ABDOMINAL EXAMINATION

Afonso Sequeira 3rd year – General Medicine



MASARYK UNIVERSITY FACULTY OF MEDICINE Masaryk International Medical Students Association



••• GASTROINTESTINAL EXAMINATION

General examination

- General inspection
- Hands and arms
- Face, eyes and mouth
- Neck

Abdominal examination

- Inspection
- Palpation
- Percussion
- Auscultation

GENERAL INSPECTION

- Nutritional state (wasting)
- Pallor
- Jaundice (liver disease)
- Pigmentation (hemochromatosis)
- Mental state (encephalopathy)

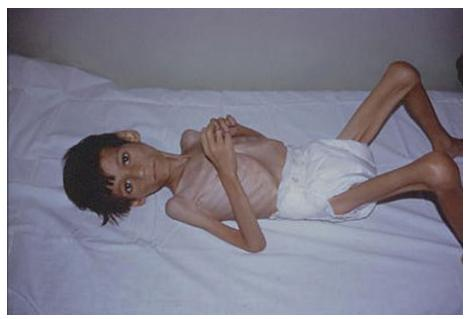

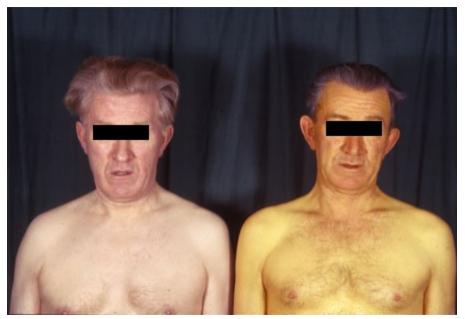

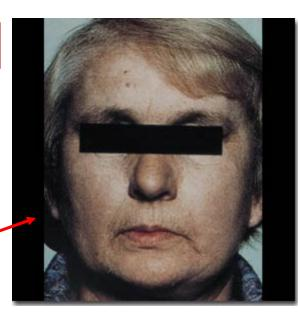

••• HANDS

- Nails
 - Clubbing
 - Koilonychia
 - Leuconychia
- Palmar erythema
- Dupuytren's contractures
- o <u>Hepatic flap</u>

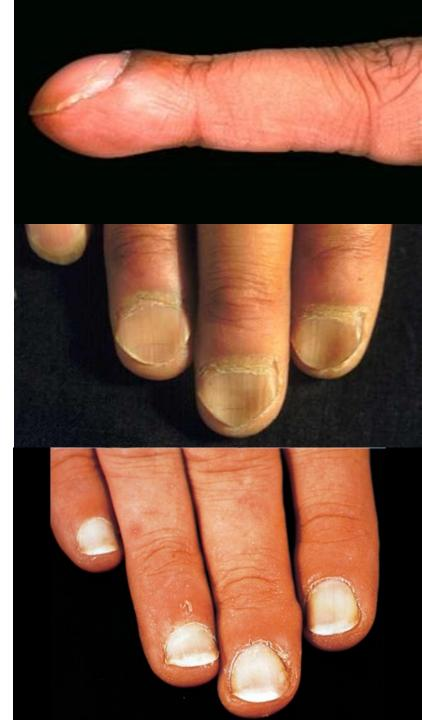



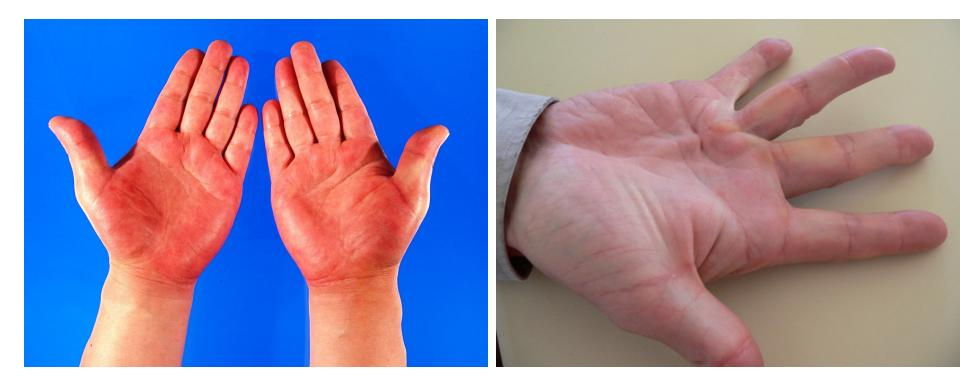

Palmar erythema

Dupuytren's contractures



- Spider naevi (telangiectatic lesions)
- Bruising
- Wasting
- Scratch marks (chronic cholestasis)

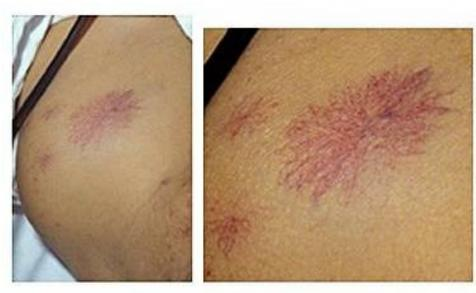

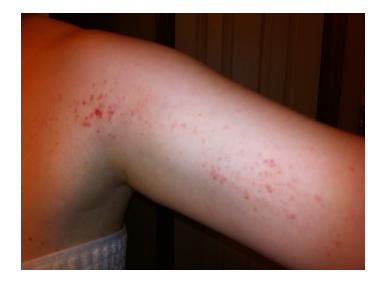

••• **FACE, EYES**

- Conjuctival pallor (anaemia)
- Sclera: jaundice, iritis

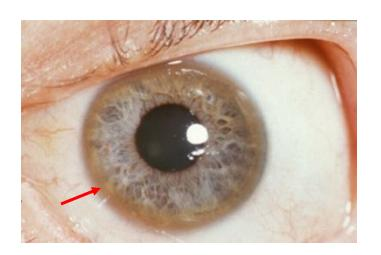

- Cornea: Kaiser Fleischer's rings (Wilson's disease)
- Xanthelasma (primary biliary cirrhosis)
- Parotid enlargement (alcohol)

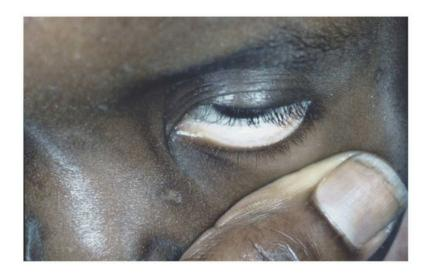

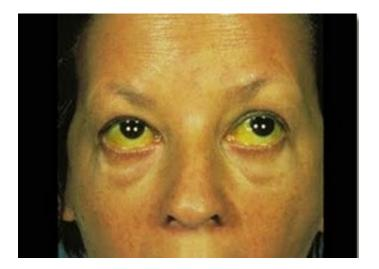

Parotid enlargement

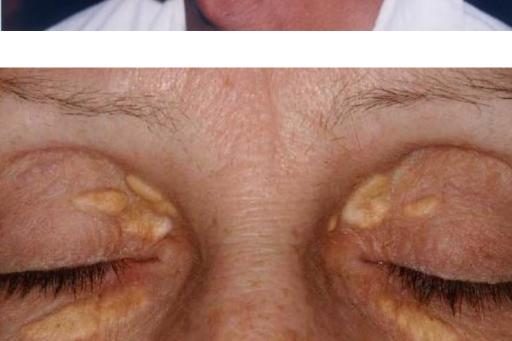

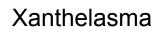

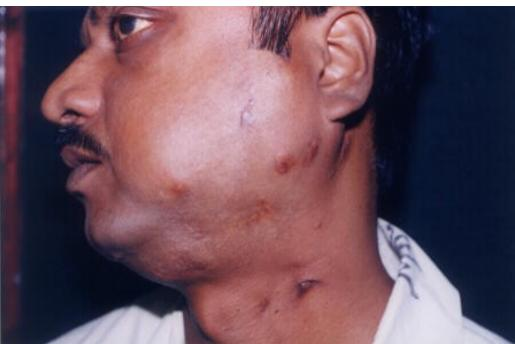



••• I... AND MOUTH

- Breath (fetor hepaticus)
- o Lips
 - Angular stomatitis
 - Cheilitis
 - Ulceration
 - Peutz-Jeghers syndrome
- o Gums
 - Gingivitis, bleeding
 - Candida albicans
 - Pigmentation
- o Tongue
 - Atrophic glossitis
 - Leicoplakia
 - Furring

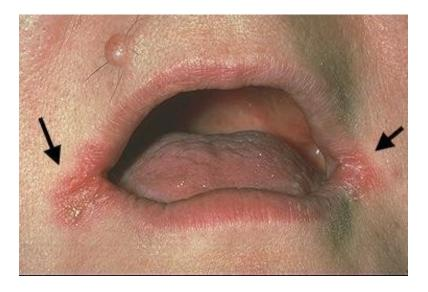

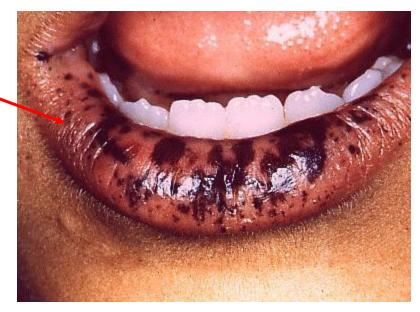

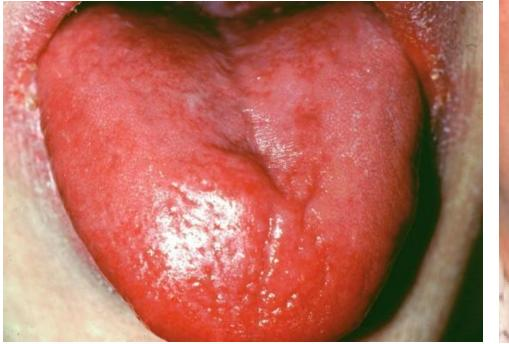

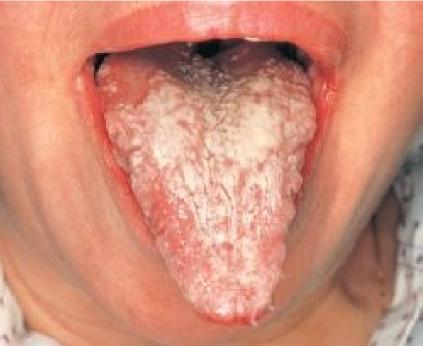

Atrophic glossitis

Thrush

••• NECK AND CHEST

- Cervical lymphadenopathy
- Left supraclavicular fossa (Virchov's node)
- o Gynaecomastia
- Loss of hair

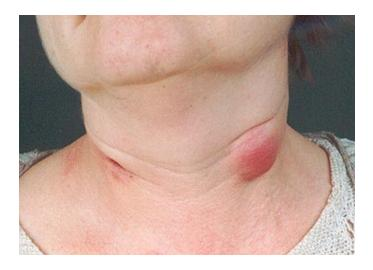

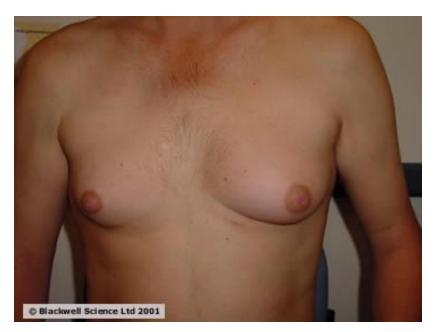

Abdomen can be divided in four quadrantsPatient should be lying on supine position

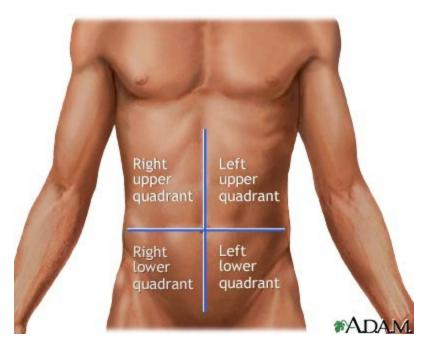



- Shape and movements
- Scars
- Distension
 - Localised: mass, organomegaly
 - Generalized: 5 F's
- Prominent veins (caput medusae)
- Striae
- o Bruises
- Pigmentation
- Visible peristalsis

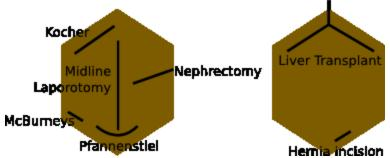

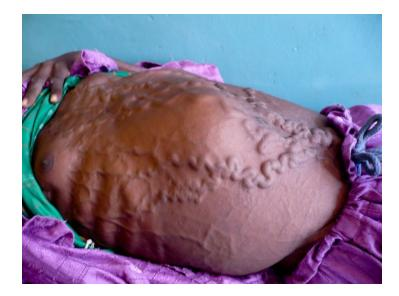



Tête de Méduse, by Peter Paul Rubens (1618)



 $\bullet \bullet \bullet$

Campbell de Morgan spots

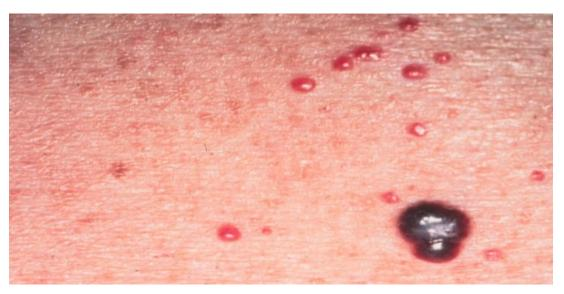

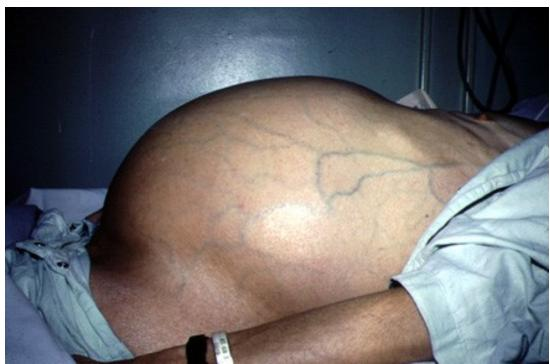

Ascitic abdomen

- 1. Ensure that your hands are warm
- 2. Stand on the patient's right side
- 3. Help to position the patient
- 4. **Ask** whether the patient feels any pain before you start
- 5. Begin with **superficial** examination
- 6. **Move** in a systematic manner through the abdominal quadrants
- 7. Repeat palpation **deeply.**

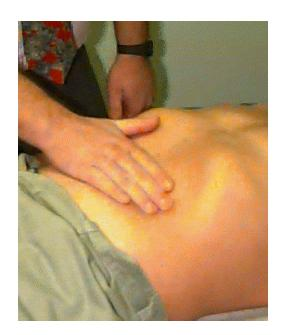

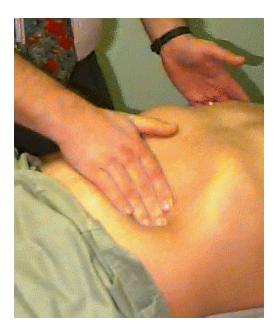

BODMINAL EXAMINATION PALPATION

- **Tenderness**: discomfort and resistance to palpation
- Involuntary guarding: reflex contraction of the abdominal muscles
- Rebound tenderness: patient feels pain when the hand is released
- Tenderness + rigidity: perforated viscus
- Palpable mass (enlarged organ, faeces, tumour)
- Aortic pulsation

•••• ABDOMINAL EXAMINATION MURPHY'S SIGN

- Pain in RUQ
- Inflammation of gallbladder (cholecystitis)
- Courvoisier's law

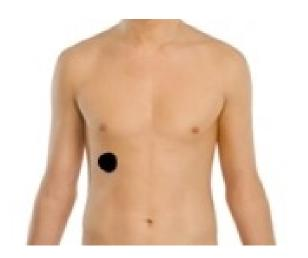

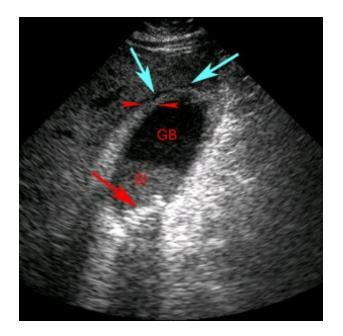

- o a.k.a. rebound tenderness
- Pain upon removal of pressure rather than application of pressure to the abdomen
- Peritonitis and/ or appendicitis

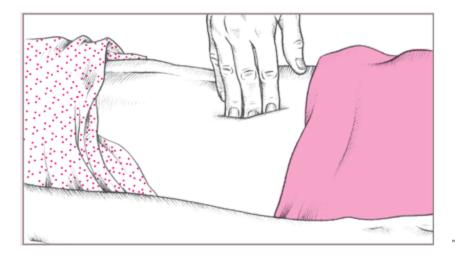

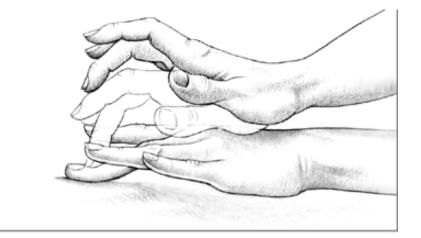

ABDOMINAL EXAMINATION MCBURNEY'S POINT

- 1/3 ASIS to umbilicus
- Location of AV in retrocecal position
- Deep tenderness (= acute appendicitis)

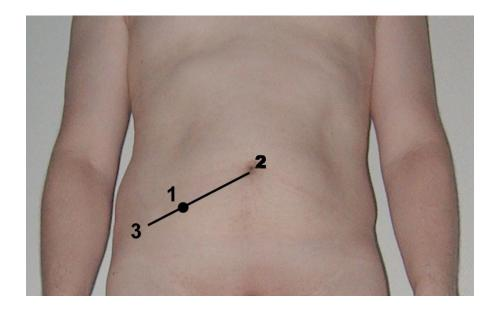

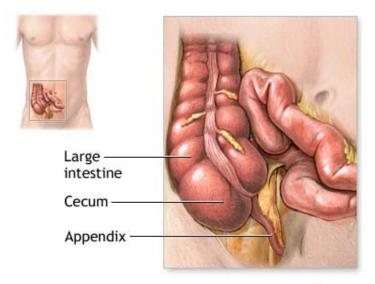



- Place the palm of your left hand against the left side of the abdomen
- Flick a finger against the right side of the abdomen
- Ask the patient to put the edge of a hand on the midline of the abdomen
- If a ripple is felt upon flicking we call it a fluid thrill = ascites

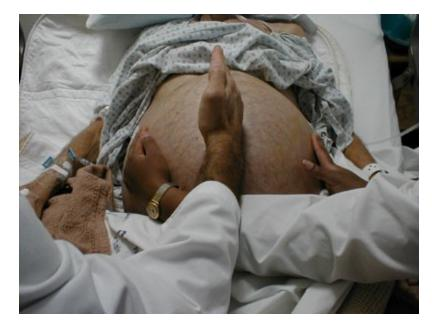

BODMINAL EXAMINATION PALPATION OF THE LIVER

- 1. Start palpating in the right iliac fossa
- 2. Ask the patient to take a deep breath in
- 3. Move your hand progressively further up the abdomen
- 4. Try to feel the liver edge

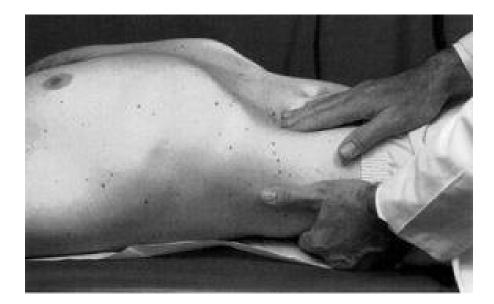

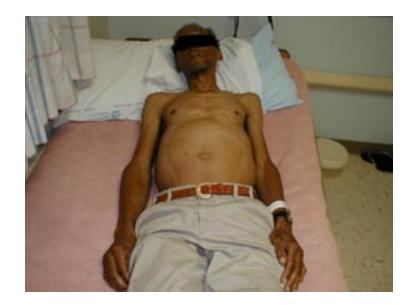

- 1. Roll the patient towards you
- 2. Palpate with your left hand while using your left hand to press forward on the patient's lower ribs from behind
- 3. Feel along the costal margin

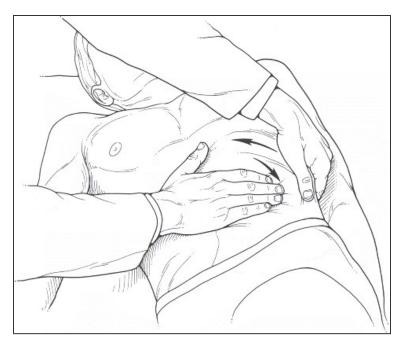

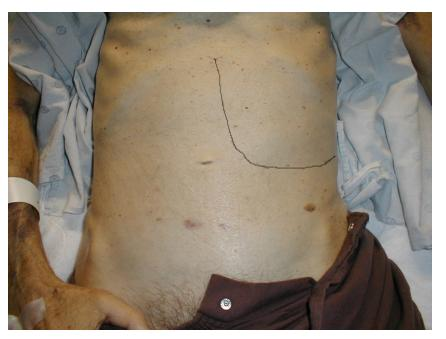



- Dull sounds: solid or fluid-filled structures
- **Resonant sounds**: structures containing air or gas

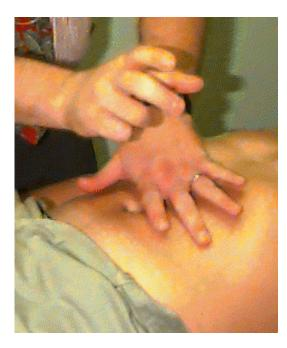

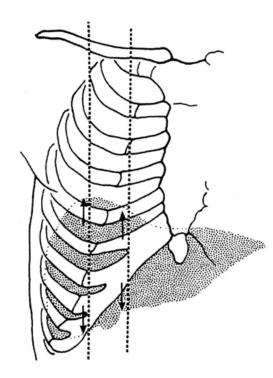

ABDOMINAL EXAMINATION AUSCULTATION

- Place the diaphragm of the stethoscope to the right of the umbilicus
- Bowel sounds (borborygmi) are caused by peristaltic movements
- Occur every 5-10 sec.
- Absence of b.s.: paralytic ileus or peritonitis
- Bruits over aorta and renal a. could be a sign of an aneurysm and stenosis

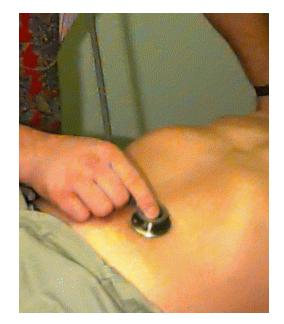

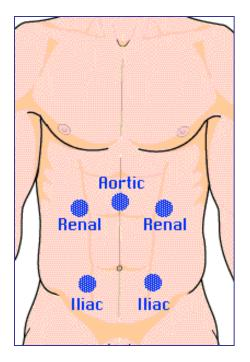









THANK YOU FOR YOR ATTENTION.

Afonso Sequeira 3rd year – General Medicine FRENETIC WANDERINGS WWW.SWENSONFUNNIES.COM





MASARYK UNIVERSITY FACULTY OF MEDICINE



