# Infection of bones and joints

Rozkydal, Z.

 Causal organism:
 Gram- positive and Gram- negative with aerobic or anaerobic metabolism

- Gram +:
- Staphylococcus aureus in 80 %
   Streptococcus pyogenes
- Staphylococcus epidermidis
- Haemofilus influenzae

- Gram :
- Escherichia coli
- Klebsiella
- Proteus vulgaris
- Pseudomononas aeruginosa
- Salmonella, Shigella
- Clostridium

They way of infection

- Haematogenous seeding from infection focus in the body
- Suppurative focus in the vicinity (phlegmona, absces, Batson plexus in urinary tract infection)
- Dirrect transport (open fracture)

## Typical localisation -Metaphysis of long bone

#### More often in children

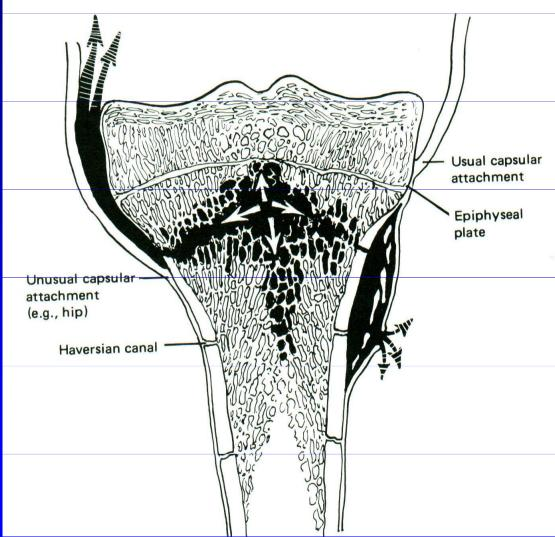

Hyperemia, swelling, pus Subperiostal abscess Disturbace in circulation, infective trombosis Osteolytic lesion Necrosis of bone, sequestra Sequestra of the whole diaphysis - involucrum Destruction of growth plate Spread into the lungs and other bones Sepsis

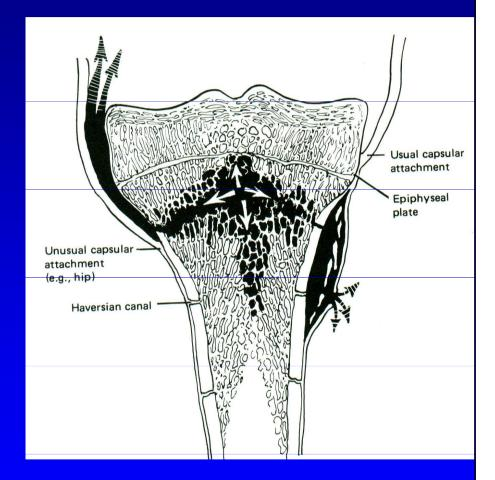

In children up to six months: spread through growth plate In children above six months: growth plate is a barrier

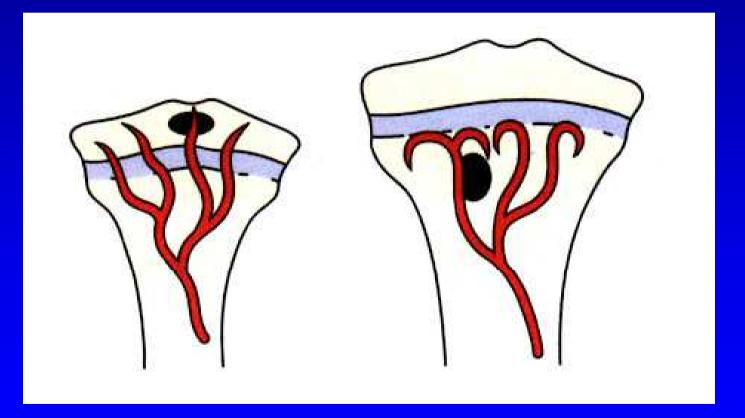

Local symptoms: Rubor, calor, dolor, tumor, functio laesa Tenderness, fistula, discharge

Systemic symptoms: Fever ( septic fever – two degress between in the morning and in the afternoon) Shivering Fatique Tachycardia, tachyponoe,hypotension Nausea, stomach problems

# Laboratory tests

- Leucocytosis
- ESR
- CRP
- Differential blood test
- Electrophoresis of proteins
- Metabolic acdosis
- Bacteriological examination from the pus
- Haemoculture

#### Radiological finding

Swelling of soft tissues Irregular rarefaction in bone Osteolysis in the metaphysis Elevated periosteum Sequestra

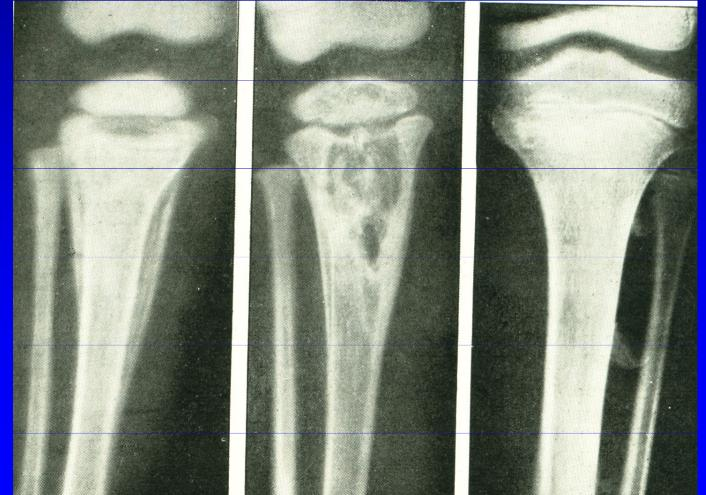

#### Radiological finding

Swelling of soft tisseue Irregular rarefaction in bone Osteolysis in the metaphysis Elevated periosteum

Sequestra

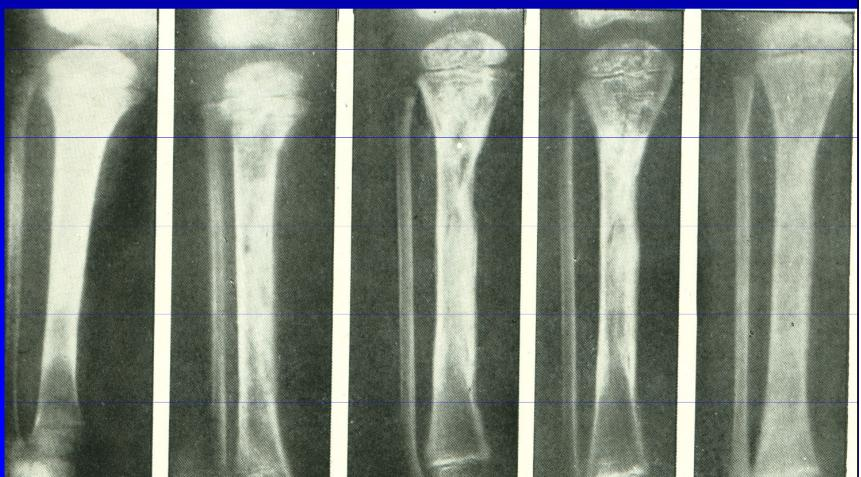

Bed rest, splinting Analgetics Antibiotics i.v. for 2 weeks, than oraly 6-12 weeks (amoxicilin/ ac. clavulanicum Ciprofloxacin Cefalosporins Gentamycin) Vancomycin - in MRSA infection Change of antibiotics – according bacteriological examination



Aspiration of the abscess Drilling of the bone and decompression Drainage Local application of antibiotics

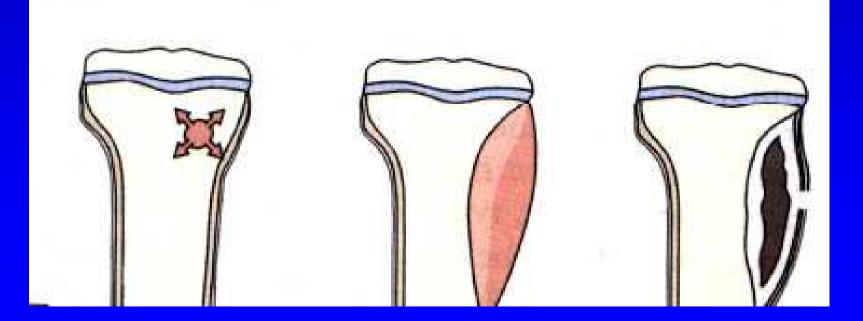

#### Posttraumatic osteomyelitis

Antibiotics Debridement Rinsing lavage Removal of internal fixation External fixator Local application of antibiotics

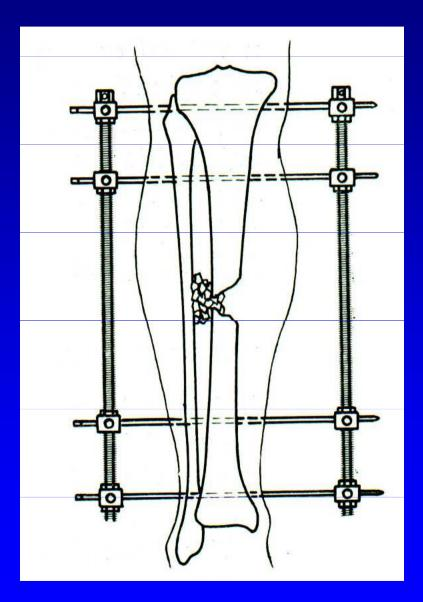

#### Subacute osteomyelitis

#### Less virulent organims Mild symptoms

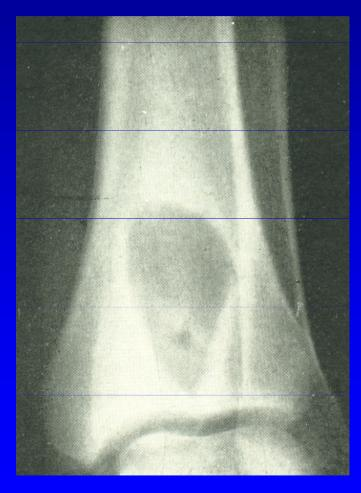

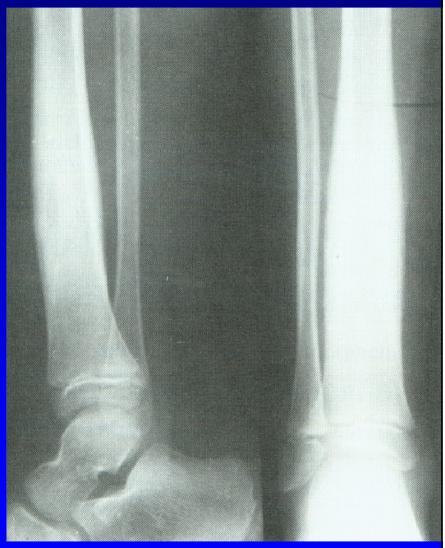

Brodie's abcess

Sclerosis of bone

#### Osteomyelitis of the vertebra

Slow onset Subfebrilia Back ache Limited movements Tenderness Spasm of paravertebral muscles

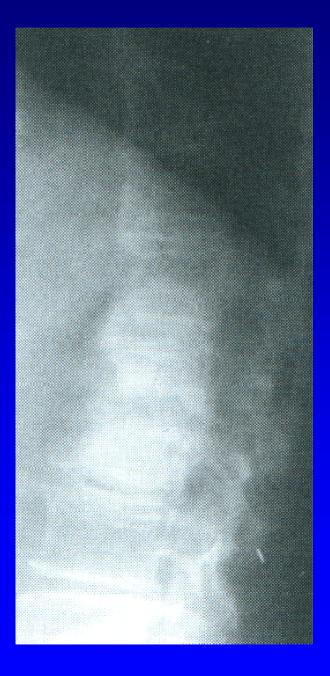

# Radiological finding

Swelling of soft tissue Erosion of the end plates Osteolysis and destruction Narrowing of intervertebral space

#### MRI

Scintigraphy

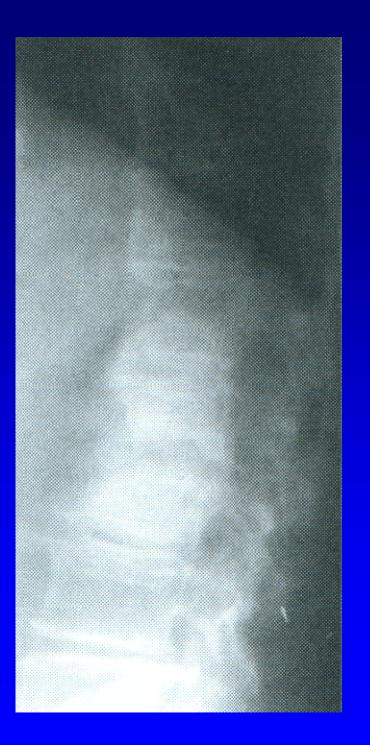

## Management

Bed rest, orthesis Antibiotics i.v., after 2-3 weeks oraly 6-12 weeks If not succesul – aspiration from the abscess Drainage, debridement, sequestrotomy Antibiotics localy

# Chronic osteomyelitis

Cause: not succesfull treatment of acute stage imunodeficiency high virulent organism

Sequestra - necrotic bone surrounded by pus and granulation tissue

Pyogenic membrane
Sclerotic surrounding
prevents revasculation and transport of antibiotics

Diffuse rarefaction and osteolysis

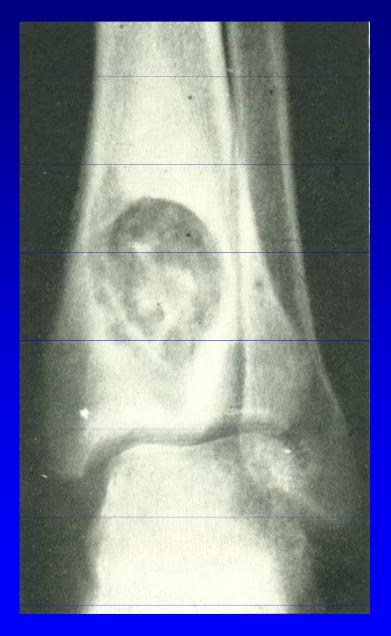



Pain, tenderness, limited function Discharging sinuses Sequestra Recurrence of acute stage Fatique Cachexia

## Radiological finding

Combination of rarefaction and sclerosis of bone Sequestra Periosteal apposition of bone

Fistulography MRI CT

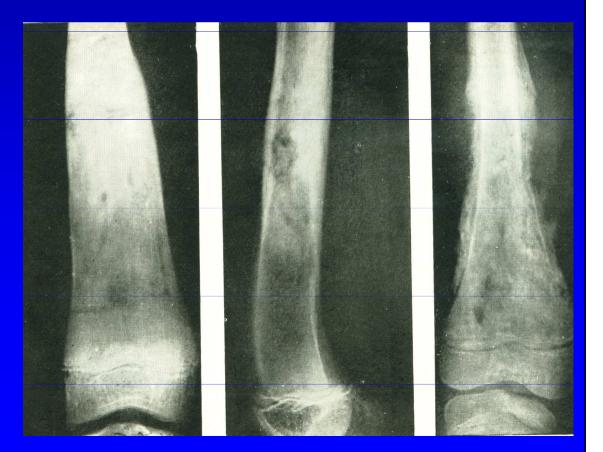

#### Combination of rarefication and sclerosis of bone Sequestra Periosteal apposition of bone

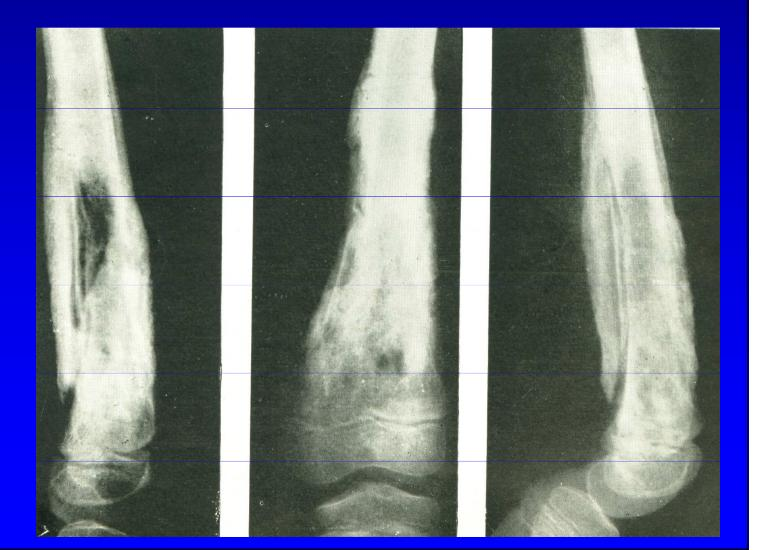

## Management of chronic osteomyelitis

The rule: ubi pus, ibi evacua ! Sequestrotomy, lavage Local antibiotics – garamycin Systemic antibiotics Support of imunity

Seldom: conservative treatment

## Postoperative infection

**Periprosthetic infection** - Up to 2 weeks: debridement, lavage, synovectomy - Later: one stage revision two stage revision (spacer) Girdlestone, Prostalac

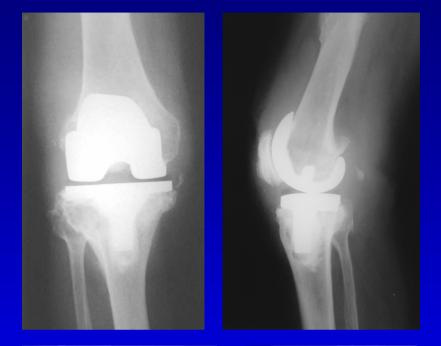

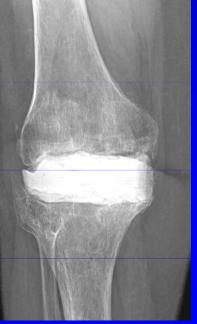

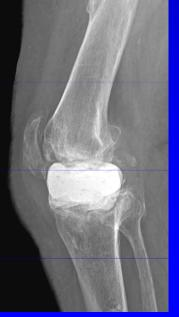



**Recurrence of infection** Growth arrest – shortening of the extremity Weakness of muscles Joint contracture Septic arthritis Amyloidosis **Epidermoid carcinoma Patological fracture** Sepsis

## Septic athritis

#### Suppurative arthritis of the joint

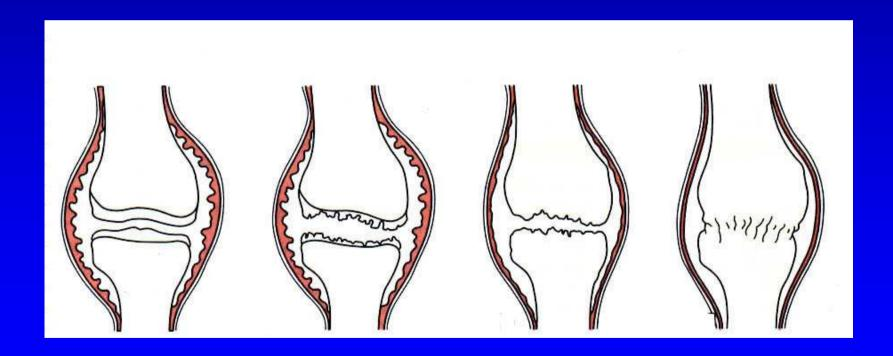

# Septic arthritis

- Gram +:
- Staphylococcus aureus
- Streptococcus pyogenes
- Staphylococcus epidermidis
- Haemofilus influenzae
- Gonococcus
- Pneumococcus

# Septic arthritis

- Gram :
- Escherichia coli
- Klebsiella
- Proteus Hauseri
- Pseudomononas aeruginosa
- Salmonella

## The way of infection

Haemotogenous seeding

From metaphysis – hip, elbow

Direct wayby aspiration, surgery, trauma

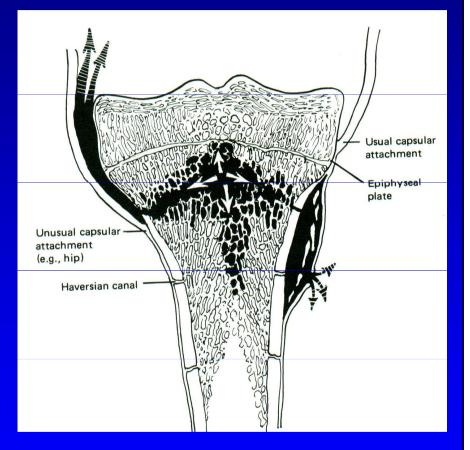

# 1. Synovitis purulenta synovial membrane is thick, pus

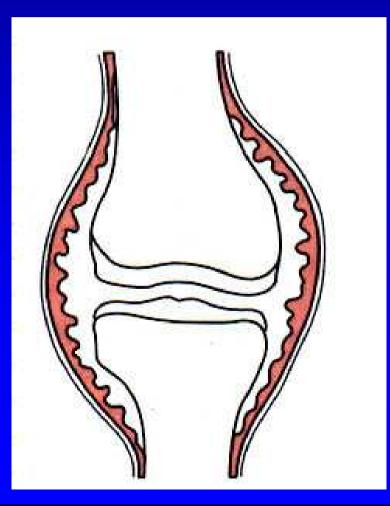

2. Phlegmona of joint capsule The whole joint capsule is involved, pus and granulation tissue, erosions of the cartilage, pannus formation

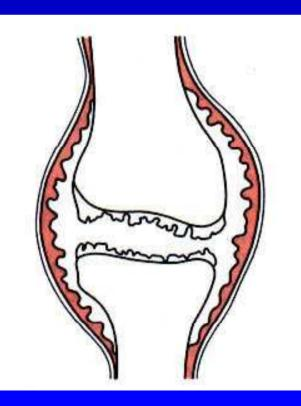

3. Panarthritis. Inflamation involves the joint and periarticular tissues, abscesses, destruction of cartilage, fibrous or osseous ankylosis

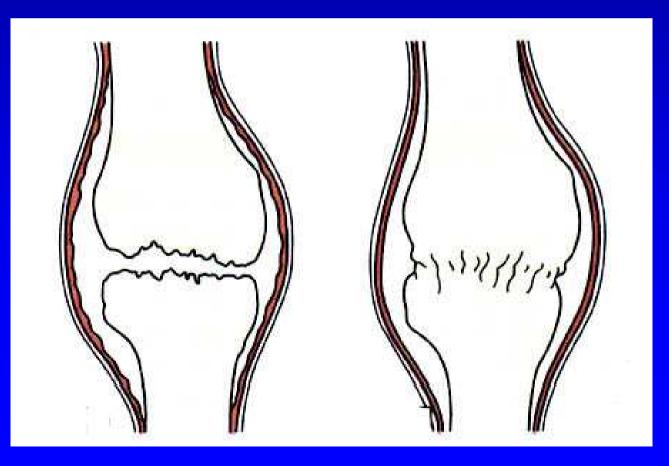

## Local symptoms Rubor, calor, dolor, tumor, functio laesa tenderness, discharge from sinuses

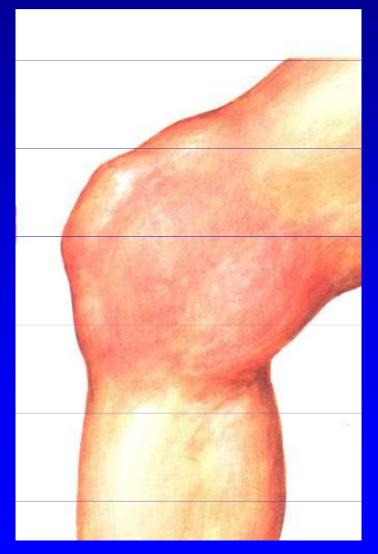

#### Systemic symptoms:

Fever ( septic fever – two degress between in the morning and in the afternoon)
Shivering
Fatique
Tachycardia, tachyponoe,hypotension
Nausea, stomach problems

### Newborn septic arthritis

X-ray: Soft tissue swelling Widening of joint space **Pathological subluxation Periostal thickening Rarefication of epiphysis** and metaphysis Later on narrowing of joint space

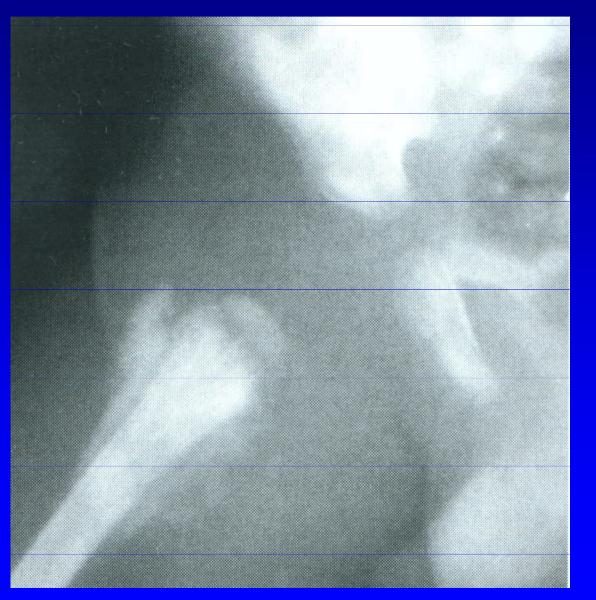

### Adult septic arthritis

X-ray: Soft tissue swelling Widening of joint space **Pathological subluxation Periostal thickening Rarefaction of epiphysis** and metaphysis Later on narrowing of joint space

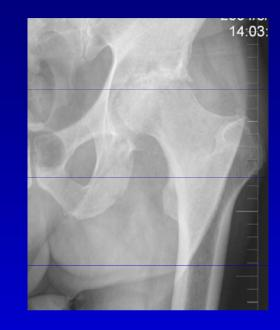

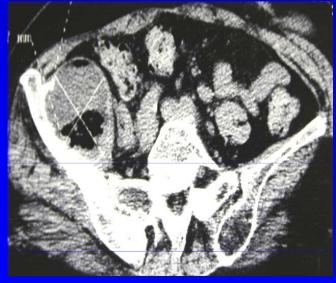

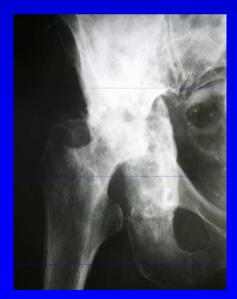

# Laboratory tests

- Leucocytosis
- ESR
- CRP
- Differential blood test
- Electrophoresis of proteins
- Metabolic acdosis
- Bacteriological examination from the pus
- Haemoculture

## Management

Aspiration Splinting, analgetics Antibiotics i.v., after 2 weeks oraly 6-12 weeks Arthroscopy and lavage Incision and drainage

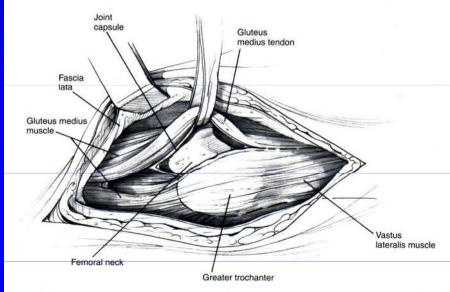

# Sequelae

Osteoarthritis Epiphyseal destruction Necrosis Disturbace of growth plate Ankylosis Subluxation or dislocation Sepsis

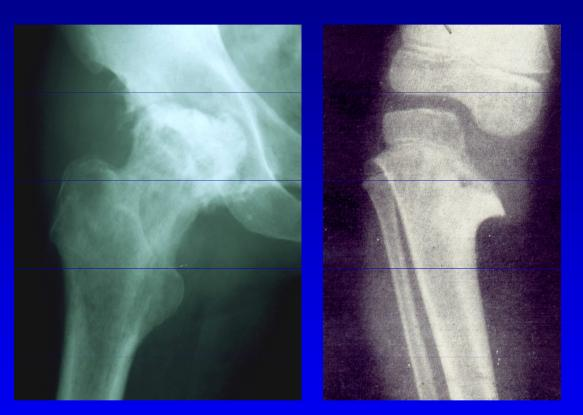

#### Tuberculosis Granuloma formations Nodes 1-2 mm connecting together The cause- Mycobacterium tuberculosis Mycobacterium bovis Haemotogenous seeding (from lungs)

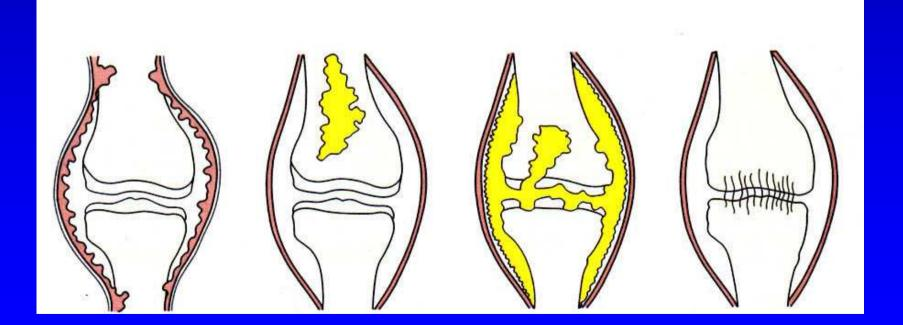

## Patological anatomy

Proliferative form (tbc granuloma, fungus)
 Exsudative form (caseation, hydrops, empyema)
 Miliar TB nodes:
 Langerhans cells (with Mycobacteria)
 Epiteloid celles, lymfoid cells
 Nodes form TB granuloma

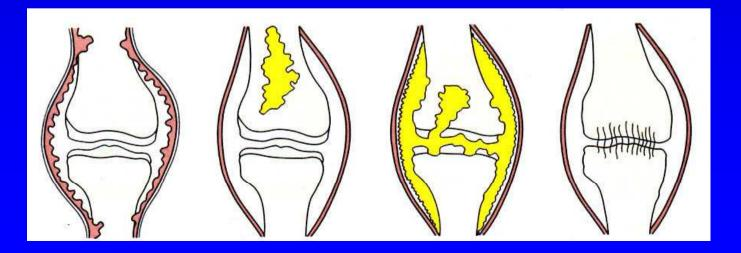

Patological anatomy Cold abscess Hydrops Fungus Starts as synovitis or spreads from epiphysis Slow progression Destruction of cartilage Fibrous or osseous ankylosis

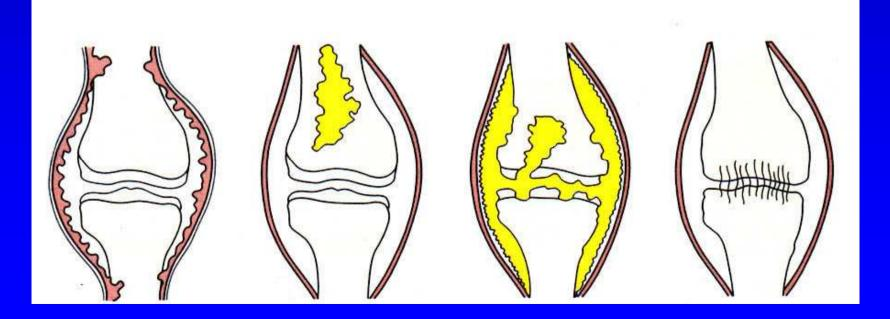

## TB coxitis

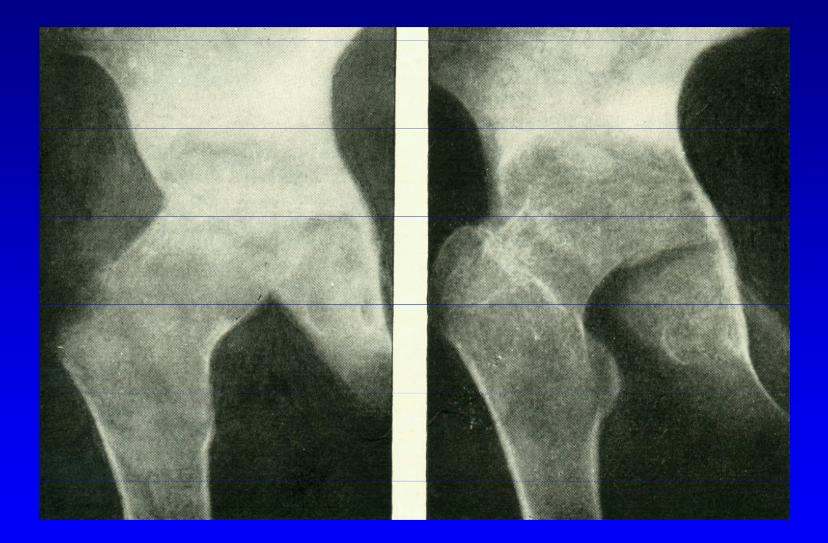

# TB of the knee joint

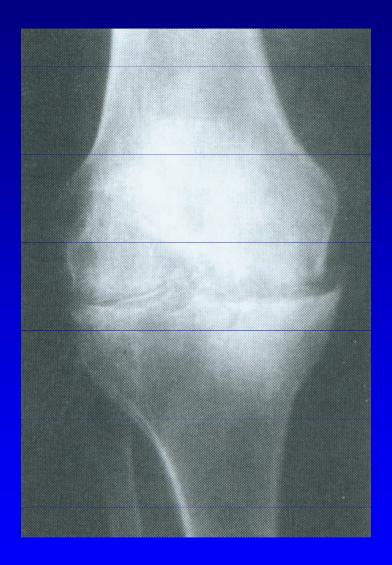

### TB paraarticular lesion in metaphysis

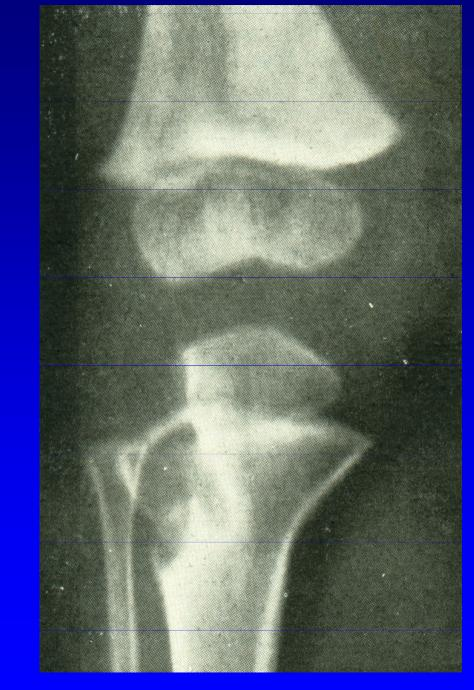

### TB of the knee joint- subluxation

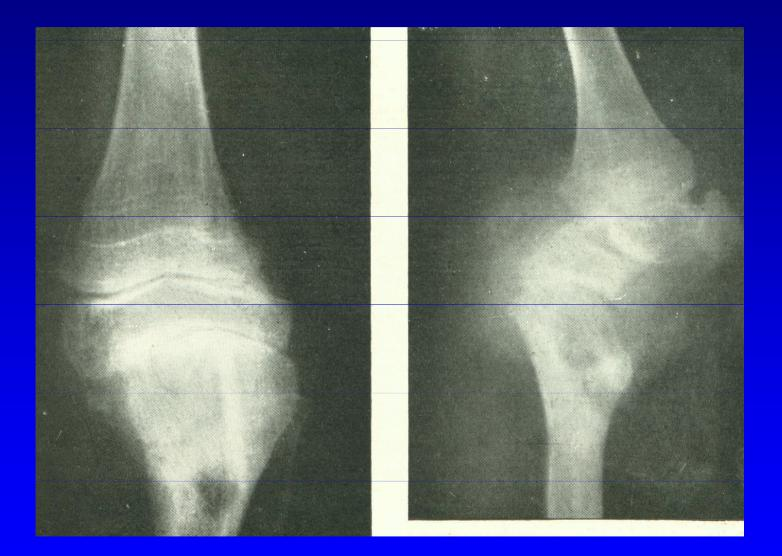

# Diagnostics

Aspiration Biopsy Histology PCR (polymerase chain reaction) Serology: IgM, IgA, IgG MTD test : Mycobacterium tuberculosis direct test – amplification of RNA with chemiluminiscent agent

#### TB coxitis helad by extraarticular arthrodesis

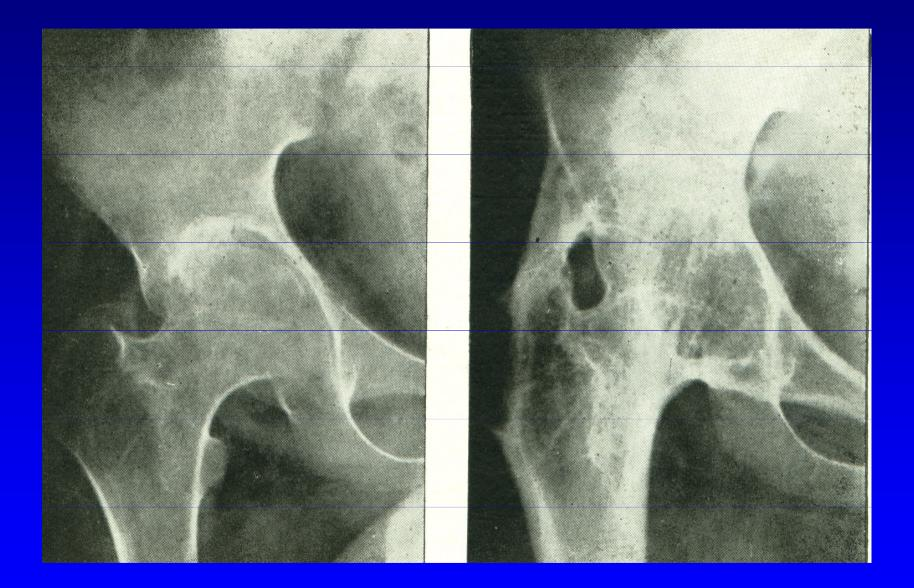

### TB arthrisis of the knee joint Arthrodesis

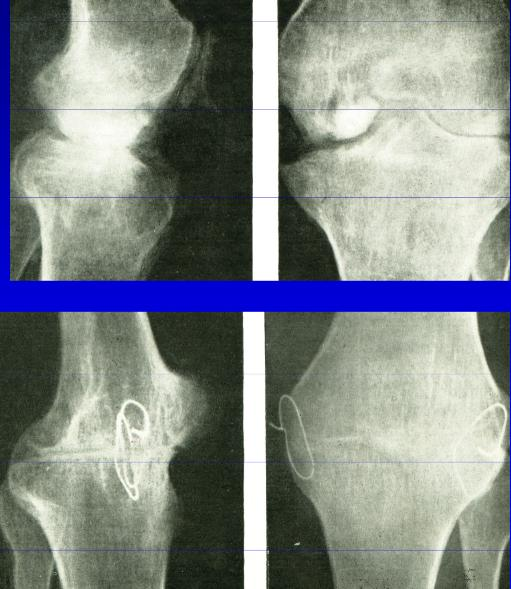

#### Management

Antituberculous chemotherapy: Two bactericid agent: Isoniazid, rifampicin, PAS, ethambutol, pyrazinamid, cycloserin, capreomycin, STM. Therapy is long-9 months at least Rest, orthesis Surgery- debridement, synovectomy, In the hip – Girdlestone resection arthrodesis

## Spina ventosa

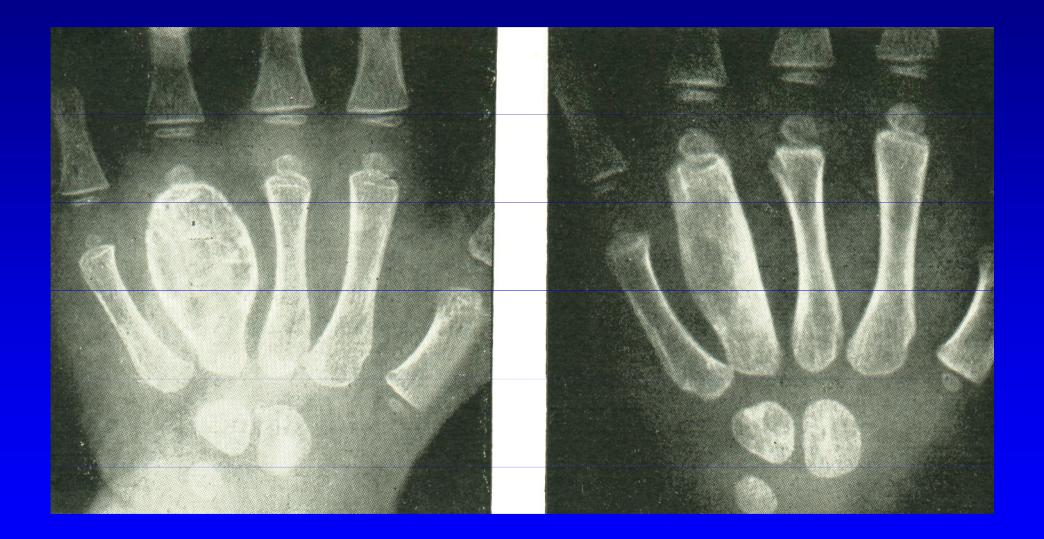

# TB spondylitis

Half of all cases Thoracic and lumbar spine- malum Potti Cervical spine -malum Rusti

Osteolytic lesion in anterior part of the body Paravertebral abscess Narrowing of disc space Spreading into the adjacent vertebra Collapse forwards Angular kyphosis

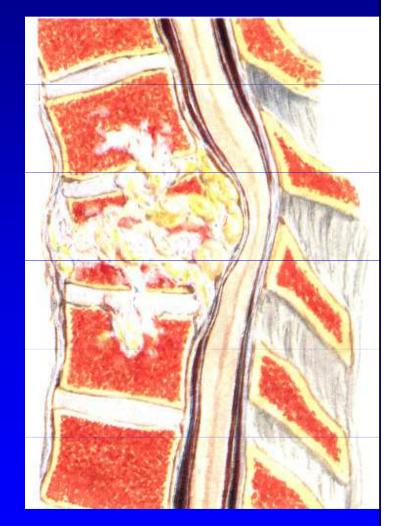



Back ache, tenderness, spasm Sharp gibbus Spasticity, paraparesis, paraplegia Sinuses from cold abscess

#### Radiological finding

Osteolytic lesion in anterior part of the body Paravertebral abscess Narrowing of disc space Spreading into the adjacent vertebra Collapse forwards Angular kyphosis

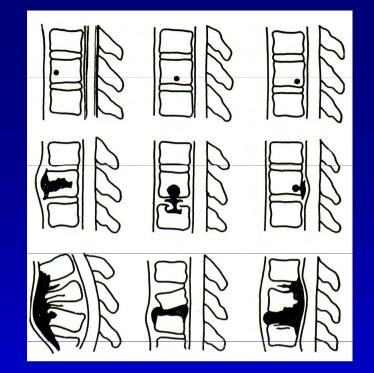

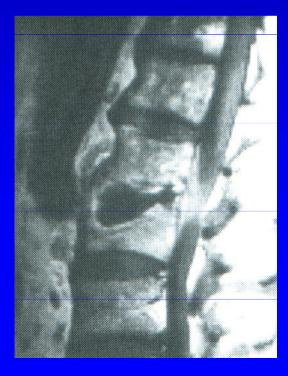

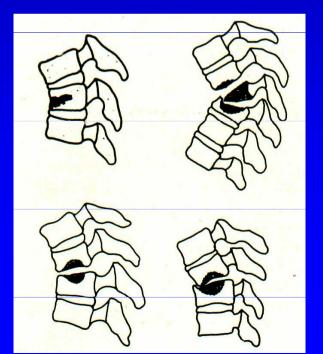

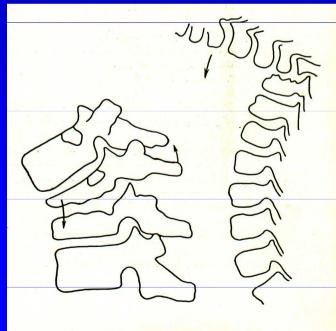

## Management

Debridement of the lesion Revision of abscess Decompression of spinal cord and nerve roots Stabilisation of the spine