

RED EYE

 "Red eye" is sign of pathology of anterior or posterior ocular segment, of orbit or of ocular adnexa.

Anamnesis

- Systemic disease
- Eye disease
- Devolopment of difficulties
- Character of diffuculties

Eyelids - blepharitis

- Blepharitis anterior and posterior
- Chronic anterior blepharitis
- Anterior blepharitis affects the area surrounding the bases of the eyelashes and may be staphylococcal or seborrhoeic

Eyelids - blepharitis

- Burning, grittiness and mild photophobia with remissions and exacerbations
- Symptoms are usually worse in the mornings

Eyelids - anterior blepharitis

- Staphylococcal blepharitis
- Hard scales and crusting mainly located around the bases of the lashes (collarettes).
- Madarosis, trichiasis and poliosis in severe long-standing cases.
- Seborrhoeic blepharitis
- Hyperaemic and greasy anterior lid margins with sticking together of lashes
- The scales are soft and located anywhere on the lid margin and lashes

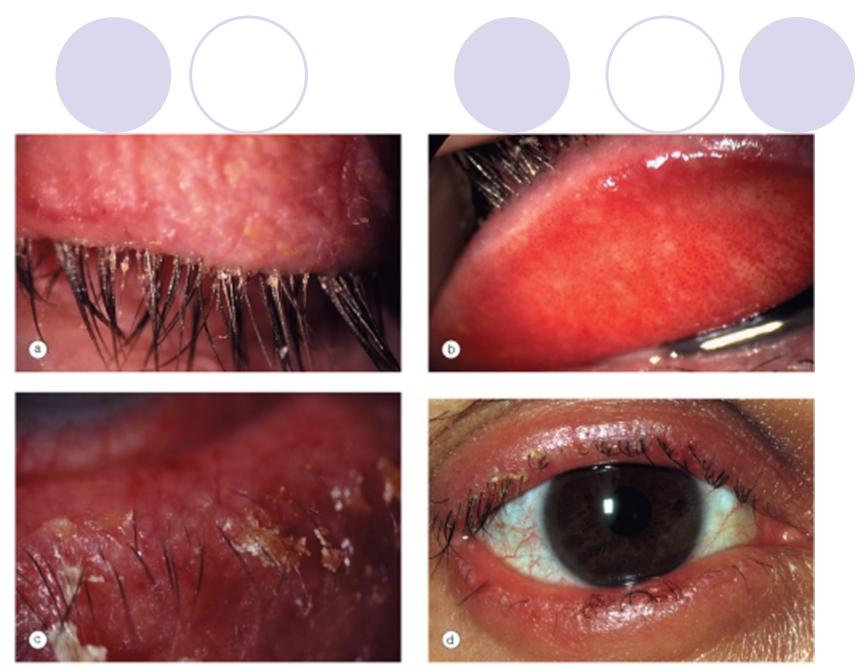

© 2007 Elsevier Ltd. Kanski: Clinical Ophthalmology 6e

Chronic seborrhoeic blepharitis

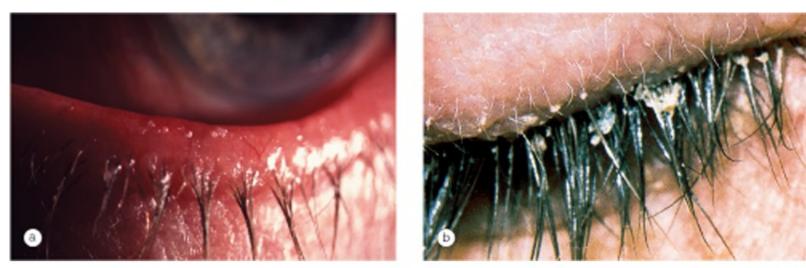

© 2007 Elsevier Ltd. Kanski: Clinical Ophthalmology 6e

Eyelids – posterior blepharitis

Chronic posterior blepharitis

Caused by meibomian gland dysfunction

Eyelids – posterior blepharitis

- Signs of meibomian gland dysfunction :
- Capping of meibomian gland orifices with oil globules
- Pouting, recession, or plugging of the meibomian gland orifices
- Hyperaemia and telangiectasis of the posterior lid margin
- Pressure on the lid margin results in expression of meibomian fluid that may be turbid or appear like toothpaste
- The tear film is oily and foamy and froth may accumulate on the lid margins or inner canthi

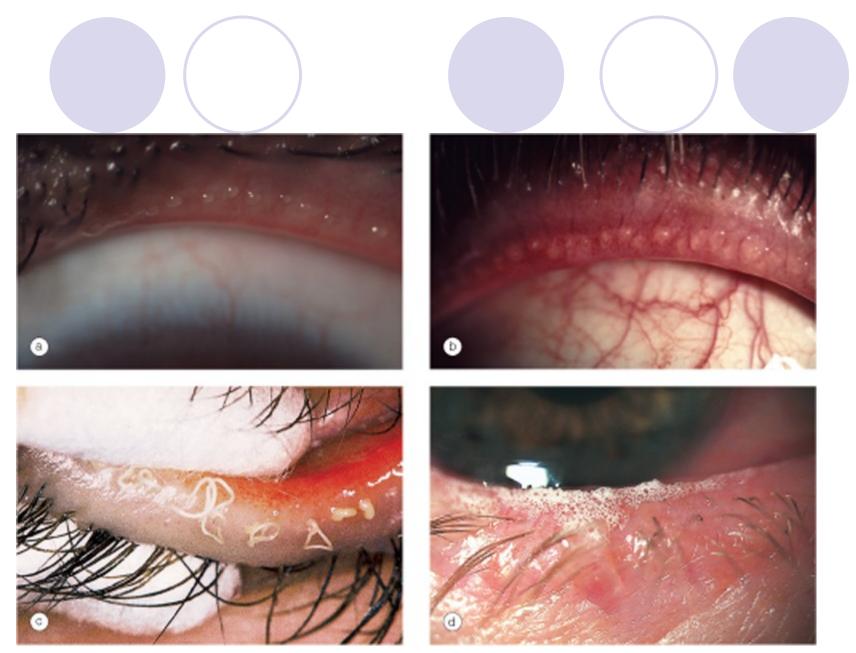

© 2007 Elsevier Ltd. Kanski: Clinical Ophthalmology 6e

Orbit – preseptal cellulitis

Infection of the subcutaneous tissues anterior to the orbital septum.

Causes

- Skin trauma laceratio, insect bites (S. aureus or S. pyogenes)
- Spread of local infection from an acute hordeolum or dacryocystitis.
- From remote infection of the upper respiratory tract or middle ear by haematogenous spread
- Signs Unilateral, tender and red periorbital oedema

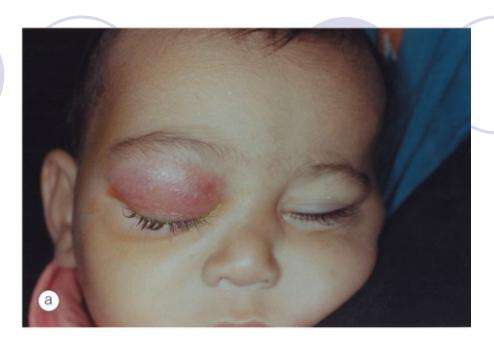

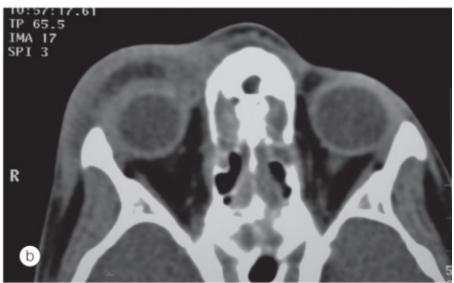

© 2007 Elsevier Ltd. Kanski: Clinical Ophthalmology 6e

Orbit - Bacterial orbital cellulitis

- Life-threatening infection of the soft tissues behind the orbital septum, mainly in children
- The most prevalent causative organisms are S. pneumoniae, S. aureus, S. pyogenes and H. influenzae.

Pathogenesis

- Sinus-related ethmoidal, typically affects children and young adults.
- Extension of preseptal cellulitis
- Local spread from adjacent dacryocystitis, and mid-facial or dental infection
- Haematogenous spread

Orbit - Bacterial orbital cellulitis

- Presentation is with a rapid onset of severe malaise, fever, pain and visual impairment
- Signs
- Unilateral, tender, warm and red periorbital oedema
- Proptosis, lid swelling
- Painful ophthalmoplegia
- Optic nerve dysfunction

Orbit - Bacterial orbital cellulitis

Complications

- Ocular complications exposure keratopathy, raised intraocular pressure, occlusion of the central retinal artery or vein, endophthalmitis and optic neuropathy
- Intracranial complications meningitis, brain abscess and cavernous sinus thrombosis
- Subperiosteal abscess along the medial orbital wall
- Orbital abscess in post-traumatic or postoperative cases.



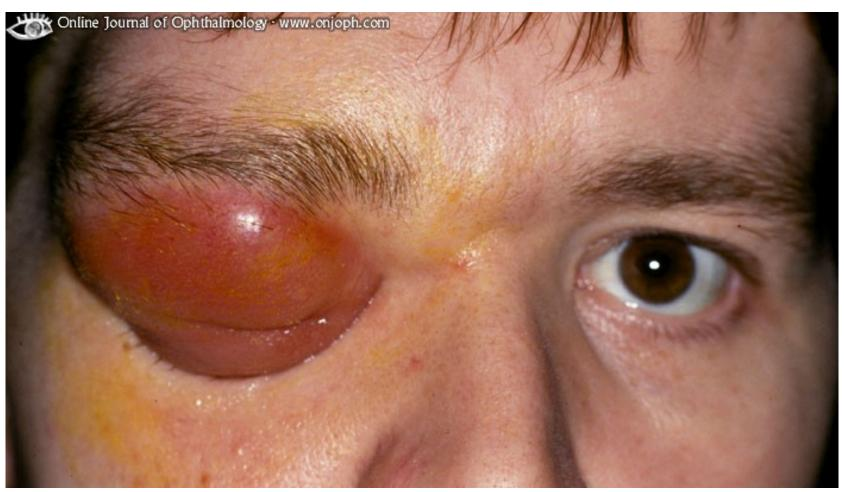

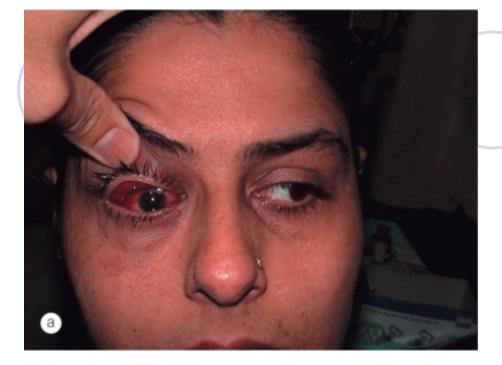

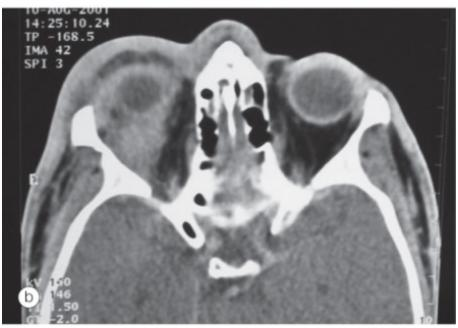

© 2007 Elsevier Ltd. Kanski: Clinical Ophthalmology 6e

Dry Eye Disorders

- There is inadequate tear volume or function resulting in an unstable tear film and ocular surface disease.
- Keratoconjunctivitis sicca (KCS) refers to any eye with some degree of dryness.
- Xerophthalmia describes a dry eye associated with vitamin A deficiency.
- Xerosis refers to extreme ocular dryness and keratinization that occurs in eyes with severe conjunctival cicatrization.
- Sjögren syndrome is an autoimmune inflammatory disease which is usually associated with dry eyes.

Dry Eye Disorders

Symptoms

 feelings of dryness, grittiness and burning worsen during the day, transient blurring of vision, redness and crusting of the lids

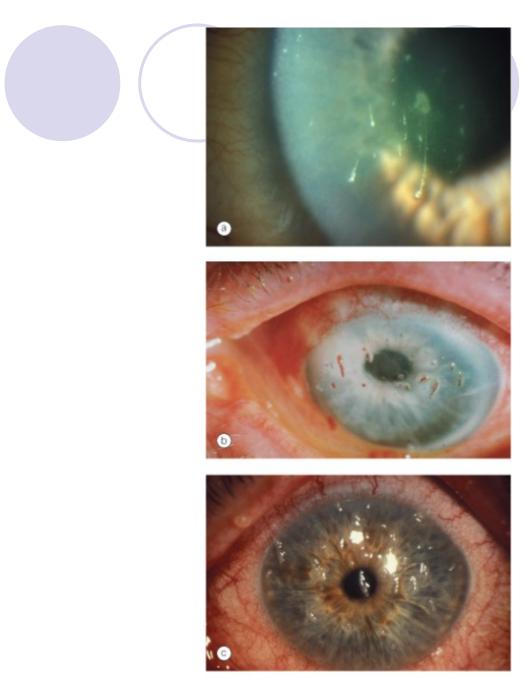

© 2007 Elsevier Ltd. Kanski: Clinical Ophthalmology 6e

Conjunctiva

 Conjunctival injection is diffuse, beefy-red and more intense away from the limbus

Instillation of 10%
phenylephrine drops
will constrict the
conjunctival and
superficial episcleral
vasculature

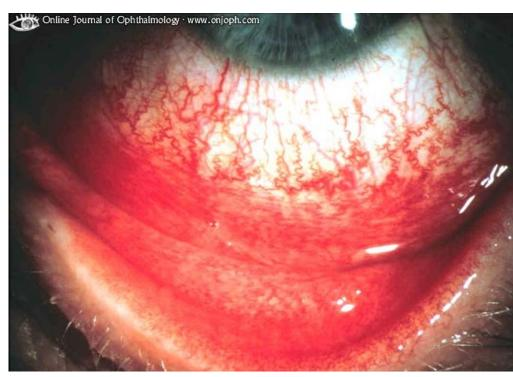

- Bacterial H. influenzae, S. pneumoniae, S. aureus
- Papillary reaction over the tarsal plates
- Mucopurulent discharge
- Gonococcal keratoconjunctivitis pseudomembrane formation, Lymphadenopathy, Corneal ulceration

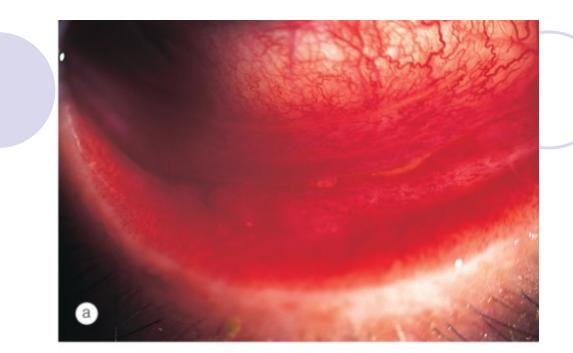

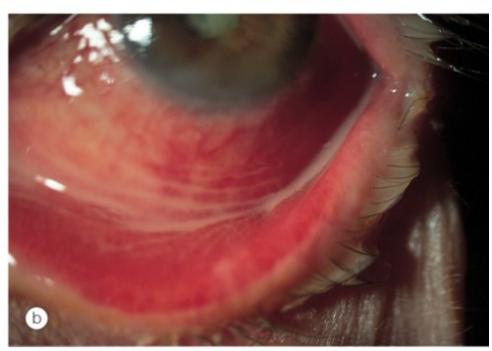

© 2007 Elsevier Ltd. Kanski: Clinical Ophthalmology 6e

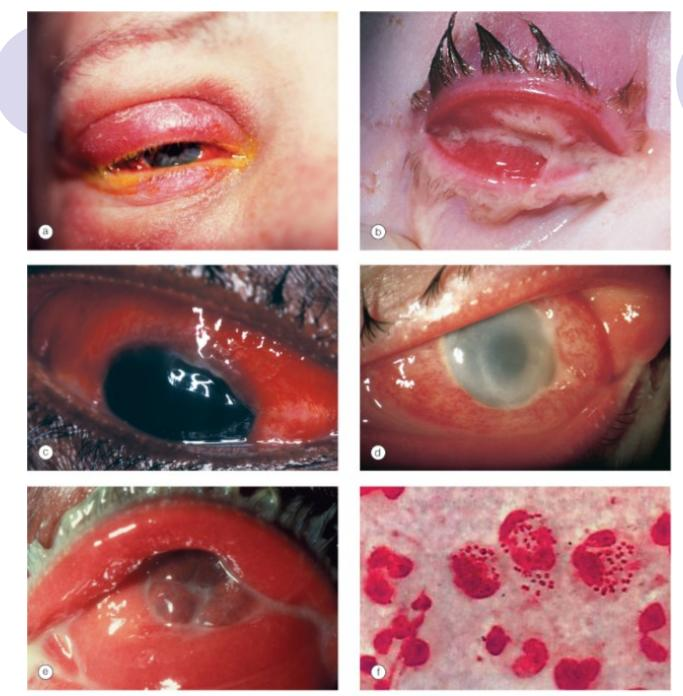

© 2007 Elsevier Ltd. Kanski: Clinical Ophthalmology 6e

- Viral conjunctivitis
- Adenoviral keratoconjunctivitis the most common external ocular viral infection
- Sporadic or occur in epidemics in hospitals, schools and factories
- Transmission of this highly contagious virus -respiratory or ocular secretions
- Dissemination is by contaminated towels or equipment such as tonometer heads

Presentation

- Unilateral watering, redness, discomfort and photophobia
- The contralateral eye is typically affected 1-2 days later, but less severely
- Eyelid oedema and tender pre-auricular lymphadenopathy.
- Follicular conjunctivitis

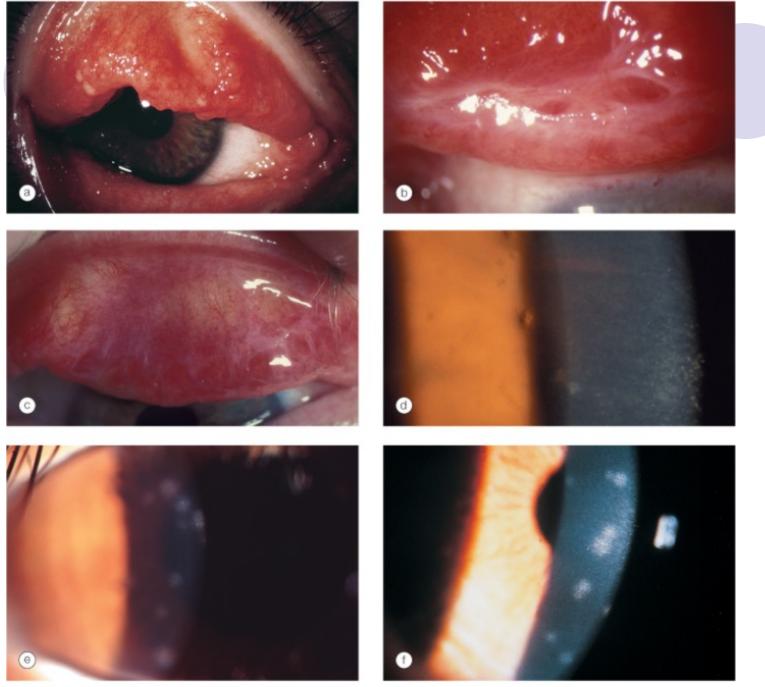

© 2007 Elsevier Ltd. Kanski: Clinical Ophthalmology 6e

- Acute allergic rhinoconjunctivitis
- Seasonal allergic conjunctivitis (hay fever) onset during the spring and summer
- The most frequent allergens are tree and grass pollens
- Perennial allergic conjunctivitis causes symptoms throughout the year with exacerbation in the autumn when exposure to house dust mites, animal dander and fungal allergens is greatest
- Presentation redness, watering and itching, associated with sneezing and nasal discharge

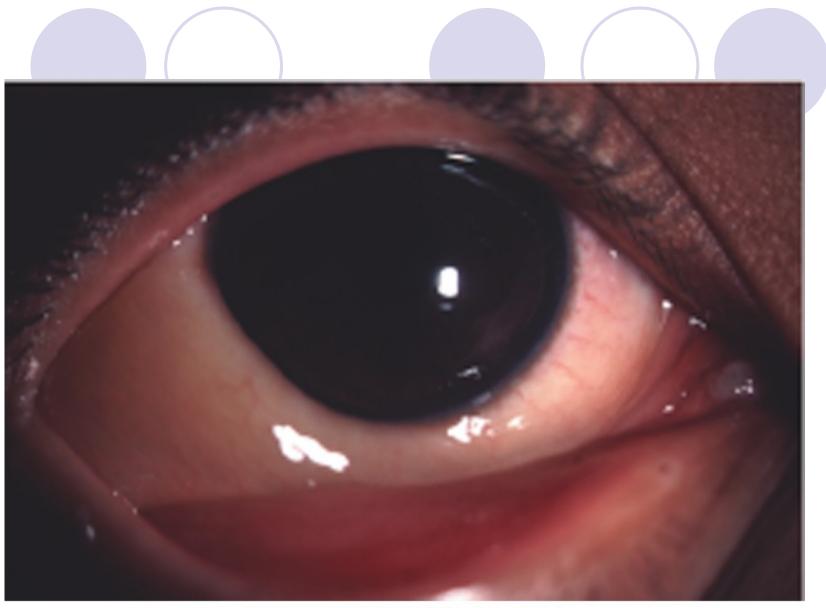

© 2007 Elsevier Ltd. Kanski: Clinical Ophthalmology 6e

Cornea – infectious keratitis

- Keratitis bacterial (P. aeruginosa ,S. aureus, S. pyogenes)
- Risk factors Contact lens wear, trauma
- Presenting symptoms pain, photophobia, blurred vision and discharge
- Signs
- An epithelial defect, infiltrate around the margin, circumcorneal injection
- Stromal oedema and small hypopyon
- Progressive ulceration may lead to corneal perforation and endophthalmitis.

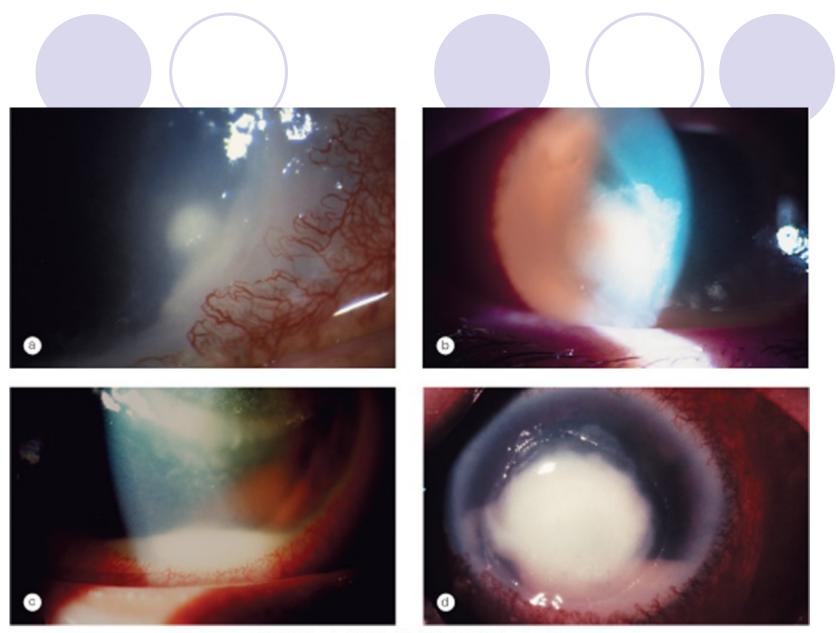

© 2007 Elsevier Ltd. Kanski: Clinical Ophthalmology 6e

Cornea – infectious keratitis

 Keratitis – fungal (stromal infiltrate with indistinct margins, surrounded by satellite lesions, hypopyon)

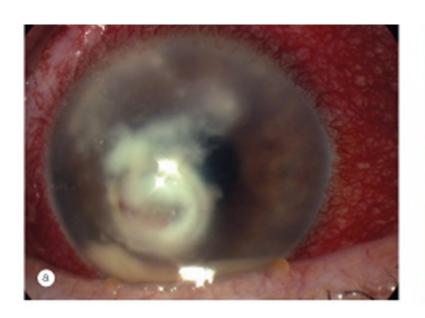

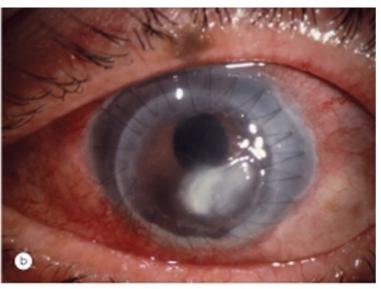

Cornea – infectious keratitis

- Keratitis viral herpes simplex virus
- linear-branching (dendritic) ulcer, corneal sensation is reduced

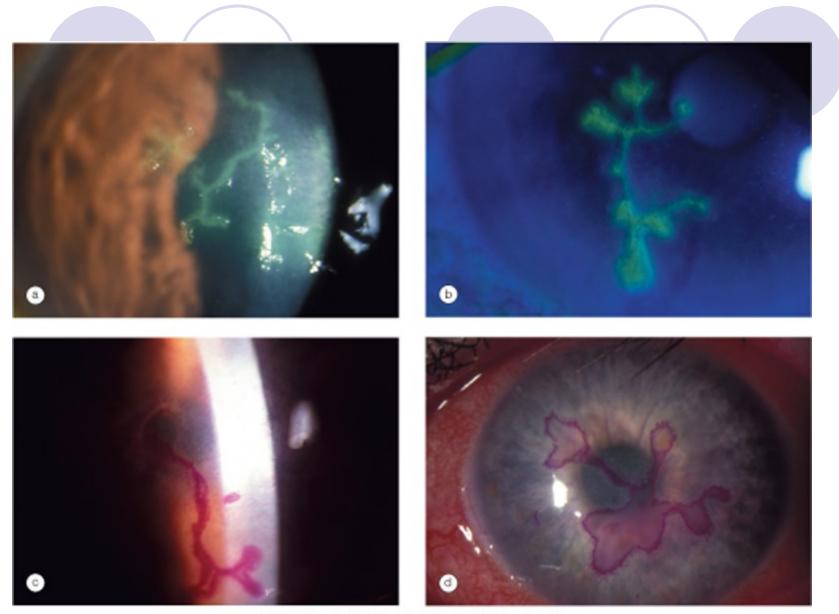

© 2007 Elsevier Ltd. Kanski: Clinical Ophthalmology 6e

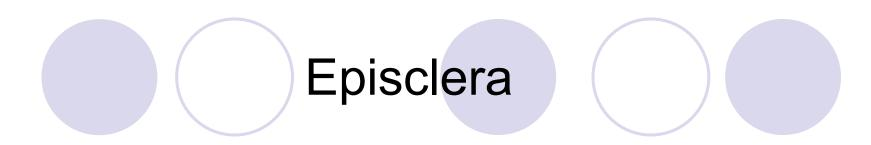

 Episcleritis – simple (sectoral or diffuse) , nodular – young, female

- Presentation always sudden
- The eye becoming red and uncomfortable within an hour of the start of an attack - hotness, pricking or generalized discomfort
- Without systemic associations

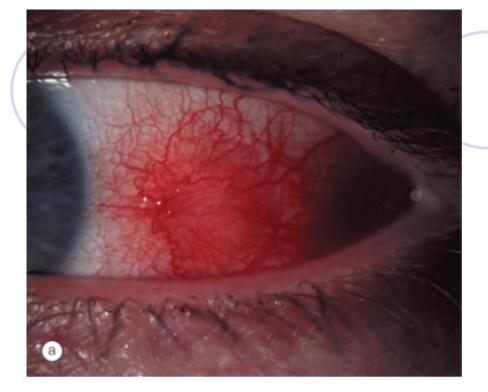

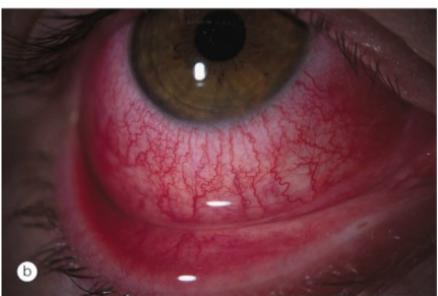

© 2007 Elsevier Ltd. Kanski: Clinical Ophthalmology 6e

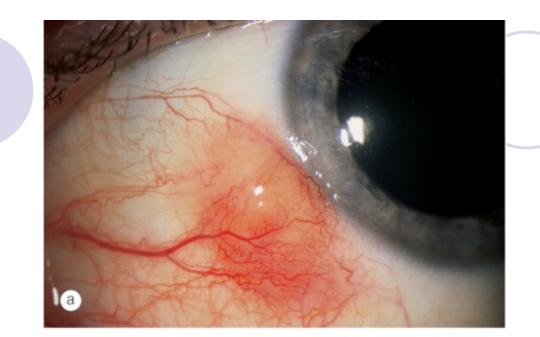

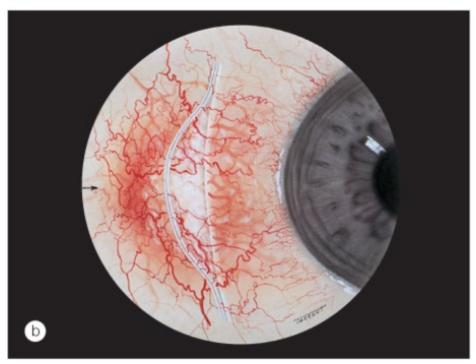

© 2007 Elsevier Ltd. Kanski: Clinical Ophthalmology 6e



- Scleritis oedema and cellular infiltration of the entire thickness of the sclera
- Anterior non-necrotizing scleritis diffuze or nodular
- Redness,pain which may spread to the face and temple

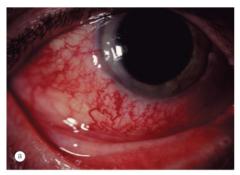

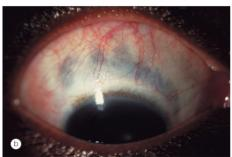

© 2007 Elsevier Ltd. Kanski: Clinical Ophthalmology 6e

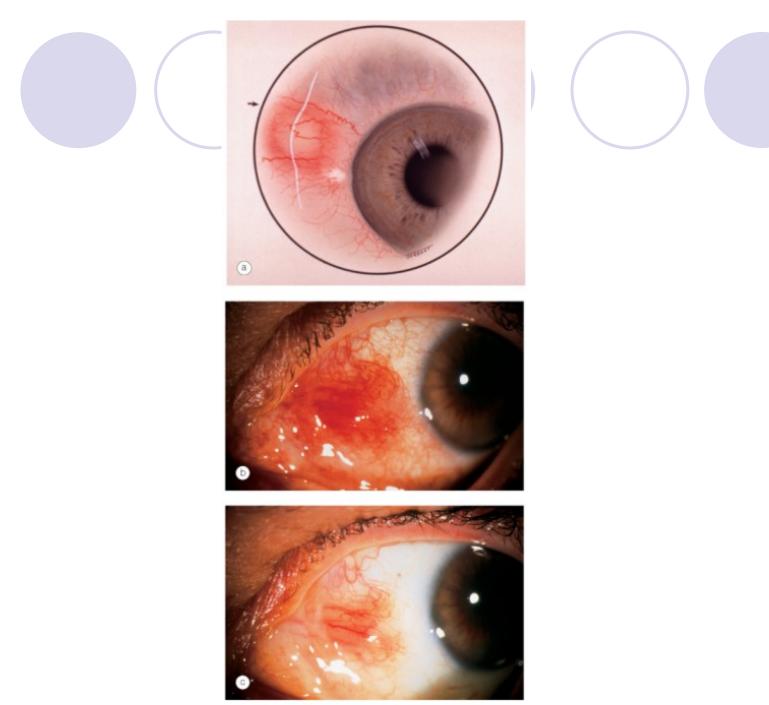

© 2007 Elsevier Ltd. Kanski: Clinical Ophthalmology 6e

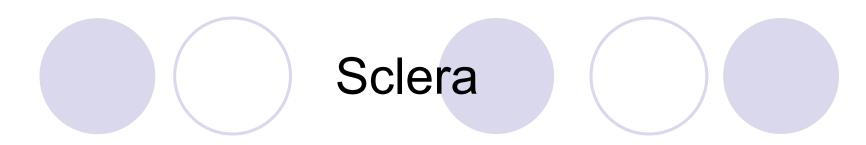

- Necrotizing anterior scleritis with inflammation
- pain severe and persisten
- Scleral thinning due to necrosis allows the blue choroid to show through the translucent hydrated scar tissue that has replaced normal sclera

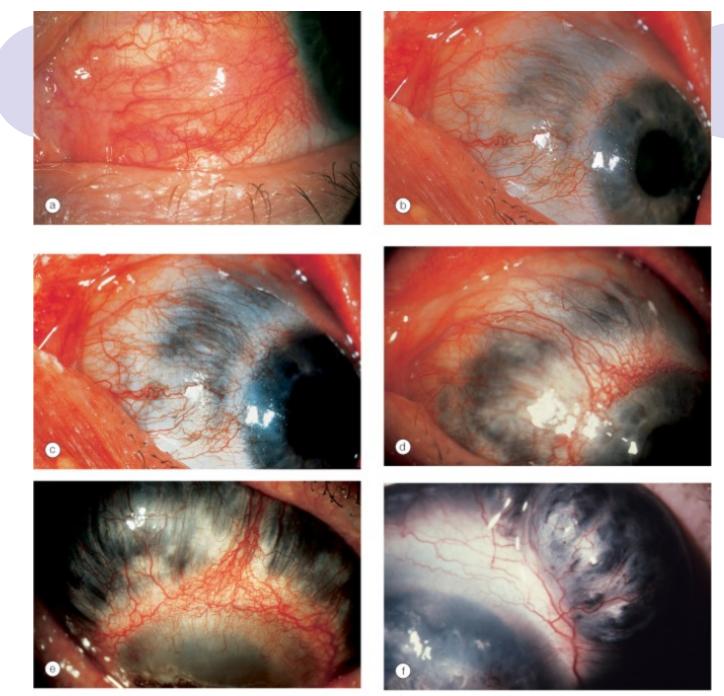

© 2007 Elsevier Ltd. Kanski: Clinical Ophthalmology 6e



- Scleromalacia perforans
- Specific type of necrotizing scleritis without inflammation that typically affects elderly women with long-standing rheumatoid arthritis
- Yellow scleral necrotic plaques near the limbus without vascular congestion

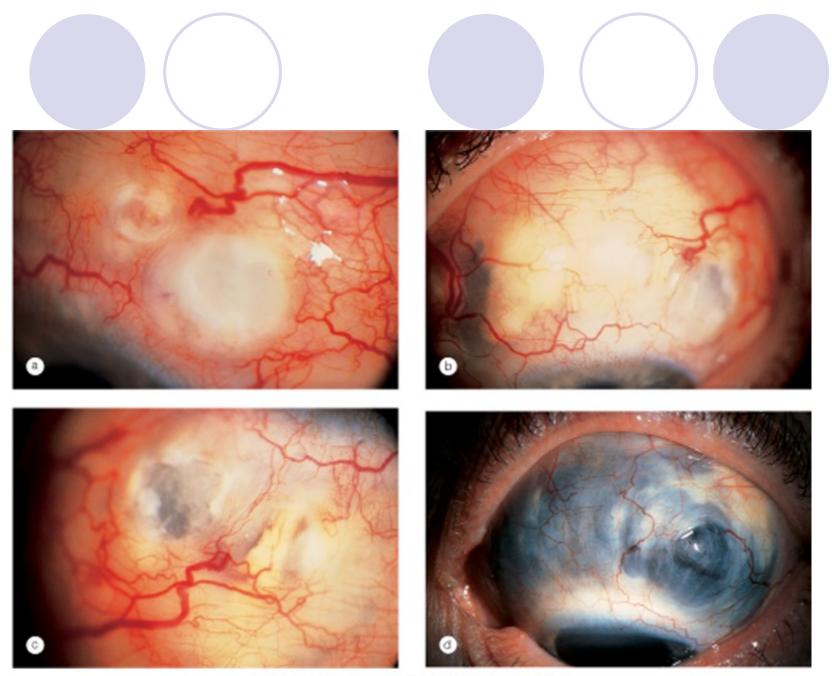

© 2007 Elsevier Ltd. Kanski: Clinical Ophthalmology 6e

Glaucoma - Acute congestive angle closure

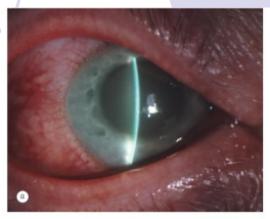

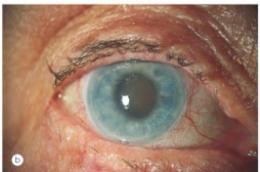

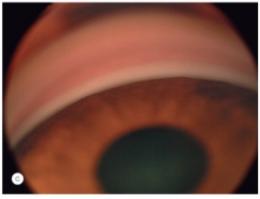

© 2007 Elsevier Ltd. Kanski: Clinical Ophthalmology 6e



- Anterior uveitis may be subdivided into:
- Iritis in which the inflammation primarily involves the iris.
- Iridocyclitis in which both the iris and ciliary body are involved
- Ciliary injection peripheral hyperemia of the anterior ciliary vessels which produces a deep red or rose color of the corneal stroma, and must be distinguished from hyperemia of the conjunctival vessels. May spread to the perilimbic corneal tissue. Called also ciliary flush.

Anterior uveitis

- Ciliary (circumcorneal) injection
- Miosis due to sphincter spasm Endothelial dusting by myriad of cells is present early and gives rise to a 'dirty' appearance
- Aqueous cells
- Aqueous flare reflects the presence of protein due to a breakdown of the blood-aqueous barrier
- Aqueous fibrinous exudate
- Hypopyon
- Posterior synechiae may develop quite quickly and must be broken down before they become permanent

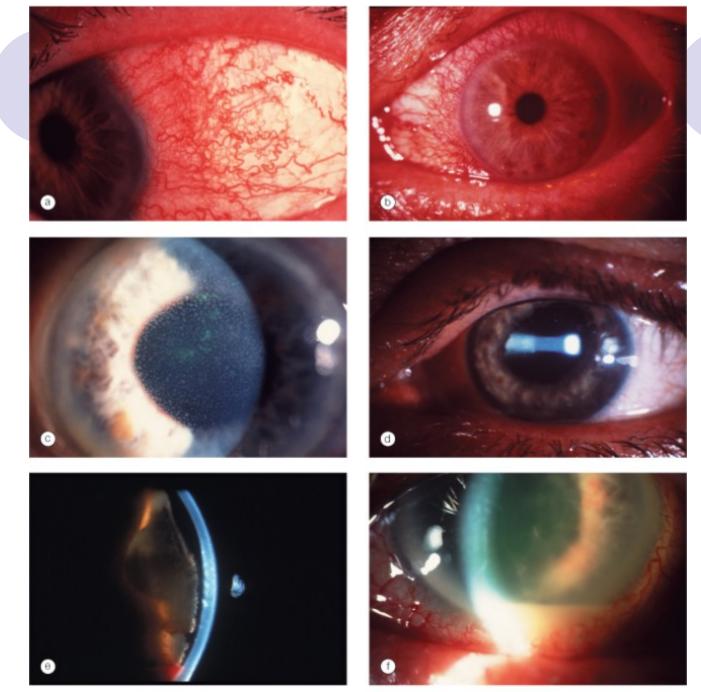

© 2007 Elsevier Ltd. Kanski: Clinical Ophthalmology 6e

Acute endophtalmitis

- Acute inflammation of all ocular structure
- Endogennous or exogennous (surgery,trauma)
- Signs chemosis, corneal injection, relative afferent pupil defect, corneal haze, fibrinous exudate and hypopyon, vitritis with impaired view of the fundus

Acute endophthalmitis

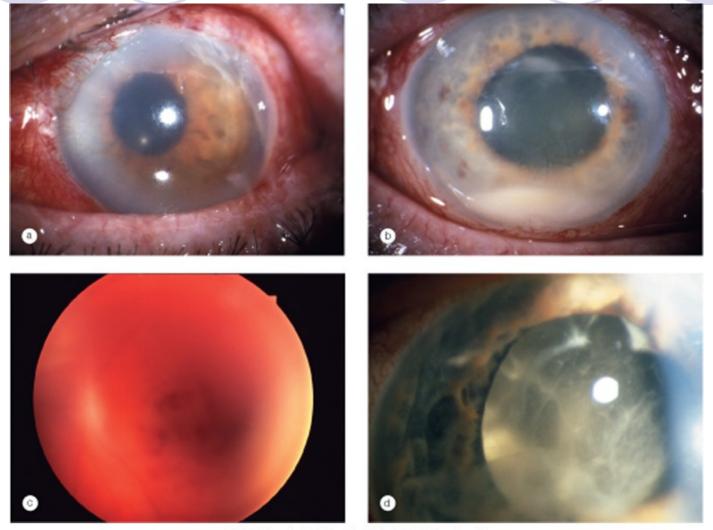

© 2007 Elsevier Ltd. Kanski: Clinical Ophthalmology 6e

End !!!!

