# Morfology

MUDr. Anna Žáková

I. DVK FNUSA a LF MU v Brně

## 1) Types of skin lesions

- A lesion is any single area of altered skin
- Primary macule, papule, nodule, wheal, vesicle, bulla, pustule
- Secondary scale, crust, fissure, erosion, excoriation
- Other –plaque, cyst
- A rash is a widespread eruption of lesions
- Exanthema generalized, symetric
- Enanthema mucous membranes

 Are the initial manifestation of the disease, unaffected by the course of the disease or manipulation by the patient.

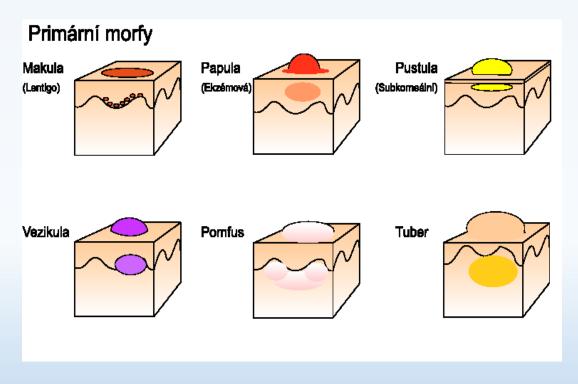



#### **MACULE**

- = is a flat lesion, identified only by color change and not palpable
- Large macules- are sometimes called patches
- Example: it can be caused by leakage of blood, changes in the blood flow, hemosiderin, melanin

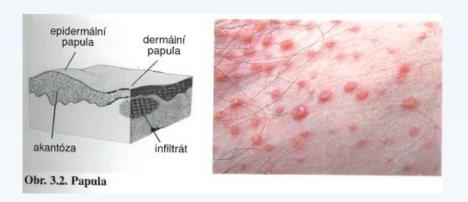

#### **PAPULE**

- = A raised lesion, usually defined as less than 1 cm in diameter, a papule may consist of a thickened epidermis, dermis or combination of them
- Larger similar lesions are nodules, they are occupying subcutaneous space
- Example: psoriasis vulgaris, pityriasis rubra pilaris

Papulopustule – papule with pustule on the top (acne vulgaris)

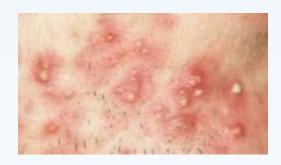

• Papulovesicule – papule with central vesicule (prurigo acuta)

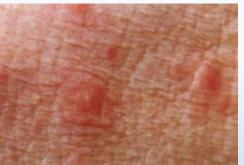

### **PLAQUE**

= a flat-topped lesions larger than 1 cm in diameter

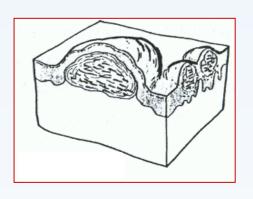

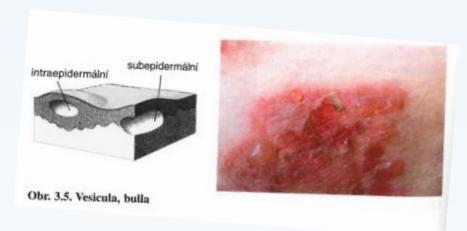

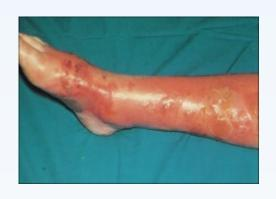

#### **VESICLE**

= a fluid-filled lesion less than 1 cm, herpes simplex, herpes zoster

#### **BLISTER**

- = a fluid-filled lesion larger than 1 cm
- The site of fluid may be within the epidermis or subepidermal
- It is either clear or hemorhagic

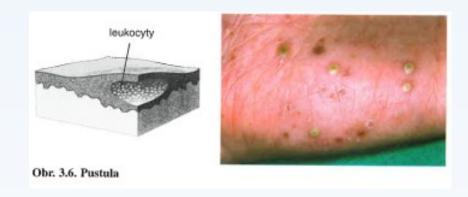

#### **PUSTULE**

- = a pus-filled vesicle
- -it can be primary (psoriasis pustulosa), or secundary, when a vesicle becomes cloudy (impetigo)

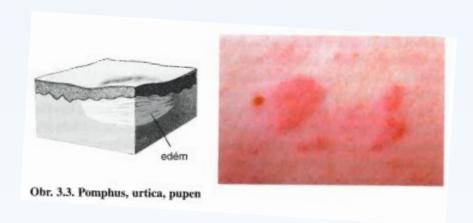

#### **HIVE**

- = also known as urtica or wheal, this elevated lesion is caused by leakage of fluid from a vessel, it is usually pruritic and transient, disappears < 24 hours
- Example: urticaria

# b) Secondary Lesions

- Are showing changes during next development of the disease, it is caused by degeneration or reparation of the skin, or by influence of external factors

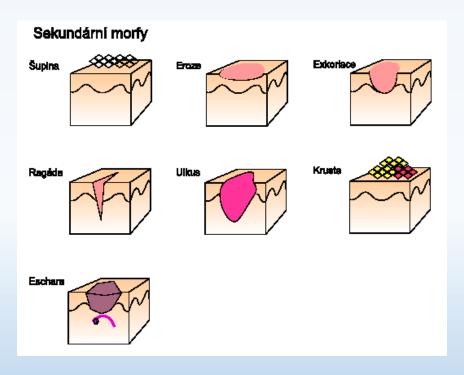

#### **EROSION**

A superficial loss of epidermis, caused by ruptured intraepidermal blister or slight trauma

#### **EXCORIATION**

A defect in the epidermis, and often the dermis, induced by scratching or manipulation
- It is bleeding, it heals with crust without scar

#### **ULCER**

A defect in the epidermis and dermis with impaired healing, caused by trauma, impaired vascular supply, tumors, and infections
- It heals with scar

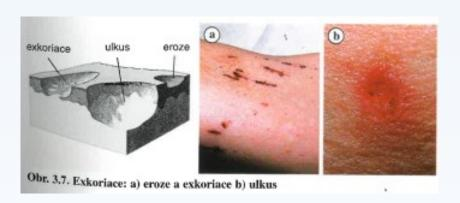

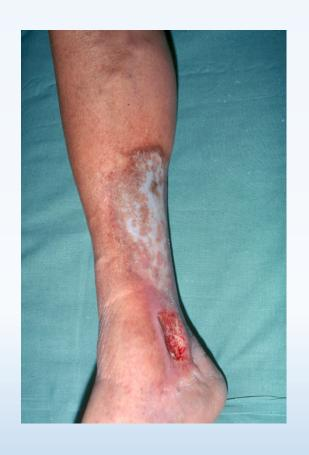

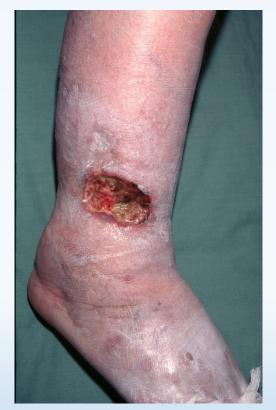

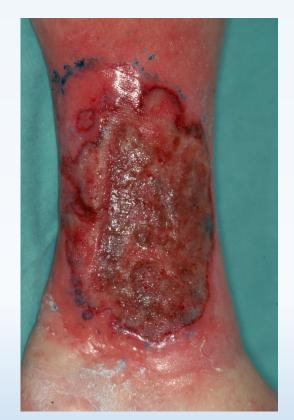

#### **FISSURE**

A crack or split in the epidermis and dermis

- Fissures around circular orifices are known as rhagades

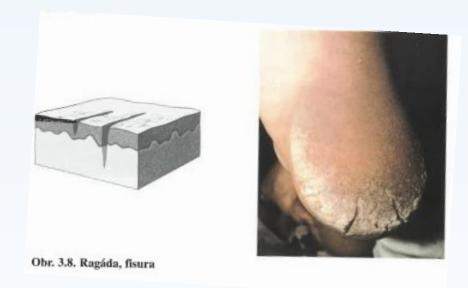

#### **SCALE**

An abnormal accumulation of corneocytes, secondary to excassive epidermal turnover (psoriasis) or delayed shedding

#### Types include:

- Psoriasiform silvery
- Pityriasiform fine
- Rupiar thick, coarse
- Collarette prominent at the periphery



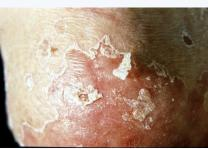

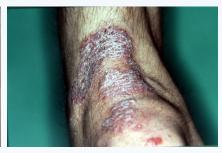

#### **CRUST**

- A surface coating consisting of dried serum, pus, or blood, sometimes with scale.

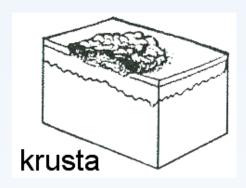

#### **ATROPHY**

Thinning of the skin because of loss of dermis, epidermal atrophy is a microscopic finding

#### **SCLEROSIS**

Dermal scar-like induration, such as in morphea or systematic sclerosis

#### **SCAR**

The site of repair of a dermal defect, scars may be:

- hypertrophic- thickened
- flat
- atrophic (depressed)

#### LICHENIFICATION

A distinctive response to inflammation, leading to pronounced skin markings. Rubbing produces epidermal thickening with many small smooth papules, as in lichen simplex chronicus or atopic dermatitis

# Description of lesion

- Localisation
- Arrangement
- Size
- Shape (circular, geografical)
- Surface (flat, depressed)
- Borders (sharpened / unsharpened)
- Color (brown-red, yellow, white)
- Consistency

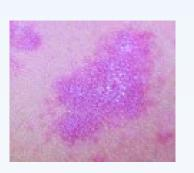

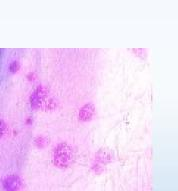

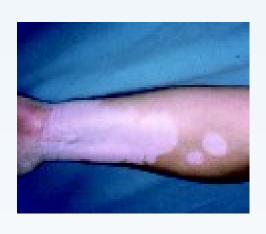

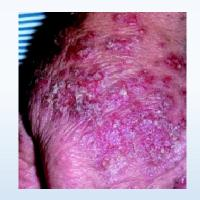

# **Location and Distribution**

- It is important to notice:
- Lesions are single or multiple
- It could create groups with typical arrangement
- Distribution is random or patterned, symmetric or asymmetric
- Localized on certain place
- Disseminated scattered in several places
- Generalized lesions everywhere
- Erythroderma continuous skin involvement

# 2) Arrangement of lesions

- = can make a group of shapes
- Linear (in the line)
- Anular (circular), circinár (to the ring), semicircinální (into semicircle)
- Herpetiform (grouped vesicles, as in herpes simplex)
- Zosteriform (group of lines)
- Geographical psoriasis



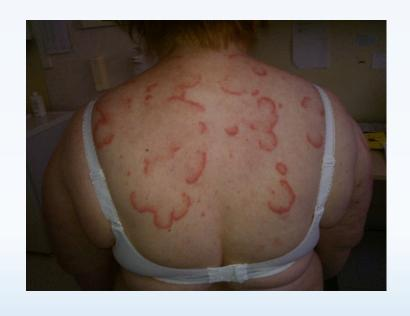

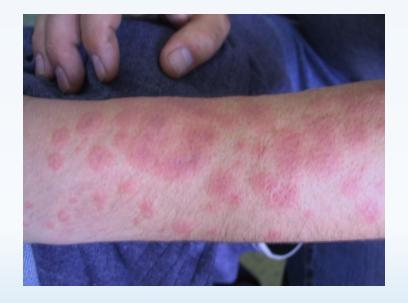

#### **Texture**

Some skin lesions have visible or palpable texture that suggests a diagnosis.

Verrucous lesions have an irregular, pebbly, or rough surface. Examples include warts and seborrheic keratoses.

Lichenification is thickening of the skin with accentuation of normal skin markings; it results from repeated scratching or rubbing.

Induration, or deep thickening of the skin, can result from edema, inflammation, or infiltration, including by cancer. Indurated skin has a hard, resistant feeling. Induration is characteristic of panniculitis, some skin infections, and cutaneous metastatic cancer

# 3) Localization of skin diseases

- = describe where the lessions are placed
- Predilections = typical localization of each disease
- Intertriginous
- Embolization
- Seborhoic
- Solar

# **Predilections of atopic dermatitis**

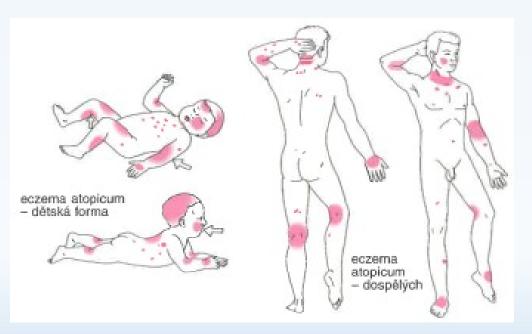

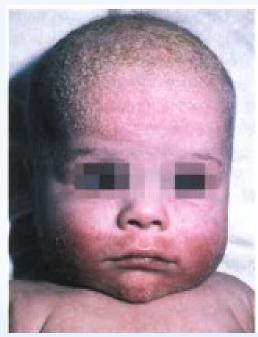

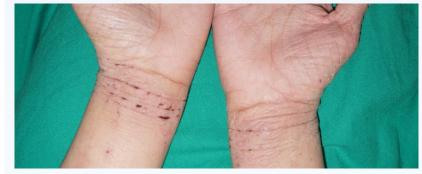

### **Predilections of Psoriasis**

• Acute – gutate form

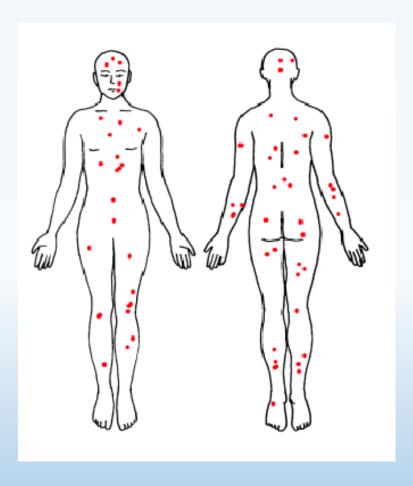

Chronical

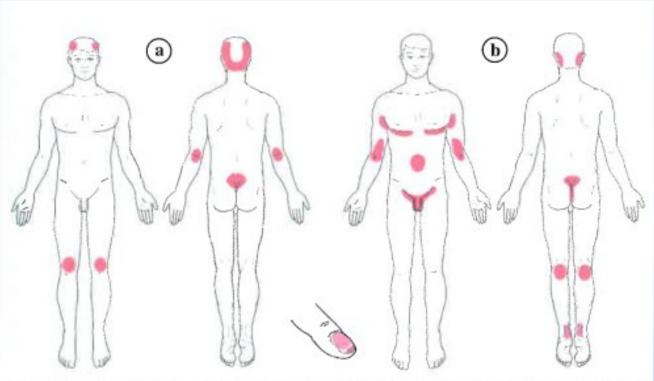

Obr. 12.22. Psoriasis – schéma predilekční lokalizace: a) psoriasis vulgaris, b) psoriasis inversa

• Acute – gutate form

Chronical - psoriasis vulgaris, psoriasis inversa

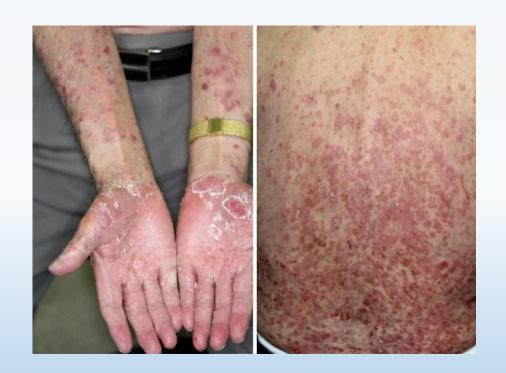

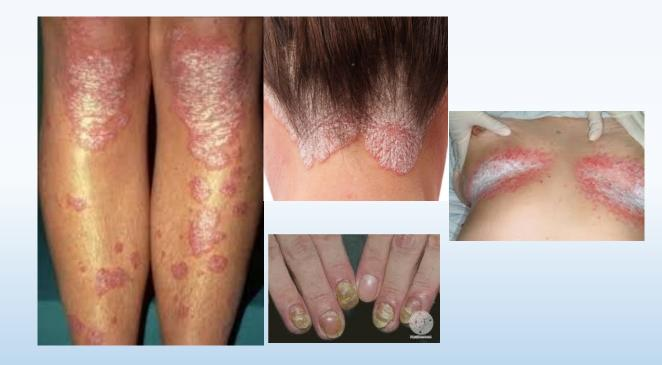

# **Predilections of Acne, or rosacea**

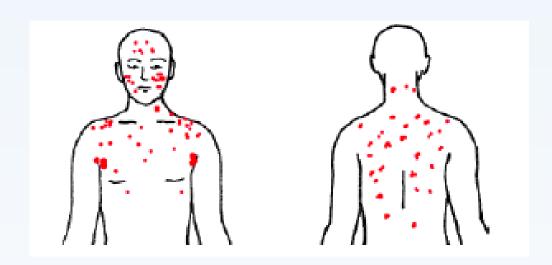

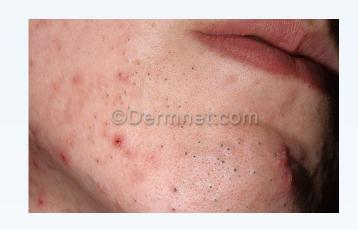

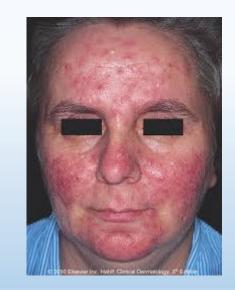

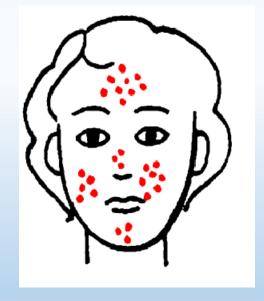

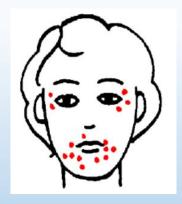

### **Predilections of scabies**

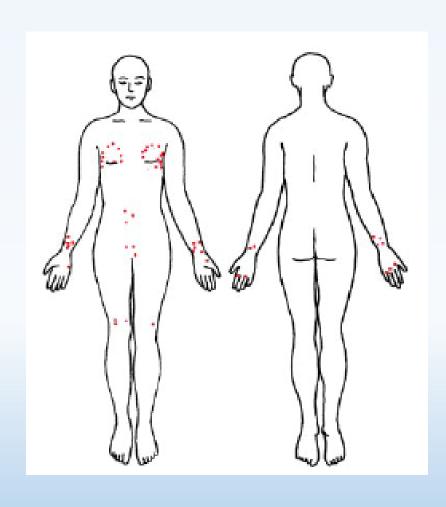

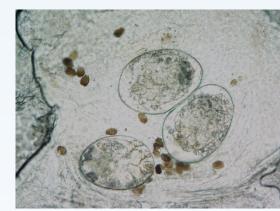

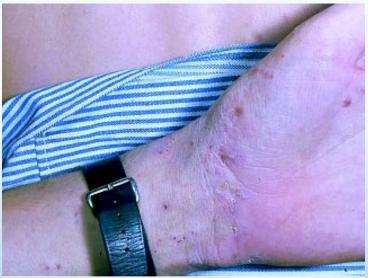

# Intertriginous localization

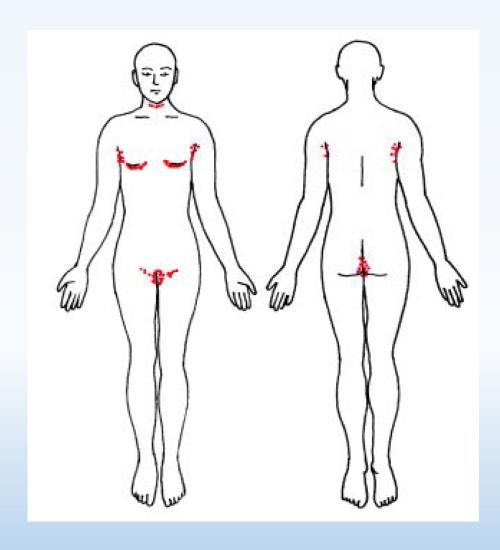

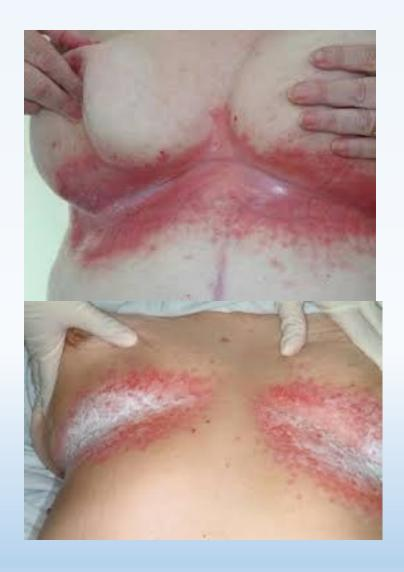

# **Embolic localization- drug exantemas**

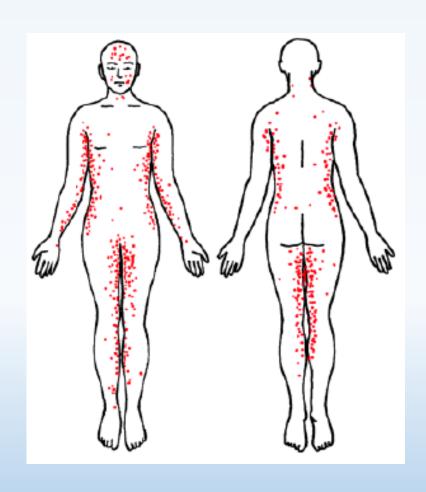

### **Seborhoic localization**

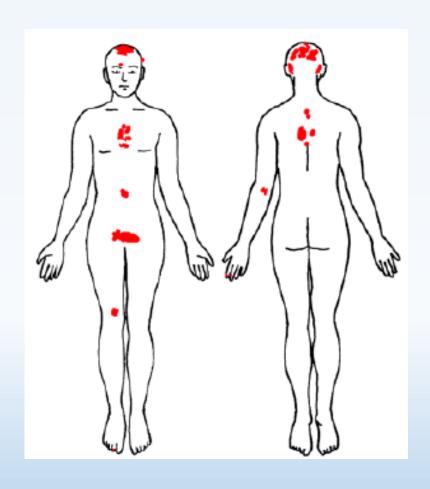

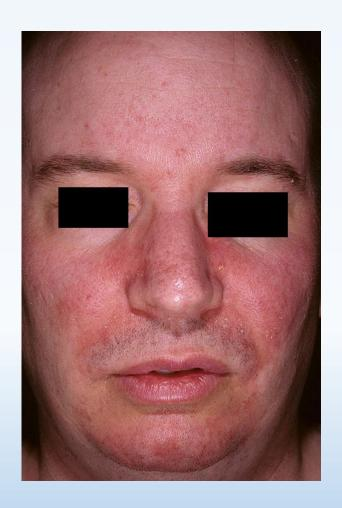

### **Solar localization**

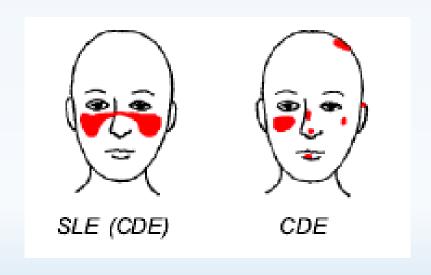

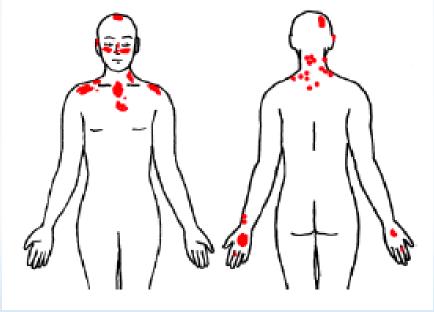

# What is what?

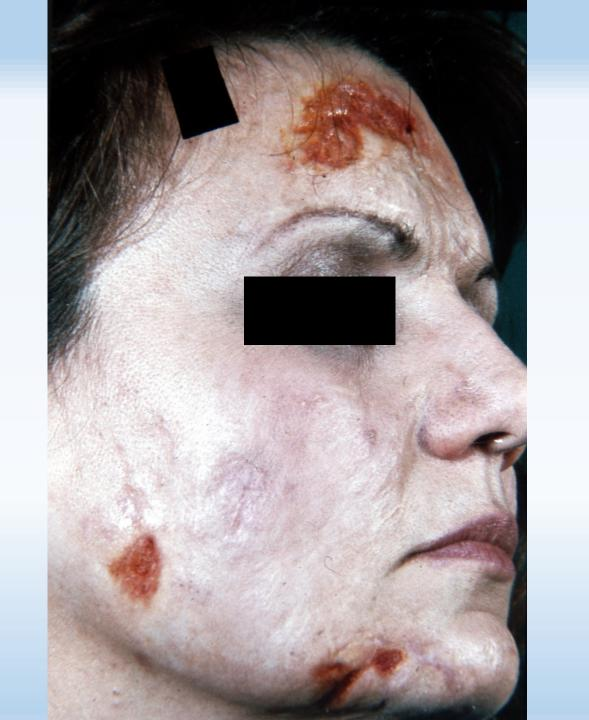

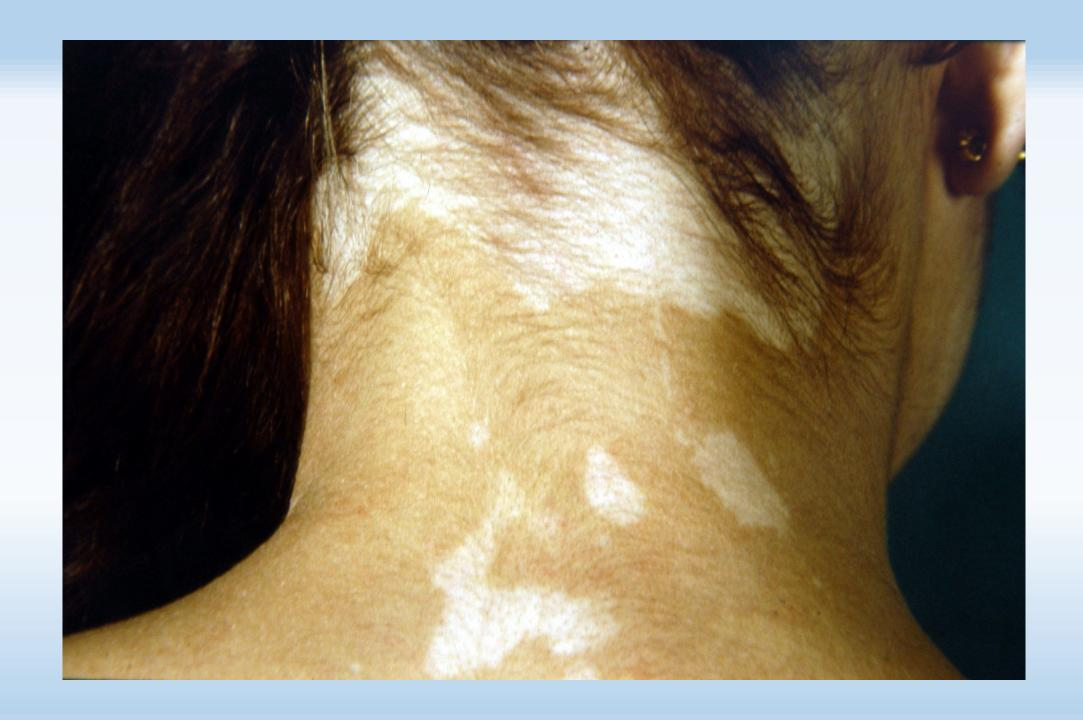

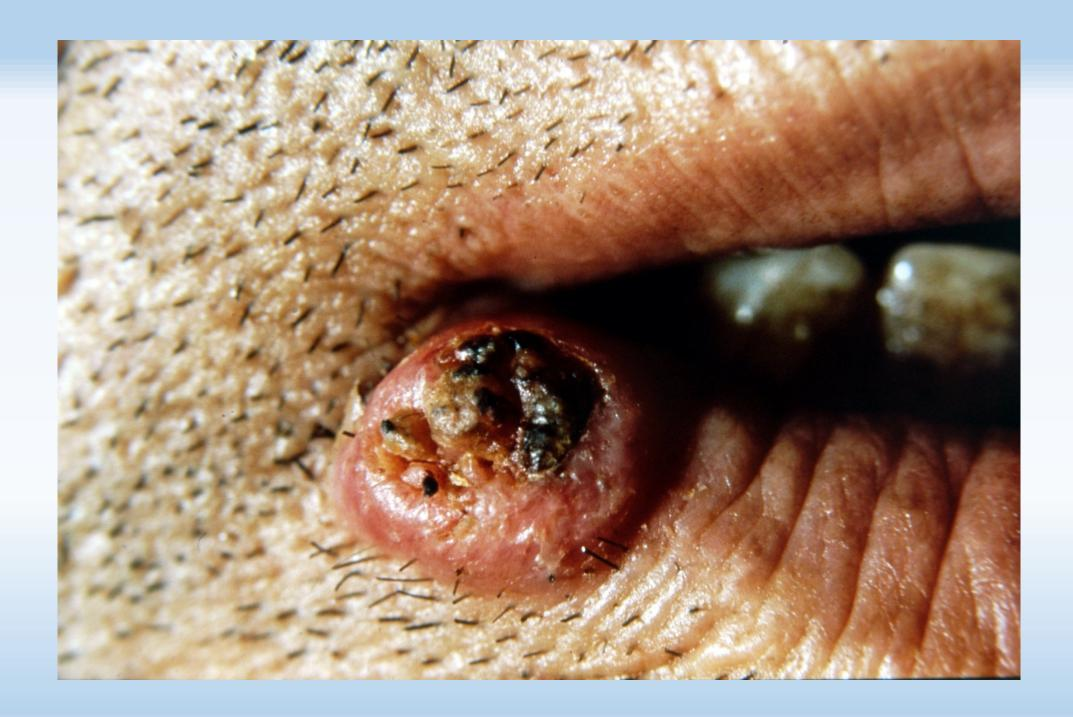

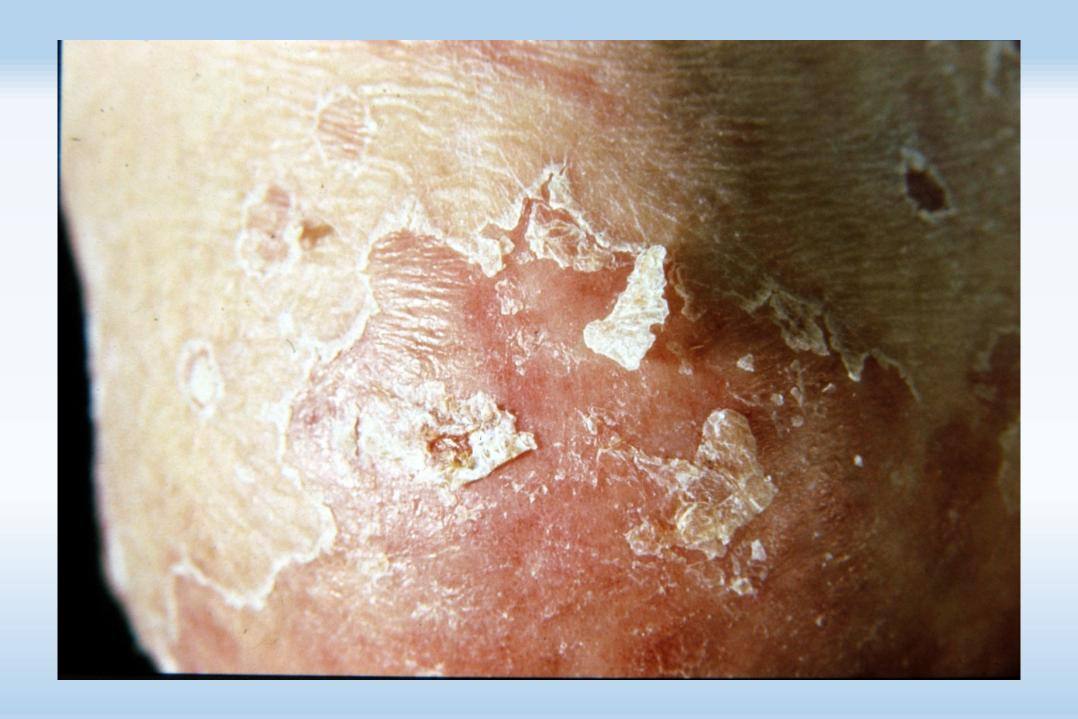

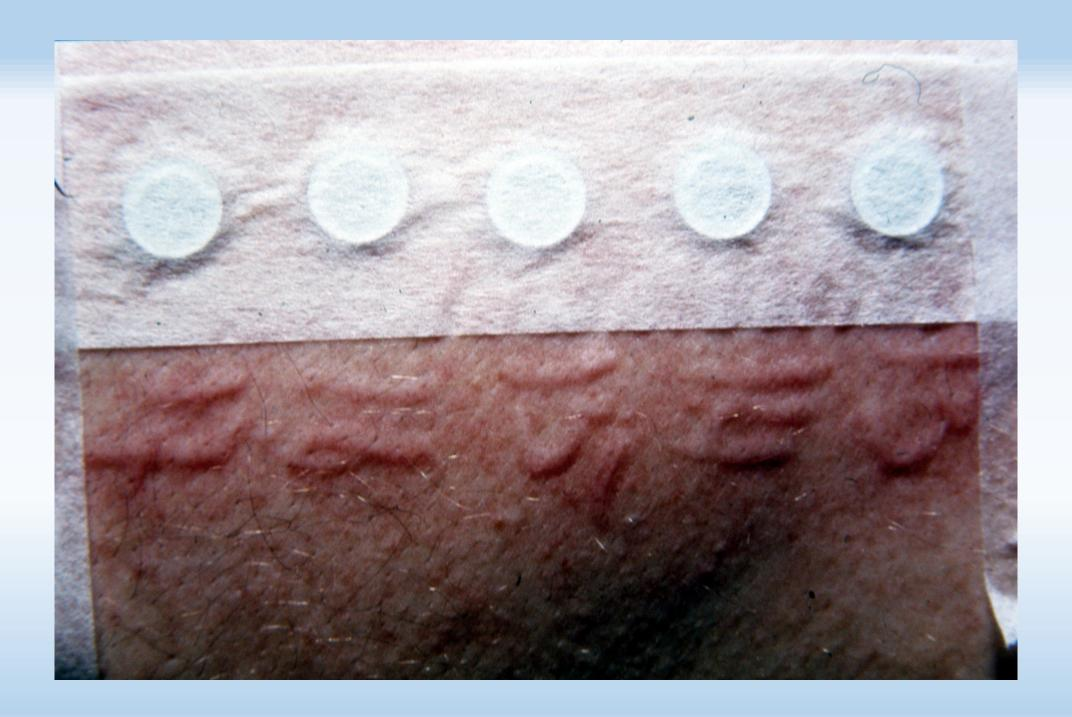

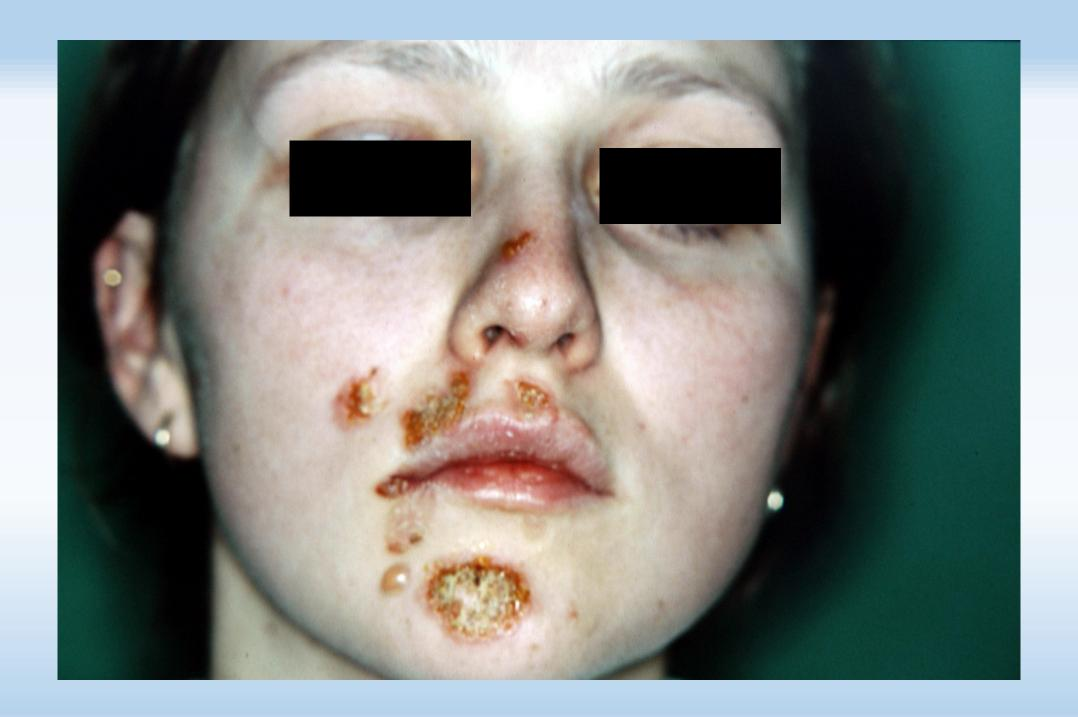

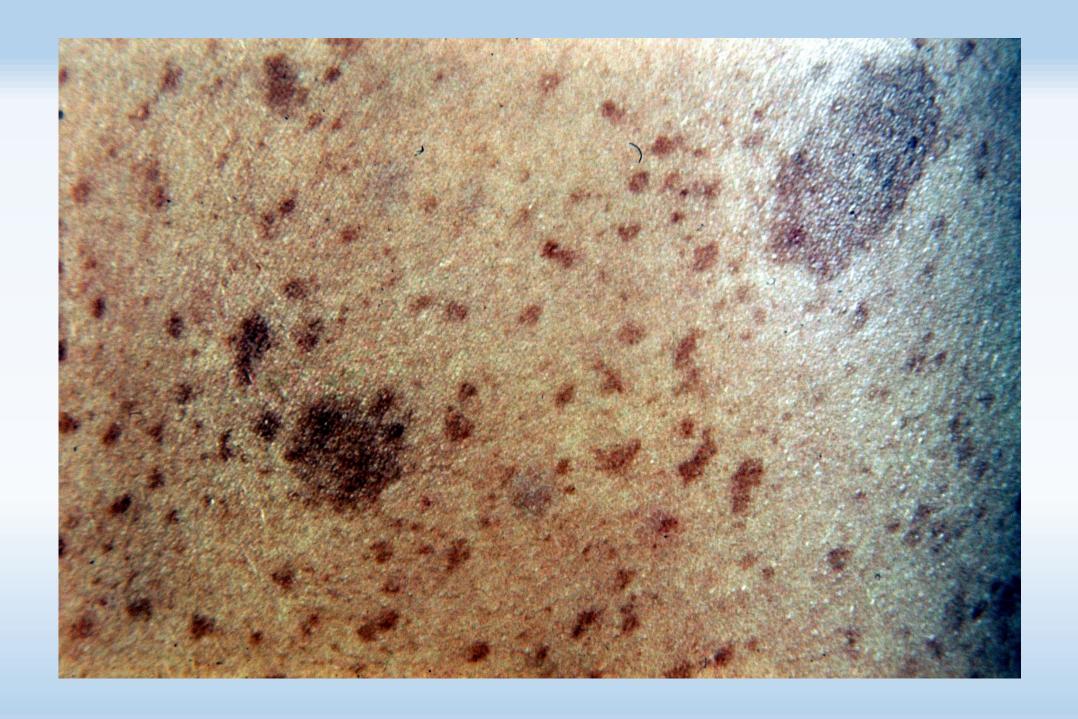

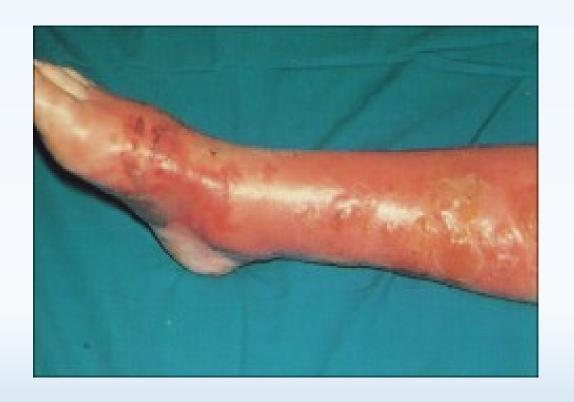

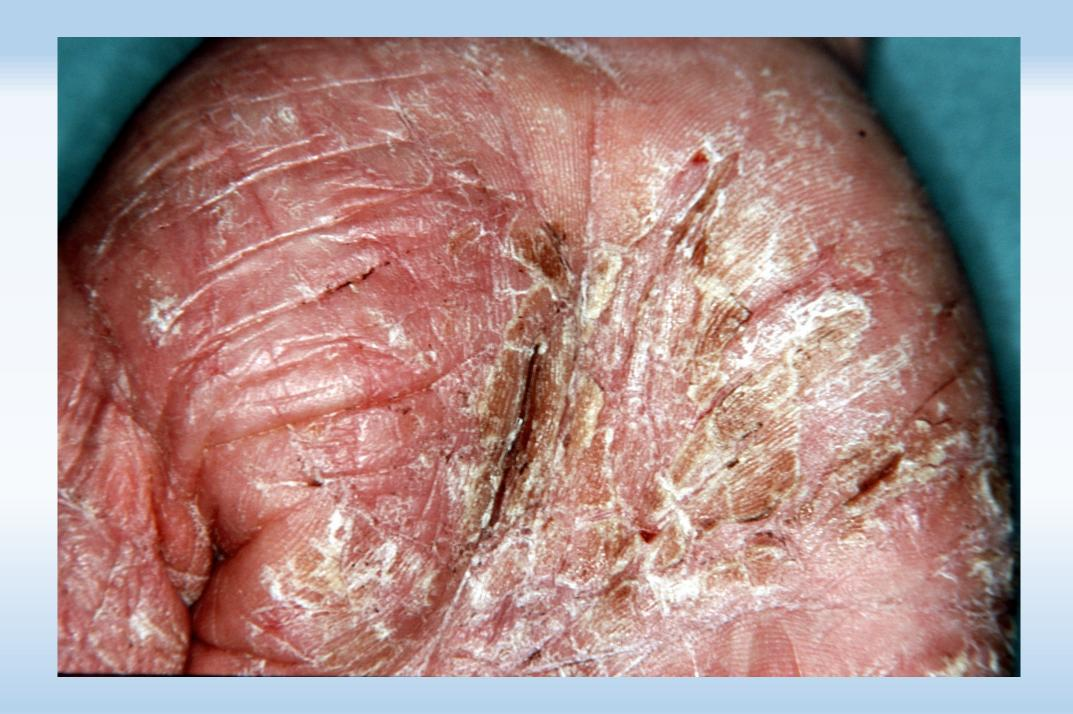

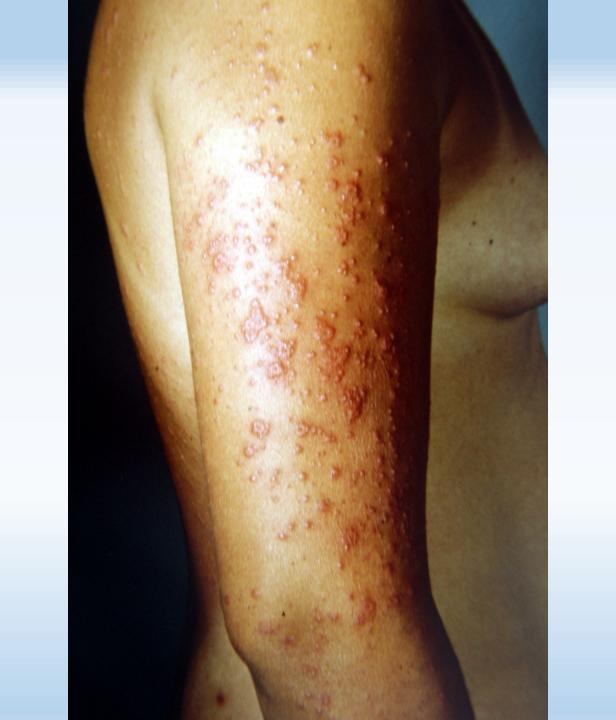

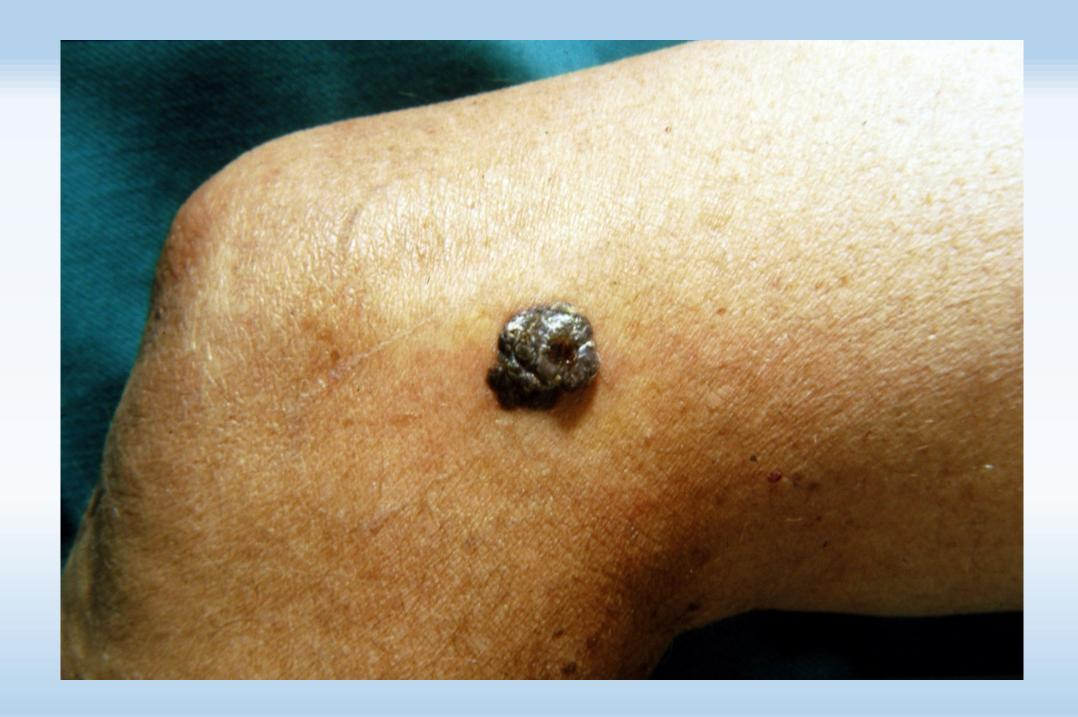

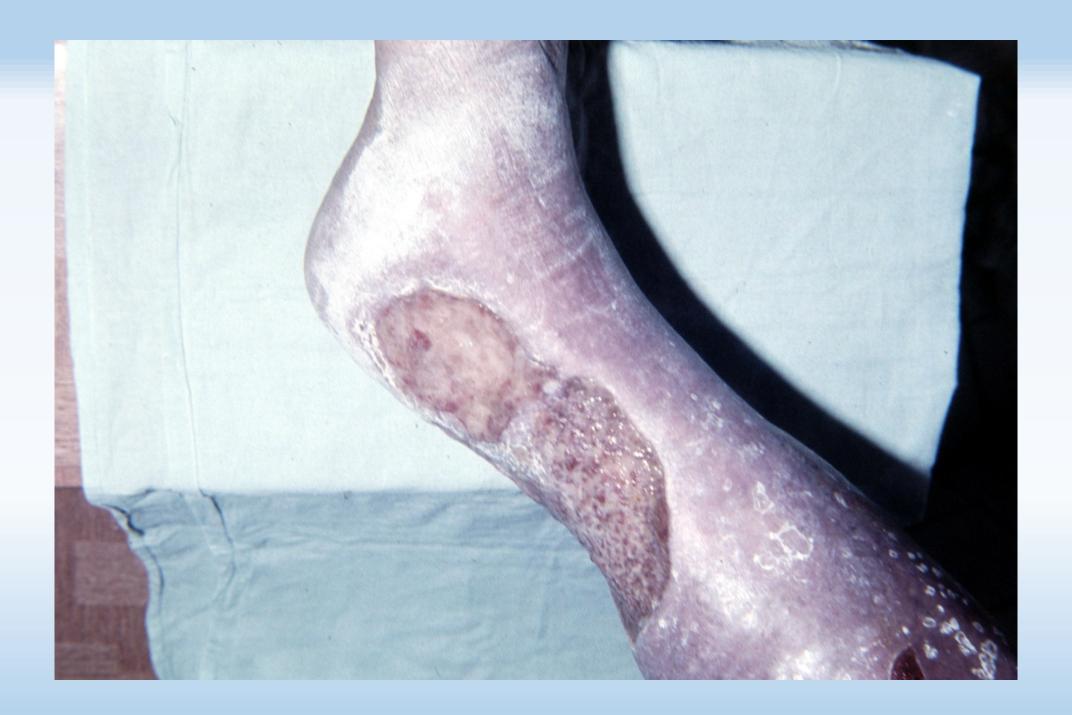

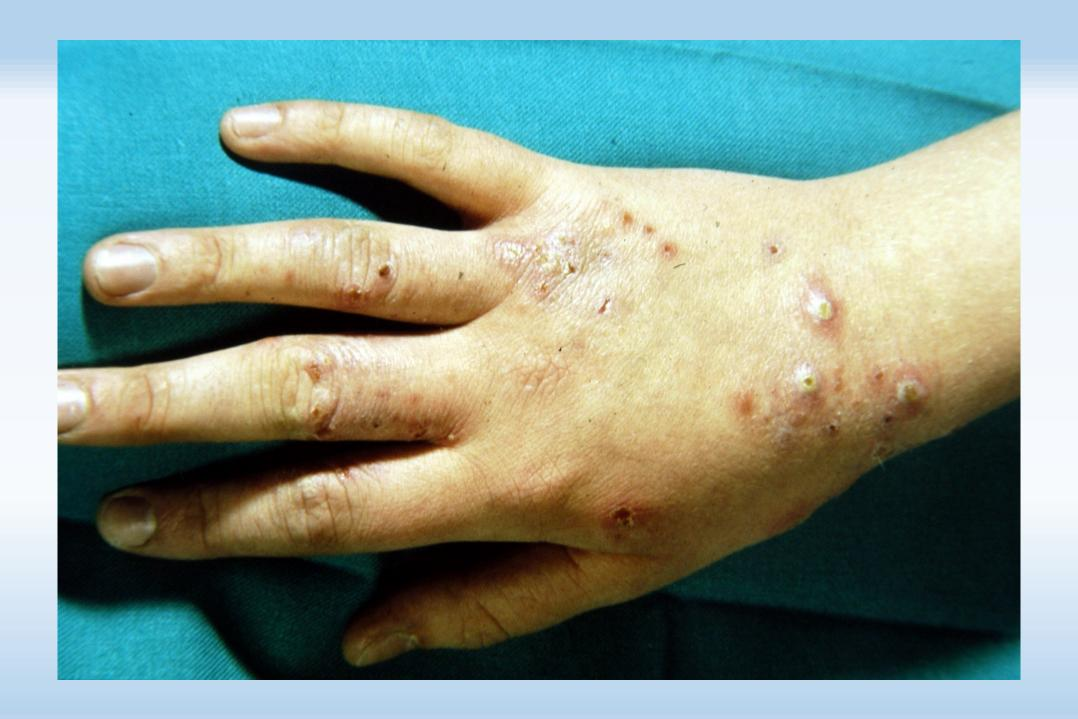

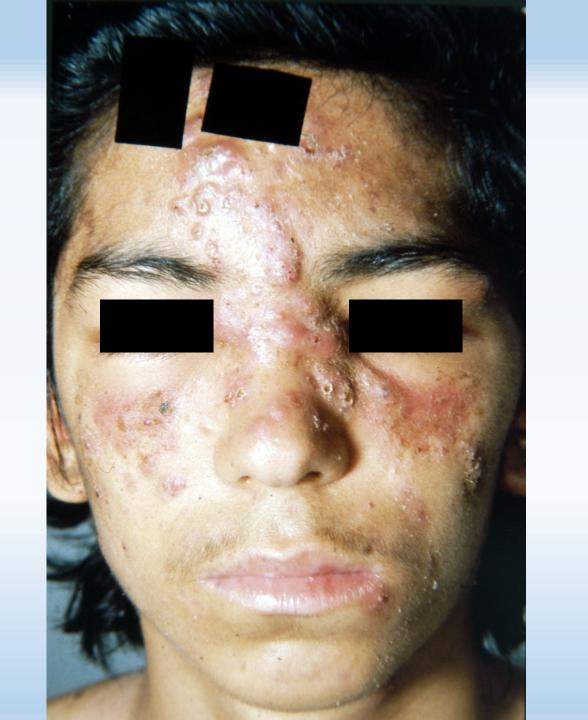

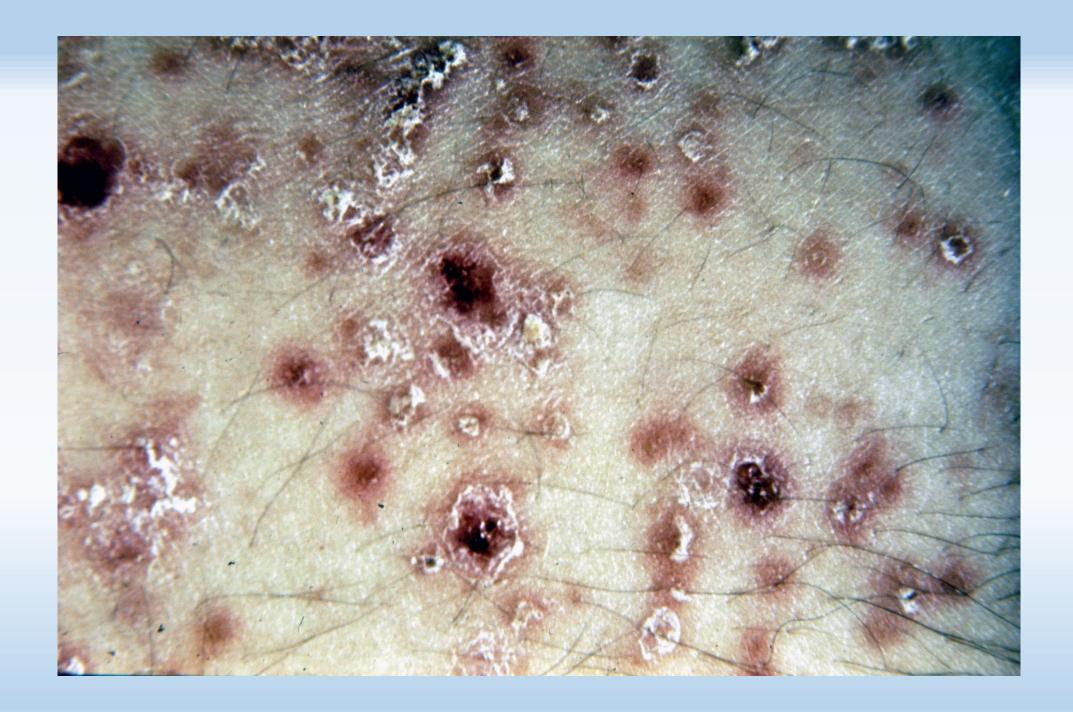

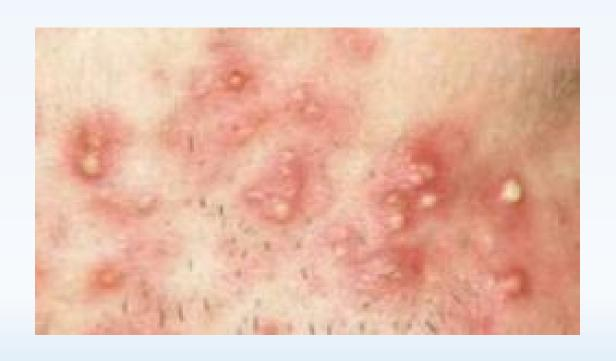

## Thank you for your attention