# Infection of bones and joints

Rozkydal, Z.

### Orthopaedics

Inlamations of bones, joints and tendons

### Infection of bones- osteomyelitis

Osteomyelitis occurs often in childhood

Infection in compound fractures type II. III. 7- 20 %

Infection in elective orthopaedic procedures 0,5-3 %

Periprosthetic infection – primary up to 2% revision 2-14 %

• Causal organism:

Gram- positive and Gram- negative with aerobic or anaerobic metabolism

- Gram +:
- Staphylococcus aureus in 80 %
   Streptococcus pyogenes
- Staphylococcus epidermidis
- Haemofilus influenzae

- Gram :
- Escherichia coli
- Klebsiella
- Proteus vulgaris
- Pseudomononas aeruginosa
- Salmonella, Shigella
- Clostridium

MRSA methicilin resistant staphylococcus aureus
MRSE methicilin resistant staphylococcus epidermidis
Multiresistant G- bacteria
Clostridium difficile

# The way of infection

 Haematogenous seeding from infection focus in the body

• Suppurative focus in the vicinity (phlegmona, absces, Batson plexus in urinary tract infection)

• Direct transport (open fracture)

Typical localisation - Metaphysis of long bone

More often in children

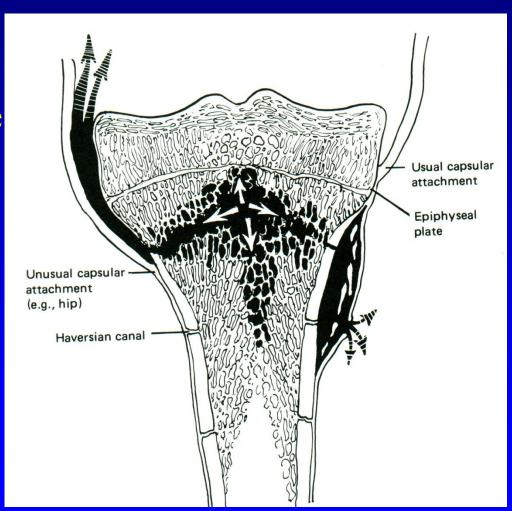

### Pathological anatomy

Hyperemia, swelling, pus Subperiostal abscess Disturbace in circulation, infective trombosis Osteolytic lesion Necrosis of bone, sequestra Sequestra of the whole diaphysis - involucrum Destruction of growth plate Spread into the lungs and other bones Sepsis

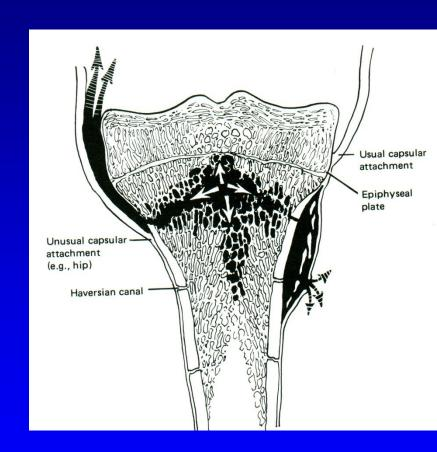

In children up to six months: spreading through growth plate In children above six months: growth plate is a barrier

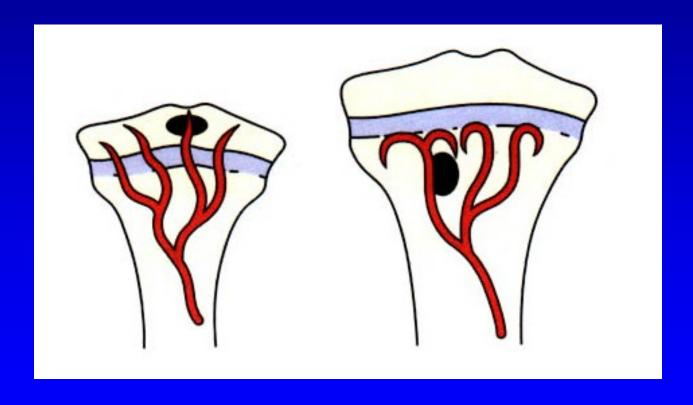

0-6 months

more than 6 months

### Local symptoms:

Rubor, calor, dolor, tumor, functio laesa Tenderness, fistula, discharge

### Systemic symptoms:

Fever (septic fever – two degress between in the morning and in the afternoon)

Shivering

Fatique

Tachycardia, tachyponoe, hypotension Nausea, stomach problems

# Laboratory tests

- Leucocytosis
- ESR
- CRP
- Bacteriological examination from the pus
- Haemoculture
- Differential blood test
- Electrophoresis of proteins
- Metabolic acidosis

#### Radiological finding

Swelling of soft tisseue Irregular rarefaction in bone Osteolysis in the metaphysis Elevated periosteum

Sequestra

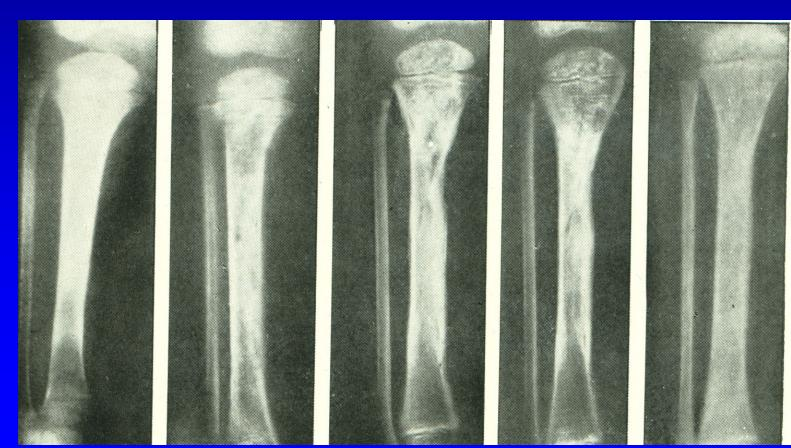

#### Radiological finding

Swelling of soft tissues
Irregular rarefaction in bone
Osteolysis in the metaphysis
Elevated periosteum

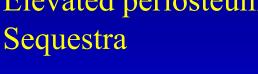

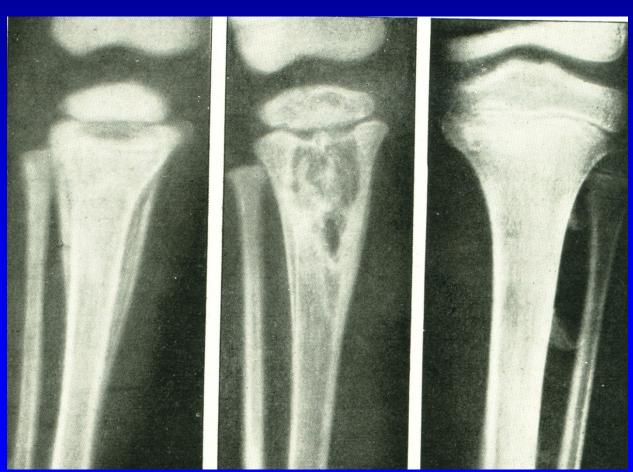

### Management

Bed rest, splinting Analgetics Antibiotics i.v. for 2 weeks, than oraly 6-8 weeks Amoxicilin/ ac. clavulanicum Ciprofloxacin, cefalosporins, dalacin Gentamycin Vancomycin - MRSA infection Change of antibiotics – according sensitivity to bacteriological examination

# Surgical treatment

Aspiration of the abscess
Drilling of the bone and decompression, curretage
Drainage
Local application of antibiotics
Systemic antibiotics

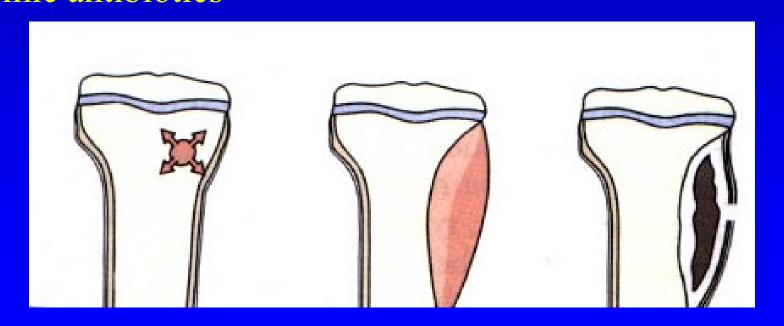

#### Posttraumatic osteomyelitis

Antibiotics Debridement Jet lavage Rinsing lavage 7 days Removal of internal fixation External fixator Local application of antibiotics

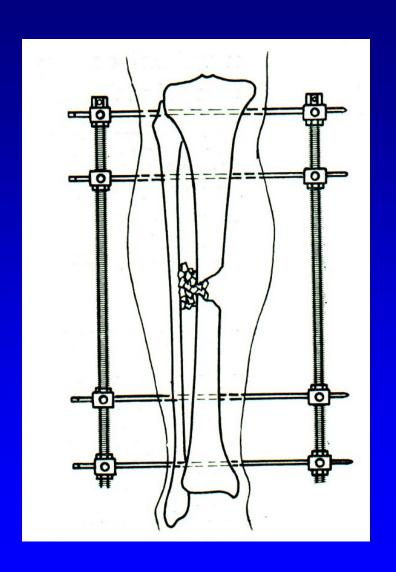

# Chronic osteomyelitis

Cause: not successfull treatment of acute stage imunodeficiency high virulent organism

### Pathological anatomy

#### Sequestra

- necrotic bone surrounded by pus and granulation tissue

Pyogenic membrane Sclerotic surrounding

- prevents revasculation and transport of antibiotics

Diffuse rarefication and osteolysis

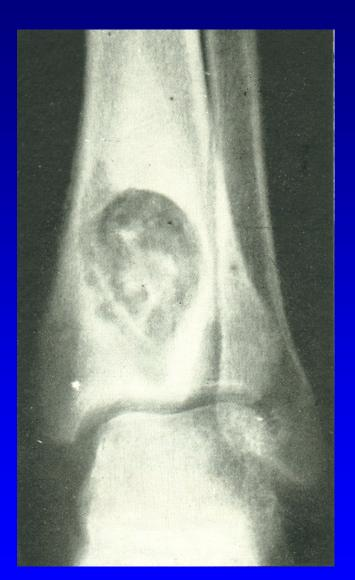

# Symptoms

Pain, tenderness, limited function
Discharging sinuses with small sequestra
Recurrence of acute stage
Fatique
Cachexia

Combination of rarefication and sclerosis of bone Sequestra
Periosteal apposition of bone

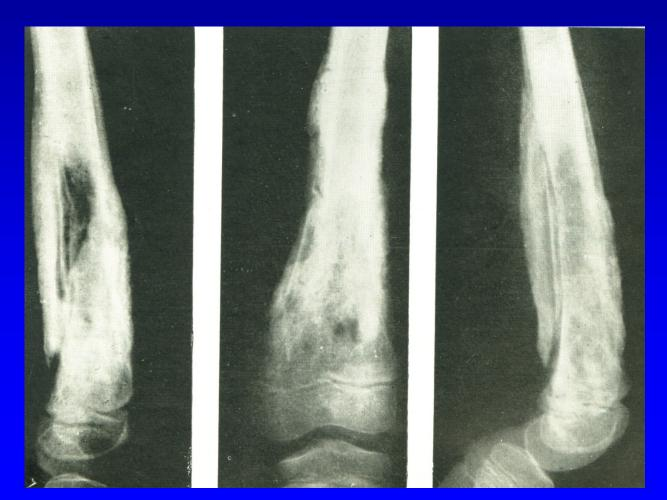

### Radiological finding

Combination of rarefaction and sclerosis of bone Sequestra
Periosteal apposition of bone

Fistulography MRI CT

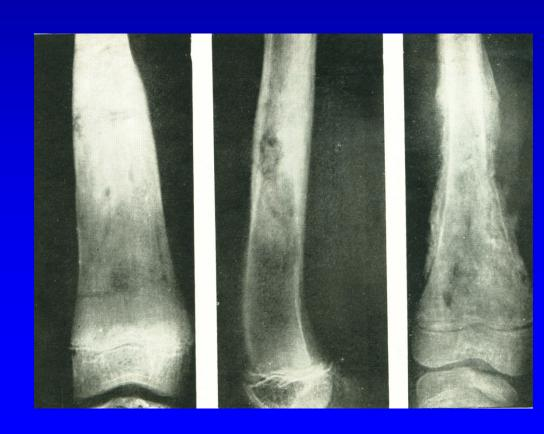

# Chronic osteomyelitis

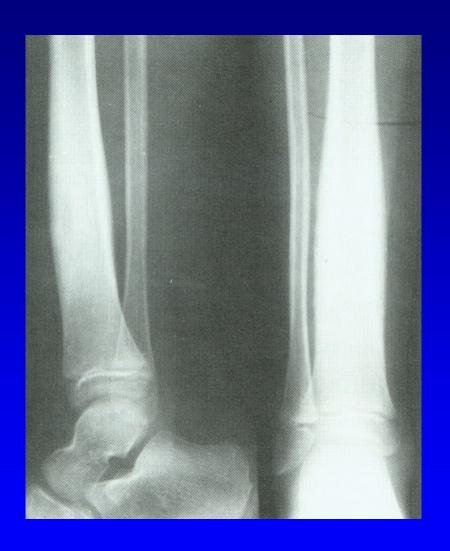

Sclerosis of bone

# Management of chronic osteomyelitis

The rule: ubi pus, ibi evacua!
Sequestrotomy, lavage
Local antibiotics – garamycin
Systemic antibiotics
Support of imunity

Seldom: conservative treatment

Osteomyelitis of the vertebra

- spondylodiscitis

Slow onset
Fewer
Back ache
Limited movements
Tenderness
Spasm of paravertebral
muscles

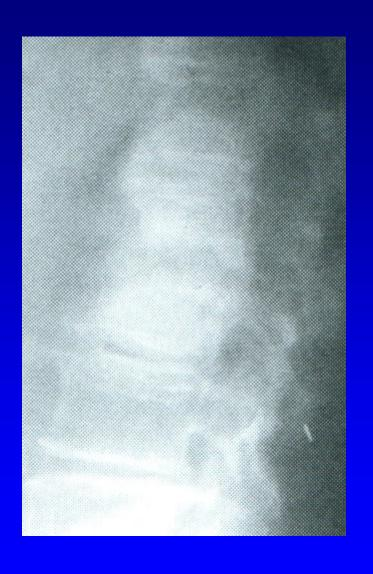

# Radiological finding

Swelling of soft tissue
Erosion of the end plates
Osteolysis and destruction
Narrowing of intervertebral space

**MRI** 

Scintigraphy

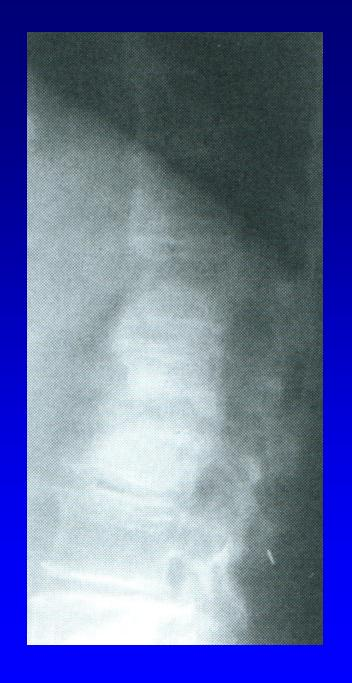

### Management

Bed rest, orthesis
Antibiotics i.v., after 2-3 weeks oraly 6-10 weeks
If not succesul – aspiration from the abscess
Drainage, debridement, sequestrotomy
Antibiotics localy, oraly

### Differencial diagnostics

Tumors
Tumor like lesions
Stress fractures
Entesopathies

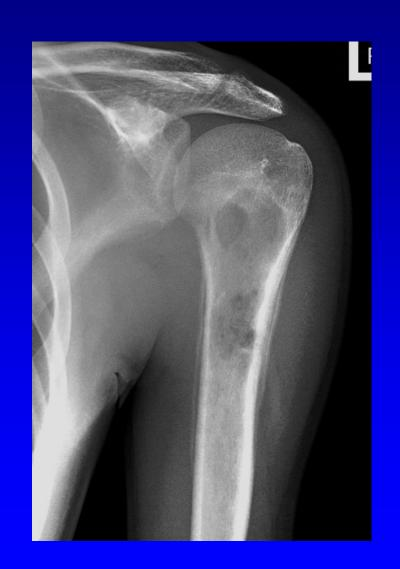

#### Clostridium difficile

After antibiotic therapy- postantibiotic colitis
- aminopenicilins, fluorochinolons, cefalosporins.

Toxin A- enterotoxin, efect on GI mucose membrane

Toxin B- cytotoxin, 10-100 more efective

Risk of colonisation of GI during hospitalisation 10-20 %

Causes severe enterocolitis with diarrhoea, sepsis

Management: Metronidazol, Vancomycin, Meropenem

#### Periprosthetic infection

St. aureus

St. coagulase negative

Streptoccoci

Enteroccoci

MRSA, MRSE

Polyresistant G- bacteria

to betalactam antibiotics

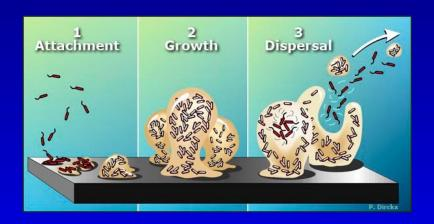

Planctonic and sesssile forms

Bacteria- race for surface

- Glycocalyx (mucouse substance of glycoproteins)

Leads to high resistance to antibodies and antibiotics

**Biofilm** 

#### **Biofilm**

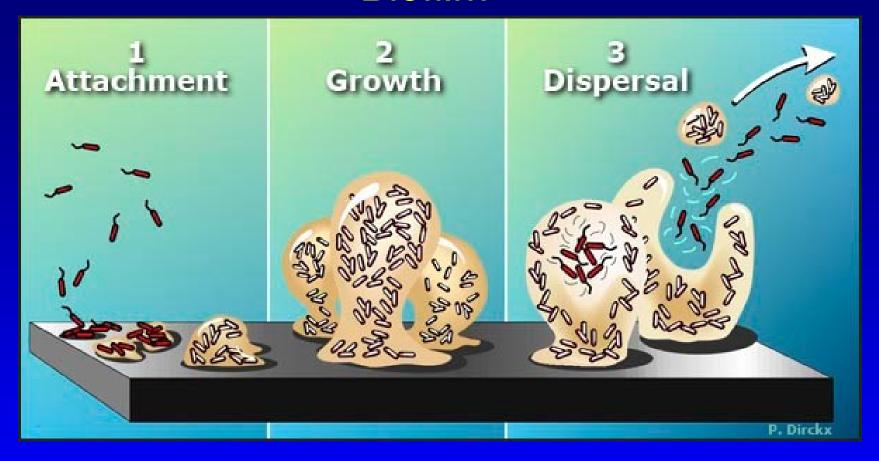

Adhesion of bacteria - reversible

**Exopolymers** 

- glycolalyx
- extracelular matrix irreversible

Dispersal

#### Periprosthetic infection - diagnosis

Symptoms:- pain, oedema, readness, fistula

loss of function

Labor: CRP, leu, ESR bacteriological ex.

X-ray- osteolysis, rdiolucency

USG-soft tissues

Scintigraphy Tc-99

Perioperative finding- liquid, pus Sonication of implant Bacteriological examination Prolonged cultivation 5-7 dayes

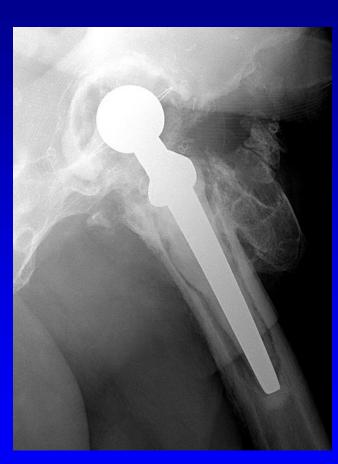

### Therapy in THA

Debridement, synovectomy
One stage reimplantation
Two stages reimplantation (spacer)
Resection arthroplasty
Long antibiotic supression

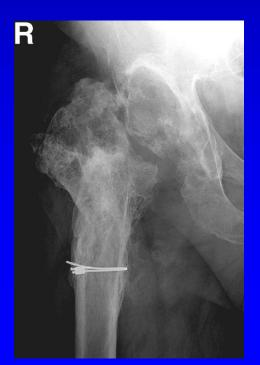



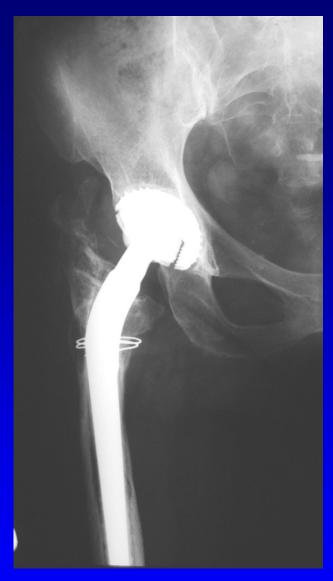

#### Spacers

Better movement
Better walking
Correct distance
Release of antibiotics

- 90 % of all pathogens
- + MRSA, MRSA, Entero
- + Enteroccoci

Easier revision

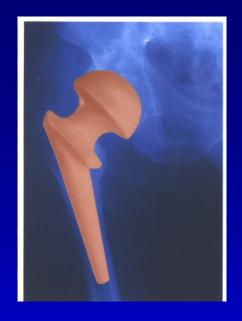

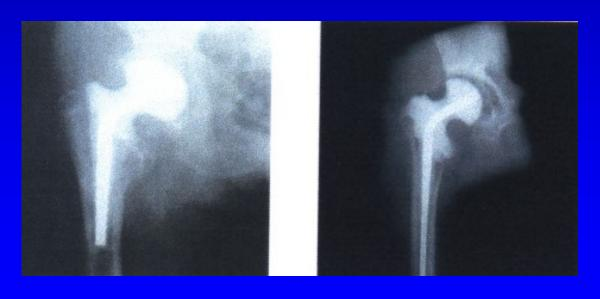

#### Therapy in TKA

- Up to 2 weeks: debridement, lavage, synovectomy
- Later: one stage revision

  two stage revision

  Prostalac

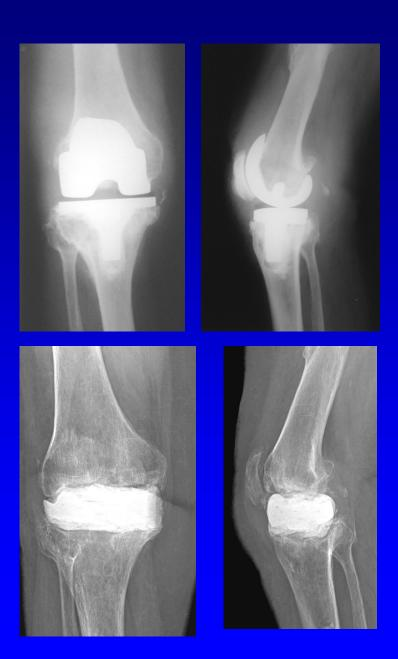

# Consequences of chronic inflamation of bone

Recurrence of infection Growth arrest – shortening of the extremity Weaknes of muscles Joint contracture Septic arthritis Amyloidosis Epidermoid carcinoma Patological fracture Sepsis

# Pyogenic (septic) arthritis

Suppurative arthritis of the joint

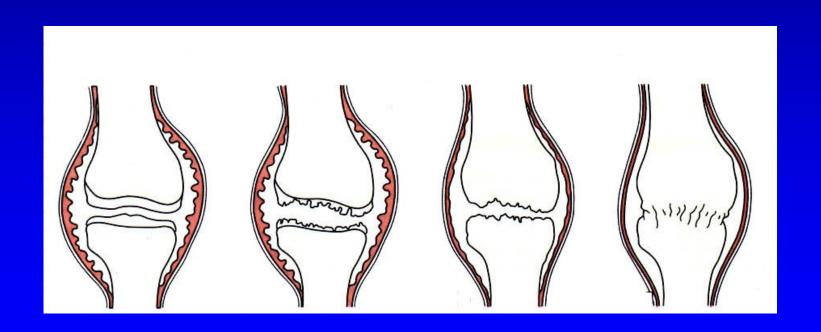

## Septic arthritis

- Gram +:
- Staphylococcus aureus
- Streptococcus pyogenes
- Staphylococcus epidermidis
- Haemofilus influenzae
- Gonococcus
- Pneumococcus

## Septic arthritis

- Gram :
- Escherichia coli
- Klebsiella
- Proteus Hauseri
- Pseudomononas aeruginosa
- Salmonella

## The way of infection

Haemotogenous seeding

From metaphysis – hip, elbow

Direct wayby aspiration, surgery, trauma

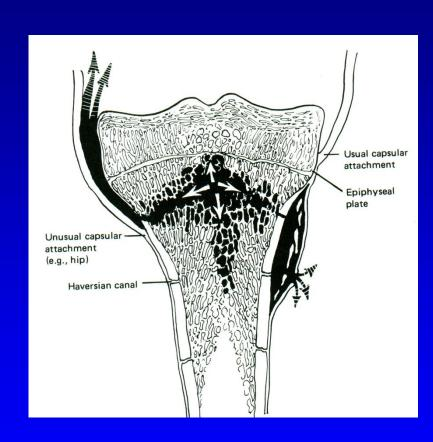

1. Synovitis purulenta synovial membrane is thick, pus

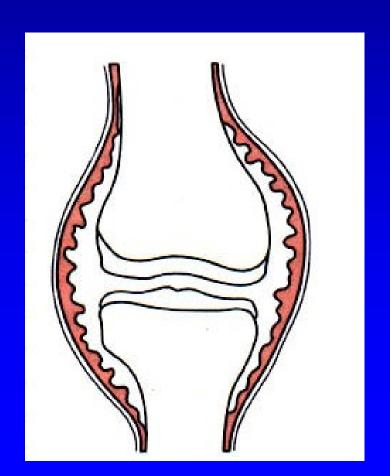

2. Phlegmone of joint capsule
The whole joint capsule is involved, pus and granulation tissue, erosions of the cartilage, pannus formation

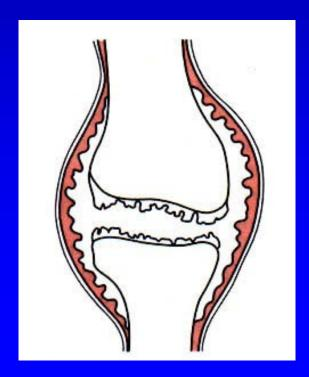

3. Panarthritis. Inflamation involves the joint and periarticular tissues, abscesses, destruction of cartilage, fibrous or osseous ancylosis

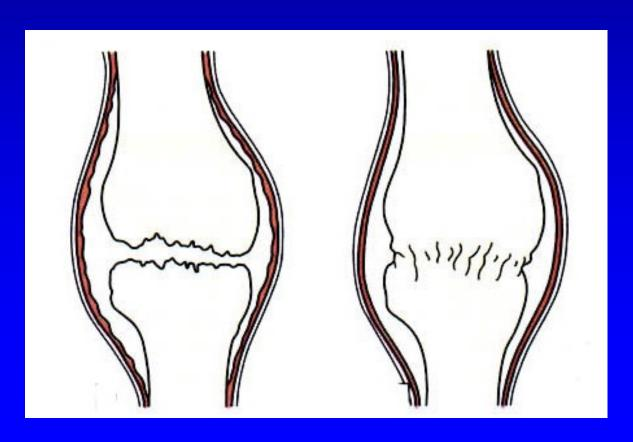

### Local symptoms

Rubor, calor, dolor, tumor, functio laesa tenderness, discharge from sinuses

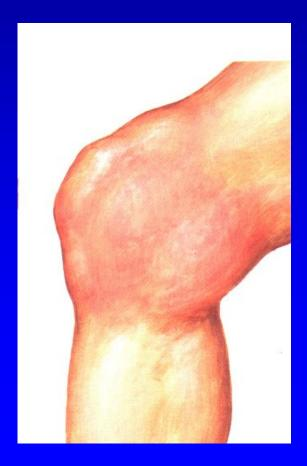

#### Systemic symptoms

Fever (septic fever – two degress between in the morning and in the afternoon)

Shivering

Fatique

Tachycardia, tachypnoe, hypotension

Nausea, stomach problems

#### Newborn septic arthritis

X-ray:
Soft tissue swelling
Widening of joint space
Pathological subluxation
Periostal thickening
Rarefication of epiphysis
and metaphysis
Later on narrowing

of joint space

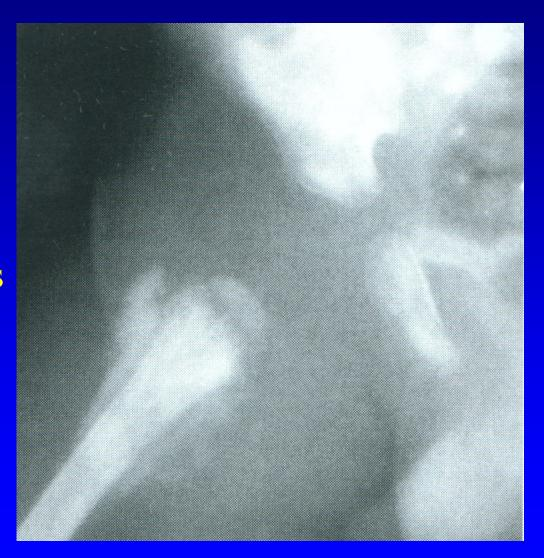

#### Adult septic arthritis

X-ray: Soft tissue swelling Widening of joint space Pathological subluxation Periostal thickening Rarefaction of epiphysis and metaphysis Later on narrowing of joint space

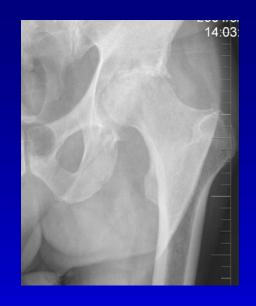

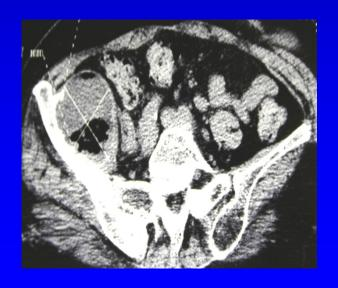

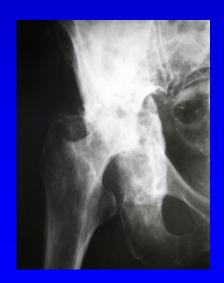

## Laboratory tests

- Leucocytosis
- ESR
- CRP
- Differential blood test
- Electrophoresis of proteins
- Metabolic acdosis
- Bacteriological examination from the pus
- Haemoculture

#### Management

Aspiration
Splinting, analgetics
Antibiotics i.v., after 2 weeks oraly 6-8 weeks
Arthroscopy and lavage
Incision and drainage

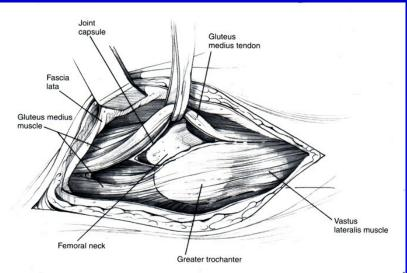

## Consequences

Osteoarthritis
Epiphyseal destruction
Necrosis
Disturbace of growth plate
Ancylosis
Subluxation or dislocation
Sepsis

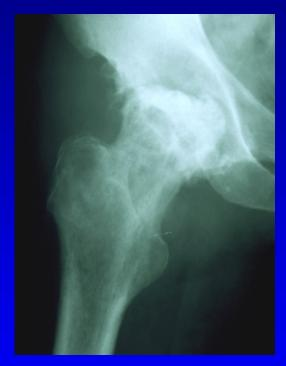

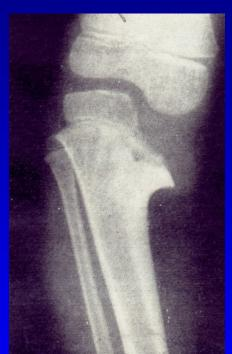

#### Tuberculosis- TB

Granuloma formations

Nodes 1-2 mm connecting together

The cause- Mycobacterium tuberculosis

Mycobacterium bovis

Haemotogenous seeding (from lungs)

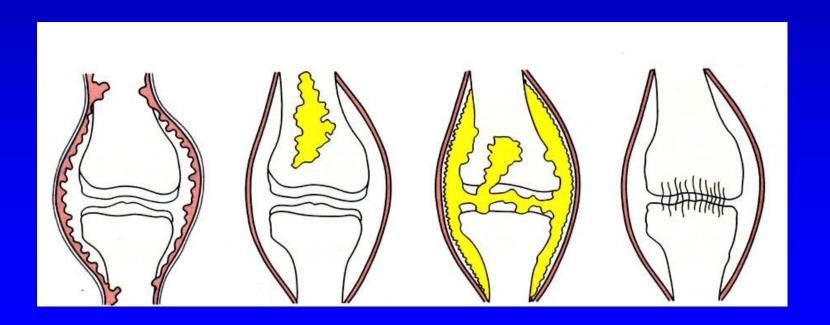

- 1. Proliferative form (tbc granuloma, fungus)
- 2. Exsudative form (caseation, hydrops, empyema) Miliar TB nodes:

Langerhans cells (with Mycobacteria)

Epiteloid celles, lymfoid cells

Nodes form TB granuloma

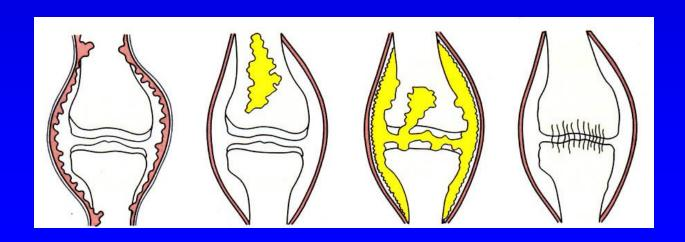

Cold absces
Hydrops
Fungus
Starts as synovitis or spreads from epiphysis
Slow progression
Destruction of cartilage
Fibrous or osseous ankylosis

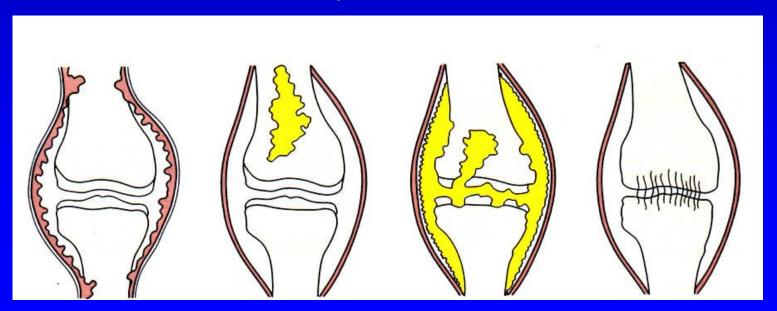

## TB coxitis

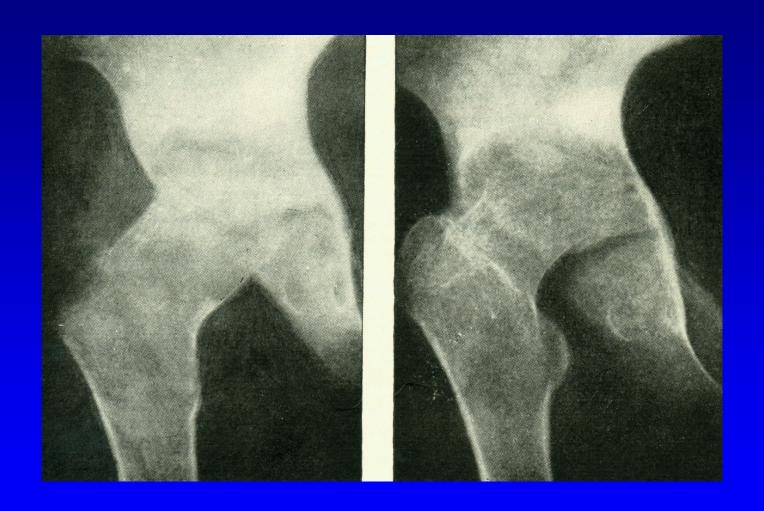

# TB of the knee joint

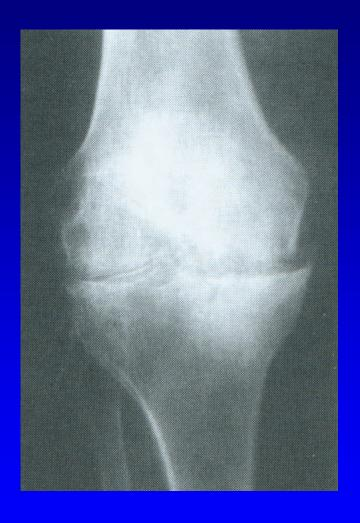

# TB paraarticular lesion in metaphysis

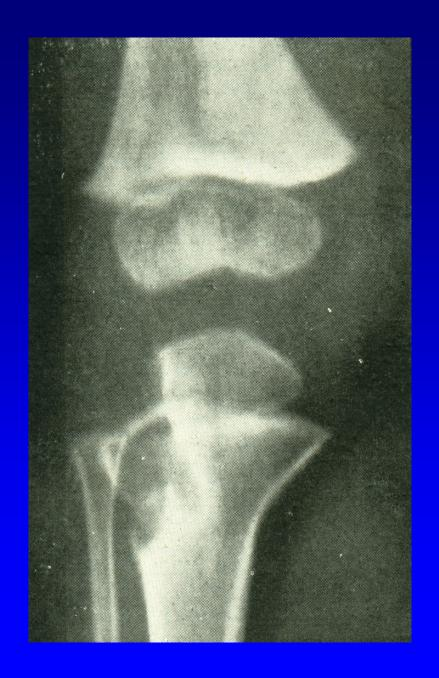

## Spina ventosa

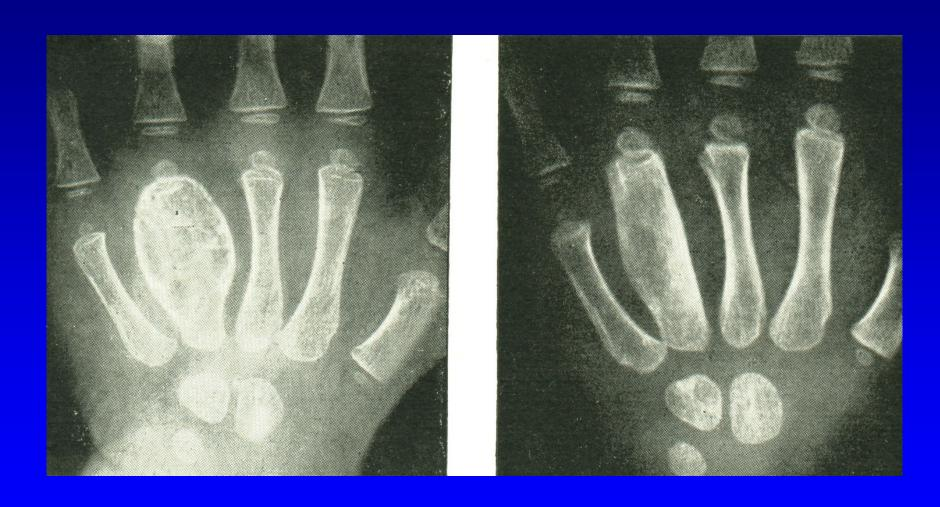

## TB of the knee joint- subluxation

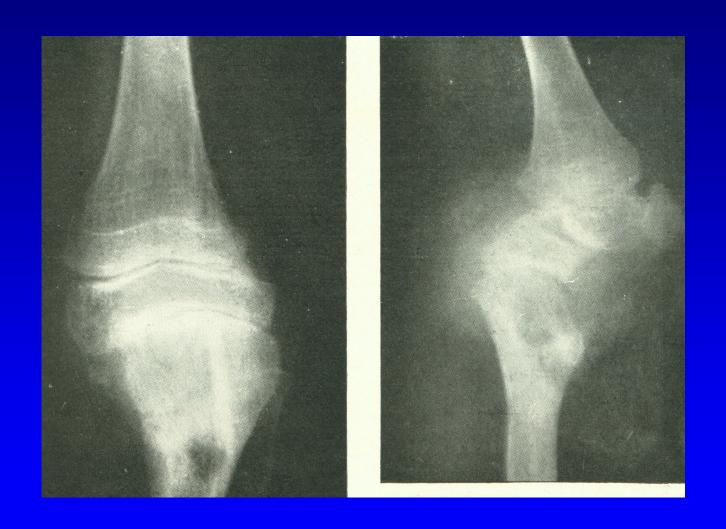

## Diagnostics

Aspiration

**Biopsy** 

Histology

Mantoux II

PCR (polymerase chain reaction)

Serology: IgM, IgA, IgG

QuantiFERON -TB Gold

#### TB coxitis healed by extraarticular arthrodesis

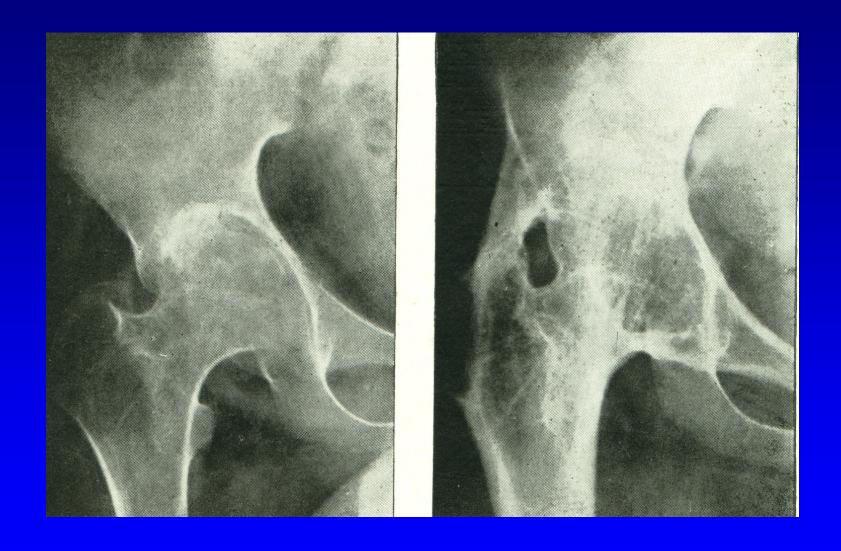

# TB arthrisis of the knee joint Arthrodesis

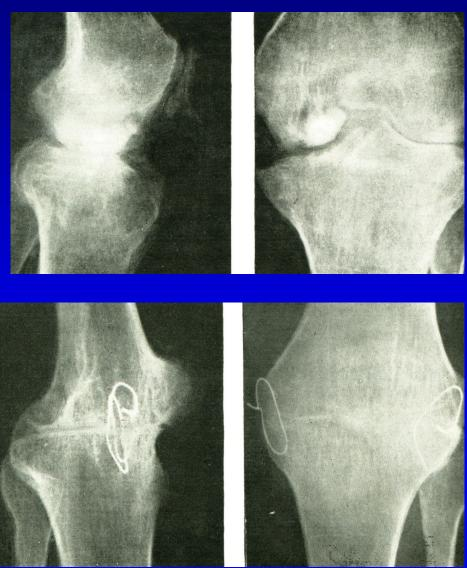

#### Management

Antituberculous chemotherapy: Combination of bactericid agent: Isoniazid, rifampicin, PAS, ethambutol, pyrazinamid, cycloserin, capreomycin, STM. Therapy is long lasting- 9 months at least Rest, orthesis Surgery- debridement, synovectomy, In the hip — Girdlestone resection arthrodesis

## TB spondylitis

Half of all cases
Thoracic and lumbar spine- malum Potti
Cervical spine -malum Rusti

Osteolytic lesion in anterior part of the body
Paravertebral abscess
Narrowing of disc space
Spreading into the adjacent vertebra
Collapse forwards
Angular kyphosis

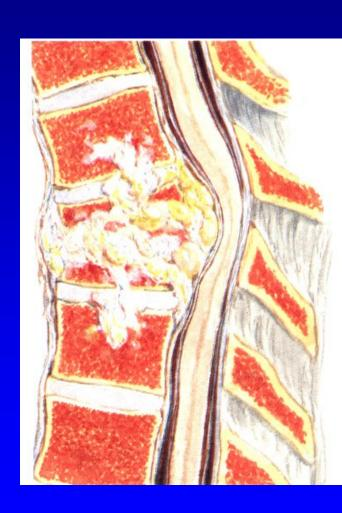

#### Symptoms

Back ache, tenderness, spasm Sharp gibbus Spasticity, paraparesis, paraplegia Sinuses from cold abscess

#### Radiological finding

Osteolytic lesion in anterior part of the body
Paravertebral abscess
Narrowing of disc space
Spreading into the adjacent vertebra
Collapse forwards
Angular kyphosis



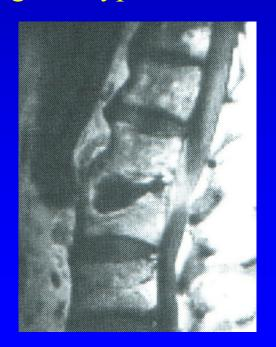

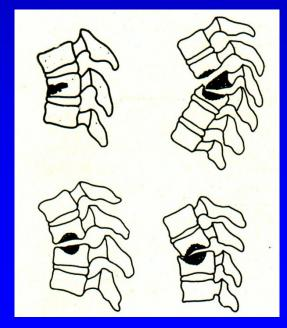

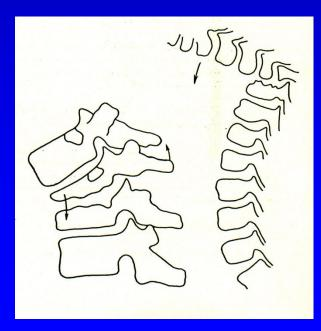

### Management

Antibiotics for TB
Debridement of the lesion
Revision of abscess
Decompression of spinal cord and
nerve roots
Stabilisation of the spine