



# Oral cavity and Pharynx KOCHHK FNUSA

Ass.prof. P. Smilek, MD, Ph.D.

ENT Clinic of Masaryk university, Brno Faculty St. Ann Hospital

Head: Ass.prof. Gál Břetislav, MD, Ph.D.

Pekařská 53, Brno, 656 91



### Anatomy - oral cavity

patrový oblouk

krční mandle

slinné žlázy

dolní ret

horní ret

tvrdé patro

měkké patro

cípek
hltan
jazyk

uzdička jazyka

- Lips (m.orbicularis oris)
- Cheek (m.buccinator, d.Stenoni)
- Processus alveolaris maxillae et mandibulae, teeth (adult 32, child 20)
- Hard palate
- Base of the oral cavity (m.geniohyoideus, m.myohyoideus) –
   gl.sublingualis, ductus Warthoni (gl.submandibularis)



### Anatomy - oral cavity

Tongue – intraglossal and extraglossal ("deep") muscles (m.styloglossus, m.palatoglossus, m.genioglossus, m.hyoglossus)

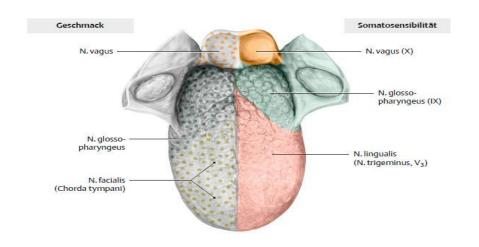

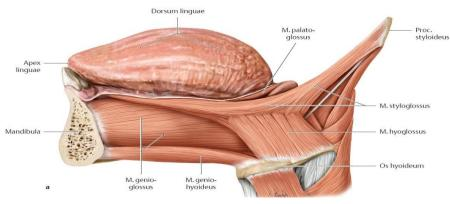



### **Anatomy - pharynx**

Muscular-fibrous tube, from skull base to C6 (cricopharyngeal sphincter)

- Tunica Adventitia
- Tunica Muscularis
- Tunica Mucosa
- lymphatic subepithelial tissue

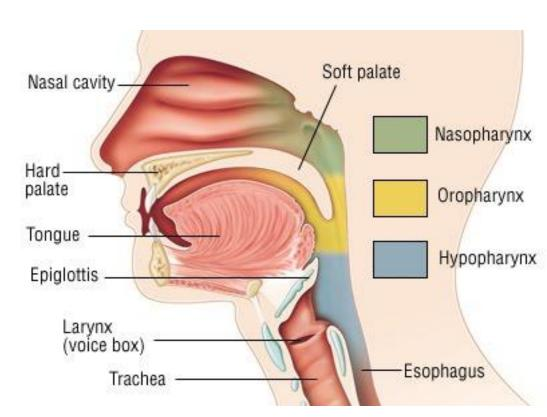



### **Epipharynx**

plane interlaced with soft palate

### **Oropharynx**

plane interlaced with hyoid Hypopharynx

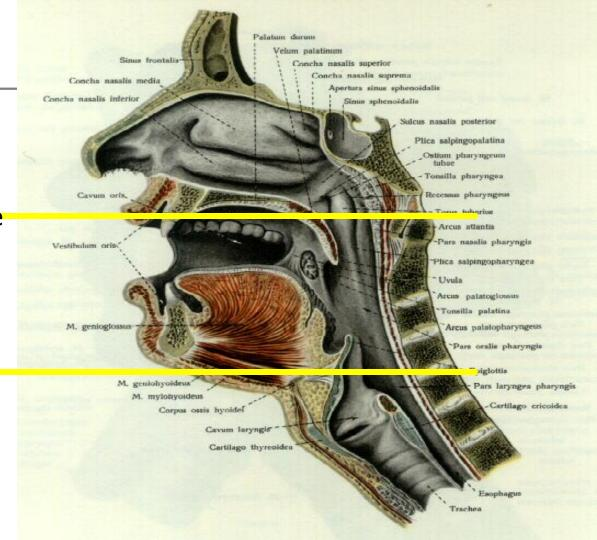



## Pars laryngea (hypofarynx)

- from superior edge of hyoid bone (vallecula glossoepiglottica) to

inferior edge of cricoid cartilage (C6)

piriform recess – bordered medially by aryepiglotic fold, laterally internal space of thyroid cartilage, posteriorly posterior wall of hypopharynx

- anteriorly - postcricoid region

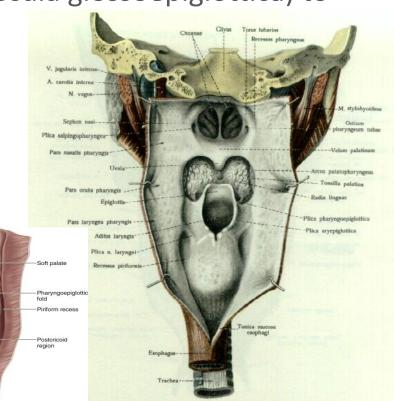



## Waldayer's lymphoepithelial ring (system of the Pharynx)

Lies at the opening of the upper aerodigestive tracts. Lymphatic tissue surrounds the upper aerodigestive tract in vertical and horizontal planes. Tonsila:

- pharyngea (epipharynx)
- tubariae (epipharyngeal opening of tuba Eustachii)
- palatinae
- lingualis (tongue)
- lymphatic tissue on lateral pharyngeal walls
- lymphatic tissue on posterior pharyngeal walls
- lymphatic tissue in ventriculus laryngis



### Immune-specific function of Waldeyer's Ring

Lymphoepithelial tissue, reticulohistiocytic system. Lymphoepithelial organ – tonsils (lymphatic follicles, interfollicular tissue, lymphatic vessels, vains).

- The tonsils ensure controlled and protected contact of the organism with environment, immunologic surveillance
- The tonsils produce lymphocytes
- The tonsils expose B- and T-lymphocytes to current antigens
- The tonsils produce specific antibodies after the production of the appropriate plasma cells.
- All types of immunoglobulins occur in tonsillar tissue.

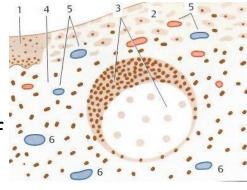

- 1. Continuus squamous epithelium
- 2. Reticular epithelium
- 3. Secondary nodes
- 4. Basic lymphoid tissue
- 5.,6. Arterioles and venules



## Main symptoms indicating disease of the mouth and pharynx I:

#### Pain on eating, chewing, or swallowing

Frequent cause: inflammations, tumors, foreign bodies

**Dysphagia** (difficult swalloving)

Inflammations (glossitis, abscess, angionerutic edema, edema of introitus laryngis)

Neurogenic etiology (disorder of n. vagus a glossopharyngeus, amyotrophic lateral sclerosis, bulbar amd pseudobulbar paralysis, sclerosis multiplex, diabetic and alcoholic neuropathy)

Mechanical obstruction (foreign body, diverticulosis, stricture, tumor)

Miscelanea (epithelitis post actinotherapiam, xerostomy, fractures of mandibula and maxilla, disorder of chewing muscles)

#### **Burning of the tongue**

toxic stomatitis, various diseases of GIT, xerostomia, syndrome Plummer-Vinson, Diabetes mellitus, food allergy, mucoviscidosis, psychogenic glossodynia



## Main symptoms indicating disease of the mouth and pharynx II: - superfitialis laesions of the tongue

Red tongue (anemia, scarlet fever, hepatic cirrhosis, hypertension, allergy, Sjögren's syndrome)

**Gray smooth tongue** (st.p. radiotherapiam, vitamin A deficiency, lichen planus)

Black hairy tongue (antibiotics, mycosis

Fissured tongue (lingua plicata, Melkersson-Rosenthal syndrome)

Coated tongue (mycosis, non-specific inflammation, reduced food intake, fever, malhygiene of oral cavity)

**Brownish plaques (uremia in renal insufficiency)** 



#### Presence of blood in saliva, sputum

Bleeding in paradentosis, injury, foreign bodies, varices in base of the tongue, tumors.

Differential diagnosis: epistaxis, hemoptysis (coughing of blood from lower airways, hematemesis (bleeding from swallowing ways)

### Foetor ex cavo oris (Oral Fetor)

teeth, gingiva- caries dentium, parodontosis, stomatitis, exulcerated tumors
Pharynx - inflammation (acute, chronic, specific), foreign bodies, tumors
Airway - atrophic rhinitis, ozaena, purulent rhinosinusitis, bronchiectasis
Digestive tract - esophageal diverticulum, disorder of stomach etc.
Metabolic cause- diabetes mellitus (acetone), renal insufficiency (urine),
liver coma (sweet aromatic smell)



#### **Trismus**

Inflammation of the teeth or mandible, temporomandibular joint, oropharynx (peritonsillar abscess) injury, muscle spasm from neurologic origin, tumors of oropharynx and around the temporomandibular joint, congenital ankylosis of temporomandibular joint

### **Disorder of salivary secretion**

xerostomia - dehydration, st.p.RT, Sjögren's syndrome, sialoadenosis, sialorrhea - psychogenic factors, gravidity; ...

#### **Disorder of speech**

dysarthria - bulbar and pseudobulbar palsy, ...etc.



## Methods of investigation

- Inspection indirect, direct endoscopy
- Palpation
- Investigation of innervation
  - ✓ tongue motoric innervation (n. hypoglossus lying tongue the tip to the sound side, tongue out to the disease side
  - ✓ Sensitive
  - ✓ Sensorics (anterior 2/3 n. V., posterior 1/3 n. IX), elektrogustometry



## Oropharynx – normal finding

at rest

retching

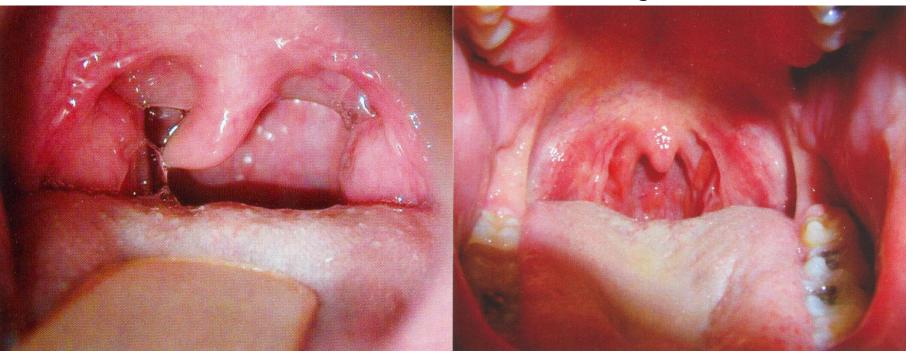



## **Tonsillar pin**

the crypts usually contain cell debris, bacteria, lymphocytes - that smell extremely foul when released and can cause bad breath.

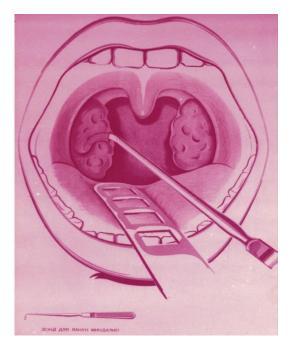

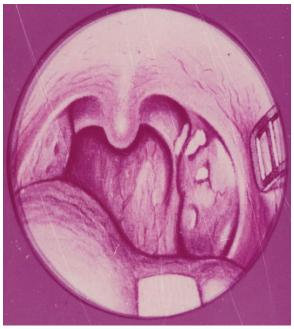

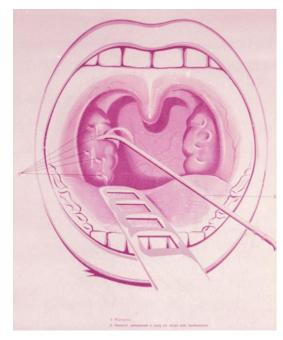



### Inflammation of pharynx

- division according to site of disorder
- Tonsillitis inflammation of lymphoepithelial tissue of pharynx.
- Pharyngitis inflammation of mucosa membrane of pharynx.
- Tonsillo-pharyngitis inflammation of mucosa membrane of pharynx and also lymphoepithelial tissue.

#### According to course

- acute
- chronic

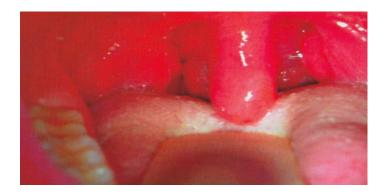



## Types of tonsillitis according to various criterion

- Anatomic (site)
- Microbiologic
- Pathogenetic
- Pathology- anatomy



## Site of disorder – acute tonsillitis

- angina palatina
- angina retronasalis
- angina pharyngis lateralis
- angina lingualis



## Microbiology

- bacterial infection: Streptococcus pyogenes 90% of bacterial origin, Haemophillus influenzae, Staphylococcus aureus, Mycoplasma pneumoniae
- viral adenoviruses, parainfluenza, enteroviry, coxsackie, etc.
- fungal rarely in immunocompromised patients (imunosupression, HIV, tumors)



## Distinguishing between viral and bacterial infections

- Cultures; CRP
- Rapid strep test
- "strep score" diagnostic scoring scheme for streptococcal infections: if achieved an overall score of 5-6, a diagnosis of streptococcal infection is likely, and up to 80% can be beta hemol can be cultured. In 80-80% of cases streptococcal infection can be detected. The administration of antibiotics is indicated.

Age (5-15 year)	1 point
Season (november – may)	1 point
Temperature (above 38 degree)	1 point
Lymphnode enlargement	1 point
Inflammation of pharynx	1 point
Without symptoms of infection of upper airways	1 point



### **Pathogenetic view**

#### **Acute tonsillitis**

- suppurative
- symptomatic local symptom of general disease with bacteriemia or viremia

### **Secondary tonsillitis**

in immunodefficiency (agranulocytosis, leukemia etc.)



### Pathologic - anatomy view

#### **Acute tonsillitis**

According the grades of severity and pathomorphology

- catarrhal
- follicular
- lacunar
- vesiculous
- pseudomembranous
- phlegmonous and gangrenous

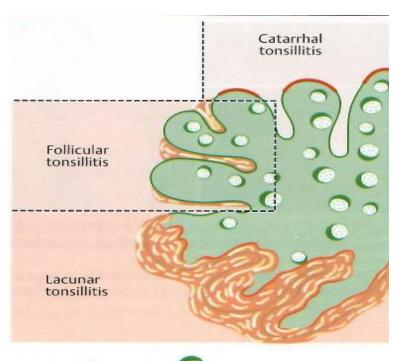

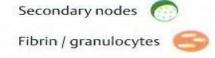



### Tonsillitis ac. catarrhal

Bilateral odynophagy

redness, swelling of tonsills, febris

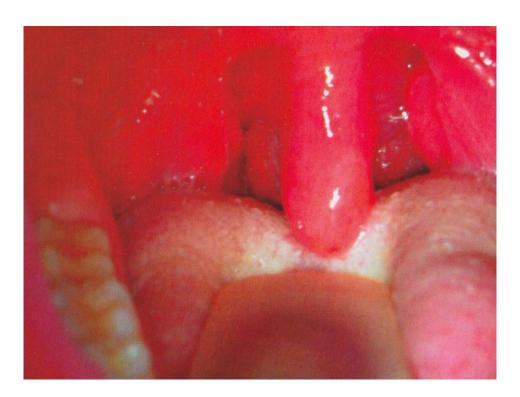



### Tonsillitis ac. follicular

Bilateral odynophagia, increasing in swallowing, irradiated into ears

Micro-abscessus in follicles visible through mucosa membrane on the tonsillar surface

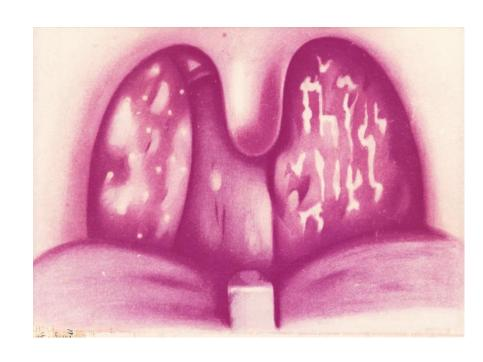



### Tonsillitis ac. lacunar

Bilateral odynophagia, increasing in swallowing, irradiated into ears

infiltrated, reddened, enlarged tonsils with plagues in opening of tonsillar crypts, sometime confluent (angina confluens), not spreading to tonsillar pillars, fever

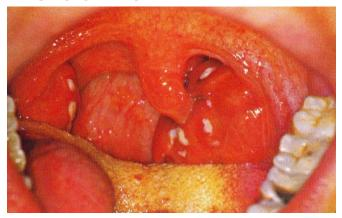

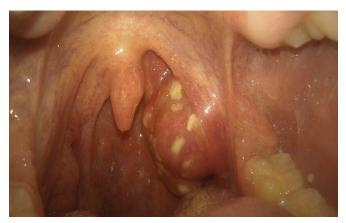



## Herpangina (angina vesiculosa) - Coxsackie virus

Marked **generalized symptoms**, such as high fever, headache, pains in the neck, loss of appetite, stomatitis, vomiting

Vesicles form initially, particularly on the anterior faucial

pillar, than small

flat **ulceration** covered in milky white plaques

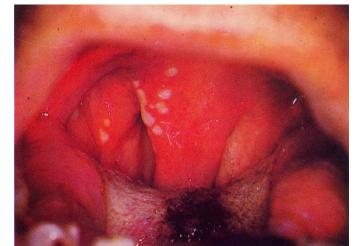



# Pseudomembranous tonsillitis (mononucleosis infectiosa)

Epstein-Barr virus's

Bilateral odynophagia, headache fever 38-39, marked lymphadenopathy, tonsil is swollen, covered with a fibrinous exudate or membrane, hepatosplenomegaly, marked feeling of being unwell, leukocytosis, mononuclear cells and atypical lymphocytes Higher transaminases (ALT, AST), positive antibody against EB virus (positive Paul-Bunnel reaction), PCR detection of virus.

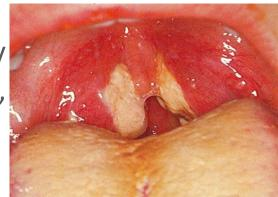



## **Pseudomembranous tonsillitis**

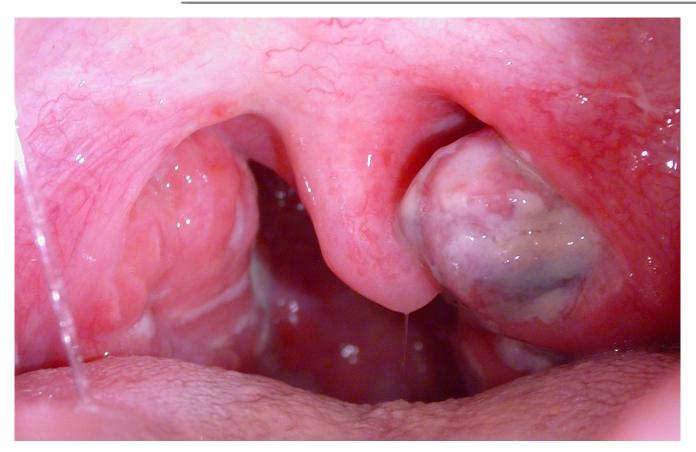



### **Pseudomembranous tonsillitis**

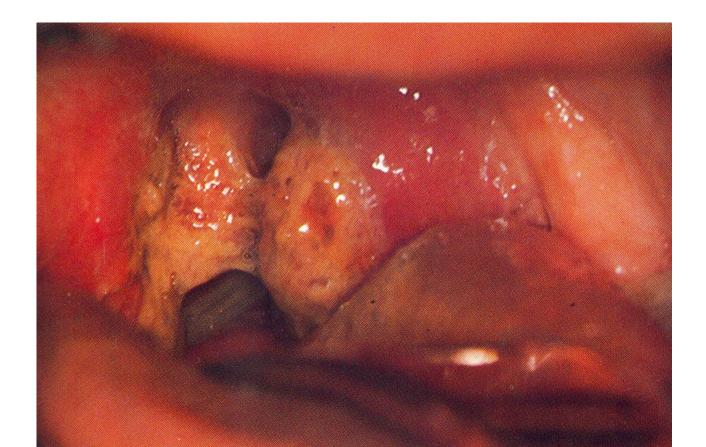



### **Tonsillitis ac. retronasal**

Pain experienced in depth behind the nose, blocked nose, running nose

Closed mumbling, hearing disorder (bad function of Eustachian tube), pus in posterior wall of oropharynx



## Tonsillitis ac. of the tongue base

odynophagy increasing with movement of tongue in laryngeal mirror- the finding as in tonsillitis ac. lacunaris



# Plaut-Vincent angina (ulceromembranous pharyngitis)

feeling of foreign body, scratching, no general

symptoms

in superior pole of one tonsil ulceration with fibrin coatings, halitosis (foetor ex ore), bad teeth. Bacteriology: Bacillus fusiformis and Spirocheta buccalis,

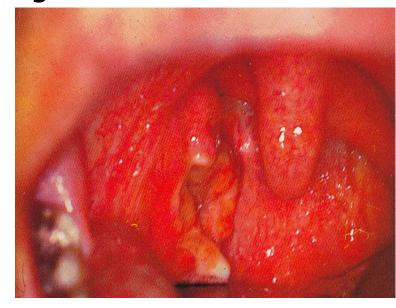



### Syphilis, Lues

primary ulcer gray coated syphilitic angina mucous plaques or hazy, smoke-colored mucosal lesions

gummose stage swelling with ulceration

typical bacteriology, serology and histology evaluation

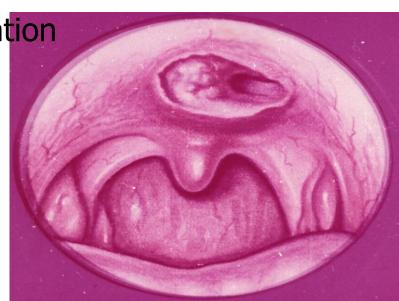



*primary ulcer* on soft palate in 21 old male

syphilitic angina mucous plaques

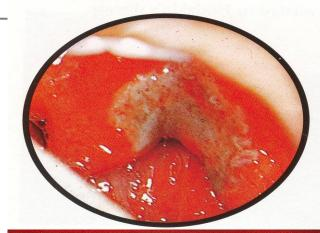

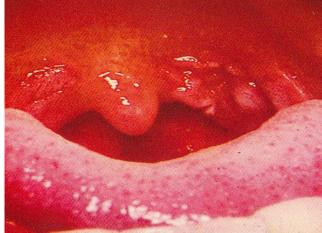



Syphilis II. st. oropharynx male 29 let

cook in public catering

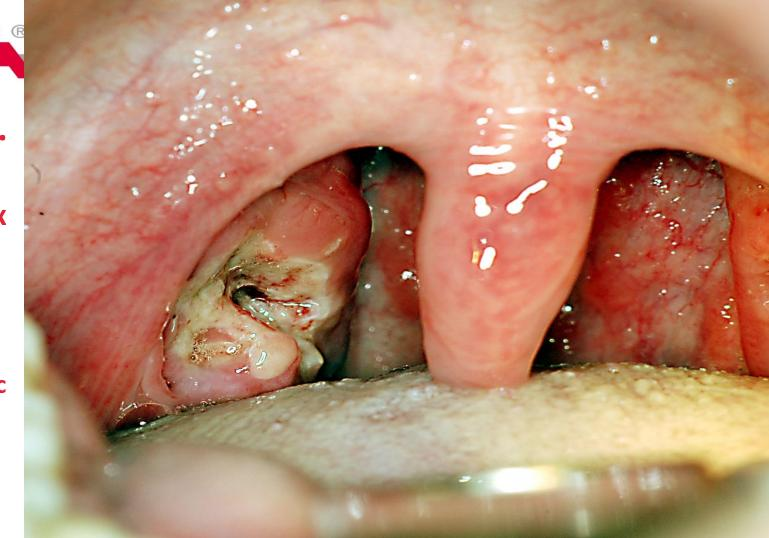



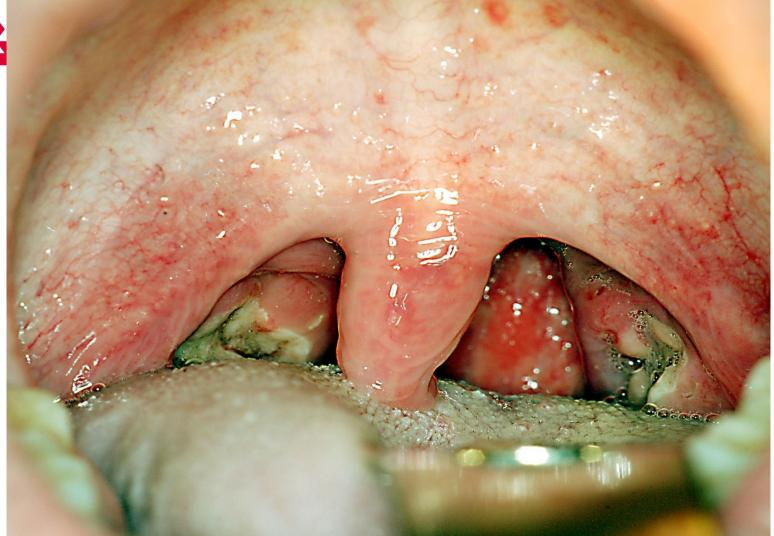



## Serious complications of inflammatory disease of tonsills

#### "Internal"

- Febris rheumatica, sterile consequences of streptococcic infection, autoimmunity
- Sepsis tonsillogenes (angina septica, sepsis post anginam, trombophlebitis v. jug. int.)

#### "Surgical"

- Abscessus et phlegmona peritonsillaris
- Abscessus et phlegmona parapharyngealis
- "Deep inflammation of neck soft tissues", Phlegmona colli



#### **Complications during and after tonsillitis**

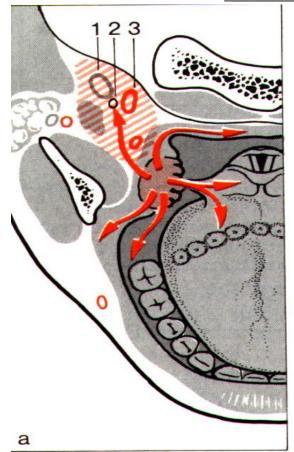

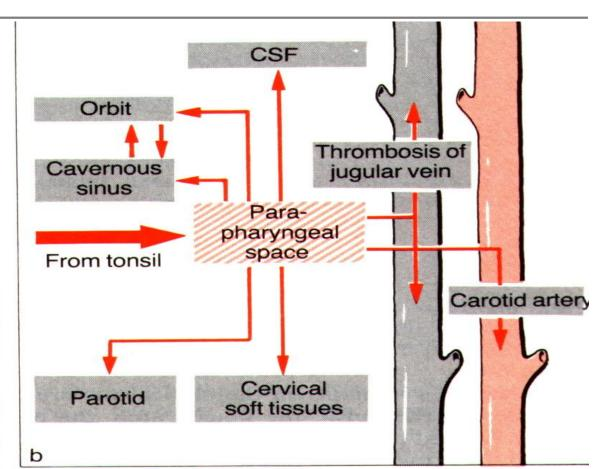



#### Phlegmona et abscessus peritonsillaris

**Localization**: supratonsillar, retrotonsillar, infratonsillar, lateral **Symptoms**:

- Increasing difficulty in swallowing occurs after a symptom free interval of a few days after tonsillitis
- Fever not too high
- Sever pain on diseased side, spreading to the ear, patient refuses to eat,

**Differential diagnosis**: tonsilogenic sepsis, dentitio diffitilis tertii mollaris inferioris

**Treatment:** absces drainage - puncture, incision, dilatation, antibiotics



#### **Abscessus infratonsillaris**

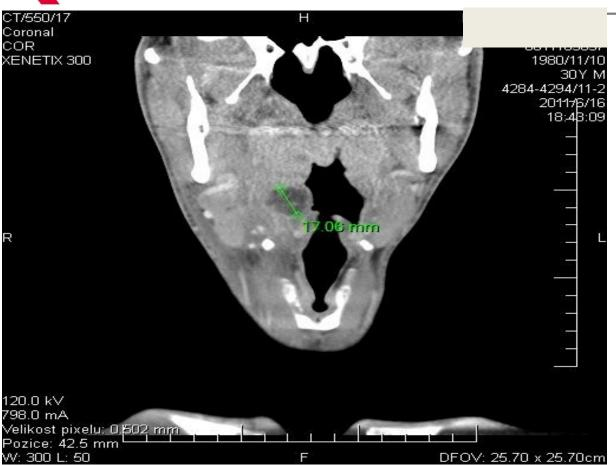



#### Peritonsillar phlegmona and abscess

Clinical picture of swelling, redness and protrusion of the tonsil, faucial pillar, the palate and the uvula, marked tenderness of the tonsillar area, trismus

Typical side for incision:

X midpoint between the uvula and the last molar

- 2) Arteria carotis interna
- 3) Vena jugullaris int.

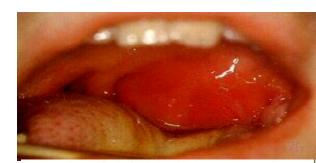

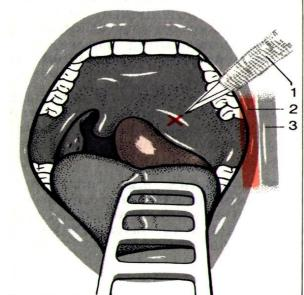



# Phlegmon base of the oral cavity "Angina Ludowici"

tongue pain, odynophagy, fever with shivering fit, symptoms of sepsis

elevation of base of oral cavity, tongue not moving, infiltration in submandibular region

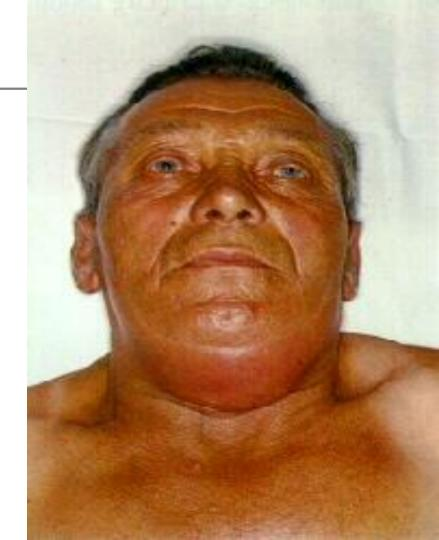



#### Phlegmon and abscess parapharyngeal

- Spreading infection from tonsils into the parapharyngeal space, borderline – the wall of pharynx
- **Symptoms**: Fever, pain, trismus, torticollis, swelling of external neck, swallowing of hypopharynx
- Risk of infection spreading into the mediastinum
- Treatment: incision, drainage of infection focuses, antibiotics – broad spectrum in sufficient dosage, external approach

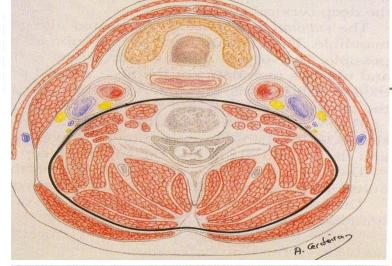

# Carotic sheath between deep and superficial cervical fascia

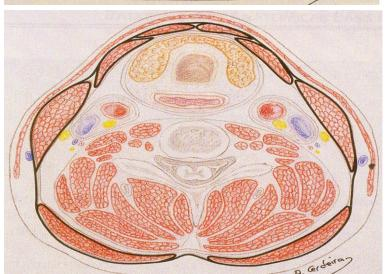

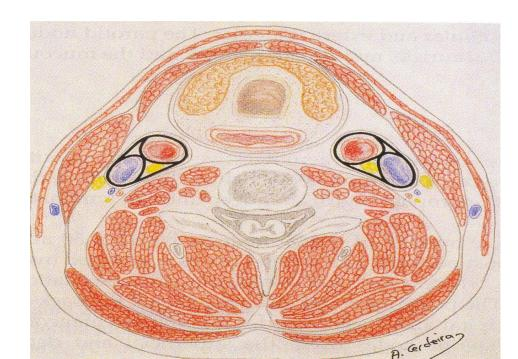

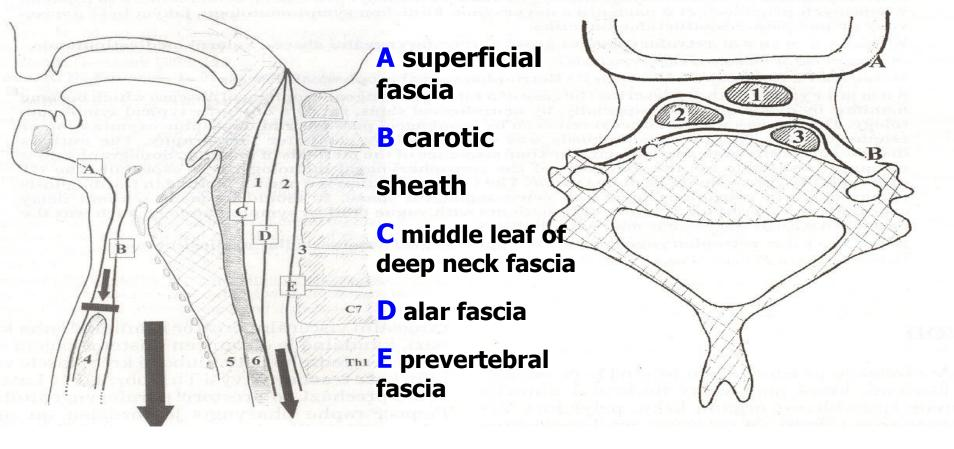

#### **Neck fascial spaces**

1.abscess in retropharyngeal space, 2. in "dangerous space, 3. in prevertebral space.



#### Phlegmona colli, Mediastinitis

- Source: **odontogeneses origin** (80 %), infection of paratonsillar and retromolar region (20 %), injury of oral cavity base, pharynx or cervical esophagus. Cofactor **reduced immunity** (diabetes mellitus, alcohol abuse)!
- Visceral spaces of the neck have no distal boundary with mediastinum.
- Clinical picture fever, usually septic, dysphagia, pain in the neck, back (intrascapular), retrosternal pain
- Inflammatory infiltration of the neck without boundary, fluctuation, special palpation feeling; by spread into the mediastinum – dysphagia and even dyspnoe
- **Treatment** surgical opening of space surrounding great neck vessels, collateral mediastinotomy, treatment of primary source, general treatment aimed against sepsis, thrombosis, kidney failure etc.
- Bad prognosis, high mortality

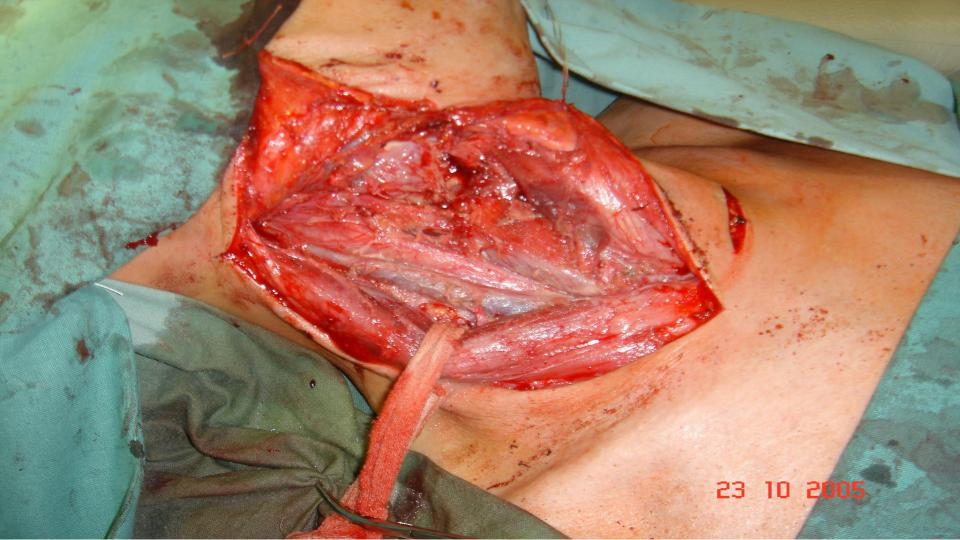

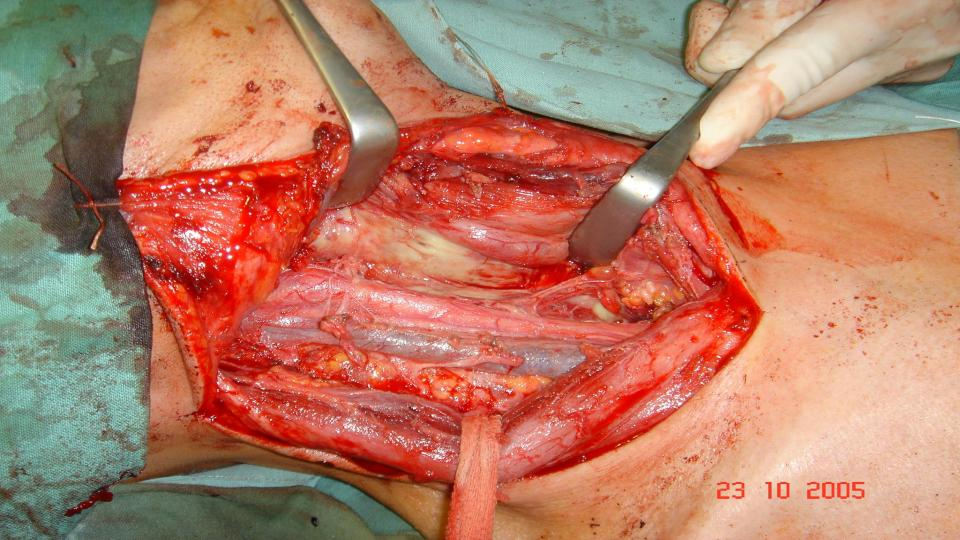

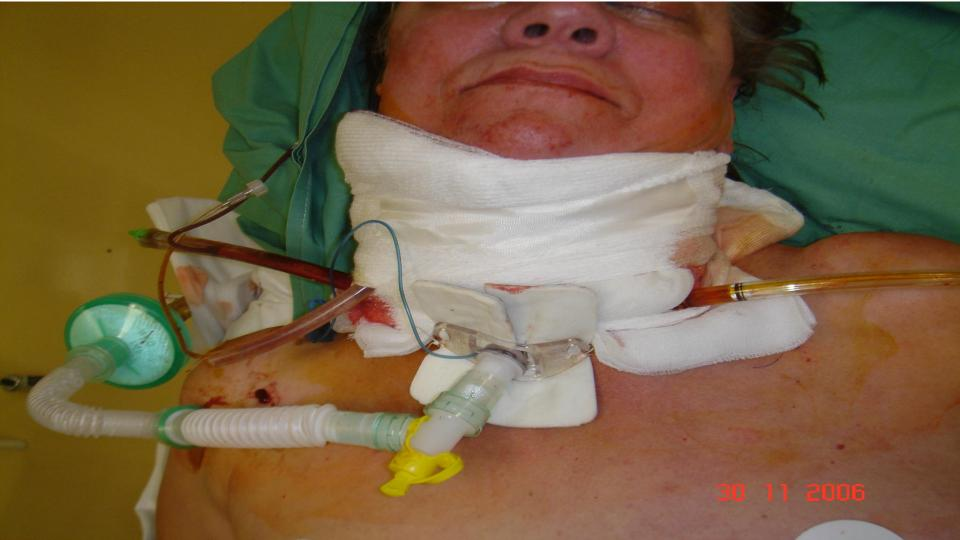

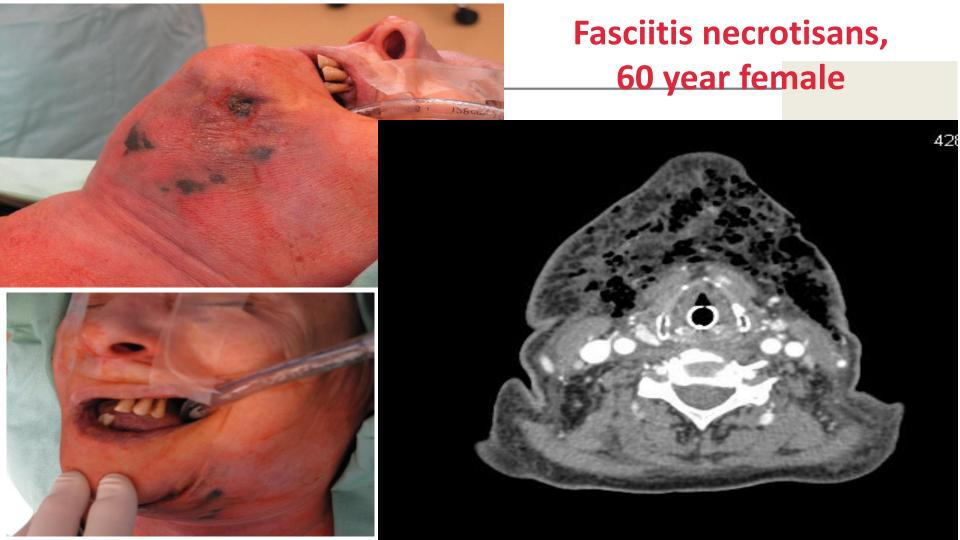

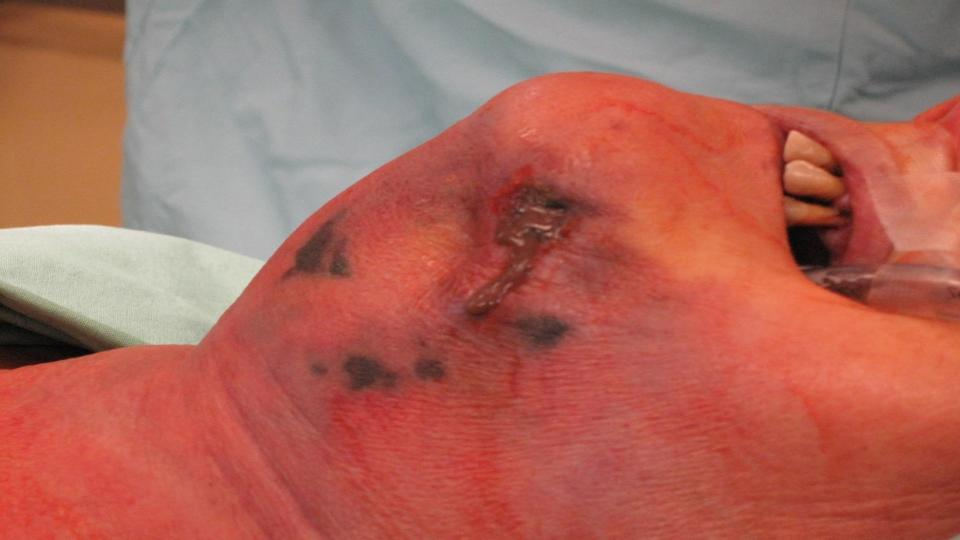

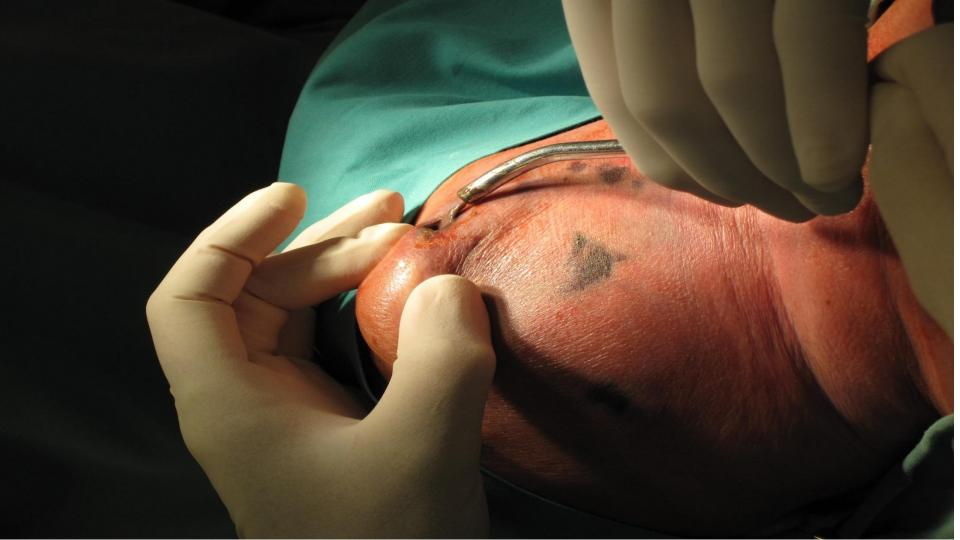

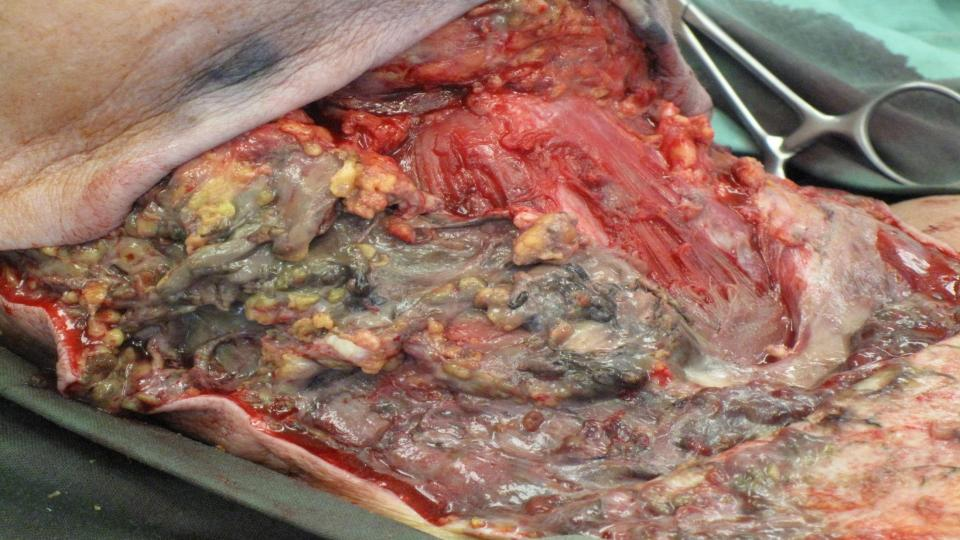

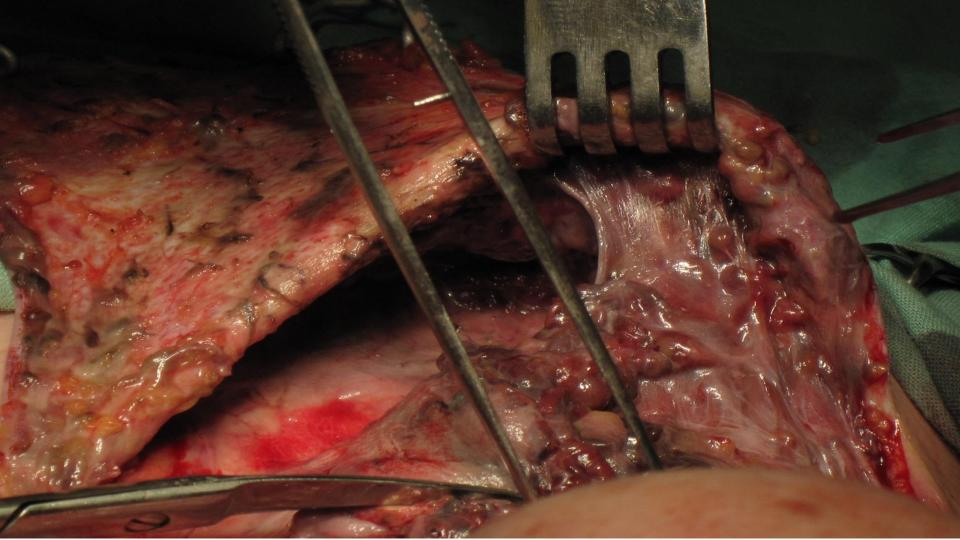



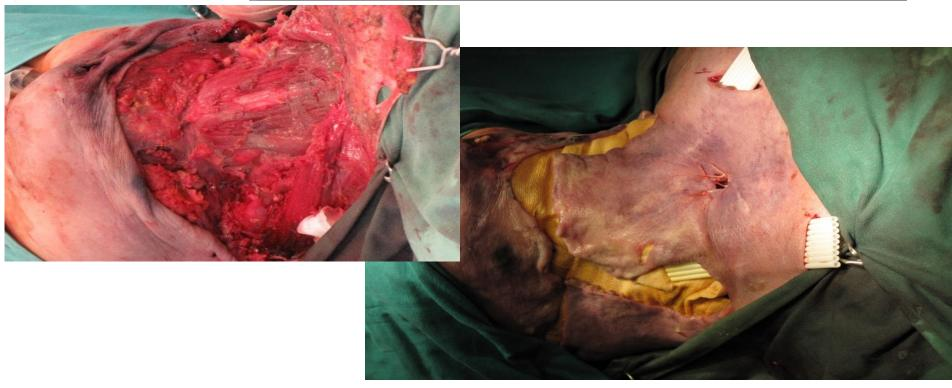

60y female, caries teeth, submandibular fistula and phlegmon of soft tissues of neck and anterior mediastinum, death as consequence of sepsis next day after surgery.



## Genesis of tonsillogenic (internal) complications (sepsis)

- 1) Extension through veins
- 2) Extension through lymph vessels
- 3) Internal jugular vein
- 4) Regional lymph nodes around the VJI
- 5) Extension in continuity via the cervical soft tissue

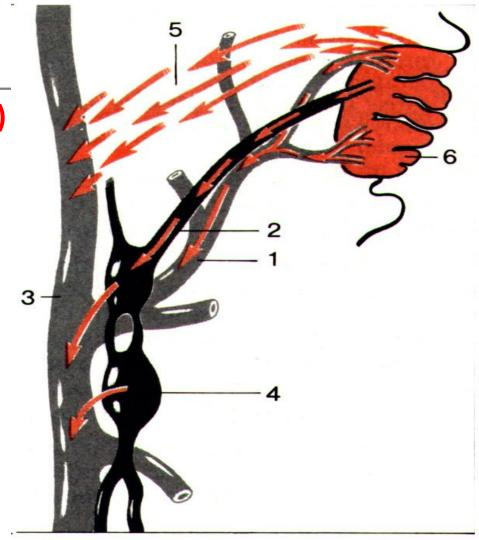



#### Sepsis tonsillogenes

- Angina septica thrombophlebitis of small veins occurring during tonsillitis spreading into internal jugular vein. Symptoms: fever, shivering fit, palpation pain before anterior edge of sternocleidomastoid muscle. Possibility of spreading into the intracranial space.
- Sepsis post anginam symptoms free interval of a few days after tonsillitis, normal finding on tonsils; Lymphatic way: lymph node periadnitis -periphlebitis-trombophlebitis VJI
- Thrombophlebitis v. jug. int. treatment :surgery, removal of inflam. focus, suture of VJI and resection in extension of thrombosis, antibiotics



#### **Fasciitis necrotisans**

inflammation of soft tissues of the neck with fast spreading in fascial compartments without borders, with necrosis Incision, drainage

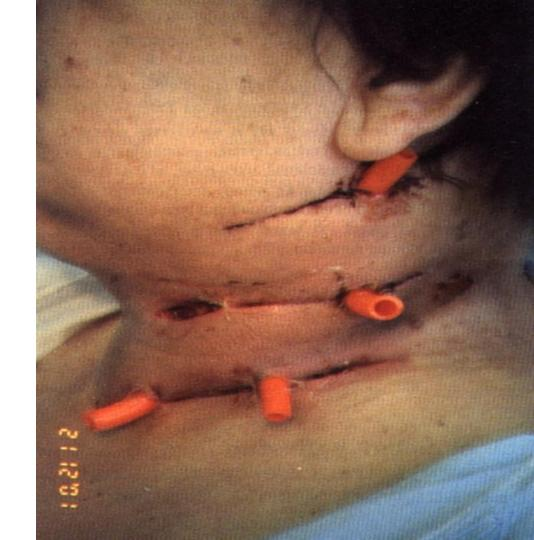



#### **Chronic pharyngitis**

- Frequent disease in adult population
- Part of chronic inflammation of breathing pathways

 Etiology – chronic inflammation, long lasting nasal blockage, breathing through mouth, fume and dust, extreme temperatures, spicy food, hard alcohol, smoking, GERD – gastro-esophageal-reflux-disease

**Hyperplastic** 

**Atrophic** 



#### **Chronic hyperplastic pharyngitis**

- symptoms: strange sensation in the pharynx with compulsive throat-clearing and swallowing, little better after income of food
- Objective finding: the mucosa of posterior pharyngeal wall is thickened and granular, prominent solitary follicles, venous telangiectasis and secretion
- Therapy: reduction of hyperplasti nitrate, removal of focuses in breathing ways



#### **Chronic atrophic faryngitis**

- Etiology: stay in dry or extremely humid environment, frequently in diabetes mellitus and after tonsillectomy
- Symptoms: feeling of foreign body, burning sensation and dryness feeling;
- Objective: posterior pharyngeal wall is dry and glazed, often with dry crusts of secretion. The mucosa is smooth, pink
- Therapy: moisturizing the pharyngeal mucosa with steam inhalation, saline solution, "vincentka", a change of climate, air humidity, seaside stay

Nicotin, alcohol mentol, chamomile, sage must be avoided,

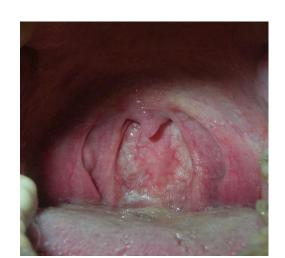



#### **Chronic atrophic pharyngitis**

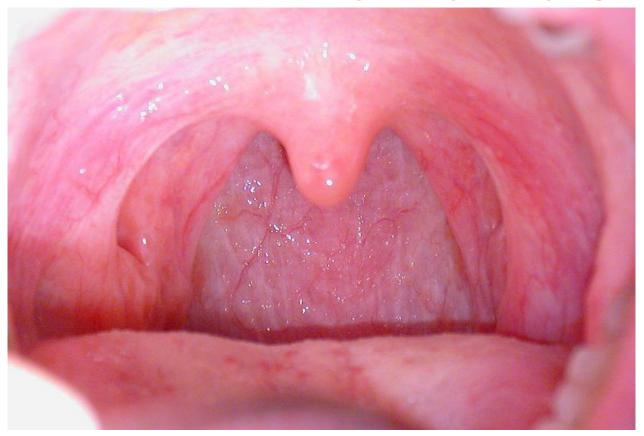



#### **Chronic tonsillitis**

- Focal inflammation in tonsillar tissue
- Frequent disease in population
- Etiology: mixed bacterial infection in tonsillar crypts -Streptococcus β-hemolyticus gr. A, less B,C,G, gold staphylococcus)
- Symptoms: strange feeling in pharynx, feeling of foreign body, foetor ex ore, higher level of ASLO, sometimes subfebrilie. After exercising fevers, pain in muscles... repeated use of antibiotics



#### **Chronic tonsillitis**

Objectively: hypertrophic / atrophic tonsils; tonsils are fixed to theirs base, tonsillar surface is fissured or scared, watery pus and grayish-yellow material can be pressed out of the openings of the crypts

#### Therapy:

- Conservative antibiotics

   (uncertain effect bad spreading into crypts)
   local antiseptics, autovaccines,
   immunostimulants
- Surgery : tonsillectomy

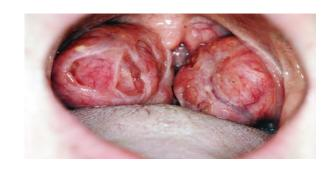

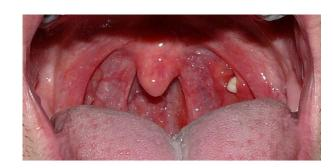



#### **Tonsillectomy - indication**

- Recurrent tonsillitis according to Pittsburg protocol (7/y in 1st y, 5/y in 2 x, 3/y in 3 y)
- Chronic tonsillitis
- Tonsillar hypertrophy with sleep apnea syndrome
- Peritonsillar (or parapharyngeal) abscess
- Suspicion on tumor
- Tonsillogenic septicemia, Angina septica
- Focal infection "metatonsilar troubles" (pain in joints, trouble in cardiology, urology)
- Branchial cleft fistulas (2nd branchial arch)
- Processus styloideus elongatus with dysphagia
- Part of plastic treatment of palate cleft

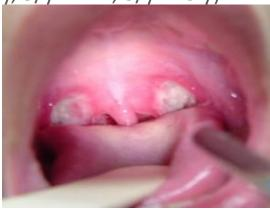



#### Principples of tonsillectomy

- Performed under intubation anesthesia,
- introduced McIvor gag
- "cold" vs. "hot" technics
- Infiltration of tonsillar pillars, combination of blunt and sharp dissection
- Bleeding bipolar el

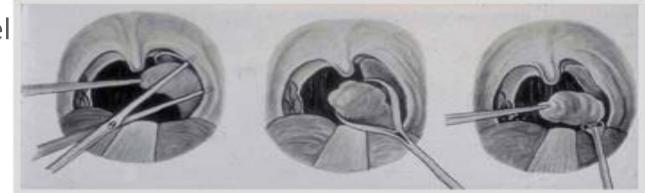



#### **Tonsillotomy**

#### Tonsils are removed only partly

- Laser
- coblation technique
- Radiofrequency surgery
- simple tonsillar hypertrophy in children (with clinical symptoms – breathing, swallowing etc.),
- sleep apnea syndrome in children



#### **Diphtery**

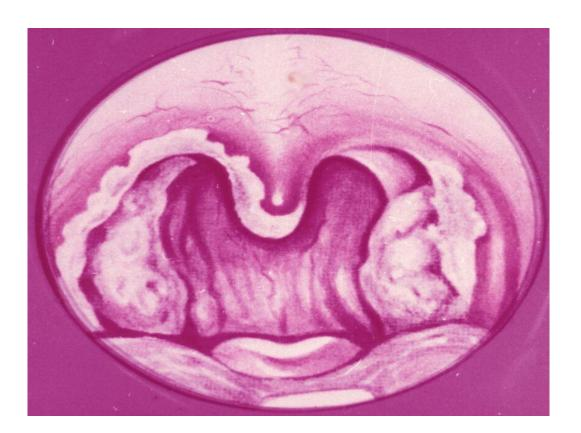



#### tumors of oropharynx

history – long lasting: pain, feeling of foreign body, bleeding, halitosis asymetric changes in istmus facium, ulceration, hyperkeratosis, bleeding, tough tonsil, exofytic growth - histology!

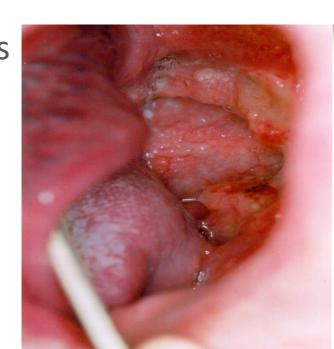



#### Foreign bodies

onside pain, feeling of foreign body

History- sudden onset during eating, finding of foreign body.



#### **Evaluation of epipharynx**

- Posterior indirect rhinoscopy
- Direct epipharyngoscopy
- Rtg, CT
- (Palpation)



#### **Evaluation of Eustachian tube**

- Epipharyngoscopy
- Politzeration
- Catheterization murmur
  - Normal dry, filled
  - In stenosis discontinuous, abrupt
  - In liquid in middle ear cavity— moist fennomen's
  - In perforation of ear drum high, whistle
- Tubometry even in perforated ear drum (Valsalva, Toynbee),



# Vegetationes adenoideae (tonsila pharyngea)

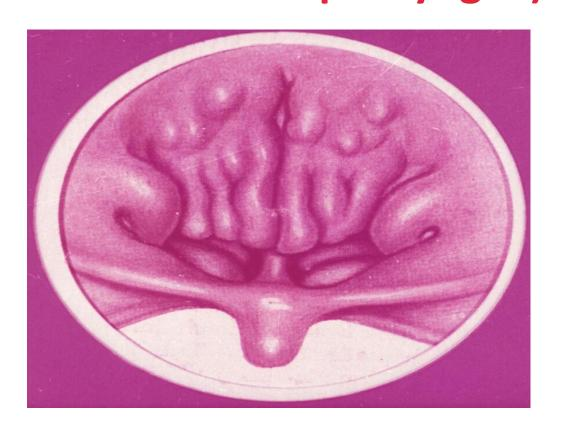



#### **Adenoidectomy**

under general anesthesia

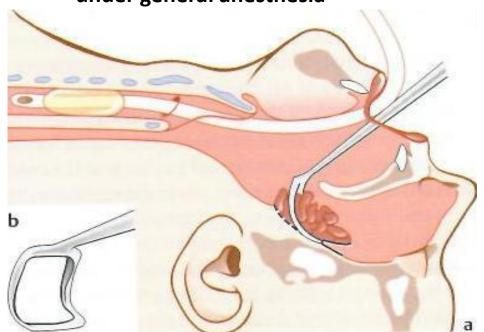

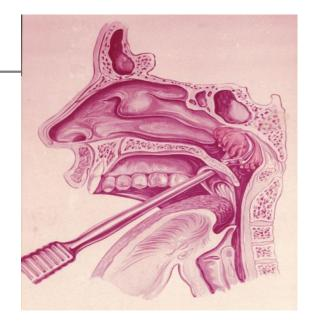

under local anesthesia



# Benign tumors of epipharynx – juvenil angiofibroma

- Frequent benign tumor of epipharynx, usually arises from the pterygomaxillary fissure (foramen sphenopalatinum), spreading into epipharynx, or nasal cavity, paranasal sinuses, orbit and base of the skull.
- Highly vascularized tumor, locally destructive, recurrent
- Occurs exclusively in males 15-25 let
- Vessels –

ACE (a.maxillaris, a.pharyngica asc.)
ACI (a.opthalmica, sin.cavernosus)

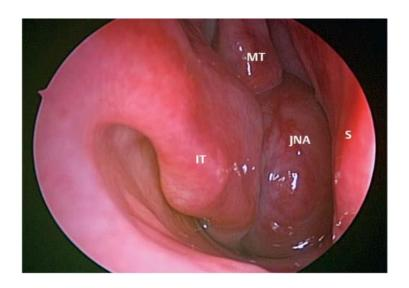



#### Nasopharyngeal angiofibroma

#### Etiology not sufficiently known

- A) hormonal adolescent male
- B) other disturbances in embryonal development

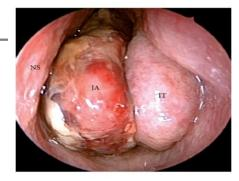

#### Classification according to Chandler

- I) limited to nasopharynx
- II) spreading into nasal or sphenoidal cavity
- III) spreading into maxillary and ethmoidal cavities, fossa pterygopalatina or infratemporalis, into orbit or face
  - IV) intracranial spreading



#### Nasopharyngeal angiofibroma

Symptoms: recurrent epistaxis, one sided or both sided nasal ostruction, nasal discharge, rhinosinusitis, rhinolalia, hearing disorder, headache, in advanced stage: diplopia, eye bulb protrusion, liquorhea, loss of smell, deformaties of face, palate Diagnossis

- rhinoendoscopy red-yellow soft, bleeding tissue on contact
- Imagination methods CT with contrast medium+angiogragphy,
   NMR with contrast medium+angiogragphy, DSA
- Biopsy usually contraindicated for strong bleeding



#### Nasopharyngeal angiofibroma - therapy

#### Surgery

- Trans nasal endoscopic technique (small tumors)
- <u>External approaches</u> medial maxillectomy from lateral rhinotomy, transpalatinal, transantral, neurosurg. approaches
- Preoperative embolization of the feeding vessels within 48 hours before surgery (risk of CMP)

Actinotherapy - success rate 80 %

chemotherapy intraarterial – only advance, or palliative

Recurrences in 20-50% - uncomplete removal



#### Nasopharyngeal cancer

- South-east asia; in European rare
- WHO classification:
  - I. Spinocelular cancer with keratinization
  - II. Small differentioted Spinocelular cancer without keratinization
  - III. Not-differentiated cancer
- Type I local spred into base of the skull, less frequently regional or distant metastasis, low chemo and radiosenzitivity
- Typ II a III (lymphoepithelioma, nasopharyngeal type cancer)
- usually both large regional metastasis and distant metastasis, good chemoradiosensitivity, is thought to be due to the Epsttein-Barr virus



#### Nasopharyngeal cancer

#### **Symptoms**

- 1st symptom frequently enlarged, not painful bilateral neck lymph nodes
- Ear Eustachian tube dysfunction from obstruction- conductive hearing loss, tinnitus, middle ear effusion
- Nasal obstruction, bloodstained purulent nasal discharge
- Neurology typical for advanced tumors (n.VI, n.V diplopia, disorder of face sensitivity, n.IX-XI), Trotterova trias: palate paresis, neuralgia n V., conductive hearing loss

#### **Diagnosis**

- rhinoepipharyngoscopy
- Biopsy
- CT (bone destruction) a MR (intracranial spread)



#### Nasopharyngeal cancer

- Radiotherapy
- Advanced primary tumor Radiotherapy + chemotherapy (neoadjuvant, concomitant)
- Surgery only in case persisting neck metastases after non

surgical treatment – neck dissection

Lymphoepithelioma
 (Schmincke-Regaud) 5y survival rate 40 %
 other malignant tumors in this region 20 %