# MUSCULI MASTICATORII

Muscles of mastication

- Lat. masticare = to chew
- Embryologically, the muscles of mastication develop from the first (mandibular) pharyngeal arch
- Movements of the mandible in the temporomandibular joint, while the rest of the skull remains stable
- origin from the bones of the neurocranium (non-movable bones), insertion - on the mandible (freely movable bone)

- Pinnate structure
- Blood supply: maxillary artery (end branch of ACE)
- Nerve supply: mandibular branch of trigeminal nerve

4 pairs of muscles

## Masseter muscle

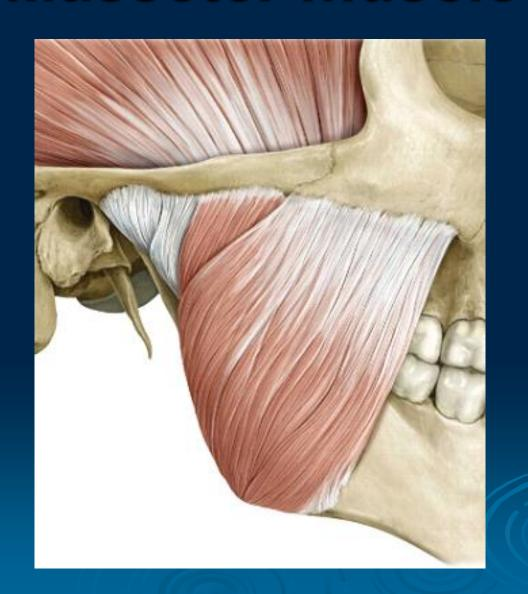

- Thick, quadrilateral muscle, superficially located on the side of the face, anterior to the parotid salivary gland
- Divided into Superficial, middle and deep portion
- inervation: n. massetericus (V3)

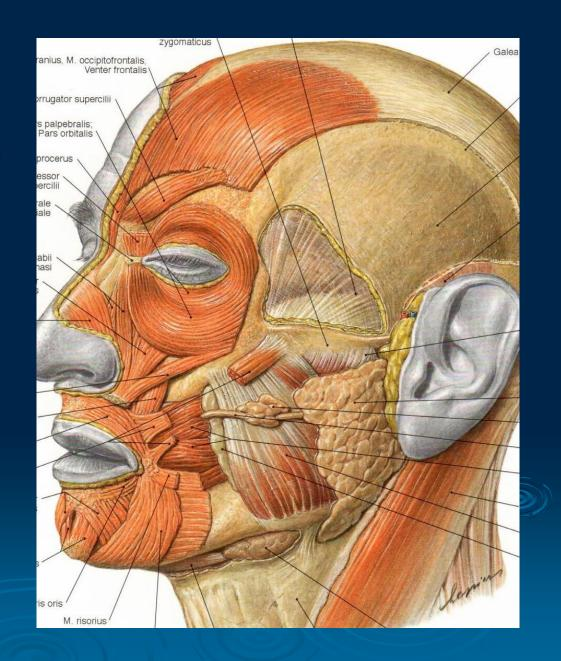

Functional organization of the human masseter muscle. J.F. Gaudy et al. (2000) Surg Radiol Anat 22:181-190.

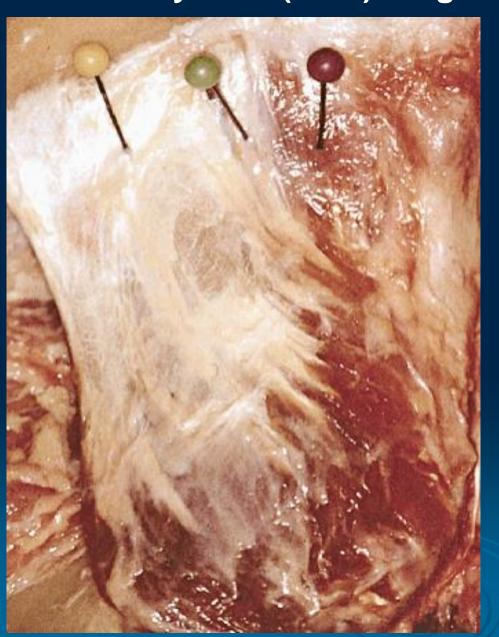

Pars superficialis

lamina spf. lamina prof.

Pars intermedia

Pars profunda

pars ventralis pars dorsalis:



I. spt.
I. intermedia

I. prof.

### Pars spf.

#### Origo

the lower edge of the os zygomaticum up to the zygomaticotempor suture

#### Insertio

outer surface of the ramus mandibulae lower ½ up to tuberositas masseterica

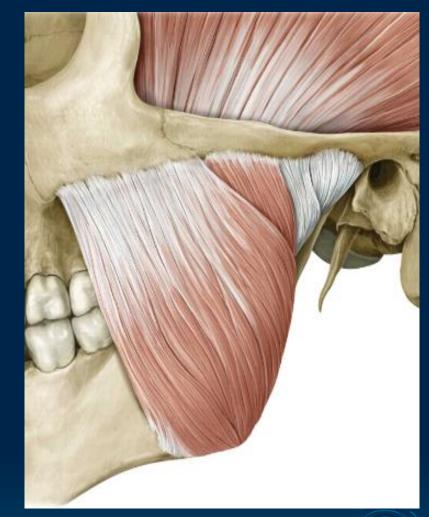

### Pars media

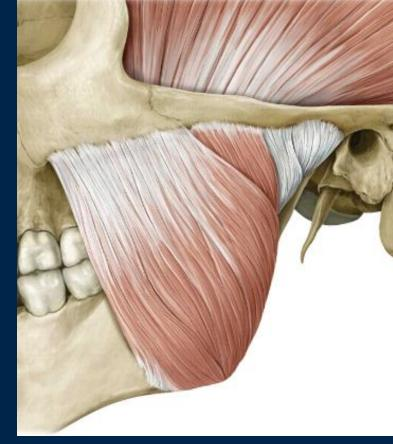

#### Origo

lower edge of anterior 2/3 arcus zygomaticus

**Insertio** middle 1/3 of ramus mandibulae

Pars prof.

#### Origo

inner side of arcus zygomat. deep lamina of temporal fascia

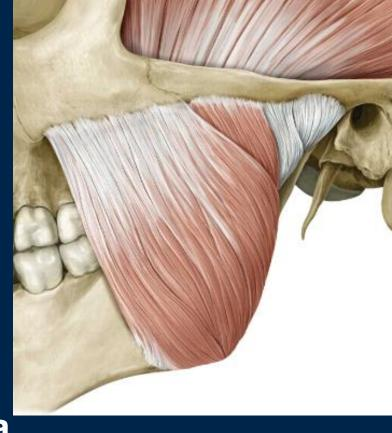

#### Insertio

outer side of ramus mandibulae (upper ½) visible as so-called fovea m. zygomaticomandibularis

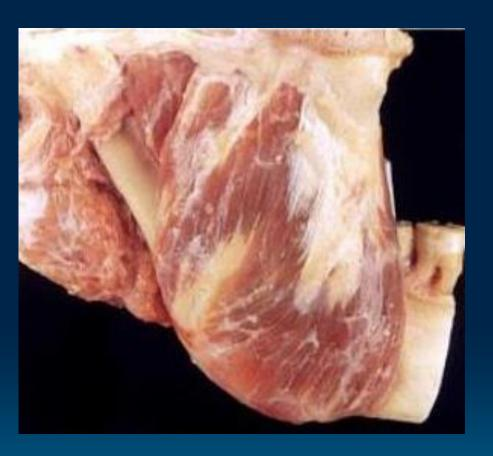

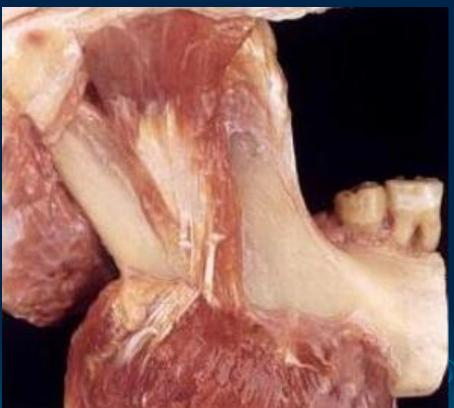

Functional organization of the human masseter muscle www.springerlink.com/index/U007G453650W2163.pdf

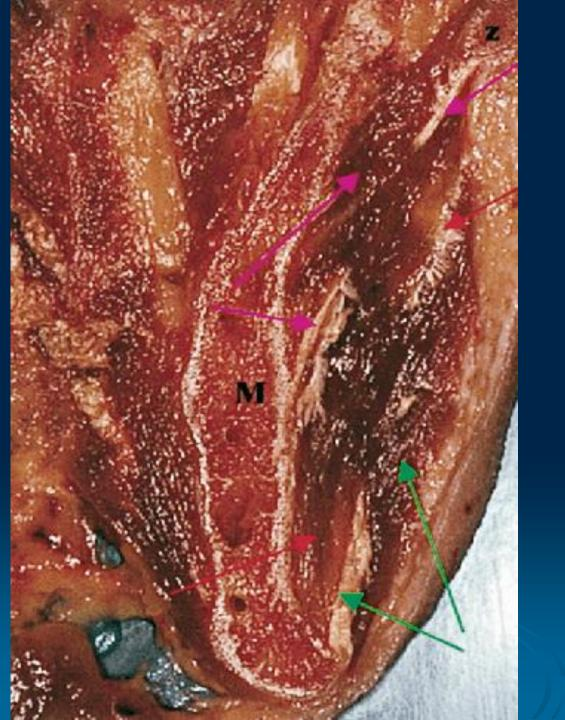

### Frontal section

p. superficialis

p. intermedia

p. profunda





## **Function**

Pars media et profunda works together as one unit Bilateral contraction:

The superficial part:

Elevation – closes the mouth propulsion

The deep portion: elevation

<u>Unilateral contraction:</u> ipsilateral lateropulsion

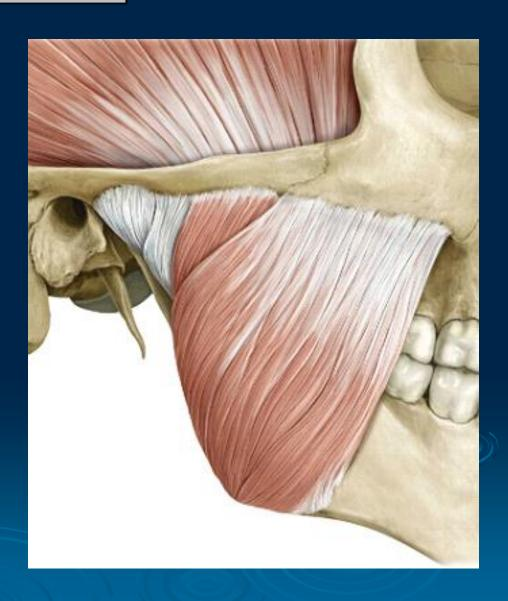

## The Architecture

- The typical pinnate structure
- Zones of muscular and aponeurotic attachments
- The structure allows spreading the infection (submasseteric abscess)

## The Masseteric Fascia

- Firmly connected with the muscle
- From arcus zygomaticus to basis mandibulae
- Dorsally merge with fascia parotis (fascia parotideomasseterica)
- Caudally connected with basis mandibulae -> fascia colli spf.
- Ventrally attached to the ramus mandibulae

## **Palpation**

Palpation of the masseter muscle by having patient clench the teeth

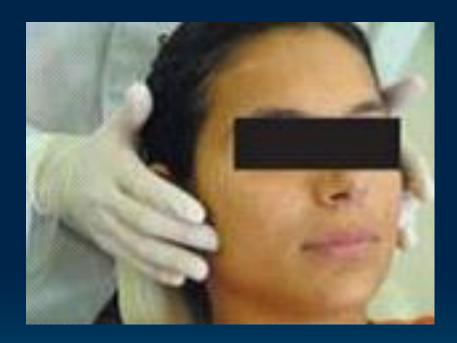

**The Superficial Portion** 

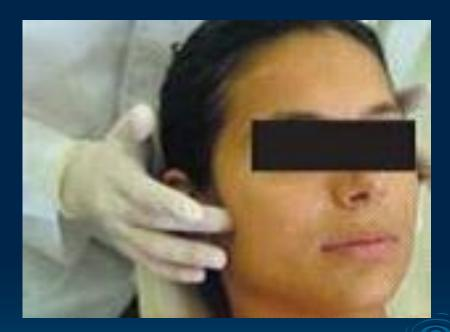

**The Deep Portion** 

# Temporalis muscle

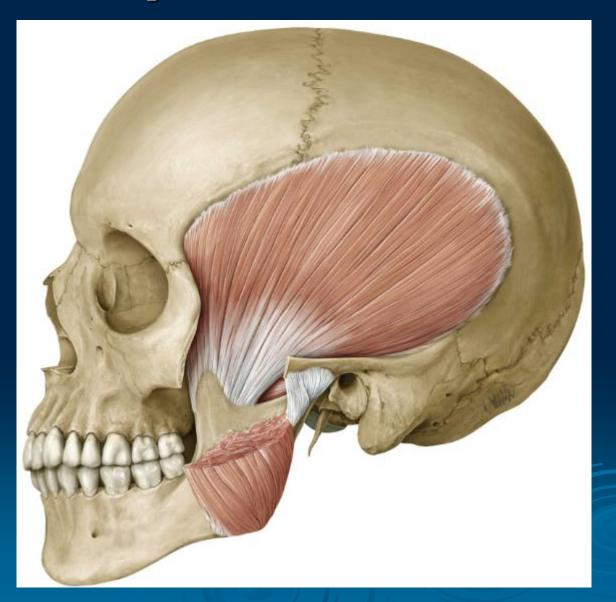

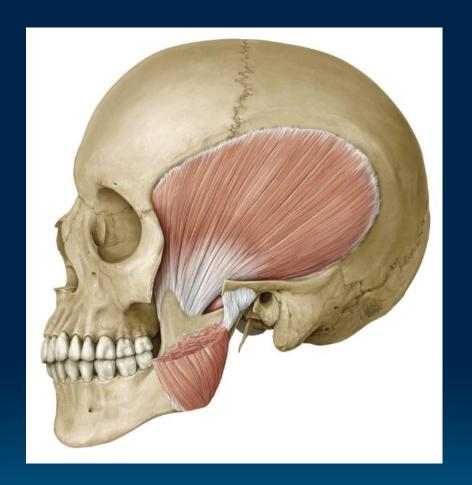

- Lies in fossa temporalis
- Flat muscle
- Fan shape, pinnate
- Covered by fascia temporalis



- Blood supply.: a. tempor. media (a.tempor.superfic.)
  a. tempor. prof. (a.maxillaris)
- inervation: nn. tempor. prof. (V3)

In the long axis of the muscle, a caudally strengthening central tendon (double pinched muscle) is formed.

Therefore, some authors divide muscle into:

- part ventrally from the tendon pars anterior
- part dorsally from the tendon pars posterior

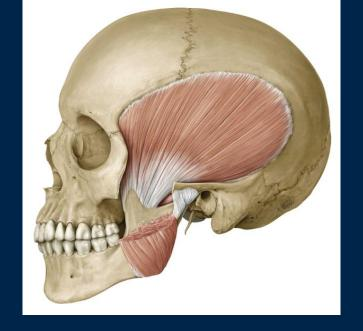

**POSTERIOR PART: squama ossis temporalis** 

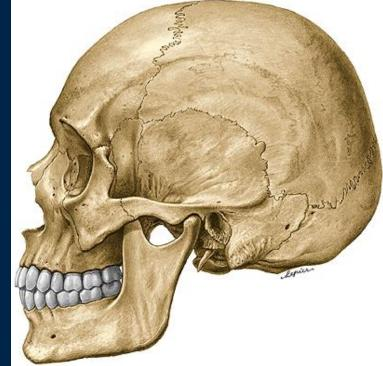

### Origo

- fossa temporalis – planum temporale
ANTERIOR PART: linea temporalis inf. ossis pariet.,
facies temporalis alae majoris ossis sphen.,
adjacent part of os frontale and os parietale
+ inner surface of the deep lamina of the fascia
temporalis

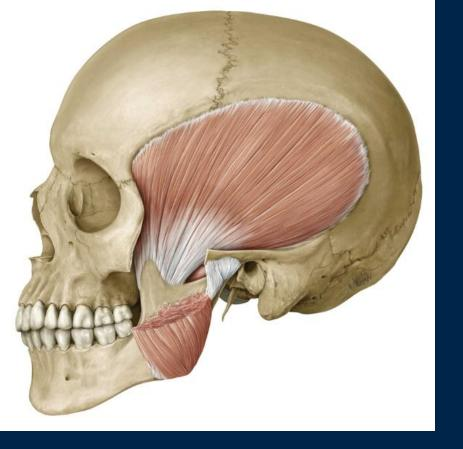

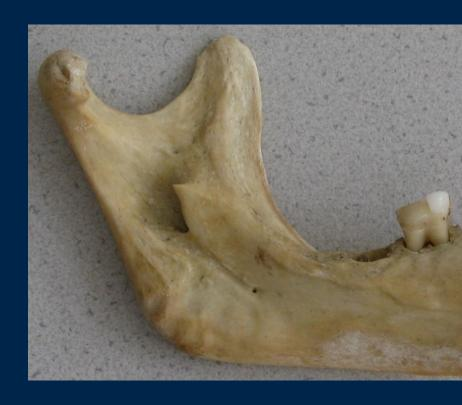

**Insertio** - muscle fibers converge caudally into a strong tendon

- tendon on the processus coronoideus
- further converges along the line obliqua and crista temporalis (up to the trig. retromolare)
- also attached to the lig. pterygomandibulare

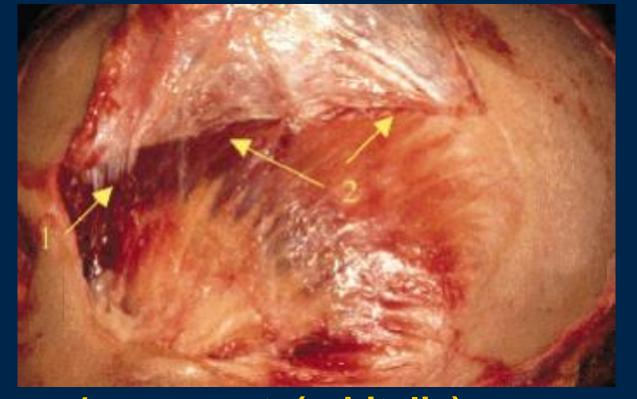

1 - pars ant. (orbitalis)
1/3, width approx. 3 cm, dark color, adheres to fascia temporalis
2 - pars post. (temp.)
2/3, light color, connection with fascia looser

#### **Detailed description**

The temporalis muscle consists of three parts:

superficialzygomaticdeep portion

The human temporalis muscle: Superficial, deep, and zygomatic ... onlinelibrary.wiley.com > ... > Journal Home > Vol 22 Issue 6

#### The Superficial Portion

Origo: temporal aponeurosis, temporal line Insertion: the coronoid process of the mandible

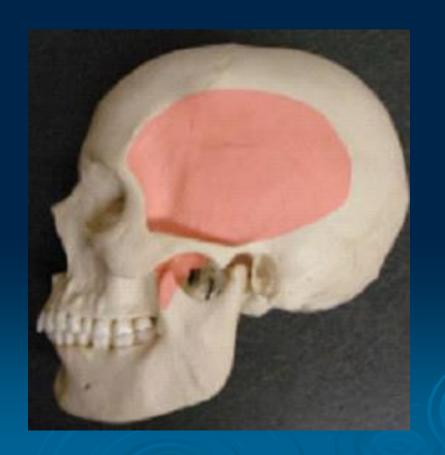



### The Zygomatic Portion

Origo: superior and medial zygoma and zygomatic arch

**Insertion:** coronoid process

Fuse with tendon of the superficial part of the temporalis muscle and with the deep masseter portion.

Rostrally interdigitated with the portion of the deep temporalis part

#### The Deep Portion

Origo: bony surface of the frontal, sphenoid, parietal and temporal bones

Insertion: coronoid process and the ramus of the mandible, just caudal to the last molar (retromolar triangle)

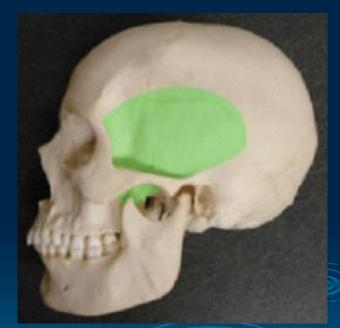

Fibers from deep part interdigitated with the buccinator and the superior pharyngeal constrictor

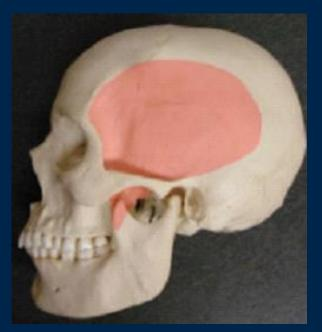

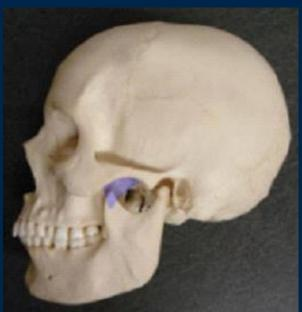

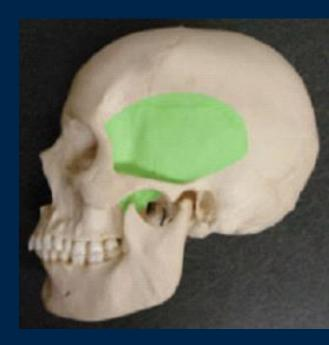

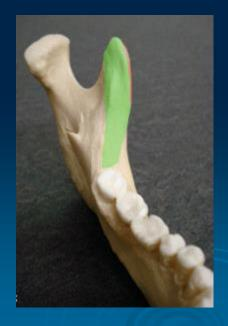

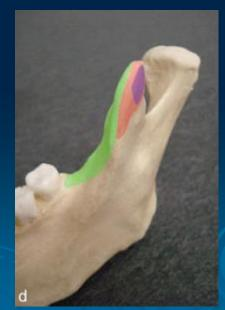



#### **Function**

#### **Contraction bilateral:**

- ant. and middle fibers = elevation, propulsion
- Posterior fibers = retropulsion

**Contraction unilateral:** 

kontralateral lateropulsion

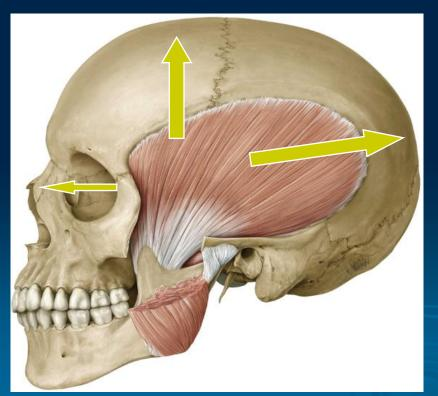

Maintains the middle position of TMJ



## The Temporal Fascia

Covers the temporal muscle Origo: superior temporal line Insertion: zygomatic arch

Has two layers:

1. superficial

inserted into the lateral border of the arch

<u> 2. deep</u>

inserted into the medial border of the arch

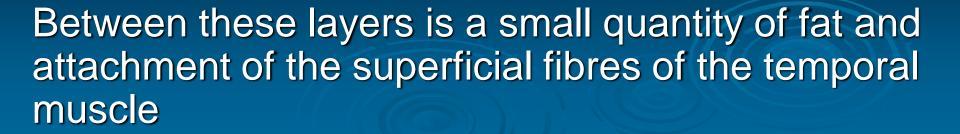

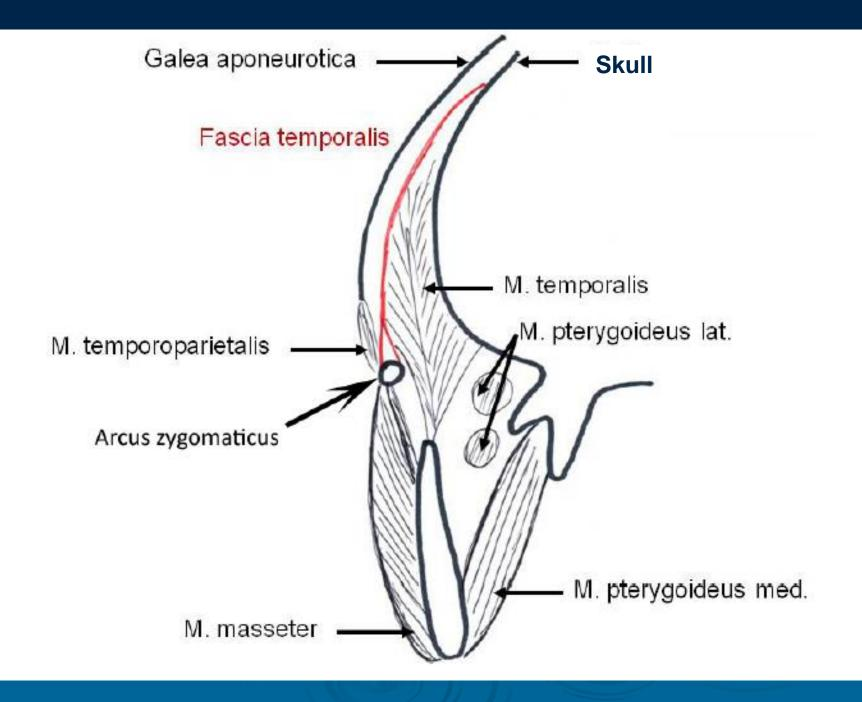

## **Palpation**

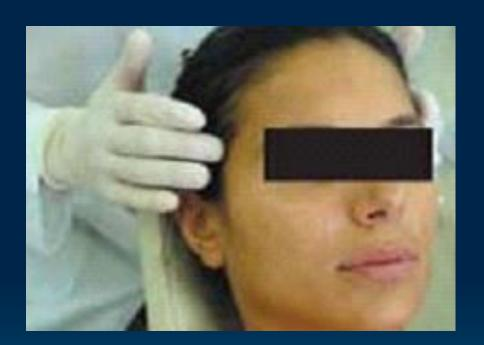

**The Anterior Part** 

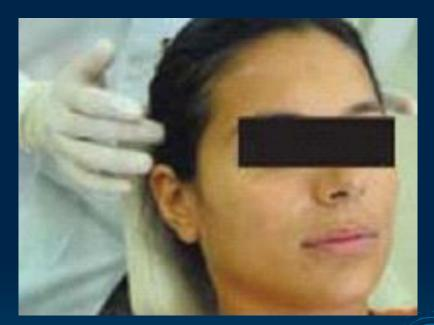

**The Posterior Part** 

# Pterygoid muscles

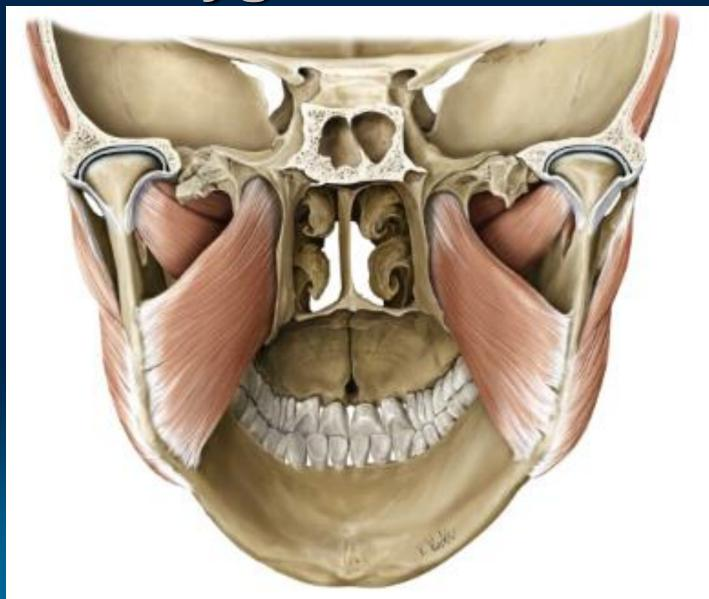



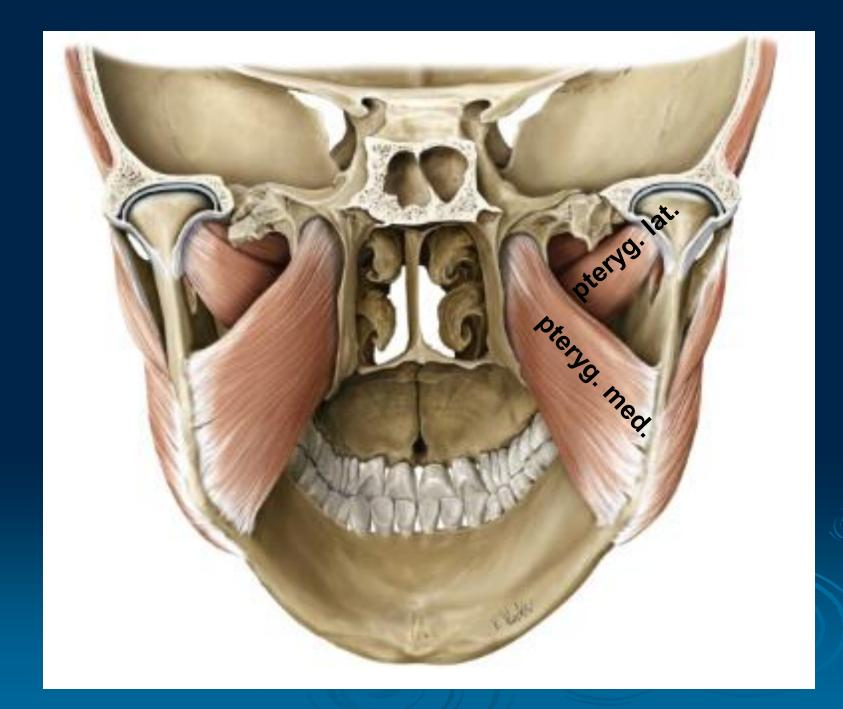



# Medial (Internal) Pterygoid Muscle

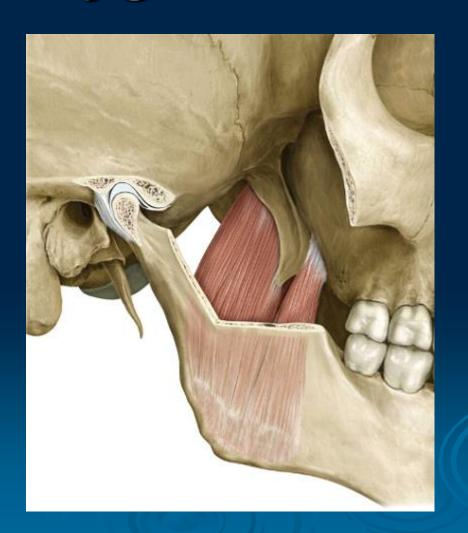

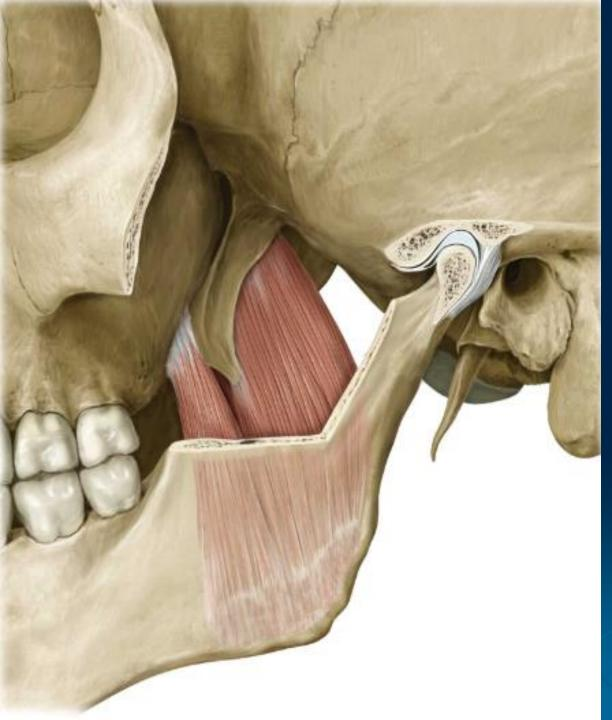

# M. pterygoideus med.

- Internal wing muscle
- Strong flattened muscle
- In the infratemporal fossa
- It is similar to the masseter on the inside of the ramus mandibulae
- Part of the muscle loop around the mandible

### Caput lat.

smaller

Origo: tuber maxillae

### Caput med.

bigger

Origo: fossa pterygoidea, from the med. surface of lamina later. proc. pteryg., proc. pyramidalis ossis palatini

Course of fibers: caudally, dorsally, later.

Insertio: tuberositas pterygoidea med. side angulus mandib., part of ramus mandib. above tuberosity

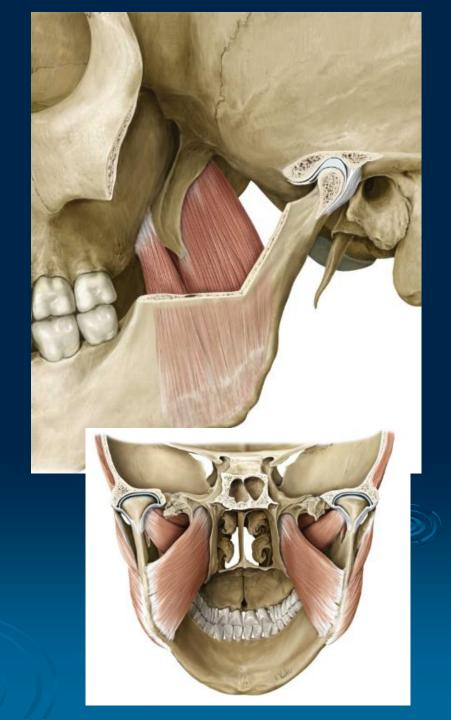

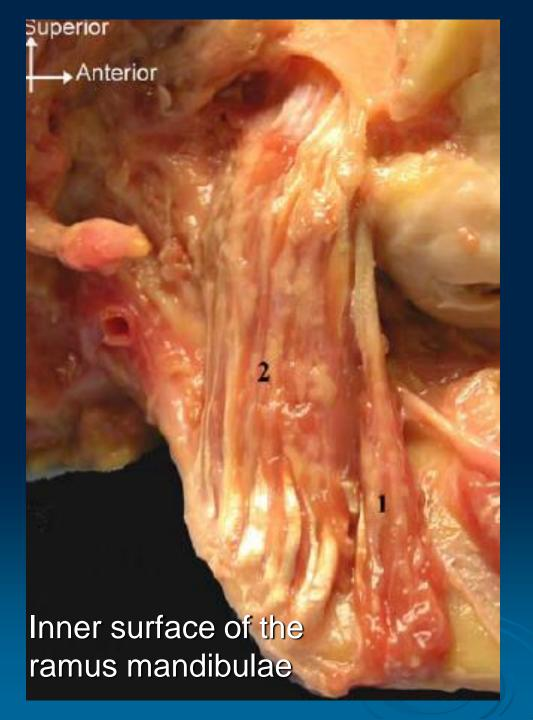

- 1 lateral part
- 2 medial part





#### **Function**

Bilateral contraction: elevation propulsion

Unilateral contraction contralateral lateropulsion

The beginning of the muscle is closer to the midline than the attachment, so in a one-sided contraction it pulls the mandible to the opposite side; plays a major role in frictional chewing movements

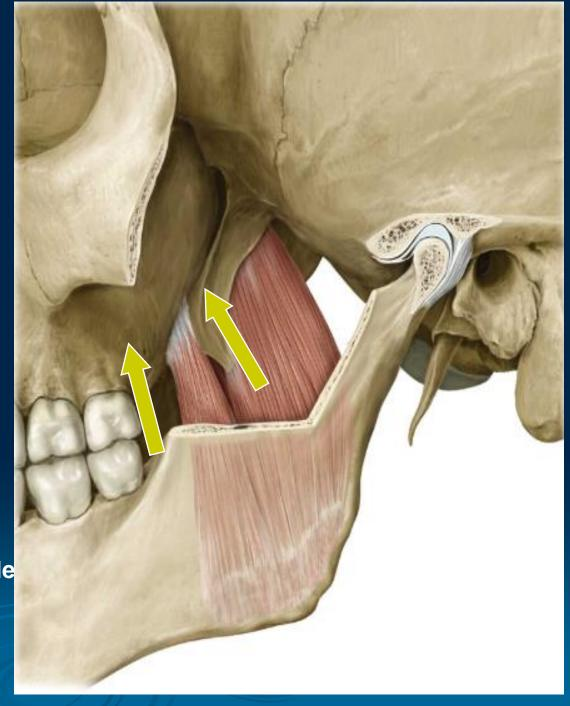

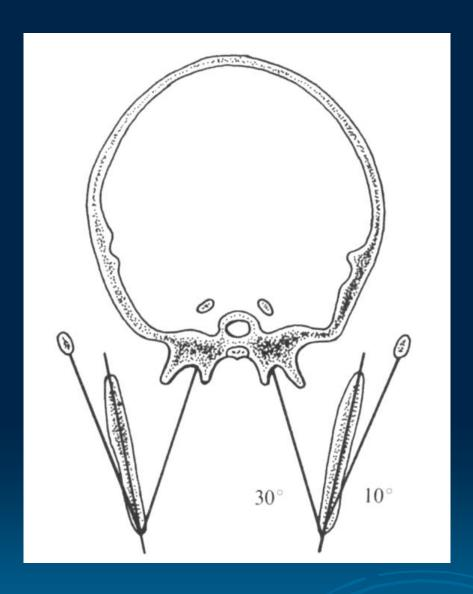

Some muscle fibres in area of angulus mandibulae could be connected with m. masseter – then create a loop around angulus mandibulae



# The Architecture

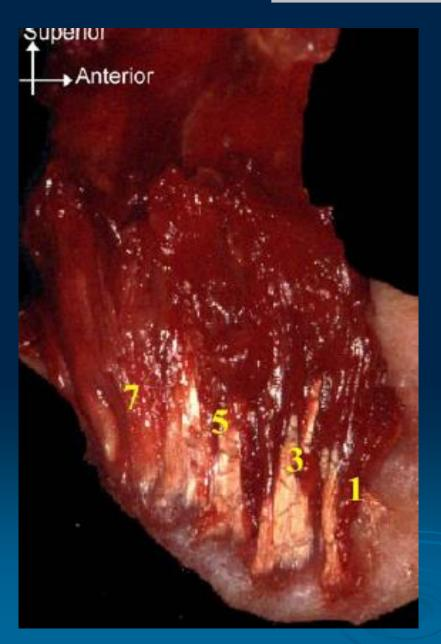

7 musculo-aponeurotic layers are making up a penniform structure



#### **Palpation**

**Difficult** 

It is performed simultaneously intra and extraorally:

Intraorally: at the site of application of seductive anesthesia and laterally

Extraorally: med. From lower edge of ramus mandibulae



# Lateral (External) Pterygoid Muscle

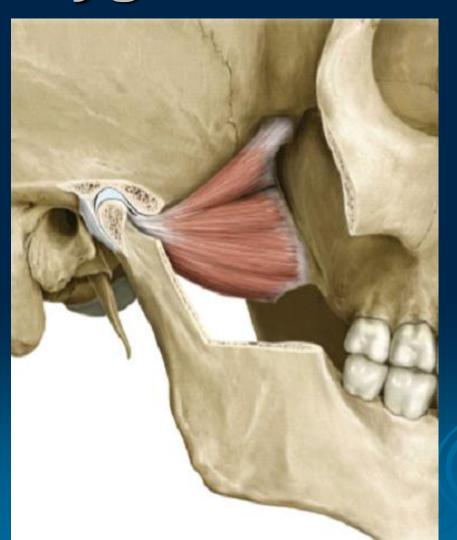

- Short, thick muscle, conical in form
- Located in upper part of infratemporal fossa, deep to the temporalis muscle
- Innervation: n. pteryg. lat. (V3)
- Two separate heads of origin, they fuse posteriorly

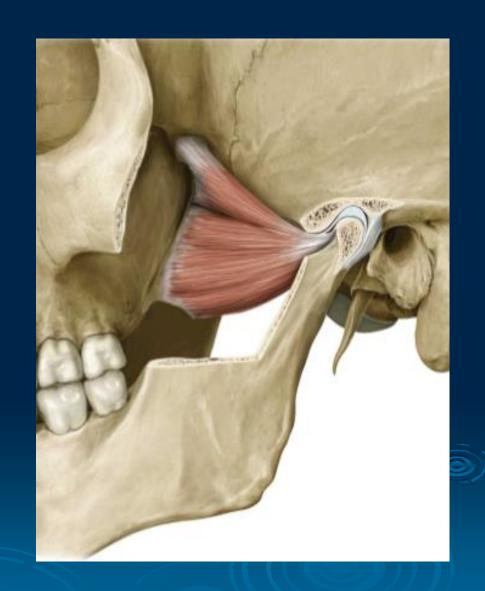

#### Origo:

caput sup.

crista infratempor. alae maj. ossis sphenoidalis

caput inf.
lower ¾ of lat. surface
lamina lat. pr.
pterygoidei

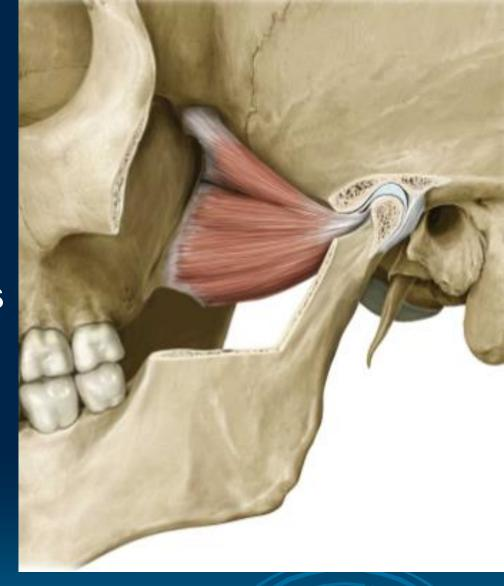

# Fibres pass horizontally backward and laterally

#### Insertion:

- fovea pterygoidea
   (depression in front of the neck of the condyle)
- joint capsule and articular disc of the TMJ (front margin)

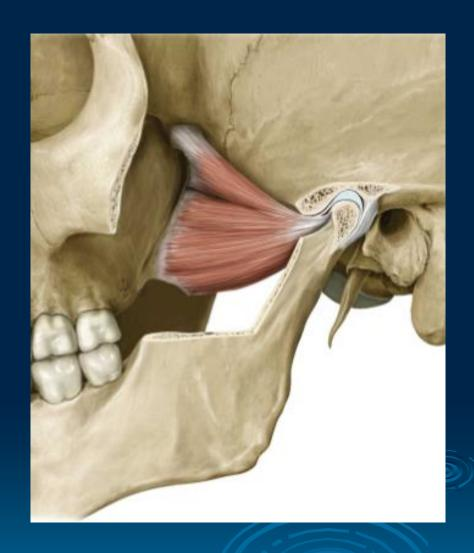

### **Function**

Bilateral contraction:

protraction, brings the lower jaw forward

Depression, opening of the jaw

 tightens the disc and the front part of the joint capsule prevents it from closing

Unilateral contraction: lateropulsion, it pulls the jaw to the contralateral side

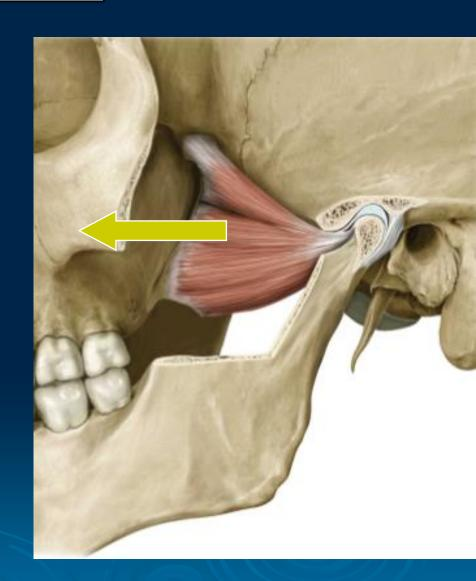

## **Palpation**

#### This muscle is inaccessible to intraoral palpation

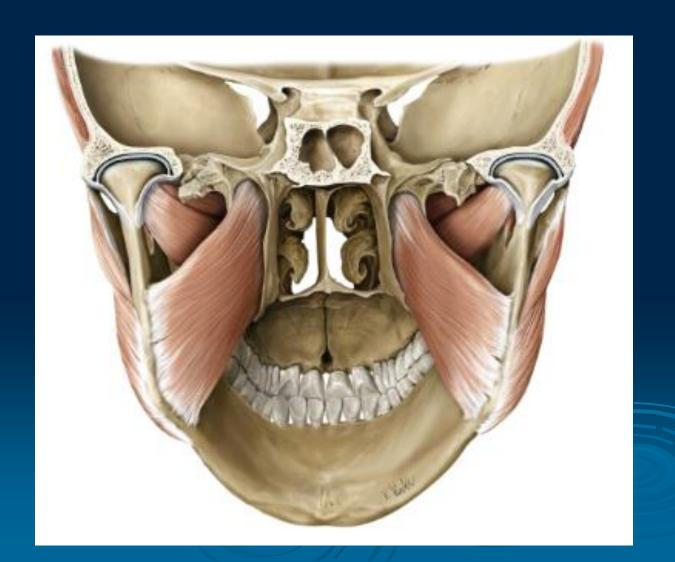



# The Interpterygoid Fascia

Between the medial and lateral pterygoid muscles

Origo: the base of the skull

Insertion: inner surface of the mandible

The border is reinforced by sphenomandibular ligament

Contain nerves and vessels

Allow spread of infection

From the functional viewpoint, some of suprahyoid muscles pull the mandible caudally and cause the mandibular depression (mouth opening) – m.mylohyoideus, venter ant. m. digastrici – and form the masticatory muscles. They both start on corpus mandibulae and are innervated by n.mylohyoideus (V3)