Mimsa Dissection 2 Session Konstantinos Choulakis





Thorax

Borders:

- Superiorly: jugular fossa clavicles acromion 7th cervical vertebra
- Inferiorly: xiphoid process ribs spinous process of 12th thoracic vertebra

Superior thoracic aperture: 1st thoracic vertebra – first ribs – superior margin of sternum

Inferior thoracic aperture: 12th thoracic vertebra – last ribs – distal

costal arches

Regions:

- 1. Deltoid
- 2. Inflaclavicular (=clavipectoral= deltopectoral)
- 3. Pectoral
- 4. Presternal
- 5. Axillary
- 6. Mammary
- 7. Inframammary

THORACIC ANATOMY

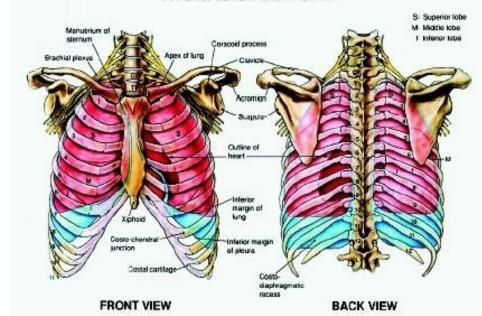

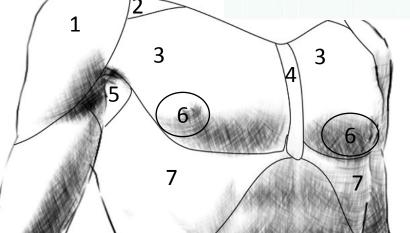

Muscles:

M. Pectoralis Major	M. Pectoralis Minor	M. Subclavius	M. Transversus Thoracis	M. Serratus anterior
O:				
1:				
Inn:				
F:				

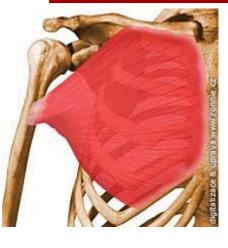

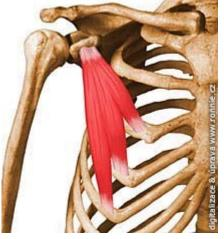

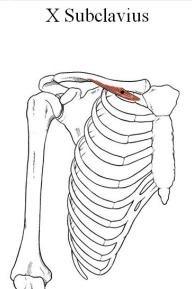

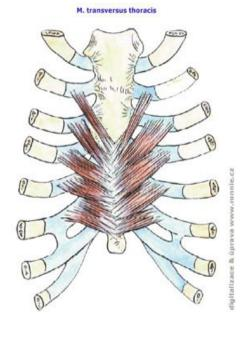

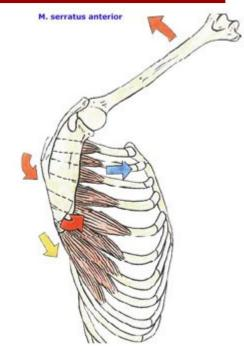

lizace & úprava www.

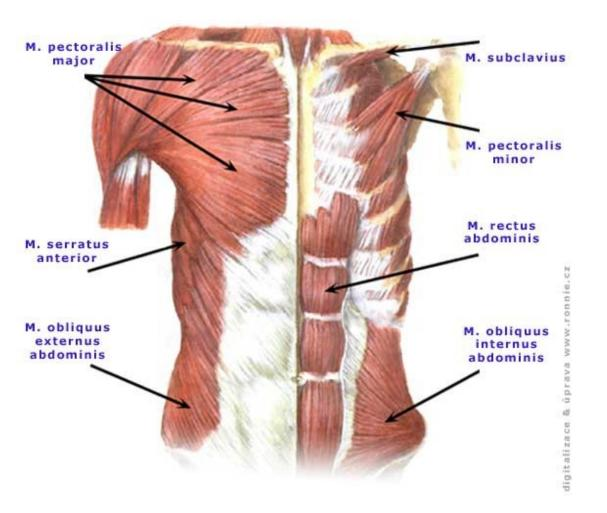

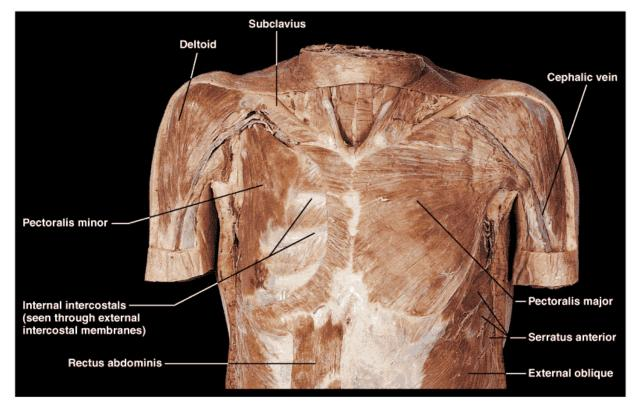

Copyright © 2004 Pearson Education, Inc., publishing as Benjamin Cummings.

M. Externus Intercostalis	M. Internus Intercostalis	M. Innermost Intercostal	

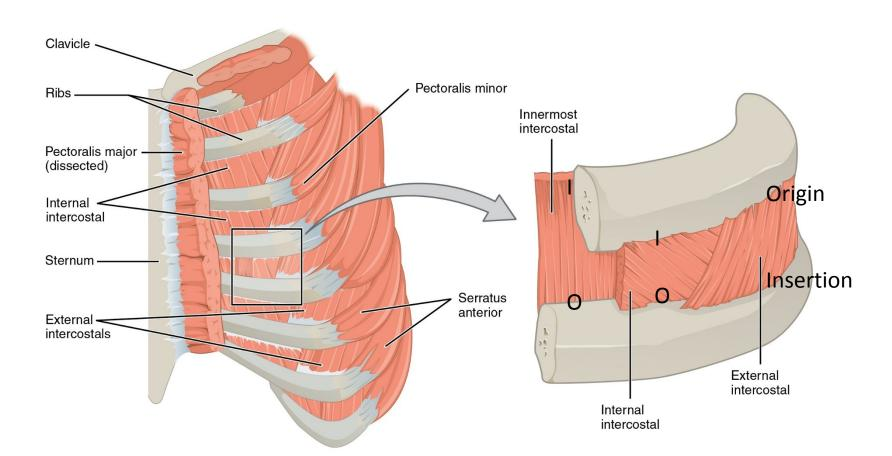

Fasciae

- <u>Superficial thoracic fascia</u>: Underneath the skin.
- <u>Pectoral fascia</u>: The pectoral fascia is a thin lamina, covering the surface of the pectoralis major, and sending numerous prolongations between its fasciculi: it is attached, in the middle line, to the front of the sternum; above, to the clavicle; laterally and below it is continuous with the fascia of the shoulder, axilla
- <u>Clavipectoral fascia</u>: It occupies the **interval between the pectoralis minor and Subclavius**, and protects the axillary vessels and nerves. Traced upward, it splits to enclose the Subclavius, and its two layers are attached to the clavicle, one in front of and the other behind the muscle; the latter layer fuses with the deep cervical fascia and with the sheath of the axillary vessels. Medially, it blends with the fascia covering the first two intercostal spaces, and is attached also to the first rib medial to the origin of the Subclavius.

 Laterally, it is very thick and dense, and is attached to the coracoid process. The portion extending from the first rib to the coracoid

process is called the costocoracoid ligament.

• <u>Endothoracic fascia</u>: Endothoracic fascia is the layer of loose connective tissue deep to the intercostal spaces and ribs, separating these structures from the underlying pleura

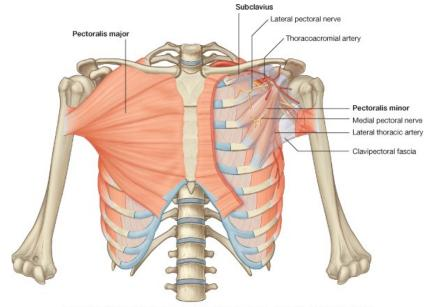

© Elsevier. Drake et al: Gray's Anatomy for Students - www.studentconsult.com

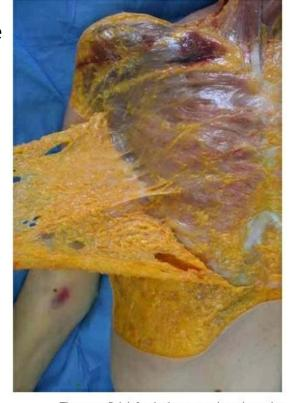

The superficial fascia is removed to show the pectoral fascia adhering to the pectoralis major muscle.

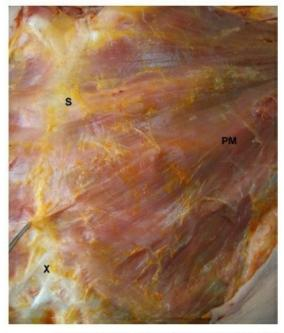

The superficial layer of the pectoral fascia passes over the stemum (S) and continues with the superficial layer of the controlateral pectoral fascia (PM), whereas the deep layer continues with the sternal periosteum. (X) Xyphoid process.

Arteries

Aorta

- Brachiocephalic Artery
- Right Common Carotid. Right Subclavian.
- Left subclavian artery
- Left common carotid artery

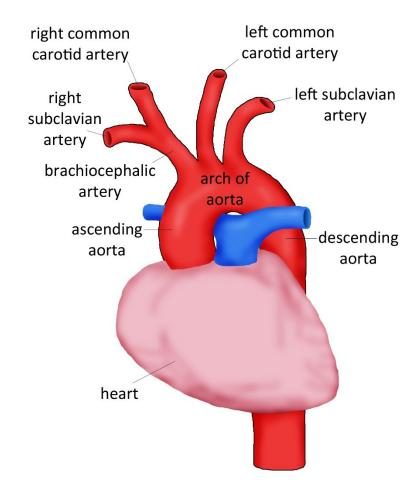

SUBCLAVIAN ARTERY. Mnemonic for branches VITamin C

It passes ventrocaudally from brachial plexus. Enters the fissure between anterior and middle scalene muscles. It lies on groove for subclavian artery of first rib passes bellow clavicle and enter axillary fossa where changes name to Axillary a..

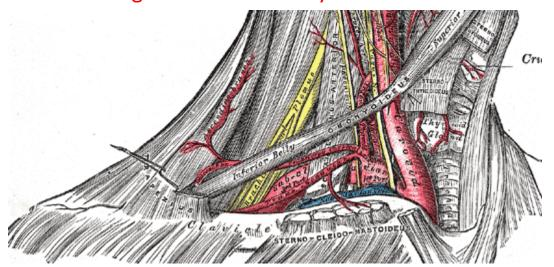

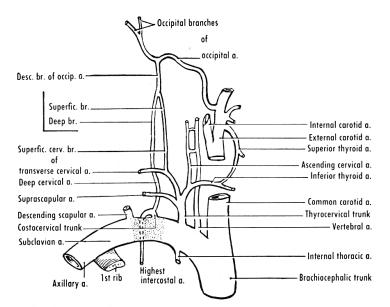

Branches

- 1. Vertebral A. It has intracranial and extracranial branches
- 2. Internal Thoracic A.. Enters the thoracic cavity through sup. thoracic aperture. It descends on the internal side of thoracic cage, 1 cm away from the margin of sternum till the level of 6th intercostal fissure where it gives the terminal brachhes: musculophrenic a., superior epigastric a.. Branches: a)mediastinal b)pericardiophrenic c)perforating d) anterior intercostal e)musculophrenic f)superior epigastric
- 3. <u>Thyrocervical trunk</u>. Arises from subclavian artery by the the medial margin of anterior scalene muscle. Branches: a)inferior thyroid b)ascending cervical c)superficial cervical d)suprascapular
- 4. <u>Costocervical trunk</u>. Rises from <u>posterior side of subclavian</u> artery and after a short run towards 1st rib's neck it divides to a)deep cervical b)supreme intercostal
- (Transverse cervical)

Branches:

- Vertebral A.
- Internal thoracic A.
- a)Pericardial. Supply pericardial sac
- b) Pericardiophrenic. Supply pericardium and diaphragm, it is accompanied by phrenic nerve
- c)Perforating. Passing through thoracic wall and supply anterior thorax
- d)Anterior intercostal enter to the 6 upper intercostal spaces and anastomose with the posterior intercostal arteries (<thoracic aorta)
- e)Musculophrenic a. . Descend from the 7th rib along the insertion of diaphragm and gives off intercostal arteries for the 5 caudal intercostal spacies
- f)Superior epigastric a. Passes through sternocostal fissure of diaphragm and it descends caudall on posterior side of rectus abdominis.

Thyrocervical trunk

- a)Inferior thyroid a. passes up at the level C6 it turns medially crosses the big cervical vessels and nerves and enters thyroid gland. It anastomoses with thyroid superior (< external carotid). It gives off branches: inf laryngeal, tracheal, oesophageal, and pharyngeal.
- b)Ascending cervical a. Ascends to anterior surface of scalenus anterior. It gives off muscular branches for the surrounding muscles and spinal branches for supply of spinal cord (these branches pass through intervertebral foraminae)
- c)Superficial cervical a (transverse cervical). Passes over ant. Scalene muscle and supplies trapezius. **Can also** arise form transverse cervical
- d)Suprascapular a. Passes above transverse scapular ligament and enters to supraspinous fossa then passes below the acromion and enters infraspinous fossa and supplies the posterior muscles of scapula. It anastomoses with circumflex scapular a. (<subscapular a. < Axillary a.)
- Costocervical trunk
- a)Deep cervical. Ascends between transverse process of C7 and Th1. Supplies surrounding muscles and vertebral collumn
- b)Supreme intercostal. It gives off branches posterior intercostal for the upper two intercostal spaces
- (Transverse cervical) It is often a branch of thyrocervical trunk. It branches of subclavian artery after scalene muscles. It gives off ascending branch for levator scapulae and descending branch for rhomboid and trapezius muscle.

Subclavian Artery Right Anterior Dissection

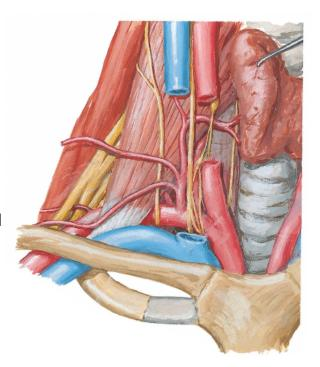



(1) Middle scalene muscle, (2) anterior scalene muscle, (3) dorsal scapular nerve, (4) transverse cervical artery, (5) phrenic nerve, (6) brachial plexus, (7) descending scapular artery, (8) suprascapular artery, (9) thyrocervical artery, (10) lung, (11) inferior cervical sympathetic ganglion, (12) longus colli muscle, (13) vertebral artery, (14) vagus, (15) inferior thyroid artery, (16) middle cervical sympathetic ganglion, (17) recurrent laryngeal nerve

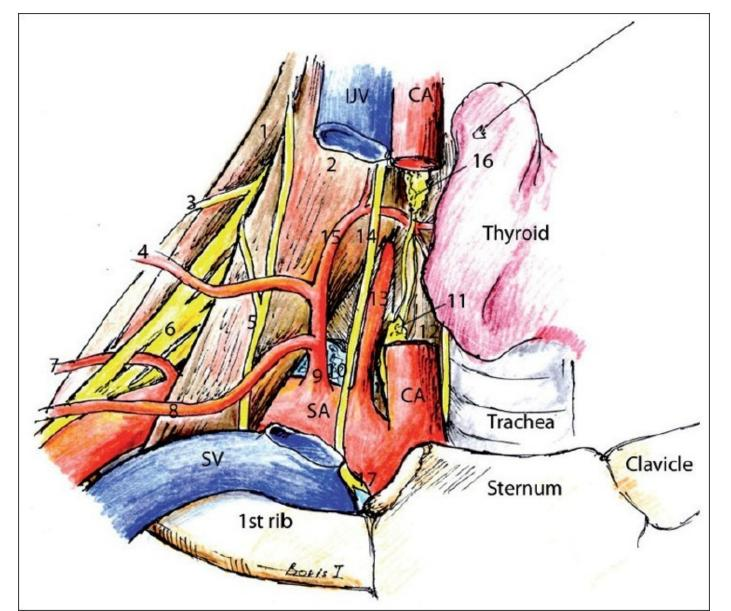



Internal thoracic

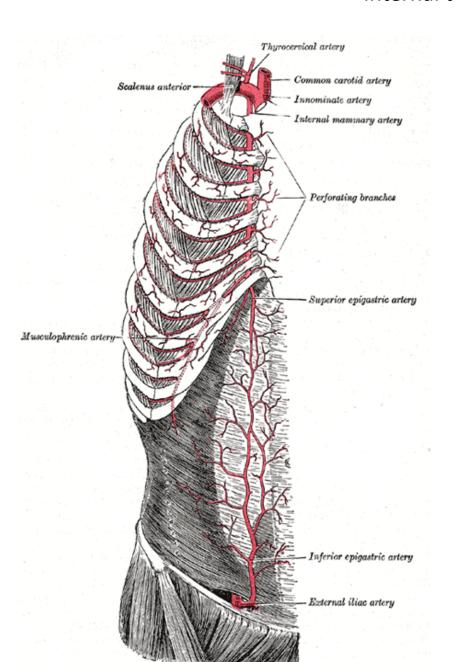

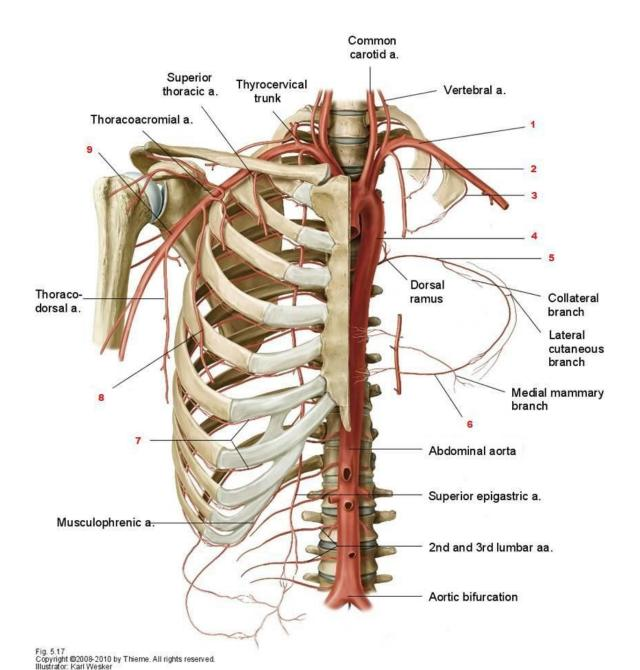



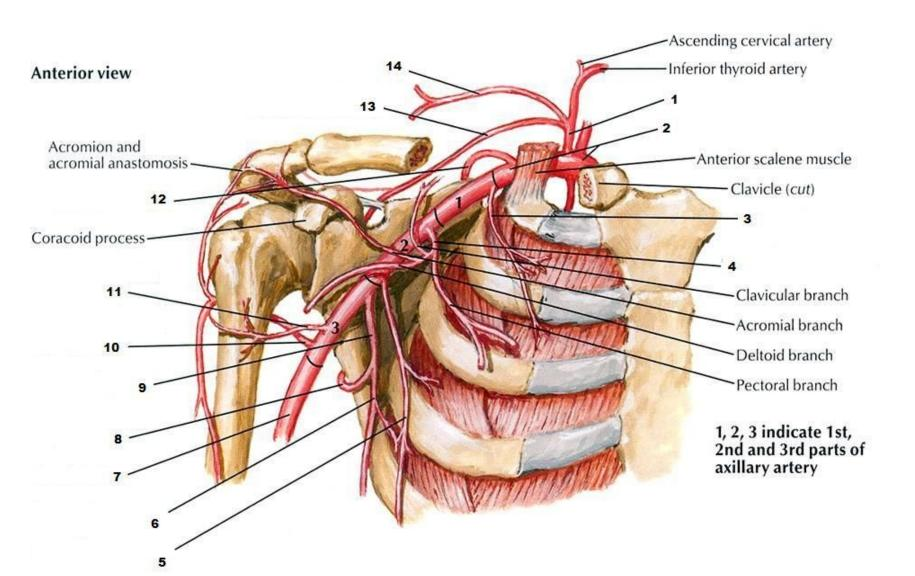

- 1. thyrocervical trunk
- 2. subclavian artery
- 3. superior thoracic artery
- 4. thoracoacromial artery
- 5. lateral thoracic artery
- 6. thoracodorsal artery
- 7. brachial artery
- 8. circumflex scapular artery
- 9. subscapular artery
- 10. posterior circumflex humeral artery
- 11. anterior circumflex humeral artery
- 12. dorsal scapular artery
- 13. suprascapular artery
- 14. transverse cervical artery

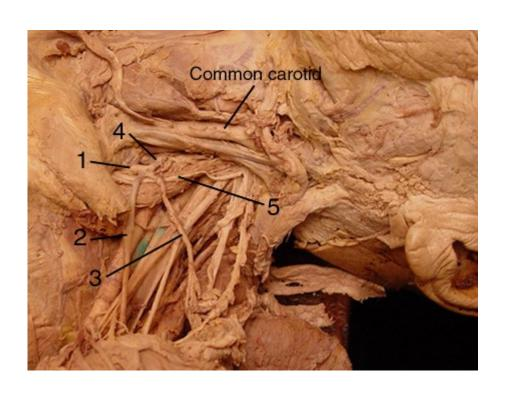

1 = thyrocervical trunk; 2 = suprascapular artery; 3 = transverse cervical artery(superficial cervical); 4 = inferior thyroid artery; 5 = phrenic nerve on the anterior scalene muscle.

Axillary artery is a direct continuation of subclavian artery into the axilla. The border between both arteries is located by the inferior margin of first rib. It descends through the armpit caudally and at the level of surgical neck of Humerus it passes to brachial artery. It gives off several branches:

- Branches to subscapular muscle
- Supreme thoracic a. supplies the pectoral and intercostal muscles
- Thoracoacromial a. enters the <u>Clavipectoral triangle</u> and gives several branches as <u>acromial</u>, <u>deltoidal for</u> <u>the muscle and pectoral</u> for the homonymic muscles.
- Lateral thoracic supplies <u>serratus anerior</u> and gives off <u>lateral mammary branches</u> for the mammary gland (women)
- Subscapular a. gives early two branches
- a) <u>Circumflex scapulae</u> a. which passes from foramen <u>omotricipitale</u> into infraspinous fossa and supply the muscles on posterior side of scapula, it anastomoses with <u>suprascapular a</u>. (< thyrocervical a. < subclavian a.)
- b) Thoracodorsal a. supply m. latissimus dorsi
- Anterior circumflex humeri supply <u>deltoid muscle</u> and nourishes glenohumeral joint
- Posterior circumflex humeri is bigger than the anterior. It passes from <u>humetricipitale triangle and</u> supply deltoid and nourishes glenohumeral joint

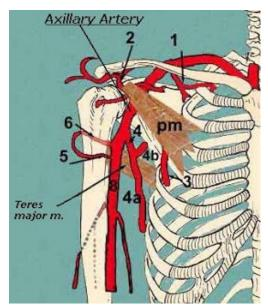

1) superior thoracic artery; 2) thoracoacromi al; 3) lateral thoracic; 4) subscapular; 5) anterior humeral circumflex; and 6) posterior humeral circumflex artery.

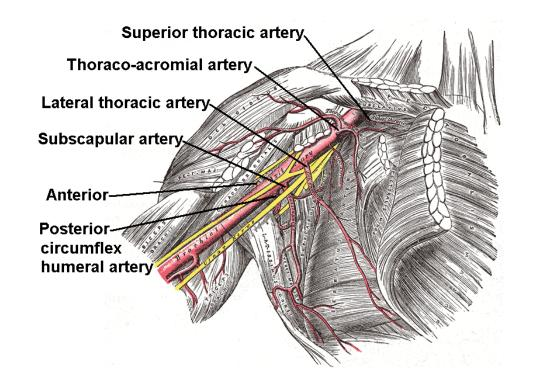

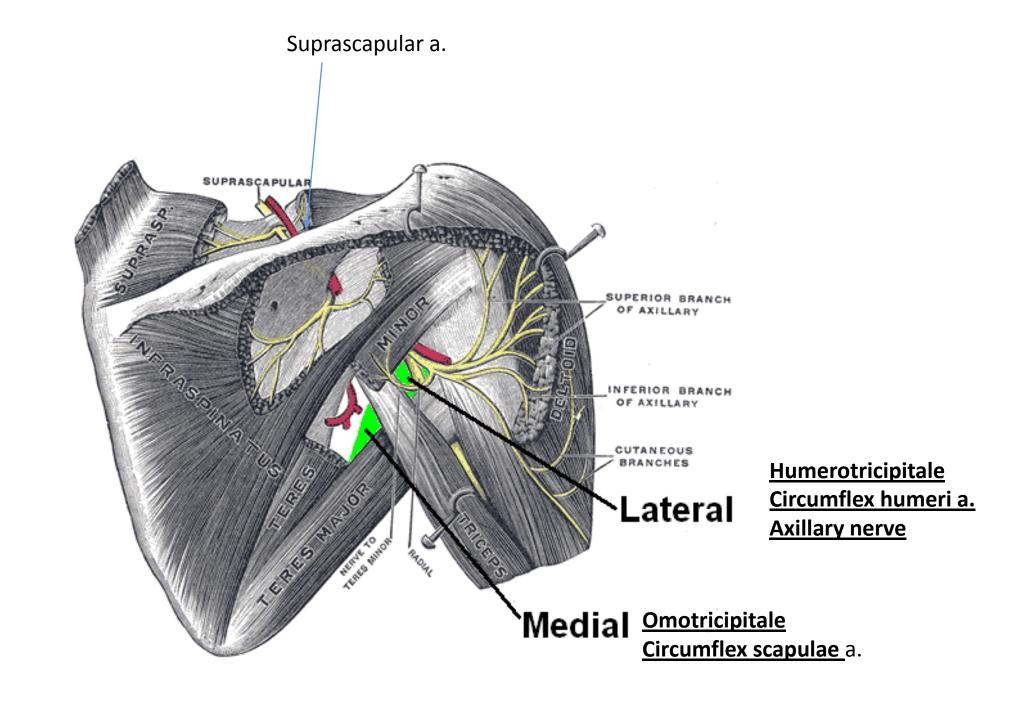



Thoracic Aorta

It begins at the **lower border of the fourth thoracic vertebra** where it is continuous with the aortic arch, and ends in front of the lower border of the **twelfth thoracic vertebra**, at the aortic hiatus in the diaphragm where it becomes the abdominal aorta.

At its commencement, it is situated on the <u>left of the vertebral</u> <u>column</u>; it approaches <u>the median line</u> as it descends; and, at its termination, lies directly in front of the column.

It is in relation, anteriorly, from above downward, with the root of the left lung, the pericardium, the esophagus, and the diaphragm; posteriorly, with the vertebral column and the azygos vein; on the right side, with the hemiazygos veins and thoracic duct; on the left side, with the left pleura and lung.

The esophagus, with its accompanying plexus of nerves, lies on the right side of the aorta above; but at the lower part of the thorax it is placed in front of the aorta, and, close to the diaphragm, is situated on its left side.

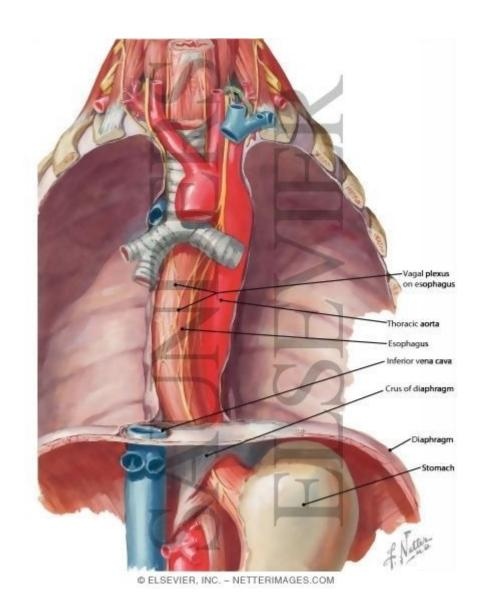

Descending Aorta

The parietal branches

- <u>Posterior intercostal arteries</u> enter the 3rd till 11th intercostal space pass within costal groove of superior rib. They anastomose with anterior intercostal arteries.
- Subcostal artery passes below 12th rib
- posterior intercostal arteries gives off branches:
- a) Dorsal: muscular (back muscles), spinal and cutaneous branches
- b) Muscular: for thoracic muscles
- c) Collateral: runs on superior margin of caudal rib
- d) Lateral cutaneous: supply lateral thoracic wall and mammary gland (in women-lateral mammary a.)

• Superior phrenic: supplies the cranial part of diaphragm

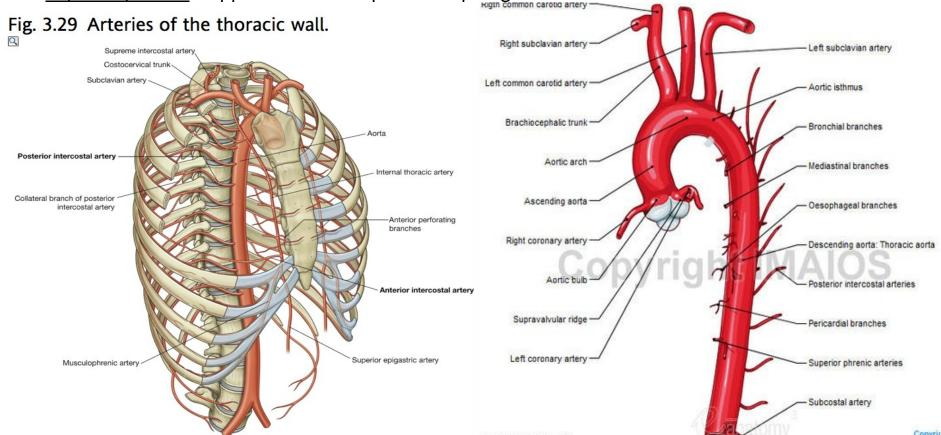

The visceral branches

- Bronchial arteries
- Oesophagial arteries
- Pericardial- Mediastinal arteries

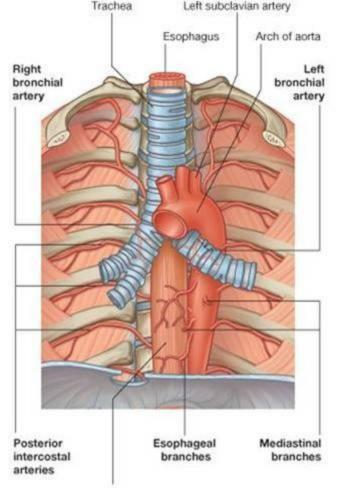

Anterior Intercostal Arteries originate from

- Internal thoracic for upper 6 intercostal spaces
- Musculophrenic (terminal branch of internal thoracic) for caudal 5 intercostal spaces

Posterior Intercostal Arteries originate from

- The 1st and 2nd posterior intercostal arteries arise from the supreme intercostal artery, a branch of the costocervical trunk of the subclavian artery.
- The lower nine arteries are the aortic intercostals, so called because they arise from the back of the thoracic aorta.

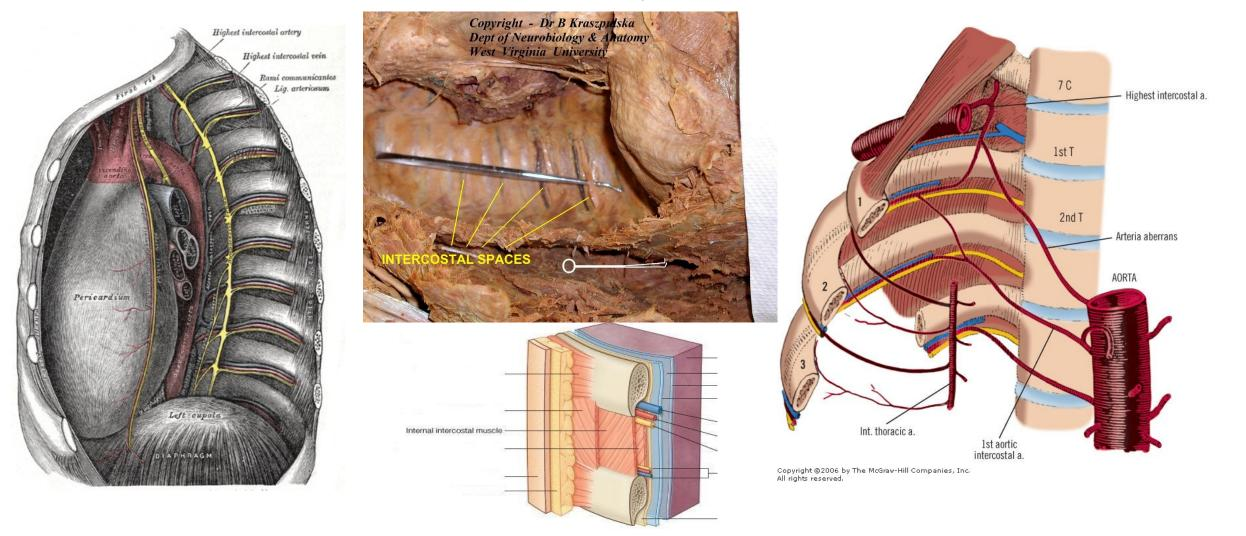

Veins

V. SUBCLAVIA

- v. transversa colli
- v. suprascapularis

V. AXILLARIS

- vv. thoracoepigastricae vv. subcutaneae abdominis
- v. thoracica lat.
- vv. costoaxillares
- v. cephalica

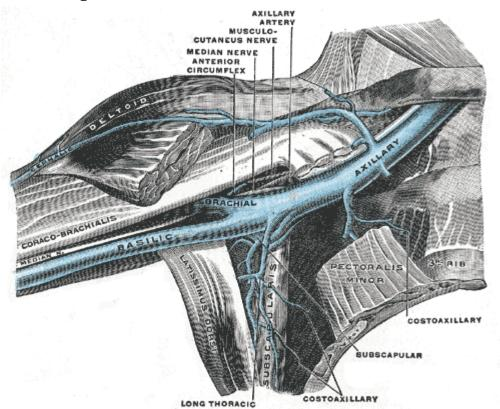

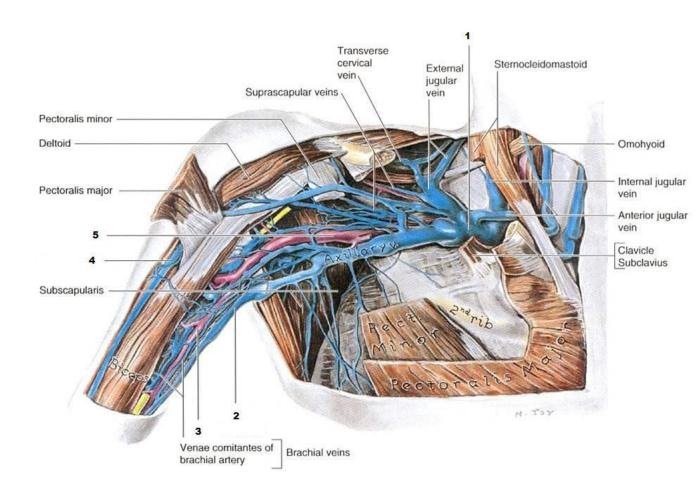

Vena cava

It is formed by the union of the <u>ascending lumbar</u> veins with the <u>right subcostal veins</u> at the level of the <u>12th thoracic vertebra</u>. A major tributary is the <u>hemiazygos vein</u>, a similar structure on the opposite side of the vertebral column. Other tributaries include the <u>bronchial</u> veins, pericardial veins, and posterior right intercostal veins. It communicates with the vertebral venous plexuses.

The hemiazygos vein and the accessory hemiazygos vein, when taken together, essentially serve as the <u>left-sided equivalent of the azygos vein</u>. That is, the azygos vein serves to drain most of the posterior intercostal veins on the right side of the body, and the hemiazygos vein and the accessory hemiazygos vein drain most of the posterior intercostal veins on the left side of the body. Specifically, the hemiazygos vein mirrors the bottom part of the azygos vein. It usually begins in the left ascending lumbar vein or renal vein, and passes upward through the left crus of the diaphragm to enter the thorax. It continues ascending on the left side of the vertebral column, and around the level of the ninth thoracic vertebra, it passes rightward across the column, behind the aorta, esophagus, and thoracic duct, to end in the azygos vein.

The accessory hemiazygos vein is a vein on the <u>left side of the vertebral column</u> that generally drains the fifth through <u>eighth intercostal</u> spaces on the left side of the body.

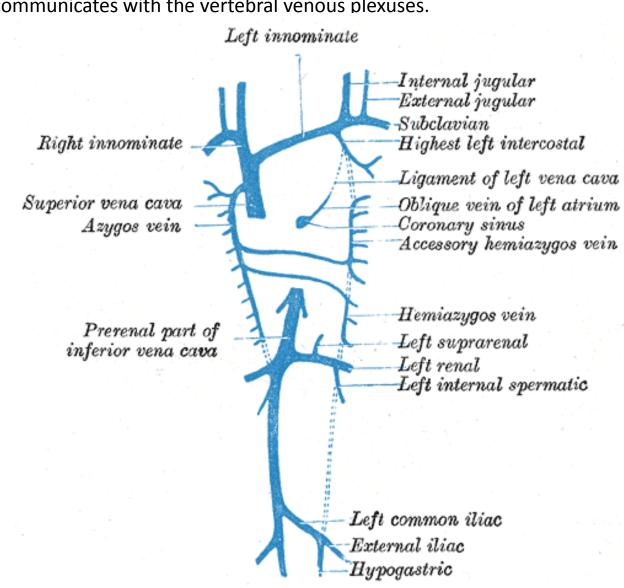

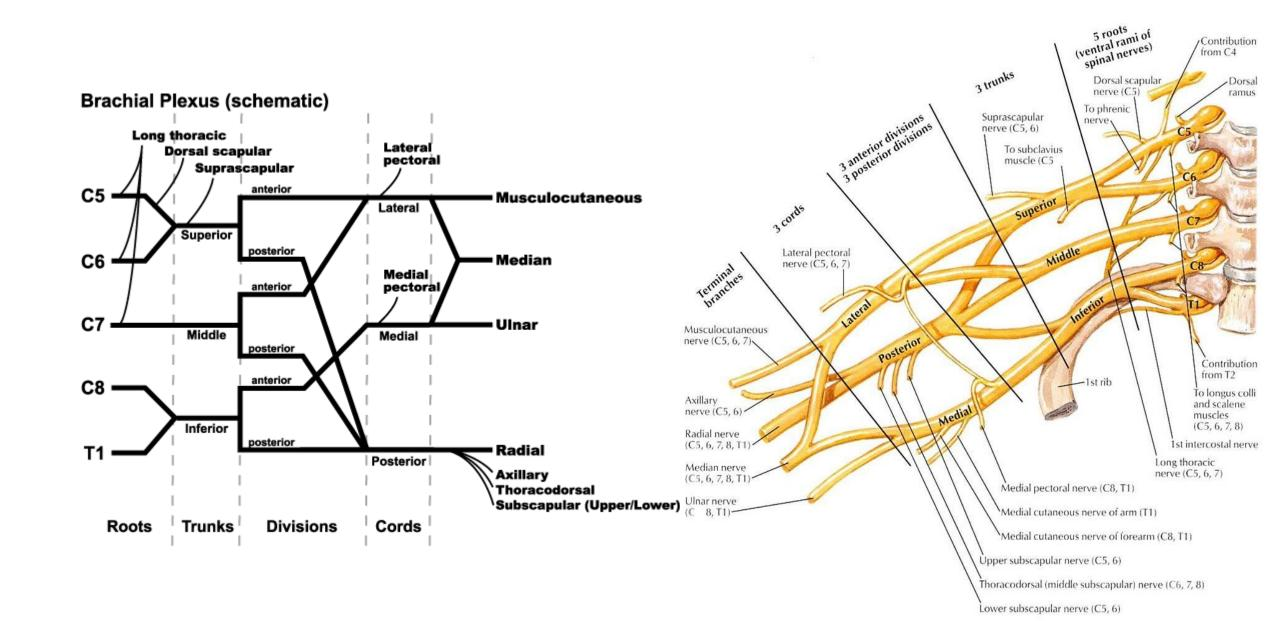

Intercostal Nerves arise from spinal nerves they contain sensory (cutaneous) and motor fibers

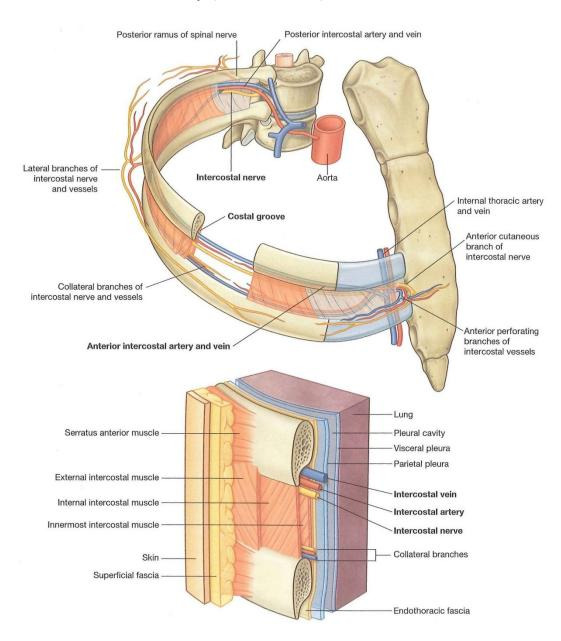



Dissection

1st Step Incisions Skin layer

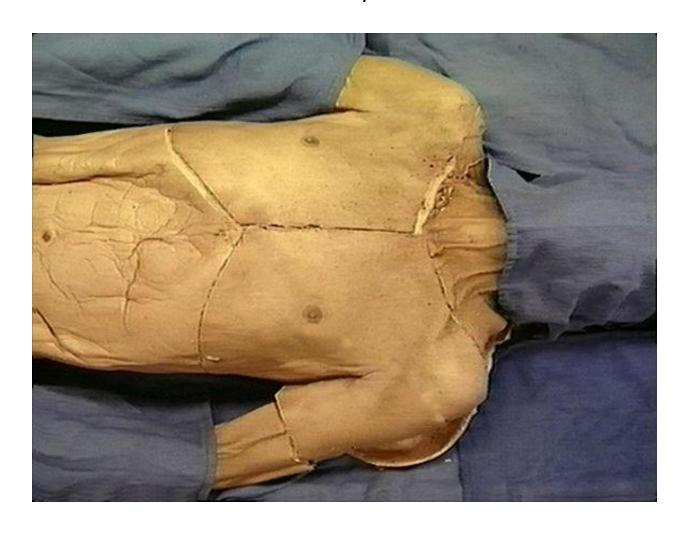

Step 2
Subcutaneous Layer
Supraclavicular Nerves
Cephalic vein
(Thoracoacromial Artery)

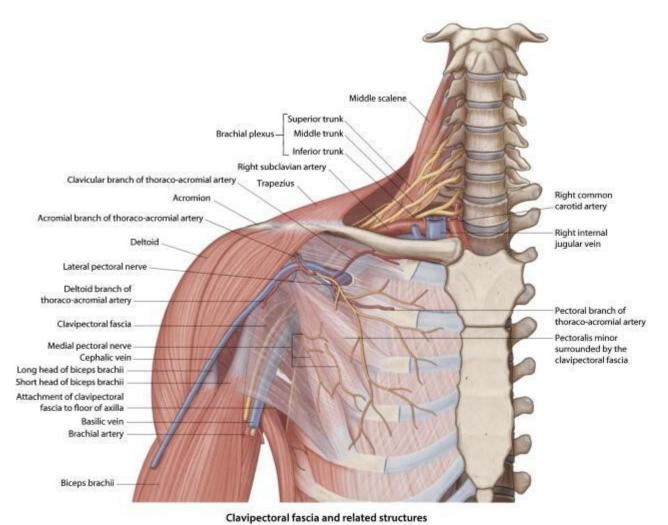

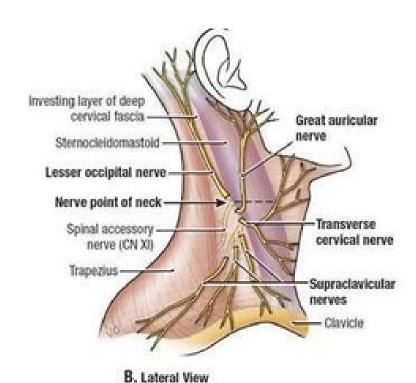



Step 3

- 1. Clean The surface of pectoralis major and deltoid muscle
- 2. Cut the pectoralis major 4 cm from the arm and reflect it. Take care to preserve the pectoral nerves and vessels.
- 3. Find and clean the pectoralis minor m. and subclavious and clean the Clavipectoral fascia
- 4. Cut the Pectoralis minor m.
- 5. Find and clean axillary artery and its branches at the lateral thoracic wall (Lateral thoracic and Subcapular arteries)
- 6. Identify and clean axillary vein and its tributaries at the lateral thoracic wall (vv. Thoracoepigastricae, vv.costoaxillares, v. thoracica lat.)
- 7. Identify and clean Long thoracic nerve

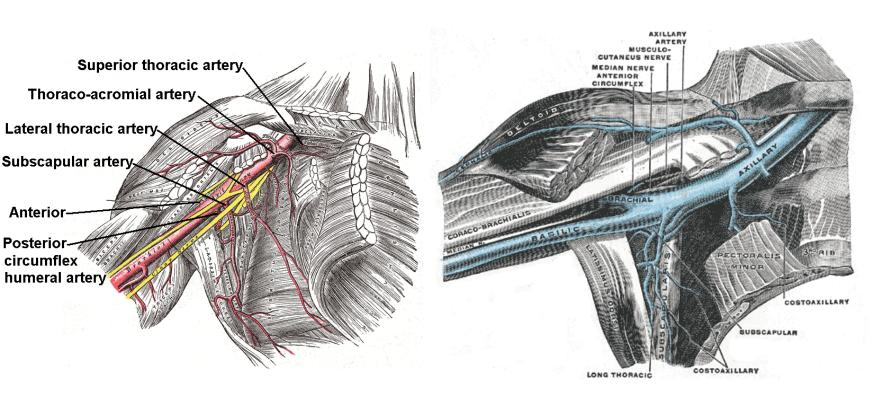

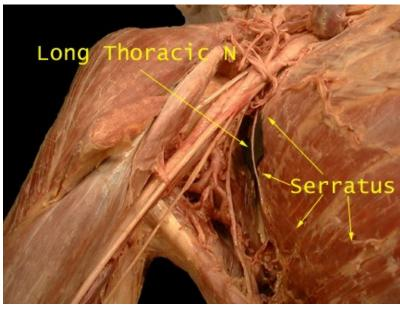

Step 4 Identify and clean the brachial Plexus

Lateral cord

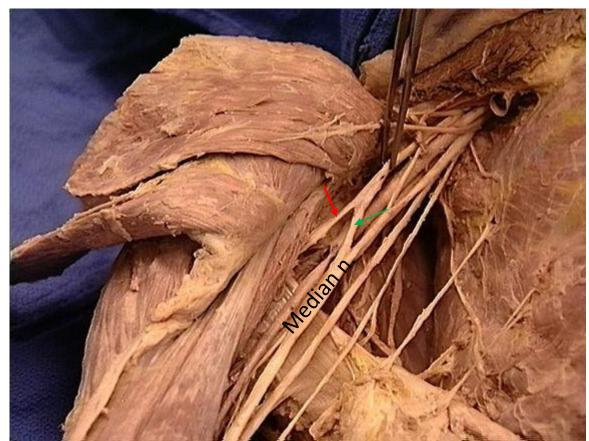

Branches:

- 1. Musculocutaneous
- **Lateral Pectoral**
- Lateral root of Median nerve

Medial cord

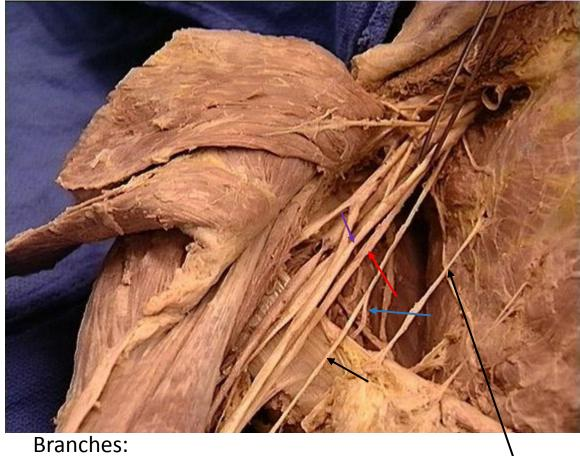

- 1. Ulnar
- 2. Medial Pectoral
- Medial root of Median nerve
- Medial cutaneous of arm
- 5. Medial cutaneous of forearm

Intercostobrachial nerve

Posterior cord

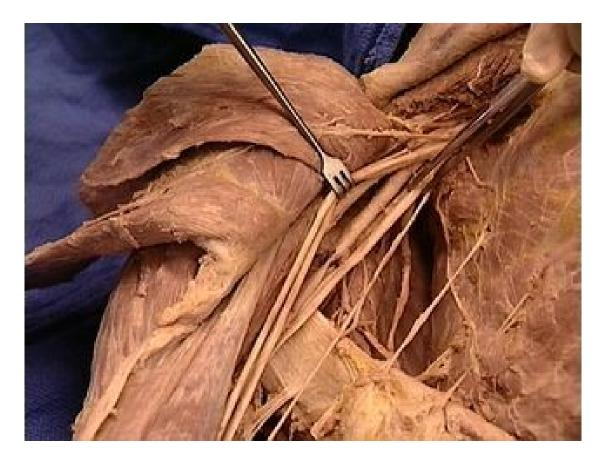

Branches: Upper and lower Subscapular Thoracodorsal Axillary Radial

Step 5

Find and clean the vessels and nerves that pass from the

1. Omotricipitale

2. Humerotricipitale

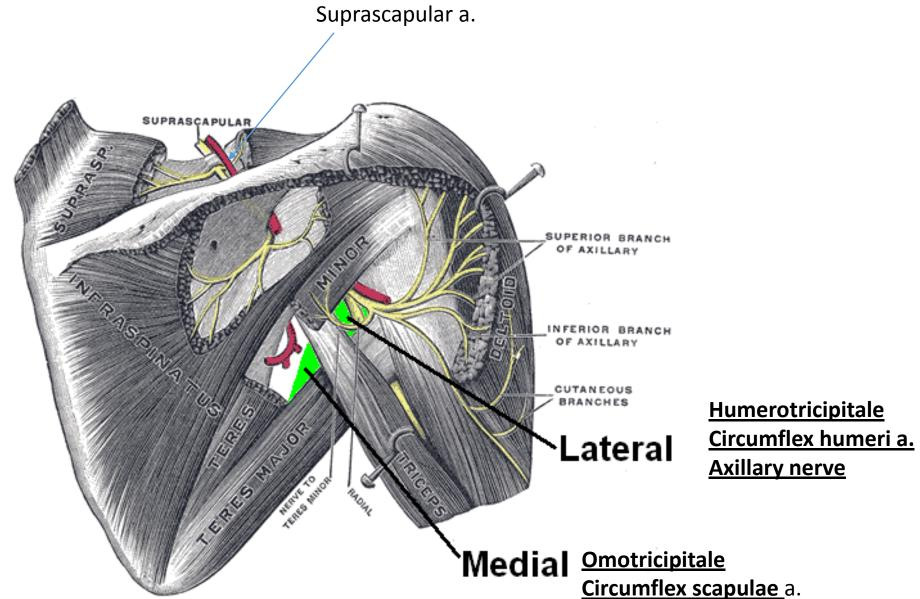

Step 6 Intercostal spaces

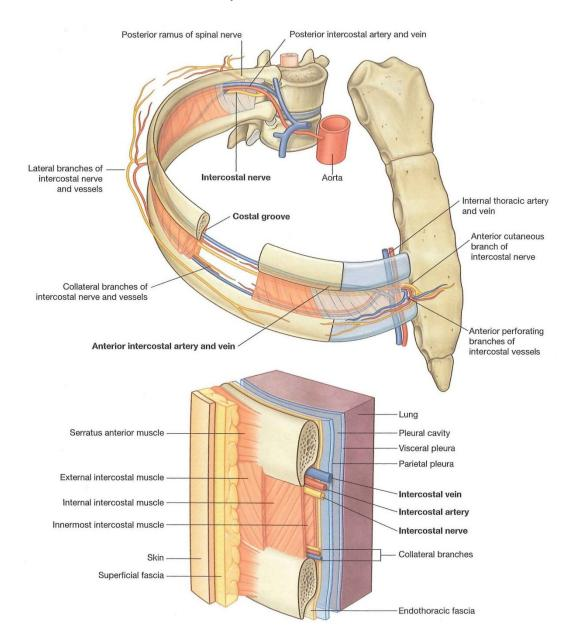

Step 7
Open the rib cage by cutting the ribs and removing the anterior thoracic wall
Find and clean the Internal Thoracic vessels and the Transversus thoracis muscle

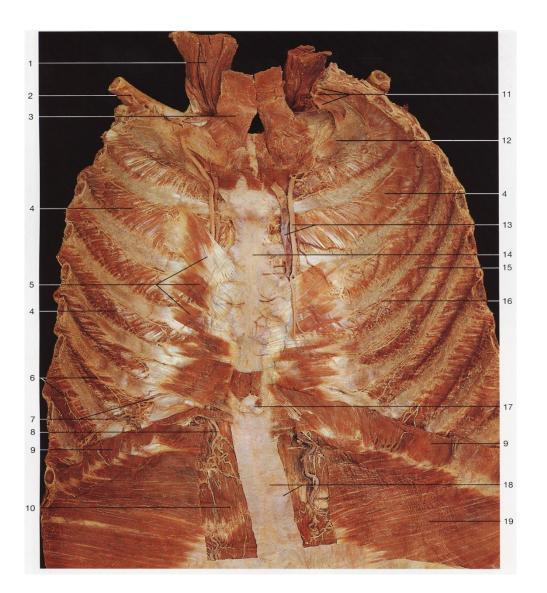

Internal Organs

Structures within the thoracic cavity include

- structures of the cardiovascular system, including the heart and great vessels, which include the thoracic aorta, the pulmonary artery and all its branches, the superior and inferior vena cava, the pulmonary veins, and the azygos vein
- structures of the respiratory system, including the trachea, bronchi and lungs
- structures of the digestive system, including the esophagus,
- endocrine glands, including the thymus gland,
- structures of the nervous system including the paired vagus nerves, and the paired sympathetic chains, lymphatics including the thoracic duct.

It contains three potential spaces lined with mesothelium: the paired pleural cavities and the pericardial cavity. The mediastinum

comprises those organs which lie in the center of the chest between the lungs.

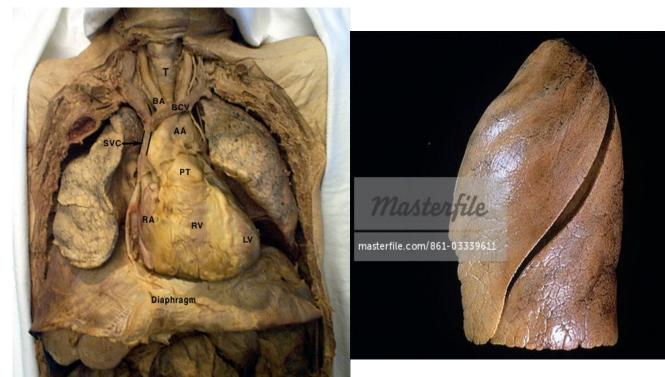

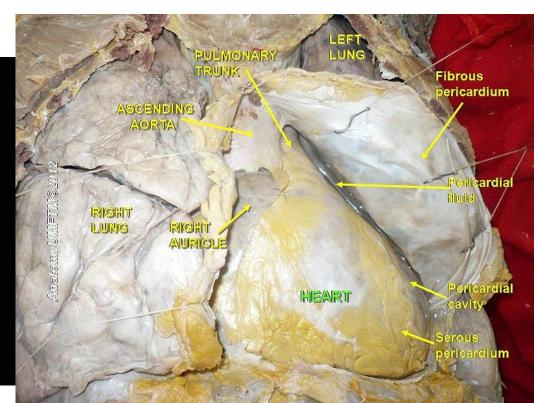

The mediastinum lies between the <u>right and left pleura</u> in and near the median sagittal plane of the chest. It extends from the sternum in front to the vertebral column behind, and contains all the thoracic viscera except the lungs. It may be divided for purposes of description into two parts:

- <u>an upper portion</u>, above the <u>upper level of the pericardium</u>, which is named the <u>superior mediastinum</u> with its superior limit at the superior thoracic aperture and its inferior limit at the plane from the sternal angle to the disc of **T4-T5** (Plane of Ludwig at Angle of Louis);
- and a lower portion, below the upper level of the pericardium. This lower portion is subdivided into three parts:
- 1. that in front of the pericardium, the anterior mediastinum;
- 2. that <u>containing the pericardium and its contents</u>, <u>the middle mediastinum</u>;
- 3. and that behind the pericardium, the posterior mediastinum.

It is surrounded by the chest wall anteriorly, the lungs laterally and the spine posteriorly. It is continuous with the loose connective tissue of the neck, and extends inferiorly onto the diaphragm.

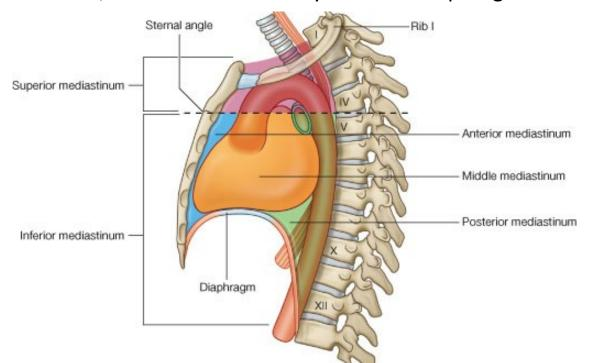

Contents of Superior Mediastinum

- aortic arch
- brachiocephalic artery
- thoracic portions of the left common carotid and the left subclavian
- brachiocephalic veins and
- upper half of the superior vena cava
- left highest intercostal vein
- vagus nerve
- cardiac nerve
- superficial and deep cardiac plexuses
- phrenic nerve
- left recurrent laryngeal nerve
- trachea
- esophagus
- thoracic duct
- remains of the thymus

Cross section through the thorax at vertebra T2 This section cuts through the superior mediastinum above the aortic arch.

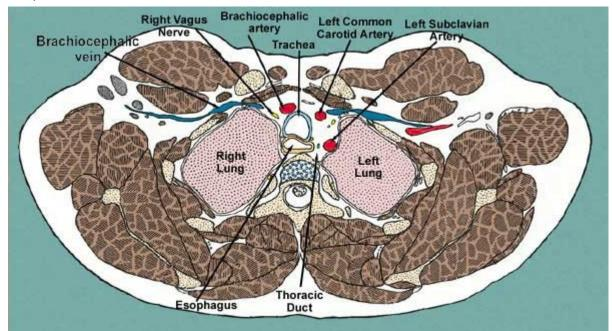

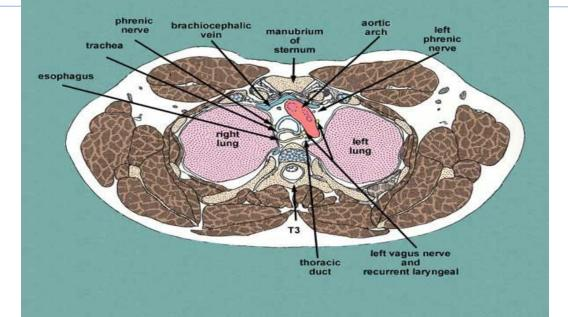

Cross section through the thorax at vertebra T3. This section is also through the superior mediastinum but a little lower than the one above. You are looking up and into the aortic arch

Contents of Anterior Mediastinum

- A quantity of loose areolar tissue
- Dome lymphatic vessels which ascend from the convex surface of the liver
- Two or three anterior mediastinal lymph nodes
- The small mediastinal branches of the internal thoracic artery
- Thymus (involuted in adults)

Contents of Middle Mediastinum

- the heart enclosed in the pericardium
- the ascending aorta
- the lower half of the superior vena cava with the azygos vein opening into it
- the bifurcation of the trachea and the two bronchi
- the pulmonary artery dividing into its two branches
- the right and left pulmonary veins
- the phrenic nerves
- pericardiocophrenic vessels

Contents of posterior Mediastinum

- thoracic part of the descending aorta
- azygos vein
- the hemiazygos vein and the accessory hemiazygos vein
- vagus nerve
- splanchnic nerves
- esophagus
- thoracic duct
- Sympathetic ganglia

Cross section through the thorax at vertebra T5.

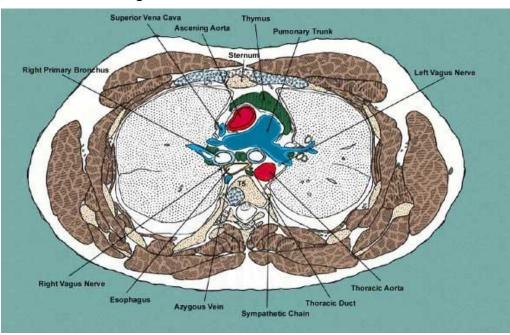

Cross section through the thorax at vertebra T8

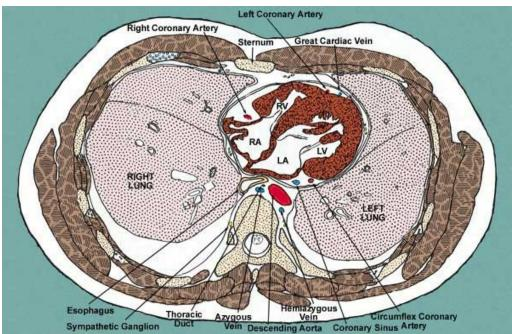

Trachea

The trachea connects to the larynx at the C6 vertebral level. It continues caudally and enters the mediastinum through superior thoracic aperture. At the Th4-Th5 vertebral level it divides (tracheal bifurcation) into two principal bronchi (at this point there is located sagitally a structure called carina). By the passing through the superior thoracic aperture, the trachea is topographically divided into pars cervicalis and pars thoracica. The underlay of the tracheal wall is created with 15-20 C-shaped, hyaline cartilages, which are connected to each other by fibrous connective tissue (annular ligaments). The posterior cartilaginous portion is substituted by fibrous connective tissue and smooth muscle tissue (pars membranaceus). The whole set of smooth muscle is called m.trachealis. The mucosa of trachea is consists of pseuodostratified cilated collumnr epithelium and in the submucosa there are numerous seromucous glands, the tracheal glands

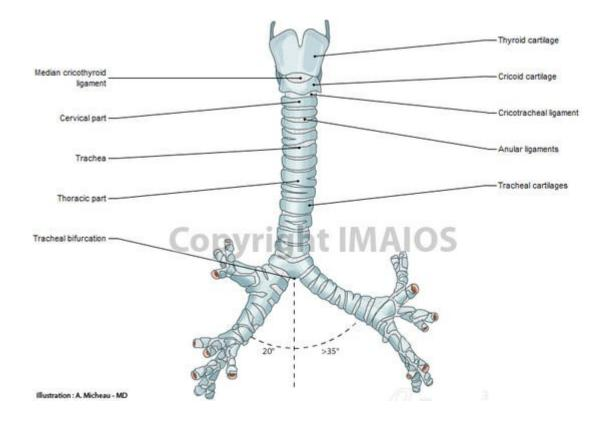



The right principal bronchus is shorter wider and it runs more steeply in comparison to the left which is longer, narrower and passes more horizontally .

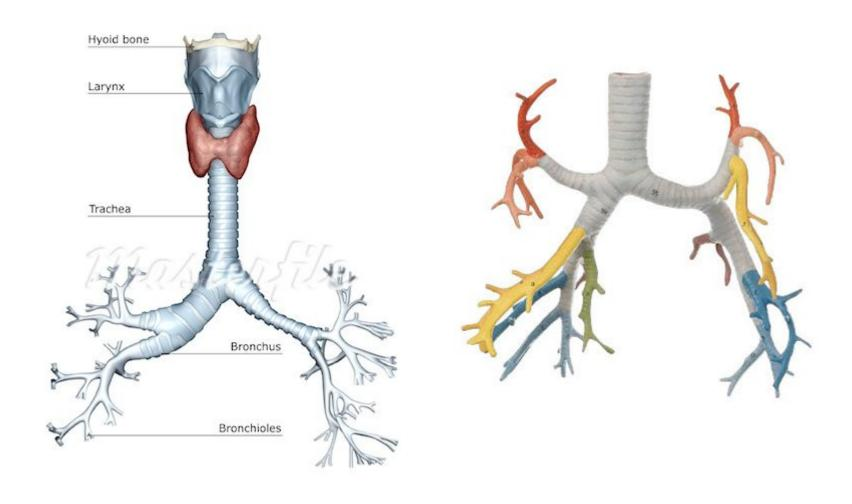

Right lung

- 1. upper lobe
- 2. lower lobe
- 3. middle lobe
- 4. oblique fissure
- 5. horizontal fissure

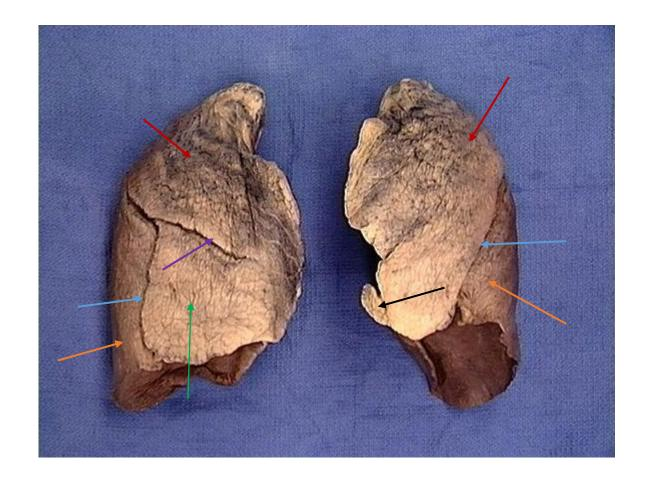

Left lung

- upper lobe
- lingula
- lower lobe
- oblique fissure

Each lung is surrounded by a pleural cavity, which consists of two pleurae. The parietal pleura lies against the rib cage, and the visceral pleura lies on the surface of the lungs. In between the pleura is pleural fluid. The pleural cavity helps to lubricate the lungs, as well as providing surface tension to keep the lung surface in contact with the rib cage.

Impressions of organs on the left lung:

The lungs

Left lung- Mnemonic :LABV

Hilum→Left

1.(pulmonary) Artery

2.Bronchus

3.(pulmonary) Veins

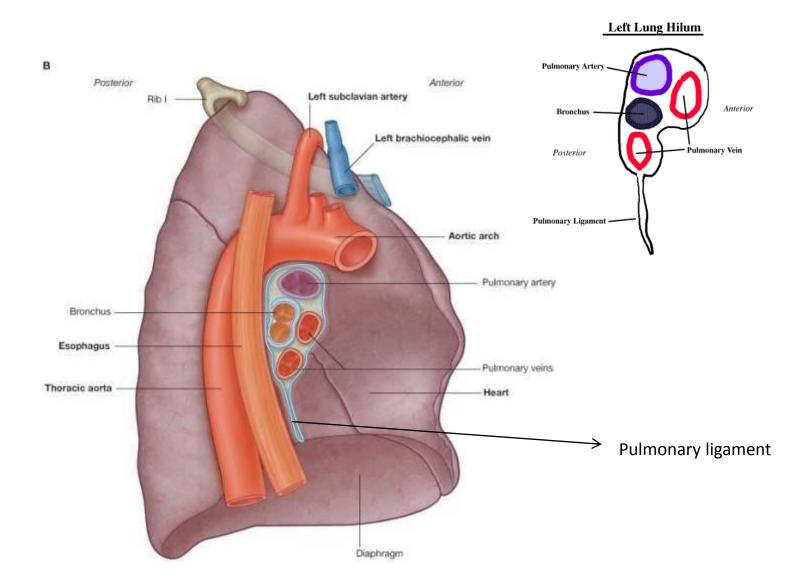

The Right Lung has an oblique and a horizontal fissure

Impressions of organs on the right lung:

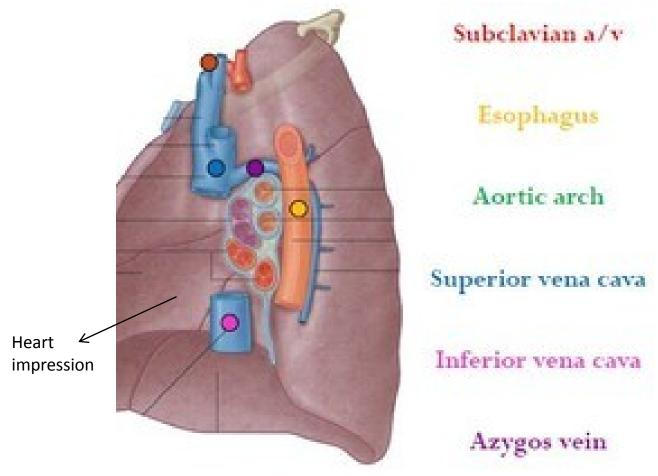

Right lung-mnemonic: RBAV

- 1. Bronchus
- 2. (pulmonary) artery
- 3. (pulmonary) vein

Right Lung Hilum

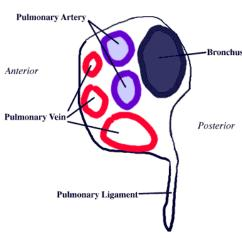

Left Vagus N.: Recurrent Laryngial, Cardiac branches Phrenic nerve

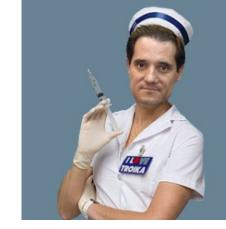

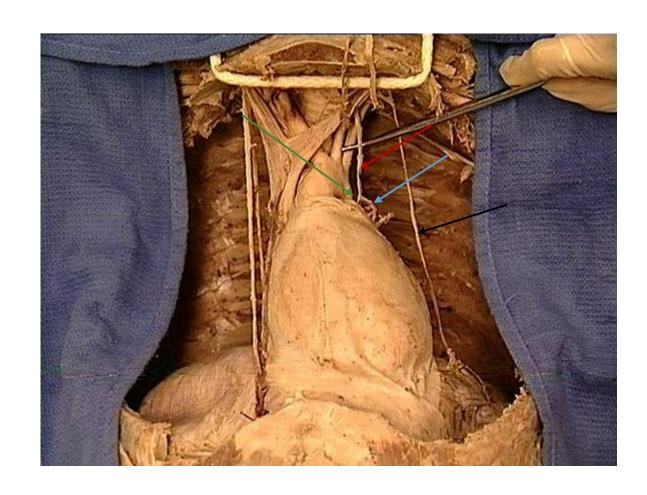

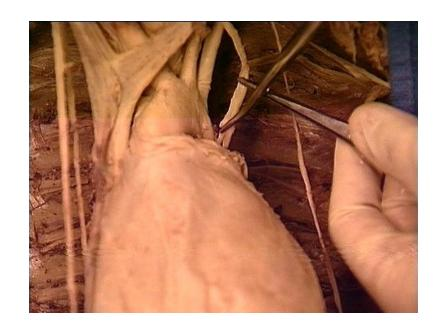

Pericardium

There are two layers to the pericardial sac: the outermost fibrous pericardium and the inner serous pericardium. The serous pericardium, in turn, is divided into two layers, the parietal pericardium, which is fused to and inseparable from the fibrous pericardium, and the visceral pericardium, which is part of the epicardium. The epicardium is the layer immediately outside of the heart muscle proper (the myocardium)

The lines of reflection between visceral and parietal pericardium form two pericardial sinuses, the transverse pericardial sinus and the oblique pericardial sinus. The transverse pericardial sinus lies anterior to the superior vena cava and posterior to the ascending aorta and pulmonary trunk. Place your finger in the transverse pericardial sinus and examine the relationships of the structures.

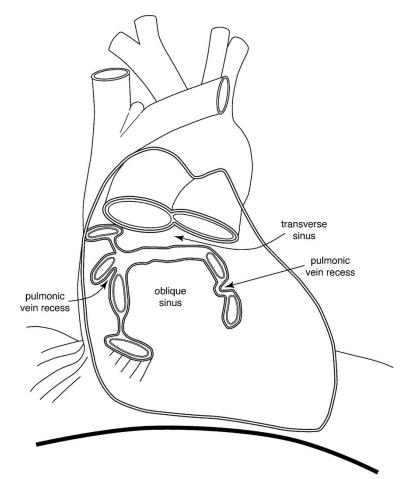

The heart

The human heart has four chambers, two <u>superior atria and two inferior ventricles</u>. The atria are the receiving chambers and the ventricles are the discharging chambers. <u>Deoxygenated blood</u> from the body flows via the <u>venae cavae</u> into the <u>right atrium</u>, which pumps it through the <u>tricuspid valve</u> into the <u>right ventricle</u>, whose subsequent contraction forces it out through the <u>pulmonary valve</u> into the <u>pulmonary veins</u> leading to <u>the lungs</u>. Meanwhile, <u>oxygenated blood</u> returns from the <u>lungs</u> through the <u>pulmonary veins</u> into the <u>left atrium</u>, which pumps it through the <u>mitral valve</u> into the <u>left ventricle</u>, whose subsequent strong contraction forces it out through the <u>aortic valve</u> to the aorta leading to the

Superior

Right atrium ulmonary

atrium

Aortic

valve

Right

ventricle

ventricle

Pulmonary

systemic circulation.

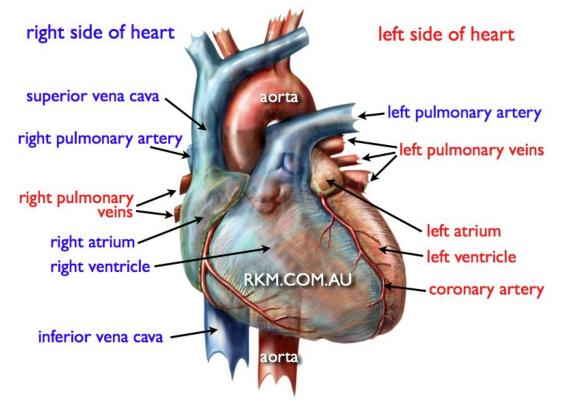

Special features

- Atrioventricular valves
- Papillary muscles
- Chordae tendinae
- Semilunar valves
- Fossa Ovale
- Anterior Interventricular sulcus
- Posterior Interventricular sulcus
- Atrioventricular groove
- Conduction system of the heart

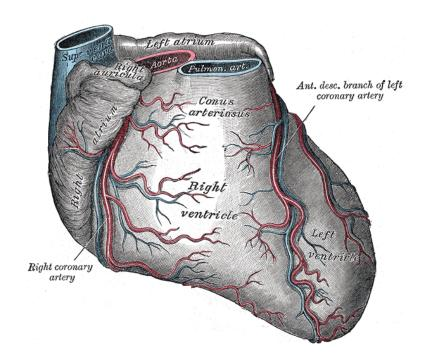

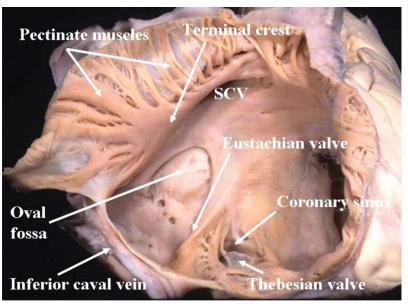

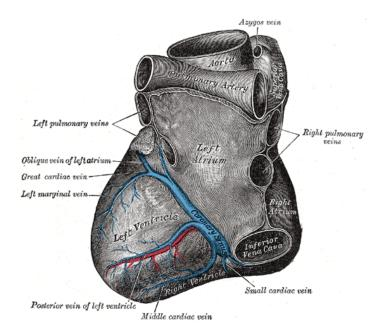

Arterial Blood supply of the heart

Left Coronary artery

Anterior Interventricular artery

Left circumflex artery

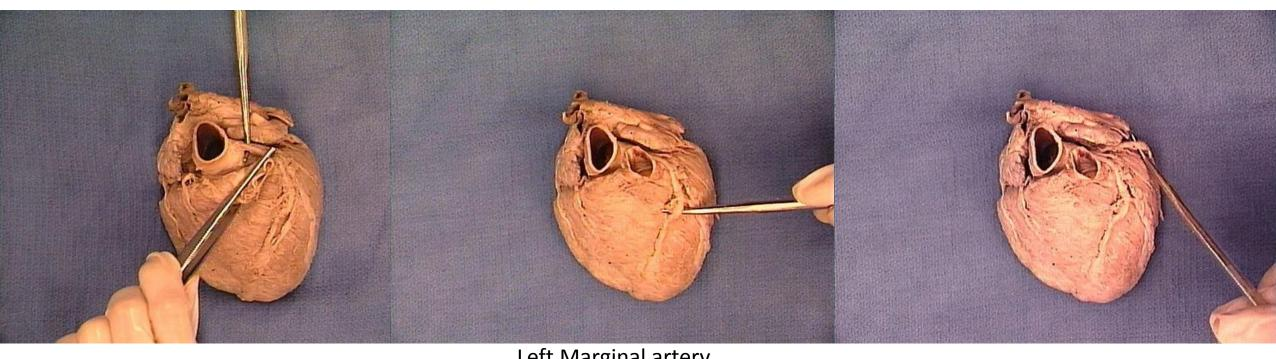

Left Marginal artery

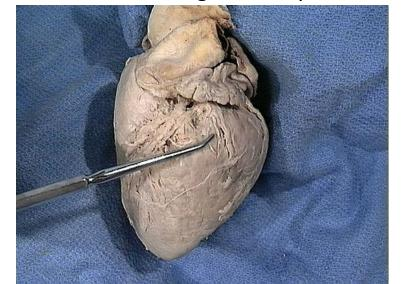

Right coronary artery

Right Marginal artery

Posterior Interventricular vein

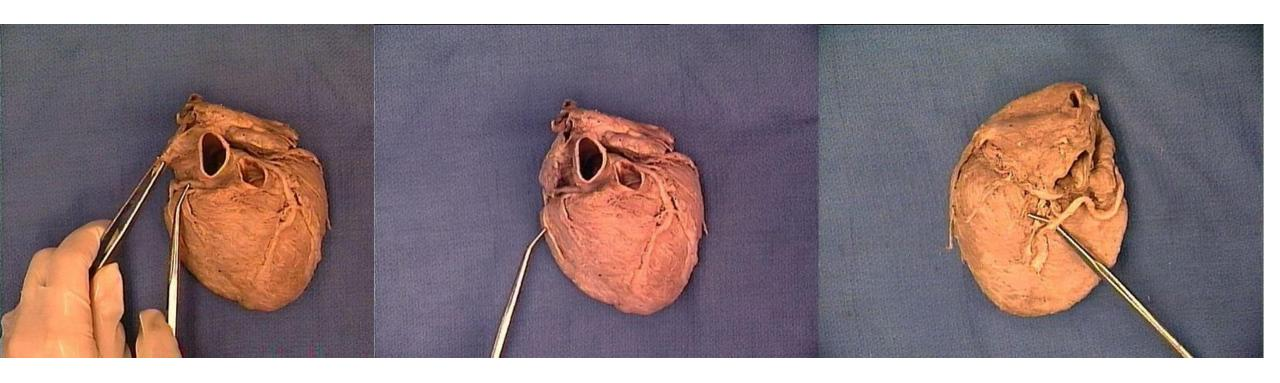

Coronary sinus

Great cardiac vein (with ant. Interventricular artery)

Middle cardiac vein (with post.Interventricular artery)

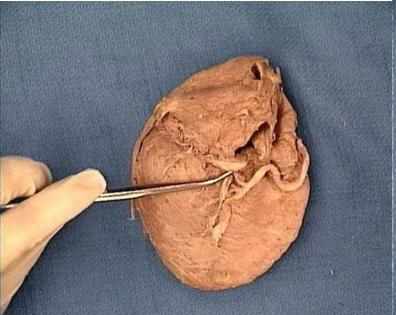

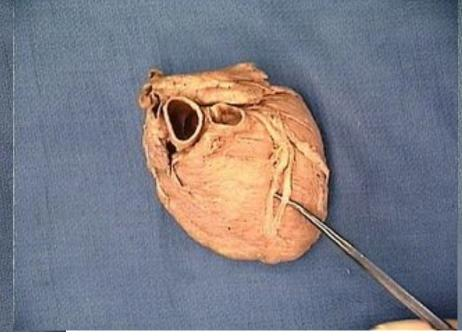

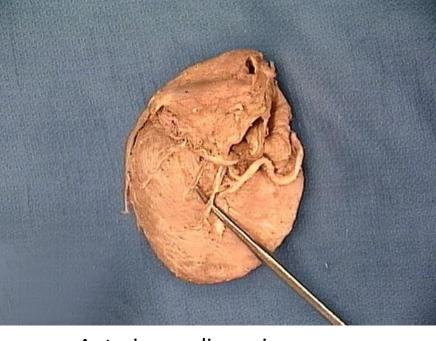

Small cardiac vein (with Right marginal artery)

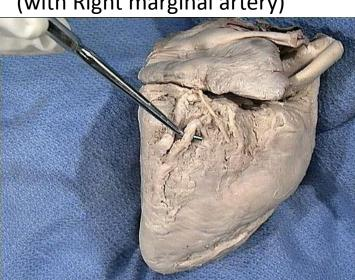

Anterior cardiac vein Empty to right atrium

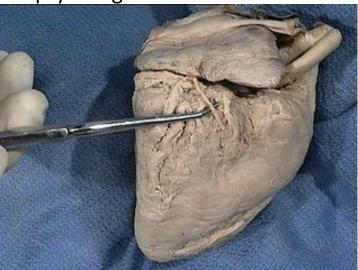

Heart

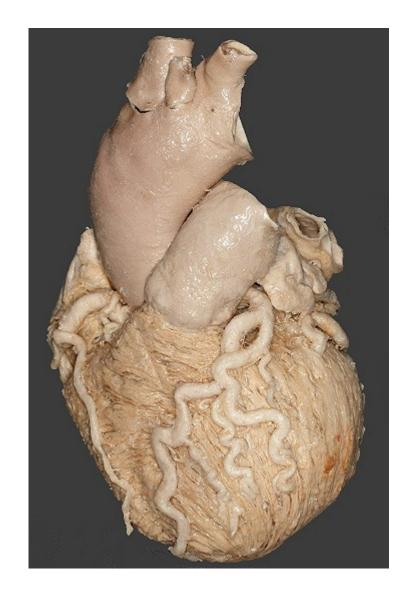

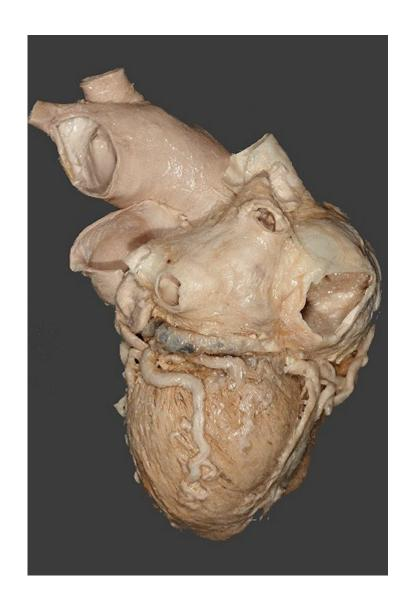

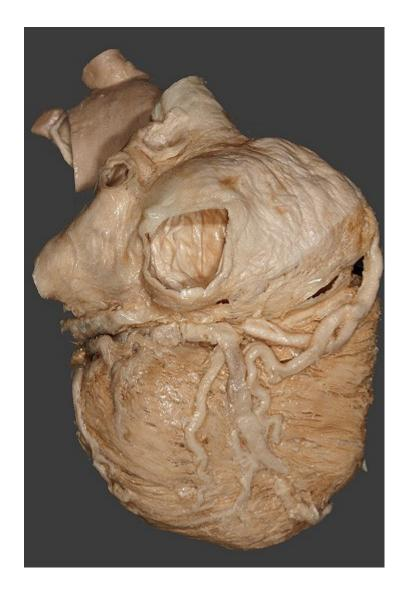

Oesophagus

The oesophagus is <u>23 till 28 cm</u> long tube, which connects the pharynx (C6 level) to stomach. It enters the thorax through <u>superior thoracic aperture</u> and it passes into the abdominal cavity through the <u>hiatus for oesophagus of diaphragm</u> and on the **left side of T11-T12 it joins the stomach**. The place that Oesophagus joins the stomach is called **Cardia**. The beginning of oesophagus is 15 cm away from the anterior teeth and the cardia is 40 cm away (important for oesophagoscopy and gastroscopy). The diameter of oesophagus is 1,5 cm but during swallowing its diameter can be double.

In the course of oesophagus we observe three short physiological constrictions

I. The Upper constriction (15 cm away from incisors) is located in the pharyngo-oesophageal junction. The constriction is due to arrangement of the circular muscles of the lower pharyngeal constrictor and also the submucosal venous plexus participates in it.

II. The middle constriction (24 cm away from incisors) is in the plane of tracheal bifurcation. At this plane the oesophagus is located between the aorta, the trachea and the left bronchus.

III. The lower contriction (40cm way form incisors) is positioned in the place where oesophagus passes through the

diaphragm

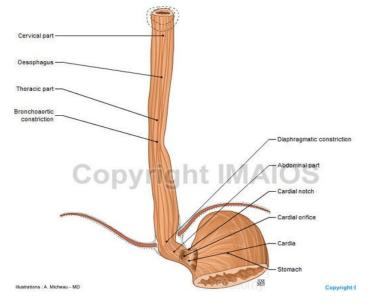

- 1. The Cervical Portion (pars cervicalis) is approximately <u>6 cm long</u> and comes up to the lower margin sternum. It lies in front of the vertebral column and it is movable against it. In front of oesophagus the trachea passes. Inside the groove between the oesophagus and the trachea the recurrent laryngeal nerve imbedded.
- 2. The Thoracic Portion (pars thoracicis) is 16 till 20 cm long. At the beginning (retro-tracheal part) it lies in front of vertebral column and caudally it draws apart from the spine. In front of the oesophagus at the beginning the trachea is situated and at the level T4-T5 the trachea bifurcates. Below this level (retro-pericardiac part) the oesophagus passes behind the heart stored in pericardial sac. At the level of T3 the beginning of thoracic aorta attaches to oesophagus. Caudally the thoracic aorta passes in the midsagittal plane and behind oesophagus. On the oesophagus is lying the anterior and posterior vagal trunk which is formed by the Left and Right Vagus Nerves respectively.
- **3.** The Abdominal Portion (pars abdominalis) is <u>1 till 2 cm long</u> and passes below the diaphragm towards the cardia. In front of it the left hepatic lobe is located . This part of oesophagus is covered by the peritoneum.





