

Ošetření svalů trupu, krku a hlavy

M. quadratus lumborum



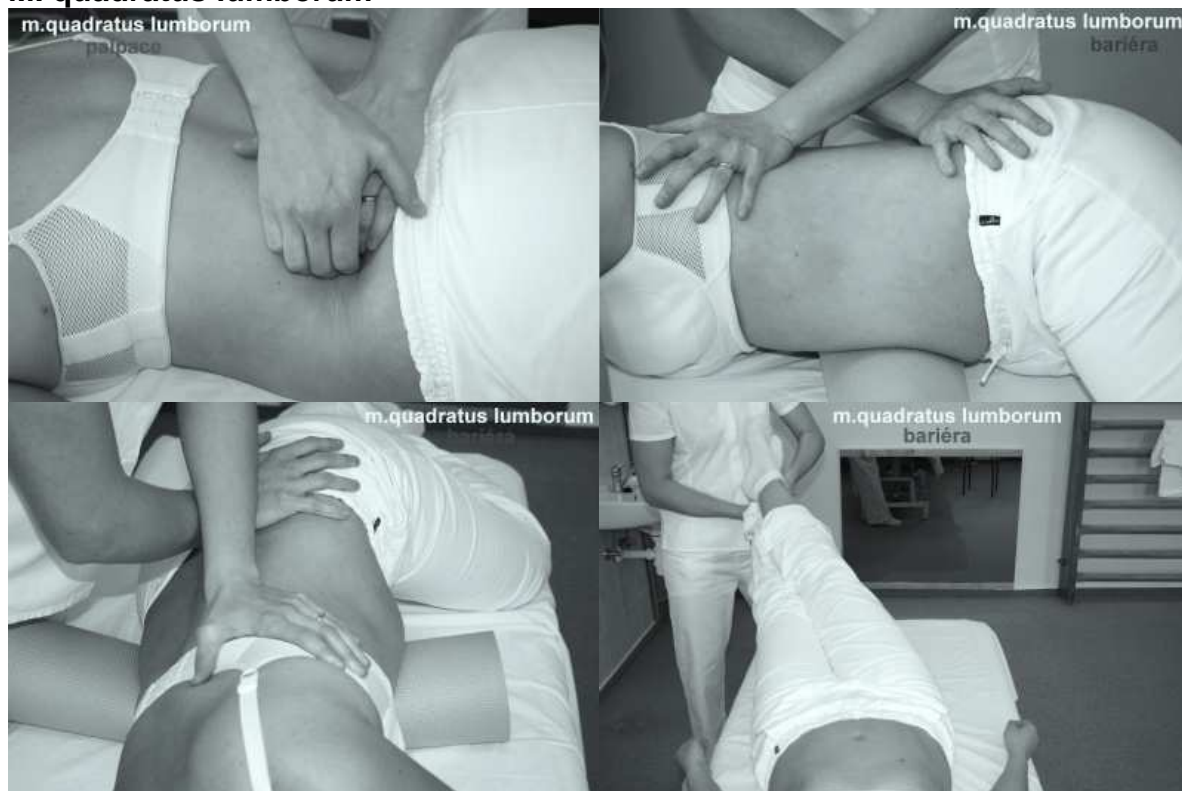

M. longissimus thoracis (M. iliocostalis lumborum)



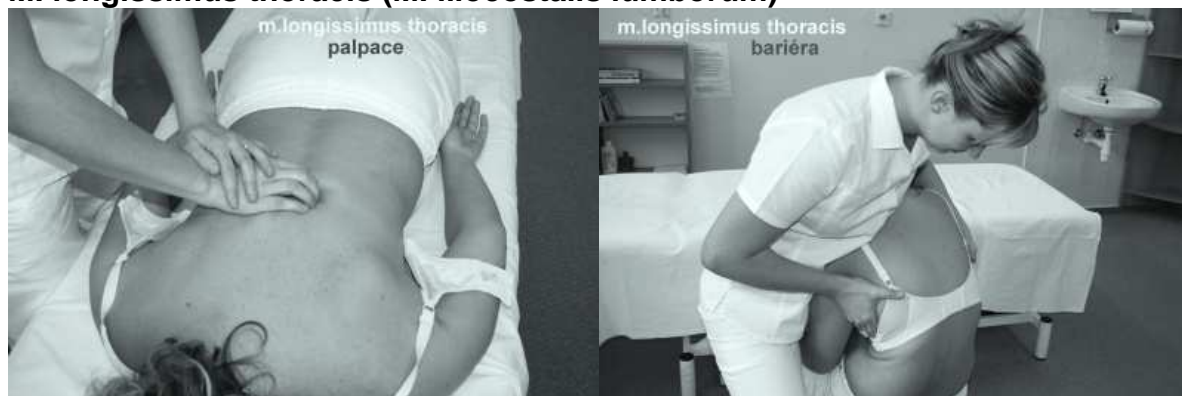

M. serratus anterior



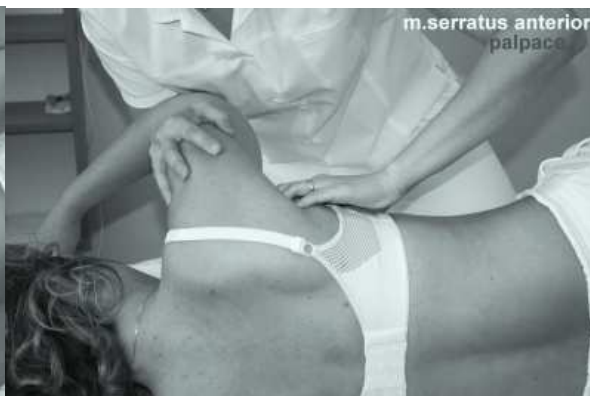

M. rectus abdominis



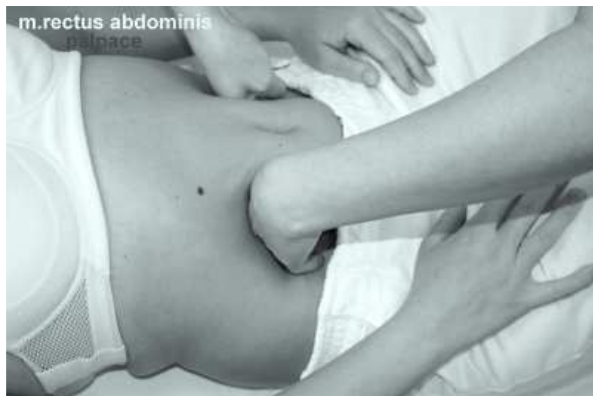

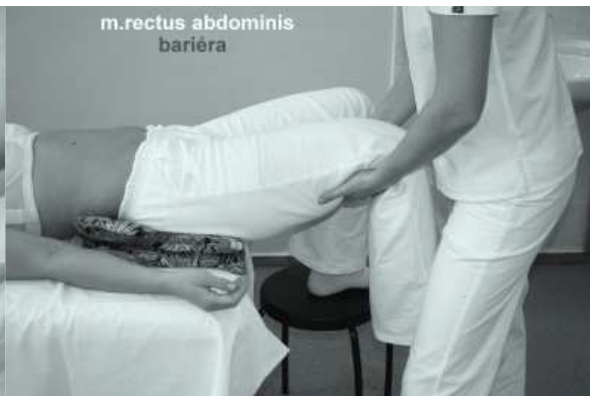

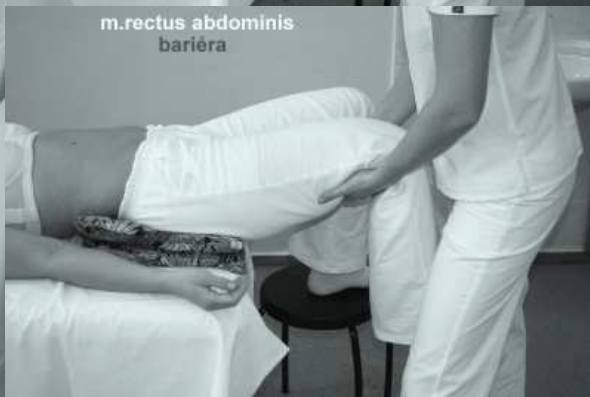

M. obliquus externus abdominis



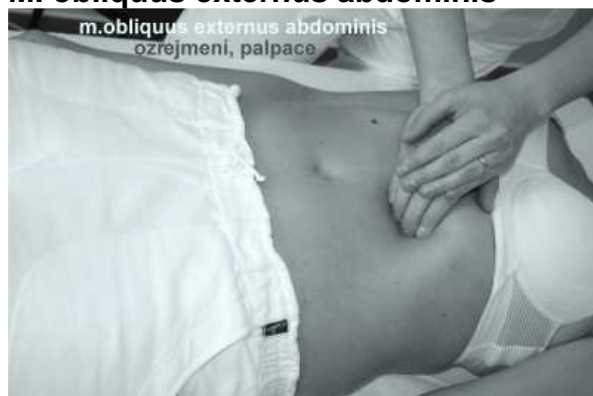

M. obliquus internus abdominis



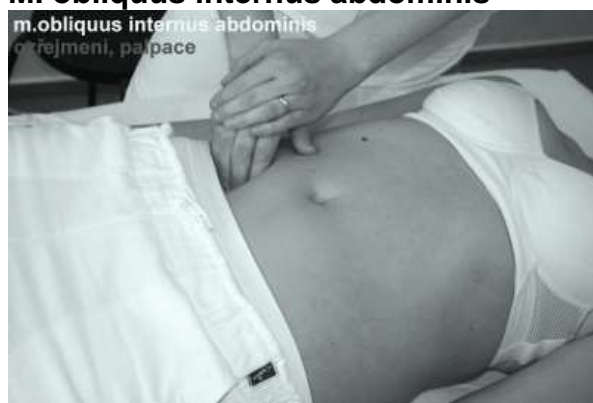

M. scalenus anterior



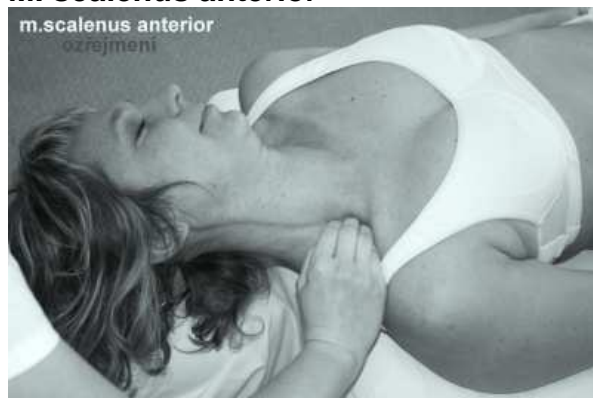

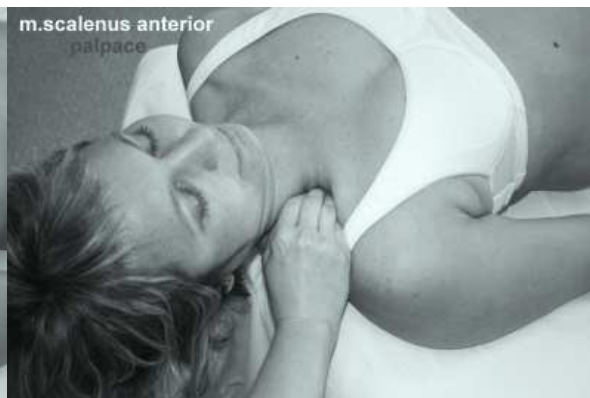

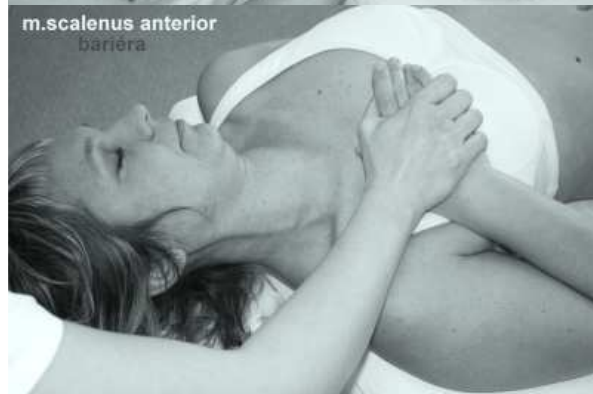

M. scalenus medius



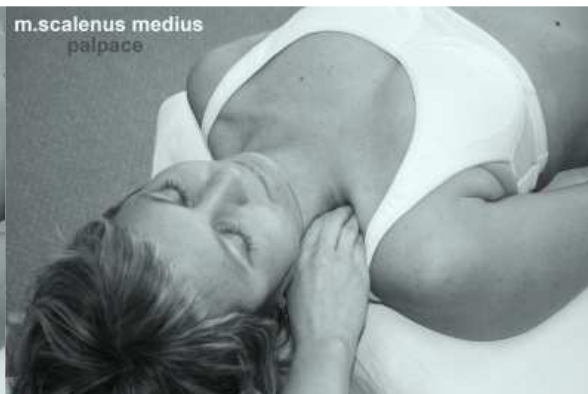

M. sternocleidomastoideus



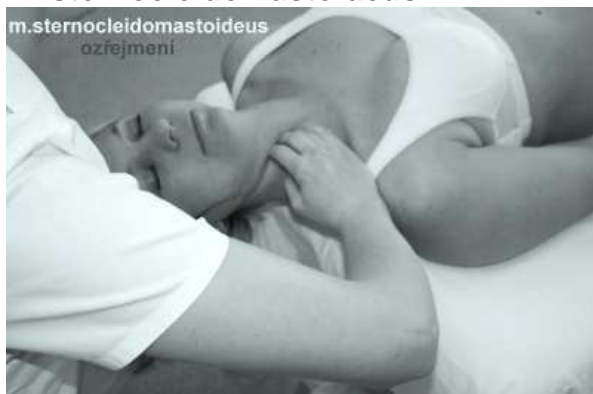

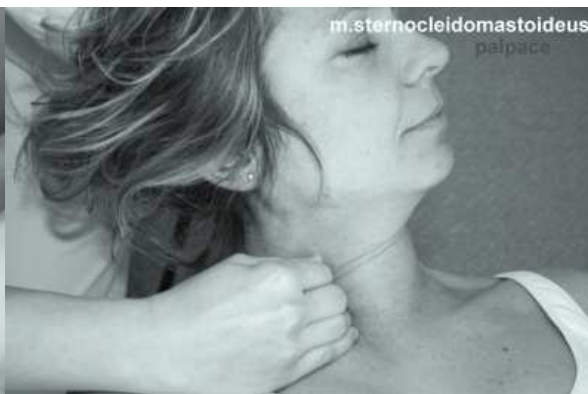

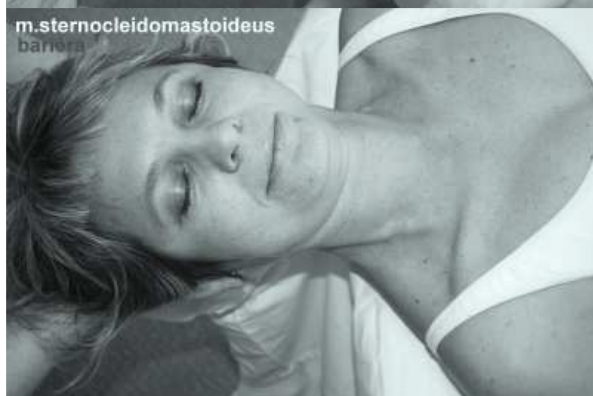

M. splenius capitis



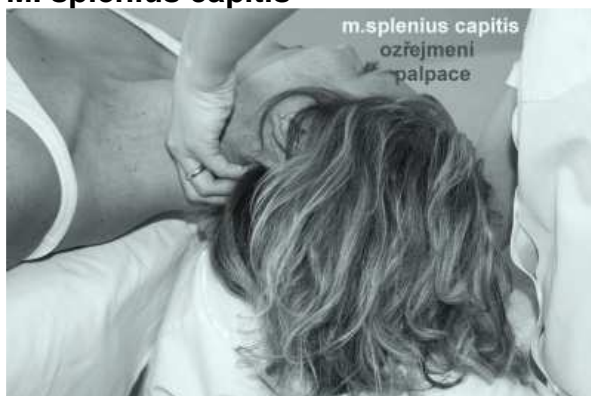

M. semispinalis capitis



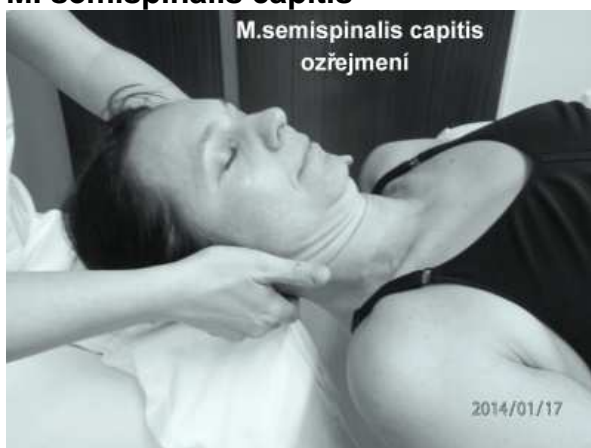

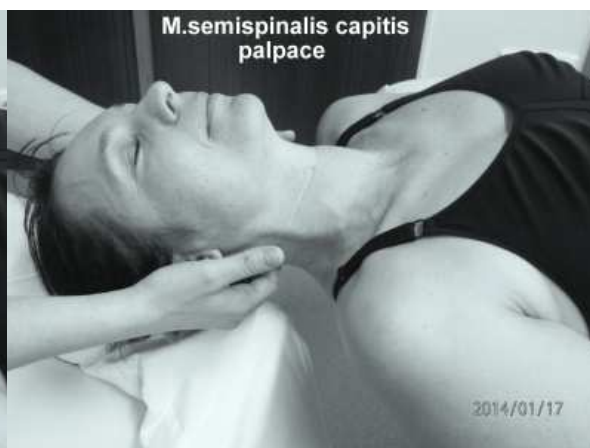

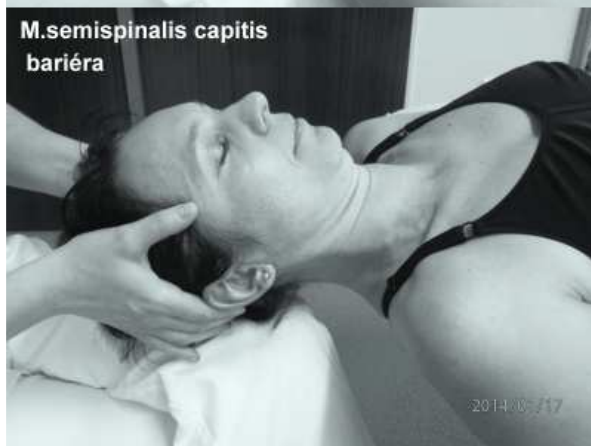

Krátké extenzory šíje



M. masseter



M. temporalis



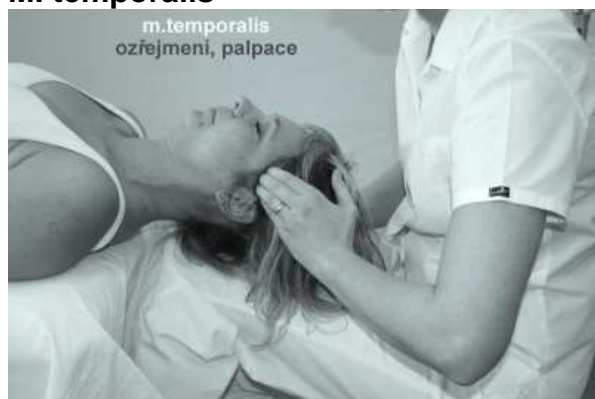

M. digastricus



M. trapezius superior



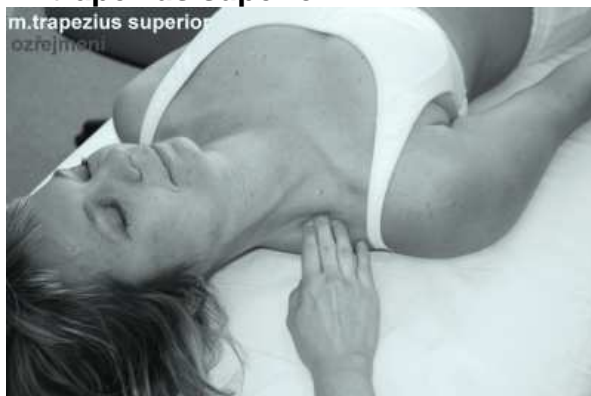

M. trapezius medius



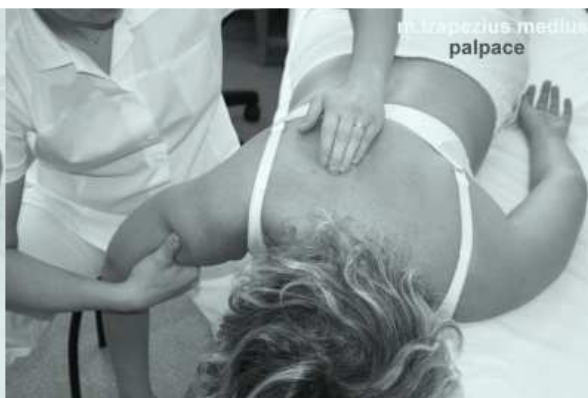

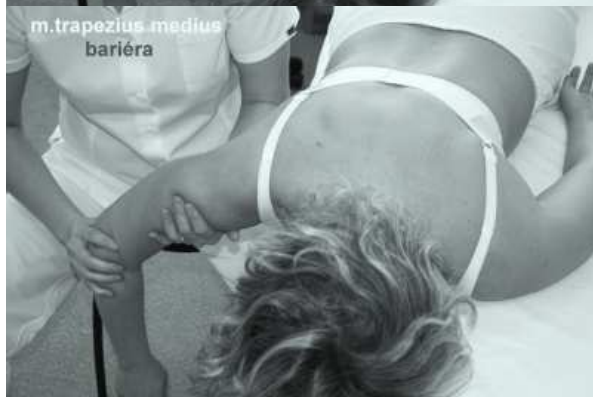

M. trapezius inferior



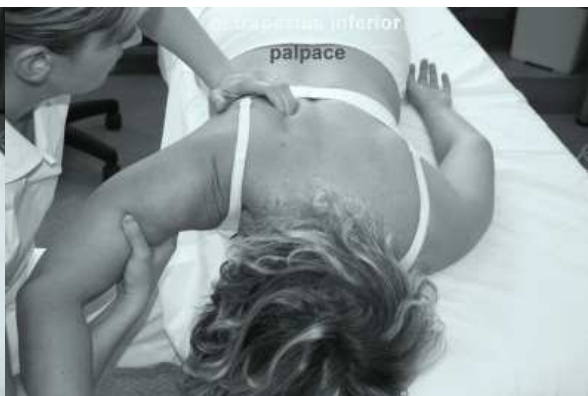

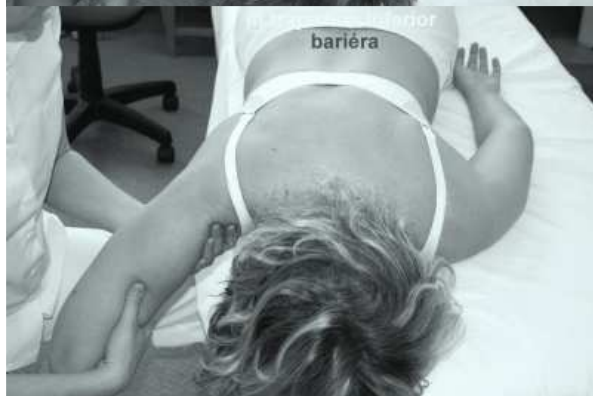

M. levator scapulae



Bránice

