*Mechanismus porodu konce pánevniho*



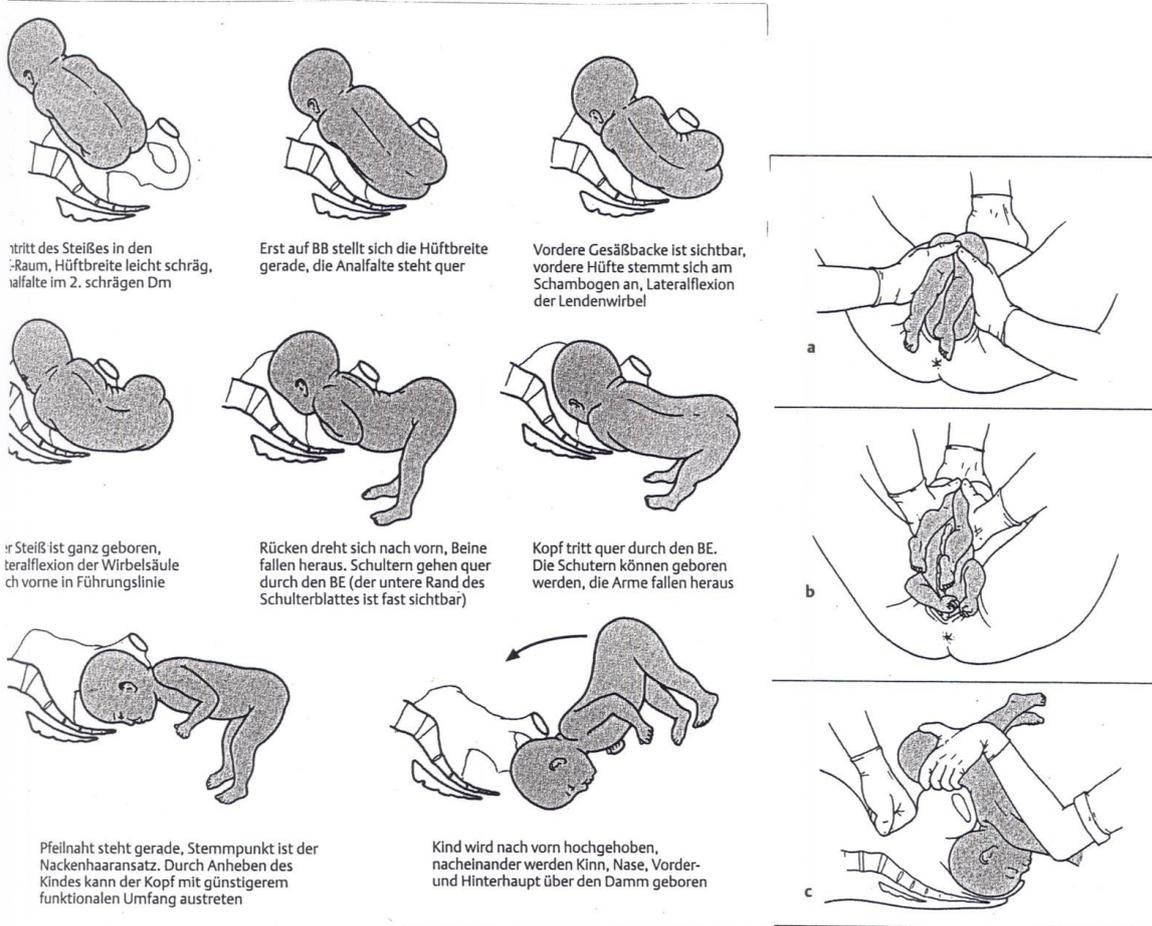

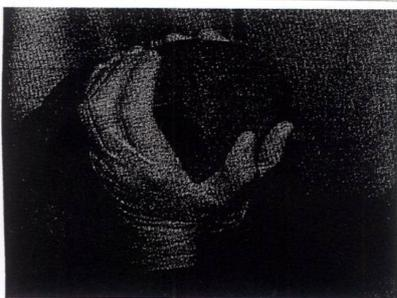

**Abb. 40-6** Bracht-Handgriff: gürtelförmiges Umfassen des Steißes (hier zur besseren Anschauung ohne Tuch)

### Konec pánevní - náléhání



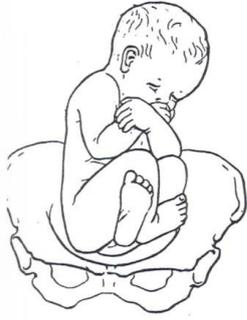

complete breech.



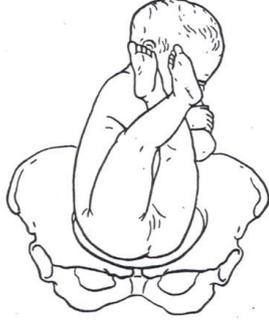

Frank breech.



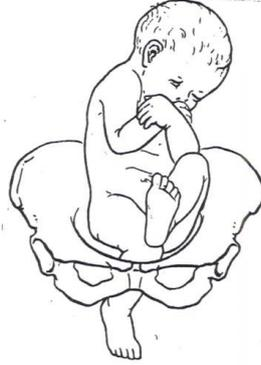

Footling presentation.



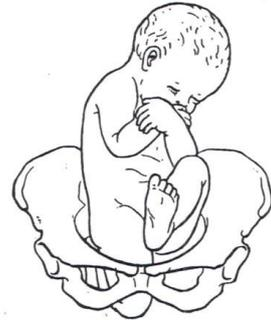

Knee presentation.

Figs. 26.42 Right sacro-anterior.

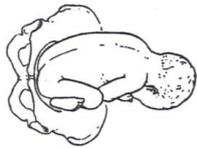

Fig. 26.40 Right sacrolateral.

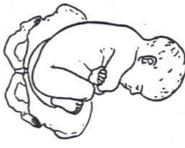

Fig. 26.38 Right sacroposterior.

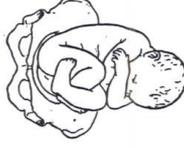

Fig. 26.43 Left sacro-anterior.



Fig. 26.41 Left sacrolateral.



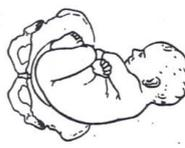

Fig. 26.39 Left sacroposterior.



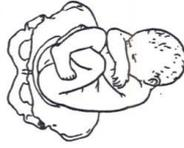

Obr. 147. Mechanizmus pôrodu predného zadočka



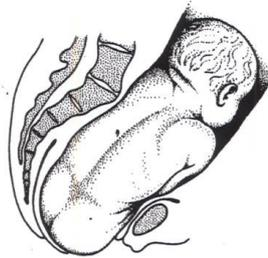

Obr. 148. Mechanizmus pôrodu trupu — hrebek bedrovej kosti sŕža ako hypomochlion, trup sa rodi v lateroflexii



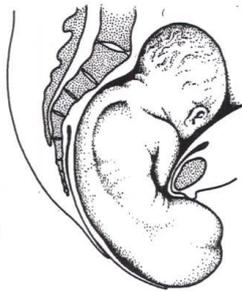

Obr. 149. Mechanizmus pôrodu hlavy — po vniknutí roľní na panvovom dne sa rodi hlavyčka, najprv brídka a nakoniec zahŕavie plodu

