Muscle tissue

- Skeletal muscle rhabdomyocytes
- Smooth muscle leiomyocytes
- Cardiac muscle cardiomyocytes

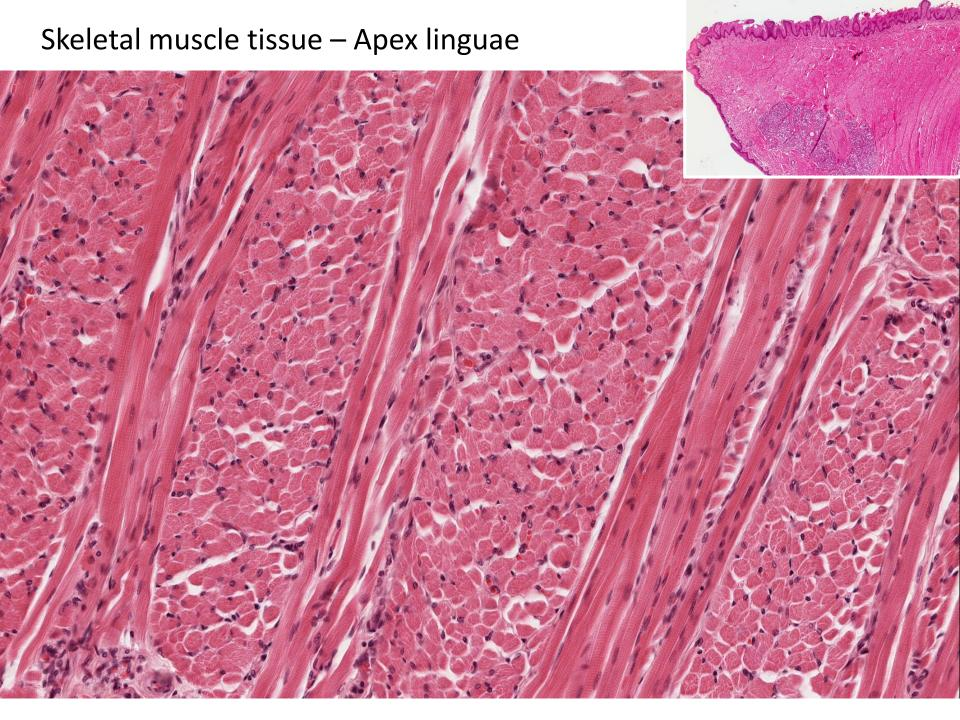

Skeletal muscle tissue (striated)

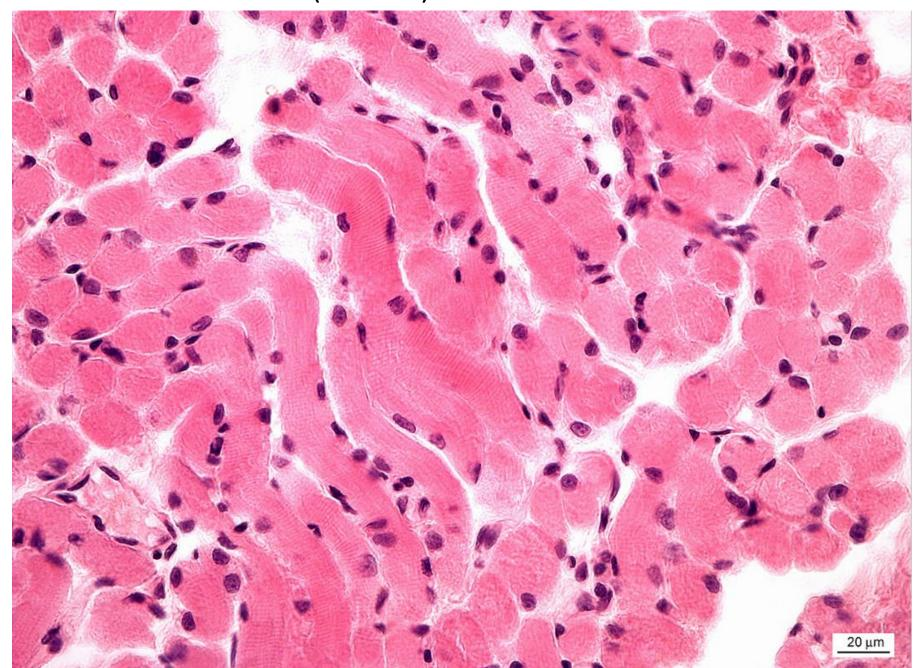

Rhabdomyocytes – oculomotor muscles of rat (TEM)

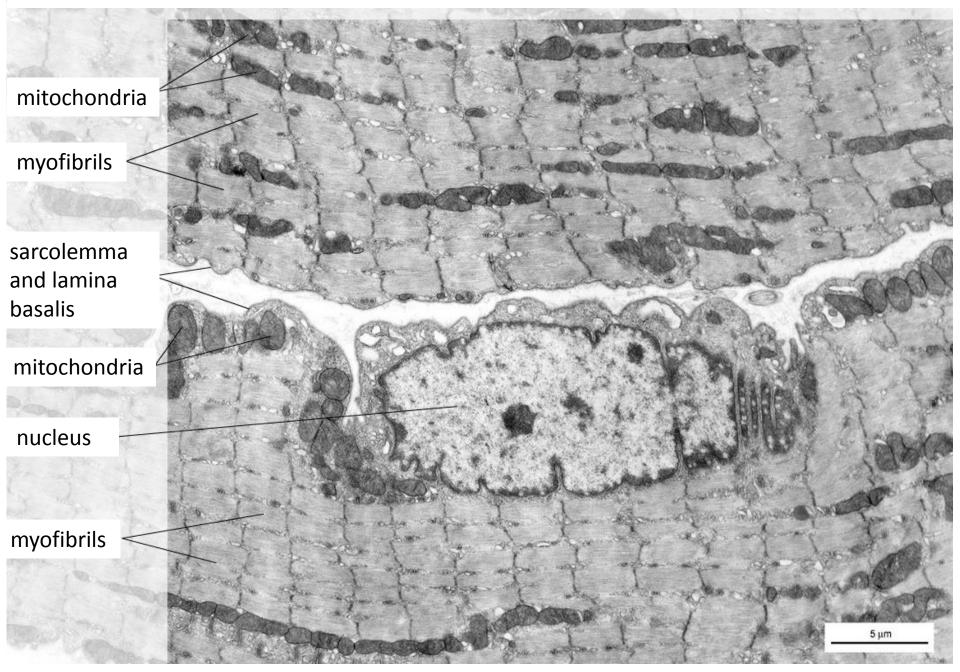

Rhabdomyocyte (TEM)

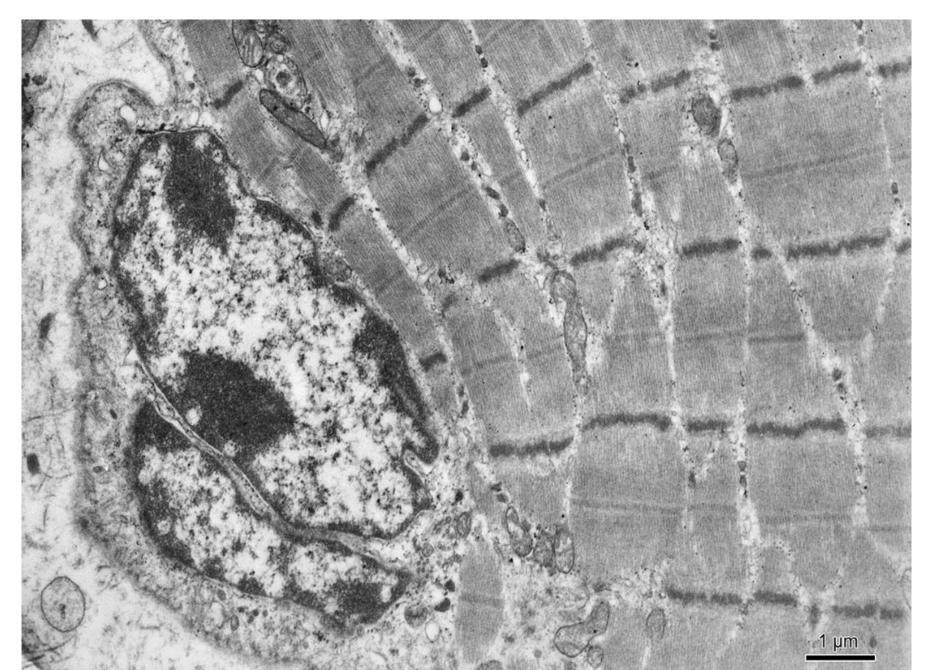

Rhabdomyocyte

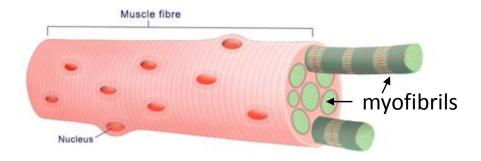

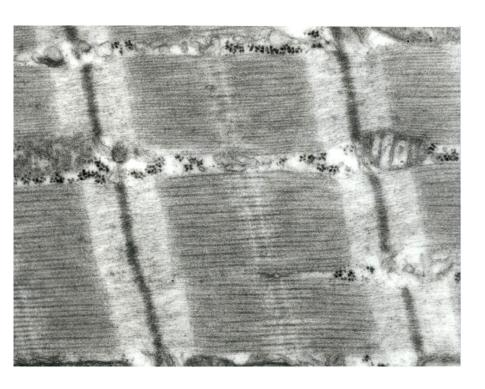

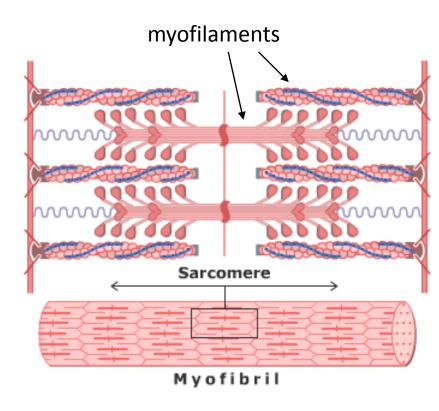

Rhabdomyocyte

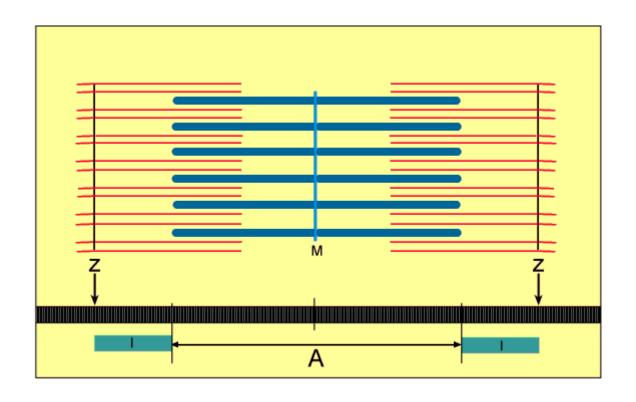

Smooth muscle tissue – Intestinum tenue (HE)

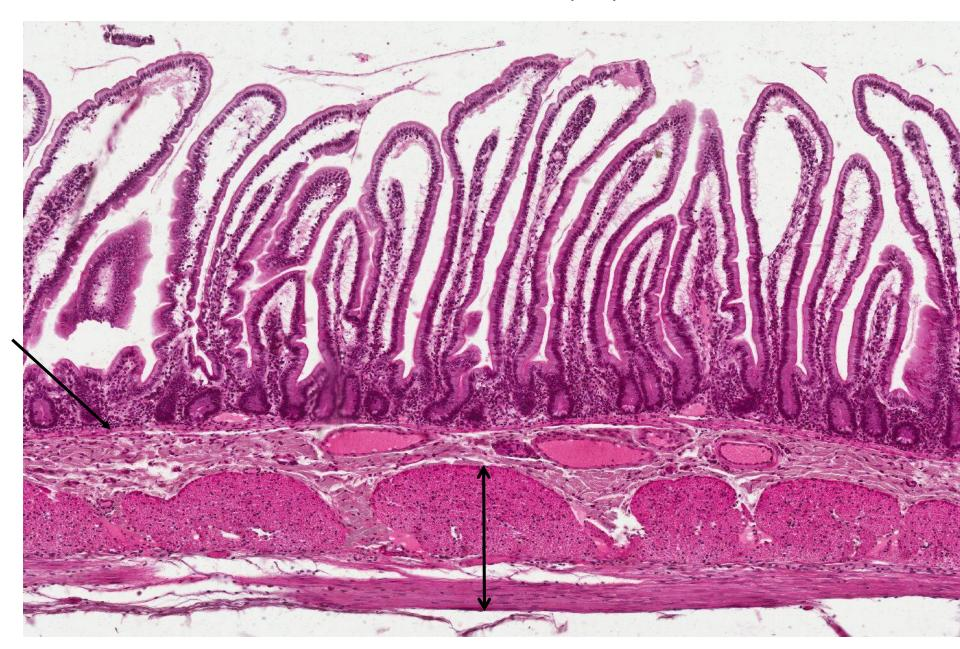

Smooth muscle tissue – Intestinum tenue (HES)

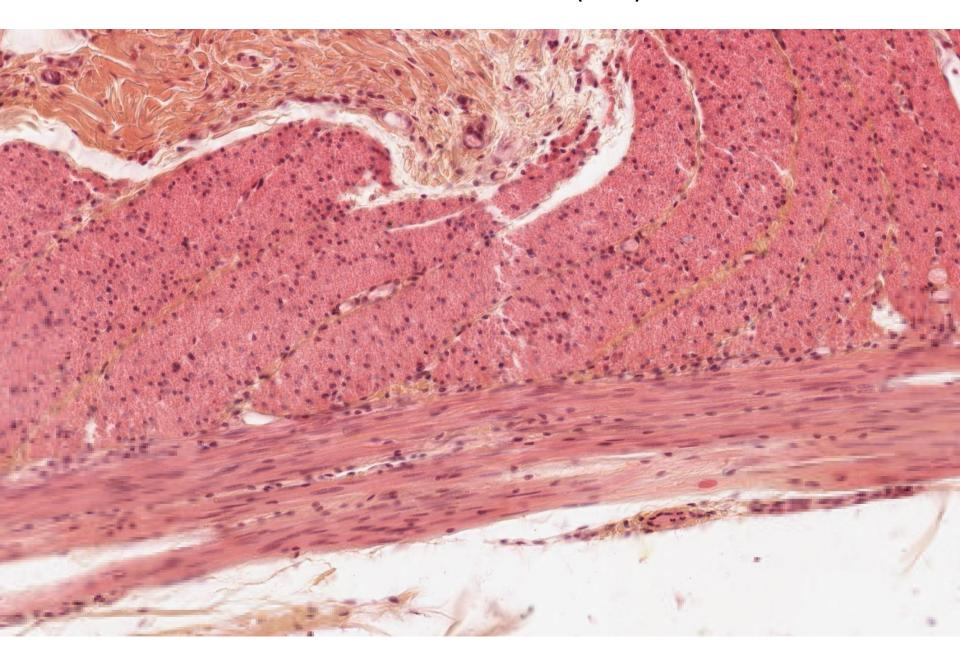

Leiomyocyte (TEM)

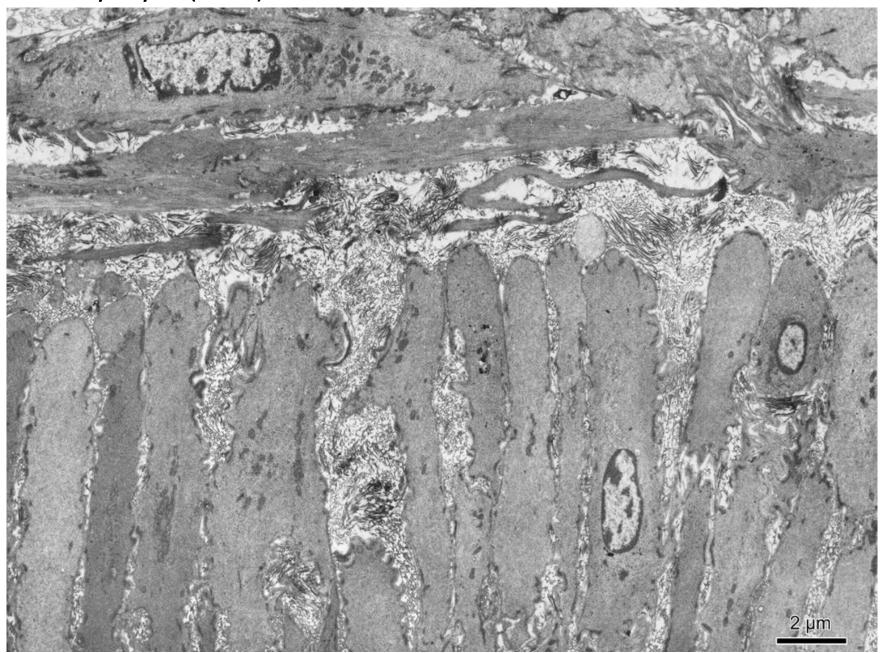

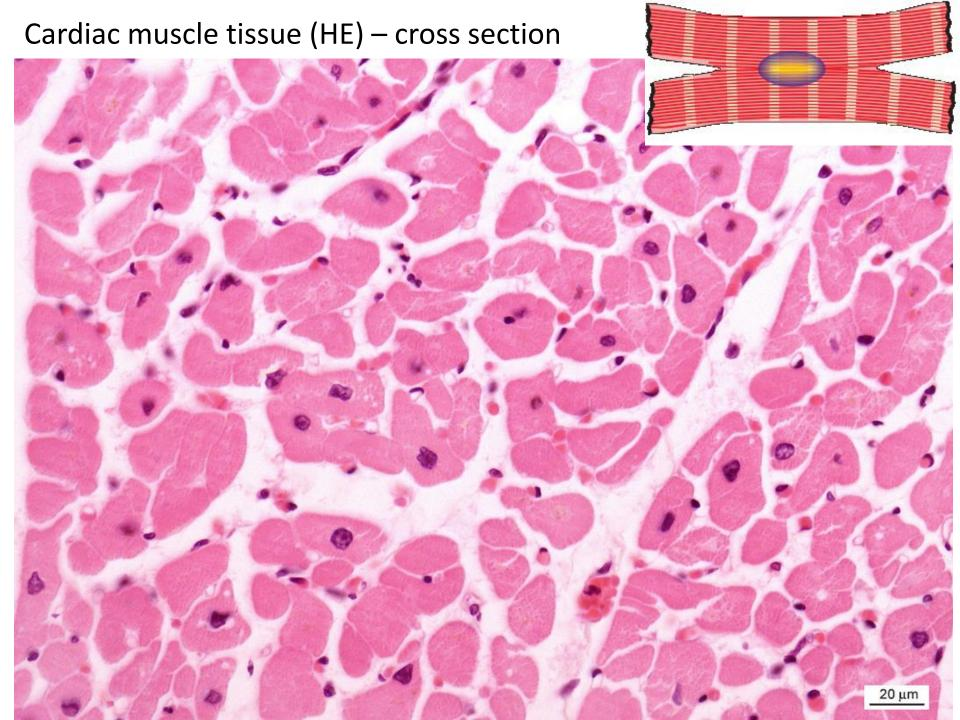

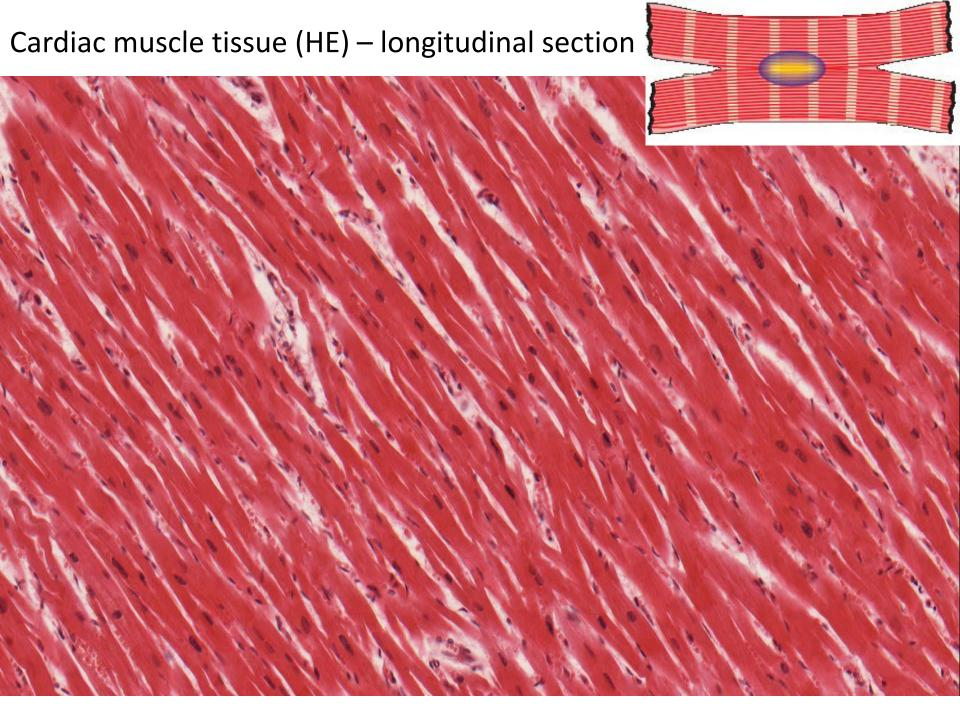

Cardiac muscle tissue (Heidenhein)

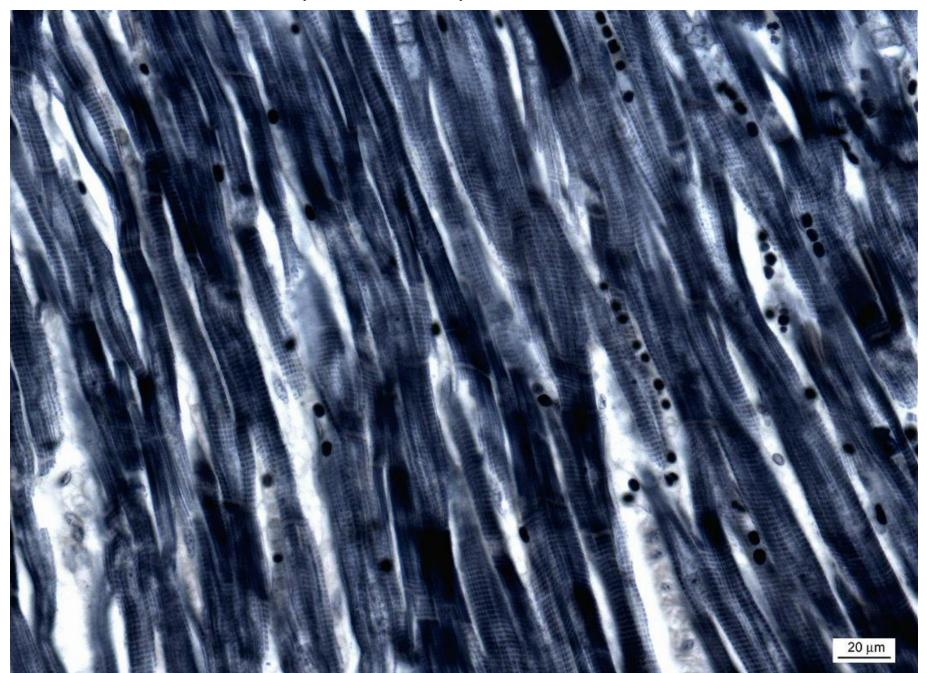

Cardiomyocyte (TEM)

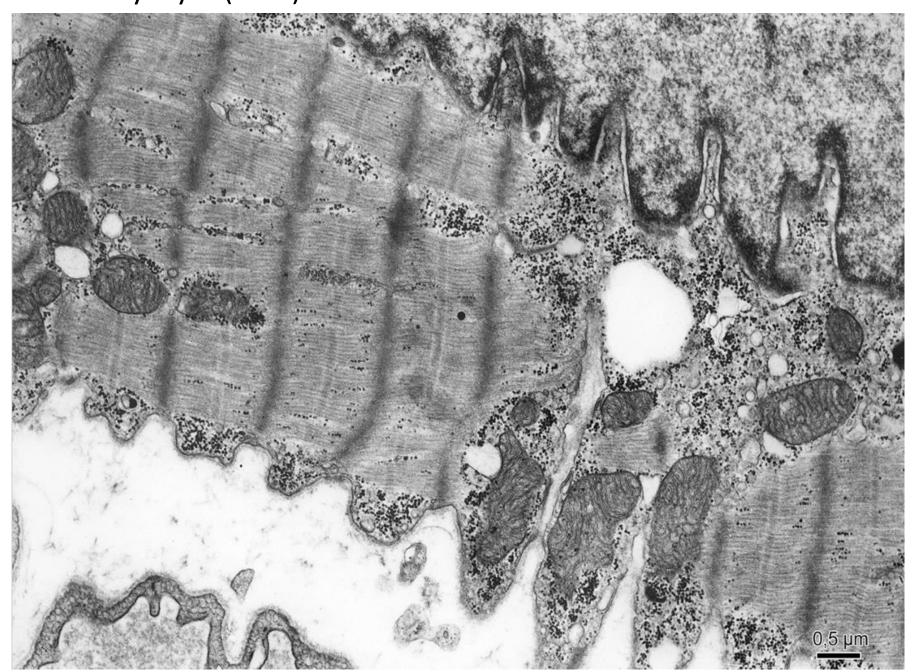

Muscle tissue

Skeletal muscle Cross sections Podélný řez Příčný řez A Cardiac muscle Smooth muscle Intercalated disks

Muscle tissue

Slides:

Skeletal muscle tissue (2. Apex linguae) Smooth muscle tissue (16. Intestinum tenue, 17. Intestinum crassum) Cardiac muscle tissue (64, 65. Myocardium)

Atlas EM:

Rhabdomyocyte (52)

Leiomyocyte (54)

Cardiomyocyte (22, 53)