Osteoarthritis

Z. Rozkydal

Synovial joint

The end of bones
Hyaline cartilage
Ligaments
Joint capsule
Synovial membrane
Synovial fluid

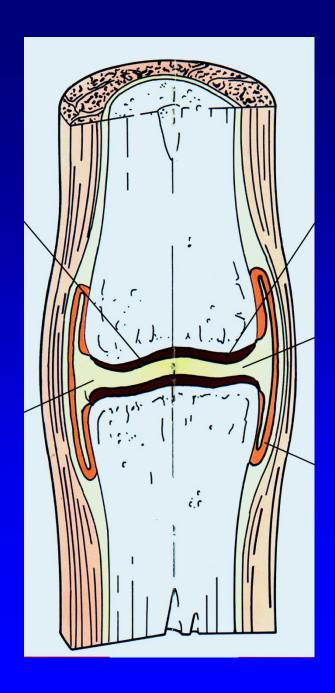

Hyaline cartilage

Chondrocytes

Matrix – intercelullar mass:

Fibrilar structure - collagen

Proteoglycans

Proteins of noncollagen nature

Hyaluronic acid

Water – 70 volume percent

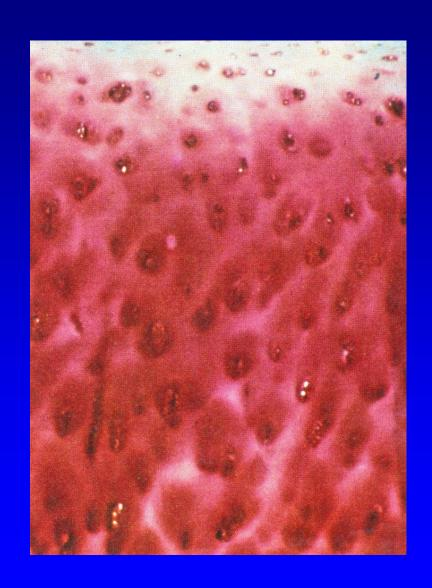

Hyaline cartilage

Chondrocytes- 2 percent of volume

Localised in lacunes of matrix

Isogenetic groups 2-8 cells from one mother cell



Hyaline cartilage - layers

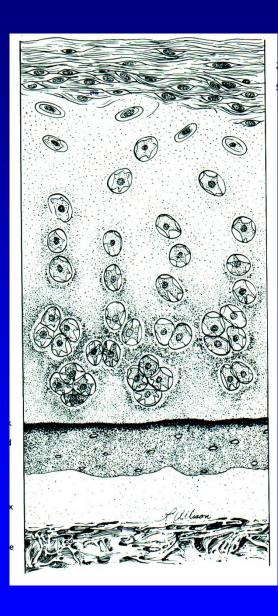

Superficial

Middle

Deep

Zone of calcifying cartilage

Bone

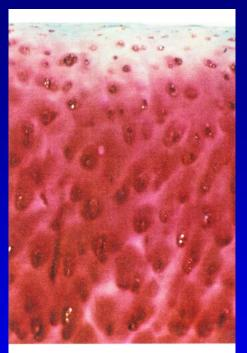

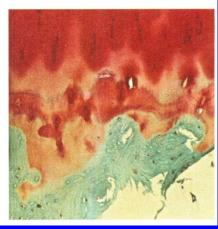

Collagen

Collagen type II (3 alfa-1 chains- 90 %)

Chains form fibrils
Fibrils form a three dimensional network
Paraler to the surface
In deep layers in columns

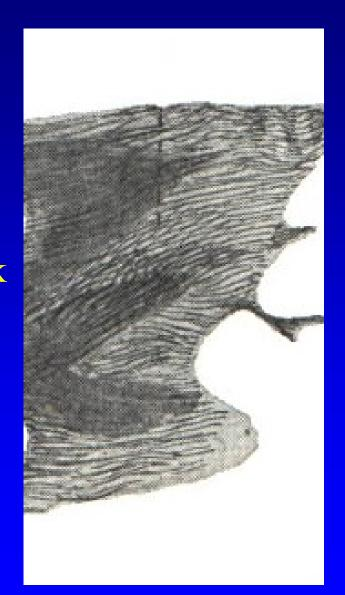

Proteoglycans- PG

They are high hydrophylic - elasticity!!

Large PG - glukosaminoglycans: Chondroitin 6- sulfate Keratansulfate Chondroitin 4- sulfate

Small PG:
Decorin, biglycan
Agrecan – binds on hyaluronic acid
Sulfatan glukosaminoglycan

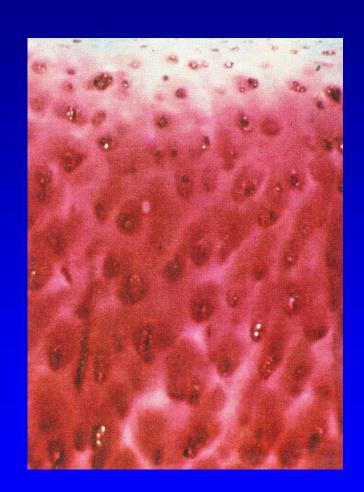

Noncollagen proteins

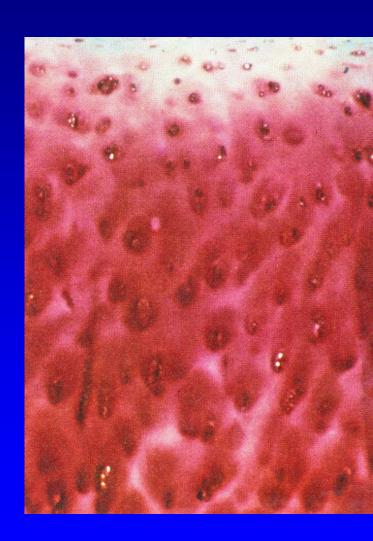

Hyaluronic acid- HA

HA + proteoglycans + collagen - intercelullar mass
Hydrophylic, maintains homeostasis
Responsible for lubrication of the joint
Promotes transport of nutritiens into the cartilage
Gives the cartilage elastic resistance
Gives rheologic properties to synovial fluid

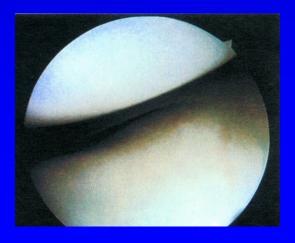

Hyaline cartilage

High volume of water gives resistance in pressure

Condrocytes are nourished from synovial fluid

Cartilage has no vessels and nerves
- low regeneration

The fluid is pushed by movements into the cartilage

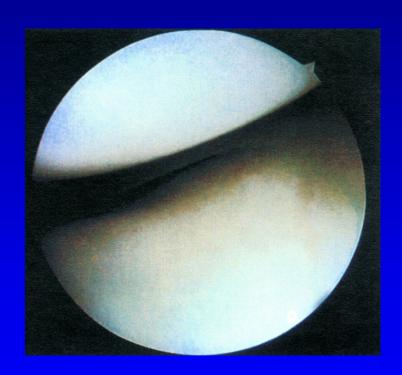

Synovial membrane

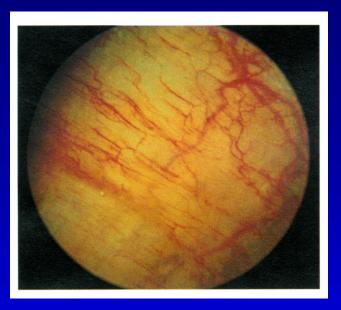

Network of vessels

It contains:

Cells A – macrophages

Cells B – produce hyaluronic acid

Cells C – mixed cells – properties of cells A and B

Synovial fluid

Clear, slight yellowish Viscous

The amount of 0,13-3,5 ml Intracelular pressure: -8 až - 12 ml H₂O

Proteins- only one third of concentration in plasma



Synovial fluid



Cytology: 65/mm³ lymfocytes, monocytes, mononucluears

Mucin = hyaluronic acid and N-acetylglucosamin - gives viscosity

No fibrinogen

Diseases of joints

- Osteoarthrosis deformans
- Rheumatoid arthritis
- Psoriatic arthritis
- Gout
- Ancylosing spondylitis
- Septic arthritis

Dieseases of joints

- Systemic arthritis (lupus erythematodes)
- Haemofilia
- Aseptic necrosis
- Osteochondritis dissecans
- Chondromatosis
- Neurogenic arthropathy
- Pigmented villonodular synovitis

Osteoarthritis

• Degenerative, slow and progressive disease of hyaline cartilage of synovial joint

 All conditions changing the structure and function of hyaline membrane and surrounding tissues lead to osteoarthritis

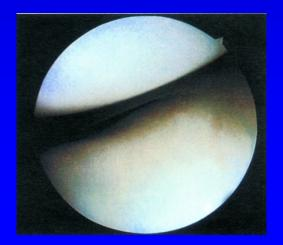

Osteoarthrosis deformans

• Primary (after 40 years of age)

• Secondary – the cause is known

Osteoarthrosis

- 15 percent of the population
- 50 percent of people above 65 years
- 80 percent of people above 75 years

Primary O.A.

Begins over 40 y.
Small joint in hands
Cervical and lumbar spine
Hip and knee joints

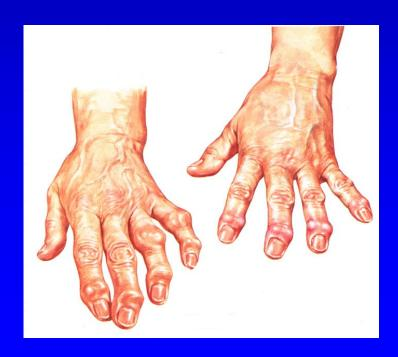

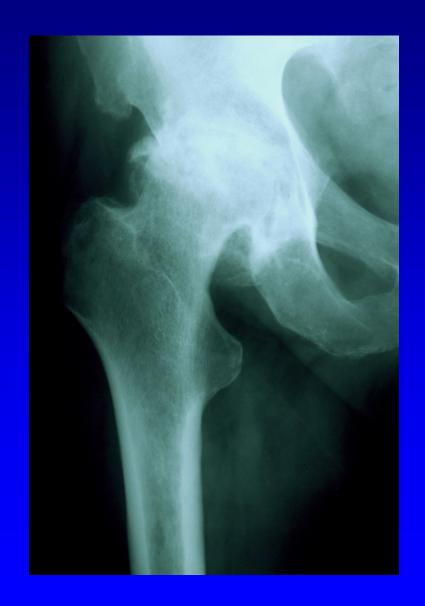

Secondary O.A.

- 1. Mechanical factors (DDH, Perthes disease, aseptic necrosis, slipped femoral epiphysis, condition after fractures)
- 2. Metabolic disorders (ochronosis, gout, chondrocalcinosis, Gaucher disease)
- 3. Hormonal disorders (acromegaly, diabetes m.)
- 4. Haemofilia
- 5. Inflamated disorders (septic artritis, R.A.)

DDH- developmental dysplasia of the hip joint

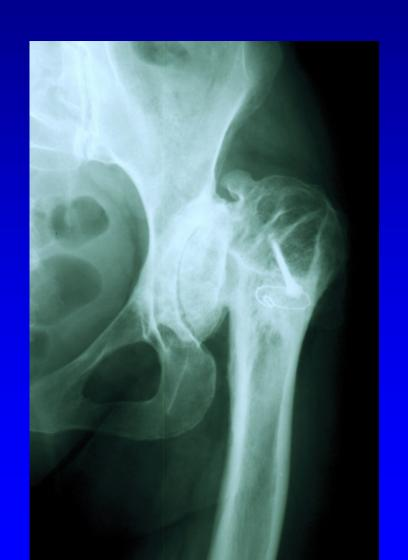

Condition after Perthes disease

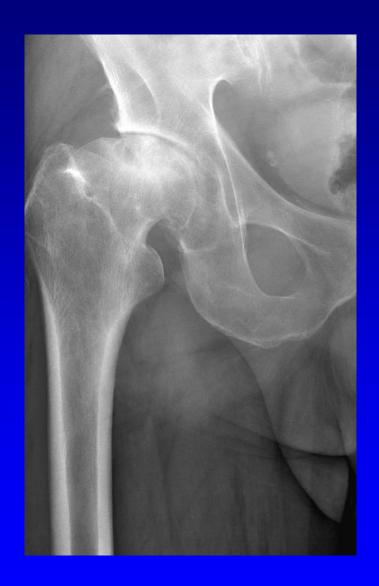

Obr. 8

Idiopatic necrosis of the femoral head

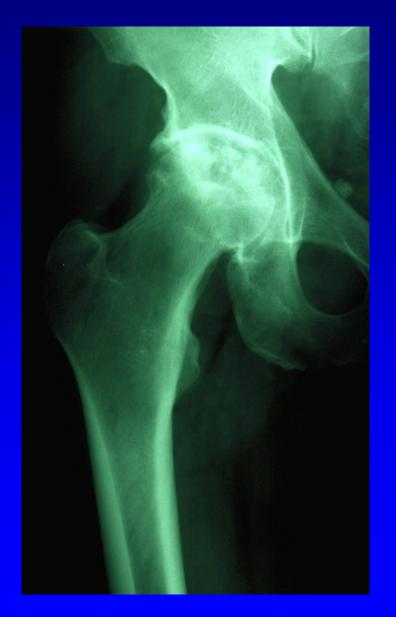

Necrosis after femoral neck fracture

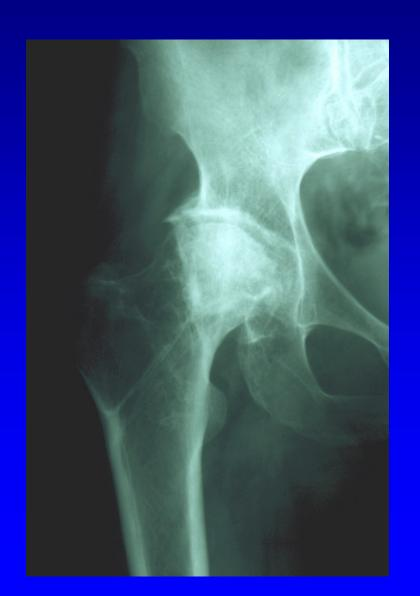

Rheumatoid artritis

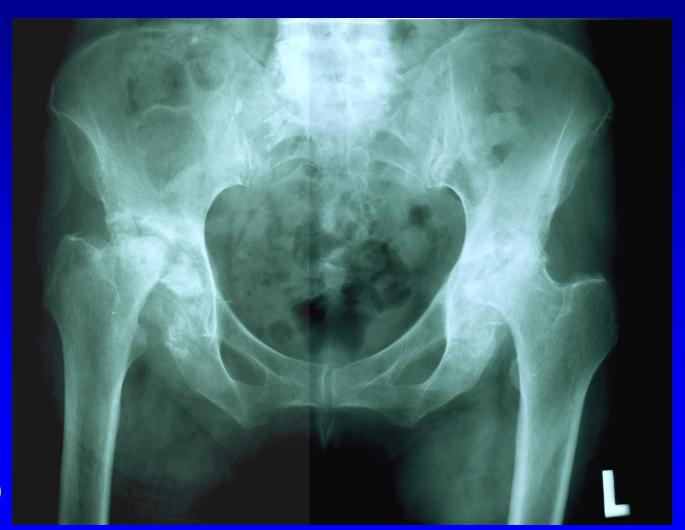

Obr. 10

Ancylosing spondylitis - hip joint

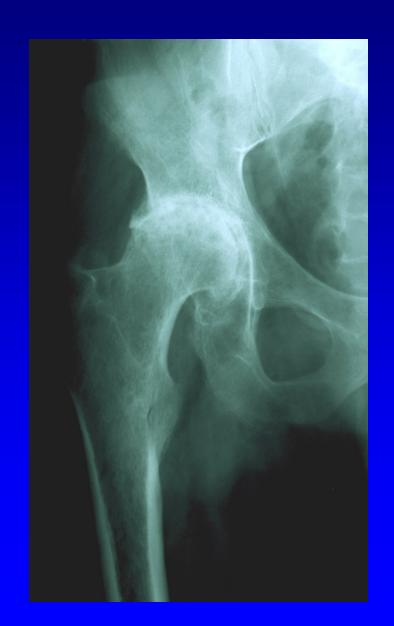

Obr. 11

Ancylosing spondylitis

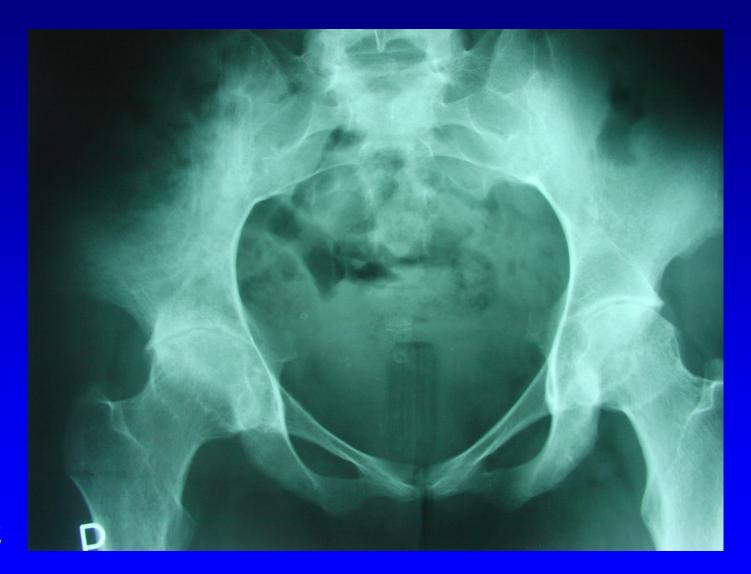

Obr. 12

Septic arthritis

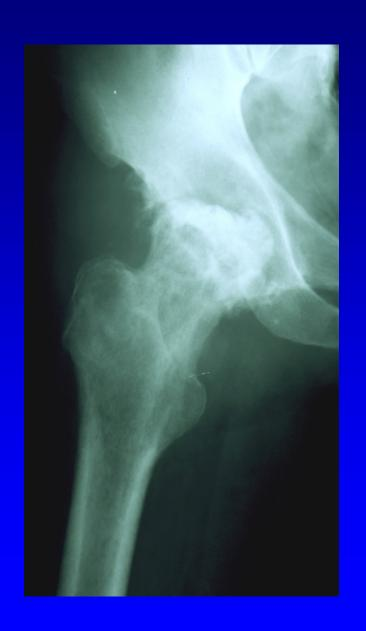

Obr. 13

Risk factors

Age over 50 years

Obesity

Mutation of gene for procollagen II (COL2A1)

Autosomal gene for Heberden's nodes is dominant in female and recessive in male

Female are involved twice oft than male
- after 55 years – postmenopausal defecit of
estrogens - O.A. is more often

Mechanical O.A.

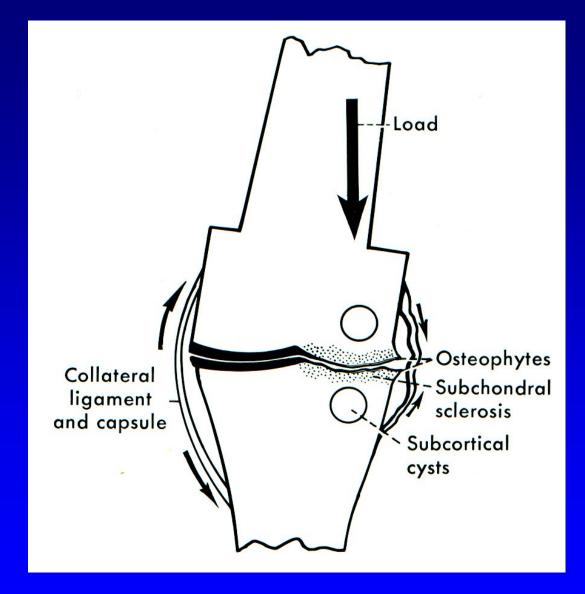

Macroscopis changes

Cartilage is matte, soft, yellowish, fibrilations

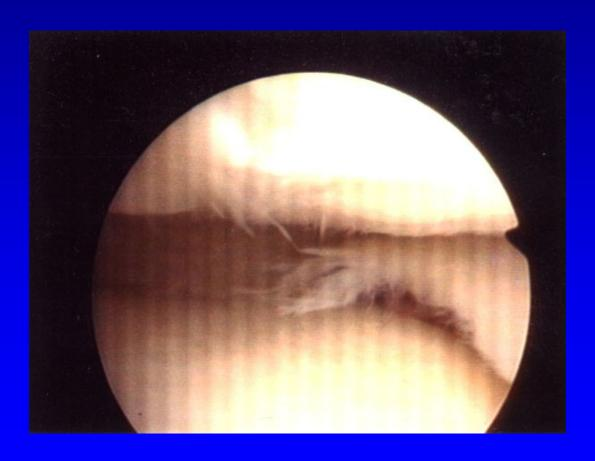

Obr. 15

Ulcers, defects

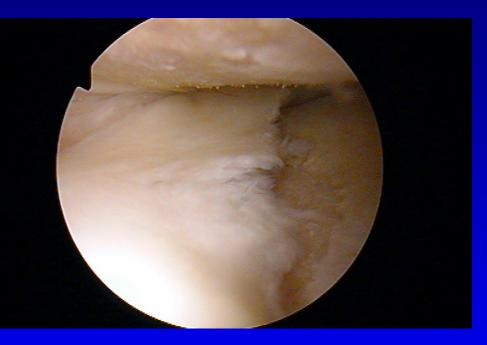

Obr. 16

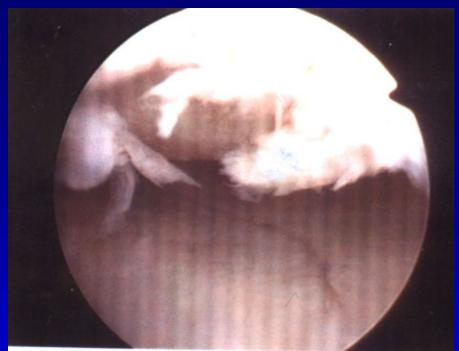

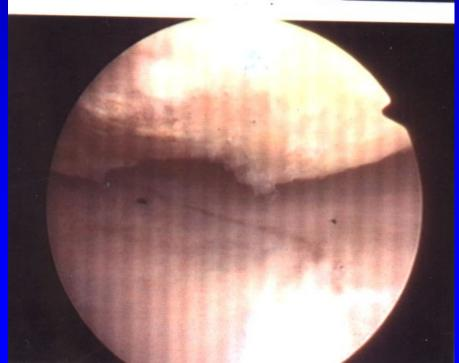

Subchondral bone is sclerotic

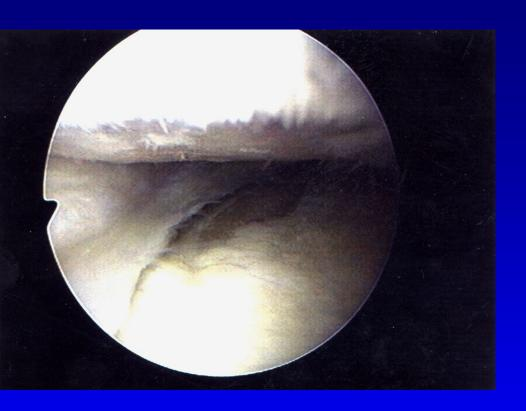

Obr. 18

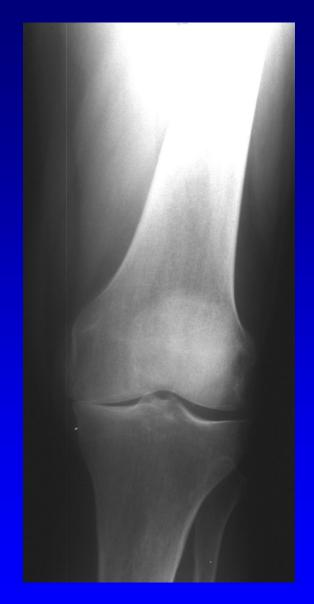

Obr. 19

Macroscopic changes

Subchondral cysts

Osteophytes

Narrowing of cartilage

Hypertrophic synovial membrane

Loose bodies

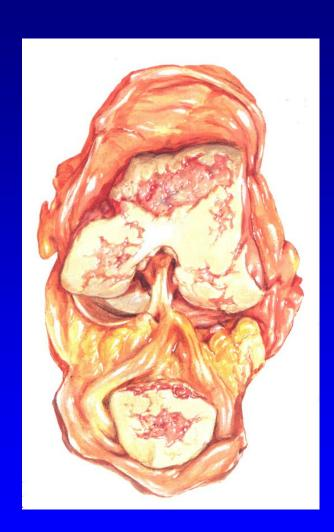

Condrocytes make clusters in 10-20
Irregularities of the surface
Lamina splendens is absent, fibrilations
Fissures, defects of cartilage
Collagen network is disturbed

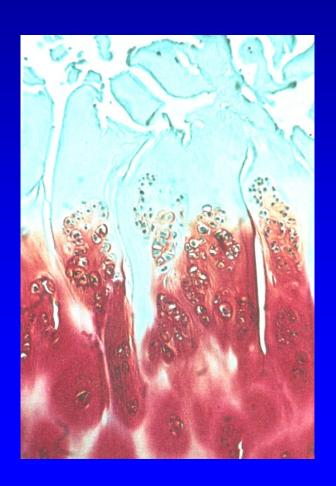

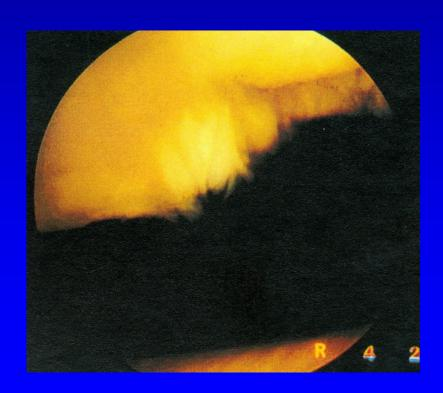

Biochemical changes

Higher amount of water
Synthesis of PG is higher
Loss of proteoglycans is high
Chondroitin 6 sulfate - less
Ketaransulfate- less
Condroitin 4 sulfate is higher

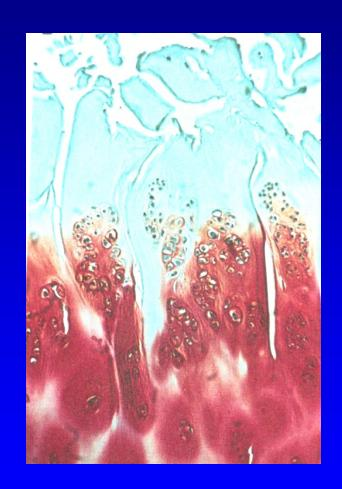

Clinical symptoms

- Pain, mild, in weather changes, later is higher Stiffness
- Effusion, synovitis
- Limping, difficultis in standing and walking
- Muscle atrophy, joint contracture
- Malalignment

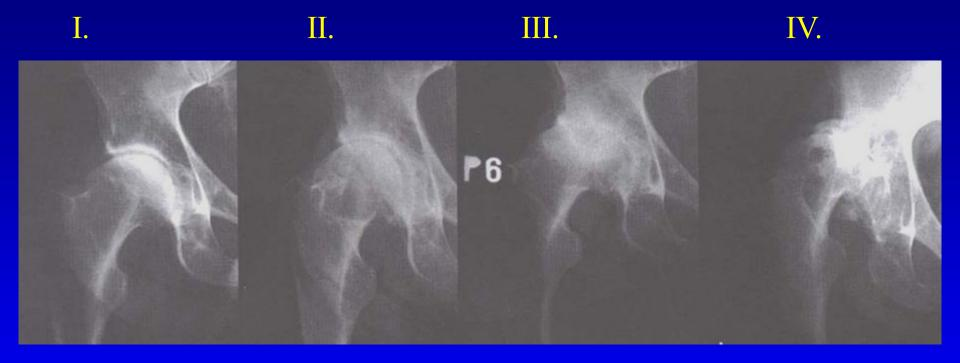

Kellgren- Lawrence classification I- IV.

Chondropathy

- 1 Softening and swelling
- 2 Fragmentation and fissures up to 1,3 cm
- 3 Fragmentation and fissures above 1,3 cm
- 4 Erosions up to subchondral bone

Chondropathy I. st.

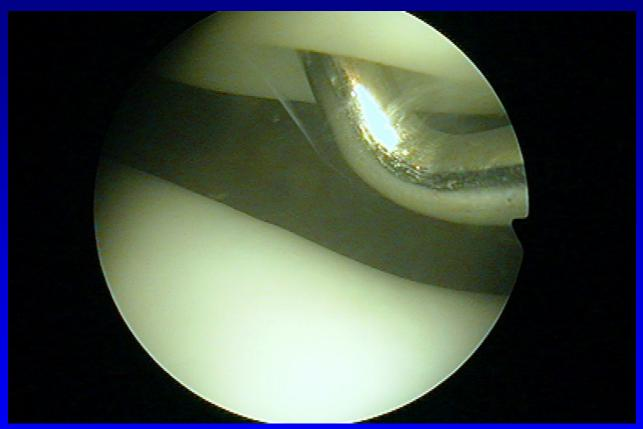

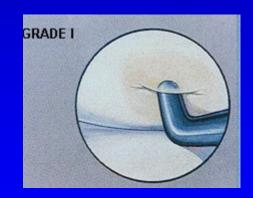

Chondromalatia- soft cartilage

Chondropathy II. st.

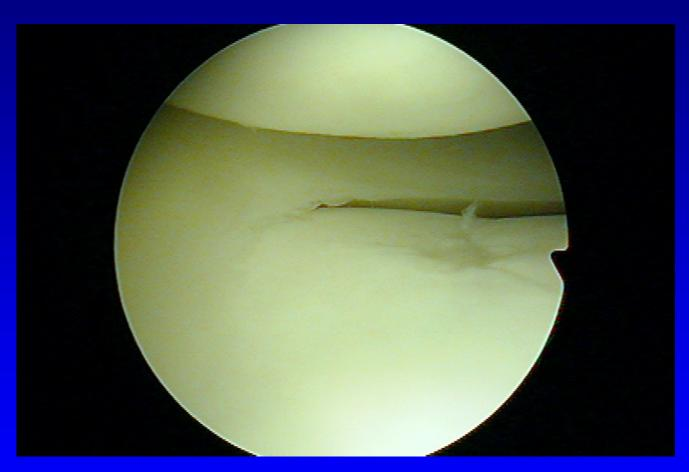

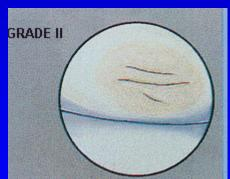

Fissures in the cartilage

Chondropathy III. st.

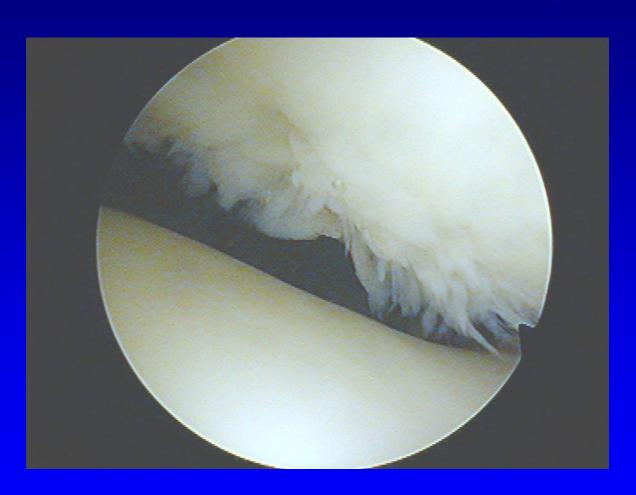

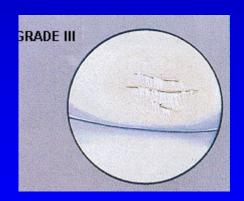

Fibrilation-,, crab meet"

Chondropathy IV. st.

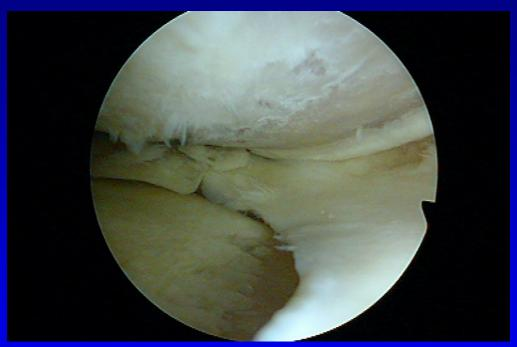

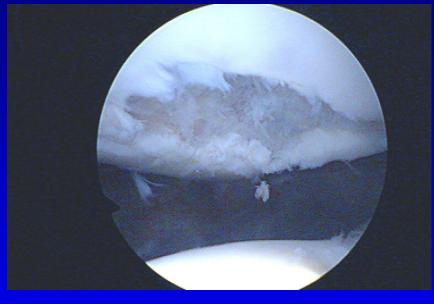

Defects to subchondral bone

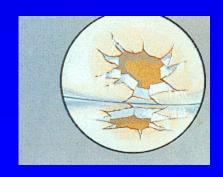

Conservative treatment

Change of life style
Low weightbearing
Loss of overweight
Crutches, sticks
Physioterapy
Physical therapy

Conservative treatment

Analgetics nonopioid (paracetamol)

Analgetics opioid (tramadol, codein,)

Nonsteroidal antiinflammatory drugs (NSAID)

NSAID

Inhibitors of cyclooxygenase 1 COX - 1 inhibitors

Ibuprofen indometacin piroxicam naproxen diclofenac tiaprofenic acid

NSAID

Inhibitors of cyclooxygenase - 2 COX 2 inhibitors

Preferred: meloxicam (Movalis, Recoxa)

nimesulid (Aulin, Coxtral, Nimesil)

Selective: celecoxib (Aclexa)

rofecoxib

SYSADOA

- Symptomatic, slow acting, antiinflamatory drugs (chondroprotectives)

Slowly acting
Long lasting efect
Stimulation of PG and collagen
Inhibition of catabolic enzymes

SYSADOA

1. systemic: glucosamin sulfate chondroitin sulfate diacerein ASU piascledine

2. local: hyaluronic acid

Combined drugs + collagen

SYSADOA local

- viscosuplementation

Hyalgan

Synvisc

Synovial

Monovisc

Hyaline

Renehavis

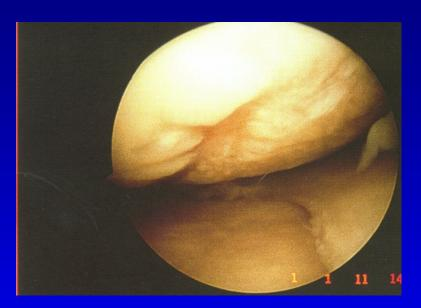

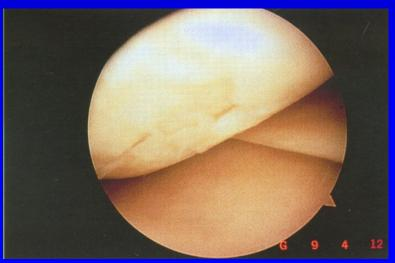

Local corticosteroids

Diprophos
Depo-Medrol

They influence synovitis
Do not stop progression of O.A.
Synthetic activity of chondrocytes is lower
The amount of chondrocytes and PG is lower

Recommended treatment

Paracetamol- up to 4 g per day

NSA - + inhibitors of proton pump (omeprazol)

Chondroprotectives

Hyaluronic acid

Local corticosteroids

Pain department- in a case we can not do surgery

Other options

PRP- platelets rich plasma

ACP- autologous conditioned serum- Orthokine

Mesenchymal stem cells?

Operative treatment

Preventive surgery

- correct treatment of intraarticular fractures
- correct treatment of ligament injuries
- correct treatment of dislocations
- correct treatment of menical lesions
- treatment of chondromalatia
- removal of loose bodies

Operative treatment

Preventive surgery

- Correction of malalignment- osteotomy
- Acetabuloplasty, shelf plasty
- Replacement of cruciate ligaments
- synovectomy, debridement, shaving

Operative treatment

Resection arthroplasty – op. sec. Keller op. sec. Girdlestone

Arthrodesis

Total joint replacement

Options for localised chondral defects

Shaving and drilling

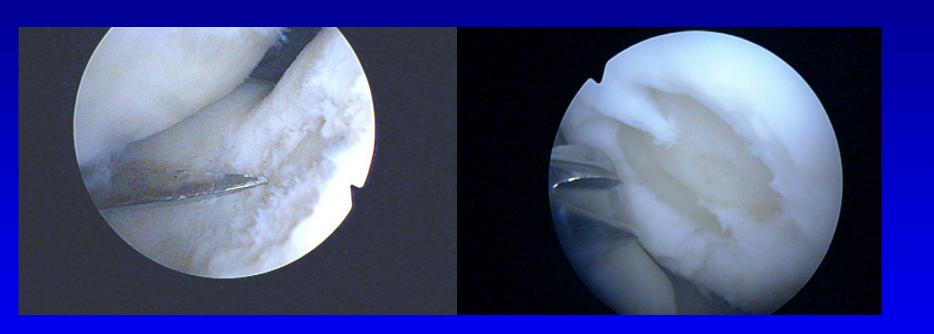

Drilling

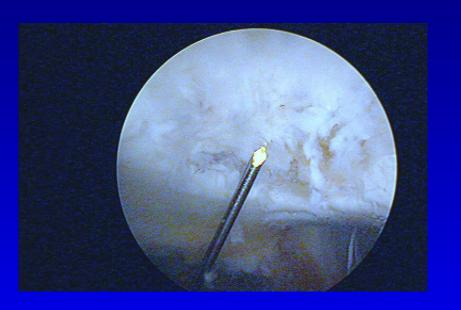

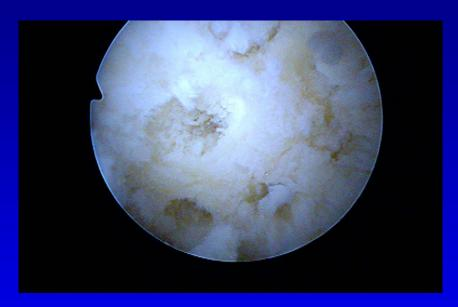

Abrasion chondroplasty

Curretage Shaver

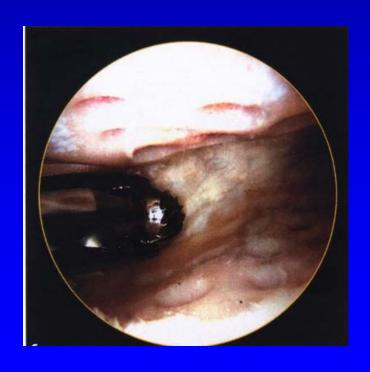

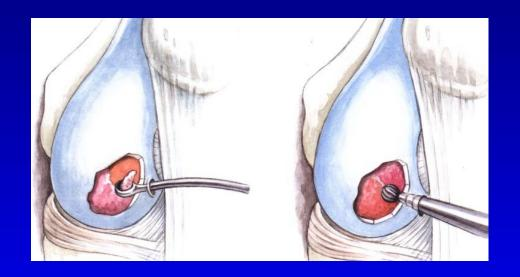

Microfractures

Perforation of subchondral bone - slight bleeding Steadman, J.R., 1999

Multipotent stem cells into the defecfts
The aim- to create fibrocartilago

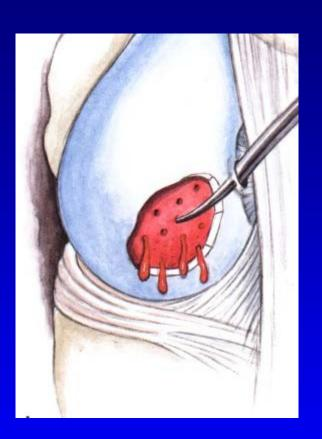

Microfractures

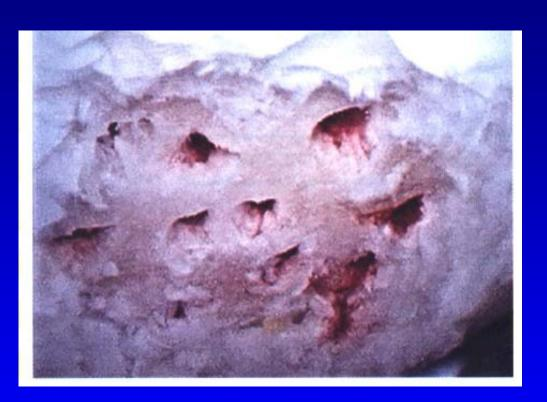

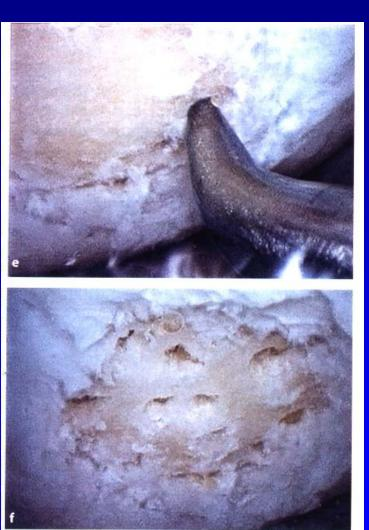

Osteochondral autograft transfer- OAT Mosaicplasty

Hangody, L., 1992 Defects up to 2 - 4 cm²

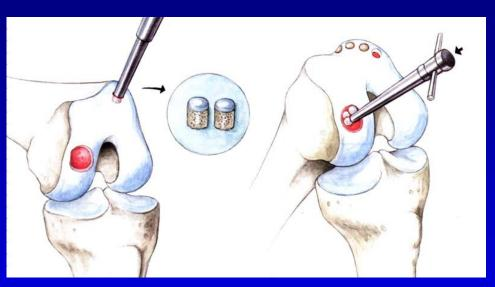

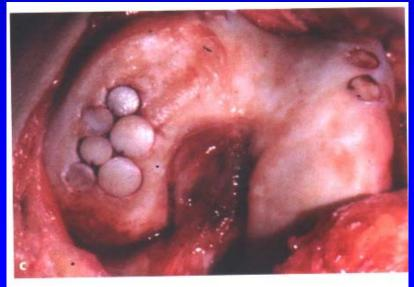

OAT

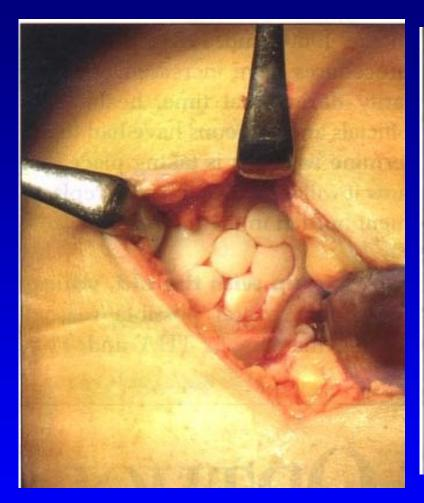

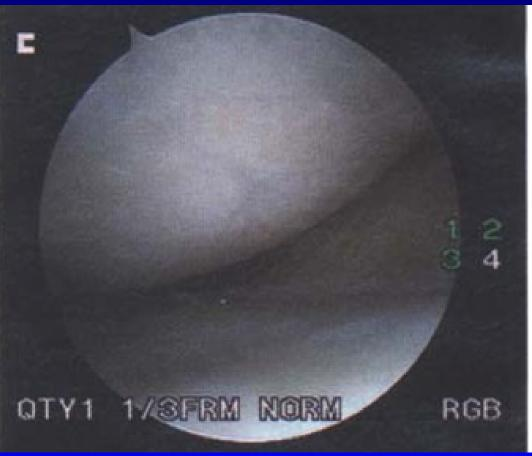

4 years after surgery

ACI – autologous chondrocyte implantation

Transplantation of autologous chondrocytes into defects of cartilage Chondrocytes in suspension under periostal layer

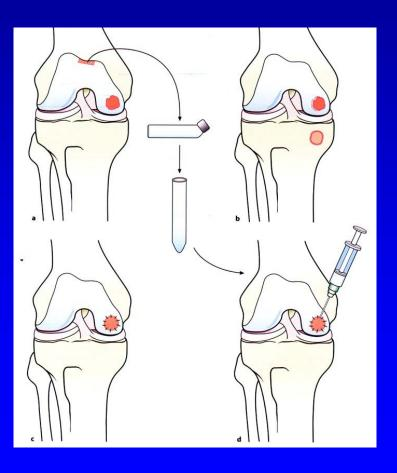



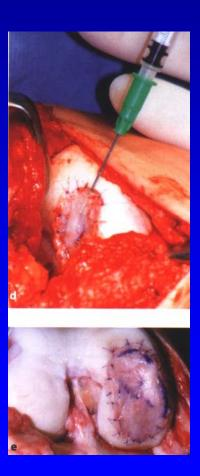

Hyalografts and chondrografts

Scaffolds- HyaloFast, Chondrotissue...

Biodegradable

Matrix for stem cells from bone marrow after drilling or from serum

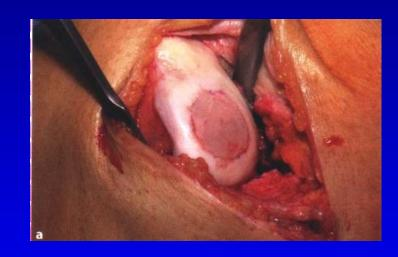

Collagen scaffolds

HyaloFast- scaffold

Polymer of HA

No special fixation

Scaffold serves for maintaining of stem cells from bone marrow

Supports viable cells

Fills the defects of hyaline cartilage

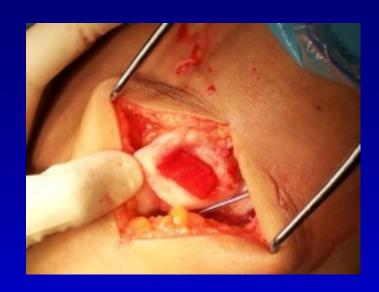

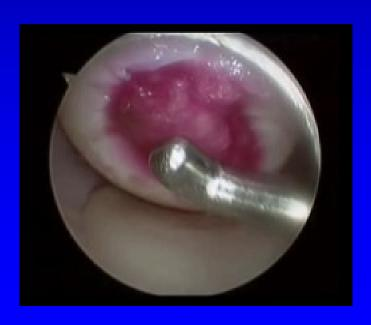

Diferential diagnosis

Rheumatoid arthritis Ancylosing spondylitis Psoriatic arthritis Septic arthritis Haemofilic arthropathy Gout Chondrocalcinosis Neurogenic arthropathy

Neurogenic arthropathy

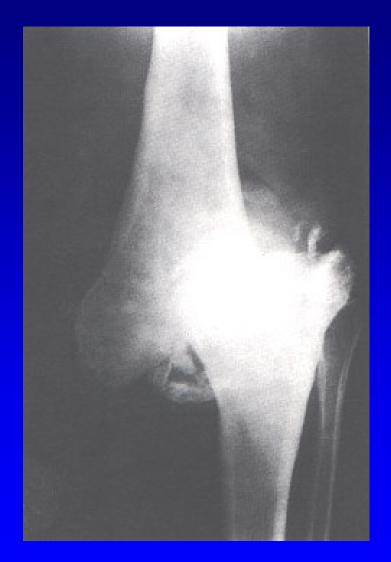

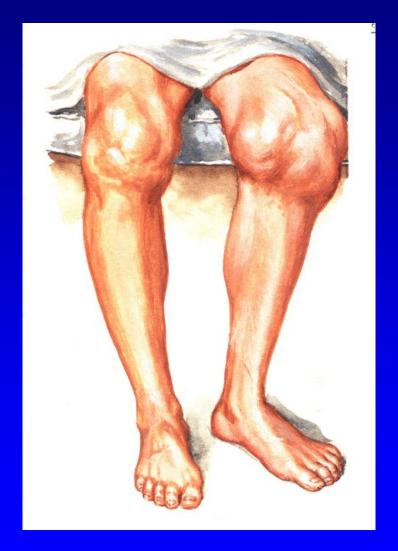

Obr. 30 Obr. 31

Neurogenic arthropathy

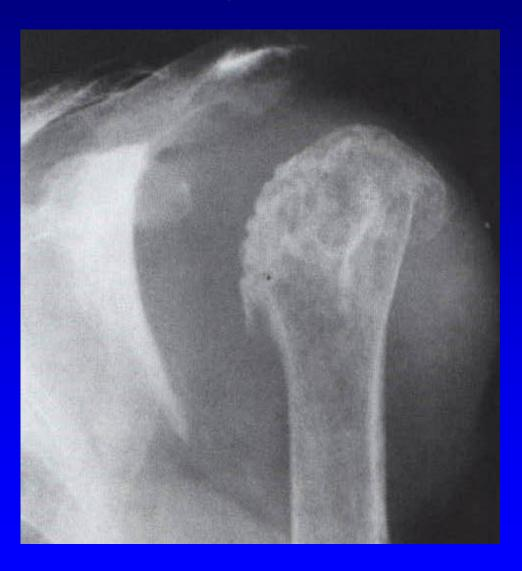

R.A.

- R.A.
- Juvenile R.A.
 - Still's disease

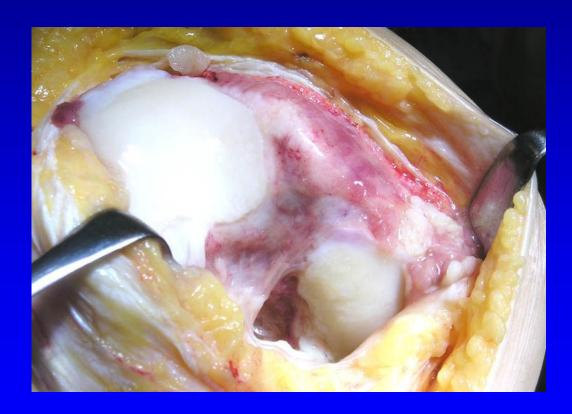

Gout

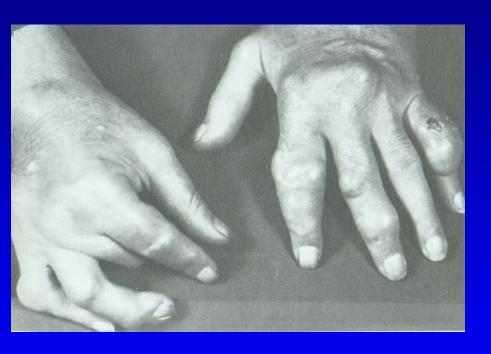

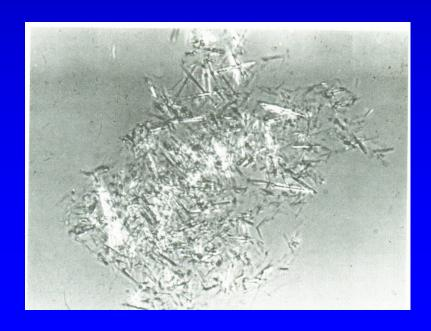

Chondrocalcinosis

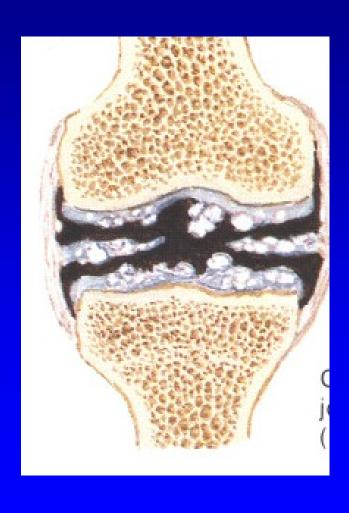

Synovial chondromatosis

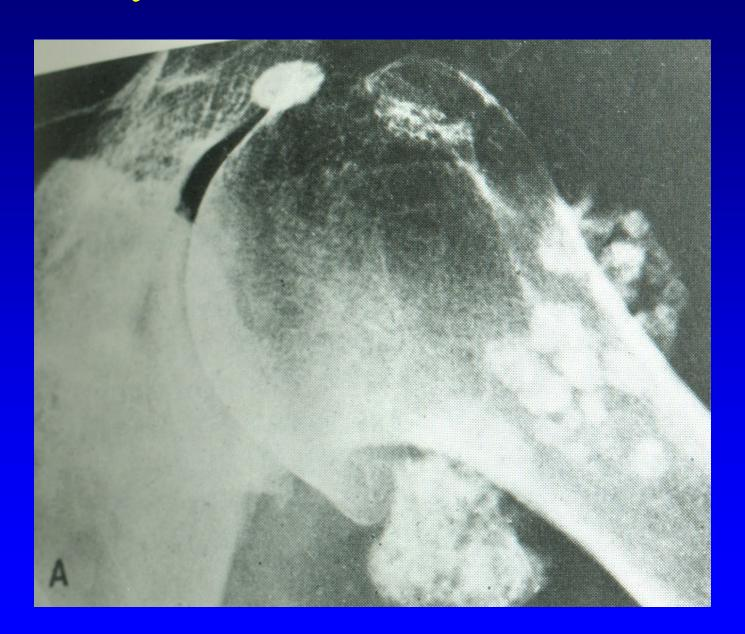

Septic arthritis

