

Epithelial tissue

Petr Vaňhara, PhD

Dept. Histology & Embryology, Faculty of Medicine MU

pvanhara@med.muni.cz

Contemporary tissue classification

Based on morphology and function:

Epithelium

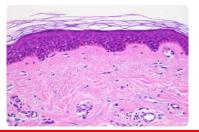

Continual, avascular layers of cells with different function, oriented to open space, with specific junctions and minimum of ECM and intercellular space.

Derivates of all three germ layers

Muscle



Myofibrils → contraction

Mesoderm – skeletal muscle, myocard, mesenchyme

– smooth muscles

Rarely ectoderm (eg. m. sphincter, m. dilatator pupillae)

Nerve

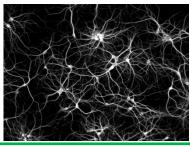

Neurons and neuroglia Reception and transmission of electric signals Ectoderm, rarely mesoderm (microglia)

Connective

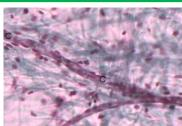

Dominant extracellular matrix Connective tissue, cartilage, bone... Mesenchyme



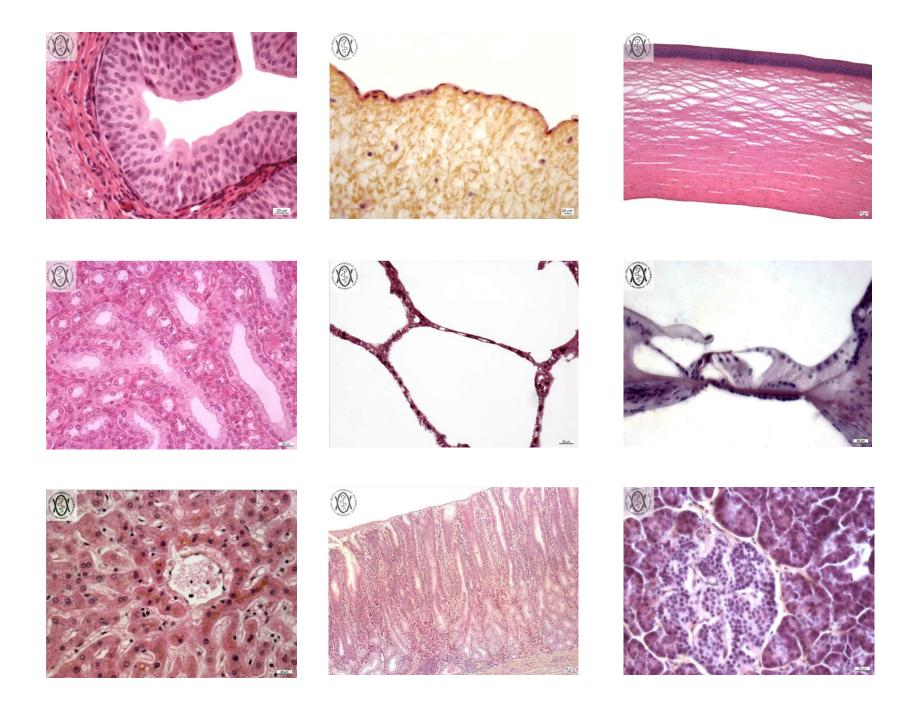

General characteristics of epithelial tissue

- Avascular (without blood supply) nutrition by diffusion from a highly vascular and innervated area of loose connective tissue (*lamina propria*) just below the basement membrane
- Highly cellular cohesive sheet or groups of cells with no or little extracellular matrix
- Typical morphology and cell connections

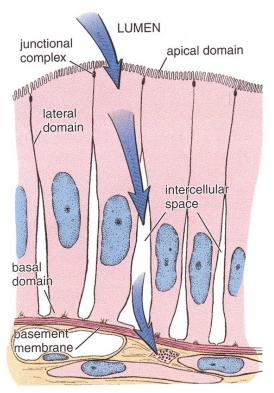

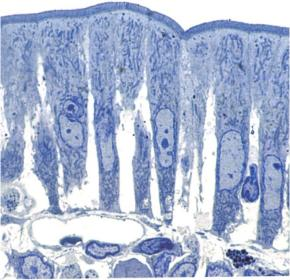

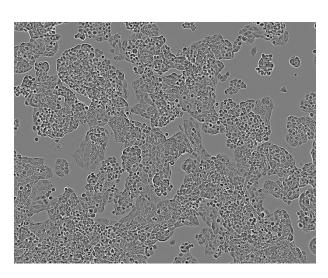

Hallmarks of typical epithelial cell

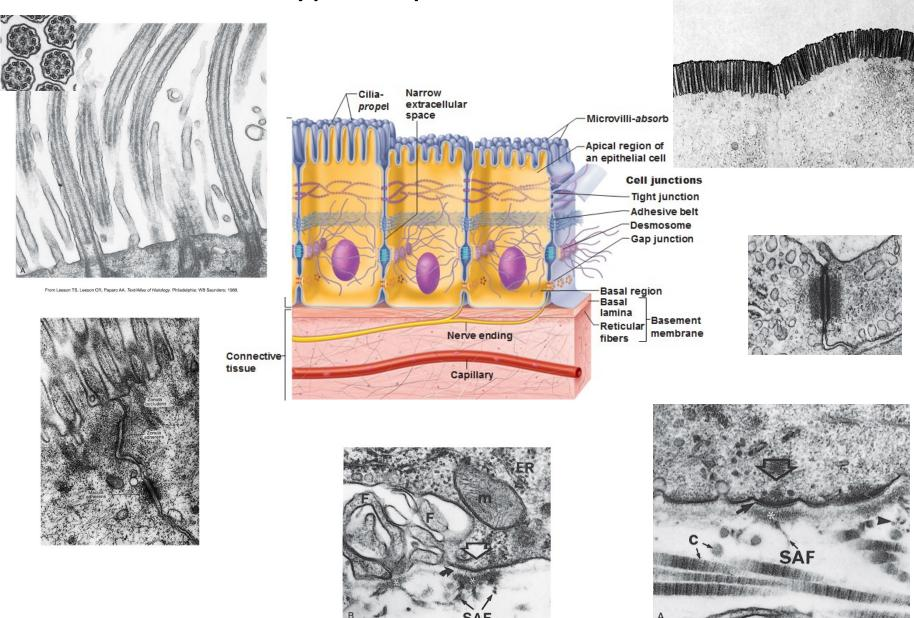

Basement membrane

- Attachment of epithelium to underlying tissues
- Selective filter barrier between epithelial and connective tissue
- Communication, differentiation

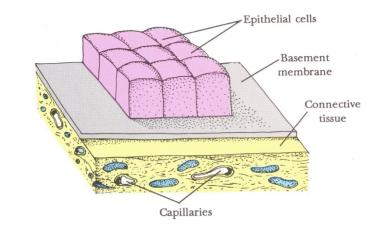

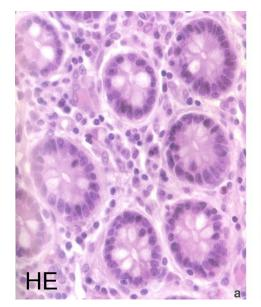

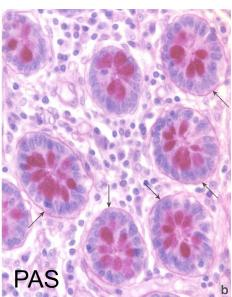

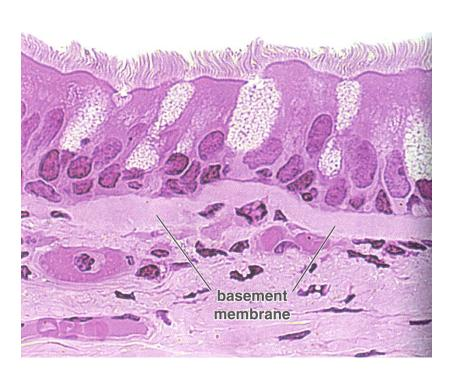

Basal lamina vs. basement membrane

- 50-100nm
- Glycosaminoglycans heparansulfate
- Laminin, collagen III, IV, VI,
- Nidogen/entactin
- Perlecan
- Proteoglycans

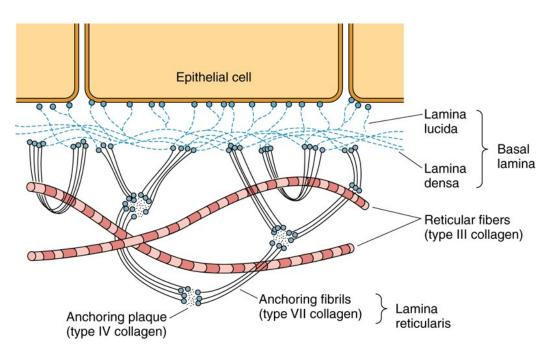

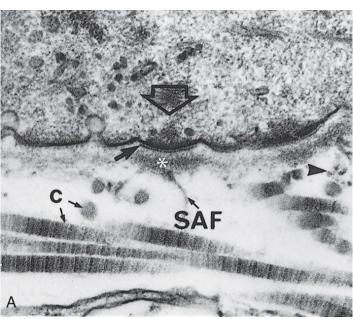

Architecture of basement membrane

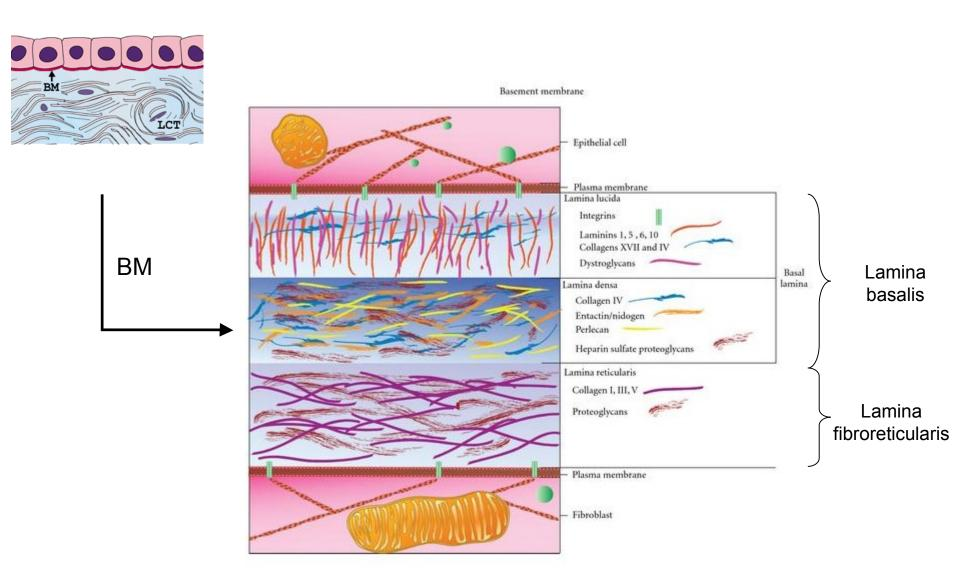

Modifications of basement membrane architecture

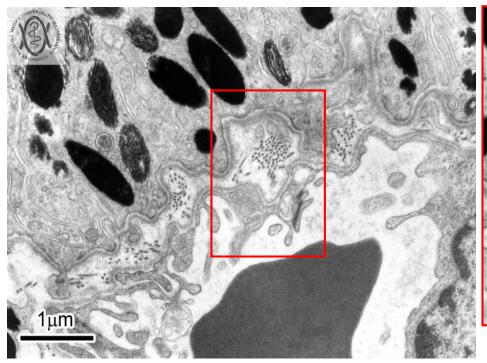

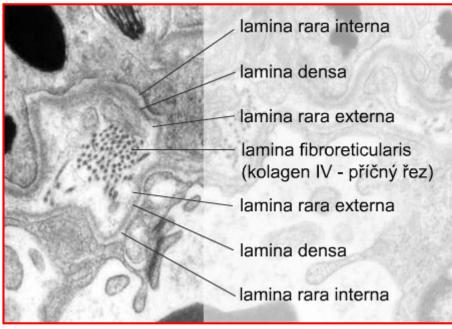

- Two basic layers
 - lamina basalis
 - lamina densa,
 - lamina rara ext. et int.
 - lamina fibroreticularis

- Tissue specific modifications
- Descemet membrane (cornea)
- Glomerular BM (Bowman's capsule)
- Part of Bruch's membran of retina

...

Basement membrane in corpusculum renis

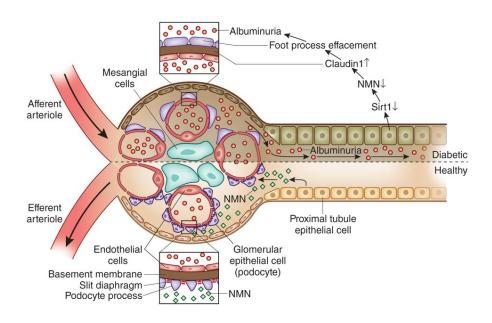

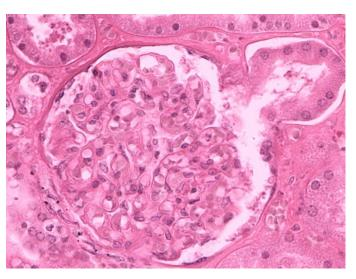

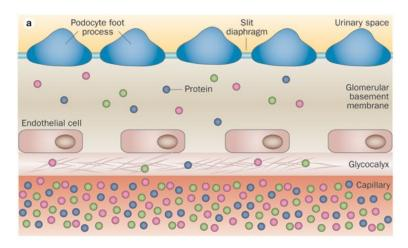

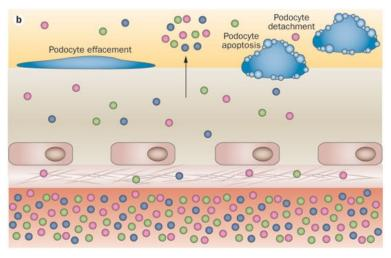

Basement membrane in corpusculum renis

Clinical correlations – Membranous glomerulonefritis

- circulationg Abs bind to BM of capillary wall
- complement (C5b-C9) attacks glomerular endothelial cells
- filtation barrier compromised
- proteinuria, edema, hematouria, renal failure

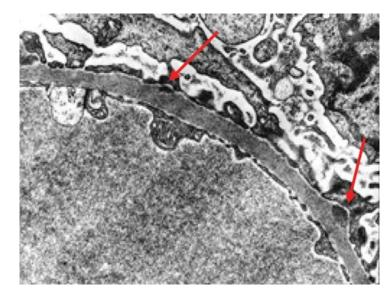

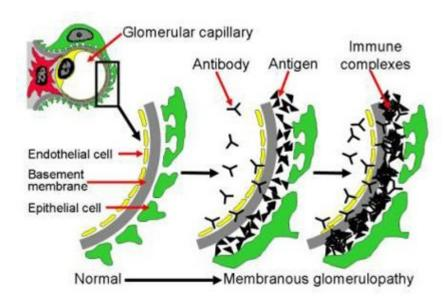

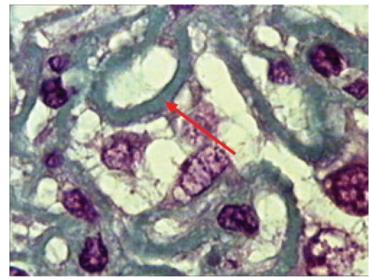

Embryonic origin of epithelial tissues

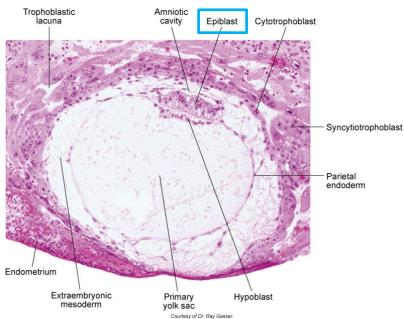

Fig. 5-3. Digital photomicrograph of a 12-day human embryo (Carnegie No. 7700) taken just as implantation within the endometrium is completed.

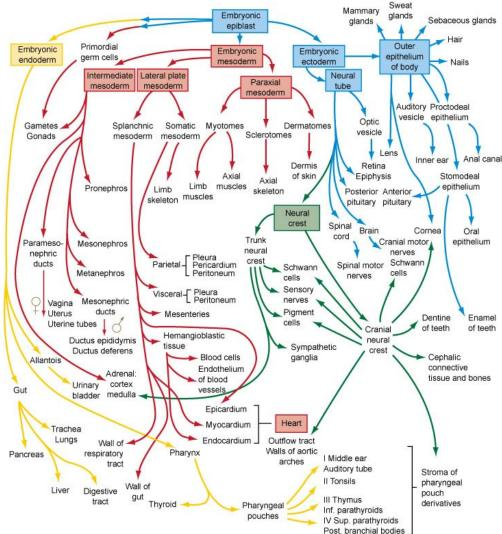

Fig. 6-27. Flow chart showing the formation of the organs and tissues of the embryo from the fundamental germ layers. The *arrows* are color-coded according to the germ layer of origin of the structure (see Fig. 4-1 for color code).

Copyright © 2014 by Saunders, an imprint of Elsevier Inc.

Embryonic origin of epithelial tissues

derived from all three germ layers

Germ layer	Epithelial derivatives
Ectoderm	 Epidermis (stratified squamous keratinized epithelium) Sweat glands and ducts (simple and stratified cuboidal epithelium) Oral cavity, vagina, anal canal (stratified squamous non-keratinized epithelium)
Mesoderm	 Endothelium of blood vessels (simple squamous epithelium) Mesothelium of body cavities (simple squamous epithelium) Urinary and reproductive passages (transitional, pseudostratified and stratified columnar epithelium, simple cuboidal and columnar epithelium)
Endoderm	 Esophagus (stratified squamous non-keratinized epithelium) GIT (simple columnar epithelium) Gall bladder (simple columnar epithelium) Solid glands (liver, pancreas) Respiratory passages (ciliated pseudostratified columnar epithelium, ciliated simple columnar epithelium, cuboidal, squamous)

Classification of epithelial tissues

by morphology by function



- Covering (sheet) epithelium
- Trabecular epithelium
- Reticular epithelium
- Covering
- Glandular
- Resorptive
- Sensory
- Respiratory
- Alveolar
- Germinal
- **-** ...

Morphology of epithelial tissue

Classification of epithelial tissues Covering (sheet) epithelia

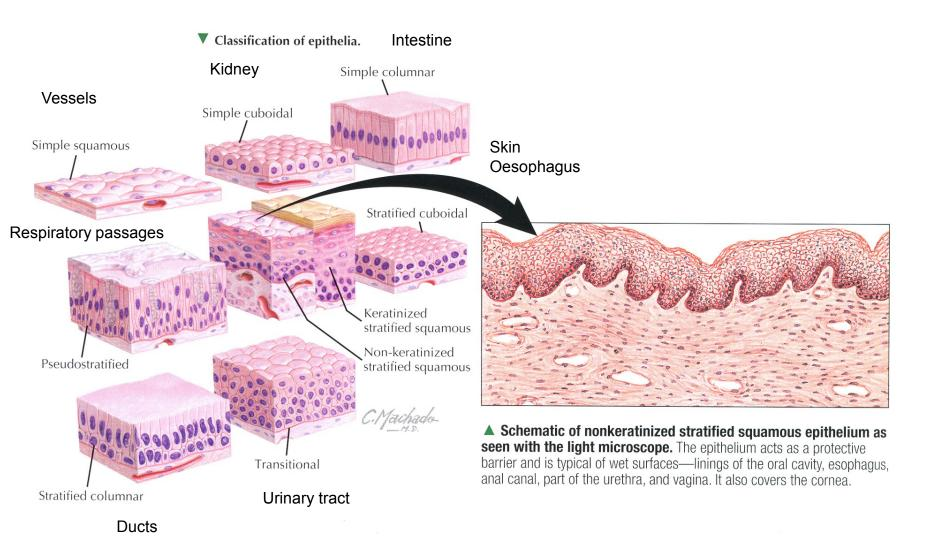

Simple squamous epithelium

Single layer of flat cells with central flat nuclei

- Capillaries
- Lung alveolus
- Glomerulus in renal corpuscle

Selective permeabilty

Endothelium.

heart, blood, and lymphatic vessels.

Mesothelium.

serous membranes - body cavities

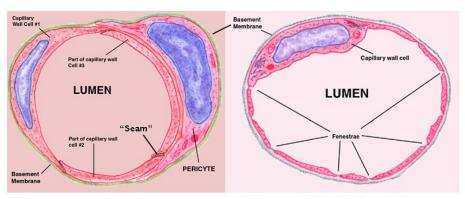

Closed or Continuous Capillary

Fenestrated Capillary

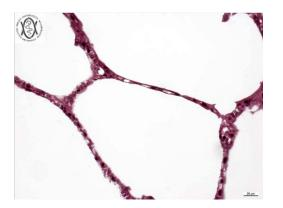

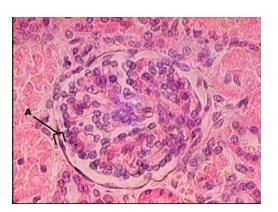

Simple cuboidal epithelium

- Single layer of cubic cells with large, spherical central nuclei
- Secretion or resorption

Simple cuboidal epithelium

Serous acini

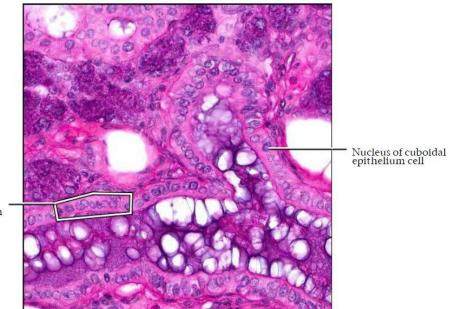

Examples:

- Ovarian surface epithelium
- Renal tubules
- Thyroid
- Secretion acini

Simple cuboidal epithelium of intralobular duct

Ovarian surface epithelium

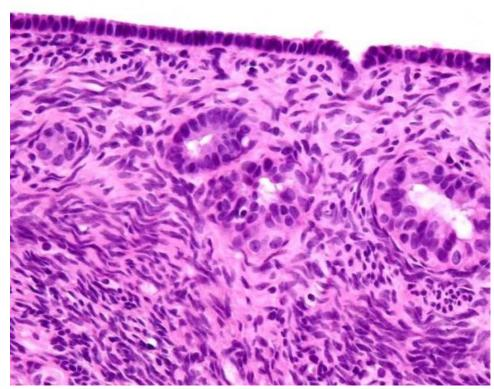

Thyroid follicles

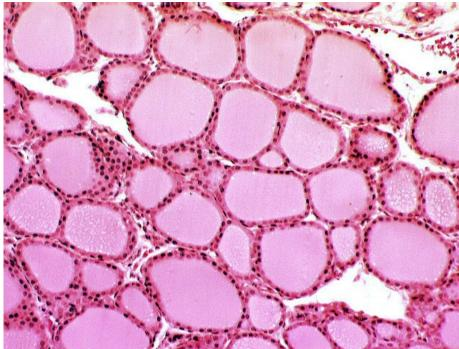

Simple columnar epithelium

- Single layer of columnar cells with large, oval, basally located nucleus
- GIT
- stomach
- small and large intestine
- gall bladder

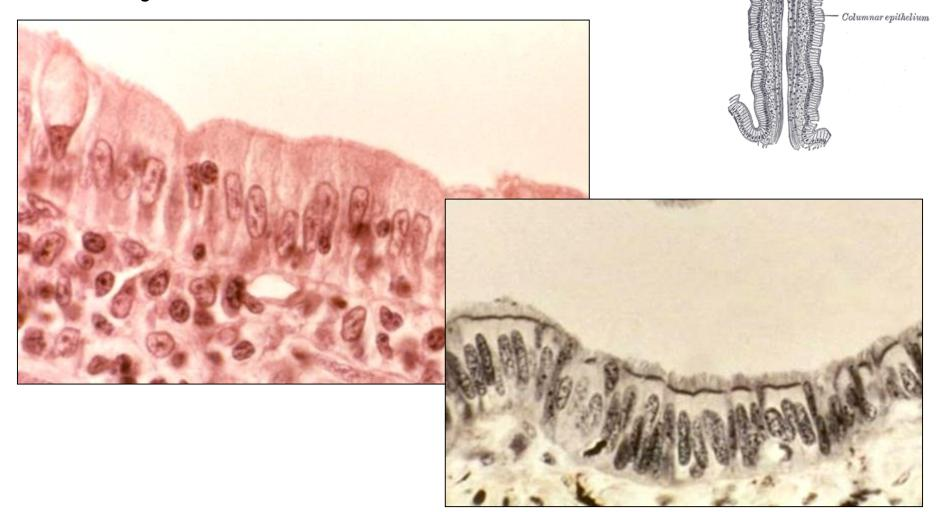

Central lacteal

Reticular tissue

Smooth muscle fibers

Simple columnar epithelium with kinocilia

- Uterine tube
- flow of the oocyte towards the uterus

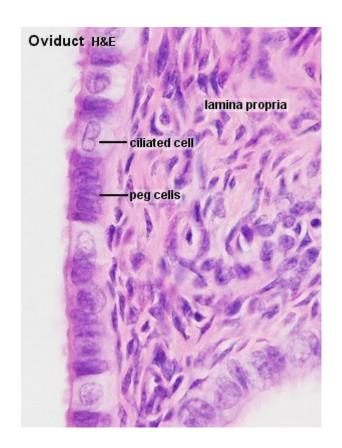

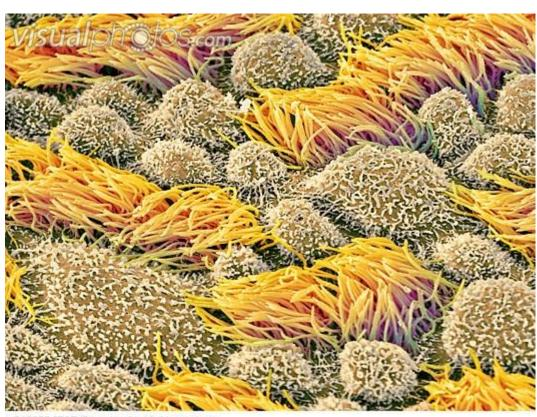

p616398 [RM] © www.visualphotos.com

Simple columnar epithelium with kinocilia (also pseudostratified)

- Upper respiratory passages
- Removal of mucus produced by epithelial glands

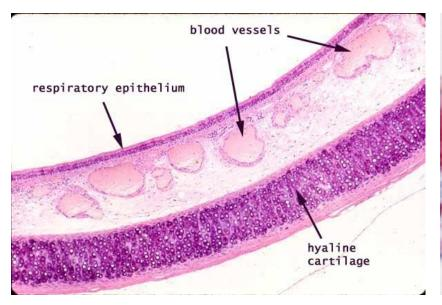

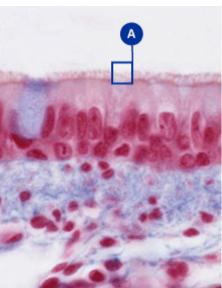

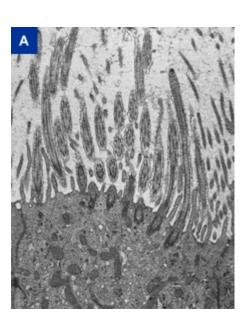

Other locations:

- Spinal cord ependyma
- Epididymis
- Vas deferens

Stratified squamous epithelium

- Multiple layers of cubic cells with central nuclei, flattening towards the surface
- First layer in contact with BM, last layer flat
- Constant abrasion
- Mechanical resilience
- Protection from drying
- Rapid renewal

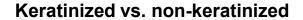

Examples:

- Cornea
- Oral cavity and lips
- Esophagus
- Anal canal
- Vagina

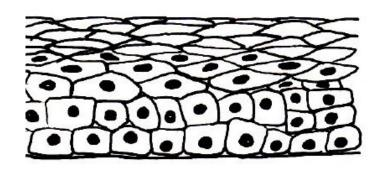

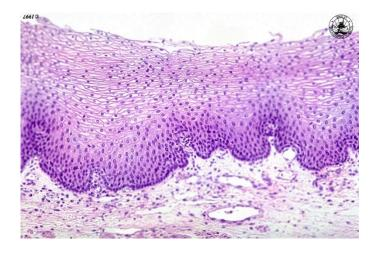

Stratified squamous epithelium

Keratinized

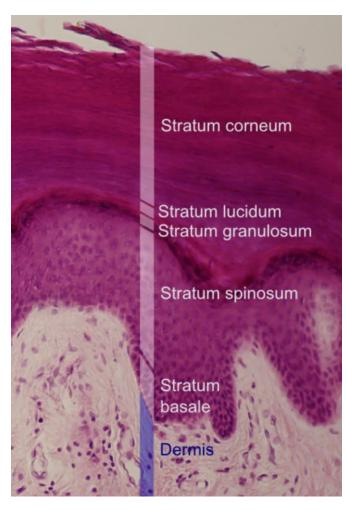

Skin (epidermis) Nail

Keratins

Fibrous proteins, ~ 40 types

Very stable, multimeric

Disorders of keratin expression – variety of clinical symptoms

e.g. Epidermolysis bullosa simplex

keratinized stratified squamous dead, keratinized cells at surface

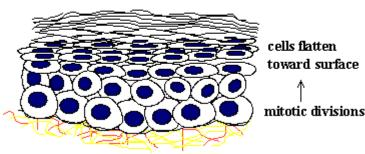

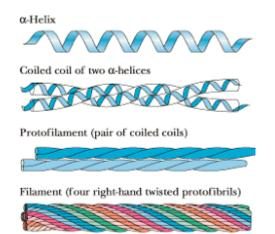

Stratified cuboidal epithelium

Large ducts of:

sweat glands

– mammary glands

salivary glands

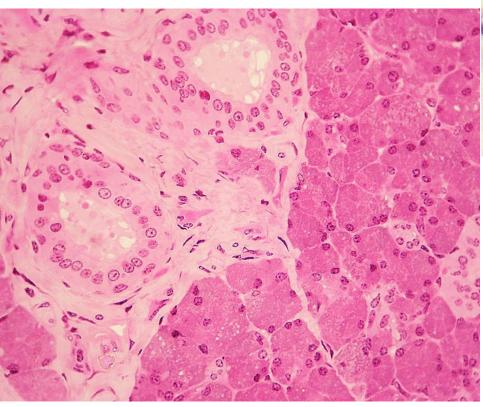

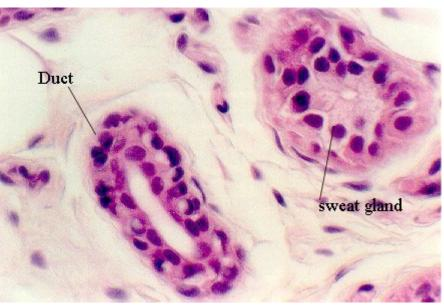

Transitional epithelium (urothelium)

- Fluctuation of volume
- organization of epithelial layers
- membrane reserve
- Protection against hyperosmotic urine

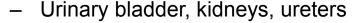

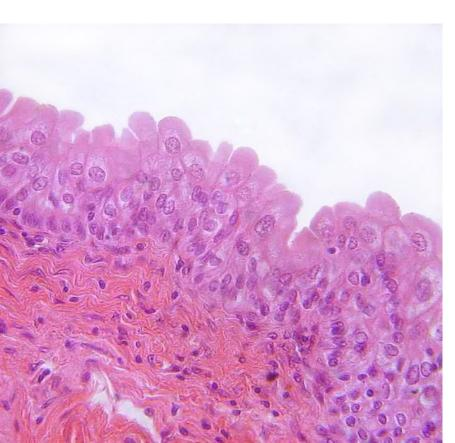





Empty: rather cuboidal with a domed apex

Relaxed: flat, stretched

Basal cells Intermediate layer Surface cells

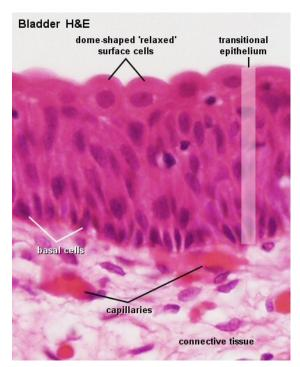

Transitional epithelium (urothelium)

glycosaminoglycan layer (GAG) on the surface

- osmotic barrier
- antimicrobial properties

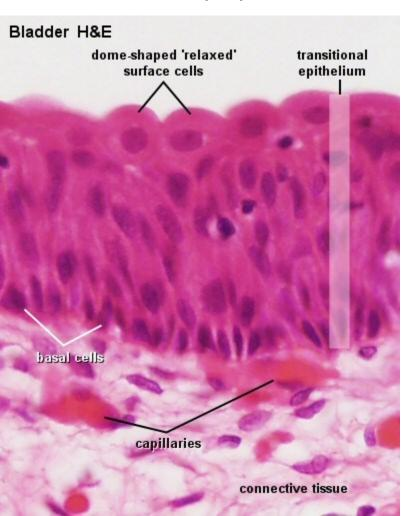

Barrier architecture:

- GAG-layer
- surface cells (tight junctions), uroplakin proteins in the apical cell membrane
- capillary plexus in the submucosa

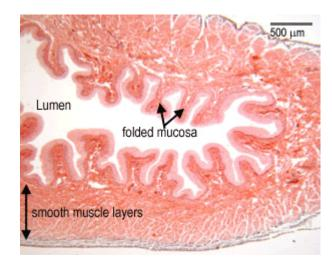

Stratified columnar epithelia

- several layers of columnar cells
- secretion / protection

- ocular conjunctiva
- pharynx, anus transitions
- uterus, male urethra, vas deferens
- intralobular ducts of salivary glands

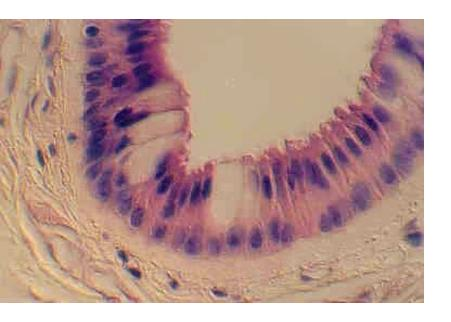

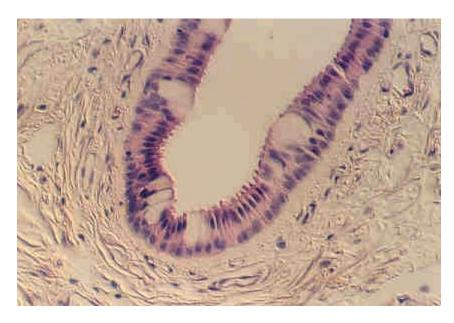

©http://www.cytochemistry.net/microanatomy/epithelia/salivary7.jpg

Classification of epithelial tissues

Trabecular epithelium

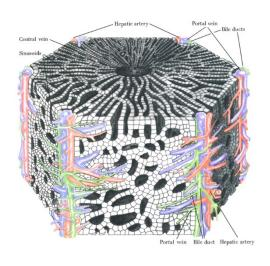

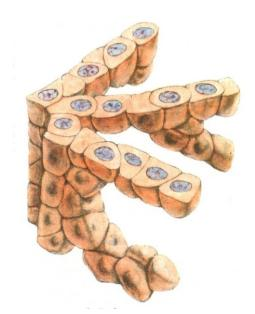

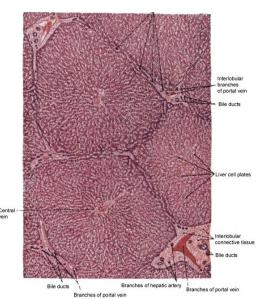

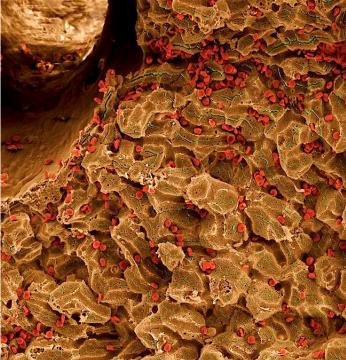

Trabecular epithelium

Cords of hepatocytes

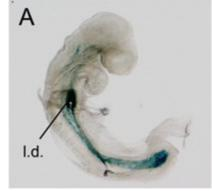

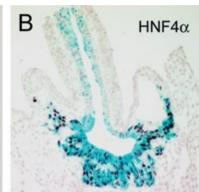

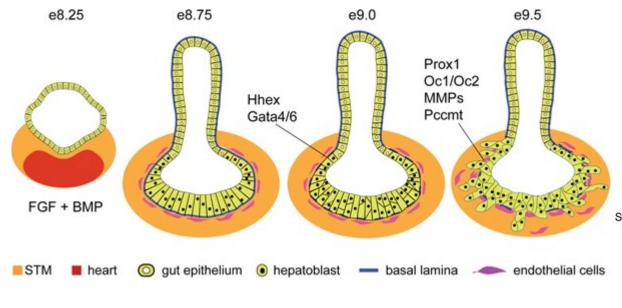

hepatoblasts:

BMPR, FGFR, c-Met, TGFR, Pi3K, Sek1/JNK, Elf5, Arf6, Raf1 Smad2/3, β-catenin, c-jun, Tbx3, NFκβ Foxm1b, Xbp1, Mtf-1

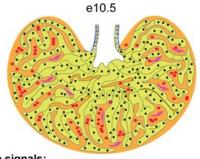

mesenchyme signals: BMP, FGF, HGF, Wnt, TGF β , RA Gata4, WT1, N-myc, Hlx, Lhx2

Endocrine glands Islets of Langerhans
 Cords of endocrine active cells

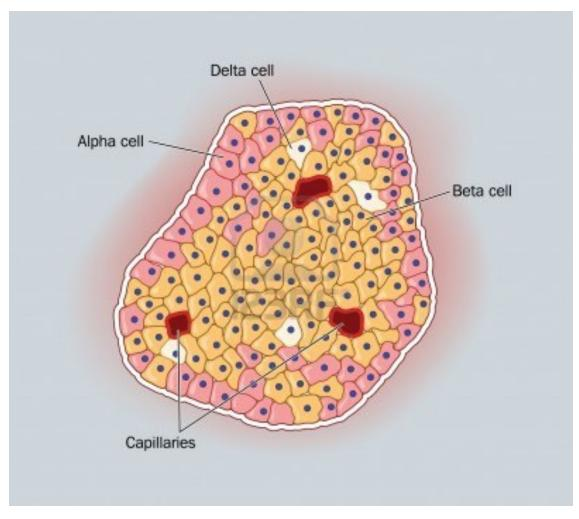

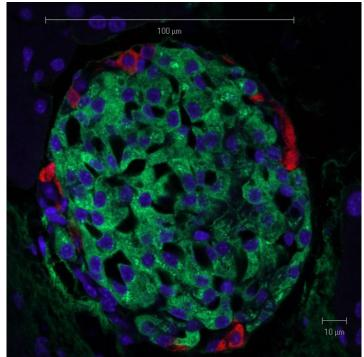

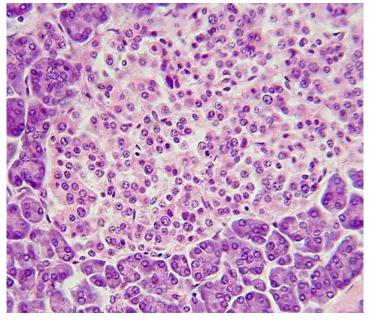

Function of epithelial tissue

Glandular epithelium

- Secret ↔ excret
- Process of secretion:

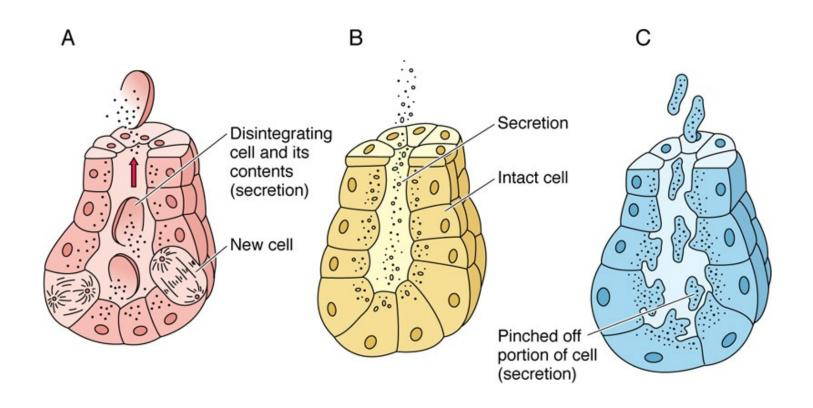

Glandular epithelium

- Single cell glands
 - Goblet
 - Enteroendocrine

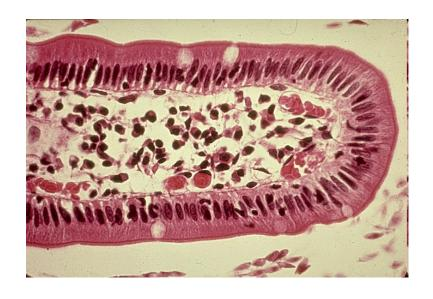

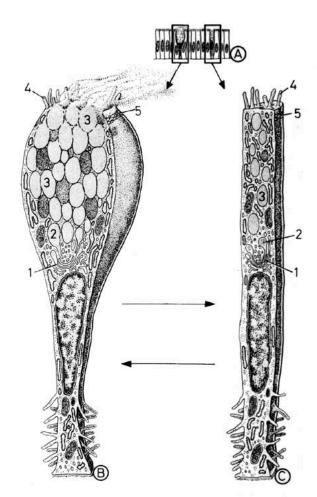

Goblet cells

- Mainly respiratory and intestinal tract
- Produce mucus = viscous fluid composed of electrolytes and highly glycosylated glycoproteins (mucins)
- Protection against mechanic shear or chemical damage
- Trapping and elimination of particular matter
- Secretion by secretory granules constitutive or stimulated
- After secretion mucus expands extremely more than
 500-fold in 20ms
- Dramatic changes in hydration and ionic charge
- Chronic bronchitis or cystic fibrosis hyperplasia or metaplasia of goblet cells

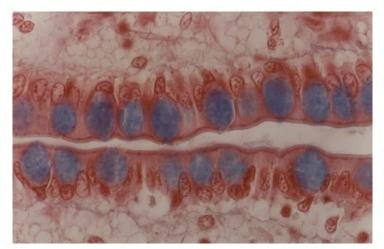

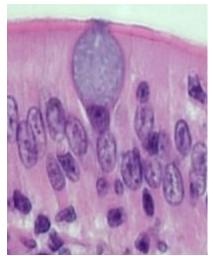

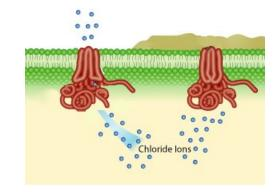

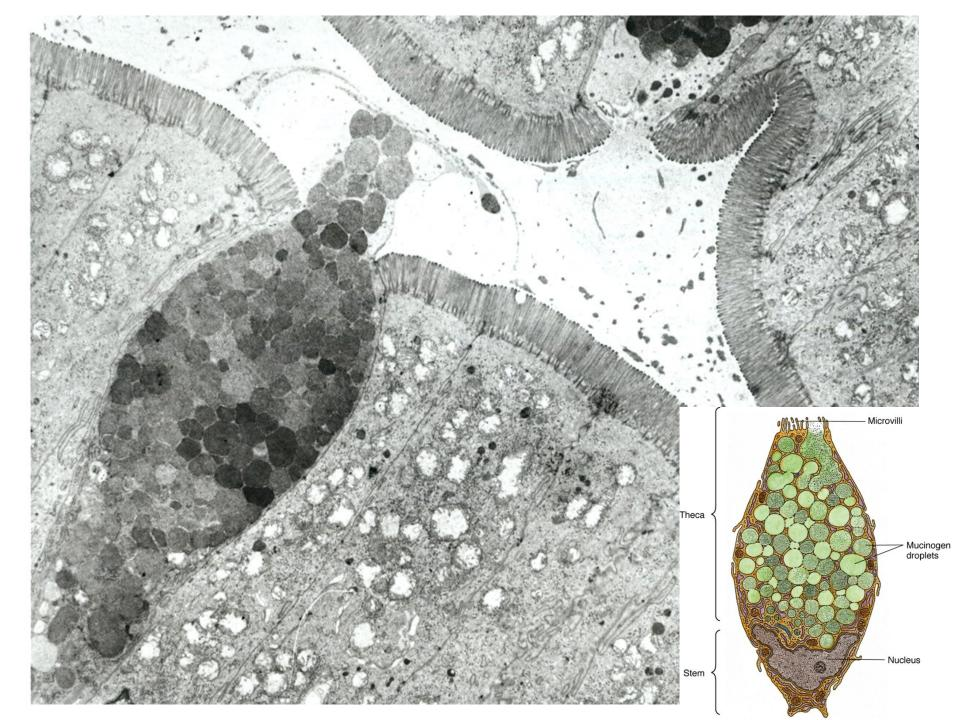

Multicellular glands

- Shape of secretion part
 - Alveolar (acinar)
 - Tubular
 - Tubuloalveolar (tubuloacinar)
- Branching
 - Simple
 - Branched
 - Compound
- Secretion
 - Mucous
 - Serous
 - Compound

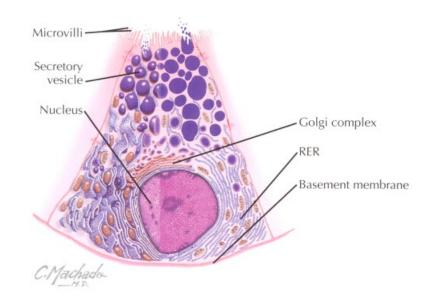

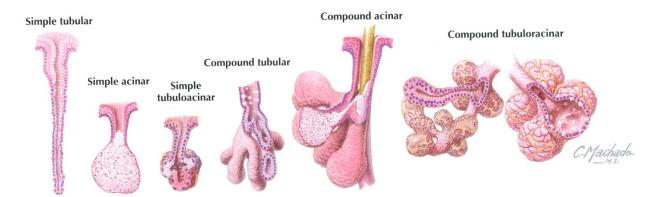

Multicellular glands

- Endocrine vs. endocrine

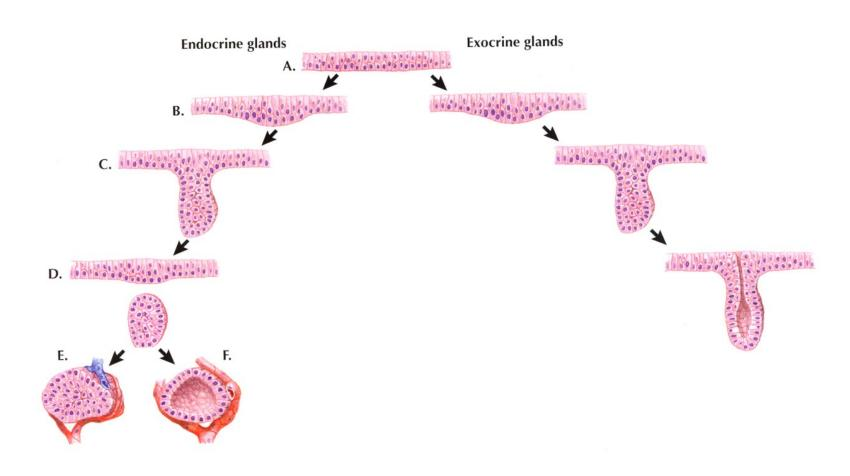

Mucous glands

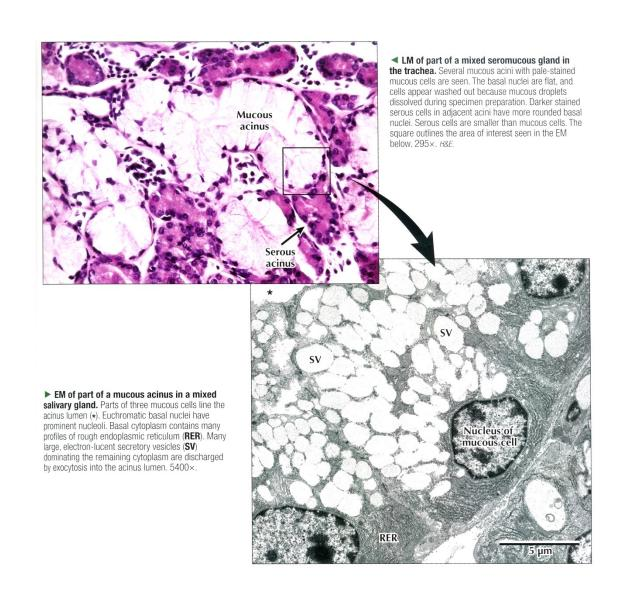

Mucous glands

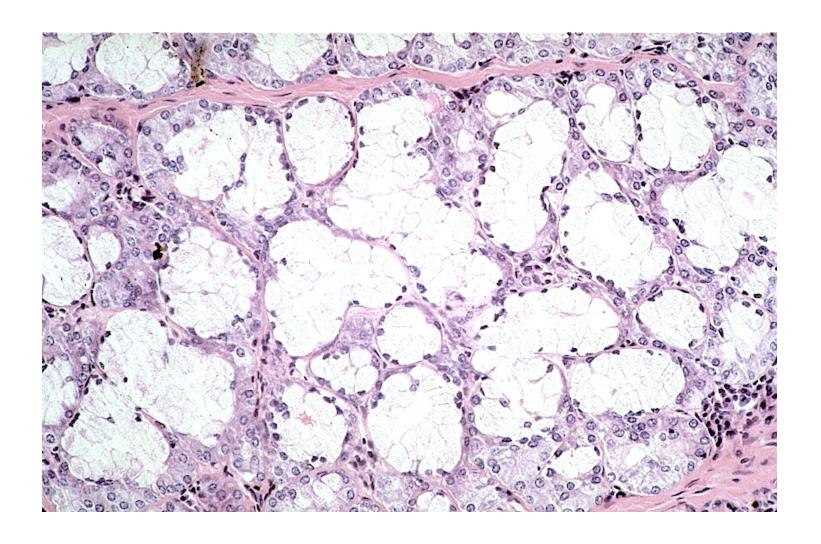

Serous glands

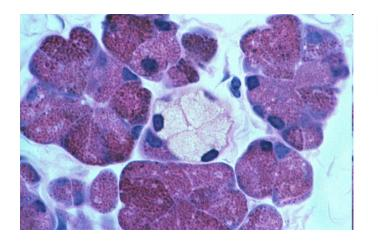

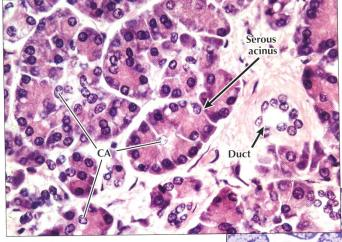

■ LM of part of the exocrine pancreas. The exocrine part of the gland consists of closely packed spherical or pear-shaped serous acini. Several columnar to pyramidal acinar cells, with round basal nuclei, face a small central lumen in each serous acinus. Basal cytoplasm is basophilic; apical cytoplasm is more eosinophilic. Small clear centroacinar cells (CA) in acini centers help distinguish this purely serous gland from others, such as the parotid salivary gland. A small duct, in the connective tissue stroma, conveys secretions from acini to larger pancreatic ducts. 385×. H&E.

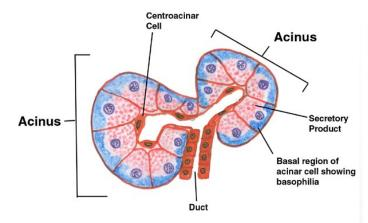

▶ LM of part of a mixed salivary gland. Several pale mucous acini surround two round serous acini. Serous cells have conspicuous, dark-stained secretory vesicles; mucous cells look vacuolated and washed out. EM in 2.15 shows the area in the square in detail. 600×. Toluidine blue, plastic section.

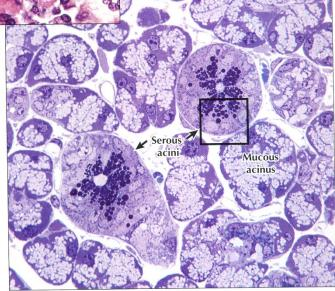

Compound glands

- both serous and mucous

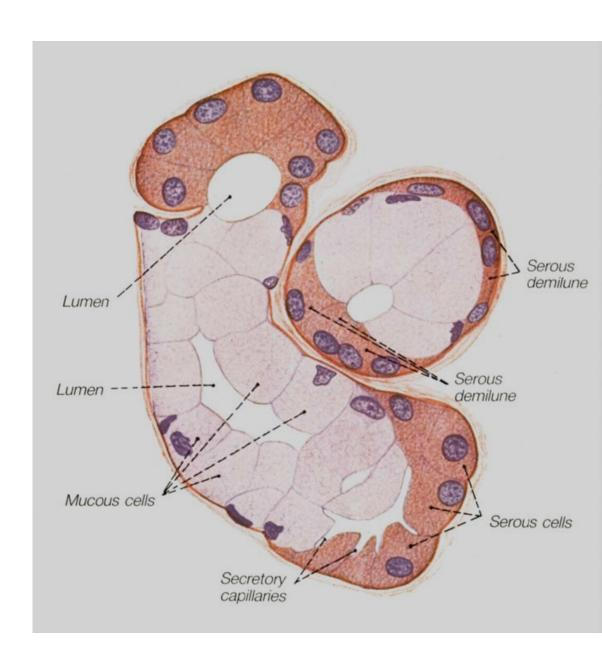

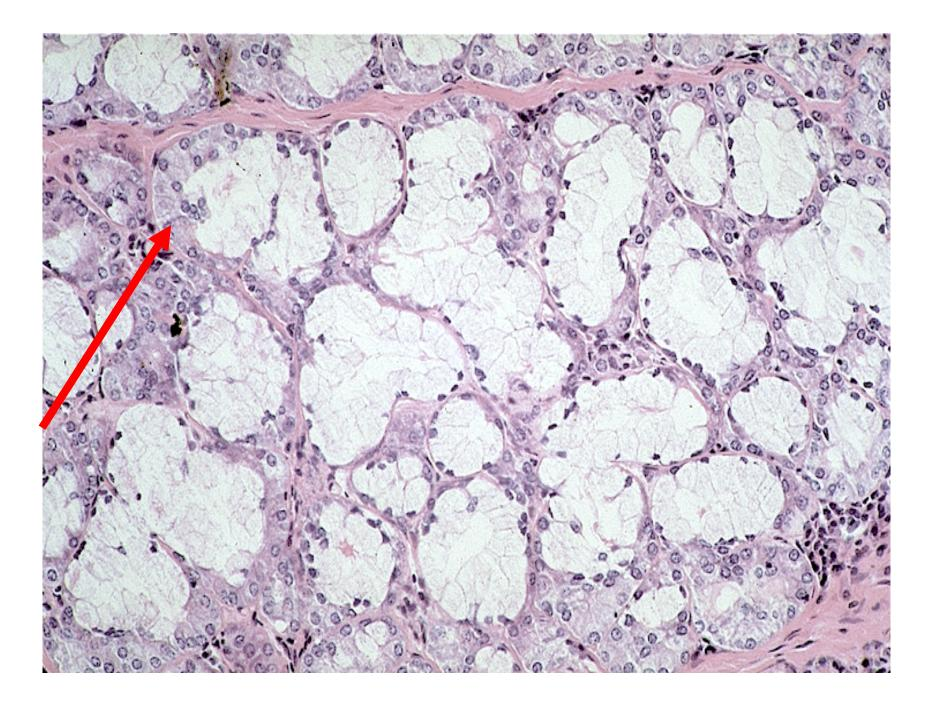

Respiratory epithelium

Respiratory passages

- Moisten, protect against injury and pathogen
- Remove particles by "mucociliary escalator"
- Pseudostratified columnar epithelim with cilia
- Basal cells- epithelium renewal

Alveolar epitheithelium

- Gas exchange
- Respiratory bronchiols, alveolar passages and alveoli
- Type I and II pneumocytes

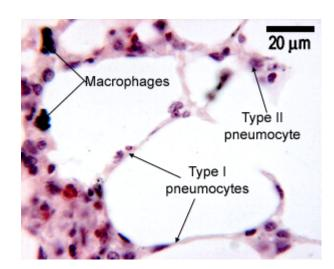

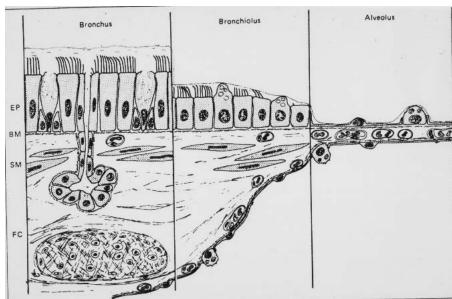

Sensory epithelium

Supportive and sensory cells

Primary sensory cells – directly convert stimuli to membrane potential Receptory region, body, axonal process

Nasal epithelium (*regio olfactoria nasi*), rods and cones

Secondary sensory cells

Receptory region and body

Signal is trasmitted by adjacent neurons terminating on secondary sensory cell

Taste buds, vestibulocochlear appratus

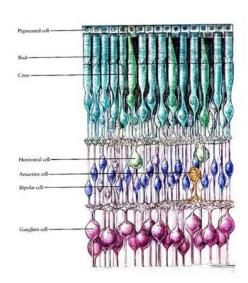

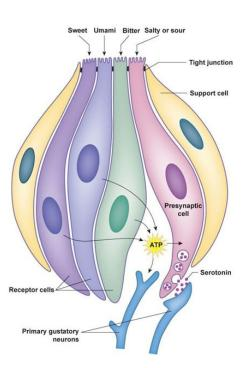

Myoepithelium

- Star-like or spindle cells
- Connected by nexus and desmosomes
- Actin microfilaments, myosin and tropomyosin
- Contraction
- Sweat and salivary glands enhancing secretion

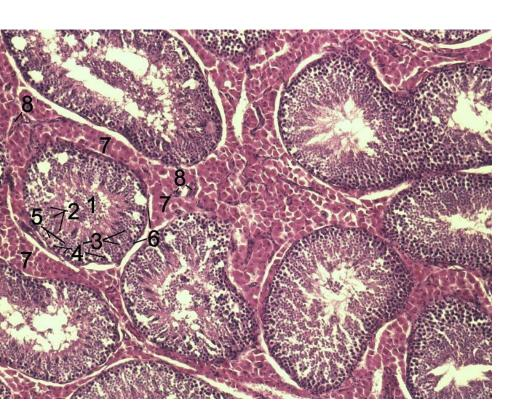

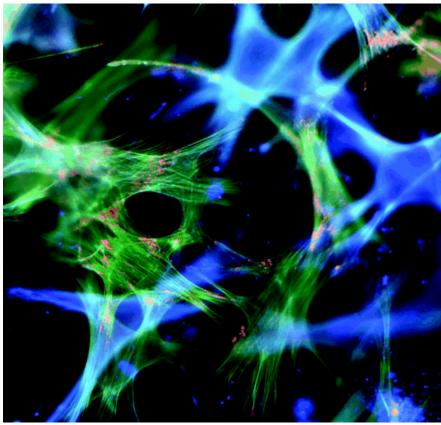

Regeneration of epithelial tissue

Different regenerative potential (epidermis × sensory epithelium of inner ear)
Multi- a oligopotent stem cells
Microenvironment – stem cell niche

Example: Regeneration of intestine epithelium

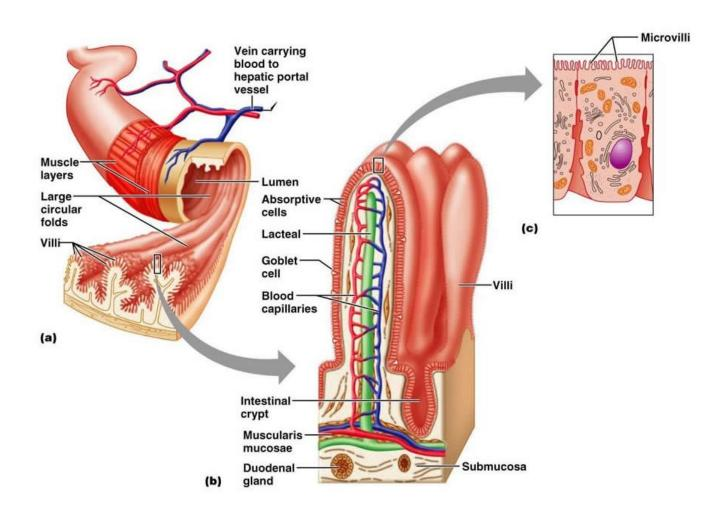

Metaplasia

Stratified squamous epithelium

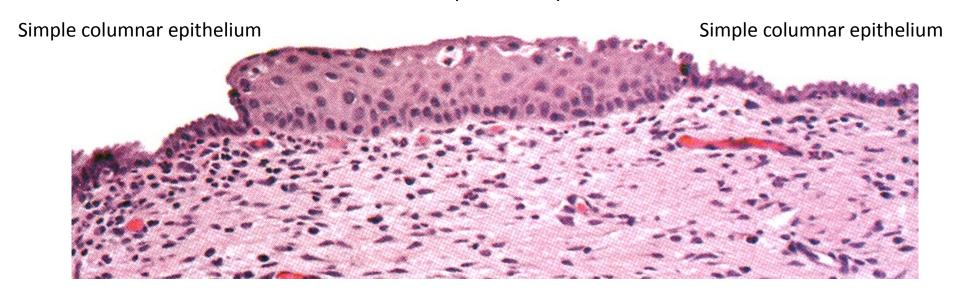

Squamous metaplasia of cervix uteri Respiratory passages

Metaplasia

Development of precancerous lesions

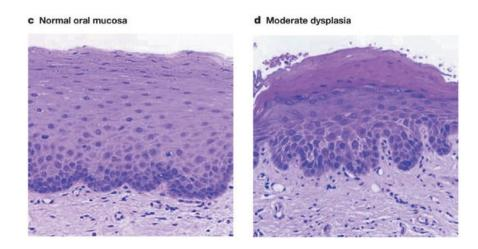

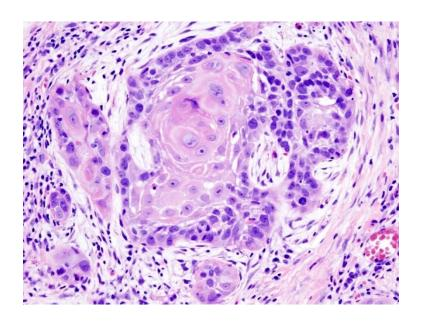

Hyperplasia

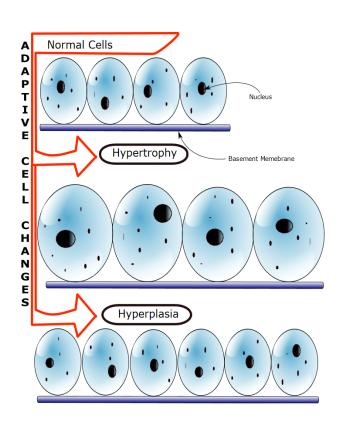

Normal prostate

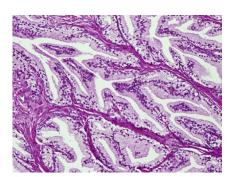

Hyperplasia of prostate glandular epithelium

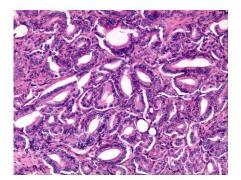

Prostate adenocarcinoma

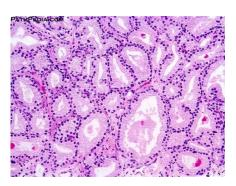

Epithelial to mesenchymal transition (EMT)

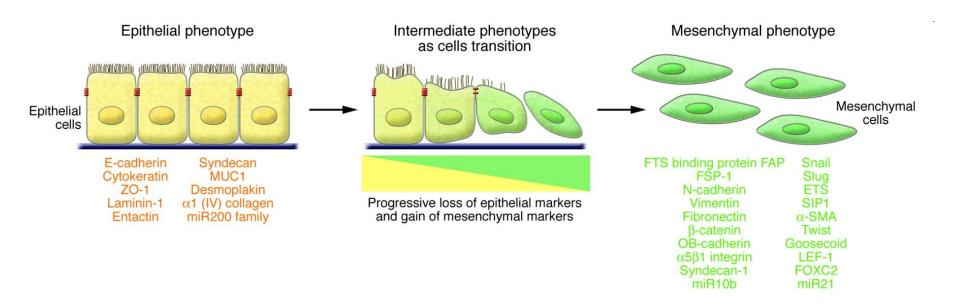

EMT in embryonic development

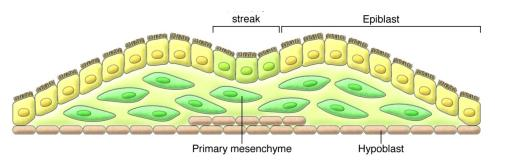

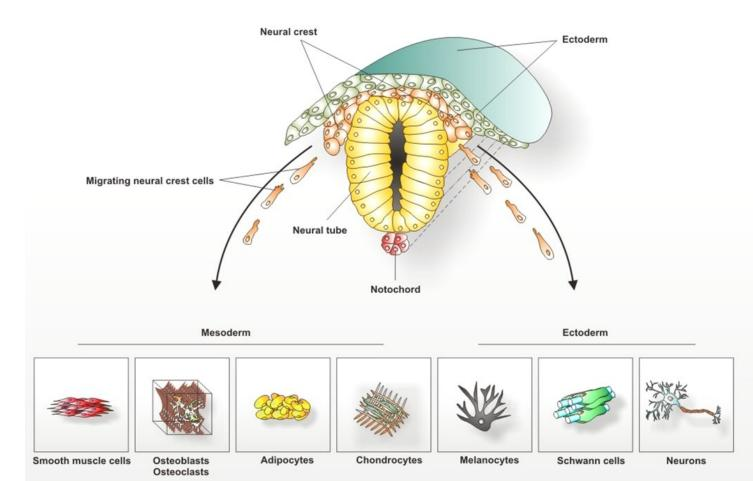

EMT in tumor dissemination

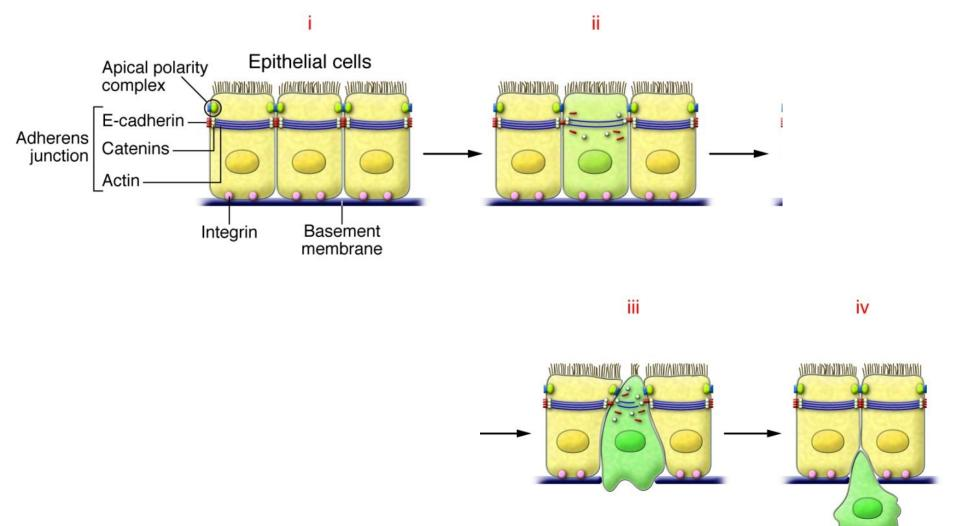

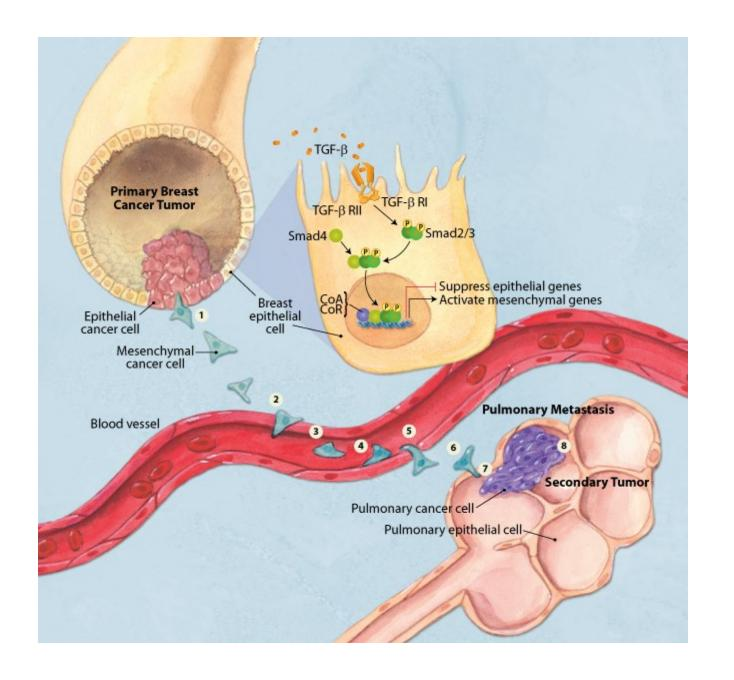

EMT

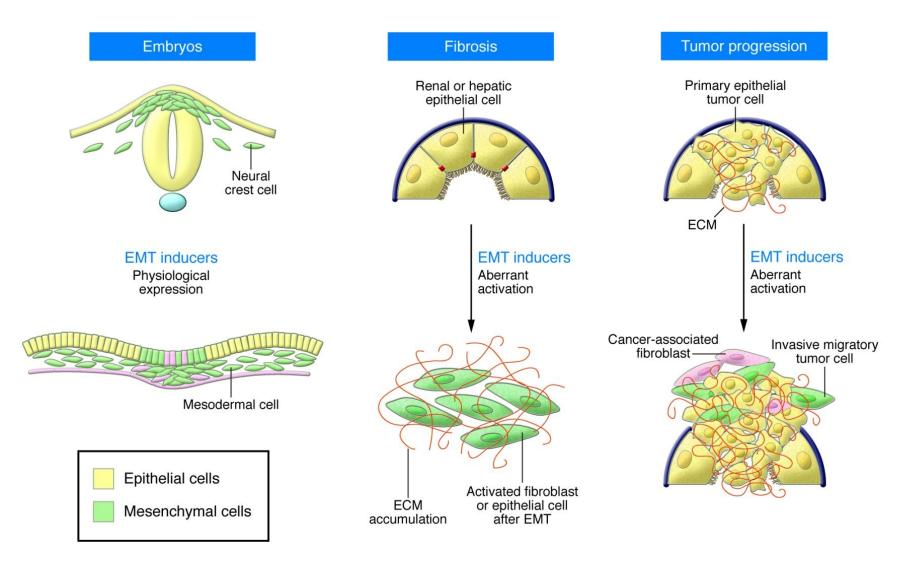

Thank you for attention

pvanhara@med.muni.cz

http://www.med.muni.cz/histology/petr-vanhara/

http://www.med.muni.cz/histology/education/



