1



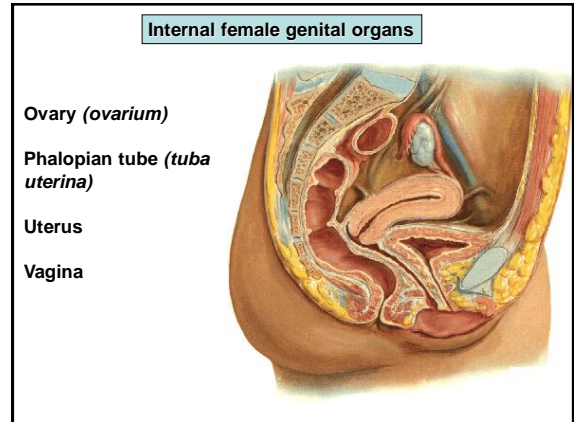

2



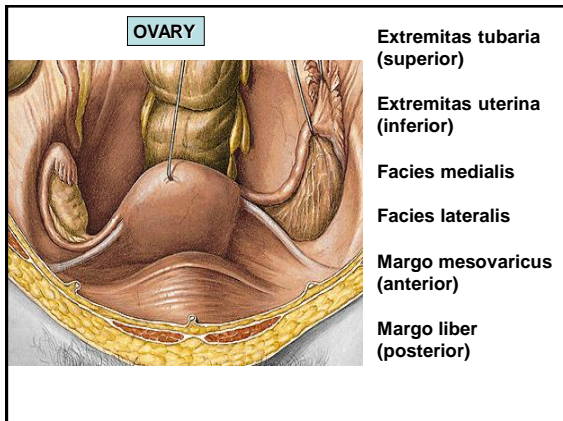

3



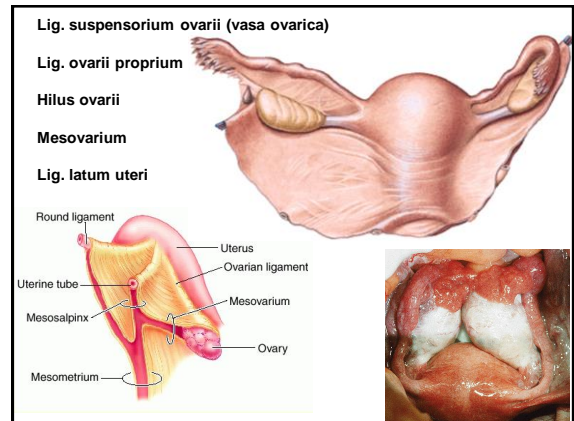

4



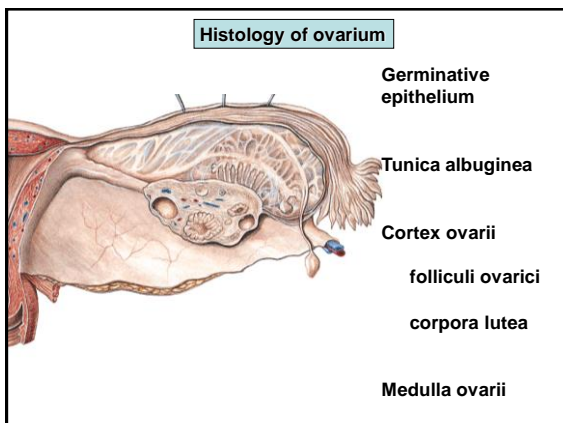

5



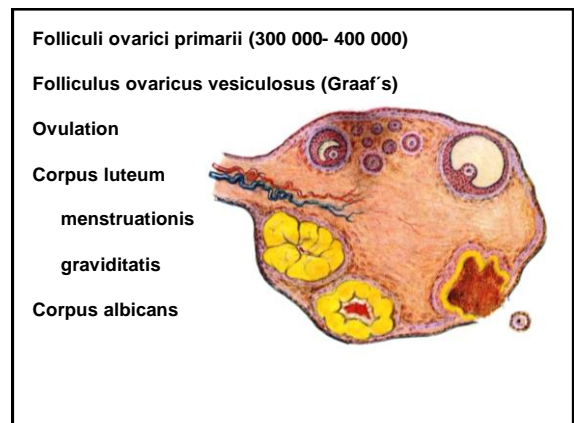

6



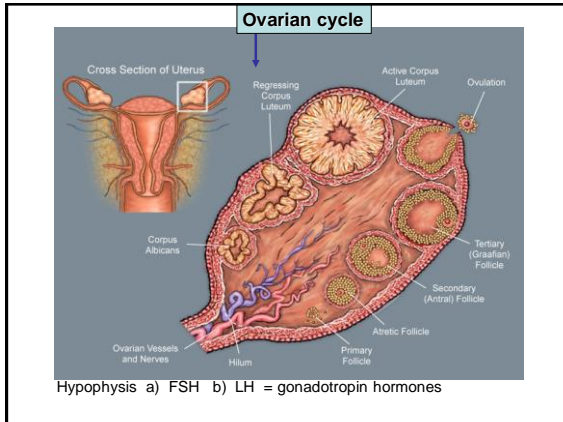

7

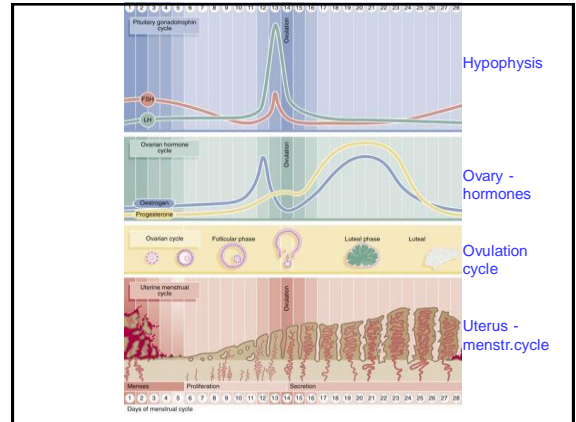

8



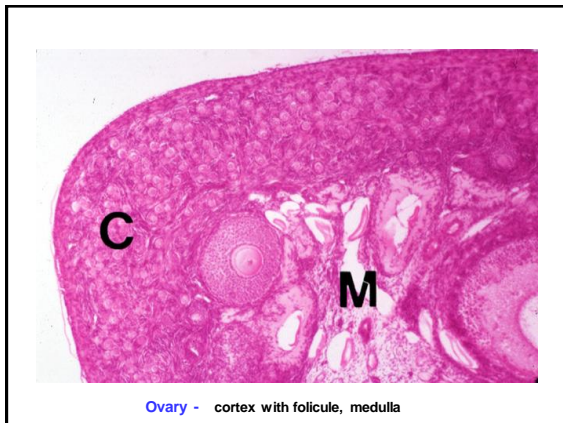

Ovary - cortex with follicle, medulla

9



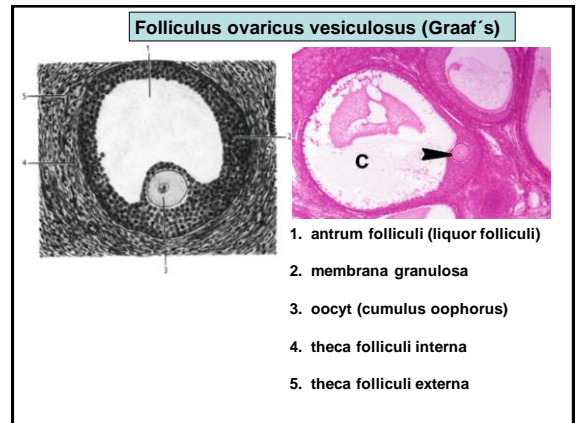

1. antrum folliculi (liquor folliculi)
2. membrana granulosa
3. oocyt (cumulus oophorus)
4. theca folliculi interna
5. theca folliculi externa

10

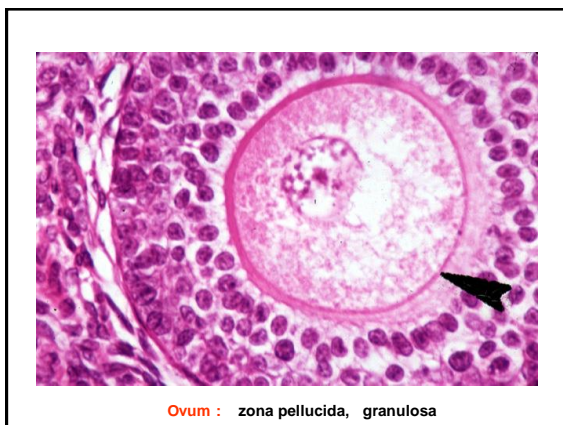

Ovum : zona pellucida, granulosa

11



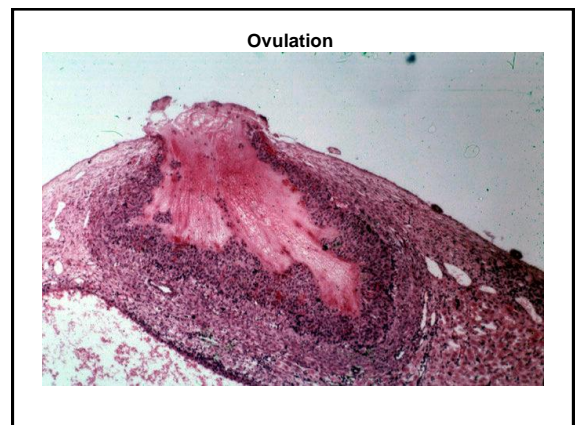

12



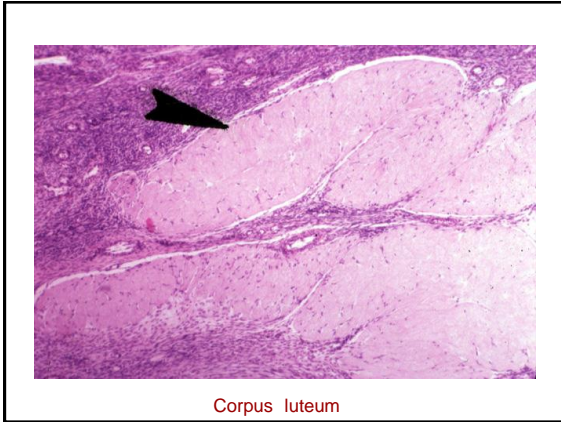

13



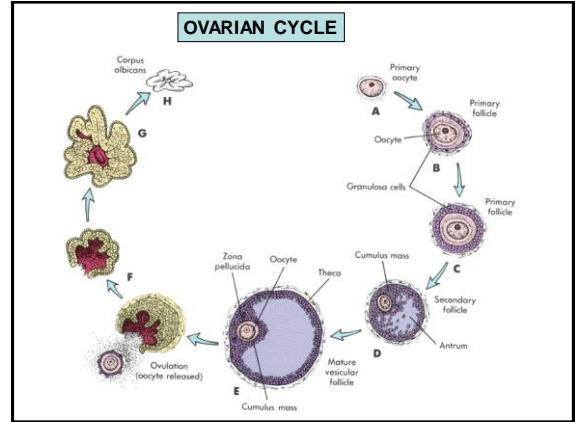

14



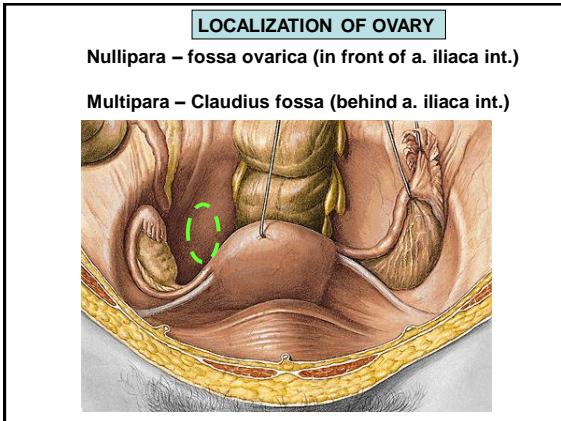

15



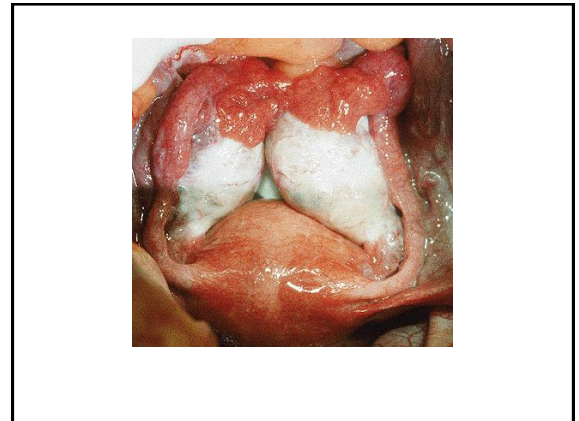

16



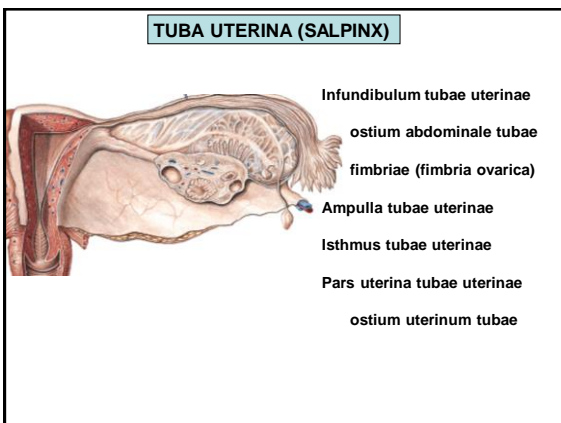

17



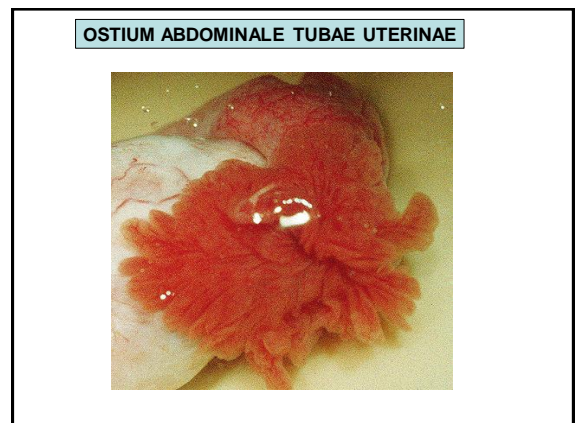

18



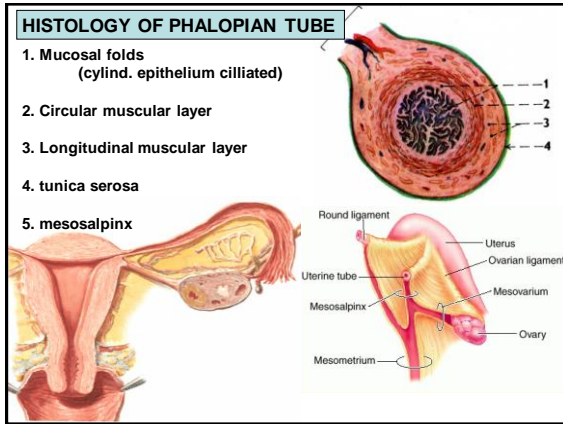

19



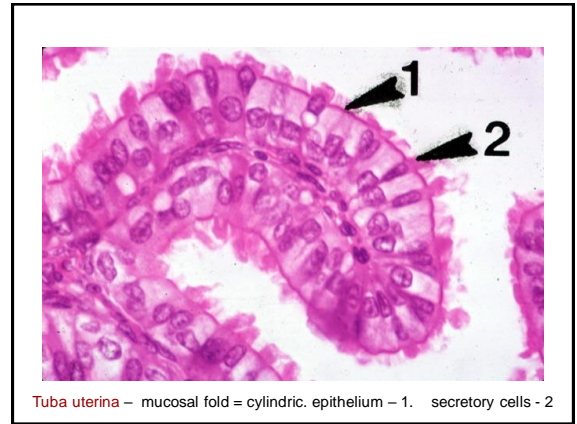

20



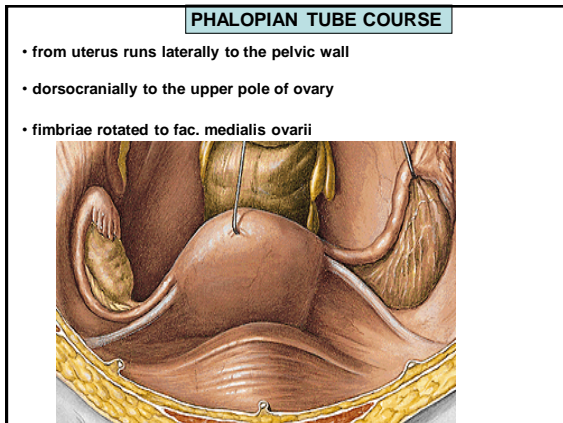

21



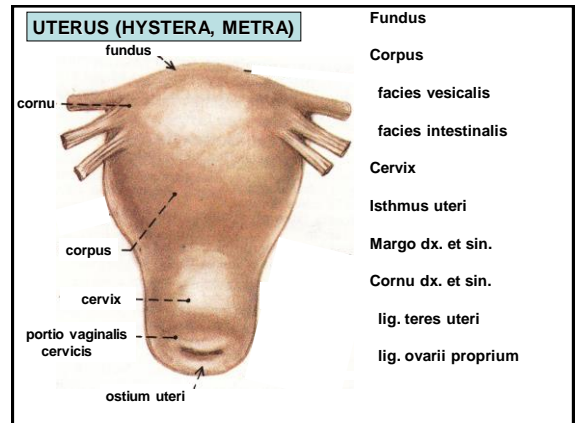

22



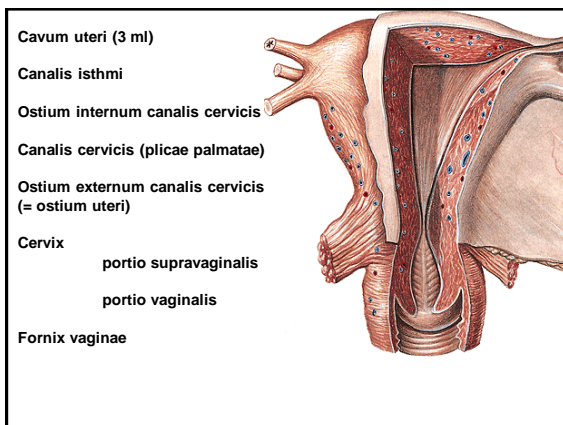

23



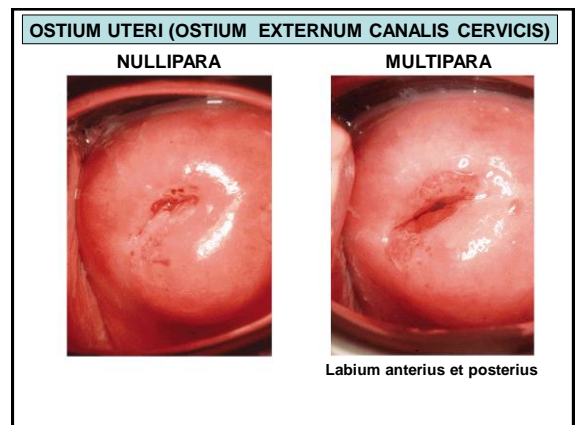

24



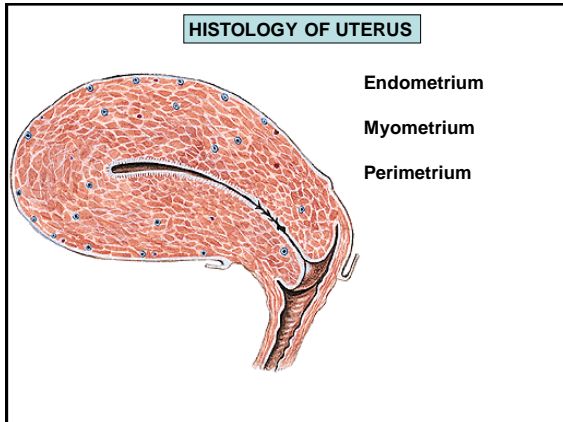

25



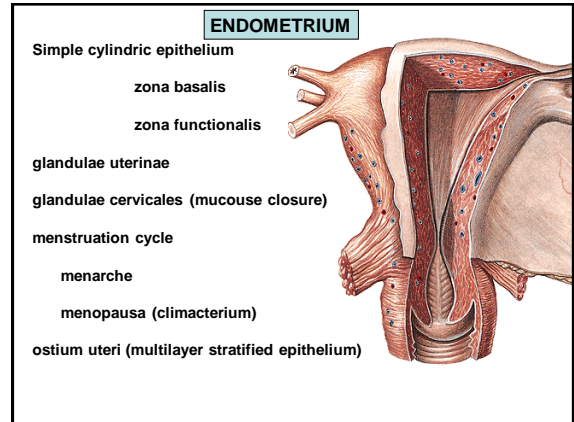

26



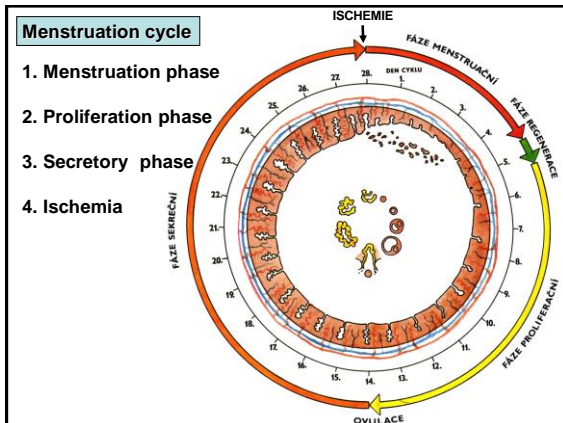

27



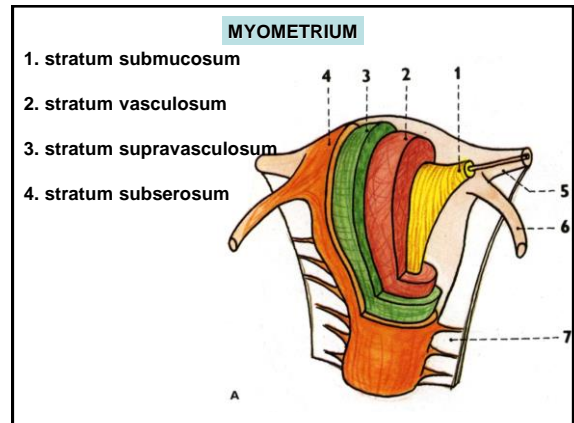

28



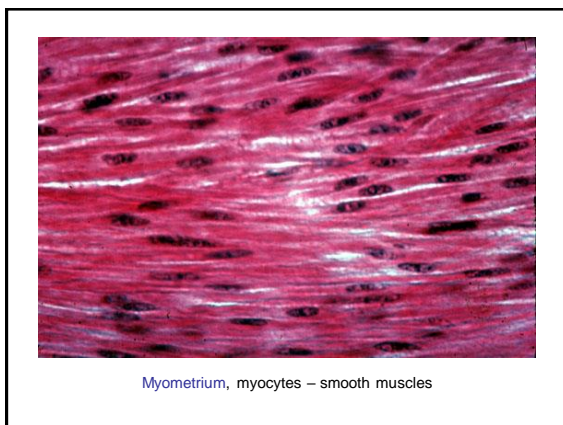

29



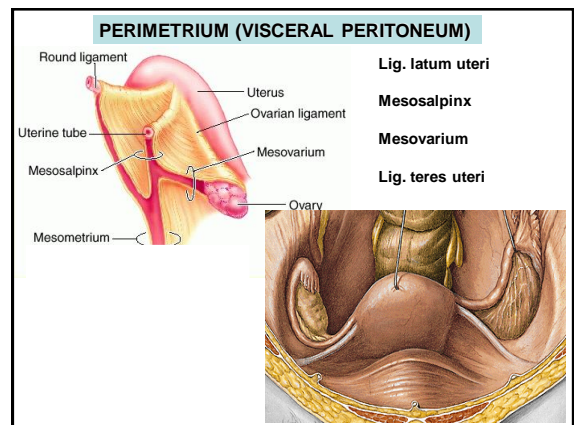

30



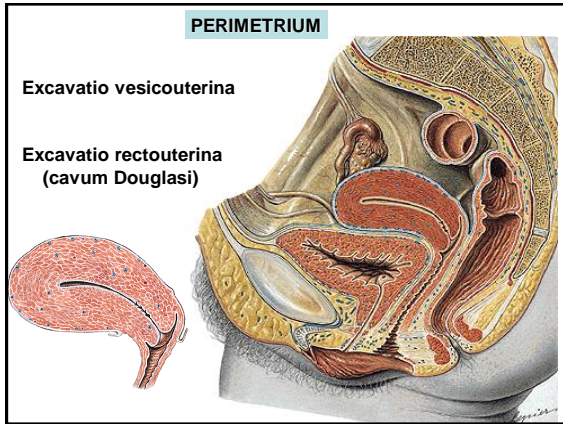

31



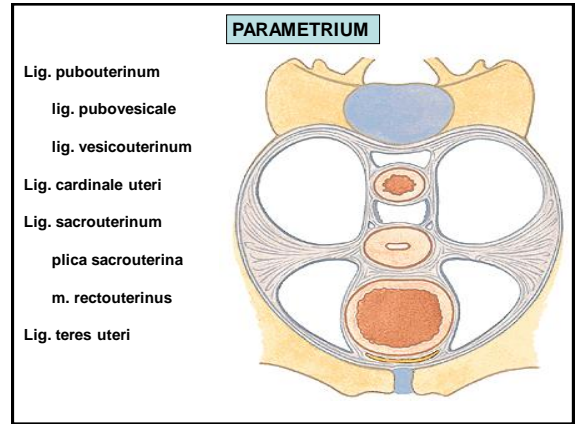

32



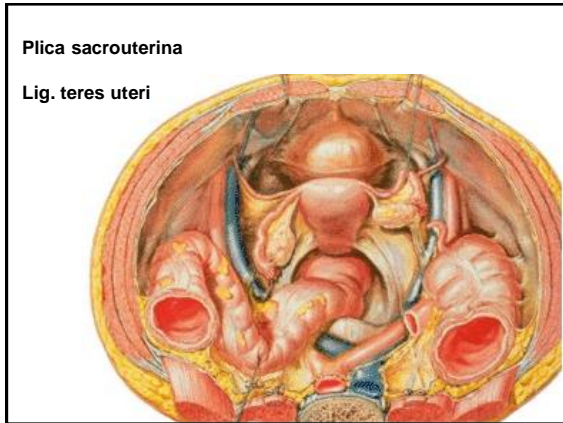

33



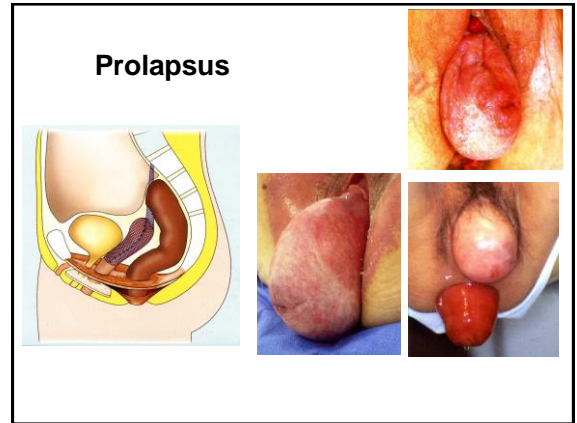

34



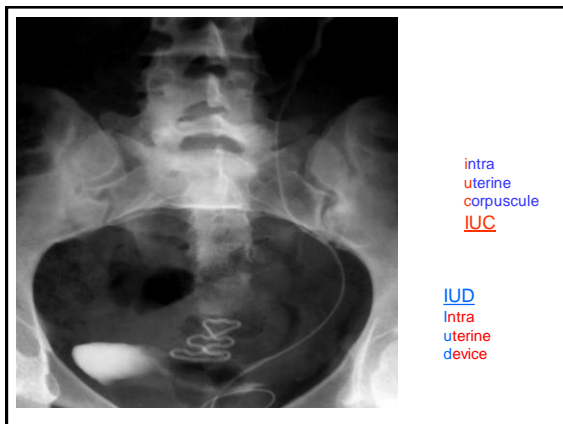

35



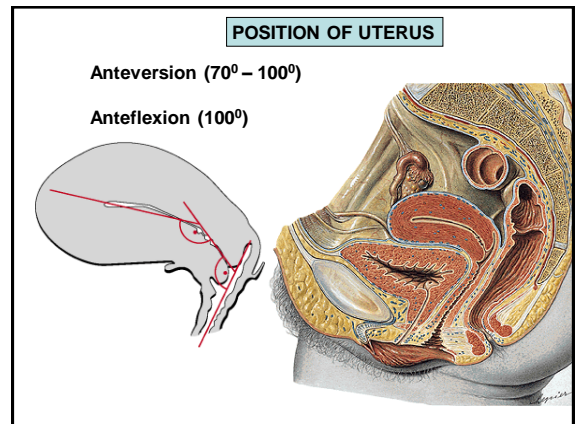

36



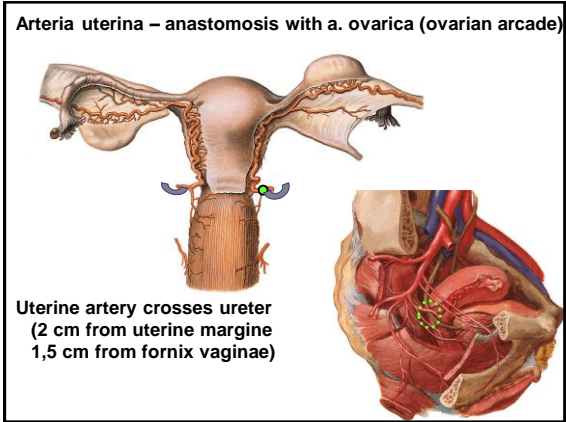

37



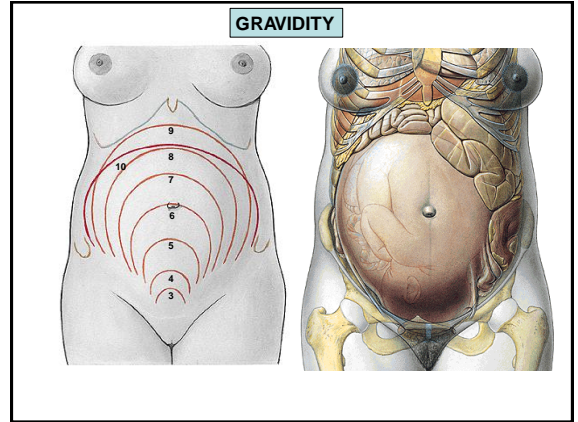

38



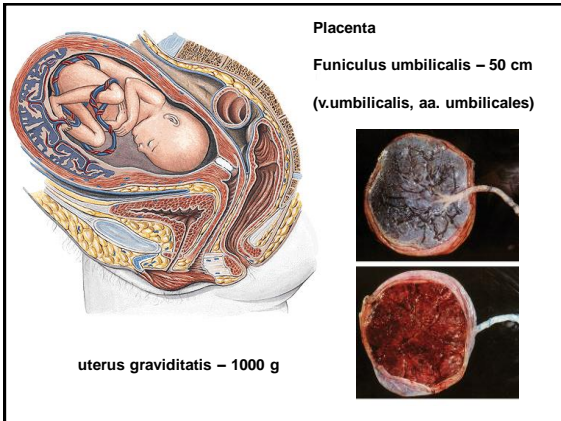

39



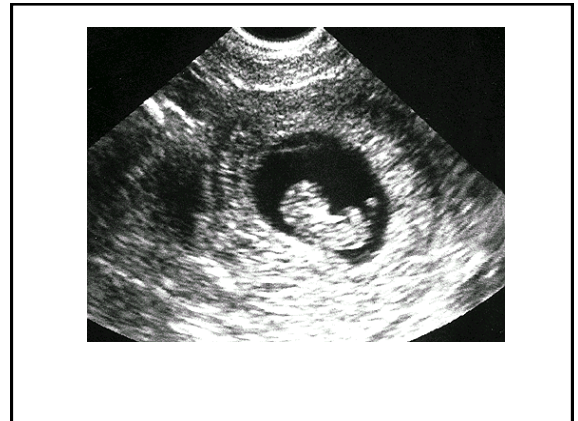

40



41



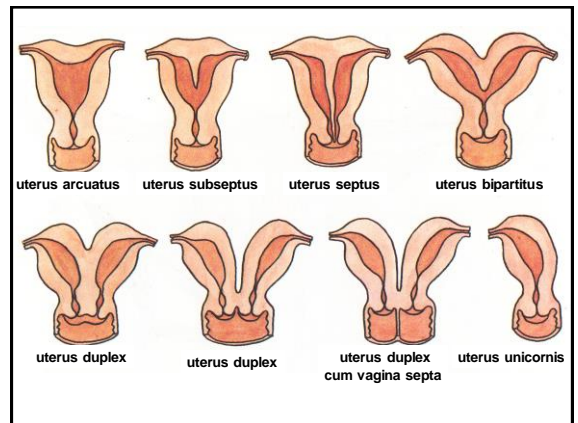

42



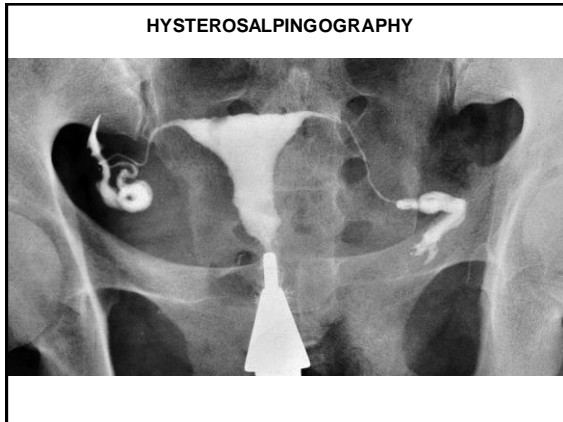

43



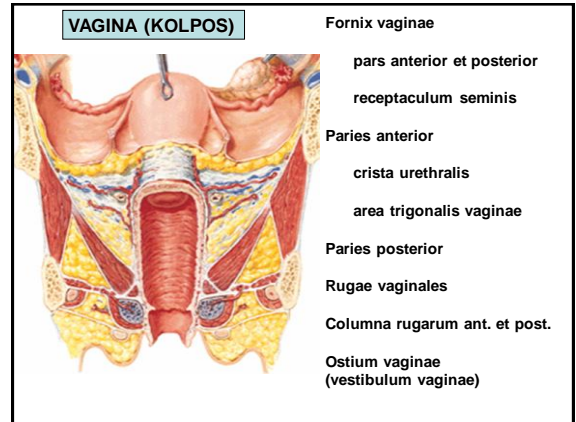

44



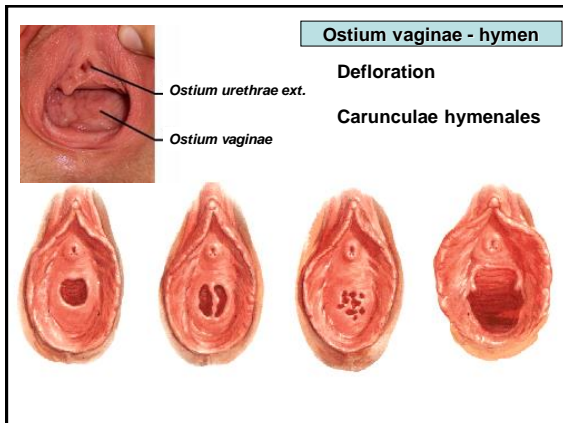

45



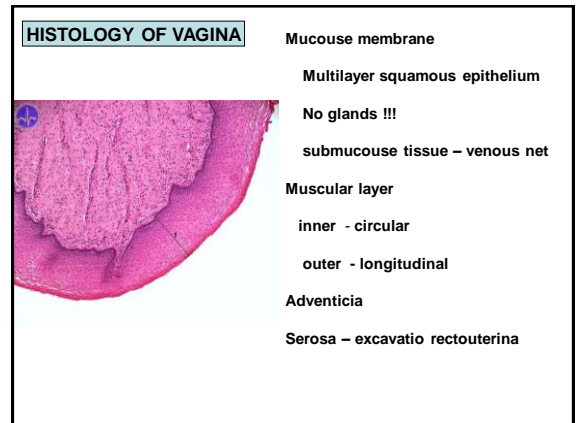

46




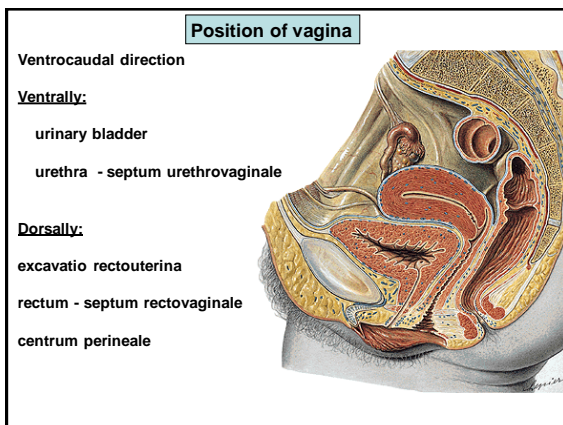

47



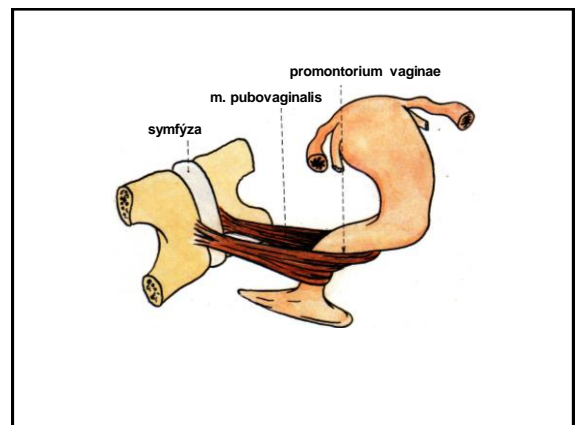

48

Organa genitalia feminina externa


- Labia majora pudendi**
- Labia minora pudendi**
- Mons pubis**
- Vestibulum vaginae**
- Clitoris**
- Glandulae vestibulares**
- Bulbi vestibuli**



49


Labia majora pudendi

- Sulcus genitofemoralis**
- Rima pudendi**
- Commissura labiorum ant.**
- Mons pubis**
- Commissura labiorum post.**
- Pubes**
- Perineum (raphe perinei)**



50



MONS PUBIS



- Pubes**
- Fatty tissue**

51

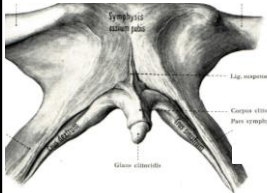

Labia minora pudendi

- Sulcus interlabialis**
- Vestibulum vaginae**
- Smegma**
- Frenulum labiorum pudendi**
- Fossa navicularis**
- Praeputium clitoridis**
- Frenulum clitoridis**

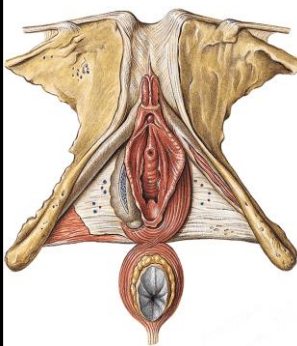
52

CLITORIS

- Crura clitoridis (crista phallica)**
- Corpus clitoridis**
- Glans clitoridis**
- Praeputium clitoridis**
- Frenulum clitoridis**
- Corpora cavernosa clitoridis**

53



- Lig. fundiforme clitoridis**
- Lig. suspensorium clitoridis**
- M. ischiocavernosus**

54

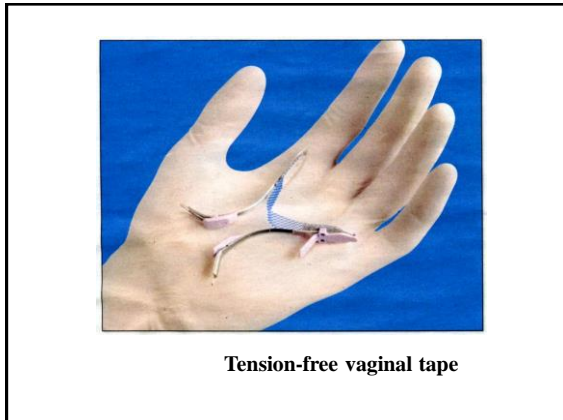

Tension-free vaginal tape

55



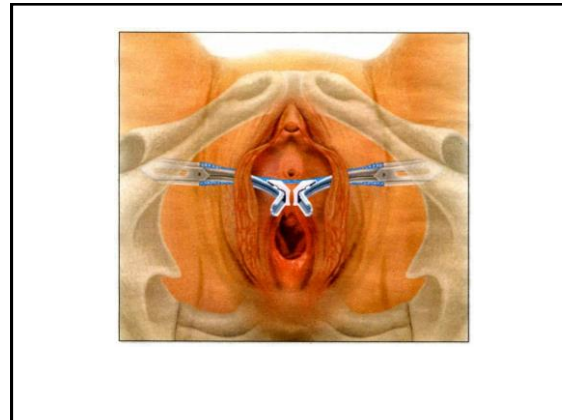

56



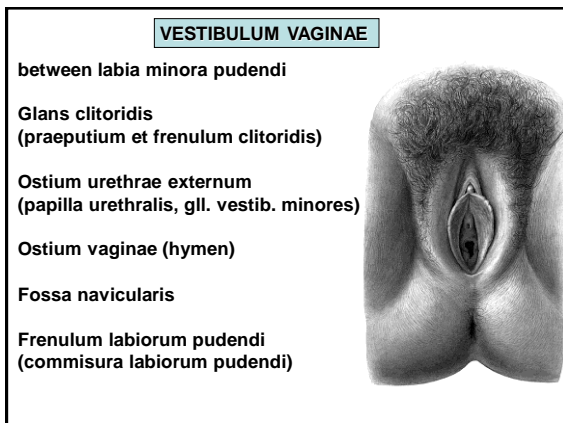

57



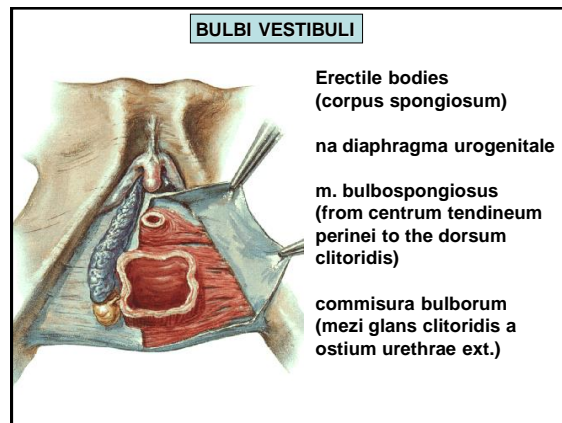

58



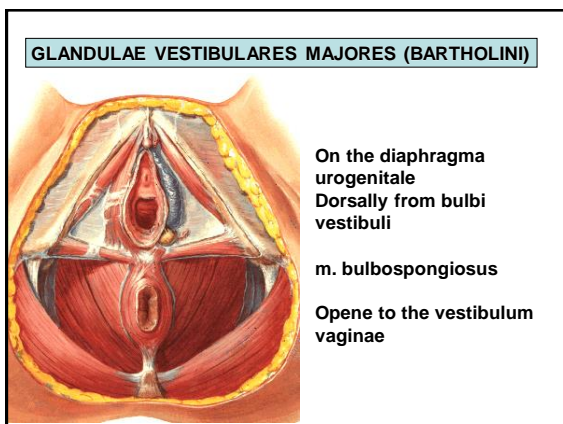

59



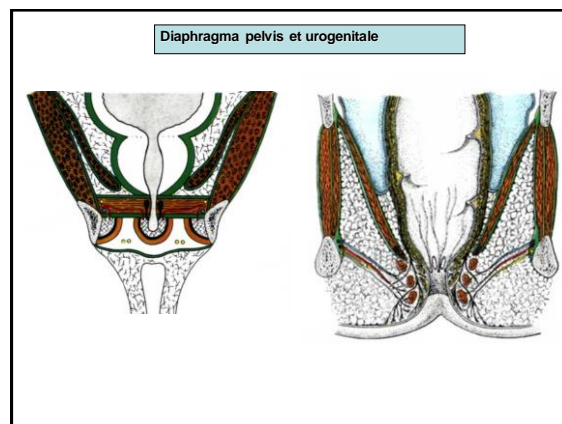

60



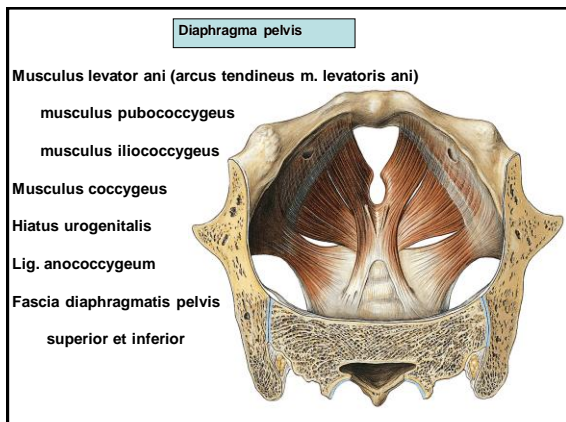

61



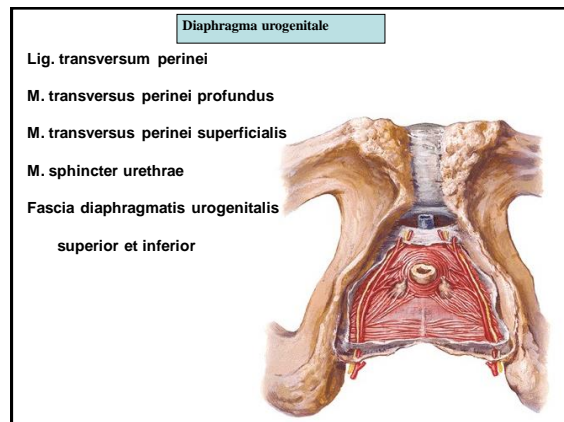

62



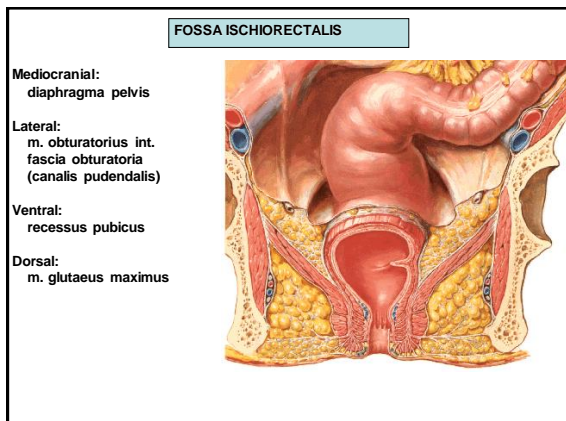

63



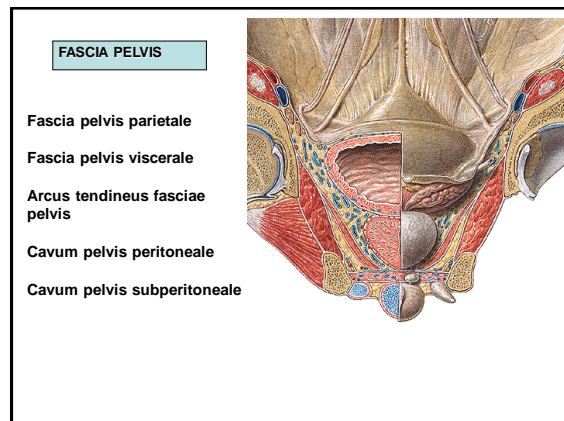

64



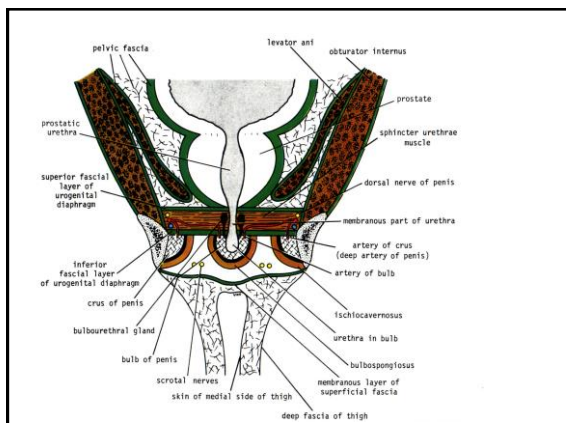

65



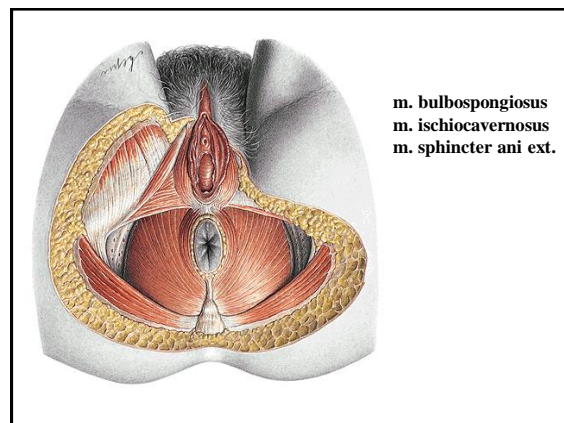

66



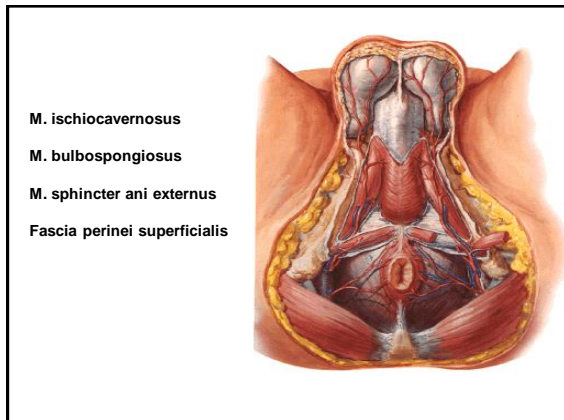

67



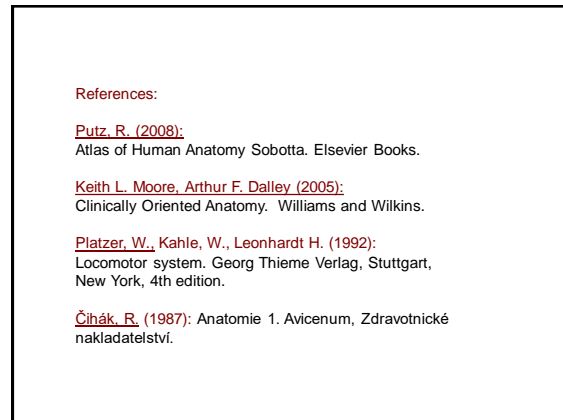

68