PROTOCOL-ANS

1) Describe the picture

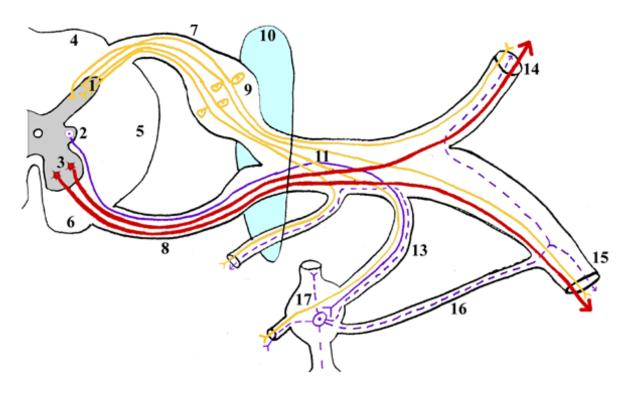

2) Which ganglion is sympathetic and which parasympathetic?

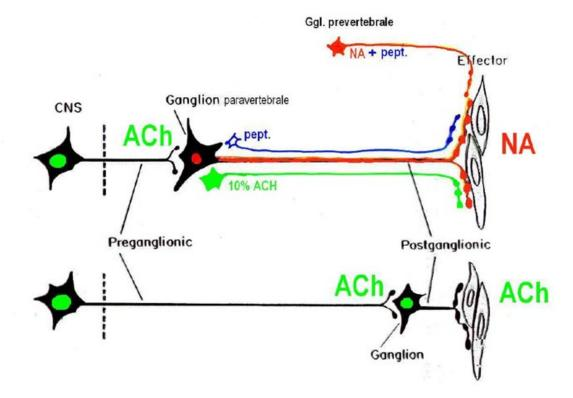

3) Parasympathetic information for which gland are transferred through this ganglion? And whats the name of this ganglion?

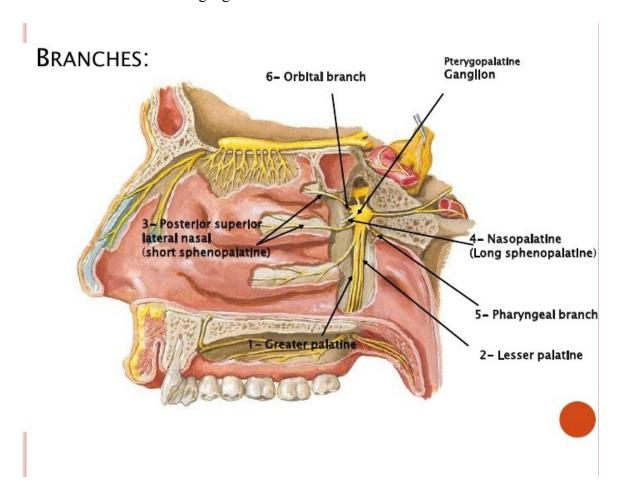

4) What is the name of this structure and where (in which space) we can find it?

