

MUDr. Martina Pýchová, Ph.D. MUDr. Lenka Vojtilová, Ph.D. Clinic of Infectious Diseases, FN Brno

## By the affected site

- meningitisencephalitis
- myelitis

meningoencephalitis (ME)
 meningoencephalomyelitis
 meningo-myelo-radiculo-neuritis

## By the affected site

### focal processes

- □ brain abscess
- epidural abscess, subdural empyema
- □ septic trombophlebitis of veins and sinuses
- epidural and subdural abscesses in the vertebral canal

# By the inflammation type

### purulent

non-purulent (serous, aseptic)

## By the cause

### purulent

- bacteria meningococcus, pneumococcus, gramnegative bacilli, mycobacteria, …
- fungi Cryptococcus neoformans, candida, aspergillus
- parasites amoebas (Naegleria fowleri)
- non-purulent (serous, aseptic)
  - bacteria borrelia, leptospira, treponema
  - viruses herpetic, enteroviruses, parotitis, rabies, …
  - parasites Toxoplasma gondii

# Patogenesis of the microbial invasion

- along the nerve fibres
   rabies virus, HSV, VZV, Naegleria fowleri
- direct invasion
  - bruise, developmental defects, purulent affection
- hematogenous spread
  - across the blood-brain barrier

# Clinical symptoms of neuroinfections

- headache, fever, nausea, vomitting, vertigo
- progressive quantitative or qualitative impairment of consciousness
  - (agitation, hallucination, confusion, somnolence to coma)
- meningeal symptoms
- focal neurological symptomatology
- first manifestation is epileptic seizure (type grand mal)

# Conditions resembling neuroinfections

- toxic infectious encephalopathy
   CNS dysfunction associated with infectious diseases
   cerebral oedema toxins, cytokines, impaired circulation
  - qualitative/quantitative impairment of concsiousness
  - normal findings in the CSF
  - associated with sepsis, typhoid
- subarachnoid haemorrhage
  - medical history, spectrophotometry, CT, CT angio
- sunstroke

## Meningeal symptoms

## upper

neck stiffness (patient cannot place their head on the sternum – unable of head anteflexion)

spine sign (patient unable to touch their knees with their forehead)

Amoss' sign (patient leaning on their arm when sitting, supporting the body with 3 limbs)

Brudzinski's sign (patient bends their knees on passive head flexion when lying down)

# Meningeal symptoms

## lower

- Lasègue's (limited ventral flexion with extended limbs)
- Kernig's (trying to extend the lower leg with the patient lying on the back, with flexed hips)

## Lumbar puncture

- appropriate premedication (modified coagulation, patient sedation)
- atraumatic / traumatic needle
- taking around 2-3ml (as needed for the tests to be performed) CSF into multiple test tubes
- CSF tests:
  - cytology
  - biochemistry, blood-CSF barrier
  - cultures, microscopy
  - □ serology, intrathecal synthesis
  - PCR, universal detection of microbial pathogens
  - flow cytometry, cytology
  - fungal antigens
  - limbic encephalitis
  - spectrophotometry

# Contraindications (LP)

skin or subcutaneous infection
increased intracranial pressure
severely impaired haemocoagulation
severe lumbar spine deformities

## risk of occipital lobe herniation

# **CSF** findings

	Appearance	Cells	Protein	Glucose	Lactate	Chloride
Normal findings	transparent, colourless	max 5/mm <sup>3</sup> , lymphocytes	0.2-0.4 g/l	2.2-4.2 mmol/l	1.1-2.2 mmol/l	116-130 mmol/l
Aseptic ME	transparent to translucent	tens to thousands, lymphocytes	slightly elevated	normal	normal	normal
Purulent ME	cloudy to purulent	thousands, tens of thousands, PMN	significantly elevated	decreased	elevated	normal
TB-induced ME	transparent to cloudy	tens to hundreds, lymphocytes > PMN	significantly elevated	decreased or normal	elevated or normal	decreased or normal
Brain abscess, spondylodiscitis	transparent to translucent	tens to hundreds, PMN and lymphocytes	elevated	normal or decreased	normal or elevated	normal
Subarachnoid haemorrhage	pink to crimson	RBCs	elevated	normal	normal	normal
Guillaune-Barré syndrome	transparent	normal findings	significantly elevated	normal	normal	normal

# Purulent meningitis

# Definition

bacterial meningitis = purulent infection of the meninges

### CSF findings

- macroscopically cloudy to purulent
- microscopically usually thousands of polymorphs, elevated protein, reduced glucose, elevated lactate

Still one of the most severe infectious diseases with a high mortality rate!

# Etiology

## different for different age groups

- 0-2mo : Streptococcus agalactiae, E.coli, Listeria monocytogenes
- 3mo-5yrs: Hemophillus influenzae, Neisseria meningitidis, Streptococcus pneumoniae
- 5-60yrs (immunocompetent): S. pneumoniae, N. meningitidis, stretokoky, S. aureus
- Over 60yrs: S. pneumoniae, L. monocytogenes, S. aureus
- Immunocompromised: Cryptococcus neoformans, gram negative bacilli (pseudomonas, escherichia, klebsiella...)

# Classification of bacterial meningitis

## 1. by origin

- primary haematogenous → primary manifestation ME
- secondary → complications of another purulent disease
  - per continuatem (infection in close proximity of the CNS – otitis media, sinusitis, osteomyelitis)
  - hematogenous from a site outside of the CNS
  - inborn or acquired extra-intradural communication (trauma, fistule, shunt, CSF leak)

## 2. by the time course

- peracute (impaired consciousness manifest within several hours)
- acute
- subacute
- chronic (rare, TB etiology)
- recurrent persisting cause (CSF leak, infected shunt, chronic vertebral osteomyelitis...)

# Diagnostics

- clinical progression and medical history (premorbid otitis media, toothache, inserted ventriculoperitoneal shunt etc.)
- objective findings

#### laboratory tests

- □ ↑ leu, ↑ CRP, and/or procalcitonin (sepsis marker)
- □ taking blood cultures !!!! (always before starting an ATB therapy)
- □ CSF tests:
  - cytology and biochemistry
  - microbiology microscopy+culture !!!!, latex, PCR diagnostics
- radiological tests brain CT or MRI, if necessary to identify the source of infection (sinusitis, mastoiditis) or complications (oedema, abscess)

# Therapy

- 1. causal
  - i.v. bactericidal ATB at high doses
    - third-generation cephalosporins + ampicillin (in patients 50 years of age and older or immunocompromised patients – risk of listeria etiology)
    - other ATBs penetrating the CNS benzylpenicillin, fourth-generation cephalosporins, chloramphenicol, meropenem, trimethoprim/sulfamethoxazole (more as an alternative ATB or for specific indications)

### 2. symptomatic

- anti-oedema therapy
- analgosedation
- antispasmodics
- oxygen therapy, artificial ventilation, rehydration, nutrition, .....

# Complications and consequences

#### impaired hearing

- developing an abscess, subdural effusion (sterile fluid accummulation, resulting from intermening. adhesions, more frequently in children)
- vascular complications (haemorrhage, sinus thromboses, cerebral artery occlusions)

#### post-inflammatory epilepsy

- impaired ion and water homeostasis (syndrome of inappropriate antidiuretic hormone secretion (SIADH), cerebral salt-wasting syndrome (CSWS))
- PNS impairment (cranial nerve paresis, limb paresis, diffuse peripheral polyneuropathy)

#### hydrocephalus

- obstructive x CSF hypersecretion
- clinically fast progression of consciousness impairment

# Meningococcal meningitis

- IMD (invasive meningococcal disease)
  - meningitis symptoms of influenza and meningitis, spasticity, focal symptoms, impaired consciousness
  - sepsis hypotension, haemorrhage, MODS
  - mixed most common
- pre-school children, adolescents
- dgs clinical suspicion
- immediate therapeutic triad:
  - 1. circulation stabilisation
  - □ 2. oxygenation
  - 3. ATB administration (taking blood culture, cefotaxime 3g)

# Meningococcal meningitis

- CSF microscopy, culture, PCR
- blood culture, from the haemorrhage sites
- laryngeal swab culture
- therapy cefotaxime, benzylpenicillin, chloramphenicol
   7-10 days
- complex MODS treatment
- complications amputation, cranial nerve impairment, deafness, hydrocephalus
- contacts ATB prophylaxis phenoxymethylpenicillin
- prevention tetravalent vaccine (ACYW135) + against group B (since 2014)

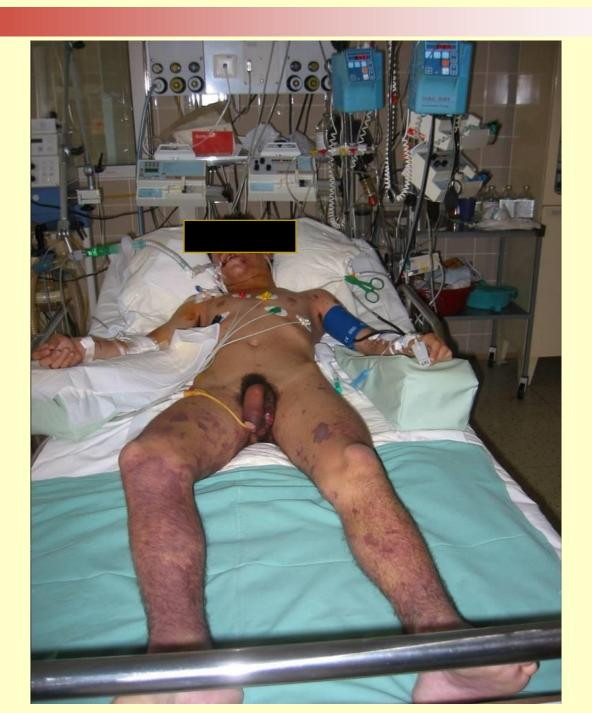

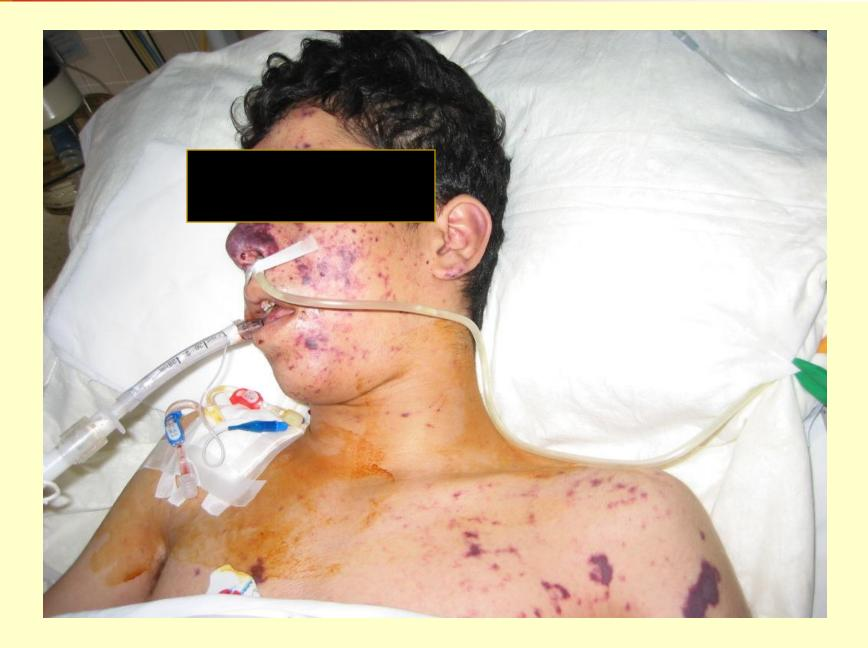

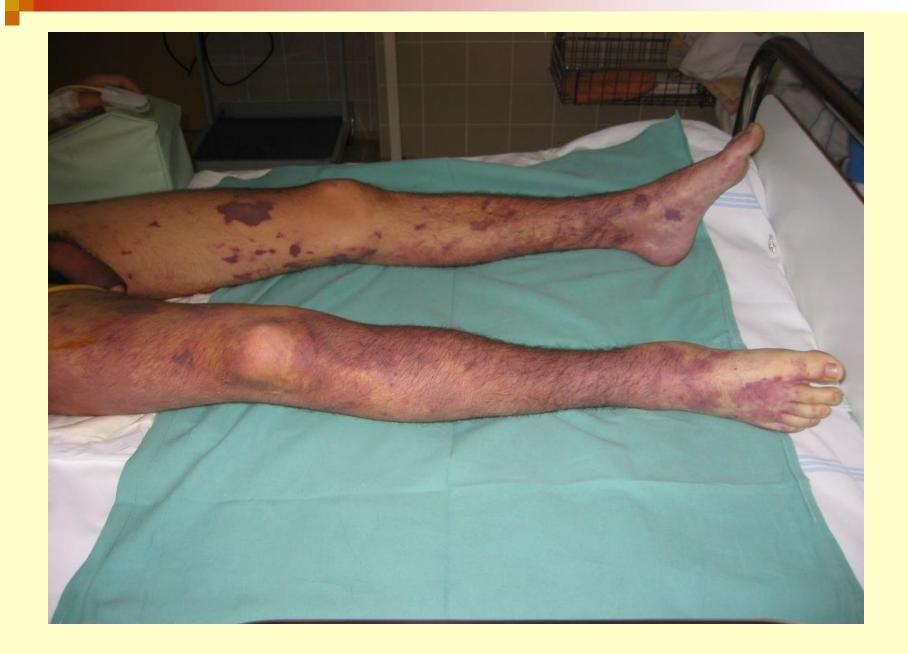

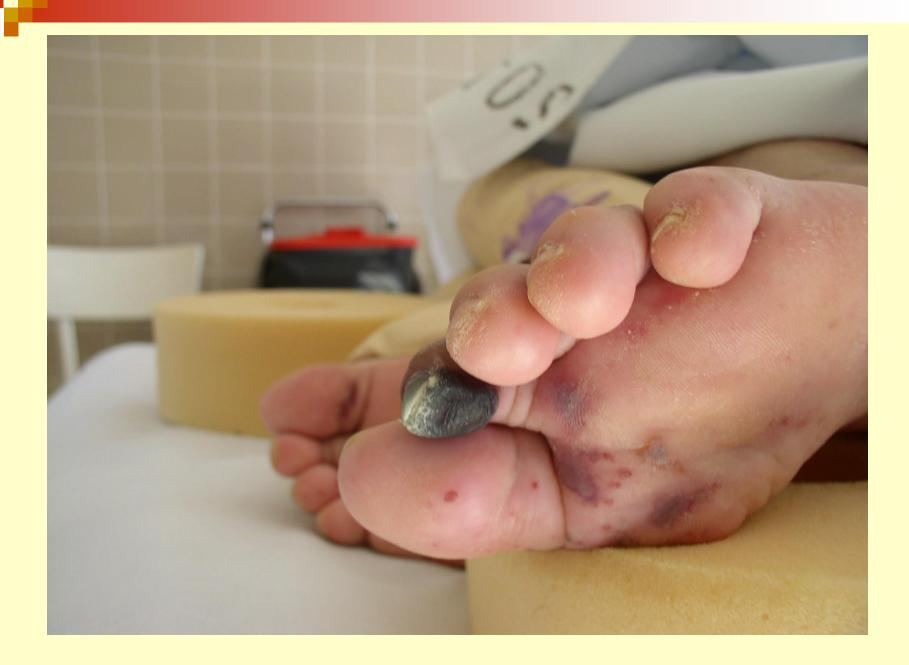

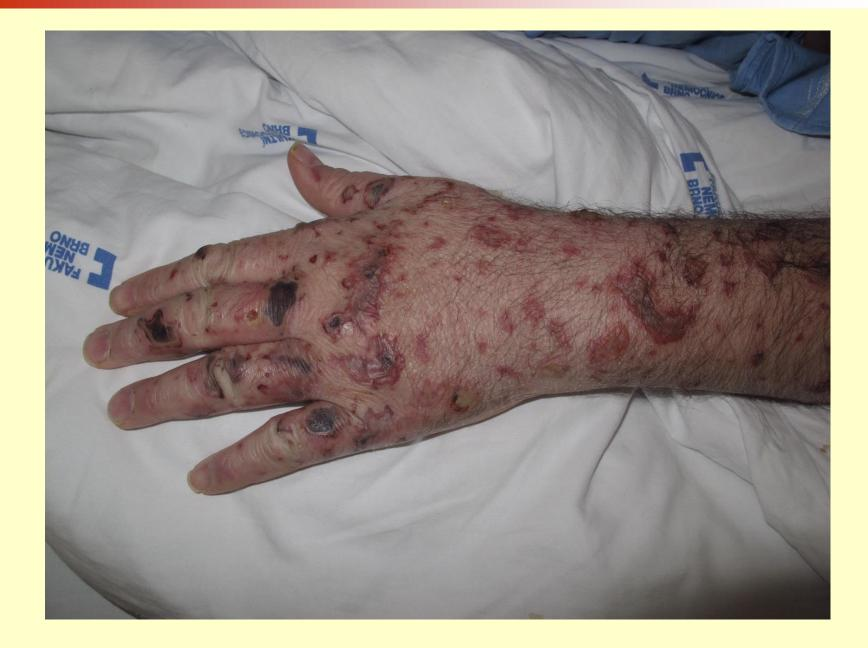

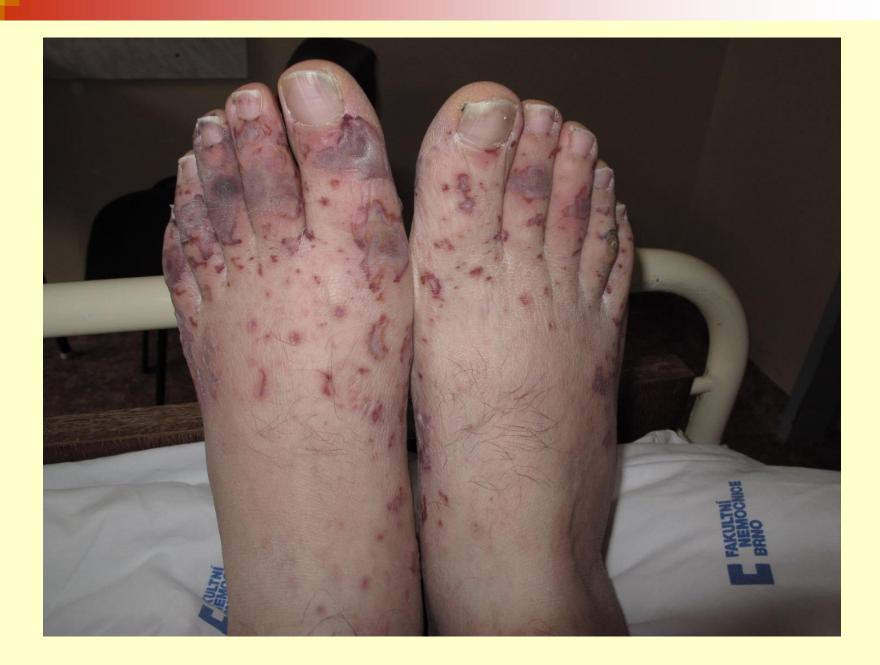

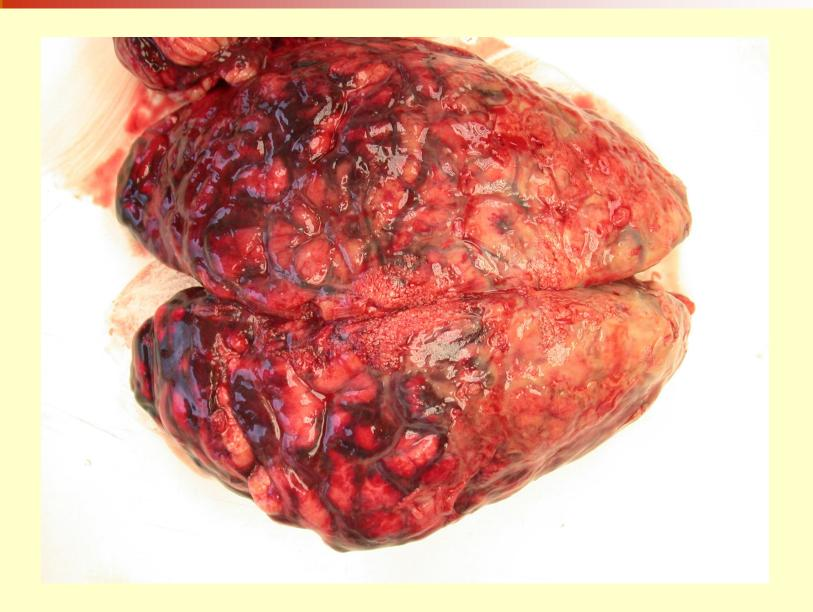

## Pneumococcal meningitis

- the most common cause of purulent ME
- secondary medium otitis, mastoiditis, sinusitis, pneumonia
- primary in immunodeficiencies, after splenectomy
- dgs respiratory disease history
- CSF microscopy, culture, antigens, PCR
- blood cultur, urine antigens, secretions culture
- CT scan of the paranasal sinuses, temporal bone
- therapy cefotaxime, benzylpenicillin
- treatment of the primary site! FESS, mastoidectomy
- preventions vaccination in risk groups, after pneumococcal ME

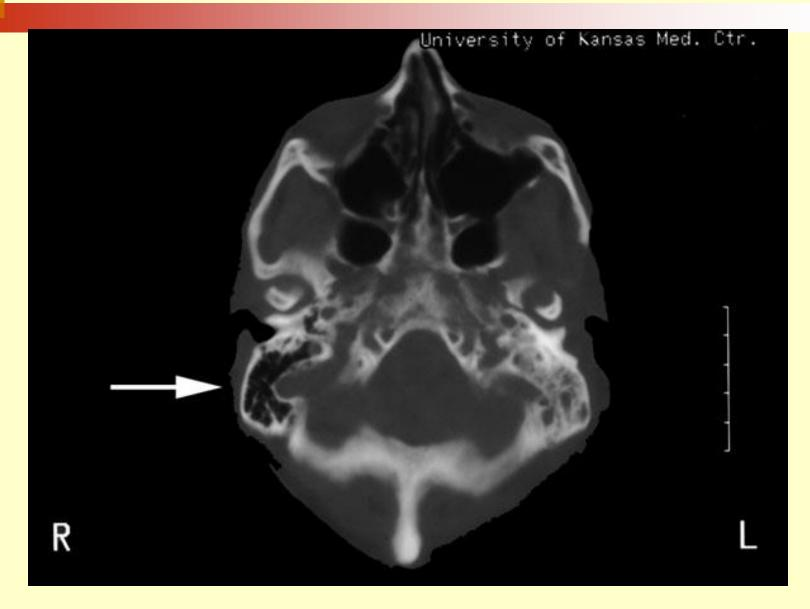

Pneumococcal meningitis with mastoiditis

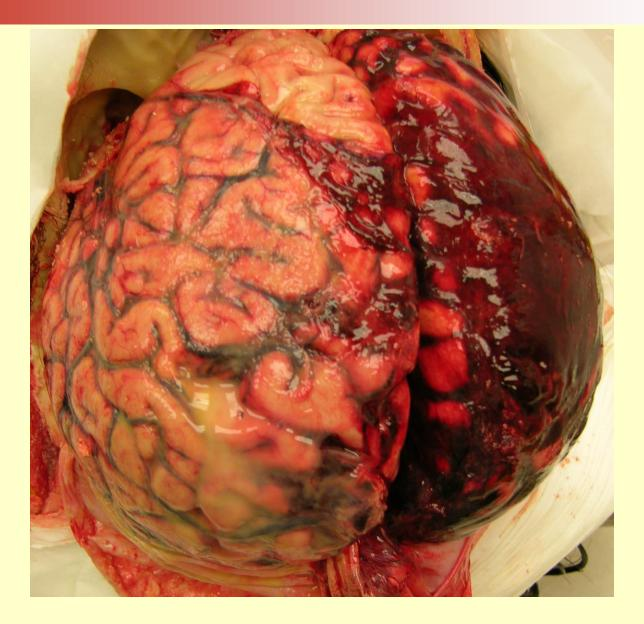

## Haemophilus meningitis

- in children of 5 months 5 years of age
- minimum incidence in the Czech Republic after implementing the state-wide vaccination in 2001
- primary and secondary
- follows respiratory diseases
- haemorrhage into skin

# Listeria meningitis

- newborns, patients of 60 years of age and older, immunocompromised
- adults (slow development of complications, initial gastroenteritis, less pronounced meningeal symptoms)
- newborns (up to 20% of ME)
  - □ perinatal (short before or during parturition) infection→ sepsis with ME
  - □ prenatal infection → general disease of the foetus affecting majority of organs granulomatosa infantiseptica
  - progress more gradual than in other ME types
  - CSF biochemistry like in purulent meningitis, cytology shows a high proportion of polymorphs
- therapy ampicillin 12-16g, meropenem

# Staphylococcal meningitis

- usually in these cases:
  - extra-intradural communication (trauma, neurosurgery)
  - □ presence of a shunt
  - haematogenous in sepsis, infective endocarditis
- treatment must involve searching for the source of infection
- possibility of induced inflammation associated with a staphylococcal abscess or spondylodiscitis

   not a classical ME, discrepancy between the CSF findings and the relatively good patient condition, practically also hard-to-distinguish forms

#### Shunt-associated meningitis

- around 20% shunts become infected and cause ME
- etiol. staphylococci (S. epidermidis, S. aureus), gram negative bacteria, enterococci
- clinical progress usually gradual
  - □ sub febrile temperature, headache, apathy, slepiness, vomitting
- dgs. brain CT distinguish shunt malfunction
- CSF microscopy, culture, PCR
- therapy meropenem, chloramphenicol, vancomycin + cefepime
- it is necessary to remove the infected shunt
- temporary external ventricular drain
- shunt re-insertion surgery after the treatment of the CSF

## Meningitis caused by gram negative bacteria

- E.coli, Kl.pnemonie, Ps.aeruginosa infants, old and immunocompromised patients
- prognosis always very bad
- therapy: according to sensitivity –thirdand fourth-generation cephalosporins, Meronem

#### **Basilar meningitis**

- etiology Mycobacterium tuberculosis
- incidence 0,5% TB patients
- frequently occurs alongside subclinical pulmonary TB→ME signs often the only symptom
- gradual progression of clinical symptoms
   differences in the CSF
  - □ hundreds of cell, predominantly monocytes
     □ ↑↑↑ protein, ↓ glucose, ↑ lactate, ↓ chloride

#### diagnostics

- □ PCR
- microscopy and culture (low sensitivity to low concentration of mycobacteria in the CSF)
- Evidence of miliary pulmonary TB (lung X ray, CT)
- □ indirect diagnostics
  - Mantoux II
  - Quantiferon

# Purulent ME of non-bacterial etiology

- mainly in patients with severe immunodeficiencies – tumours, after transplants, HIV patients
- subacute
- opportunistic pathogens
  - □fungal
  - Cryptococcus neoformans, aspergilus, yeast
     protozoa
    - Naigleria fowleri

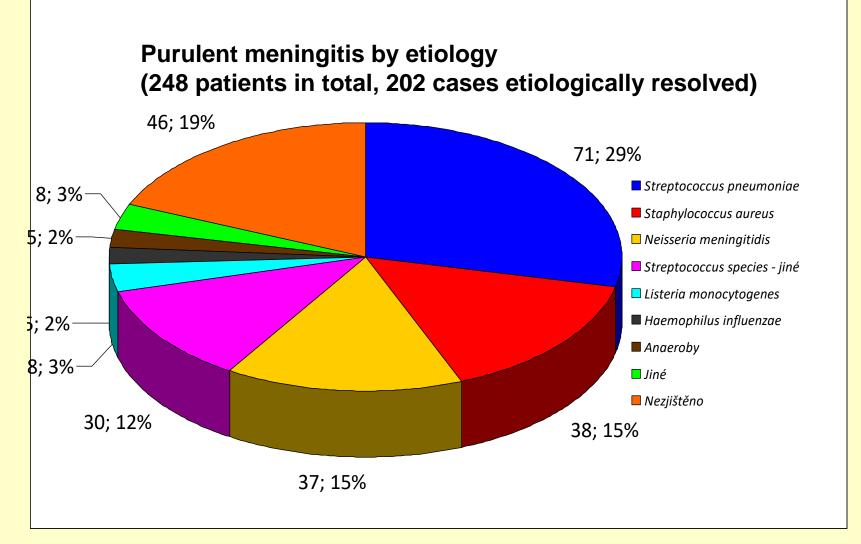

Purulent ME (primary+secondary) at KICH during years 2004-2011

Acute neurology and intensive care course in neurology

#### **Cerebral abscess**

- origin per continuitatem, haematogenous, after trauma, 20% cryptogenic
- etiol. streptococci, anaerobes, enterobacteria, staphylococci, fungi
- clinical subfebrile temperature, focal symptomatology, epileptic seizures, sometimes headache only
- dgs. brain CT / MRI
- CSF culture and PCR little benefit
- stereotactic aspiration of the affected site culture, PCR universal detection of microbial agents
- therapy cefotaxime + metronidazol + vancomycin, cefepime, meropenem, chloramphenicol
- peroral following treatment rifampicin + trimethoprim/sulfamethoxazole
- surgical evacuation of the affected site

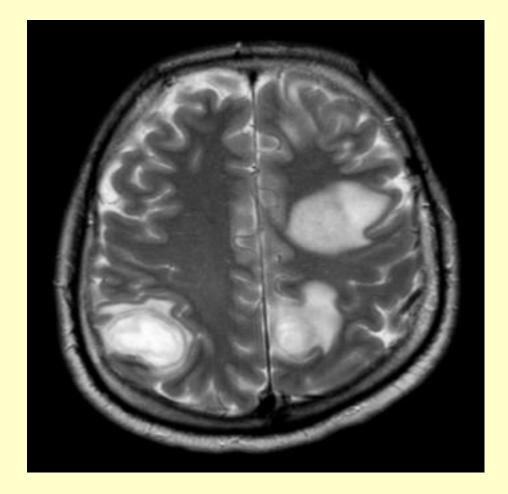

T2 weighted image, transverse – multiple hyperintense regions surrounded by oedema

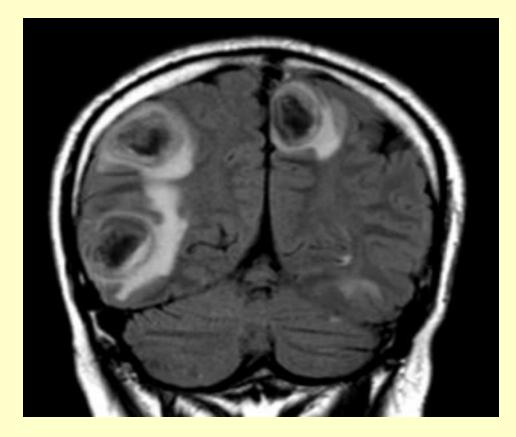

Coronal FLAIR – relatively thick walls of the affected site, content partly fluid (low-intensity signal), surrounding regions with high-intensity signal due to oedema

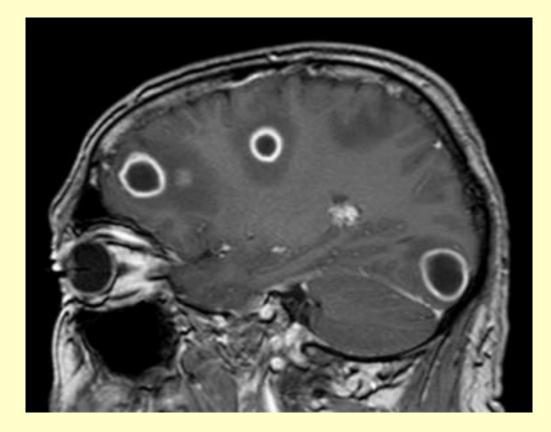

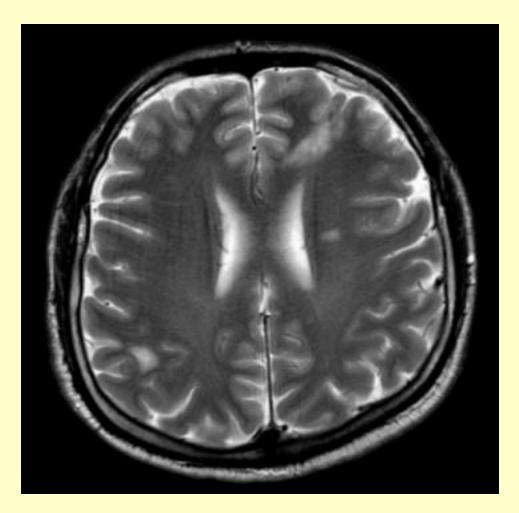

T2 transverse – several residual hyperintensities, significant regression of the findings

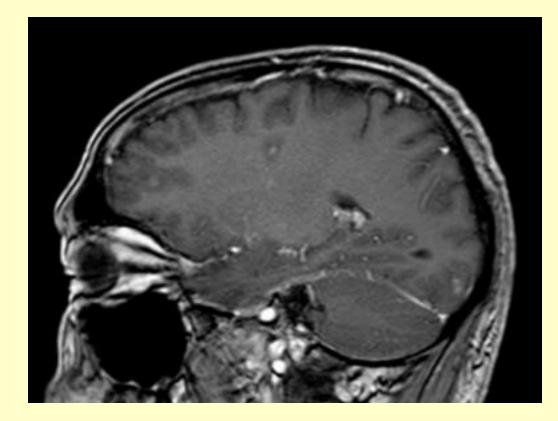

# Other focal purulent infections of the CNS

#### epidural abscess

spread of the purulent infection from surrounding tissues (pulpitis, sinusitis, mastoiditis, spondylodiscitis)

#### subdural empyema

infection of a subdural haematoma in a transient bacteremia

subdural, epidural vertebral canal abscess
free spread of the infection, across several vertebrae
most frequently *S. aureus* haematogenous in sepsis

## Aseptic meningitis

(the most common origin in the Czech Republic)

#### Tick-borne ME

#### 2 stages

 stage – fever, headache, weakness, influenza signs – lasts 3-7 days, then symptom regression
 Interval usually 2-7 days

#### 2. stage – neuroinfection

fever, strong headache peaking behind the eyes, vertigo, nausea, vomitting, photophobia, noise intolerance, impaired concentration, blurry vision, sleep disorders (somnolenceXinsomnia, sleep inversion), qualitative and quantitative impairment of consciousness, delirious states, epilept. seizures, pareses

#### form

- □ inapparent, abortive
- meningitic typical development
- encephalitic eyelid twitching and upper limb tremor
- encephalomyelitic weak paresis of the brachial plexus
- brainstem meningitis bulbar symptomps, impaired respiration and cardiac rhythm
- severe in patients of 60 years of age and over

#### Tick-borne ME

- CBC neutrophilia, CRP slightly elevated
- CSF serous appearance, hundreds to thousands of cells (polymorphs might prevail initially)
- serology serum, CSF, specific IgM
- treatment symptomatic
- prevention vaccination

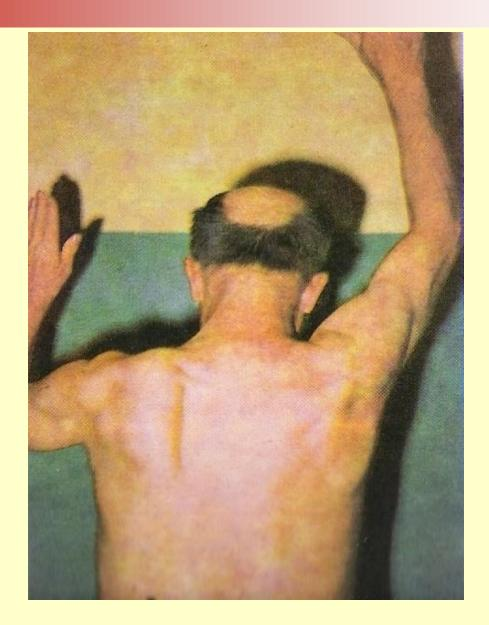

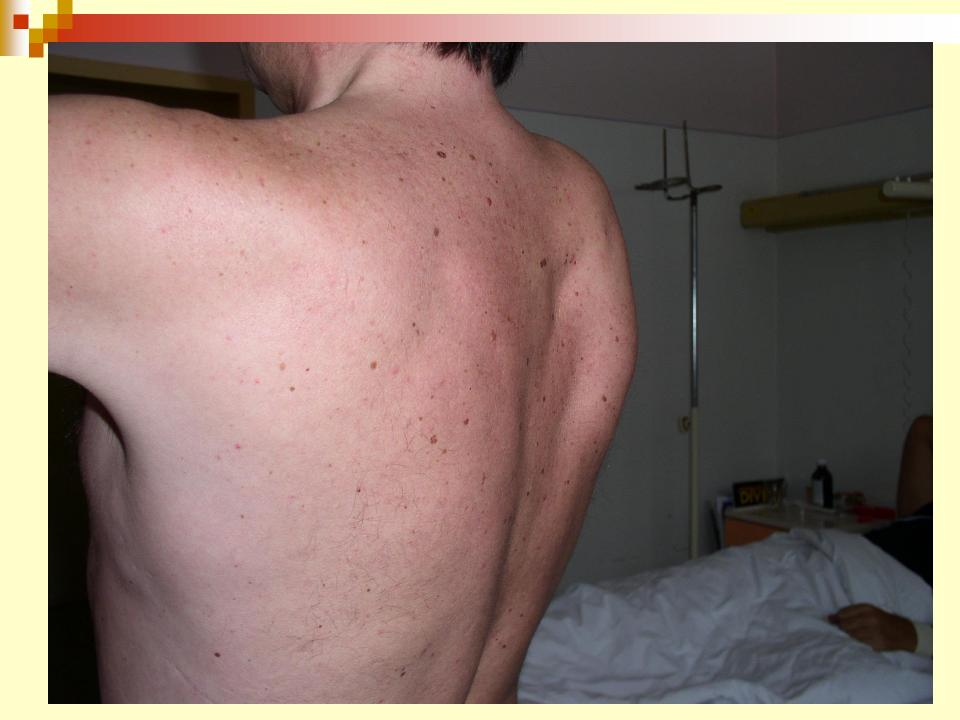

## Herpetic ME – HSV 1

- influenza symptoms, speech impairment, focal symptoms, impaired consciousness, spasticity
- CSF tens of polymorphs only, elevated protein
- PCR HSV from the CSF
- CT hypodense regions in the temporal lobe
- aciclovir immediately in case of clinical suspicion

#### Herpetic ME – HSV 2

- the most common cause of relapsing serous ME, patients tend to have relapsing eruptions of genital or perineal herpes
- milder symptoms, no necroses in the brain
- diagnostics: serous CSF inflammation,
   PCR evidence of HVS 2 DNA
- treatment: aciclovir, dexamethasone, mannitol 20%

## Herpetic ME - VZV

- varicella: cerebellitis occurs in 0,1% patients on 5th to 10th day of exanthema
- herpes zoster: VZV persists in neural ganglia after varicella – reactivation – centrifugal movement into the skin and centripetal movement into the CNS – serous CSF inflammation with signs of affected CNS + peripheral neuralgia (administration of aciclovir within 72h reduces the incidence of postherpetic neuralgias)

## Other viral infections of the CNS

- enteroviruses (ECHO, coxsackievirus) cause summer "influenzas", may cause CNS inflammations, no causal treatment, only symptomatic
- parotitis 50% patients also develop meningitis or encephalitis – benign
- measles and rubella viruses
  - nn early stages of diseases like ADEM (acute disseminated encephalomyelitis) severe with mortality rate of 3-5%
  - in immunocompromised patients within several weeks or months measles inclusion body encephalitis or subacute sclerosing panencephalitis

### Leptospirosis

- history stay in the nature, animal contact, drinking water
- in summer, 2 stages
- Weil's disease signs of meningitis, sepsis, renal failure, hepatitis with icterus, haemorrhage
- Ieucocytosis, thrombocytopenia, coagulopathy
- hepatopathy, renal failure, haematuria
- CSF hundreds of polymorphs (up to 1000/µl)
- CSF and serum PCR, culture difficult
- serology antibodies not positive until 3rd to 4th week
- ATB empirical benzylpenicillin, ceftriaxone, ampicillin

## Lyme disease

- disease with multiple organ failure, nervous system may be affected in both the early disseminated infection and the chronic stage, not lethal
- <u>cause</u>: Borrelia burgdorferi sensu lato, several genospecies, <u>B.garini</u>, B.afzelii, <u>B.bavariensis</u>, B.burgdorferi sensu stricto, B.spielmanni in the Czech Republic
- vector: tick, Ixodes ricinus in the Czech Republic, other transfer unconfirmed, borrelias may be carried by ticks of all 3 stages

#### nervous system affected in early infection generalisation

- meningitis alone or with peripheral paresis of CN VII, less commonly other cranial nerves (e.g. oculomotor)
- meningoradiculoneuritis = Garin-Bujadoux-Bannwarth syndrome (most common) – excruciating radicular pain especially at night, impaired skin sensitivity, limb, thoracic muscle, cranial nerve paresis

#### chronic disseminated infection

(meningo)encephalitis, myelitis, – headache, sleep disorders, paresthesia, pareses, fatigue, emotional unstability, impaired memory, chron. radicular night pains

affects the peripheral nervous system (associated with acrodermatitis)

 CSF tests always necessary – three conditions must be met to diagnose an acute neuroborreliosis – serous inflammation in the CSF + intrathecal synthesis of specific antibodies + clinical symptoms

treatment: ceftriaxone i.v. 14-21 days, doxycycline if allergic, or corticosteroids in paretic patients, rehabilitation

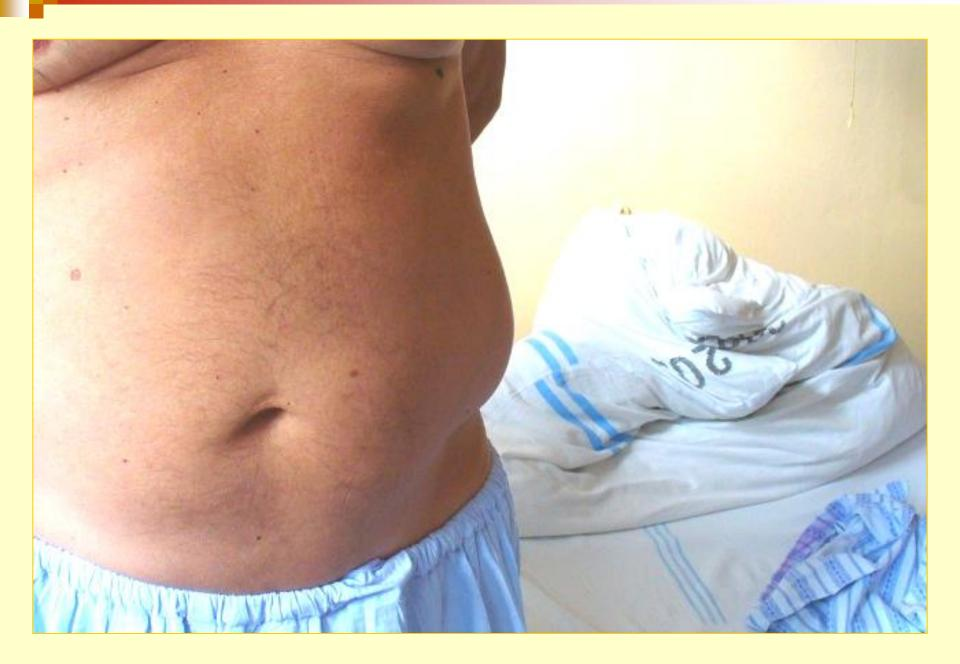

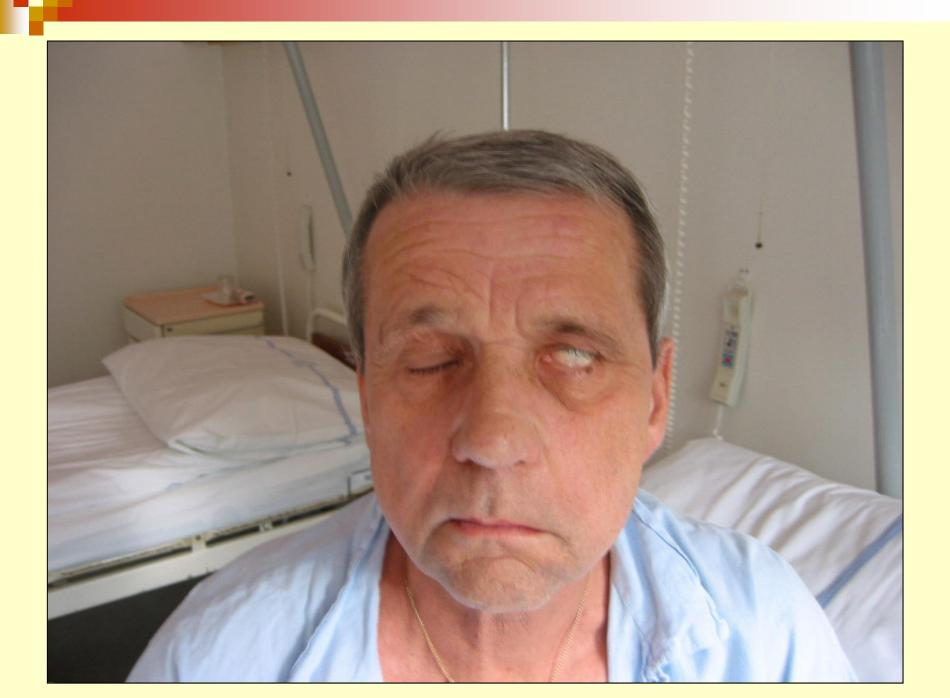

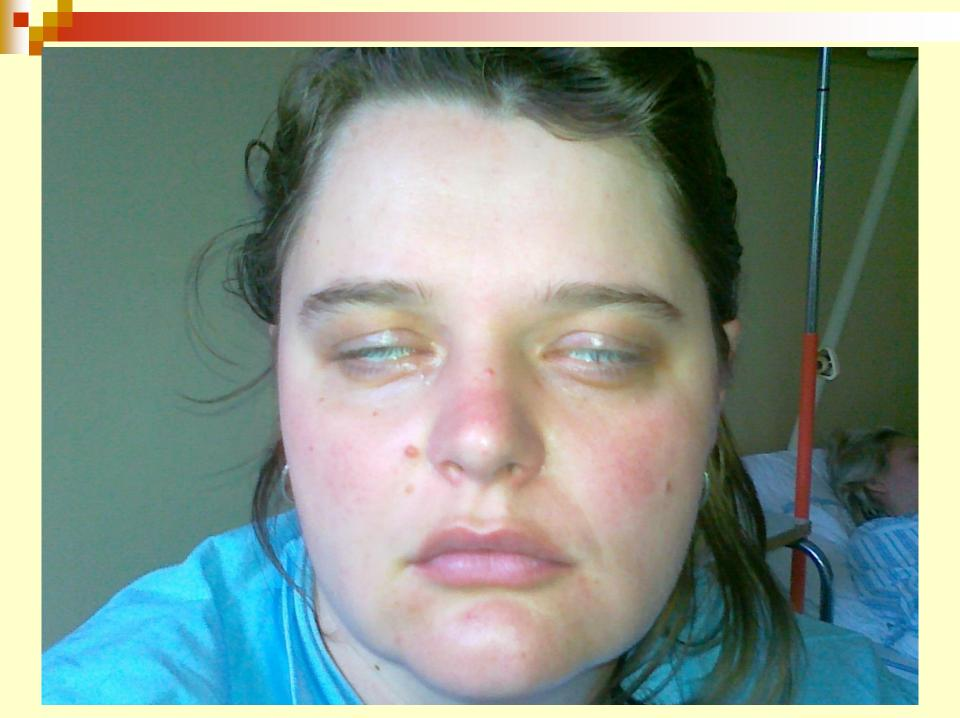

## Neuroinfection in syphilis

- growing incidence of STDs over the past few years – CNS impairment must be taken into consideration
- may be acute or chronic, associated with 10% of latent forms of syphilis, disappears spontaneously in 70% cases
- diagnostics: evidence of antibodies in the CSF – intrathecal synthesis
- ATB ceftriaxone

early syphilitic meningitis or ME – during the 2nd stage – headache, nausea, vomitting, confusion, potential spasticity, cranial nerve pareses, including impaired hearing, rarely hydrocephalus

Subacute and chronic ME used to occur before the ATB era, progression gradual, patients develop tabes dorsalis with typical gait and impaired proprioception, gradual development of dementia and immobility – progressive paralysis

Meningovascular syphilis within 3-9 years after the infection – character of a cerebral infarction

 Gummatous neurosyphilis – gummata arise from the pia and gradually pass to the brain and the spinal cord, CT scans may simulate tumour scatter

#### Aseptic meningitis consequences

- frequent headaches
- lack of concentration, productivity; fatigue, sleep and memory disorders – postencephalitic syndrome
- residual pareses of cranial nerves and limbs
- epilepsy
- organic psychosyndrome
- dementia in older patients
- psychomotor retardation in children

# Thank you for your attention.