Roentgen tube – x- ray tube:

Cathode – anode – tension



Catode (heated) - electrons –against anode – brake - x ray radiation originates

 Imaging method completing clinical examination of patients

Principle:

X- rays going through various materials (tissues) are absorbed – image on the film

(a special suspension AgBr – silver bromide) or digital receptors

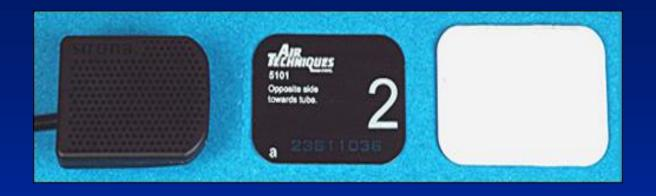

Rigid CCD Digital Sensor Sirona Dental Systems, LLC

Digital Phosphor Plate Air Technique, Inc.

F-Speed Dental Film Kodak Dental Systems

Roentgen tube X ray tube

Cathode
wolfram
(tungsten) filament inside
(heated – brought to white heat)

Focus – made of wolfram

Anode -



Extraoral and intraoral radiography

Extraoral:

The film is placed outside of oral cavity

- OPG (orthopantomography)
- Teleradiography
- Special projections of a skull (posteriorly anteriorly)
- Half axial
- Side projection (TMJ, mandible)
- CT

Extraoral and intraoral radiography

Intraoral – the film is placed in the oral cavity – a special x-ray apparatus.

- Teeth
- Alveolar bone
- Periodontal space
- Fillings
- Caries
- Level of endodontic treatment







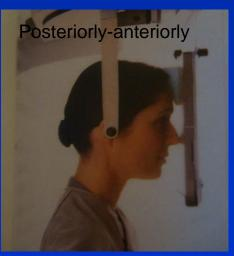

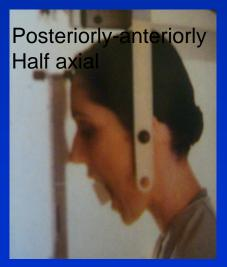

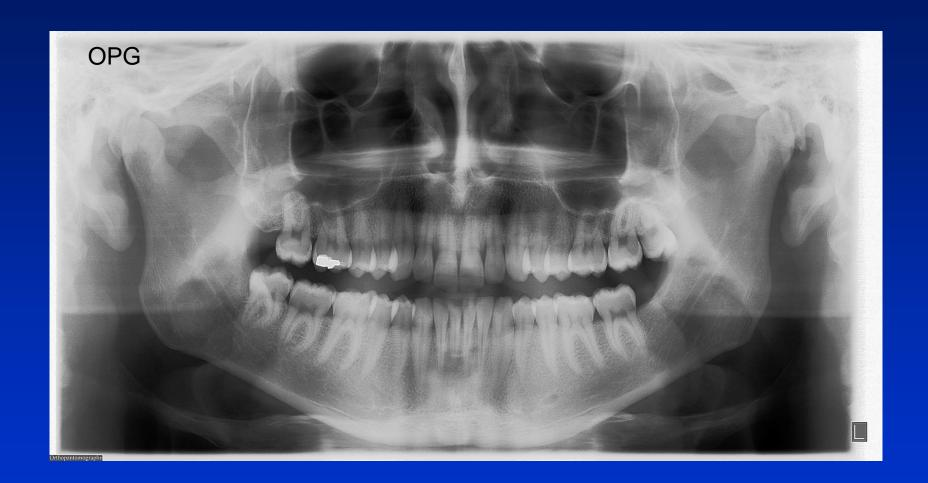

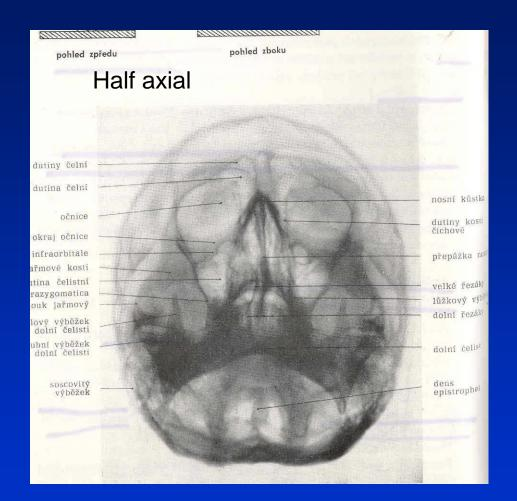

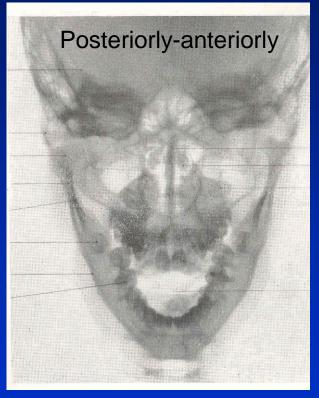

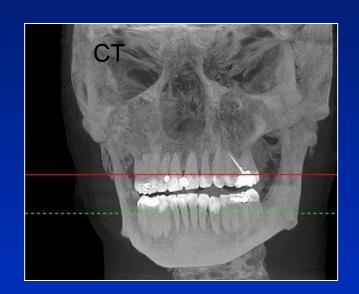

CT, 3D possibility

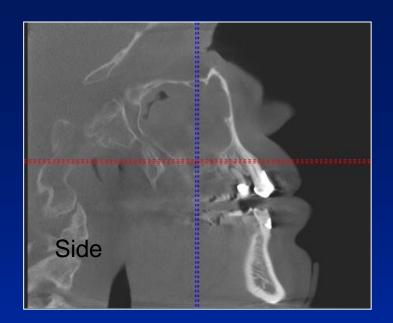

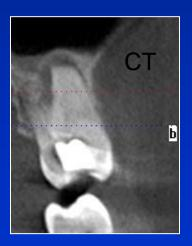

Intraoral radiography

Film or recepotor placed in oral cavity Special apparatus

- Teeth
- Alveolar bone
- Periodontal space
- Fillings
- Caries
- Impacted teeth
- Level of endodontic treatment

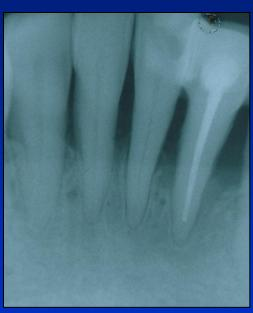

Position of the tubus

In vertical plane

In horizontal plane

In vertical plane

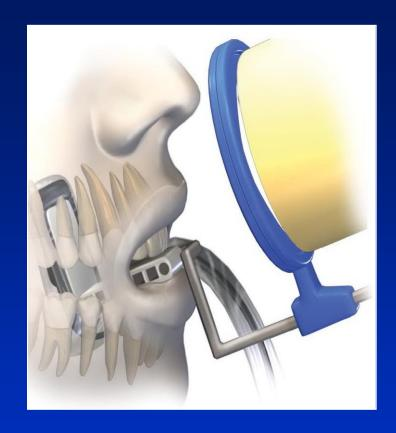

Paralleling technique
Film or receptor in a special holder
Parallel to long axis of teeth

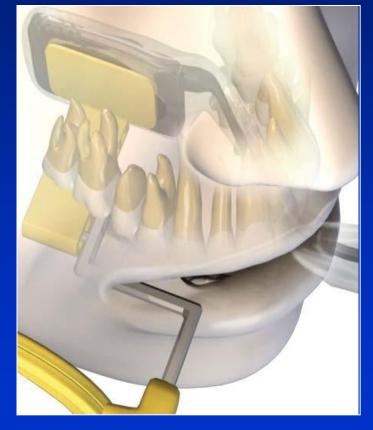

If paralleling technique is not possible use the bisecting angle technique

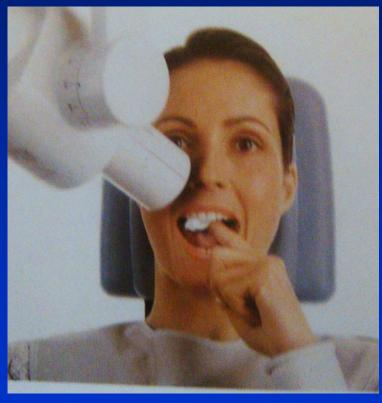

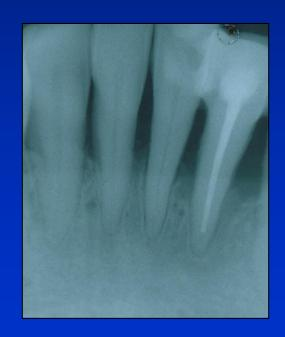

Bisecting angle technique – isometric radiogram

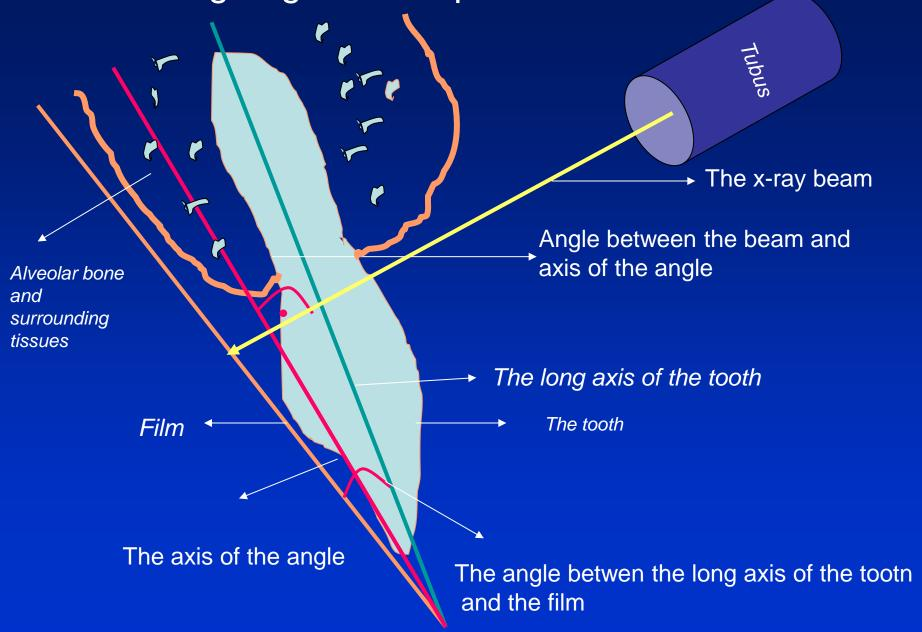

Hypometric and hypermetric picture

Hypometric – the picture is smaller

Central beam goes perpendiculary on the tooth

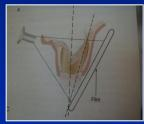



Hypermetric picture – the picture is bigger

- central beam goes perpendiculary to the film paprsek goes perpendiculary to the film.

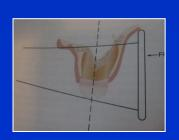

The tubus can have various position

Apical projection: the central beam goes through the apex area

 Periodontal projection: the central beam goes through the uper third of the root

 Coronal projection: the central beam goes through the crown.

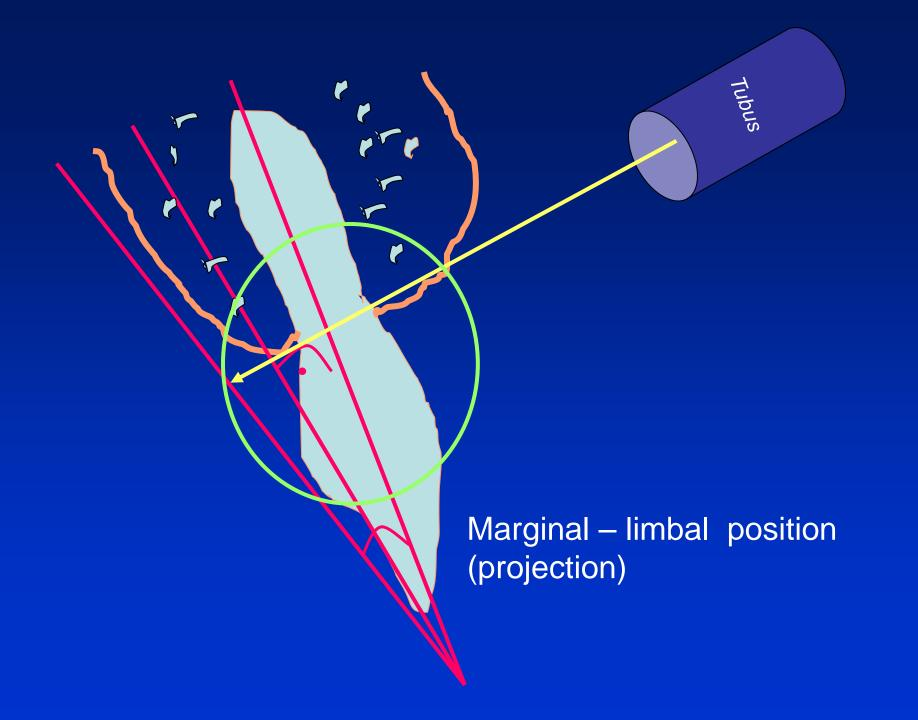

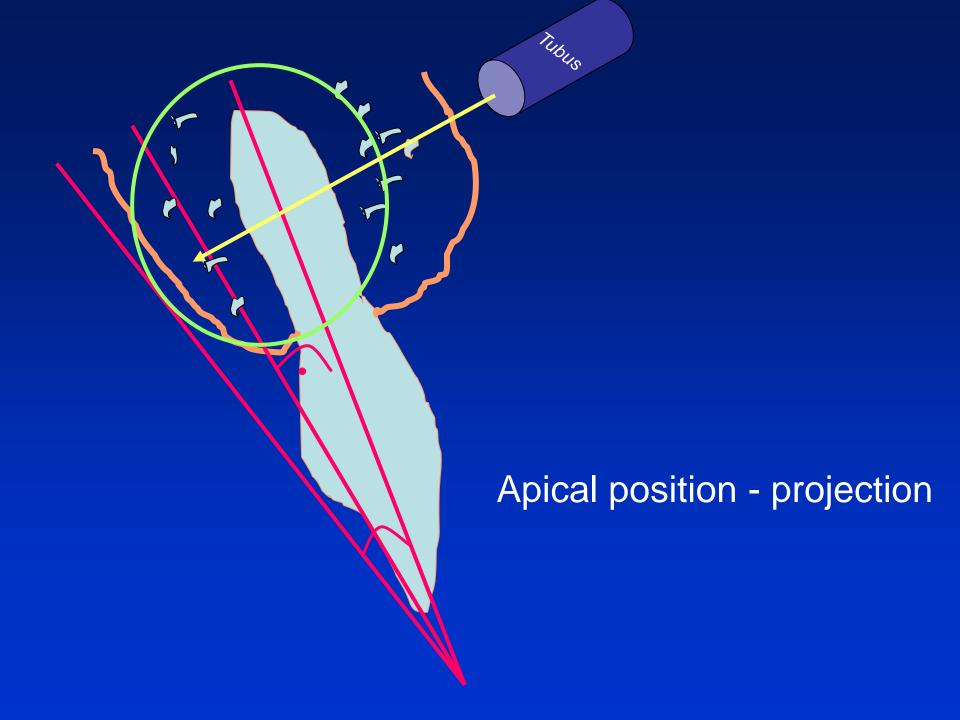

In horizontal plane

Orthoradial and excentric projection

- Orthoradial the central beam goes parallel to interdental septa
- Excentric— the central beam goes from distal or mesial side. (Useful for endodontics or impacted teeth esp. canine)

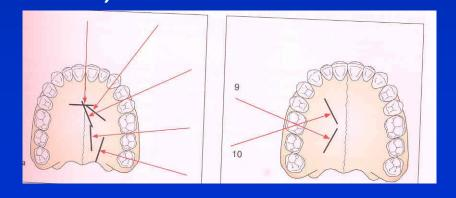

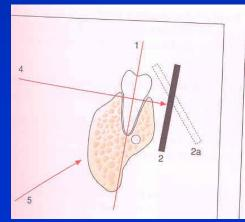

Bitewing

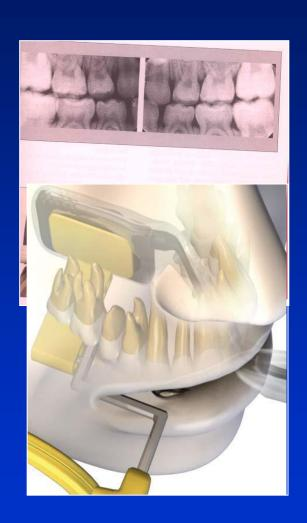

Film or receptor is placed in a special holder, patient bites into

The central beam goes parallel to interdental septa
Crowns of teeth are well seen
– good for early diagnosis of dental caries in posterior area

Principle of imaging

• Irradiation is absorbed in various materials esp. in hard tissues. Accc to amount of absorbed irradiation radioopacity or radiolucency can be seen.

Radiolucency – dark Radioopacity - white

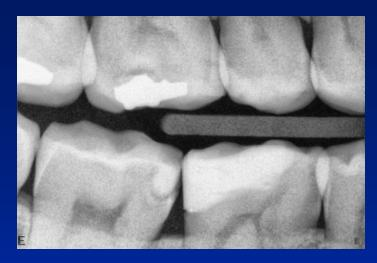

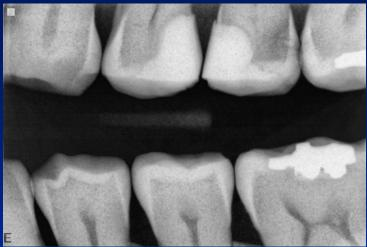

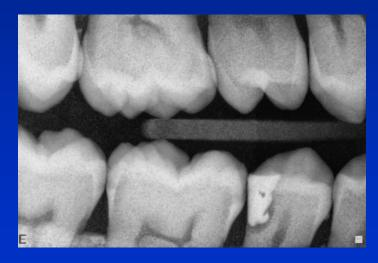

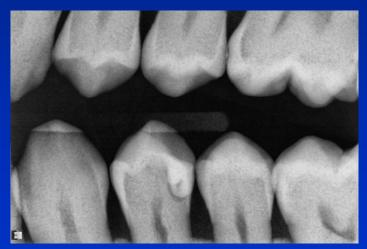

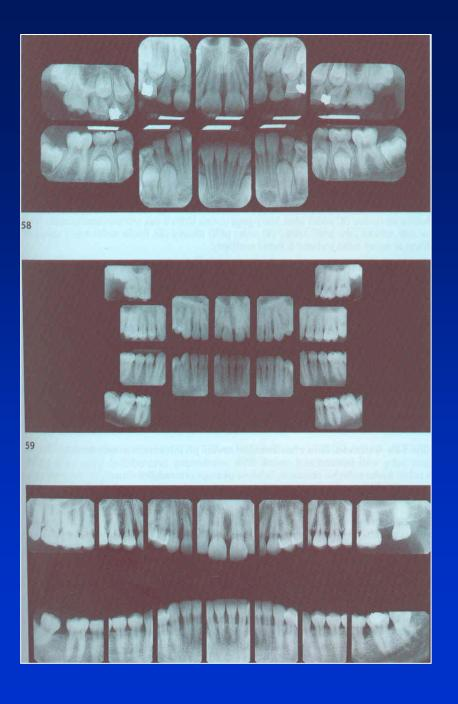

Rtg status

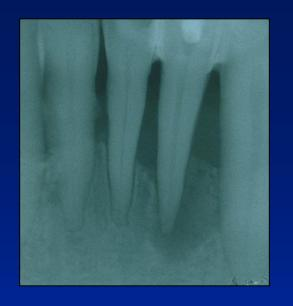

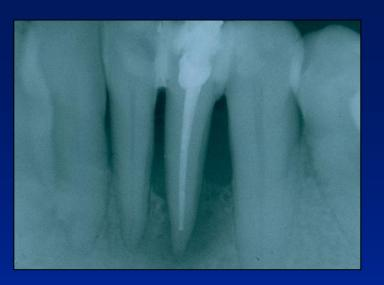

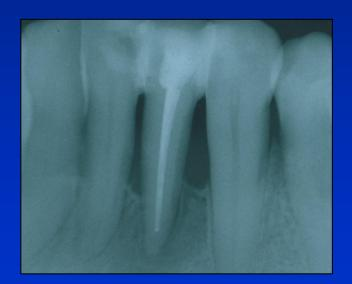

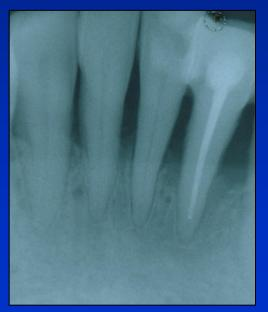

i.o.

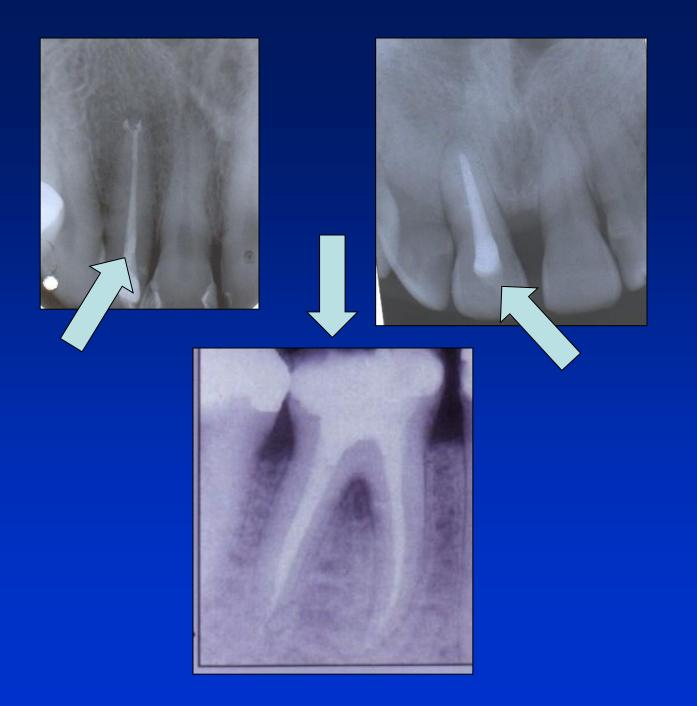

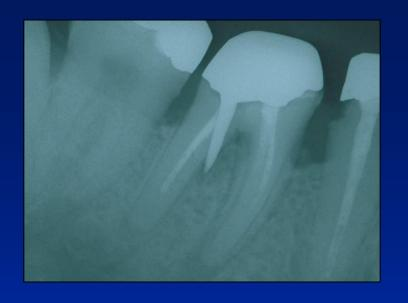

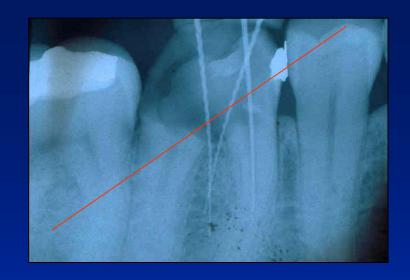

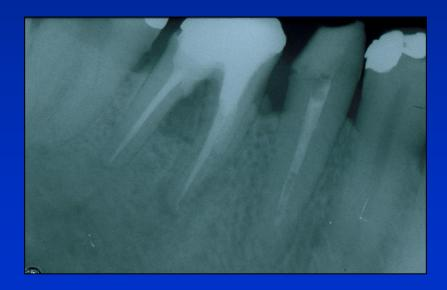

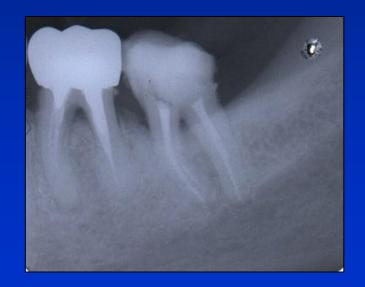

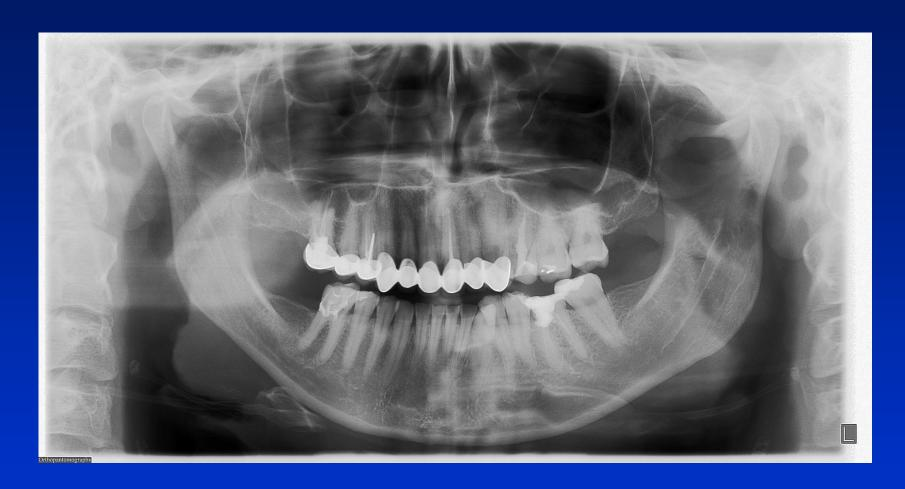

OPG

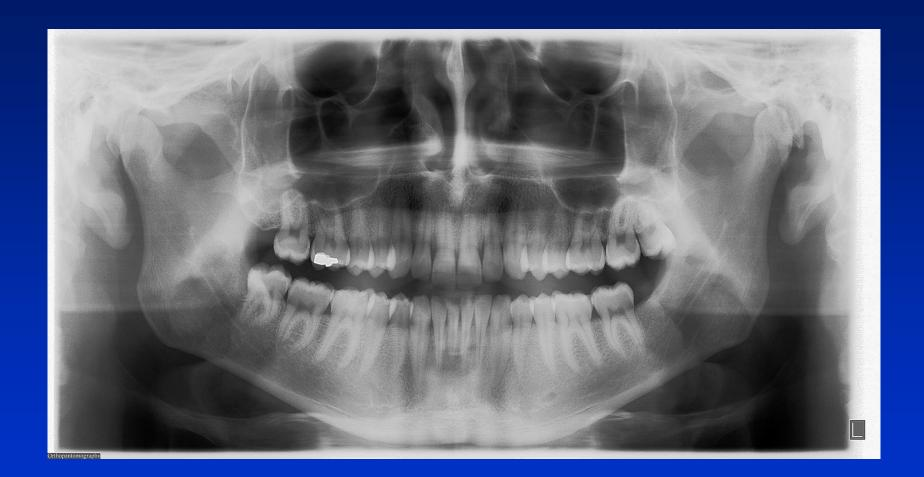

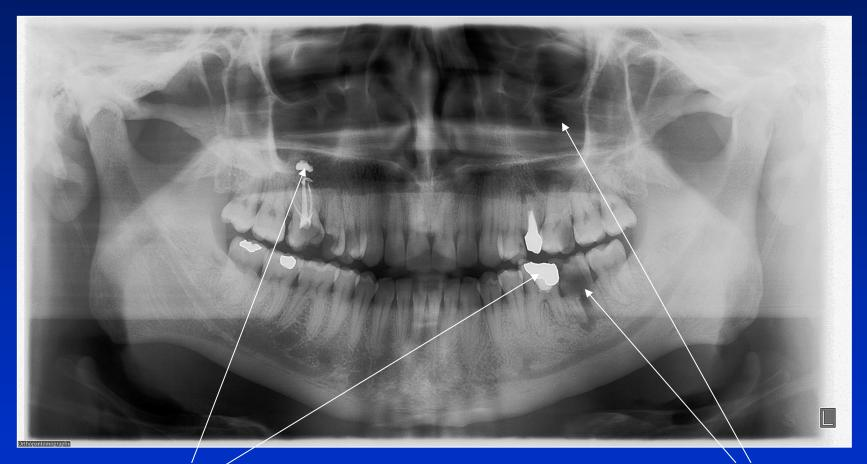

radioopacity

radiolucency



CBCT









