

Congenital disorders

Z. Rozkydal

P. Janíček

Congenital abnormalities

The child is born with them

1. Typical - genetic, chromosomes and genes abnormality, familiar occurrence
2. Atypical – not genetic
embryonal damage
during pregnancy

Gene mutation

Chromosomal disorders

Autosomal dominant transmission

Autosomal recessive transmission

X-linked disorders

Classification

1. Genetic disorders of cartilage and bone growth
(Achondroplasia, epiphyseal dysplasia..)

2. Collagen disorders

Osteogenesis imperfecta, Marfan syndrom
Neurofibromatosis ..

3. Enzyme defects

Mucopolysacharidosis, Gaucher disease..

4. Chromosome disorders

Down syndrom ..

Classification

1. Disturbance of the form (shape)
2. Disturbance of separation
3. Duplication
4. Gigantism
5. Hypoplasia
6. Congenital constrictions
7. General deformities

1. Disturbance of the form

A. Transversal defects

- terminal
- intercalary

B. Longitudinal defects

- terminal
- intercalary

Terminal defects

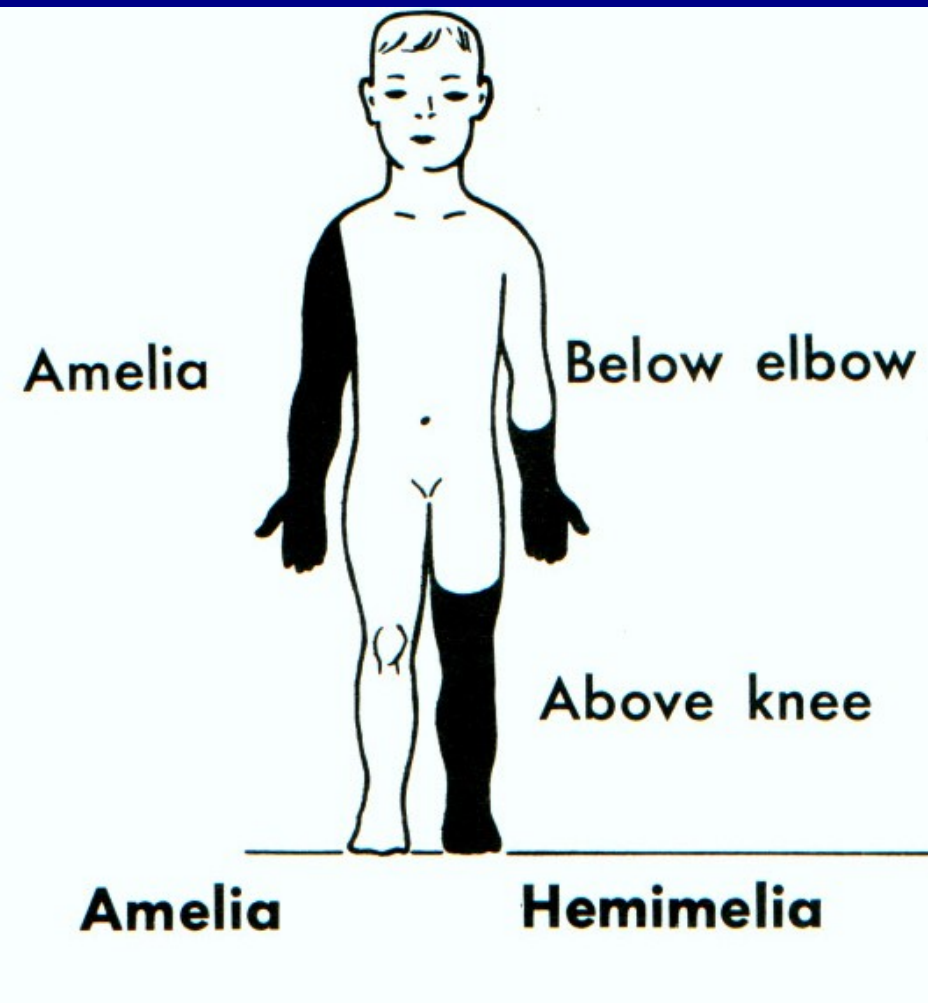

Obr. 1

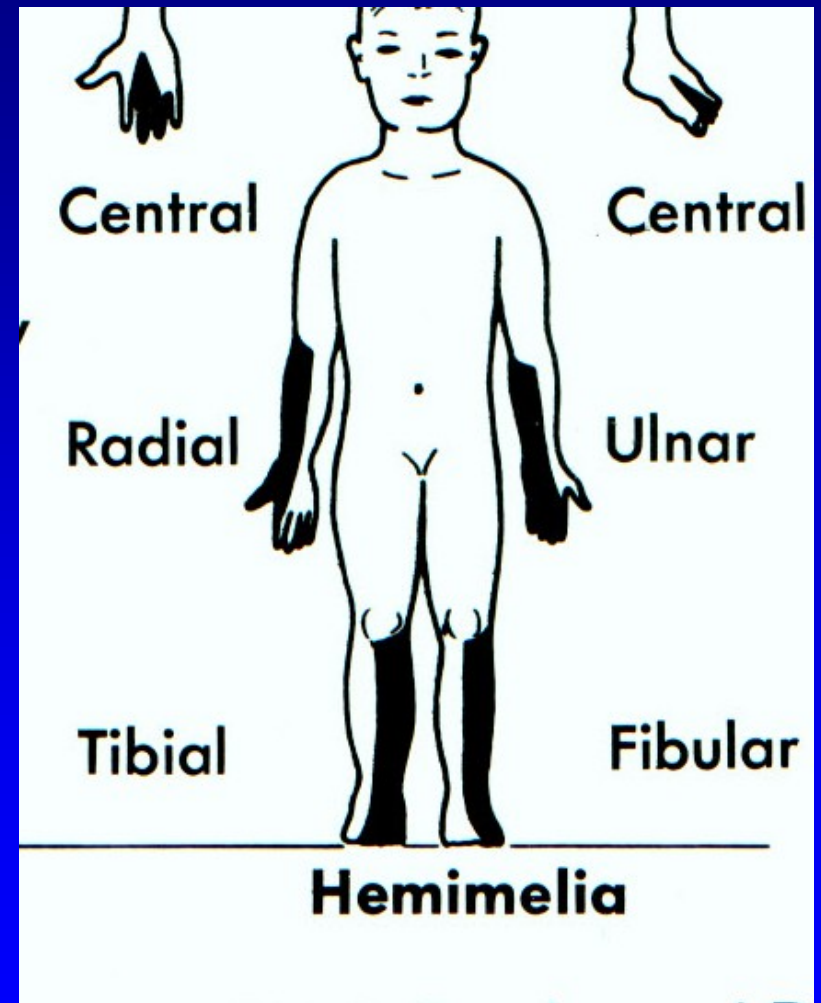

Obr. 2

Intercalary defects



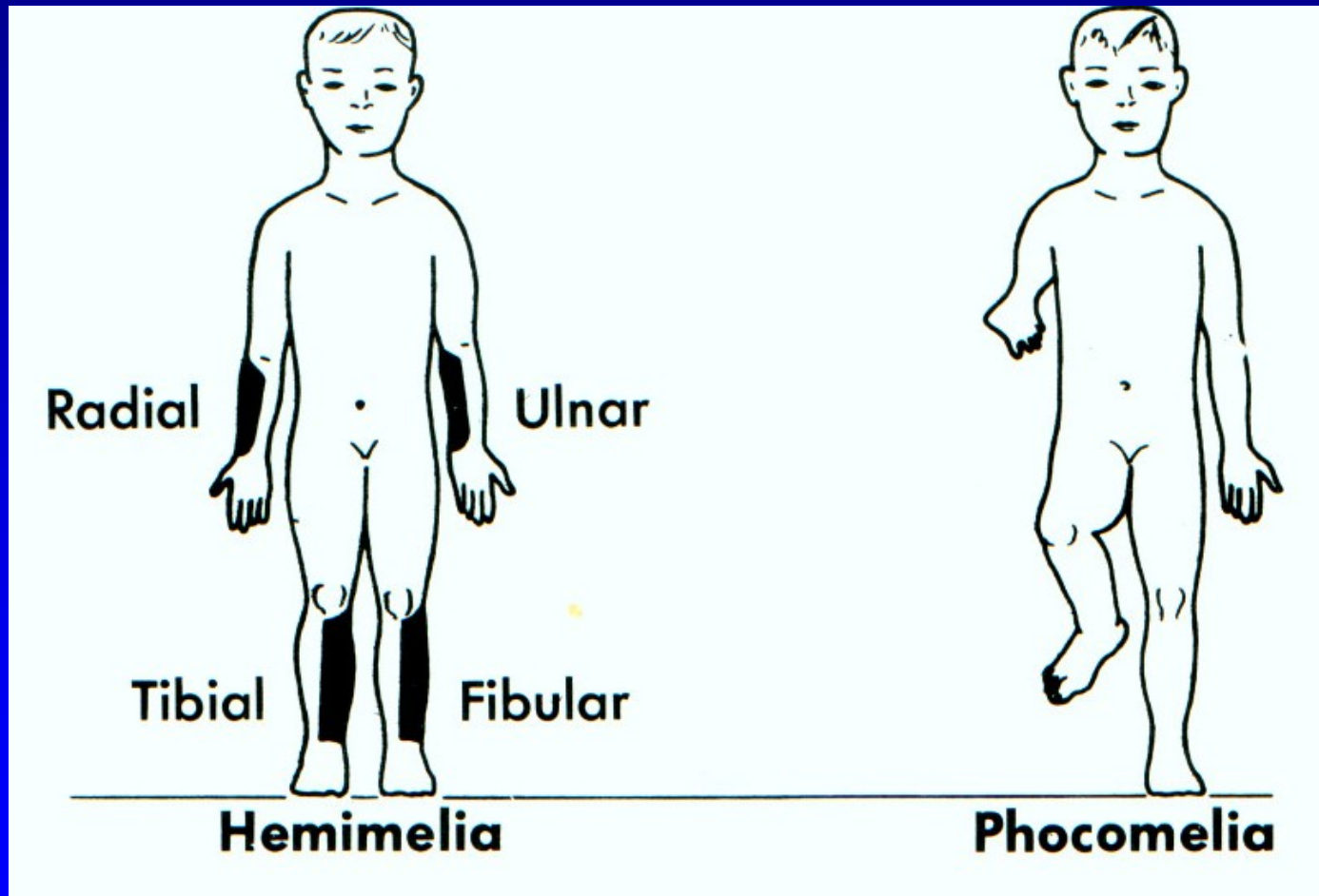

Focomelia



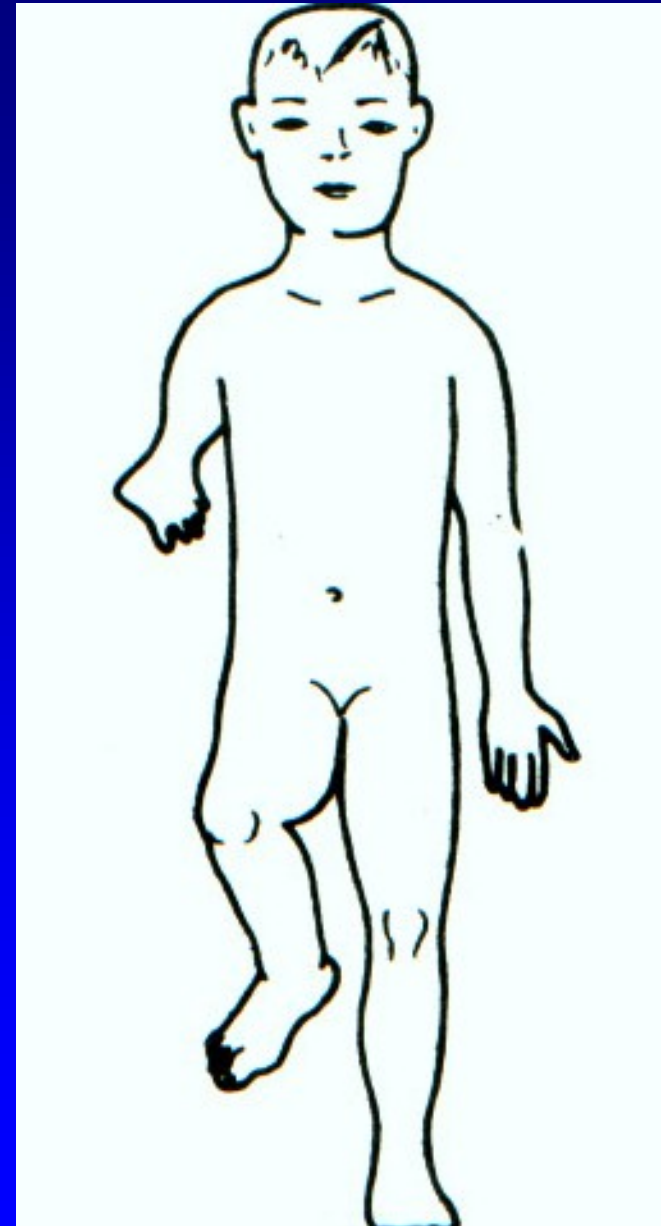

Obr. 4

Congenital aplasia of fingers



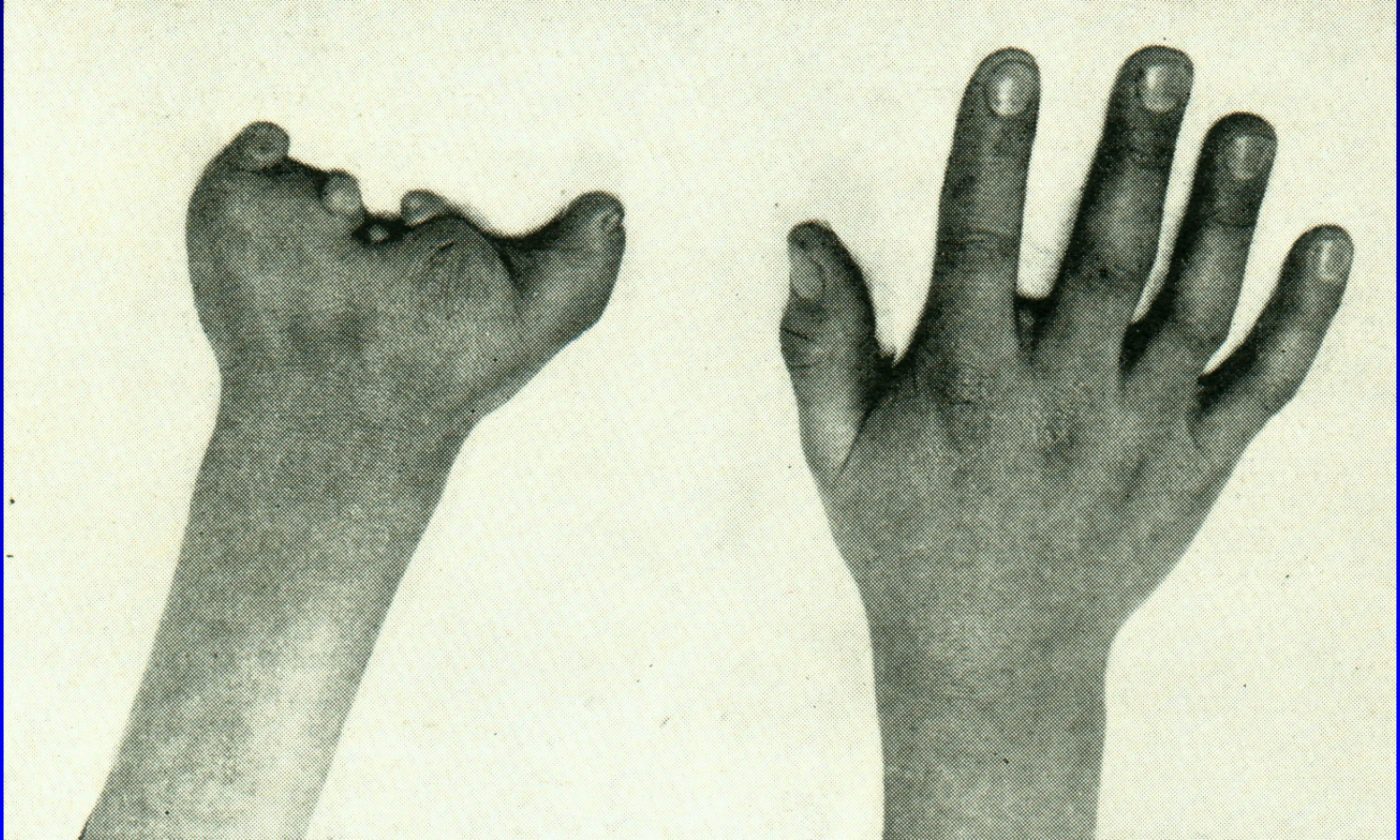

Obr. 5

Dysostosis cleidocranialis

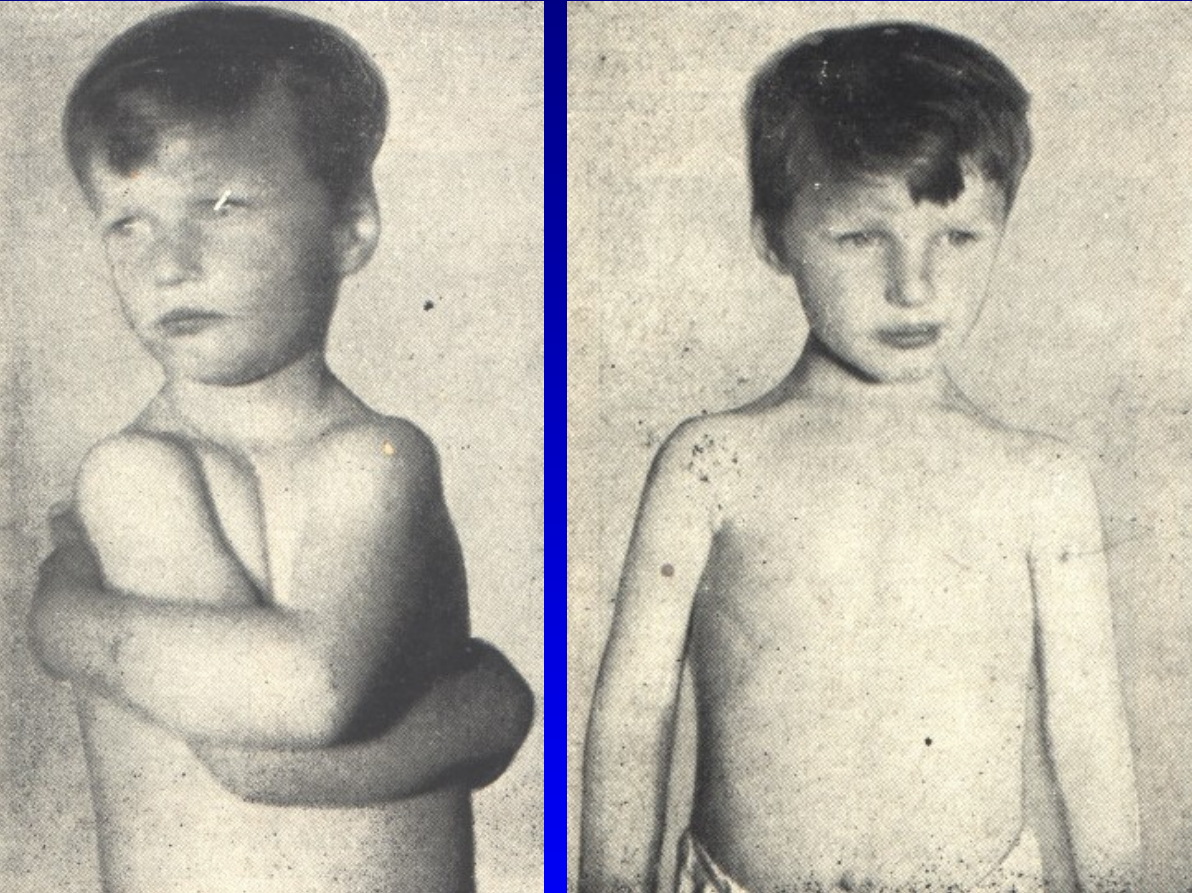

Absence of clavicle

Obr. 6

Congenital aplasia of radius

- manus vara



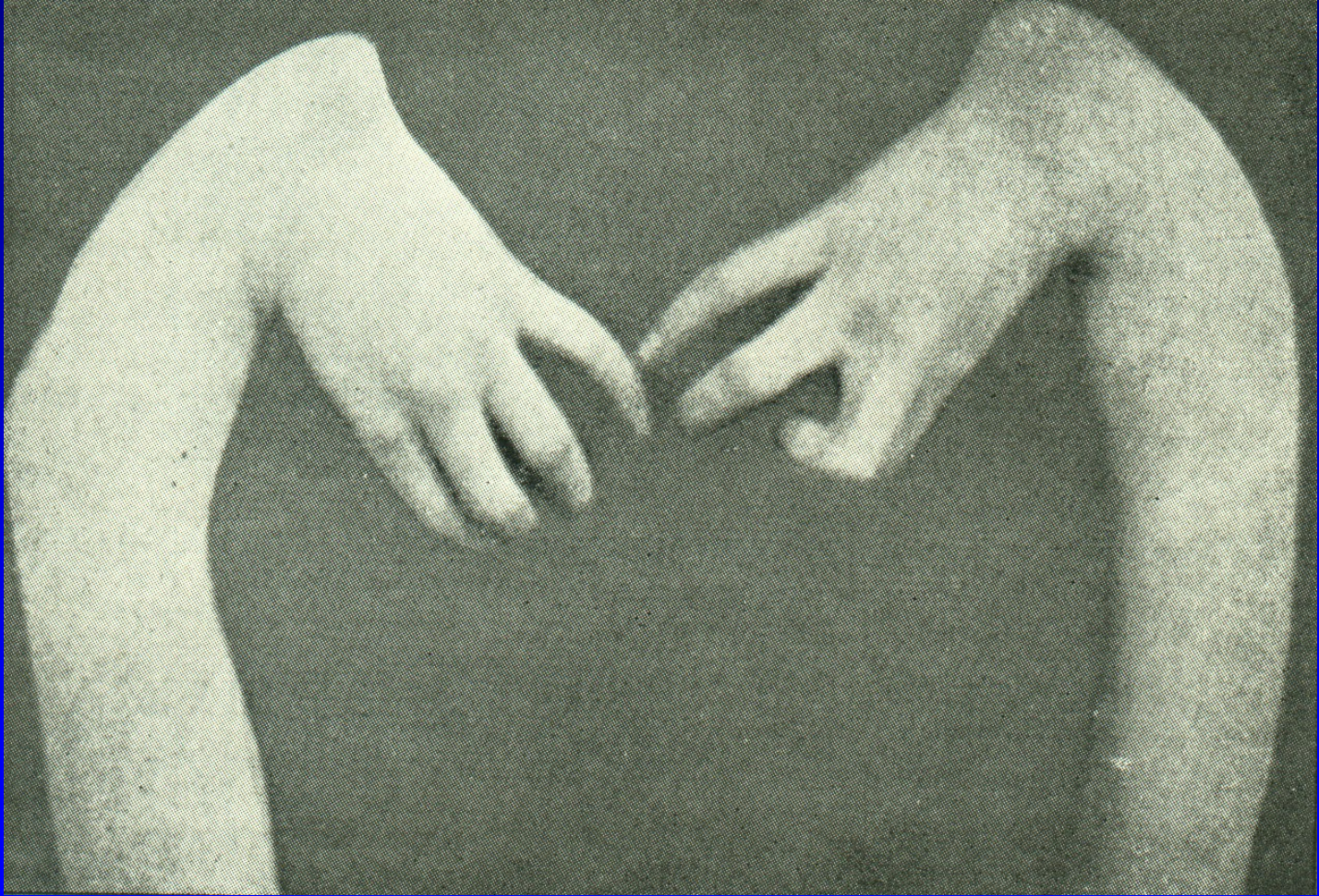

Obr. 7

Correction surgery for manus vara



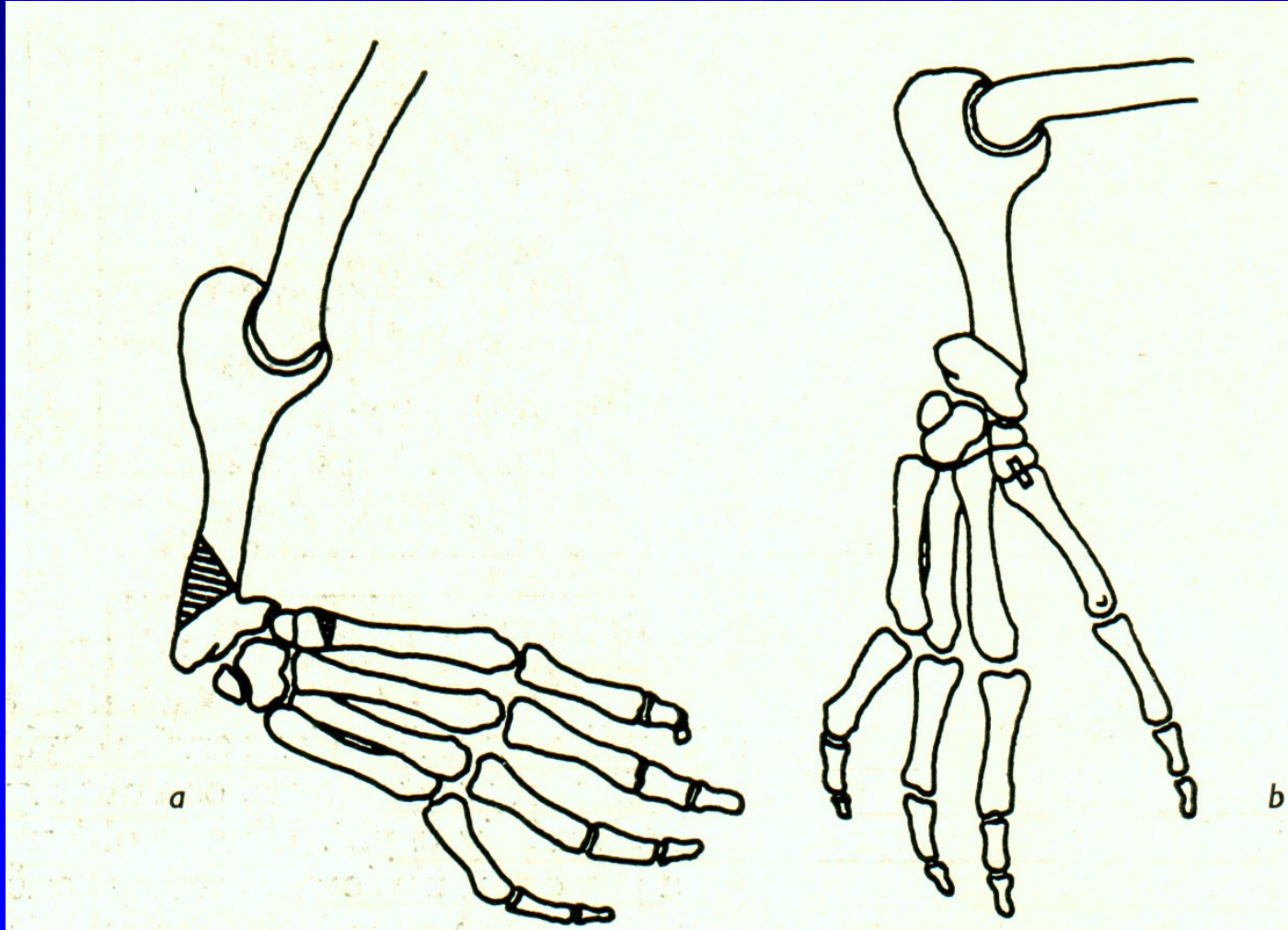

Obr. 8

Cleft hand



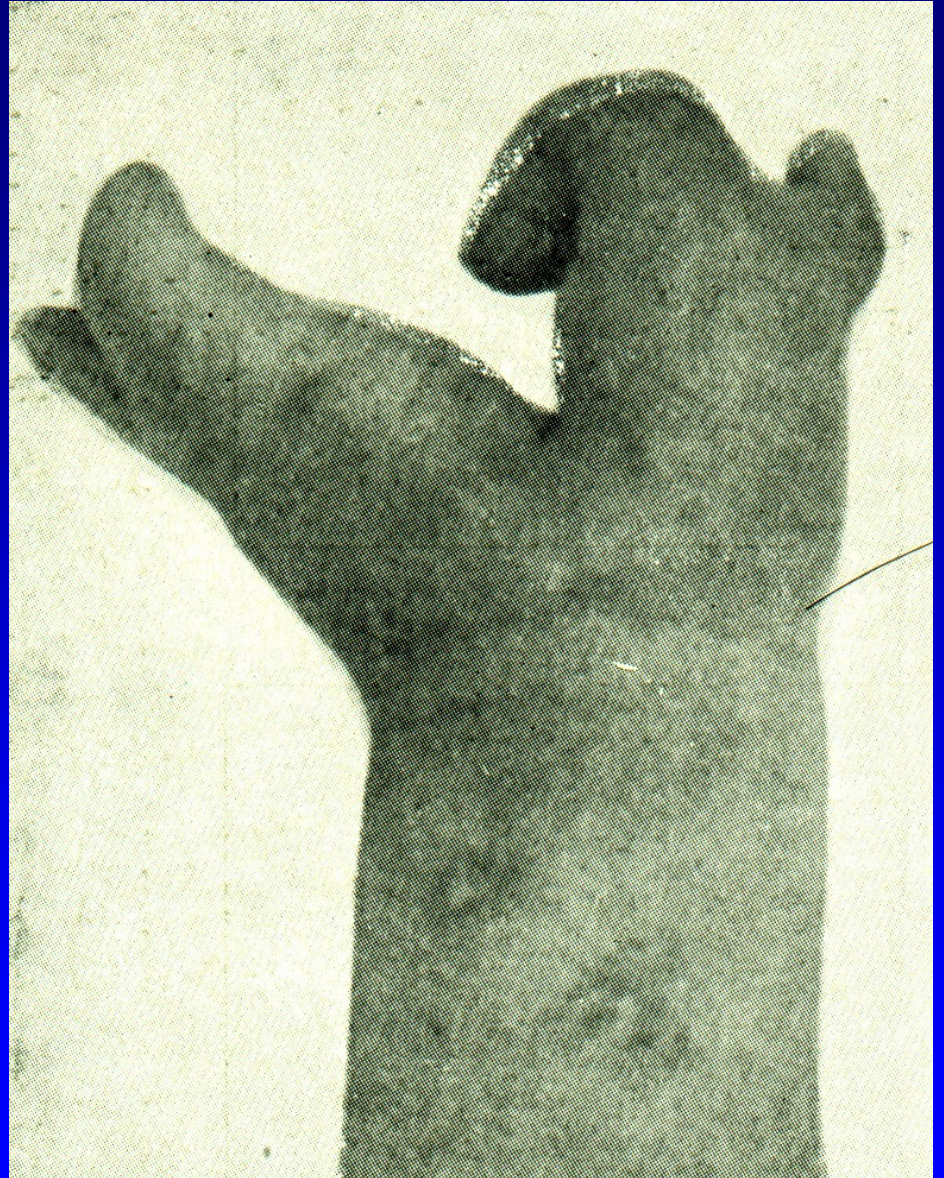

Obr. 9

Aplasia of the femur

Obr. 10



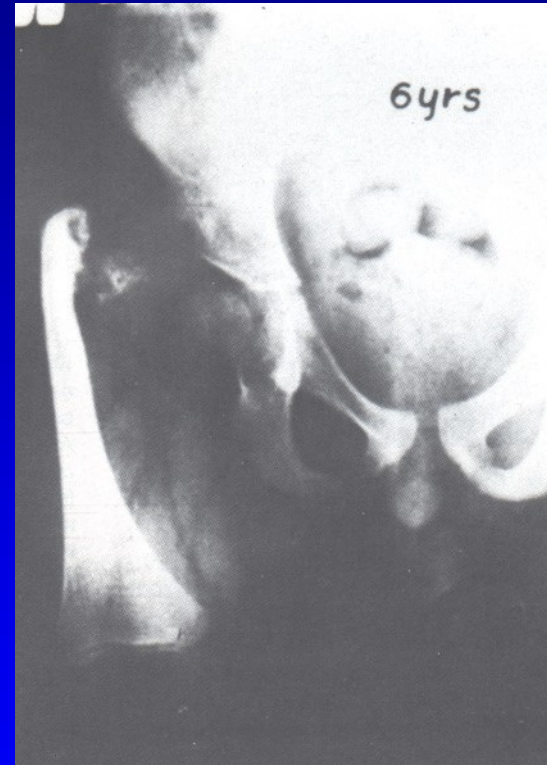

Obr. 11

Congenital aplasia of the femur



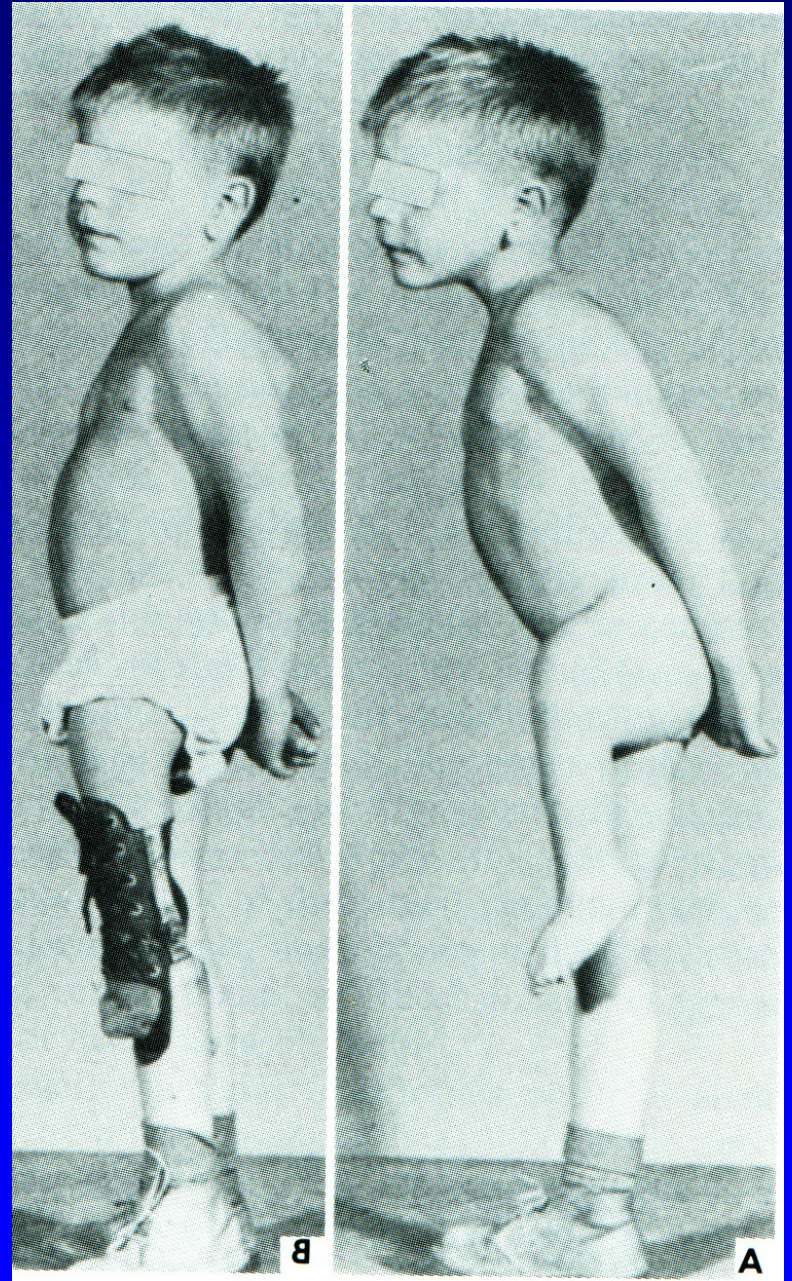

Obr. 12

Coxa vara congenita



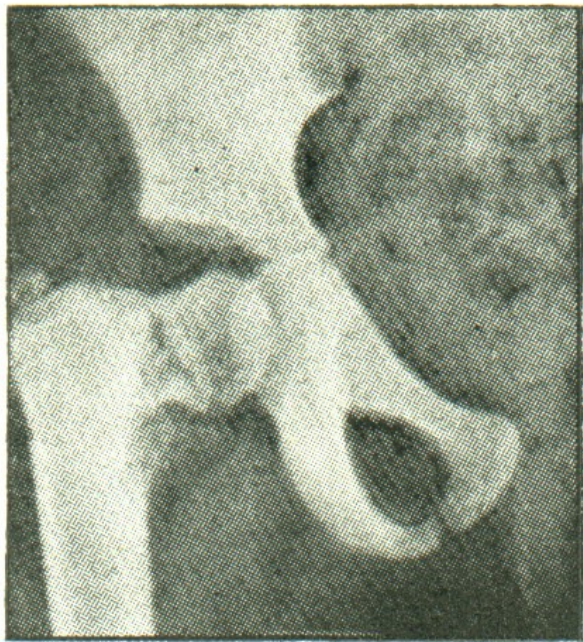

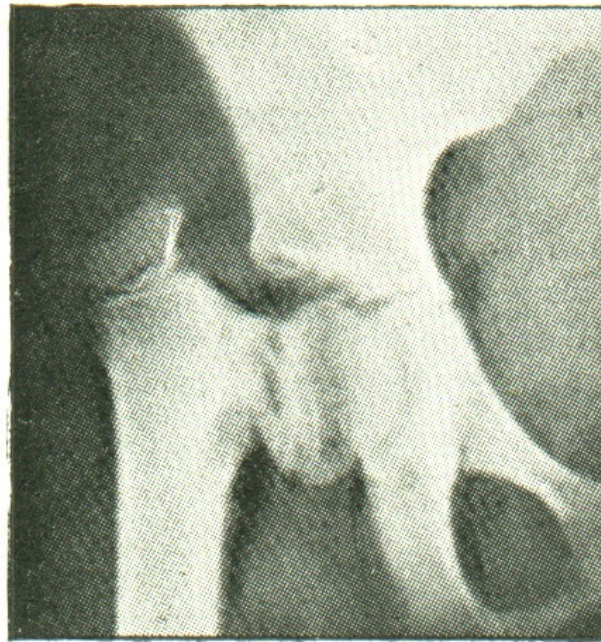

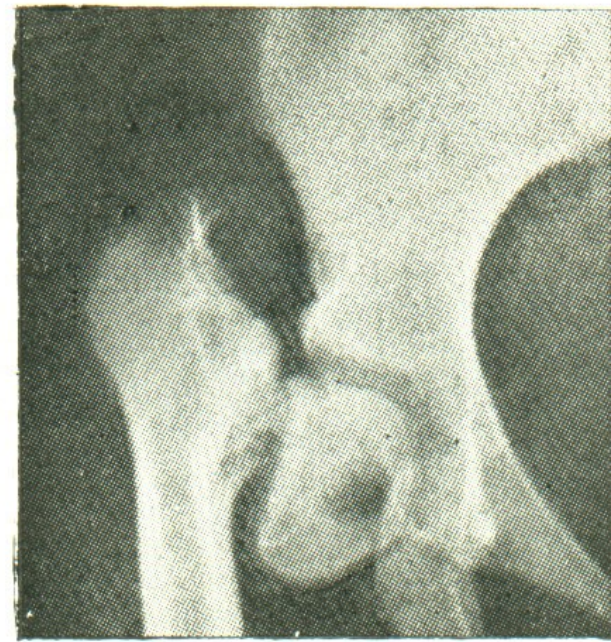

Obr. 13

Coxa vara congenita



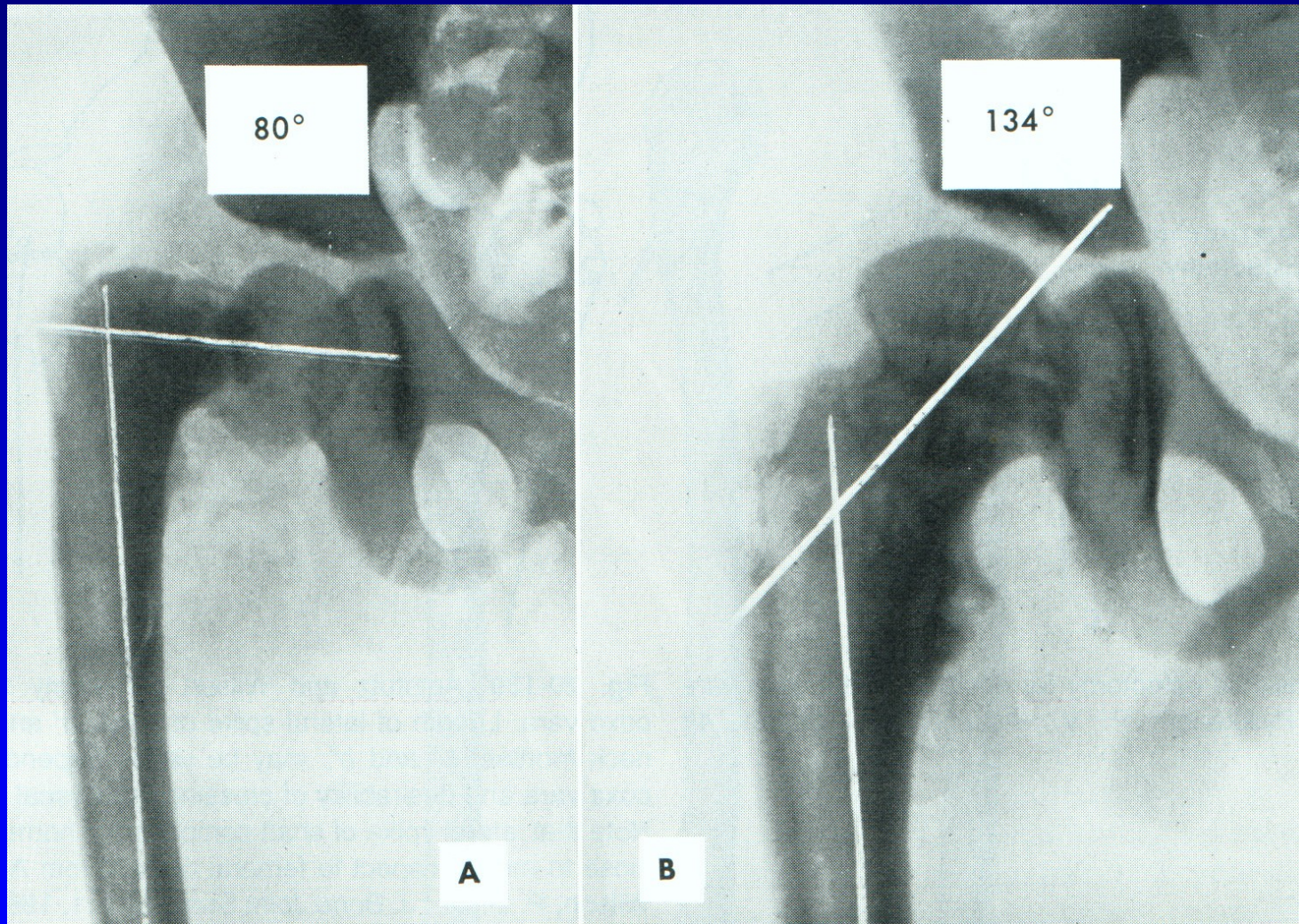

Obr. 14

Congenital nonunion of the tibia



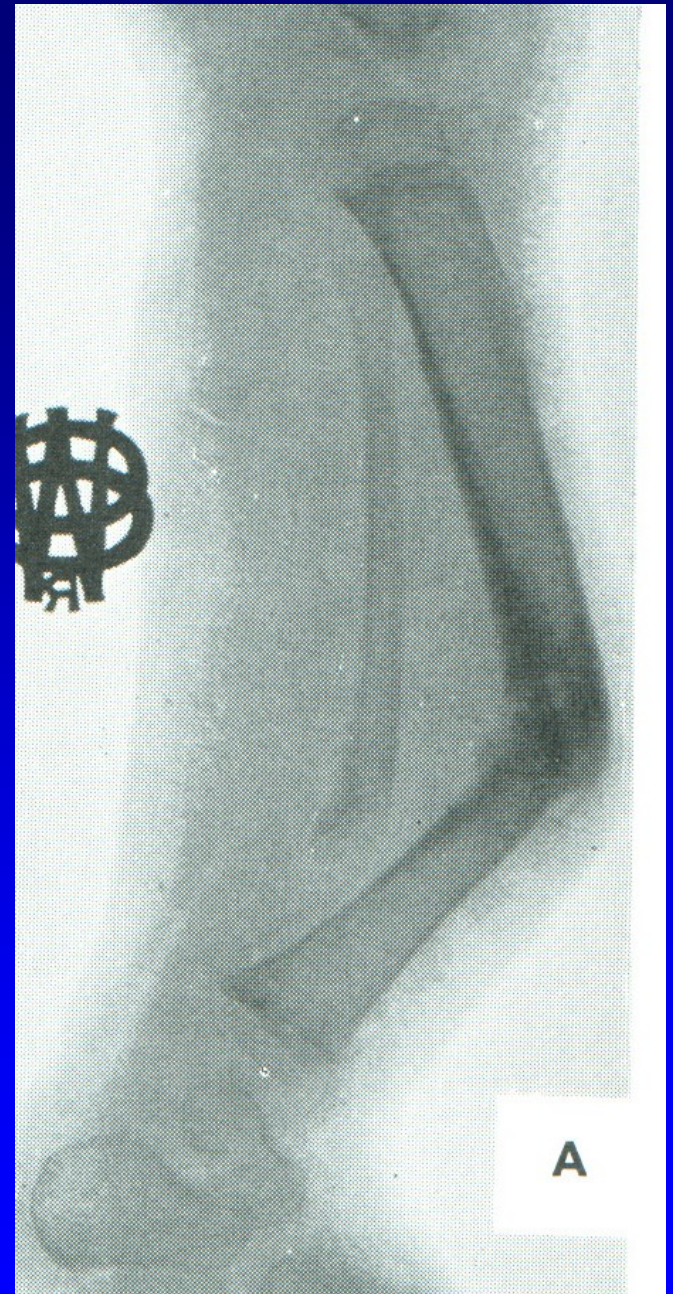

Obr. 15

Aplasia of pectoral muscles



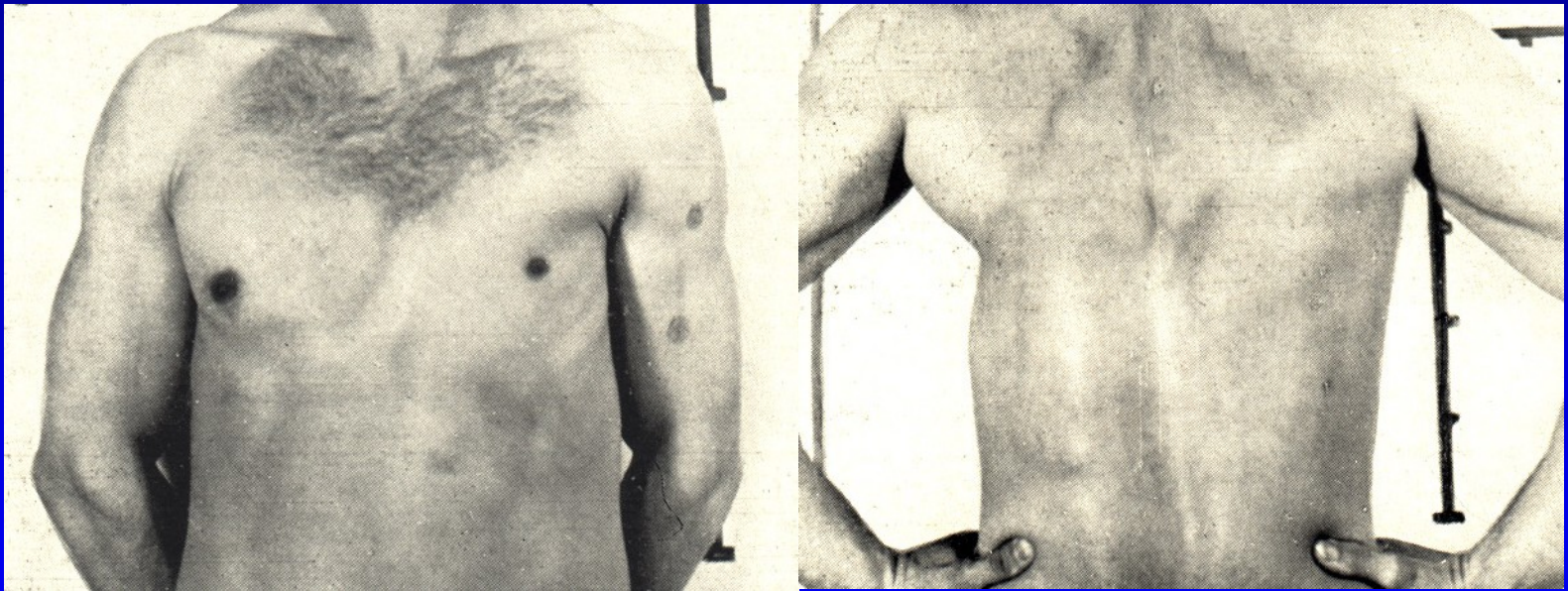

Obr. 16

2. Disorders of separation

Syndactylyia

Radioulnar synostosis

synostosis of carpal bones

Synostosis of vertebrae

Tarsal coalition

Syndaktylia



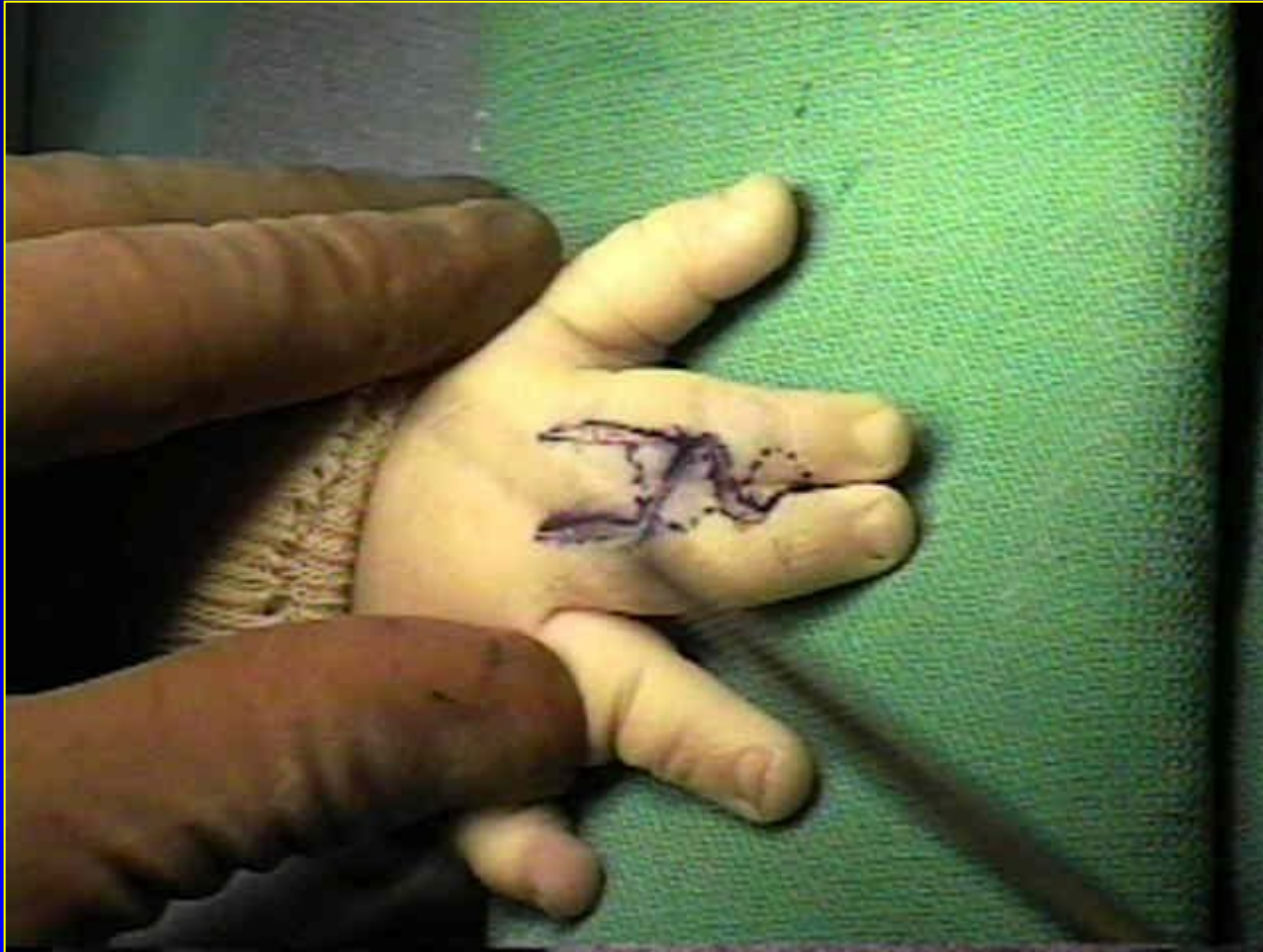

Obr. 17

Radioulnar synostosis



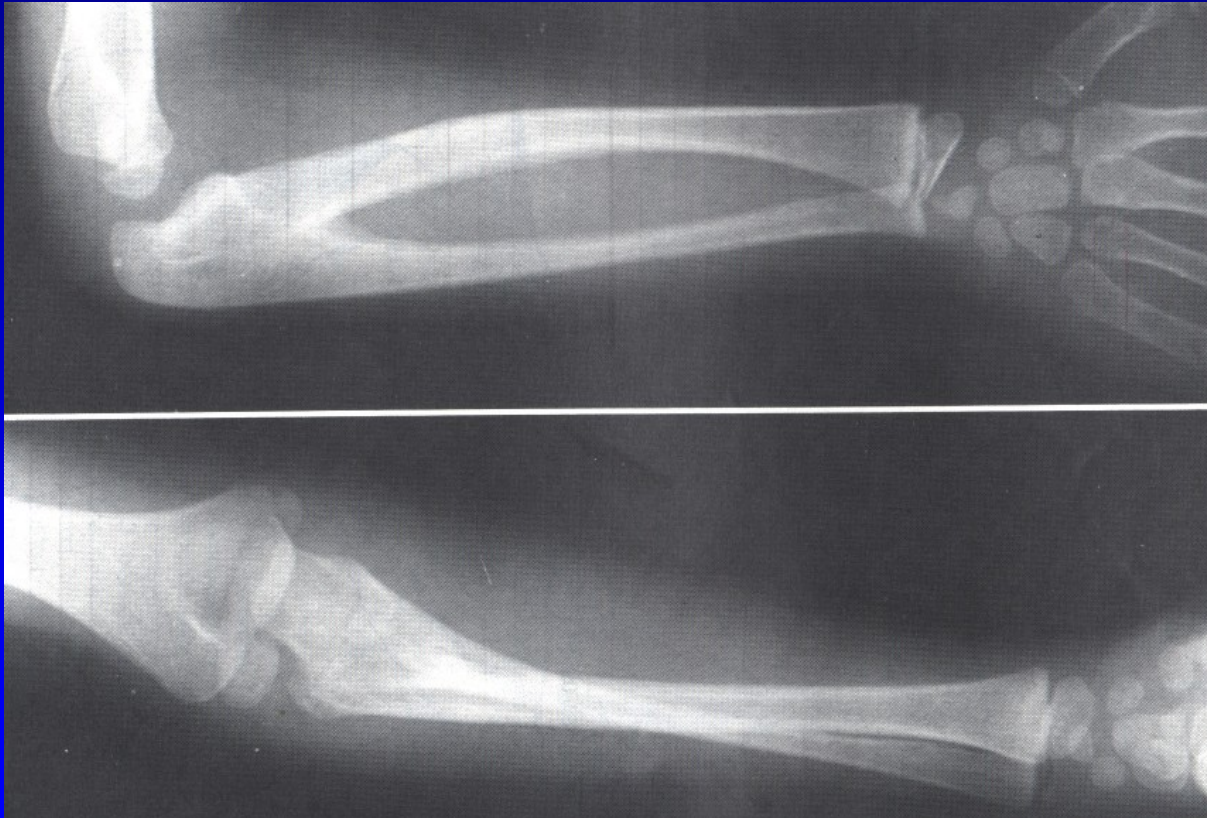

Obr. 18

Tarsal coalition



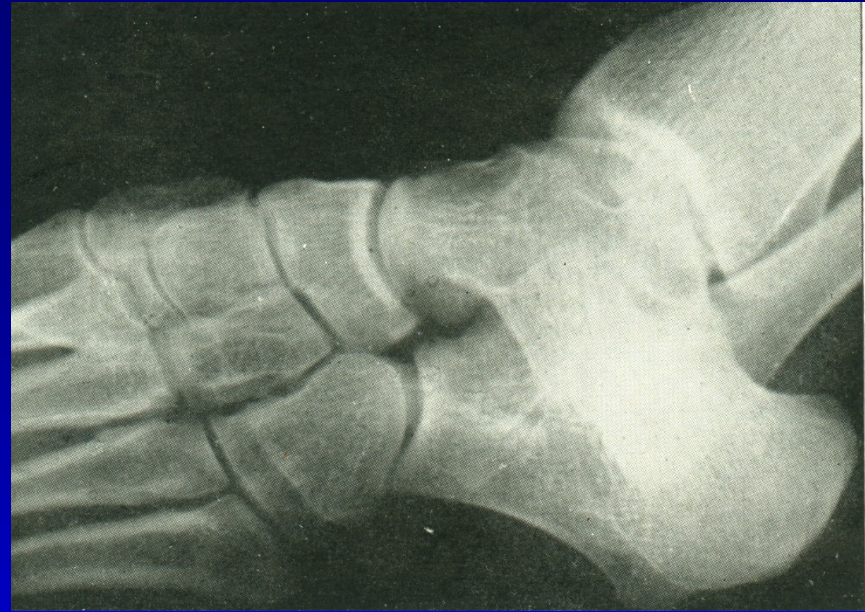

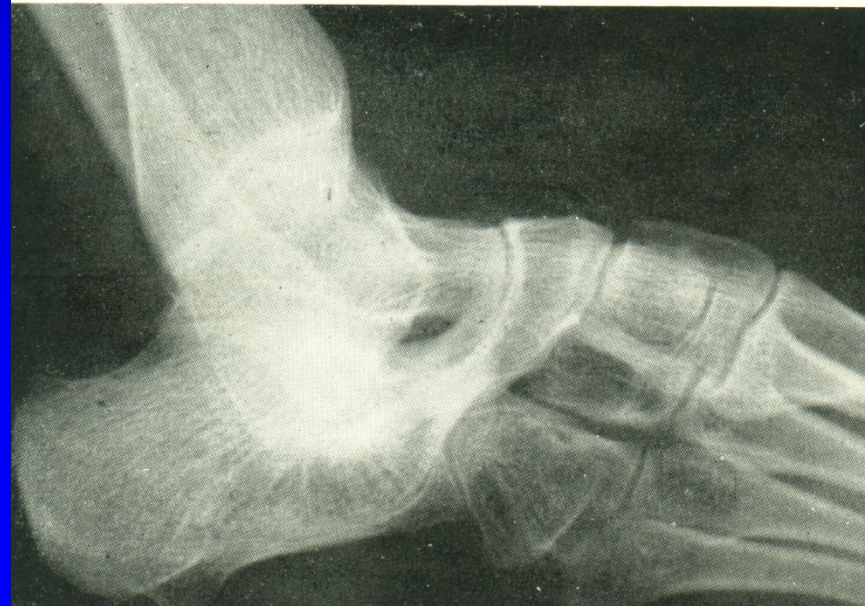

Obr. 19

Sprengel deformity

- high scapula



Small scapula

Os omovertebrale

Fixed rotation of scapula

Limited movements

Obr. 20

3. Duplication

Polydaktylia



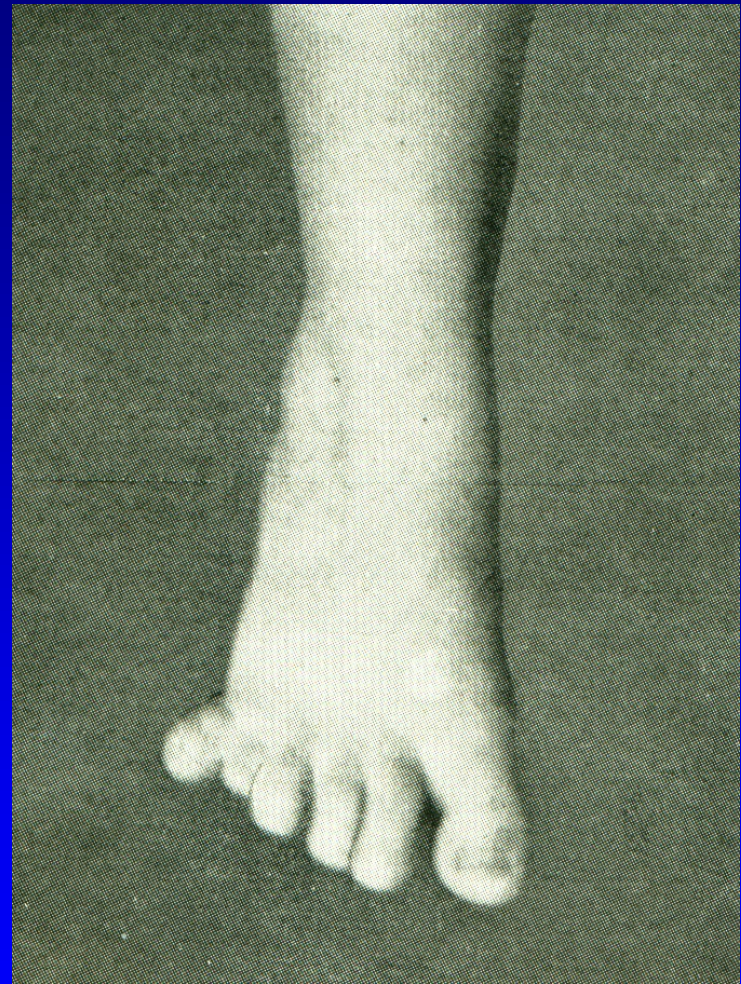

Obr. 21

Polydaktylia



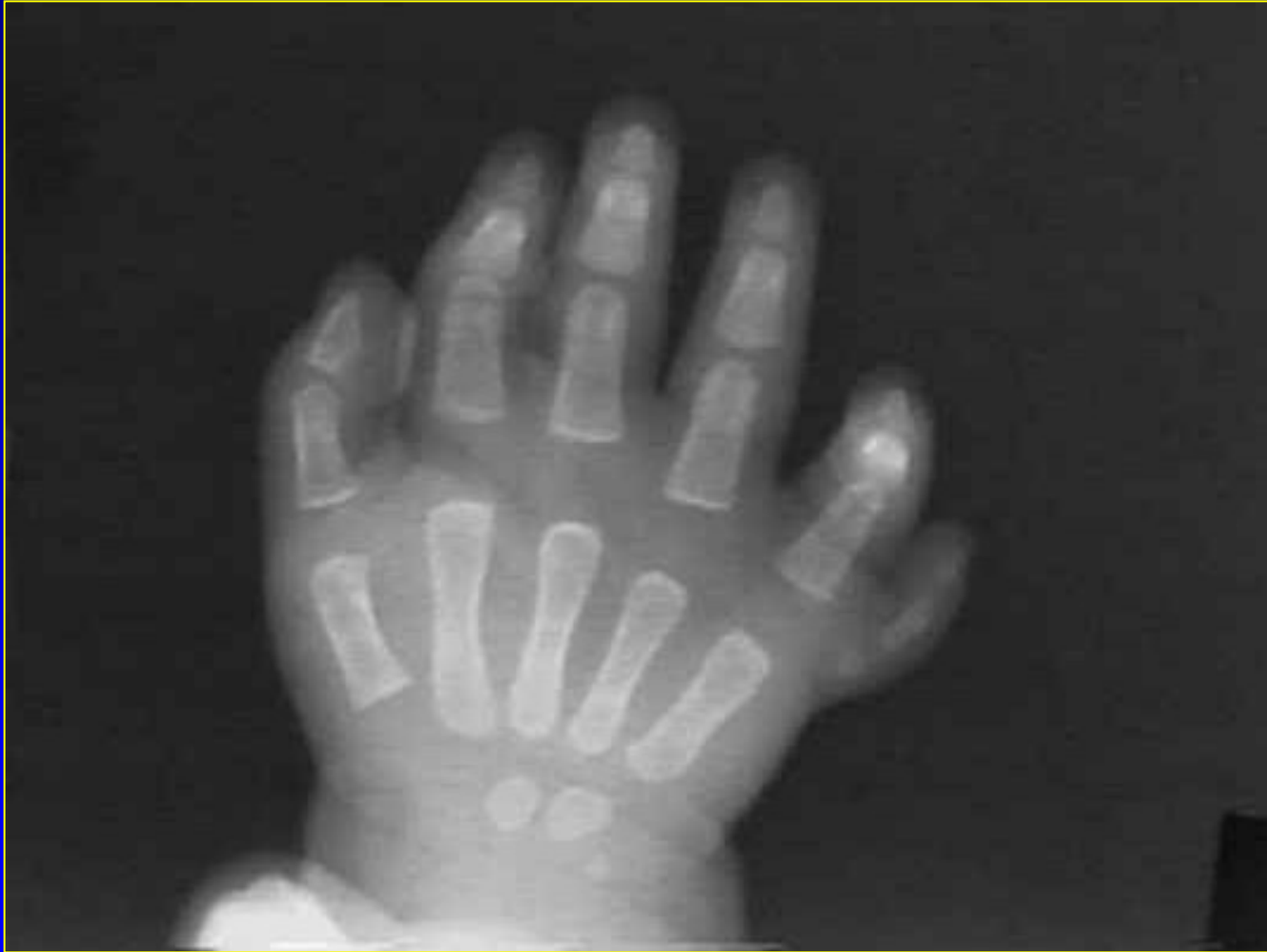

Obr. 22

Polydaktylia



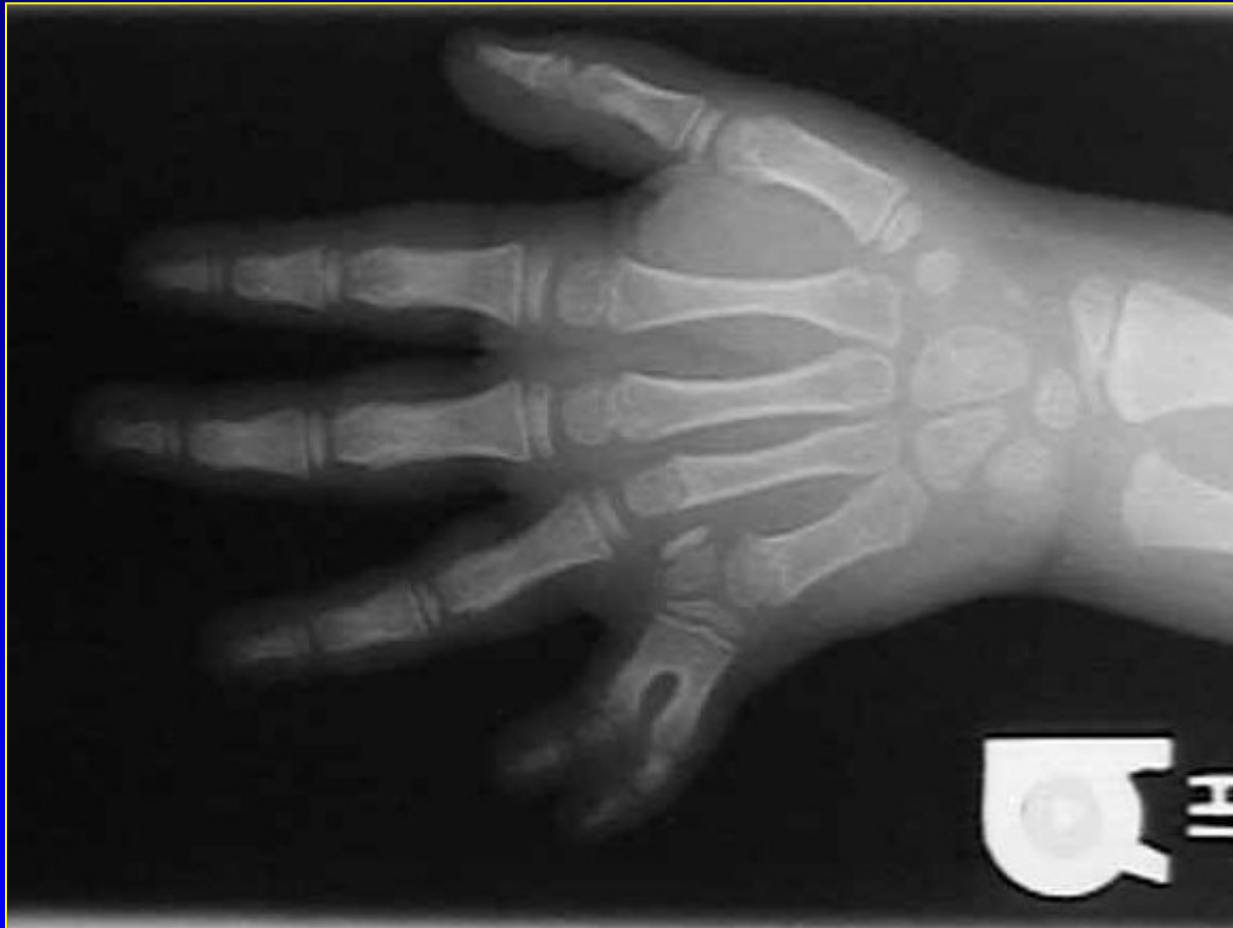

Obr. 23

4. Gigantism

Growth hormon disorders

A- high stature (over 2 m)
Gigantisms

B- hypertrophy of a part of body
macroductyilia



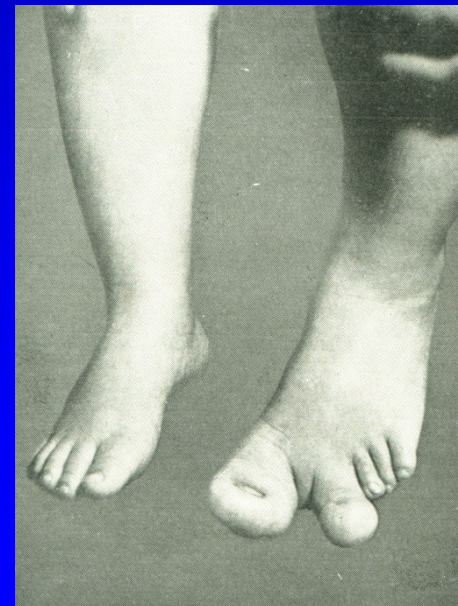

Makrodactylyia



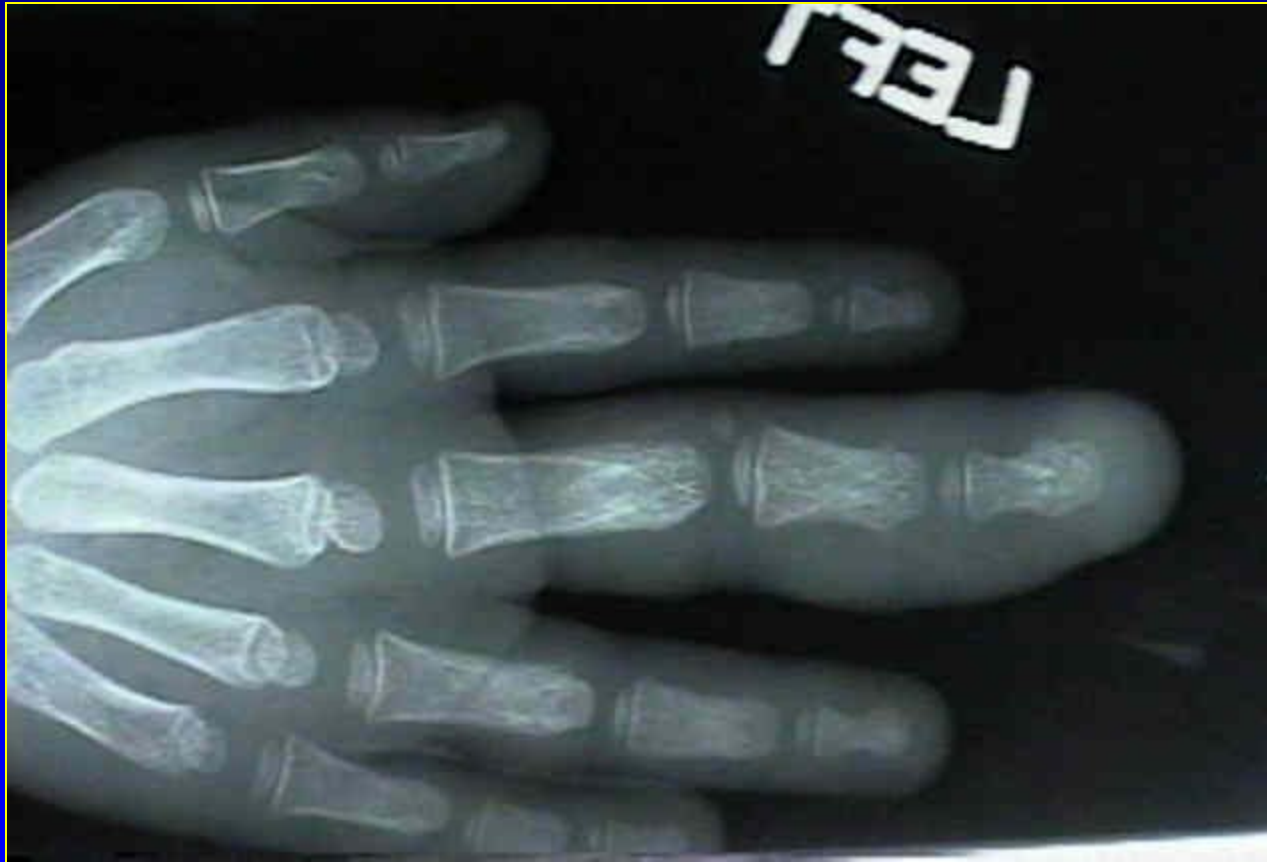

Obr. 25

5. Hypoplasia

Brachydactyly

Brachyphalangia

Madelung deformity

Talipes equinovarus

Madelung deformity



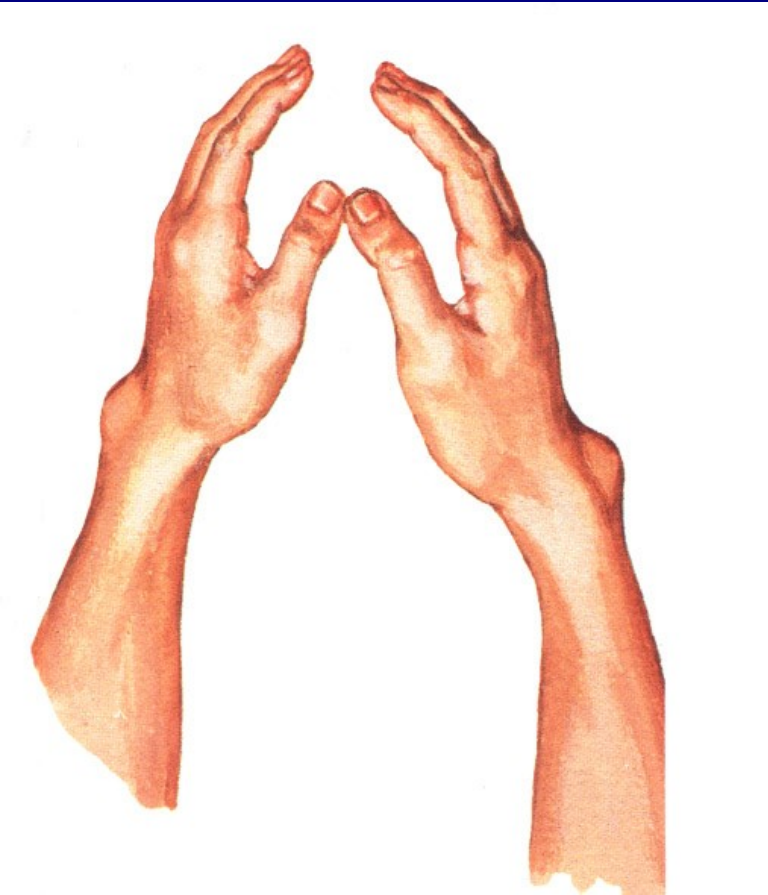

Obr. 26



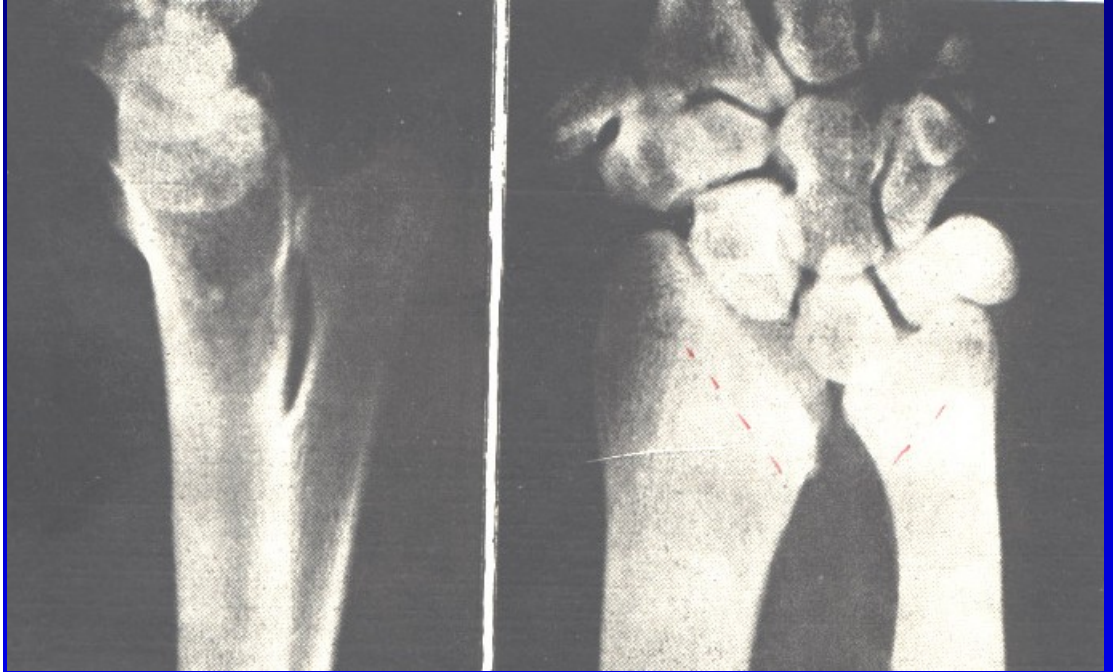

Obr. 27

Talipes equinovarus

Frequent disorder

Occurrence 1/1000

Boys more often affected

1. Equinus of the ankle
2. Varus of the heel
3. Adduction of forefoot
4. Supination of the foot
5. Excavation of dorsum of the foot



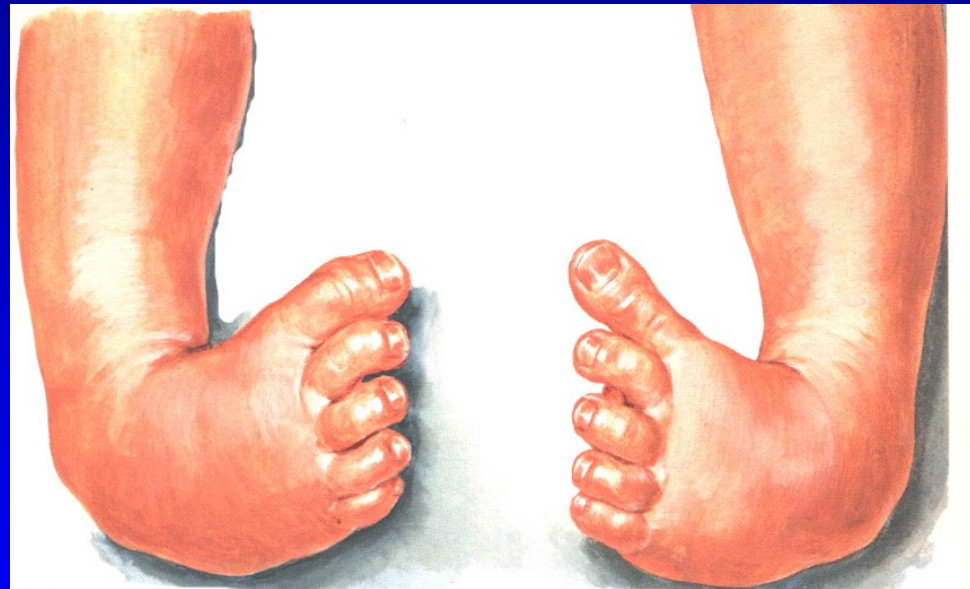

Obr. 28

Talipes equinovarus

Positional

Rigid

Rigid with other deformities



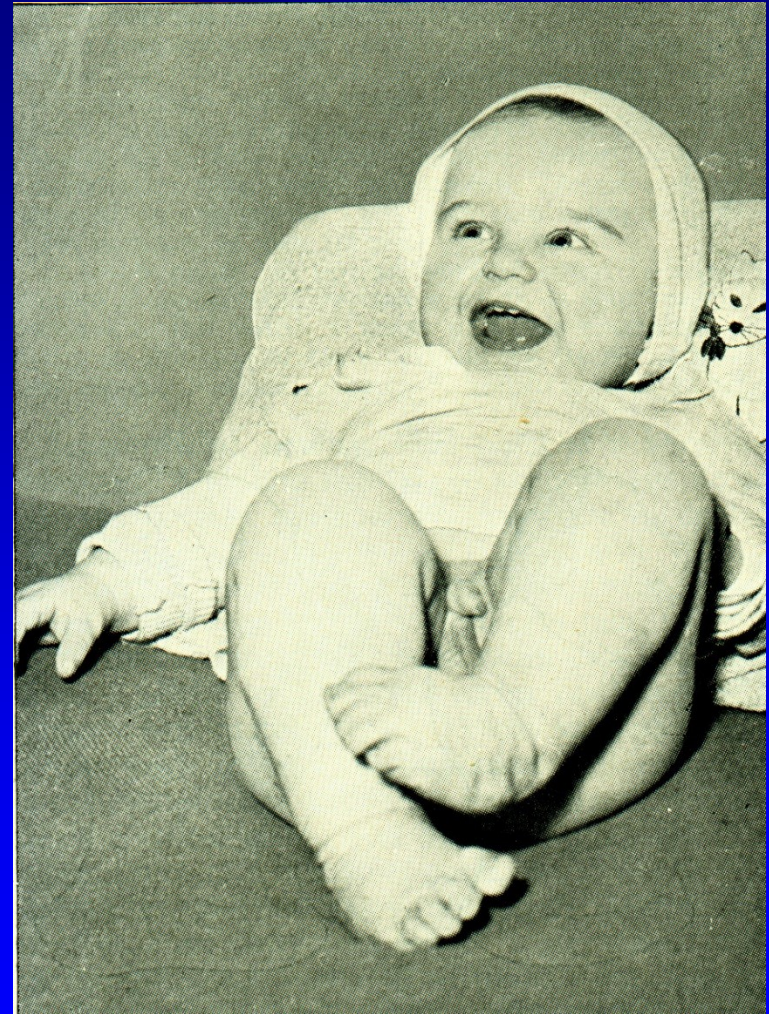

Obr. 28

Pes equinovarus congenitus

X ray

Normal

PEC



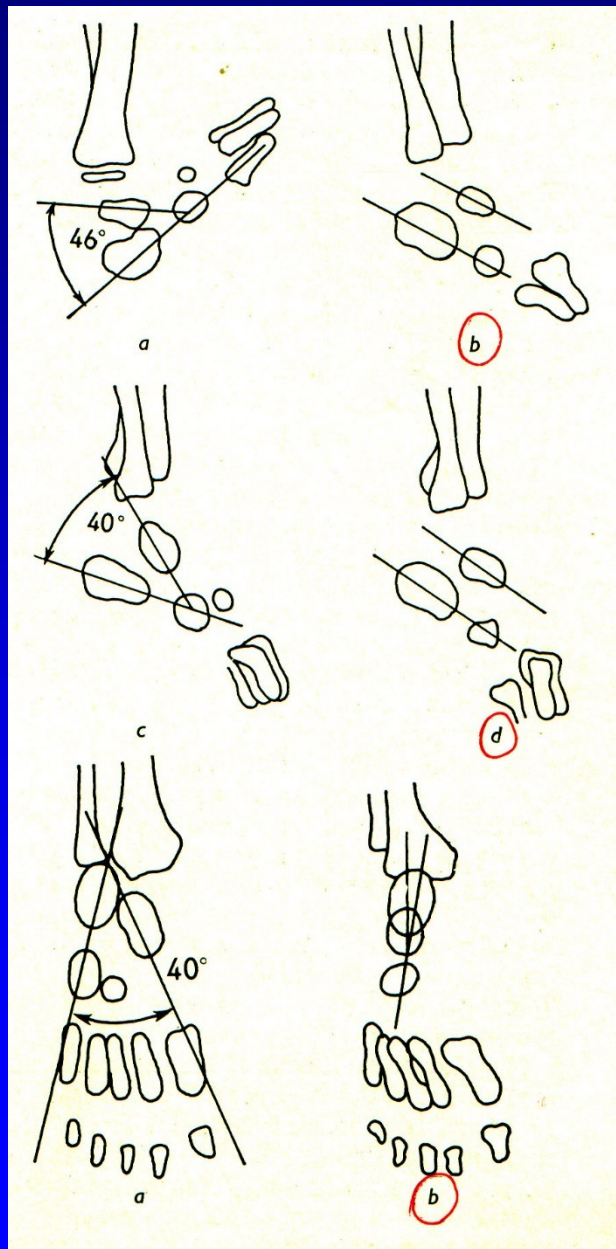

Obr. 30

Management

Fysiotherapy – first 2 days



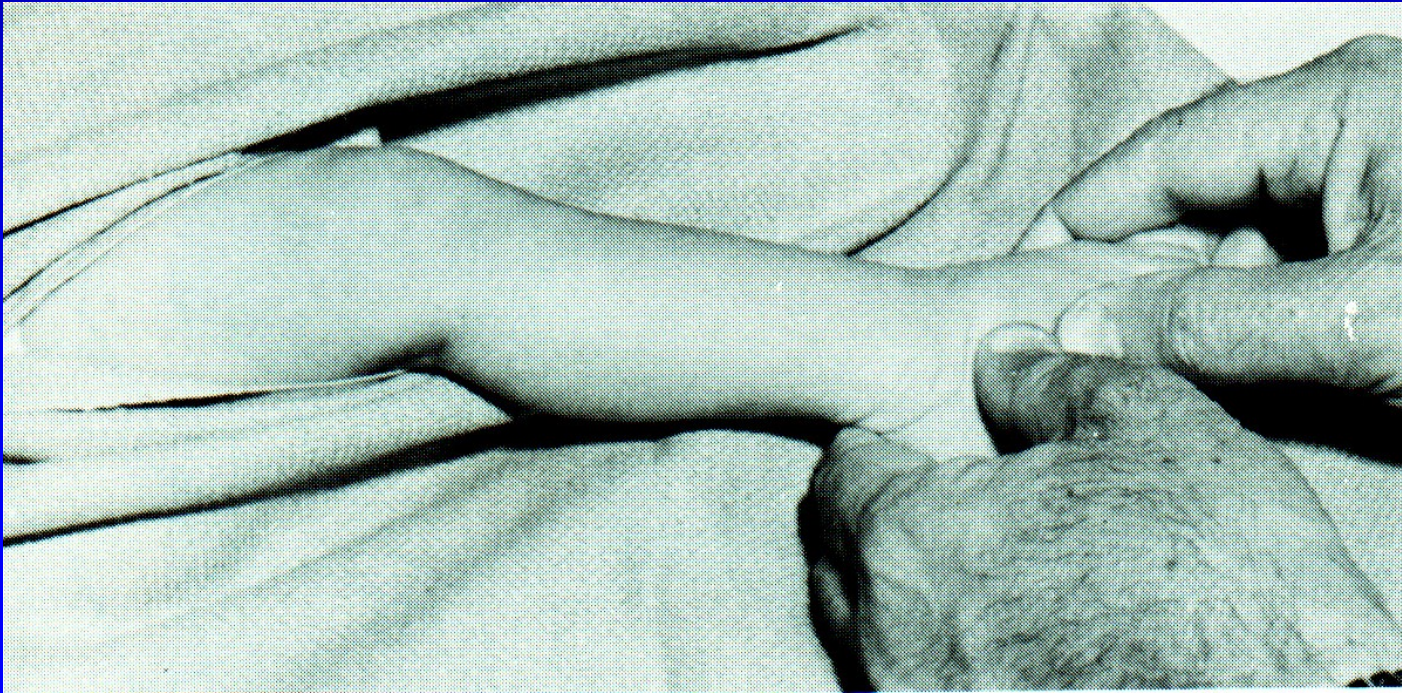

Obr. 31

Splinting

First days after a birth

Change- twice weekly

10 weeks- 3 months

Correction of all deformities



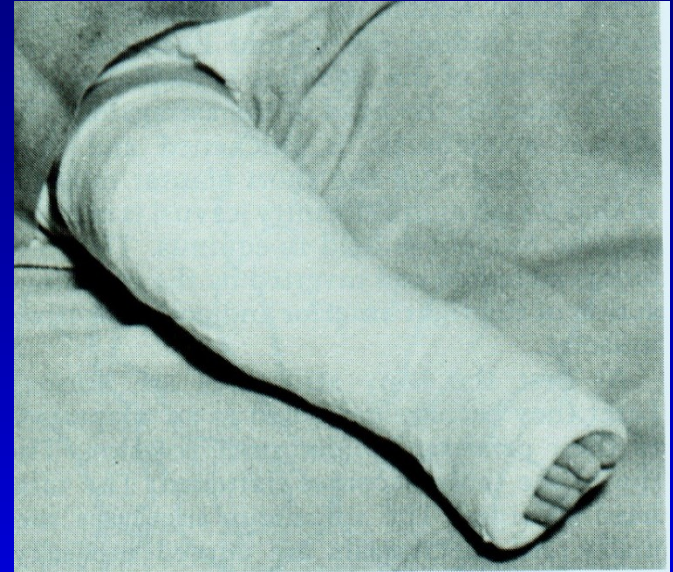

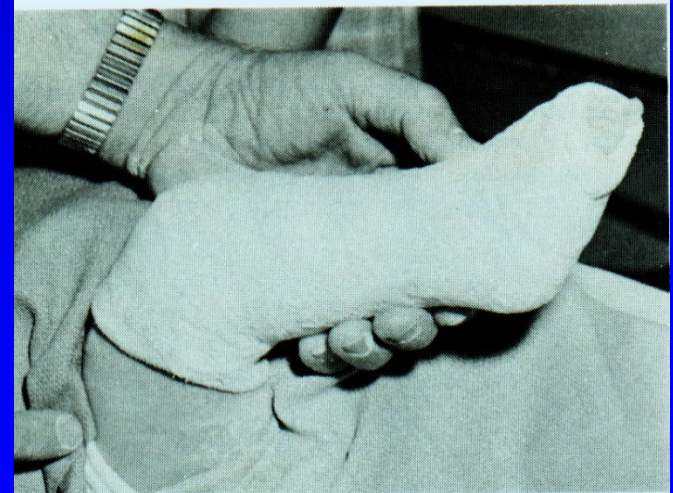

Ponseti method

Splinting 4 weeks +
correction of all deformities

Achilotomy + 6 weeks plaster

Denis- Brown splint

60 % succes

40 % surgery then necessary



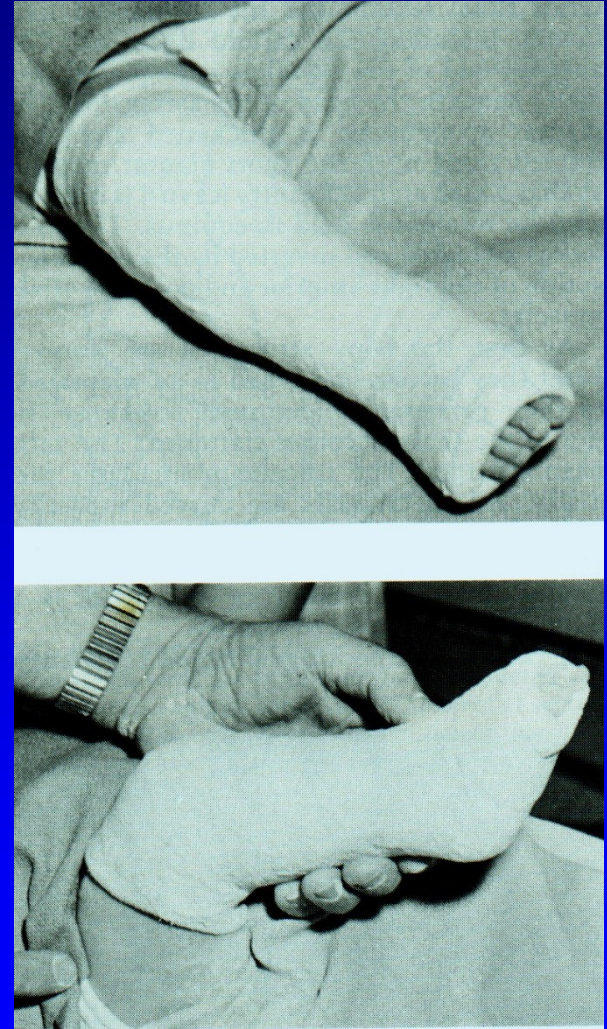

Surgery

Posterior capsulotomy +
lengthening of Achilles tendon

Surgery- Turco, Mc Kay, Dwyer,
Heymann, Bermann + Gartland.

Aftertreatment- plaster, correction splints

Triple arthrodesis



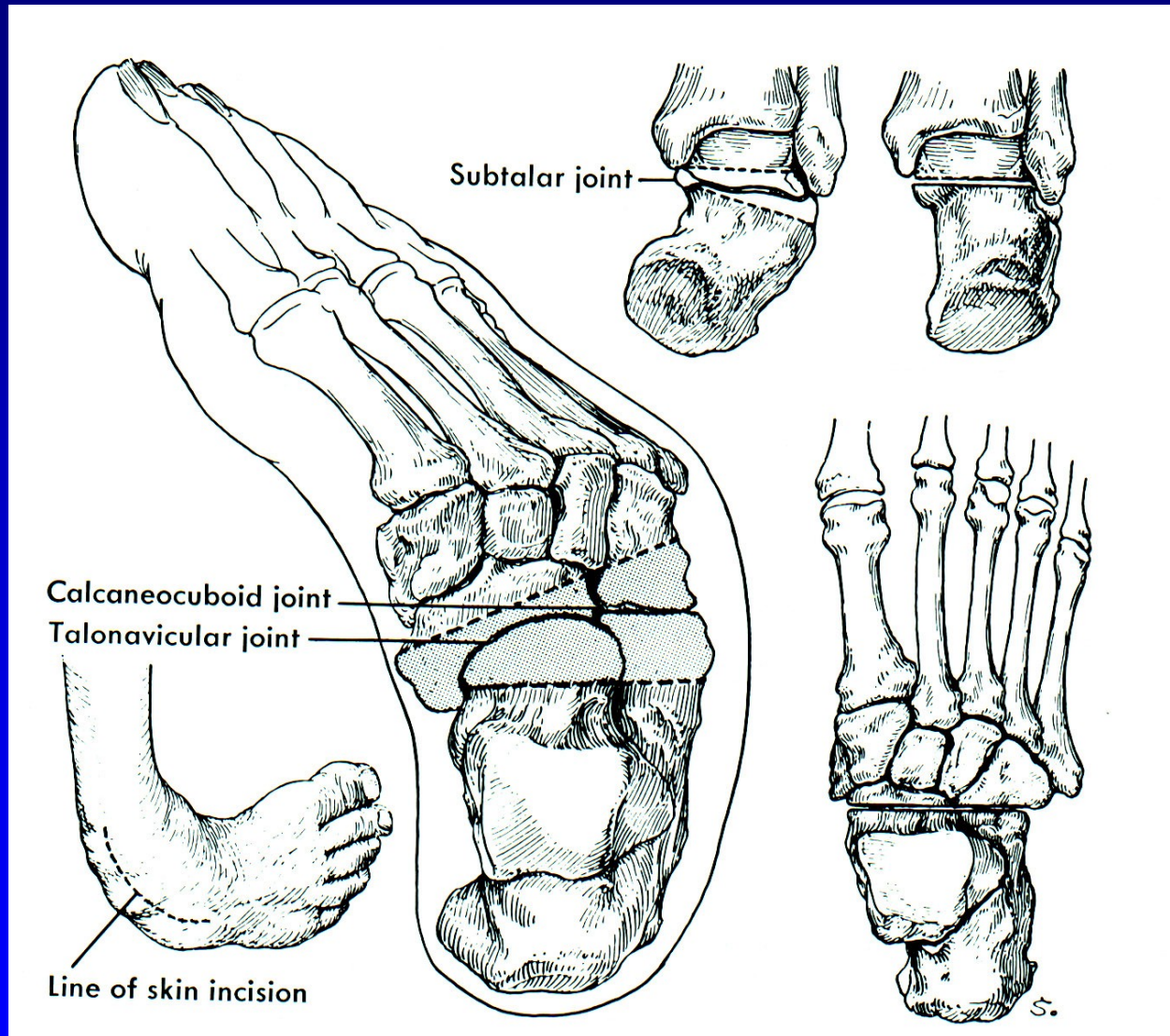

Neglected pes equinovarus congenitus



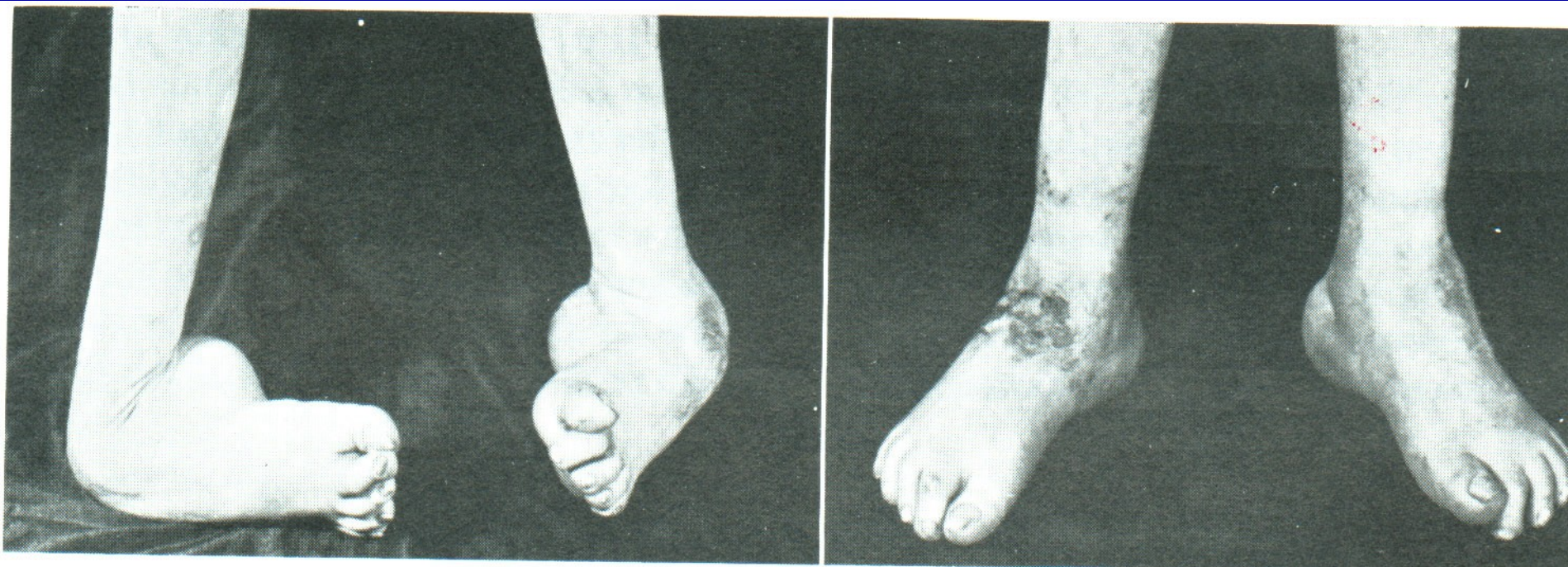

Obr. 33

Metatarsus varus congenitus

Mild form of equinovarus deformity

- adduction and supination of the forefoot

Conservative and operative treatment

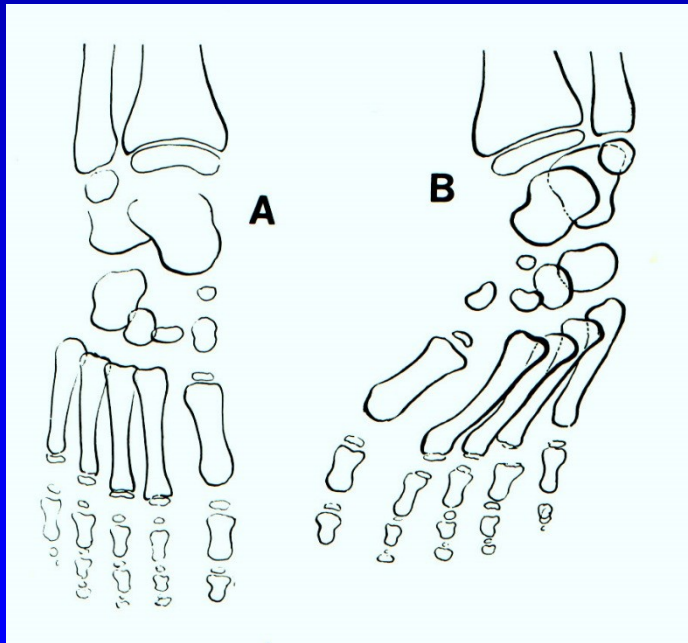

Obr. 35



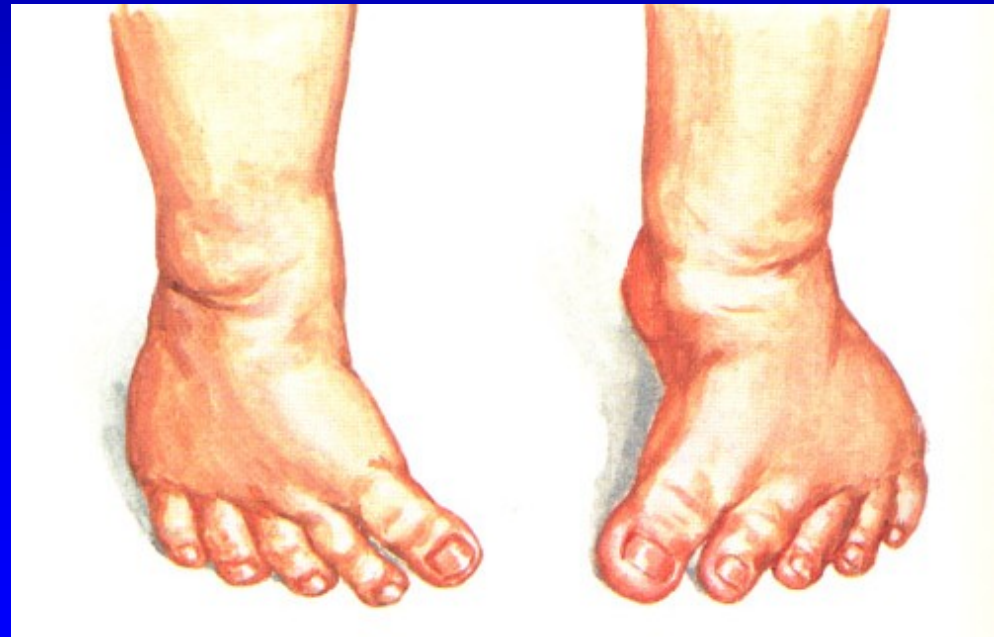

Obr. 36

6. Congenital constrictions



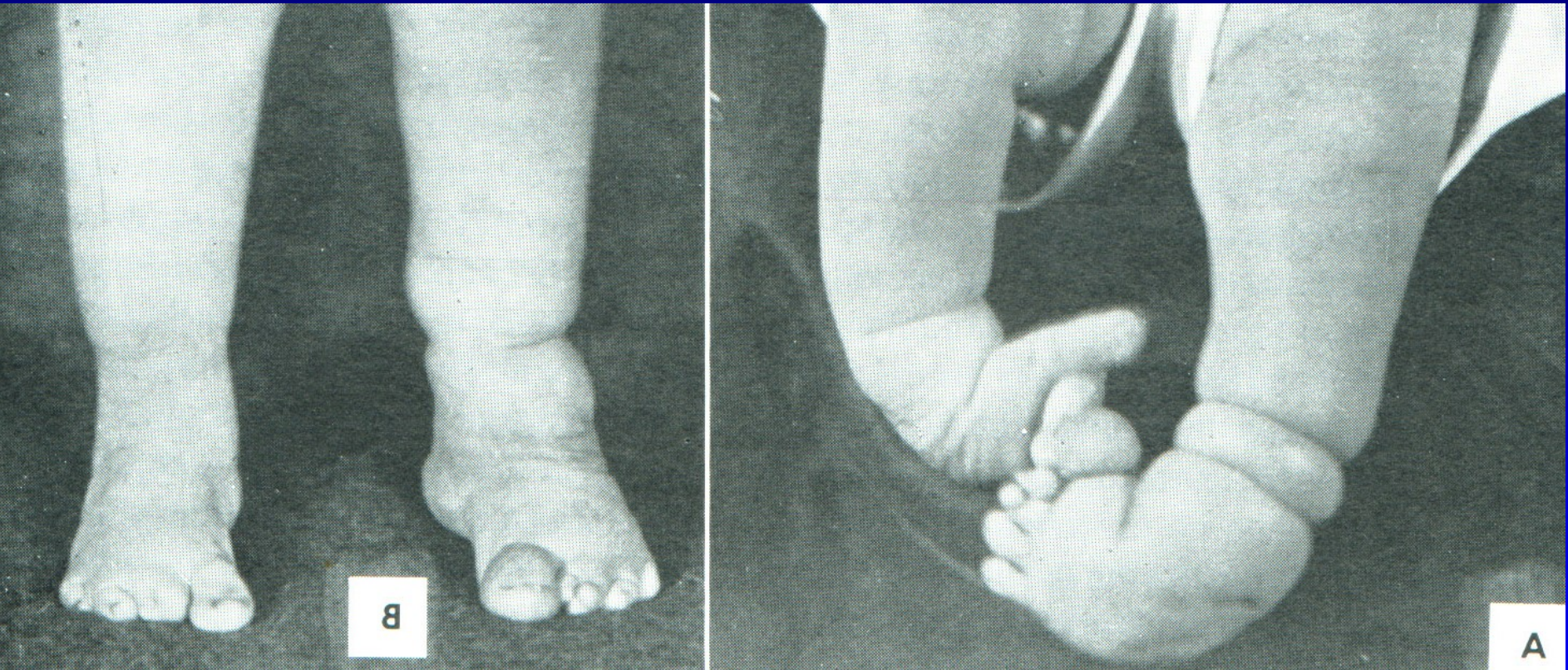

Obr. 37

Intrauterine development

Pterygium colli



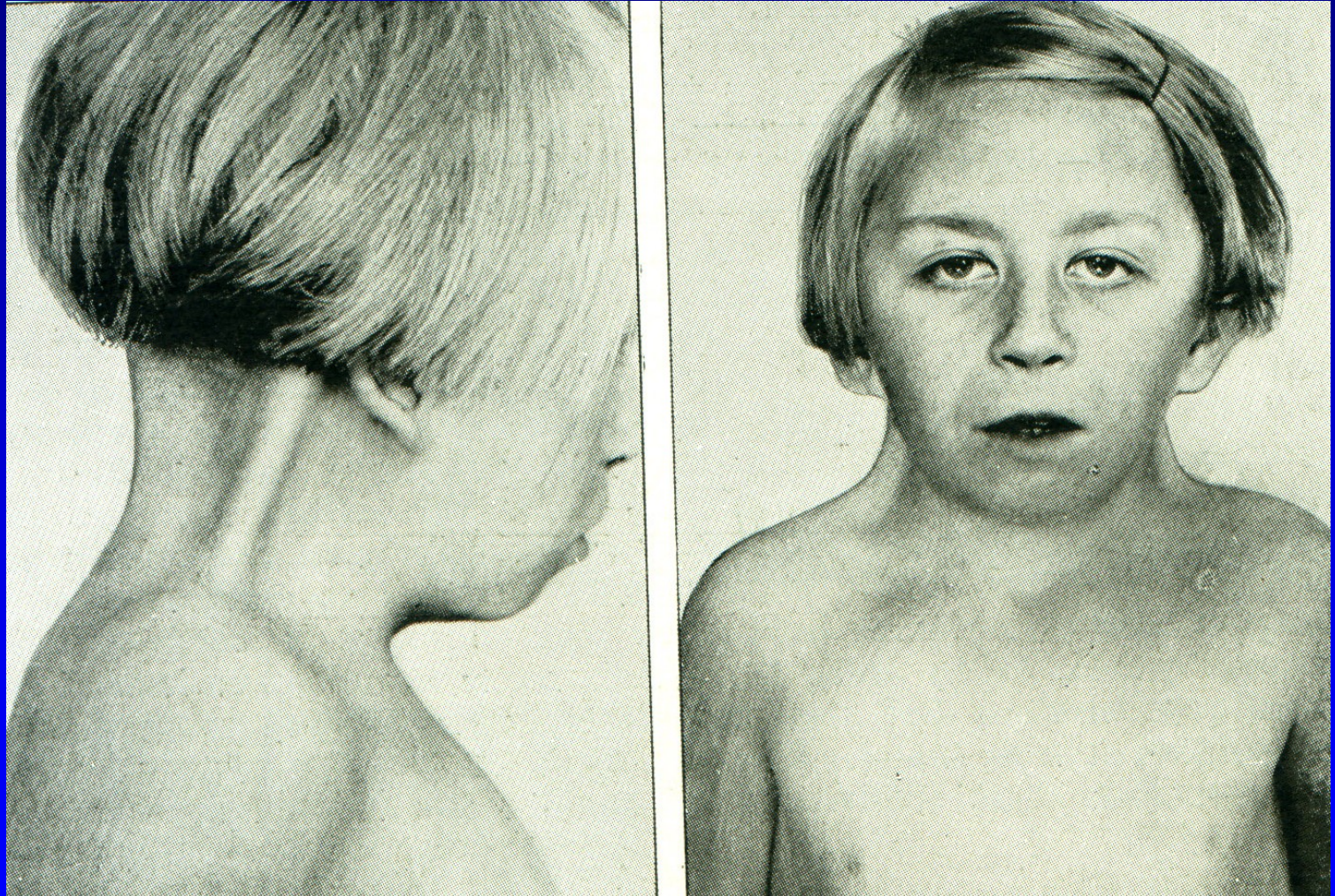

Obr. 38

Wry neck- torticollis muscularis congenita



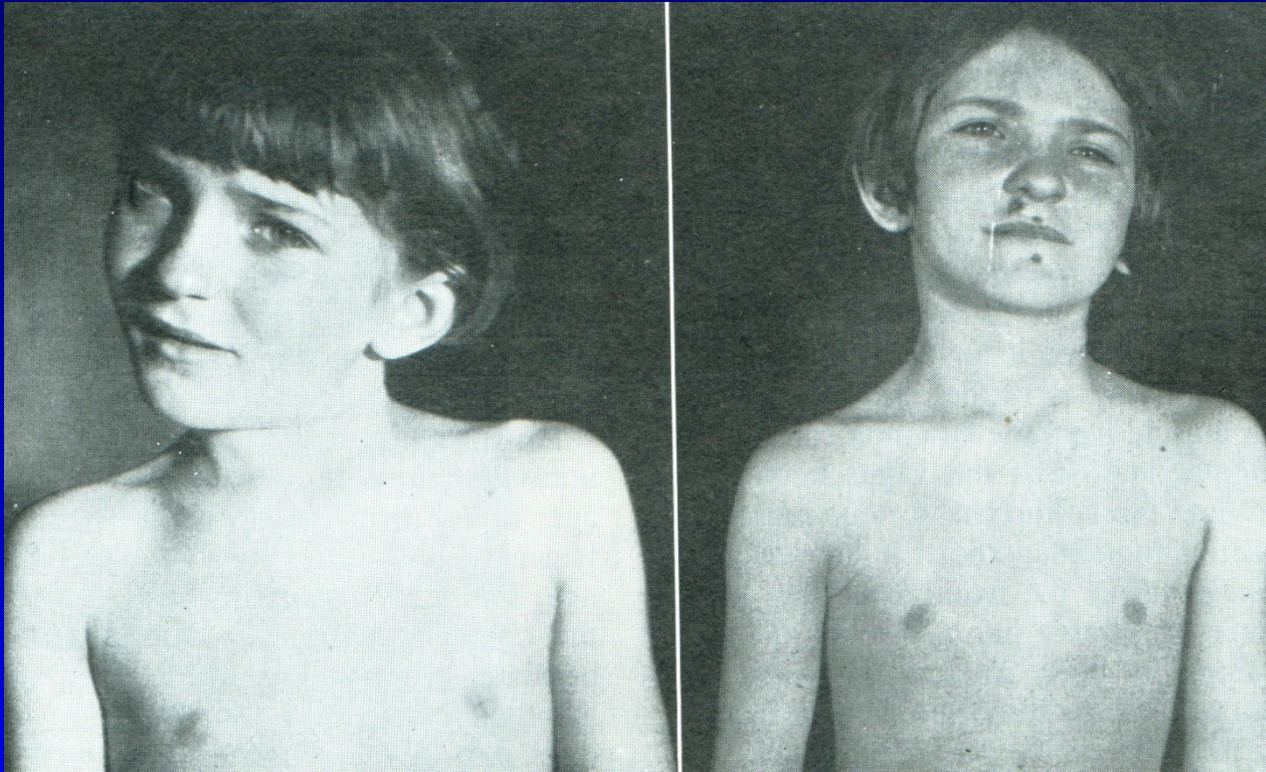

Obr. 39

Trauma of sternocleidomastoideus muscle during delivery

Haematoma, tightening and fibrous shortening

The head – rotated to the healthy side

tilted to affected side

Asymetry of the face

Torticollis muscularis congenita

Positioning
Bandage

Surgery



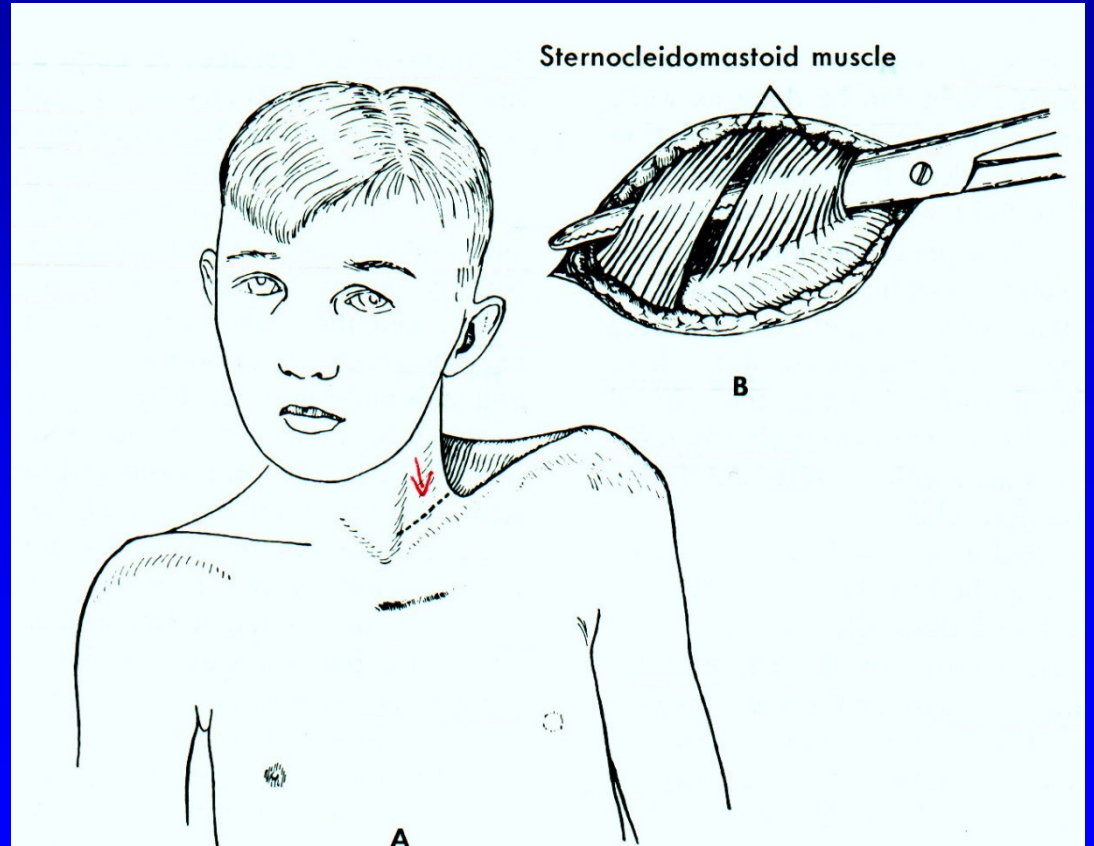

General skeletal deformities

A. osseous

B. cartilage

C. mesenchymal

A. Osseous

Osteogenesis imperfecta

Osteopetrosis

Osteogenesis imperfecta

I. – V. types

- letal (multiple fractures intrauterine)
- tarda (fractures, deformities, kyphosis, kyfoscoliosis, blue eyes, deafness (otosclerosis))



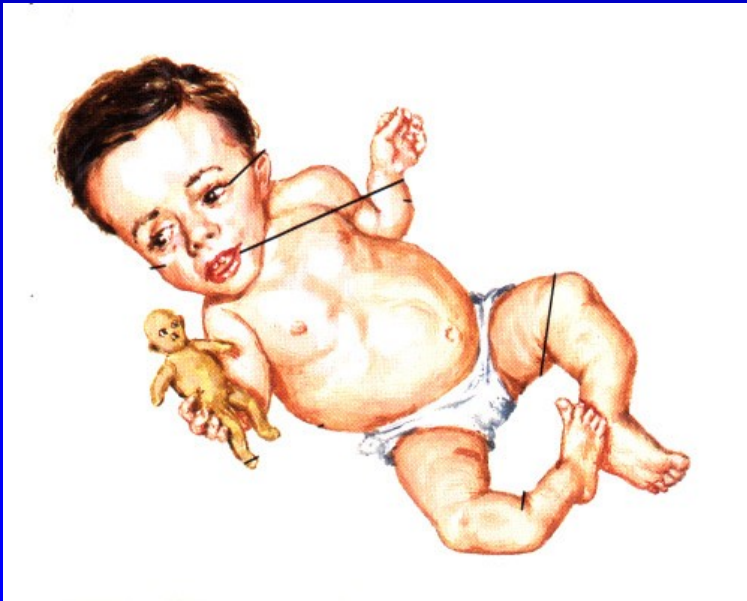

Obr. 41

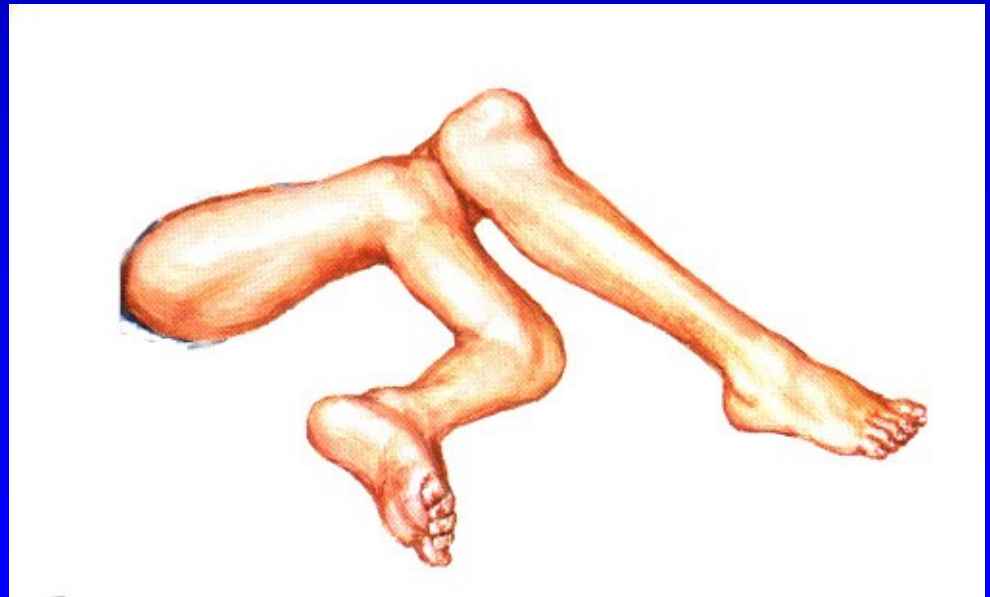

Obr. 42

Osteogenesis imperfecta

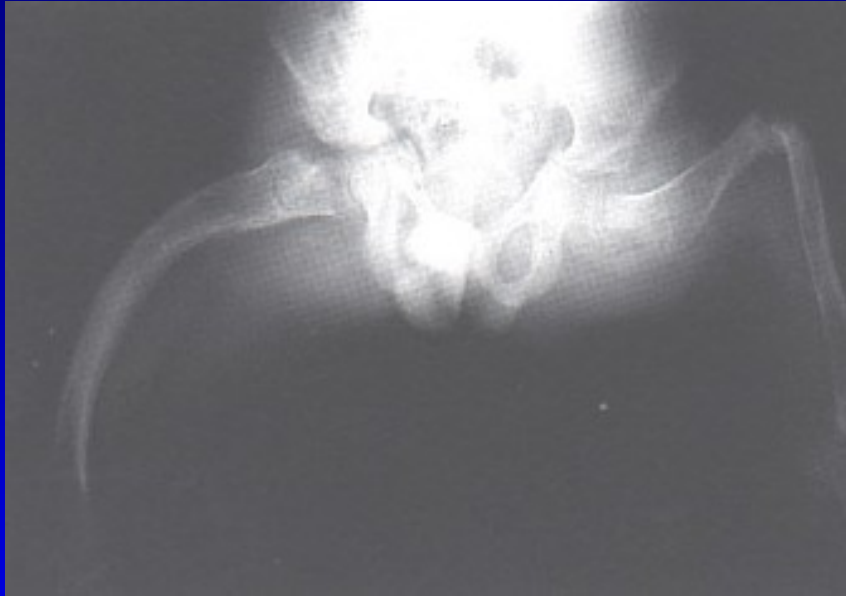

Obr. 43

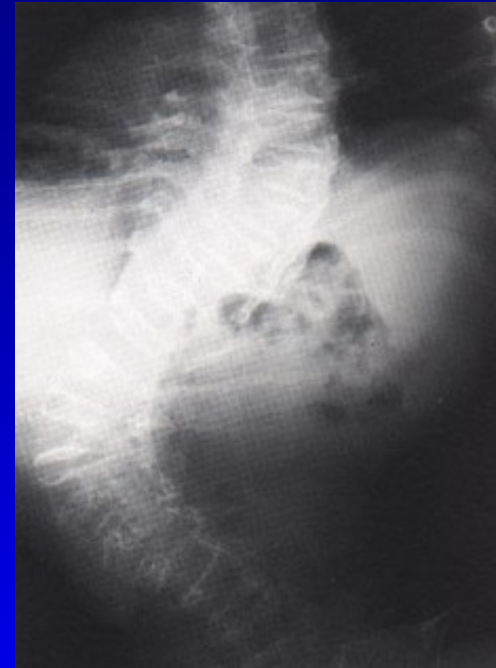

Obr. 44

Osteogenesis imperfecta



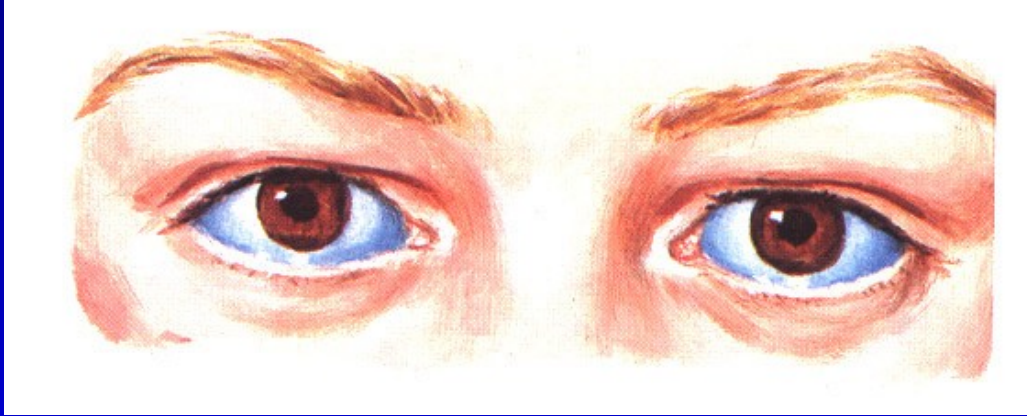

Obr. 45

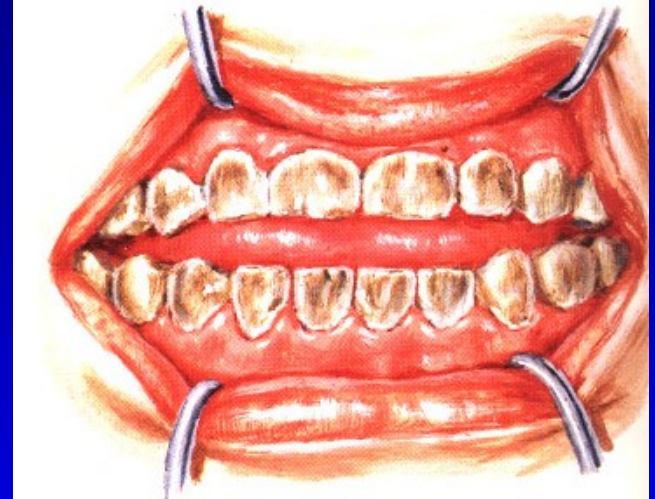

Obr. 46

Osteopetrosis



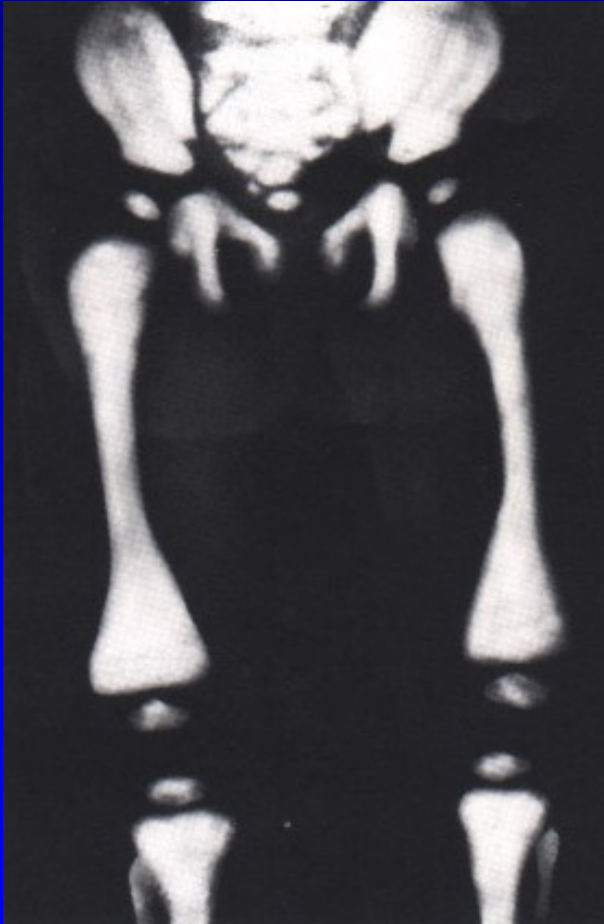

Obr. 47



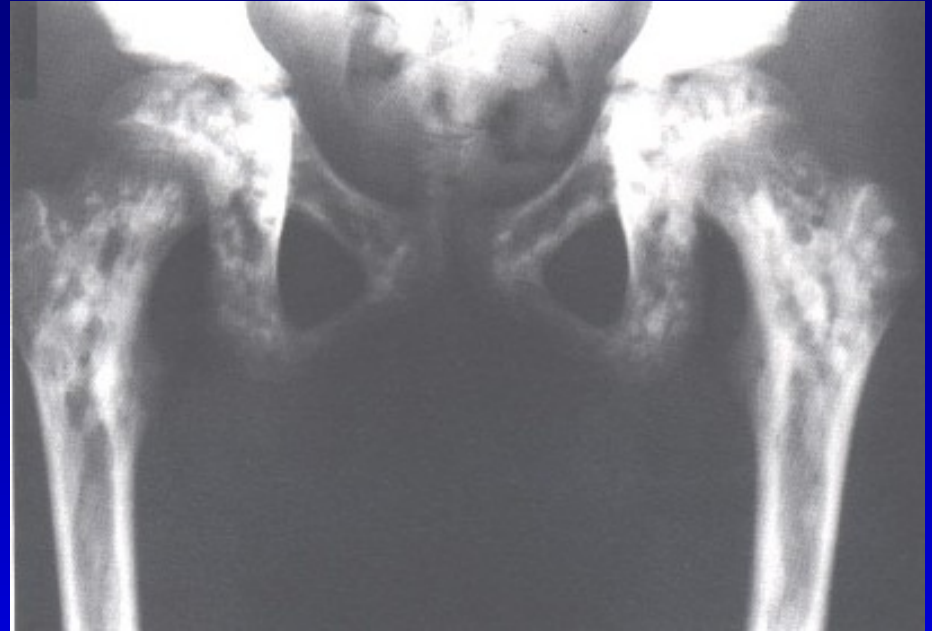

Obr. 48

Osteopoikilosis

Osteopetrosis
Sclerotic and fragile bone

B. Cartilage

Achondroplasia

Multiple chondromatosis

Multiple epiphyseal dysplasia

Dwarfism- achondroplasia



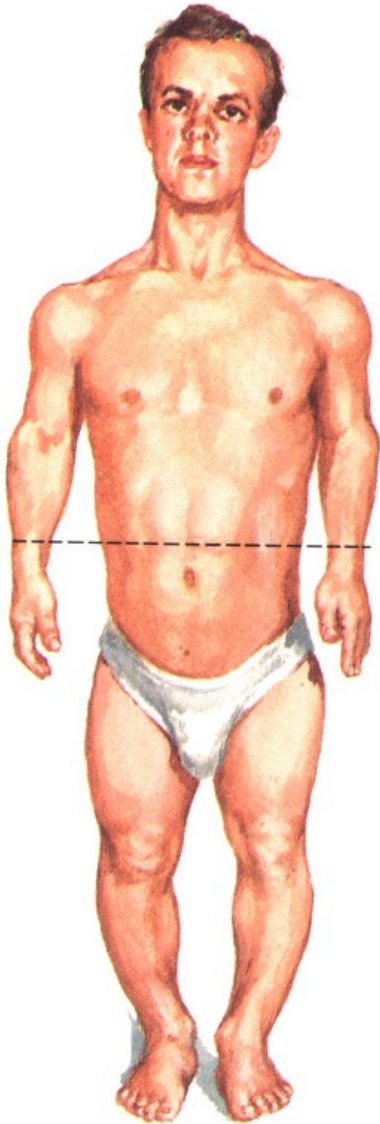

Dysproportional short stature
Long trunk, short extremities

Normal mental condition

Low function of growth plates
with their premature closure

Obr. 49

Spondyloepiphyseal dysplasia



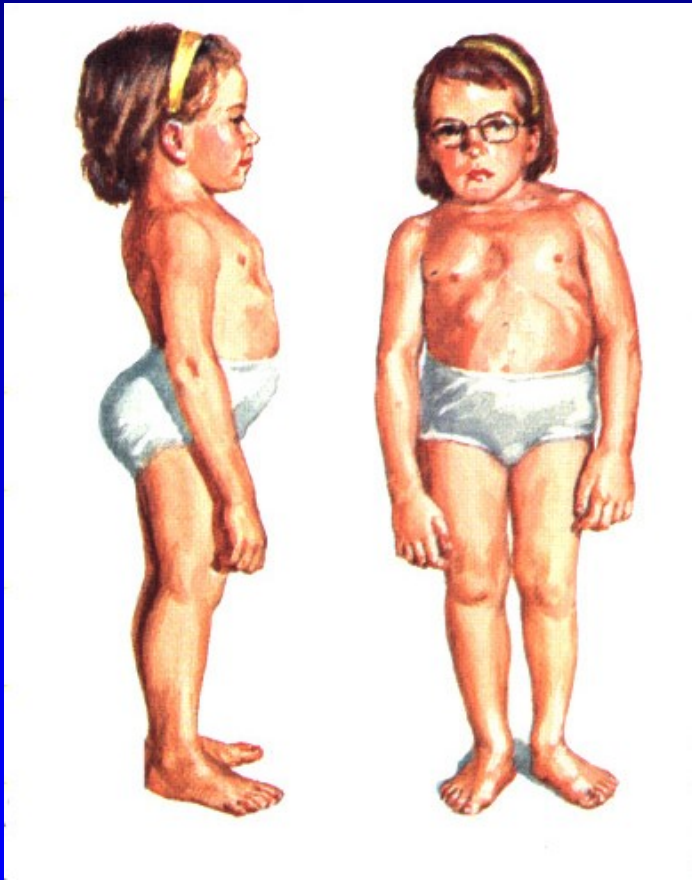

Obr. 50



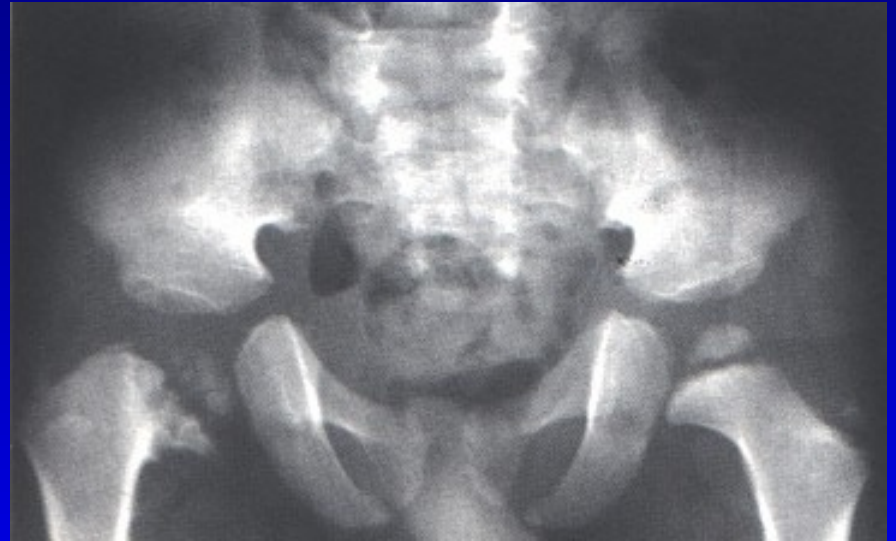

Obr. 51

Disorder of enchondral growth
and ossifications

Deformity of epiphyseal region

Affections of joints, platyspondylia

Multiple osteochondromatosis



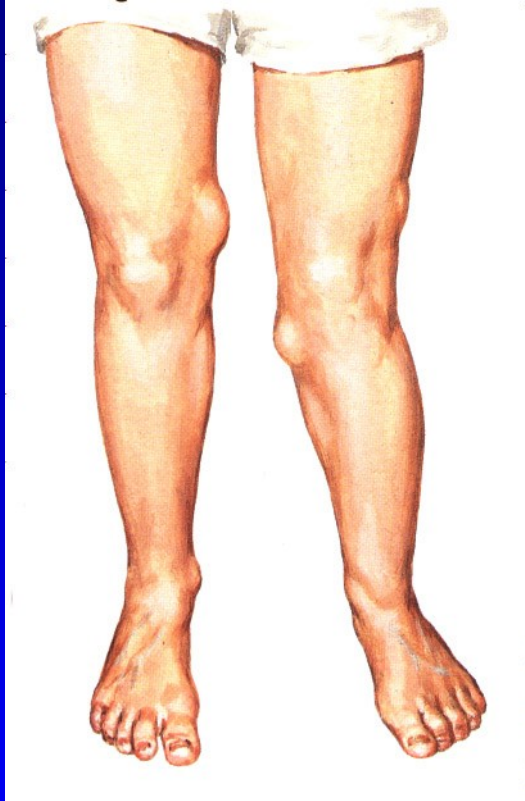

Obr. 52



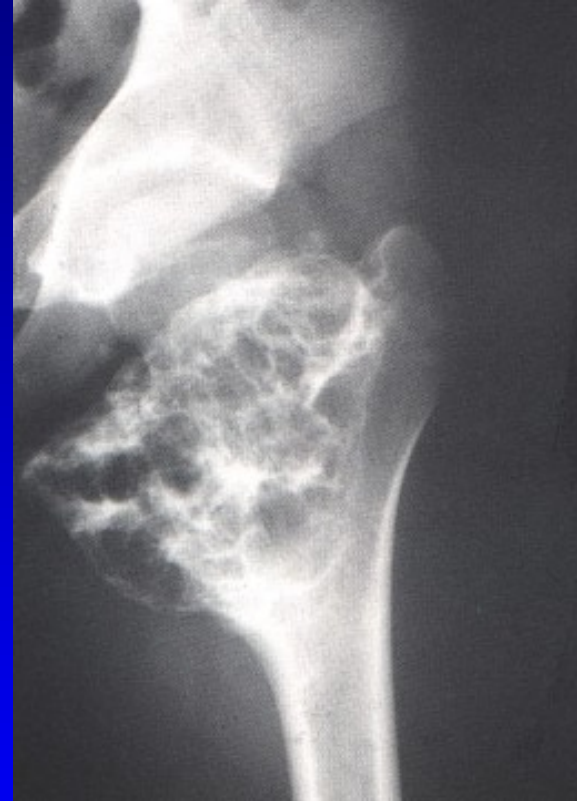

Obr. 53

Multiple osteochondroms

C. Mesenchymal

Arthrogryphosis congenita

Neurofibromatosis

Fibrous dysplasia

M. Ehlers-Danlos

Marfan syndrom

Mucopolysacharidosis

Arthrogryphosis congenita



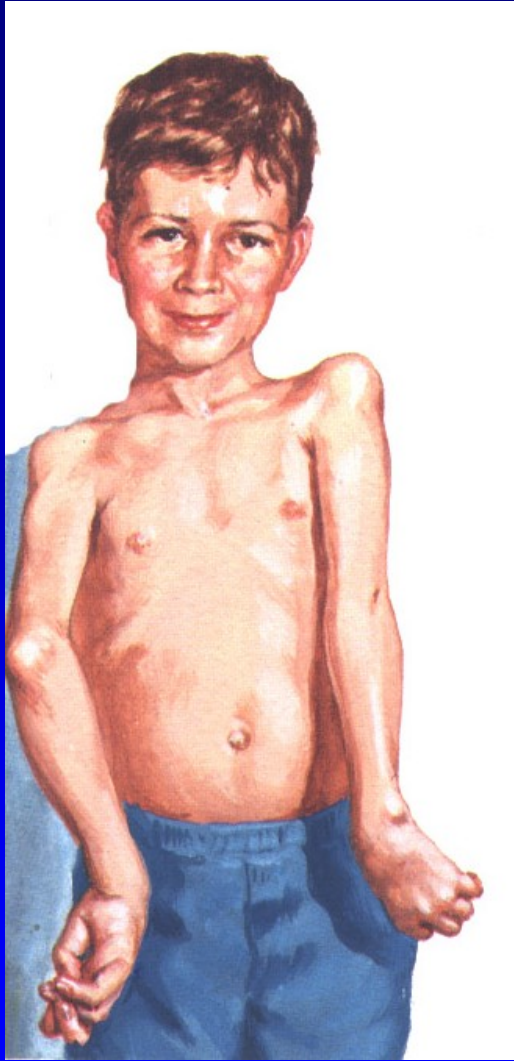

Change of muscles into
fibrous and adiposis tissue

Stiff joints

In flexion

In extension

Normal mental condition

Obr. 54

Neurofibromatosis



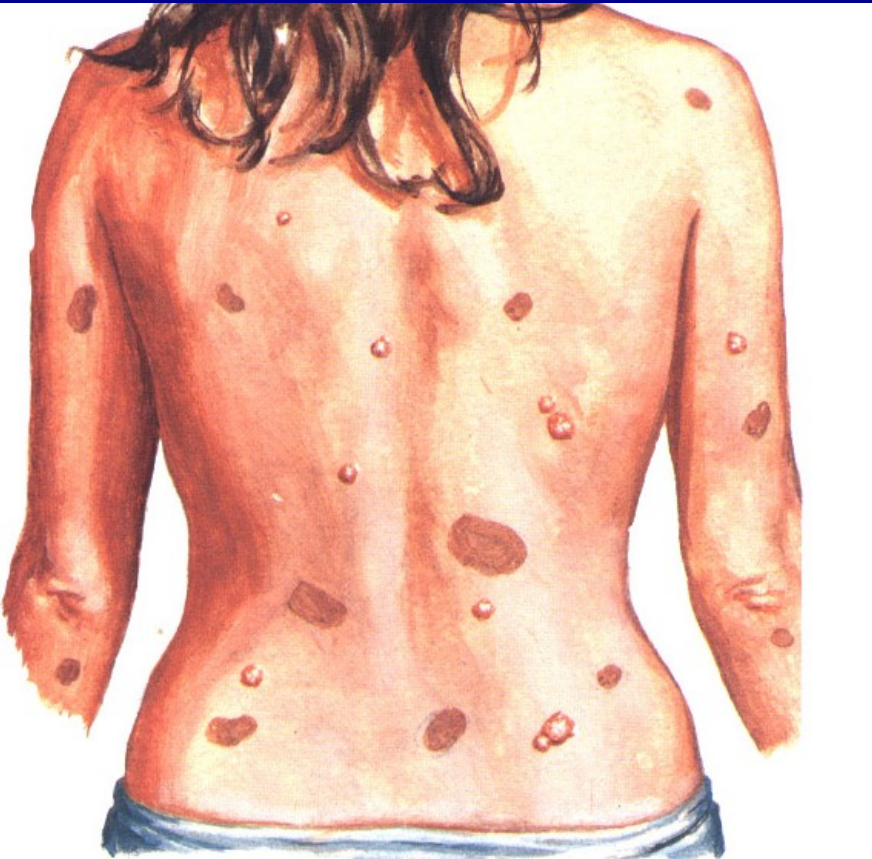

Multiple neurofibroms

Café au lait patches

Large naevus

Hyperplasia

Hypoplasia

Obr. 55

Neurofibromatosis



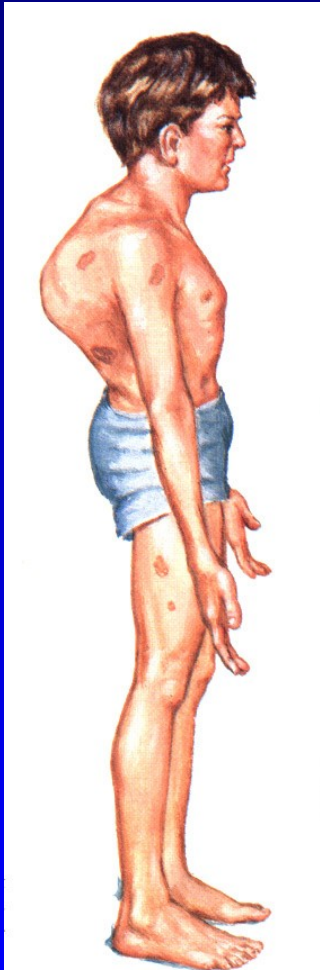

Obr. 56

Kyfoskoliosis



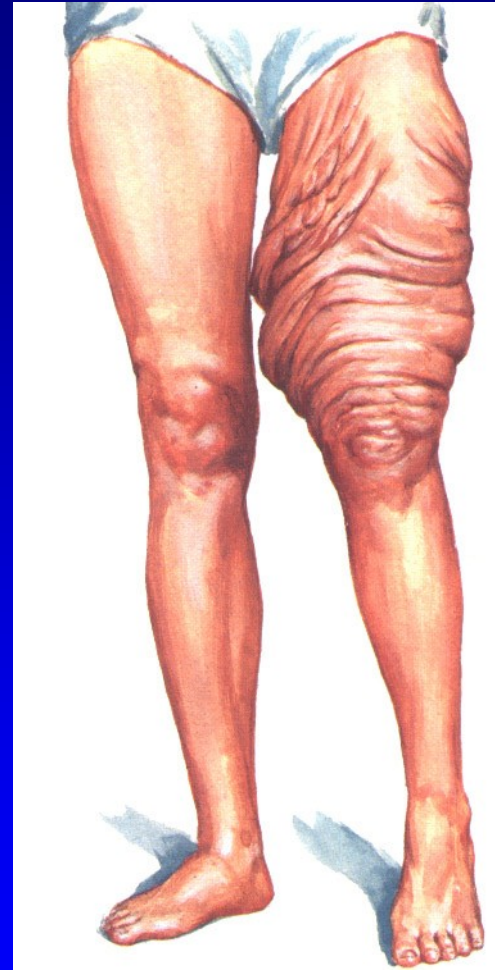

Obr. 57

Elefantiasis

Neurofibromatosis

Oedema

Elefantiasis

Haemangiomas

Hyperplasia

Hypoplasia

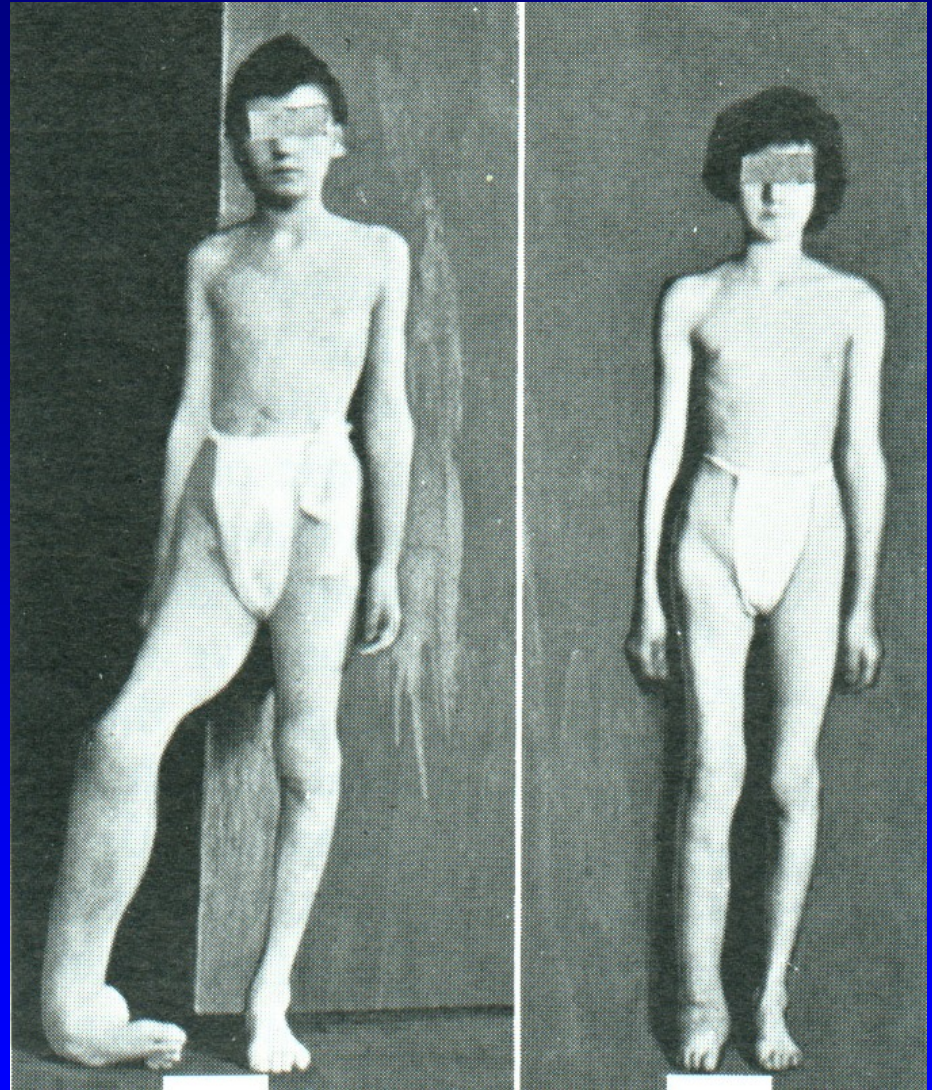

Obr. 58

Neurofibromatosis

Scoliosis

Deformity of the pelvis

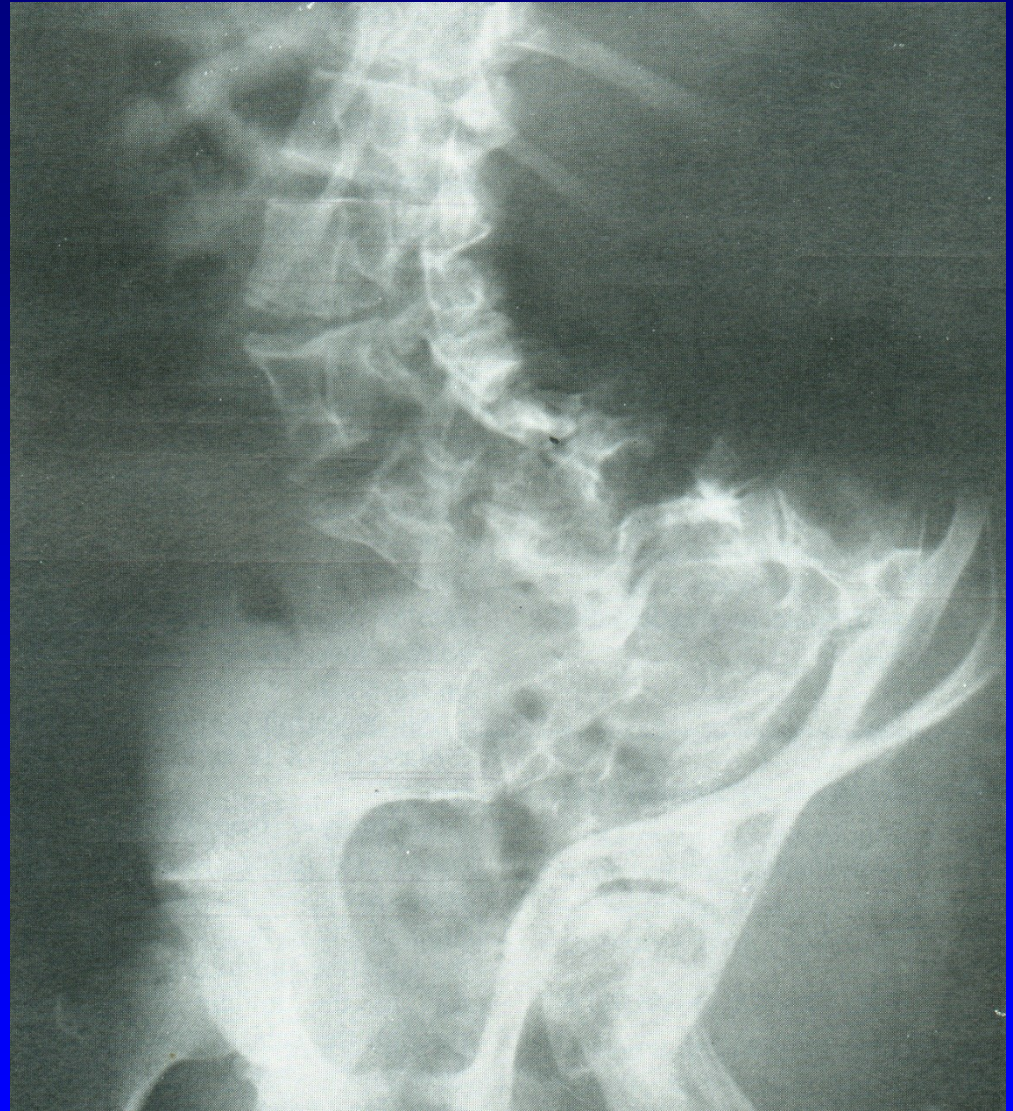

Obr. 59

Marfan syndrom

Tall stature
Long extremities
Long fingers
Scoliosis
Deformity of the sternum

Aneurysma of the aorta
Hearth failure
Lens dystopy
Gothic palate

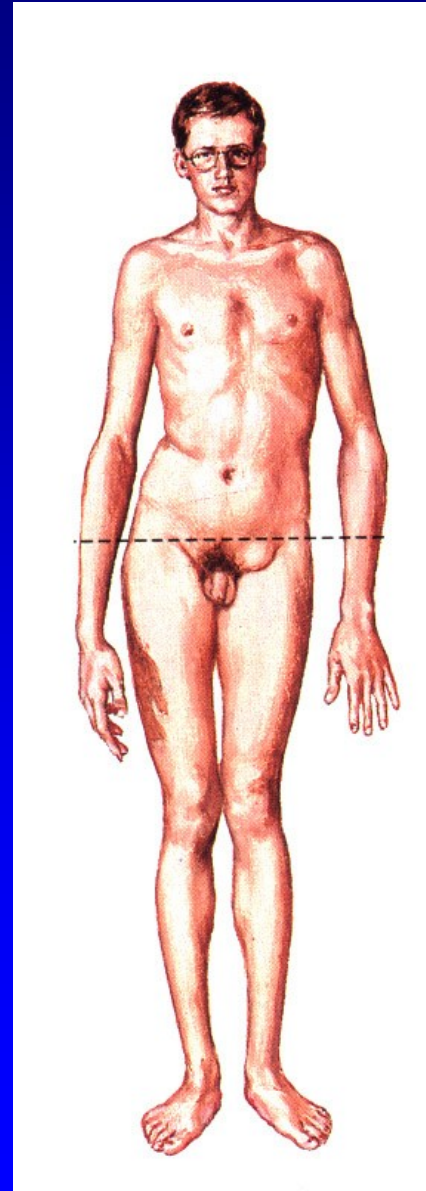

Obr. 60

Marfan syndrom



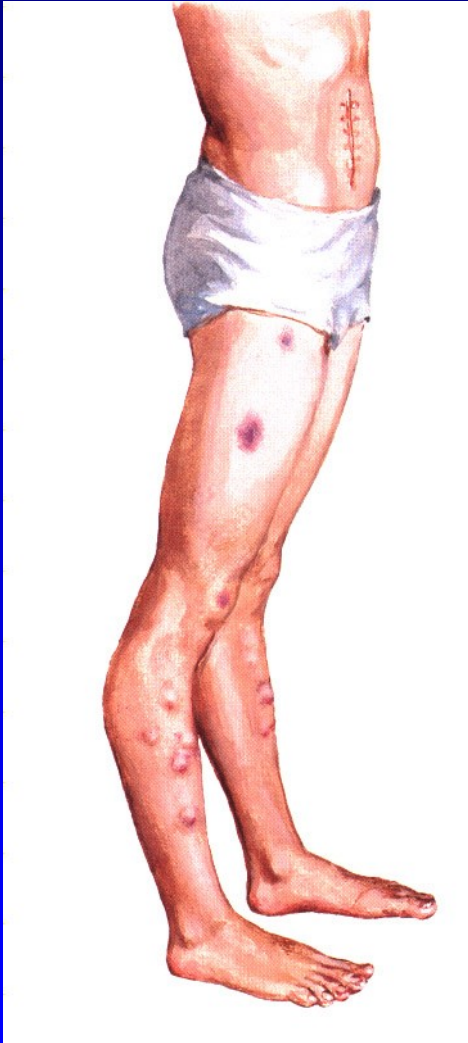

Obr. 61



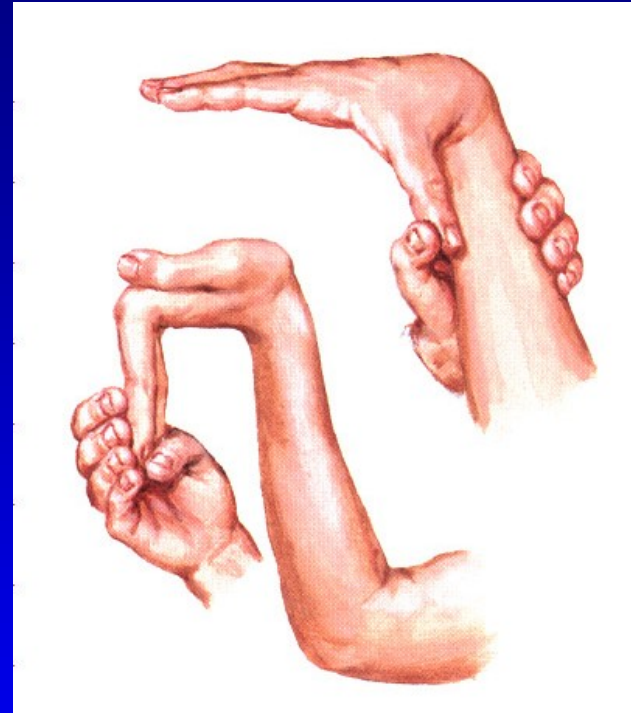

Obr. 62

Mesenchymal general laxity
genu recurvatum

Mucopolysacharidosis

Morquio- Brailsford syndrom

Hurler syndrom

Hunter syndrom

Morquio- Brailsford syndrom



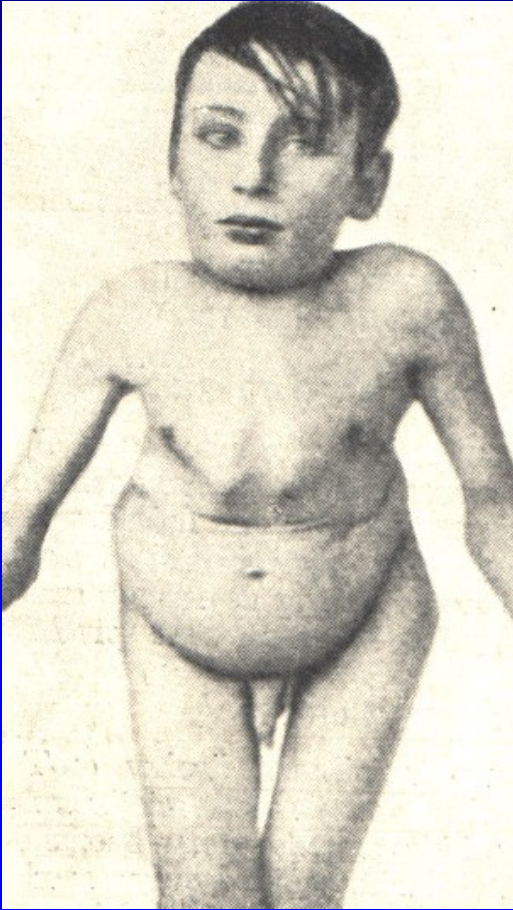

Platyspondylia
hyperkyphosis
Short stature
Short neck
Pectus carinatum
Weaknes of muscles
Hip deformities

Obr. 63

Developmental dysplasia of the hip

Occurrence: 5 % of all children

Czech republic: 80-120
diclocations/ year

3-5 time more often girls

20 % of dysplastic O.A.



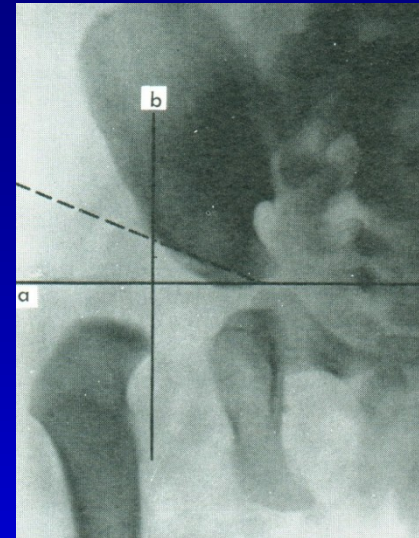

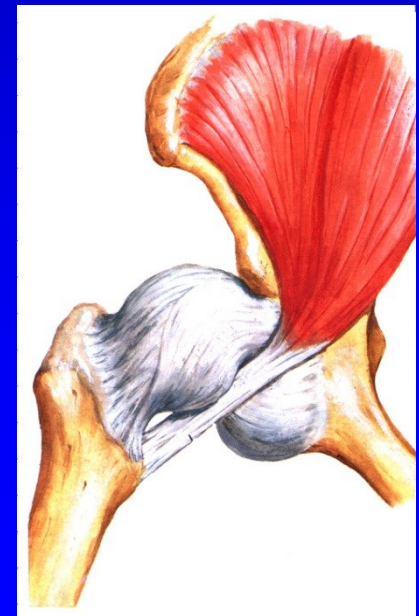

DDH

Perinatal and postnatal changes

Genes for acetabular dysplasia

Genes for joint capsule laxity

Increased laxity- relaxin

External forces

Birth- pelvis first



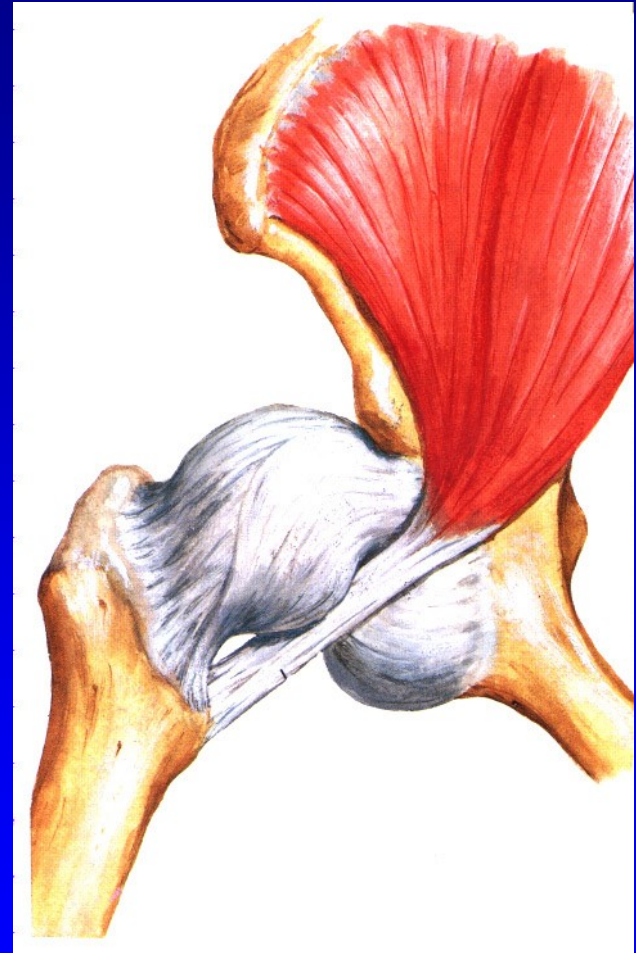

DDH

1. Dysplasia
 - a- stable hip
 - b- unstable hipsteep osseous tectum
late ossification of femoral head
no decentration
2. Subluxation – head is subluxated
3. Dislocation- head is outside of the acetabulum

DDH



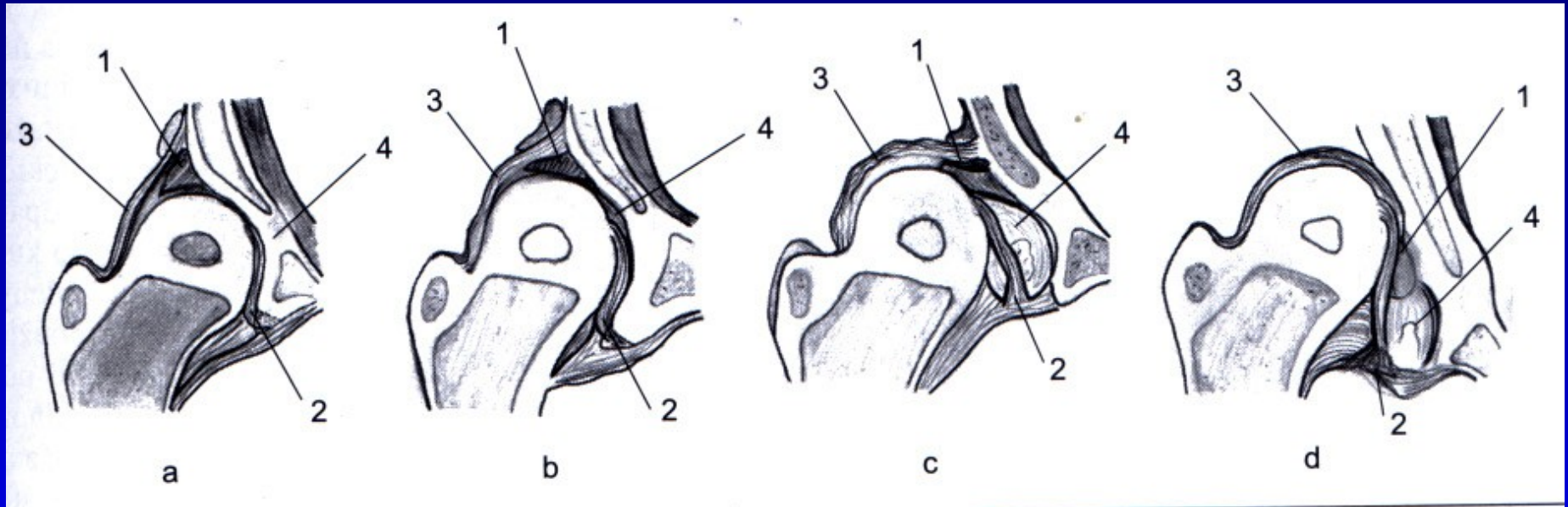

- a dysplasia, stable hip
- b dysplasia, unstable hip
- c subluxation
- d dislocation

AKH classification of DDH

- 1 stable dysplasia (preluxation)
- 2 unstable dysplasia
- 3 subluxation
- 4 dislocation

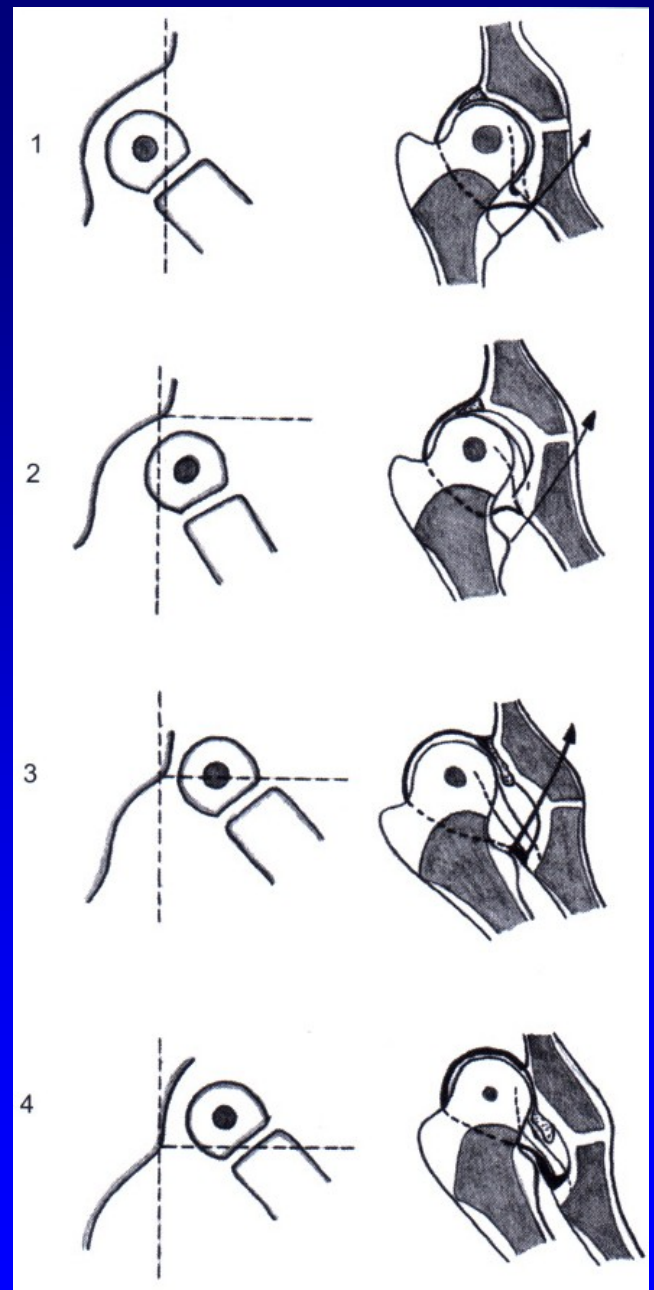

4. dislocation – head is outside of the acetabulum

luxatio marginalis

luxatio supracotyloidea

luxatio iliaca



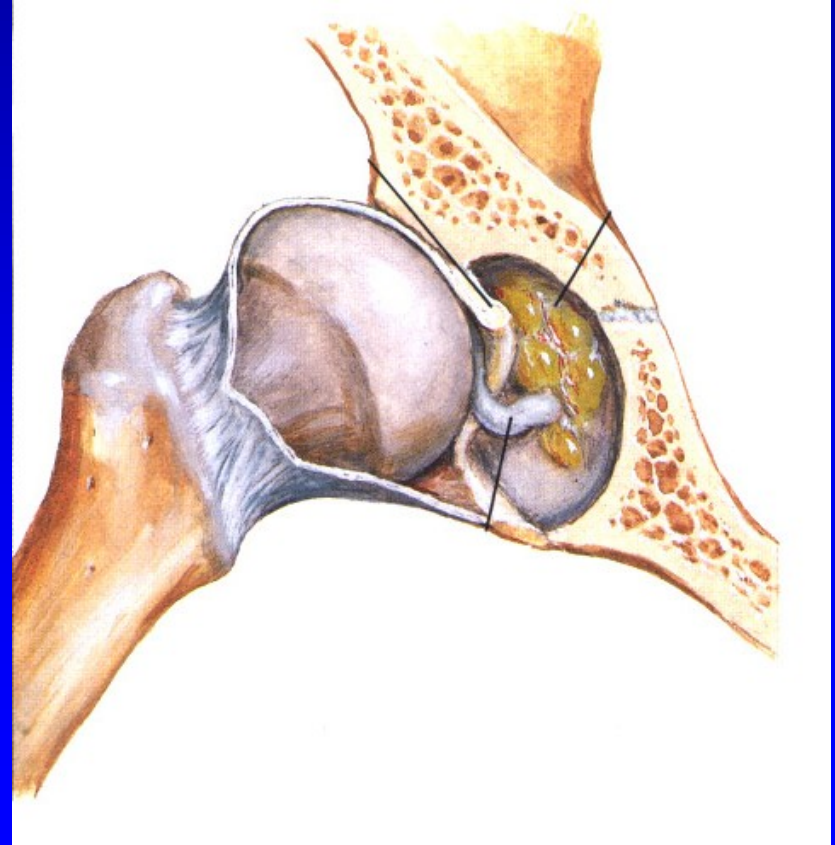

Obr. 66

Symptoms in a newborn child- certain

Ortolani abduction test (reduction)

Dislocation tests:

- Palmén test
- le Damany test
- Barlow test

High position of greater trochanter

Femoral head is palpable
under abductors or in groin region



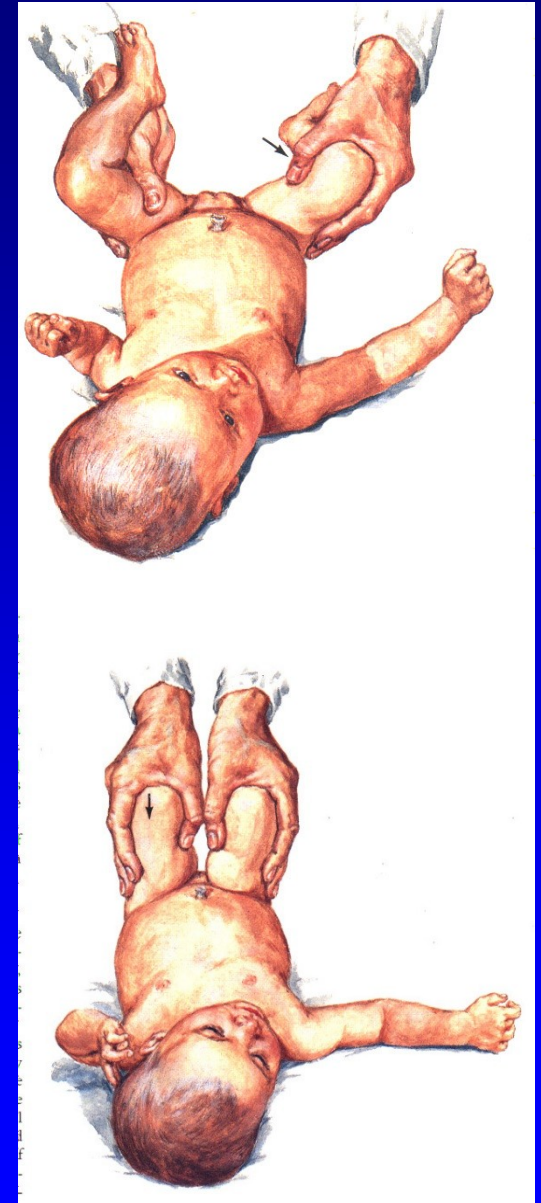

Symptoms in a newborn child - suspicion

Shortening of the extremity
Limited abduction
Asymmetry of skin grooves
Increased tonus of adductors



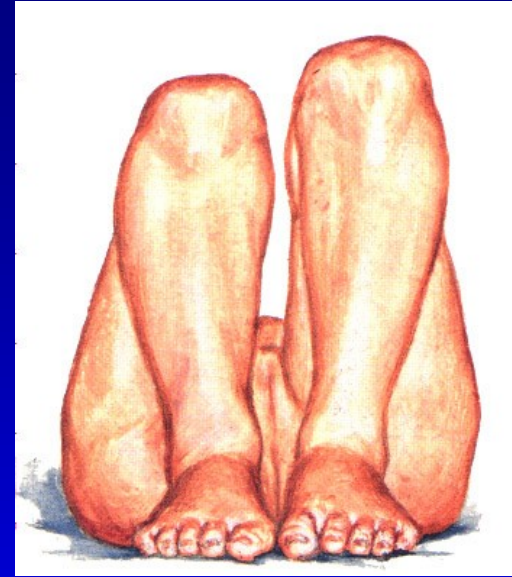

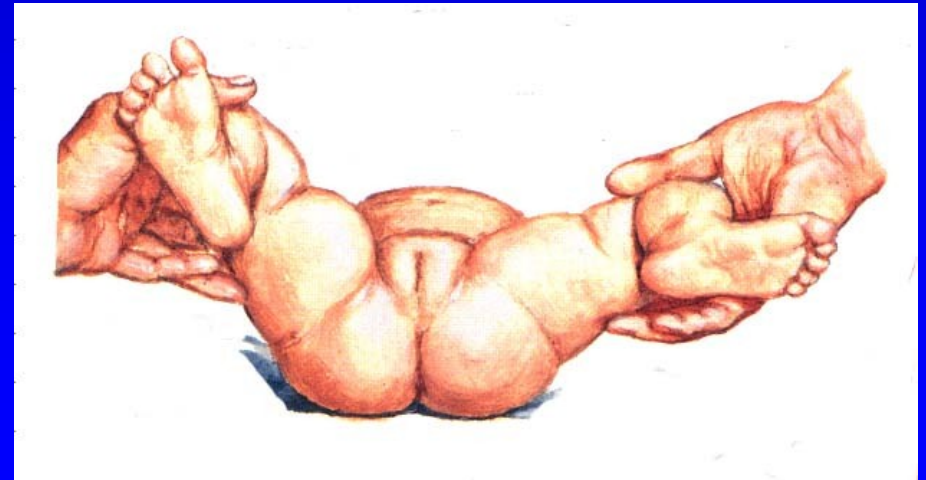

Symptoms in an older child

Limping
Shortening of the extremity
Trendelenburg sign
Lumbar hyperlordosis
Rocking child in
bilateral cases



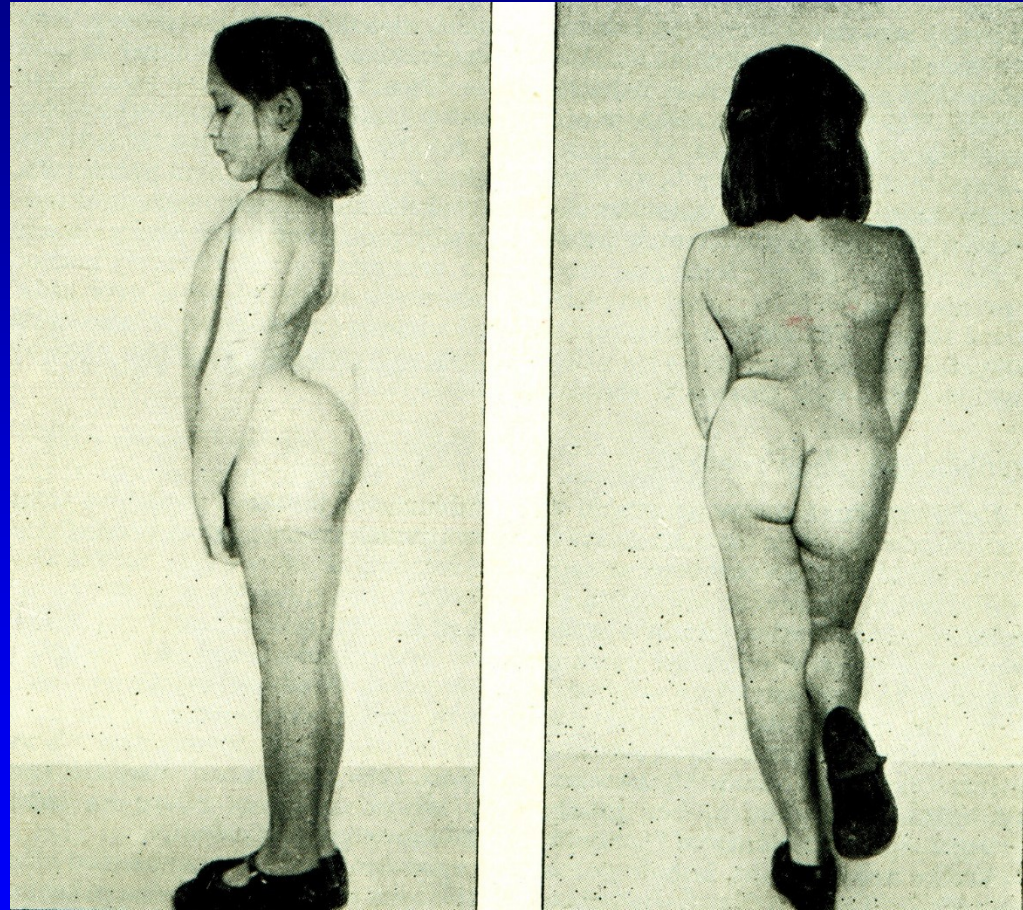

Obr. 70 Trendelenburg sign

Ultrasonography

Graf classification

1a

1b

II a

II b

II c

II d

III a

III b

IV



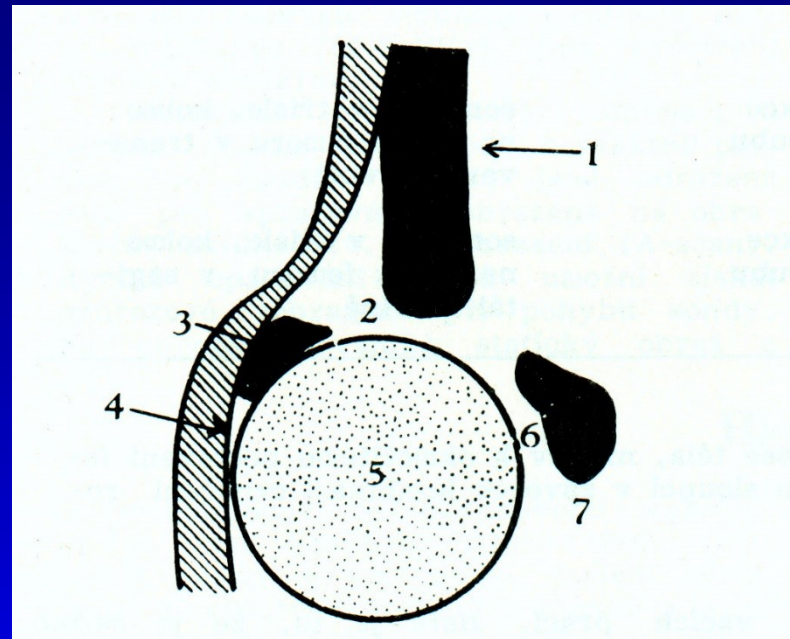

Obr. 71

1- iliac bone

2- cartilago of lateral acetabulum

3- labrum acetabulare

4- joint capsule

5- femoral head

6- osseous tectum

7- inferior margin of the iliac bone

Graf classification- ultrasonography

Ia, Ib normal

IIa,b,c,d dysplasia

IIIa,b subluxation

IV dislocation



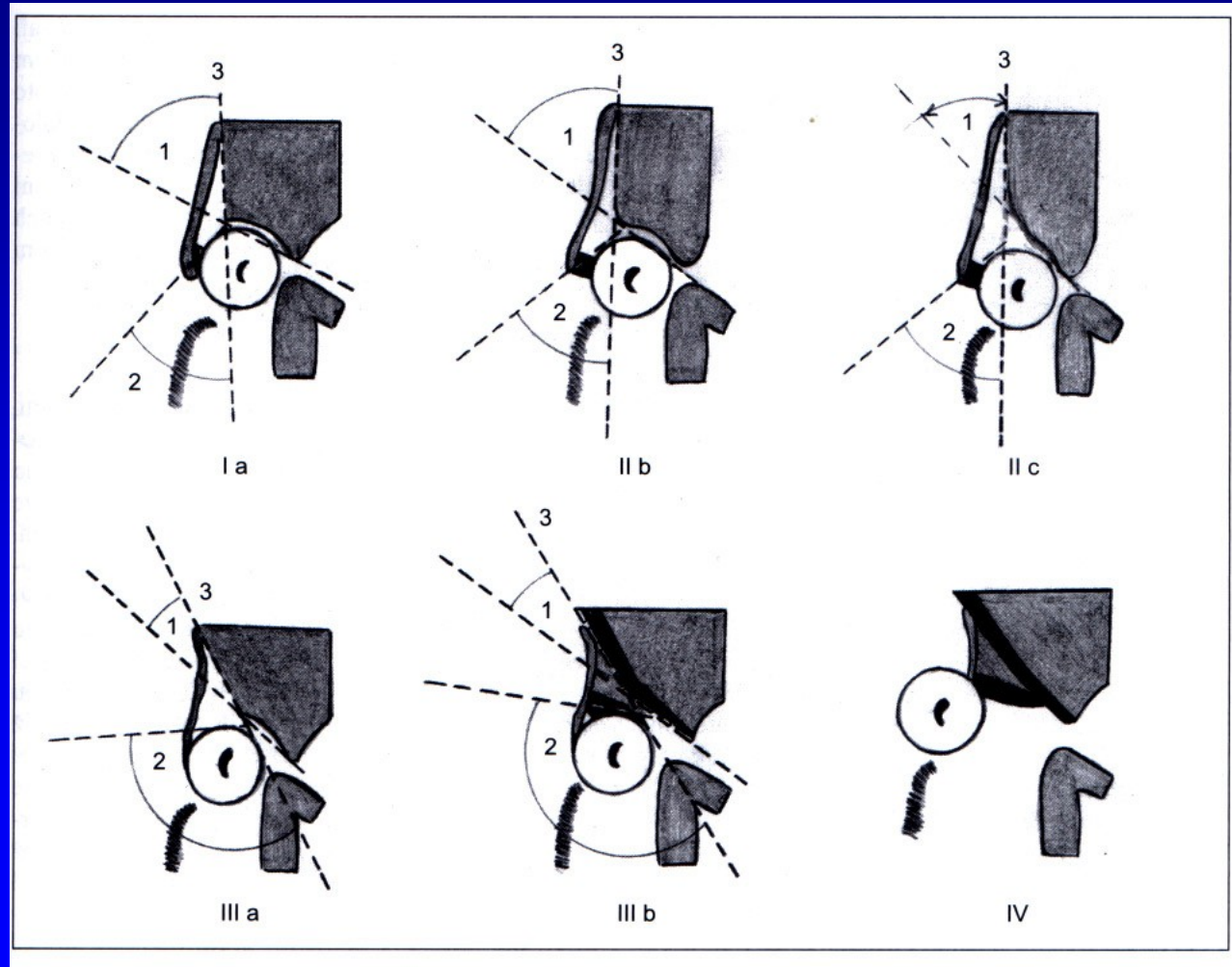

X-ray



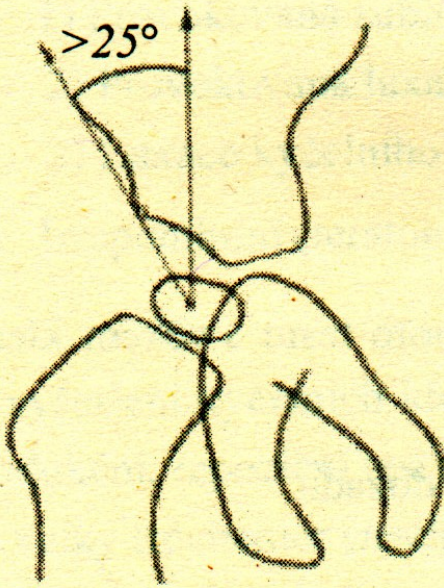

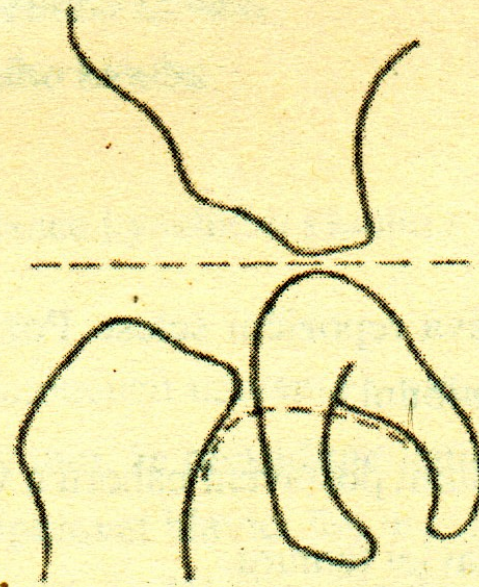

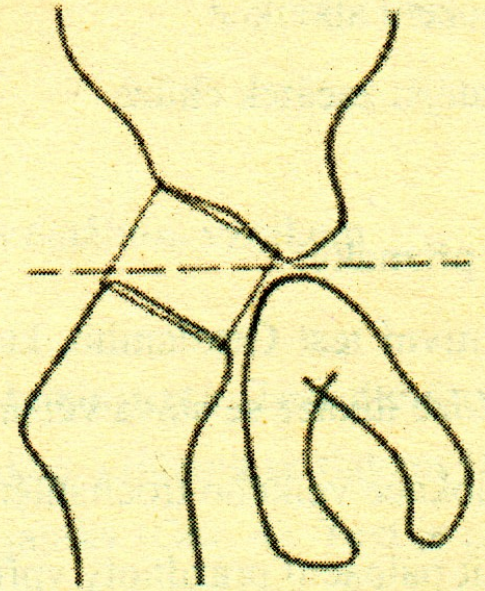

Obr. 72

Wiberg angle

Shenton line

Kopitz paralogram

X-ray



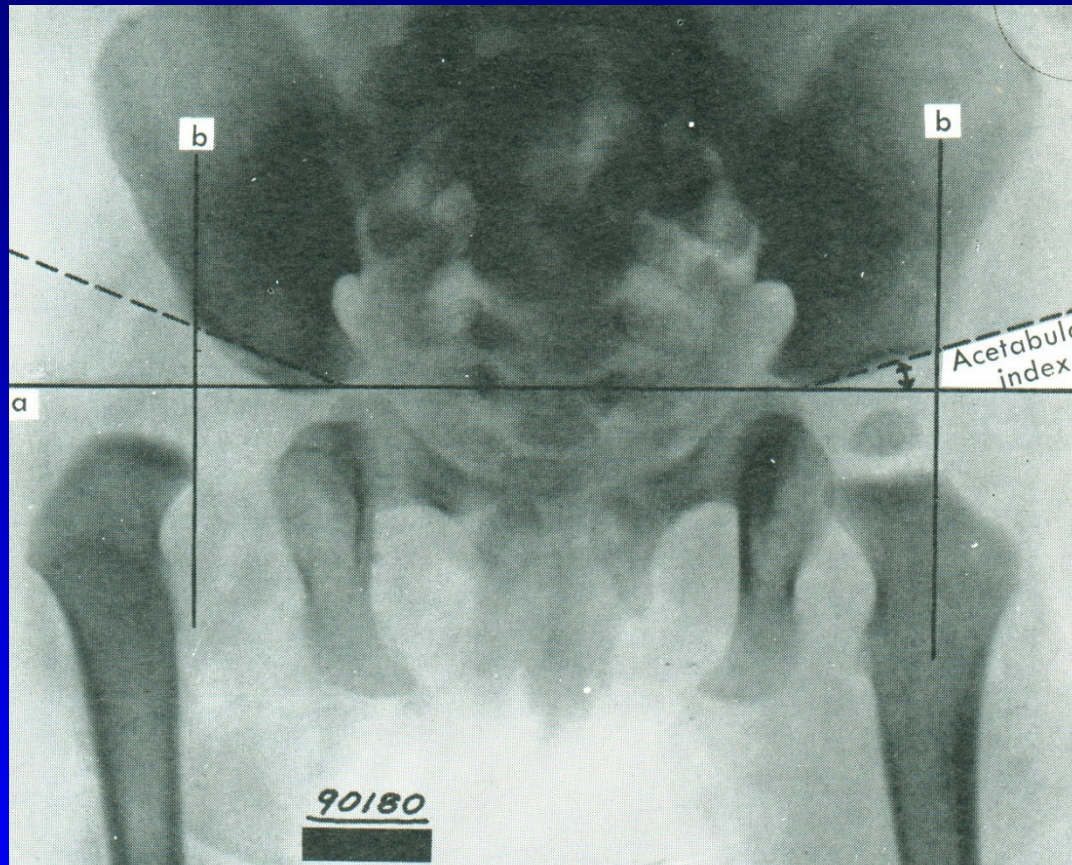

Obr. 73

Dislocation of the right hip
Absent ossification of proximal epiphysis

X-ray



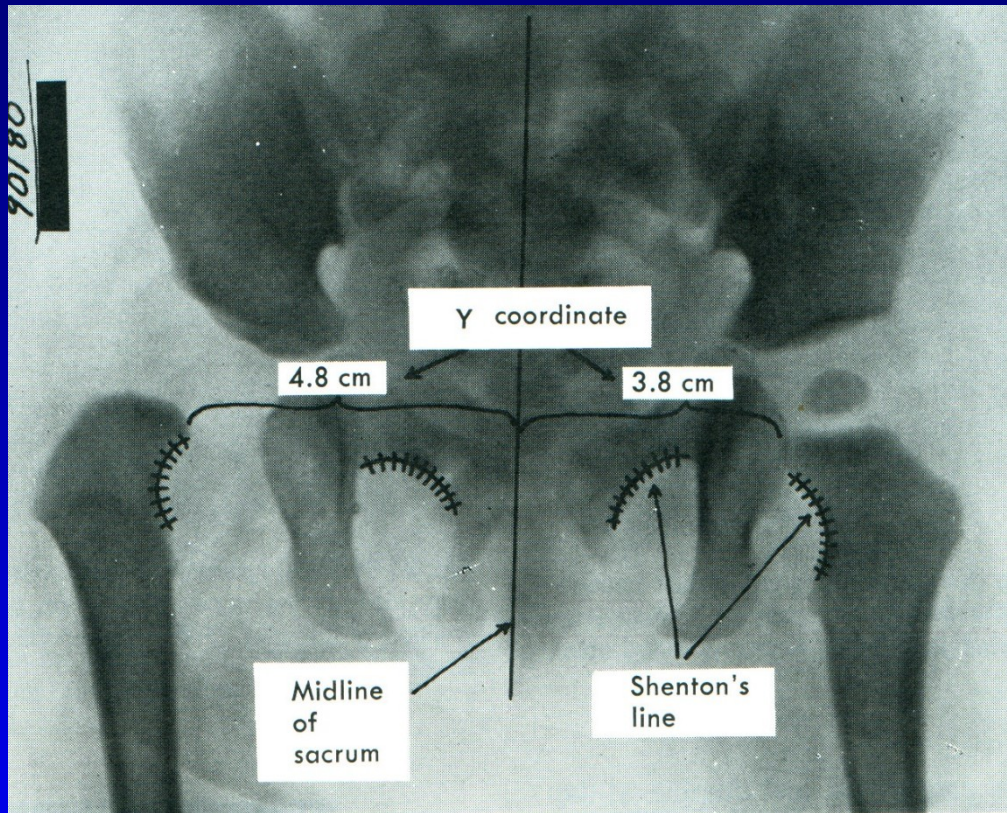

Obr. 74

Dislocation of the right hip
Femur is upwards and lateral
Shenton line is disrupted
No ossification of proximal epiphysis

Conservative management

- closed reduction

In the first month: reduction by gentle Ortolani manevuer- keep in abduction in Pavlik harness

Keep in safe zone: 90-120° flexion

50-70° abduction

Spontaneous reduction: up to 2- 3 months

- abduction positioning (napkins)

- Frejka pillow

- Pavlik harness

Functional treatment



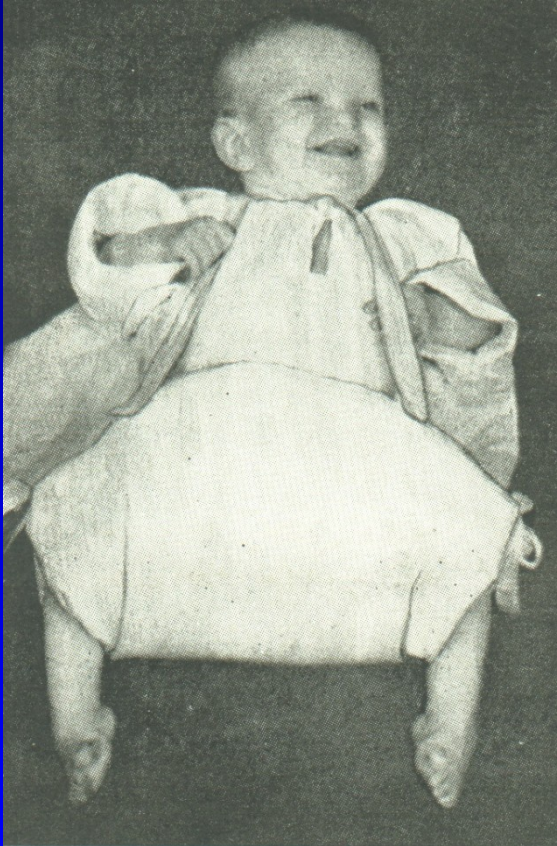

Obr. 75

Frejka pillow

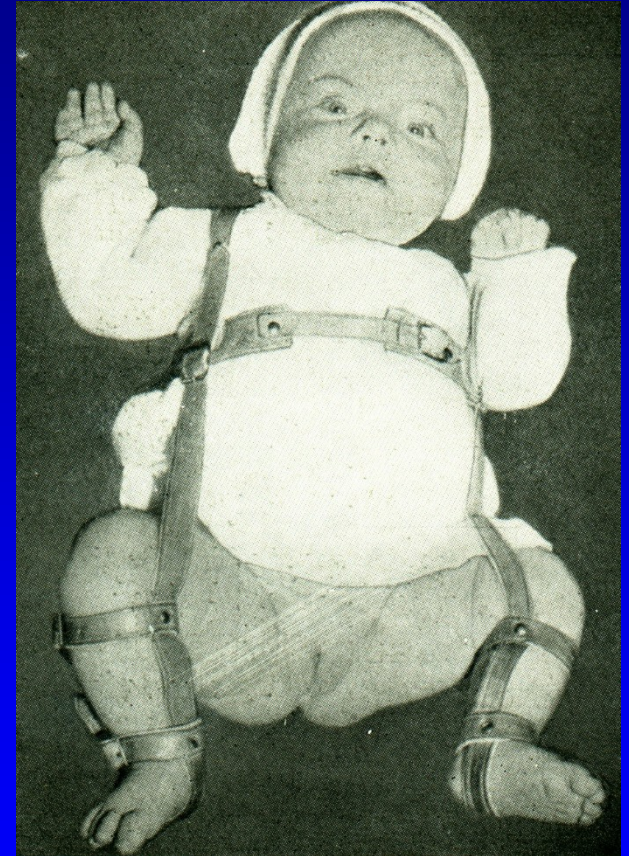

Obr. 76

Pavlik harness

Over head traction

1. 2 weeks horizontal
2. 4 weeks in flexion of 100°
gradually increasing of abduction
up to 70°
buttock is slightly above the bed
3. Bilateral hip spica
flexion 100° , abduction 50°
for 6 weeks
4. Aftertreatment with Pavlik harness
or abduction apparatus



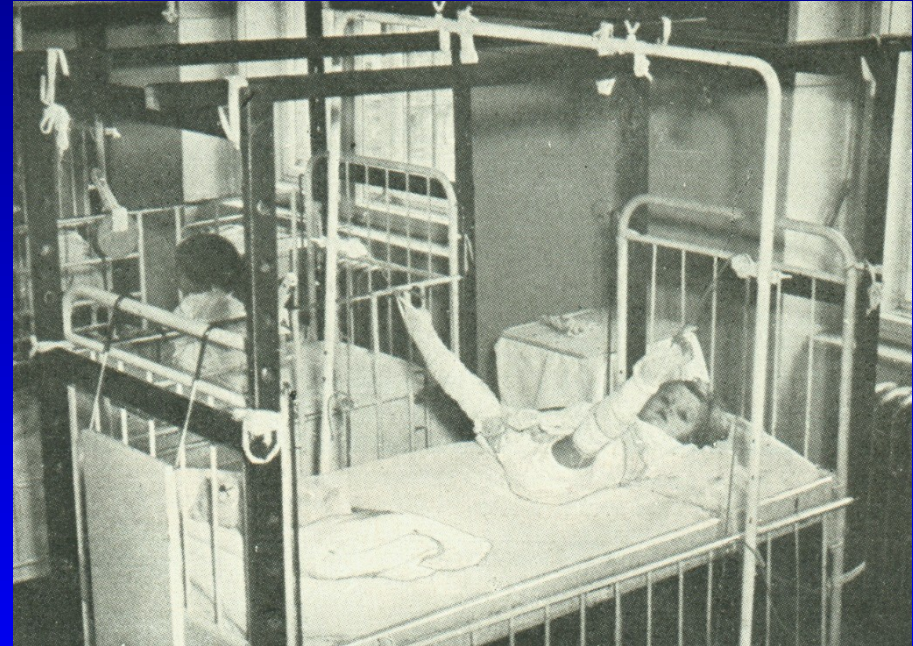

Obr. 77

Hip spica



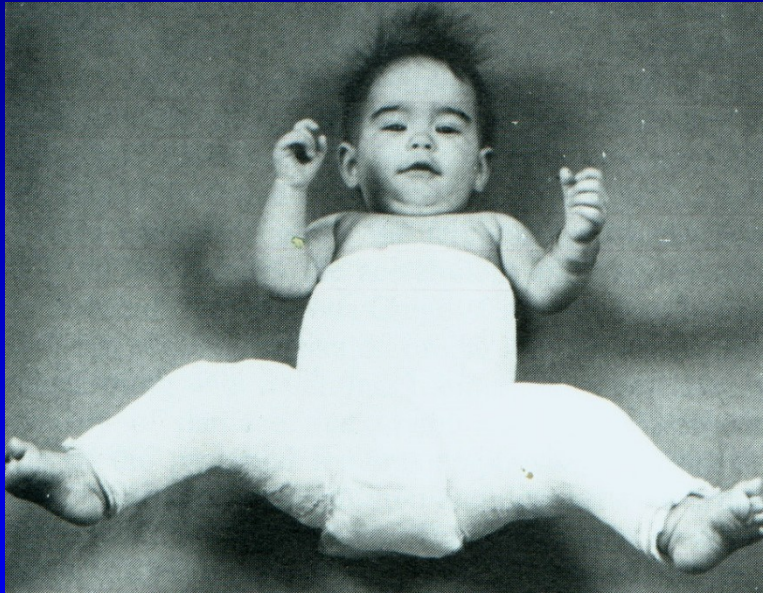

Obr. 78

Abduction apparatus



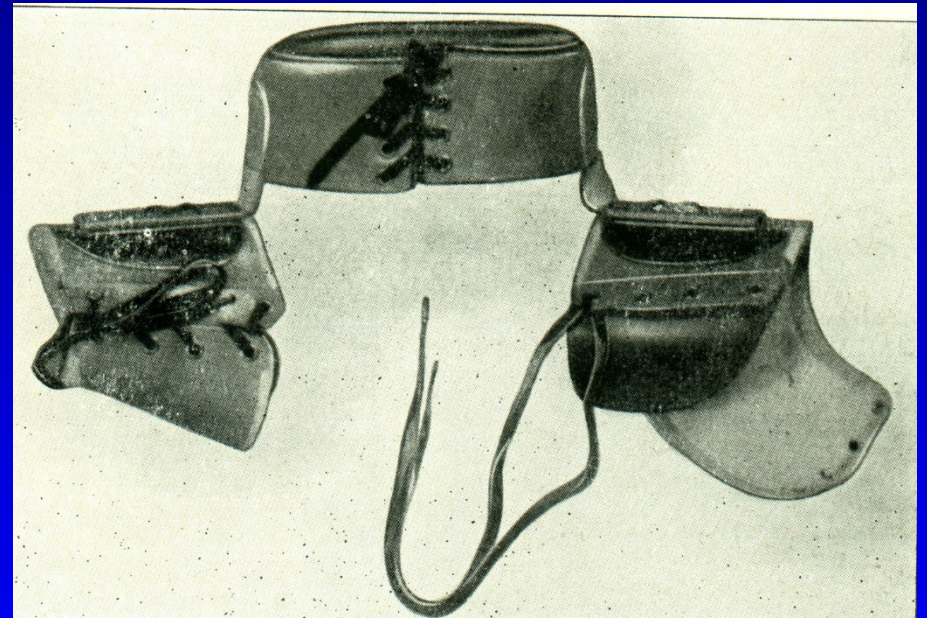

Obr. 79

Arthrography or MRI

Left hip

Inverted limbus

Constriction of joint capsule

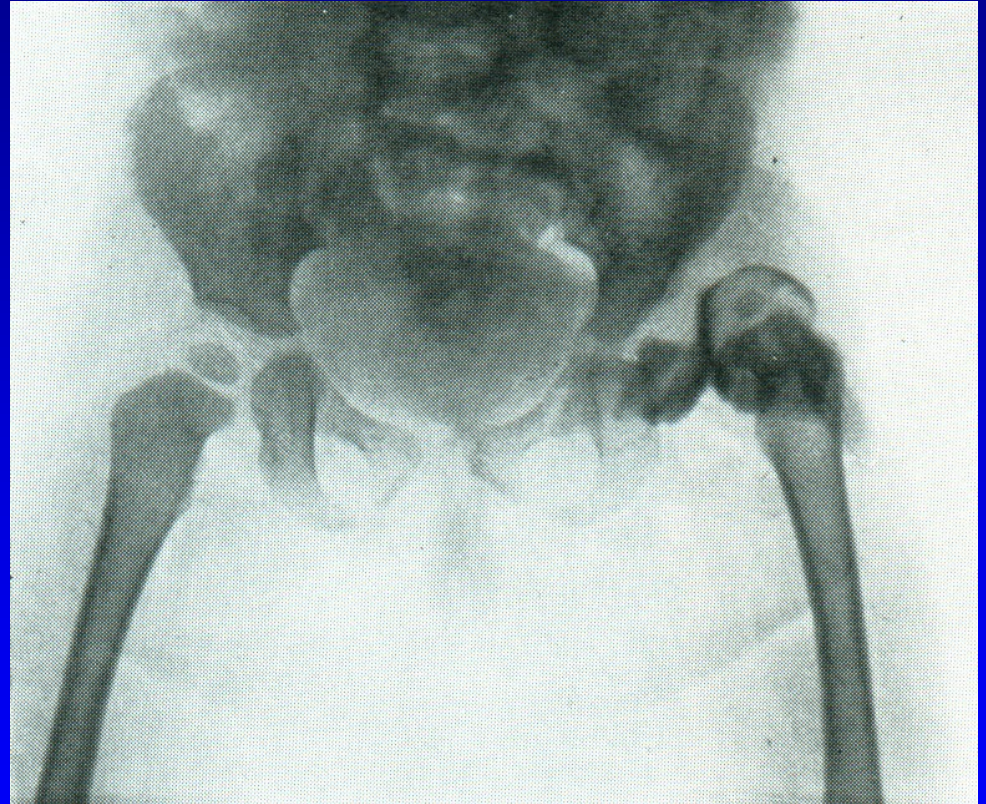

Obr. 80

Arthrography

Large inverted limbus

Dichotomy of femoral head



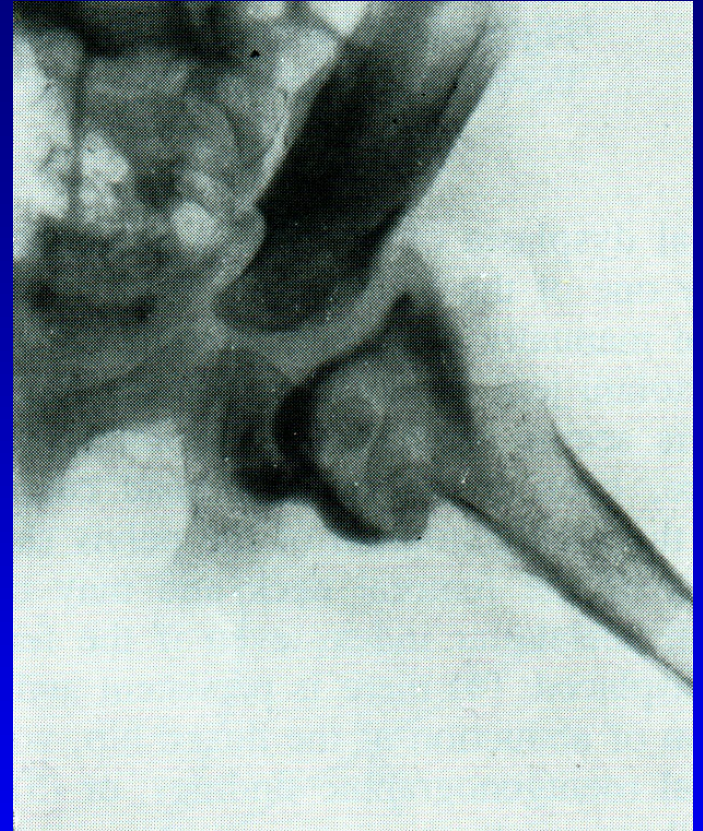

Obr. 81

Obstacles for reduction

1. Inverted limbus
2. Constriction of joint capsule
3. Hypertrophy of lig. capitis femoris
4. Iliopsoas tendon
5. Big anteversion of the femoral neck



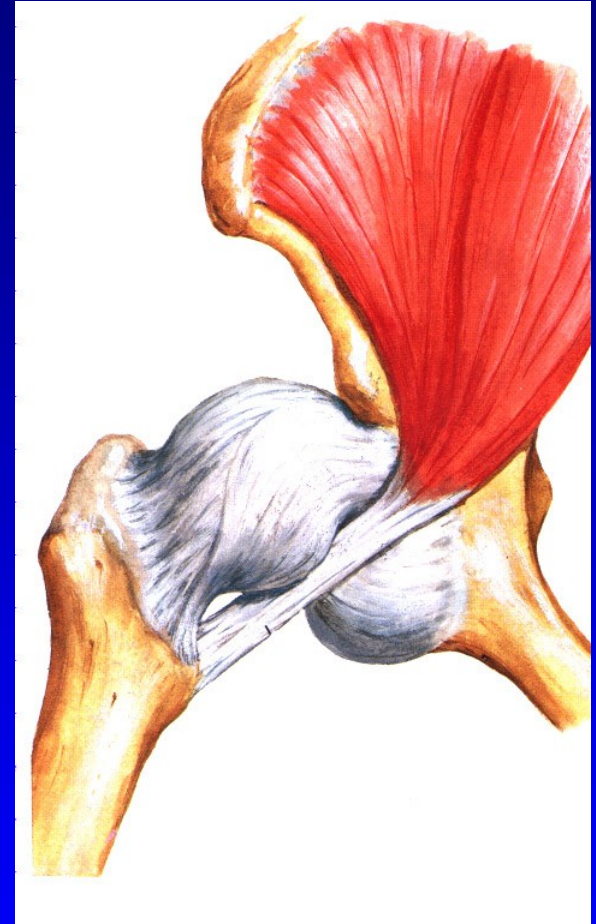

Obr. 82 Iliopsoas tendon

Operative treatment

Open reduction

Removal of the obstacle
Reduction into the acetabulum

Pelvic osteotomy-
Salter, Dega, Pemberton
Shortening osteotomy of the femur

Osteotomy of proximal femur

- Shortening of the femur
- Correction of CCD angle and anteversion



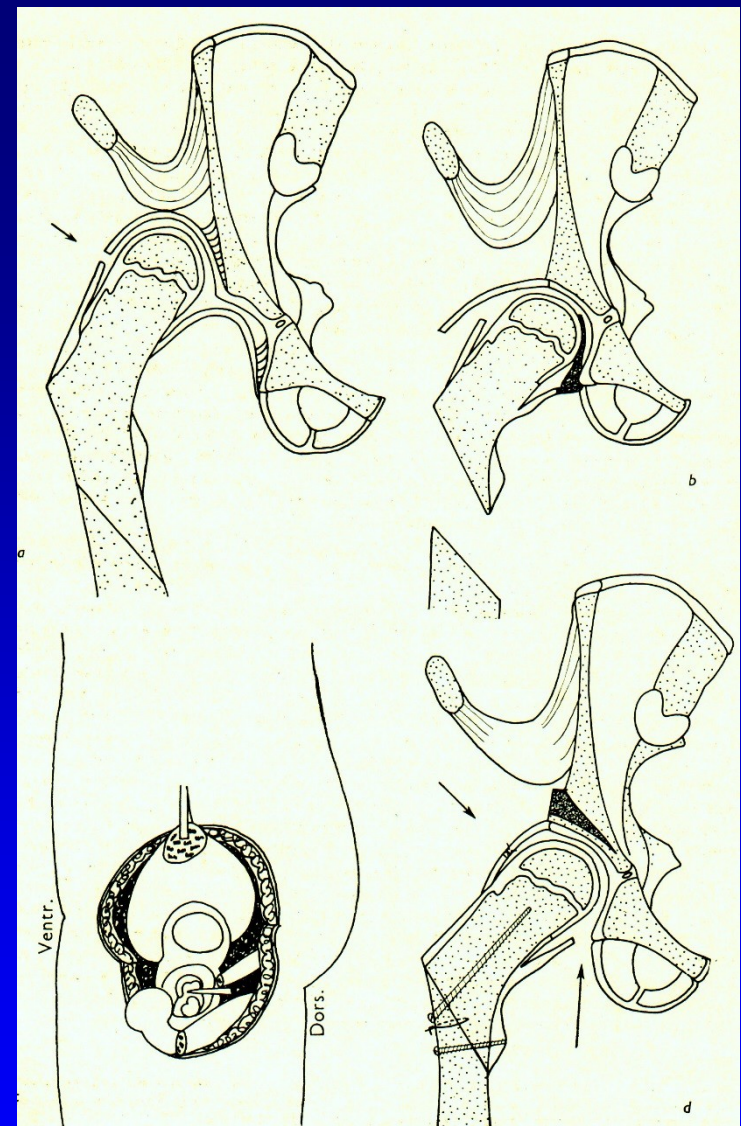

Open surgery- Zahradníček

Salter osteotomy



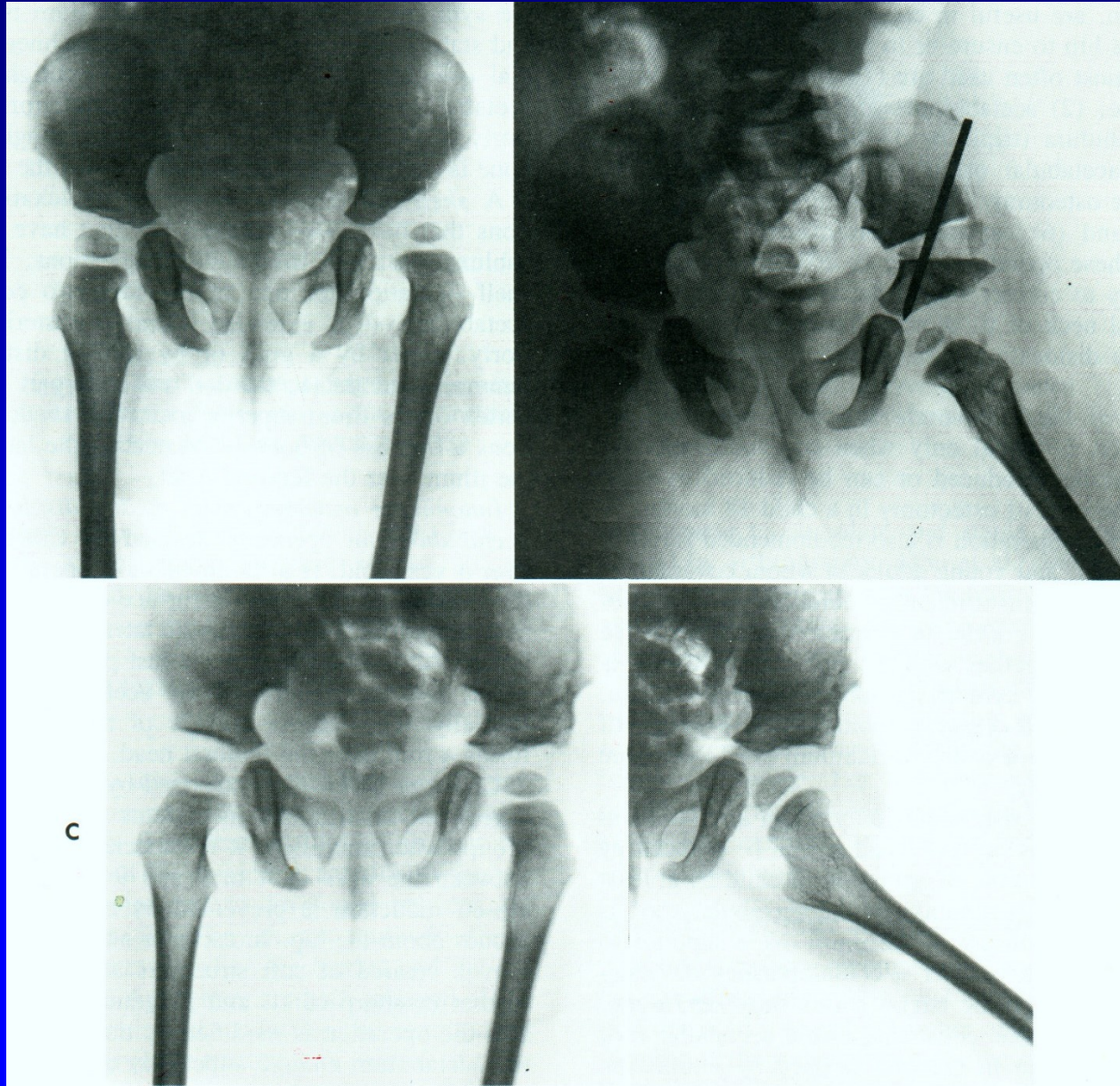

Obr. 84

Ischemic necrosis in DDH

- a normal
- b type I slight flattening
- c type II valgus deformity
- d type III severe flattening, varus neck
- e type IV medial part of epiphysis



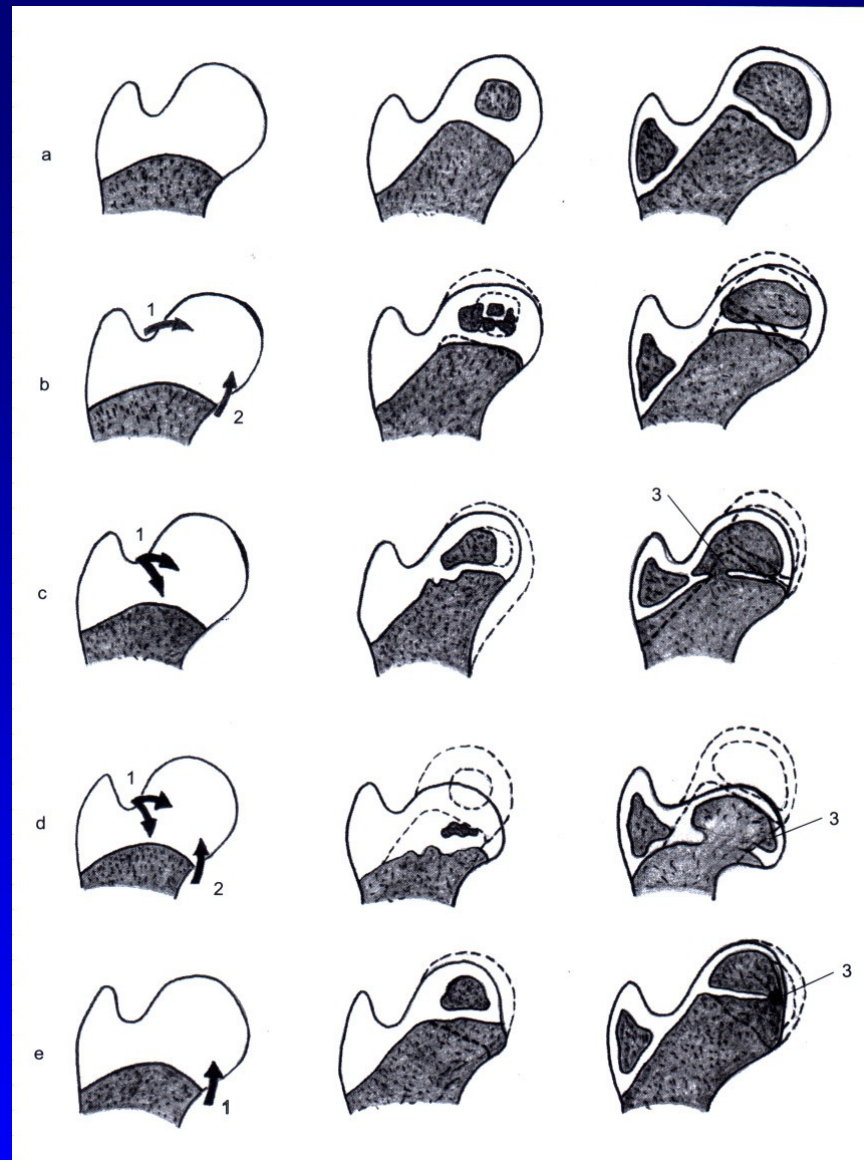

Type I



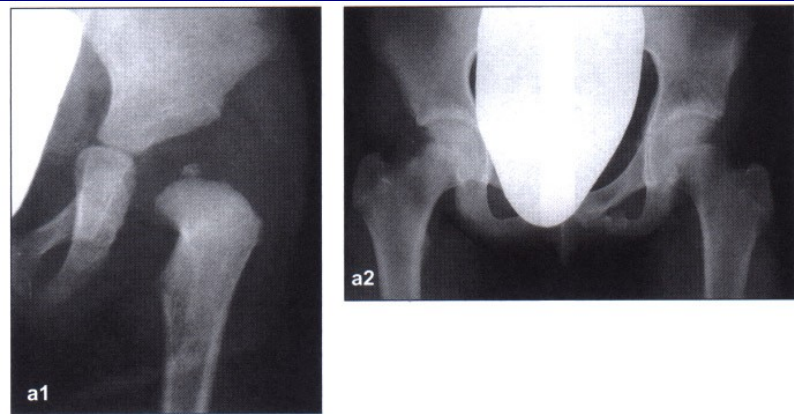

Type II



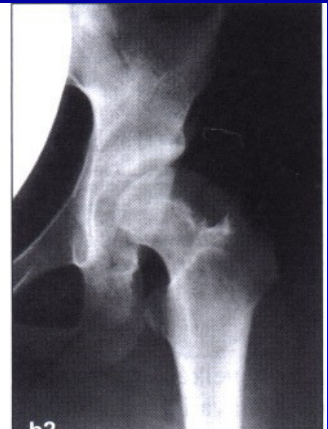

Type III



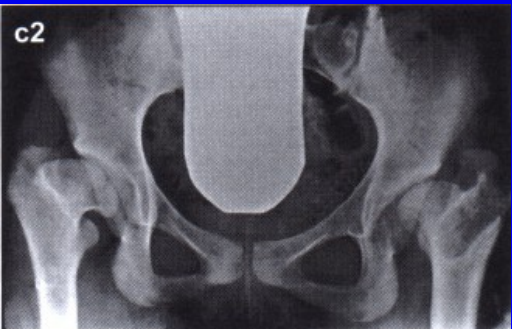

Type IV.



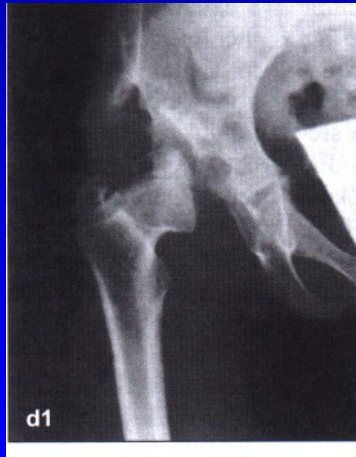

Operative treatment

Shelf plasty

Osteotomy of the pelvis

Steel, Sutherland, Eppright, Chiari

Osteotomy of the femur

- varus
- valgus
- shortening
- derotation

Shelf plasty



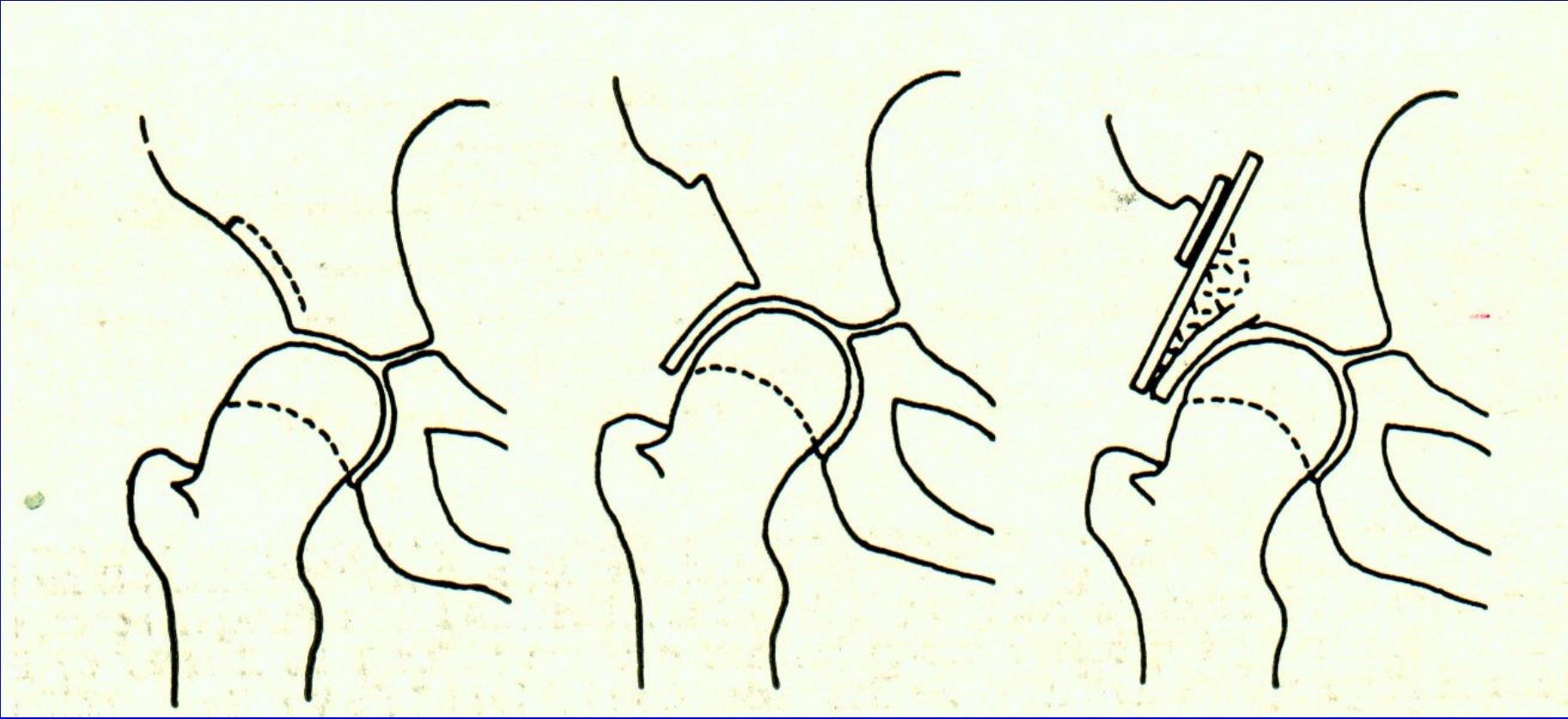

Obr. 87

Varus osteotomy



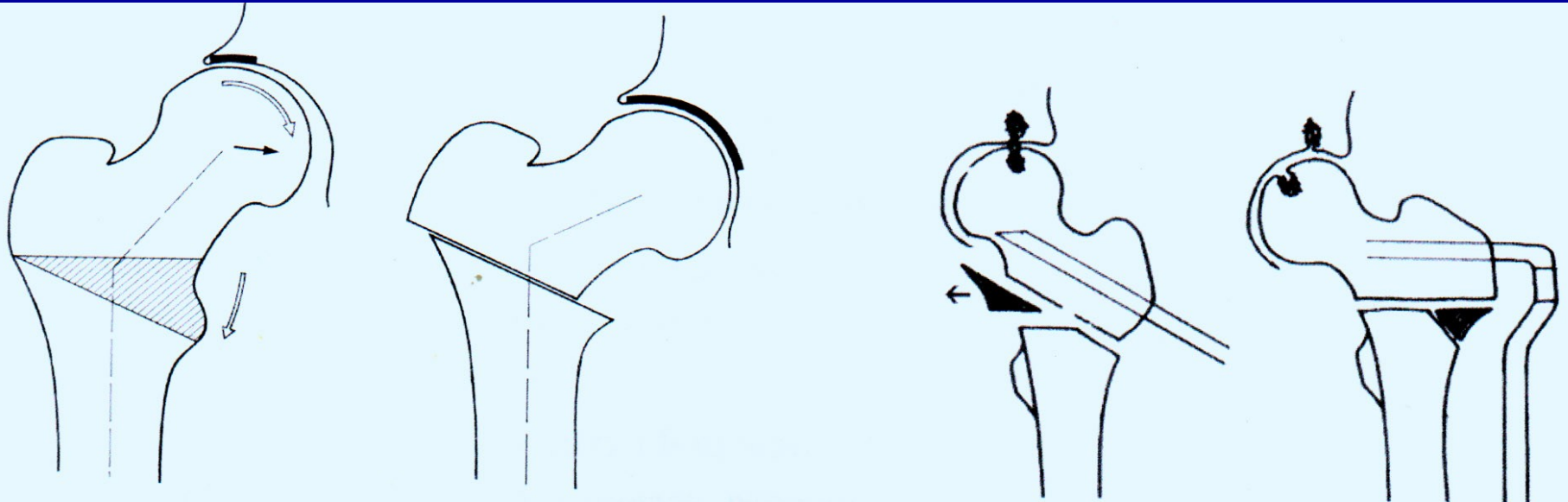

Obr. 85

Valgus osteotomy



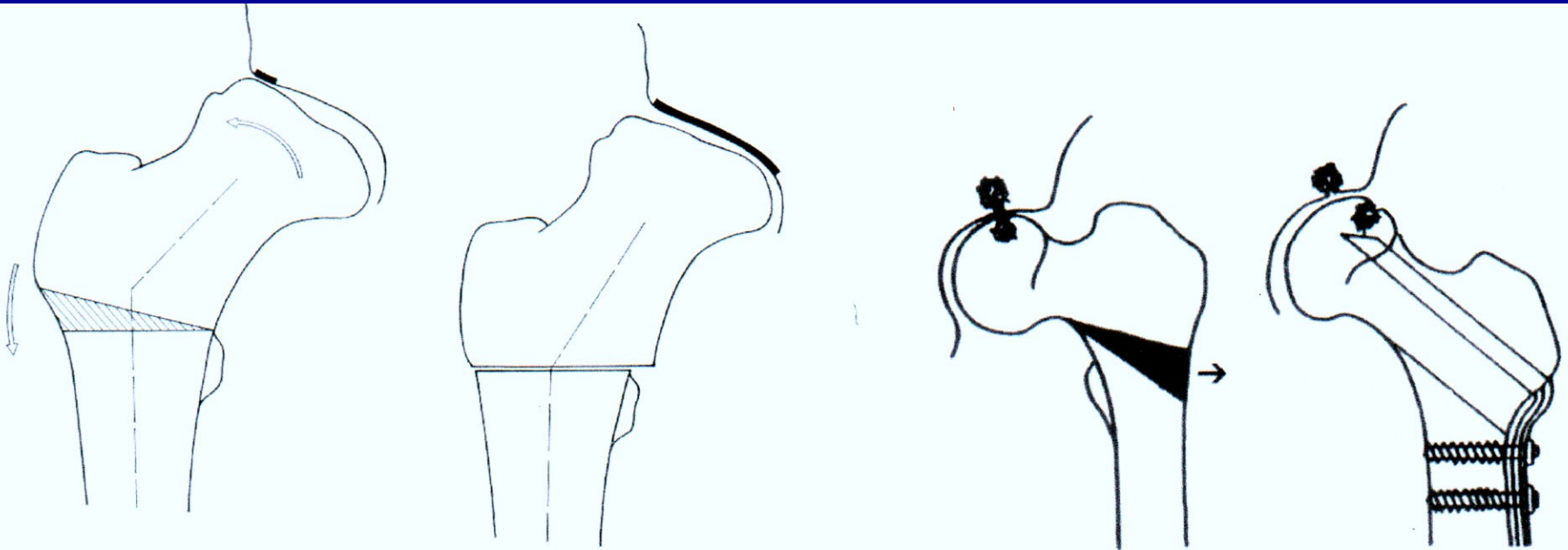

Obr. 86

Osteotomy of the pelvis

Sutherland



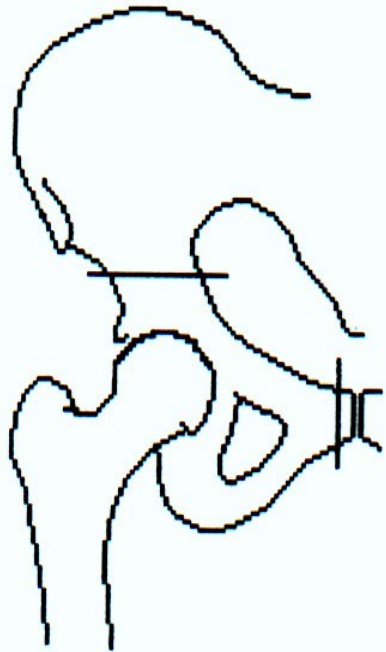

Steel

Eppright



Obr. 88

Chiari osteotomy of the pelvis



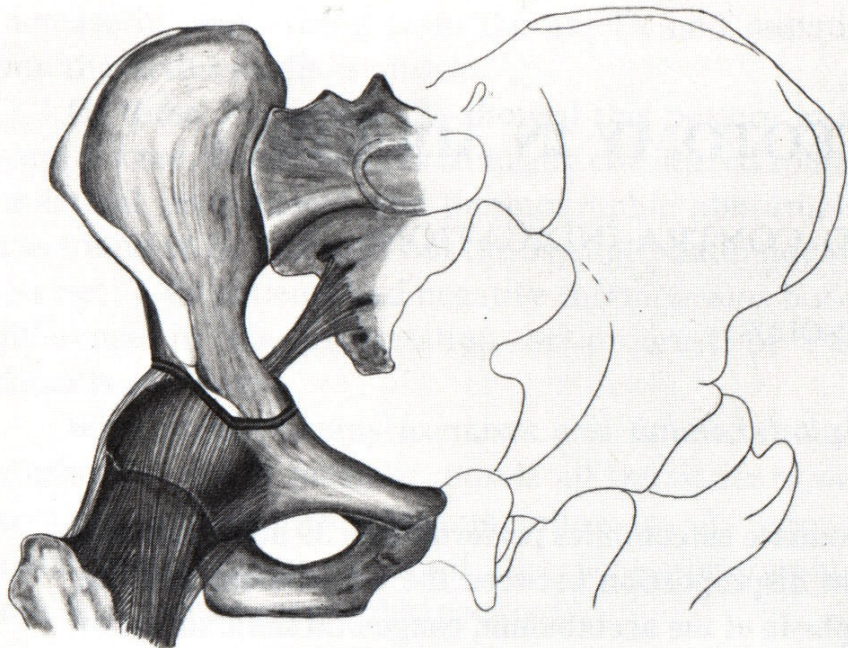

Obr. 89

Consequences of DDH in adults



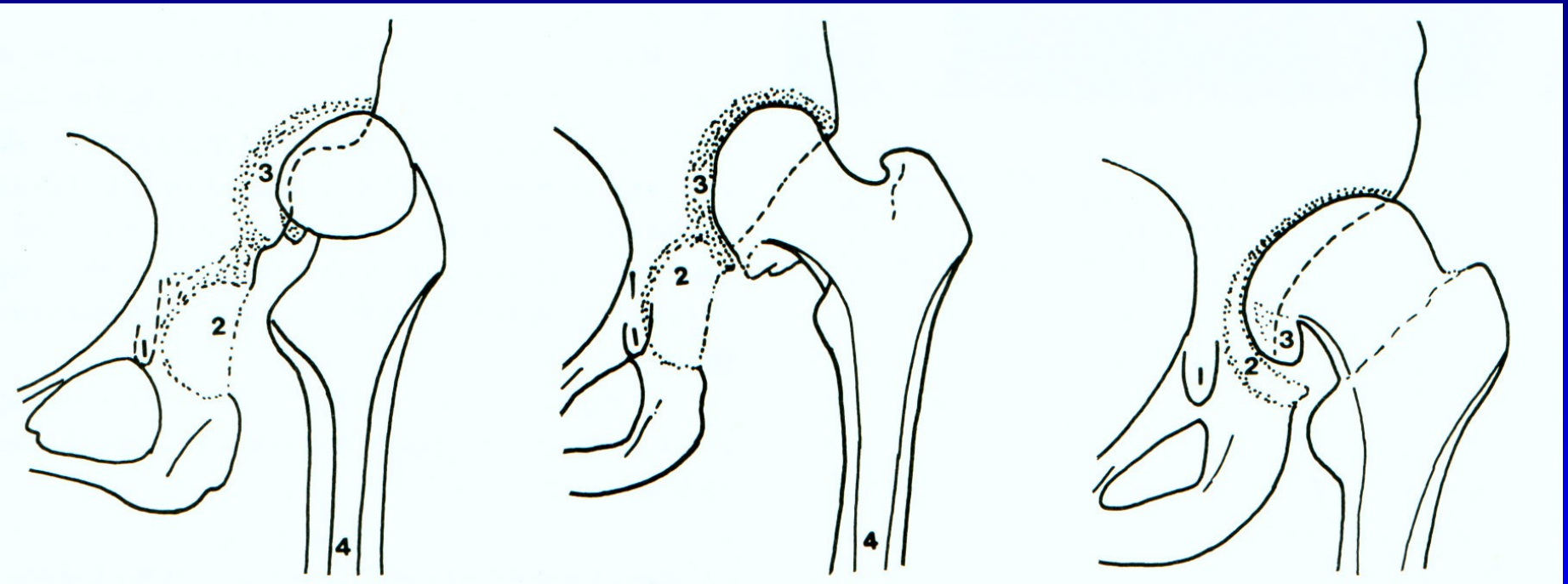

Obr. 65

Dislocation

Subluxation

Dysplasia

Consequences of DDH

Ischemic necrosis of femoral head

Residual deformity

Damage of the labrum



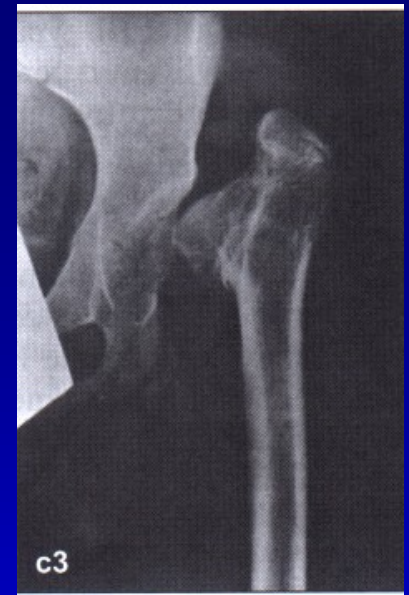

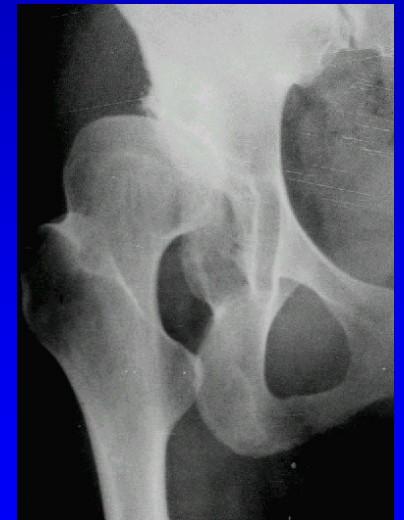

Consequences of DDH

Shortening of the extremity

Pain

Limited movements

Limping

Weak muscles around the hip

Dysplastic O.A.

Dyscomfort

Walking aids



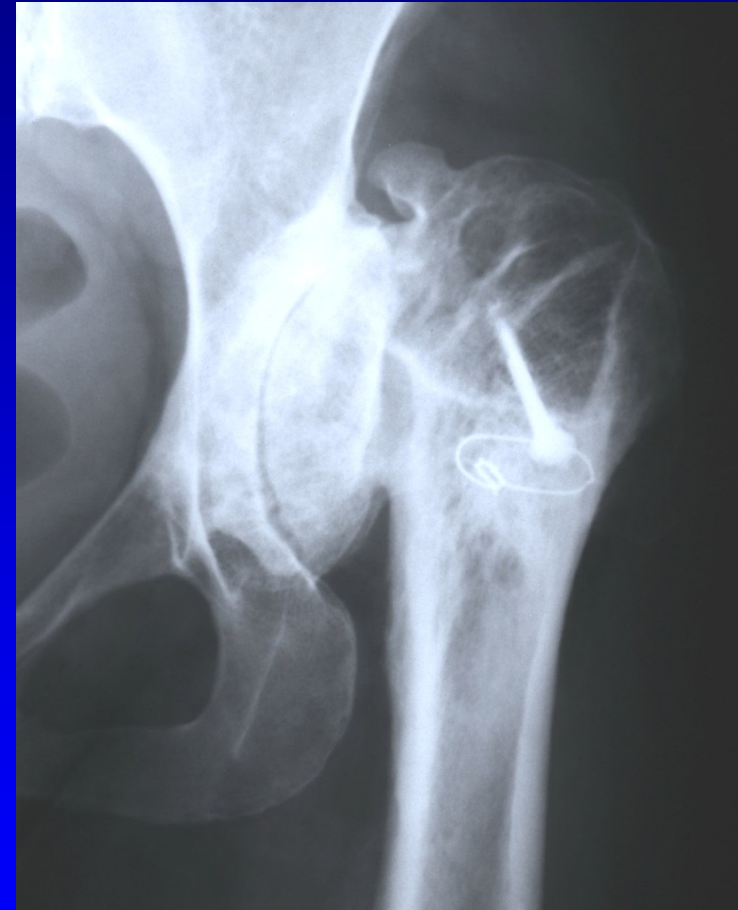

Consequences of DDH

