Rheumatoid diseases

Exercise therapy

Systemic autoimmune diseases

Rheumatoid arthritis

- Juvenile arthritis
- Systemic lupus erythematodes
- Sclerodermia
- Sjogren syndrom
- Polymyalgia rheumatica

Spondylartritis

- Ancylosing spondylitis
- Psoriatic arthritis

Crystal arthritis

- Gout
- Chondrocalcinosis (calciumpyrophosphates)

Artritis in connection with infection

- Lyme's boreliosis
- Septic arthritis

Rheumatoid arthritis

Chronic autoimmune disease

- Chronic polyarthritis
- Bone errosions
- Destruction of joints
- Disability- low physical activity
- Extraarticular symptoms
- Comorbidities, higher mortality
- 1% of population
- Female 4 times more affected
- Onset in 4. and 5. decade

Basic feature: hypervascularisation tissue – pannus formation in a joint leading to damage of hyaline cartilage, decalcination and bone errosions

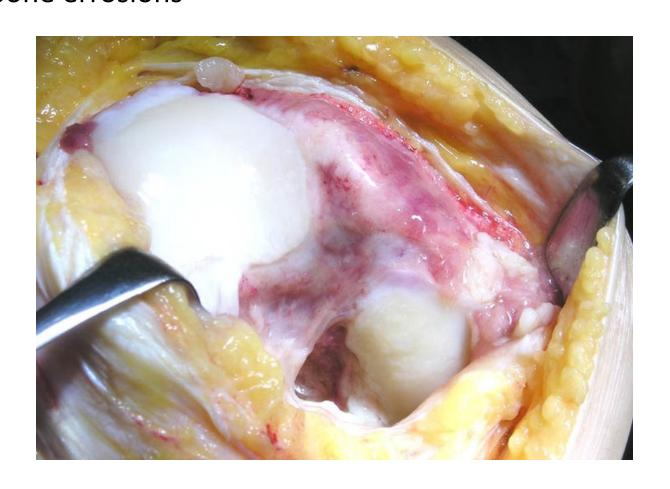

Hand

Oedema
Rheumatoid nodes
Synovitis, synovial hyperplasia
Ulnar deviations of fingers
Z deformity of the thumb
Swan neck deformity
Button hole deformity
Volar subluxation of the wrist joint

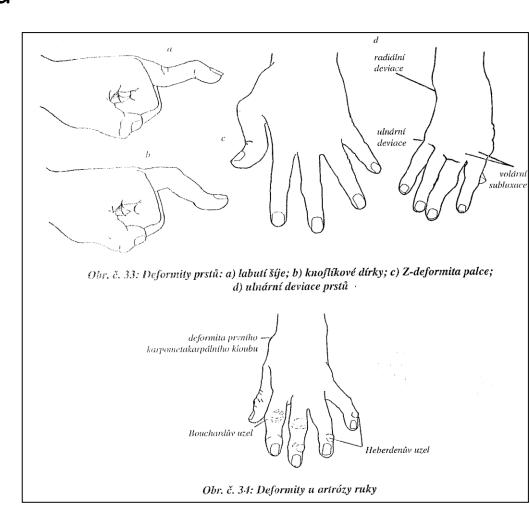

Deformities in the hand

Swan neck deformity
Z deformity of the thumb
Ulnar deviation of fingers
Synovitis of MCPh, DIP joints
Digiti telescopici
Button hole deformity

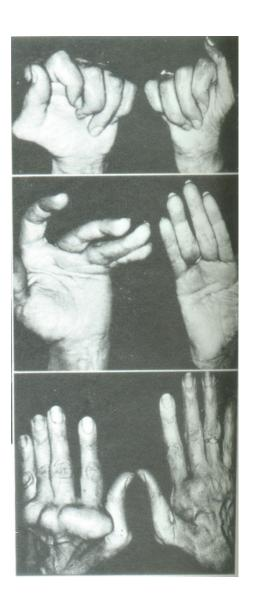

Hand in RA

Radial deviation of the wrist joint

Volar subluxation of the wrist

Dorsal prominence of the head of ulna

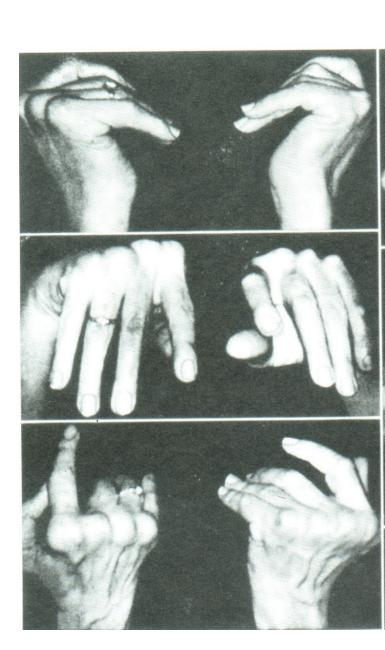

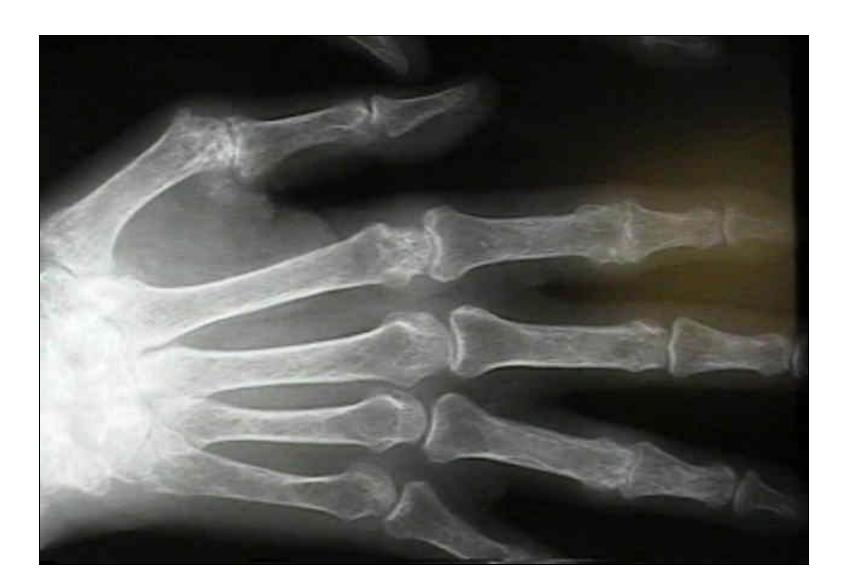

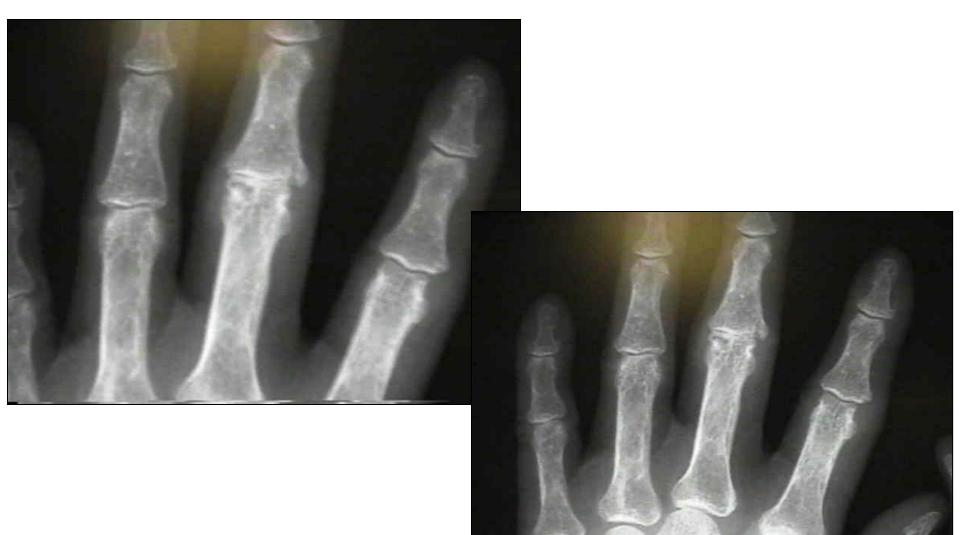

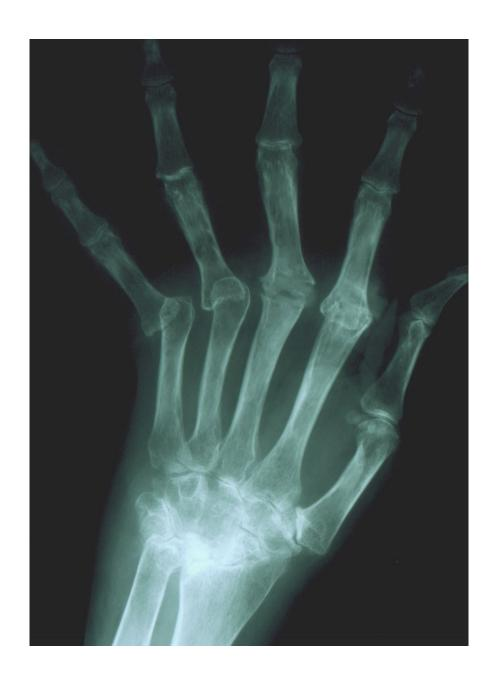

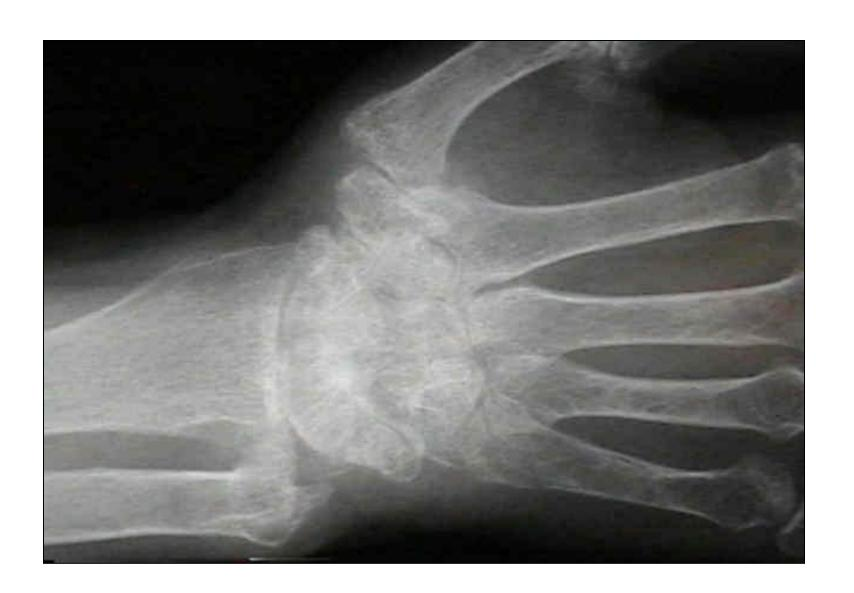

Carpal tunnel syndrom

Compresion neuropaty of median nerve
Pain
Hypotrophy of thenar muscles
Limited muscle power
Limited pinch and grasp
Parestesia, tingling and itching

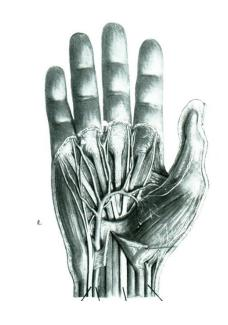

Tenderness
Tinnel sign
Phalen test

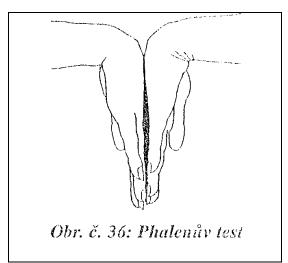

Guyon canal syndrom

Compression of ulnar nerve near os pisiforme

Symptoms:

- Parestesia in ulnar side
- Hypotrophy of hypothenar muscles
- Tenderness in region of os pisiforme

Therapy: local corticoid, NSA surgery

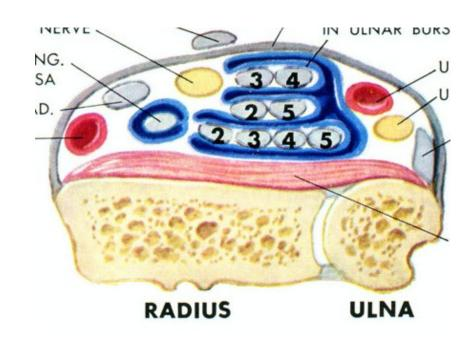

Therapy of rheumatoid arthritis

Complex

- pharmacological: NSAID, glukocorticoids, DMARDs
- Physical therapy: to maintain ROM
- social program job, pension
- surgery: to maintain biological joint replacement

Management

The aim: to achieve long lasting remision or at least low level of activity of the disease

NSAID-Cox 1 a Cox 2

DMARD- disease modifying antirheumatic drugs

- syntetic: metotrexat, leflunomid, sulfasalazin, hydroxychlorochin
- biological: infliximab, etanercept, adalimumab, golimumab abatacept, tocilizumab

Glukocorticoids: hydrocortizon, prednison, dexametason, betametazon, methylprednisolon, triamcinolon

Surgery

- Synovectomy
- Suture of tendons
- Artrodesis- fusion
- Atlantoaxial fusion
- Osteotomy
- Joint replacement

Synovectomy of MP joints and capsular plasty

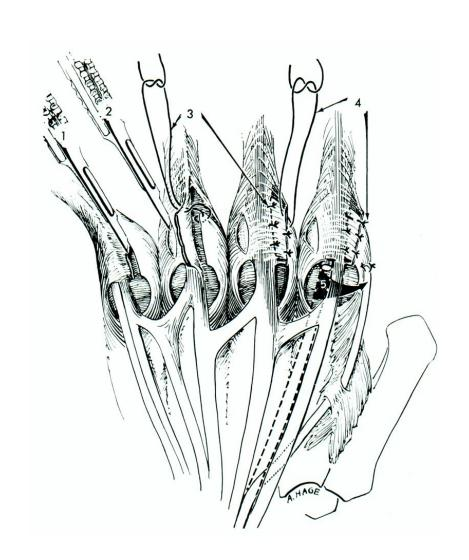

Silastik - replacement





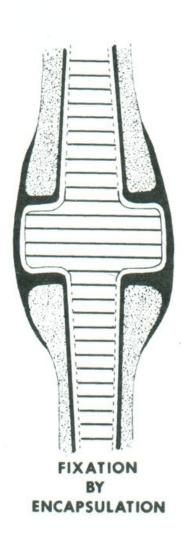

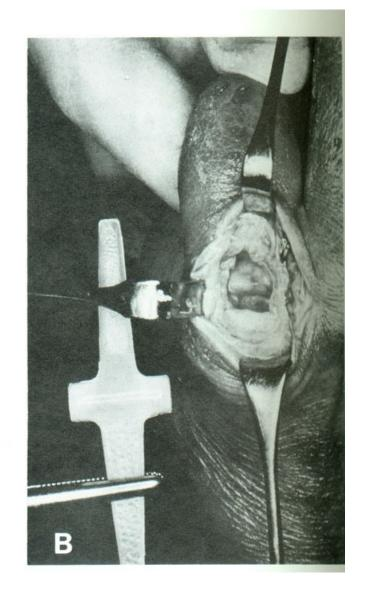

Silastik - replacement

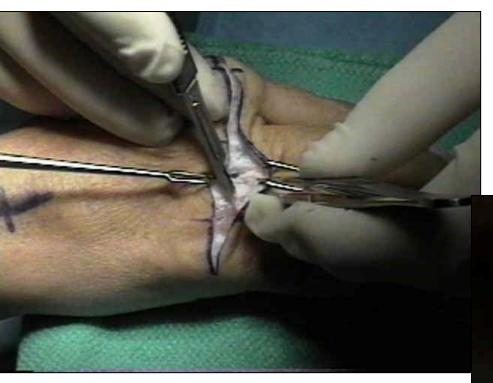

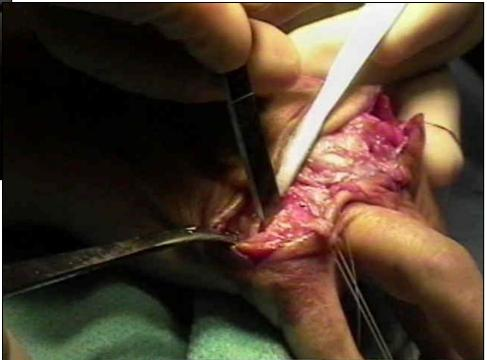

Silastik – replacement

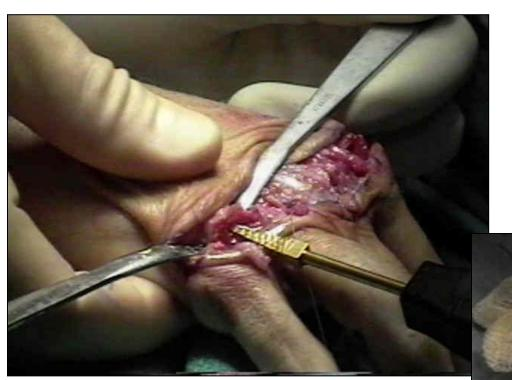



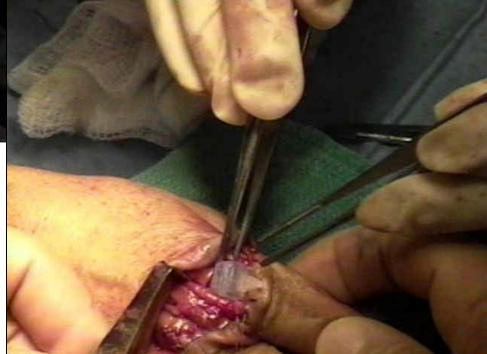

Silastic joints

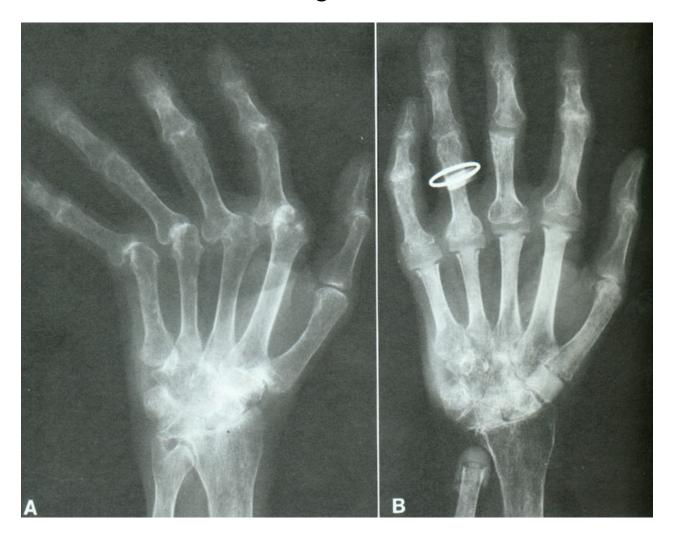

Preop postop.

Wrist fusion

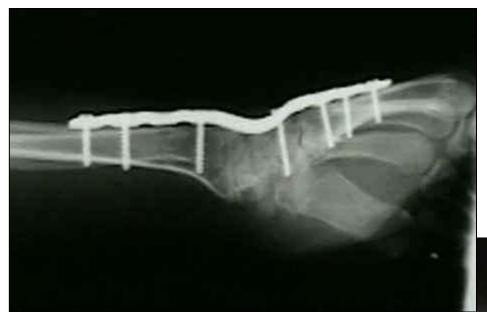

10-15 st. dorsiflexion5-10 st. ulnar deviation

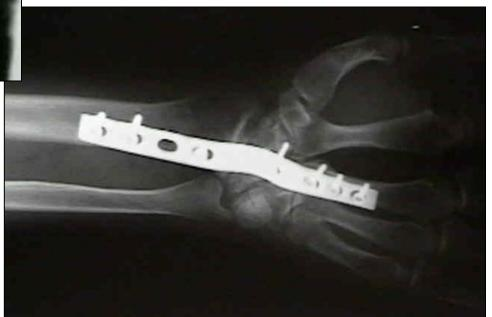

Rheumatoid arthritis

Synovialitis:
Elbow
Shoulder
IV joints C1-C2- axial instability
Hips
Knee joints
Ankle joints

Th.- synovectomy

Small joints of the foot

Tenosynovialitis of tendons

Psoriatic arthritis

```
In 20% of psoriatic patients

Seronegative arthritis associated with psoriasis

Peripheral joints (artritis DIP, telescoping fingers, oligoarthritis hips, knee, shoulder)

Axial skeleton-spondylarthritis (sacroileitis, spondylitis, severe destructions)

Entesitis (Achillis tendon, plantar aponeurosis, pelvis)

Dactylitis (Wurstfinger)
```

Management of psoriatic arthritis

NSAID

Glukocorticoids

DMARDs – syntetic (metotrexat, sulfasalazin, leflunomid, cyklosporin)
biologic- infliximab, etanercept, adalimumab aj.

Surgery- replacement, synovectomy, fusion

Ankylosing spondylitis Bechtěrev disease

Chronic affection involving SI joints, vertebral column, less peripheral joints

Sacroileitis, entesitis

Back pain

Other locations: uveitis, skin, lung, eye

HLA B27 antigen positive increases the risk of disease 50 times more

0,5 % of population

Female: male 3:1

Symptoms: back pain, gluteal region, entesitis of ligaments and tendons

rhisomelic form (hips, shoulders)

peripheral arthritis- knee, dactylitis

Ancylosing spondylitis

Onset in SI joints
Progress into lumbar, thoracic, cervical spine
Onset- 20-40 years
Back pain, heel pain, effusion in knee joints.
Progressive limitation of movements in the spine
Increased thoracic kyphosis, diaphragma breathing
Ancylosis of intervertebral joints
Ancylosis of costovertebral joints
Ossification of disc, ligaments

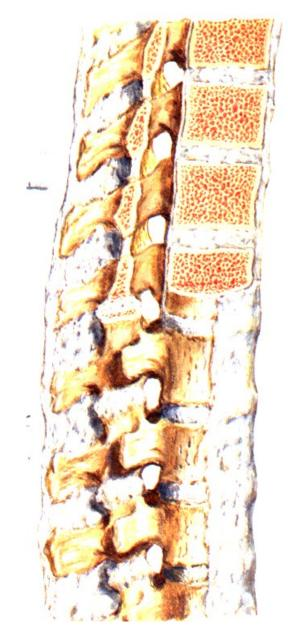

Obr. 21

Clinical examination

Restricted movements in the spine
Schober, Thomayer, bending
Exspirium- inspirium rib cage circumference
less than 4 cm
Limited rotation in cervical spine
Hyperkyphosis
Fleche- distance Th spine- wall
Entesitis
Daktylitis

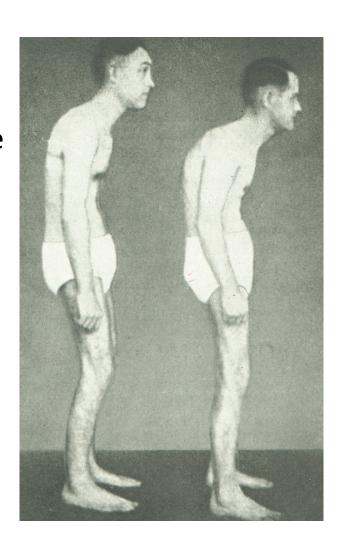

Sacroilitis
Rectangular shape of vetebras
Syndesmophytes
Fusion of apophyseal joints
Bamboo rod

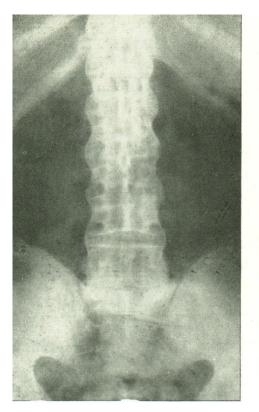

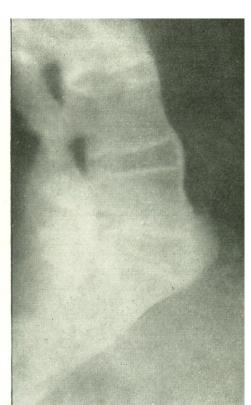

Bamboo rod

Rhisomelic form

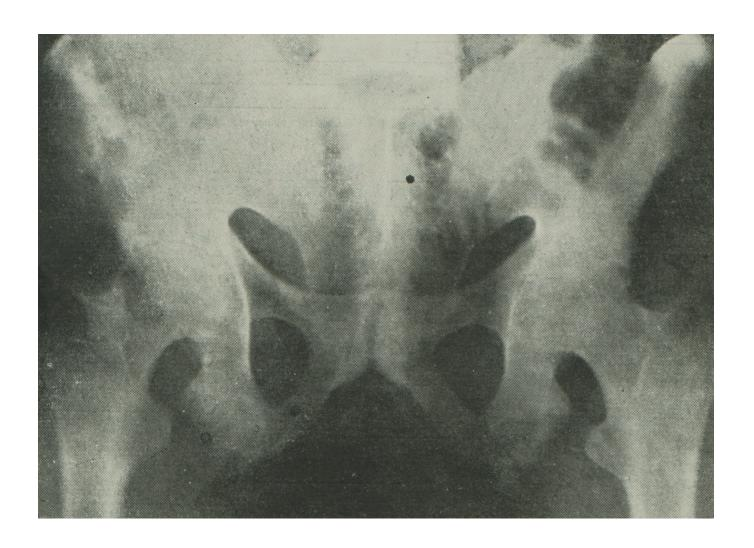

Obr. 2

Management

NSAID
Glucocorticoids
DMARDs syntetic
biologic

Physical therapy

Surgery: replacement surgery in spine