



# **Chest trauma**



Petráš M.,. Klinika úrazové chirurgie LF MU a TC FN Brno

## Introduction

- vital structures chest trauma is often sudden and dramatic
  - heart, great vessels, esophagus, tracheobronchial tree and lungs
- abdominal injuries are common with chest trauma
- the most common type of injuries is blunt
- serious pathological consequences hypoxia, hypovolemia, myocardial failure

# Physiology

#### ventilation

the mechanical process of moving air into and out of the lungs

#### respiration

the exchange of oxygen and carbon dioxide between the outside atmosphere and the cell of the body



# skin

#### bones

• 12 pair of ribs

- ribs 1-7: join at sternum with cartilage end-points
- ribs 8-10: join at sternum with combined cartilage at 7<sup>th</sup> rib
- ribs 11-12: no anterior attachment

• sternum

• thoracic spine

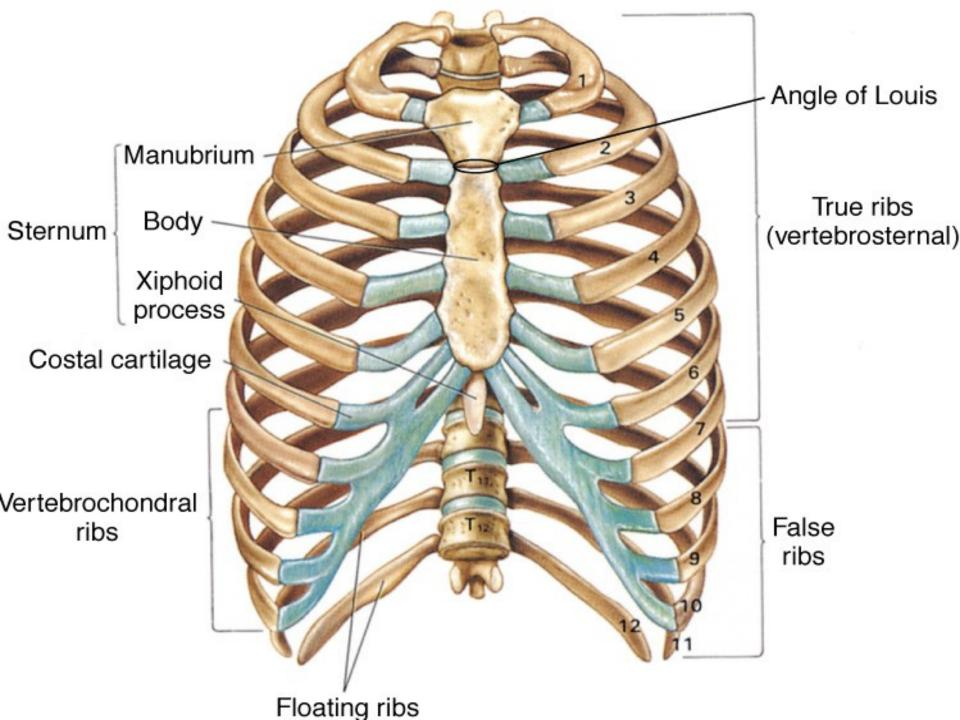

#### topographical thoracic reference lines

- midclavicular line
- anterior axillary line
- mid-axillary line
- posterior axillary line
- intercostal space
  - artery, vein and nerve on inferior margin of each rib

#### muscles of respiration

- diaphragm
- intercostal muscles
  - contract to elevate the ribs and increase thoracic diameter
  - increase depth of respiration
- sternocleidomastoid
  - raise upper rib and sternum

#### • trachea

• hollow & cartilage supported structure

#### • bronchi

- right & left extend for 3 centimeters
- enters lungs at pulmonary hilum
  - also where pulmonary arteries & veins enter
- further subdivide and terminate as alveoli
  - basic unit of structure & function in the lungs
  - single cell membrane
  - external versus internal respiration

#### • lungs

- right = 3 lobes
- left = 2 lobes

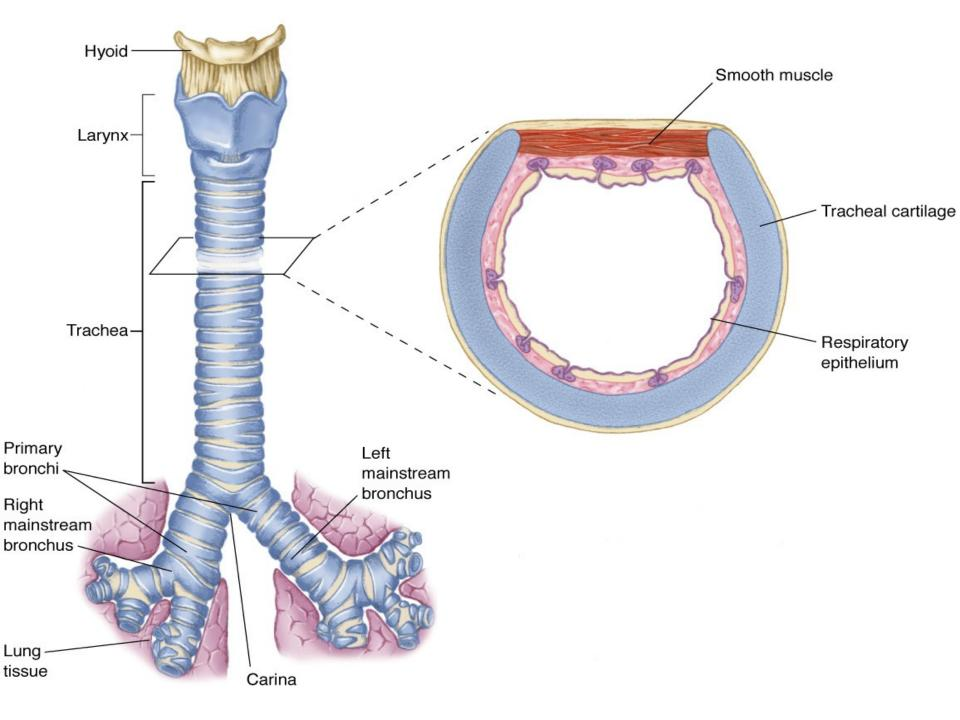



#### • Pleura

- Visceral Pleura
  - Cover lungs
- Parietal Pleura
  - Lines inside of thoracic cavity
- Pleural Space
  - POTENTIAL SPACE
    - Air in Space = PNEUMOTHORAX
    - Blood in Space = HEMOTHORAX
  - Serous (pleural) fluid within
    - Lubricates & permits ease of expansion

#### mediastinum

- central space within thoracic cavity
- boundaries
  - lateral: lungs
  - inferior: diaphragm
  - superior: thoracic outlet
- structures
  - heart
  - great vessels
  - esophagus
  - trachea
  - nerves
    - vagus
    - phrenic
  - thoracic duct

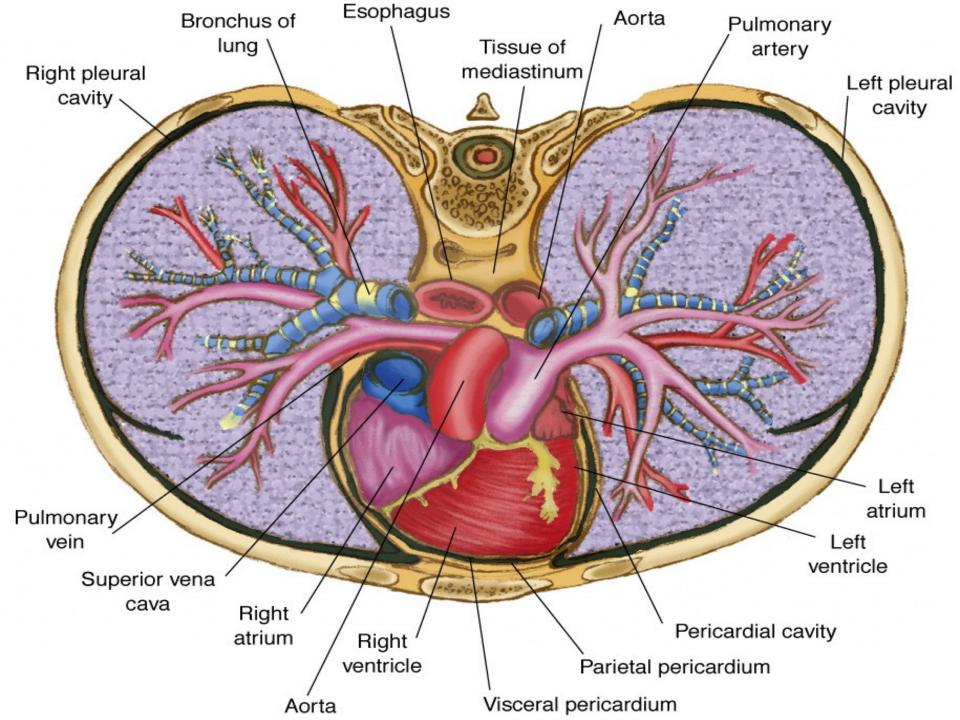

## Classifications

- skeletal injury
- pulmonary injury
- heart and great vessel injury
- odiaphragmatic injury

#### **Classification mechanism of injury**

blunt thoracic injuries
 forces distributed over a large area deceleration compression

#### age factors

- pediatric thorax: more cartilage = absorbs forces
- geriatric thorax: calcification & osteoporosis = more fractures
- penetrating thoracic injuries

# Pathophysiology

impairments in cardiac output blood loss increased intrapleural pressures blood in the pericardial sac vascular disruption impairments in gas exchange atelectasis contused lung tissue disruption of the respiratory tract

## **Assessment findings**

pulse deficit tachycardia bradycardia blood pressure narrowed pulse pressure hypertension hypotension pulsus paradoxus

## **Assessment findings**

#### respiratory rate and effort

tachypnea
bradypnea
labored
retractions
other evidence of respiratory distress

## **Assessment findings**

#### Skin diaphoresis pallor cyanosis open wounds ecchymosis other evidence of trauma

## Assessment - neck

position of trachea
subcutaneous emphysema
jugular venous distention
penetrating wounds

## Assessment - chest

contusions tenderness asymmetry lung sounds absent or decreased unilateral bilateral location bowel sounds in hemothorax

## **Rib fractures**

#### incidence

• is the most common thoracic injury

• most often elderly patients

older ribs are more brittle and rigid

- ribs 3 to 8 are fractured most often they are thin and poorly protected
- lower ribs fracture are associated with spleen and liver injury

Great force is required for sternal fractures.

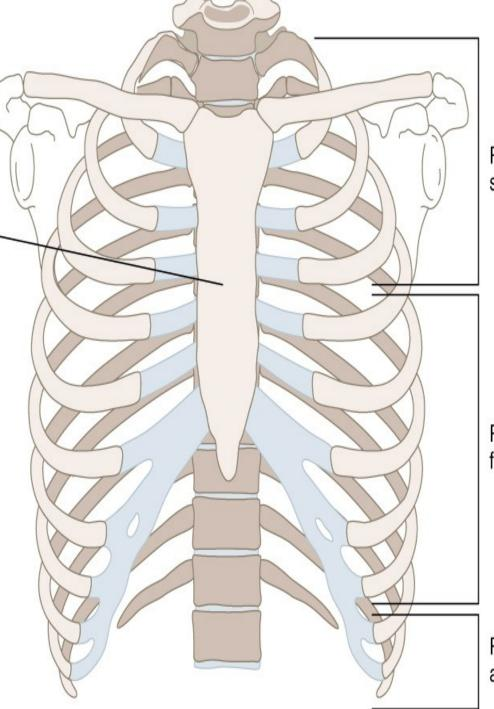

Ribs 1–3 are well protected by shoulder bones and muscles.

Ribs 4–9 are most frequently fractured.

Ribs 10–12 are relatively mobile and fracture less frequently.

### **Rib fractures**

signs and symptoms
chest pain
chest tendernes
crepitus

## **Rib fractures**

# management analgesics – for pain and improve chest excursion

•oxygen

encourage coughing and deep breathingposition of comfort

## Flail chest

3 or more ribs broken in 2 or more places
segment of the chest that becomes free to move with the pressure changes of respiration

## Flail chest

signs and symptoms
chest pain
chest tendernes
crepitus
respiratory distress

- tachypnea
- paradoxical chest wall movement

## Flail chest

management
analgesics
oxygen
position of comfort
stabilize the flail segments
endotracheal intubation, positive pressure
ventilation

## **Sternal fracture**

 high association with myocardial or lung injury myocardial contusion myocardial rupture cardiac tamponade pumonary contusion

association with thoracic vertebrae fractures

## **Sternal fracture**

#### management

analgesics

#### high –concentration oxygen

- restrict fluids if pulmonary contusion suspected
- transport to cardiology if myocardial injury suspected

# Pulmonary injury Closed pneumothorax

occurs when lung tissue is disrupted and air leaks into the pleural space incidence 10% to 30% in blunt chest trauma morbidity/ mortality extent of atelectasis associated injuries

# Pulmonary injury Closed pneumothorax

signs and symptoms

- absent or decreased breath sounds on the affected side
- hyperresonance to percussion
- tachypnea
- dyspnea
- chest pain referred to the shoulder or arm on the affected side
- respiratory distress

# Pulmonary injury Closed pneumothorax

#### Management

- analgesics
- position of comfort
- high –concentration oxygen
- positive-pressure ventilation if necessary
- if respiration is rate <12 or >28 per minute, ventilatory assistance with a bag-valve mask may be indicated

Pulmonary injury Closed pneumothorax management

tube thoracostomy – pleural decompression
 4<sup>nd</sup> intercostal space in mid-axillary line
 TOP OF RIB

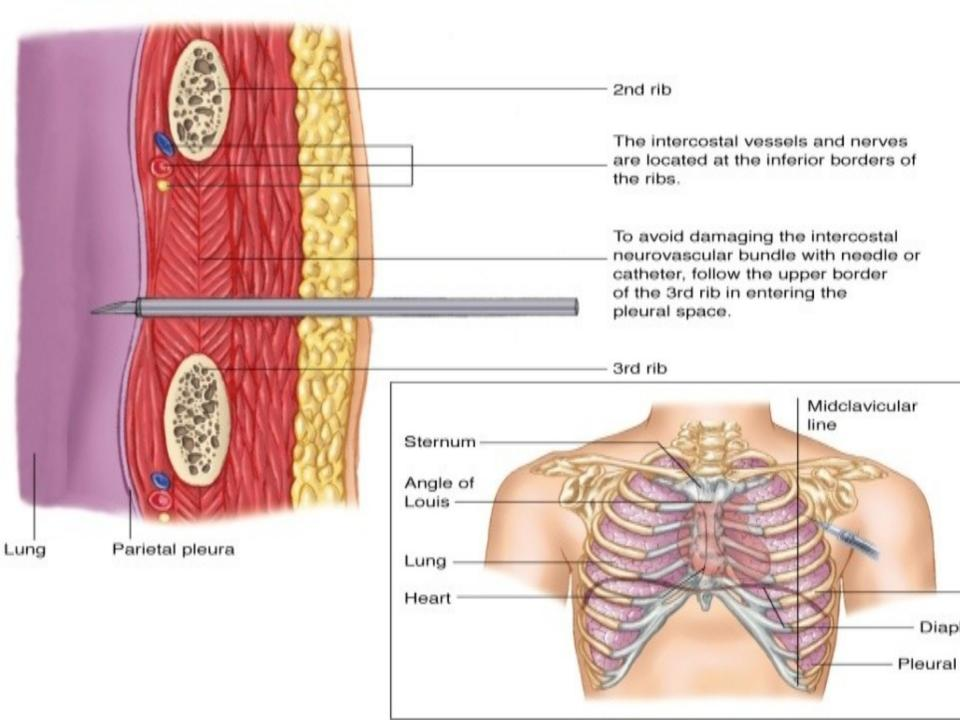

Pulmonary injury Open pneumothorax

incidence

gunshot wounds

knife wounds

falls

motor vehicle collisions

• If the chest wound opening is greater than two-thirds the diameter of the trachea, air follows the path or least resistance through the chest wall with each inspiration Pulmonary injury Open pneumothorax

signs and symptoms

- decreased breath sounds on the injured side
- a defect in the chest wall
- a sucking sound on inhalation
- subcutaneous emphysema
- tachypnea
- tachykardia
- respiratory distress

# Pulmonary injury Open pneumothorax

- analgesics
- high flow oxygen
- positive-pressure ventilation if necessary
- ventilatory assistance with a bag-valve mask
- circulation treat for shock with crystalloid infusion
- cover site with sterile occlusive dressing taped on three sides
- tube thoracostomy, videothoracoscopy, thoracotomy
  - in- hospital management

On inspiration, dressing seals wound, preventing air entry

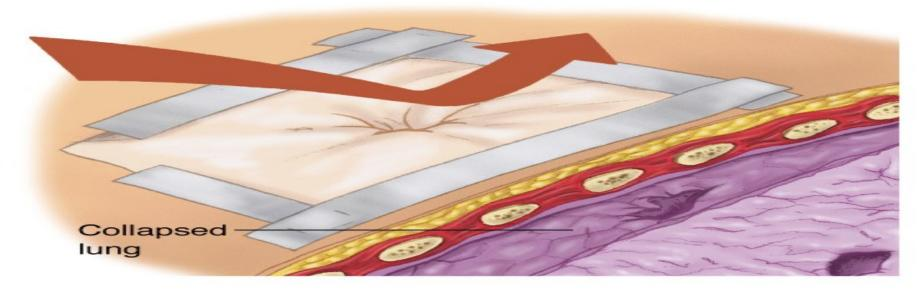

#### Expiration allows trapped air to escape through untaped section of dressing

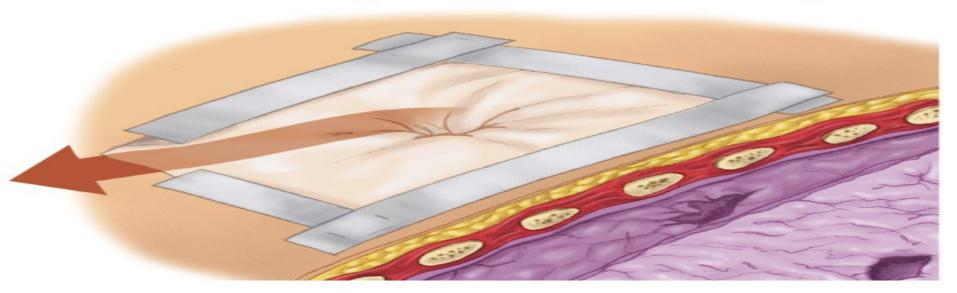

- occurs when air enters the pleural space from a lung injury or through the chest wall without a means of exit
- results in death if it is not immediately recognized and treated
- when air is allowed to leak into the pleural space during inspiration and becomes trapped during exhalation, an increase in the pleural pressure results

- increased pleural pressure produces mediastinal shift
- mediastinal shift results in:
  - compression of the uninjured lung
  - kinking of the superior and inferior vena cava, decreasing venous return to the heart

progression of simple or open pneumothorax

#### signs and symptoms

- absent breath sounds on the injured side
- hyperresonance to percussion
- subcutaneous emphysema
- tachypnea and increasing dyspnea
- tachykardia
- cynosis
- hypotension
- jugular venous distention
- extreme anxiety
- respiratory distress

- management
- emergency care is directed at reducing the pressure in the pleural space
- occlude open wound
   needle thoracostomy
   tube thoracostomy in-hospital management
   4<sup>nd</sup> intercostal space in mid-axillary line
   TOP OF RIB

### Pulmonary injury Tension pneumothorax management

pleural decompression should only be employed if the patient demonstrates significant dyspnea and distinct signs and symptoms of tension pnemothorax

accumulation of blood in the pleural space caused by bleeding from
-penetring or blunt lung injury
-chest wall vessels
-intercostal vessels
-myocardium

#### incidence

- -associated with pnemothorax it is called a
  - hemopnemothorax
- -blunt or penetring trauma
- -rib fractures are frequent cause
- hypovolemia results as blood accumulates in the pleural space

### signs and symptoms

- diminished or decreased breath sounds on the injured side
- hypotension
- tachypnea
- dyspnea
- narrowed pulse pressure
- pale, cool, moist skin
- respiratory distress

- analgesics
- high flow oxygen
- positive-pressure ventilation if necessary
- ventilatory assistance with a bag-valve mask
- circulation volume-expanding fluids to correct hypovolemia
- tube thoracostomy
- videothoracoscopy or thoracotomy if it is blood loss by tube thoracostomy more than 2000ml or next 3 hours is blood loss more than 500ml/hours

## Pulmonary injury Contusion

- 30-75% of patients with significant blunt chest trauma
- frequently associated with rib fracture
- younger patients also without rib fracture
- signs and symptoms
  - cough
  - tachypnea
  - tachycardia
  - dyspnea
  - cyanosis
  - respiratory distress

## Pulmonary injury Contusion

- analgesics
- high flow oxygen
- positive-pressure ventilation if necessary
- ventilatory assistance with a bag-valve mask
- respiratory rehabilitation
- antibiotics
- bronchoscopy

### Cardiovascular injuries Myocardial contusion

- injury may reduce strength of cardiac contractions
  - reduced cardiac output
- progressive problems
  - myocardial necrosis
  - dysrhythmias
  - cardiogenic shock

### S/S

- tachycardia and/or irregular rhythm
- retrosternal pain
- associated injuries
  - rib/sternal fractures

Cardiovascular injuries Myocardial contusion

- monitor ECG
  - Alert for dysrhythmias

- restriction to cardiac filling caused by blood or other fluid within the pericardium
- occurs in <2% of all serious chest trauma</li>
  - however, very high mortality
- results from tear in the coronary artery or penetration of myocardium
  - blood seeps into pericardium and is unable to escape
  - 200-300 ml of blood can restrict effectiveness of cardiac contractions

- increased intrapericardial pressure
  - does not allow the heart to expand and refill with blood
  - results in a decrease in stroke volume and cardiac output
- myocardial perfusion decreases due to pressure effects
   on the walls of the heart and decreased diastolic
   pressures
- ischemic dysfunction may result in infarction
  removal of as little as 20ml of blood may drastically improve cardiac output

### signs and symptoms

- tachycardia
- respiratory distress
- Becks triad narrowing pulse pressure
  - neck vein distention
  - muffled heart sounds
- ECG changes

- high flow O2
- IV therapy
- pericardiocentesis needle insertion through the skin incision directed toward the left shoulder at a 45 degree angle to the abdominal wall.

### Cardiovascular injuries Aortic rupture

occurs almost exclusively with extreme blunt thoracic trauma - rapid deceleration in high-speed motor vehicle crashes

- falls from great heights

• 85-95% of these patients die at the scene as result of massive hemorrhage

signs & symptoms

- rapid and deterioration of vitals
- retrosternal pain

### Cardiovascular injuries Aortic rupture

- IV therapy
  - mild hypotension may be protective
- keep patient calm
- endovascular repair
- operativ repair is associated with increased mortality