# Development and teratology of urinary system

5.4.2021 Anna Mac Gillavry

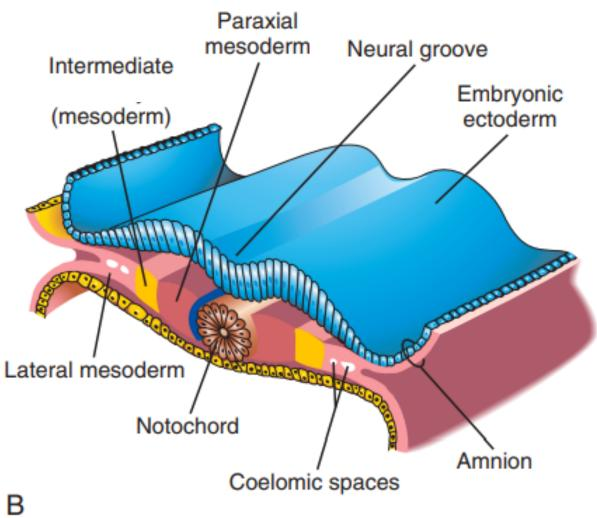

Pronephros: 4th week

Mesonephros: 4th – 10th week (6th – 12th week)

Metanephros: 5th to 9th week (12th week)

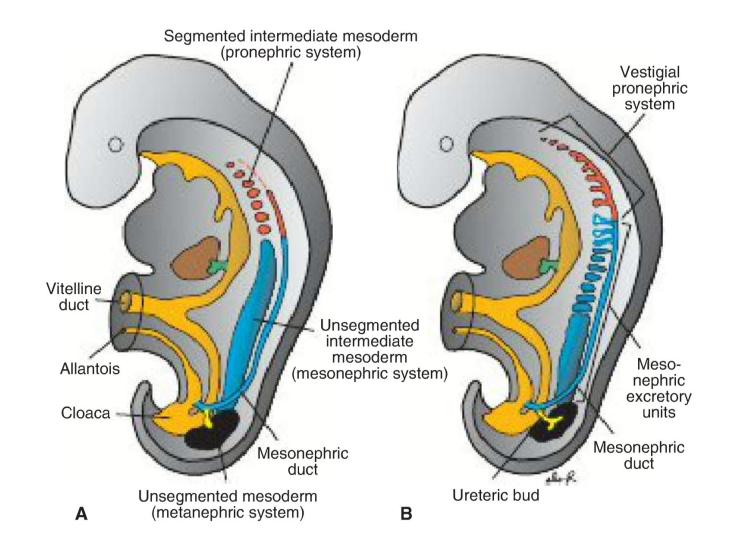

T.W. Sadler, Langman's medical embryology, 12th edition

## Mesonephros

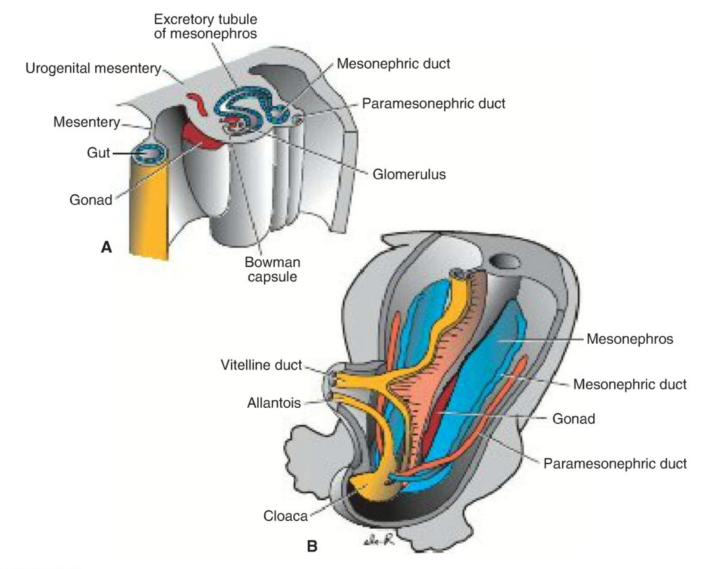

T:W:-Sadler, Langman's medical embryology, 12th edition - .....

# Metanephros

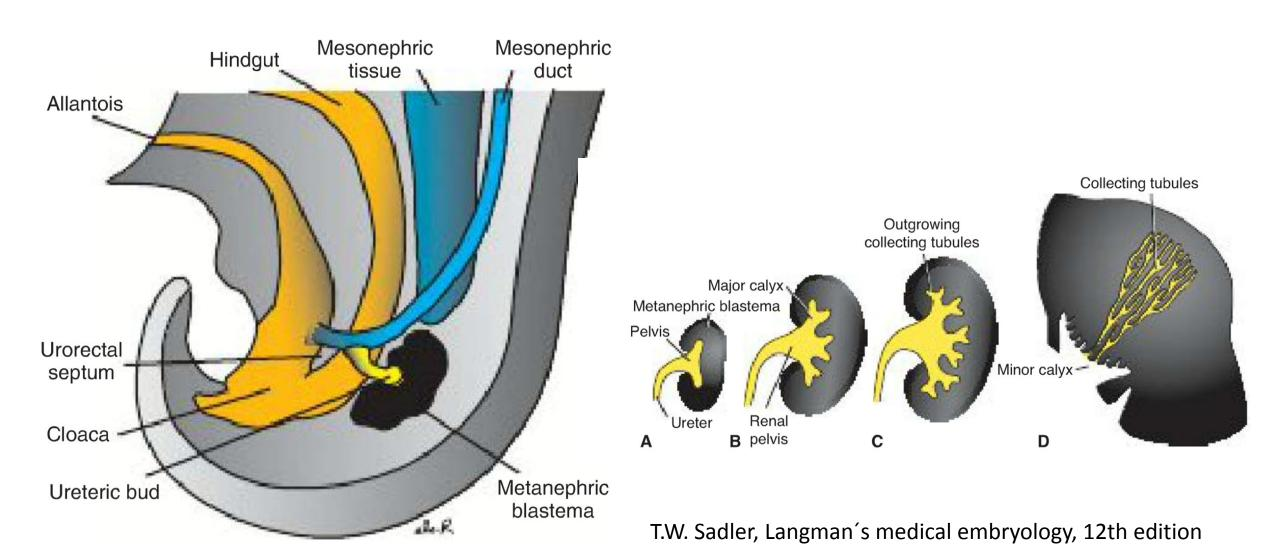

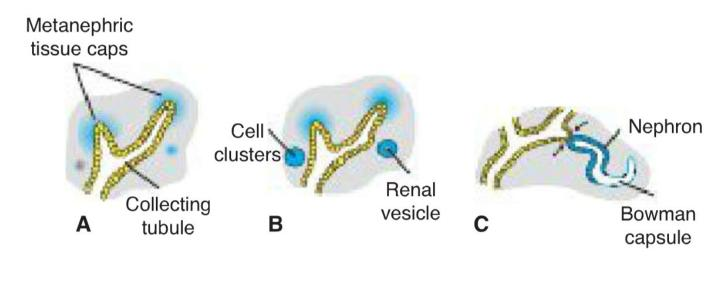

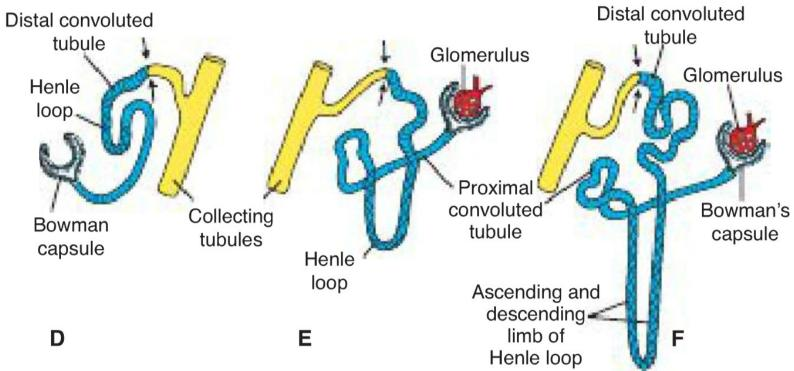

T.W. Sadler, Langman's medical embryology, 12th edition

#### Renal defects

- Renal agenesis: unilateral (1 in 1000)/bilateral (1 in 3000 10000; 3:1 males to females; Potter sequence: anuria, oligohydramnios, pulmonary hypoplasia)
- Renal displasia
- Multicystic displastic kidney
- Congenital polycystic kidney disease: autosomal recessive (1 in 5000)/ autosomal dominant (1 in 500 to 1000) – group of cilliopathties Bardet-Biedl syndrome, Mackel-Gruber syndrom
- Wilms tumor affects children by 5 years of age incl. fetal period –
  WAGR syndrom, Denis-Drash syndrome

#### Renal defects

- Duplication of the ureter splitting of the uretric bud
- Ectopic ureter development of two uretric buds
- Supernumerary kidney

#### Abnormal location:

- pelvic kidney
- horseshoe kidney (1/600)
- unilatelar fused kidney
- accessory (suprenumeral) renal arteries 25 of kidneys have 2 to 4 arteries

### Bladder and urethra

#### Urogenital sinus:

- vesical part
- pelvic part
- phallic part

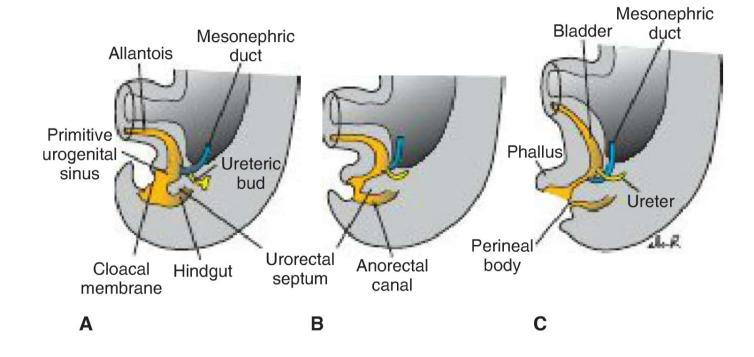

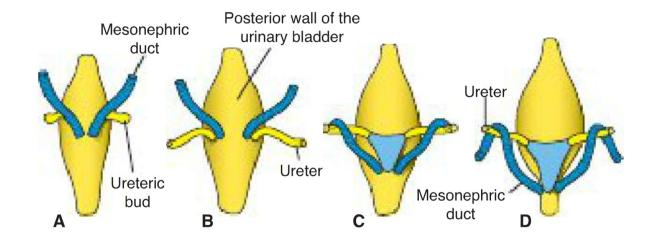

- Urachal abnormalities:
- urachal sinus
- urachal cyst
- urachal fistula

Extrophy of the bladder (1-2/10000-40000) Extrophy of the cloaca

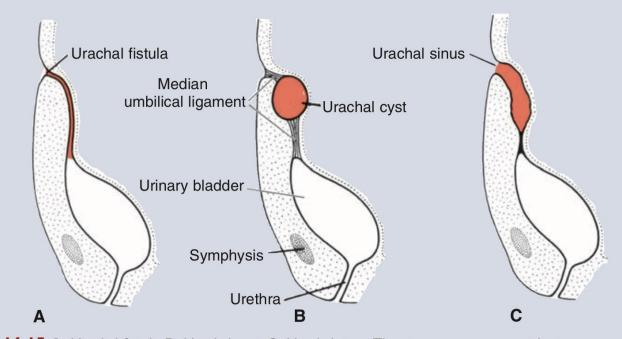

**Figure 16.15 A.** Urachal fistula. **B.** Urachal cyst. **C.** Urachal sinus. The sinus may or may not be in open communication with the urinary bladder.

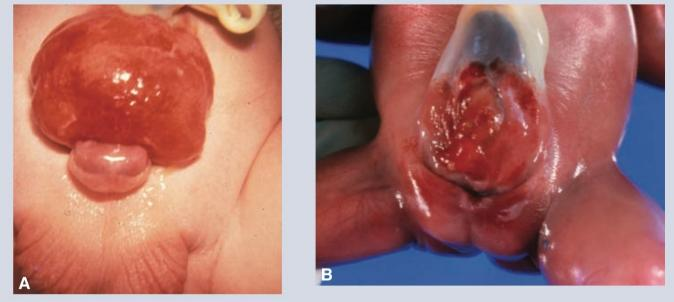

Figure 16.16 A. Exstrophy of the bladder. B. Cloacal exstrophy in a newborn.