Literature:

Hans Behrbohm, Oliver Kaschke, Tadeus Nawka, Andrew Swift: **Ear, Nose, and Throat Diseases**: Founding Authors W. Becker, H.H. Naumann, C.R. Pfaltz (Paperback) Publisher: Thieme Publishing Group; 3rd Revised edition edition (12 Aug 2009). 471 pages , Language English. ISBN-10: 313671203X, ISBN-13: 978-3136712030.

Med Servis Mgr. Jaroslava Wilhelmová, Všetičkova 29, 602 00 Brno. Tel./fax. 05/43241146 .



ENT Clinic of Masarrik university, Brno Faculty St. Ann Hospital Head: Ass.prof. Gel Břetislav, MD, Ph.D. Pekařská 53, Brno, 656 91



The hearing and balance system localized in temporal bone

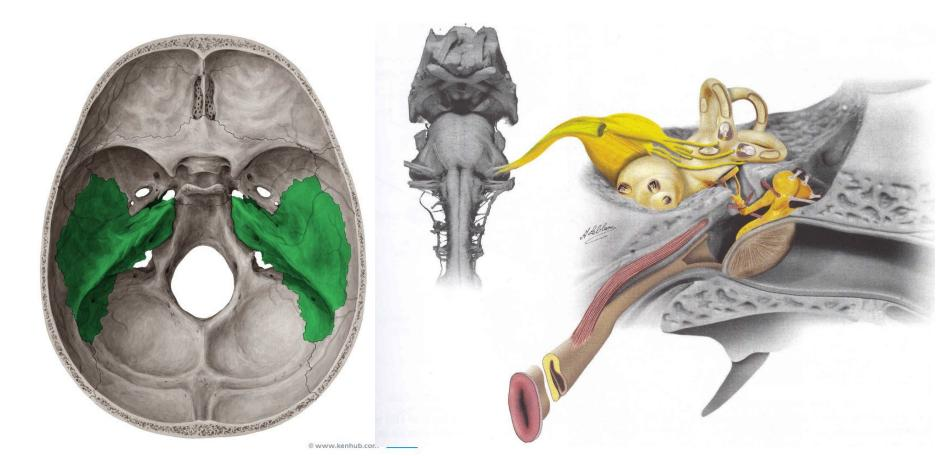



Two main subdivisions:

Peripheral Part

- external, middle and inner ear
- auditory nerve

Central Part

- central hearing pathways
- subcortical and cortical auditory centers
- central balance mechanism

Anatomic boundary - entry the VIIth nerve into brainstem.

- The external and middle ear *transport* the stimulus
- cochlea distributes the stimulus
- the sensory cells *transform* the stimulus

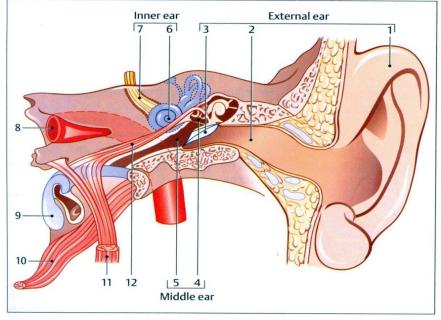



External ear

Auricle – abundantly formatted cartilage

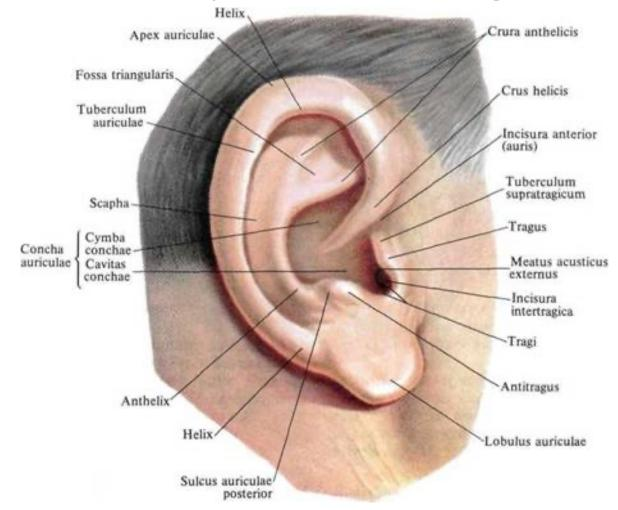



External meatus (meatus acusticus externus)

External part

- cartilage
- Lined with skin and down (tragi) and sebaceous gland cerumen

Internal part

- Temporal bone
- Lined with thinned epidermis
- curved cartilaginous mobile part –
 must be drawn upward and posteriorly –

to bring the same axis

External meatus skin has 10x higher growth potentia than middle ear linen – theory of development of acquired cholesteatoma

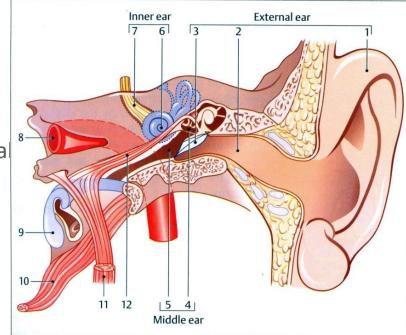





Middle Ear cavity

 summary name for the whole pneumatic system of temporal bone: tympanic cavity, cells of proc. mastoideus and Eustachian tube (tubotympanal and tympanomastoideal segment)

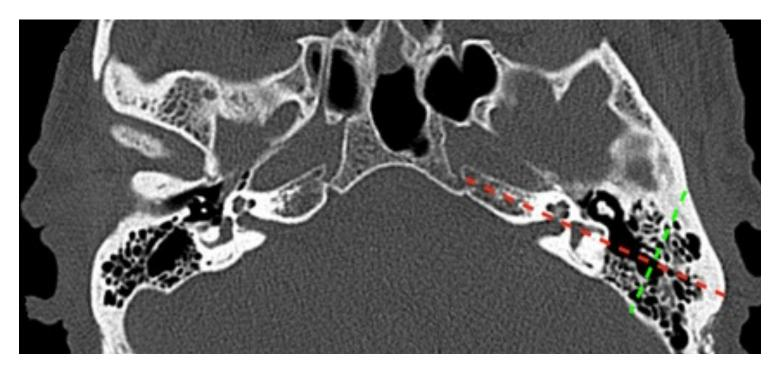



Middle Ear

Tympanic membrane (membrana tympani)

- a sound pressure receptor and transformer
- Inclination and declination angle to meatus axis surface 55 mm²
 - sulcus tympanicus
 - anulus fibrocartilagineus
 - pars tensa
 - Three layers:
 - external- epidermis (stratum cunateum)
 - middle– fibrouas layer ,str. fibrosum
 - internal- epitel, str. mucosum

pars flaccida (membrana Shrapnelli)

- Surface 5 mm² in superior part of ear drum
- Fibrous layer is missing





1,2 epitympanic recess3 mesotympanum4 hypotympanic recess

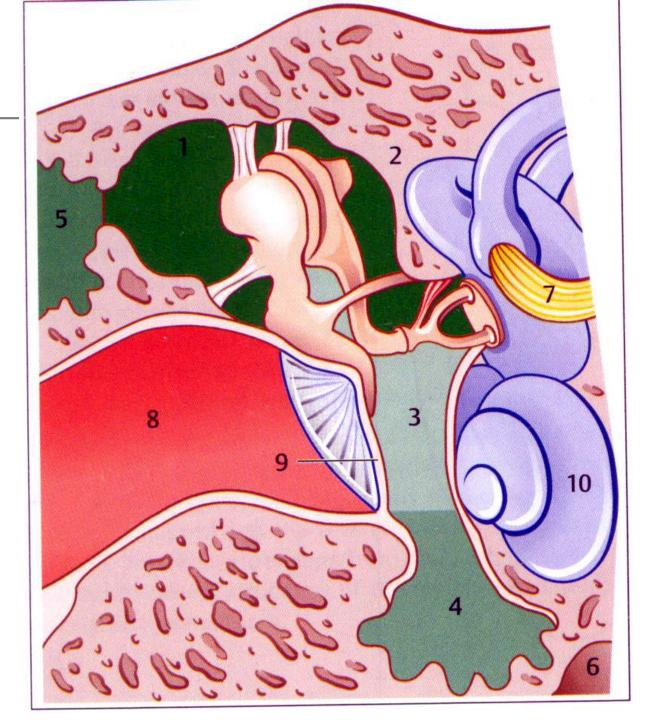



Cavum tympani - (shape of biconcave lens) 6 walls

Paries:

- membranaceus
- labyrinthicus
- tegmentalis
- jugularis
- mastoidea
- caroticus





Tympanic cavity (cavum tympani)

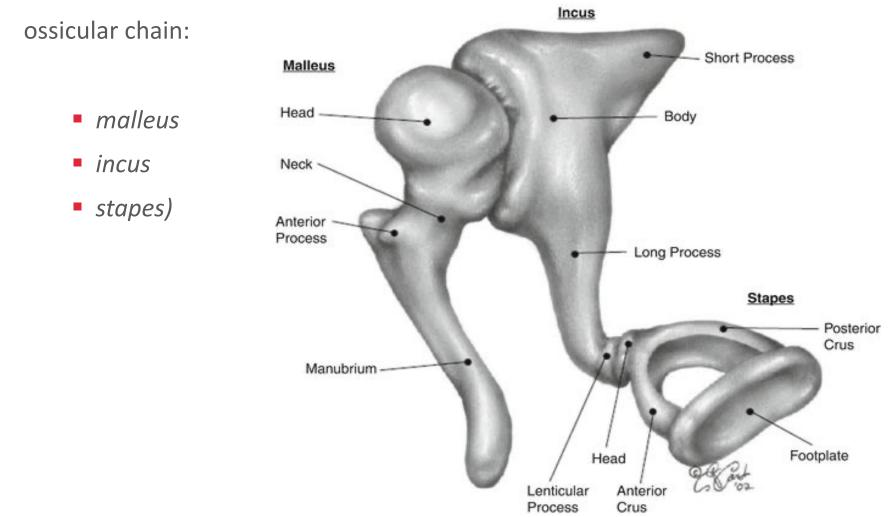



HEARING FUNCTION (TRANSFER, SYSTEM)

1. <u>Compensation of loss of acoustic energy</u> (ear-liquid):

a/tympanic membrane - oval window 14x

b/ lever-action system of ossicles 1,3x

c/ lever-action system due to uneven incurvation of ear drum, all together 30-35dB

2. <u>Mutual change of deviation and pressure acoustic vibration</u>.

Gas = great deviation, low pressure.

Liquid = low deviation, great pressure .



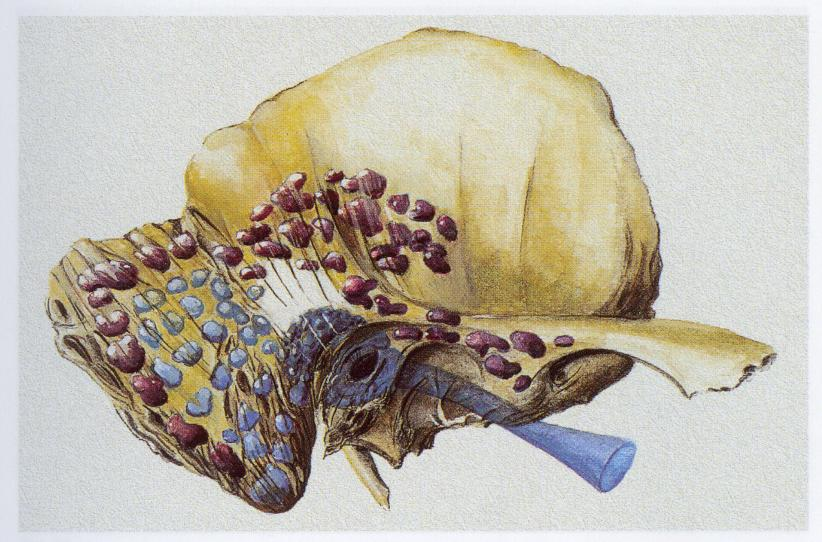

Fig. 26

Pneumatization types of the petrous bone

- compact mastoid process
- restrained pneumatization
- good pneumatization



- Ventilation function it serves to equalize the pressure between middle ear and the nasopharynx
- **Drainage function** removal of secretion from middle ear cavity
- Protective function before secretion penetration into middle ear cavity

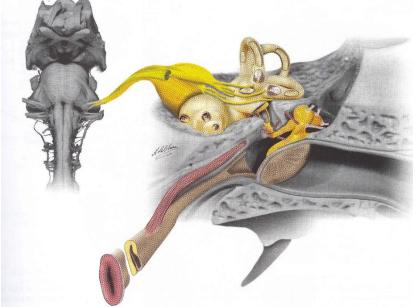



SLUCHOVÁ FUNKCE (PERCEPČNÍ ÚSTROJÍ)

Cochlear function: Change of mechanic vibration on neural excitation Basic frequency analysis



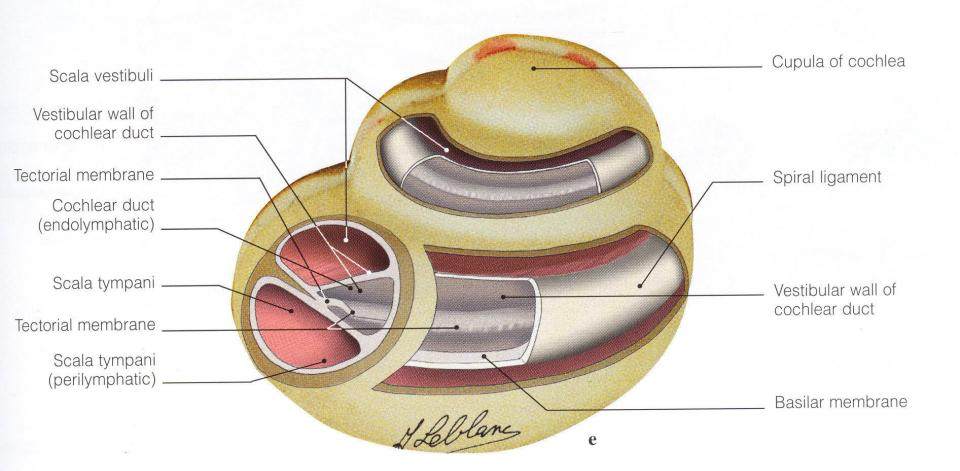



Cochlear duct cross-section

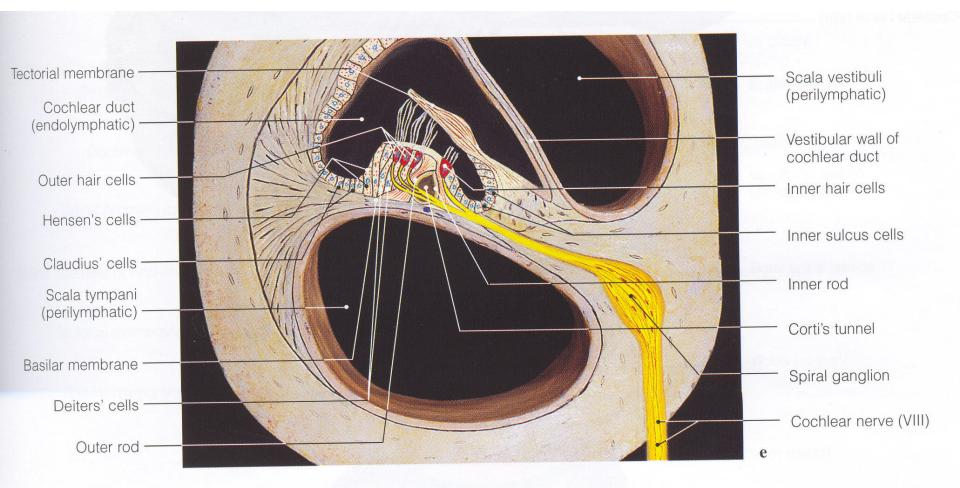



Conduction of vibration from tymp. membr. through cochlea, Organon Corti

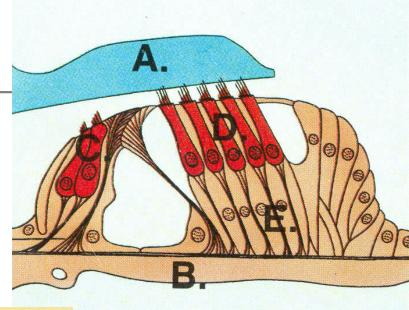

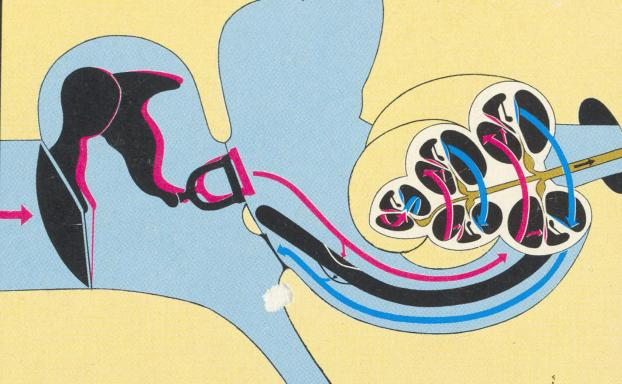

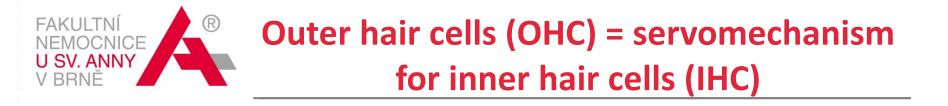

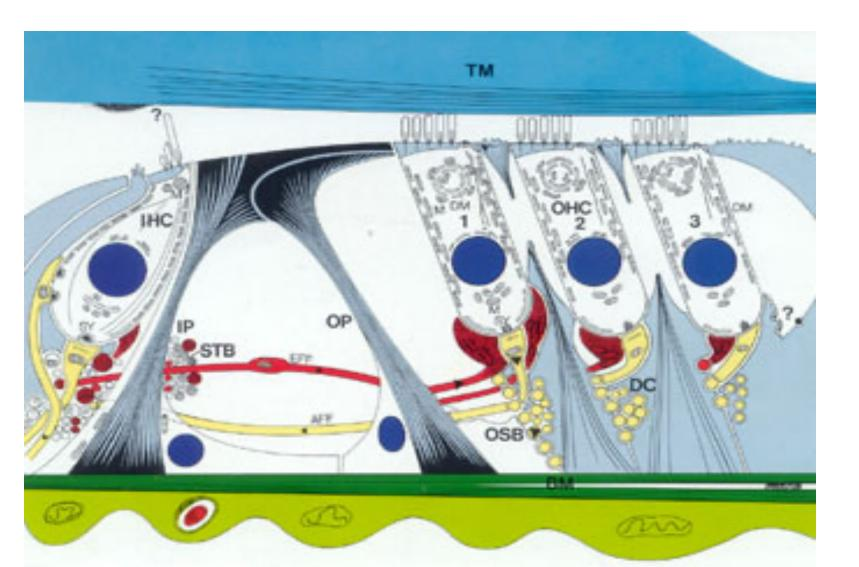



routing vibration from ear drum through cochlea, Organon Corti

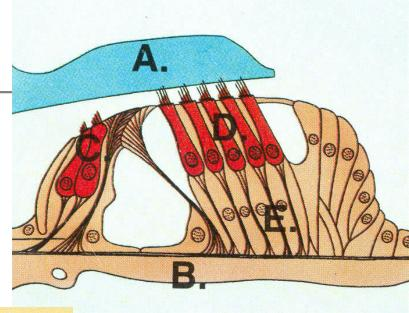

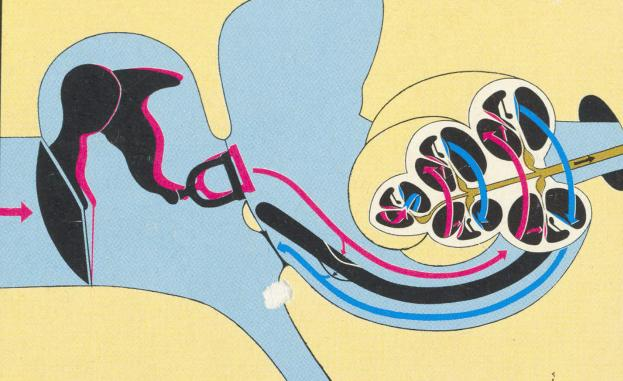





System of 3 membranes – membrana basilaris, reticularis, tectoria

Principle of tonotopy

as higher frequency, the acustic pressure balanced near to stapes.
High frequency are perceived in basal whorl, low frequencies in apical whorl.

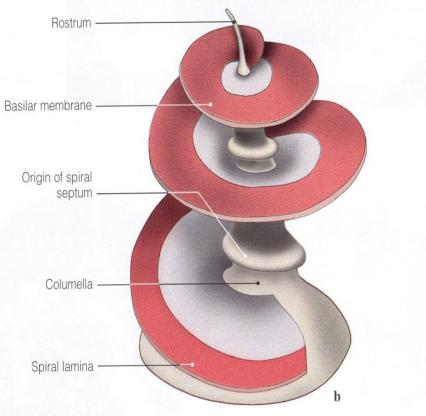



- Acoustic tension is led from ear drum through ossicles into oval window.
- Liquid is je not compressible, pressure changes are equalized on round window membrane, which vibrate in anti phase to stapes.
- Acoustic pressure is equalized on cochlear septum and it create wave.
- a sound impulse sends a wave sweeping along the basilar membrane. ... And as Helmholtz had postulated, **Bekesy** found that the high-frequency tones were perceived near the base of the cochlea and the lower frequencies toward the apex." (principle of tonotopy).
- " traveling wave" leads to shift of tectorial membrane of Organon Corti in relation to basilar membrane and deflection of hairs of sensory cells
- Thus the mechanic energy is changed into electric potential in VIII cranial nerve.



Vestibular system

Basic function

- Equilibrium of human body in stand and in walking
- Stabilization of retinal picture and keeping visual sharpness in movement
- **Basic reflex circles**
- vestibulo-ocular reflex (VOR)
- Vestibulo-spinal reflex (VSR) help keep head and body in upright position due to vestibulospinal system.

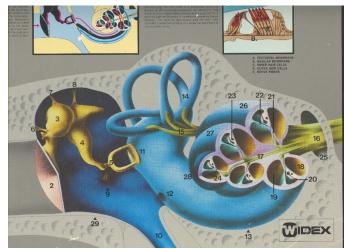



Equilibrium

Interaction of eye, vestibular-semicircular system, proprioception and cerebellum on keeping balance

Three afferent sources of equilibrium: eye, proprioception and vestibular system.

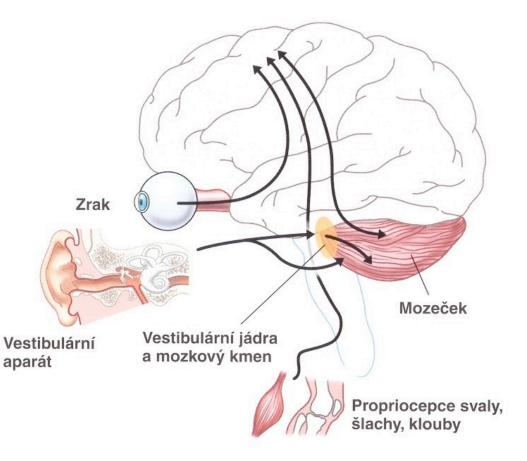



Create movement of eye, which are opposite to movement of head in some plains. Nystagmus – conjugated, coordinated eye movement around a specific axis. **The movement consists of rhythmically alternating slow – and fast beating phases.** The direction of the fast components determines the laterality of the nystagmus.

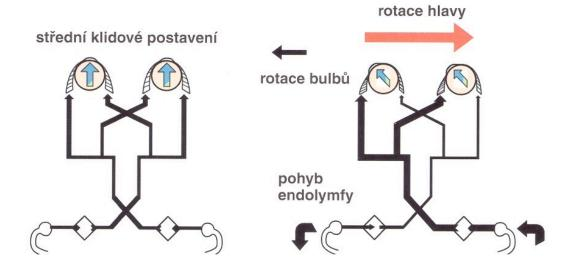



- Vestibular apparatus localized in pyramis ossis temporalis; membranous labyrinth: saccule, utricle and three semicircular canal; filled with endolymph.
- Every semicircular canal begins with pars ampullaris with ampullary crest, sense organ is static macula.

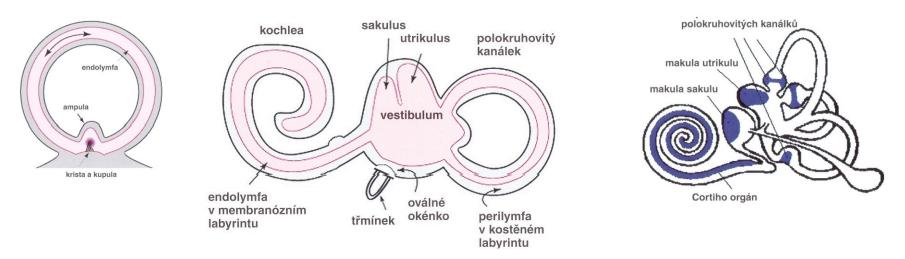

Section of semicircular canal, schema of membranous labyrinth (with one canal), sensory organs.



Genesis of receptor potential

Ampullary crests and maculae utricle and saccule are created supporting cells and hair cells. On their surface lie the otoliths (statoconia) – calcium carbonate crystal.

Linear acceleration changes the otolith pressure, **deflecting the sensory hairs.** this stimulates the sensory cell by altering the resting **potential**.

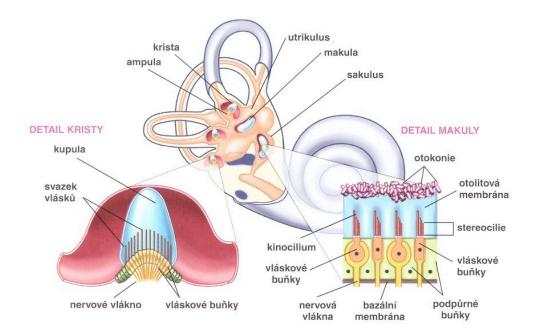



Vestibular function Tests

- History subjective feeling of dizziness
- Nystagmus
- Vestibule-spinal and cerebellar reflexes:
 - Hautant test (spontaneous deviation test),
 - Romberg test,
 - Barany test (finger-nose pointing test) ; posturography
- Head impulse test: from mild eccentric head position we provide passive quick rotation movement from side to side.



- Head shaking nystagmus spontaneous Ny can be provoked by gentle, passive, horizontal shaking of the patients head
- Detail evaluation of eye movement electronystagmography, video oculography
- Unterberger test, walk "on the rope"
- Stabilometric plain static and dynamic



- Periferal type feeling of rotation of itself body or surroundings, direction of rotation is usually into healthy part, loss of stability or feeling of swimming
- Central type ineptitude by walk, inability of walk, vertigines with aura (EPI), disorder of vision "black outs" – diplopia is seen by disorder of oculomotory.



Differential diagnosis peripheral vs. central vestibular syndrome

Symptom	Peripheral (harmonic) VS	Central VS
Nystagmus	Horizontal rotatory on side of most reactive labyrinth	Other then Horizonttal rotatoric (olnz horiyontal, vertical, "gaze" nystagmus, rebound nystagmus etc)
Tonic deviation	On side of weak labyrinth (to affected ear) in relation to position of head	Without to relation to head position
Eye fixation	In abscence of eye fixation nystagmus is growing	In abscence of eye fixation nystagmus not changejd
Cranial nerves	Without laesion (excl.: n. VII)	Laesion of cranial nerves present
Cerebellar symptoms	Not present	Could be present
Disturbance of occulomotoric function	Not present	Could be present
Hearing disorder	Usually Could be present	Usually Not present
Central compensation	Gradually compensation, harmonic symptoms: intensity of vertigo correlates with nystagmus intensity and tonic deviations	Not present, disharmonic symptoms



History of ear disease

Physician itself is a "remedy". (Michael Balint)

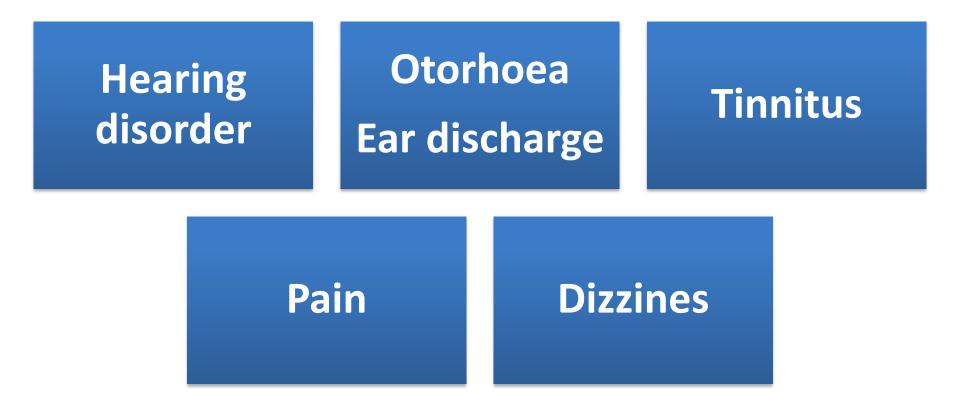



- Aspection and palpation
 - Auricle shape, deformities
 - Skin lesions, scars (also retroauriculars)
 - Discharge from external meatus
 - Pain in pressure on tragus (by otitis externa)
 - Pain in pressure on processus mastoideus (by mastoiditis acuta)

Otoskopy and oto(mikro)scopy evaluation

- Ear speculum
- Illuminated otoscope, pneumo-otoscopy
- otomicroscope

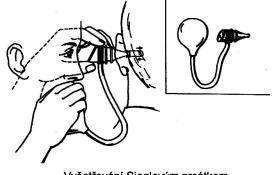

Vyšetřování Sieglovým zrcátkem





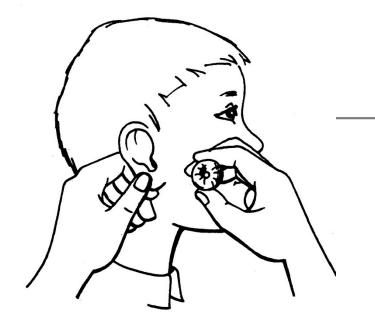

Obr. 13: Zavádění ušního zrcátka u dítěte

- Cbr. 12: Zavádění ušního zrcátka u dospělého

Otoscopy eye evaluation of deeper parts of external meatus and ear drum The cartilaginous part of ext. meatus is stretched by pulling the auricle upward and backward

Obr. 11: Ušní zrcátka



Bezold's trias

- Prominentia mallearis
- Stria mallearis
- Light reflex





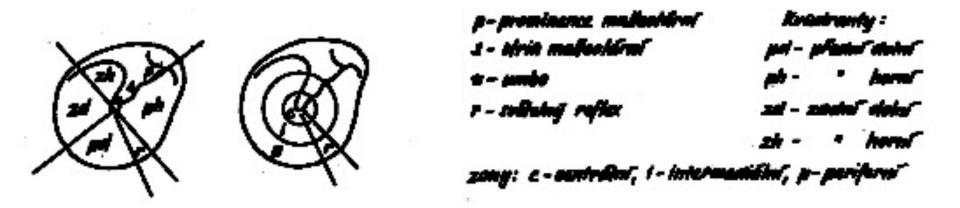

Rozdělení bubínku na kvadranty a zóny



Normal ear drum

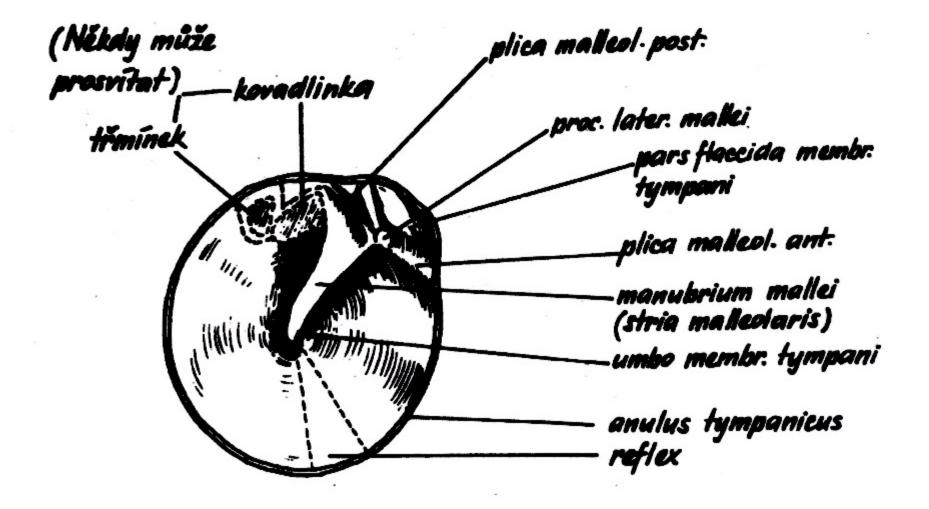

Basic pathologic finding on tympanic MEMOCNICE U SV. ANNY V BRNĚ

- Injection of the vessels of the tympanic membrane
- (position) bulgging due to exudate hyperemia, moist infiltration and opacity of the surfice, the contours of the handle of mellaeus and short process disappear
- retraction injection of blood vessels
- (integrity) perforations
 - after injury
 - inflammatory acute
 - chronic central (mesotympanic)
- marginal (peripheral)
- (changes after infamm.) thickening of the tympanic membrane, scars
- changes behind the ear-drum: middle ear efussion, fluid level, air bubbles



Various types of ear drum perforations



ruptura bubinku

okrajoné per

perforace

akrajová a centrální perforace



Siegl's ear speculum

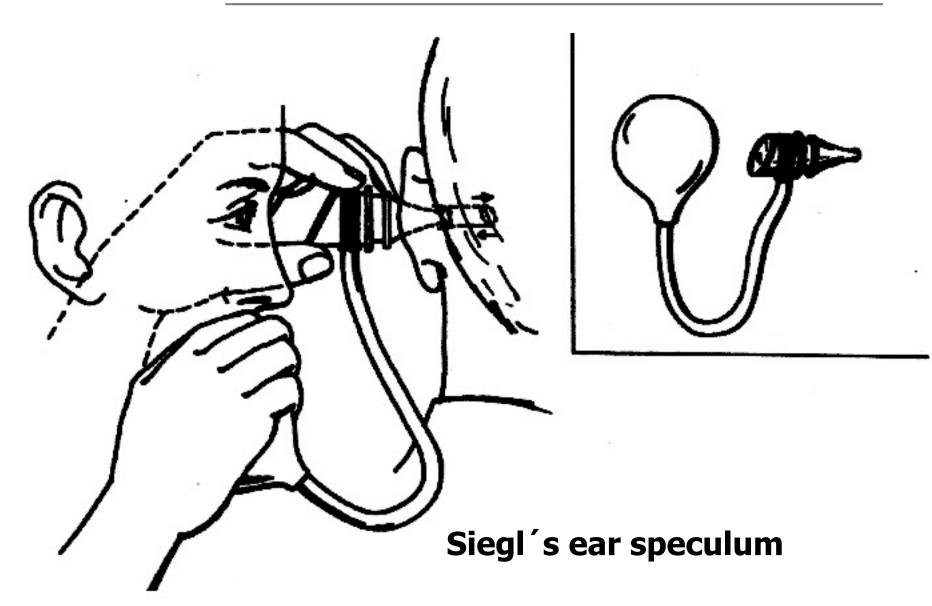

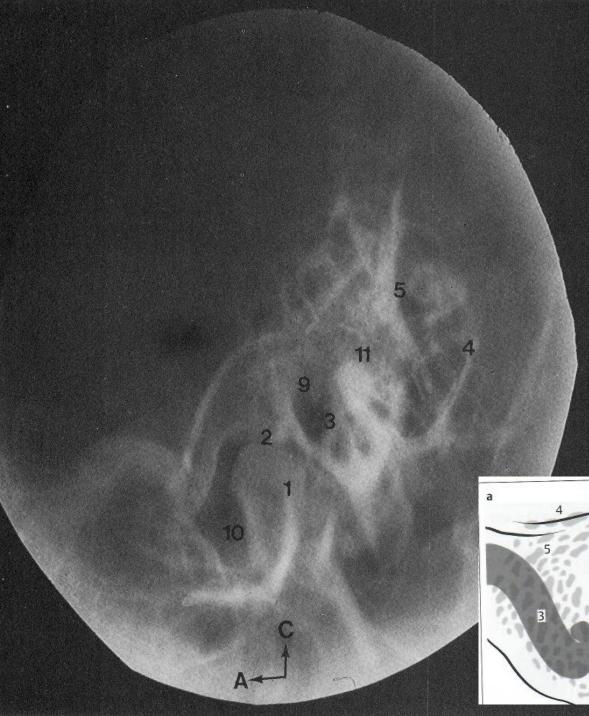

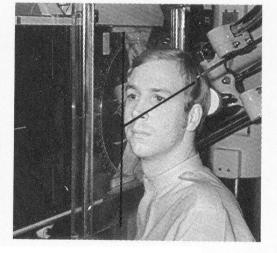

Radiographs in Schüller wiev

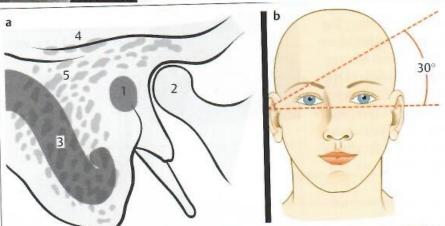



Radiographs in Schüller wiev

30°

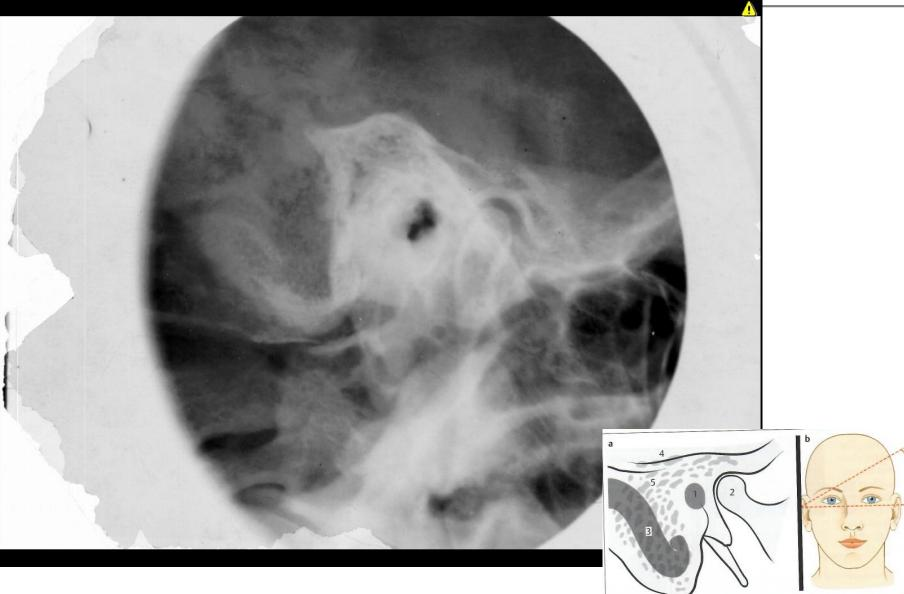

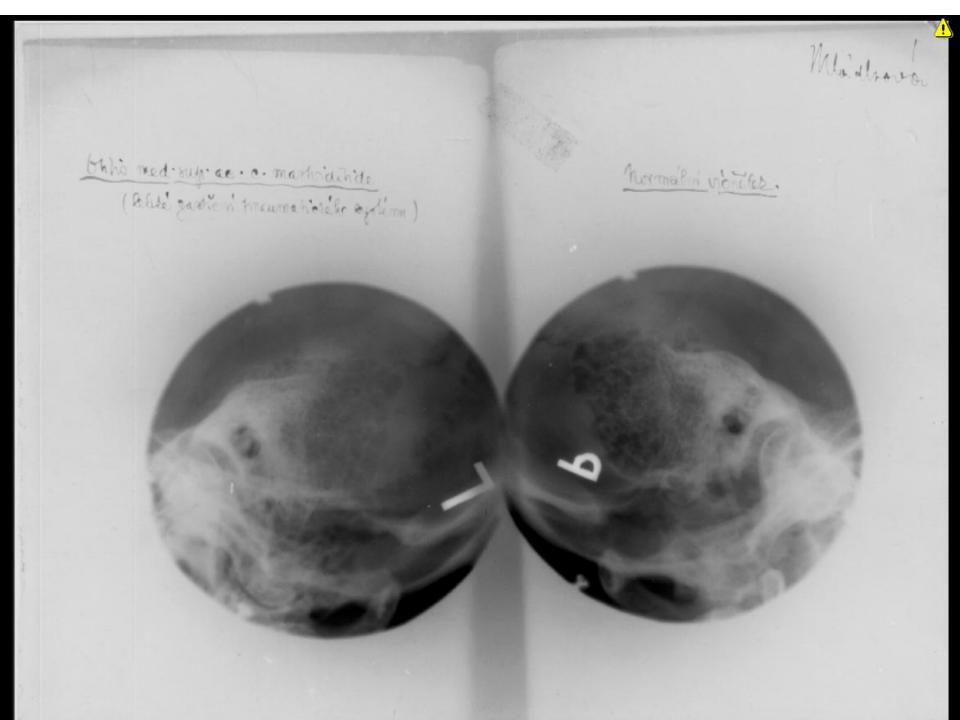

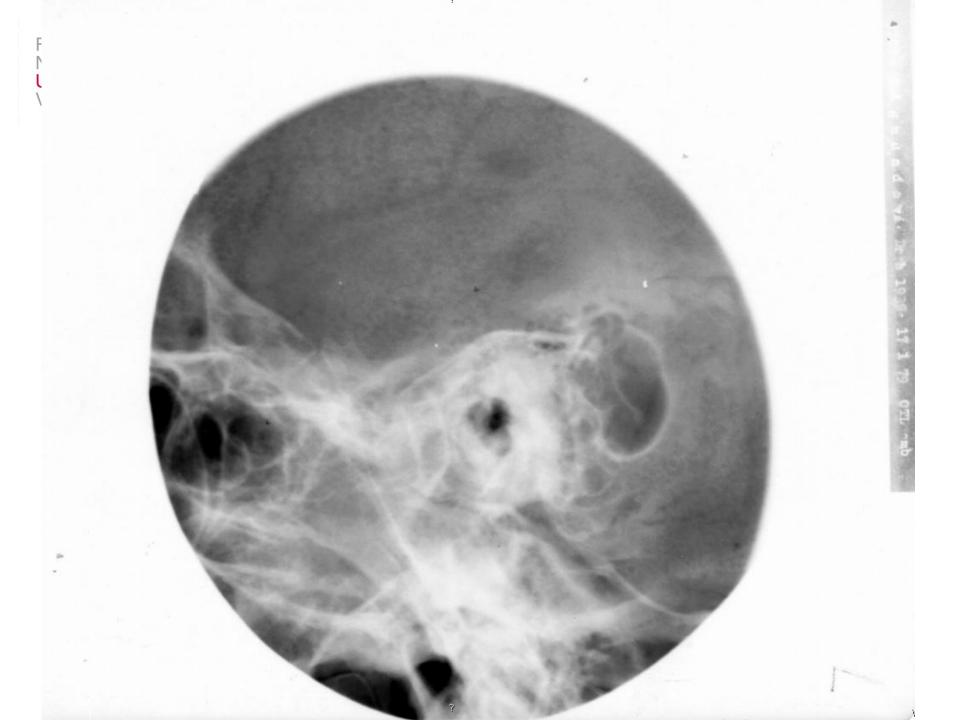



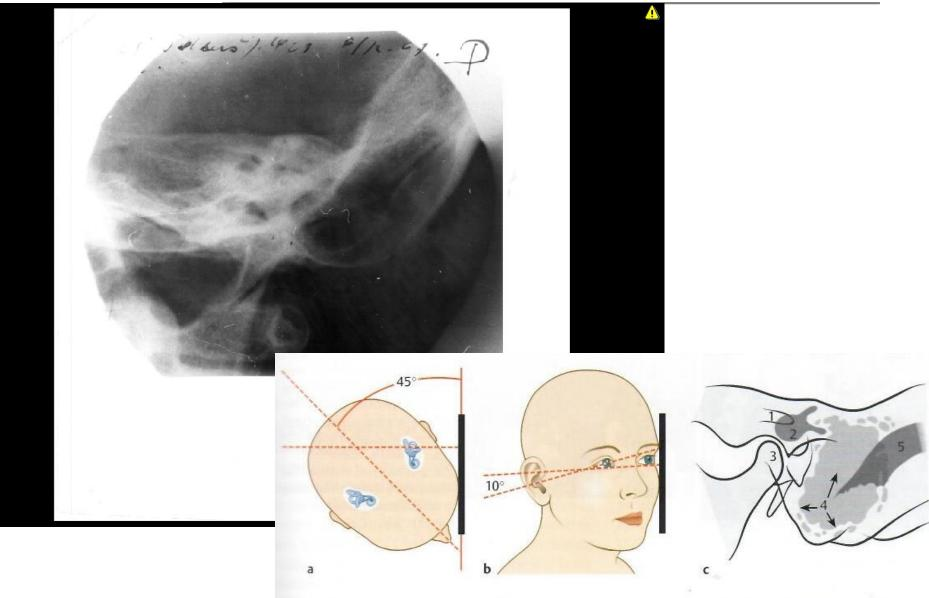

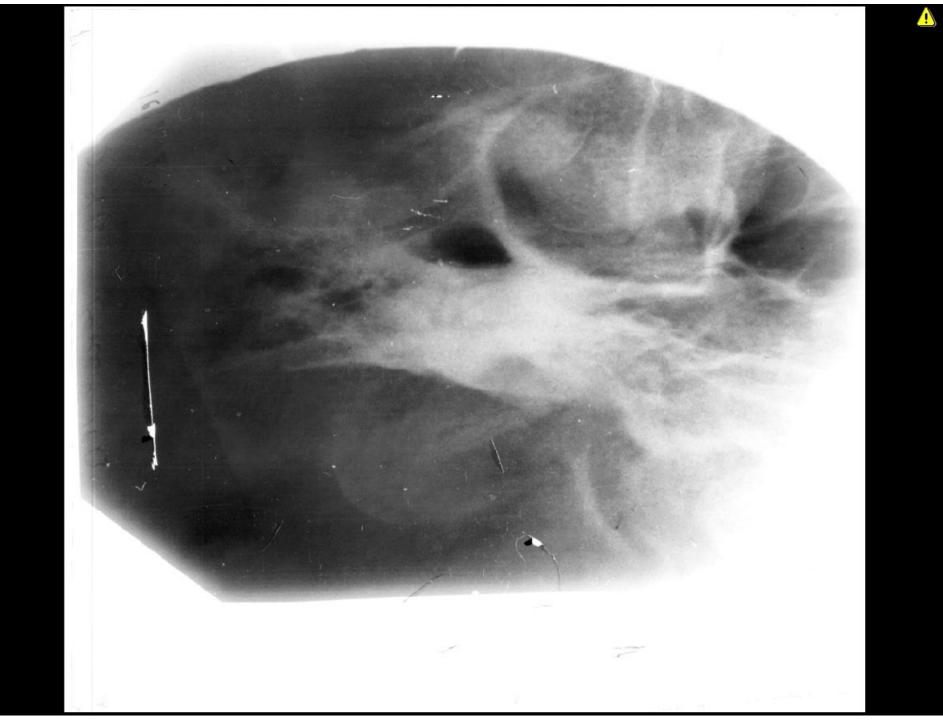



Schema of CT of ossicular chain and middle ear cavity

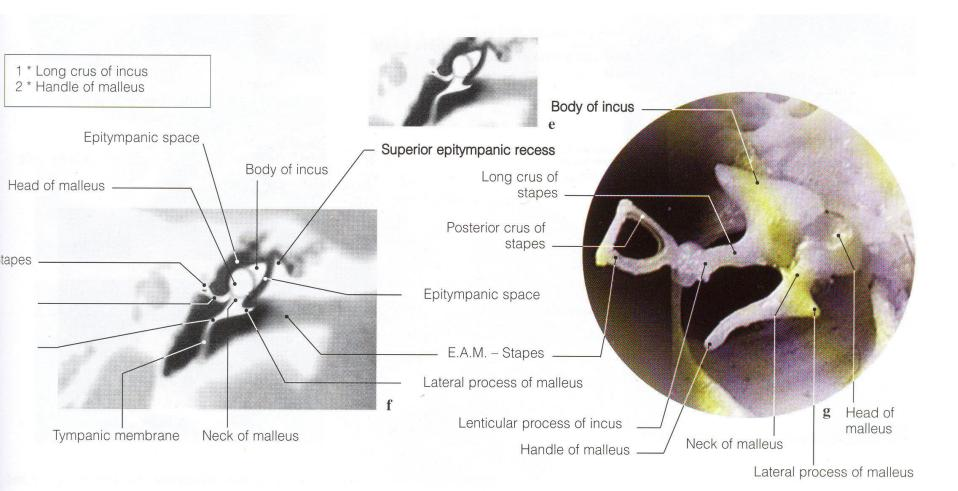

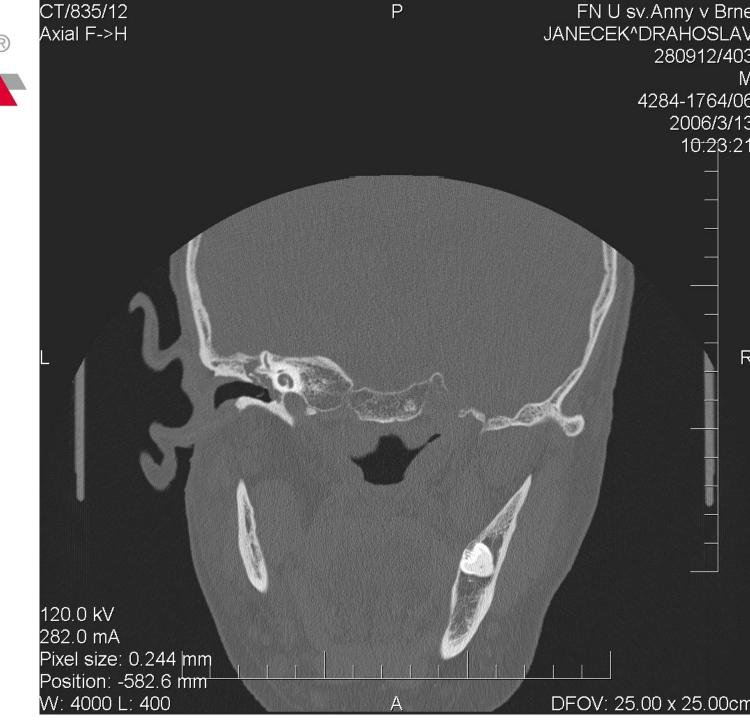



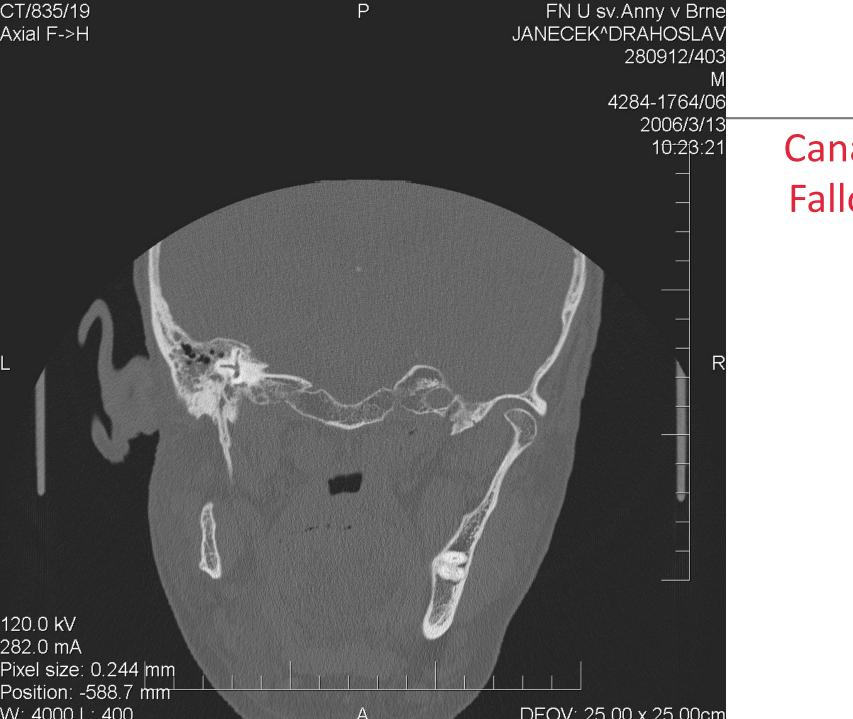

Canalis Fallopi

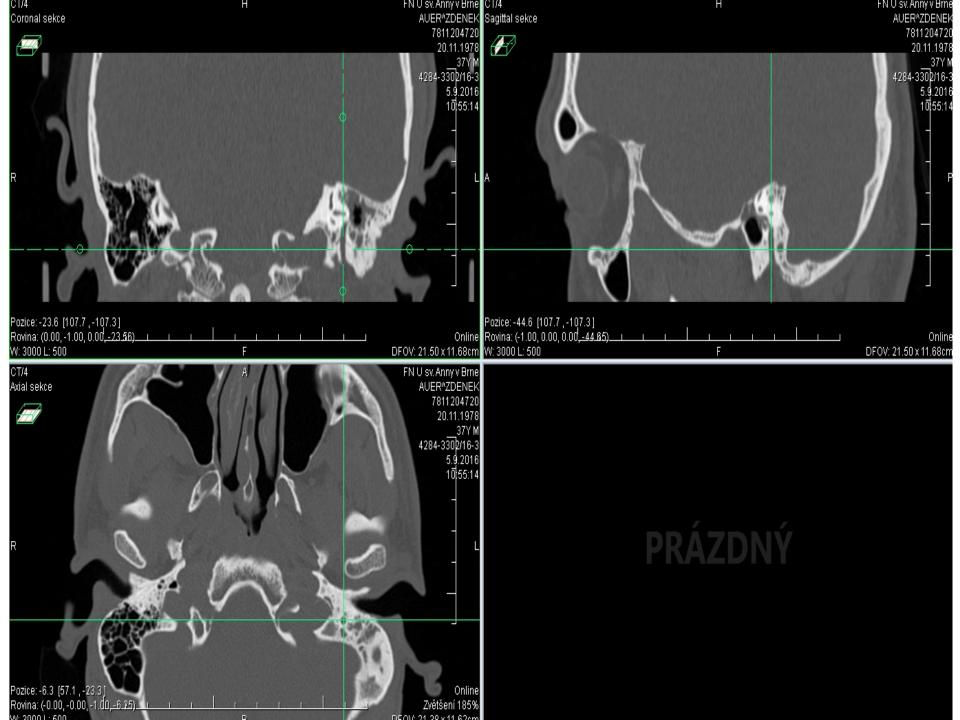



Hearing disorder according to place of lesion

Schema of hearing organ:

- External ear conductive hearing loss
- Inner ear sensorineural intracochlear hearing disorder
- Central pathways retro cochlear hearing disorder

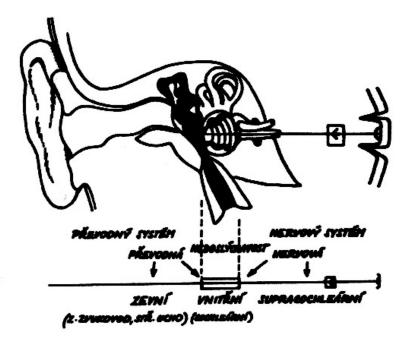

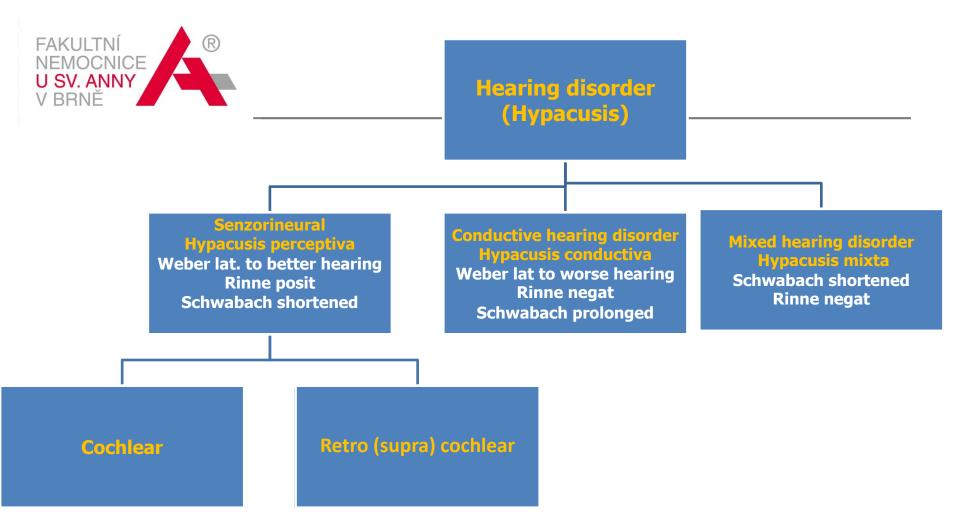

Classification of basic type of hearing dysfunction according to place of lesion



We evaluate on growing level of objectivity:

- "Classical" hearing test
- Audiometry
- Objective evaluating methods
 - tympanometry
 - evoked potentials
 - otoacoustic emissions



Classical hearing test

Important part of hearing tests:

ᠿ

quick, easy, cheap, information about understanding speech

- only for orientation
- Tuning fork tests:
 - Rinne
 - Weber
 - Schwabach,
 - Gellé, ...





Basic types of hearing disorder					
Р		L			
4	V	10			
0,5	Vs	10			
	<u>₩</u>				
	+ R+				
zkr.	Sch	norm			
Hypacusis perceptiva (Sensorineural deafness) Weber unto better hearing ear					

Rinne posit Schwabach shorter

Retrocochlear

	Р	L
4	V	10
3	Vs	10
	∢ ₩—	
-	— R +	
prod.	Sch	norm.

Hypacusis conductiva (Conductive hearing loss)

Weber unto worse hearing ear

Rinne negat

Schwabach longer

Hypacusis mixta (Mixed hearing loss) Schwabach shorter Rinne negat.

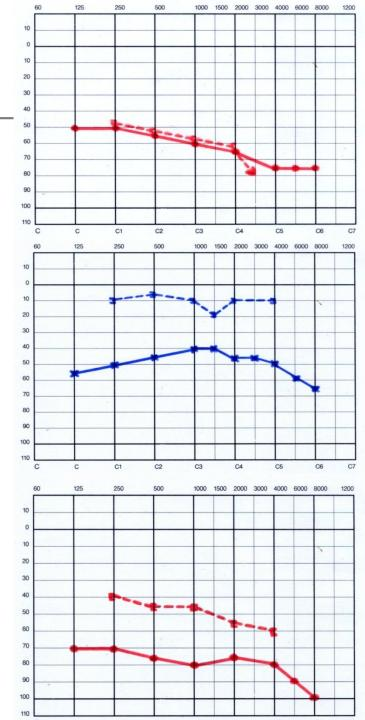



Pure-tone audiometry

An Audiometer is an electric tone generator used to determine the hearing threshold for pure tones; generates tones of specific frequency (Hz) and intensity (dB).

- audiometric room
- Air conduction:
 - \rightarrow headphones
- Bone conduction:

→bone vibrator Normal range – until 20 dB loss





Symbols for record of audiometric evaluation

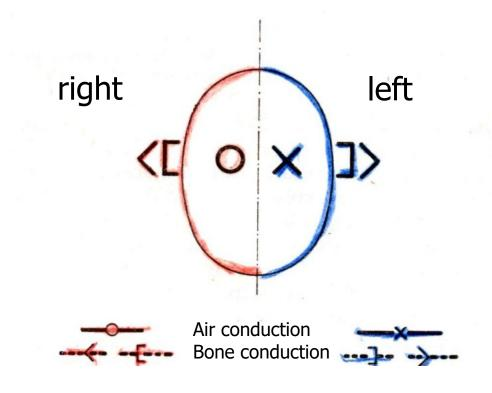



The speech field

Region of the best sensitivity for hearing

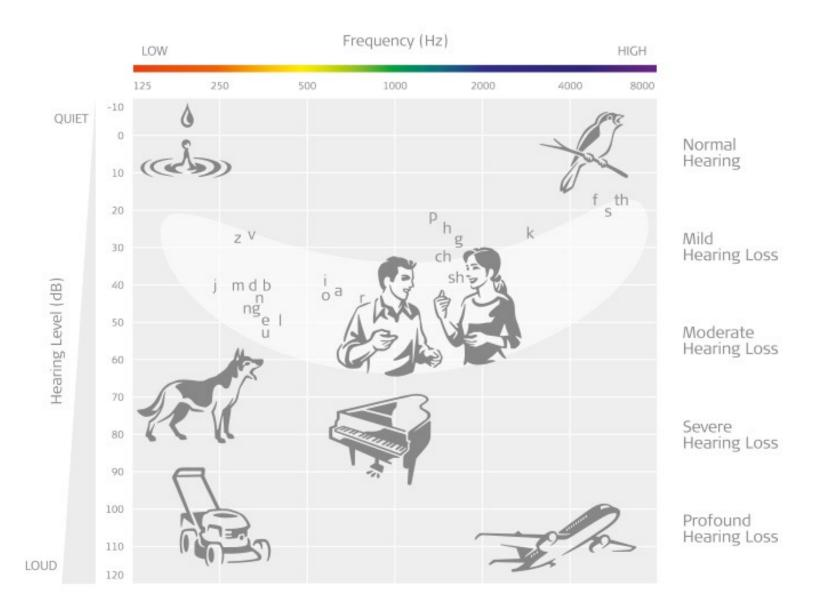

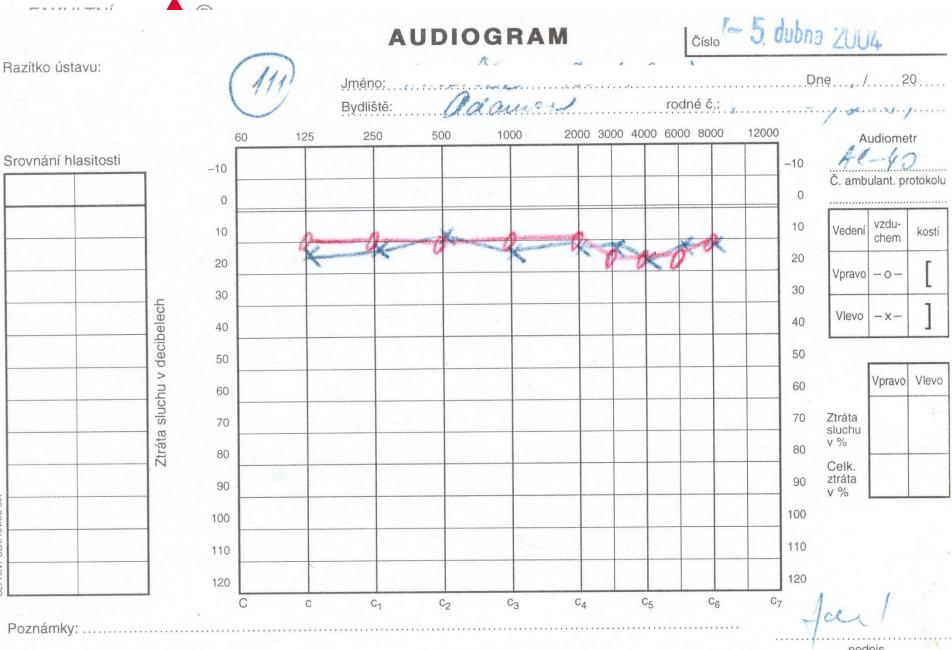

307

ŠLAPANICE

PRINT.

5



Hearing loss (Hypacusis)

Conductive Sensorineural Mixed

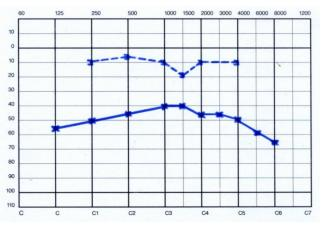

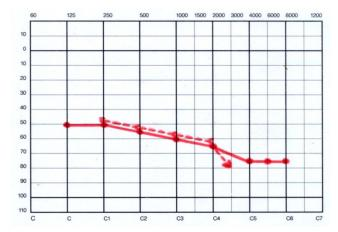

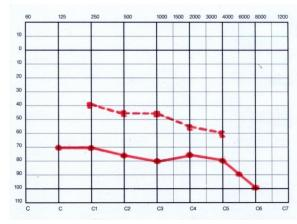

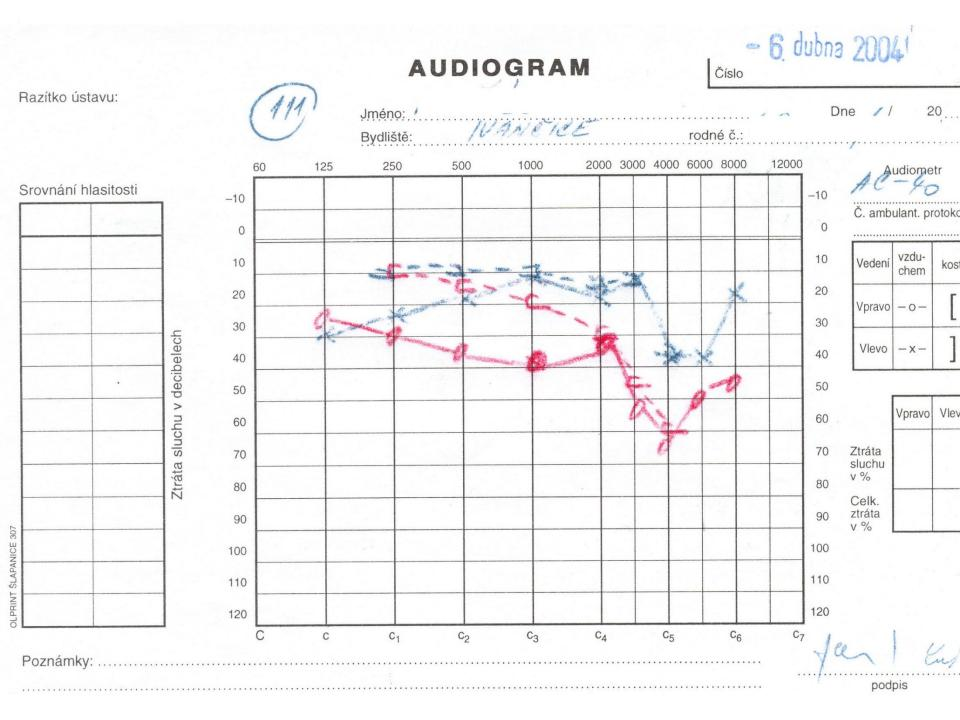

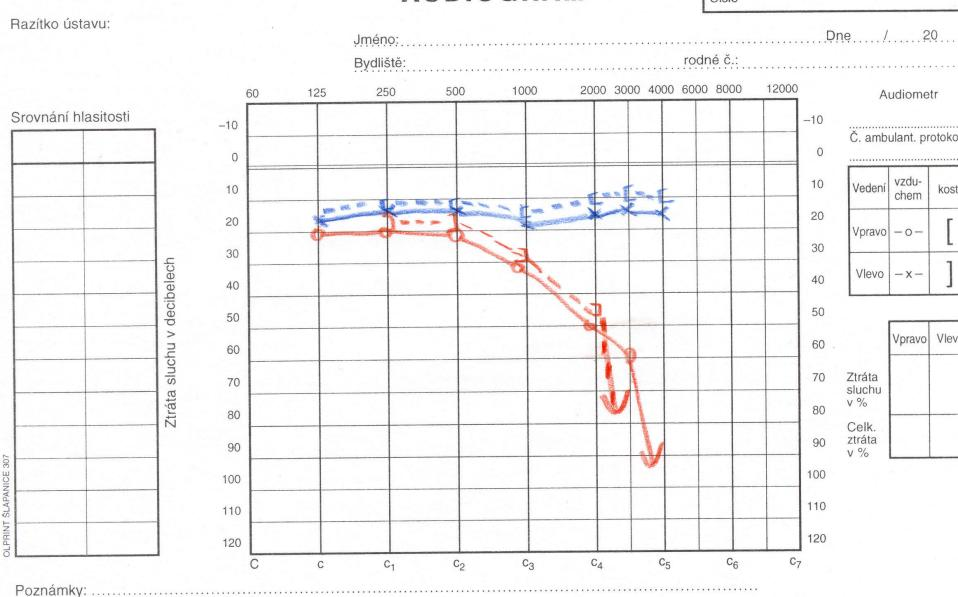

AUDIOGRAM

Číslo

nodnie

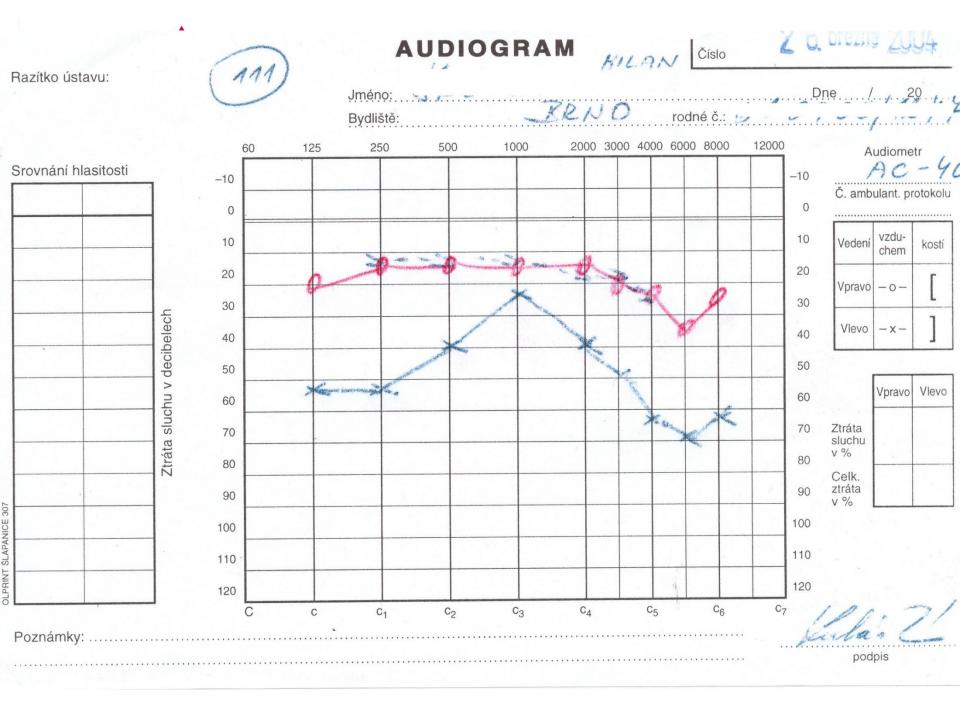

AUDIOGRAM

Číslo

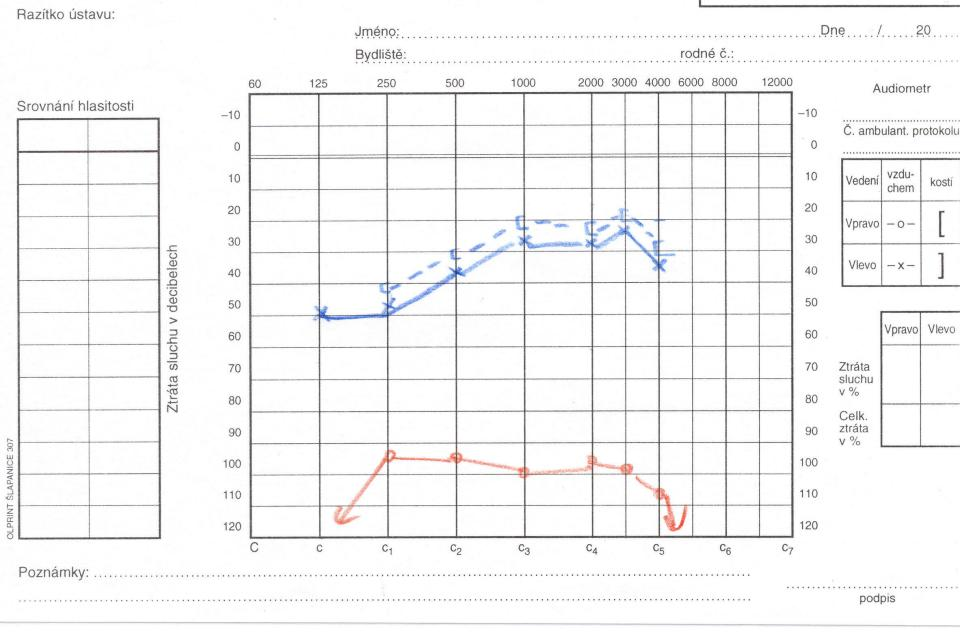



Speech audiometry

Patient repeats words which are reproduced. One correctly

repeated word means 10% of comprehension from one set. It is evaluated on increasing levels of intensity till 100% of comprehension or maximally possible per cent of comprehension .

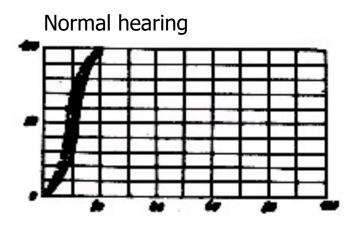

Conductive hearing loss

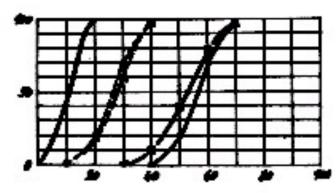

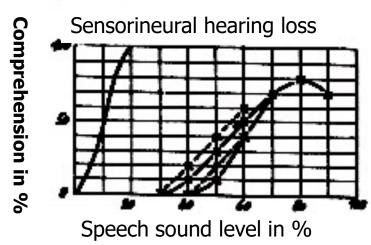

[®] Auditory evoked potentials (BERA,CERA...)

– prolonged latency of 0,2 ms – suspection

on small schwanoma n. VIII

Amplitude (µV

9

10

10 m

5 6

after acoustic stimulus (ms

0.5

-0.5

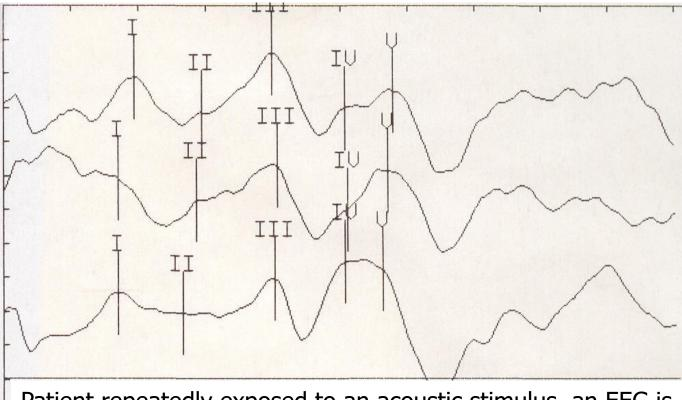

FAKUI TNÍ

/ BRNÉ

J SV. ANNY

IOCNICE

Patient repeatedly exposed to an acoustic stimulus, an EEG is recorded. **Averaging** – the individual response can be distinguished by mathematical analysis of numerous individual evoked potentials



Sensorineural hearing loss

According to type of audiometry curve:

- Basocochlear
- Pankochlear
- Apicocochlear
- Mediocochlear According to lesion localisation:
- Cochlear
- Retrocochlear

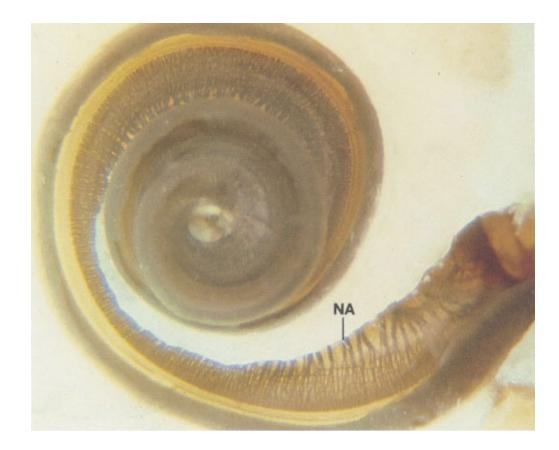



Cochlear lesion

- bothering, but not life threating

Retrocochlear lesion

 bothering, but also they could life threaten



Sensorineural hearing loss (intra) cochlear

= damage of cochlear structures

Etiology:

- Presbyacusis
- Heredo-degenerative
- Nois damage
- Toxic damage
- Menier's disease
- Acute sensorineural hearing loss

... etc.



Sensorineural hearing loss retro- (supra-) cochlear

= damage of structures proximal from cochlea

Etiology:

Demyelization

Inflammation

Tumors

Trauma

- atherosclerosis
- sclerosis multiplex
- borreliosis
- neuro-viruses
- meningitis
- meningoencephalitis
- -vestibular schwannoma
- meningioma
- other tumors of cerebellar angle
- commotion, contusion
- scull base fractures



Differencial diagnosis cochlear/retrocochlear

1. Subjective tests:

- time demanding
- active cooperation of pt
- complicated for understanding
- relatively low validity

<u>2. Objective tests :</u>

- time usually not so demanding
- demand only passive patient cooperation
- expansive technical equipment
- high validity



Subjective tests

Based on proof of:

mask effect of noise

recruitment phenomena wearisomeness of hearing organ

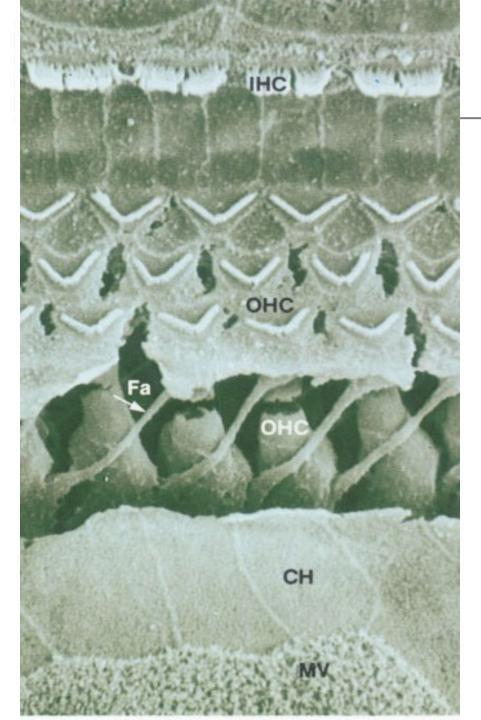

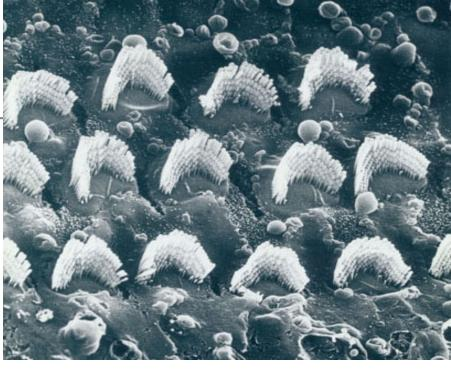

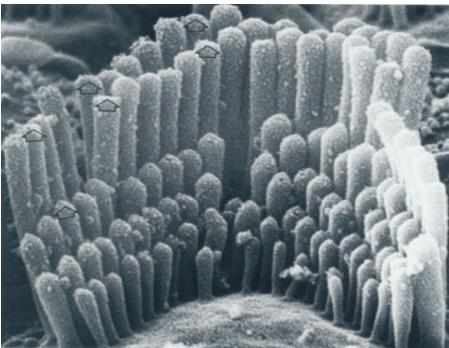



= abnormal increase of loudness in above-threshold in damage of OHC and normal function IHC

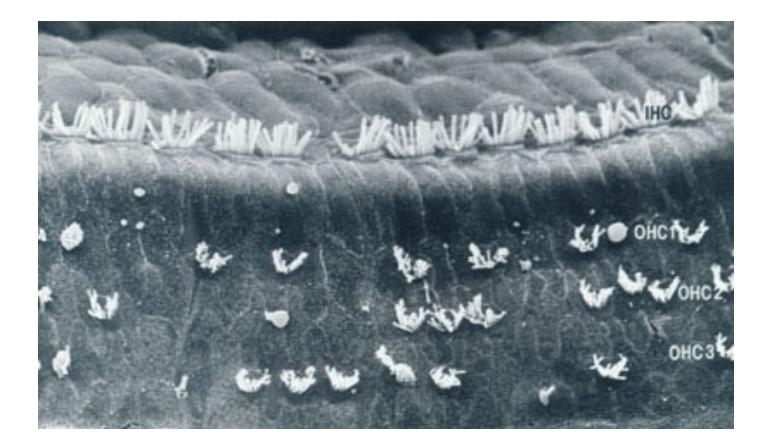



SI-SI Short Increament Sensitivity Index

short time 1 dB increase of intensity 20 dB above treshold (20x)

assuredly recognize

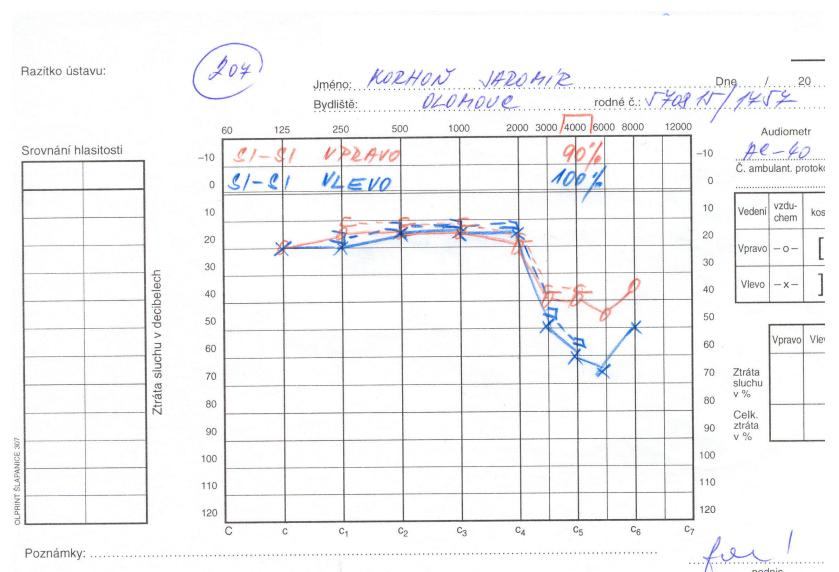

FAKULTNÍ NEMOCNICE U SV. ANNY V BRNĚ RNĚ Noise audiometry

Langebeck test

increase ability to mask tons by hum in supracochlear hearing loss. Thresholds are higher about more than 10 dB as level of ripple.

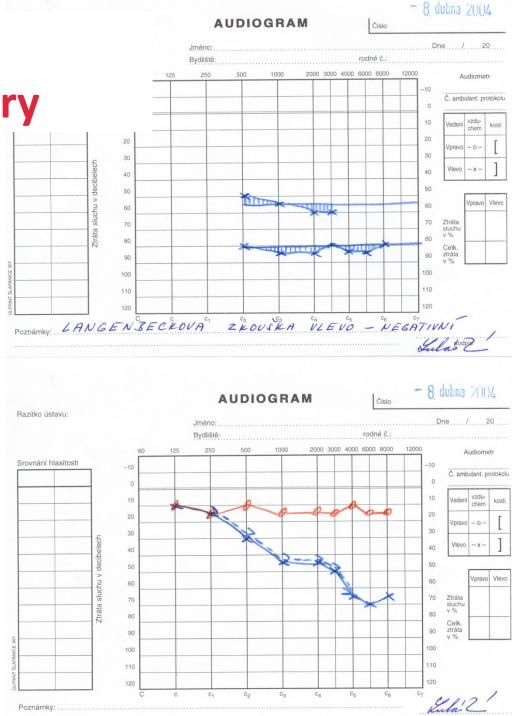



AUDIOGRAM

císio 🗧 8 dubra 2004



Supracochlear hearing loss

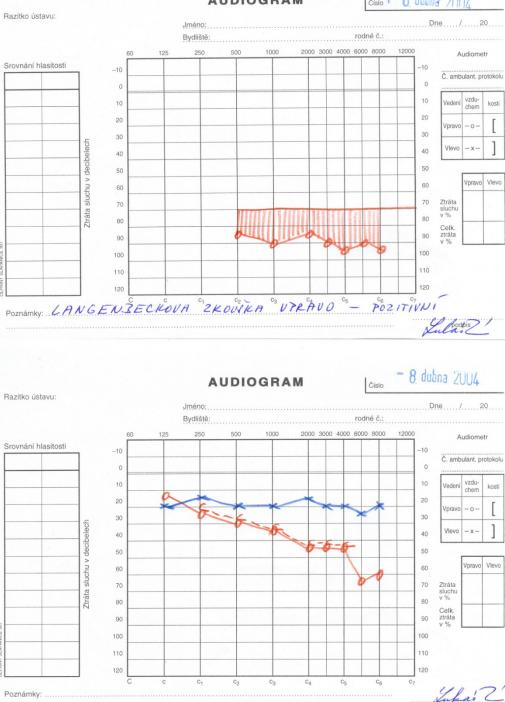



The greater the pressure differential (before and behind ear drum), the greater is the impedance of tympanic membrane and **more acoustic energy is reflected back** into external meatus. The level of testing tone in meatus is measured by sensitive microphone .



