DISEASES OF THE EXTERNAL EAR

MUDr. Kaliariková Seminar for medical students 2019/20

NORMAL OTOSCOPY

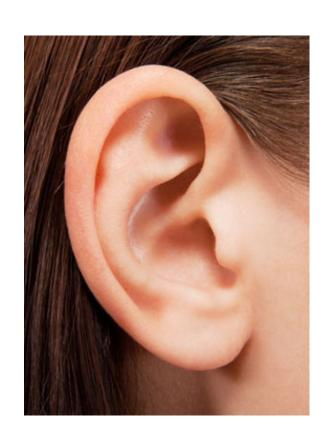

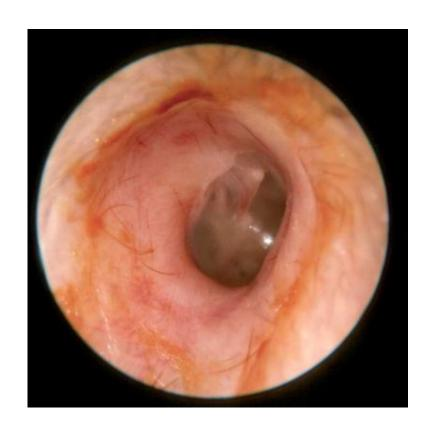

DISEASES OF THE EXTERNAL EAR

- Cerumen obturans
- External Ear Inflammatory Diseases
- Injury of the External Ear
- Foreign body in the EAC
- Tumors (benign, malignant)

CERUMEN OBTURANS

- Ear wax is produced by gl.ceruminosae in EAC
- Yellow-brown matter with fat particles
- Partially or totally obstruct the EAC
- Hearing loss, tinnitus, inflammation of the EAC
- Th: irrigation by lukewarm water, manual removal, topical oil preparations

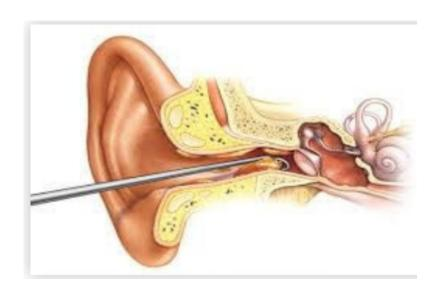

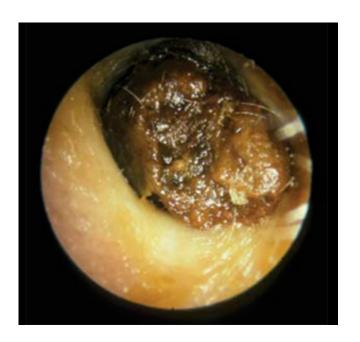

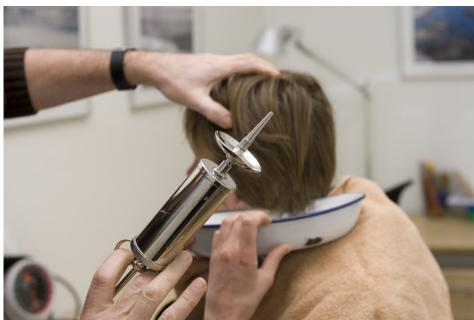

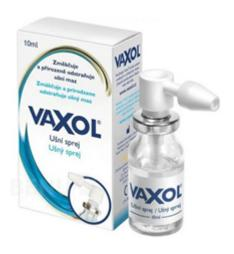

CAVE: COTTON BUDS / Q-TIPS, EAR CANDLING



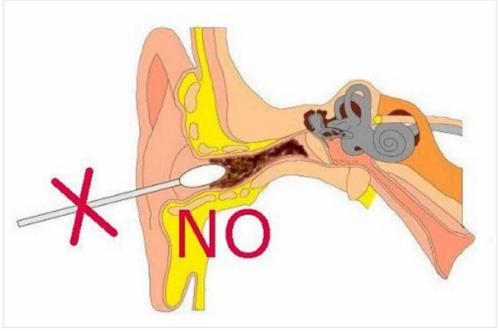

OTITIS EXTERNA DIFFUSA

- Inflammation of the skin and the submucous tissues of the EAC
- Bathing in contaminated or chlorinated water
- Disease of summer months
- Pain, erythema and stricture of the EAC, in severe cases impassability of the EAC, conductive hearing loss,
- Local ATB in unguent or drops, analgetics, in severe cases ATB generally

OTITIS EXTERNA CIRCUMSCRIPTA

- Affliction of small skin glands (gl.ceruminosae) or hair follicles of the EAC
- painful
- Erythema and swelling in the cartilaginous part of EAC (folliculitis, furuncle)
- Th: incision, local ATB, in severe cases ATB generally

OTITIS EXTERNA

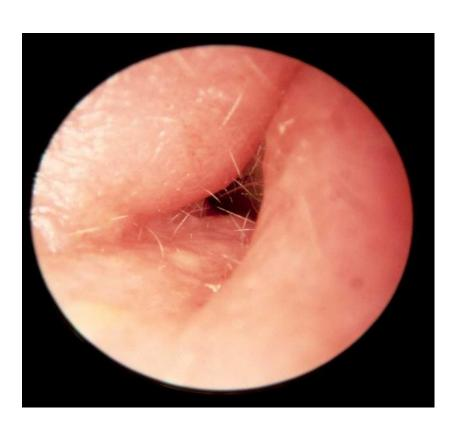

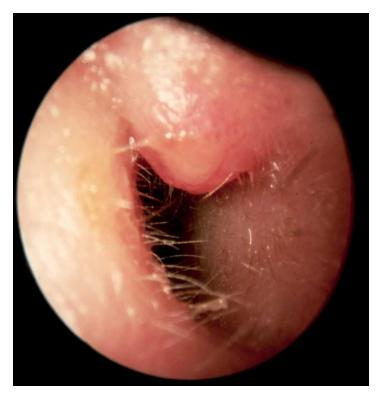

OE MYCOTICA

HERPES SIMPLEX OTICUS

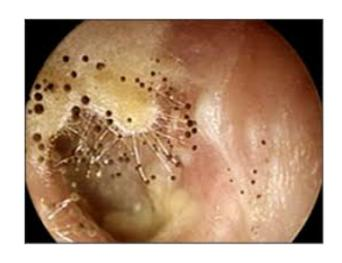

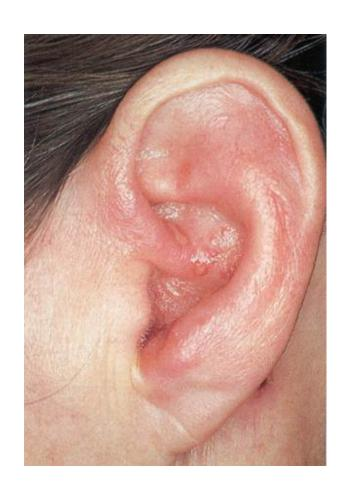

ERYSIPEL

- Streptococcal infectious disease of skin
- painful, circumscribed erythema
- Th: preferably PNC

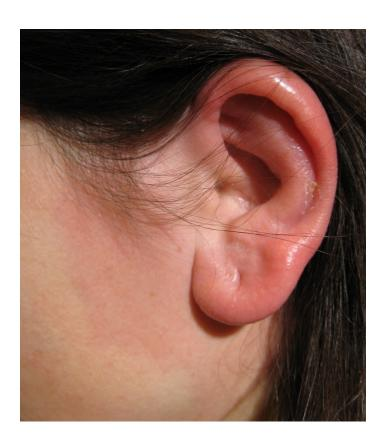

PERICHONDRITIS AURICULAE

- cartilage inflammation
- develops usually after ear injury, or e.g. after insect bite (cave - piercing)
- abscess formation may occure
- it can lead to destruction of cartilage with a permanent deformation of the auricle
- Th: ATB generally, punction, incision, drainage, remove destroyed cartilage

PERICHONDRITIS AURICULAE

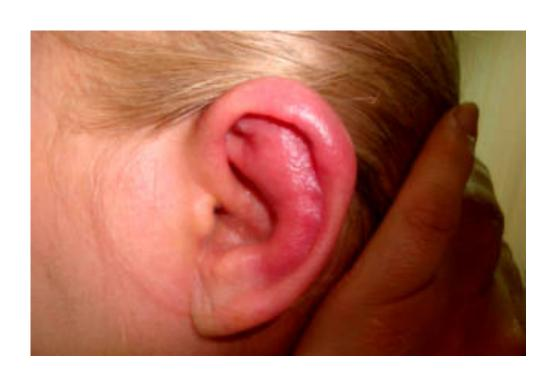

INJURY OF THE EXTERNAL EAR

Auricle injury

Open: revise, desinfection, suture in LA/GA, ATB prevention

Closed: othematoma

Frostbite, burns

EAC injury

Most frequently during personal hygiene

In pyramid fractures (cave otoliquorrhoea)

OTHEMATOMA

- Blunt injury (combat sports)
- Collection of blood between perichondrium and cartilage
- Risk of perichondritis auriculae
- Th: Early punction, incision, ATB

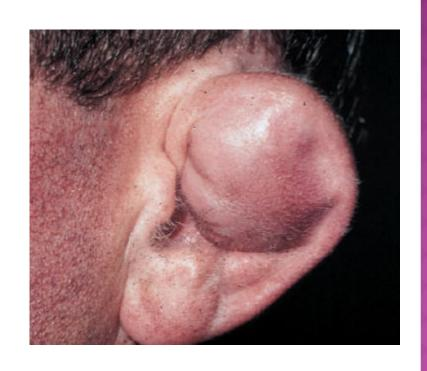

FOREIGN BODY IN THE EAC

- Organic: legume, plants, insect
- Anorganic: cotton, small part of toy, bead

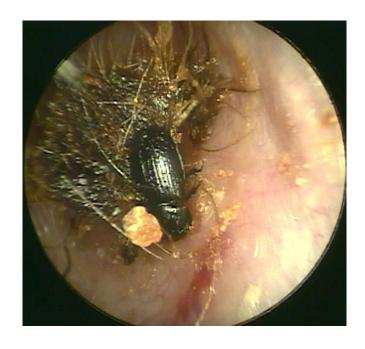

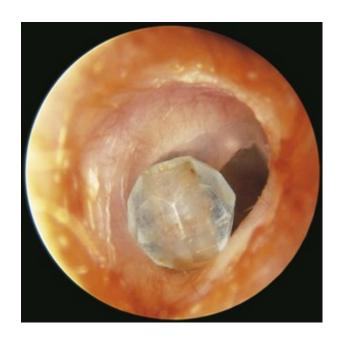

BENIGN TUMORS

- Hemangioma
- Dermoid cyst
- Neurofibroma
- Sebaceous cyst
- Exostosis
- Congenital: choristoma, hamartoma, teratoma

MALIGNANT TUMORS

- Basal-cell carcinoma (BCC)
- Spinocellular carcinoma (SCC)
- Malignant melanoma

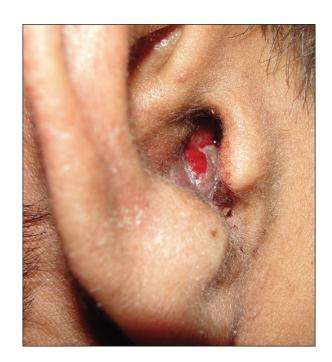

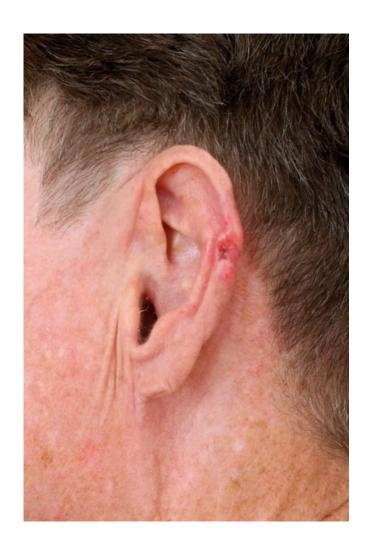

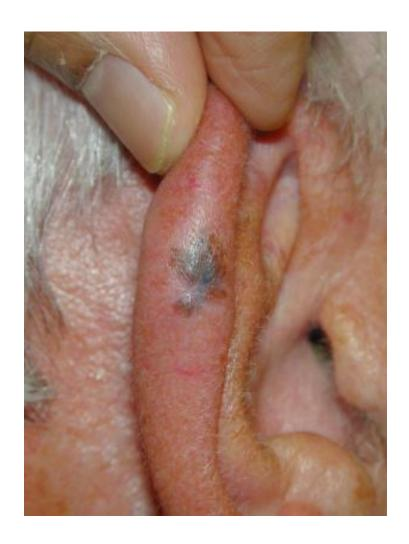

BCC Melanoma