Pathophysiology of GIT I

Oral cavity and salivary glands Esophagus - GERD Stomach and duodenum Peptic ulcer H. pylori



MED



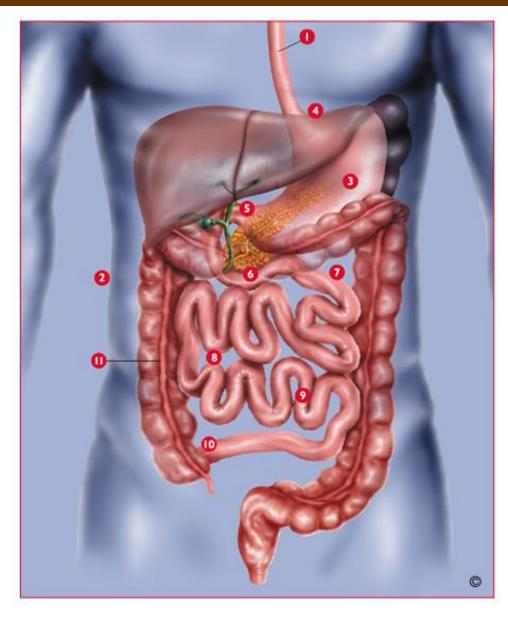

- 1- oesophagus
- 2- organs of peritoneal cavity
- 3- stomach (1.5l)
- 4- gastroesophageal junction
- 5- pylorus
- 6- small intestine (4.5 6m)

MED

- 7- duodenum
- 8- jejunum
- 9- ileum
- 10- ileocaecal valve
- 11- large intestine
 - ascendant
 - horizontal
 - descendant
 - rectum + anus

Pathophysiology of oral cavity

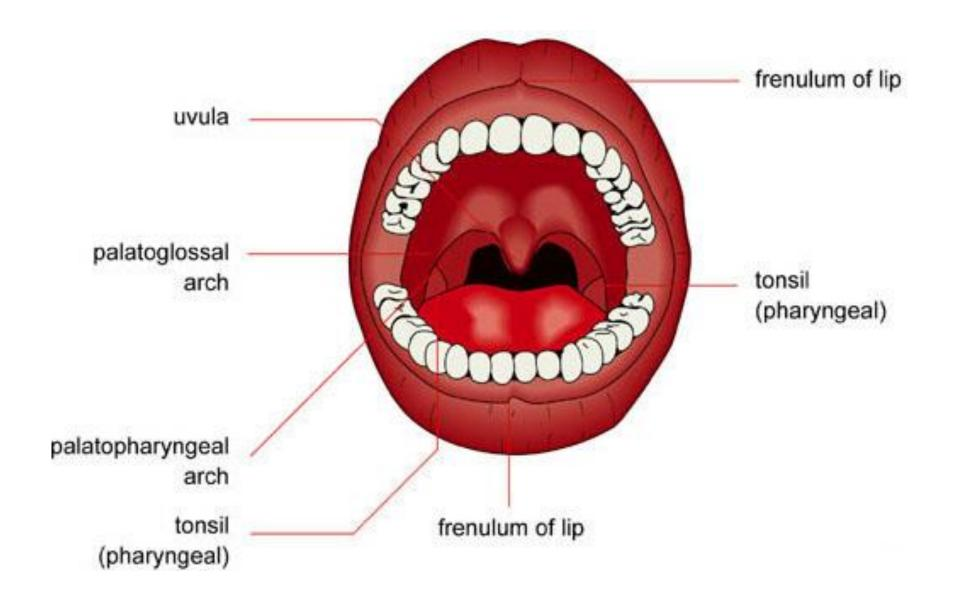

Pathophysiology of oral cavity

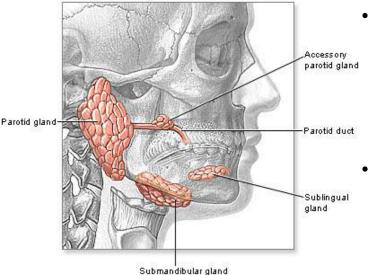

- salivary glands salivation (1 1.5l/day)
 - continual production by small salivary glands
 - large glands secerns only upon stimulus
 - centrum in medulla oblongata \rightarrow sal. glands (via n. facialis)
 - afferentation from upper centres (cortex, hypothalamus) upon stimuli (taste, smell, chewing, ...)

MUNT

MFD

- enzymes and ions of saliva
 - α-amylase (polysaccharides), lipase
 - lysozyme (bactericide)
 - K+, Na+, Cl-, HCO3-
- disease of oral cavity
 - abnormal secretion of saliva
 - înflammation (e.g. tonsillitis), mechanical irritation
 - \downarrow (= xerostomy) dehydration, Sjögren syndrome, drugs
 - abnormal chewing
 - painful mandibular joint
 - injury of tongue
 - painful teeth
 - mucosal inflammation
 - infections

٠

- herpetic (HSV-1), bacterial, candidiasis (in immune compromised patients)
- diseases of temporomandibular joint
 - pain
 - dislocation (habitual)
- precanceroses and tumors of oral cavity
 - leucoplakia
 - carcinoma smokers, alcoholics
- signs of systemic diseases in oral cavity
 - anemia
 - vitamin and iron deficiency
 - malnutrition
 - cyanosis
 - Crohn's disease

Reflexive salivation

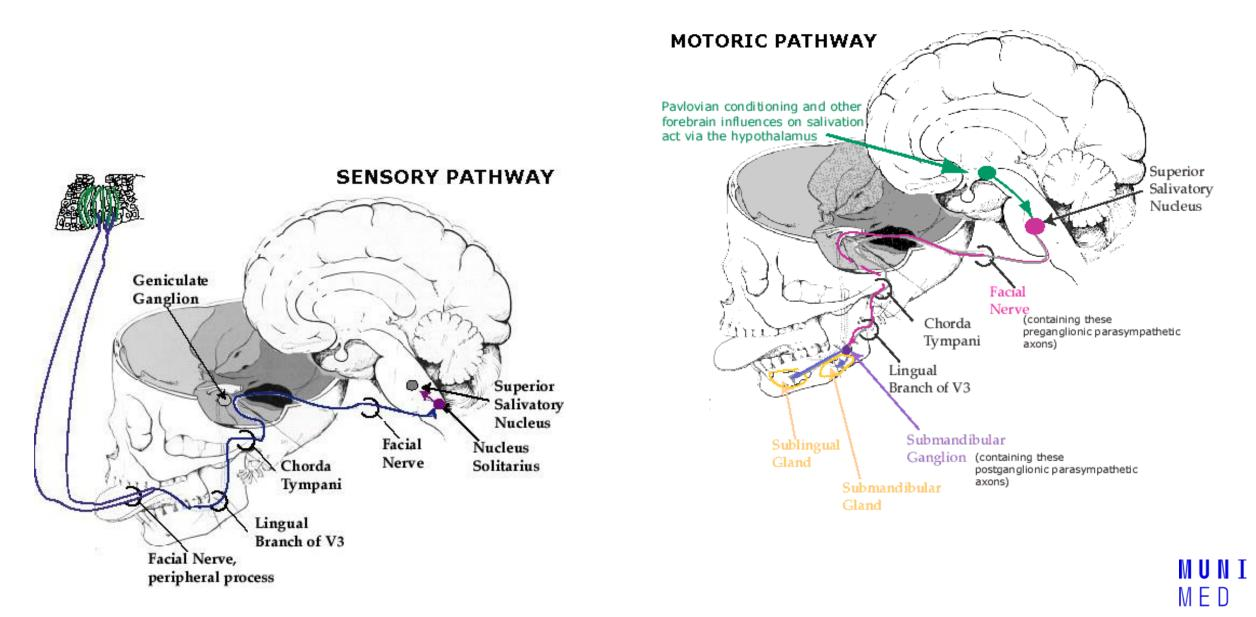

Sjögren syndrome

- syn. keratoconjunctivitis sicca
- autoimmune reaction against salivary (xerostomy) and tear glands (xerophtalmy)
 - initiated by viral infection?
- symptoms
 - difficulties of chewing and swallowing
 - difficult talking
 - dry cough
 - irritation, eye burning, foreign body feeling and reddening of eye
 - sometimes accompanied by joint and muscle pain
- SS can coexist with other autoimmune diseases
 - rheumatoid arthritis
 - systemic lupus erythematodes
 - thyreopathy

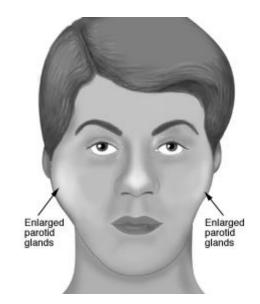

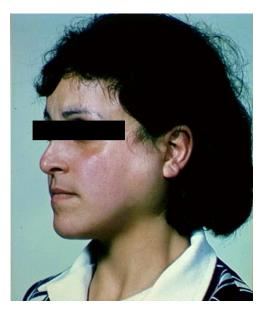

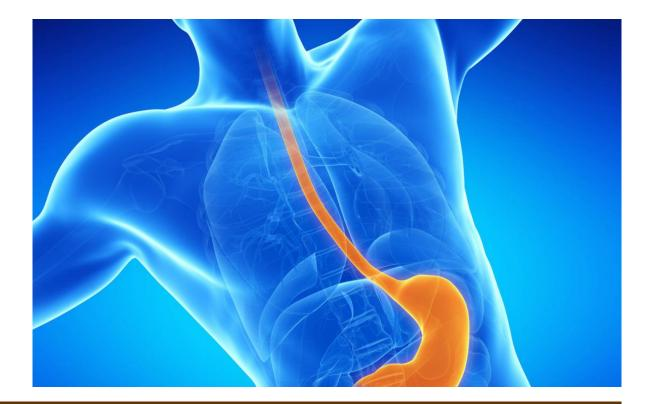

OESOPHAGUS

Anatomy and histology of oesophagus

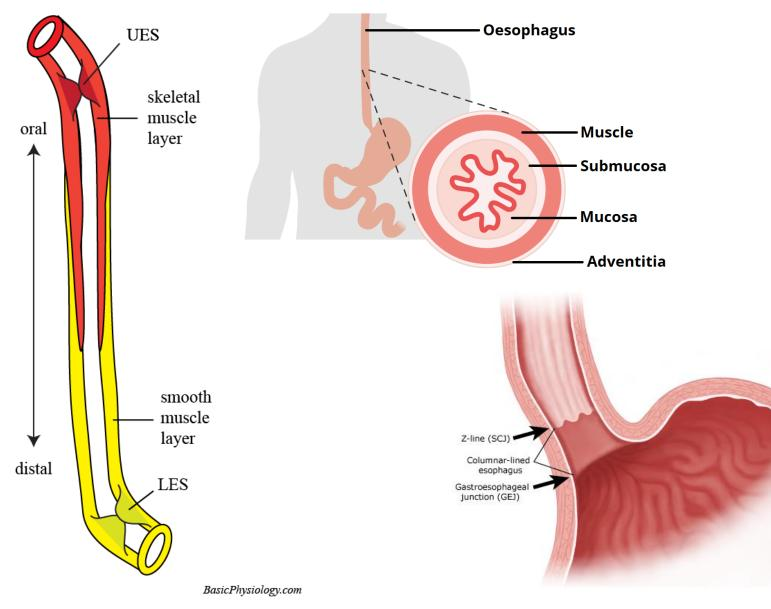

- anatomy and histology
 - upper 1/3 striated muscle
 - upper sphincter (m. cricopharyngeus)
 - bottom 2/3 smooth muscle
 - lower sphincter (smooth muscle)
 - epithelial lining
 - upper 2/3 non-keratinised squamous epithelium
 - squamous carcinoma
 - in a very terminal part cylindrical epithelium
 - adenocarcinoma
 - the squamocolumnar junction (SCJ or Z-line) is the visible line formed by the juxtaposition of squamous and columnar epithelia
 - the gastroesophageal junction (GEJ) is the imaginary line at which the oesophagus ends and the stomach begins

MUNT

MED

Motility of oesophagus

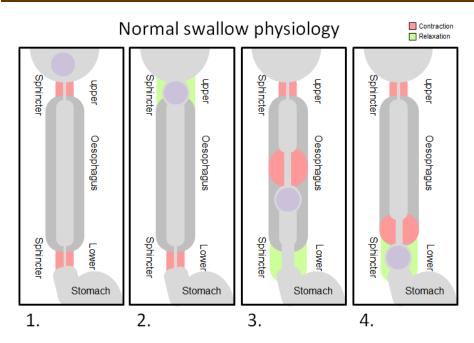

Swallowing

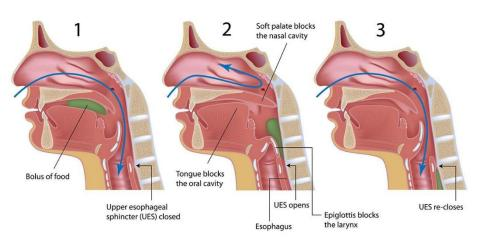

- normal motility = contractions occurring in the oesophagus, which propel the food bolus forward toward the stomach
 - swallowing reflex
 - oral, pharyngeal and oesophageal phase
 - voluntary peristaltics
- high-resolution oesophageal manometry is an examination of the oesophageal motility
 - measuring pressures generated by the oesophageal muscles and the sphincters
 - disorders of motility and swallowing
 - **dysphagia** (oropharyngeal or oesophageal)
 - 1) functional often to liquid or both liquid and solids
 - e.g. scleroderma, amyotrophic lateral sclerosis or vegetative neuropathy in diabetes mellitus, Parkinson's disease, stroke, multiple sclerosis, myasthenia gravis
 - 2) mechanical obstruction very often to solids
 - achalasia, strictures (reflux. esophagitis or irradiation), scleroderma, peptic ulcer, tumours

odynophagia

painful swallowing

globus pharyngeus

 persistent or intermittent non-painful sensation of having a lump or foreign material in the throat }e.g. pill, food bolus,

MED

Disorders of oesoph. motility

- achalasia
 - inability to relax lower oesoph. sphincter + lack of peristaltics
 - due to inborn or acquired impairment of inhibitory neurons of myenteric nerve plexus (Meissneri) and production of nitric oxide (NO) by NO synthase
 - causes idiopathic, neurodegenerative, autoimmune, infection (viral, parasitic)
 - example Chagas disease
 - common in Middle and Latin America
 - affect approx. 15 mil. people
 - 25% of Latin-American population endangered
 - infection by parasite Trypanosoma cruzi
 - incest born
 - acute phase only swelling in the site of bite
 - e.g. periorbitaly
 - chron. stage
 - GIT (megacolon and megaoesophagus)
 - heart (dilated cardiomyopathy)
 - later stages malnutrition and heart failure
 - dementia

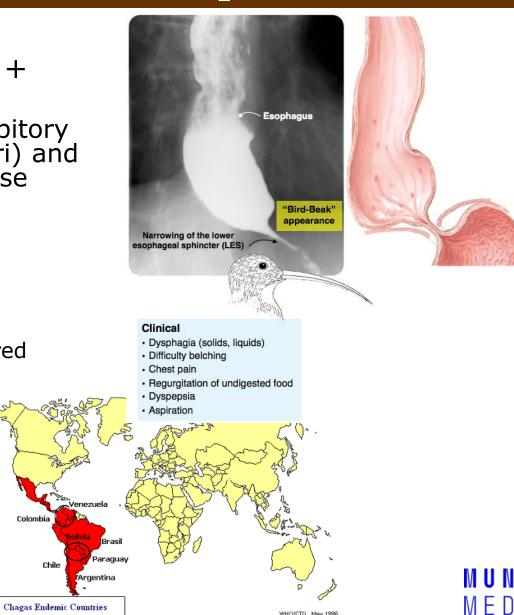

Hiatal hernias

- protrusion (herniation) of the part of the stomach through the opening in the diaphragm into chest cavity (posterior mediastinum)
 - 1) sliding
 - 2) rolling (paraoesophageal)
- risk factors
 - inborn larger diaphragm hiatus
 - obesity
 - increased intraabdominal pressure (e.g. chron. obstipation)
 - gravidity
- complications
 - acute complete herniation
 - gastroesophageal reflux and Barrett's oesophagus

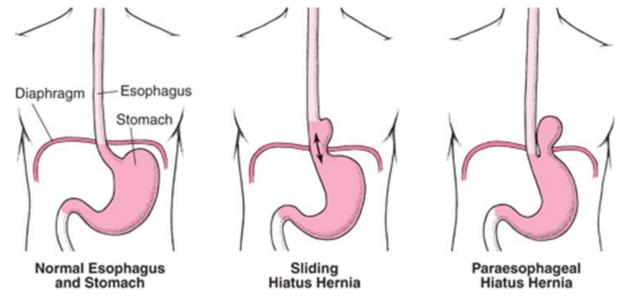

MUNT

MED

Gastroesophageal reflux disease(GERD)

oesophagus

Lower

Intraabdominal

oesophagus

oesophagea

sphincter

anti-reflux barrier •

- lower oesoph. sphincter
- mucosal rugae
- angel between stomach and oesophagus
- oesoph. peristaltics
- GERD = retrograde passage of gastric content up to oesophagus (or further up to mouth and respiratory tract) where it acts . aggressively
 - due to HCl, enzymes proteases (pepsin) and event, bile (when dudodeno-gastric reflux also present)
- occasional reflux appears in healthy ٠ subjects
- risk is substantially higher in the presence • of hiatal hernia
- symptoms (oesoph. reflux disease) •
 - subjective
 - dysphagia
 - heart burn (pyrosis) .
 - abdominal discomfort or pain ٠
 - throat pain
 - objective
 - burping
 - regurgitation
 - risk of aspiration, respiratory infection
 - cough
 - ٠ vomiting
- complications of GER
 - reflux esophagitis
 - ulcers, strictures, bleeding
 - Barrett's oesophagus
 - approx. 10% patients with GER
 - adenocarcinoma

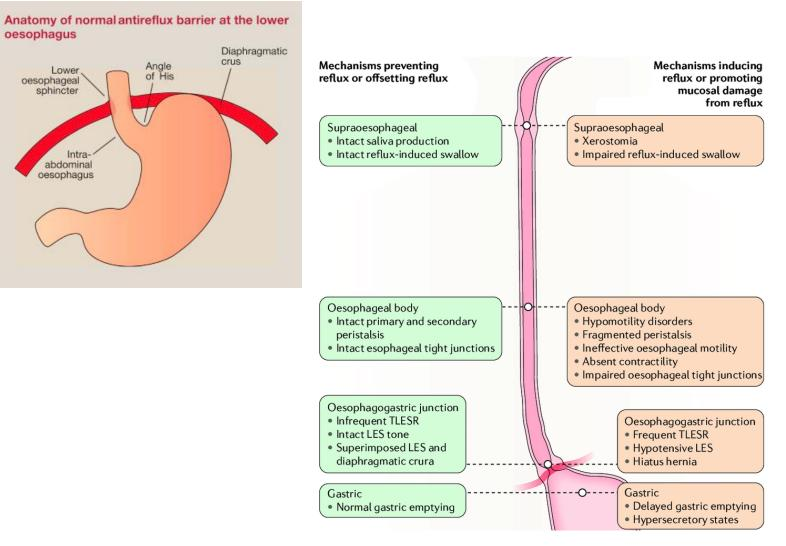

MFD

Barrett's oesophagus

- metaplasia of mucosa in long term GER
 - squamous epithelium changes to cylindrical
- ↑ risk of adenocarcinoma
 - up to 40x higher than in healthy subjects
- pathogenesis not clear
 - suspected error of differentiation of pluripotent stem cells

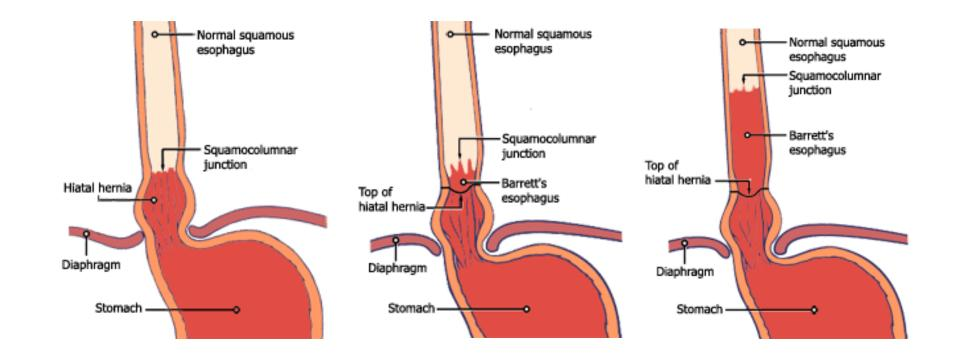

MFD

Barrett's oesophagus

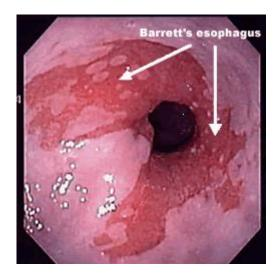

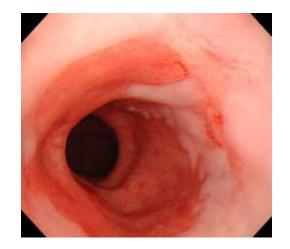

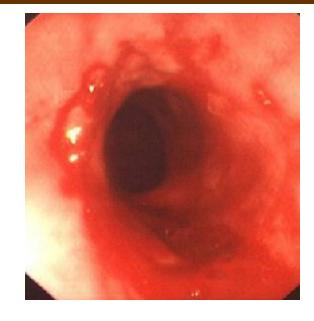

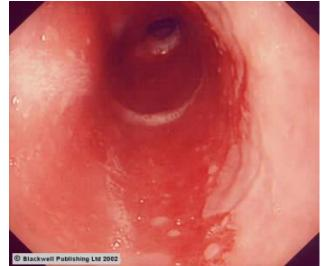

Oesophageal diverticuli

- according to the mechanism of development
 - traction
 - passion
 - combined
- according to localization
 - hypopharyngeal
 - Zenker's (pulsion)
 - false (only mucosa)
 - regurgitation without dysphagia
 - risk of aspiration
 - epibronchial
 - often due to traction by mediastinal lymph node in TBC
 - epiphrenic
 - due to increased intraluminal pressure
 - regurgitation of fluid at night

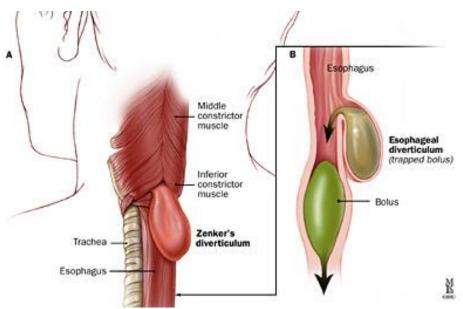

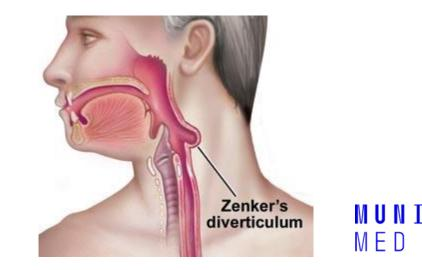

Oesophageal varices

- due to portal hypertension (increased pressure in v. portae)
 - pre-hepatic (congestive heart failure)
 - hepatic (liver cirrhosis)
 - post-hepatic (thrombosis of v. portae)
- blood circumvents liver and enters the syst. circulation (lower v. cava) via
- portocaval anastomoses
- risk of bleeding from superficially located veins

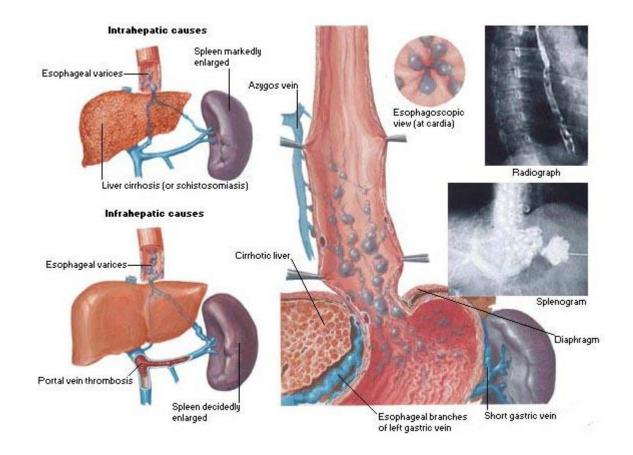

MFD

Tumours of oesophagus

- benign
 - leiomyoma
 - fibroma
 - haemangioma
- malign
 - squamous cell carcinoma
 - adenocarcinoma
 - late complication of chron. GER!!!
 - males > females
 - only 10% of patients survives 5 yrs after diagnosis
 - TNM classification
 - T = tumour (size and depth of invasion)
 - N = lymph nodes (regional and distant)
 - M = metastases (most often liver)

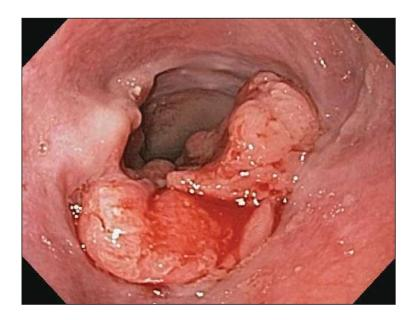



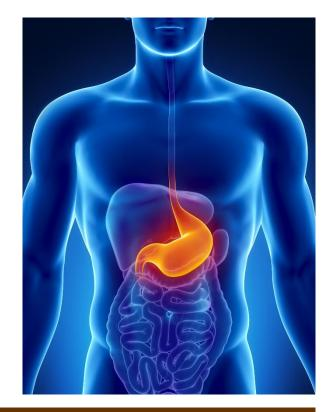

STOMACH

Stomach anatomy, gastric pits and cells

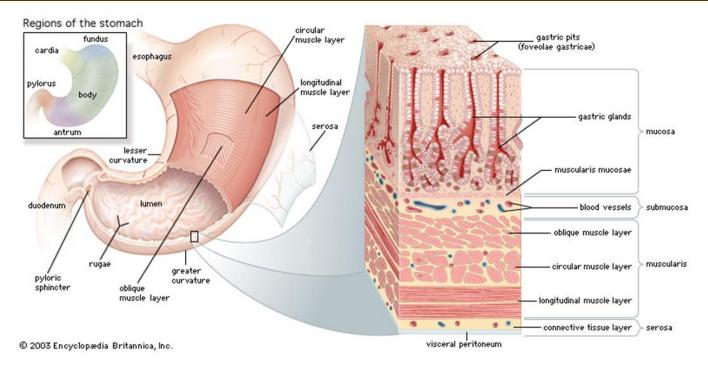

- motoric function
 - reservoir
 - mechanical crushing
 - emptying
- secretion
 - upper 2/3 of stomach contain mainly parietal and chief cells
 - antrum contains mucous and G cells

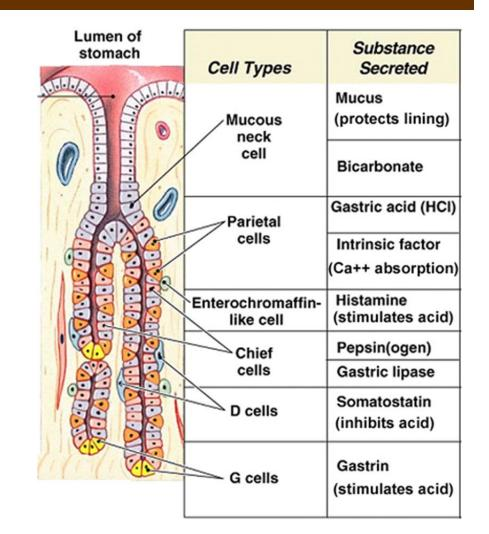

MFD

Cellular anatomy of the stomach

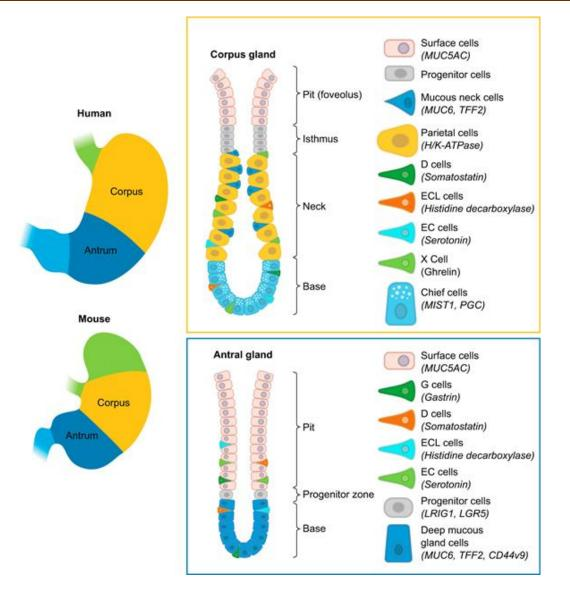

- The human stomach is composed of three distinct regions:
 - the cardia, the corpus, and the antrum
 - (1) gastric cardia resides in the most proximal portion of the human stomach
 - (2) the corpus contains the oxyntic glands that harbor an isthmal progenitor region and contains the majority of acid-secreting parietal cells and pepsinogen-secreting chief cells
 - corpus glands uniquely contain ghrelinsecreting X cells
 - (3) the antrum with antral glands that are predominantly mucus secreting glands and uniquely harbor the gastrin expressing G cells
 - in the human stomach, the antrum contains a mix of oxyntic and antral glands; however, the oxyntic-type glands in the antrum have significantly fewer chief cells and parietal cells compared with corpus glands

 $M \in D$

Gastric juice secretion (and its composition)

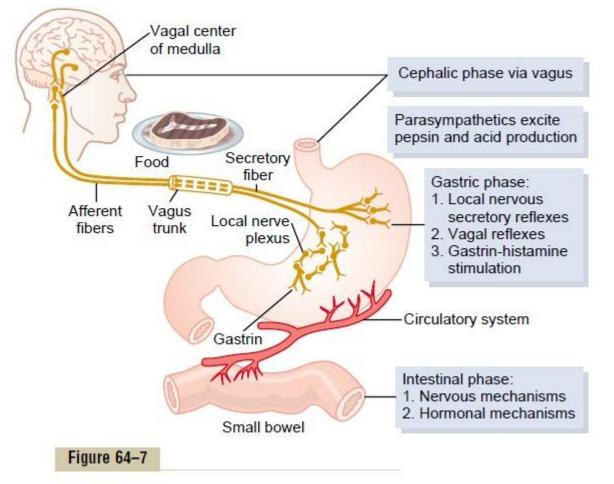

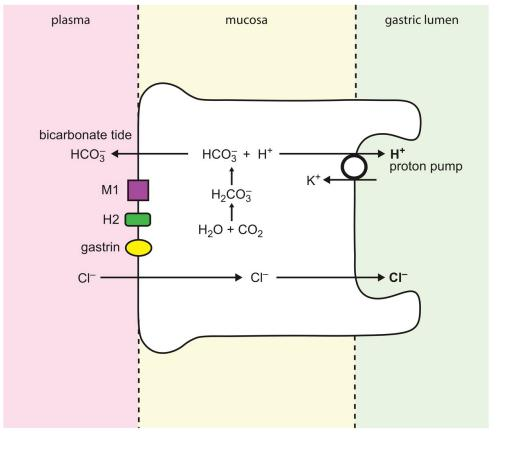

Phases of gastric secretion and their regulation.

Regulation of gastric acid secretion

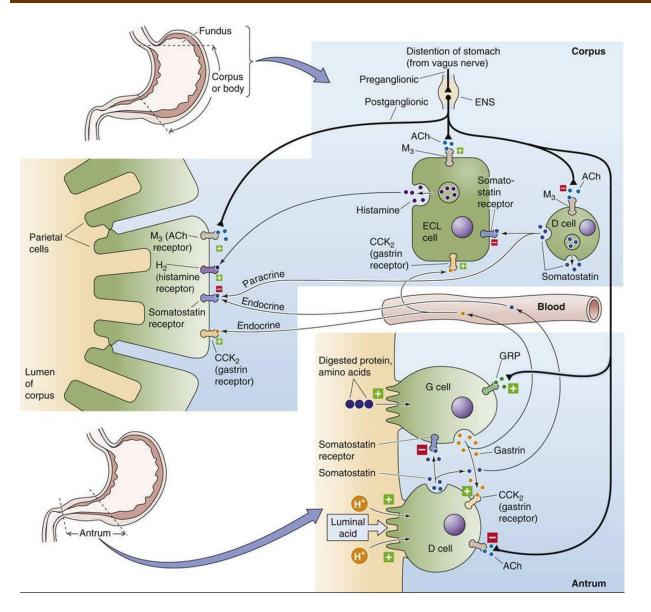

- In the corpus of the stomach, the vagus nerve not only stimulates the parietal cell directly by releasing ACh, it also stimulates both ECL and D cells
 - vagal stimulation of the ECL cells enhances gastric acid secretion via increased histamine release
 - vagal stimulation of the D cells also promotes gastric acid secretion by inhibiting the release of somatostatin, which would otherwise inhibit—by paracrine mechanisms—the release of histamine from ECL cells and the secretion of acid by parietal cells
- In the antrum of the stomach, the vagus nerve stimulates both G cells and D cells
 - vagus stimulates the G cells via GRP, promoting gastrin release
 - gastrin promotes gastric acid secretion by two endocrine mechanisms: directly via the parietal cell and indirectly via the ECL cell, which releases histamine
 - products of ongoing protein digestion (i.e., peptides and amino acids) directly stimulate the G cells to release gastrin, which stimulates gastric acid secretion (positive feedback)
 - vagal stimulation of D cells via ACh inhibits the release of somatostatin, which would otherwise inhibit—by paracrine mechanisms—the release of gastrin from G cells and—by an endocrine mechanism—acid secretion by parietal cells
- decreasing pH (increasing luminal H+) directly stimulates the D cells to release somatostatin, which gradually inhibits gastrin release from the G cells, thereby reducing gastric acid secretion (negative feedback)

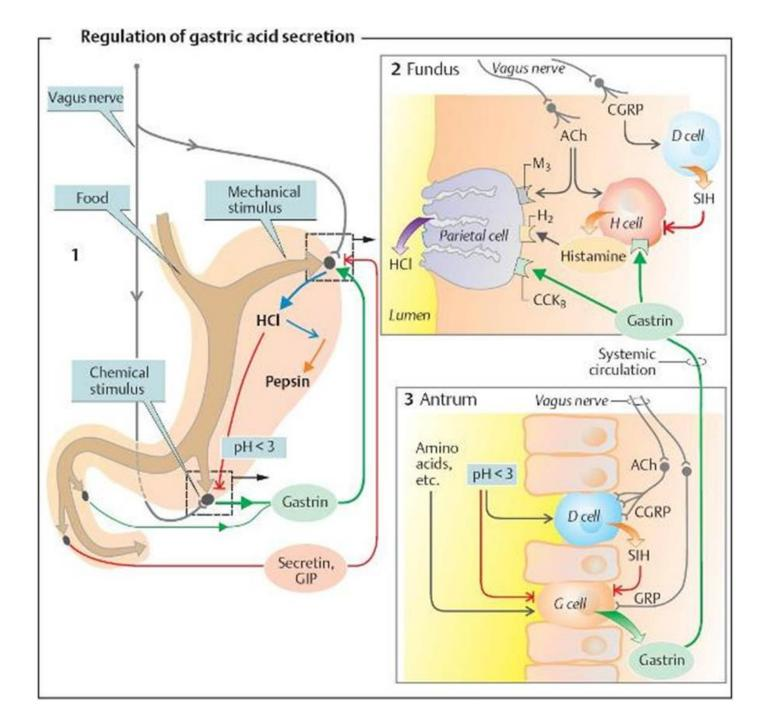

Important role of prostaglandins in the regulation of gastric juice production!!!

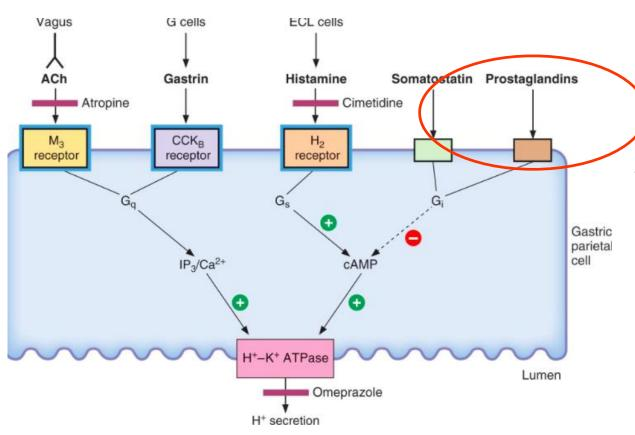

- Prostaglandins (PGE2 and PGI2) are found in high concentration in the gastric mucosa and gastric juice
 - prostaglandins inhibit acid secretion
 - stimulate mucus and bicarbonate secretion
 - maintain mucosal blood flow
 - and provide dramatic protection against a wide variety of agents which cause acute mucosal damage
 - pharmacological inhibition of COX1 therefore affects gastric mucosa in a negative way

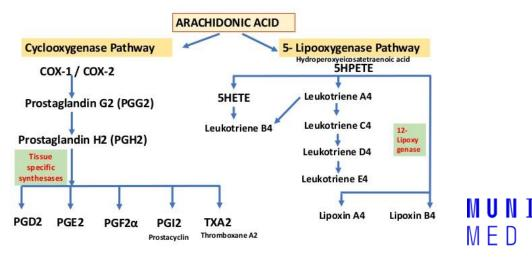

Disorders of gastric motility

- vomiting reflex (emesis)
 - reflex act leading to expulsion of gastric content by mouth
- initiated from emetic centre in reticular formation in oblongate medulla
 - in proximity of respiratory and vasomotor and salivation centres
 - therefore increased heart frequency and salivation
- act of vomiting
 - deep inspirium followed
 - closure of glottis
 - contraction of diaphragm, abdominal and chest muscles (i.e. increase of intra-abdominal and intra-thoracic pressure)
 - contraction of pylorus and duodenum and vice versa relaxation of stomach and lower oesoph. sphincter
 - stomach has obviously a passive role, everything is due to increased intraabdominal pressure
- vomiting is usually preceded by nausea
 - sensoric stimuli (sight, smell, taste)
 - distension of stomach, slow emptying, gastritis
 - irritation of vestibular apparatus
 - pain
- vomiting of central origin
 - meningitides, head trauma, tumours, epilepsy
 - usually without nausea

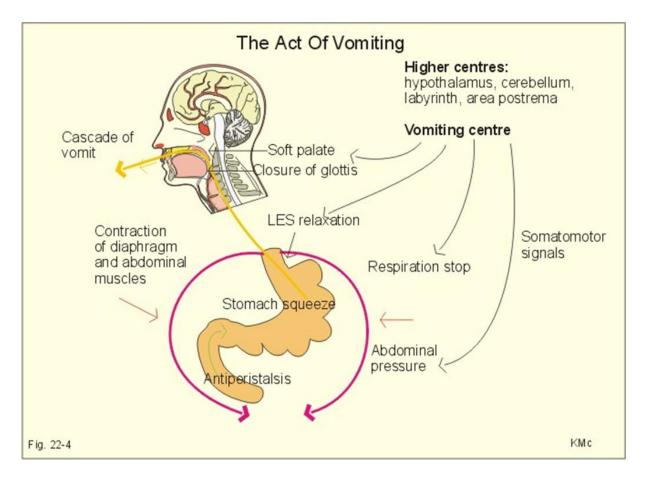

Gastritis

- acute
 - stress (\rightarrow Cushing ulcer)
 - trauma, burns, after surgery
 - shock
 - infectious
 - post-radiation
 - alcohol
 - corrosive
 - systemic infection
 - bacterial and viral
 - uraemia
 - alimentary intoxication
- chronic
 - type A autoimmune (\rightarrow atrophic gastritis)
 - type B bacterial (infectious)
 - inflammation of antrum due to H. pylori infection (without achlorhydria and ↑ gastrin)

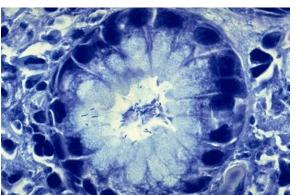



MED

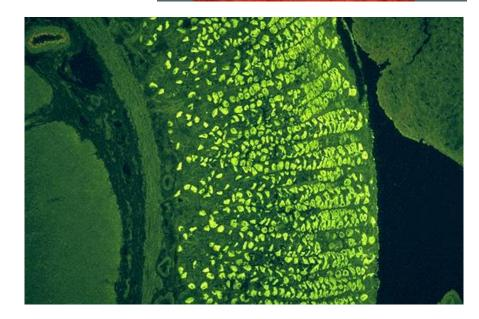

Autoimmune/atrophic gastritis (A-type)

- destruction of mainly parietal cells by cytotoxic T-lymphocytes
 - compensatory 1 gastrin
- antibodies against
 - intrinsic factor (IF) and complexes IF/B12
 - Na/K-ATPase
 - carbonic anhydrase
 - gastrin receptor
- consequences
 - achlorhydria leading to sideropenic anaemia
 - later megaloblastic (pernicious) anaemia
 - the liver stores of B12 are much larger than those of iron
 - pre-cancer state

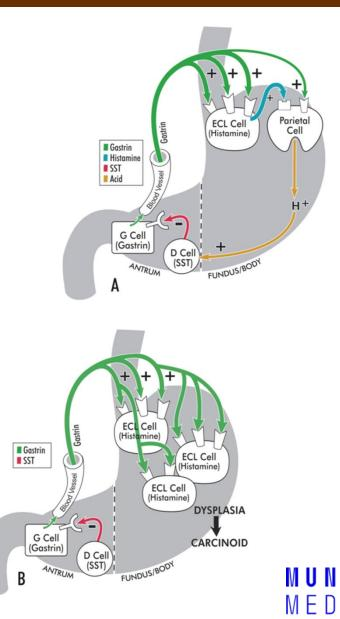

Normal mechanisms and defects of B₁₂ absorption

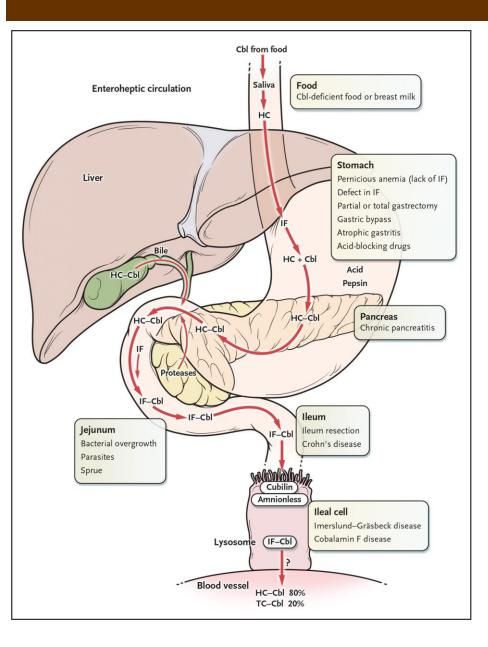

- The vitamin B₁₂ (Cbl) released from food protein by peptic action is bound to haptocorrin (HC, also commonly known as the R-protein, or the R-factor) produced by the salivary glands of the oral cavity in response to ingestion of food
- CbI-HC complexes are formed in the stomach and travel to the duodenum, where pancreatic proteases digest the HC, releasing CbI to bind to intrinsic factor (IF)
 - !!! B12 is structurally very sensitive to the hydrochloric acid found in the stomach secretions, and easily denatures in that environment before it has a chance to be absorbed by the small intestine
- The IF-Cbl complex binds to a specific receptor in the distal ileum (the cubilinmegalin receptor) and is internalized, eventually released from lysosomes, and transported into the blood
- Both HC and transcobalamin (TC) bind Cbl in the circulation, although the latter is the cellular delivery protein

MFD

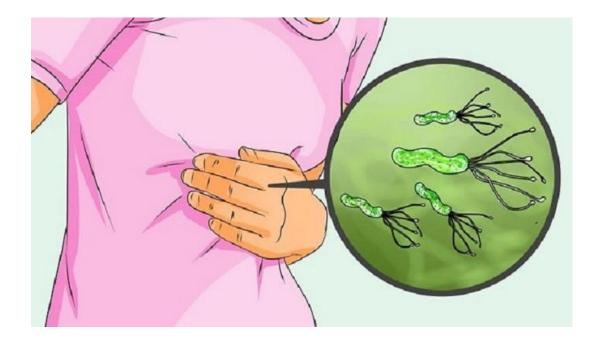

PEPTIC ULCER

The gastric mucosal barrier

- property of the stomach that allows it to safely contain the gastric acid required for digestion
- the barrier consists of three protective components
 - (1) a compact epithelial cell lining
 - cells in the epithelium of the stomach are bound by tight junctions that repel harsh fluids that may injure the stomach lining
 - very high regenerative capacity
 - (2) a special **mucus** covering, derived from mucus secreted by surface epithelial cells and foveolar cells
 - this insoluble mucus forms a protective gel-like coating over the entire surface of the gastric mucosa
 - the mucus protects the gastric mucosa from autodigestion by e.g. pepsin and from erosion by acids and other caustic materials that are ingested
 - (3) **bicarbonate ions** secreted by the surface epithelial cells
 - the bicarbonate ions diffuse into the mucus (and gastric circulation) and act to neutralize harsh acids

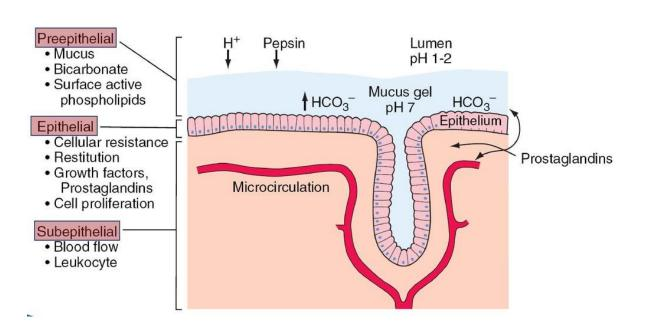

MED

Components involved in providing gastroduodenal mucosal defense and repair

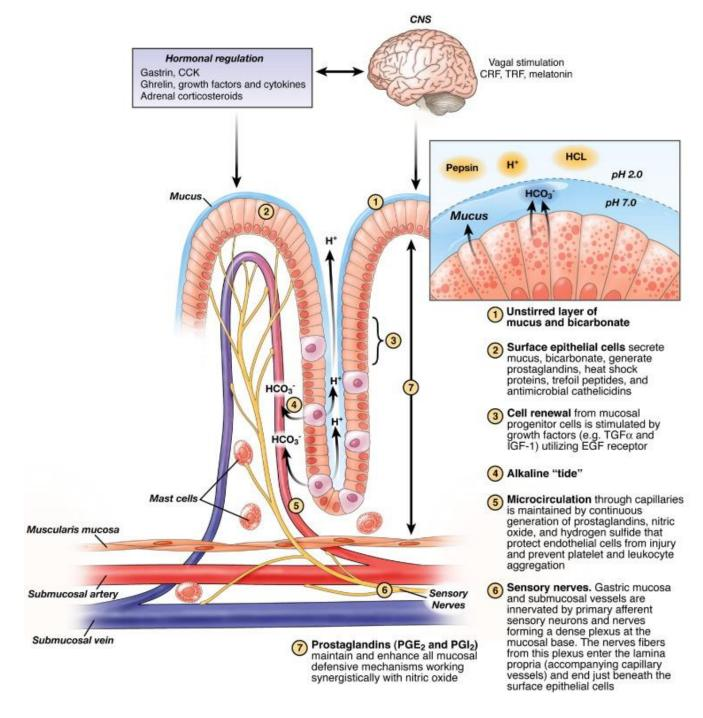

Peptic ulcer

- historically hyperacidity was the main etiologic factor blamed
 - but the true hyperacidity is present only in few cases (gastrinoma Zollinger-Ellison syndrome)
 - tumour arising from gastrin producing cells of pancreas
- localization in dist. part of oesophagus (in GERD), stomach, duodenum and event. prox. part of jejunum
- extent/severity
 - ulcer = mucosal defect penetrating muscularis mucosae
 - erosion = defect limited only to mucous
- complications of pept. ulcer
 - bleeding
 - perforation
 - air in the peritoneal cavity (pneumoperitoneum)
 - penetration
 - stricture

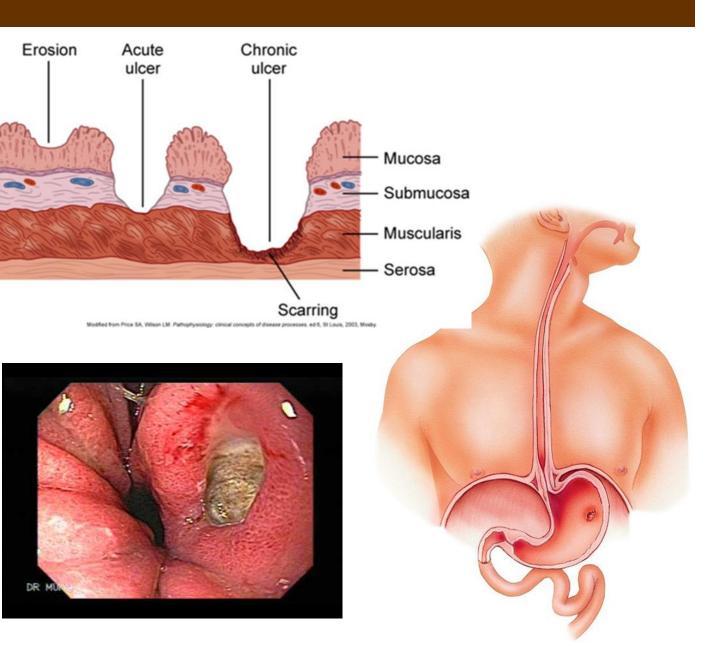

Pneumoperitoneum

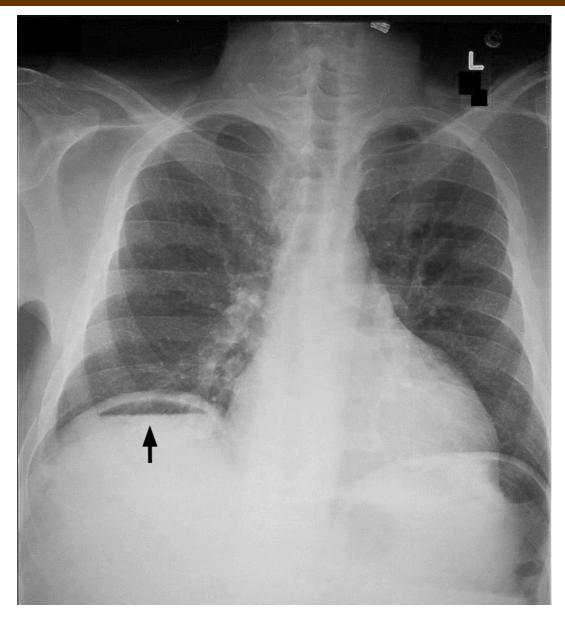

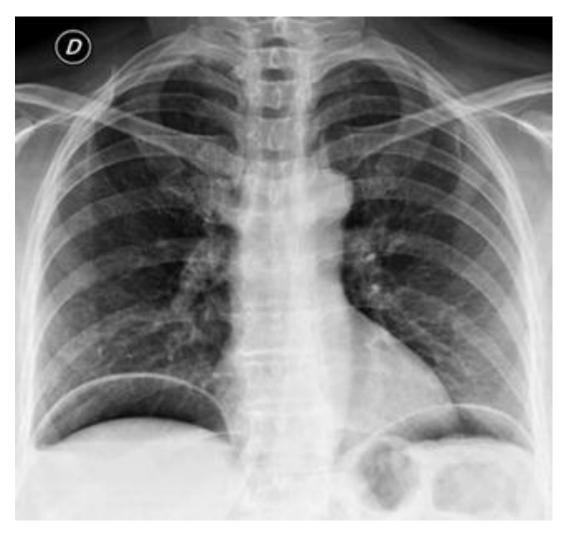

Pathophysiology of peptic ulcer

- disease is always a consequence of dysbalance between aggressive and protective factors (i.e. fall in mucosal defence)
- fall in mucosal protection/defence
 - decreased mucosal blood flow
 - e.g. stress or shock (burns!), high ICP (Cushing ulcer)
 - drugs COX1 or phospholipase A inhibitors
 - NSAIDs
 - corticosteroids
 - dysmotility
 - delayed gastric emptying for gastric ulcer
 - accelerated emptying of stomach fro duodenal ulcer
 - impaired epithelial restitution
 - impaired prostaglandin synthesis
- aggressive factors
 - hyperacidity ([†]HCl)
 - habitually increased secretion of parietal cells interindividual variability in
 - basal secretion
 - number
 - sensitivity to histamine or gastrin
 - ↑ pepsin
 - bile (in duodenal-gastric reflux)
 - alcohol, nicotine, caffeine
 - Helicobacter pylori

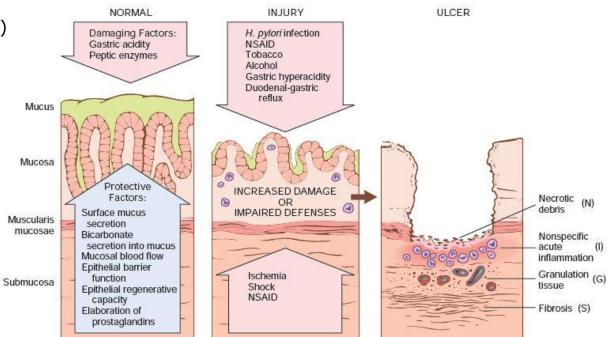

MFD

Helicobacter pylori

- successful human microbial pathogen
 - infects >20% of population (some estimate >50%)
- pathogenicity is determined by
 - host factors as well as
 - variation among H. pylori strains
 - clinical outcomes
 - chronic gastritis type B dyspepsia (~ 50% patients positive for H. pylori)
 - gastric ulcer (~75% patients positive for H. pylori)
 - duodenal ulcer (~ 90% patients positive for H. pylori)
 - asymptomatic (~ 20% healthy positive for H. pylori)
 - its contribution to the development of gastric carcinoma is debated
- H. pylori is G-negative, nonsporing curvilinear bacillus
 - its genome encodes 1500 proteins incl. enzymes (e.g. urease, phospholipase), adhesive proteins, exotoxins (e.g. VacA), proinflammatory mediators (e.g. CagA)
 - the genome of *H. pylori* changes continuously during chronic colonization of an individual host by importing small pieces of foreign DNA from other *H. pylori* strains during persistent or transient mixed infections
- H. pylori causes gastritis by 2 ways :
 - direct injury of gastric epithelial cells
 - encapsulated flagellum enables H. pylori to move quickly in acidic surface and penetrate to the deeper layers (higher pH)
 - produces urease (and thus NH3) = local neutralization of HCl
 - produces proteases and phospholipases = destruction of mucus
 - produces catalase = resistance to phagocytosis
 - stimulating production of
 - HCl (by the action on G-cells in the antrum) and activation of proton pump
 - exotoxins (such as VacA \rightarrow cytochrome C release from mitochondria \rightarrow apoprotsis)
 - pro-inflammatory mediadotrs (CagA) inducing proinflammatory cytokines (IL 1β and TNF)
- mechanisms of action and resistance to acid environment
- H. pylori does not penetrate through epithelium \rightarrow minimal or none systemic immune reaction
 - IgA antibodies

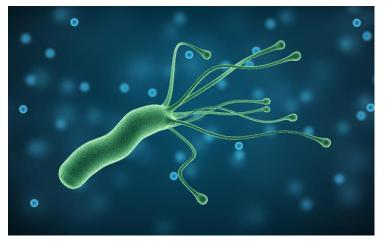

 $M \vdash D$

Pathogenesis of H. pylori

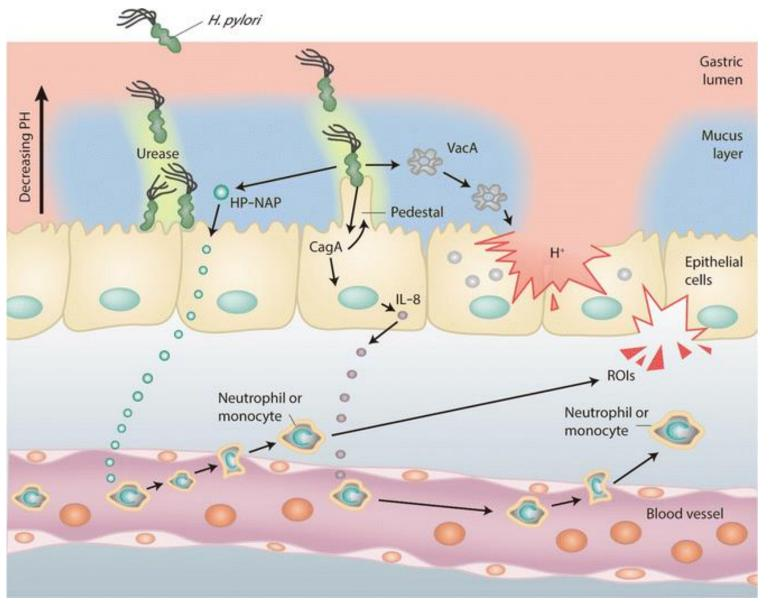

- H. pylori moves in the viscous mucin layer via flagella
- the urease activity enables production of ammonia from endogenous urea that buffers gastric acid in the immediate vicinity of organism
 - expresses of bacterial adhesins that enhances the bacterial adherence to foveolar cells
 - expression of bacterial toxins
 - Cag A (Cytotoxin associated gene A protein)
 - alters signalling pathway, alters the cytoskeletal rearrangement and alters the tight junctions between the cells
 - Vac A (Vacuolating cytotoxin gene A protein)
 - causes formation of vacuoles in the cells, induces apoptosis, causes disruption of epithelial junctions and blocks the T cells response

MUNT

MED

Symptoms of gastric vs. duodenal ulcer

• stomach

- etiologically more often contribution of loss of barrier function rather than true hyperacidity
 - chron. gastritis type B
 - duodenogastric reflux
 - drugs
- older people
- painful soon after the onset of eating
 - avoiding eating, patients often put on weight
- duodenum
 - protection of duodenum weak
 - Brunner's glands secreting alkalic mucus
 - coordinated peristaltics mixing gastric content with pancreatic and biliary juices which then acidic content
 - etiologically more often hyperacidity and infection by H. pylori
 - genetic effects
 - often blood group 0
 - HLA-B5
 - younger people
 - neurotics (faster gastric motility)
 - painful later after meal
 - relieved by food
 - seasonal manifestation

Clinical comparison of Gastric ulcer and Duodenal ulcer	
Gastric Ulcer	Duodenal Ulcer
Occur in the stomach	Occur in the duodenum
Epigastric pain 1-2 hours after eating	 Epigastric pain 2-5 hours after eating
Can cause hematemesis or melena	Can cause melena or hematochezia
 Heart burn, chest discomfort and early satiety are commonly seen 	Heart burn, chest discomfort are less common but may be seen
Can cause gastric carcinoma (mostly in the elderly)	 Pain may awaken patient during the night

 $M \vdash L$

Detection of H. pylori

- invasive by biopsy during gastroscopy
 - light microscopy
 - PCR
 - cultivation
 - intravital microscopy
 - urea test
- non-invasive
 - aspiration of gastric juice by nasogastric tube with subsequent PCR
 - PCR from stool
 - urea breath test



