

Lecture 9

Nerve tissue

- Nerve tissue
- Neuron
- Synapse
- Neuroglia
- Nerve
- Saltatory signal propagation
- Development of nerve tissue
- Nerve regeneration

Brno, April 2022

Nerve tissue – general 1

Controls and integrates all body activities within limits that maintain life

Key functions

- **sensing** changes with sensory receptors
- **interpreting** and remembering those changes
- **reacting** to those changes with effectors



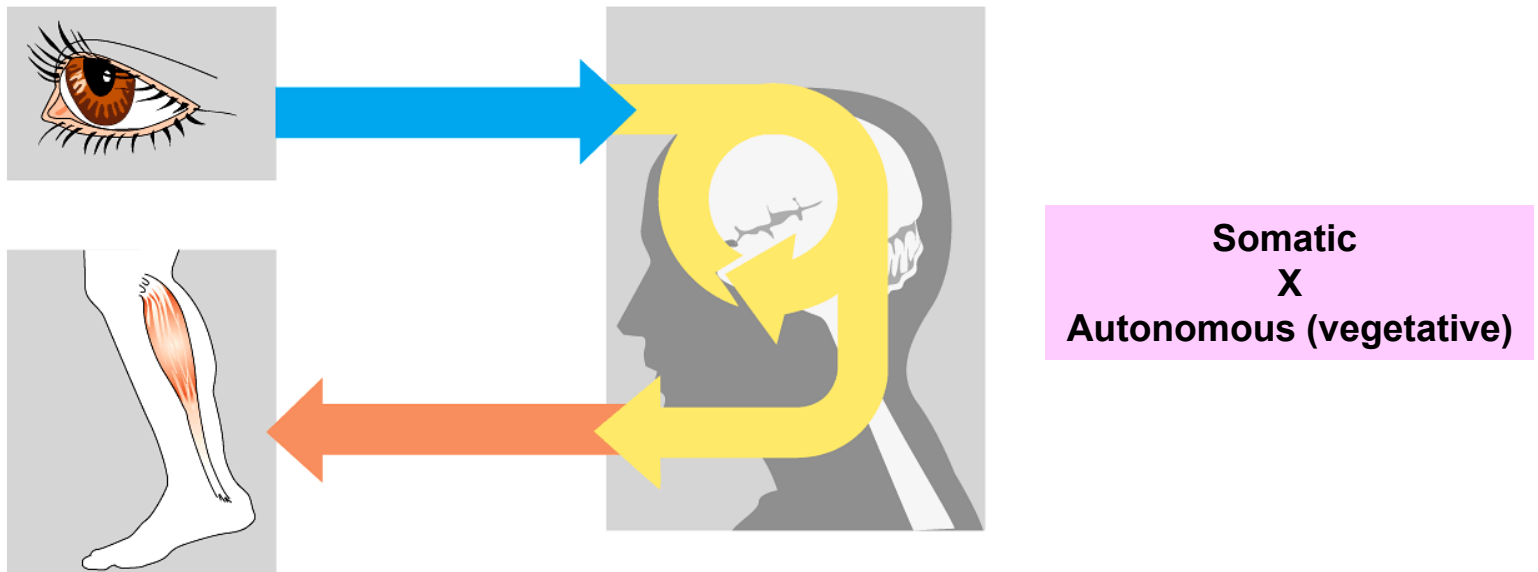

Anatomical organization of nervous system 1

Central nervous system - CNS

Definition:

Unpaired, bilaterally symmetrical structures extending along the longitudinal axis of the midsagittal plane of the body.

Structures arising directly from the neural tube.

Includes:

- Brain
- Spinal cord

Peripheral nervous system - PNS

Definition:

Made up of transmission pathways carrying information between the CNS and external/internal environments.

Afferent (sensory) pathways:

Carry information to the CNS.

Efferent (motor) pathways:

Carry information from the CNS.

Includes:

- Cranial nerves (12 pairs)
- Spinal nerves (31 pairs)
- Peripheral nerves
- Ganglia

Anatomical organization of nervous system 2



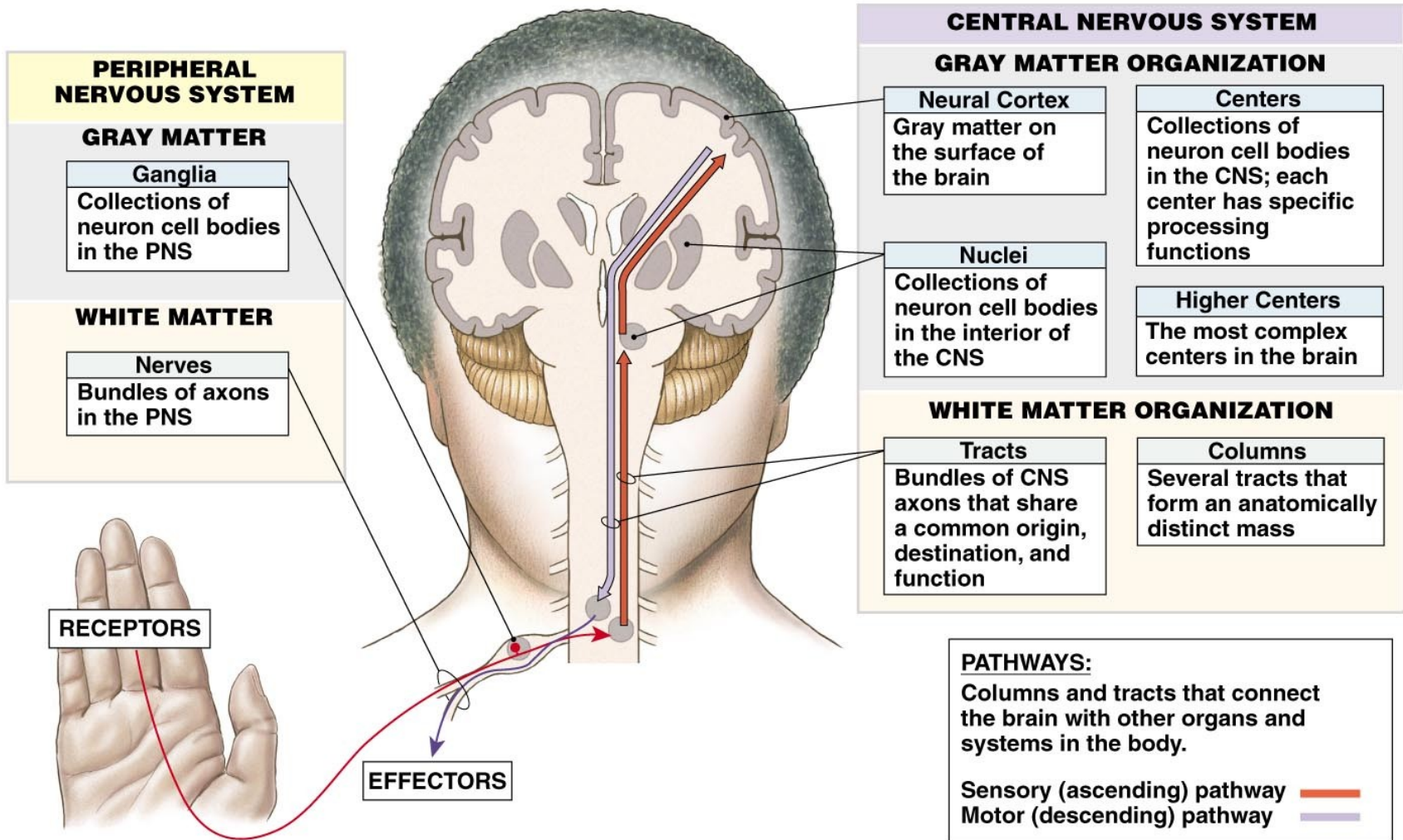

Nerve tissue – General – Neuron 1

Nervous tissue is made up of **just 2 types of cells**:

- **Neurons**
- **Neuroglia - glial cells** (supporting cells)
- Neurons are the basic functional units of nervous tissue.
- They are highly specialized to transmit nerve impulses.





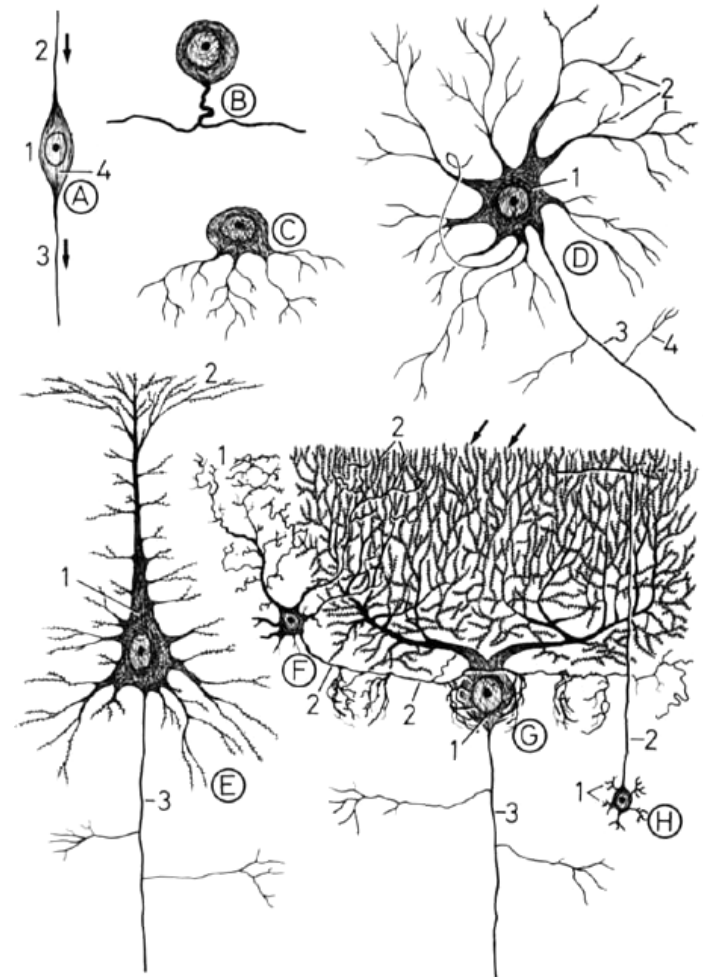

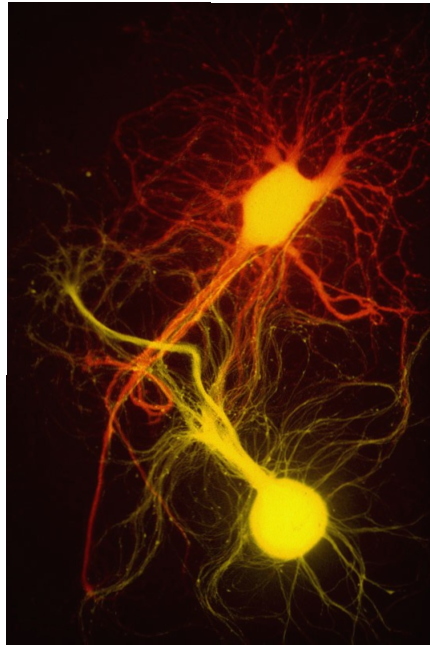

Neuron 2



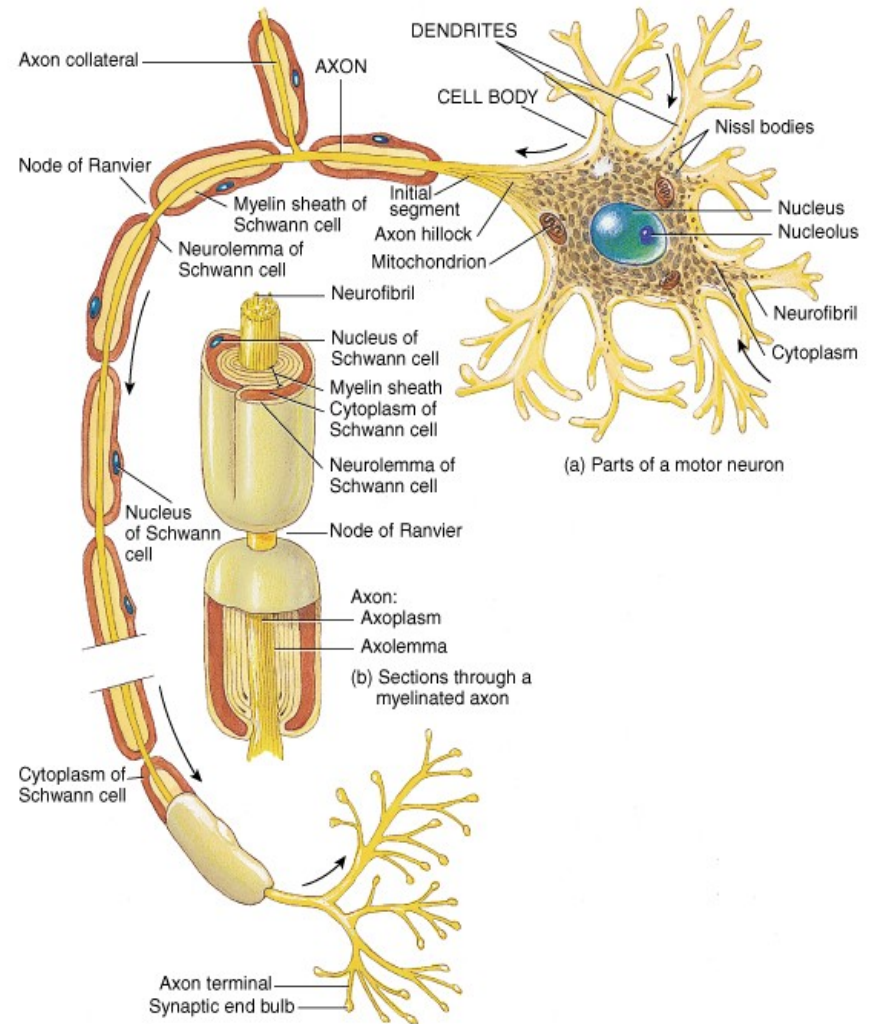

1. **Perikaryon (neurocyte)**
2. **Processes:**
(one-way signal conduction)
 - **axon**
(always only one; centrifugal conduction)
 - **dendrit(es)**
(centripetal conduction)

Neuron 3 - Perikaryon

Position:

CNS – grey matter

PNS – ganglia

Shape:

pyramidal, spherical, ovoid, pear-shaped

Size:

5 to 150 μm

Organelles:

- Nucleus – large + pale + prominent nucleoli
- Nissl substance – rough ER
- Neurofibrils (neurofilaments + neurotubules + actin)
- Lipofuscin pigment clumps



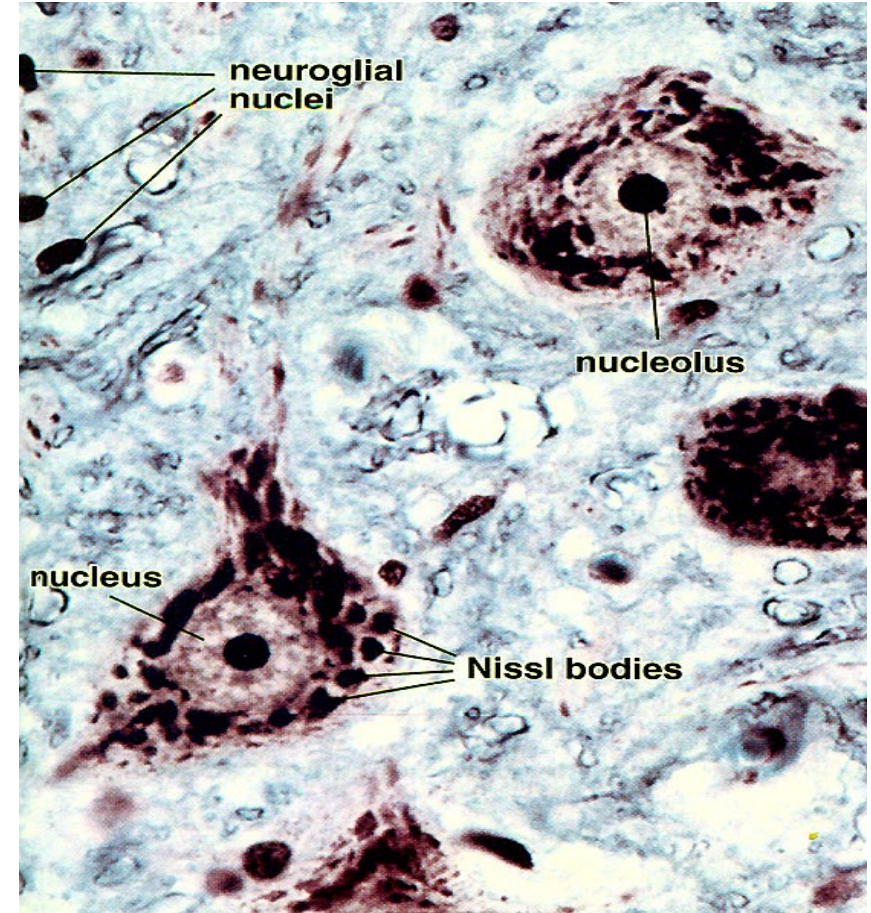

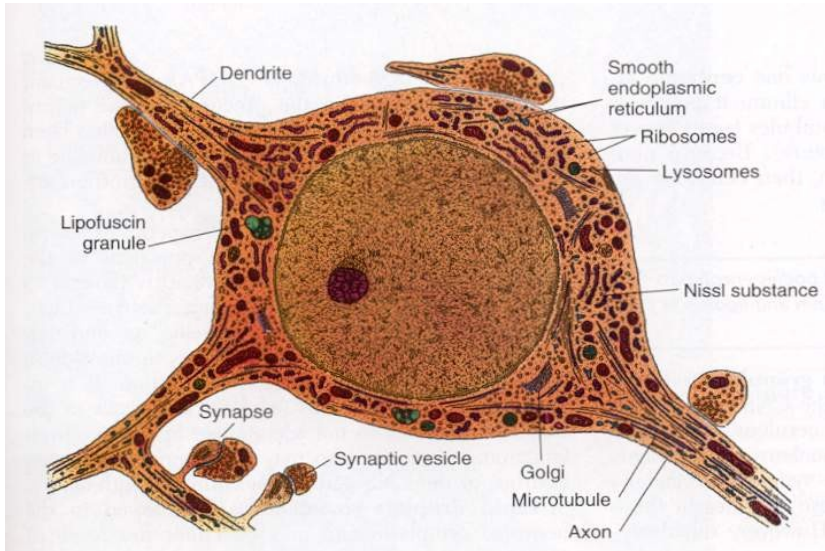

Neuron 4 - Perikaryon

Nissl substance in TEM

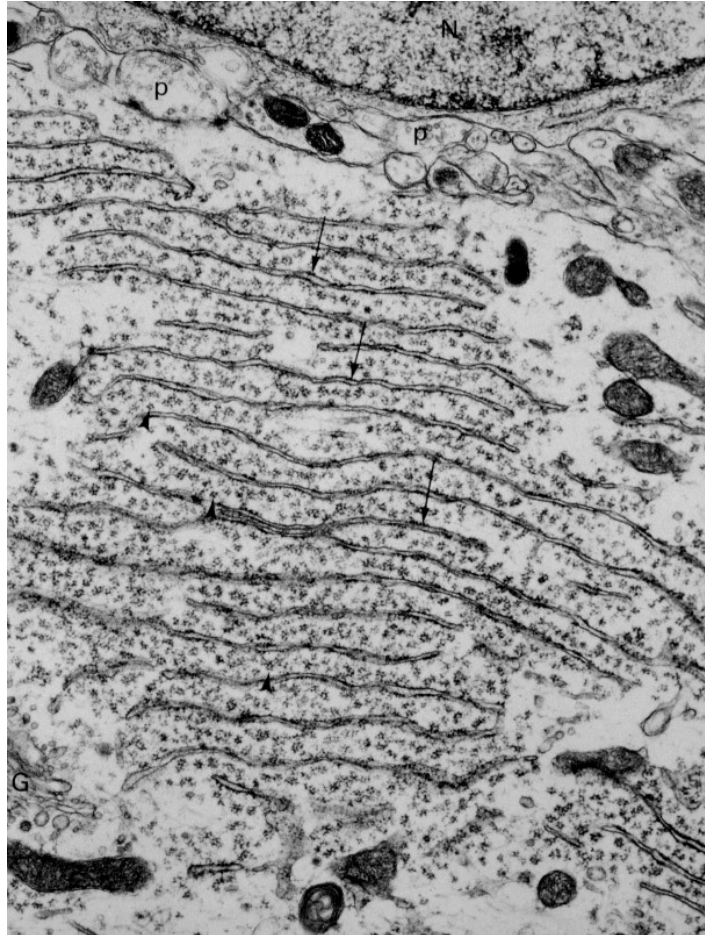

Neuron 5 - Perikaryon



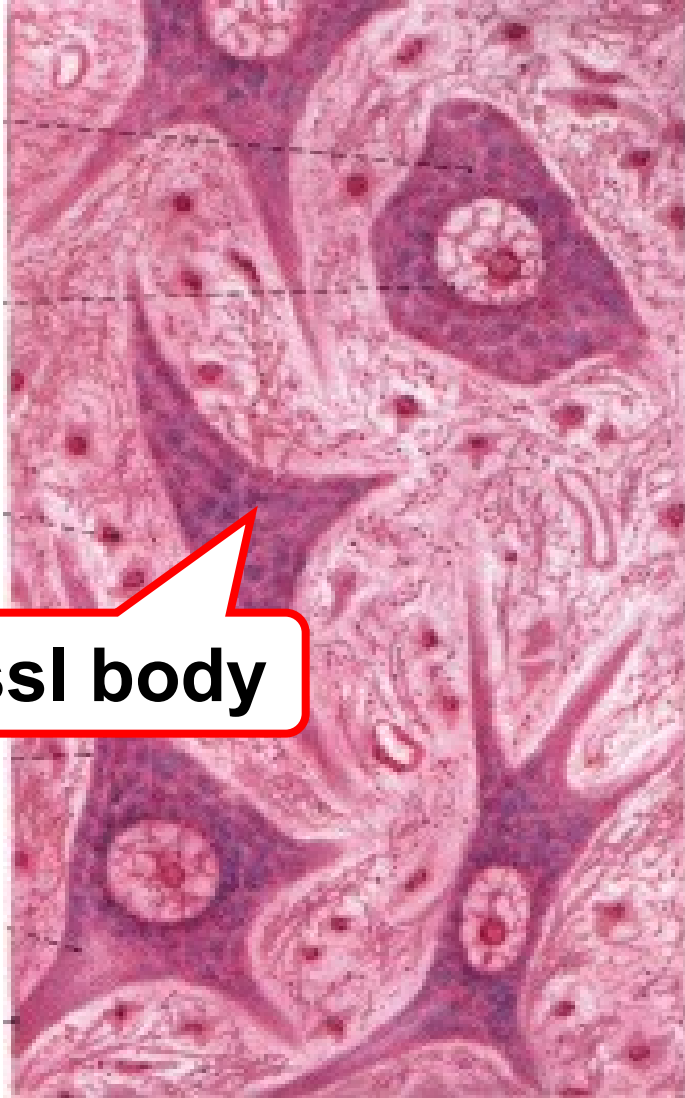

Nissl body

H-E stains



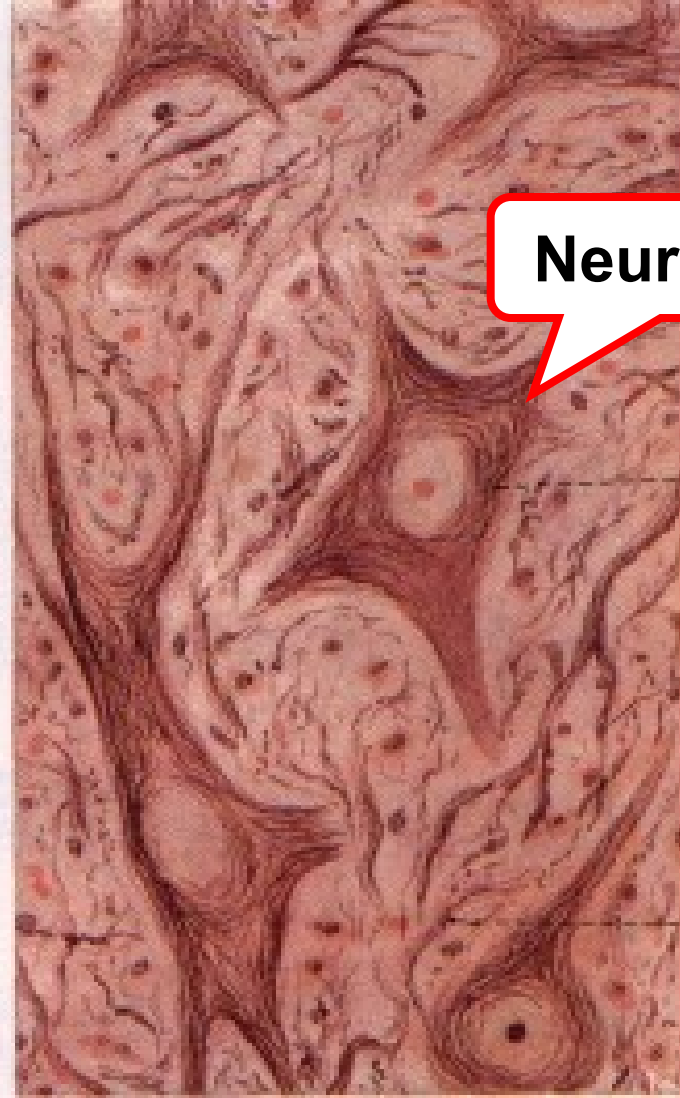

Neurofibril

Silver nitrate

Neuron 6 - Perikaryon



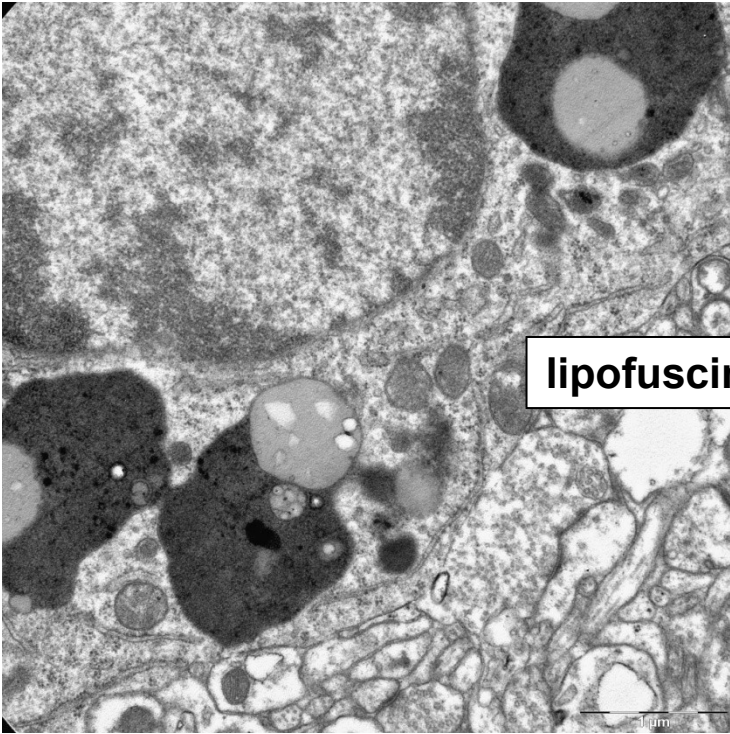

lipofuscin granules



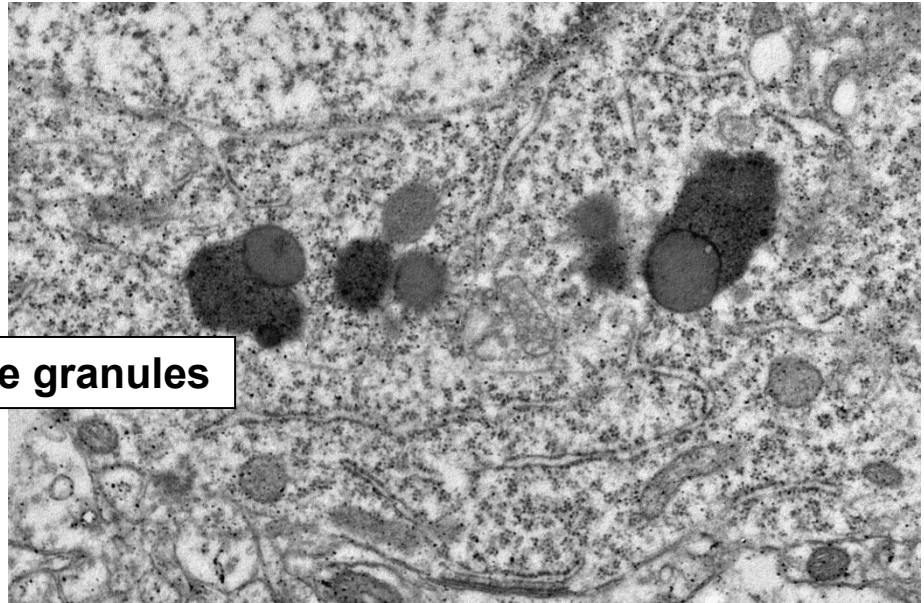

**Cilium derived from
unused centriole**



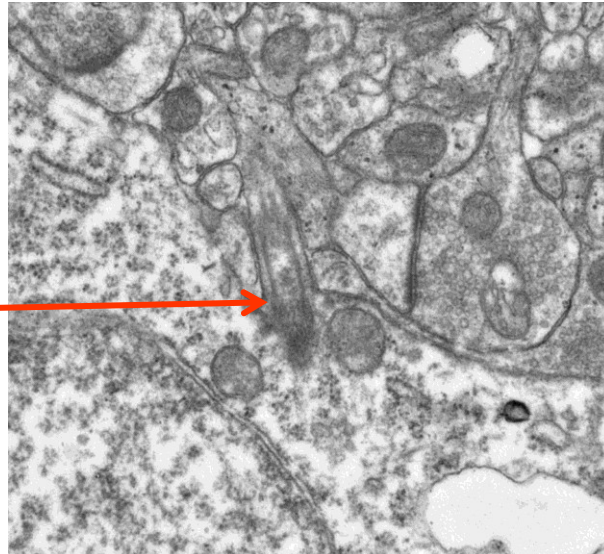

Neuron 7 – Neurites / Processes



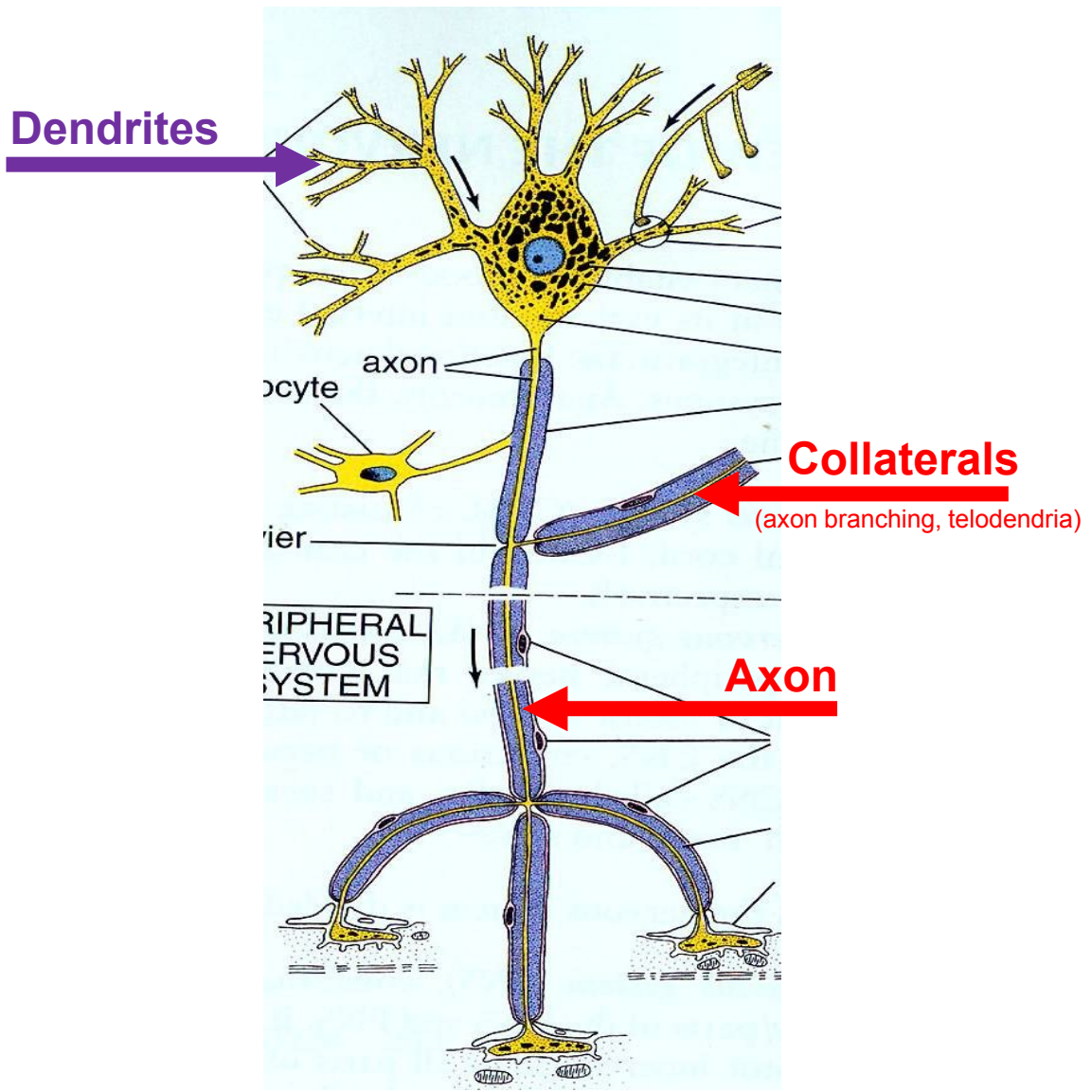

Neuron 7 – Neurites / Processes

Dendrites

- Conducts impulses **towards the cell body**
- Typically **short, highly branched & unmyelinated**
- Surfaces specialized for contact with other neurons
- Contains **neurofibrils & Nissl bodies**
- Receptive surface for synaptic junctions
- Contain **MAP-2** (distinction from axon)
- Tens of thousands of synapses on large dendrites
- **Dendritic spines** located on surface of some dendrites
- Spines diminish with age and poor nutrition



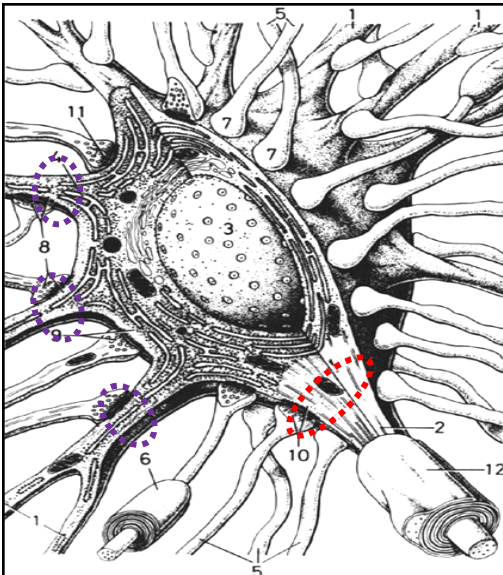

Axon (nerve fiber)

- 1 axon projects from cell body at axon hillock
- **Axon hillock** - pyramid shaped region of the soma that is **devoid of RER**
- Some axons are up to **100 cm**
- **Initial segment = Spike trigger zone** (a portion of axon from its origin to the beginning of myelin sheath)
- **At spike trigger zone** trigger zone summation of excitatory and inhibitory impulses occurred
- Collateral branches, Terminal arbor
- **Myelinated** or **Unmyelinated**
- Conduct impulses **away from cell body**
- Swollen tips called **synaptic knob (terminal button)** contain **synaptic vesicles** filled with neurotransmitters
- Cell membrane = **axolemma**
- Cytoplasm = **axoplasm**

White matter: areas of myelinated axons

Gray matter: areas of unmyelinated axons, cell bodies, and dendrites

Neuron 8 – Neurites / Processes



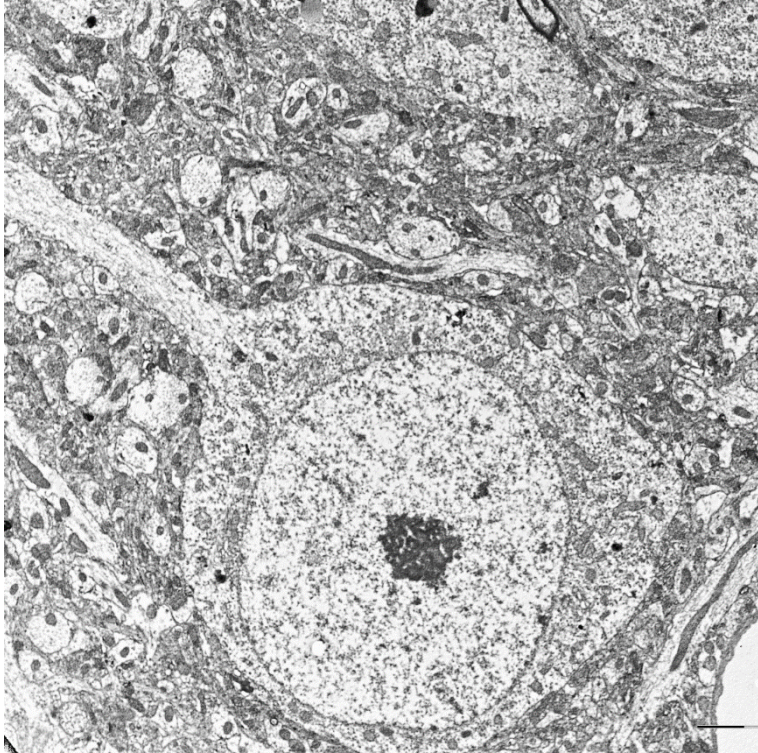

Neuron in TEM



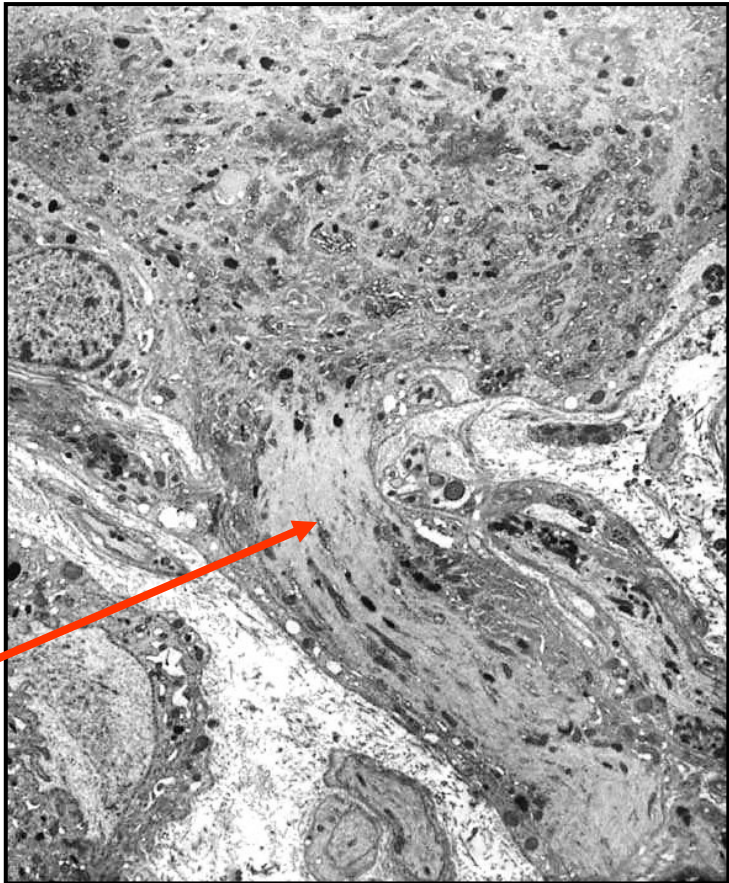

Axon hilloc



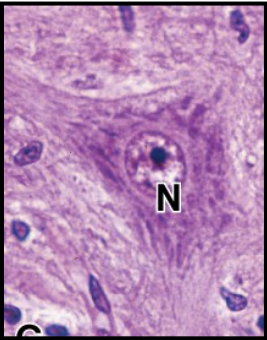

Neuron 9 – Axonal transport



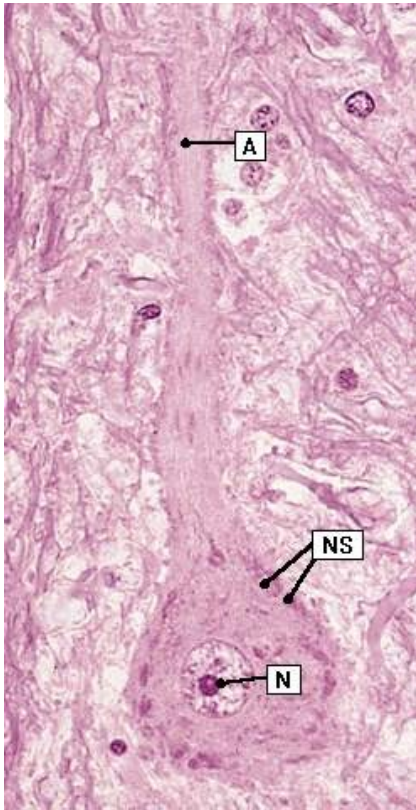

Why?

many proteins made in soma must be transported to axon and axon terminal to repair axolemma, serve as gated ion channel proteins, as enzymes or neurotransmitters

How?

axonal transport – two-way passage of proteins, organelles, and other material along an axon

- **anterograde transport** – movement down the axon away from soma (dynein)
- **retrograde transport** – movement up the axon toward the soma (kinesin)

- **Slow transport:** 1-5 mm/day
- **Fast transport:** 200-400 mm/day

Nerve tissue – Neuropil 1

All the material filling space among the bodies of neurons and glial cells + ECM



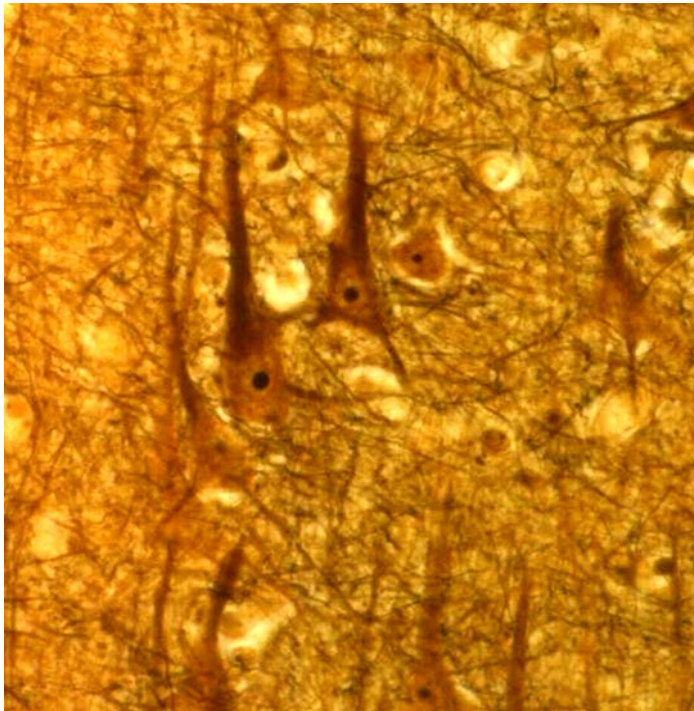

pyramidal cells - impregnation



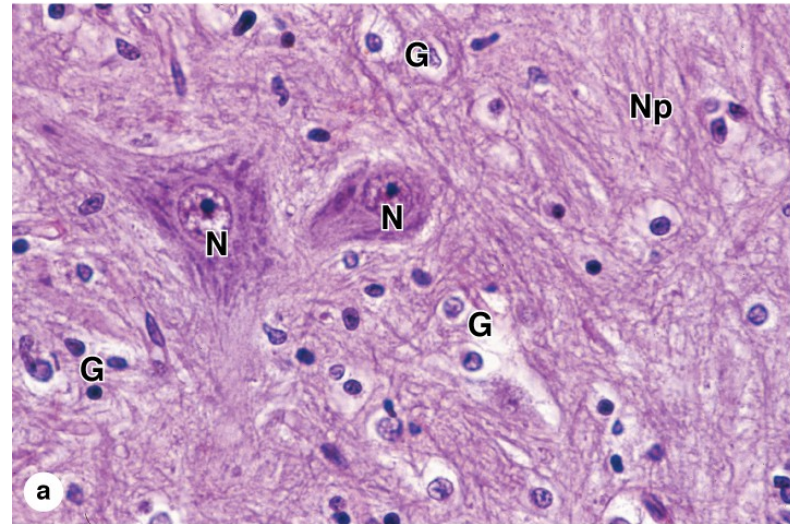

motoneurons - HE



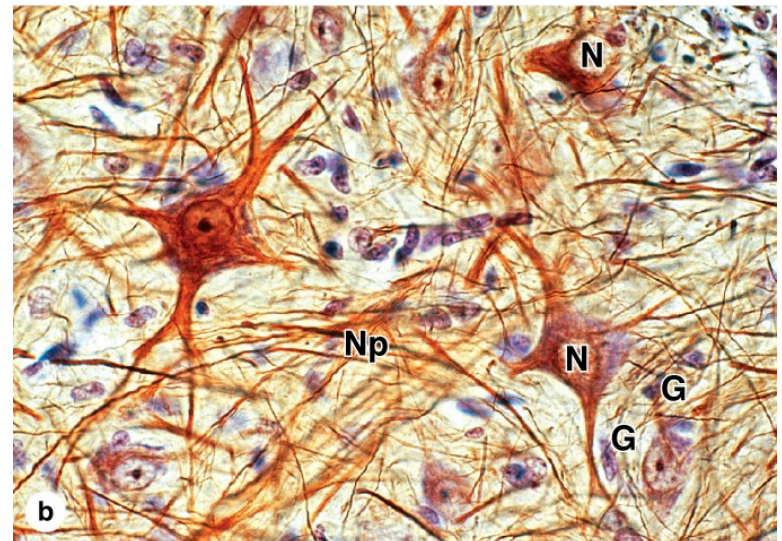

motoneurons – combined method

Nerve tissue – Neuropil 2

Neuropil in TEM

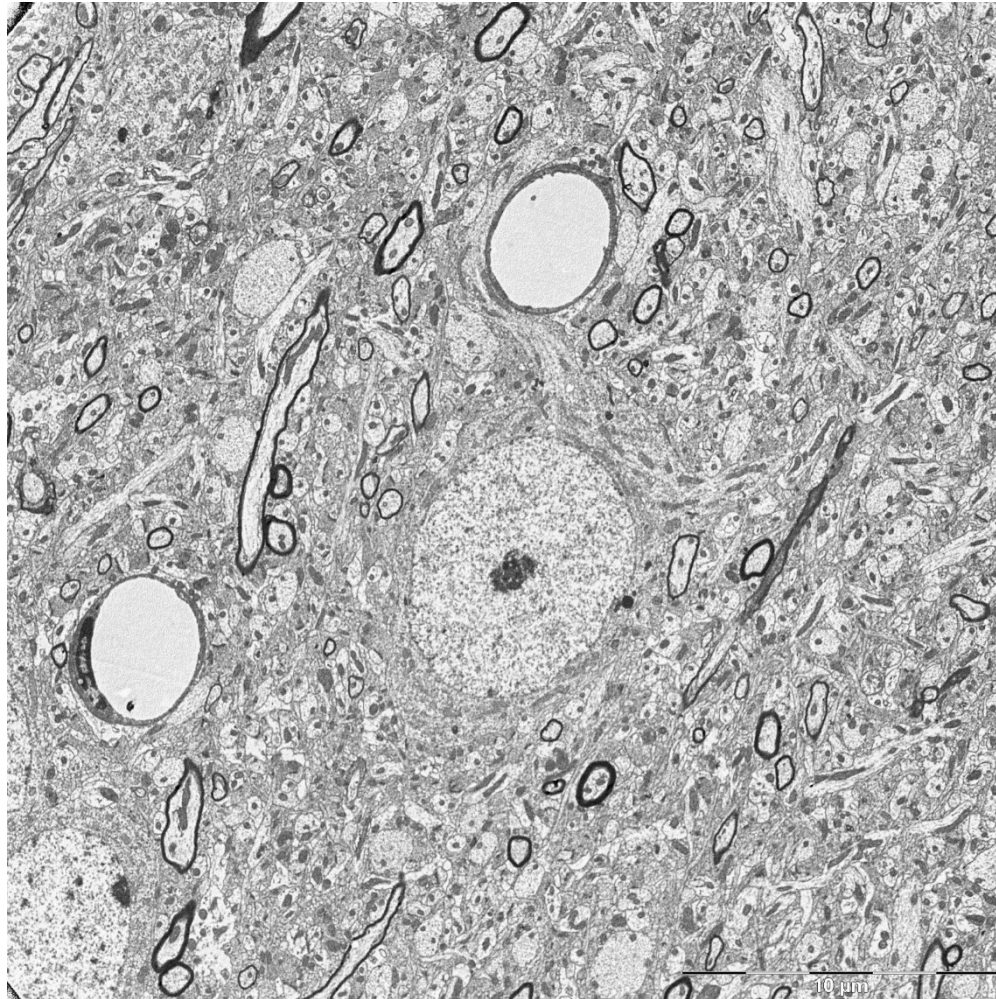

Neuron – Classification 1

According to the **number of the processes**

Multipolar

several dendrites & one axon
(most common cell type)



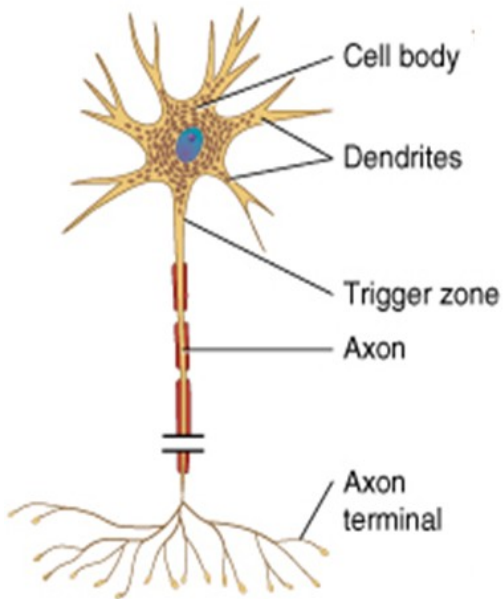

Bipolar

one main dendrite & one axon
(in retina, vestibular and cochlear ganglion)



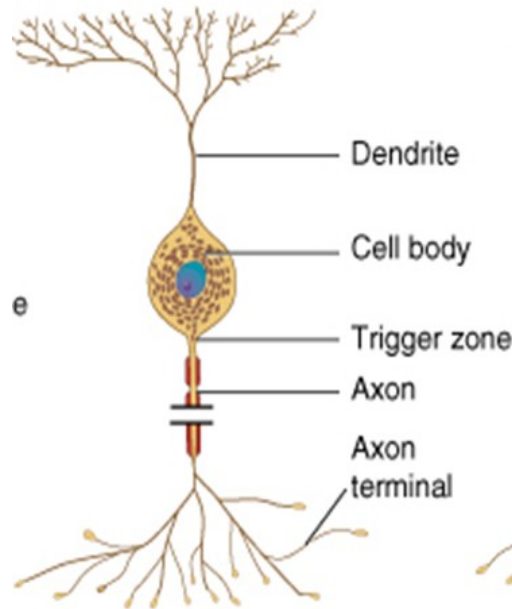

Unipolar (pseudounipolar)

one process only
(develop from a bipolar)
(always sensory, in spinal ganglia)



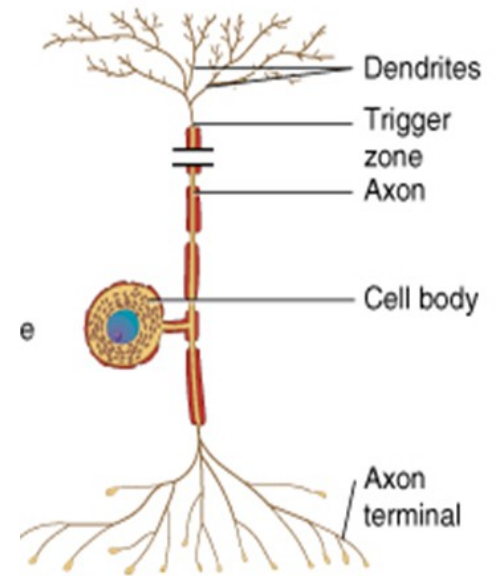

Neuron – Classification 2

According to the **function**



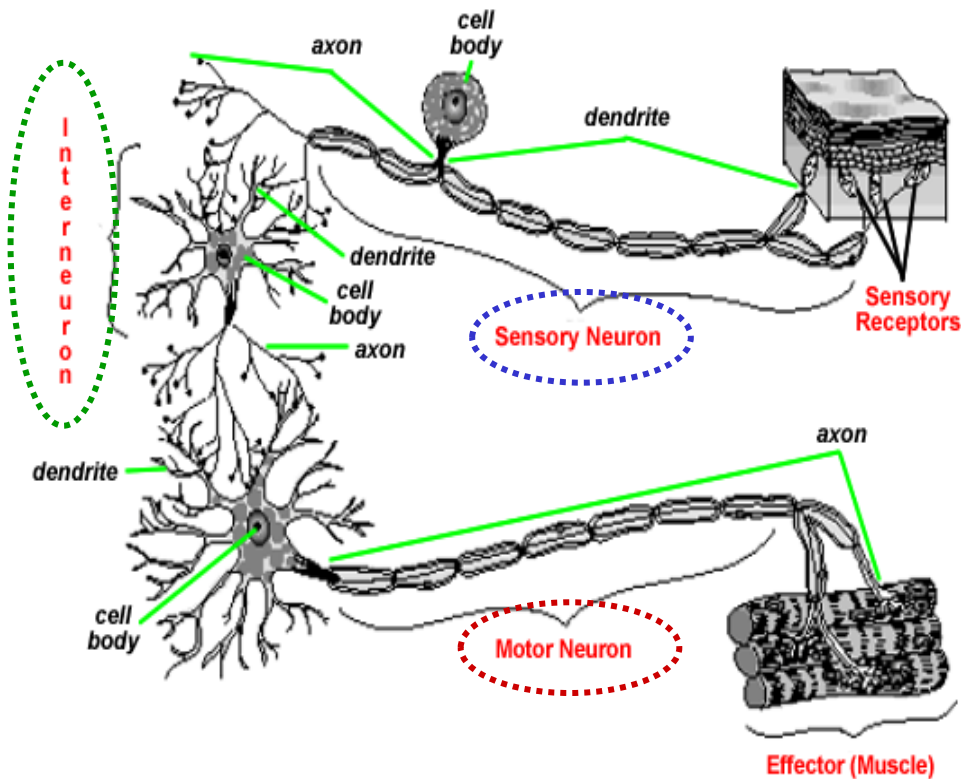

Motor (efferent) neurons:

- conduct impulses to muscles, neurons, glands

Sensory (afferent) neurons:

- receive sensation

Interneurons:

- local circuit neurons

Synapse 1

Definition

Synapses are highly specialized intercellular junctions, which link the neurons of each nervous pathway



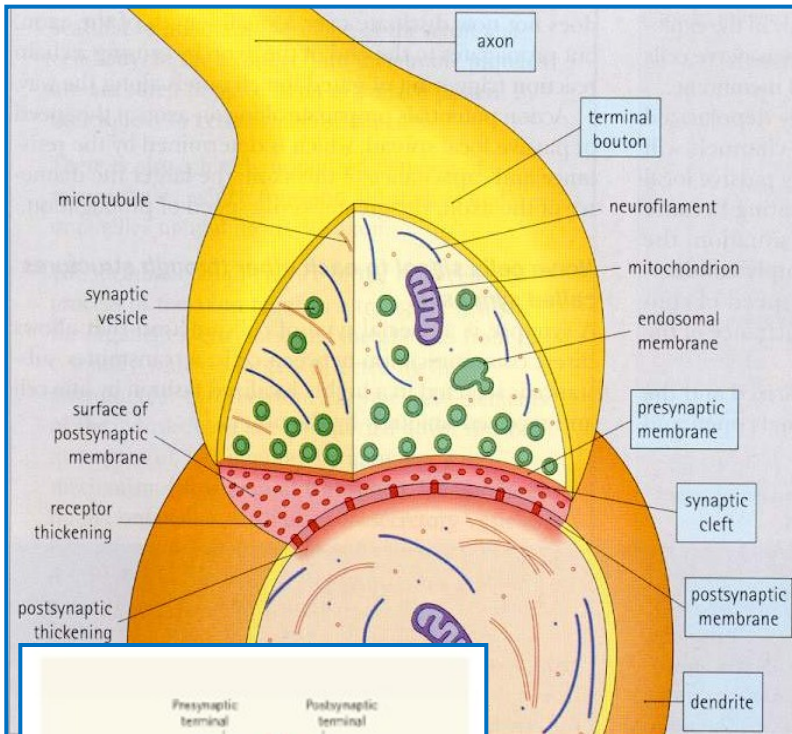

- **Axon terminal** forms **bouton terminal**
- **Presynaptic membrane** - contains mitochondria, and an abundance of **synaptic vesicles with neurotransmitter**
- **Presynaptic dense projections** - are associated with synaptic vesicles form active sites of synapse
- **Synaptic vesicles** (smaller + larger – storage)
- **Postsynaptic membrane** - contains receptors and some dense materials
- **Synaptic cleft** - 20-30 nm width, occupied by fine filaments
- **Glial cells** increase synaptic efficacy
- **Asymmetric synapses are excitatory** (a thick postsynaptic membrane and a 30 nm synaptic cleft)
- **Symmetric synapses are inhibitory** (thin postsynaptic membrane and a 20 nm synaptic cleft)
- Need **special staining** to see by light microscopy



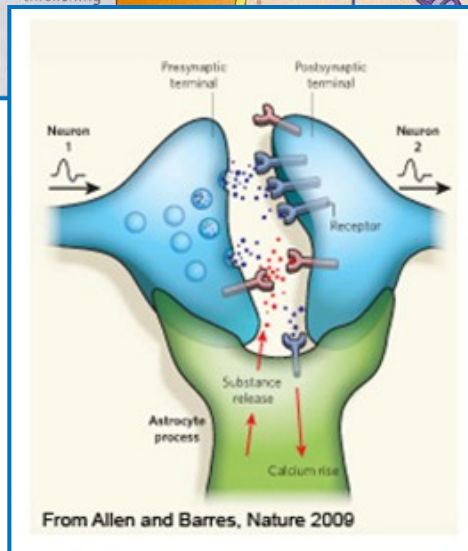

Synapse 2

Excitatory synapses

- postsynaptic Na⁺ channels open
- influx of Na⁺
- **depolarization** of membrane of postsynaptic neuron

X

Inhibitory synapses

- postsynaptic Cl⁻ (or other anion) channels open
- influx of anions
- **hyperpolarization** of membrane of postsynaptic neuron

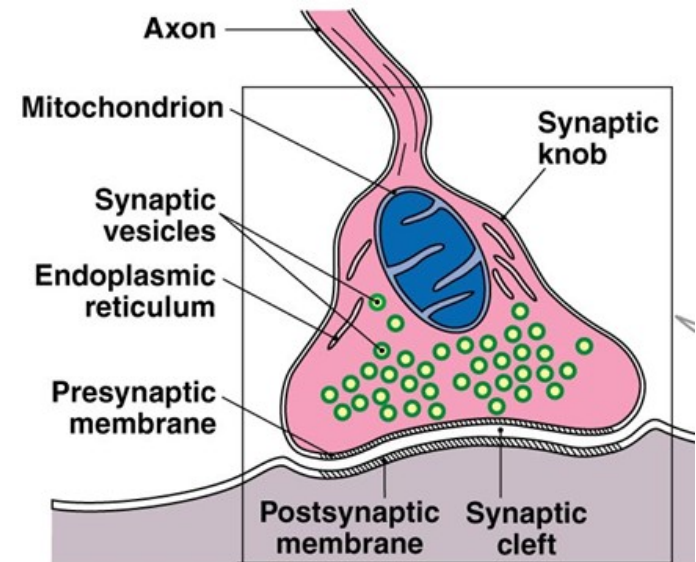

Copyright © 2007 Pearson Education, Inc., publishing as Benjamin Cummings

Neurotransmitters

- **Acetylcholine**
- **Amino acids** – glutamate, glycine, GABA (gamma-aminobutyric acid)
- **Monoamines** – serotonin, catecholamines, dopamine, adrenaline, ...
- **Neuropeptides** – enkephalin, somatostatin, neurotensin,
- **Others** – adenosine, nitric oxide

Synapse 3



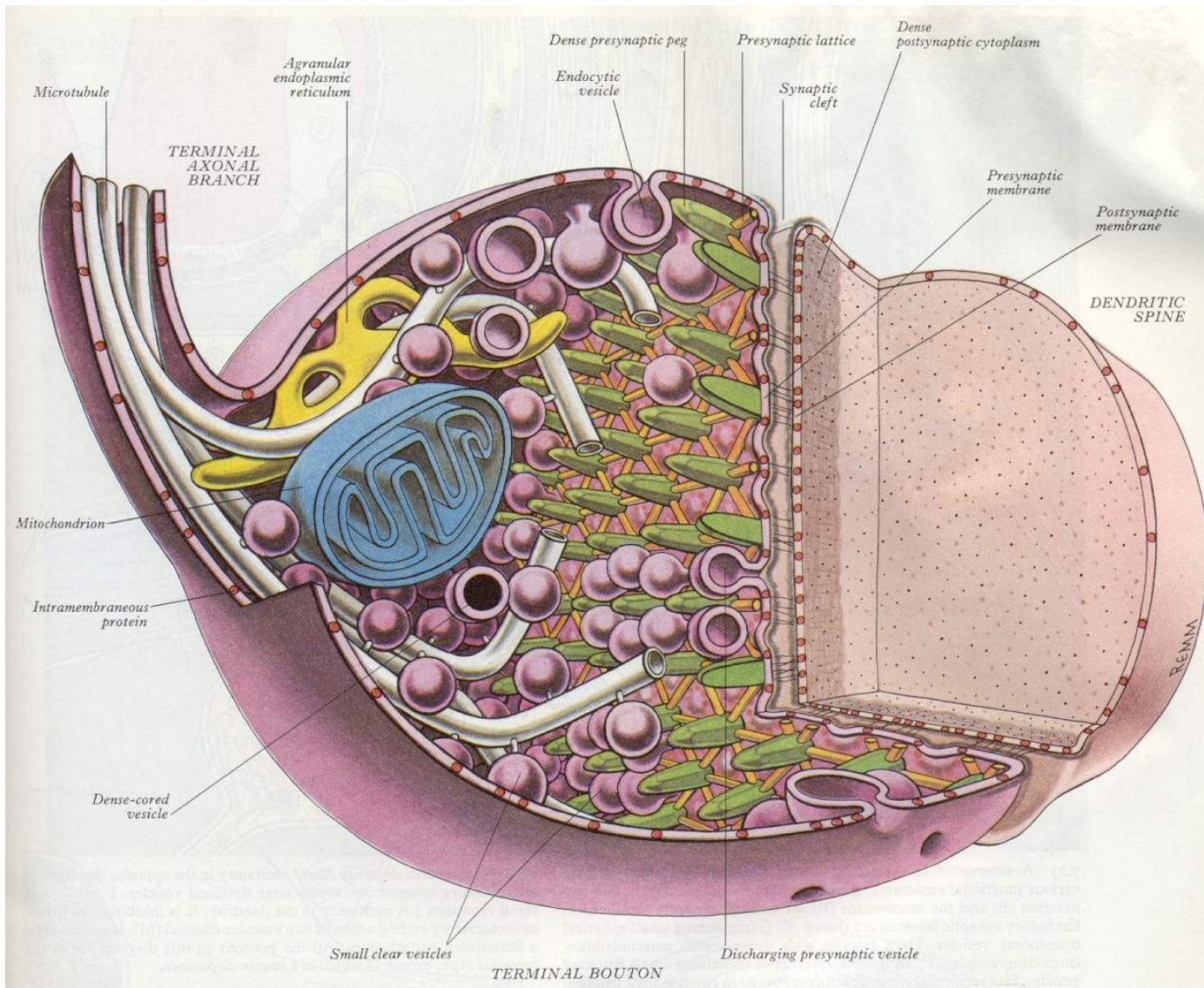

Synapse 4

Synapse in TEM



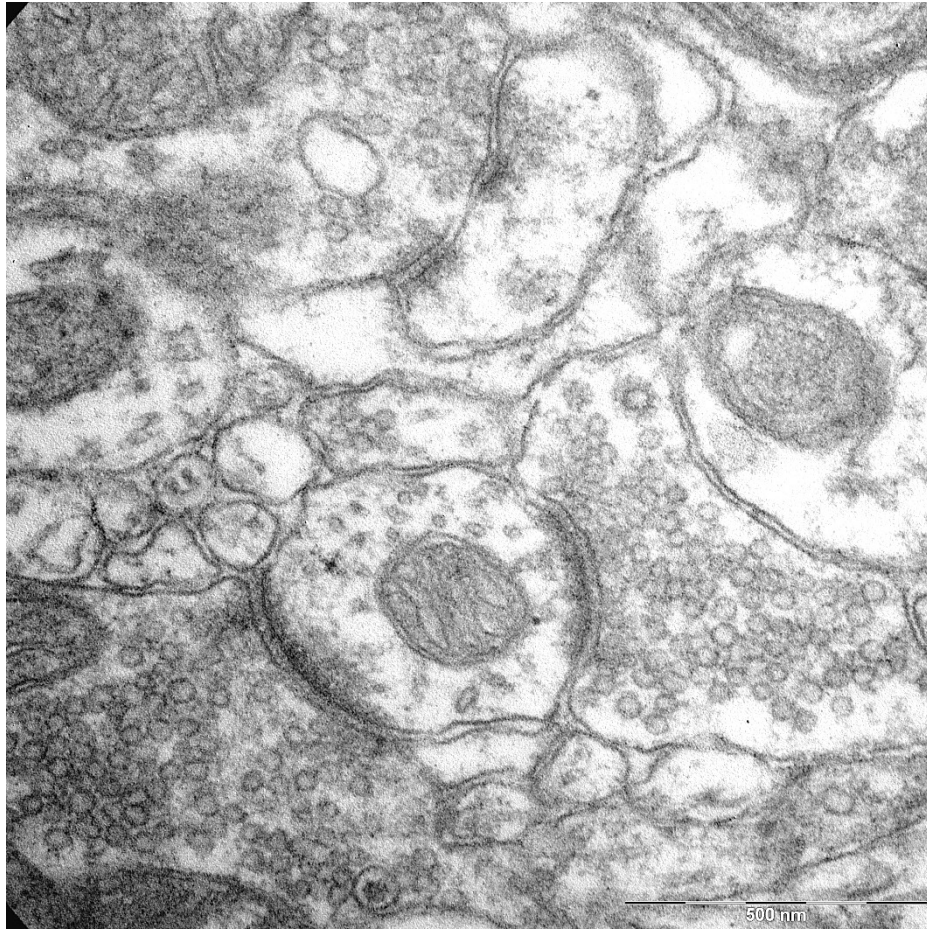

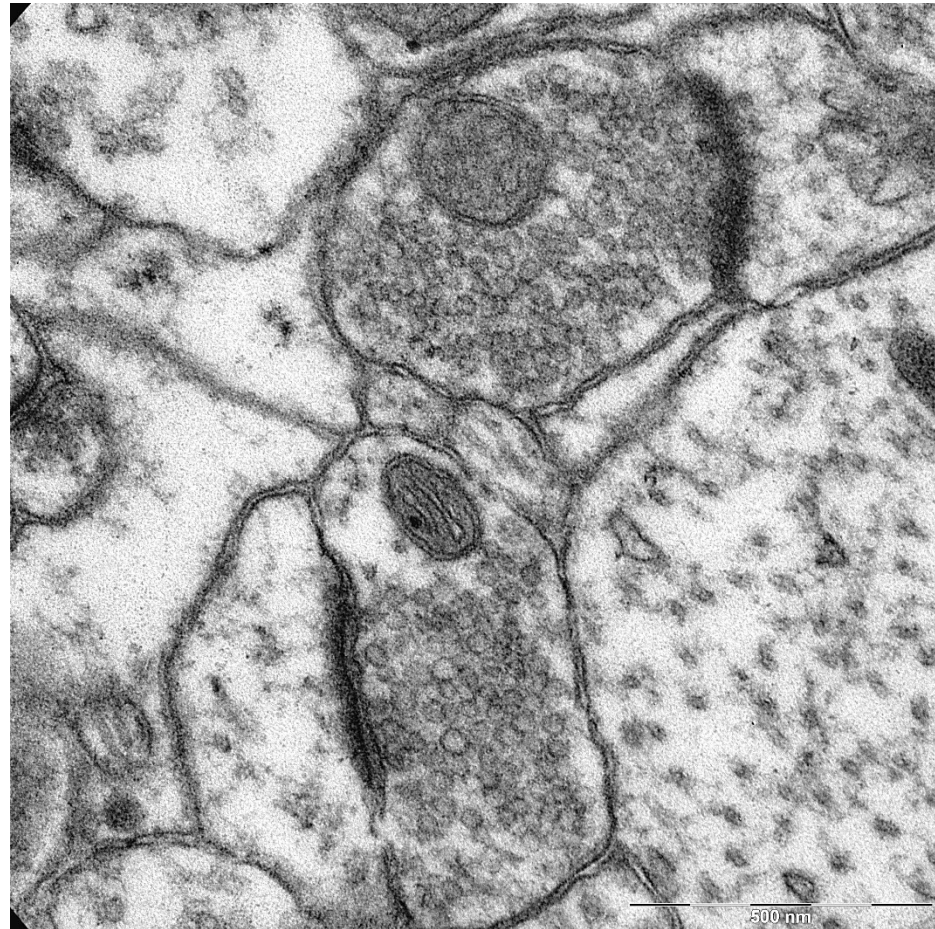

Synapse 5

Classification according to the **constitution**

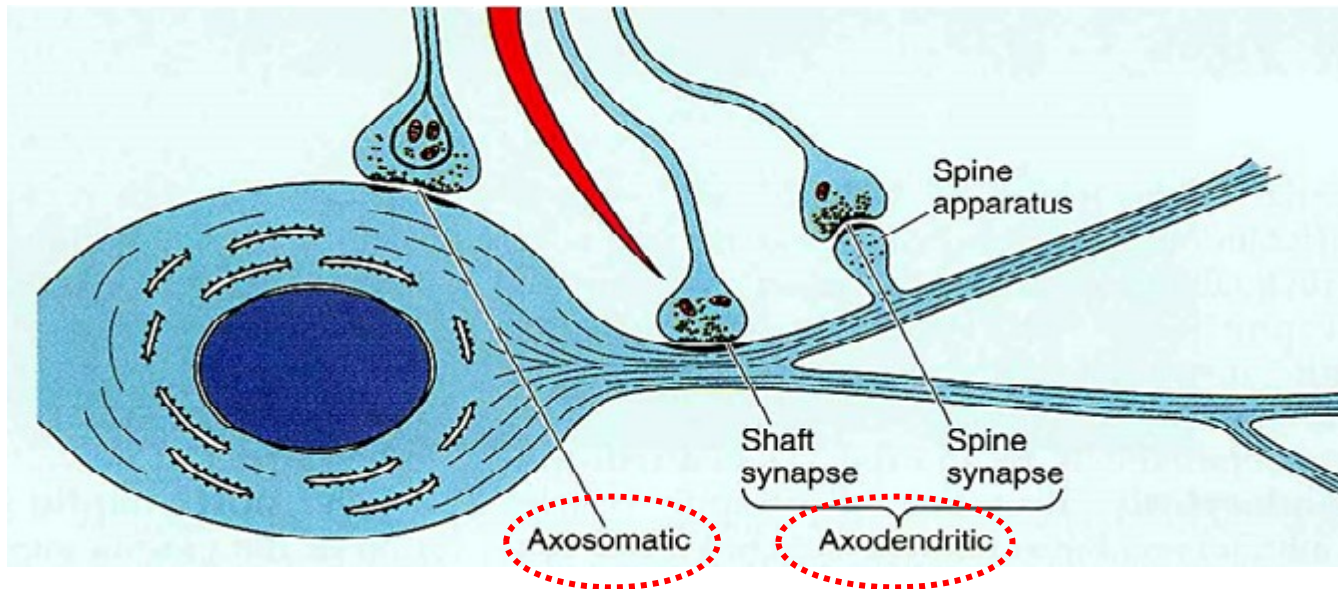

Axodendritic
Axosomatic
Axoaxonic

Note:
Neuromuscular junction – synapse between neuron and effector muscle fibre



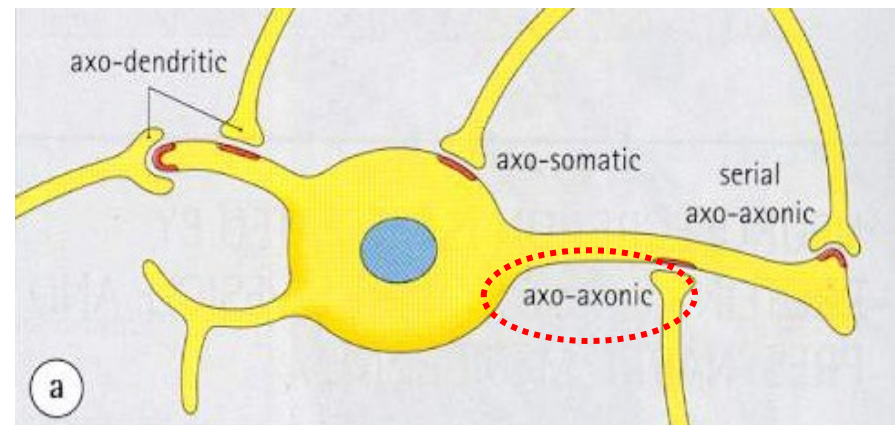

Synapse 7



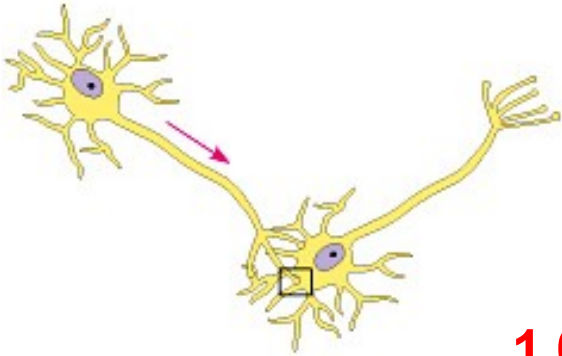

One neuron may have
1 000 to 10 000 synapses !!!



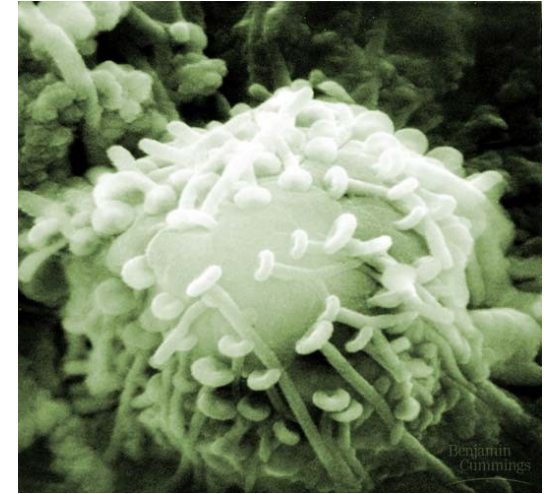

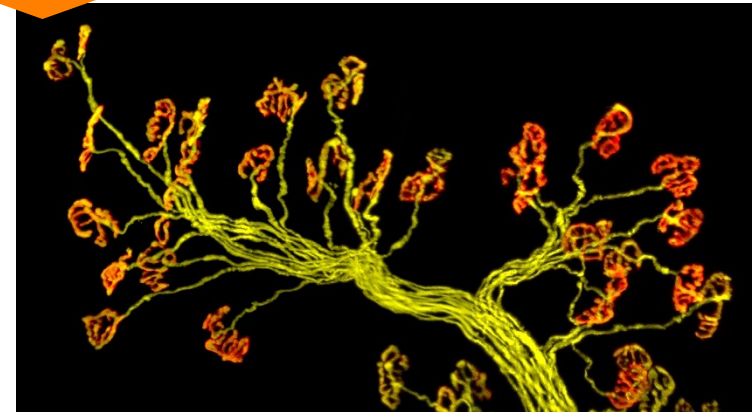

Neuroglia

General features

- **non-neuronal** cells of several types
- support and protect the neurons
- bind neurons together and **form framework for nervous tissue**
- in fetus, **guide migrating neurons** to their destination
- if mature neuron is not in synaptic contact with another neuron it is covered by glial cells
- prevents neurons from touching each other
- gives **precision to conduction pathways**
- only nuclei visible by light microscopy without special staining
- there are several glial cells for each neuron

Number of **neurons**: about **100 billions to 1 trillion**
Number of **glial cells**: **50x more** than neurons

Central neuroglia

- Astrocytes
- Oligodendrocytes
- Microglia
- Ependymal cells

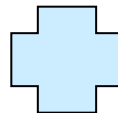

Peripheral neuroglia

- Schwann cells
- Satellite cells

Neuroglia - Astrocytes

- most abundant glial cell in CNS
- covers entire brain surface and most non-synaptic regions of the neurons in the gray matter of the CNS
- **diverse functions:**
 - ✓ form a **supportive framework** of nervous tissue
 - ✓ have extensions (**perivascular feet**) that contact blood capillaries that stimulate them to form a tight seal called the **blood-brain barrier**
 - ✓ convert blood glucose to **lactate** and supply this to the neurons for nourishment
 - ✓ **nerve growth factors** secreted by astrocytes promote neuron growth and synapse formation
 - ✓ communicate electrically with neurons and may **influence synaptic signaling**
 - ✓ regulate chemical composition of tissue fluid by absorbing excess neurotransmitters and ions
 - ✓ **astrocytosis** or **sclerosis** – when neuron is damaged, astrocytes form hardened scar tissue and fill space formerly occupied by the neuron
 - ✓ contains **GFAP**

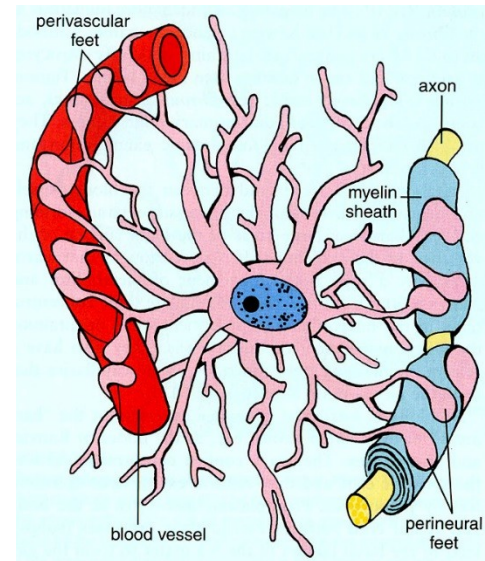

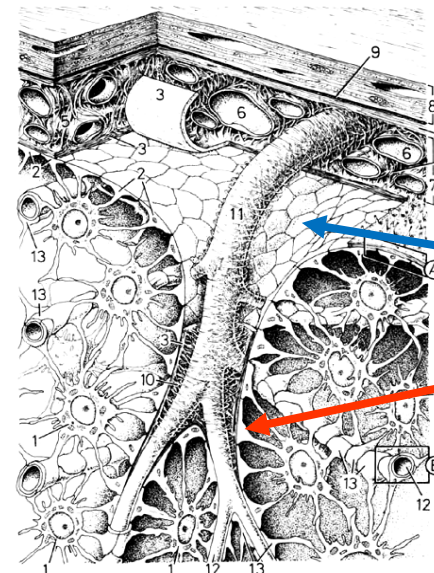

Membrana limitans gliae...

...superficialis

...perivascularis

Neuroglia - Astrocytes



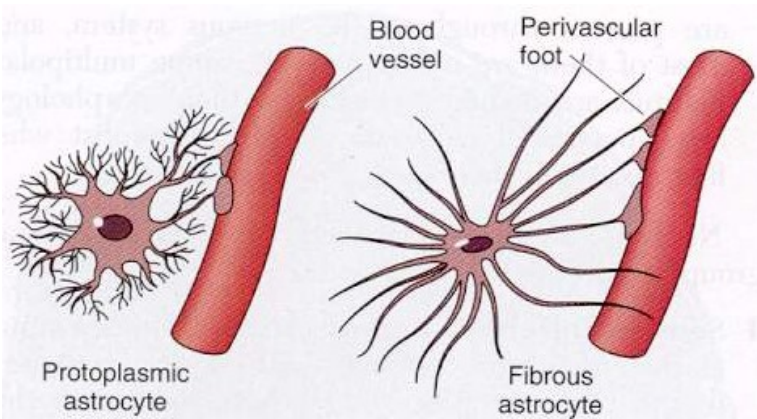

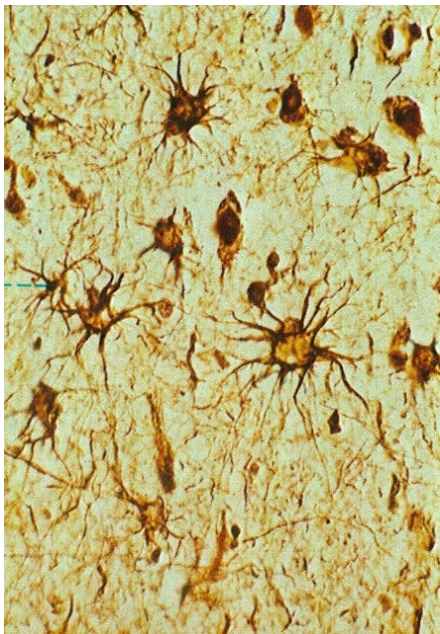

protoplasmic astrocyte
(predominant in grey matter)



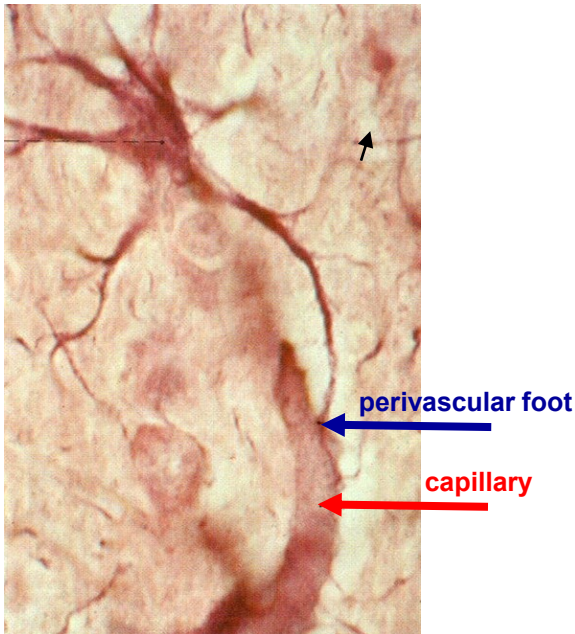

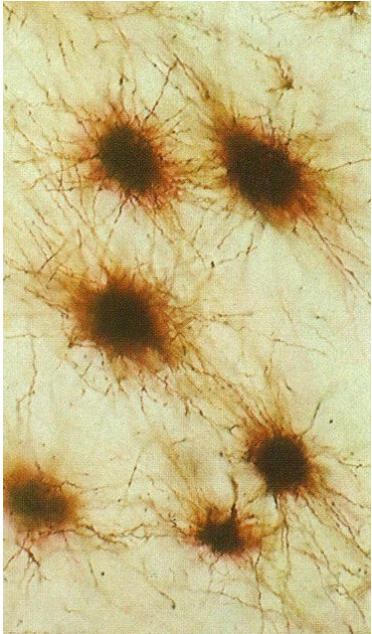

fibrous astrocyte
(predominant in white matter)

Neuroglia - Oligodendrocytes

- ✓ smaller than astrocytes; darker, round nucleus, abundant RER, well developed golgi apparatus
- ✓ form **myelin sheaths in CNS**
- ✓ one cell **serves more than one axon**
- ✓ **cannot migrate around axons** (unlike Schwann cells) must push newer layers of myelin under the older ones so myelination spirals inward toward nerve fiber
- ✓ nerve fibers in CNS have **no Schwann sheath (neurilemma) or endoneurium**
- ✓ each arm-like process wraps around a nerve fiber forming an **insulating layer** that speeds up signal conduction
- ✓ damaged in **multiple sclerosis**



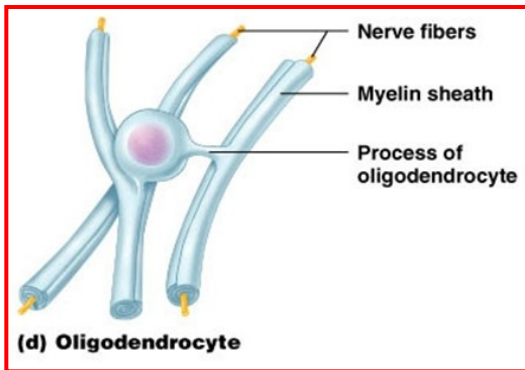

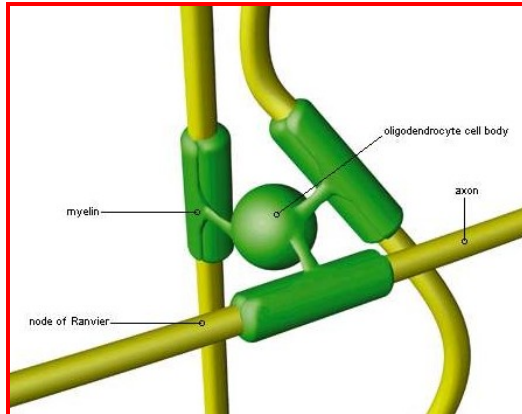

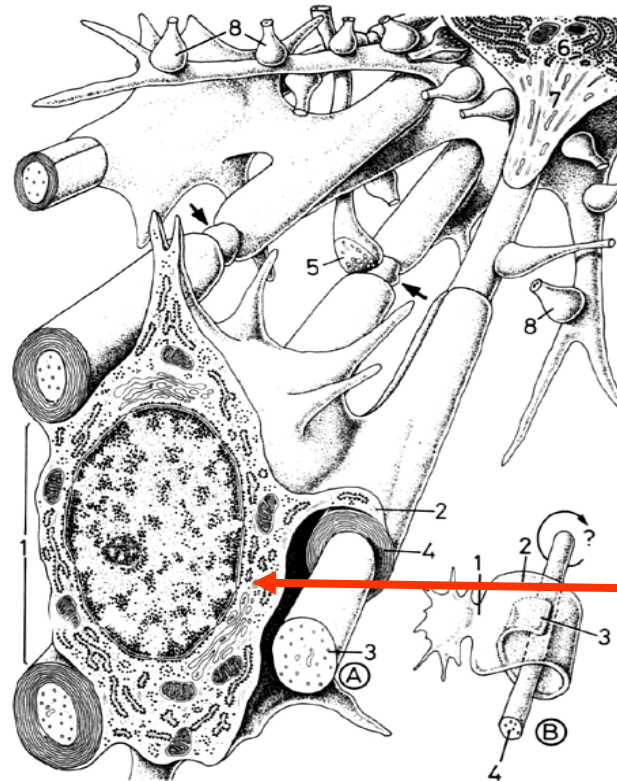

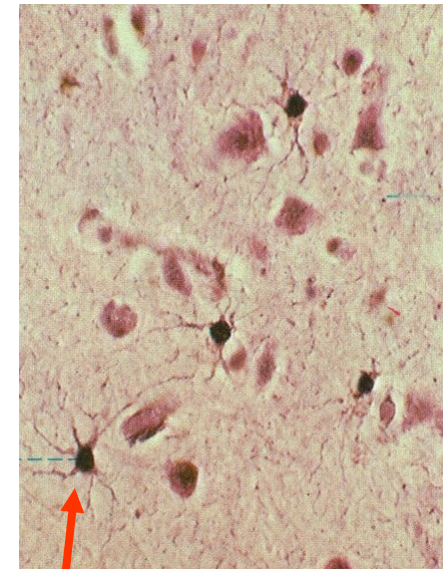

oligodendrocyte

Neuroglia - Microglia

- ✓ **smallest** neuroglial cell
- ✓ small, dark, **elongated nuclei**
- ✓ possess **phagocytotic** properties
- ✓ when activated – **antigen presenting cell**
- ✓ originate in bone marrow (**mesodermal** origin)

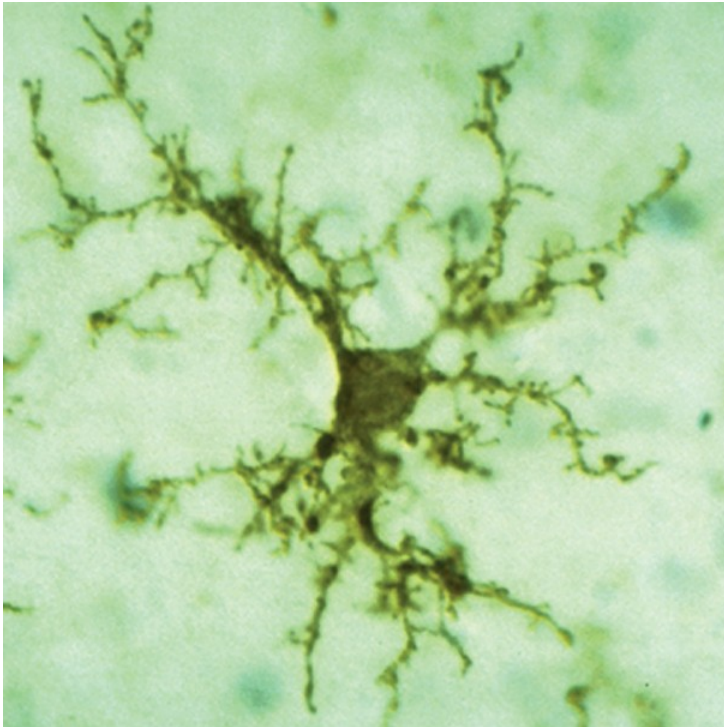

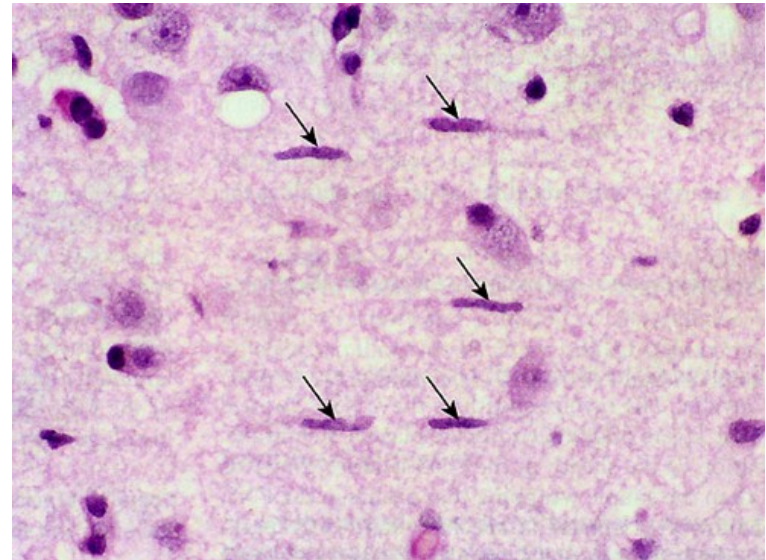

Neuroglia – Ependymal cells

- ✓ line ventricles of CNS and central canal of spinal cord
- ✓ cuboidal or low columnar shape
- ✓ no basal lamina
- ✓ **secrete** cerebrospinal fluid (CSF)
- ✓ some are **ciliated**, facilitate movement of CSF
- ✓ participate in formation of **Choroid plexus**



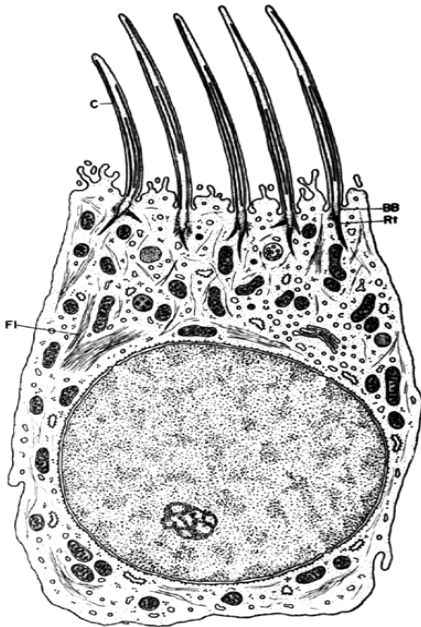

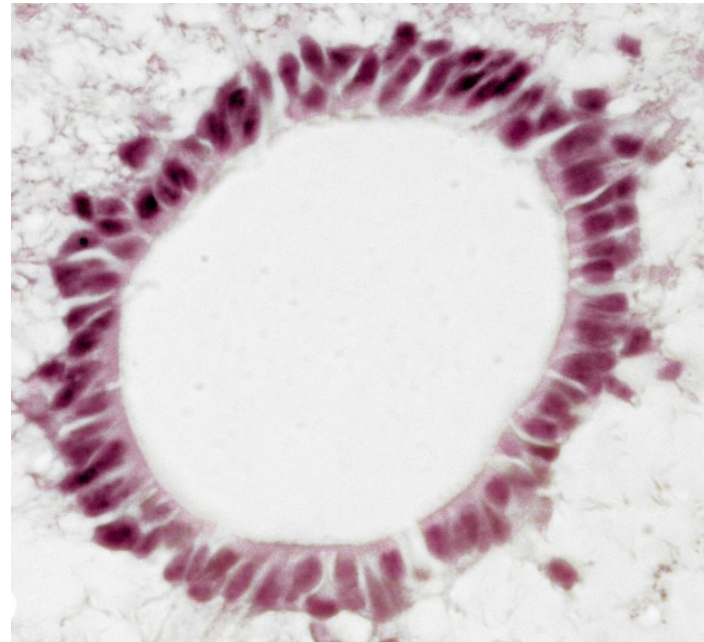

Neuroglia – Central - Summary

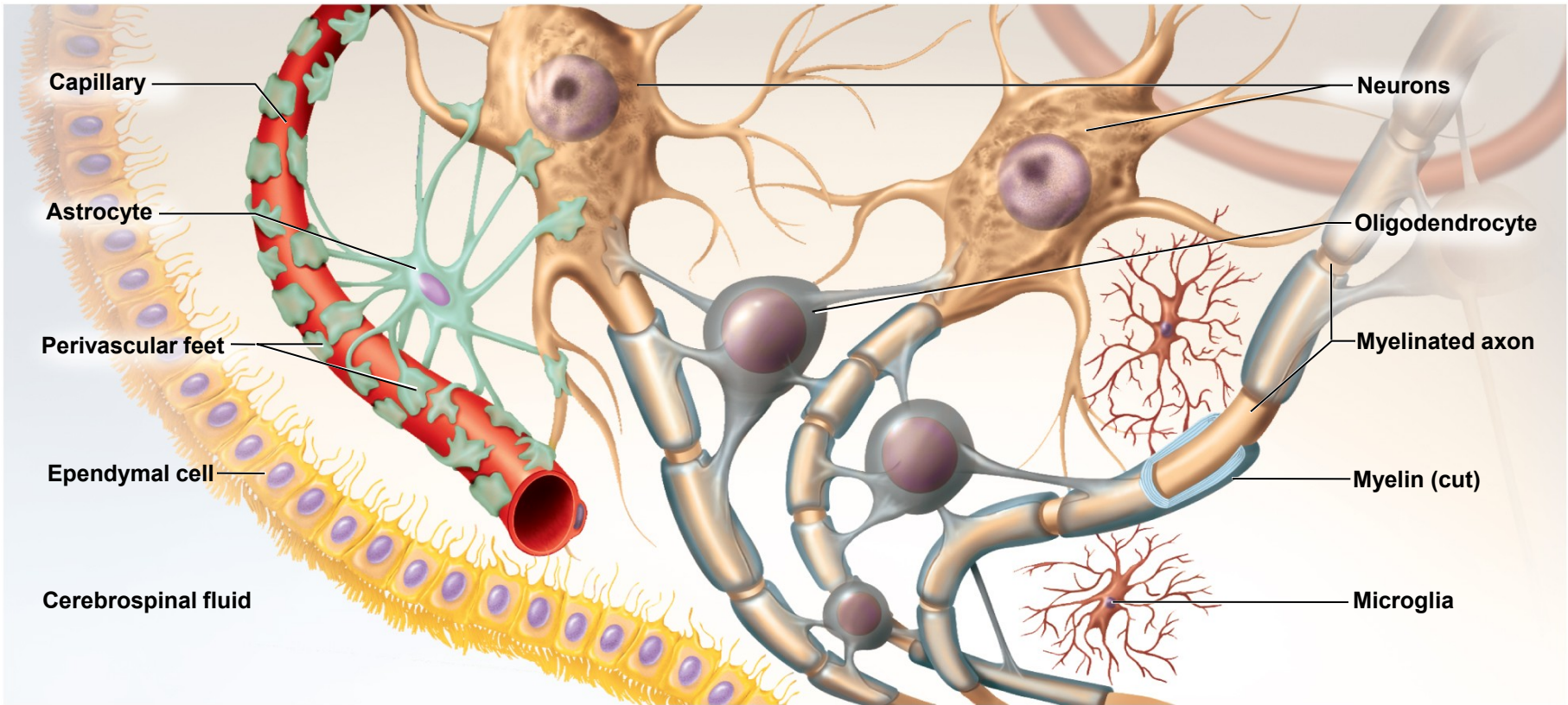

Copyright © The McGraw-Hill Companies, Inc. Permission required for reproduction or display.

Neuroglia in PNS – Schwann cells 1

- cells that encircle all axons in PNS
- provide structural and metabolic support to axons
- provide guidance for axonal growth

Small diameter axons Enveloping by only cytoplasm



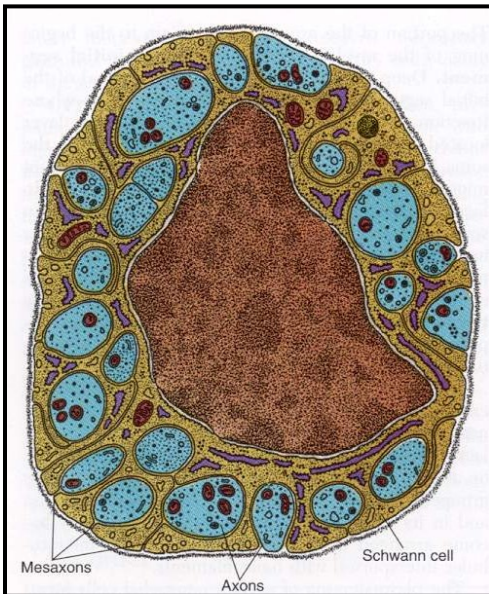

only Schwann sheath – **gray** nerve fiber

Large diameter axons Wrapping by myelin sheaths



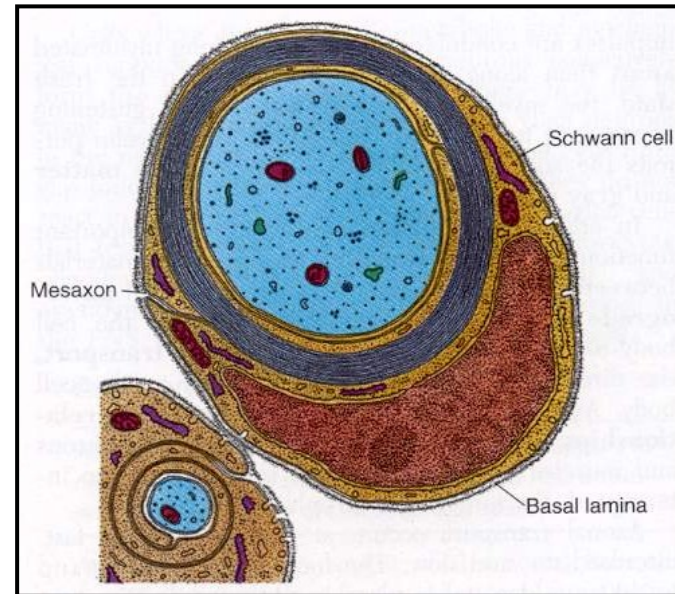

X

Schwann + myelin sheath – **double contoured** nerve fiber

Neuroglia in PNS – Schwann cells 2

double contoured nerve fiber (myelinated)

Copyright © The McGraw-Hill Companies, Inc. Permission required for reproduction or display.



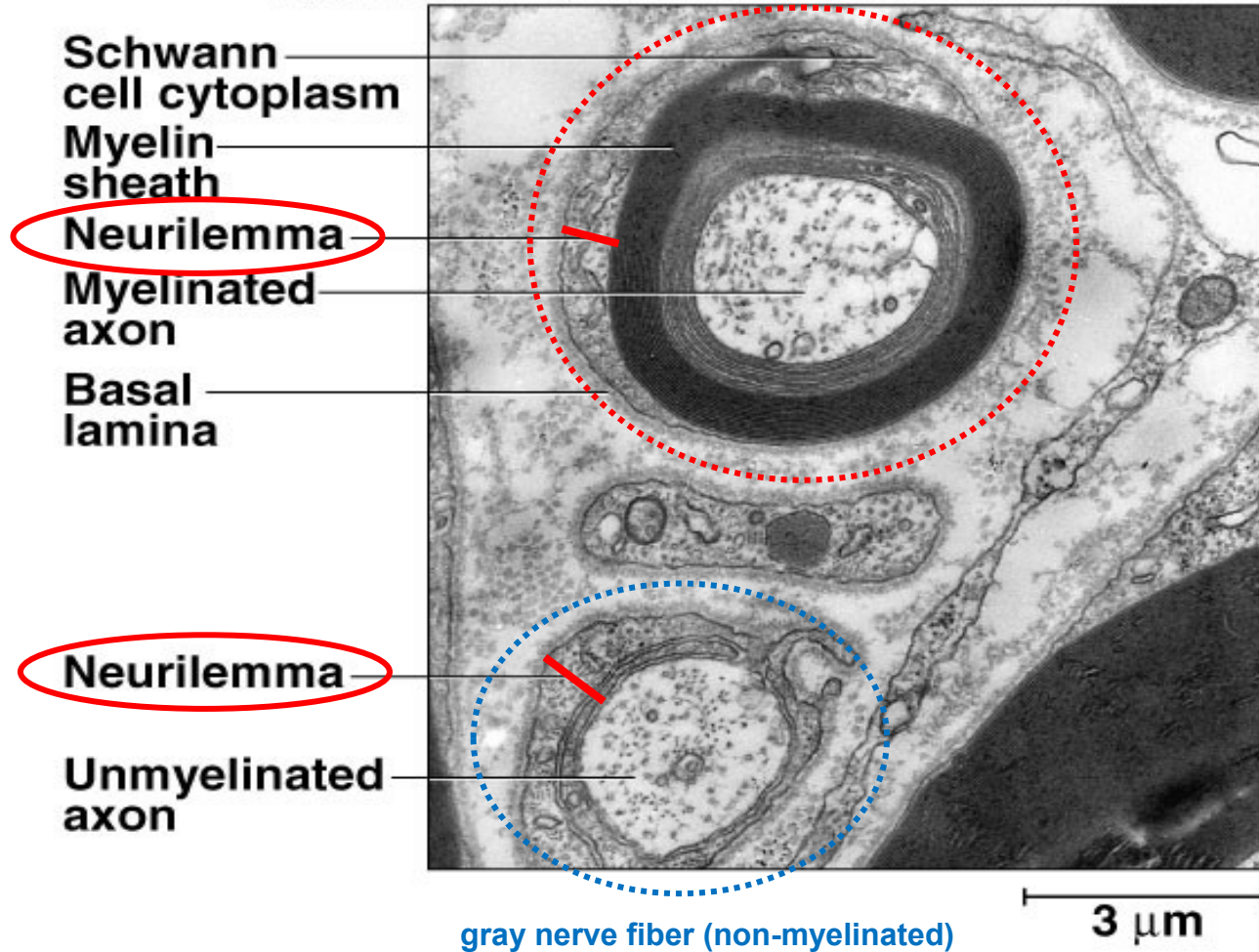

Neuroglia in PNS – Schwann cells 3

Small diameter axons \Rightarrow **Non-myelinated fibers**
(typical for autonomous nerve system)

only Schwann sheath – gray nerve fiber



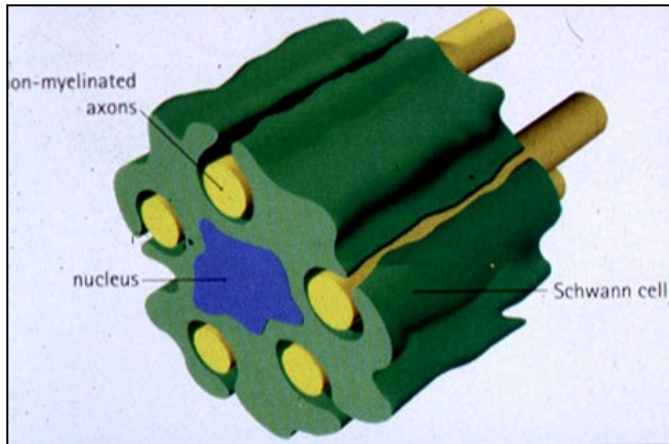

One Schwann cell can ensheath multiple axons

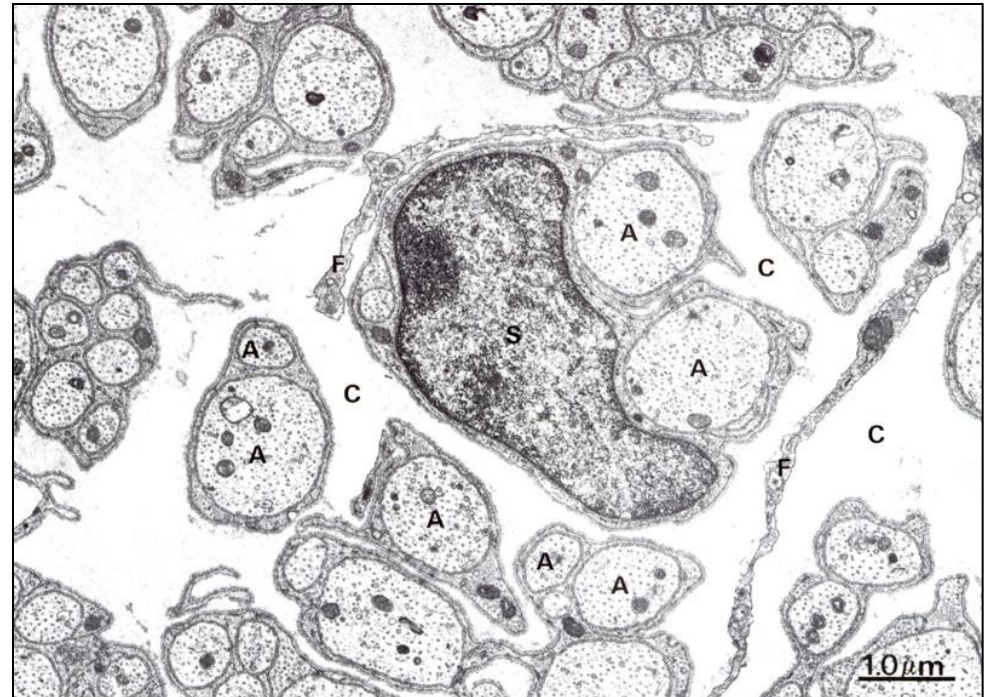

Neuroglia in PNS – Schwann cells 4

Large diameter axons \Rightarrow Myelinated fibers

Myelination

- begins 14th week of development
- proceeds rapidly during infancy
- completed in adolescence

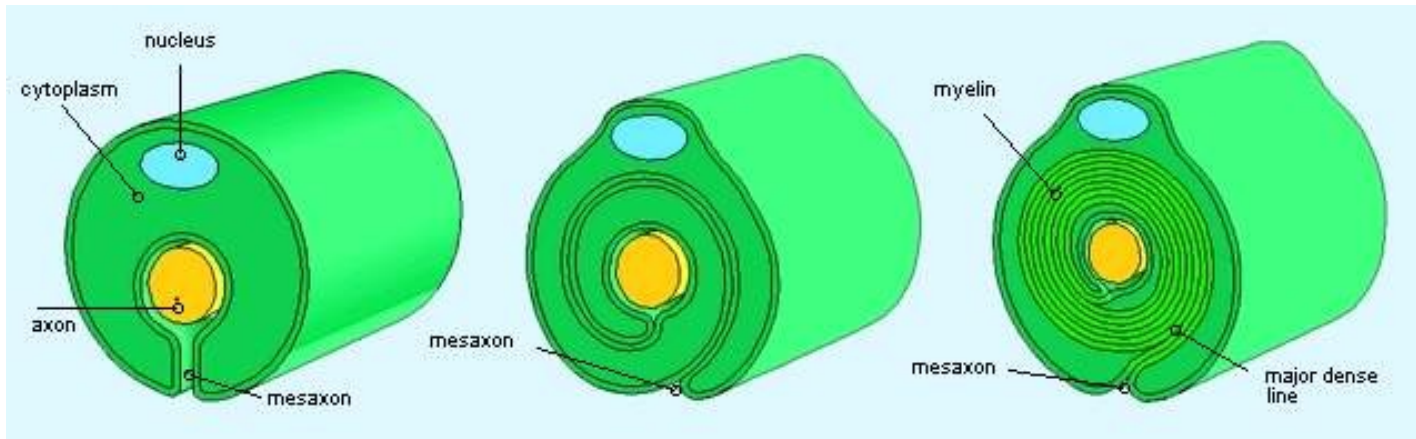

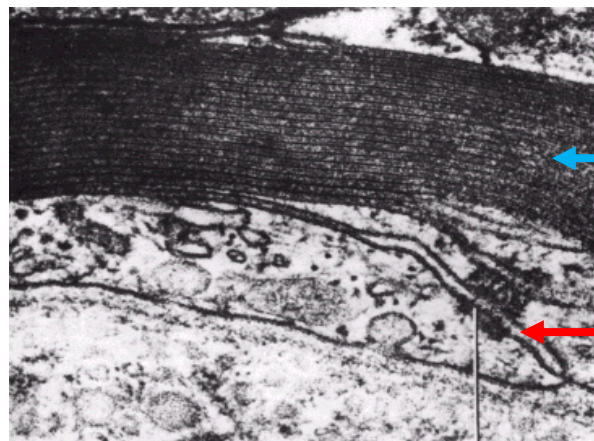

Myelin sheath

Mesaxon

Neuroglia in PNS – Schwann cells 5

Double contoured nerve fiber

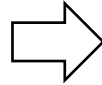

Schwann sheath = Neurilemma
+
Myelin sheath



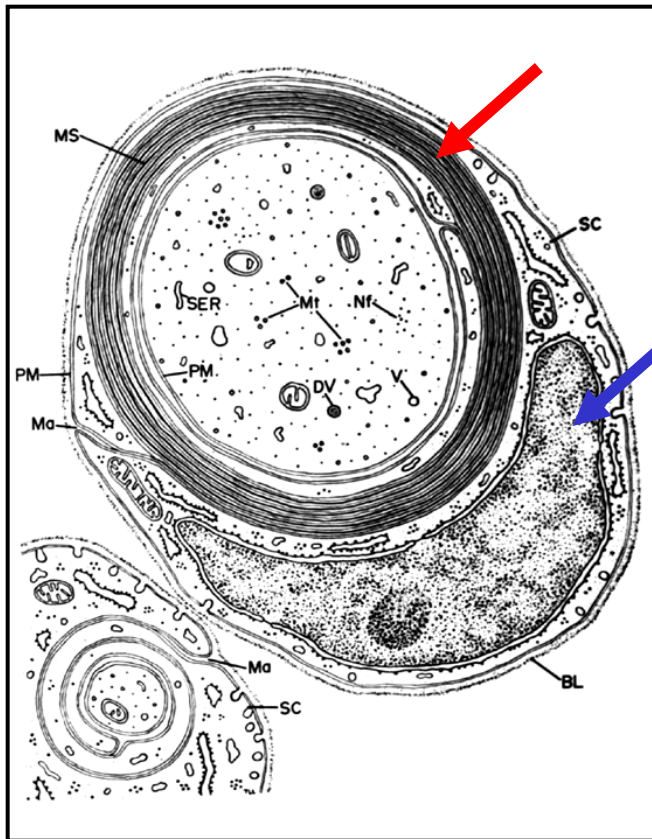

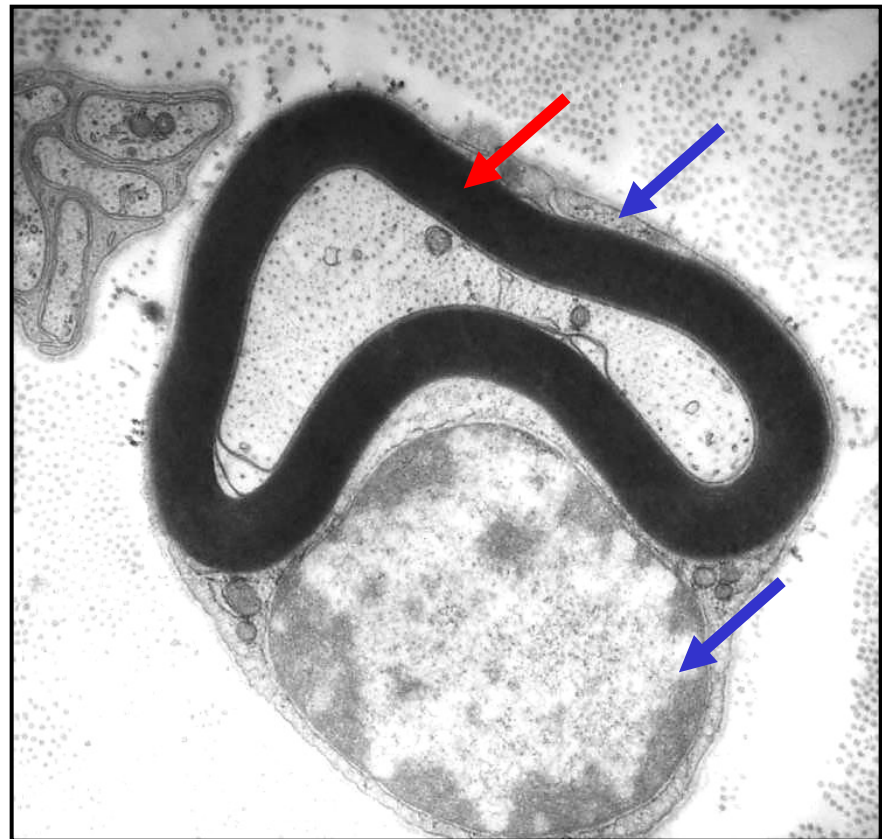

Neuroglia in PNS – Schwann cells 6

Myelin sheath is segmented = Many Schwann cells are needed to cover one nerve fibre



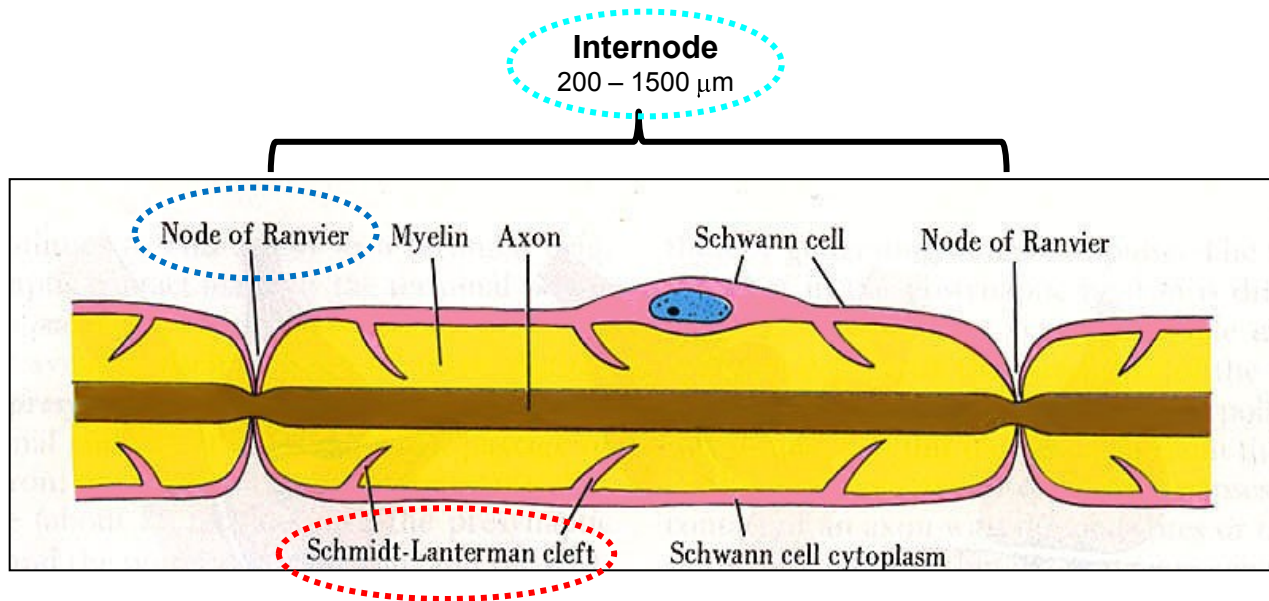

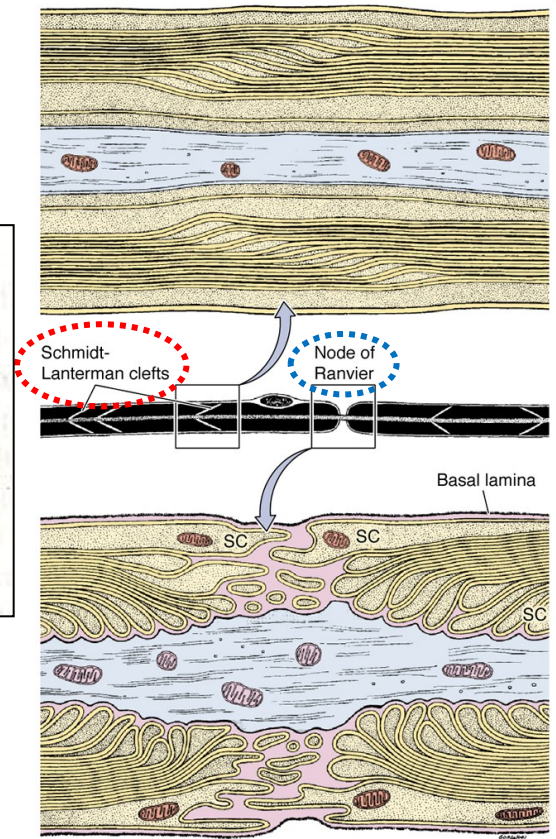

Schmidt-Lanterman clefts

- Schwann cell cytoplasm trapped within the lamellae of myelin

Neuroglia in PNS – Schwann cells 7



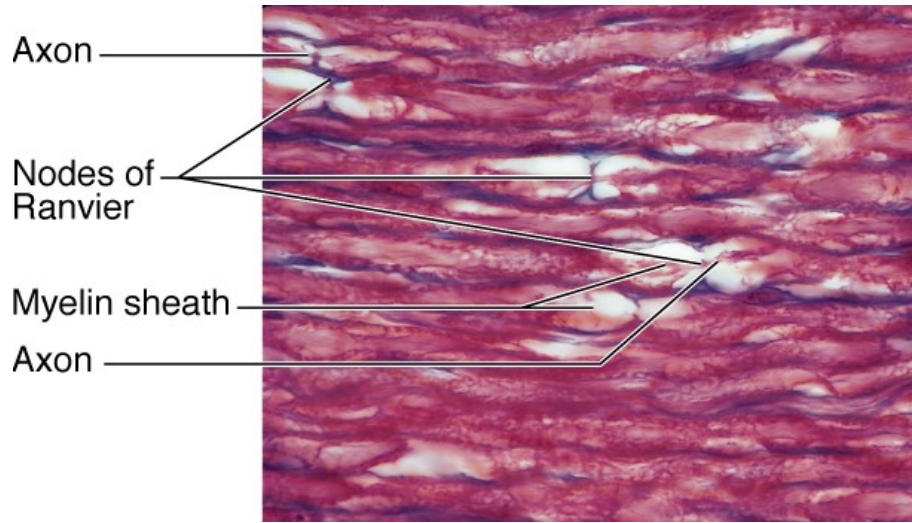

Schmidt-Lanterman clefts

Neuroglia – Functional effect of myelination

Signal propagation

Non-myelinated axons – slow (0.5 – 2 m/s)

Myelinated axons – fast (15 – 20 m/s)



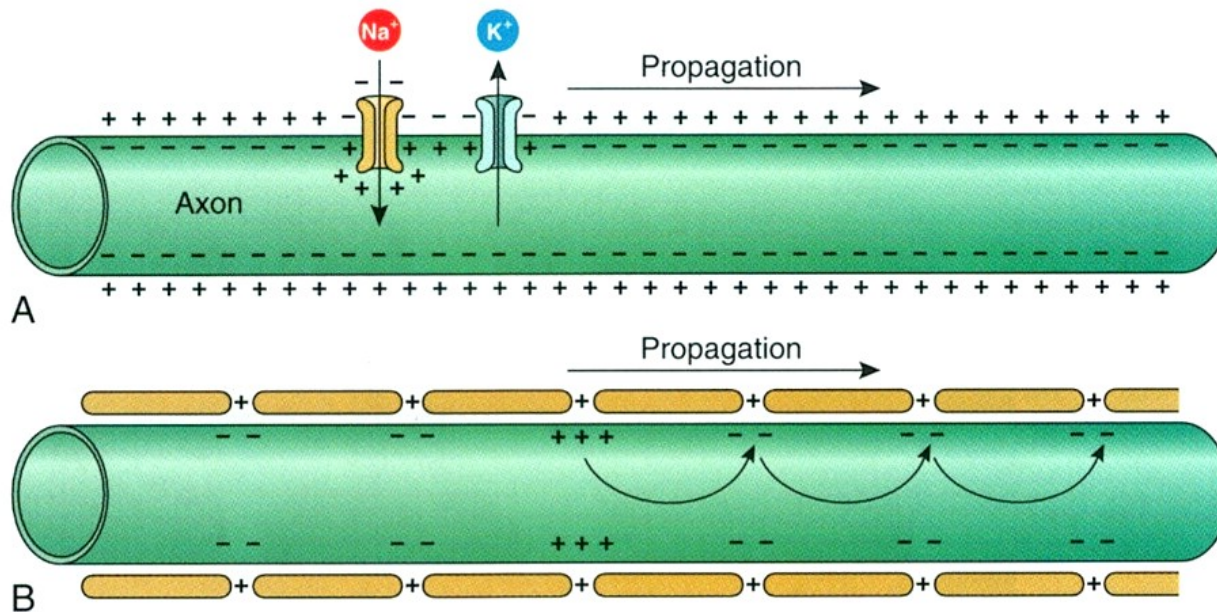

Saltatory (salta=jump)

Peripheral nerve – Organization 1

Consists of 100's to 100,000's of myelinated and unmyelinated axons (nerve fibers).



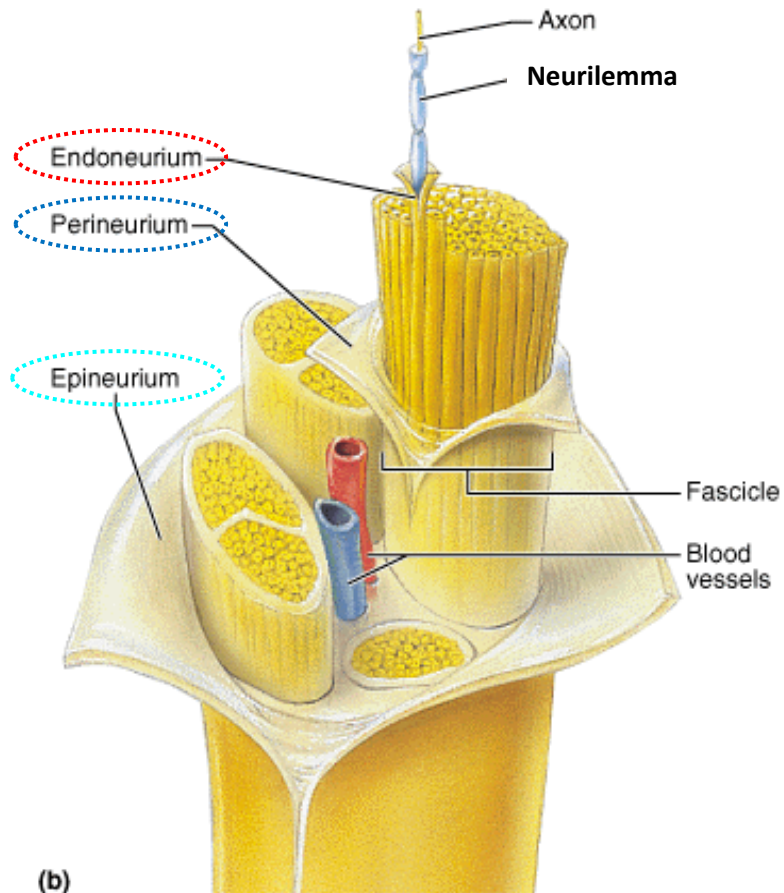

Copyright © 2001 Benjamin Cummings, an imprint of Addison Wesley Longman, Inc.

Connective tissue layers composing nerves:

- **Endoneurium** - surrounds axons
- **Perineurium** - surrounds fascicles
- **Epineurium** - surrounds the entire nerve

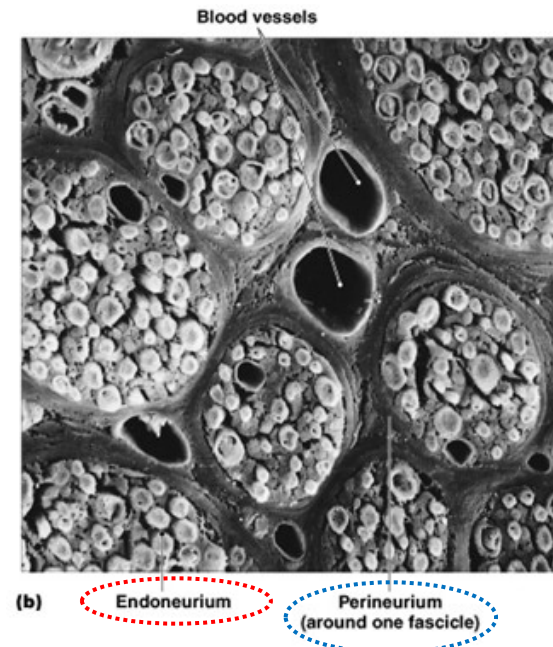

Copyright © 2006 Pearson Education, Inc., publishing as Benjamin Cummings.

Peripheral nerve – Organization 2



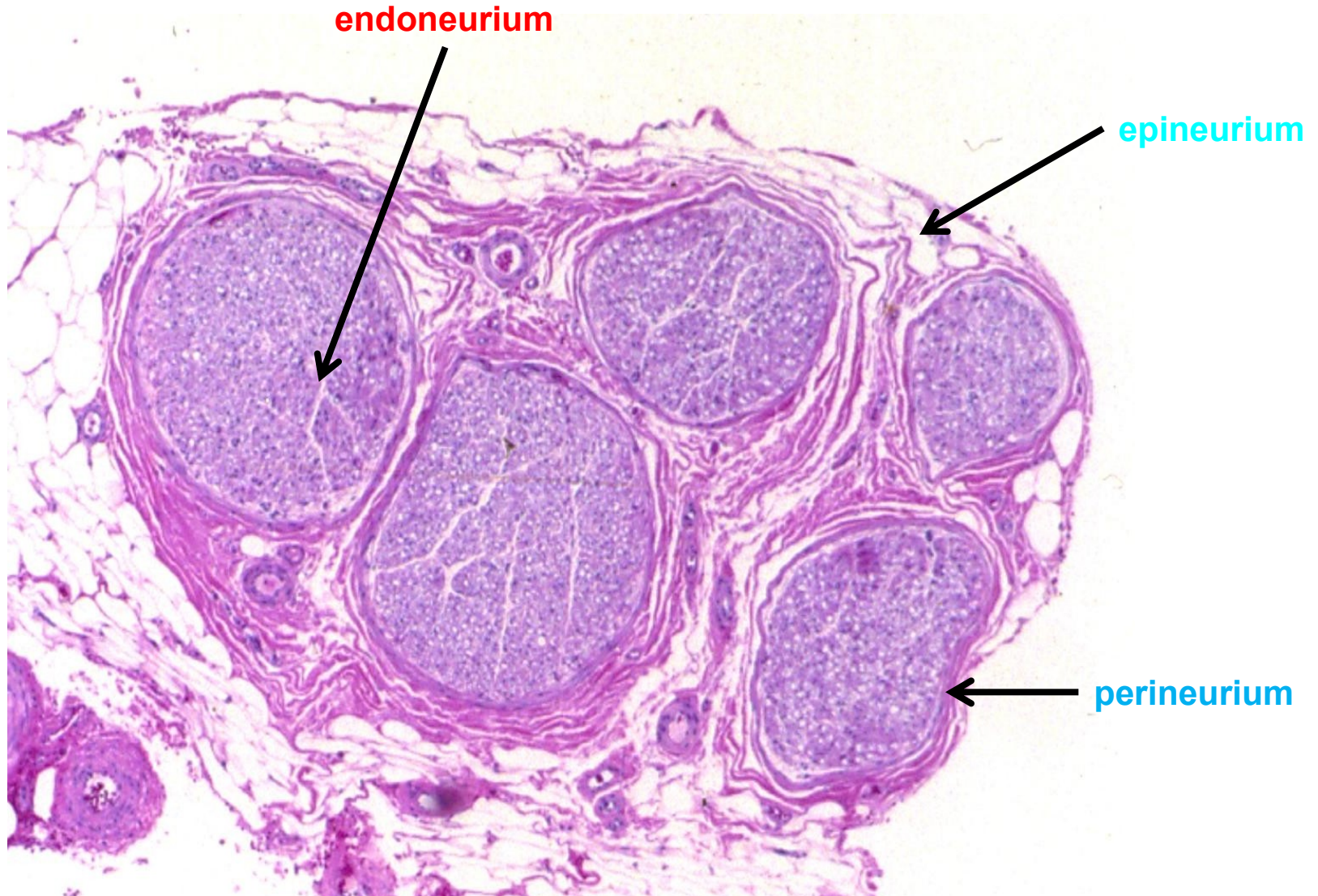

Peripheral nerve – Organization 3



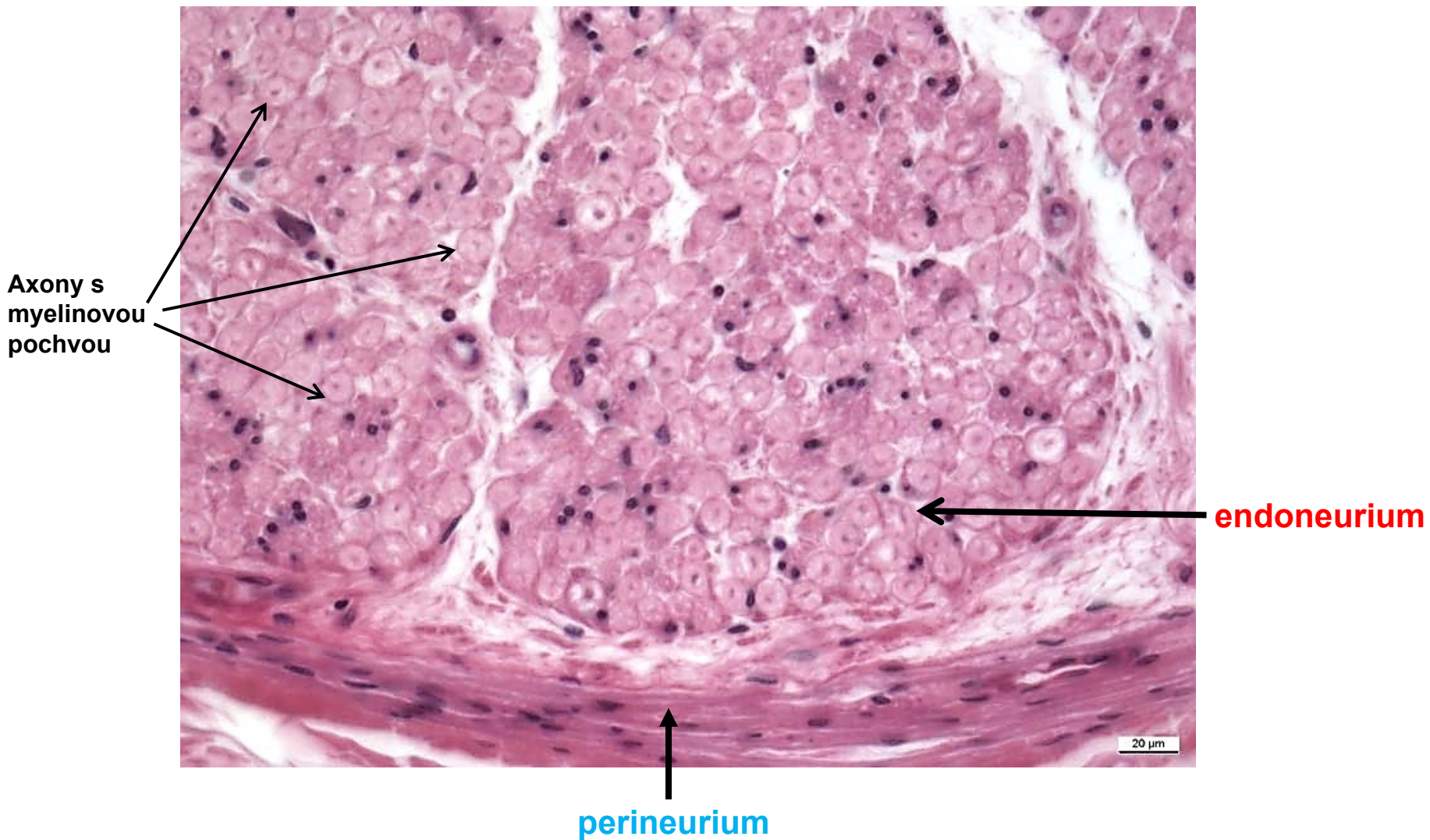

Nerve tissue – Development 1

Gastrulation

Formation of the three germ layers



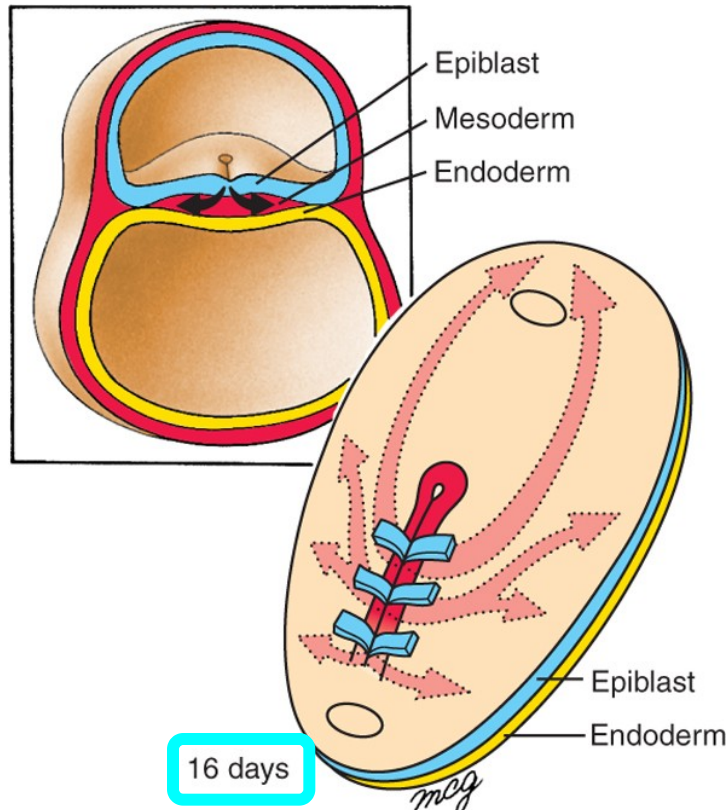

Ectoderm: outside, surrounds other layers later in development, generates **skin** and **nervous tissue**.

Mesoderm: middle layer, generates most of the **muscle, blood** and **connective tissues** of the body and placenta.

Endoderm: eventually most interior of embryo, generates the **epithelial lining** and associated **glands** of the **gut, lung,** and **urogenital tracts**.

Nerve tissue – Development 2

Neural Induction

In addition to patterning the forming mesoderm, the **primitive node** also sets up the **neural plate**



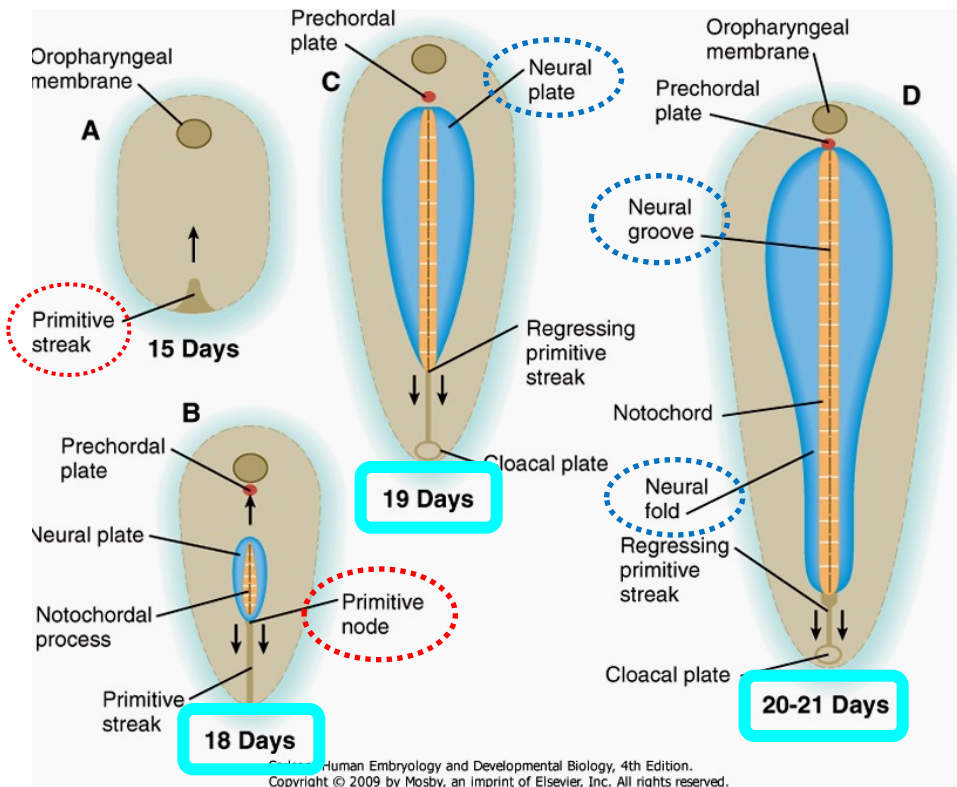

Endoderm + Mesoderm

BMP-4

Ectoderm to Skin

X

Primitive node

noggin
chordin
follistatin

BMP-4 antagonists

Ectoderm to Nerve tissue

Nerve tissue – Development 3

Neurulation

Folding and closure of the neural plate



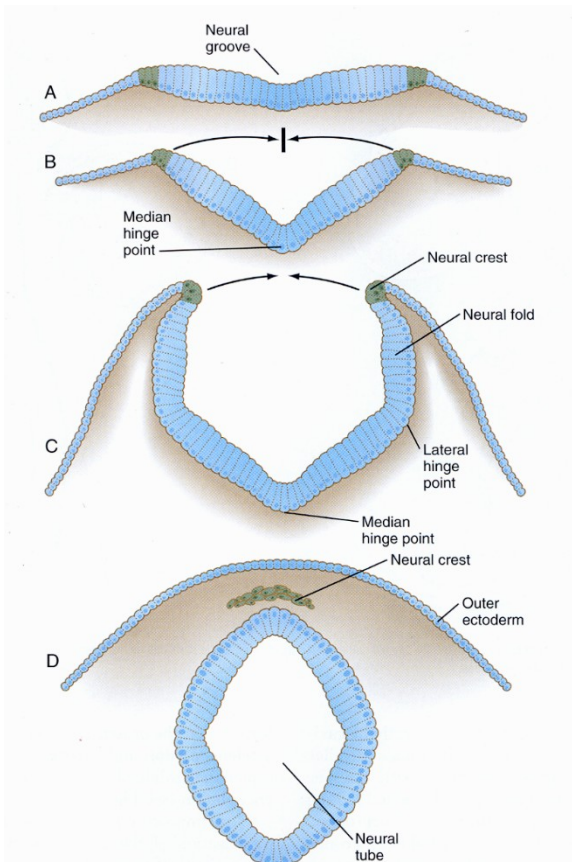

- **neural folds close**
- **neural crest delaminates** and migrates away
- **closure happens first in middle** of the tube and then **zips rostrally and caudally**
- **anterior neuropore closes around day 25**
- **posterior neuropore closes around day 28**



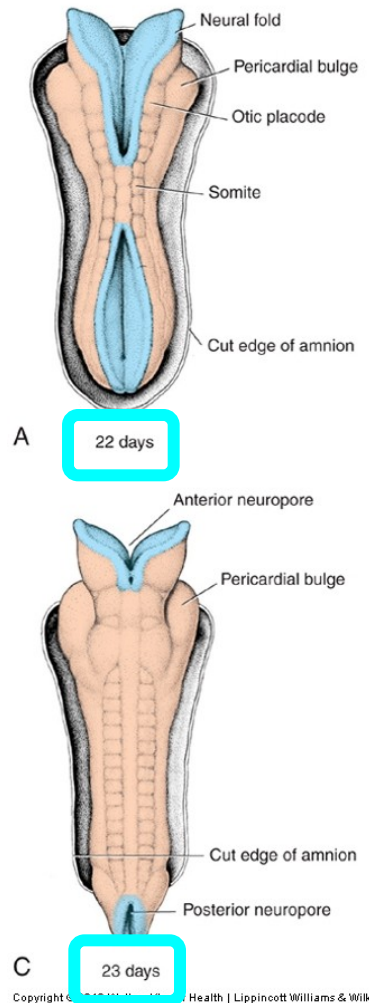

Nerve tissue – Development 4

The **early neural tube** is a pseudostratified epithelium

- The “**apical**” portion abuts the **central canal**
- The “**basal**” portion abuts the **surrounding tissue** (e.g. somites, notochord, etc.).
- Cell division occurs in the apical portion.



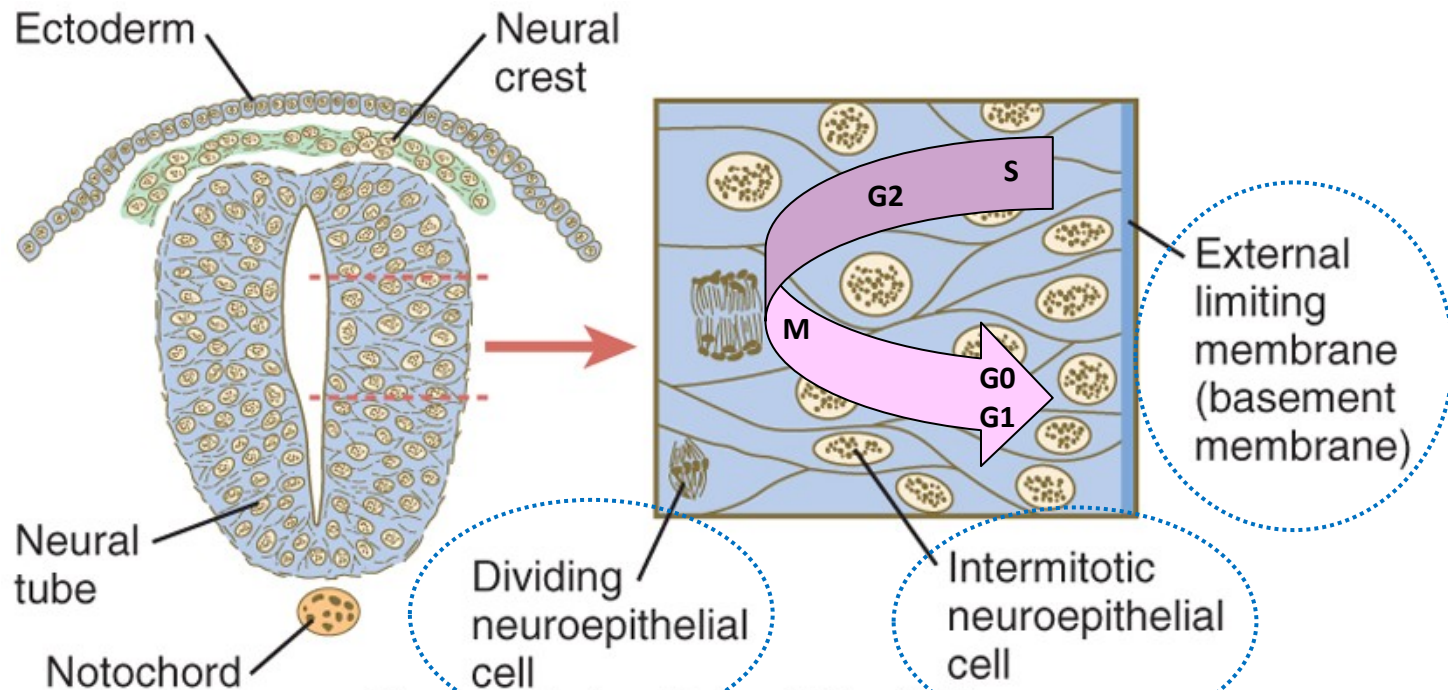

Nerve tissue – Development 5

Neural crest the “4th germ layer”



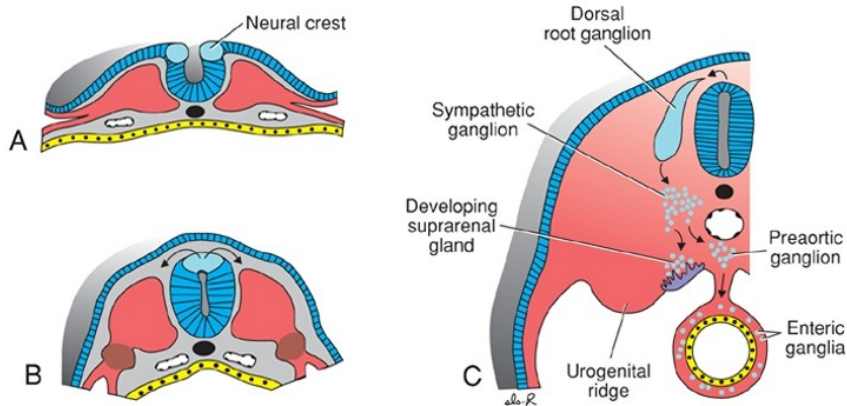

Signals from:

- Mesoderm
- Adjacent skin
- Neural plate

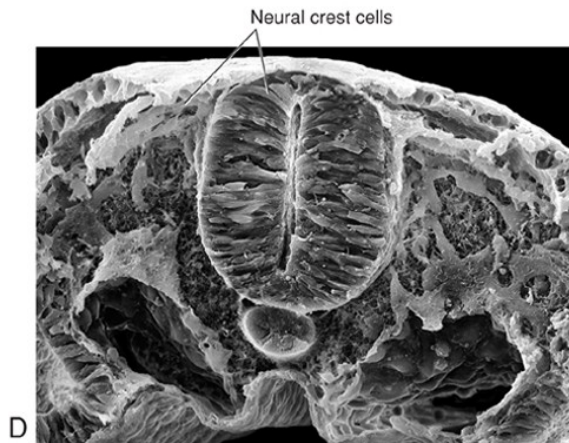

Neural crest cells

- Down-regulate cadherin
- Delaminate from neuroepithelium
- Transform into migratory mesenchymal cells
- Give rise to many cell types

Nerve tissue – Development 5

Neural crest derivatives

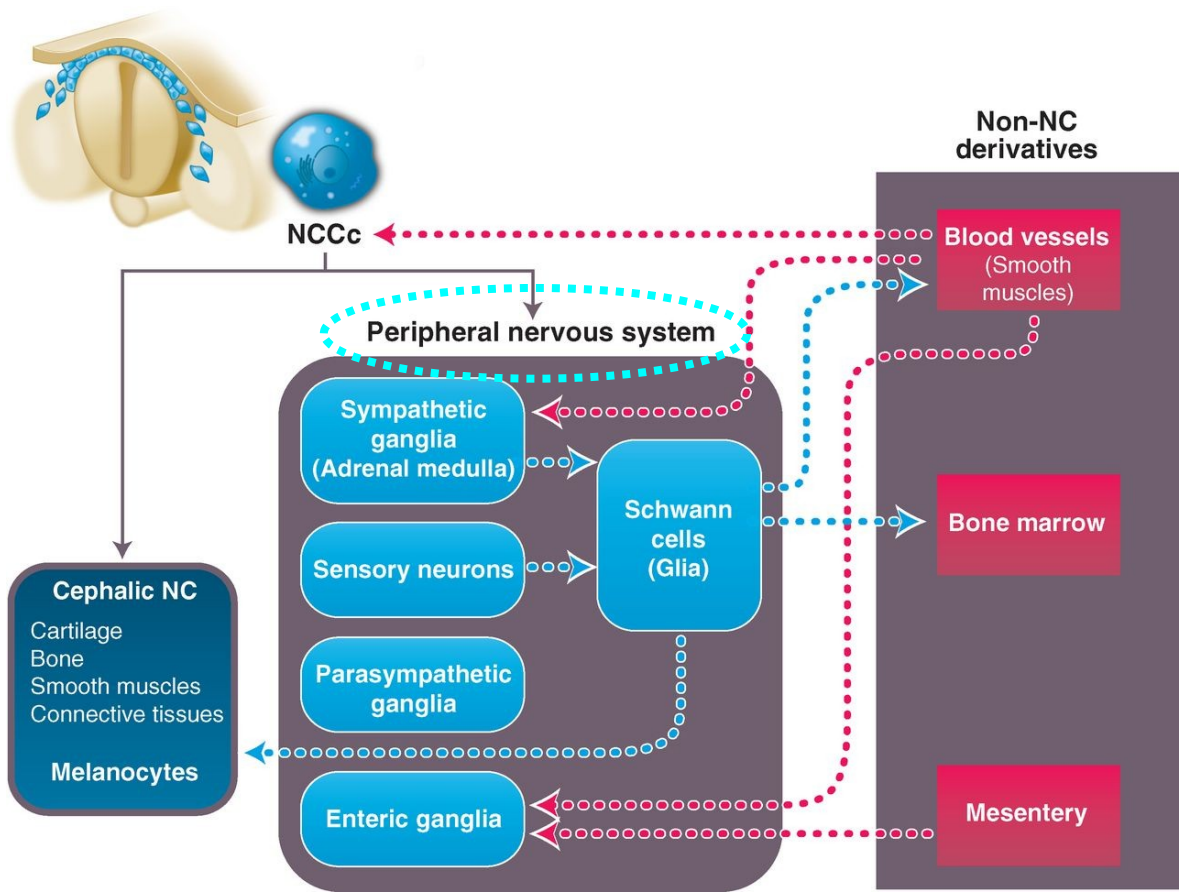

Nerve tissue regeneration - CNS

Stem / progenitor cells residing in some areas of adult brain

Life-long plasticity of CNS

- Sprouting new dendrites
- Synthesis of new proteins
- Changes of synaptic contacts



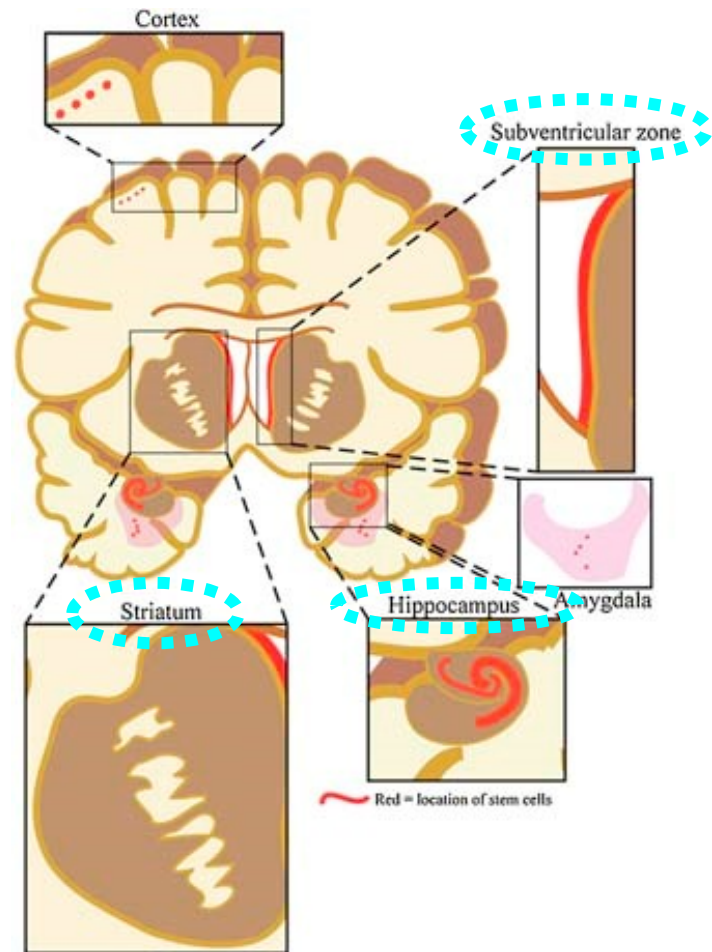

Nerve tissue regeneration - PNS

Axons and dendrites may be repaired if:

- Neuron cell body remains intact
- Schwann cells remains active and form tube
- Scar tissue does not form too rapidly



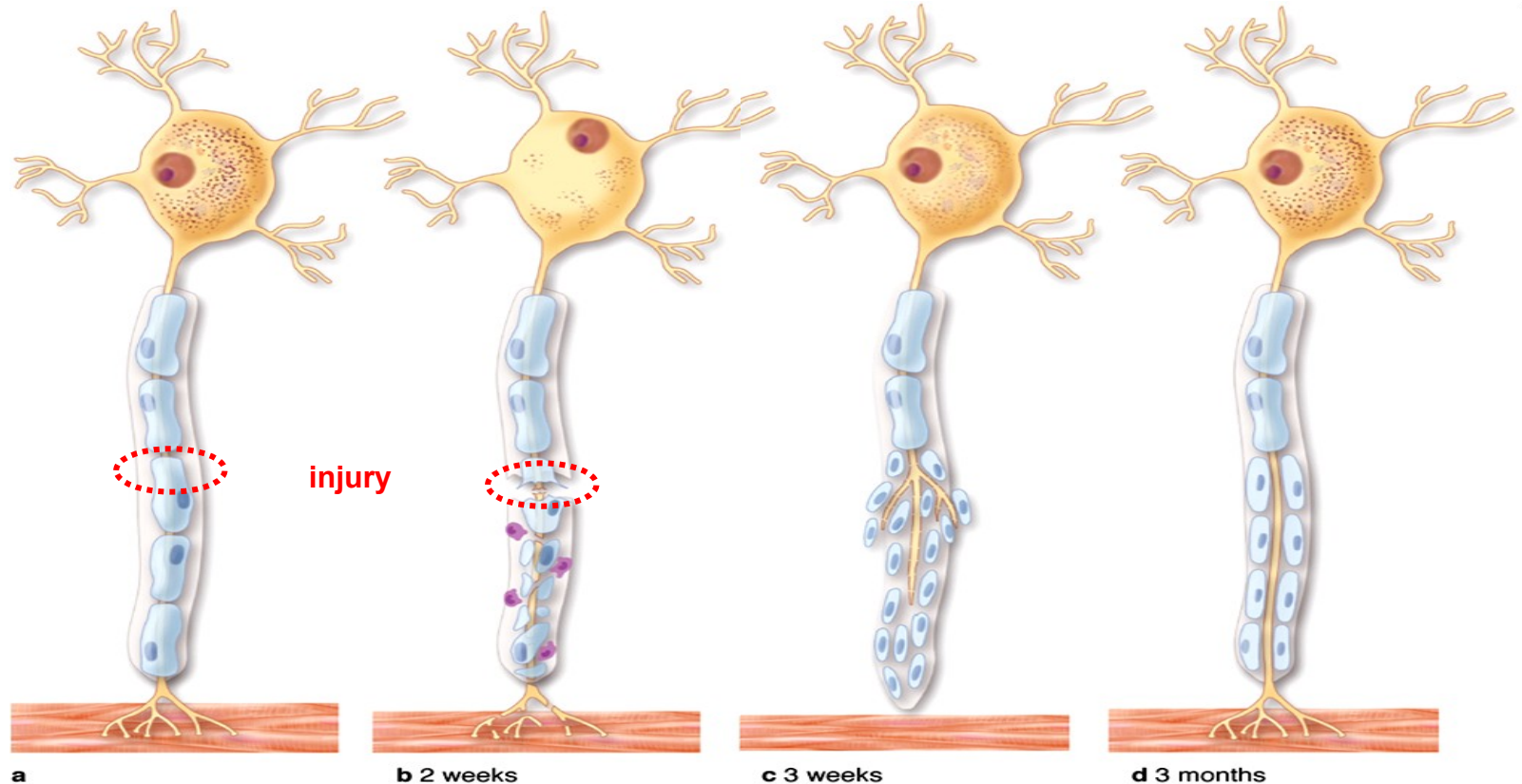

Breakdown of axon
Breakdown of myelin sheath

Schwann cells divide
Axon begins to grow
(1.5 mm/day)
Navigation by Schwann cells
Collaterals will die

Thank you for your attention !

**Questions and comments at:
ahampl@med.muni.cz**