Oral Histology and Embryology

PRACTICE

Mgr. Jan Křivánek, Ph.D.

Oral Histology and Embryology PRACTICE

1. practice

Introduction

Cards, sitting order

Organisation of practice

Attendance and substitution of missed lessons

Protocols

Tests (3. and 6. pract.)

Safety rules

Microscopic anatomy

Lips Tongue Palate Cheeks

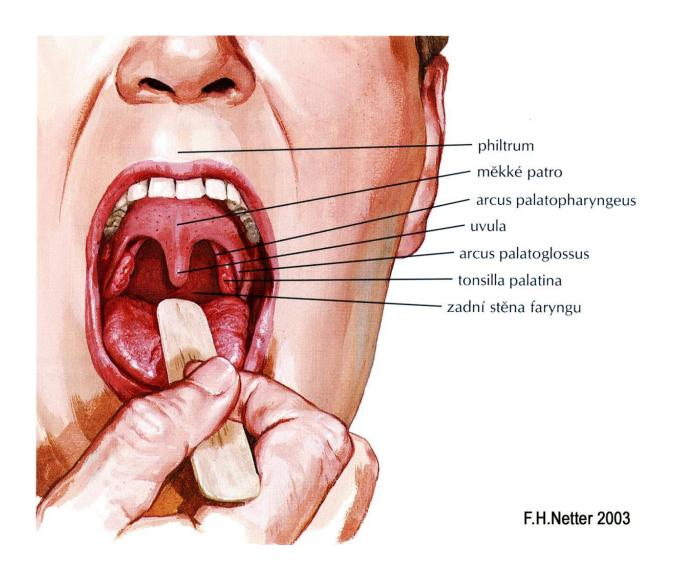

Oral cavity (cavitas oris)

vestibulum oris / cavitas oris propria

Borders

Lips, cheeks, hard and soft palates, caudally floor of cavity, faucial isthmus (connection to oropharynx)

Inside

Tongue, teeth, gums, tonsilla palatina

Major salivary glands:

gl. submandibulatis

gl. sublingualis

gl. parotis

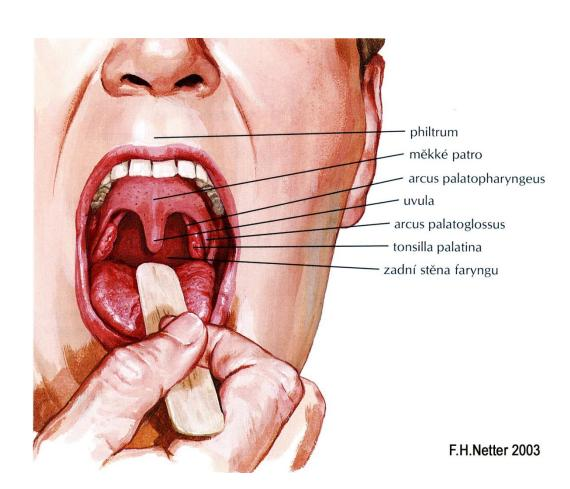

Oral mucosa

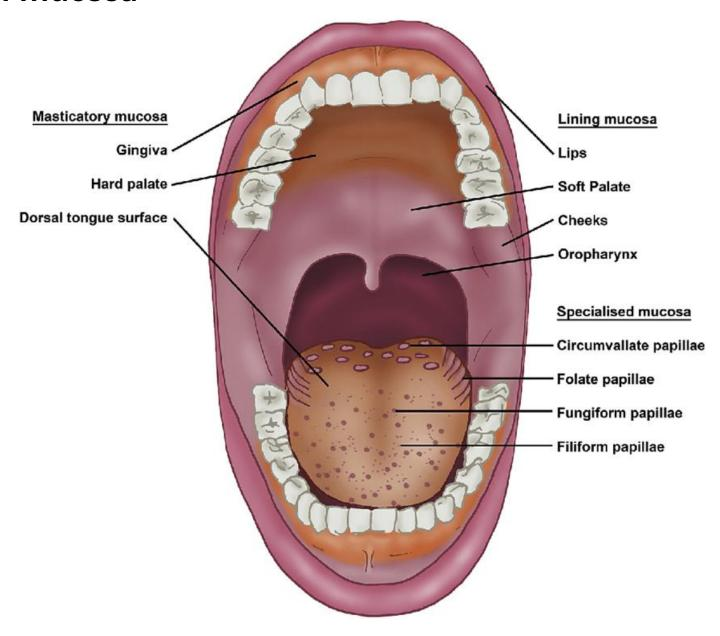

Oral mucosa

epithelium thick stratified squamous

nonkeratinized

Lining mucosa

keratinized

- Masticatory mucusa
- (Specialized mucosa)

Gingiva

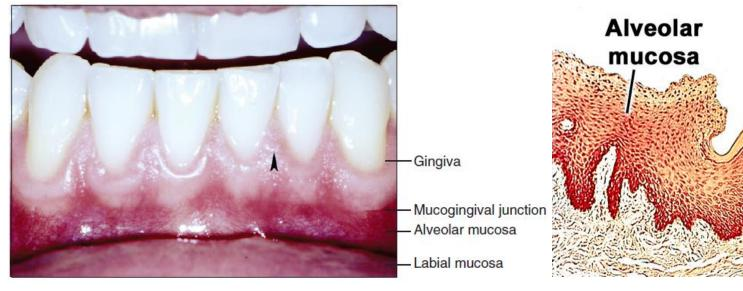

Lamina propria mucosae

Contains numerous of melanocytes or melanophages Multiple papilae projected against the epithelium. Their shape and density are spatially different (depends on different mechanical needs of oral mucosa)

Oral mucosa classification

Lining (65 %)

Inner part of lips, cheeks soft palate, inferior aspect of the tongue, floor of the mouth and alveolar

process (except of the gingiva)

tela submucosa located under mucosa soft and slightly movable (submucous coat) lamina propria from loose connective tissue

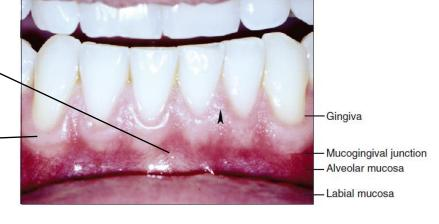

Masticatory (25 %)

Hard palate and gingiva
epithelium keratinized
tela submucosa is missing

lamina propria composed from dense collagenous of irregular type and firmly connected with

periosteum (mucoperiosteum)

Specialized (10 %)

dorsal surface of the tongue mucosa protrudes into papillae tela submucosa is missing

lamina propria connected with aponeurosis linguae

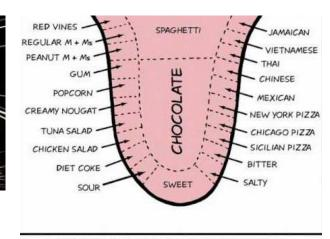

AREAS OF THE HUMAN TONGUE

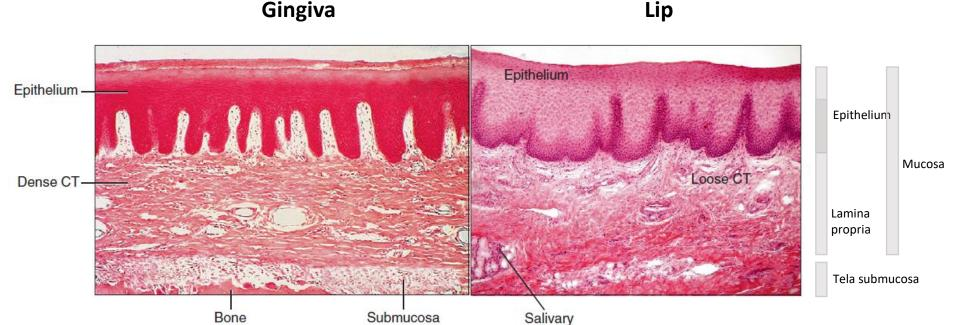

Masticatory mucosa

- Lamina propria from dense collagenous connective tissue of irregular type
- Firmly connected to periosteum (mucoperiosteum)

Lining mucosa

gland

- Lamina propria from loose collagenous tissue
- Tela submucosa under mucosa
- Mucosa is slightly movable

B, In histologic sections, the **gingival** epithelium is seen to be tightly bound to bone by a dense fibrous connective tissue (CT), whereas the epithelium of the **lip (C)** is supported by a much looser connective tissue.

Oral mucosa regeneration

Oral epithelium turnover time: 4 - 24 days

Significant local differences

Gingivo-dental junctional epithelium

Gingiva affixa epith. (masticatory mucosa)

Taste buds

Lining epith. of <u>lips and cheeks</u> mucosa

Lining epith. of the <u>floor of mouth</u>

Masticatory epithl. of <u>hard palate</u>

4-6 days

10 days

10 - 14 days

14 days

20 days

24 days

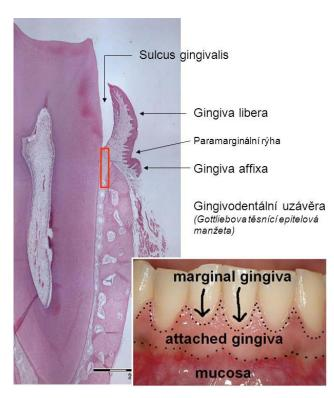

Epidermis of the face and neck frontal side 7 days Epidermis (rest) 30 days

(faster turnover time in case of the face is probably caused by inductive effect of the ectomezenchyme)

Lip

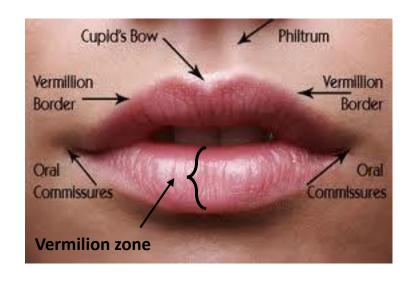

Sagitally:

- ventral aspect of the lip
- dorsal aspect of the lip
- a) lamina epithelialis mucosae -
- stratified squamous epithelium
 - b) lamina propria mucosae -

loose areolar connective tissue

- m. orbicularis oris
- vermilion zone

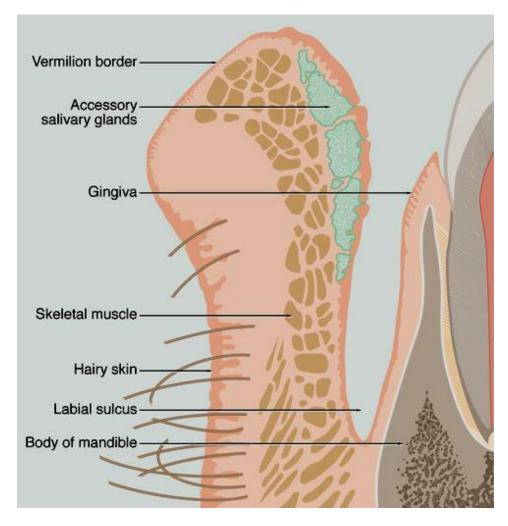

Why do the lips have a red color?

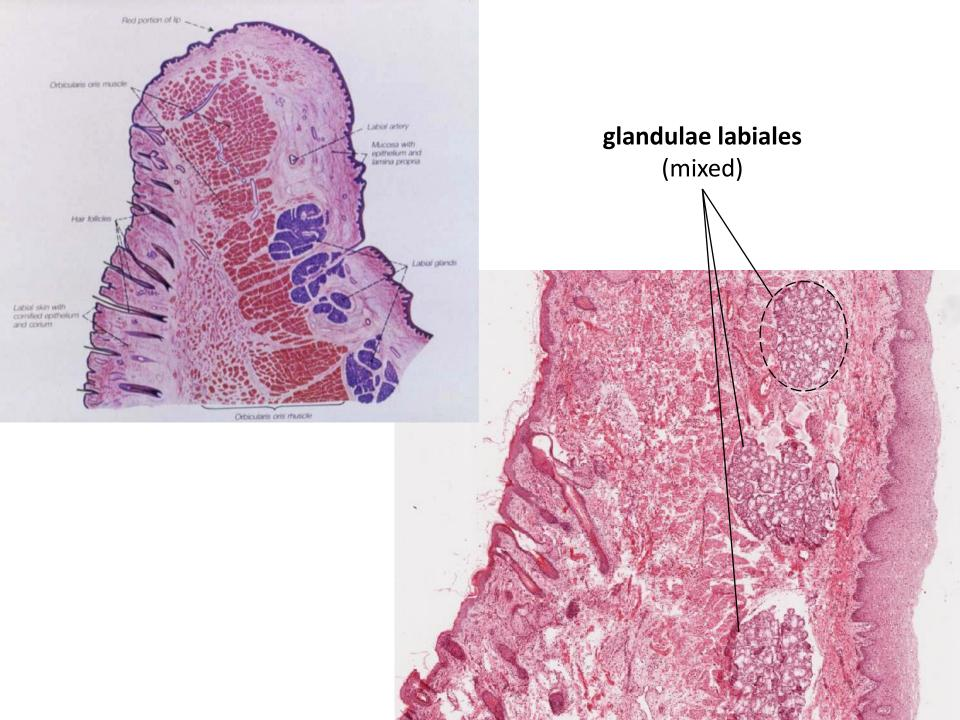

Lip (skin side)

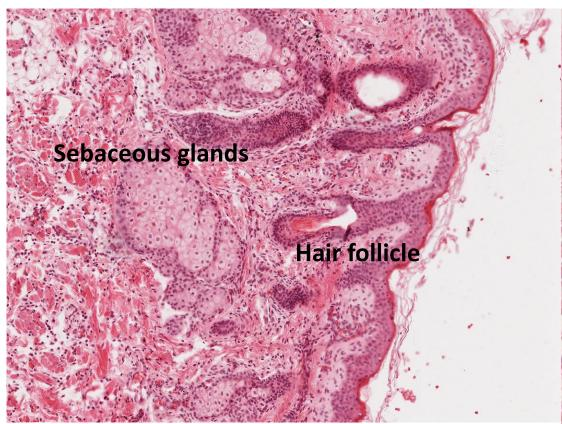

Ret (mucous side)

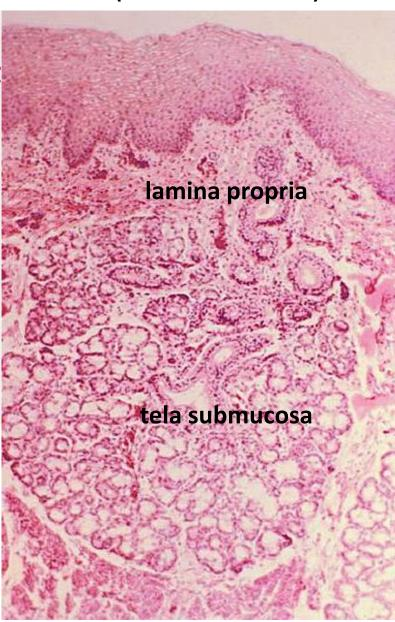

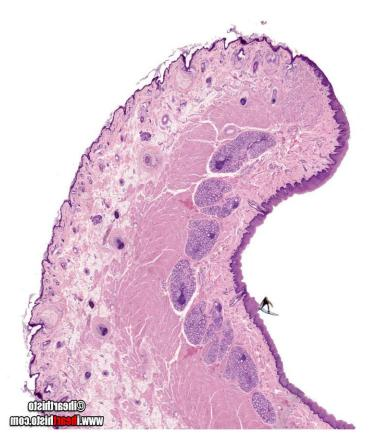

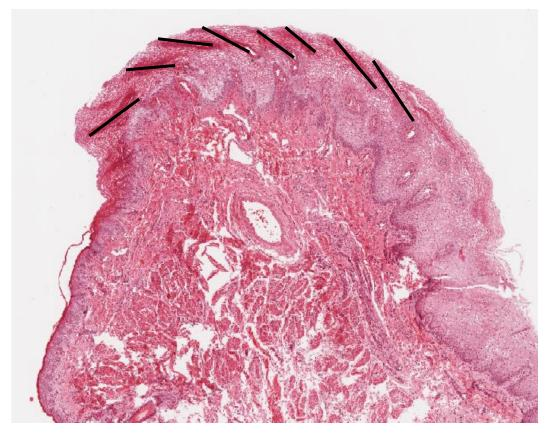

Adult

Newborns vermilion zone can be divided into:

```
PG - pars glabra (Glabra = flat)PV - pars villosa (Villosa = vilous)(PM - pars mucosa)
```

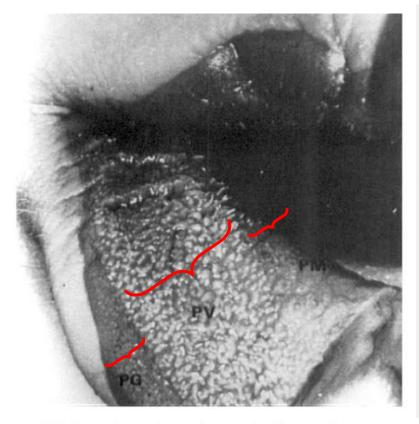

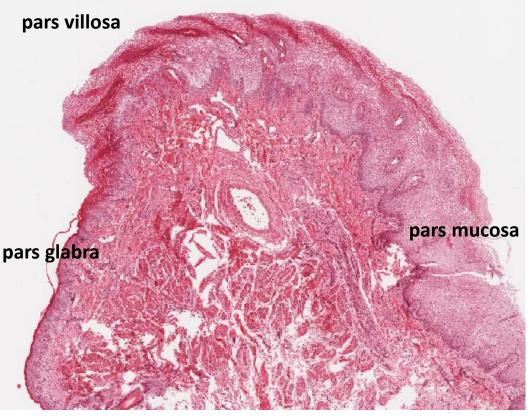

FIG. 1.10. Lips and commissure of mouth of a 39-week-old fetus.

Newborns vermilion zone

ventral (skin) and dorsal (mucous) side are connected by vermilion zone

NEWBORNS vermilion zone can be divided into:

pars glabra (2 mm) more narrow, ventral pars villosa (asi 4 mm) wider, dorsal

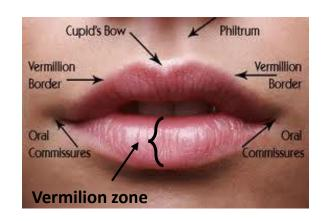

Pars glabra

- Stratified squamous epithelium with keratinization signs
- Lamina propria protrudes by higher papillae than dermal papillae
- In 50 % small sebaceous glands are in lamina propria

Pars villosa

- Thick stratified squamous epithelium
- Numerous and slender papillae, which form the labial torus (torus labialis)
- Papillae are HIGHLY VASCULARIZED and contains numerous of sensitive NERVE ENDINGS
- Facilitates firm connection with the nipple during breastfeeding

zonation of the vermillion zone disappears with advanced age of a child



Cheek (bucca)

Histologically similar to the lip

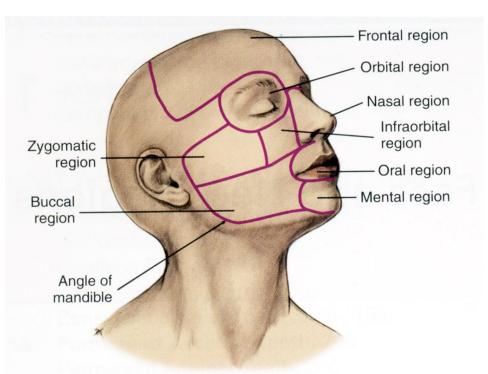

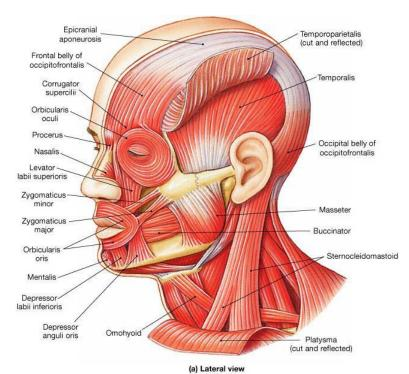

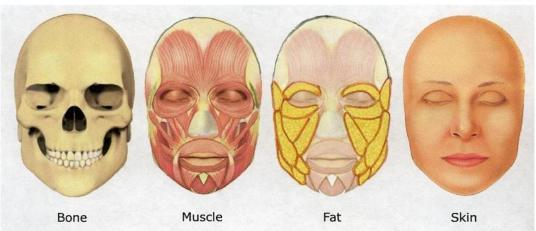

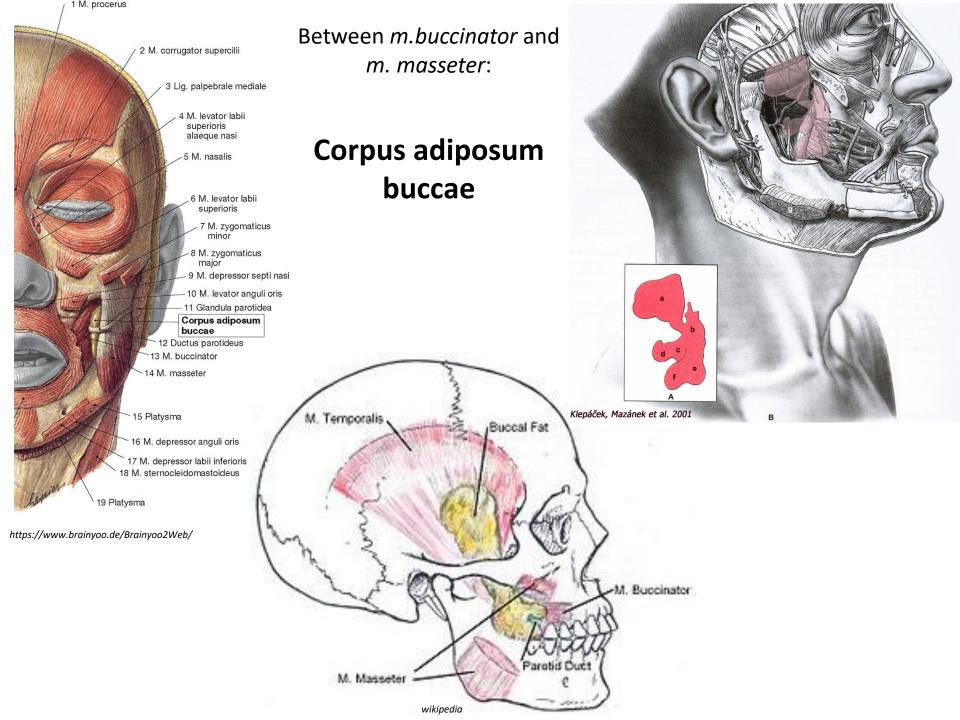

Palate

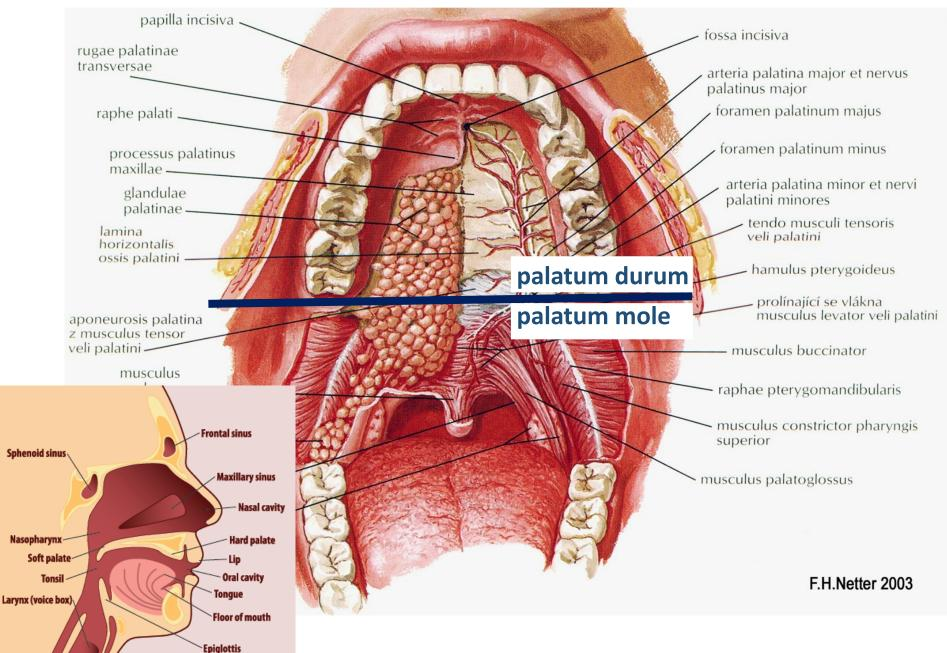

Hard palate (palatum durum)

Masticatory mucosa:

- Epithelium stratified squamous keratinizing
- Tela submucosa missing

Huge regional variability:

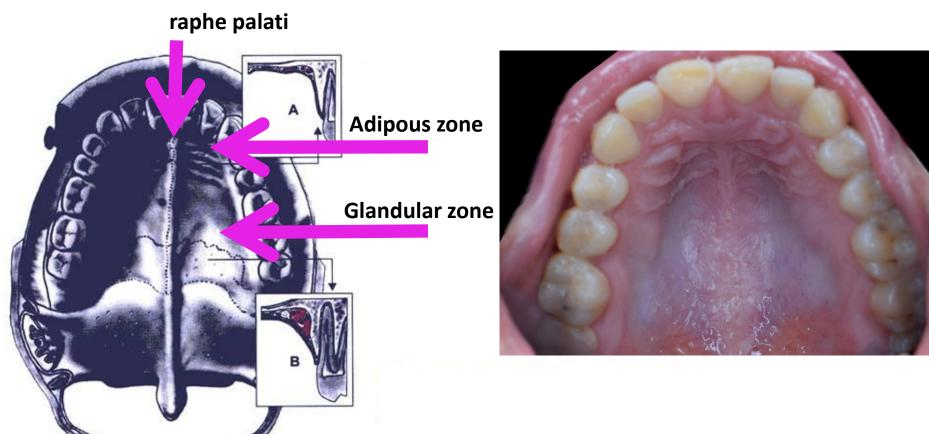

Local differences in hard palate structure

Palatal raphe

Midline from the incisive papilla to soft palate, mucosa without glandulae and adipocytes

Foramen incisivum

- Location on the papilla incisiva
- Maintains connection with nasal cavity before birth is closed

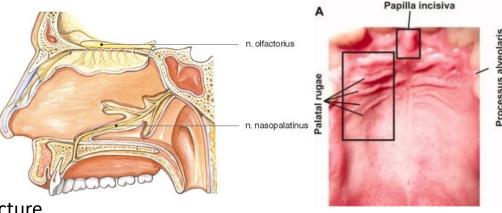

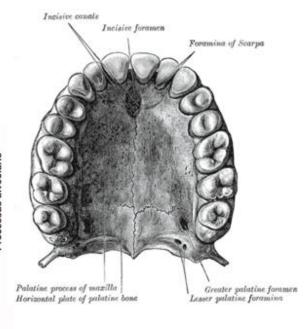

Paired structure

Adipose zone

- Medially divided by papilla incisiva and raphe palati, Laterally bordered by gingiva and premolars
- Mucosa is thickened into 3-5 transversal plicae *plicae palatinae transversae*, core of plicae is formed by stripes of dense colagenous connective tissue interlaced with adipocytes

Glandular zone

- Paired structure
- Mucosa is smooth and contains true mucous glands gll. palatinae

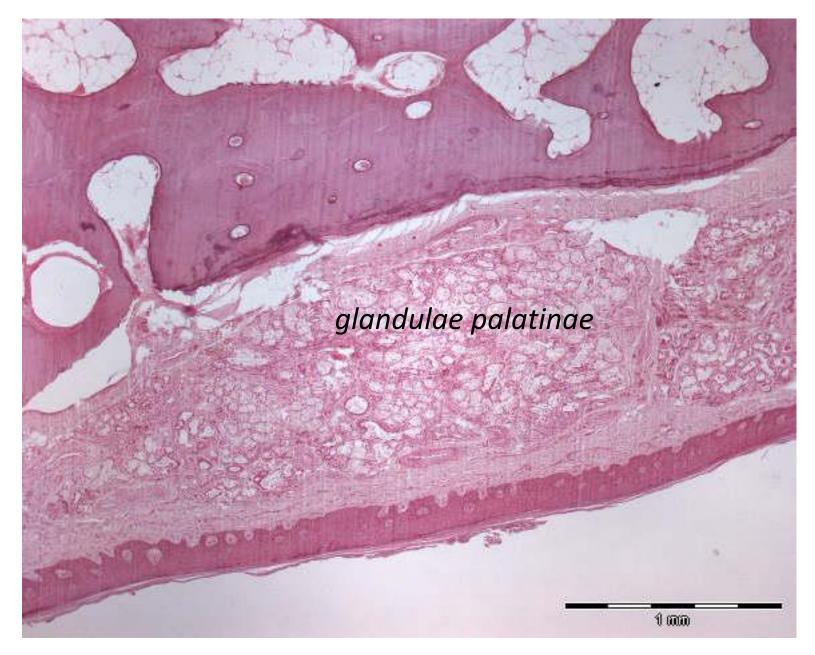

Hard palate – glandular zone (frontal view)

Vomeronasal organ (organon Jacobsoni)

- RUDIMENTARY in human
- Under nasal septum musosa anteriorly to and above the incisive duct
- 2- 6 mm long, dead-end thin canal
- Well developed in reptiles the olfactory organ
- Chemoreceptors

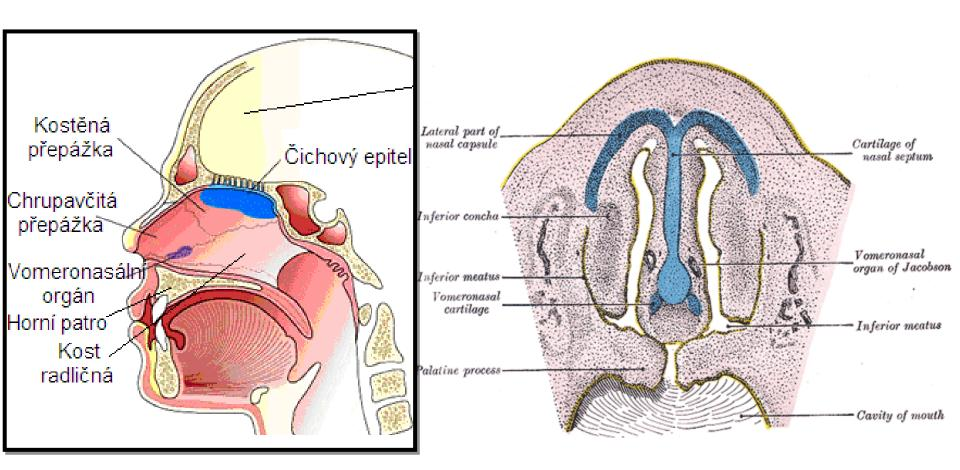

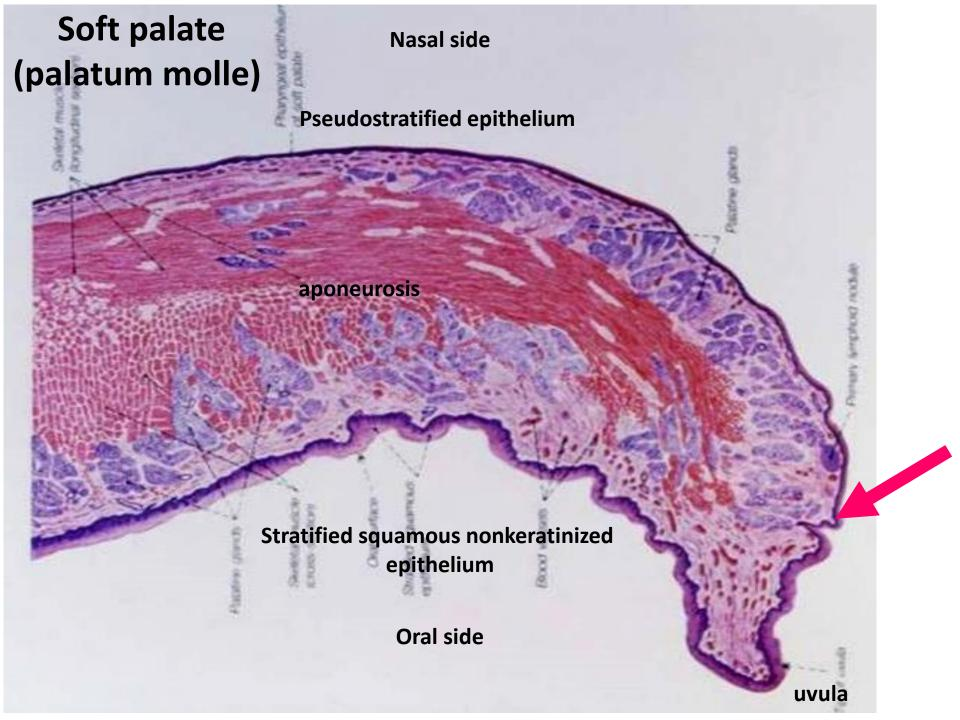

Transitional zone on nasopharyngeal side

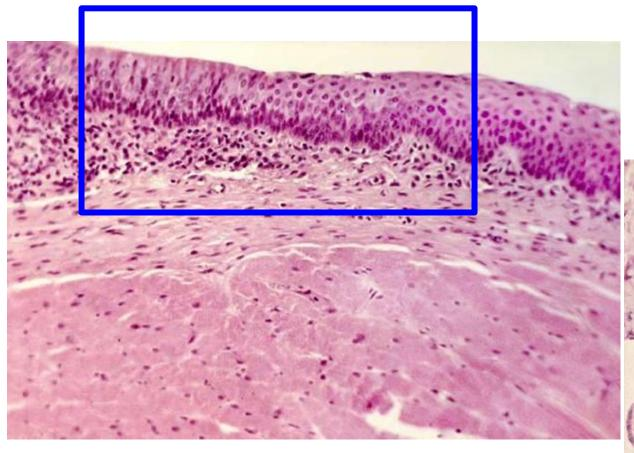

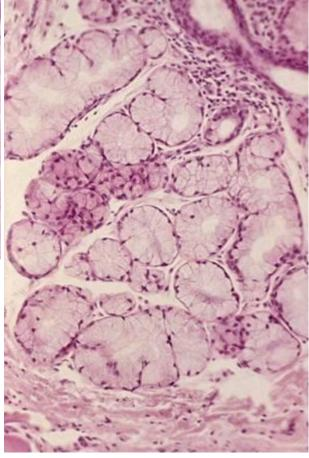

Mixed gll. nasales (nasal side)

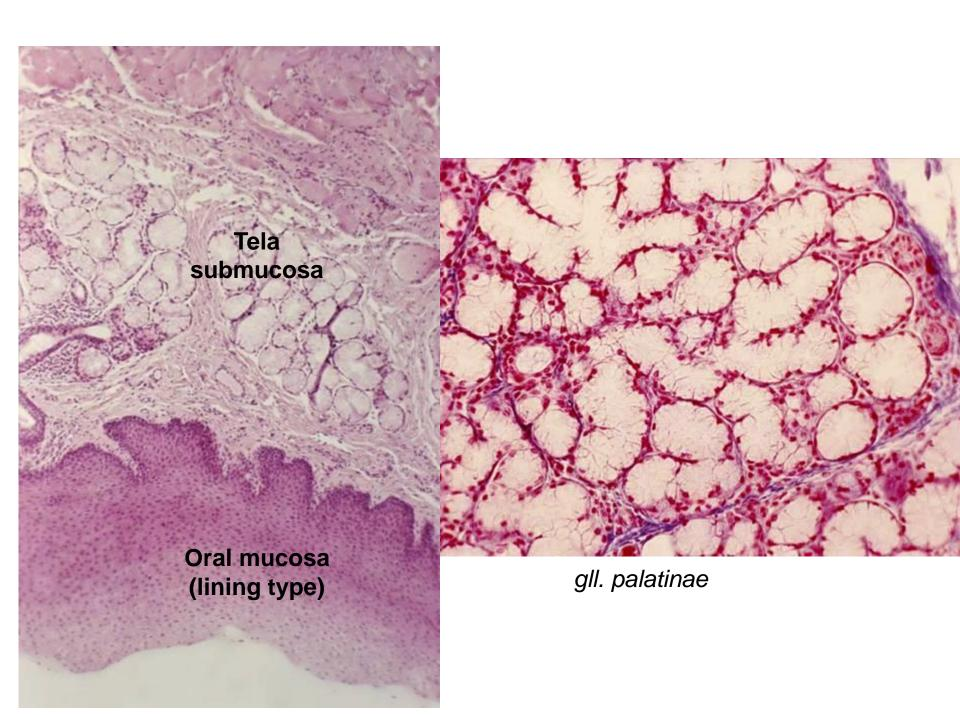

Soft palate(palatum molle)

- Movable mucosal fold terminated by a uvula uvula (gr. staphylos)
- Interposed between the oral cavity and nasal fossae

Core tissue - *aponeurosis palatina*, composed of tendons and muscles of striated muscles (mostly *m. tensor veli palatini*)

- Nasal aspect mucosa of respiratory passages and tela submucosa with <u>mixed</u> glandulea (glandulae nasales)
- **Oral aspect** lining mucosa, dorsally passes to the nasal aspect (over uvula) between mucosa nad aponeurosis is submucous coat with <u>mucinous glandulae</u> (glandulae palatinae)

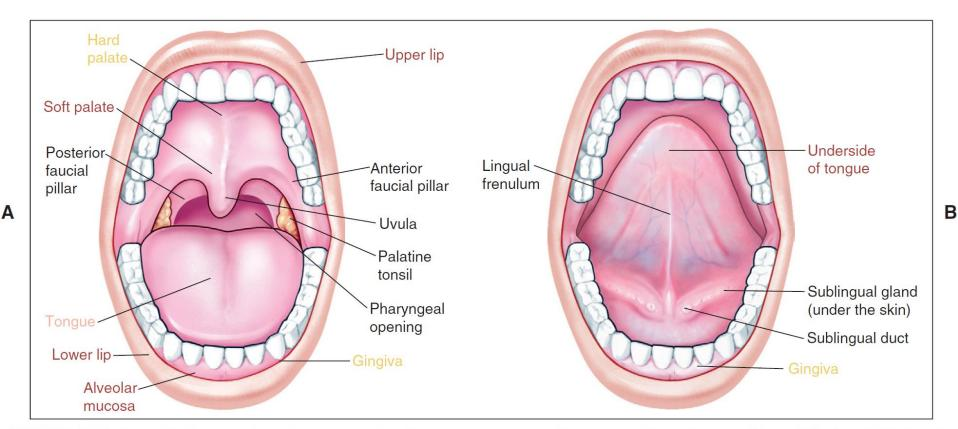

FIGURE 12-1 A and **B**, Anatomic locations occupied by the three main types of mucosa in the oral cavity. (From Thibodeau G, Patton K: *Anatomy and physiology,* ed 6, St Louis, 2007, Mosby.)

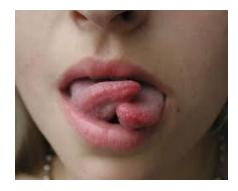

Tongue

Lingua (lat.) Glossa (gr.)



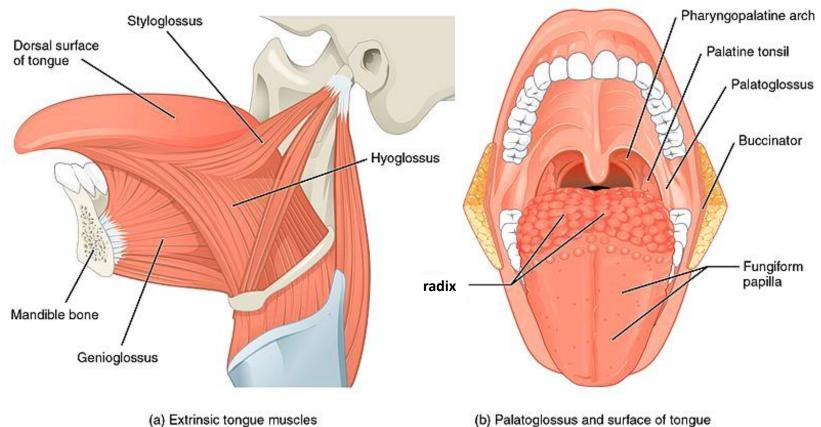

Base: intra- and extraglossal striated muscles

Evulutionary: developed in terrestrial vertebrates and amphibians (tetrapods) from muscles of oral floor

Root Body-Apex-

Surface

Dorsum linguae

Specialized oral mucosa

Inferior aspect

Lining mucosa

Fibrous parts

aponeurosis linguae very stiff fibrous membrane

septum linguae Composed from dense collagenous tissue

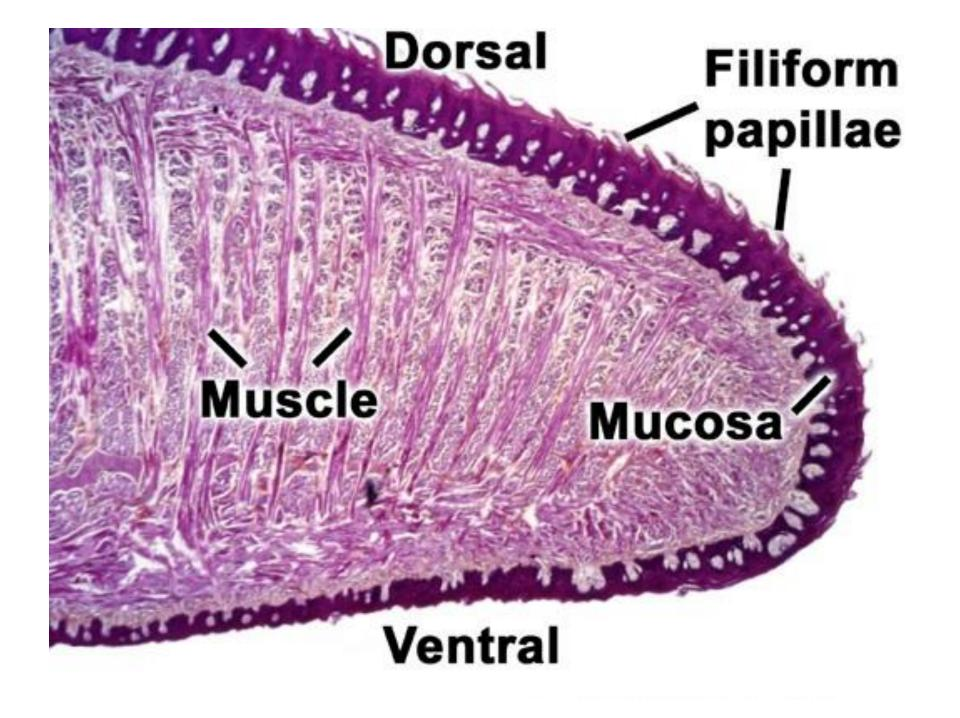

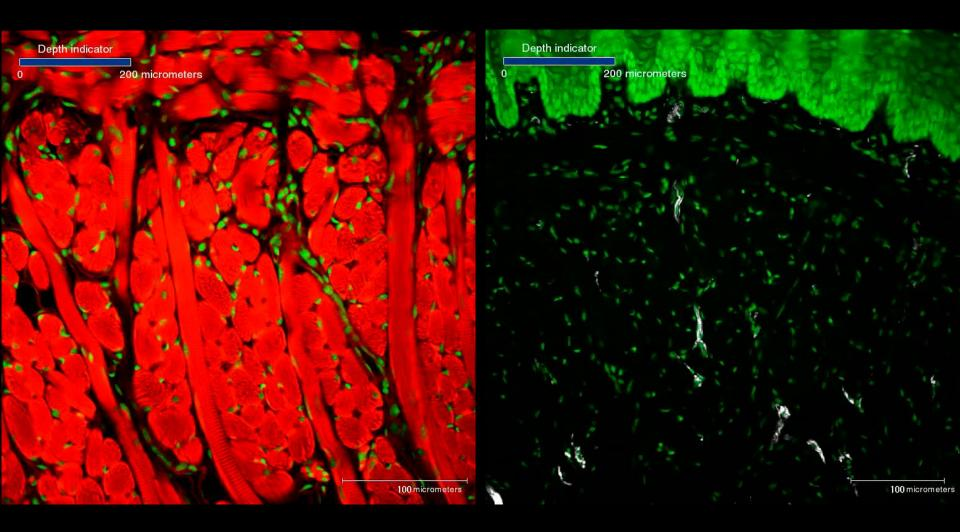

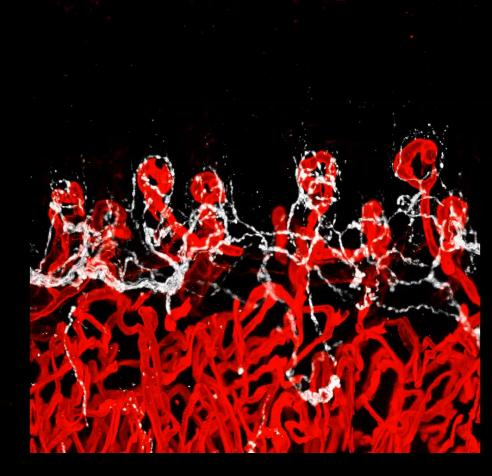

100 micrometers

Dorsum lingue

Specialized oral mucosa

- Firmly connected with *aponeurosis linguae*
- Rough surface
- Mucosal outgrowths lingual papillae
- Covered by nonkeratinized squamous stratified epithelium (except of papillae filiformes)

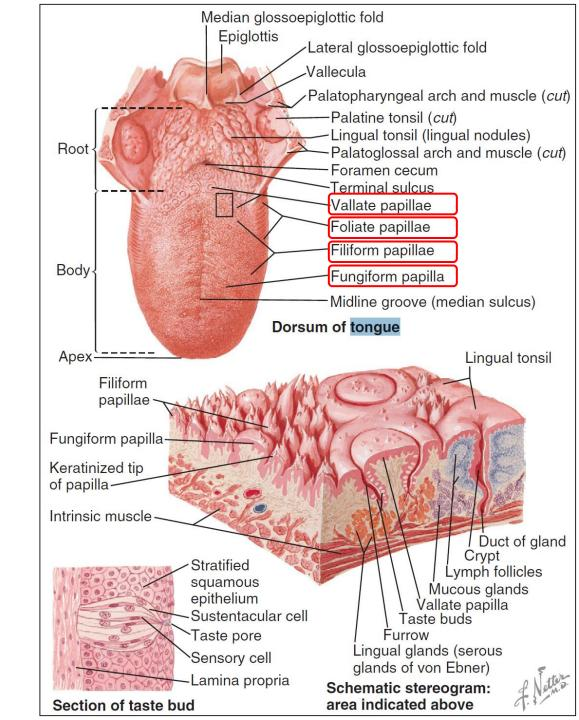

Papillae filiformes

The most abundant and distributed over the entire dorsal surface of the tongue; Brush-like appearance (0.5-1 mm in height, 0.2-0.3 mm in width); The stratified squamous epithelium is often cornified

Papillae fungiformes

Mushroom-shape (0.5-1.5 in height, 0.5–1.0 mm in width) Taste buds in epithelium

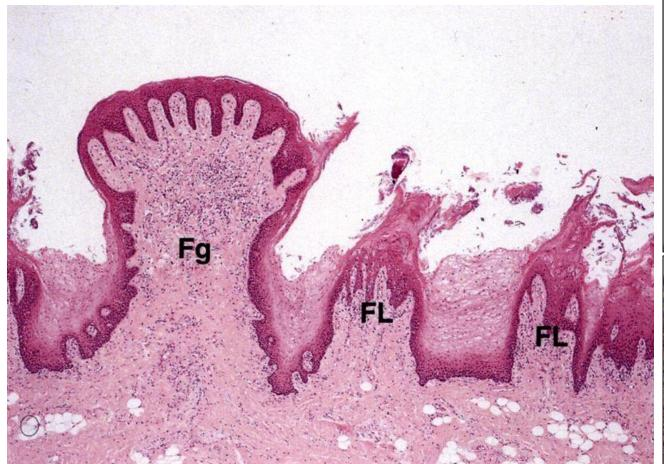

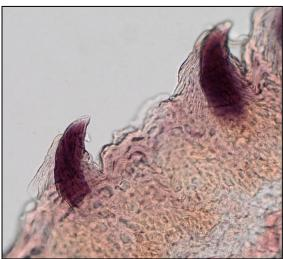

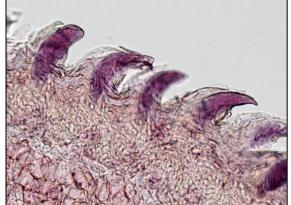

Keratinisation differences

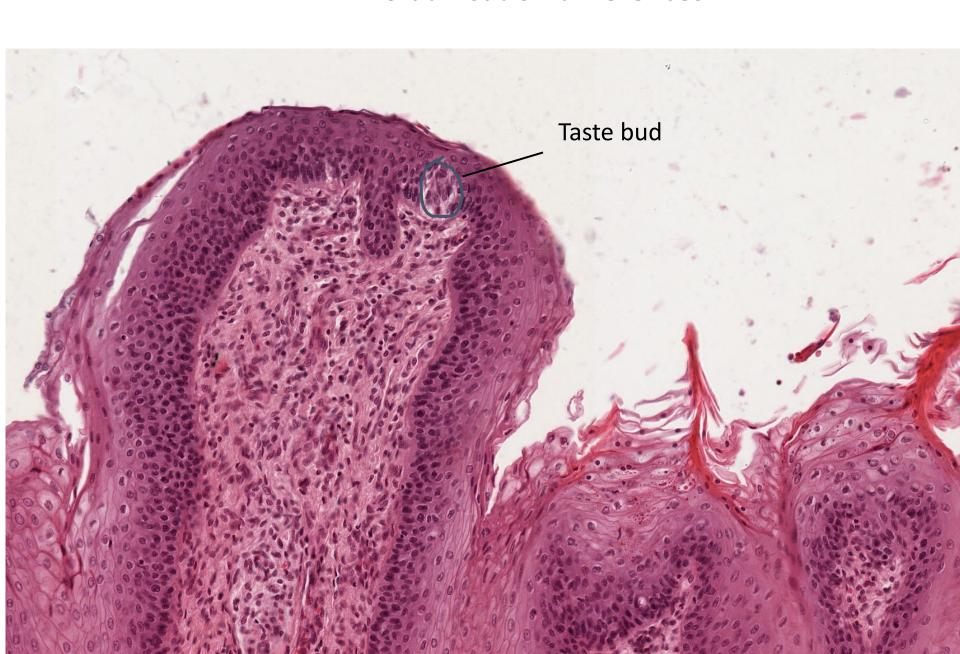

Papillae vallatae (Papila circumvallata)

Largest (1-4 mm in height, 1-3 mm in width), 7–12 just in front of sulcus terminalis, submerged into mucosa. Deep circumpapillary furrow.

Taste buds

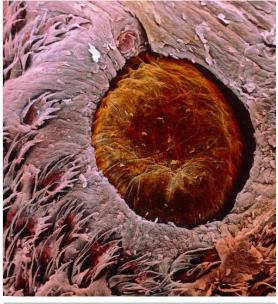

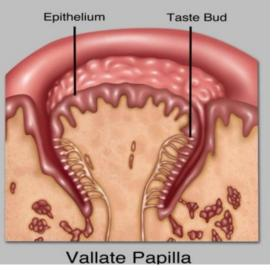

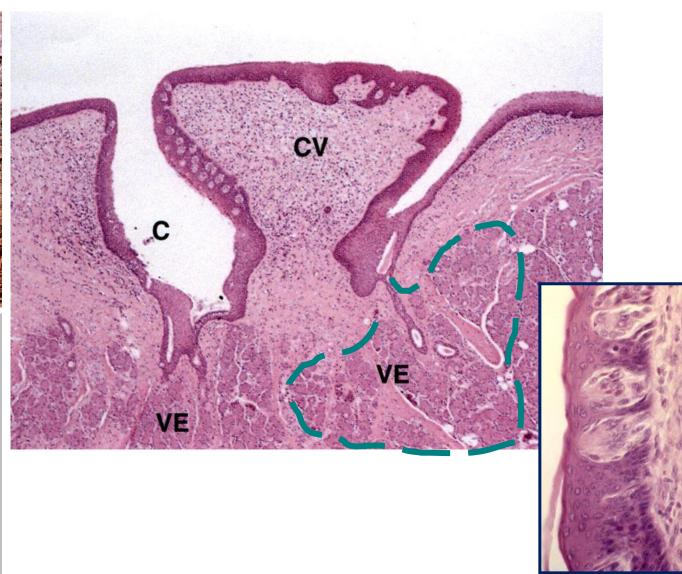

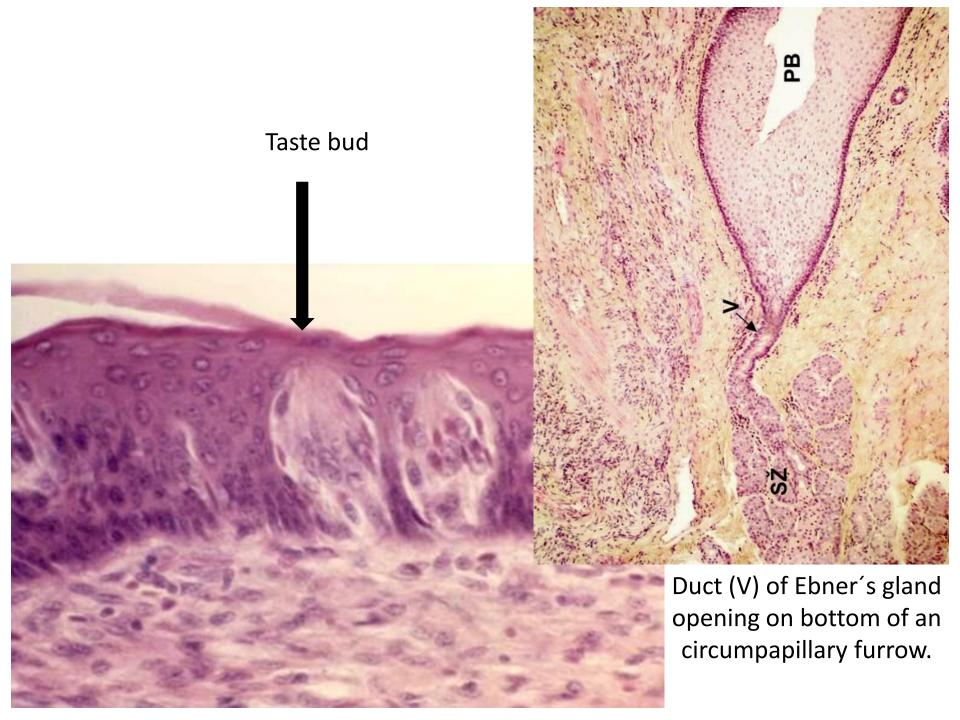

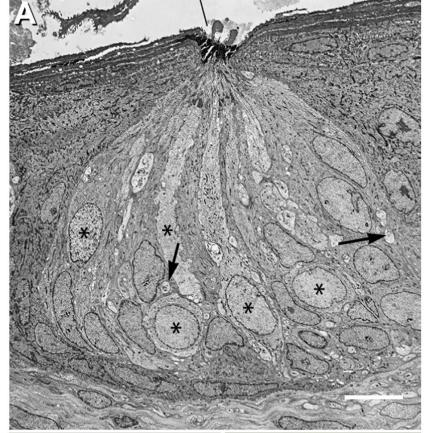

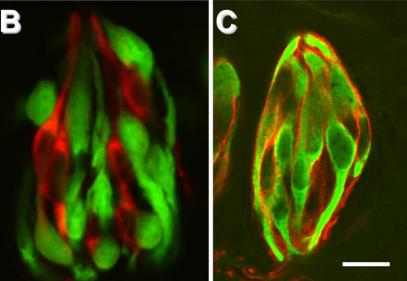

TASTE?

Basic tastes:

Sweet Salty Sour Bitter Umami

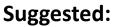

Fatty Metalic

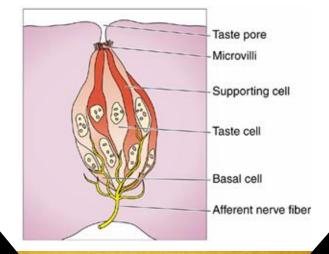



Samples:

- labium oris (1)
- palatum molle (5)
- apex linguae (2)
- papilla vallata (3)