



Enamel

(enamelum, enamel, email, substantia adamantina, s. vitrea)

Enamel, cementum

Jan Křivánek

7. 4. 2022

ENAMEL

(enamelum, email, substantia adamantina, s. vitrea, sklovina)

- Tissue covering tooth crowns
- Ectodermal origin
- Hardest tissue (fragile) in the vertebrates bodies
- Acelular

Thickness:Permanent dentition	+- 2,5 mm
Primary dentition	+- 1,3 mm
Tooth neck	+- 0,1 mm

Physical properties

- Refractive index: 1,62; density: 2,9 g.cm⁻³,
- Mohs scale hardness 5
- **Translucent**, color white shades depends on thickness and mineralization degree

Grey-white – occlusion sides
White – middle part of crown
Yellowish – near the neck (dentin bellow)

High resistence to abrasion

- Denser, harder and less porous in the surface (aprismatic)
- Hardness is decreasing towards DEJ (dentino-enamel junction) and from top of crown towards the neck



Chemical composition

Inorganic 96 - 97 % Water 2 - 3 %

Organic 1 %

- Hydroxyapatite building hexagonal crystals
- Fluoroapatite (more on the surface of enamel), it is harder
- Main elements: Calcium, fluoride, magnesium, phosphorus (and others).
- Deposition of other elements (e.g. lead) due to environmental pollution once depositite, always there.



Chemical composition

Inorganic 96 - 97 %

Water 2 - 3 %

Organic 1 %

NON-collagenous proteins

a) Amelogenins

- 90 %
- Main product of ameloblasts secretory stage
- Spherical polymers, regulation of enamel prisms growth

b) Non-amelogenins:

- Enamelin Nucleation and direction of growth regulation of crystals
- Ameloblastin Adhesive molecule
- Kalikrein 4 Protease secreted by ameloblasts in the final sectretory stage
- Tuftelin Stabilizes connection to dentin

c) Proteins with enzymatic activity

- Metaloproteases (MMP20) amelogenin degradation
- Alkalic phosphatase, phosphomonoesterase and serinprotease 1

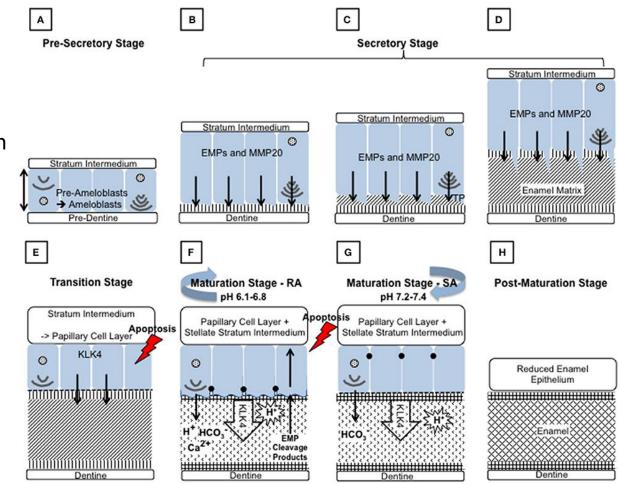

Microscopis structure

Complicated and species-specific inner structure

Enamel prisms (prisms and interprismatic substance), +-1 μm wide

Direction: from DEJ up to the surface, approx. 8,5 milions (incisivi)

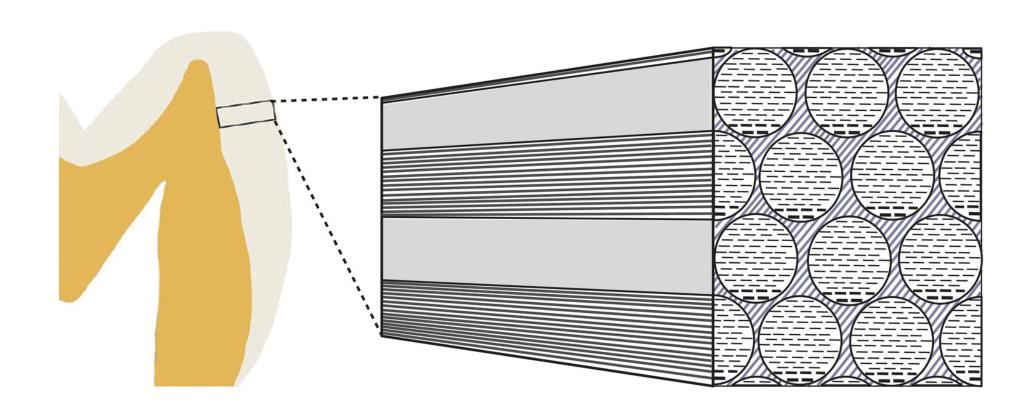

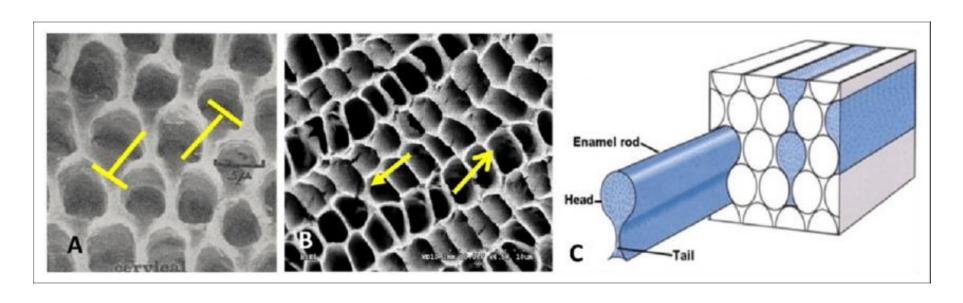

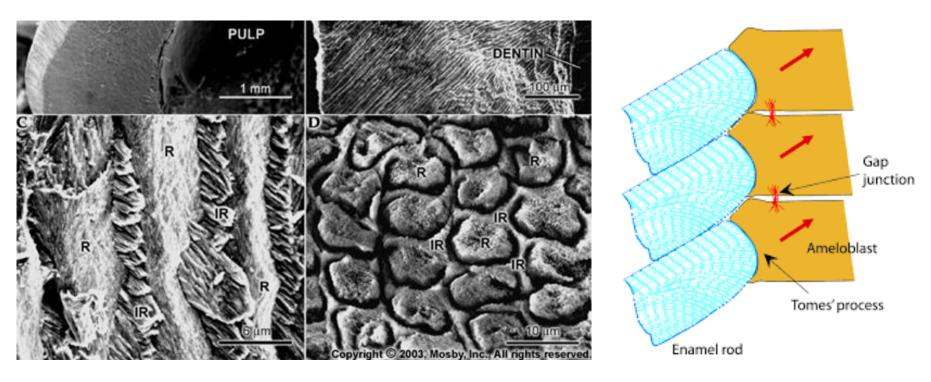

Prisms ultrastructure

Consists of longitudinal arranged crystals of hydroxyapatite, inserted into proteinous matrix (amelogenins, non-amelogenins) Interprizmatic substance structure is the same, but crystals are laid down under different angle

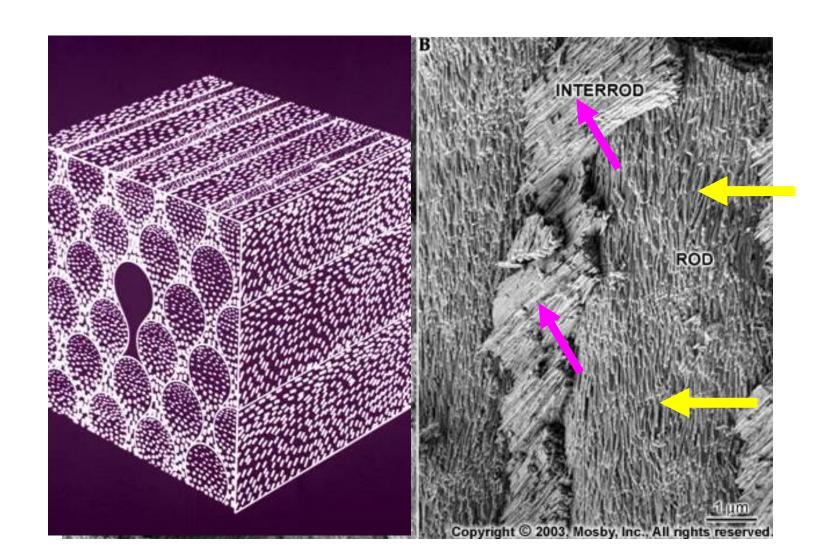

Enamel decussation pattern (rodents)

- Very precise and homogeneous organization of enamel microstructure
- Little differences within different species

Heterosminthus gansus

(late Miocene)

Fundamental mechanisms controlling decussation pattern formation are evolutionary conserved



Wood Mouse (Apodemus sylvaticus)

Mus musculus

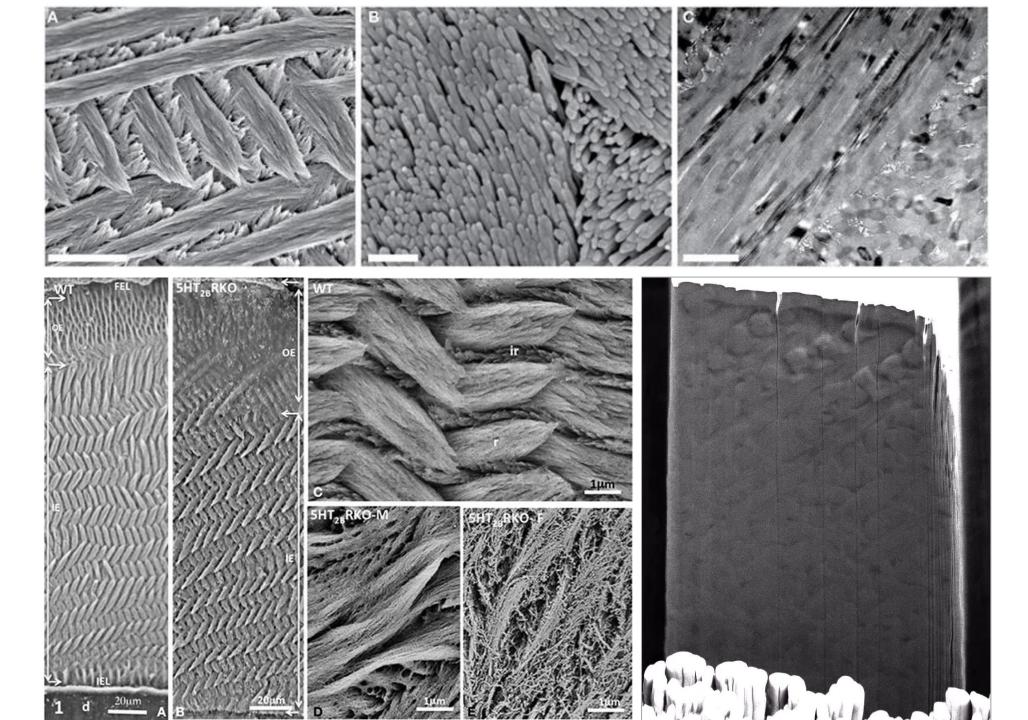



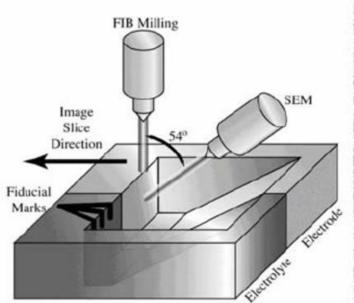



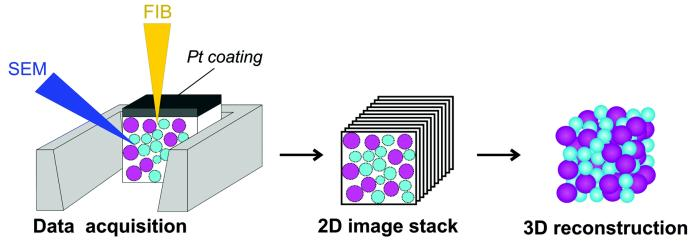

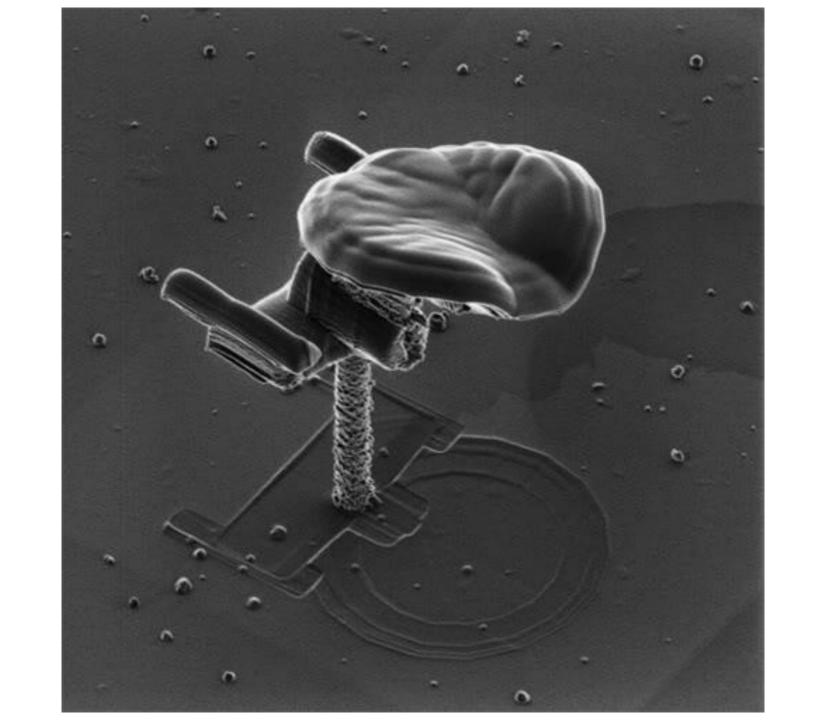

External characteristics of enamel

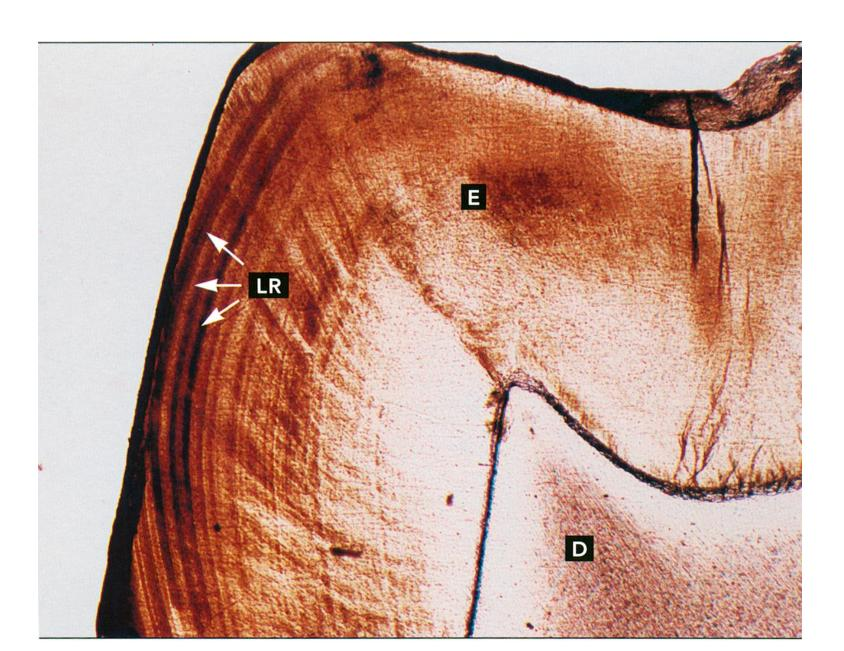

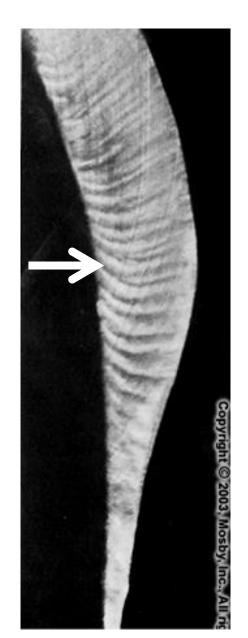

External characteristics of enamel

Striae of Retzius

Perikymata

Hunter - Schreger bands

Neonatal line

Enamel tuffs

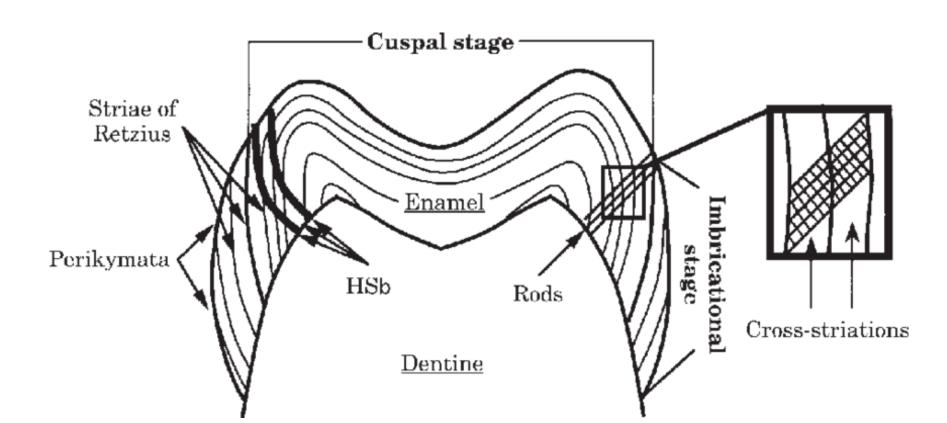

Hunter - Schreger bands

- Consequence of changes in the direction of prisms
- The course of enamel prisms changes in all directions, especially in premolars and molars.
- Optically, they appear as alternating lighter and darker bands

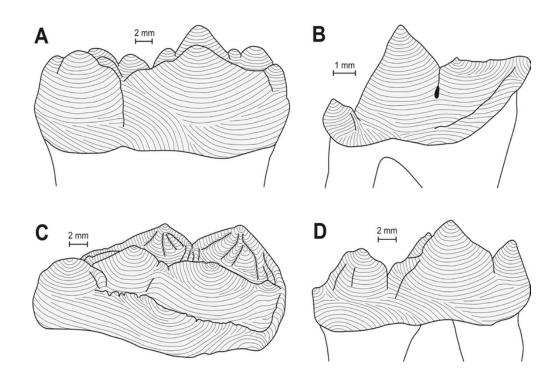

Course of Hunter-Schreger bands (HSB) on: the buccal side of M 2 from Ursus spelaeus (A), the buccal side of P 4 from Felis catus (B), the U. wenzensis M 2 viewed from the lingual and occlusal side (C) and the buccal side of M 1 from U. wenzensis.

Nowakowski et al., 2010

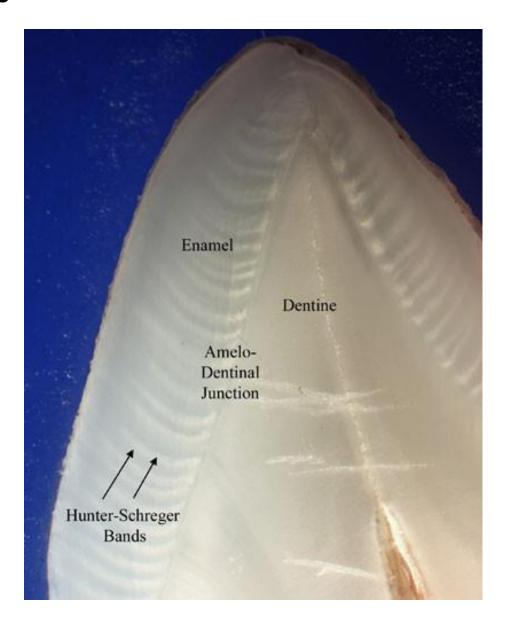

Lynch et al., British dental journal, 2010

Incremental enamel bands

The enamel grows periodically: the influence of circadian rhythms

Manifestation of periodic activity of ameloblasts or joint mineralization of a larger number of daily incremental lines

Based on the incremental lines, we distinguish the characteristic types of incremental bands

a) Daily incremental lines

- Cause prisms cross-striation, very thin (2,5 6 μm)
- Circardial rhytms influenced
- Alternation of the phase of intense secretion with the resting phase

b) Stripes of Retzius (Retzium lines; enamel striae)

- Can be observed under optical microscope on ground sections (25-35 μm)
- From DEJ to enamel surface
- Forms perikymata

c) Neonatal line

- A distinctive stripe of less mineralized enamel
- In primary dentition and M1
- It belongs to the Retzius line
- Due to abrupt change in nutrition at birth

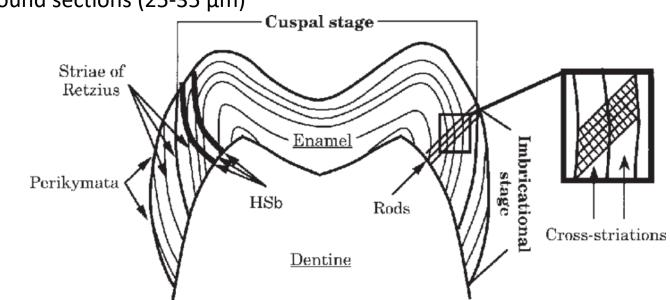

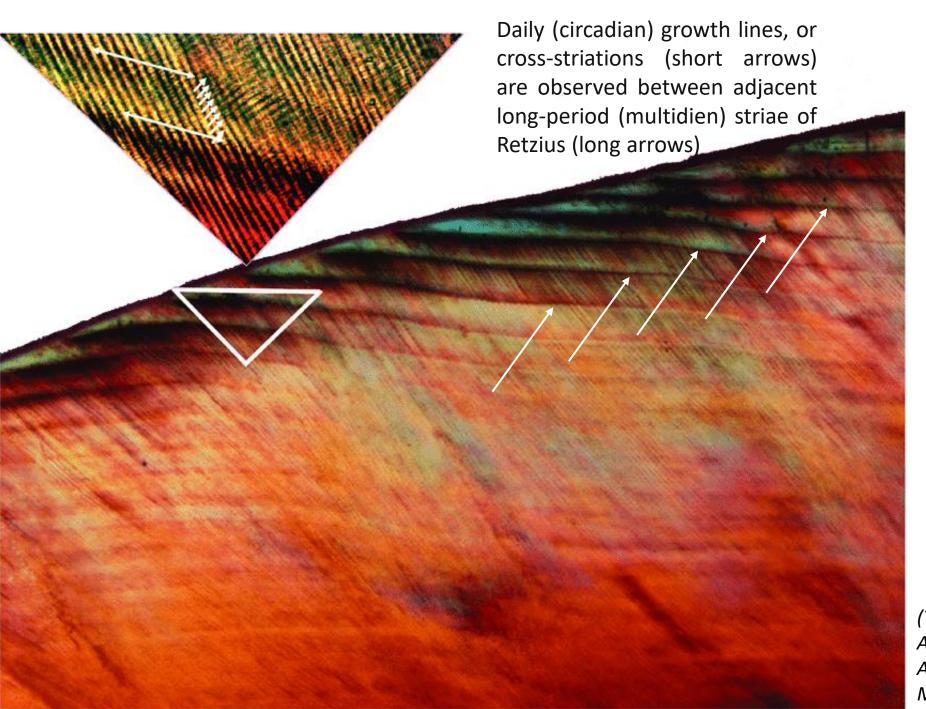

Daily incremental lines

Striae of Retzius may be seen to course across the horizontal field of view. The number of cross-striations between adjacent striae of Retzius is termed the "repeat period" (RP).

(Timothy G. Bromage et al., 2015, American Journal of Physical Anthropology; Hard Tissue Biology, Metabolomics, and Life History)

Daily incremental lines

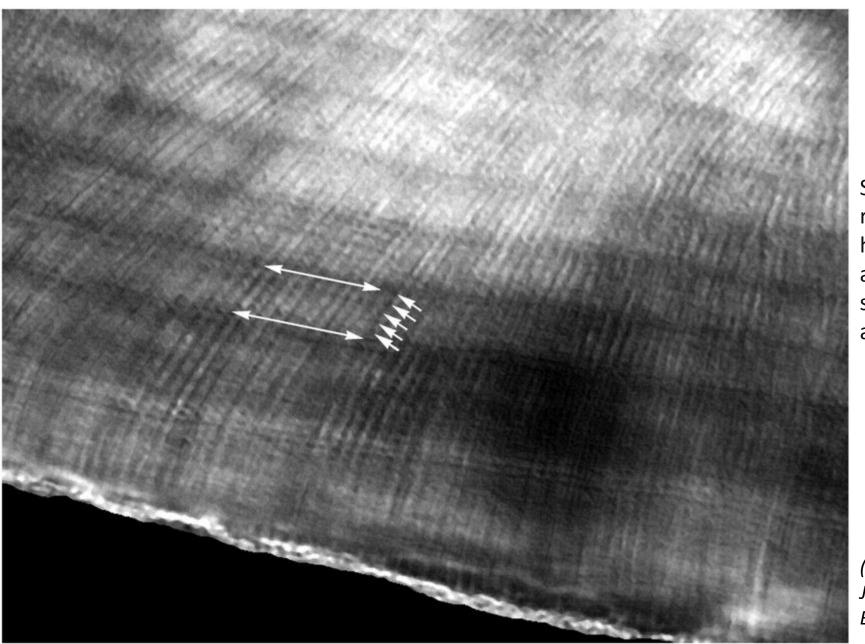

Swine enamel circadian and multidien rhythms. Dark banding across the horizontal field are striae of Retzius (long arrows), while 5 daily events may be seen between adjacent striae (short arrows)

(Timothy G. Bromage et al., 2015, American Journal of Physical Anthropology; Hard Tissue Biology, Metabolomics, and Life History)

Striae of Retzius



Striae of Retzius

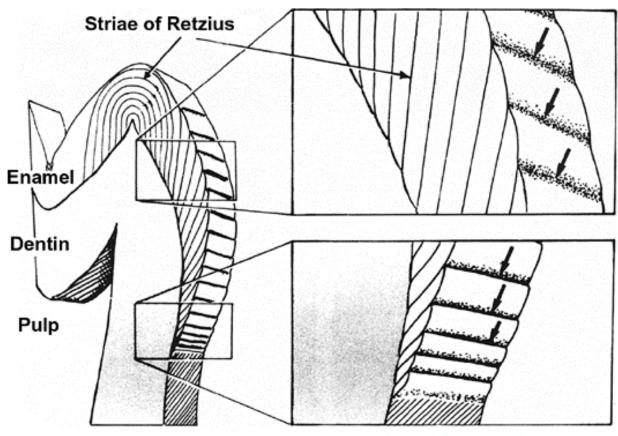

Copyright © 2003, Mosby, Inc., All rights reserved.

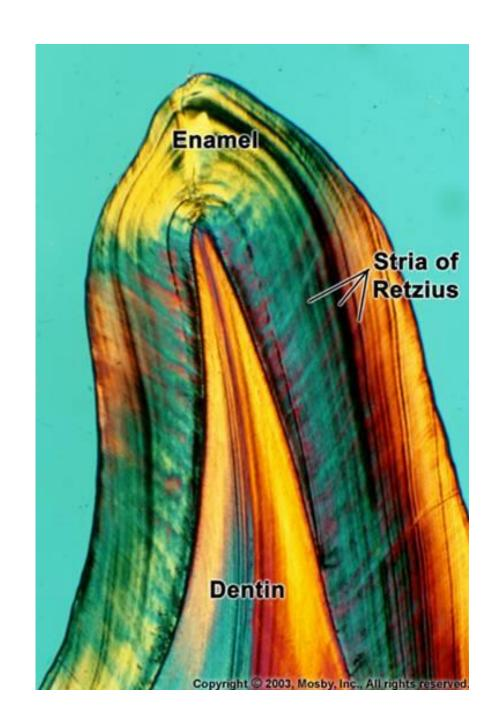

Perikymata



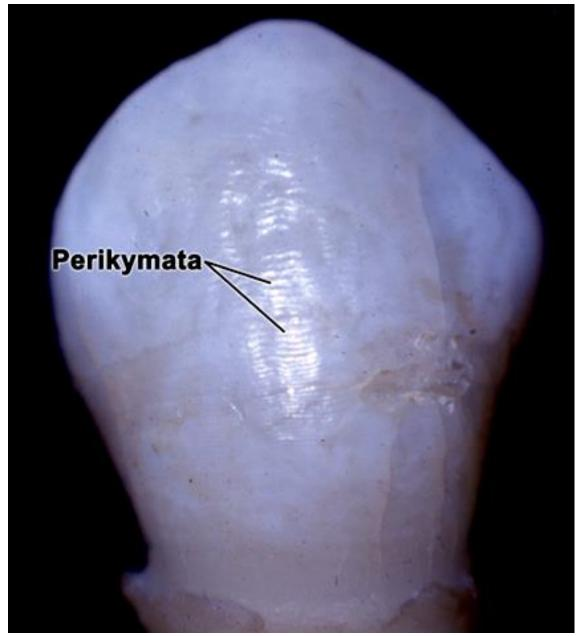

Neonatal line



Incremental enamel bands

The enamel grows periodically: the influence of circadian rhythms

Manifestation of periodic activity of ameloblasts or joint mineralization of a larger number of daily incremental lines

Based on the incremental lines, we distinguish the characteristic types of incremental bands

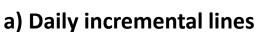

- Cause prisms cross-striation, very thin (2,5 6 μm)
- Circardial rhytms influenced
- Alternation of the phase of intense secretion with the resting phase

b) Stripes of Retzius (Retzium lines; enamel striae)

- Can be observed under optical microscope on ground sections (25-35 μm)
- From DEJ to enamel surface
- Forms perikymata

c) Neonatal line

- A distinctive stripe of less mineralized enamel
- In primary dentition and M1
- It belongs to the Retzius line
- Due to abrupt change in nutrition at birth

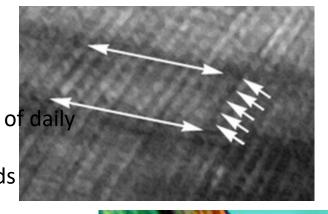



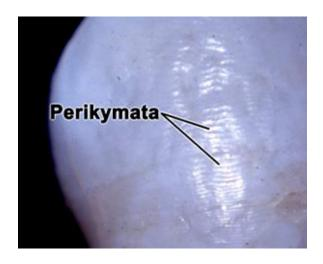

Aprismatic enamel

- 20-70 um wide layer on the surface of crown enamel
- Harder and more mineralized. Contains more fluoride
- Is formed just before the end of ameloblasts aktivity
- Hydroxyapatite crystals are hightly packed and perpendicular to enamel surface





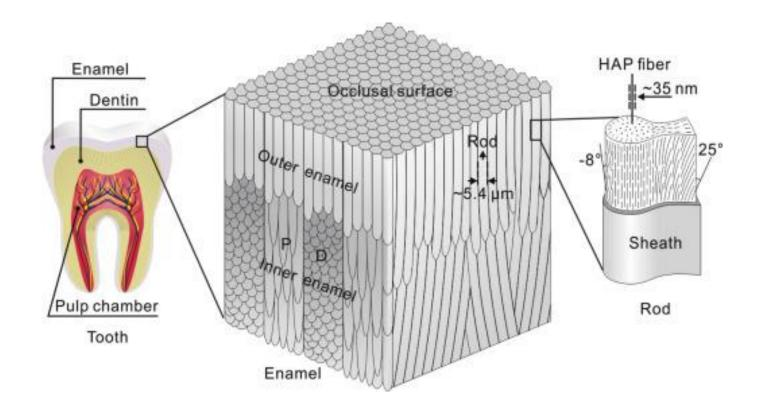

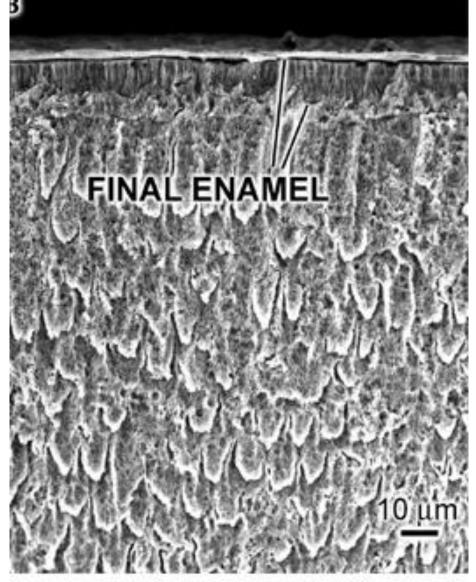

Copyright © 2003, Mosby, Inc., All rights reserved.

DEJ (Dentino-Enamel Junction)

- The **boundary between the enamel and the dentin**, forms the **functional connection** of these two hard tissues
- Developmentally, it is located at the site of the (disintegrated) basal membrane of ameloblasts
- It has wavy structure
- Multiple small holes where enamel prisms bundles are connected

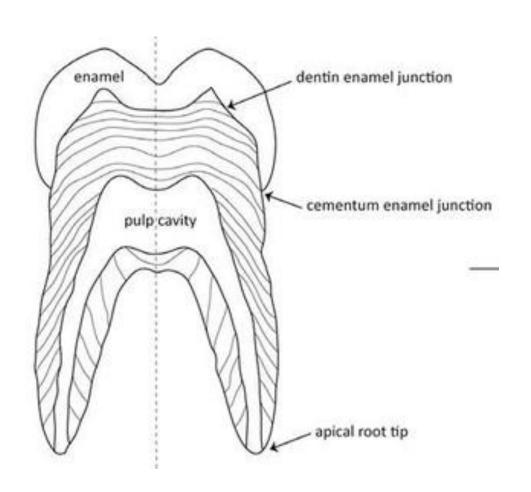

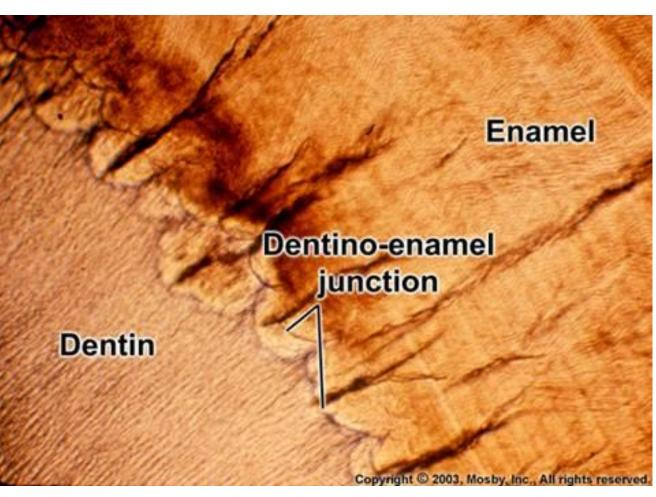

Cuticula dentis (Nasmyth's membrane)

- Covers a newly erupted tooth, after eruption its remnants can only be seen near the tooth neck
- A thin cuticular structure remains of the enamel organ
- Formed by proteins and polysaccharides
- 1 um wide, remains on the surface of primary dentition nearby the neck

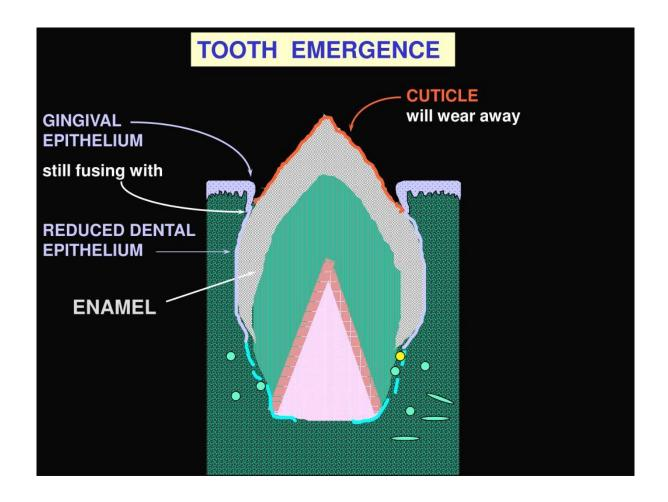

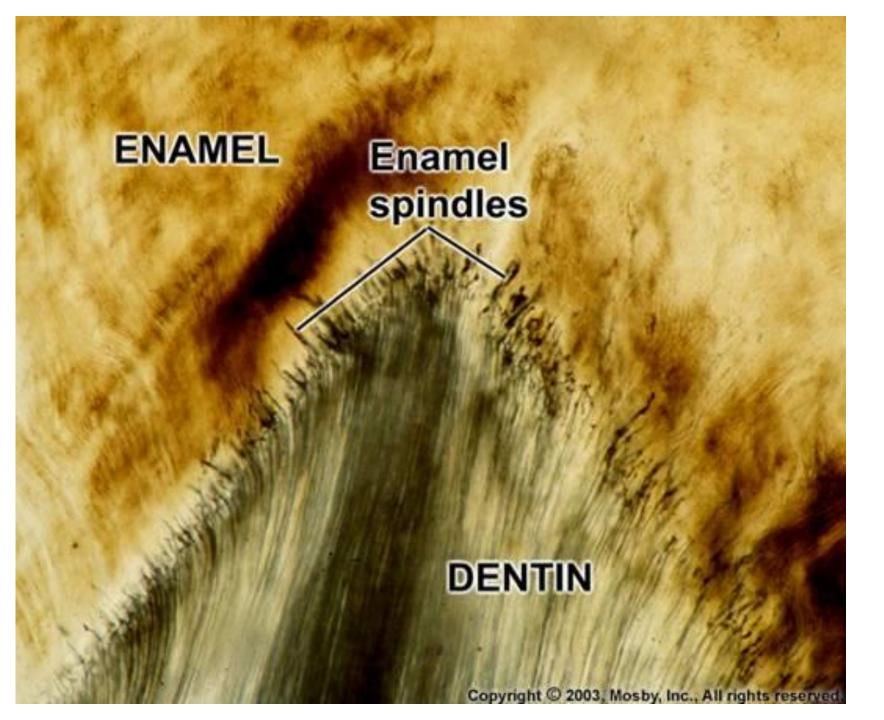

Enamel spindles

(fuzus enameli)

Up to 100 um prolongation of dentin tubules into enamel

Cementum-enamel border

3 types:

Cementum overlap over enamel **15 %** (60 %)

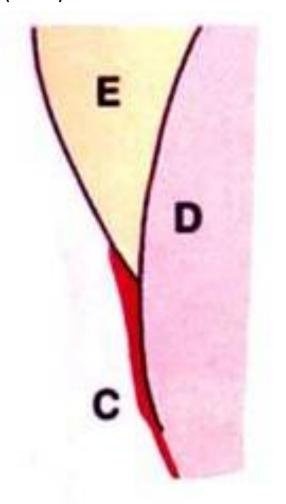

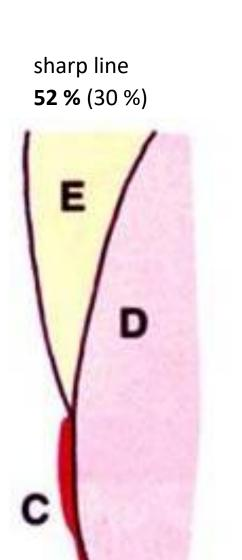

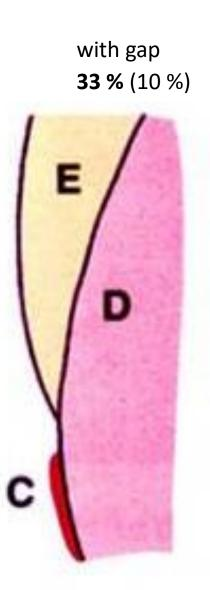

Enamel regeneration

X

Enamel reparation

Enamel do NOT regenerate!

Ameloblasts became apoptotic during eruption

Remineralization of damaged enamel by the action of saliva

Enamel hypoplasia

Enamel is soft and fragile Etiology:

- Ameloblasts damage and/or premature end of their function
- Genetical disorders (amelogenesis imperfecta)
- Longterm increase of fluorides income (5x higher increase of fluorides in drinking water)
- Tetracykline antibiotics incorporation into enamel during calcification
- High fevers

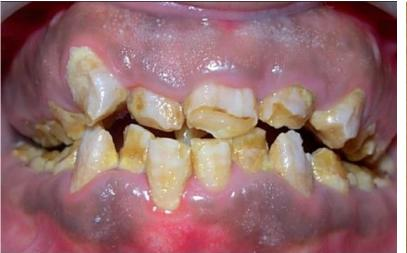

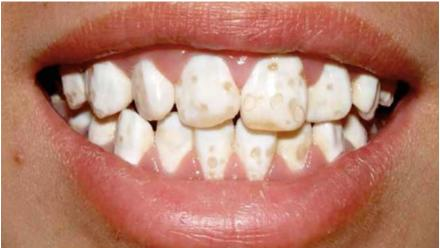

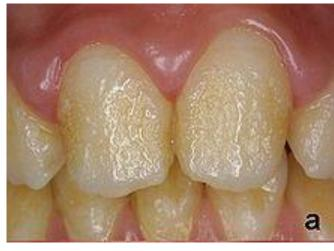

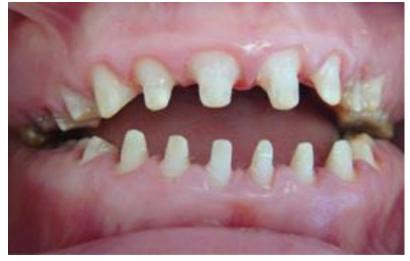

Age related changes in enamel

- **Abrasion** in more advanced stages, dentin exposure may occur
- **Change of chemical composition** increasing the content of fluorides, reducing of the water and organic compounds
- Change in enamel pigmentation incorporation of organic material into the enamel, dentin thickening and darkening
- **Permeability changes** decreases with age, crystals grow during life and the pores between them shrink

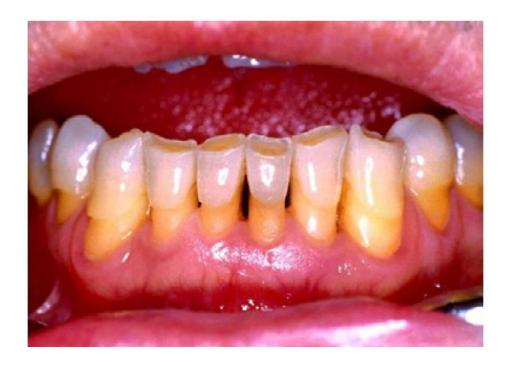

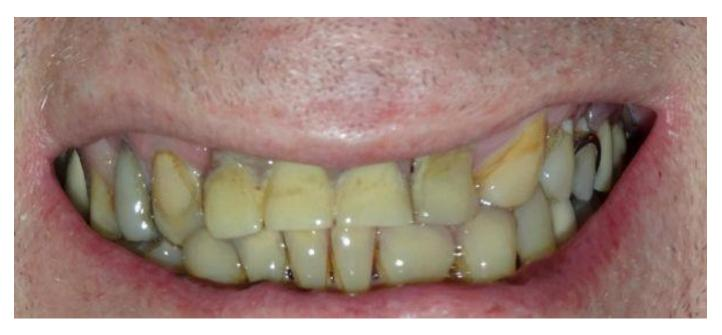

Cementum

(cementum, substantia petrosa)



Cementum

- Hard, bone-like tissue covering the root of the tooth
- Yellowish color
- Avascular tissue
- Does NOT rebuild (in contrast to bone)
- Can be resorbed by cementoclasts during the tooth replacement
- It is continuously deposited by new layers formation. Growth related to **circardial rhytms** incremental lines.
- Development from ectomesenchyme

Composed of:

- Cellular part
- ECM

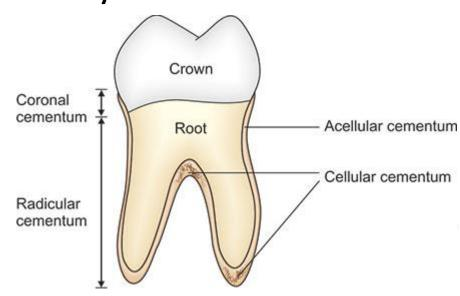

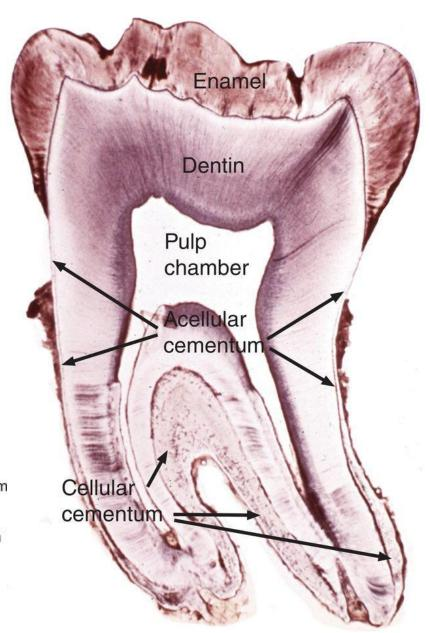

Sharpey fibers

- Collagen fibers (especially collagen 1) of periodontal ligaments, which are immersed on the one side in cementum and on the other side in the periosteum of alveolar bone
- It forms a functional attachment of the tooth in the alveolus
- They run all the way to acellular cementum, where they are fully mineralized

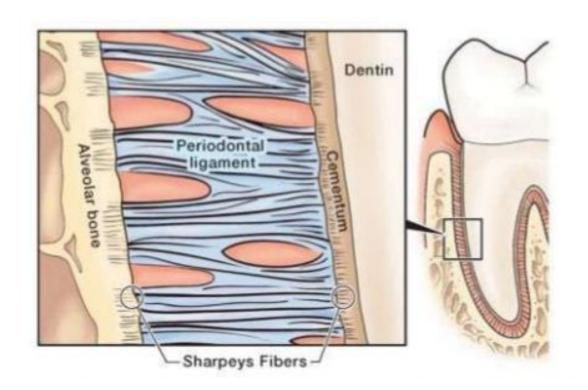

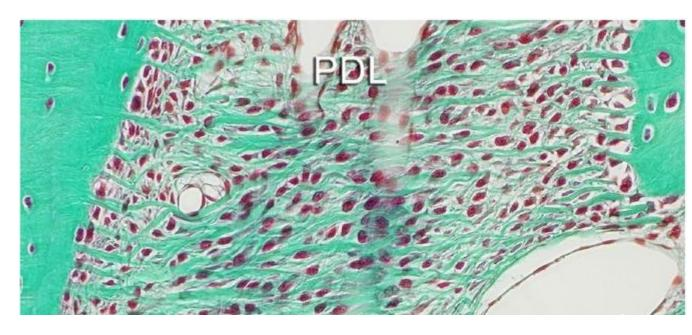

Microscopic anatomy

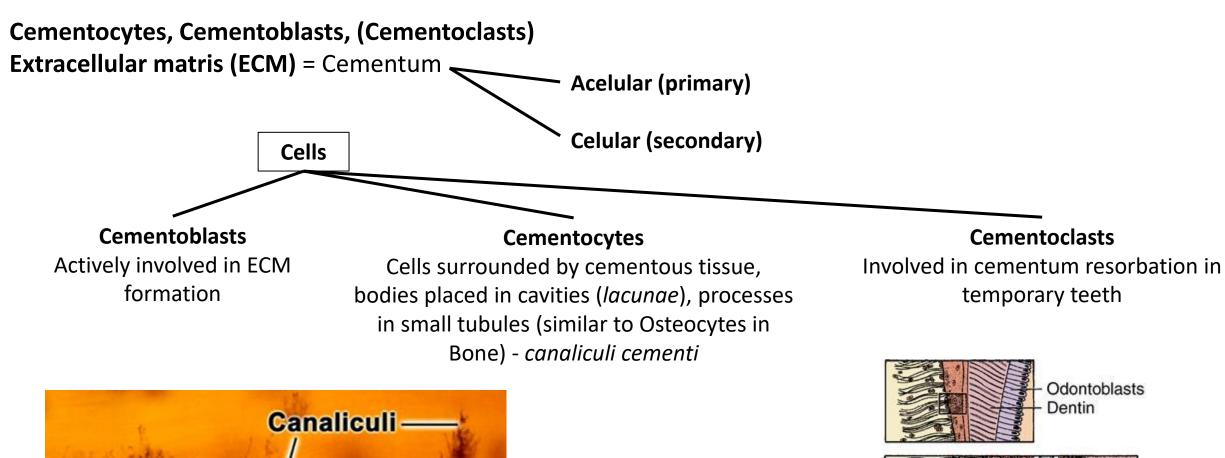

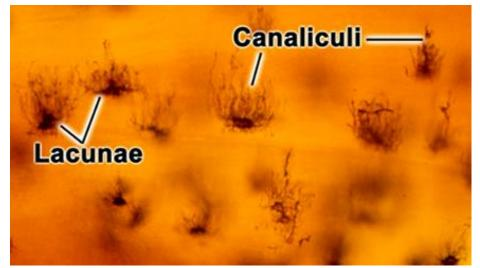

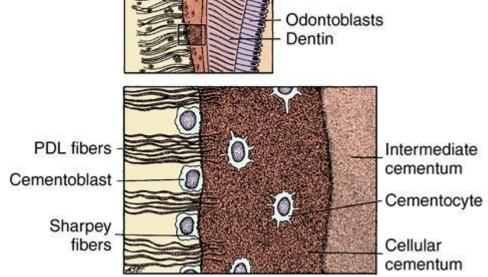

Cementum matrix

Collagen fibres and calcified amorphous mass Collagen fibres run in bundles (orientation is determined by the forces on teeth)

Cementum is divided by origin into:

Primary (acellular)

Does not contain cementocytes In the range of the entire tooth root Directly connected to the dentine Thickness: 10 to 200 μ m

Secondary (cellular)

Contains cementocytes
Especially on dental apexes
Grows up to 500 µm thick

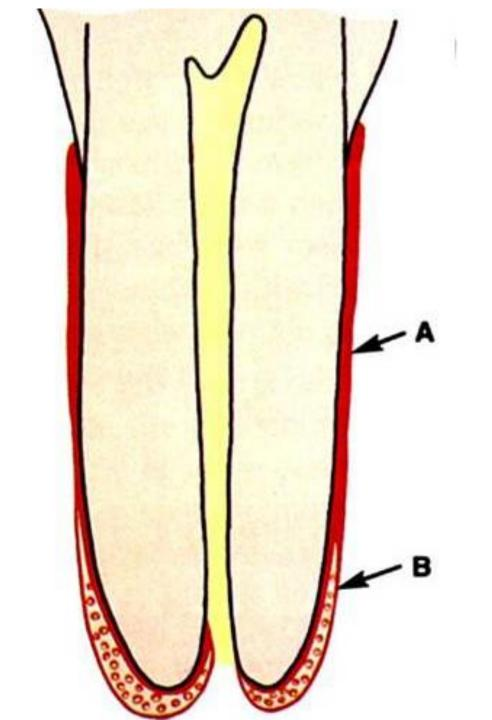

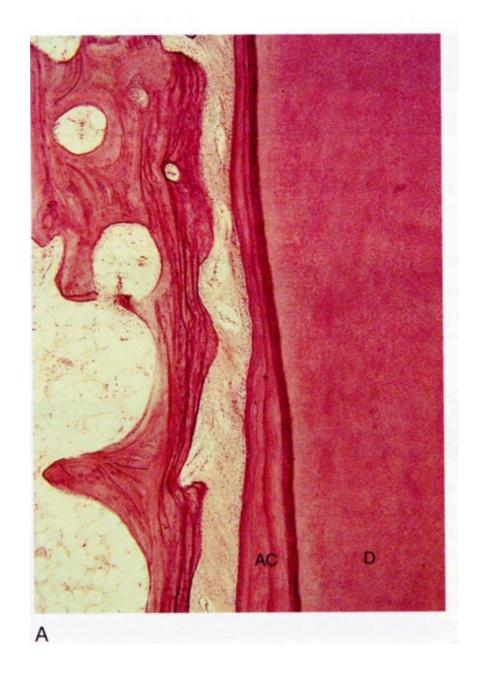

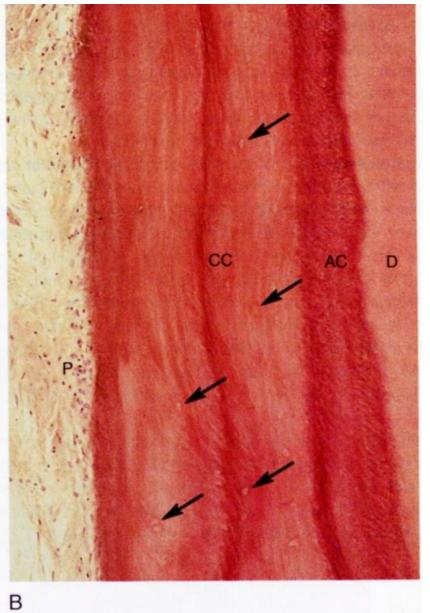

Cementum hyperplasia

(hypercementosis)

Abnormal cement thickening

Occurs either in single tooth/teeth or in a whole dentition (Paget's disease)

The most frequent cause of hypercementosis is long-term and excessive tooth load

Cementicles – in PDL

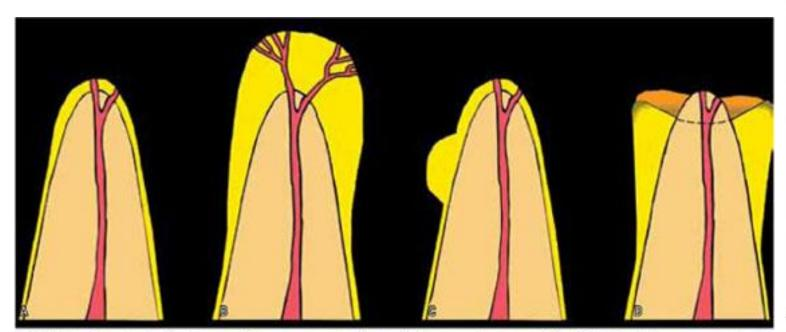

FIGURE 1 - Morphological types of hypercementosis: In (**A**) the root is normal; in (**B**) diffuse hypercementosis, when the root assumes a club shape. In (**C**) focal or localized hypercementosis, which is restricted to an isolated root surface; in (**D**) hypercementosis in the shape of a shirt sleeve cuff, which does not involve the most apical part and occurs on the periphery, as result of chronic periapical lesion (Source: Pinheiro²⁵).

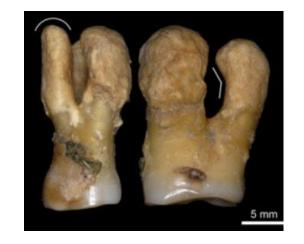

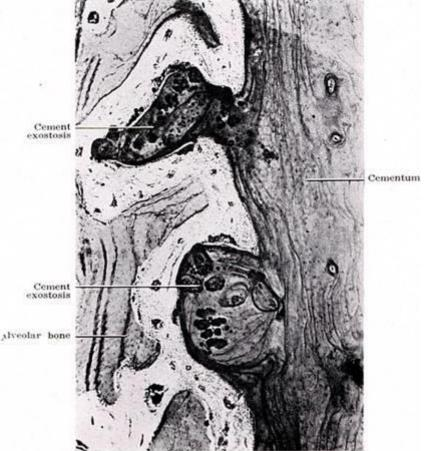

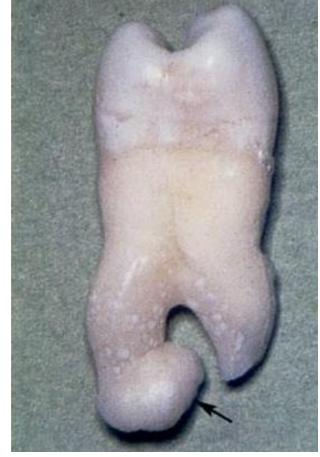

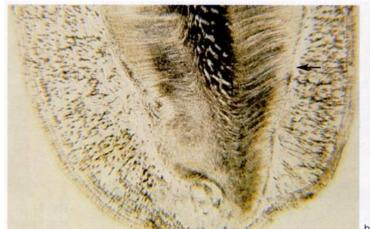

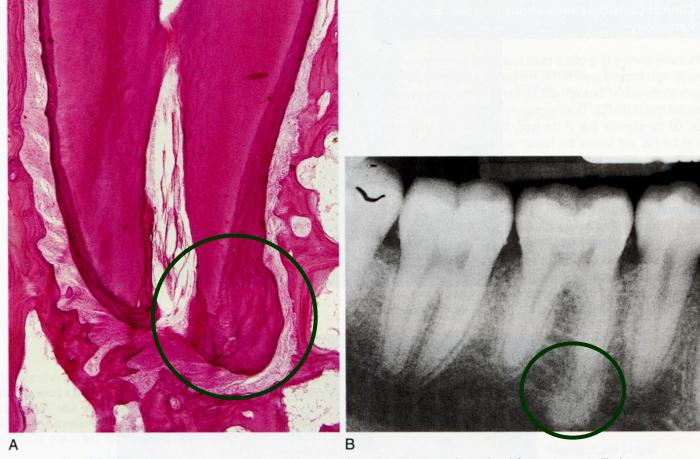

FIGURE 14-12 Hypercementosis at the root apices due to traumatic occlusal forces on mandibular molar teeth. **A:** Microscopic view with dentin (*D*), cementum (*C*), and radicular pulp tissue (*P*). **B:** Radiograph. (**A** courtesy of James McIntosh, PhD, Assistant Professor Emeritus, Department of Biomedical Sciences, Baylor College of Dentistry, Dallas, TX.)

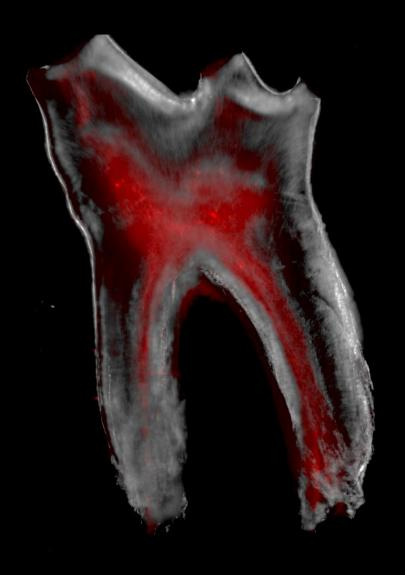

Thank you for your attention!