

Dental pulp Dentin

Jan Krivanek 14. 4. 2022

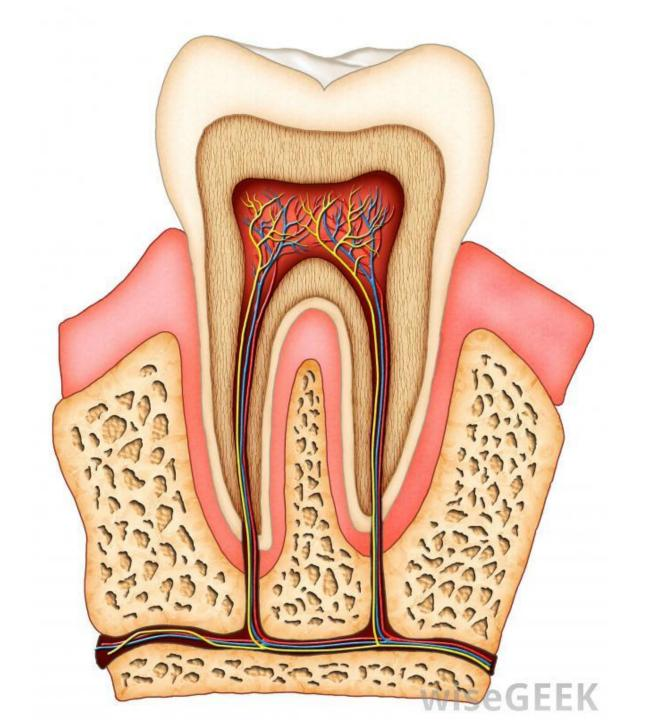

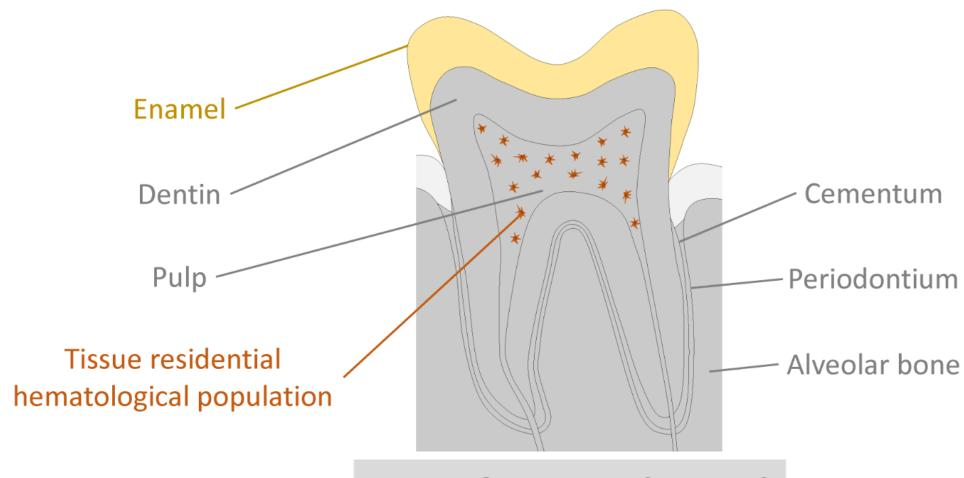

Neural crest - derived

Epithelial - derived

Mesodermal - derived

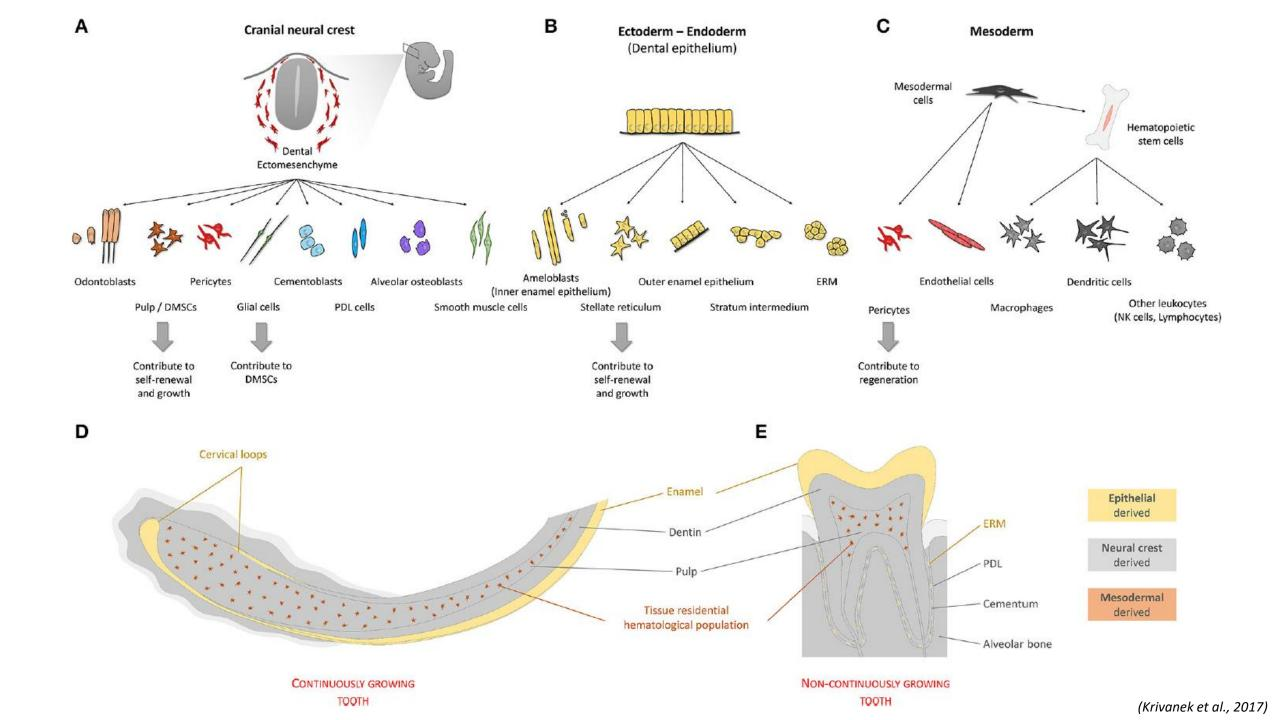

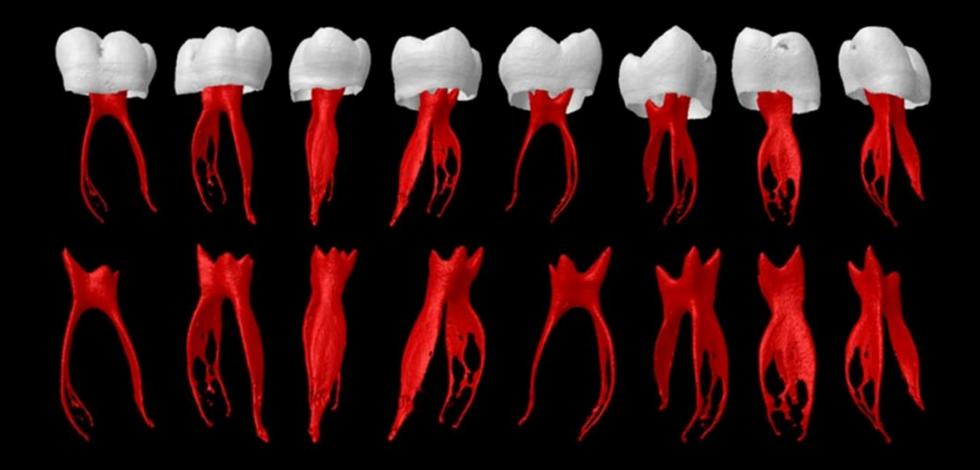

The fundamental importance of the pulp:

- **a) Tooth vitality** nutrition and protection of odontoblasts against foreign and infectious agents
- **b) Reparative processes** pool of undifferentiated cells for pulp fibroblasts and odontoblast-like cells

Dental pulp shape depends on:

- Tooth Type
- Age of the individual
- Pathological and repair changes

Dentin-pulp complex

Summary term used for dental pulp and dentin

Tight developmental, histological and functional connections

Common development history (ectomesenchymal origin)

Dental pulp Fibroblasts

Interactions

Stromal pulp tissue
Support for odontoblasts
Support for blood vessels and nerves
Immune reactions
Stem cell niche

Dentin production

Living component of dentin

Reactions on tooth damage

(pain, immune response, reparative processes)

Odontoblasts

Dentin-pulp complex

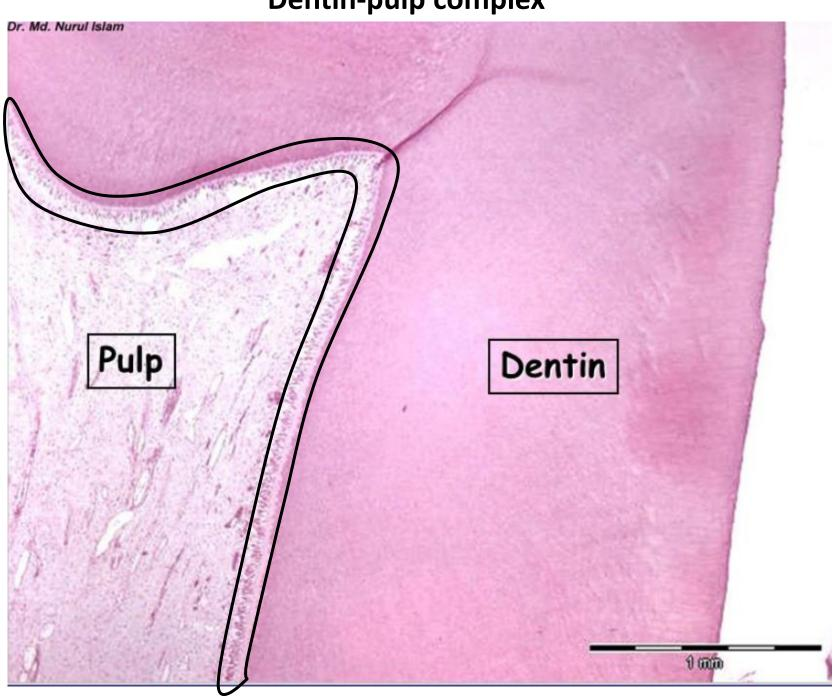

Odontoblasts

Interface of dentin and the pulp Elongated shape, polarization (nucleus with organelles in basal third) Single cell layer Secretory vesicles on apical side

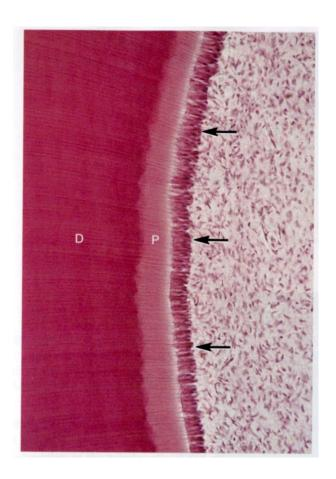



Odontoblasts function

- In healthy teeth, lifetime-active cells
- Odontoblasts' processes/fibres (Tomes Fibres) maintain dentin matrix formation, responsible for dentin viability
- Odontoblats' processes involved in the pain perception
- Periodontoblastic space between the tubule wall and Tomes fibre, contains dentinal fluid and mucopolysaccharide material

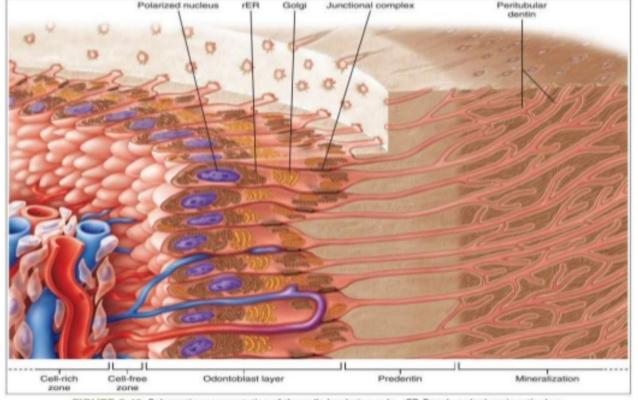

FIGURE 8-40 Schematic representation of the cells bordering pulp. rER. Rough endoplasmic reticulum

Odontoblasts

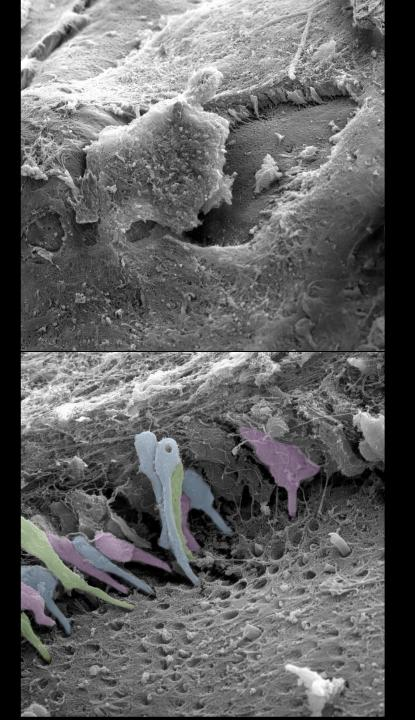

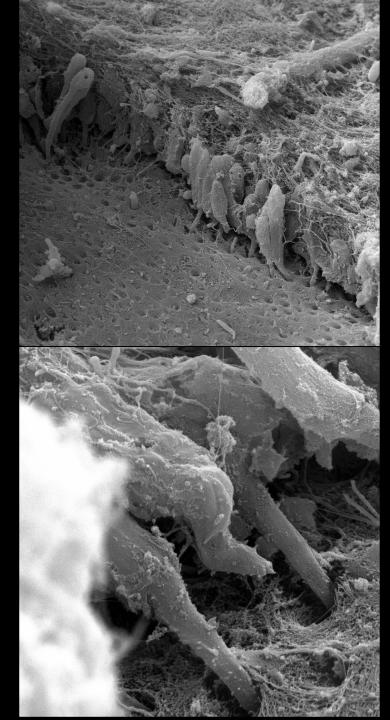

Odontoblasts

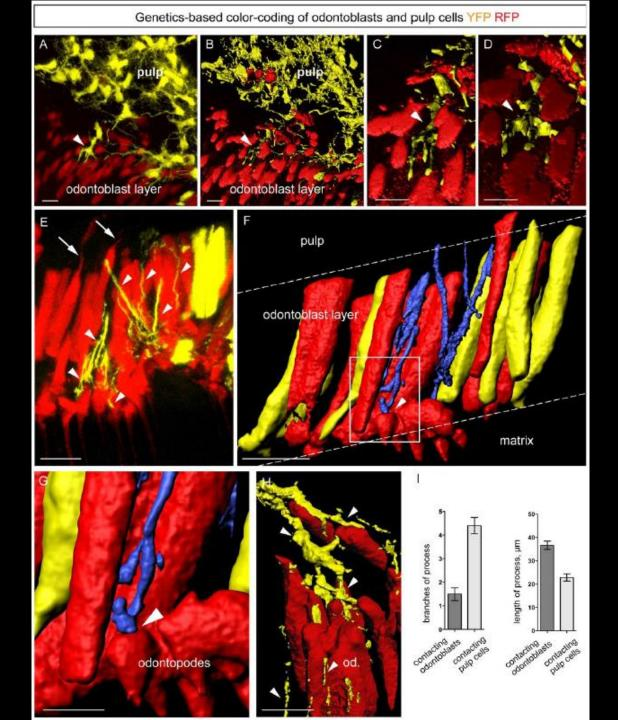

Odontoblasts / Pulp cells

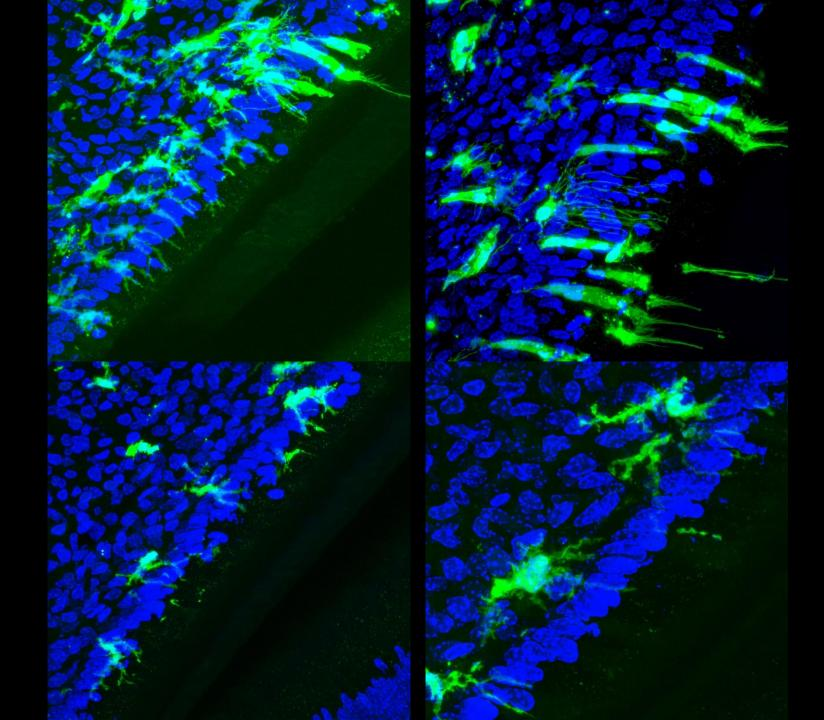

Development of odontoblasts

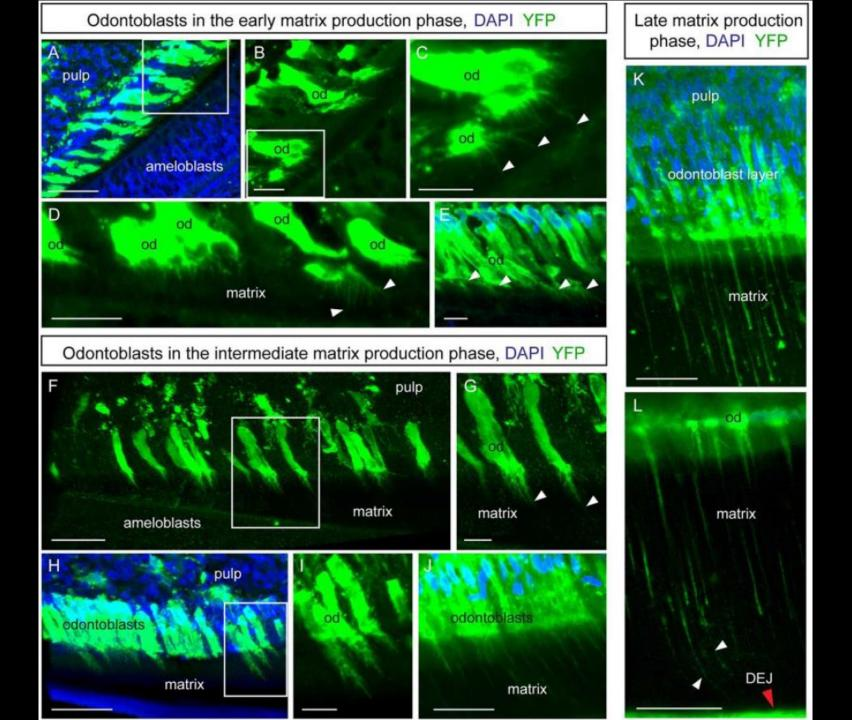

Development of odontoblasts

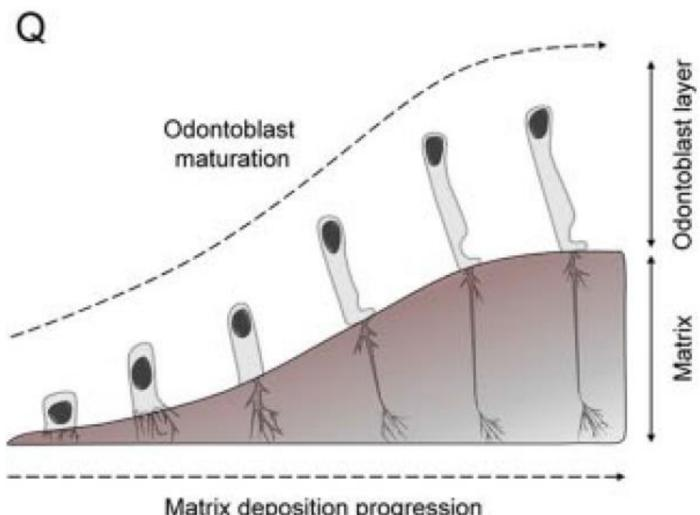

Matrix deposition progression

Odontoblasts dentinal processes analysis

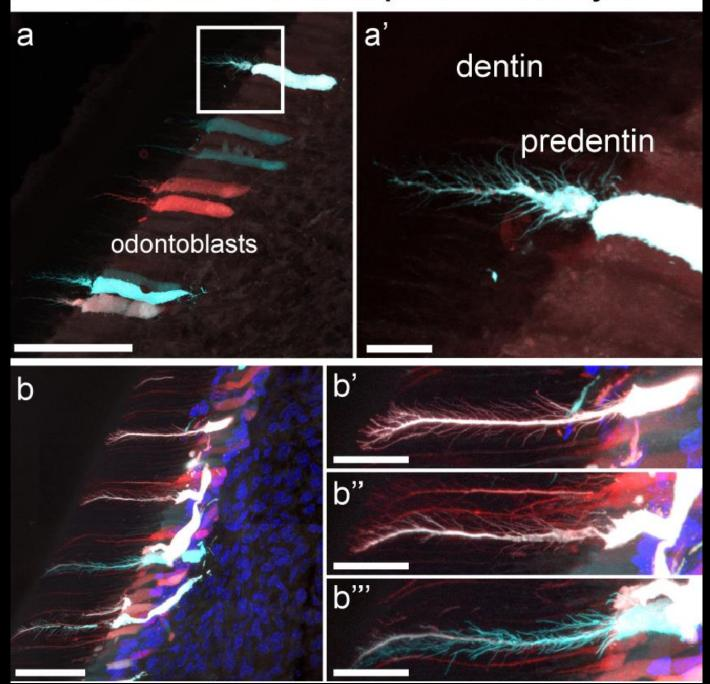

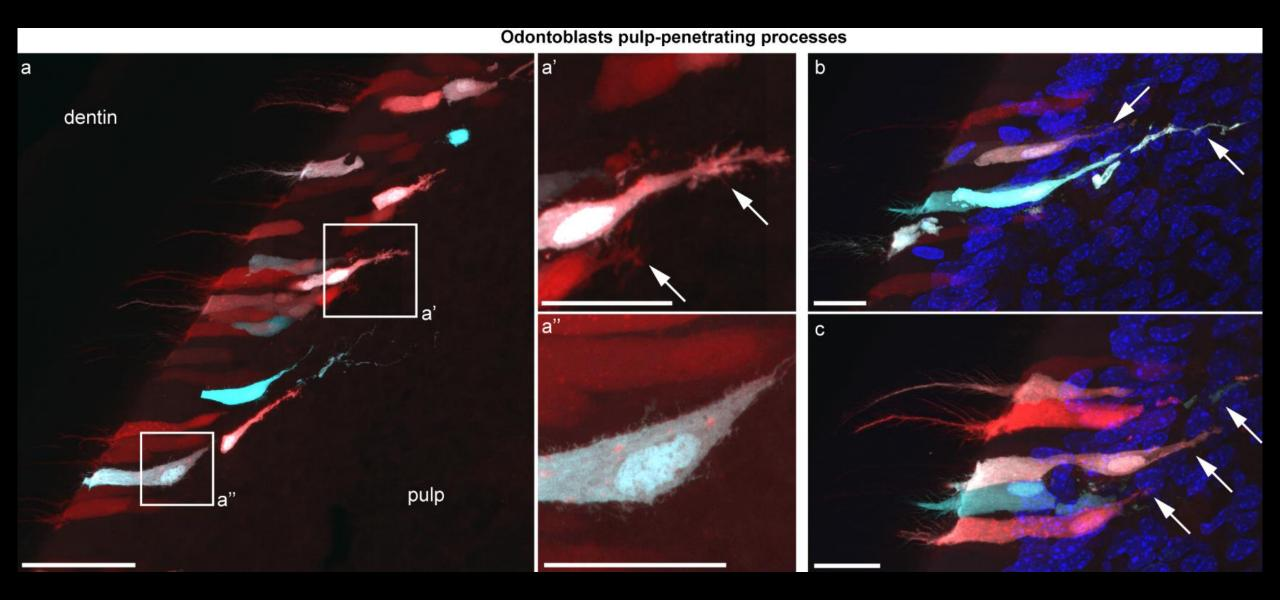

Enamel

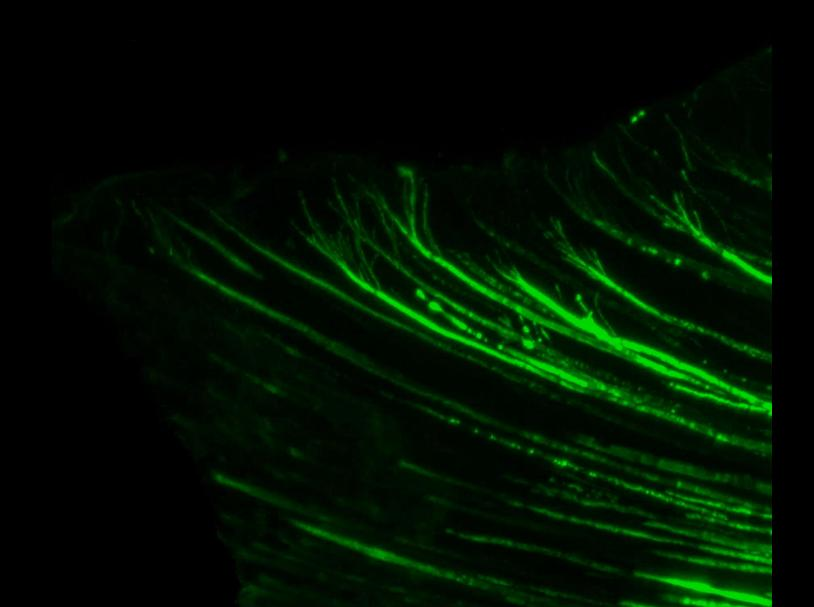

Dentin

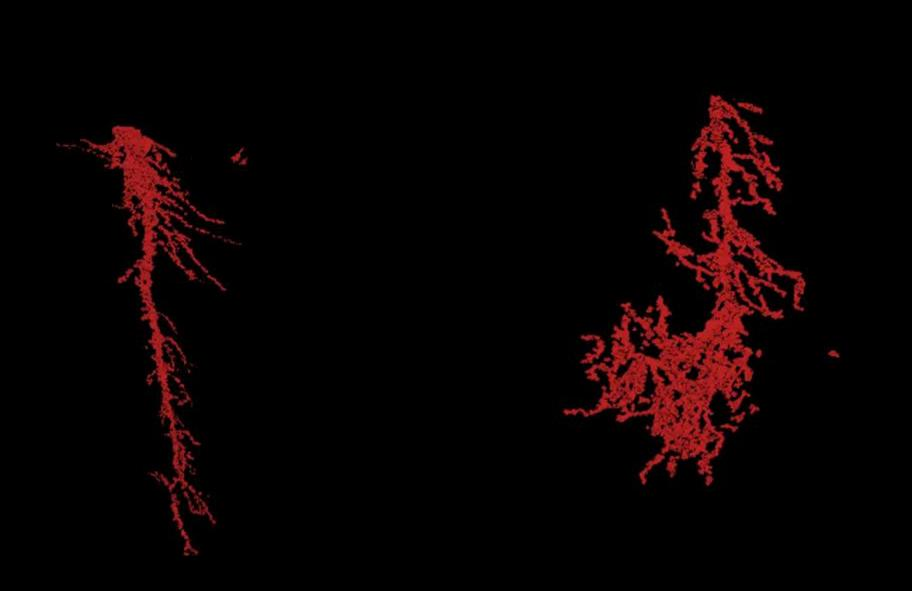

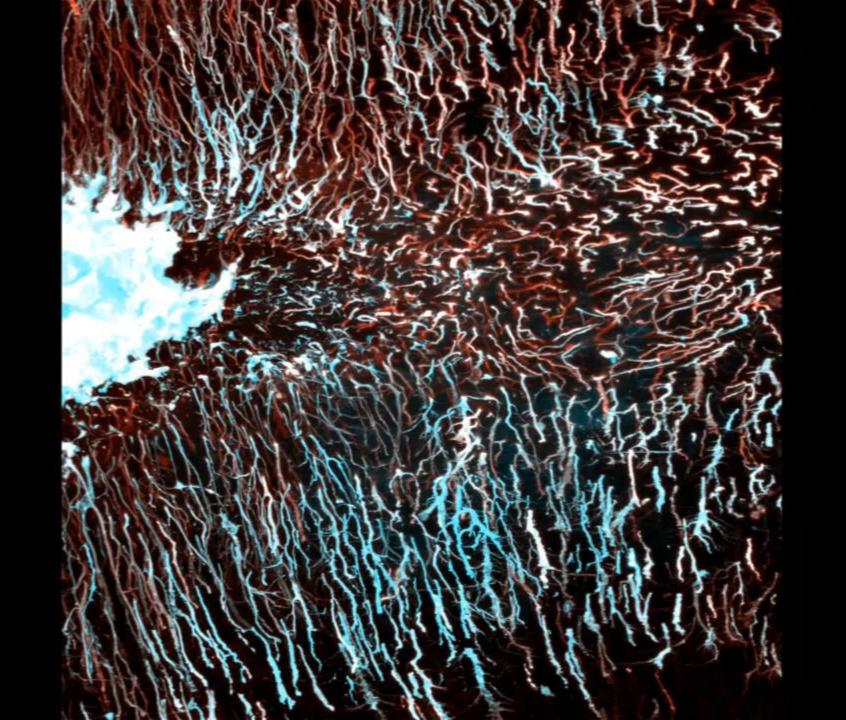

Microscopic structure of dental pulp, function and changes during aging

Ectomesenchymal origin Located in *cavitas dentis* Reticular structure

In primary dentition structure similar to jelly-like connective tissue

Extracelular matrix (ECM)

- Fibres:
 - Collagen
 - Reticular fibres
- Amorphous matter:
 - Glycosaminoglycans and glycoproteins

Cellular part

- Particularly fibroblasts,
- Immune system: macrophages, plasma cells, dendritic cells and tissue-residential blood cells (neutrophiles or eosinophiles, granulocytes, lymphocytes)
- Glial cells
- Endothelial cells, pericytes
- Dental mesenchymal cells

Stem Cells in (human) teeth

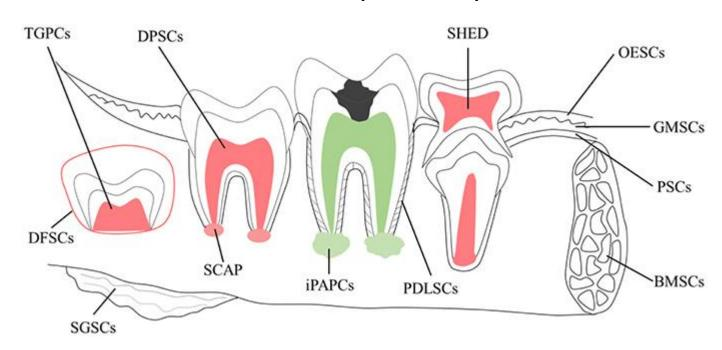

Schematic of potential sources of adult stem cells in the oral environment

TGPCs	tooth germ progenitor cells
DFSCs	dental follicle stem cells
SGSCs	salivary gland stem cells
SCAP	stem cells of the apical papilla
DPSCs	dental pulp stem cells
iPAPCs	inflamed periapical progenitor cells
SHED	stem cells from human exfoliated deciduous teeth
SHED PDLSCs	stem cells from human exfoliated deciduous teeth periodontal ligament stem cells
_	
PDLSCs	periodontal ligament stem cells
PDLSCs BMSCs	periodontal ligament stem cells bone marrow stem cells

(Yang et al., 2017)

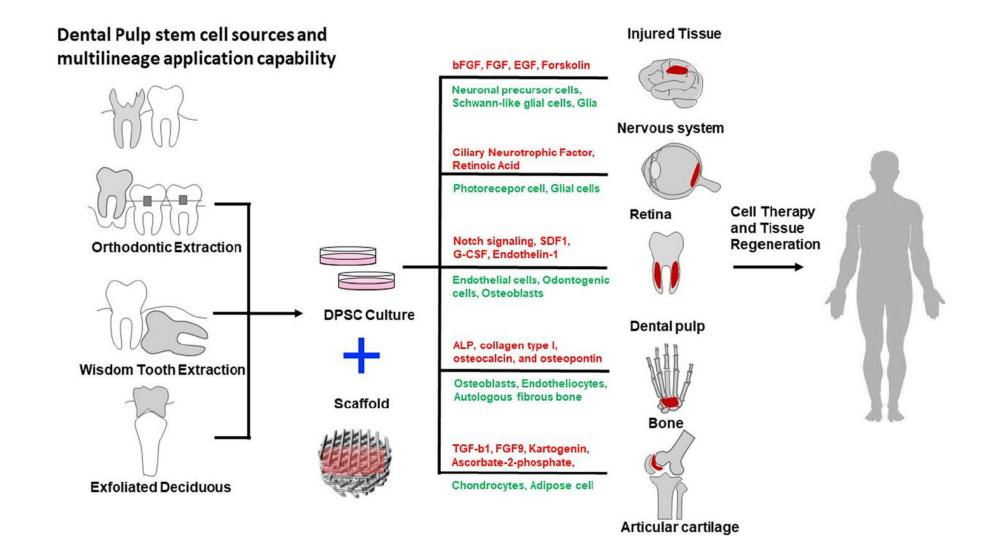

Dental pulp stratification

Two layers (crown part)

Outer - surface

Inner - central

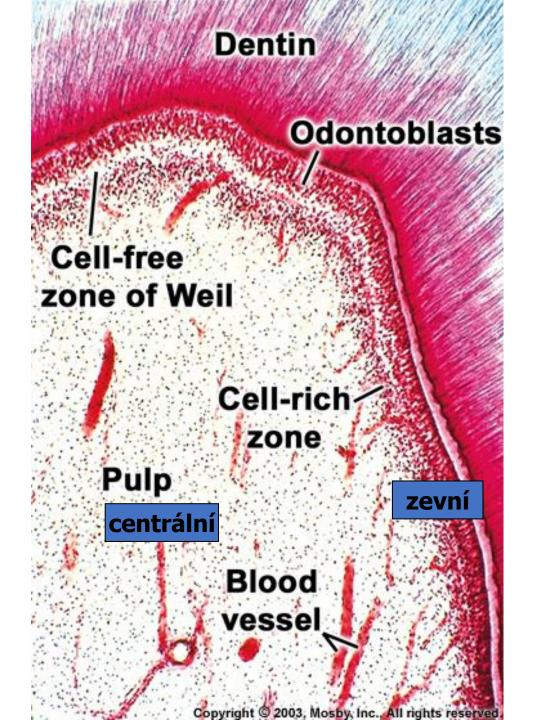

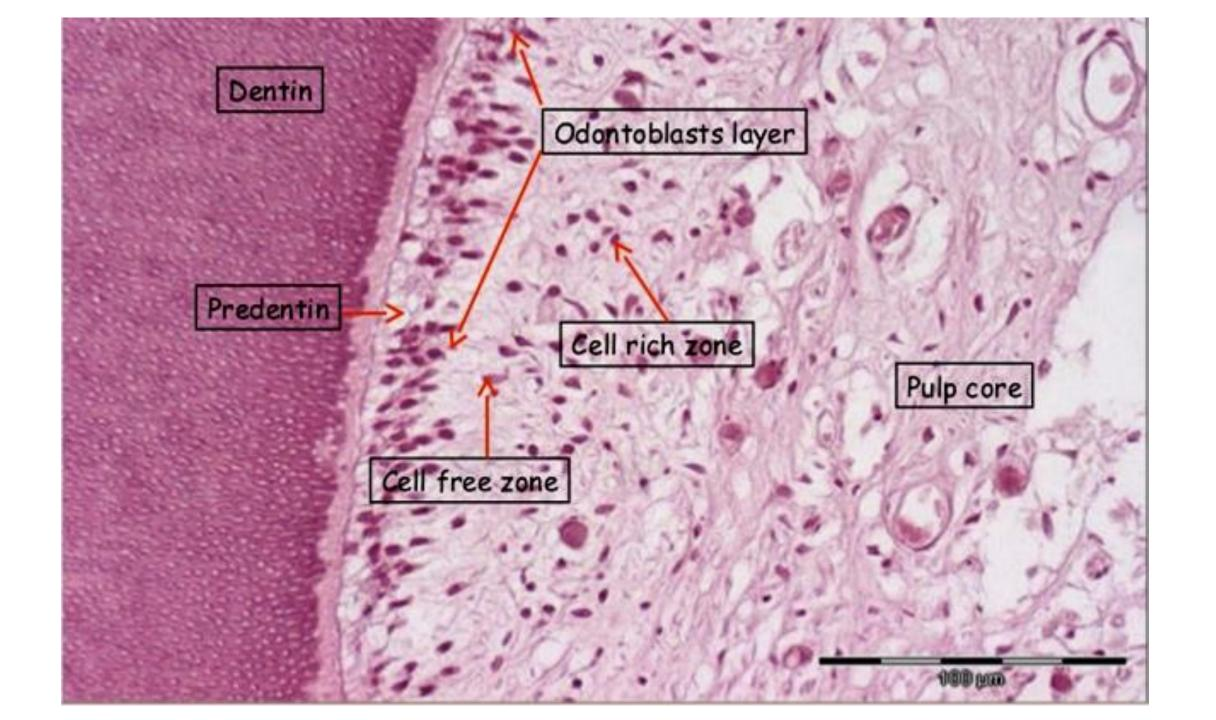

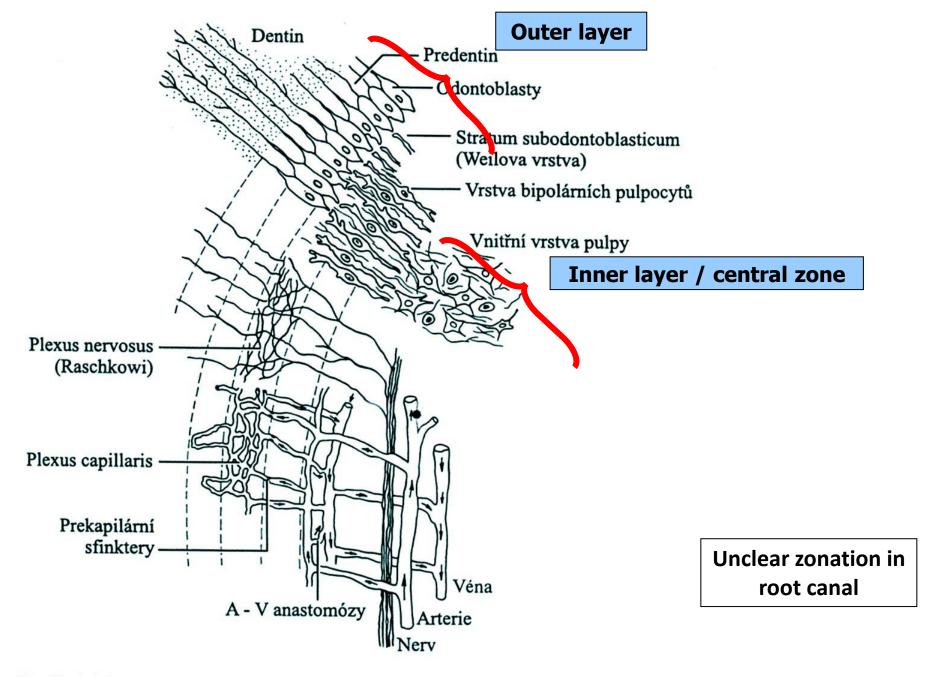

Obr. 15-6. Schematický nákres mikroskopické stavby zubní pulpy, její inervace a cévního zásobení

Blood and lymph vessels

Very rich blood supply (especially at a young age)

Arteries (2-10)

- Oriented longitudinally through the center of the pulp
- Numerous side branches
- They divide into terminal networks odontoblasts supply

Subodontoblastic capillary network

- Arteries with narrow lumen, thick wall reinforced by several layers of smooth muscle cells
- Veins and venules wall very thin, which strikingly contrasts with their wide luminosity

Lymph circulation begins with the lymph capillaries that connect to small lymph vessels leaving the dental pulp together with the blood and nerve vessels through the foramen of the apicis radicis dentis

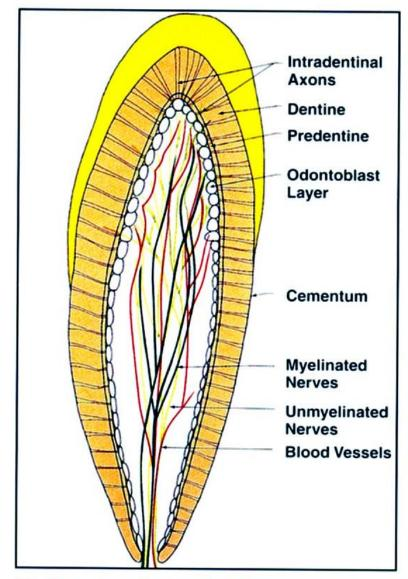

32 General distribution of myelinated nerves (dark green), elinated nerves (light green) and blood vessels (red) in the

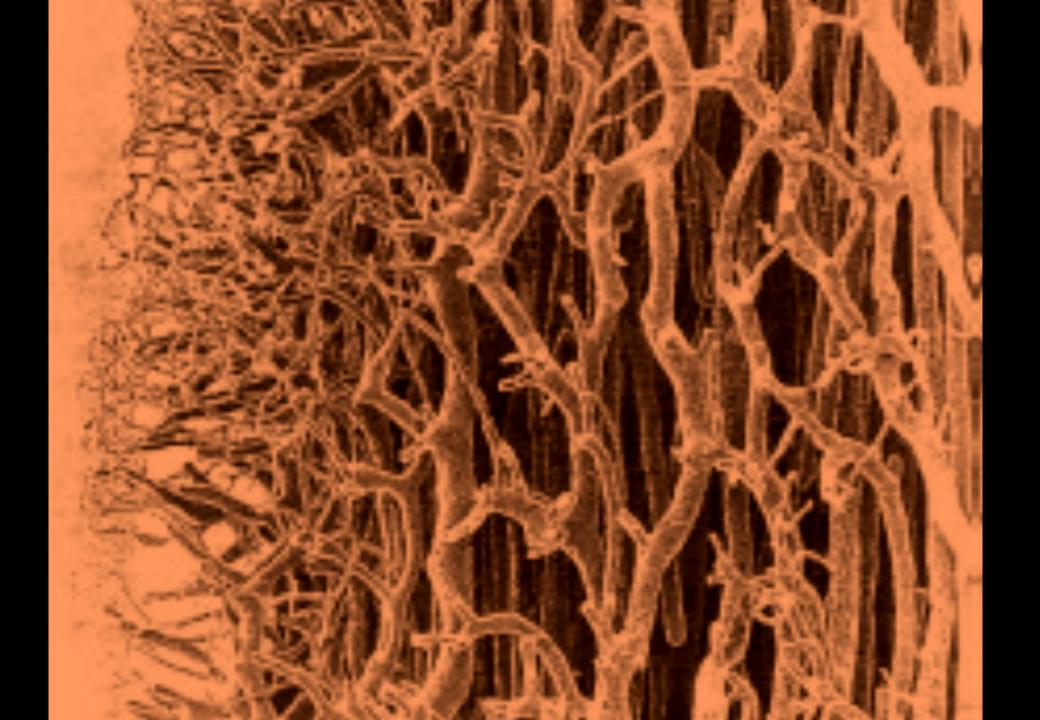

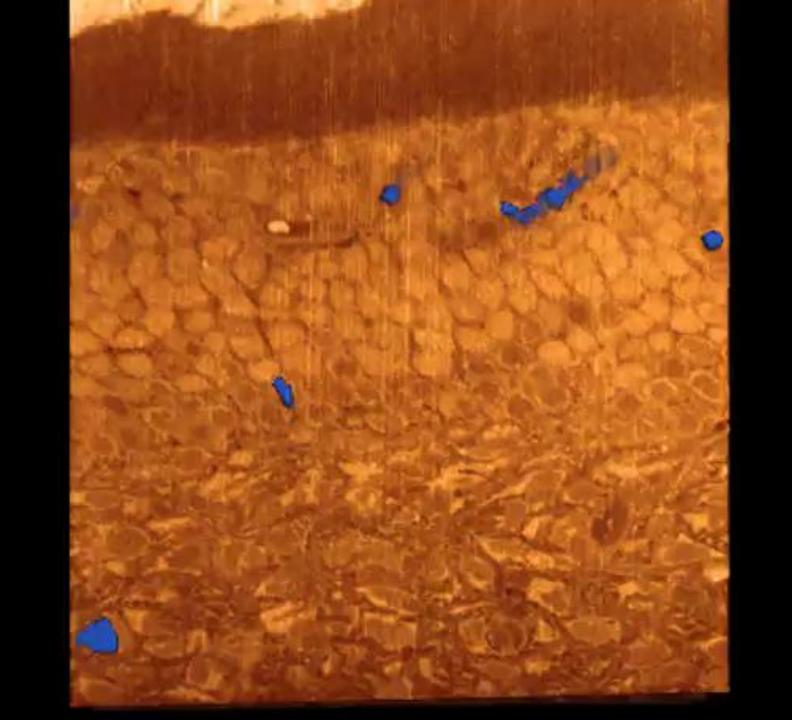

Pulp inervation

Both myelinated and non-myelinated

Myelinated nerve fibres in the dental pulp are rich in branches and reach up to the odontoblast bases under which they form a dense network:

Plexus subodontoblasticus Raschkowi

the nerve fibres ends on the bodies of the odontoblasts, some enters the predentin and dentin channels

Non-myelinated nerve fibres innervate blood vessels in the dental pulp

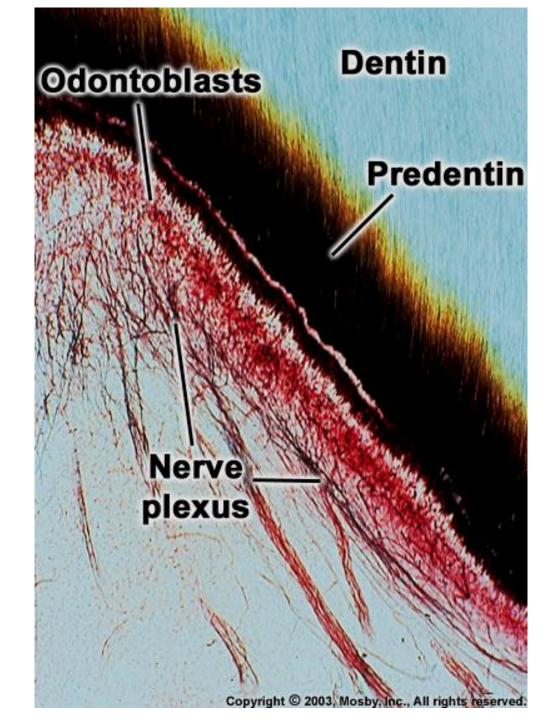

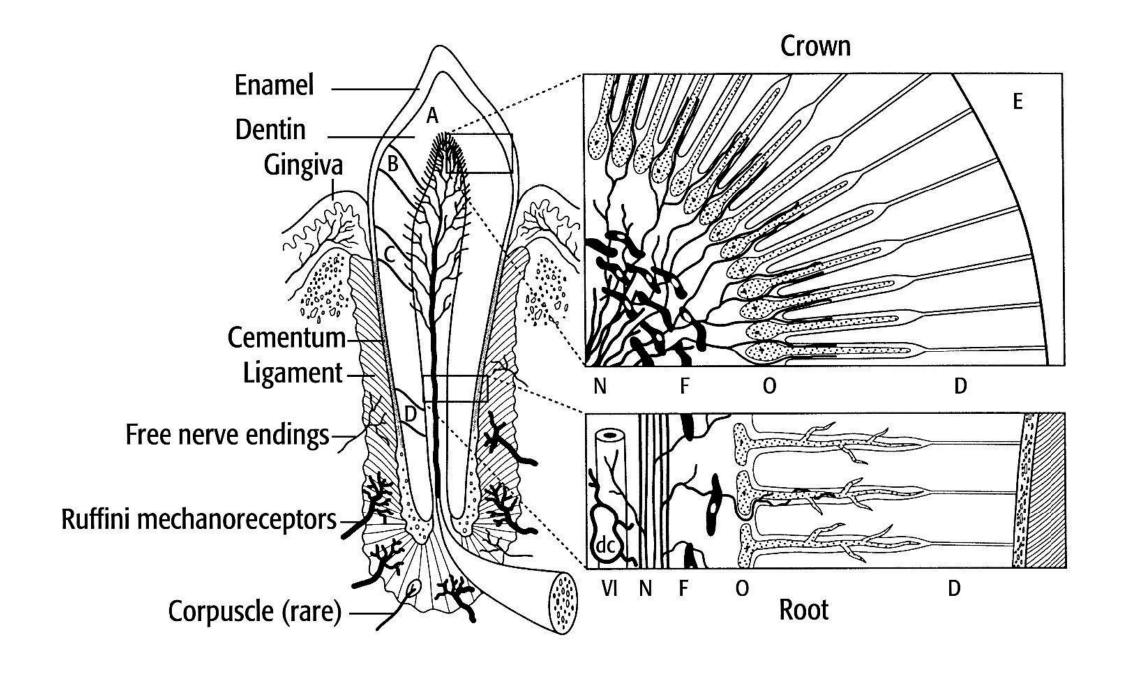

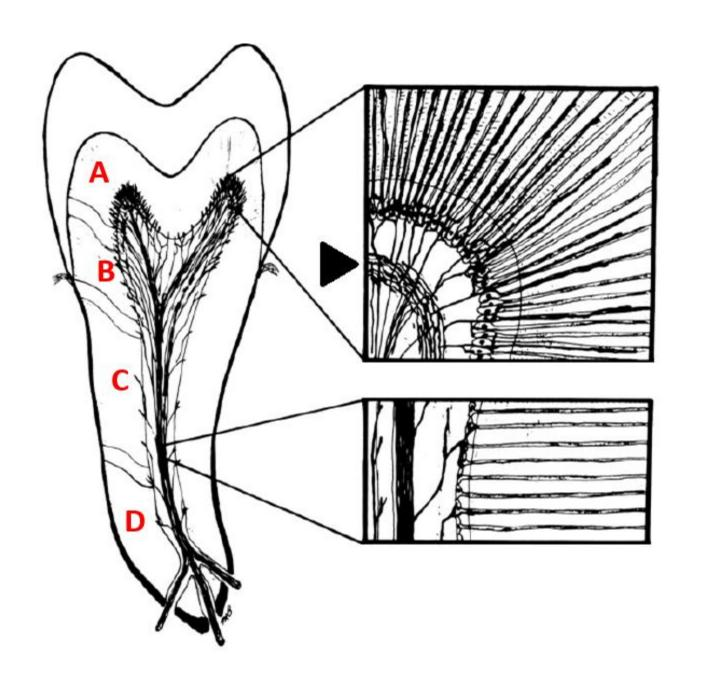

Temperature changes, mechanical or chemical stimuli, osmolarity changes

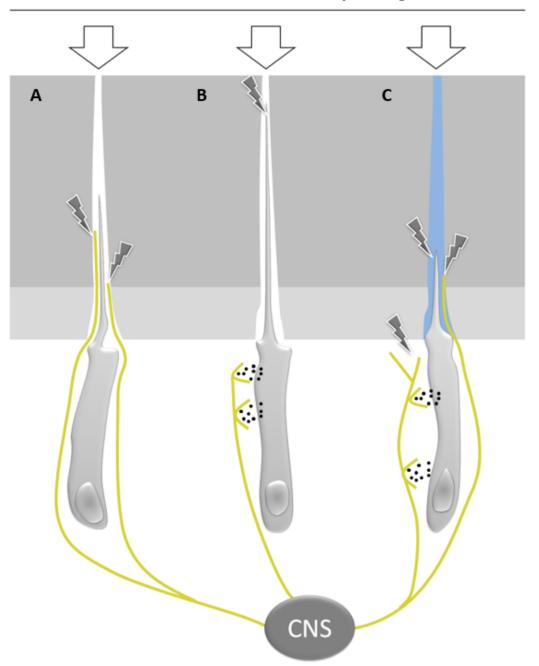

Theories of dental pulp perception

- a) Nerve endings in pulp and dentin
- b) Odontoblasts acting as sensory cells
- c) Hydrodynamic theory



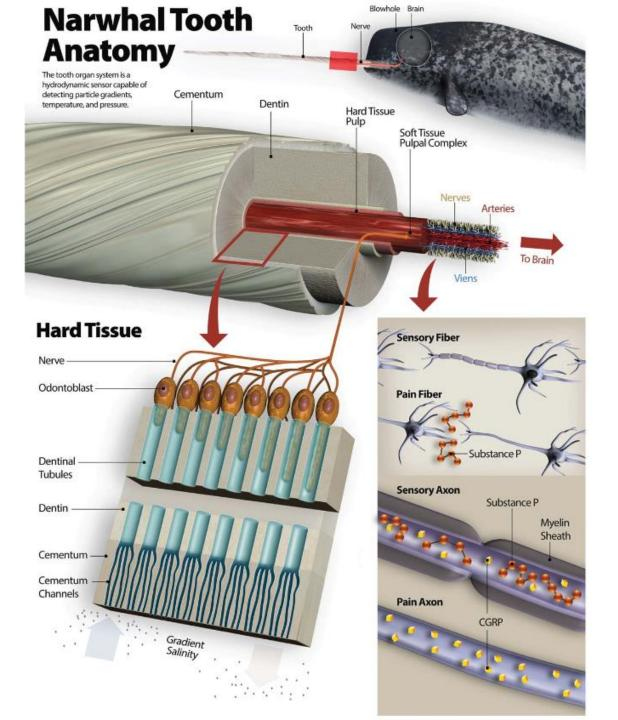

Pulp changes during aging

- Fastest development immediately after pruning
- Age-related changes: chemical composition, structure and volume

Chemické složení – amorphous matter loses its mucilaginous character **Structure** – cell loss, increase of fibres - transformation into dense collagenous connective tissue **Volume** – loss due to deposition of secondary and tertiary dentin and denticles formation

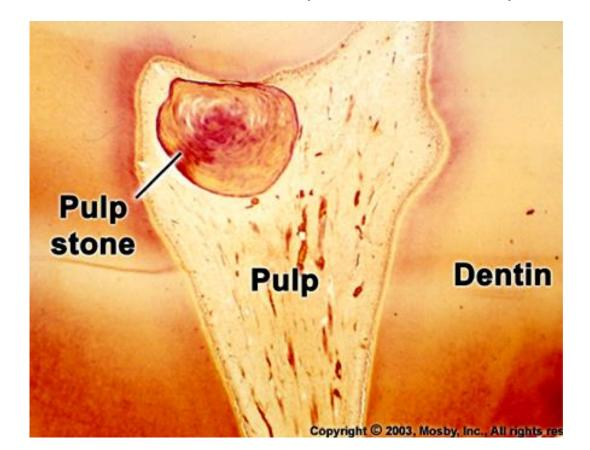

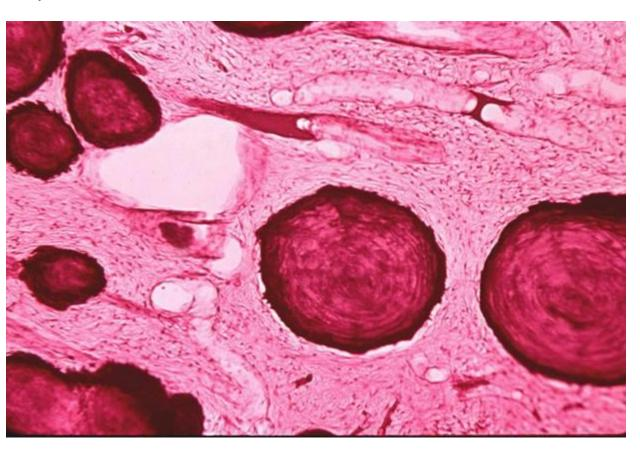

DENTIN

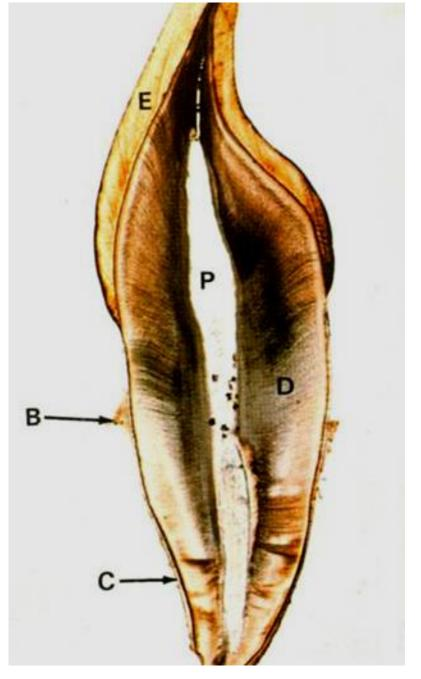

Podélný výbrus

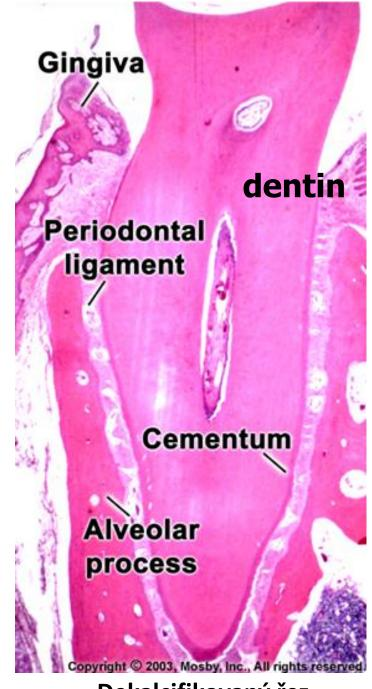

Dekalcifikovaný řez

Microstructure of dentin, dentin types, clinical significance

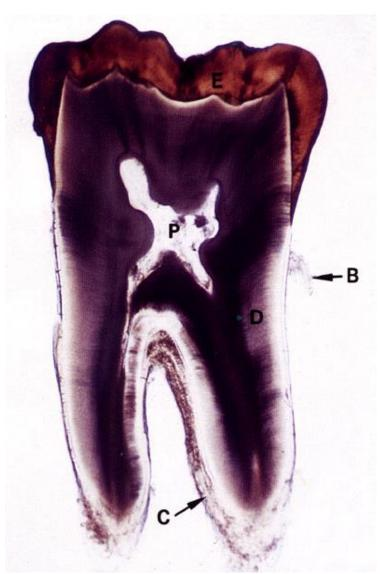

The most abundant dental tissue Living tissue - contains parts of living cells No blood vessels nor bone-lamelar structure Derives from ectomesenchyme

Functional and developmental connection with the pulp (dentin-pulp complex)

Physical properties

Ivory color

Harder than bone or cementum, but softer than enamel Refractive index 1.62 (same as enamel)

Specific weight 2.14 g/cm3 (lower than enamel)

Flexible and permeable (permeability decreases with age)

Thickness 2-4 mm (primary dentition half)

Comparison of the hard tooth tissues (and lamellar bone)

	Enamel	Dentin	Cementum	Lamellar bone
Colour	White (to light blue)	Ivory	Brown-yellow	Brown-yellow
Inorganic (%)	96 (86)	70 (45)	61 (33)	45 (23)
Organic (%)	1 (2)	20 (30)	27 (31)	30 (37)
H ₂ 0 (%)	3 (11)	10 (25)	12 (36)	25 (40)
Collagen fibres	NO	YES (perpendicular to the dentinal tubules)	YES (in all directions)	YES (same direction in lamellas)
Cells	Ameloblasts (missing in adults)	Odontoblasts (on the pulpal side of dentin)	Cementoblasts (cementocytes)	Osteoblasts osteocytes
Blood vessels	NO	NO	NO	YES (in Haversian canals)
Nerves	NO	YES (on entry of dentinal tubules)	NO	YES (in Haversian canals)

Dentin matrix

Consists of collagen fibrils (collagen type I) forming bundles

The fibres run parallel to the tooth surface from the root tip to the crown (perpendicular to the the dentin tubules) Amorphous matrix - glycosaminoglycans, proteoglycans and lipids, impregnated with hydroxylapatite crystals

In the **tubular dentinal matrix, the collagen fibers are missing**, contain more hydroxylapatite crystals, compact appearance, about 15% harder than the matrix between the channels

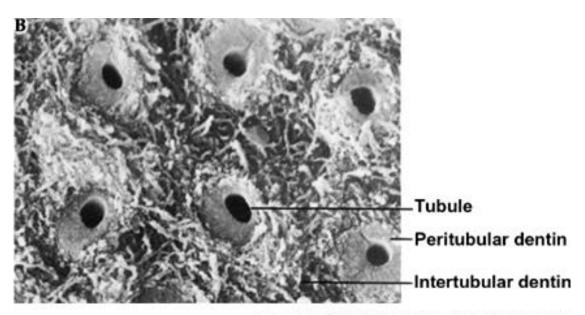

Copyright © 2003, Mosby, Inc., All rights reserved.

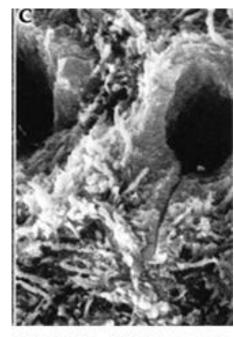

3, Mosby, Inc., All rights reserved.

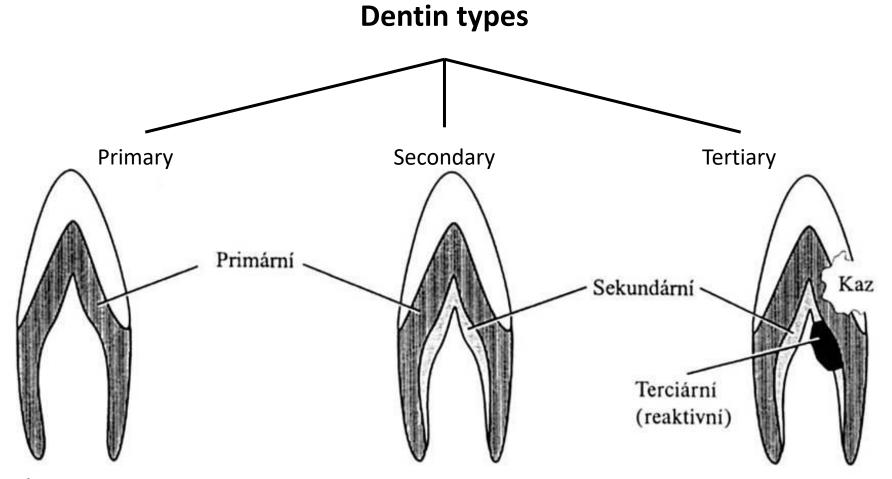

Secondary dentin

Laid down **after the root growth is finished**, when the crowns have reached the occlusal plane and the teeth are functionally loaded

Only for permanent dentition teeth

Stored slowly throughout the whole existence of a permanent tooth.

Can be separated from the primary dentin by a more pronounced incremental line Secondary dentine deposition results in a reduction in the pulpal cavity

1° Dentin 2° Dentin Pulp Copyright © 2003, Mosby, Inc., All rights reserved.

Dentin types

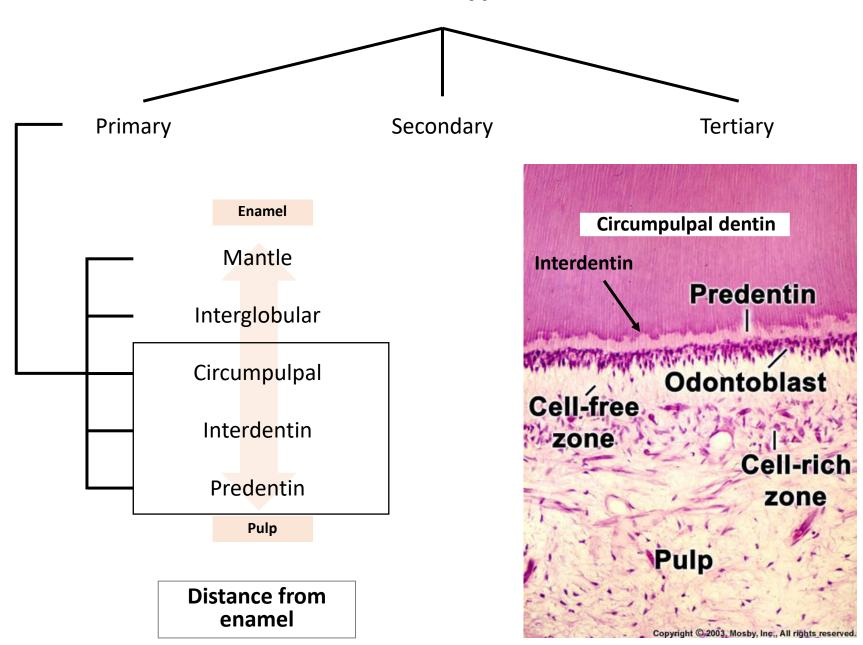

Circumpulpal dentin

90 % of all dentin
Contains dentinal tubules

Interdentin

Thin layer between circumpulpal dentin and predentin where dentin mineralization starts

Predentin

Non-calcified layer near odontoblasts
Forms a collagen skeleton for mineralization
In both temporary and permanent teeth

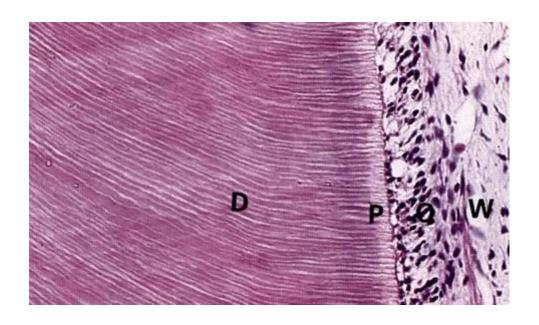

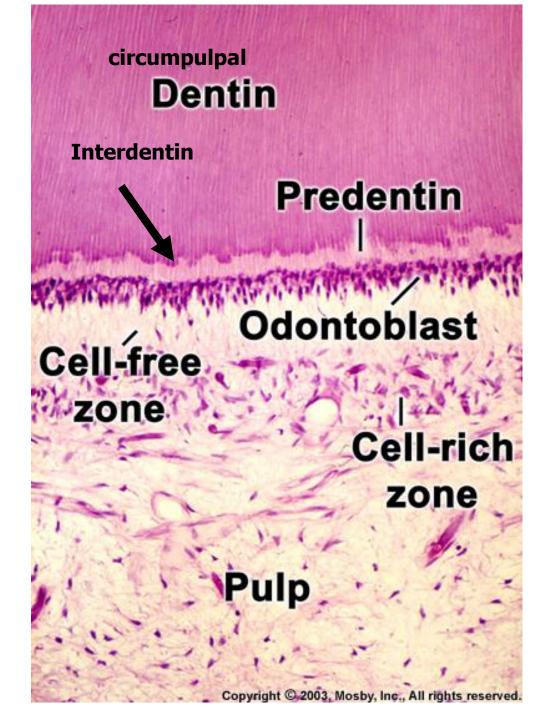

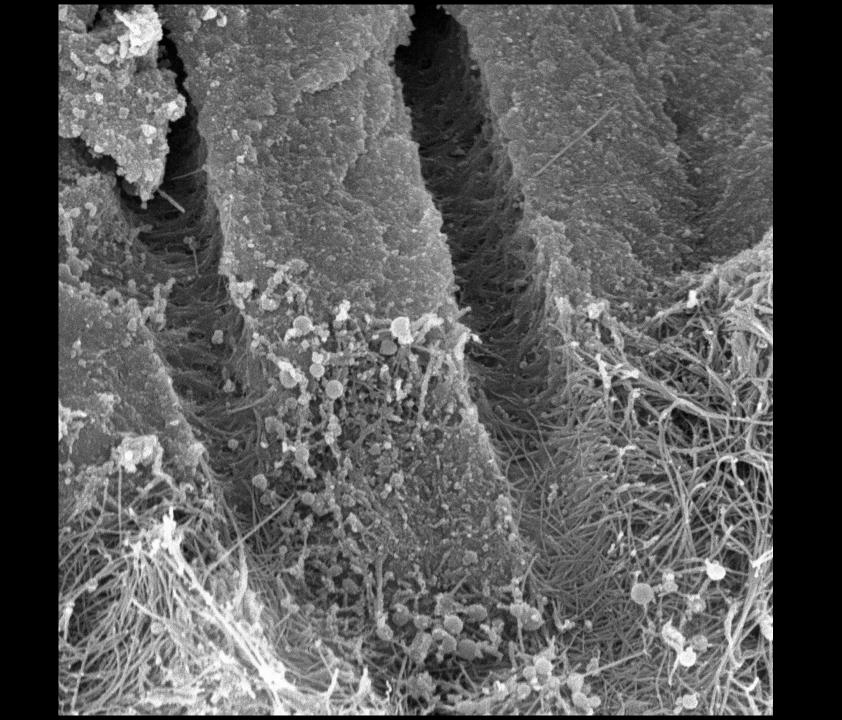

Dentin types Primary Secondary Tertiary Enamel Mantle Enamel Dentinoenamel Inter<mark>glob</mark>ular junction Circu<mark>mp</mark>ulpal Mantle dentin-Inte<mark>rde</mark>ntin Predentin Interglobular dentin Pulp **Distance from** enamel

Mantle dentin

Firstly-formed dentin, thickness around 30 um

Variable mineralization

Collagen fibres oriented perpendicular to the DEJ surface (Korff bundles)

Branched terminal parts of dentin tubules terminates here

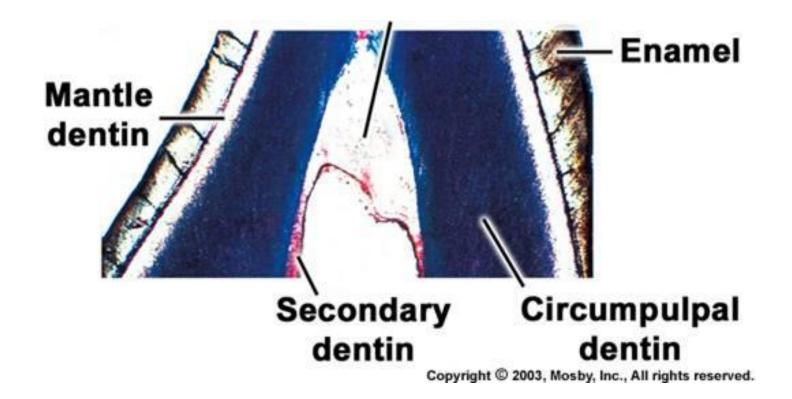

Interglobular dentin

Imperfectly calcified dentin at the interface of mantle and circumpulpal dentin Fusion of dentin globules is impaired

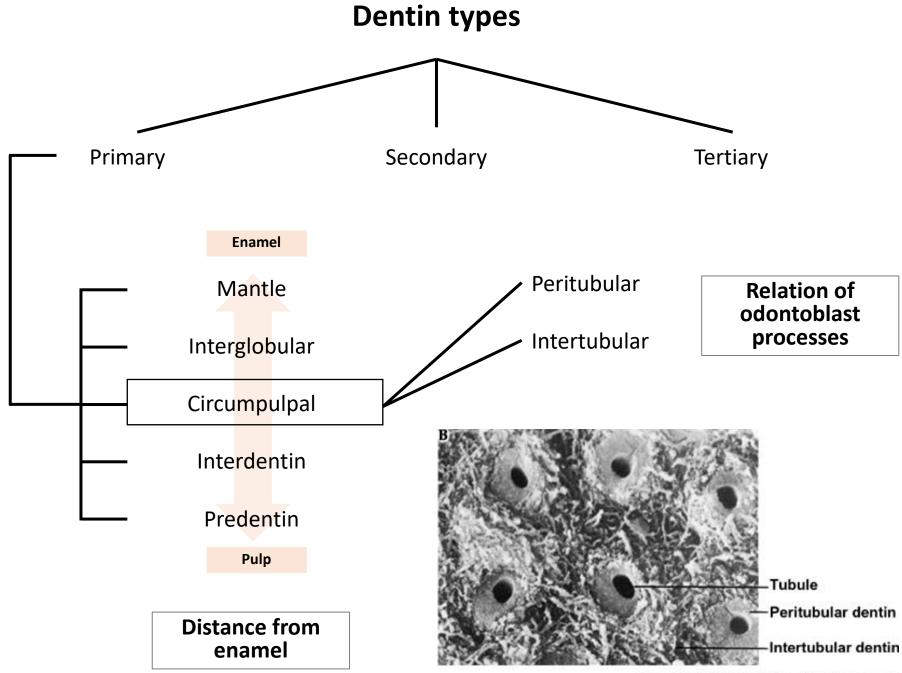

Copyright © 2003, Mosby, Inc., All rights reserved.

Circumpulpal dentin (von Ebner)

- Collagen fibres run obliquely to perpendicular to the course of tubules
- Mineralization is globular.
- Only minor branching of the dentinal tubules here.

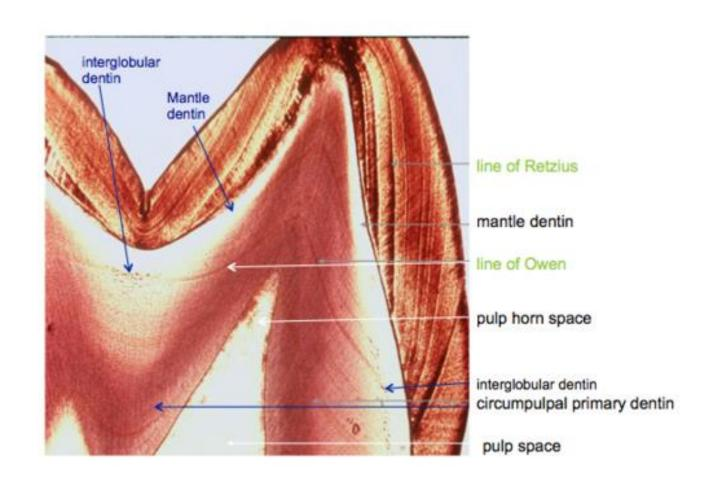

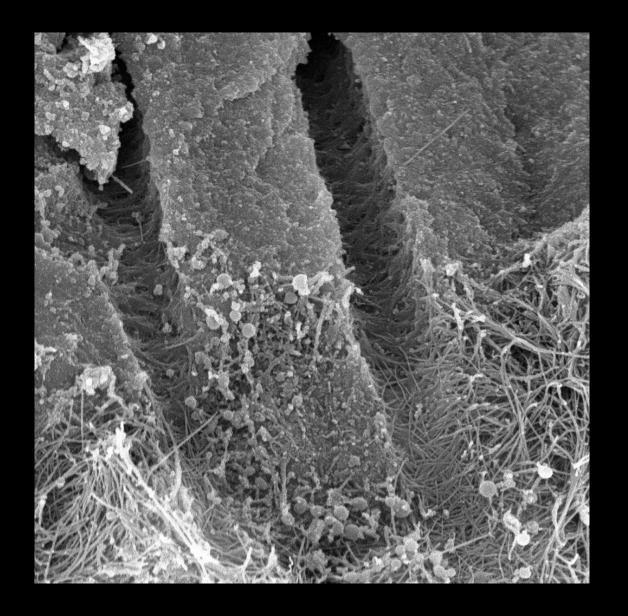

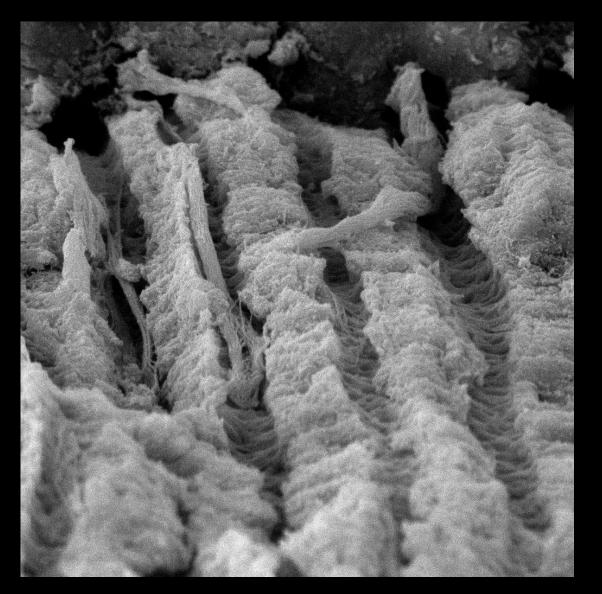

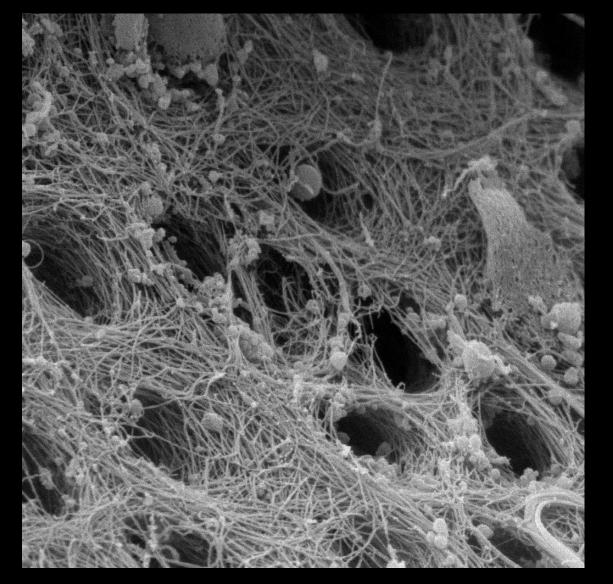

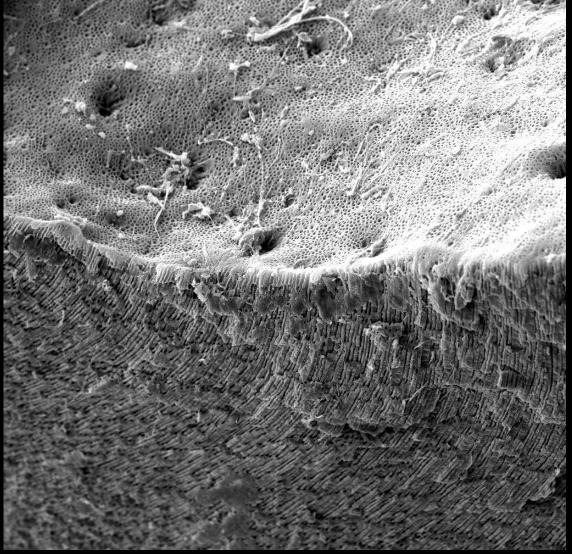

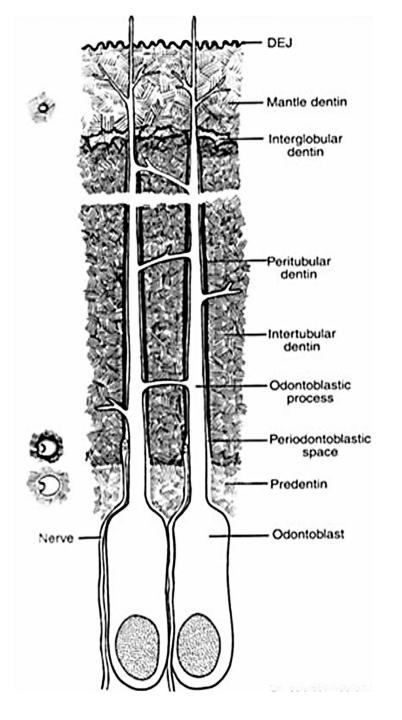

Dentin types Secondary Tertiary Primary Damage extent Reparative Reactive Terciární

Tertiary dentinogenesis

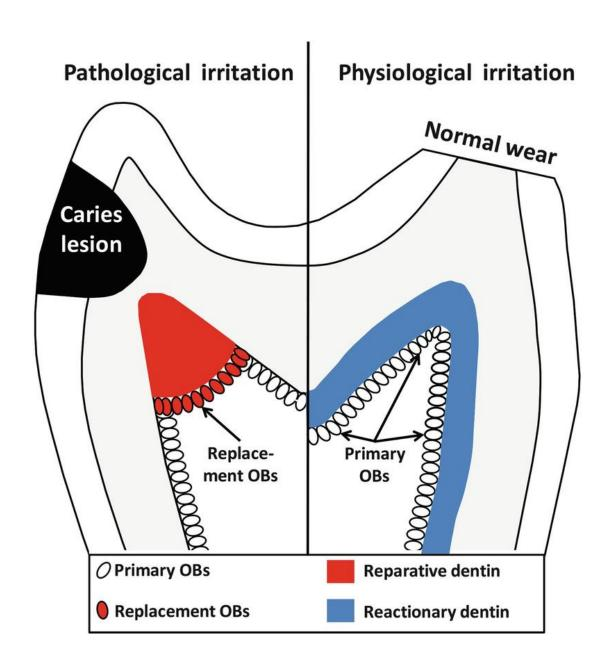

Tertiary dentinogenesis

Reparative dentin

Reactionary dentin

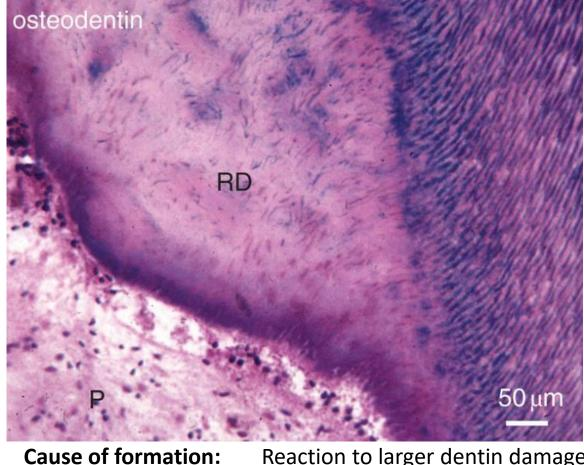

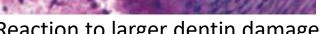

Structure:

Dentinal tubules: NO

Dentin-forming cells:

Cell bodies:

Main function:

Reaction to larger dentin damage

Amorphous structure

Newly differentiated from pulp

May be present (osteodentin)

Protection from infection

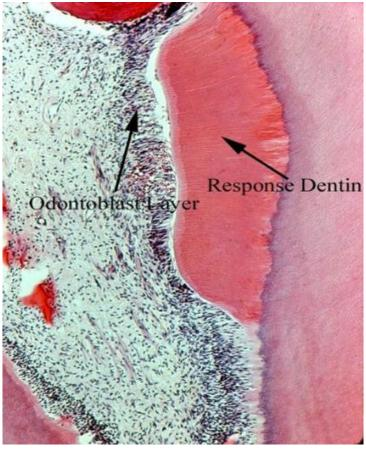

Minor stimuli

Arranged

YES

Odontoblasts

NO

Increase of tooth wall

Tertiary dentinogenesis

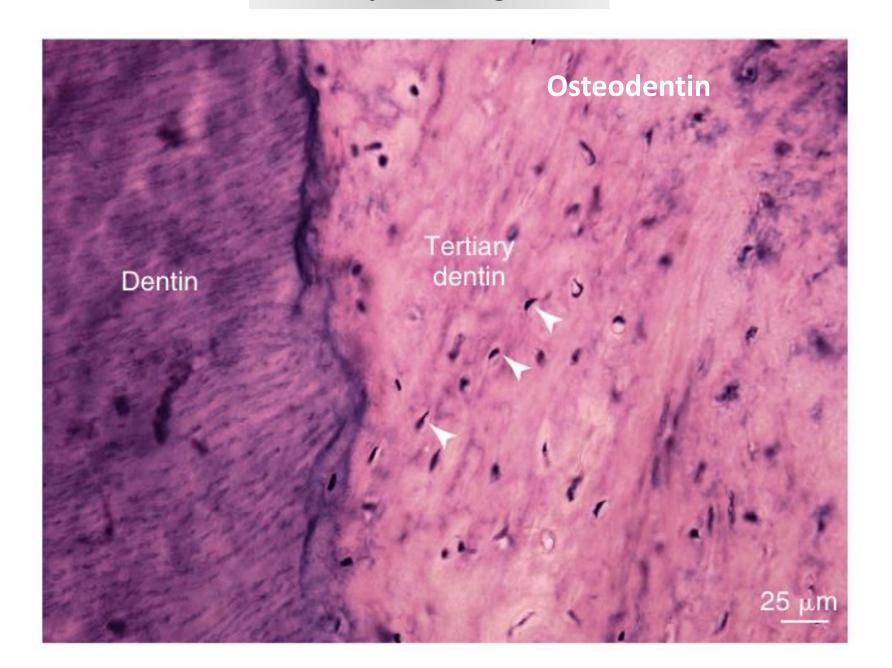



Histologický výbrus vysoce abradovaného horního dočasného špičáku v oblasti korunky a vrcholu dřeňové dutiny, kde se pod vlivem vnějších stimulů ukládá terciární dentin. Šipka ukazuje na **reakční dentin**, formu terciárního dentinu, která vzniká jako pomalá reakce zubu na poškození atricí/abrazí. Jako rychlá odpověď při poškození zubu kazem se vytváří dentin reparační. Foto: AH

Chemical composition

Inorganic 70 %

- Hydroxylapatite crystals
- Crystals smaller than than in enamel
- Crystals attached to fibres

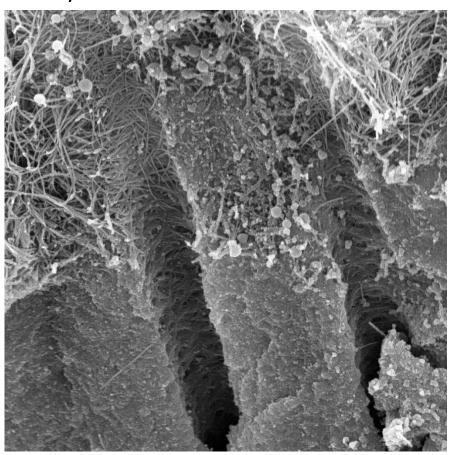

Water 10 %

Organic 20 %

(2%)

- Collagens collagen I (III a V) (90 %)
- Non-Collagenous Proteins (8%)
- a) Phosphorins Ca2+ and phosphate donors, crystal growth control
- b) Gla-proteins (gamma-carboxyglutamate proteins, acidic character) + glycoproteins (osteonectin, osteopontin, sialoprotein I and II) calcium carriers, crystal growth
 - c) Proteoglycans control of crystal growth
- Phospholipids

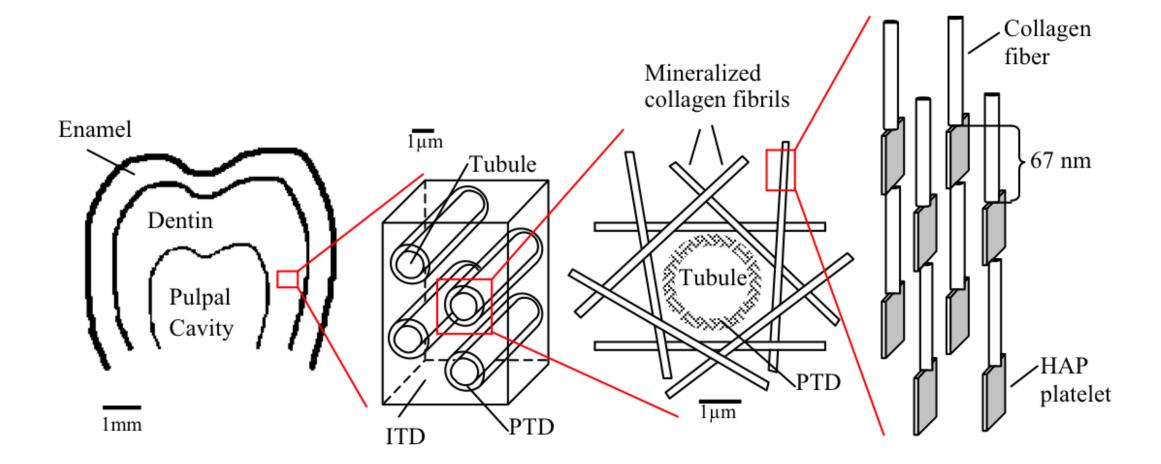

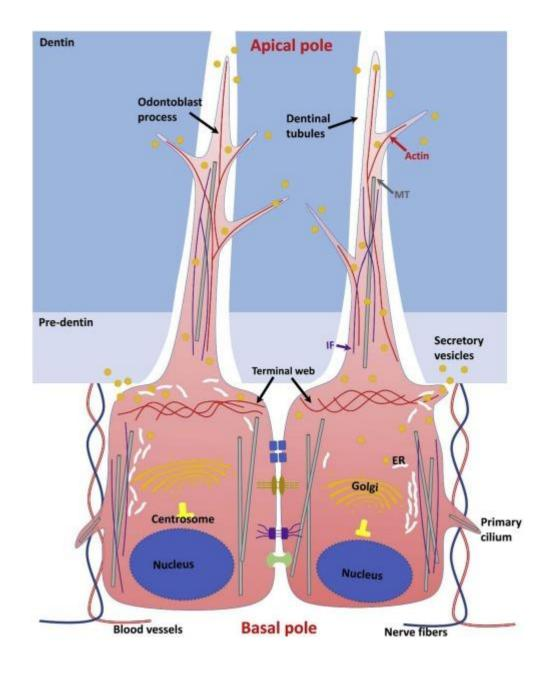

Junctional complex

Numerous connecting complexes among the odontoblast apexes: tight junctions, gap junctions, desmosomes - synchronization of odontoblasts

Above the connecting complexes, the apex slowly changes into a thin and long, short-sided branch - Tomes fiber

A basal process may be present

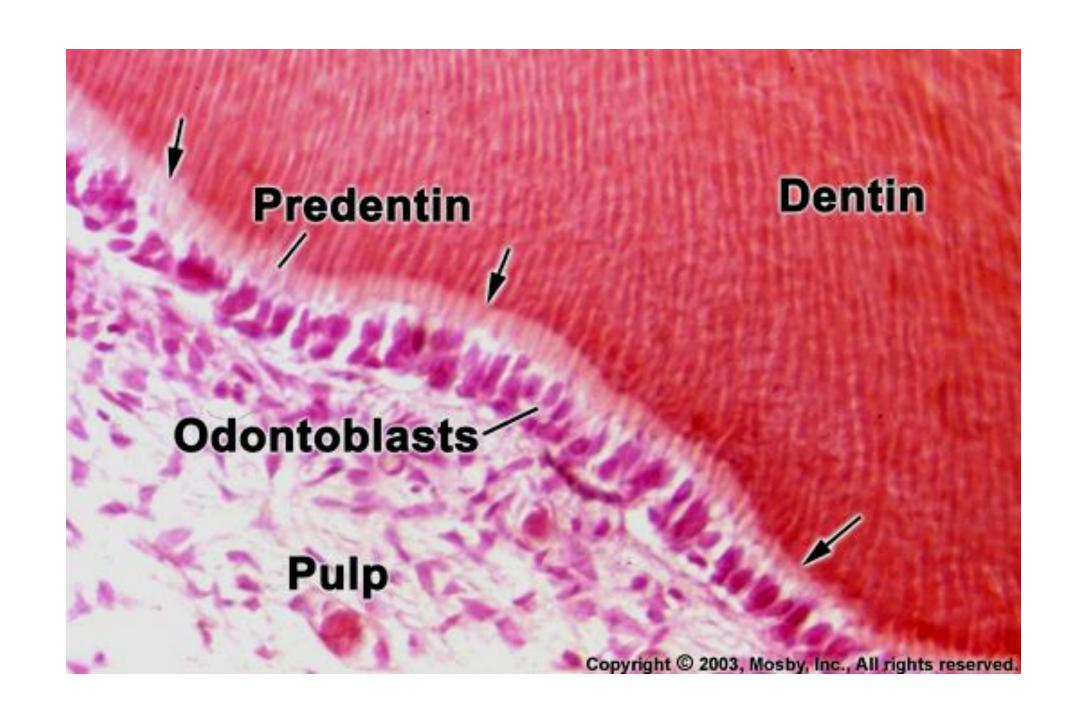

Each fiber is has its own canal - **Dentinal Canal** (tubulus)

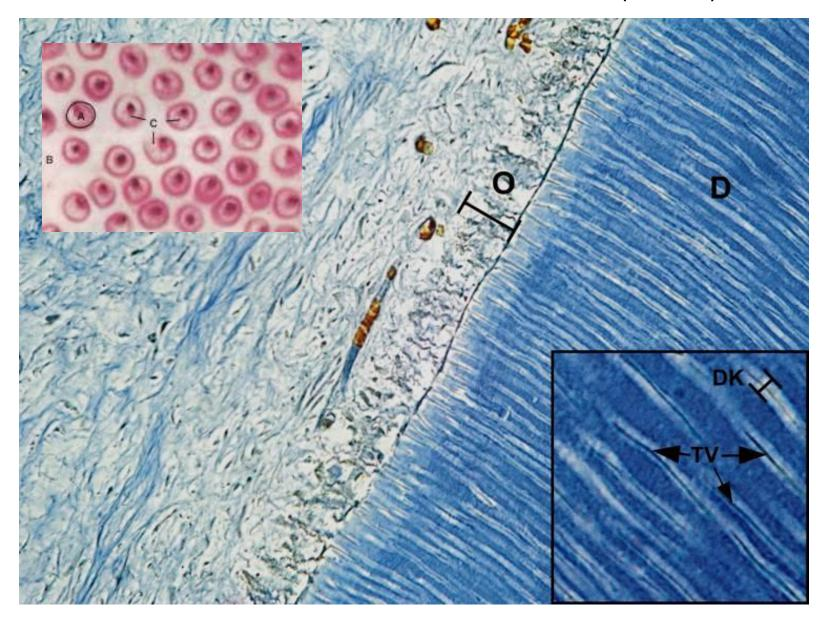

Tomes fibres



Channels with Tomes fibres penetrate the entire dentin and cause the dentinal stripes

visible on stained sections as well as ground sections





Dentinal tubules (transversal section)

Dentinal tubules with Tomes fibres (transversal section)

1 mm² surface can contain around 50 000 tubules

Dentinal tubules shape

S-shaped (2 bends - primary bending) towards DEJ (or cemento-dentinal junction)

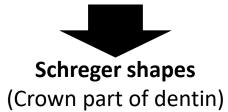

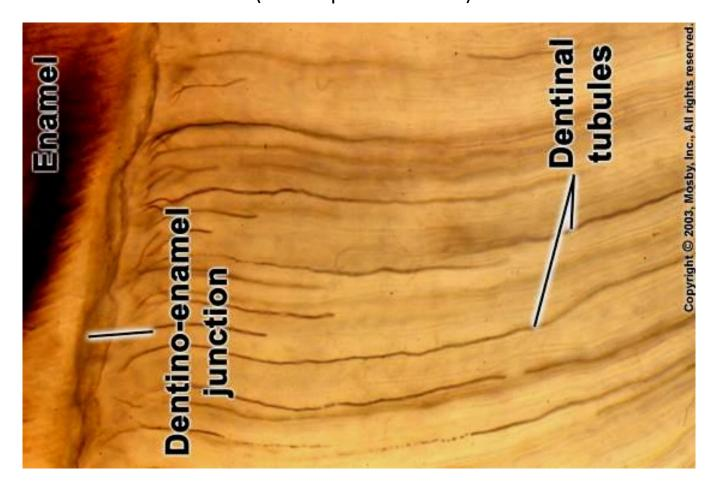

Primary dential bending

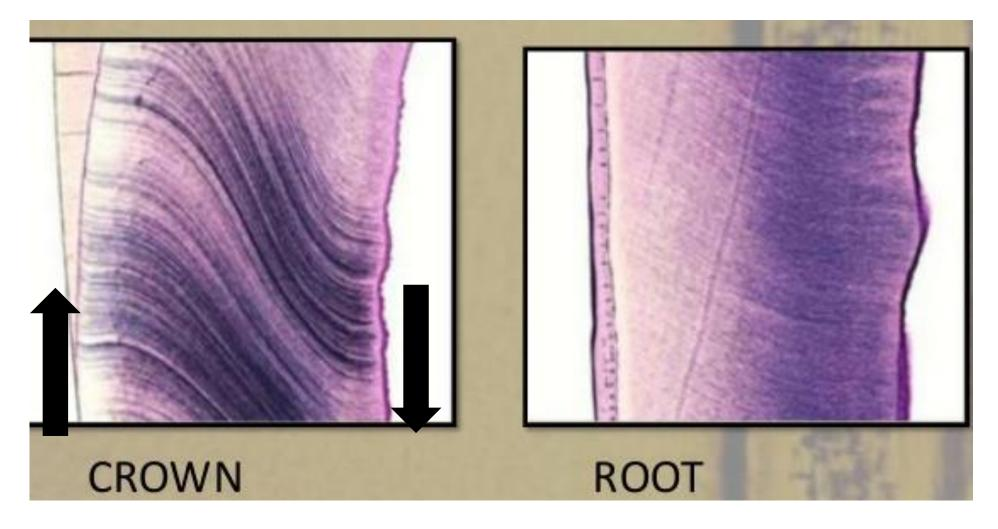

In addition to S-shape primary bending, up to another 200 secondary bends -

Primary and secondary tubular bending caused by migration movements of odontoblasts during dentinogenesis

Diameter of the dentin tubules is around **1–4 um**Decreasind towards DEJ (or cemento-dentinal junction)

Neighboring tubules can be interconnected by anastomoses (tubicles)



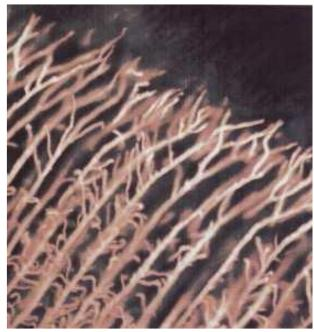

Enamel spindles (fusus enameli)

Dentine tubules extension into enamel

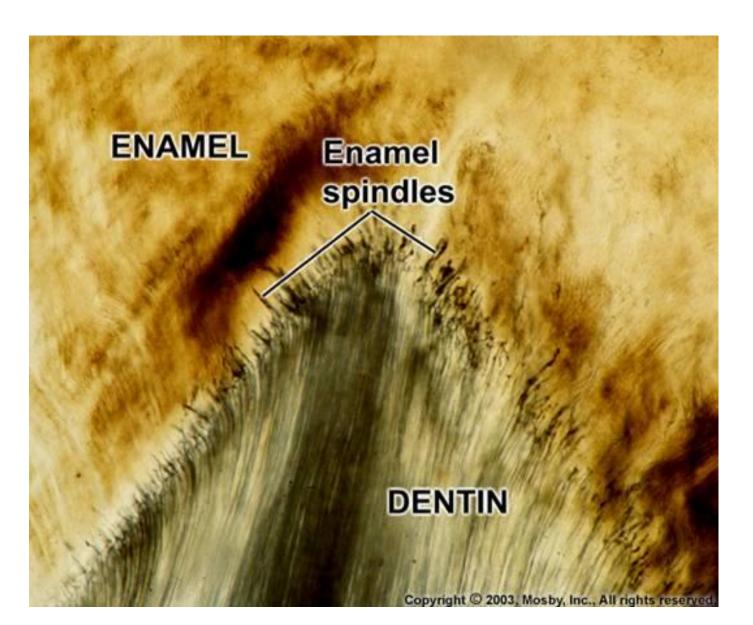



Detail *dentino-cementového spojení* na longitudinálním výbrusu trvalého zubu, zobrazeno v procházejícím světle. Dentin je nahoře; cement dole, je patrné jeho vrstevnaté přirůstání (vodorovné linie). Foto: AH



Dentino-sklovinné spojení na transverzálním výbrusu trvalého zubu, zobrazeno v procházejícím světle. Dentin je dole, sklovina nahoře. Ve vnitřní třetině skloviny jsou patrné sklovinné trsy (enamel tufts), podobné trsům trávy a prasklinky probíhající celou její tloušťkou, tzv. sklovinné lamely (enamel lamellae). Foto: AH

Dentin incremental lines

Caused by gradual deposition and mineralization of dentin

- von Ebner lines 4-8 um distance daily increments
- Owen's lines 15-30 μm distance joint calcification of 4-5 day increments
- **Neonatal** line Owen line in temporary teeth separates fetal and postnatal dentine

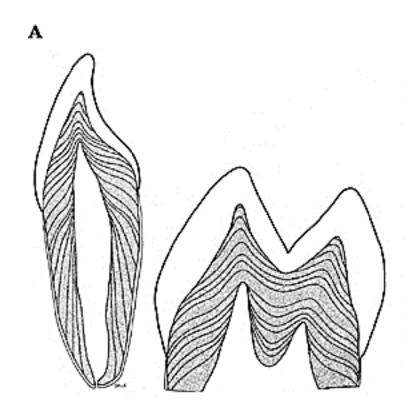

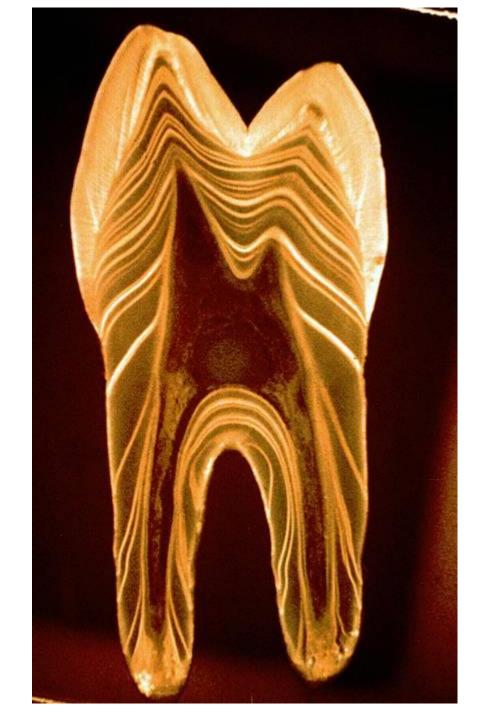

Circular pattern on cross section

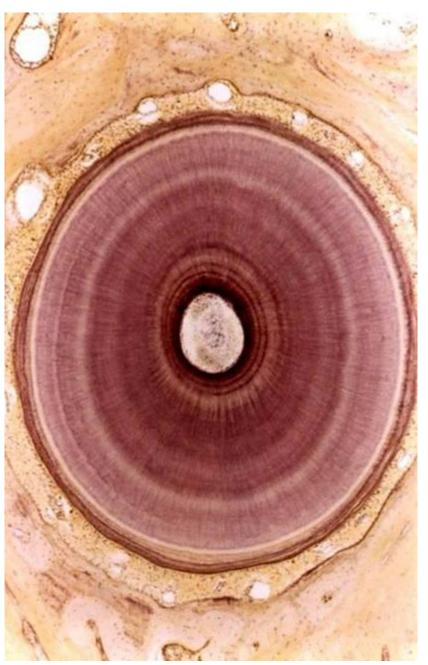

Sclerotic dentin

"Dead Dentin", more resistant to dental caries, color of amber
Origin of dentin tubule closure by the thicknessing of peritubular dentin until complete tubules termination
Formed in the crown part and increases with age - a sign of aging
According to its amount, the age of the individual is determined (forensic)



