

Case: 1

Patient male, age 43, First time in your office. No symptoms. Teeth vital, no caries destruction. Compliance good. Hypertension compensated. First time in your office. No symptoms. Teeth vital, no big caries destruction.

Suggest therapy.



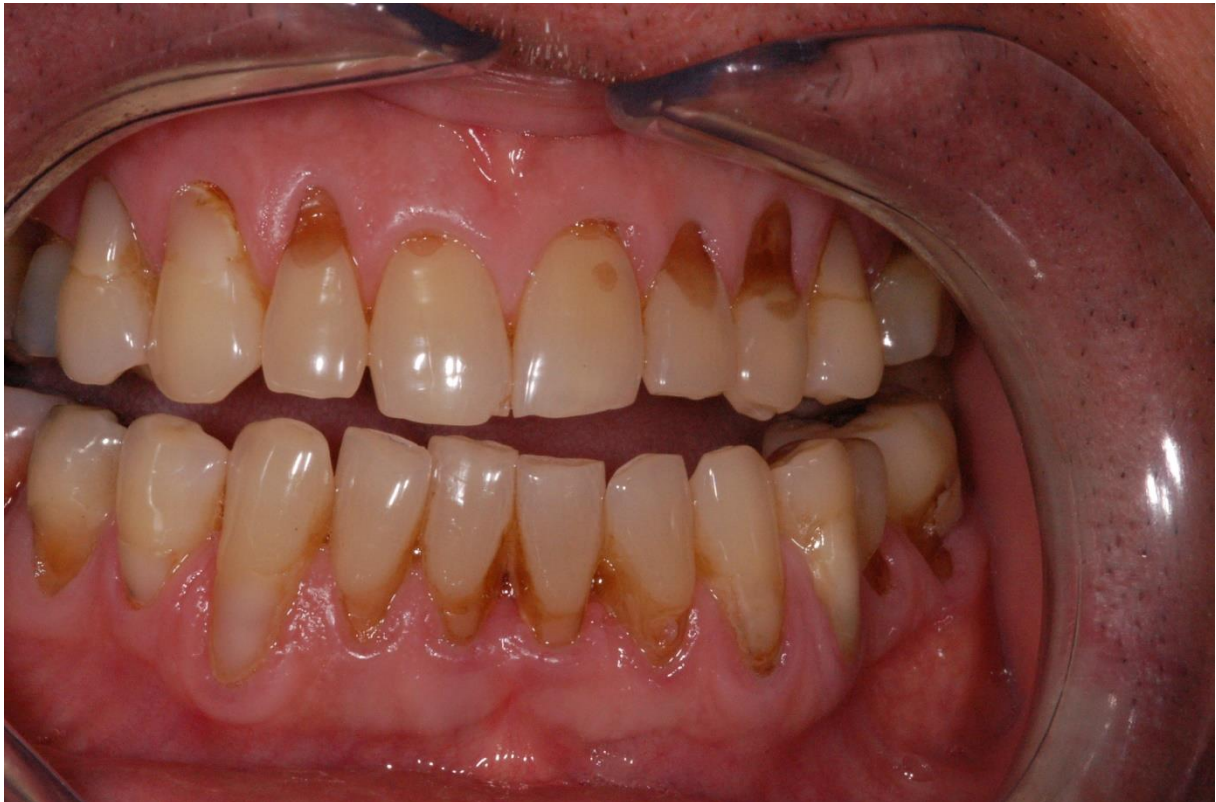

Suggest diagnostic steps, therapy.