

# Pathophysiology of gastrointestinal tract pt. 1, upper GIT

Jaromír Gumulec

### The GIT

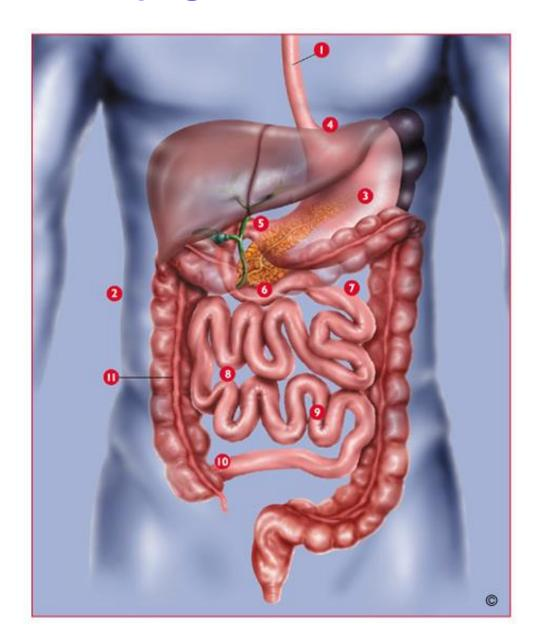

- 1- esophagus
- 2- peritoneal cavity
- 3- stomach (1.5l)
- 4- gastroesophageal junction
- 5- pylorus
- 6- small intestine (4.5 6m)
  - 7- duodenum
  - 8- jejunum
  - 9- ileum
- 10- ileocoecal valve
- 11- large intestine

ascendent

transversal

descendent colon

rectum + anus



# Head and neck squamous cell cancer

- **Etiology**: tombacco, alcohol, HPV, UV light, poor oral hygiene, exposure environmental polutants

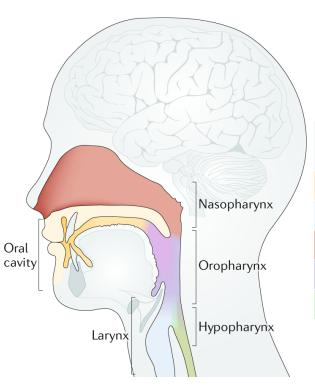

Cancer subtype	Annual incidence	
	Worldwide	USA
Oral cavity and lip	358,864	33,950
Laryngeal	177,422	13,150
Nasopharyngeal	129,079	Rare
Oropharyngeal	92,887	NA
Hypopharyngeal	80,608	NA

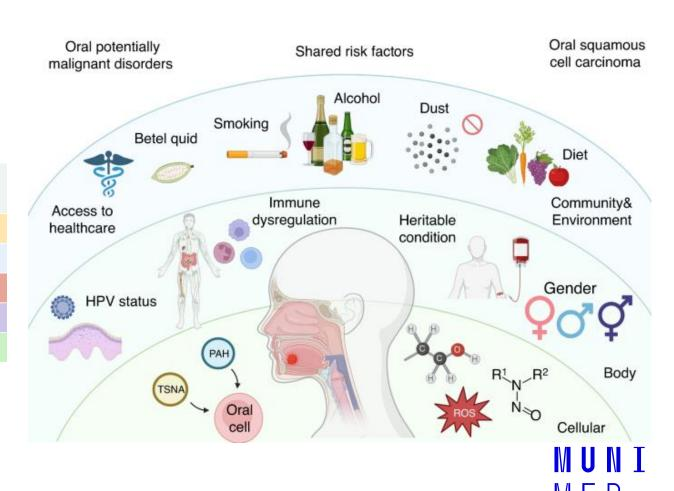

# Head and neck squamous cell cancer

### Pathogenesis:

- Initiation: Exposure to carcinogens or oncogenic viruses (e.g., HPV) leads to genetic alterations (mutations, deletions, amplifications)
- Promotion: Proliferation of initiated cells driven by continued exposure of carcinogens.
- Progression: additional genetic alterations, leading to invasive carcinoma.

#### **Molecular Alterations:**

- TP53 mutations: Commonly observed in HNSCC, associated with resistance to apoptosis and poor prognosis.
- HPV infection: Integration of HPV DNA into host genome, leading to overexpression of viral oncoproteins (e.g., E6, E7), inactivation of tumor suppressor genes (e.g., p53, Rb), and promotion of cellular proliferation.
- EGFR (epidermal growth factor receptor) overexpression:
   Associated with tumor proliferation, angiogenesis, and resistance to therapy

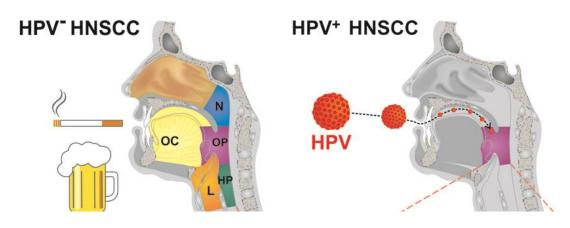

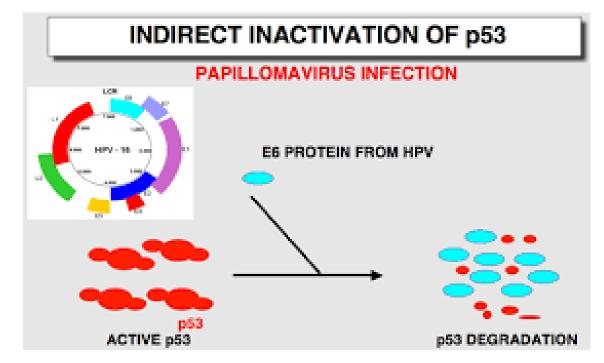

# EGFR in head and necjsquamous cell cancer

### Impact on Tumor Behavior:

- Proliferation: EGFR signaling stimulates cell proliferation and tumor growth.
- Survival: Enhances cell survival by inhibiting apoptosis Invasion and Metastasis:

### Clinical Implications:

- Prognostic Marker: Higher EGFR expression associated with poorer prognosis
- Therapeutic Target: EGFR inhibitors (e.g., cetuximab) used in targeted therapy
- Resistance Mechanisms: Development of resistance to EGFR inhibitors through HER2, MET or mutations in EGFR itself.

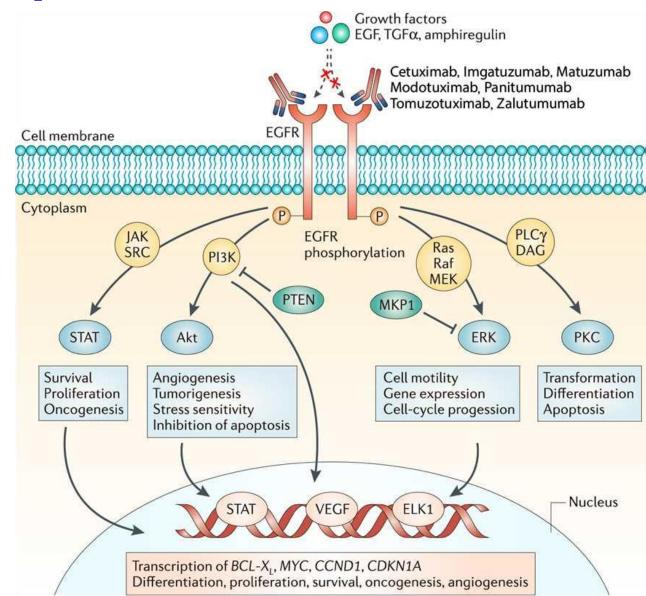

# **Esophagus - anatomy**

- Upper sphincter (cricopharyngeal muscle)
- Upper 2/3 skeletal muscle, squamous epithelium
- Lower 1/3 smooth muscle
- Lower sphincter (LES)
- Cylindrical epithelium in the terminal part

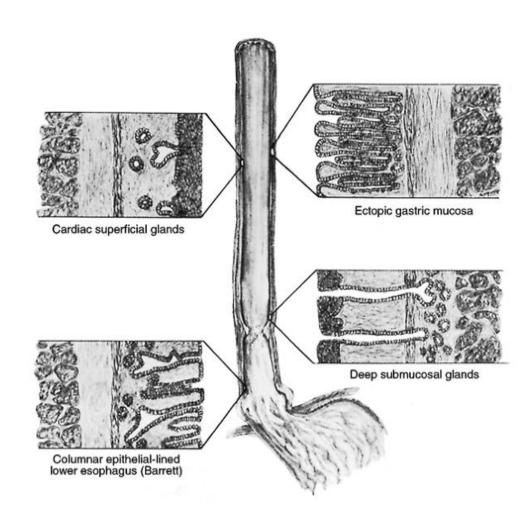



# Esophageal diverticula

# Weakness in the esophageal wall leading to outpouching formation

- true diverticula (traction) include muscular layer
- pseudodiverticula only mucous layer

#### Localization

- Zenker's Diverticulum: Located in the posterior hypopharyngeal wall, just above the upper esophageal sphincter.
- Epiphrenic Diverticulum: Arises in the distal esophagus, typically just above the lower esophageal sphincter.

#### Factors contributing to the development:

- Zenker's Diverticulum: Dysfunction of the cricopharyngeal muscle (upper esophageal sphincter dysfunction) leads to increased pressure in the hypopharynx during swallowing, causing mucosal herniation.
- Epiphrenic Diverticulum: Associated with esophageal motility disorders such as achalasia or diffuse esophageal spasm, leading to increased intraluminal pressures in the distal esophagus.

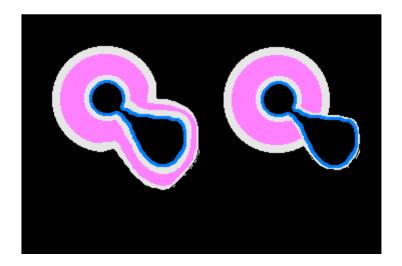

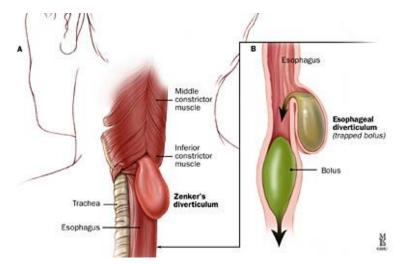

pseudodiverticulum true diverticulum

# Esophageal diverticula

#### Factors contributing to the development:

- Increased intraesophageal pressure
- Dysfunction of the esophageal sphincters
- Structural abnormalities
- Motor disorders (e.g., achalasia)

#### Pathophysiology:

- Result of mediastinal or periesophageal inflammation or fibrosis
- Traction on the esophageal wall leads to outpouching

#### Clinical features and complications:

- Often asymptomatic
- Dysphagia if large enough to obstruct the esophageal lumen
- Diverticulitis: Inflammation or infection of diverticula

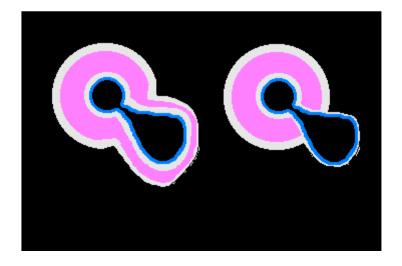

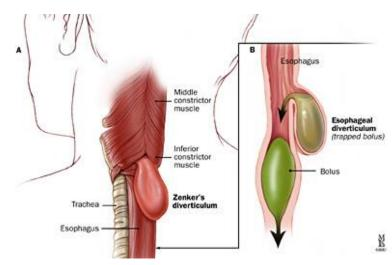

pseudodiverticulum true diverticulum

# **Dysphagia**

- •Difficulty swallowing, a common symptom in esophageal diverticula
- •Mechanisms:
  - Mechanical obstruction caused by the diverticulum
  - Functional impairment due to associated motility disorders

### **Functional**

- Inflammation in gastroesophageal reflux
- Sclerodermia
- Neuropathy (e.g. in diabetes)
- Amyotrophic lateral sclerosis
- Achalasia

#### **Obstructive**

Tumours
Strictures
Penticulors

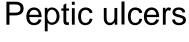



# Esophageal achalasia

The lower sphincter is incapable of relaxation
This leads into esophageal dilatation and loss of
peristaltic movements

- The primary cause is the disorder of myenteric plexus (plexus Auerbachi), which produces NO
- NO acts as a neurotransmitter, leading to relaxation of the LES

Most often, it is caused by autoimune destruction

**Complications:** Esophageal dilation, aspiration pneumonia.

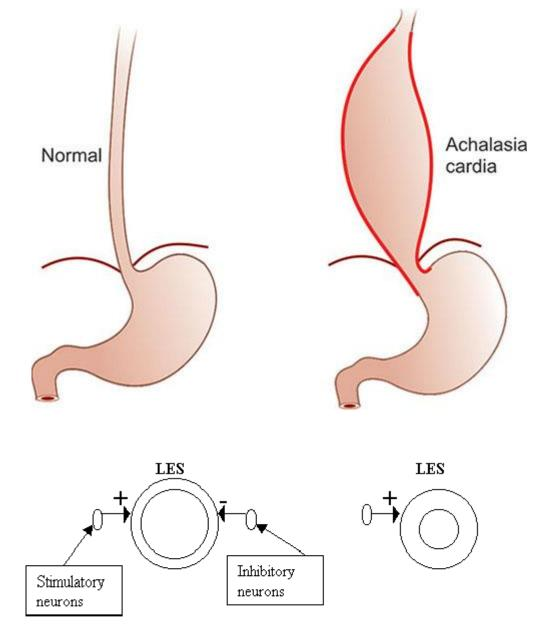

NORMAL

ACHALASIA

### **Hiatal hernias**

- •Weakness in Diaphragmatic Structures:
  - •phrenoesophageal ligament and muscular diaphragmatic crura, allowing the stomach to herniate through the esophageal hiatus.
- Increased Intra-abdominal Pressure: (obesity, pregnancy, chronic cough, or heavy lifting)
- Aging: Age-related changes in connective tissue

### sliding

Lower esophageal sphincter and upper part of stomach slides into thoracic cavity

Low external pressure in the thoracic cavity leads into the loss of function of LES and gastroesophageal reflux

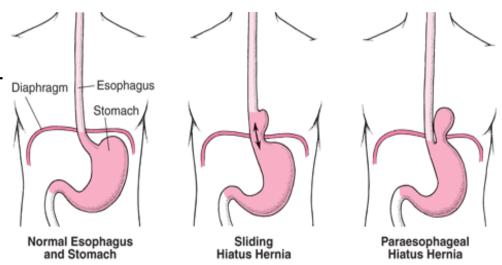

### paraesophageal

Part of stomach's fundus is squeezed into thoracic cavity paralelly with esophagus This can lead into its incarceration or strangulation with necrosis (life-threatening)
Mostly, it manifests by pain and vomiting

# Hiatal hernias – risk factors, complications

- Wide hiatus
- Obesity
- High intraabdominal pressure
- Gravidity

### Complications:

- Gastroesophageal Reflux Disease
- Esophagitis: Barrett's esophagus
- Bleeding



# Gastroesophageal reflux disease (GERD)

**Retrograde movement of gastric juice =** Loss of antireflux barrier

#### Pathophysiology:

- Incompetent lower esophageal sphincter (LES) allowing retrograde flow of gastric contents.
- Impaired esophageal clearance mechanisms.
- Factors contributing to LES dysfunction:
  - Hiatal hernia
  - Obesity
  - Smoking
  - Certain medications (e.g., anticholinergics, calcium channel blockers)

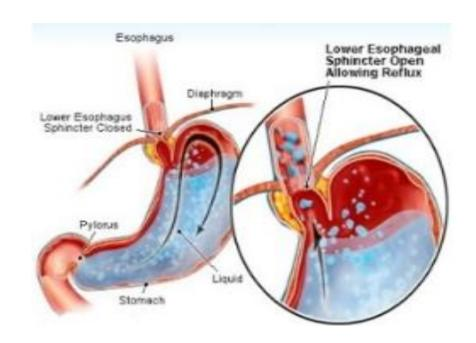



### **GERD** – symptoms and complications

#### Clinical Features:

- Heartburn: Retrosternal burning sensation, often exacerbated by lying down or after meals.
- Regurgitation: Sour or bitter taste in the mouth due to refluxed gastric contents.
- Dysphagia: Sensation of difficulty swallowing, especially in severe cases.

### Complications:

- Esophagitis: Inflammation of the esophageal mucosa.
- Barrett's esophagus: Metaplastic change in the esophageal epithelium, predisposing to esophageal adenocarcinoma.



### **Barrett's esophagus**

metaplastic change in the esophageal epithelium, where normal squamous epithelium is replaced by columnar epithelium containing goblet cells.

### Causes

- GERD
- Hiathal hernia
- Genetic factors
- Lifestyle (obesity, smoking), age, male gender, NSAID overuse

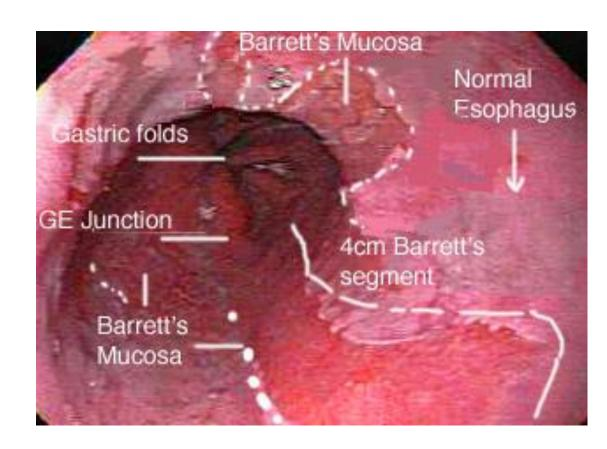

# Barrett's esophagus

#### **Mechanism**

Activation of signaling pathways involved in

# epithelial cell differentiation and proliferation

•Wnt/β-catenin, Notch, and Hedgehog signaling, contributes to the **development** and maintenance of metaplasia.

### **Complications:**

- •Esophageal Adenocarcinoma (EAC) (not Esophageal Squamous Cell Carcinoma!)
- •Dysplasia:
- Gastroesophageal Reflux Disease (GERD)

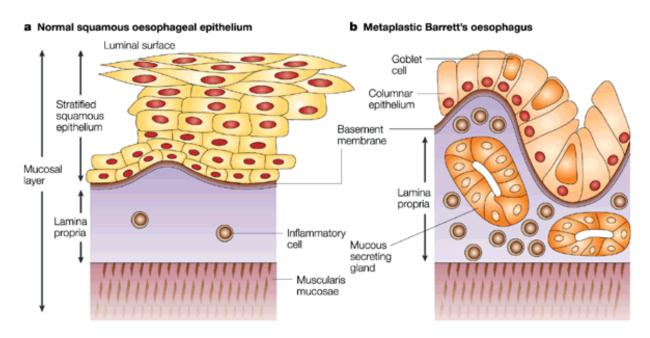

Nature Reviews | Cancer

# **Esophageal varices**

Definition: dilated, tortuous veins located in the submucosa of the esophagus, typically as a result of portal hypertension.

#### Pathophysiology

- Portal hypertension from liver cirrhosis.
- Collateral vessels form, causing varices.
- Varices prone to rupture, leading to bleeding.

#### **Causes of Portal Hypertension:**

- Liver Cirrhosis: Main cause.
- Portal Vein Thrombosis.
- Budd-Chiari Syndrome (hepatic venous outflow obstruction).

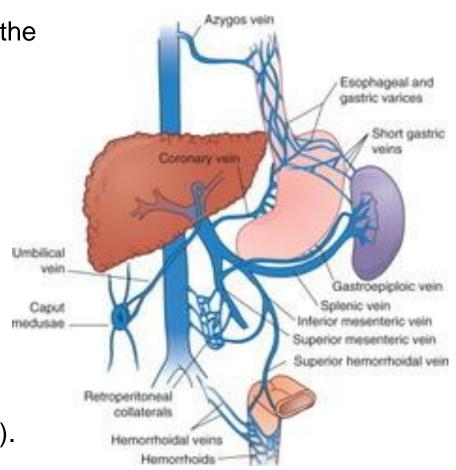

# **Esophageal varices - complications**

### **Diagnosis:**

- Upper endoscopy.
- Imaging: Doppler ultrasound, CT, MRI.
- Liver function tests.

### **Complications:**

- Variceal hemorrhage.
- Hypovolemic shock.
- Hepatic encephalopathy.

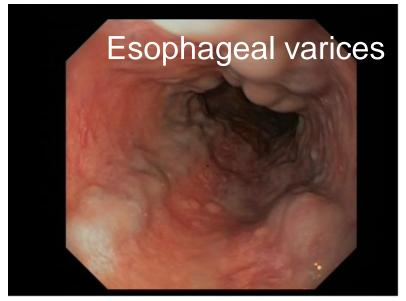

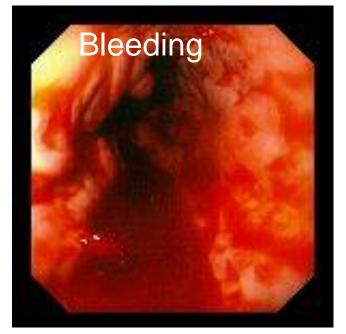

# Stomach physiology

### – Motor functions of the stomach

- storage
- mixing and propulsion
- emptying

### Secretions

- parietal cells HCl, intrinsic factor
- chief cells enzymes (pepsinogen, gastric lipase)
- surface cells mucous, sodium bicarbonate

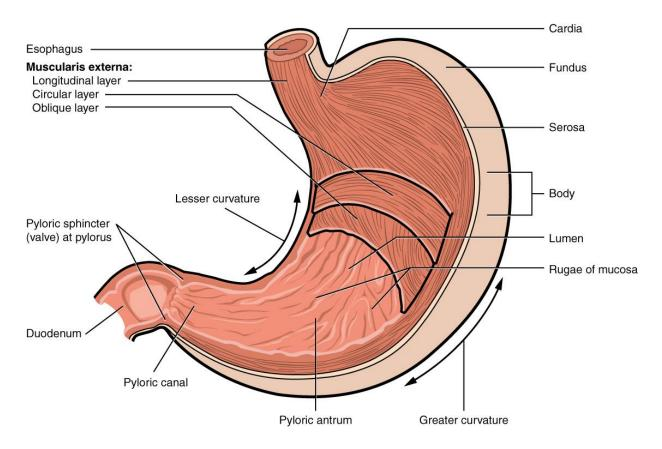



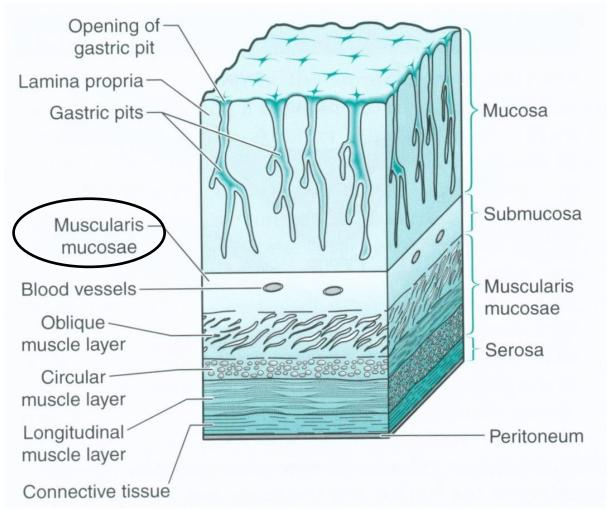

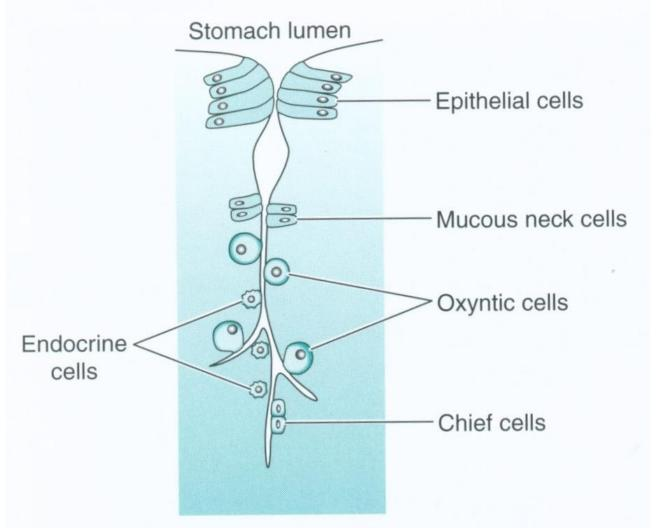

#### Parietal cell

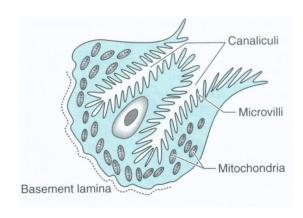

- •Secretion of Hydrochloric Acid (HCI):
  - Activated by histamine, gastrin, and acetylcholine.
  - Lowers pH of gastric contents for optimal enzymatic activity and antimicrobial defense.
- Secretion of Intrinsic Factor:
  - Essential for absorption of vitamin B12 in the ileum.
  - Deficiency leads to pernicious anemia.

#### Chief cell

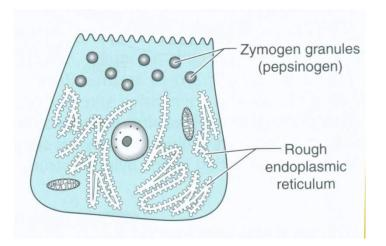

- •Secretion of Pepsinogen:
  - Inactive precursor of pepsin, a proteolytic enzyme.
  - Activated to pepsin by low pH in the stomach.
- Contribution to Protein Digestion:
  - Breaks down dietary proteins into peptides and amino acids.

#### Mucous neck cell

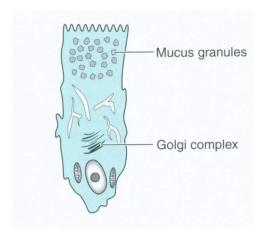

- •Production of Mucus:Forms protective layer over gastric mucosa.
- •Prevents self-digestion by gastric acid and pepsin.
- •Facilitates smooth passage of food through stomach.

# Other cell types

### Enterochromaffin-like (ECL) Cells:

- Secretion of Histamine:
  - Acts as a paracrine signaling molecule to stimulate parietal cells.
  - Potentiates secretion of HCl in response to gastrin and acetylcholine.

### G Cells (Gastric Cells):

- Secretion of Gastrin:
  - Stimulates acid secretion by parietal cells.
  - Promotes gastric motility and emptying.
  - Regulated by luminal pH and presence of food in stomach.

#### D Cells:

- Secretion of Somatostatin:
  - Inhibits acid secretion by parietal cells.
  - Acts as a negative feedback regulator of gastric acid secretion.



# Hydrochloric acid secretion in parietal cells

- •Stimulation: Triggered by various stimuli including histamine, gastrin, and acetylcholine.
- •Activation of H+/K+ ATPase Pump:
  - Proton pump located on the apical membrane of parietal cells.
  - Exchanges cytoplasmic K+ for luminal H+ ions, generating an electrochemical gradient.
- •Secretion of HCI:
  - H+ ions are actively pumped into the stomach lumen.
  - CI- ions follow passively via anion channels, forming HCI.
- Acidification of Gastric Contents:
  - Lowers pH to around 1-2, creating an acidic environment optimal for digestion and microbial defense.

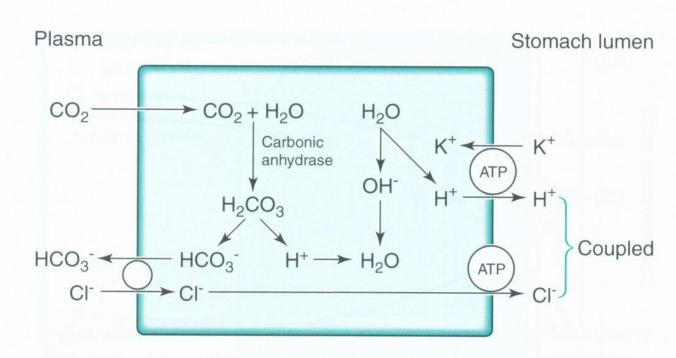

Fig. 3.7
Hydrochloric acid secretion by the oxyntic cell.



# Regulation of HCI secretion

 Histamine: (ECL) in response to gastrin or acetylcholine stimulation.

• Gastrin: (G cells) in the antrum of the stomach in response to stomach distention, amino acids, and gastrin-releasing peptide (GRP).

 Acetylcholine: Released by vagal nerve fibers and stimulates parietal cells directly or via ECL cells.

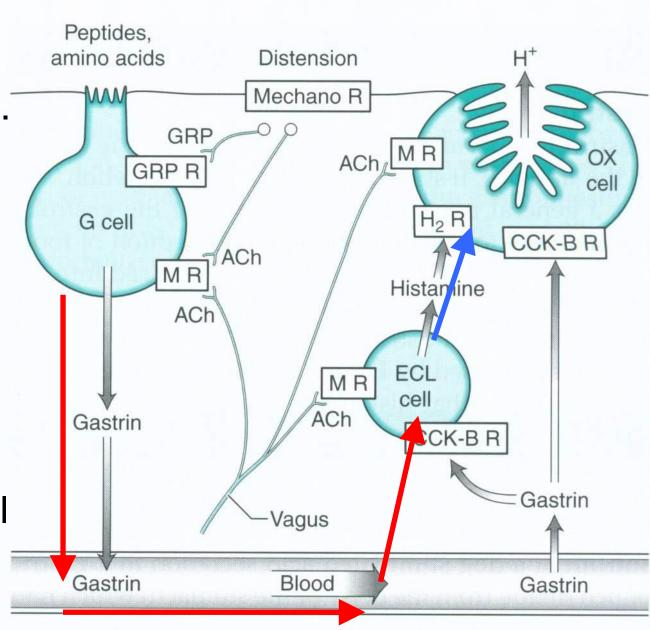

**Negative Regulation of HCI secretion** 

- Somatostatin: Released by D cells in response to low luminal pH and inhibits acid secretion by parietal cells.
- Feedback loop helps maintain gastric pH balance and prevent excessive acid production.

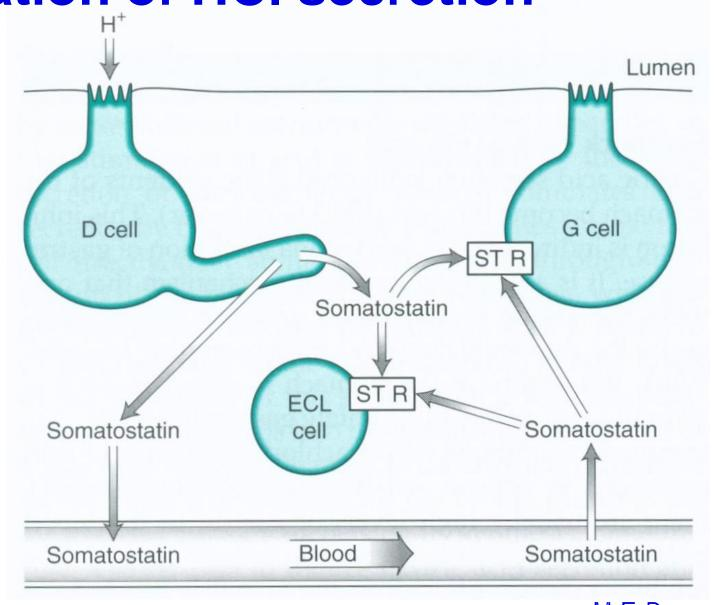

# **Pathology**

### Pathophysiology:

- **Peptic Ulcer Disease** (PUD): Erosion of gastric or duodenal mucosa due to imbalance between protective factors (mucus, bicarbonate) and damaging factors (acid, pepsin).
- Gastritis: Inflammation of gastric mucosa, often due to infection (Helicobacter pylori), NSAID use, or alcohol abuse.
- Gastric Cancer: Malignant tumor arising from gastric epithelium, often associated with chronic gastritis, H. pylori infection, or genetic predisposition.

### Common Symptoms:

- Dyspepsia: Epigastric discomfort, bloating, early satiety.
- Hematemesis: Vomiting of blood, indicative of gastrointestinal bleeding.
- Melena: Dark, tarry stools due to digested blood.
- Nausea, vomiting, weight loss.



### **Gastritis**

Inflammation of the gastric mucosa, characterized by mucosal injury and infiltration of inflammatory cells.

- Acute Gastritis: Sudden onset, often due to irritants such as NSAIDs, alcohol, or infectious agents (e.g., H. pylori).
- Chronic Gastritis: Persistent inflammation, typically associated with H. pylori infection, autoimmune conditions (e.g., autoimmune gastritis), or long-term use of NSAIDs.
- Etiology:
  - Helicobacter pylori (H. pylori) infection: Most common cause of chronic gastritis, implicated in peptic ulcer disease and gastric cancer.
  - NSAID Use: Direct mucosal injury leading to erosions and inflammation.
  - Alcohol: Disruption of mucosal barrier and stimulation of acid secretion.
  - Autoimmune Disorders: Antibodies target gastric mucosal cells, leading to chronic inflammation (e.g., autoimmune gastritis).



### **Gastritis mechnaism**

#### •Activation:

- H. pylori: Release of virulence factors (e.g., cytotoxin-associated gene A, CagA) causing mucosal damage.
- NSAIDs/Alcohol: Direct injury to gastric mucosa, disrupting barrier function.

#### •Inflammatory Response:

- Recruitment of immune cells (neutrophils, lymphocytes) to the gastric mucosa.
- Release of pro-inflammatory cytokines (e.g., interleukin-1β, tumor necrosis factor-α).

#### •Mucosal Damage:

- Disruption of epithelial integrity, erosion of gastric mucosa.
- Activation of inflammatory pathways, amplifying tissue injury.

#### •Consequences:

- Chronic Inflammation: Persistence of inflammatory
- Ulcer Formation
- Carcinogenesis: Chronic inflammation-associated

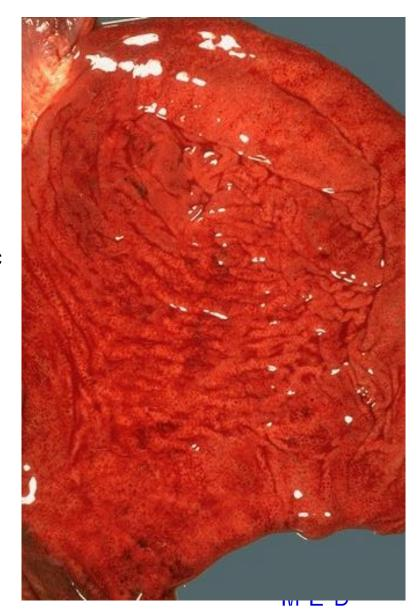

# **H** Pylori

estimated that over half of the world's population is infected with H. pylori.

- •Adherence: H. pylori adheres to gastric epithelial cells via adhesins (e.g., BabA, SabA).
- •Colonization: Bacterium penetrates the gastric mucous layer and adheres to epithelial cells.
- •Inflammatory Response: Activation of host immune response leads to chronic gastritis and tissue damage.

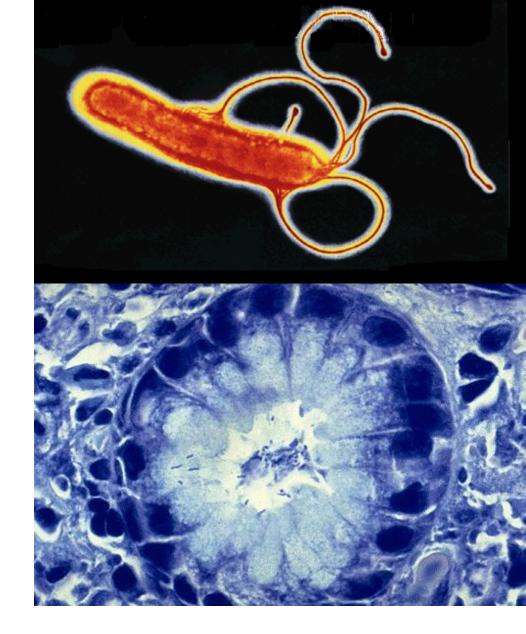



# Helicobacter pylori

#### •NH4 Production:

H. pylori converts urea to NH4, buffering gastric acid.

#### •Movement:

Flagella enable motility, facilitating penetration of mucus layer.

#### •Adhesins:

- BabA, SabA, AlpA/B: Bind to gastric epithelial cells, facilitating colonization.
- Cytotoxin-Associated Gene A (CagA):
  - Injected via Type IV Secretion System (T4SS).
  - Phosphorylated CagA alters host cell signaling, contributing to gastric carcinogenesis.
- Vacuolating Cytotoxin A (VacA):
  - Forms pores, causing vacuolation and cellular damage.
  - Induces apoptosis and modulates immune response.
- •Gamma-Glutamyl Transpeptidase (GGT):
  - · Generates reactive oxygen species, promoting oxidative stress.
  - Impairs host immune response and mucosal integrity.
- •Outer Inflammatory Protein A (OipA):
  - Induces inflammation and enhances adherence.

#### major virulence and colonization lactors

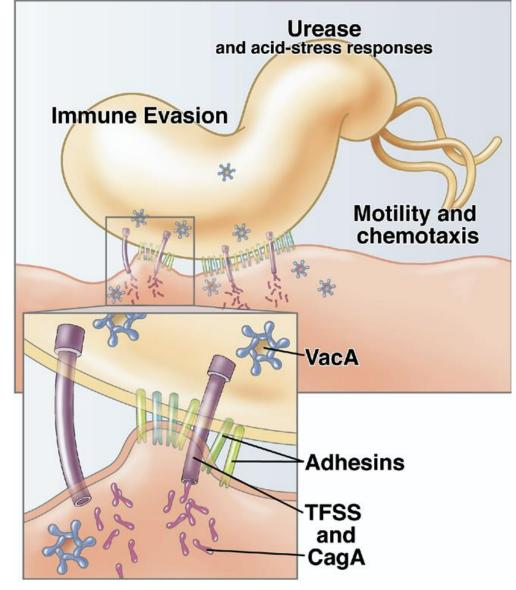

Figure 1 Halicohactor pulori major virulance and colonization factors

# **Peptic ulcer**

 Mucosal defect reaching deeper than muscularis mucosae layer, localized in areas exposed to acidpepsin secretions.

#### Causes:

- Helicobacter pylori (H. pylori) infection
- NSAIDs Disrupt mucosal integrity, inhibit prostaglandin synthesis, increasing susceptibility to injury.
- Excessive alcohol consumption, smoking, stress, and genetic predisposition.

#### Common ulcer sites

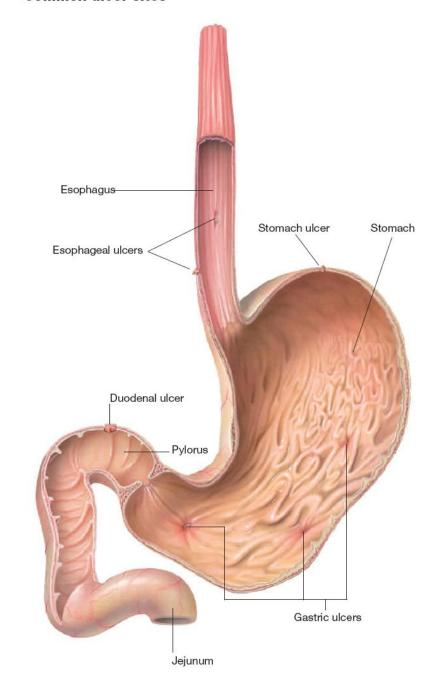

# Pathological anatomy

### Diagnosis:

- •Upper Endoscopy: Direct visualization of ulcers, biopsy for H. pylori testing and histological examination.
- •H. pylori Testing: Serology, urea breath test, stool antigen test.
- •Imaging Studies: Upper GI series, CT scan, MRI, to assess ulcer size and complications.

### **Erosion**Penetration of only the superficial layer

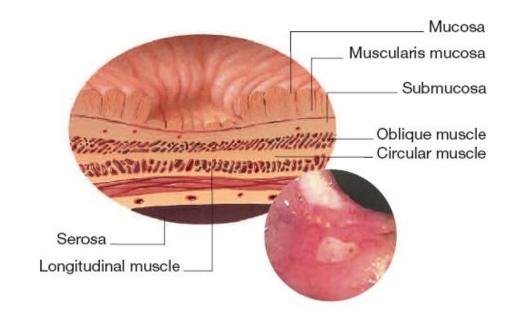

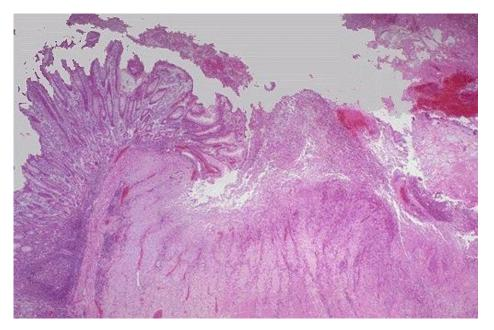

# Complications of peptic ulcer

### Complications:

- Bleeding: Major complication, requires urgent medical attention and may necessitate endoscopic hemostasis or surgery.
- Perforation: Ulcer penetration through the gastric wall, leading to peritonitis and requiring emergency surgery.
- Gastric Outlet Obstruction: Scar tissue formation or edema may obstruct gastric emptying, requiring endoscopic dilation or surgical intervention.



**Erosion**Penetration of only the superficial layer

Acute ulcer
Penetration into muscle layer

Perforating ulcer
Penetration of wall

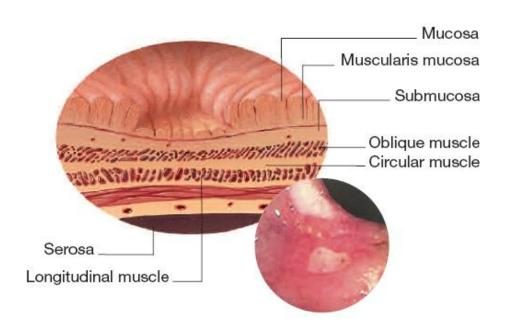

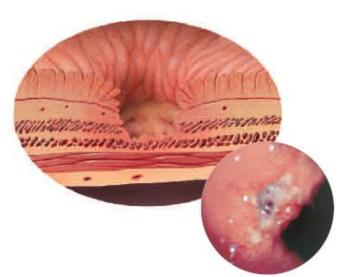

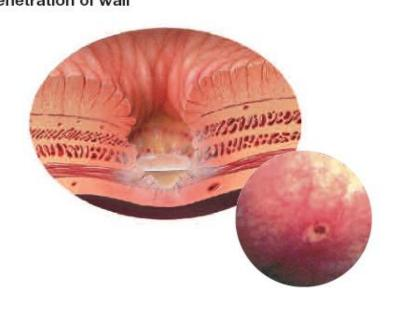

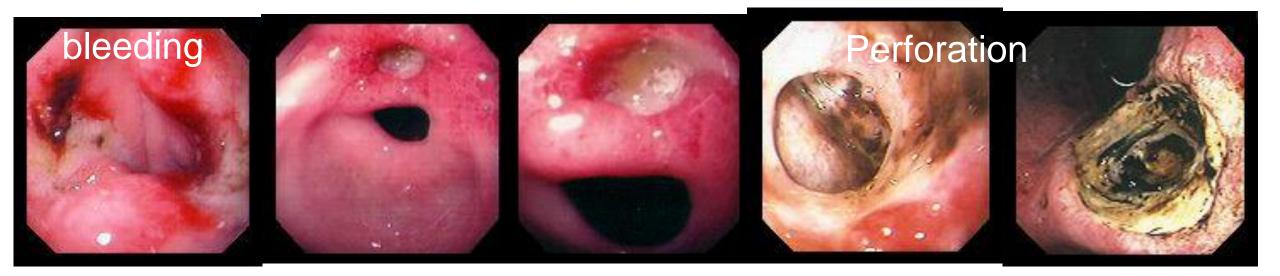

### **Treatment**

- Eradication of H. pylori: Antibiotics (e.g., clarithromycin, amoxicillin) with proton pump inhibitors (PPIs).
- Acid Suppression: PPIs or H2-receptor antagonists to reduce acid secretion and promote ulcer healing.
- NSAID Use: Discontinue or reduce dosage, consider alternative medications or gastroprotective agents.
- Lifestyle Modifications: Smoking cessation, moderation of alcohol intake, stress management.



### **Treatment**

- Histamine Receptor Antagonists (H2 Blockers):
  - Examples: Ranitidine, Cimetidine, Famotidine.
  - Mechanism: Block histamine receptors (H2 receptors) on parietal cells, reducing gastric acid secretion.
- Proton Pump Inhibitors (PPIs):
  - Examples: Omeprazole, Esomeprazole, Lansoprazole.
  - Mechanism: Irreversibly inhibit the H+/K+ ATPase pump on parietal cells, preventing acid secretion.

#### Antacids:

- Examples: Aluminum hydroxide, Magnesium hydroxide, Calciu carbonate.
- Mechanism: Neutralize gastric acid, providing rapid but shortterm relief from ulcer symptoms.
- Result: Temporary reduction in acidity and symptomatic relief, but not effective for long-term ulcer management.

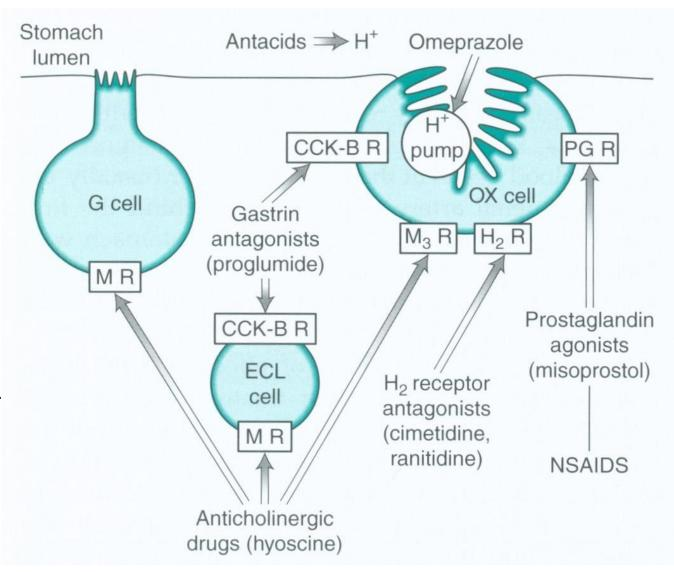



### Stomach vs duodenal ulcers

	Gastric	Duodenum
Causes	H. pylori infection. NSAID use. Excessive alcohol consumption. Smoking.	H. pylori infection NSAID use. Hypersecretory states (e.g., Zollinger-Ellison syndrome).
Clinical presentation	Epigastric pain worsened by meals. Nausea and vomiting. Hematemesis or melena.	Epigastric pain <b>relieved by meals</b> (hunger pain). Nighttime awakening due to pain. Hematemesis or melena

