Development and teratology of digestive system.

Anna Mac Gillavry 04.03.2024

- Primitive gut formation results from the lateral folding of the embryo
- Foregut, midgut and hindgut
- (Yolk sac, allantois)

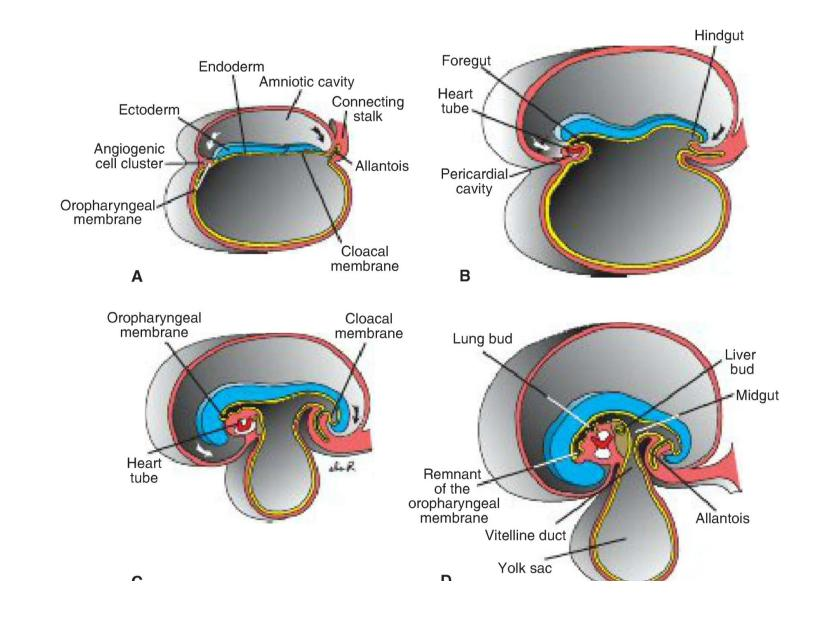

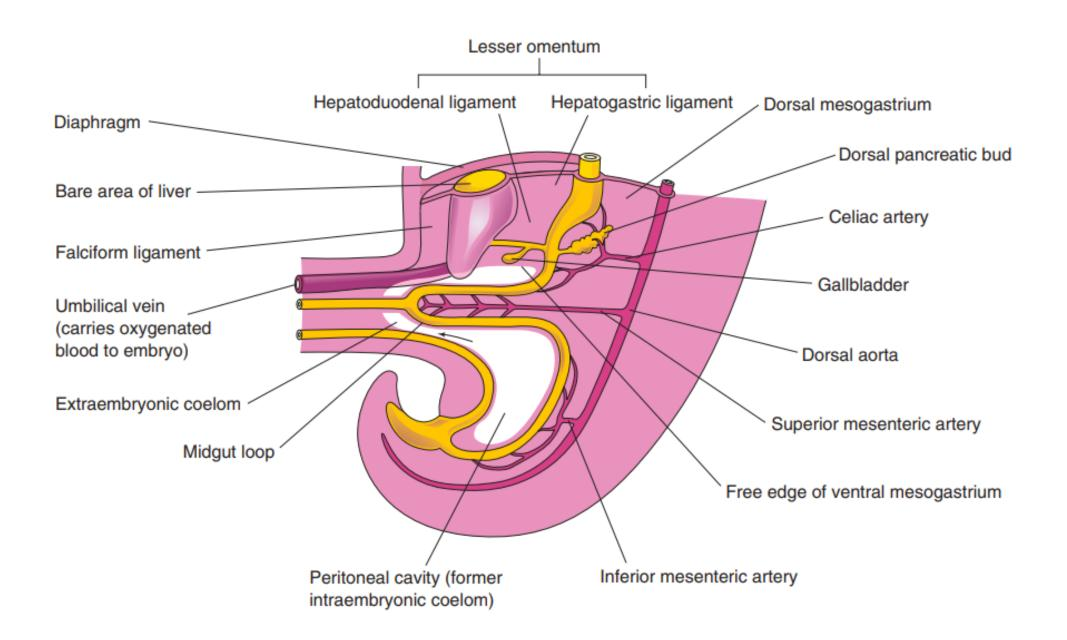

Esophagus

4th week

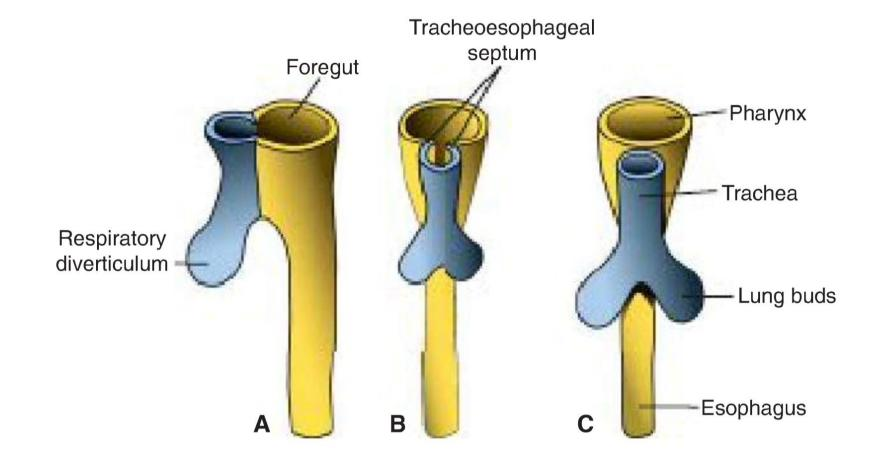

Stomach

Two rounds of rotation:

1. 90° clockwise along the longitudinal axis

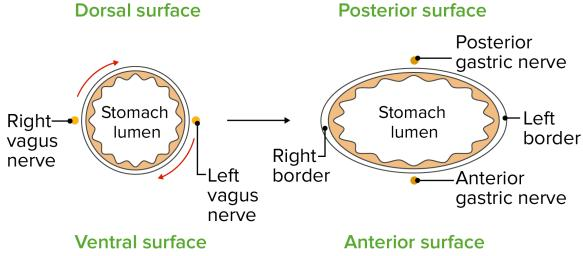

Desarrollo de los Órganos Abdominales | Concise Medical Knowledge (lecturio.com)

2. anteroposterior axis

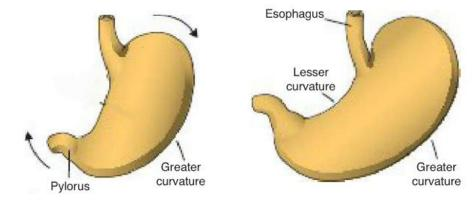

T.W. Sadler, Langman's medical embryology, 14th edition

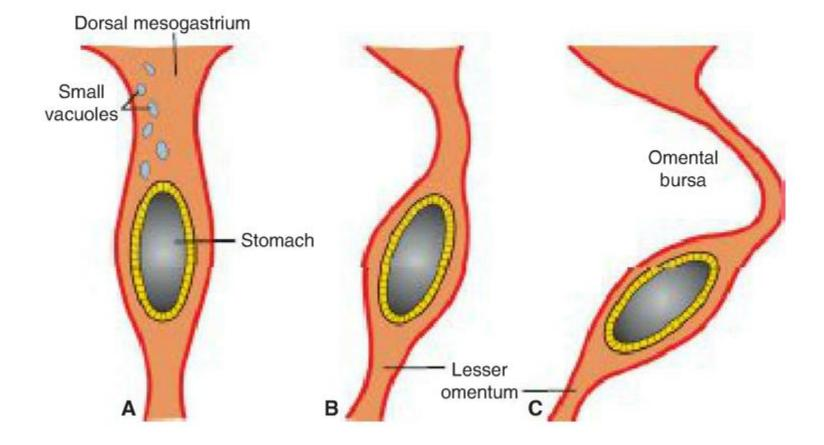

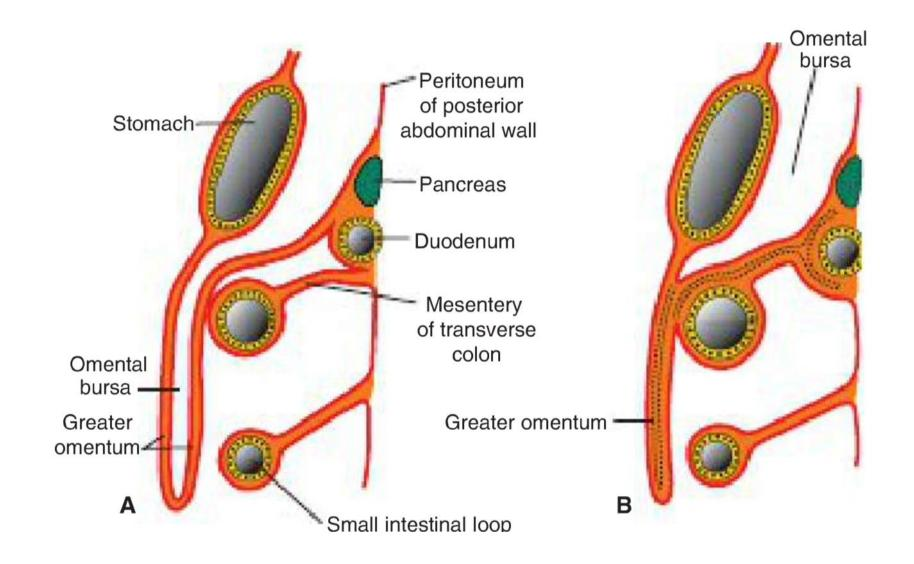

Esophagus:

- esophageal atresia and/or tracheoesophageal fistula polyhydramnios
- esophageal stenosis
- congenital hiatal hernia

Stomach:

- pyloric stenosis (1 in 150 males, 1 in 750 females) – develops during fetal life, however, can develop as a result of postnatal exposure (e.g. erythromycin)

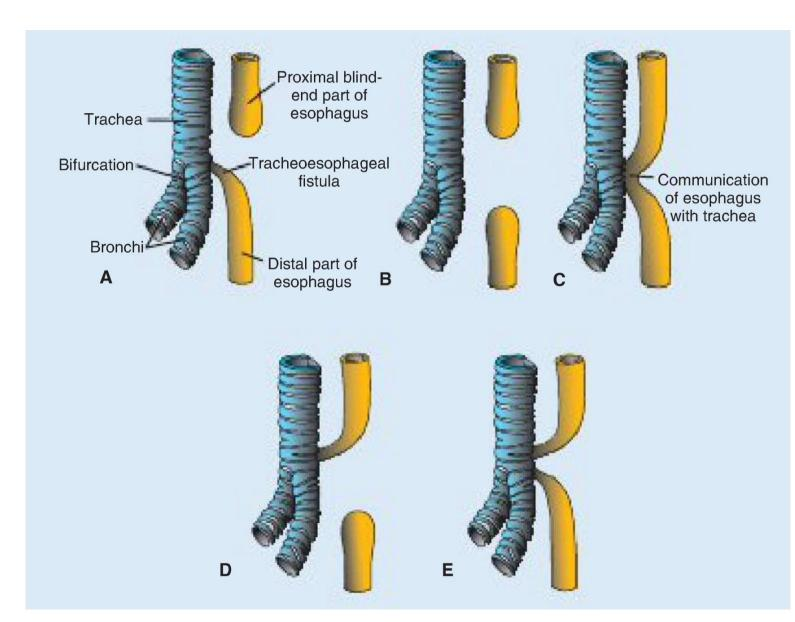

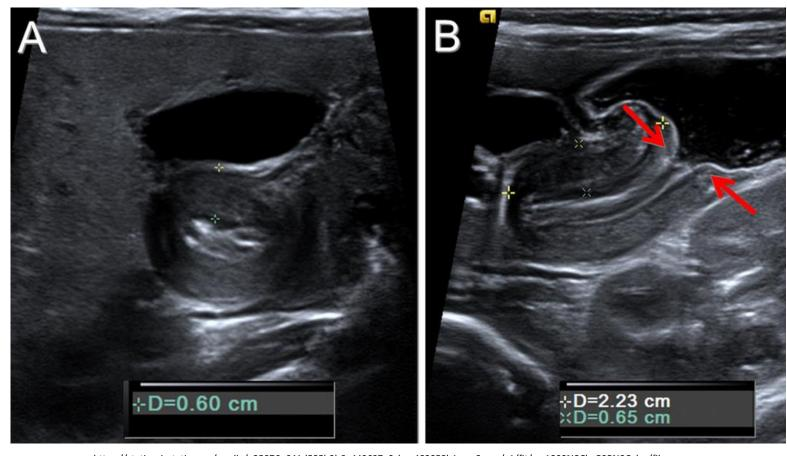

https://static.wixstatic.com/media/e35976_641d585b9b6e449697a0cbae483058b1~mv2.png/v1/fit/w_1000%2Ch_595%2Cal_c/file.png

Caterpillar sign

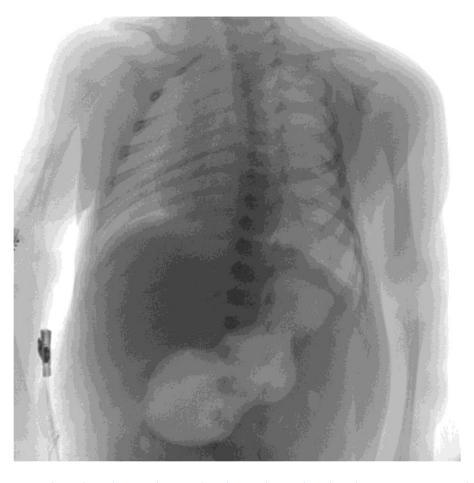

https://www.nejm.org/na101/home/literatum/publisher/mms/journals/content/nejm/2017/nejm_2017.377.issue-24/nejmicm1614216/20180122/images/img_xlarge/nejmicm1614216_f1.jpeg

Development of the liver and pancreas

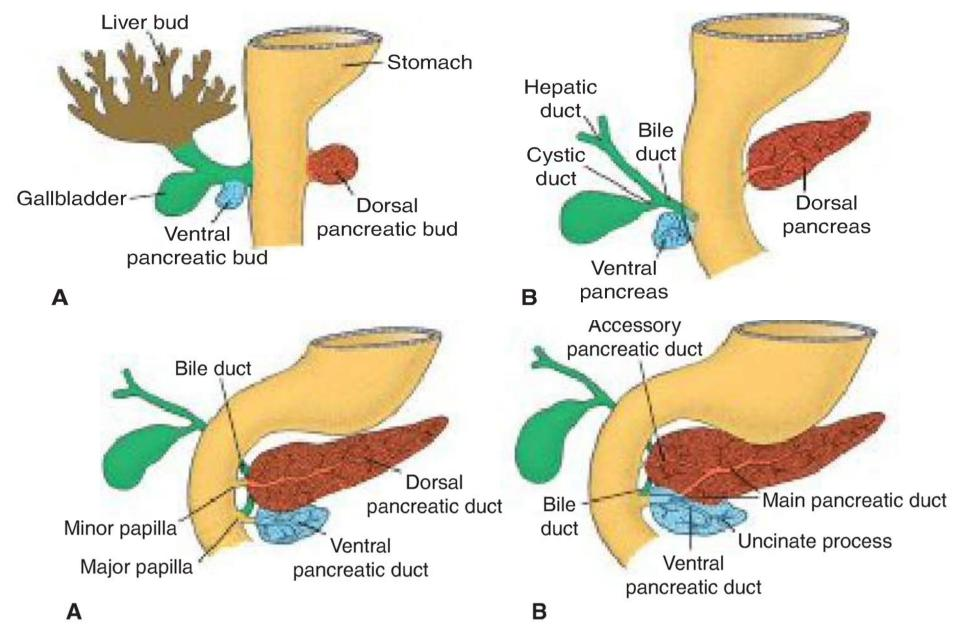

Development of the pancreas

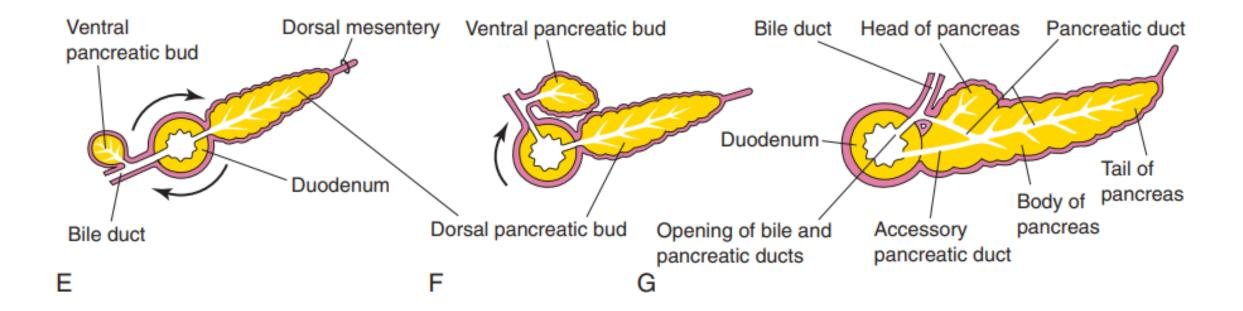

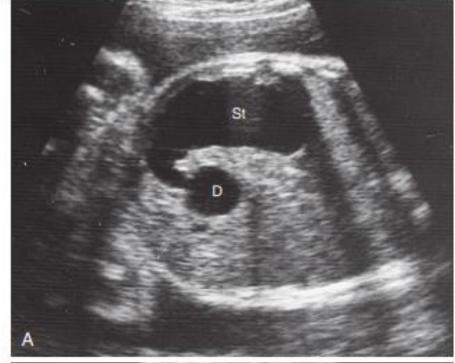

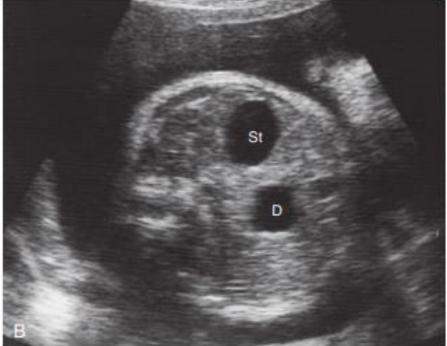

Duodenum:

- duodenal stenosis/atresia – results from incomplete recanalization; affects 20-30% of patients with Down syndrome, 20% of premature neonates

polyhydramnios
"Doble-Bubble" = stomach and proximal
duodenum

Liver - birth deffects are rare:

Accessory hepatic ducts – usually asymptomatic, in 5% of population

Gallbladder duplication - usually asymptomatic

Extrahepatic biliary atresia (1/15000 in US, however, higher rates in East Asia) –

15-20% has a potent proximal duct and fixable defect, the rest requires the liver transplant; *symptoms*: neonatal jaundice;

Kasai procedure (hepatoportoenterostomy) → liver transplant!!!

Intrahepatic biliary duct atresia/hypoplasia (1/100000)

Pancreas:

Annular pancreas

Accessory pancreatic tissue

Accessory spleens – in 10 % of population

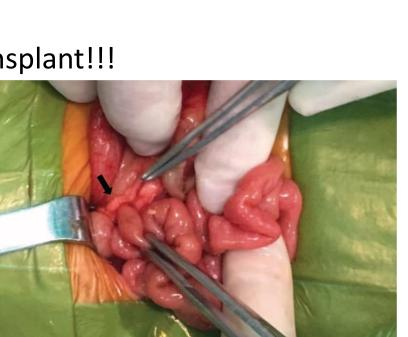

Development of the midgut

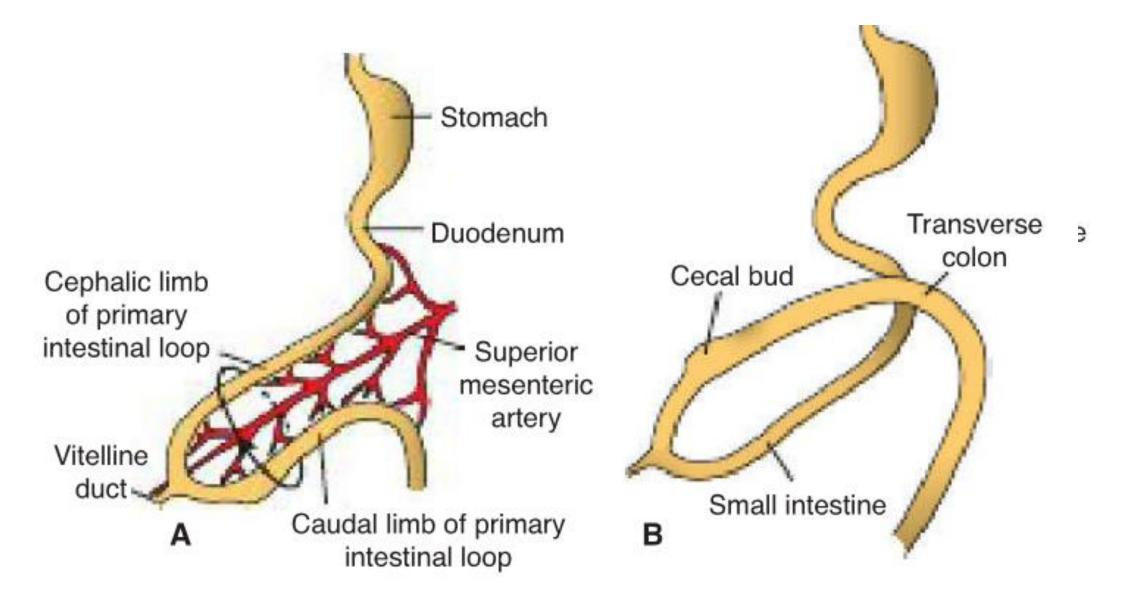

6th – 10th week



https://youtu.be/AscKR_cQExY

Body wall defects

Gastroschisis (3,5/10000) – most common in infants from thin women under 20; usually not associated with chromosomal abnormalities and other severe defects, thus the mortality rate is low (unless associated with volvulus)

Omphalocele (2,5/10000) – up to 25 % mortality rate

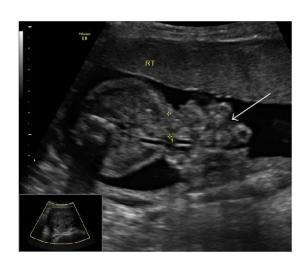

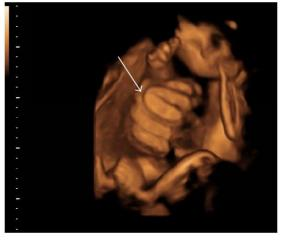

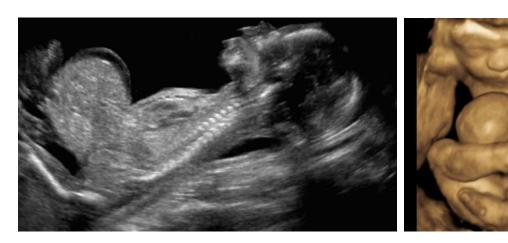

Omphalocele | Children's Hospital of Philadelphia (chop.edu)

 $https://www.researchgate.net/publication/270909178_Gastroschisis_Antenatal_Sonographic_Predictors_of_Adverse_Neonatal_Outcome$

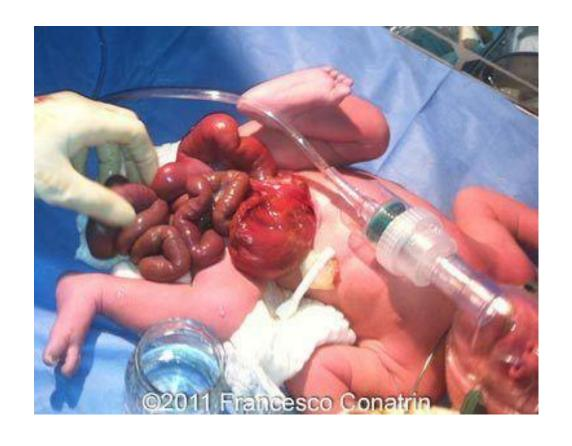

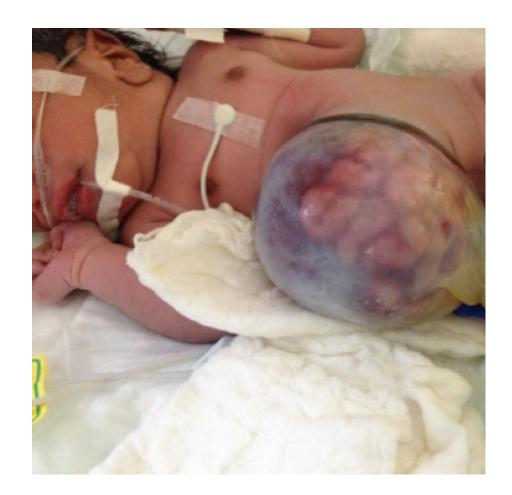

Vitelline duct abnormalities

Meckel or ileal diverticulum – in 2 to 4 % of people, 3-5 times more prevalent in males (inflammation symptoms mimic those of appendicitis)

Enterocystoma or vitelline cyst

Umbilical or vitelline fistula

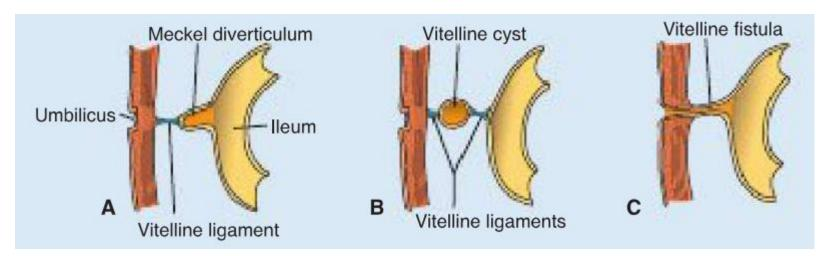

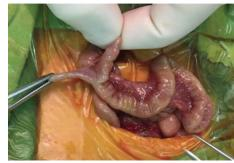

A newborn patient with both annular pancreas and Meckel's di...: Medicine (lww.com)

Gut rotation defects

Left-sided colon – colon and cecum are the first to return from the umbilical cord cavity as the result of only 90° rotation

Reversed rotation of the intestinal loop

Duplications of intestinal loops and cysts

Gut atresias and stenoses

 Most occur in duodenum, fewest in the colon, equal number in jejunum and ileum; in 50 % of cases a region of bowel is missing completely, in 20 % cases the fibrous cord is present; stenoses represent only 5 % of cases

Apple peel atresia - 10 % of atresias: in the proximal jejunum, intestine is short, portion distal to the lesion coiled around remanent of mesenteries

Hindgut

Hindgut derivatives:

- Left third of the transverse colon, descending colon, sigmoid colon, rectum, superior part of the anal canal
- The epithelium of the urinary bladder and most of the urethra!!!

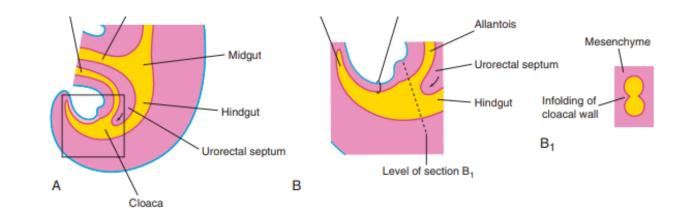

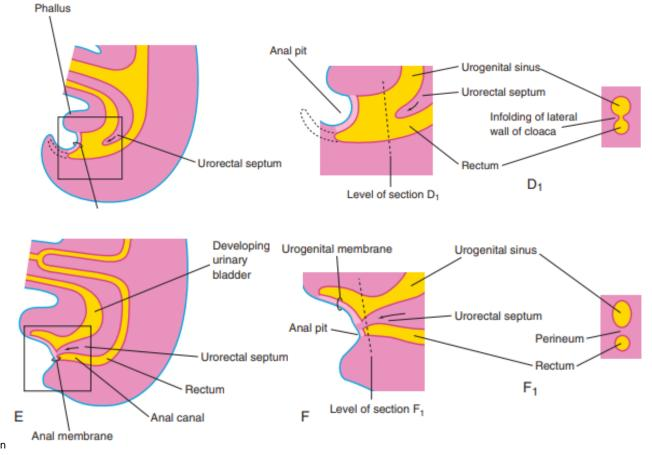

Congenital megacolon

(Hirschsprung disease) – 1/5000, males are affected 4 times more often than females

Imperforate anus - 1/5000 more common in males than females

Anorectal birth defects

- High vs. Low (rectum ends superior or inferior to the *puborectalis* muscle respectively)

Low: anal agenesis, with or without fistula anal stenosis membranous atresia of anus

High: anorectal agenesis, with or without fistula (2/3 of anorectal defects) rectal atresia

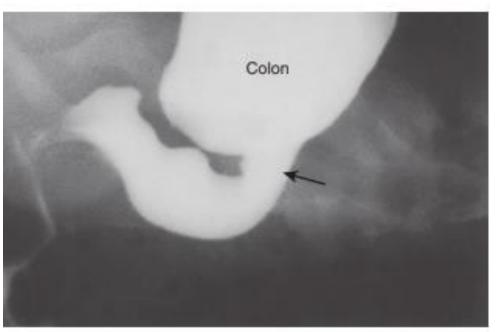

K. Moor, Before we are born, 10th edition

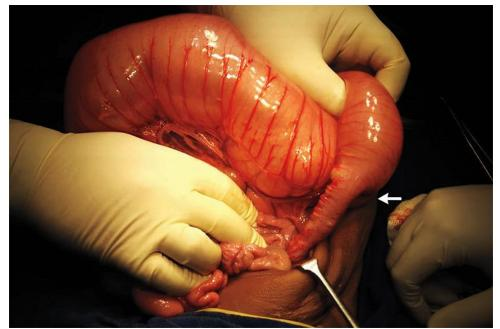

Transition Zone in Hirschsprung's Disease | NEJM