Development and teratology of the nervous system

Anna Mac Gillavry Danylevska 15.4.2024

Neural tube development

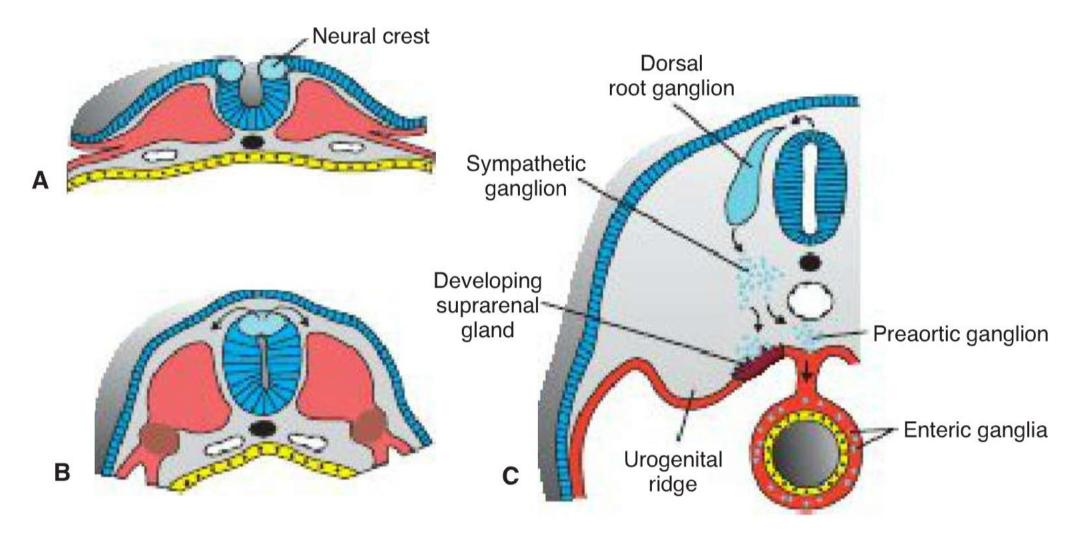

Neural crest

Neural tube development

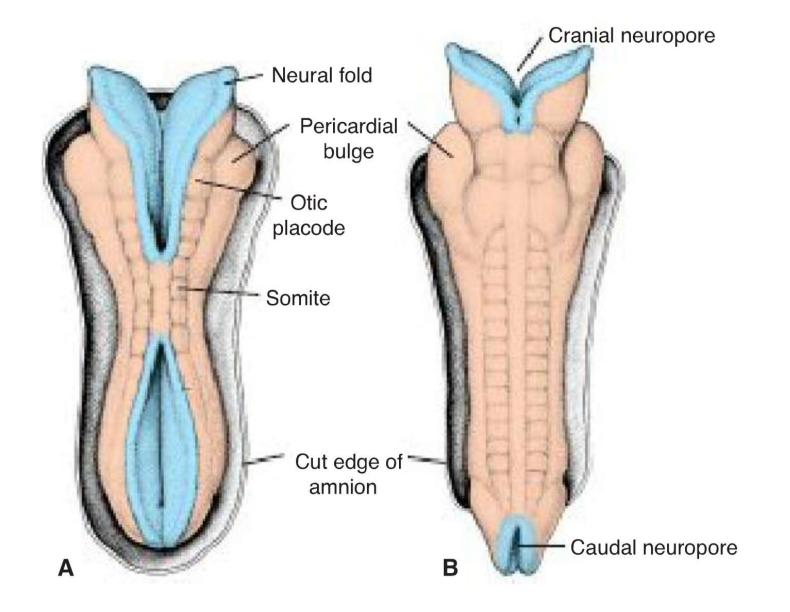

Histogenesis of the neural tube

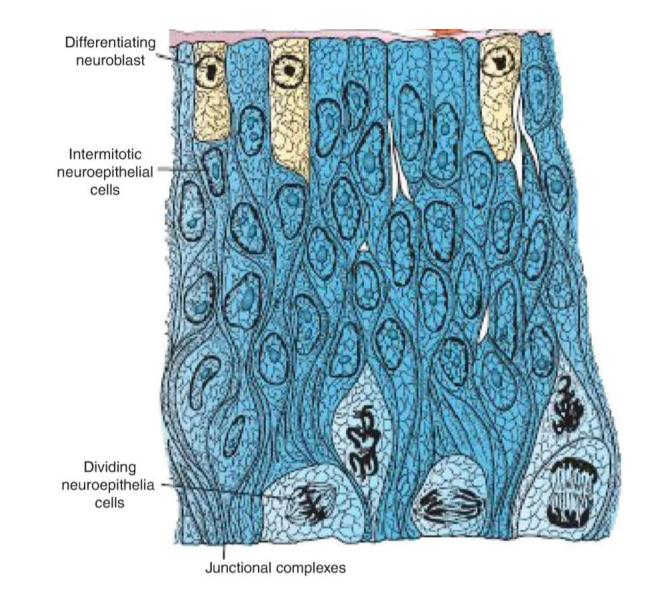

Histogenesis of the neural tube

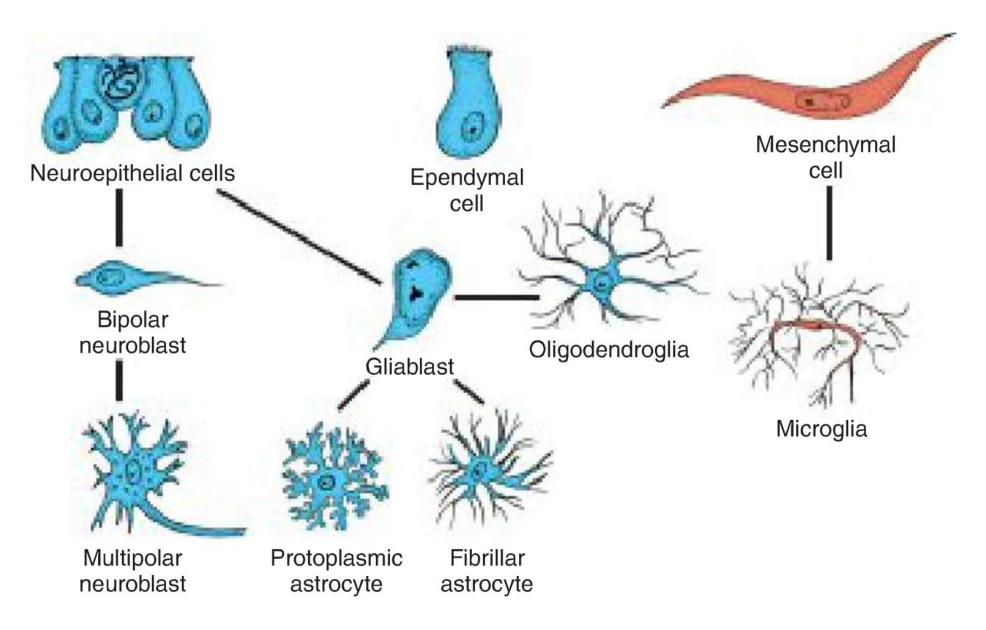

Development of the brain

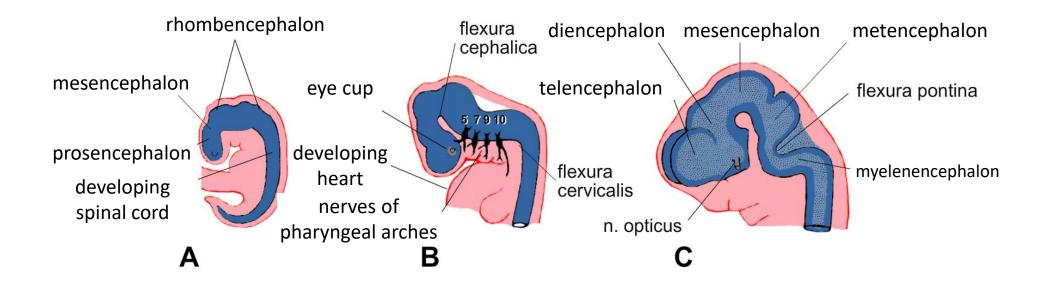

Development of the brain

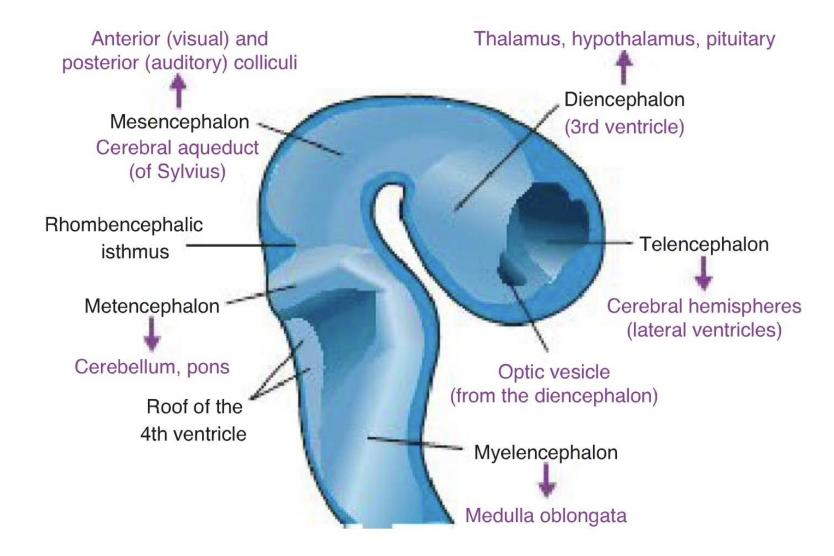

Development of the spinal cord

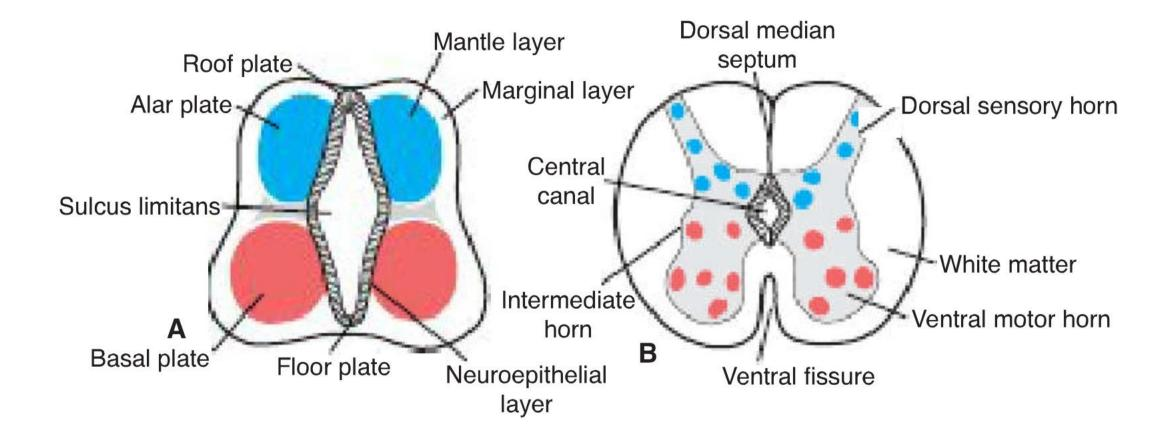

Neural tube defects (NTDs)

 Spina bifida: spina bifida occulta – defect of vertebral arches covered with skin and usually does not affect the neural tissue – 10 % of population; meningocele; meningomyelocele

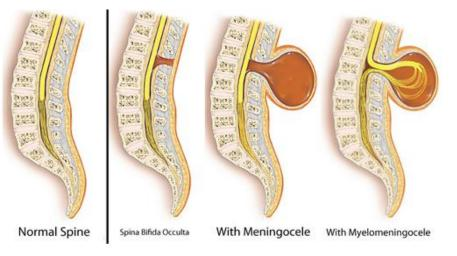

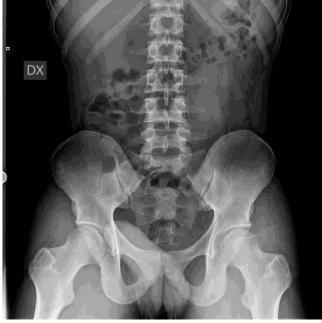

- Rachischisis
- Hydrocephaly due to Arnold-Chiari malformation

Neural tube defects (NTDs)

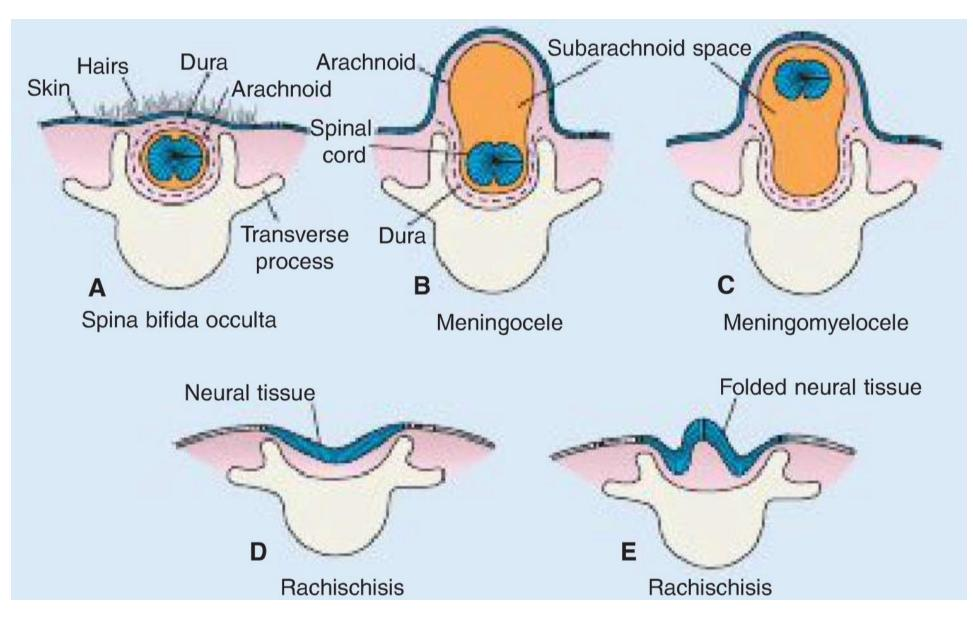

Cranial defects

- Schisencephaly

- Holoprosencephaly (HPE) – 1 in 15000 (1 in 250 early miscarriage)

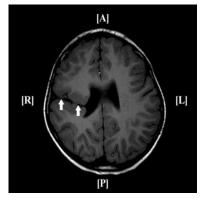

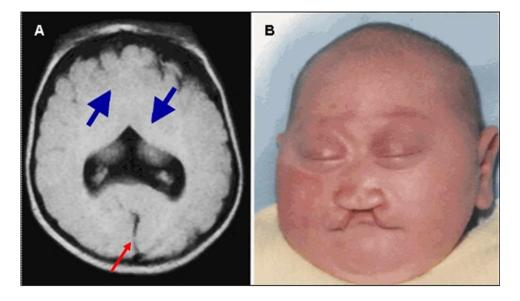

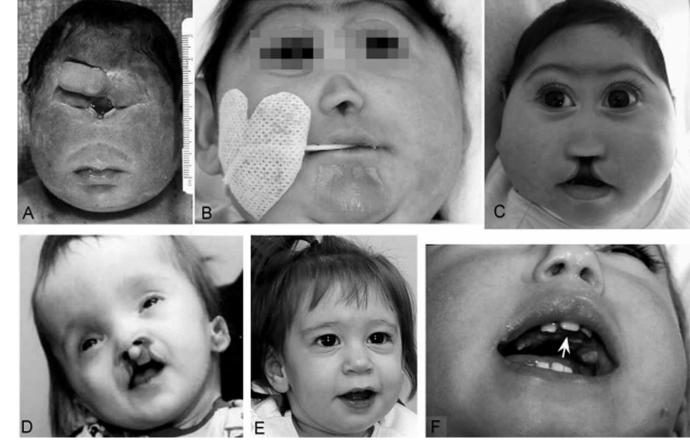

Cranial defects

- Meningocele, meningoencephalocele, meningohydroencepahlocele –
 1 in 12000
- Exencephaly: anencephaly (=meroencephaly 2-4 times more common in female foetuses), craniorachischisis – polyhydramnios
- Hydrocephaly in most cases due to obstruction of the aqeduct of Sylvius (aqueductal stenosis)
- Microcephaly (rubella, cytomegalovirus, toxoplasmosis)

The leading cause of intellectual disability is maternal alcohol abuse!