MUNI MED

Systolic time intervals Apex beat Heart sounds

Physiology – practice Spring, weeks 7th-9th

Apex beat, heart sounds

Examination of external manifestations of cardiac activity using the senses:

- Inspection
 - Configuration of the anterior chest chest shape, postoperative scars and visible pulsations in this area
- Palpation
 - Apex beat, heaves (systolic lifting of the sternum and left parasternal region), thrills (palpable vibration murmur)
- Percussion
 - Very approximate determination of heart size
- Auscultation

2 Department of Physiology, Faculty of Medicine, Masaryk University

Apex beat

- The area where the heart apex is in the contact with the chest wall (1-2 cm medially from the midclavicular line in the 4th or 5th intercostal space
- Localization of the maximal apex beat palpation, inspection
- Examined mostly in the supine or half-sitting position
- A change in position of the maximal apex beat to the left + visible apex beat – signs of hypertrophy and dilatation of the left ventricle

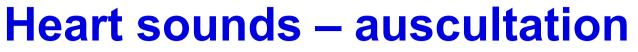

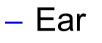

- Stethoscope
 - Bell
 - Diaphragm
- Microphone phonocardiography

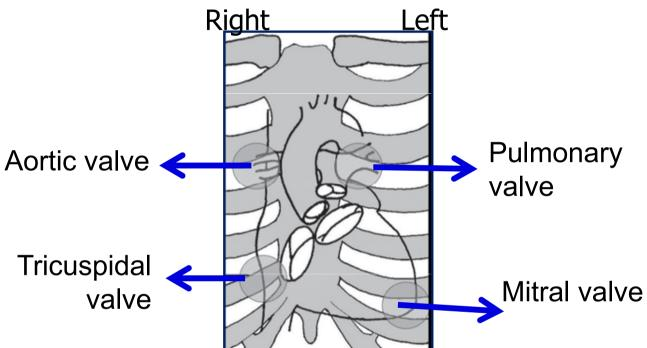

Heart valves auscultation points

4 Department of Physiology, Faculty of Medicine, Masaryk University

MUNI Med

Heart sounds – auscultation points

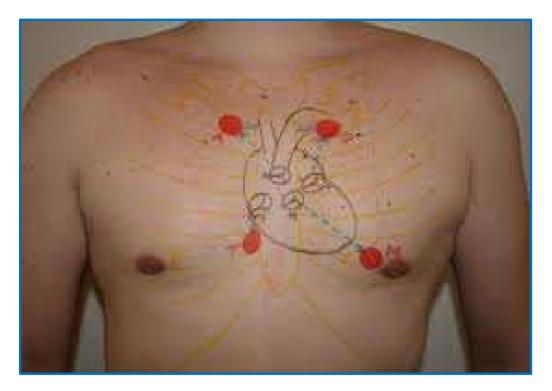

– Aortic valve:

- 2nd intercostal space at the right sternal edge
- Pulmonary valve:
 - 2nd intercostal space at the left sternal edge
- Mitral valve:
 - 5th intercostal space in the midclavicular line
 a site of apex beat
- Tricuspidal valve:
 - 5th intercostal space at the lower right sternal edge

MUNT

MED

Heart sounds – phonocardiogram

- 1st sound: mitral and tricuspis valve closure
- 2nd sound: aortic and pulmonary valve closure
 - Systolic pause: between 1st and 2nd heart sound
 - Diastolic pause: between 2nd and 1st heart sound
- 3rd sound: at the beginning of diastole, rarely heard mainly in young and athletes, in people older than 30 y. almost always a sign of pathology – dilated left ventricle
- 4th sound: atrial systole, very rarely in children, in adlts always pathological hypertrophic left ventricle

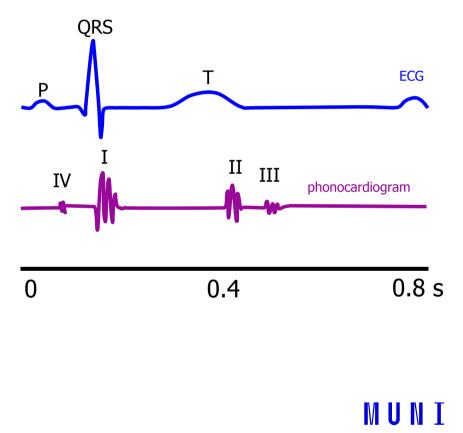

MFD

First heart sound (S₁)

- As a result of the filling of the ventricle with blood flowing from the atrium, the pressure in the ventricle increases to above the pressure in the atrium, which leads to the closure of the cusp valves (mitral and tricuspid) and simultaneous oscillation of the valvular apparatus
- Low-frequency sound, almost only from the mitral valve
- Can be heard about 50 ms after the beginning of the QRS complex, duration of around 100 ms
- Is best heard above the apex in the left supine position
- CLINICALLY IMPORTANT: assessment of the loudness of the sound, in particular the finding of a clear increase or attenuation, or split of the first sound

MFD

Second heart sound (S₂)

- Rapid vibrations of the aortic and pulmonary valves, associated with their closure
- A high-frequency sound that has two components pulmonary and aortic, pulmonary one delays behind the aortic one, especially during deep inhalation
- Is best heard above the apex in the left supine position
- CLINICALLY IMPORTANT: assessment of the loudness of the sound, in particular the finding of a clear increase or attenuation, or fixed split of the second sound

Murmurs

Heart murmurs are produced as a result of turbulent flow of blood strong enough to produce audible noise. They arise mainly in places where the heart cavity or vessels are either narrowed or have an uneven surface.

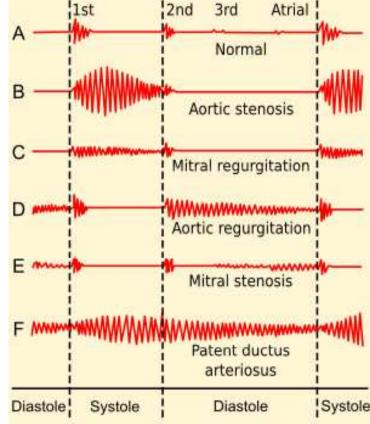

Cardiac cycle

- Isovolumic contraction (IVC):

 Contraction of ventricular myocardium leads to an increase in intraventricular pressure, AV valves close around 50 ms after the beginning of QRS, it produces 1st sound

- Ejection (E):

 Intraventricular pressure overcomes diastolic pressure in big arteries, semilunar valves open, and blood flows to the arteries

- Isovolumic relaxation (IVR):

 Semilunar valves close, rapid decrease in intraventricular pressure even below pressure values in atria, AV valves open

- Inflow (I):

Rapid inflow phase, slow inflow phase (ventricular diastole), atrial systole

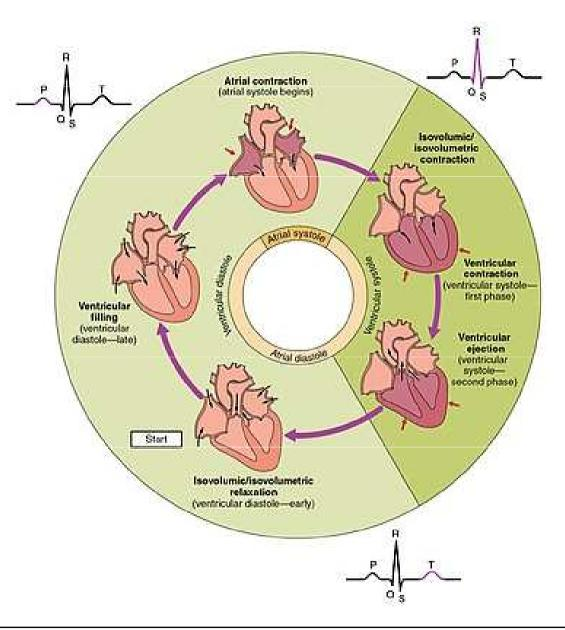

Cardiac cycle phases: PV (Wiggers) diagram

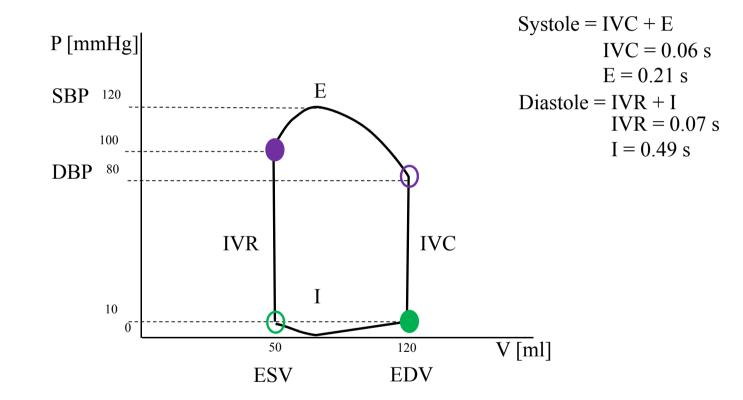

11 Department of Physiology, Faculty of Medicine, Masaryk University

Polygraphy

- Simultaneous recording of several physiological parameters using various non-invasive or invasive methods
- Phonocardiography a graphical recording of heart sounds
- Electrocardiography recording of cardiac electrical activity
- Sphygmography a graphical record of the arterial pulse
- Inotice: Pulse recorded on *a. carotis* is shifted in time in relation to aortal pulse!

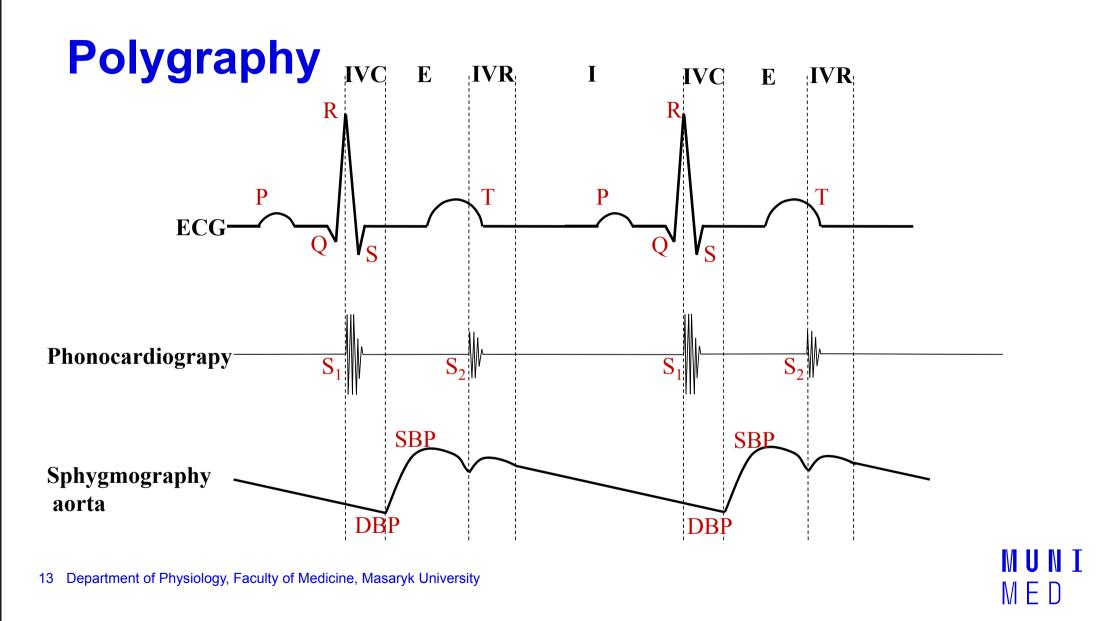

Polygraphy

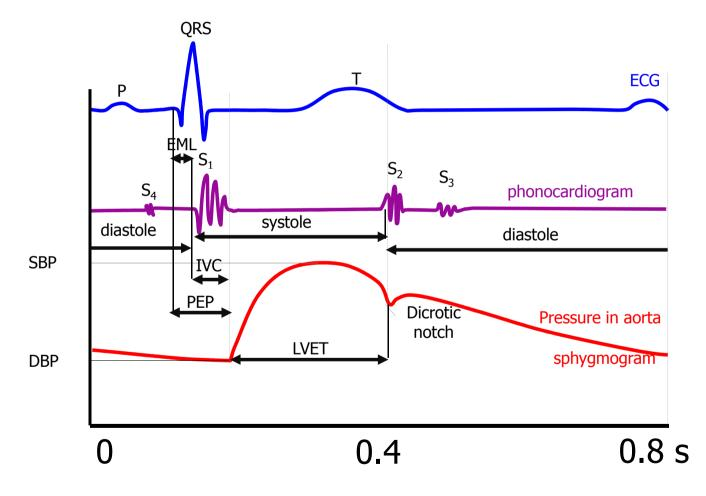

EML – electromechanical latency IVC – isovolumic contraction LVET – left ventricular ejection time PEP – pre-ejection period (EML+IVC)

The sphygmogram (SpG) corresponds to the shape of the blood pressure curve, but with sphygmography, it is not possible to measure blood pressure values.

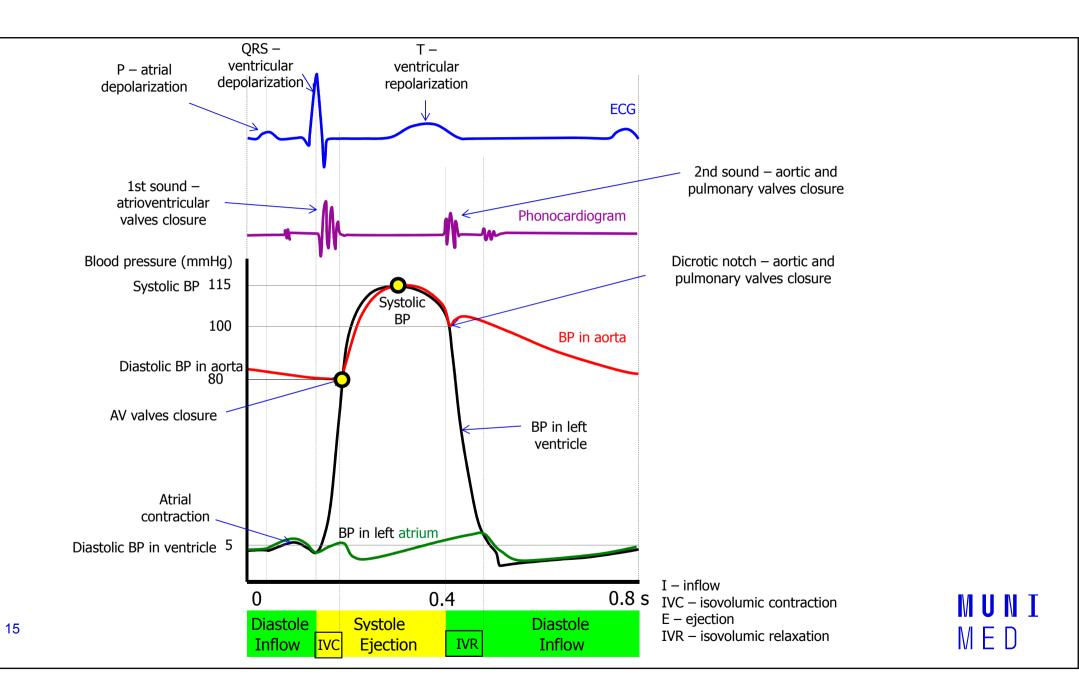

Polygraphy – in practicals

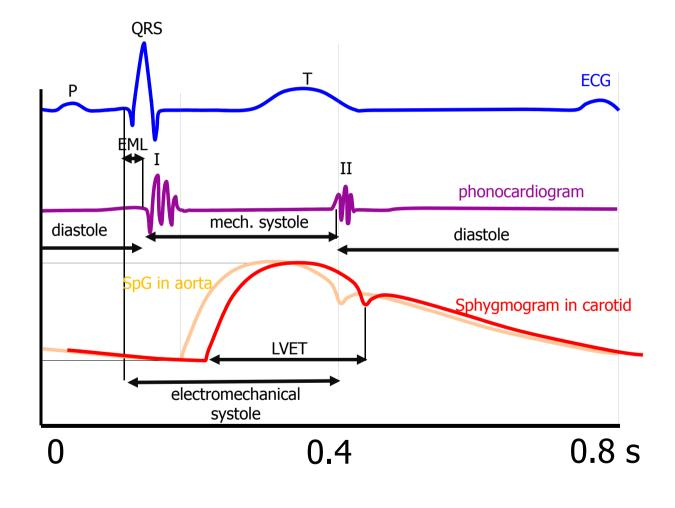

The pressure wave in the carotid artery is time-shifted compared to the wave in the aorta

Cardiac contractility indexes – ejection fraction (EF) $EF = \frac{\text{systolic volume}}{\text{end} - \text{diastolic volume}}$

– Normally, EF is around 60%. EF less than 40% is a sign of systolic dysfunction (contraction disorder). Such a low EF leads to a diagnosis of heart failure. But there are also heart failures with EF preserved.

https://www.kardio-

cz.cz/data/upload/doporucene postupy/2016/Doporucene postupy pro diagnostiku a lecbu akutniho a chron ickeho srdecniho selhani 2016.pdf

- EF is influenced not only by contractility but also by the filling of the heart (Frank-Starling)
- Most often measured by ultrasound

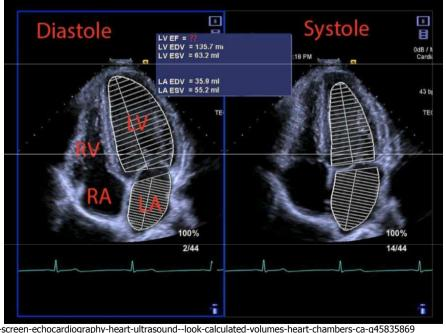

https://www.chegg.com/homework-help/guestions-and-answers/4-look-screen-echocardiography-heart-ultrasound-

Cardiac contractility indexes

- Relationship between end-diastolic BP (EDBP) and end-diastolic volume (EDV) at rest and during physical exercise
 - Systolic dysfunction increase in EDV and EDBP during exercise compared to at rest
 - Diastolic dysfunction (relaxation disorder) EDBP increases in exercise, EDV does not change

Contractility indexes derived from systolic ejection:

 $\mathbf{Emax} = \frac{\mathbf{dP}}{\mathbf{dV}}$

Sagawa-Suga index

A: normal P-V diagram
B: P-V diagram for artificially increased afterload
1: healthy heart
2: failing heart

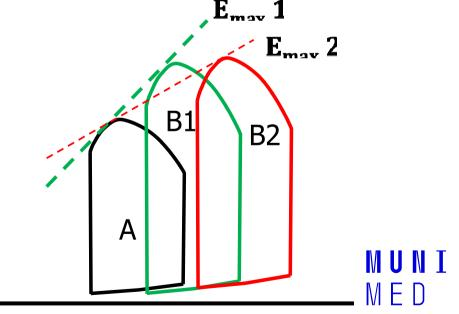

Cardiac contractility indexes – Δ P/ Δ t

- Contractility indexes derived from isovolumic systolic phase:

- In clinical practice, we determine the fastest velocity of increase in pressure during IVC (just before opening of semilunar valves – at the end of IVC)
- In practicals, we determine a mean velocity of increase in pressure during IVC:

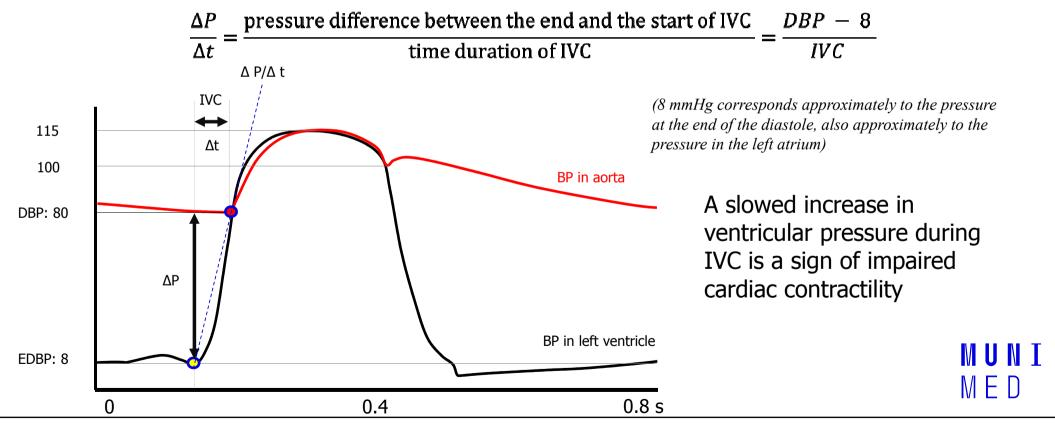

Cardiac contractility indexes – LVET and PEP

 The ratio of LVET to PEP – shortening of LVET and prolongation of PEP is a sign of decreased cardiac contractility.

20

 The heart spends most of its energy on reaching the opening pressure, and there is no energy left for blood ejection
 IVC
 LVET

