MUNI MED

Pathophysiology of Central Nervous System

Stroke

Brain injury

Spinal cord injury

Intracranial Compatments, Intracranial Pressure and Cerebral Perfusion Pressure

Brain is enclosed in the skull...

... an advantage before trouble occurs...... big problem after trouble occurs.

Intracranial compartments

- Brain
- Cerebrospinal fluid (CSF)
- Blood

Intracranial pressure (ICP)

• Pressure inside the skull

Cerebral perfusion pressure

Physiological values ICP: 7 - 15 mmHg ICP: 70 - 90 mmHg (swelling is reliable sign the illedema

http://ars.els-cdn.com

The pressure gradient through which blood flows to the brain
 CPP = MAP - ICP

Cerebral perfusion pressure

Intracranial pressure

Mean arterial pressure

Causes of Intracranial Hypertension

Brain compartment

- Edema
- Tumor
- Hemorrhage
- Infection

CSF compartment

• Hydrocephalus

Compartment of blood

- Venous sinus thrombosis
- Acidosis ischemia

Lumbar puncture should not be performed if there is intracranial hypertension. Cerebral herniation may occur in such a case.

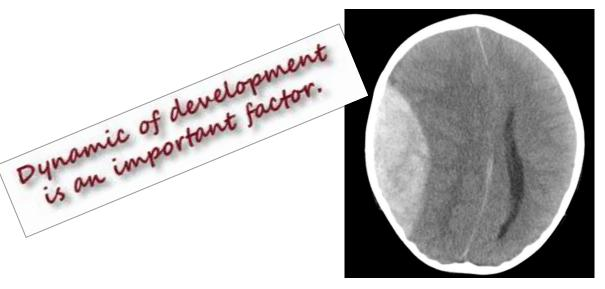

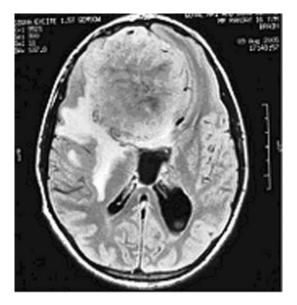

Causes of Intracranial Hypertension Brain Edema

Cytotoxic (intracellular)

- Na/K ATPase failure
- Na or Ca influx
- H₂O
- Mainly occurs in first 24 h. following insult

Vazogenic (extracellular)

- Damage of endothelial cells and Blood Brain barrier
- Extravasation of proteins and electrolytes into Interstitial space
- Mainly occurs at 24 h. after insult and later
- Neovascularization of tumor imperfect vessels

Interstitial

- Obstruction of CSF circulation
- Mechanical damage of CSF- brain barrier
- Infiltration of CSF into intersticial space

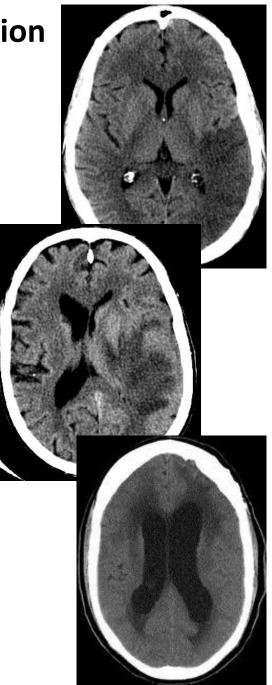

Causes of Intracranial Hypertension Hydrocephalus

Abnormal accumulation of CSF in liquor space

CSF production

- Choroid plexus (CP)
- 450-750 ml/day

CSF resorption

Archnoid granulations (AG)

Hydrocephalus

- Obstructive (Non- communicating)
 ✓ Impaired CSF circulation due to obstruction
 ✓ For example: ventricular obstruction
- Non obstructive (Communicating)
 - ✓ Impaired CSF resorption

Acute X Chronic

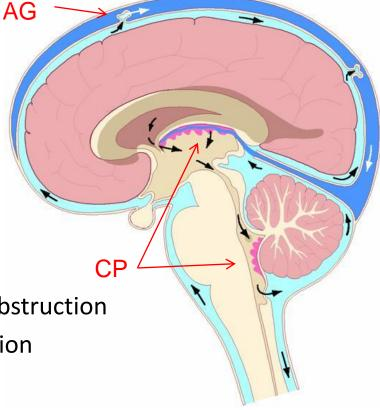

http://www.control.tfe.umu.se

Causes of Intracranial Hypertension Hydrocephalus

-

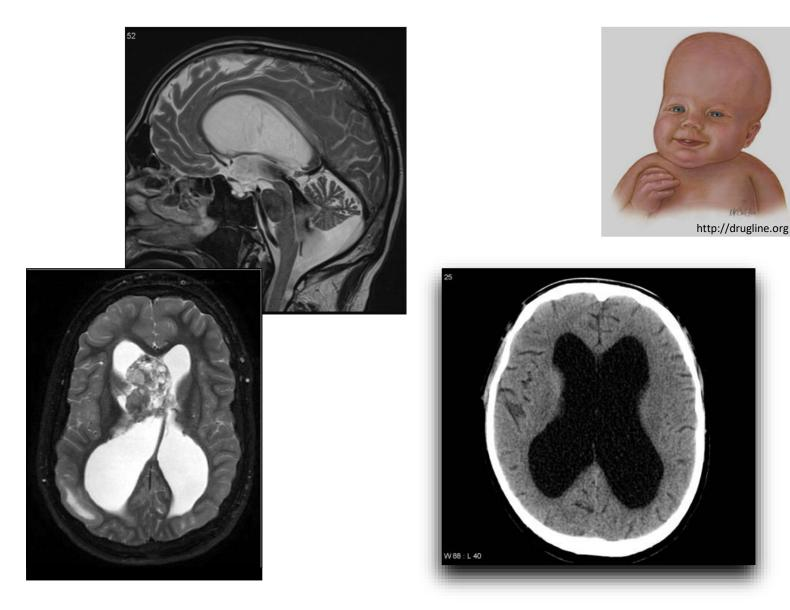

Consequences of Intracranial Hypertension

Tentorial notch

Falx cerebelli

Compression of adjacent tissue

Ischemization

Infratentorial lesions

- Allvays acute Tentorium cerebelli
- **Risk of brain** •
- stem compression

Cerebral herniation

- Subfalcine •
- Transtentorial
- Tonsillar
- Central •
- ✓ Permanent damage of brain
- ✓ Risk of brain stem compression

Lumbar puncture should not be performed if there is intracranial hypertension. Cerebral herniation may occur in such a case

Diaphragma sellae

Drake: Gray's Anatomy for Students, 2nd Edition.

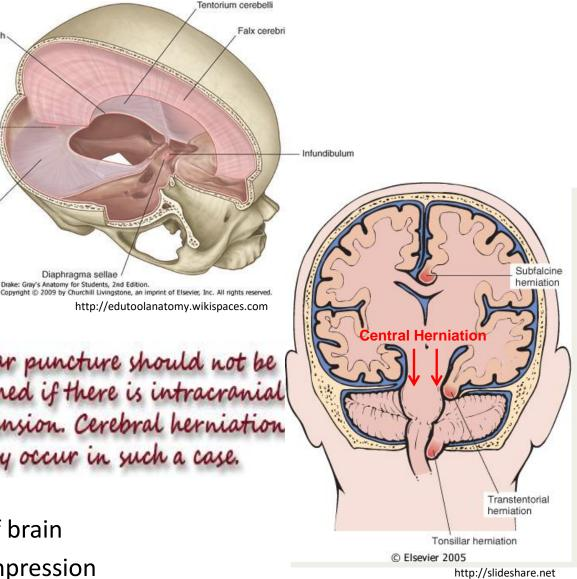

Stroke

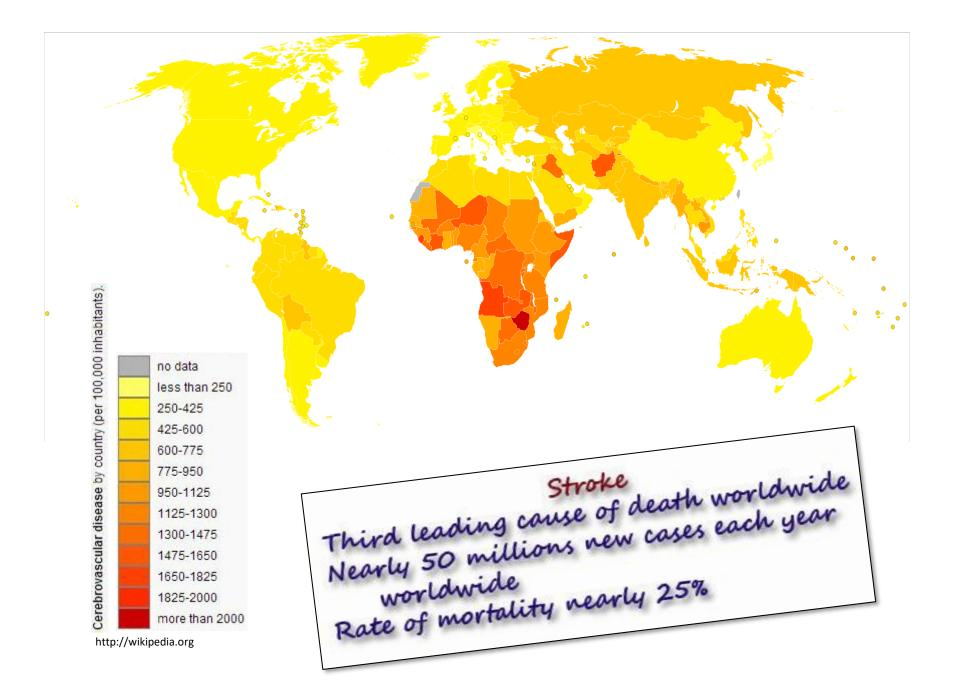

Stroke

Stroke is an acute neurological dysfunction due to vascular disturbance resulting in rapid loss of brain functions

Vascular pathologies

- Disturbance of vessel wall permeability
- Disturbance of vessel contractility
- Vessel occlusion
 ✓ Thrombosis
 - ✓ Fmbolism
- Vessel rupture

Atherosclerosis

Types o f stroke

- Ischemic (70%)
- Hemorrhagic (30%)
 - ✓ Intracerebral hematoma
 - ✓ Subarachnoid hemorrhage

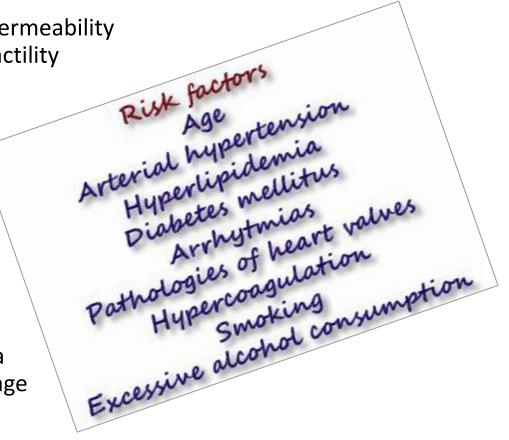

Ischemic Stroke

Critical parameters

- Extent of ischemia
- Duration of ischemia

Atherosclerosis

Focal ischemic stroke

- Transient
 - ✓ Transient ischemic attack (TIA)
 - ✓ Prolonged reversible neurological deficit
- Permanent
 - ✓ Cerebral infarction
 ♦ Embolism
 - Thrombosis

Global ischemic stroke

- Transient
 - ✓ Syncope
- Permanent
 - ✓ Hypoxic ischemic encephalopathy

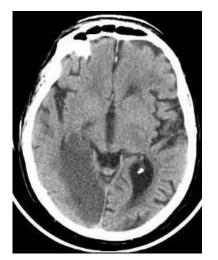

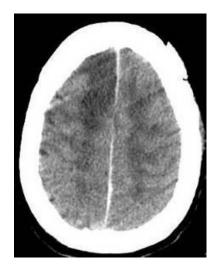

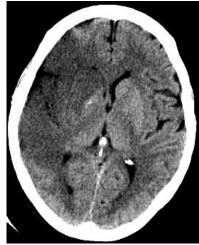

Why is brain sensitive to ischemia?

Tissue resistance to ishcemia Brain: less than 5 min. Liver and kidney: 15 - 20 min. Sceletal muscle: 60 - 90 min. Visceral muscle: 24 - 72 hours Hair: several days http://assassinscreed.ubi.com

High metabolic activity

- Membrane potential maintaining repolaristion (Na/K pumps)
- Almost exclusivelly oxidative phosphorylation
- Consumption
 - ✓ Oxygen- 20% of body consumption
 - ✓ Glucose 25% of body consumption

Small amount of energy reserves

Ischemic Stroke

constant of the orgen war and manual constant of the orgen in delayed manual Developed in eastable Potentially treatable

ry by reaction of orga

Core of infarction (centre of ischemia)

- Ireversible neuronal damage ٠
- Primary injury

Penumbra (periphery of ischemia)

- Reversible neuronal damage •
- Directly coursed by the posth eloped in the same time Risk of secondary injury development •

Ischemic Cascade

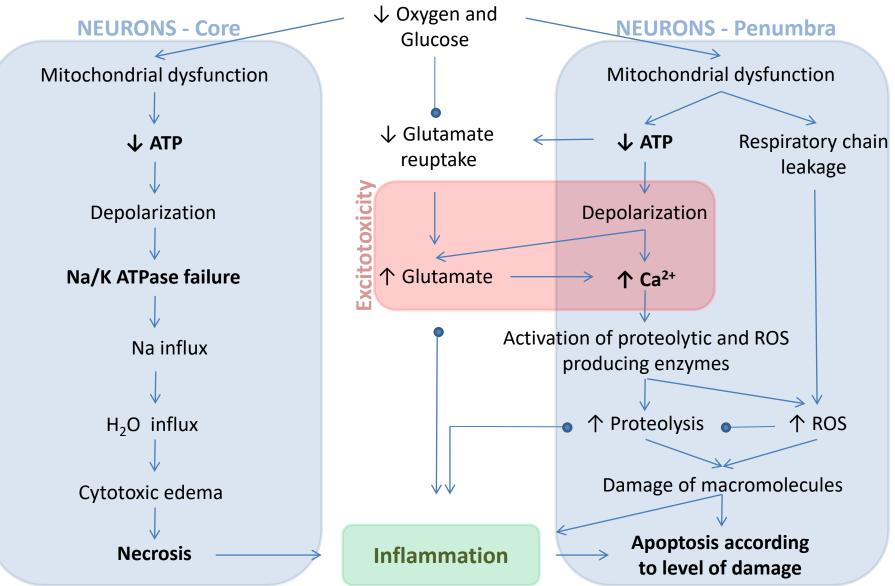

Role of Inflammation in Ischemic Cascade

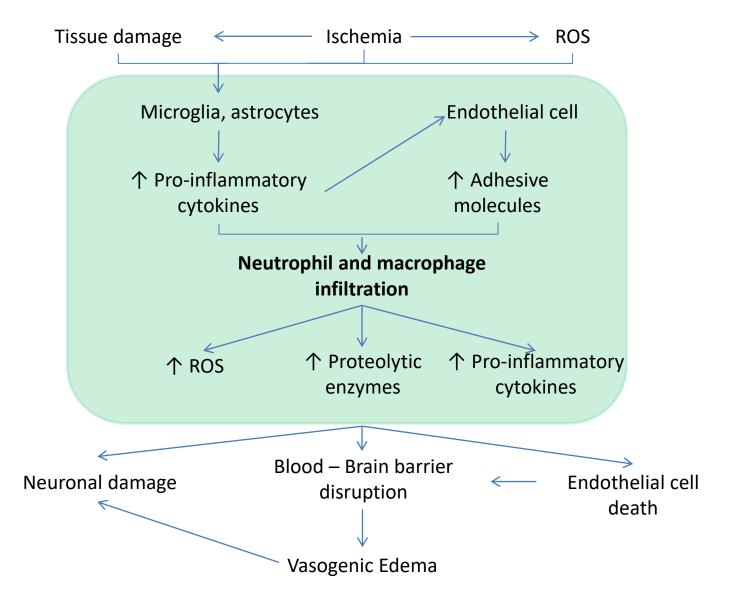

Mechanisms of Ischemic Damage Excitotoxicity

Accumulation of excitatory neurotransmiters

- in extracellular space
 - Glutamate
 - Aspartate

Neuronal dmage due to excessive stimulation

Cause

- Depolarization
- Decreased reupteke

Consequence

- Stimulation of adjacent neurons
- Ca overload
 - Proteolysis
 - Excessive ROS production
 - Cytotoxic edema

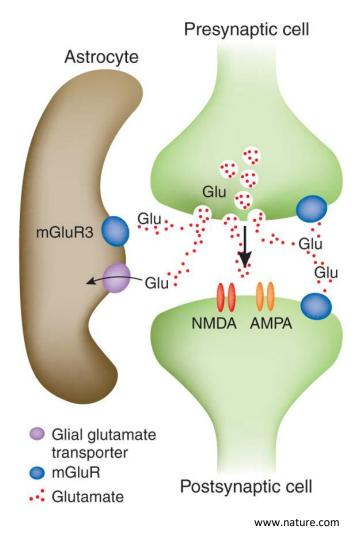

Mechanisms of Ischemic Damage Reactive oxygen species (ROS)

ROS are highly reactive particles

ROS are mainlu produced during reperfusion

Cause

- Intracellular
 - ✓ Respiratory chain leakage

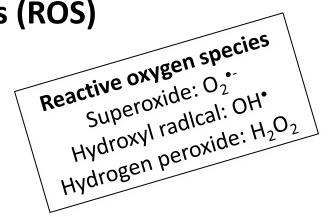

- Disruption of electron transport chains in mitochindria
- ✓ Ca overload activation of ROS producing enzymes
- Extracellular
 - ✓ Inflammation

Consequence

- Lipid peroxidation damage of membranes
- Protein oxidation damage of enzymes and structural proteins
- Oxidation of purin a pyrimidine bases damage of DNA
- Stimulation of inflammatory response

Mechanisms of Ischemic Damage Inflammation

Cause

- Ischemia and tissue damage trigger production of
 - ✓ Pro inflammatory cytokines activation of leukocytes in periphery
 - ✓ Adhessive molecules attraction of leukocytes to dmaaged area
- Infiltrating leukocytes produce
 - ✓ Proteolytic enzymes –
 - ✓ Pro infl. Cytokines
 - ✓ ROS

Consequence

- Damage of
 - ✓ Endothelial cells
 - ✓ Blood Brain barrier
 - ✓ Neuronal cells



Hemorrhagic Stroke Intracerebral hematoma (ICH)

Bleeding into the brain parenchyma (intraaxial) The most often localization Arterial

- **Basal ganglia** ٠
- Thalamus ۲

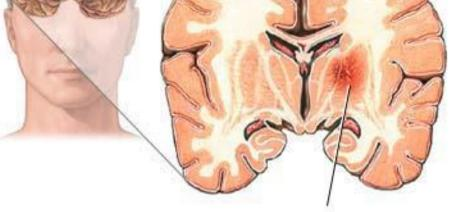

Intracerebral hemorrhage

*ADAM

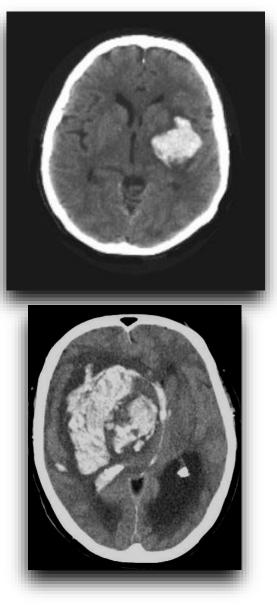

Pathophysiology of ICH

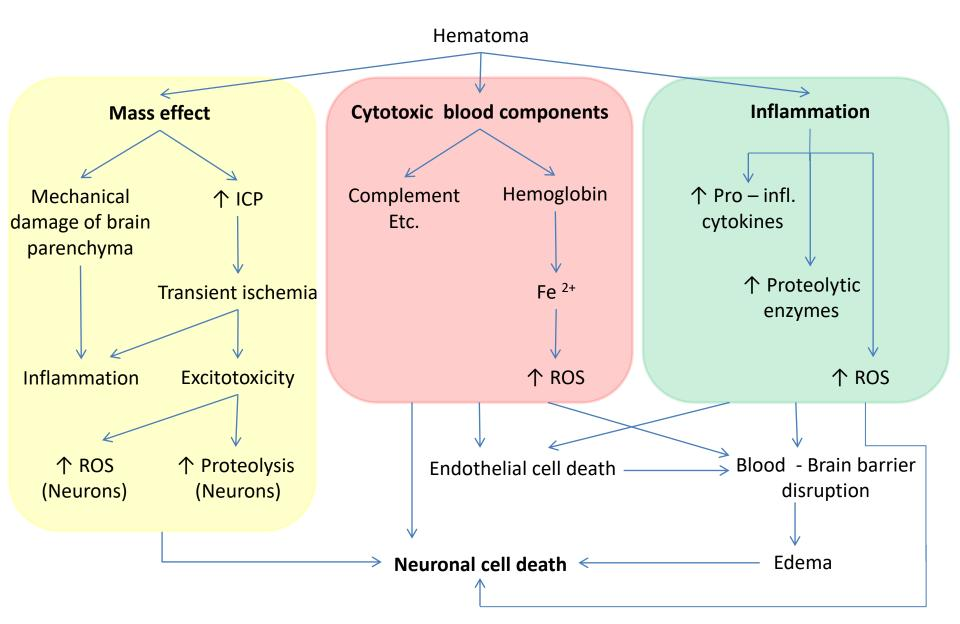

Hemorrhagic Stroke Subarachnoid Hemorrhage (SAH)

Bleeding into the subarachnoid space (extraaxial) The most often cause – cerebral aneurysm rupture The most often localiztion of aneurysm - Willis circle

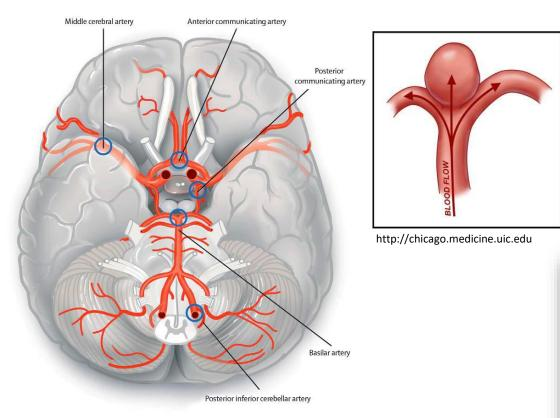

van Gijn J, Rinkel GJ. Subarachnoid haemorrhage: diagnosis, causes and management. *Brain*.2001;124:249–278.

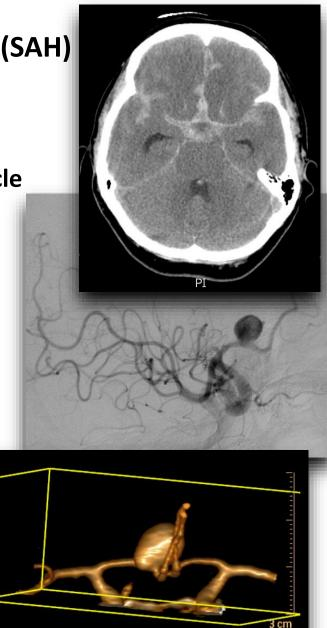

Pathophysiology of SAH

Accumulation of blood in subarachnoid space

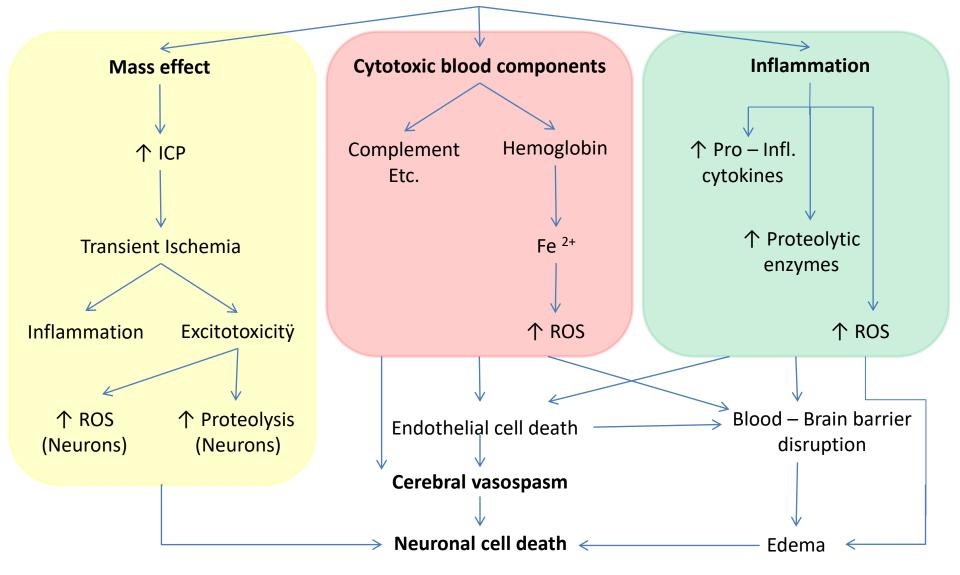

Traumatic Brain Injury

Traumatic Brain Injury Introduction Traumatic brain injury Traumatic brain injury 100 000 death among 150 cases/ 100 000 death among 150 cases/ 100 000 death among 150 cases/ 100 000 death among The wost often up to 45 years

The most often causes

- Traffic accidents
- Falls
- Sport injuries

Classificarion

- Primary
 - ✓ Results from trauma...
- Secondary
 - ✓ Results from reactions initiated by trauma
- Focal
- Difuse



http://www.seattlecaraccidentlawyerblog.com

Primary Brain Injury

Mechanism of production

- Contact injury
 - \checkmark Head hits the object or head is hited by the object
 - ✓ Risk skull fracture
 - Impressive small objects
 - Linear big objects
 - ✓ Gunshot injury
- Par coup injury
 - $\checkmark\,$ Contusion close to impact site
- Par contre coup
 - Contusion opposite to impact site
- Noncontact injury
 - Acceleration deceleration injury

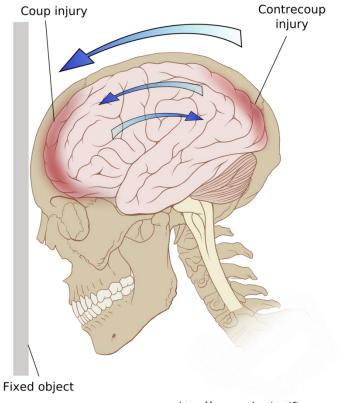

http://www.yalescientific.org

Focal injury

Contusion

- Mechanical damage of brain tissue, pia arachnoid membranes not damaged
- Smoot transition between contusion and ICH
- The most often localizations
 - ✓ Frontal lobe
 - ✓ Temporal lobe

Laceration

- The most severe grade of contusion
- Mechanical damage of both brain tissue and pia-arachnoid membranes
- Contusion + traumatic subarachnoid (subdural) hemorrhage

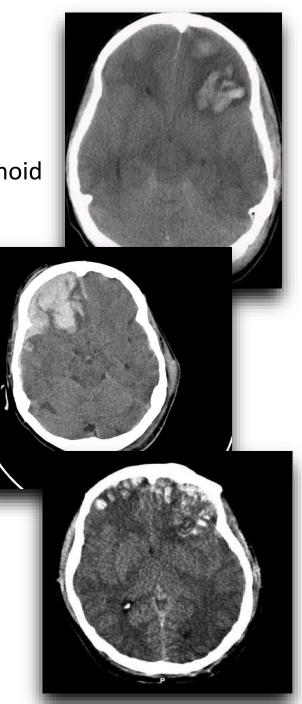

Diffuse Brain Injury

Diffuse axonal injury

- Structural damage of axons (white matter)
- Acceleration deceleration, rotational forces
- No macroscopically detectable pathology
- Microscopicly detectable axonal swelling
- Wallerian degeneration develops later
 - \checkmark Degeneration of axon distally to injury
 - \checkmark No axonal regeneration inCNS

Concussion

- The mildest grade of diffuse axonal injury
- No structural tissue damage
- Transient functional damage (loss of consciousness not longer than 10 minutes)

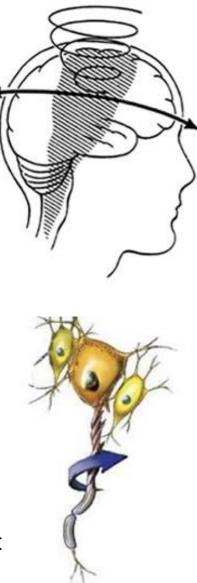

http://www.givengain.com

Secondary Brain Injury

Edema

- Cytotoxic
- Vasogenic

Ischemia

Brain swelling

- Causes
 - ✓ Acidosis vasodilatation
 - ✓ Diffuse microvascular injury
 - Vascular autoregulation failure
 - \checkmark Damage brain areas responsible for vasoregulation
 - Thalamus, brain stem
 - ➤ Vasoparalysis

Secondary injury results in ICP increase

Traumatic Hematomas

Intraaxial

• Intracerebral

Extraaxial

- Epidural
- Subdural
- Subarachnoid

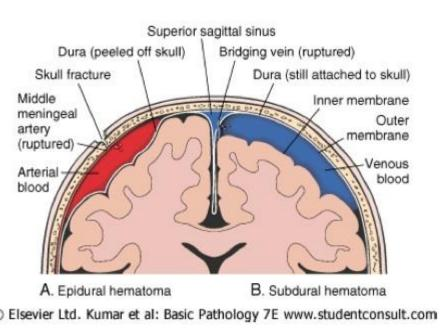

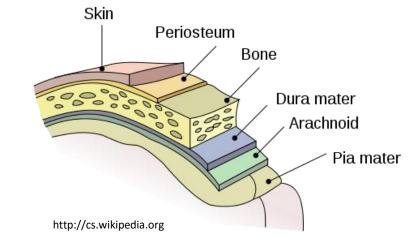

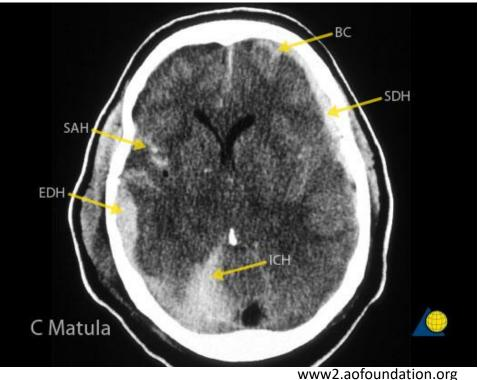

Intracerebral Hemorrhage

Smoot transition between contusion and ICH according to sverity of injury

The most often localization

- Temporal lobe
- Frontal lobe

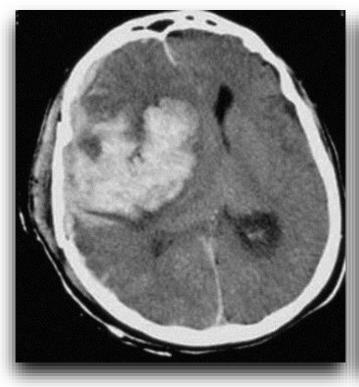

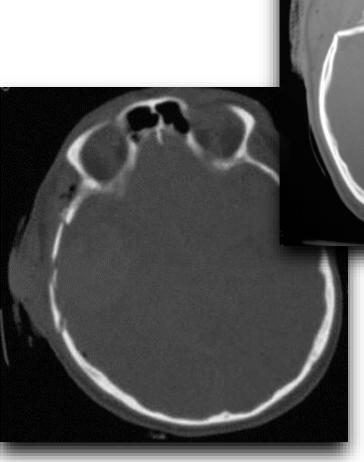

Epidural Hematoma

- Blood collection between the skull and dura mater
- The most often cause is skull fracture, which leads to damage of meningeal artery (contact injury)
- Separation of dura from the skull convex shape

The most often localization

- Temporo basal
- Temporo parietal

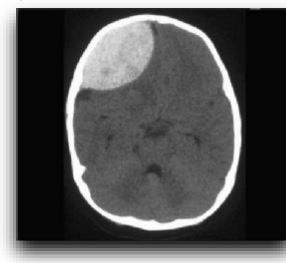

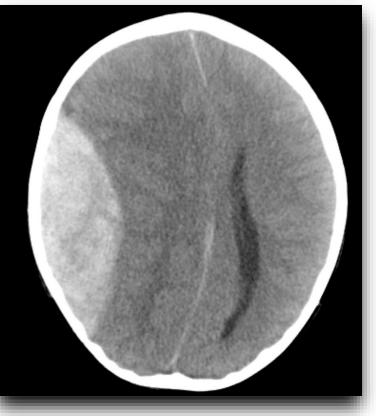

Subdural Hematoma

- Blood collection between dura mater and arachnoidea
- The most often results from tears in briding veins which cross subdural space (acceleration deceleration injury)
- Acute fresh blood Chronic – colliquated blood

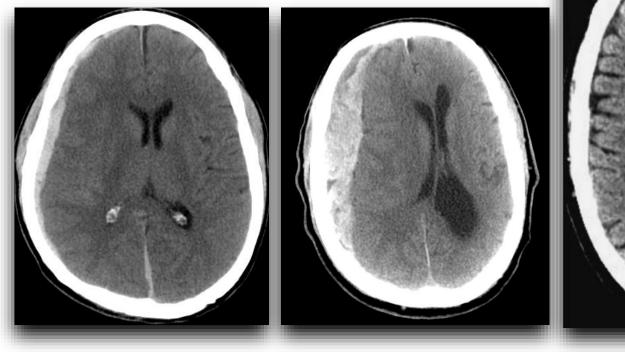

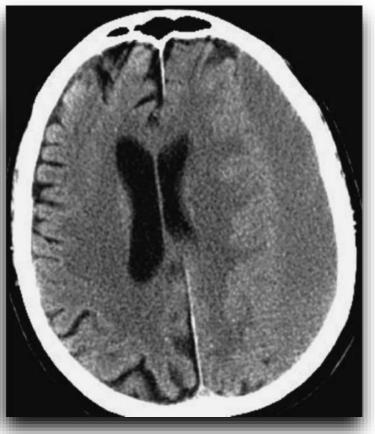

Traumatic Subarachnoid Hemorrhage

- Blood collection between arachnoidea and pia mater
- Often associates with brain laceration
- No vasospasm occurs in traumatic SAH

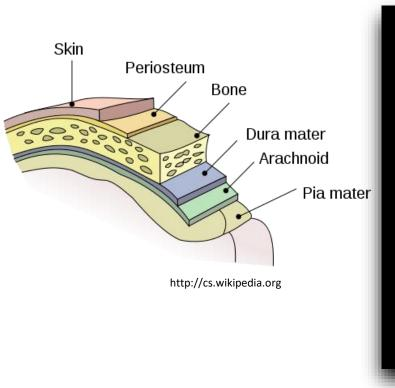

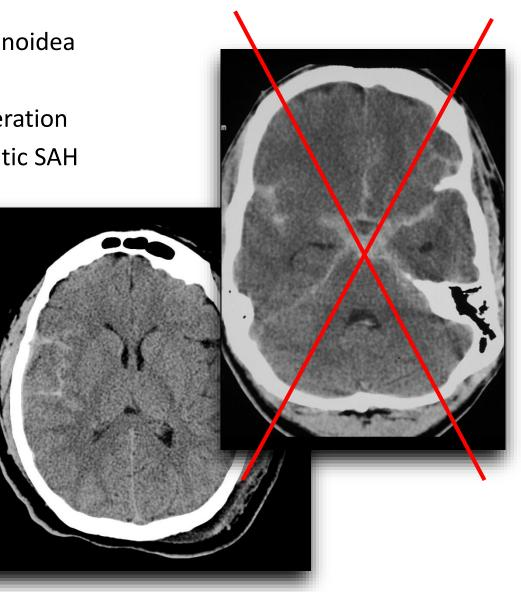

Consequences of Brain Injury

- Impairment of consciousness
- Cognitive impairment (including executive functions)

Focal neurological deficit

Impairment of Consciousness

Qualitative

- Normal vigility, impairment of content
- Disorientation

Quantitative

- Impairment od vigility
- *Somnolence* state of near-sleep, responsivnes
- *Stupor* responsivness only to base stimuli (pain)
- *Coma* unresponsivness

Glasgow Coma Scale

Best eye opening	Best verbal	Best motor
1 - None	1 - None	1 - None
2 – To pain	2 - Incomprehensible	2 – Extensor (decerebrate)
3 – To speech	3 - Inappropriate	3 – Flexion (decorticate)
4 - Spontaneous	4 - Confused	4 – Withdraws to pain
Nor. Glass	5 - Oriented	5 – Localizes pain
Morid by cone Con	N a	6 - Obeys
Normal conscions 5 - Oriented 5 - Localizes pain Mild brain conscions 6 - Obeys Moderate brain injury: GCS 14 5 - Severe brain injury: GCS 15 Severe brain injury: GCS 14 13 Severe brain injury: GCS 12 13 Severe brain injury: GCS 12 13		

Cognitive Impairment and Focal Neurological Deficit

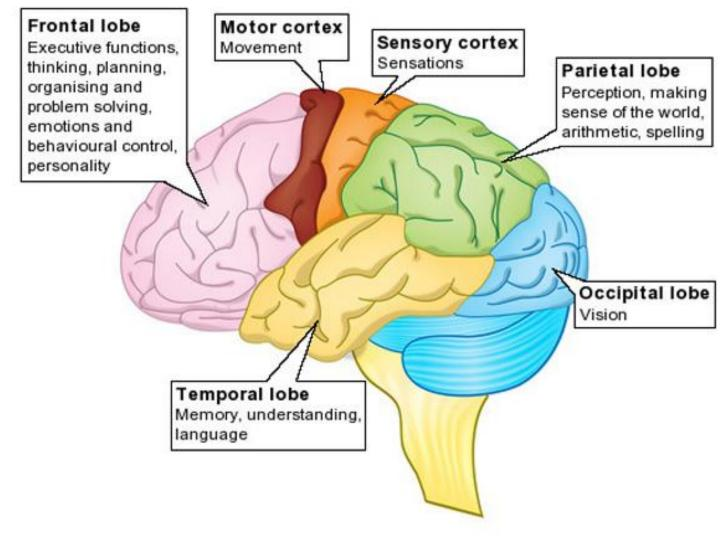

http://www.modernfamilyideas.com

Cognitive impairment and Focal Neurological Deficit

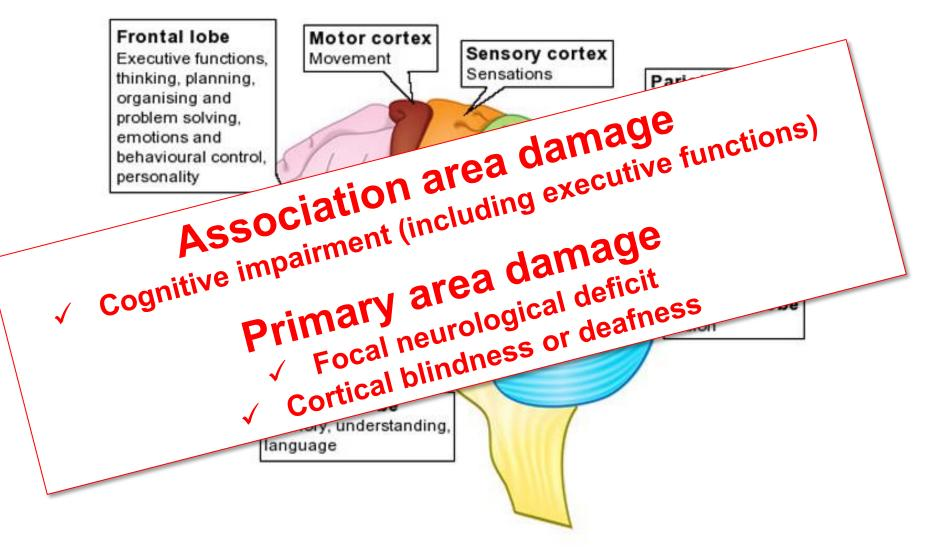

Frontal lobe and mental arousal

- Right frontal lobe
 Bilateral influence
 Inhibition
- •Left frontal lobe —Unilateral influence
 - -Activation
- Left frontal lobe damage
 - -Reduced spontaneous activity
 - –Reduced self-control; impulsive instinct behavior



"Dementia" and Focal Neurological Deficit

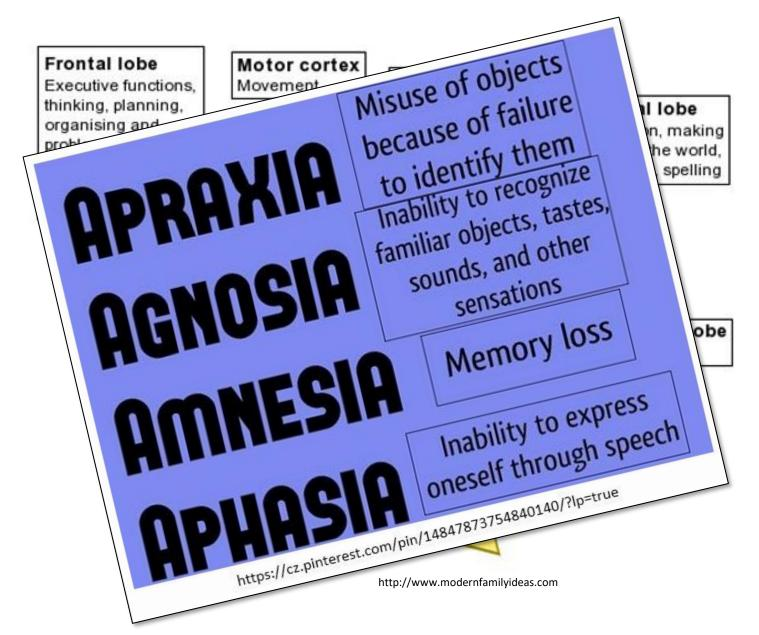

Language areas

•

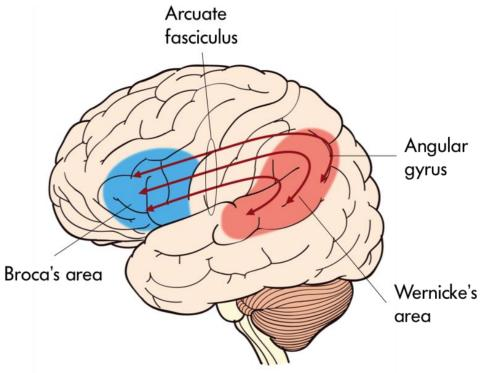

- Broca´s aphasia
 - ✓ Motor, expressive
 - Comprehension preserved, speach unarticulated
- Wernicke´s aphasia
 - ✓ perceptive, sensor
 - Comprehension damaged, speech fluent, but not meaningful

nttp://www.slideshare.net/CsillaEgri/presentations

42

There are two main language areas

- Broca's area (motor)
 - Close to motor cortex
- Wernicke's area (sensor)
 - Close to auditory cortex
- Fasciculus arcuatus

- Conduction aphasia
 - ✓ Damage of fasc. arcuatus
 - ✓ Speech fluent, comprehension preserved
 - Problem with repeating words and sentences
- Dysarthria
 - ✓ Problem with articulation

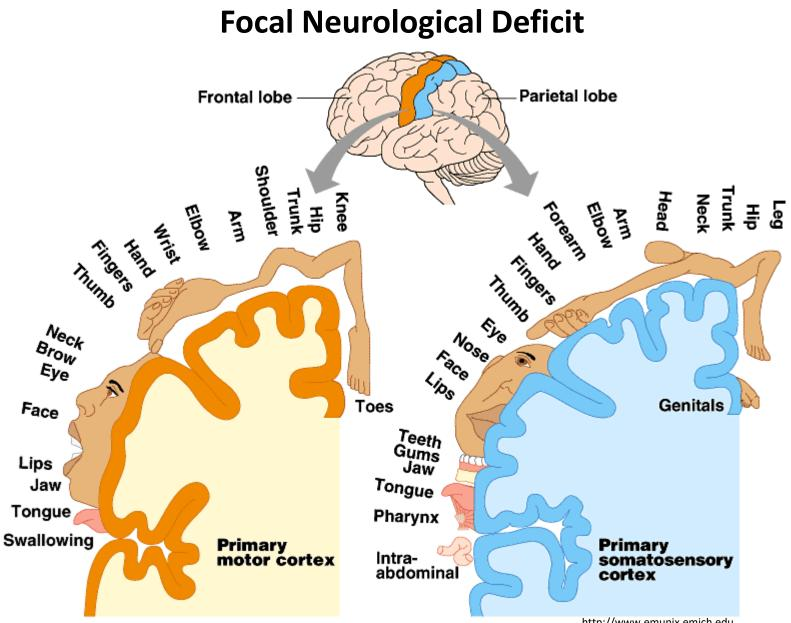

Copyright @ Pearson Education, Inc., publishing as Benjamin Cummings.

http://www.emunix.emich.edu

Focal Neurological Deficit

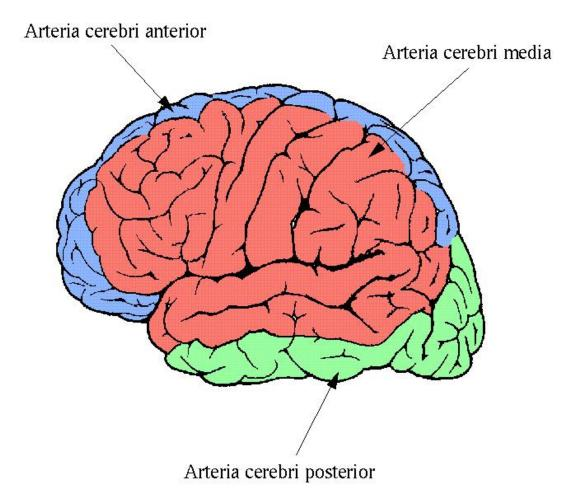

http://www.ims.uni-stuttgart.de

Focal Neurological Deficit Examples of Ishcemia

Arteria cerebri anterior

- ✓ Contralateral hemiparesis accentes on lower limb (FL)
- ✓ Behavioral impairment- billateral oclusion (FL)

Arteria cerebri media

- ✓ Contralateral hemiparesis accentes on upper limb (FL)
- ✓ Impairment of speech functions left side occlusion (FL, TL)
- ✓ Impairment of writing, counting, right left orientation (TL)
- Impairment of spatial orientation when non-dominant parietal lobe affected

Arteria cerebri posterior

- ✓ Impairment of vision (OL)
- ✓ Reading disorders (Corpus callosum, PL)

Vertebrobasilar arteries

- ✓ Cerebellar symptomatology
- Brain stem symptomatology
 - Vertigo, nystagmus, diplopia, bilateral hemiaresis, paresis of cranial nerves respiratory disorders

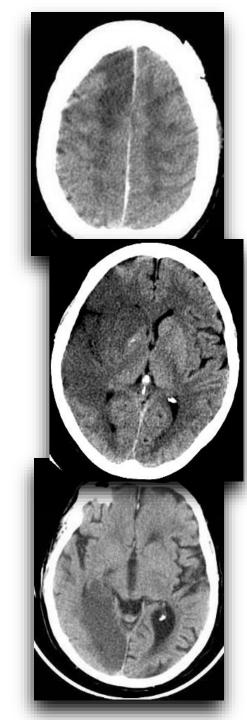

Spinal Cord Injury

Spinal Cord Injury ries

The most often causes

- Traffic accidents
- Work and sports injuries

Mechanisms of injury

- Extensive Flection, extension or rotation
- Direct impact

Back injury

- Vertebrae
 - ✓ Fracture
 - \checkmark Dislocation
- Ligaments
- Intervertebral disc

Spinal cord injury

- Streetch
- Pressure

The most often localization of injury C4-C6 a Th11-L2

Hyperextension

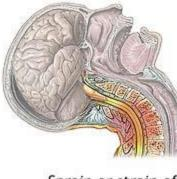

Sprain or strain of cervical tissues

Hyperflexion



Spinal Cord Injury

Commotion

- Transient functional disability
- Reversible

Contusion

- Incomplete spinal cord injury
- Complete spinal cord injury
 - ✓ Phase 1 spinal shock
 - Areflexia and loss of descending facilitation distally from injury
 - Atony of urinary bladder detrusor with retention of urine and ishuria paradoxa
 - ✓ Phase 2 spinal automatism
 - Hyperreflexia/spasticity distally from injury, loss voluntary motoric activity and loss of descending facilitation
 - Spasticity of urine bladder

Consequences of Spinal Cord Injury Paralysis

Loss of muscle function most often caused by damage of nervous system

Plegia

Total paralysis

Paresis

- Partial paralysis
- Mono-, di-, quadru-, para-, hemi-
- Central
 - ✓ Loss of upper motor neuron
 - ✓ First flaccid
 - Spinal shock
 - ✓ Then spastic
 - Activity of lower motor neuron
- Peripheral
 - \checkmark Loss of lower motor neuron
 - ✓ Flaccid

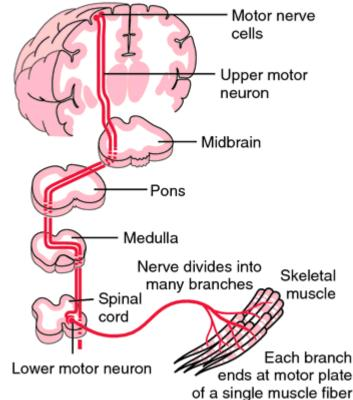

http://medical-dictionary.thefreedictionary.com

Consequences of Spinal Cord Injury Paralysis

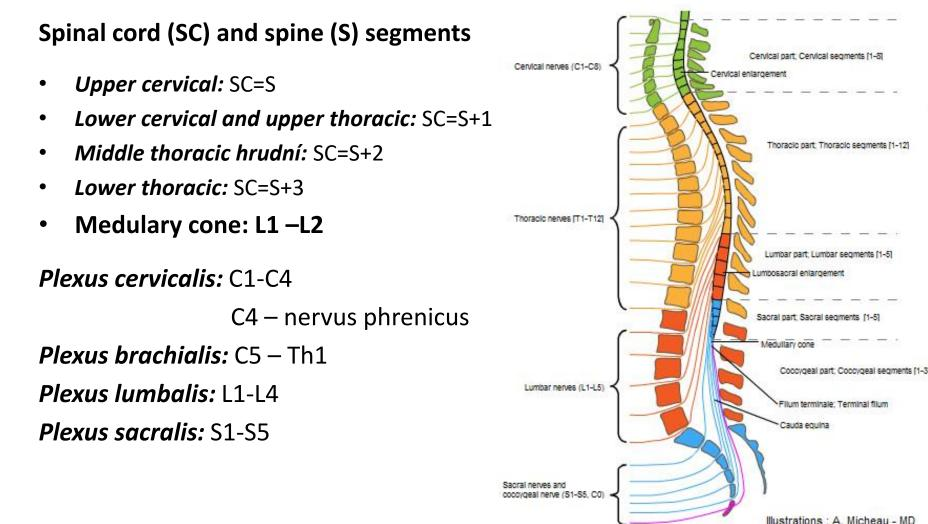

http://www.jhu.edu

Consequences of Spinal Cord Injury Paralysis

C1 – C4

- ✓ Spastic quadruplegia
- ✓ Sphincter function disorders

C5 – Th2

- ✓ Upper limbs: flaccid paresis/plegia
- ✓ Lower limbs: spastic paresis/plegia
- ✓ Sphincter function disorders

Th3 – Th10

- ✓ Lower limbs: spastic paresis/plegia
- ✓ Sphincter function disorders

Th9 – L2

- ✓ Lower limbs: flaccid paresis/plegia
- ✓ Sphincter function disorders

L3 – S5

✓ Sphincter function disorders

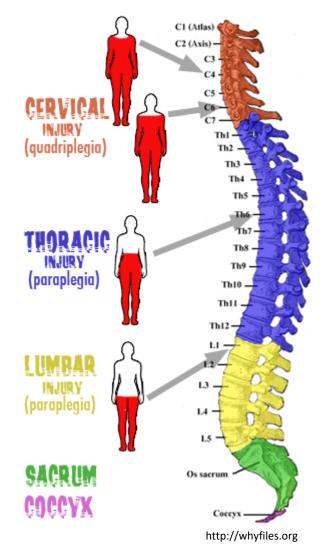

Consequences of Spinal Cord Injury Loss of sensation

Hypesthesia

- Incomplete loss of sensation
- For example: Thermal hypestesia, tactile hypestesia

Anesthesia

 Complete loss of sensation

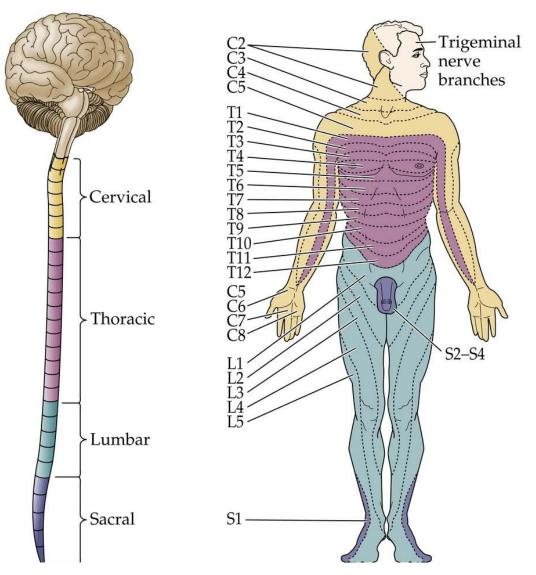

http://www.rci.rutgers.edu

THANK YOU

MUNI MED