Lecture

Cardiovascular system

- Overall concept of blood circulation
- Vessels
- Arteries
- Microcirculation
- Veins
- Lymphatics
- Heart

Brno, May 2024

Cardiovascular system = part of circulatory system

Circulatory s. = Closed tubular system

(carries fluids (blood, lymph) in tubes

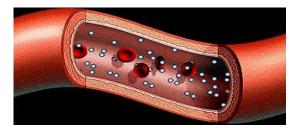

Blood cardiovascular

Lymphatic vascular system

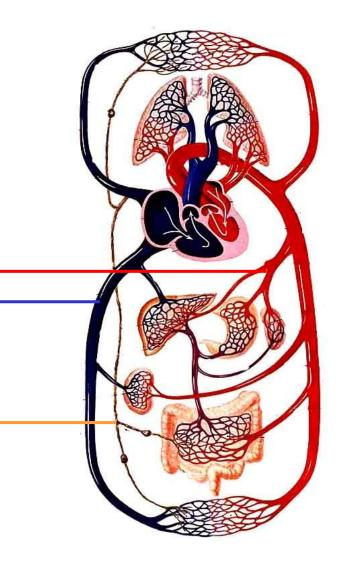

Cardiovascular system – overall composition

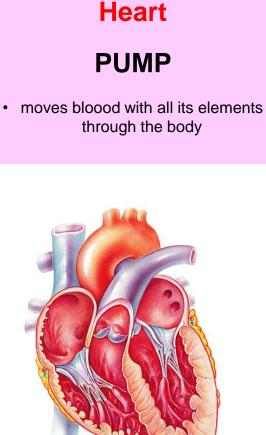

Blood vessels

TUBES

 distribute the blood to the cells throughout the body and then back to the heart

Three major types

Arteries

• deliver blood from the heart to the capillaries

Capillaries

 intimate with body cells – place of exchange between blood and tissues

Veins

· carry blood from body to the heart

Blood vessels – several different flavours

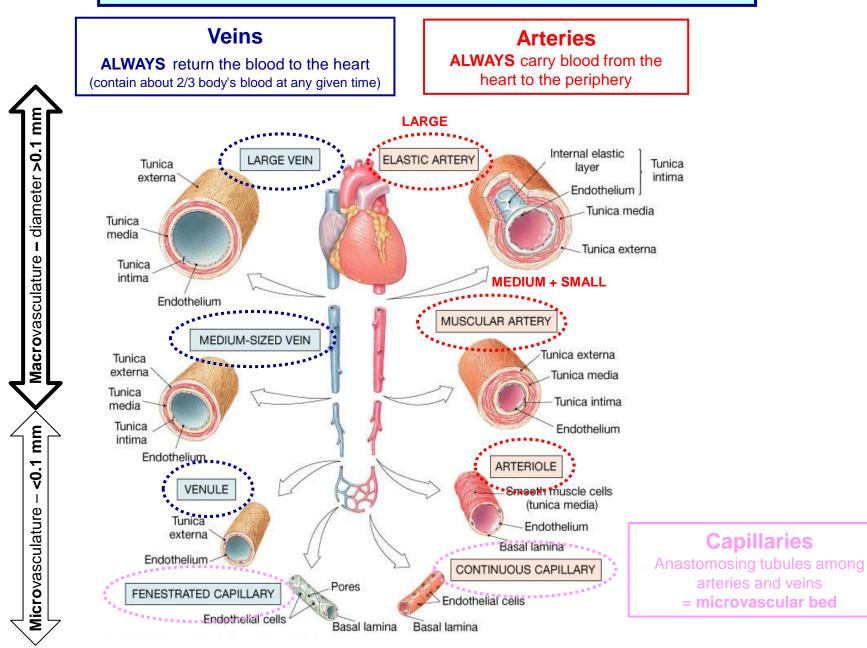

Blood vessels – flow of blood

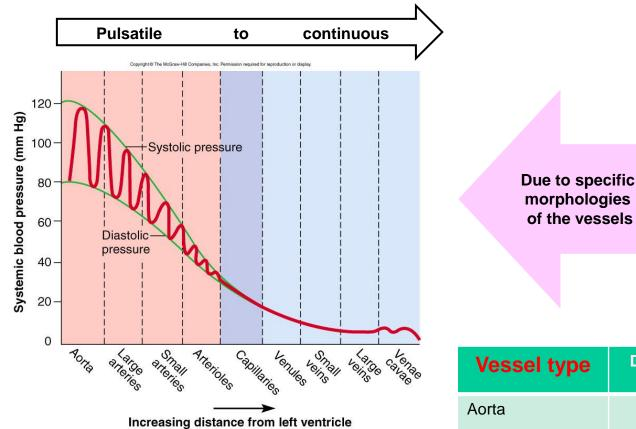

For example

At ventricular diastole:

the semilunar valves are closed
no blood enters the arteries
the blood moves forward due to the action of arteries

Blood velocity Diameter (mm/sec) (mm) 25 1 200 (systolic) Arterioles 0.02-0.05 15 Capillaries 0.005-0.009 0.4 Venules 0.02 5 80 Inferior vena cava 30

...reflected by uneven distribution of blood

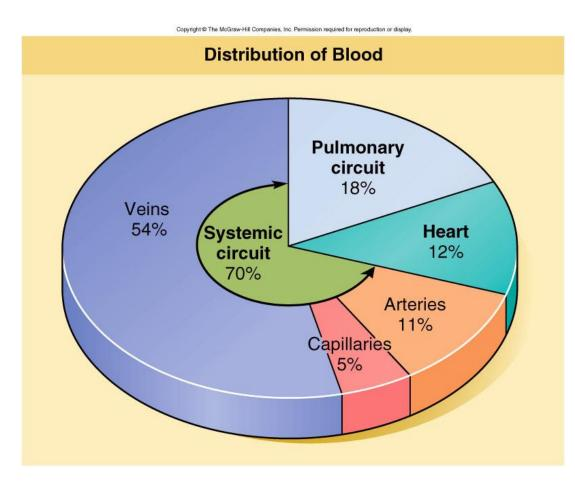

65 – 70% in veins

Reservoir

• Lumens are larger than in corresponding arteries

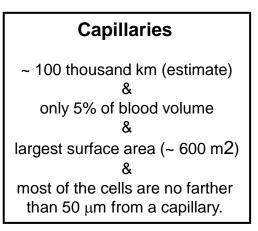

Blood vessels – common building plan (three-layered)

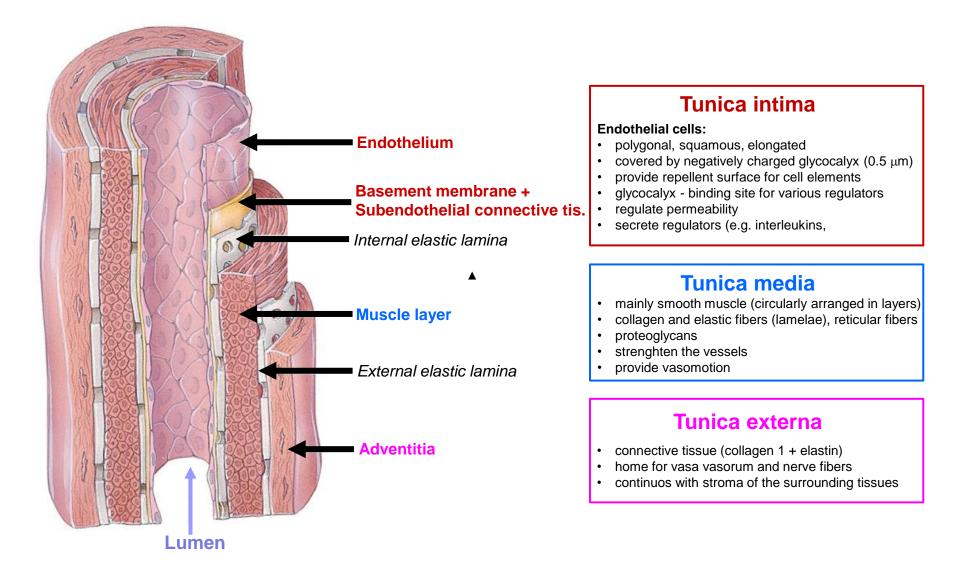

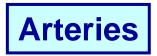

Several categories accoriding to their: Size + Structure + function

Large = conducting = elastic artery (aorta, common carotid, sabclavian a., common iliac a., pulmonary trunk)

Medium-sized = distributing = muscular artery (D > 1 mm) (*brachial, ulnar, femoral, renal, ...*)

Small artery (D = 0.1 -1 mm)

Arteriole (D < 0.1 mm)

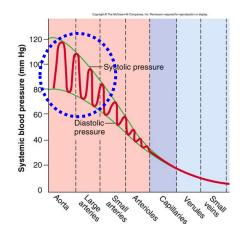

Conducting

• their major function is to transport blood away from the heart

Elastic

- they absorb and store the contractile energy of the left ventricle and transform the pulsatile flow of blood in smooth out
- during ventricular contraction (systole), the elastic laminae of conducting arteries are stretched and reduce the pressure change
- during ventricular relaxation (diastole) ventricular pressure drops to a low level but the elastic rebound of conducting arteries helps to maintain arterial pressure
- as a consequence, arterial pressure and blood flow decrease and become less variable as the distance from the heart increases

Relatively thin wall as compared to their wide lumen (1/10 of the vessel diameter).

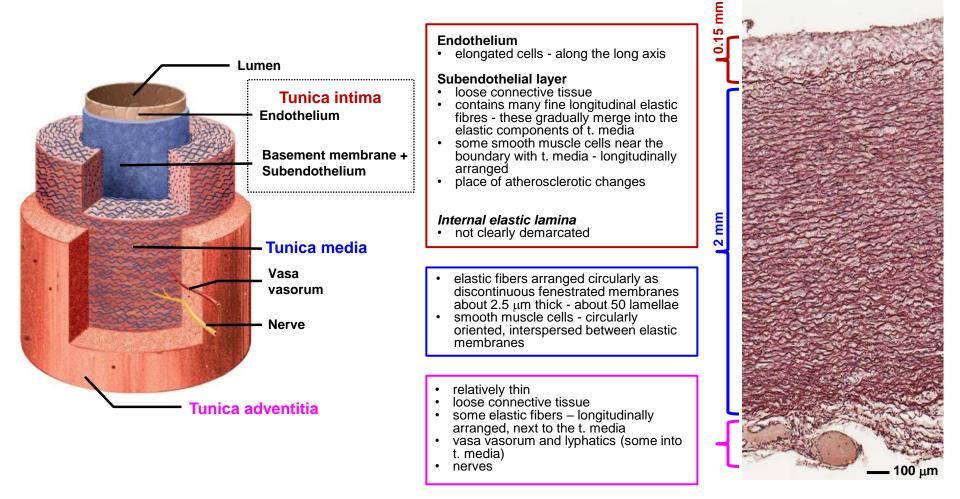

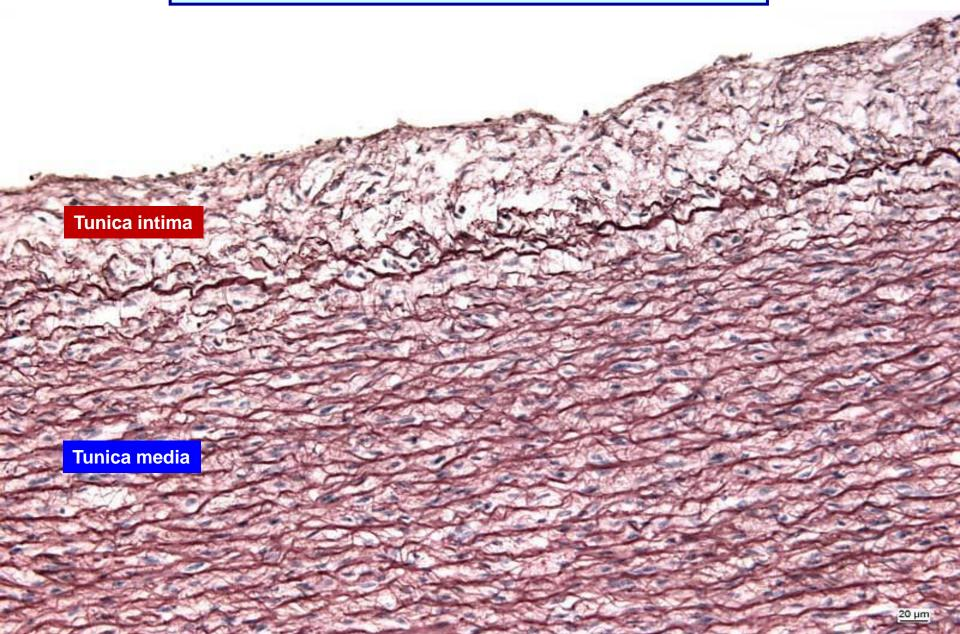

Monkey H & E x540

Tunica intima

Tunica media

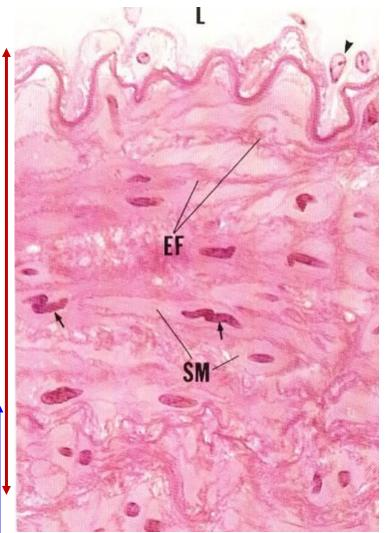

transition

Artery - Endothelium

Weibel-Palade bodies

- organelles that are unique to endothelial cells
- contain von Willebrand factor (activates coagulation factor VIII) + P-selectin

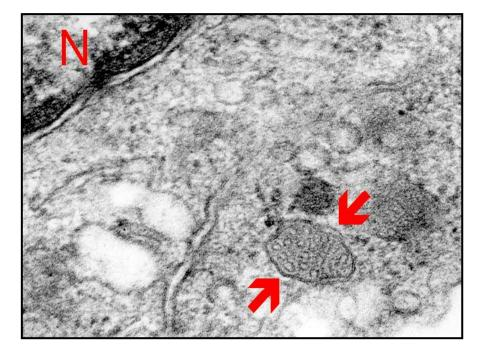

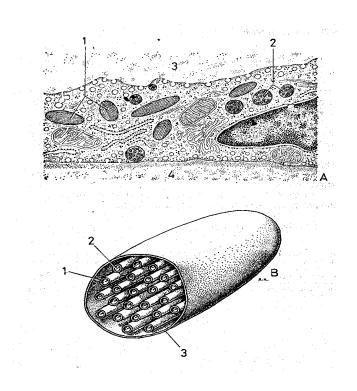

Arteries - Atherosclerotic changes

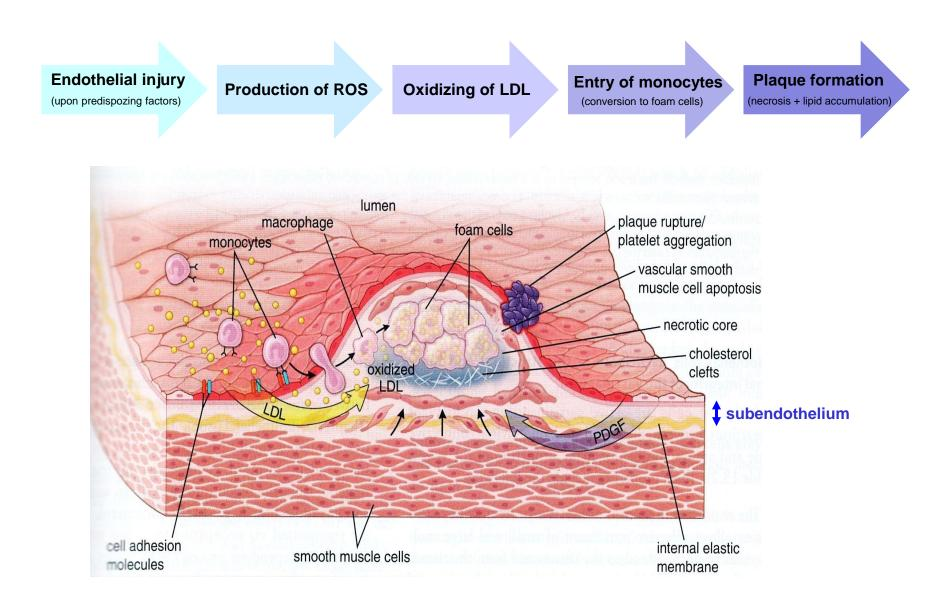

Arteries - Atherosclerotic changes

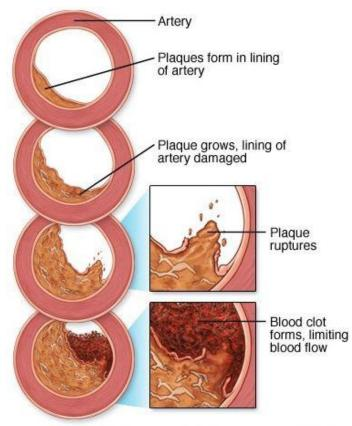

@ MAYO FOUNDATION FOR MEDICAL EDUCATION AND RESEARCH. ALL RIGHTS RESERVED.

Artery clogging

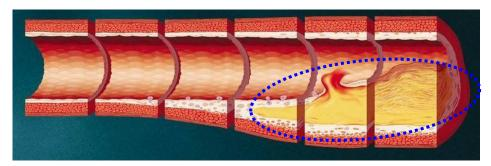

Atheromatous plaque

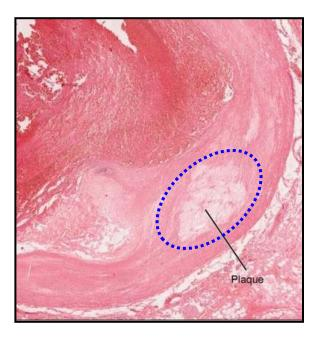

Muscular arteries = distributing arteries

Distributing

- distribute blood to specific destinations/organs
- size varies from centimeter down to just visibility by unaided eye

Muscular

• they regulate the perfusion of different parts of the body under physiological conditions

Muscle arteries = distributing arteries

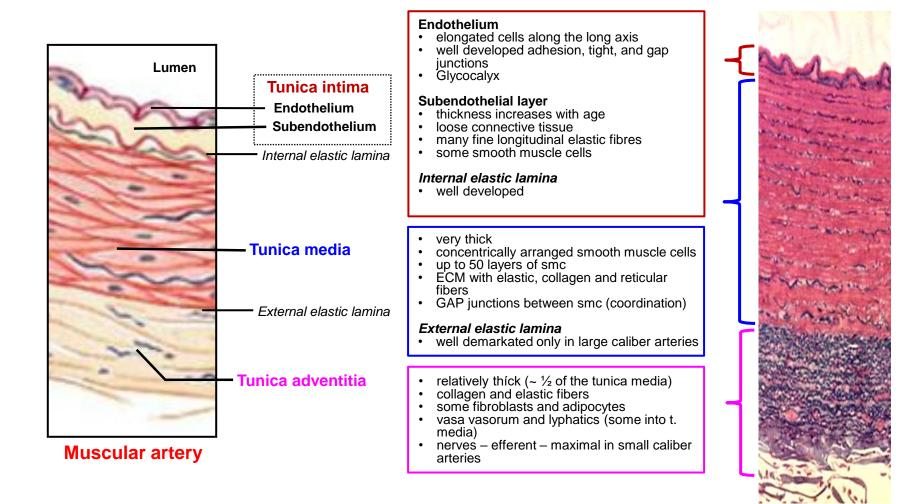

Muscular arteries = distributing arteries

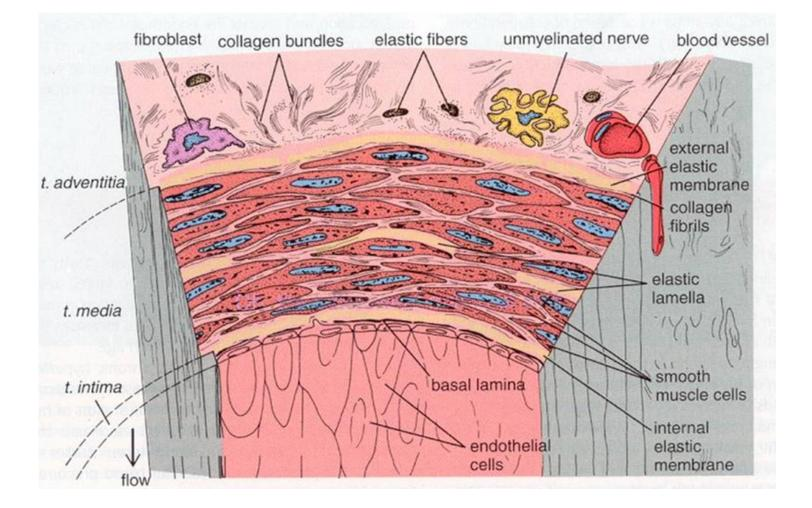

Muscle arteries = distributing arteries

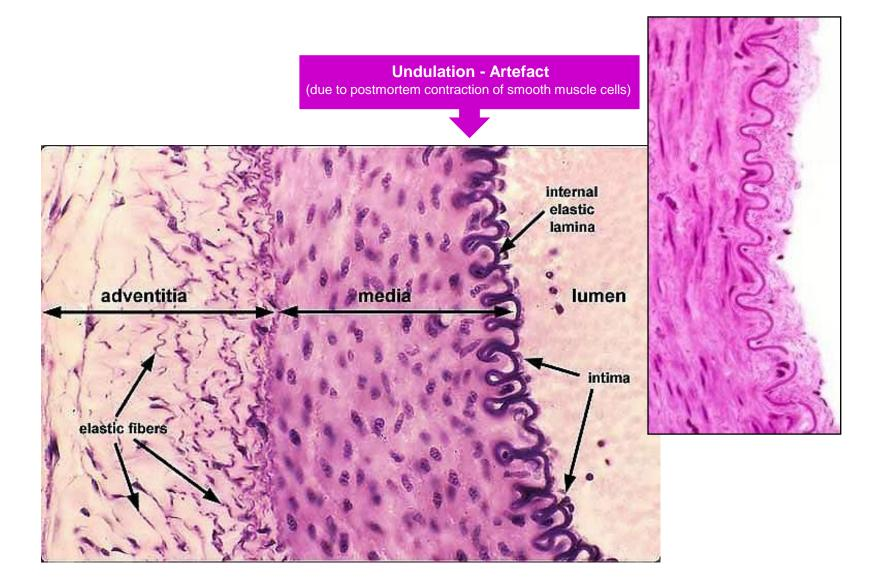

Muscle arteries = distributing arteries

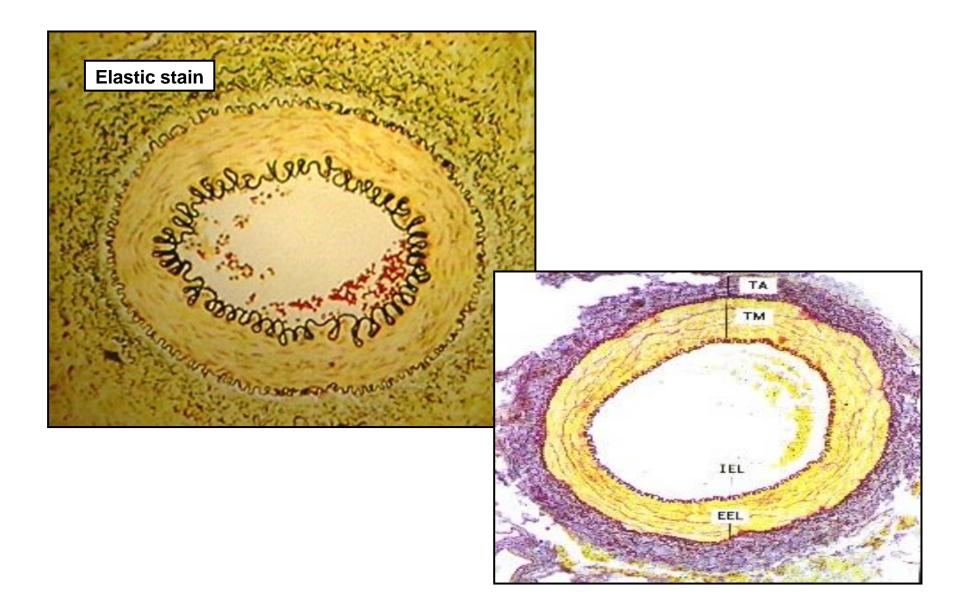

Muscle arteries = distributing arteries – *small sized*

- peripheral resistance vessel (along with arterioles)
- internal elastic lamina is clear x external elastic lamina is not distinguished
 - the tunica media contains 3 to 10 layers of smooth muscles

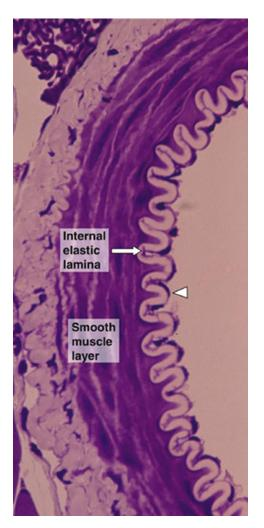

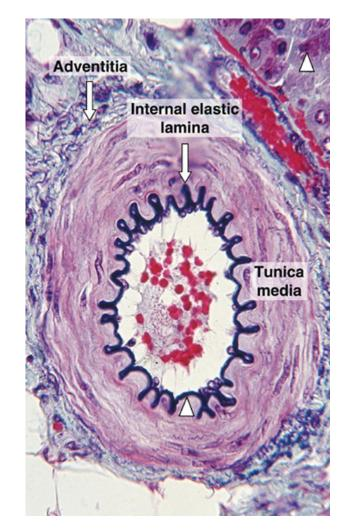

Muscle arteries = distributing arteries – *small sized*

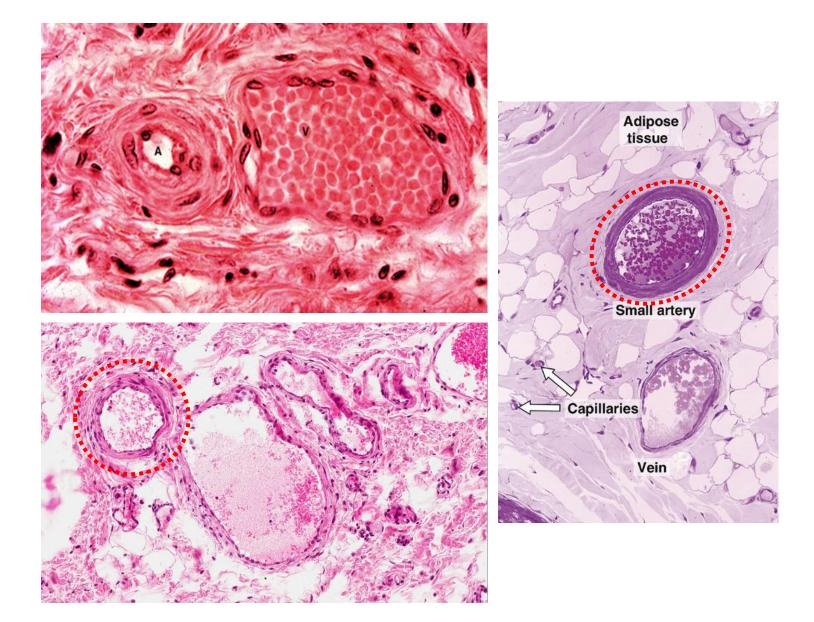

Muscle arteries x Elastic arteries

Smooth muscle cells predominate in their media

Elastic elements predominate in their walls

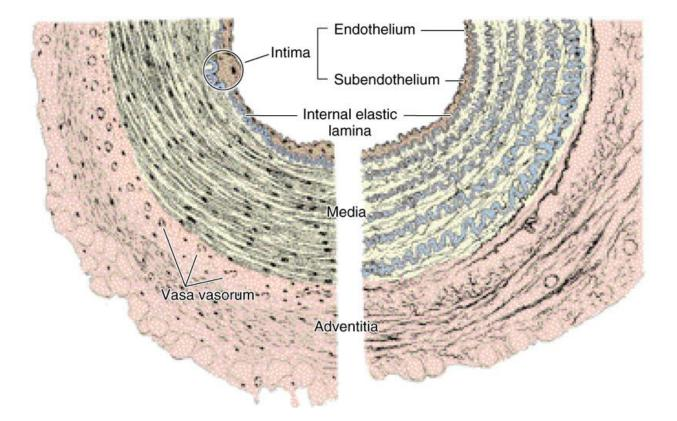



- peripheral resistance vessel (along with small-sized arteries)
- part of the microcirculation (terminal circulation)
- internal diameter < 0.1 mm
- they regulate the flow of blood through capillary bed

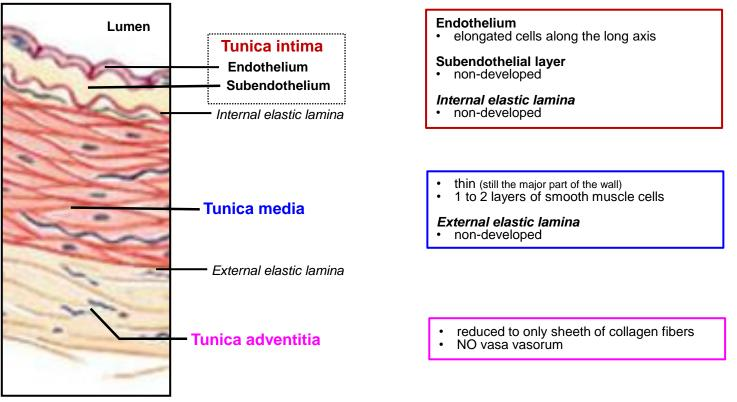

Muscular artery

Arterioles

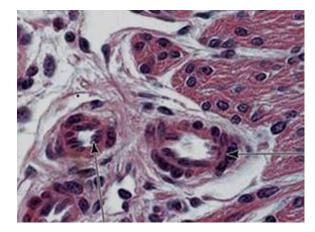

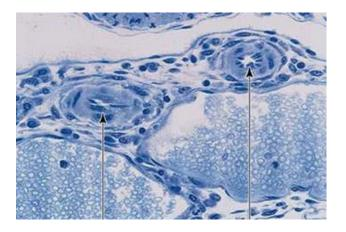

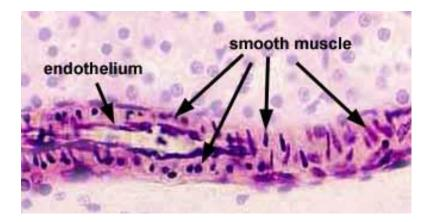



- are the site where materials carried in the blood are unloaded and other materials are loaded into the blood
- are the thinnest, simplest, largest, longest, and most widely distributed functional unit of the blood vascular system
- are inserted between arterial and venous limbs of the circulation
- branch extensively to form elaborate networks, the extent of which reflects the activity of an organ or tissue
- are the largest part of the microcirculation (along with arterioles and venules)

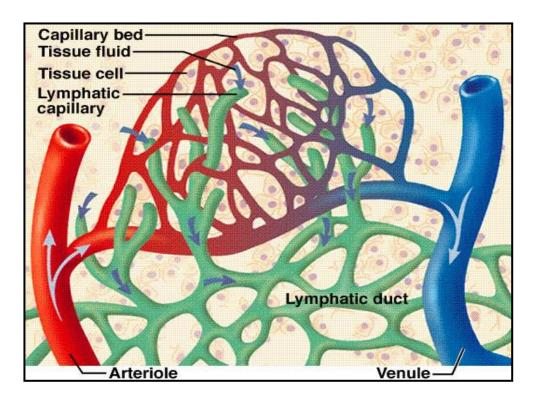

The total length of all the capillaries of the human body =

about 100 000 km

The total cross-sectional area of capillaries = **about 800 x** greater than of the aorta

Maximal distance of tissue cell from the capillary =

about 50 µm

The length of the capillaries usually varies between

about 0.25 and 1 mm



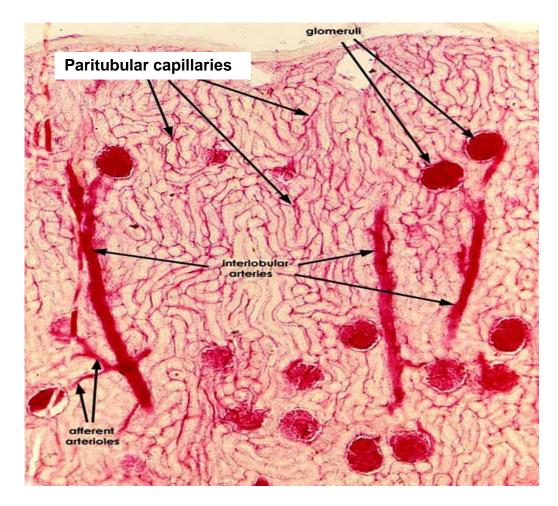

Extensive vasculature of renal cortex (perfused by red dye)

Scarse in: tendons, ligaments Absent from: cartilage, epidermis, cornea



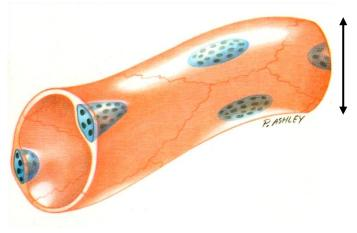

average diameter about 8 μm

Capillary wall

Endothelium

- single layer, squamous
- serrated (wavy) cell borders
- zonulae occludentes + desmosomes + GAP junctions

Basal lamina

"Envelope"

• pericytes (+ reticular fibers and macrophages)

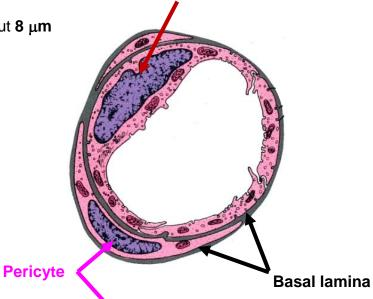

Endothelium

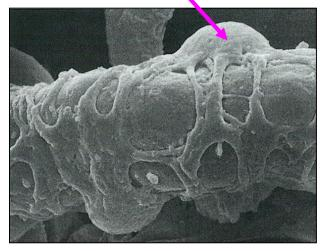



Only about 25 - 50 % of capillary volume is actively moving (containing) blood under normal conditions.

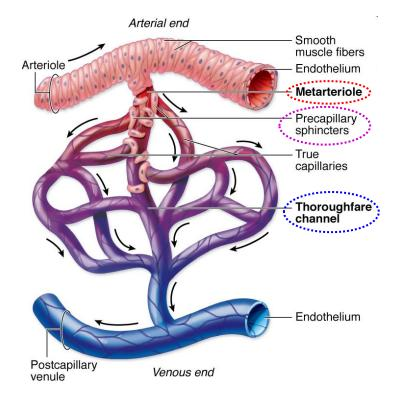

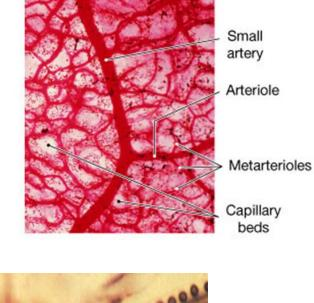

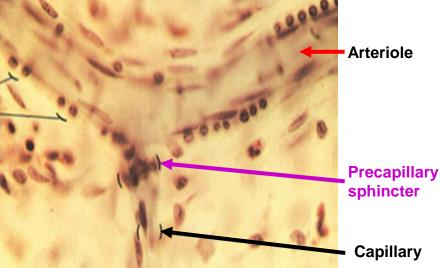

Rabbit mesentery (H+E; 600x)

Capillaries – Regulation of blood flow

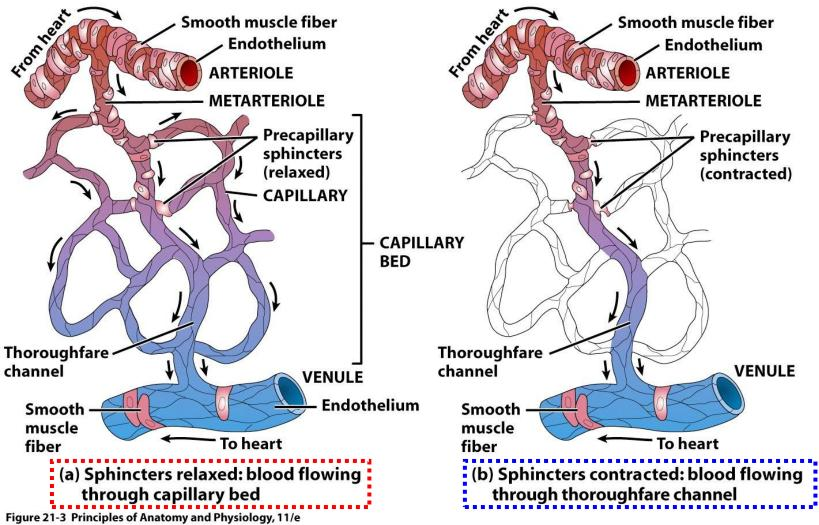

© 2006 John Wiley & Sons



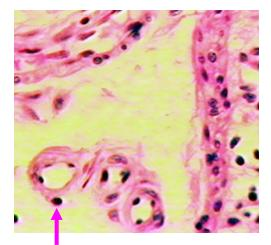

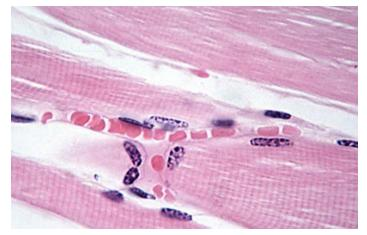

Striated muscle

Pericyte

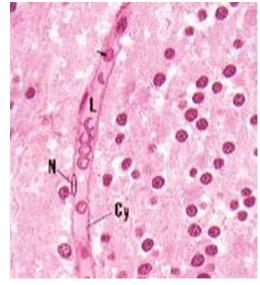

Cerebellum (monkey)



According to the integrity of the endothelium and basement membrane – by TEM:

- Continuous capillary
- Fenestrated capillary
- Sinusoidal

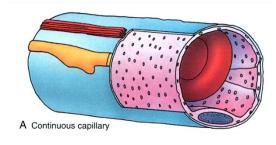

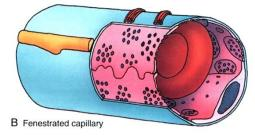

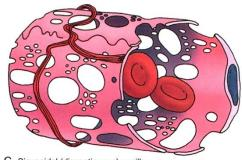

C Sinusoidal (discontinuous) capillary

Capillaries - Continuous

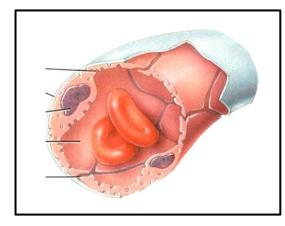

How?

- non-interrupted lining
- no defects in the wall (endothelium + basal lamina

Where ?

- most common type
- muscle, connective tissue, nerve tissue (blood-brain barrier), exocrine glands

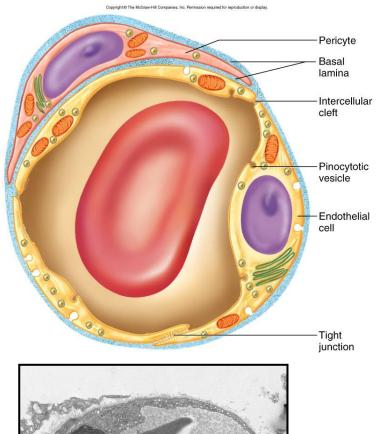

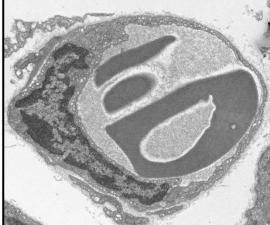

Capillaries - Fenestrated

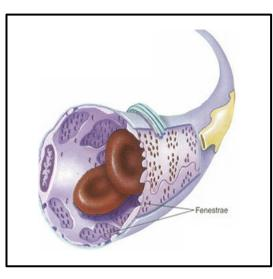

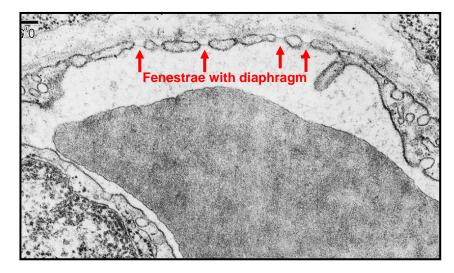

How?

- endothelial cells perforated (diameter ~60-80 nm; diphragm 4-6 nm)
- · continuous basal lamina

Where ?

- in tissues where rapid interchange of substances occurs between the tissue and the blood
- intestinal mucosa, some endocrine glands, pankreas, choroid plexus, ciliary body, ...
- kidney glomeruli (no diaphragm over fenestrae)

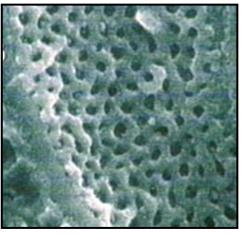

Fenestrated capillary - kidney

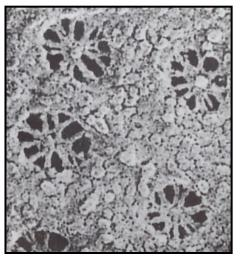

Diaphragm

Capillaries – Sinusoidal - Discontinuos

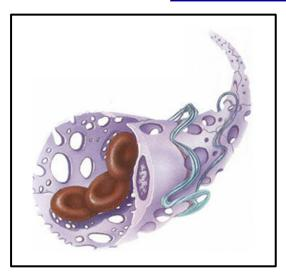

How?

- enlarged diameter (up to 40 μm)
- endothelial cells with large pores without diaphragm
- large clefts between endothelial cells
- discontinous basal membrane (or even absent)
- pericytes are absent (macrophages instead)

Where ?

- liver (pores 100 nm)
- hematopoietic regions (bone marrow)
- endocrine glands (adenohypophysis, islets of Langerhans)

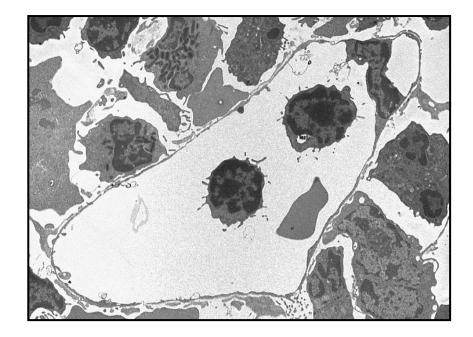

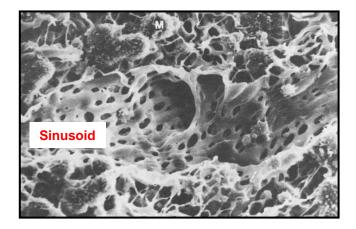

Capillaries – Sinusoidal - Discontinuos

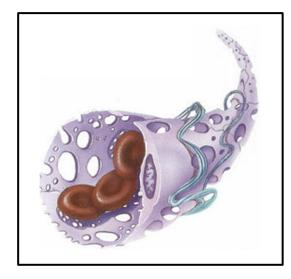

Bone marrow

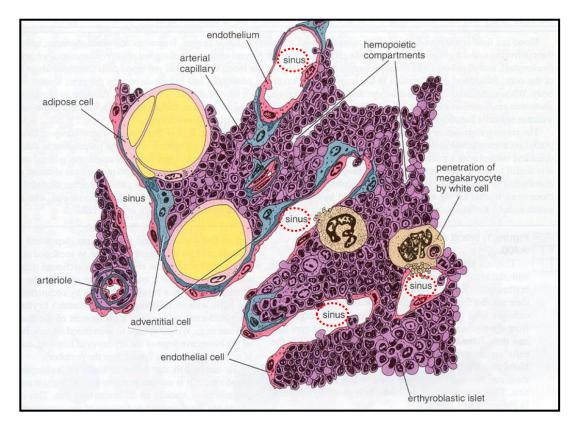

Blood vessels – several different flavours

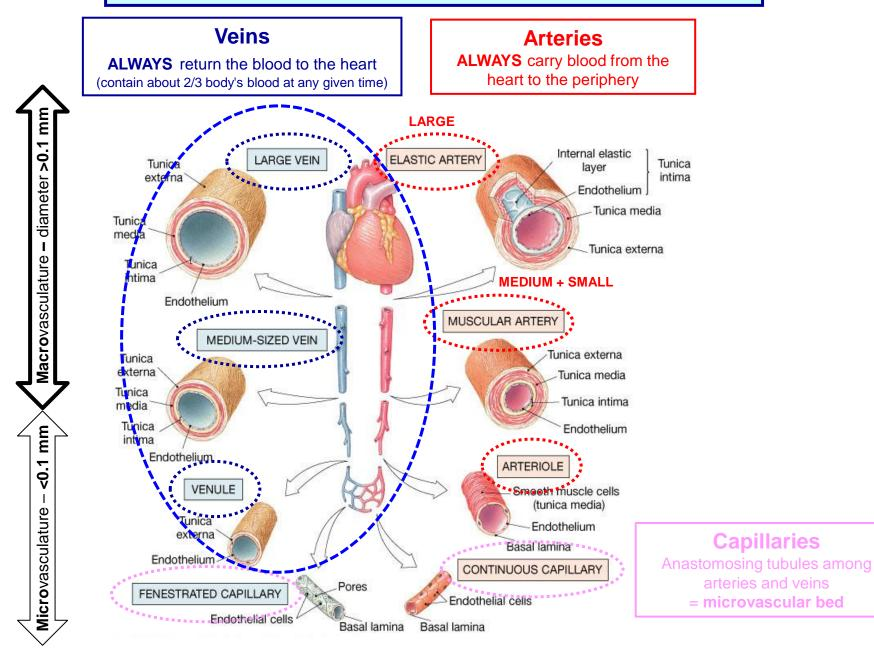

Veins – capacitance vessels

- they function as blood reservoir greater capacity for blood containment than arteries due to thinner wall
- lower blood pressure (10 mm Hg with little fluctuation)
- valves aid skeletal muscles in upward blood flow (typically in lower limbs veins with diameter > 2 mm)

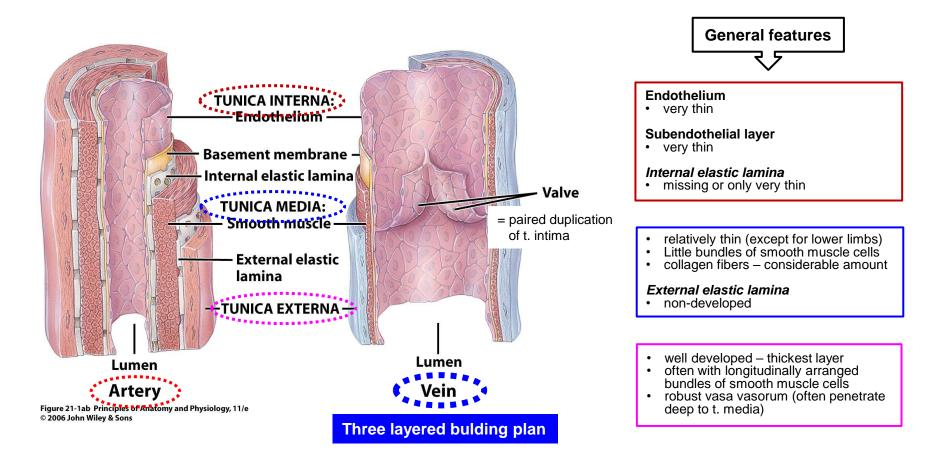

Veins – Categories according to their diameter

Postcapillary venules

- · endothelial cells + some pericytes
- receive blood from capillaries
- · more porous than capillaries
- larger diameter than capillaries (15-20 μm)

Collecting & Muscular venules

- · increasing number of contractile cells
- tunica media is defined in muscular venules

Small- & Medium-sized veins

- most have individual names
- run parallel with corresponding arteries
- many have valves

Large veins

- · close to the heart
- (v.cavae, pulmonary veins, internal jugular veins)
- paired with elastic arteries
- diameter > 10 mm
- with valves
- t. media is thin (muscle cells+connective tissue)
- thick t. externa (with longitudinal bundles of smc; myocardial sleeves)

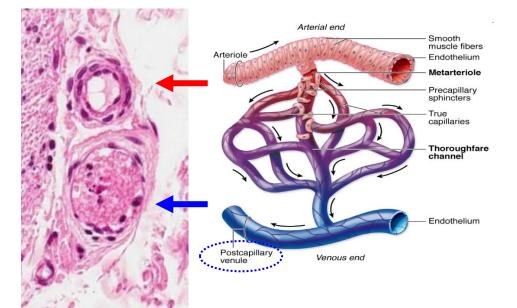

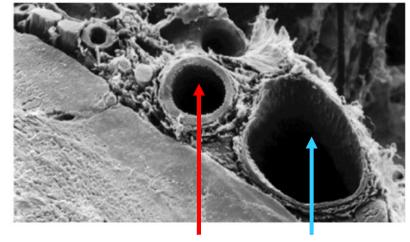

Artery

Vein

Veins – Middle-sized

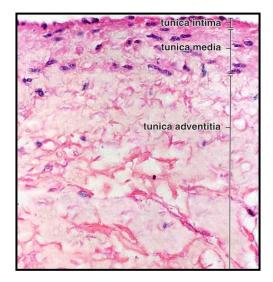

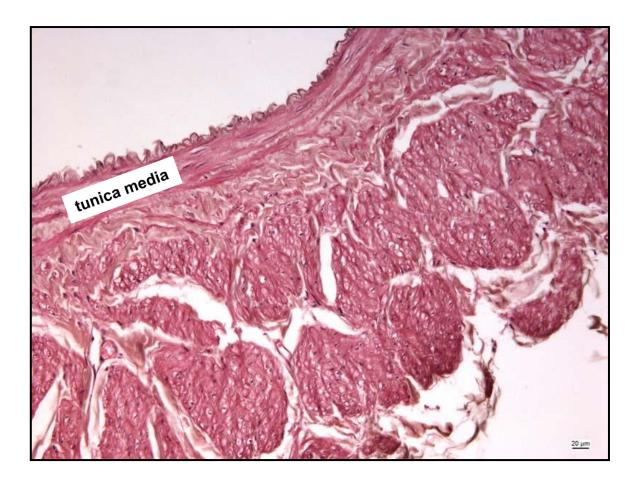

Veins - Large

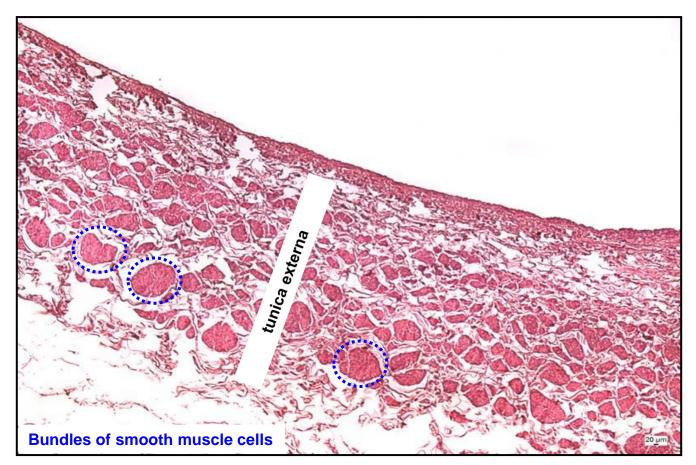

Vena cava

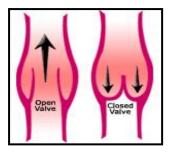

Veins – Valves

- bag-like protrusion of tunica intima, which prevent the blood flow from running to opposite direction

- only in the veins that has low position or far away from heart



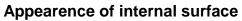

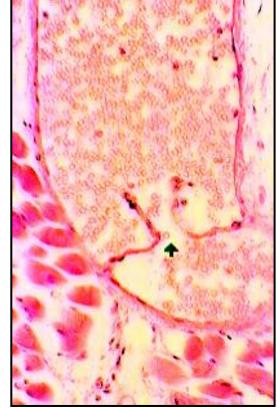

Histological view

Lymphatic vessels

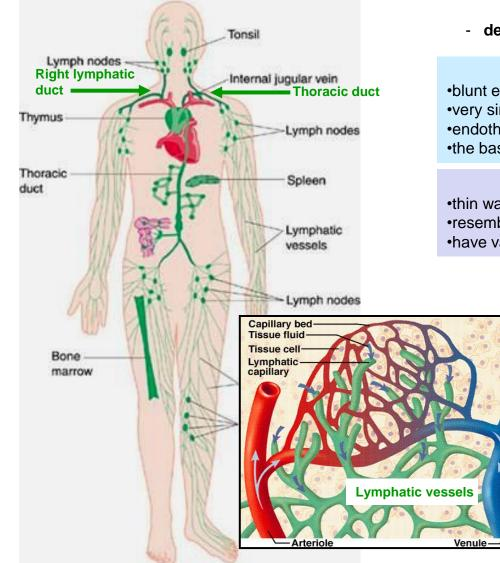

- return fluid from tissues to the circulatiory system
- depend on skeletal muscles to move fluid

Lymphatic capillaries

blunt ended

very simple structure

•endothelial cells + fine reticular fibres of circular orientation •the basal lamina is not developed

Lymphatic vessels and ducts

thin walled tubes

•resemble veins in their structure (intima+media+adventitia) have valves

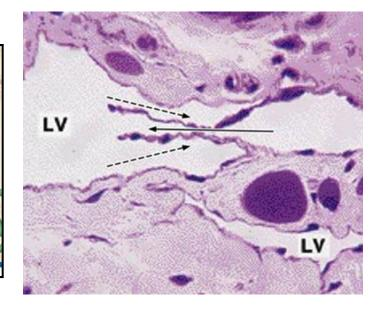

Heart - Anatomy

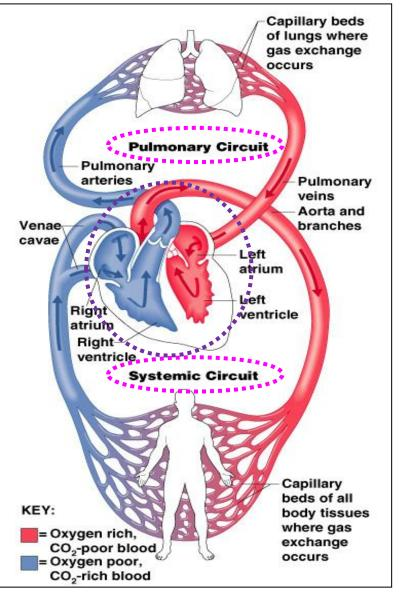

- a hollow organ that contracts rhytmically
- it functions as a pump
- it is composed of two sets of chambers:

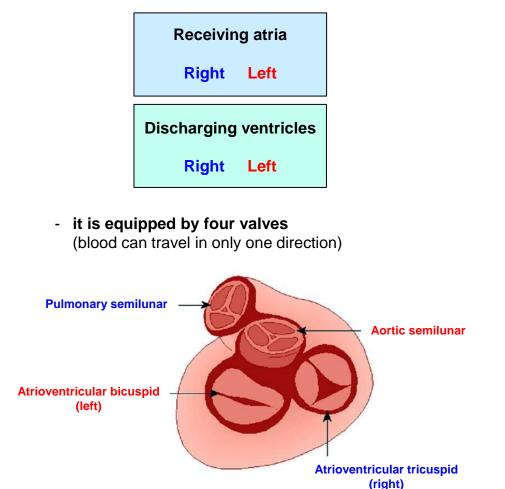

Heart - Wall

inner surface

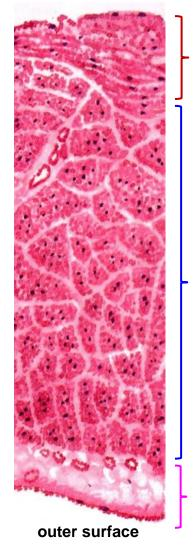

Endocardium endothelium subendothelial layer subendocardial layer Myocardium

Epicardium

- mesothelium
- submesothelial layer

inner surface

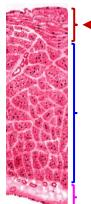

Heart - Endocardium

- is continuous with the tunica intima of the large vessels entering and leaving the heart
- the endocardium of the left half of the heart is not continuous with the one on the right half as it is separated by a heart septum
- valves are derivatives of endocardium

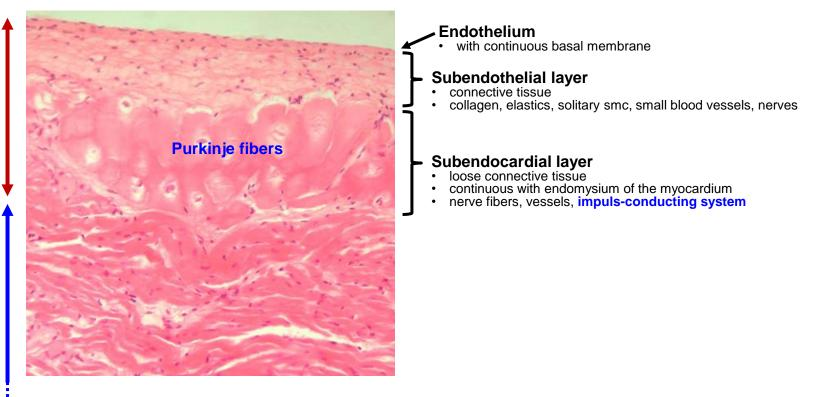

inner surface

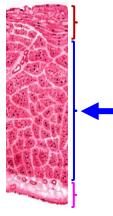

Heart - Myocardium

- its thickness varies in different parts (thickest left ventrikle; thin in atria)
- has rich blood supply (many capillaries)
- has no regenerative capacity
- muscle fibers are arranged circularly around chambers
- masses of connective tissue in between the muscles cardiac skeleton (anuli fibrosi in valves, trigonum, septum membranaceum)

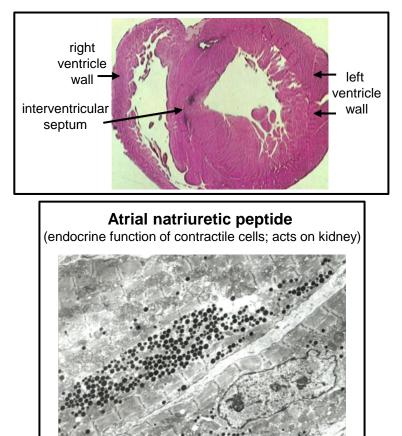

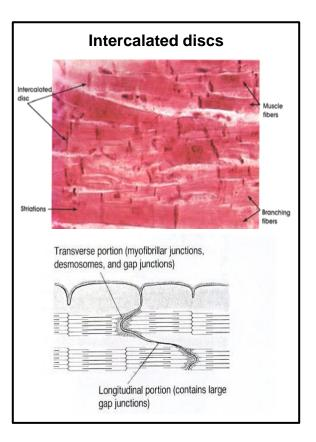

inner surface

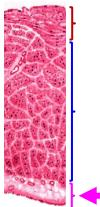

Heart - Epicardium

- represents visceral layer of the pericardium

Pericardium

Fibroserous sac enveloping heart

- mesothelium with basal lamina (faces epicardium)
- fibrous layer (dense connective t. with vessels and nerves)

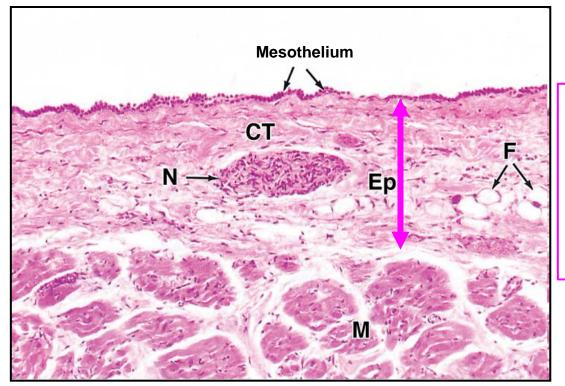

Mesothelium

- simple squamous epithelium
- bas'al lam'ina
- · secretes pericardial fluid

Submesothelial layer

- loose connective tissue
- elastic fibers
- nerves
- blood and lymphatic vessels
- home of coronary vessels
- adipocytes (high in obese individuals)

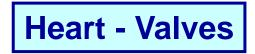

- composed of connective tissue layers covered by endothelium on each side

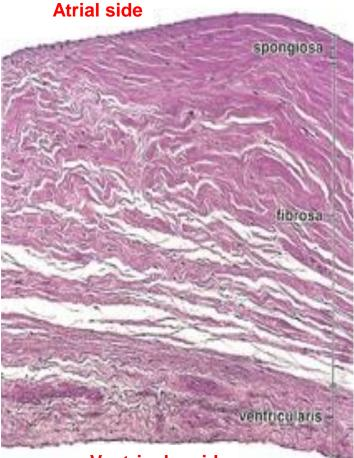

Ventricular side

Spongiosa

loose collagen

Fibrosadense core of connective tissue

Ventricularis
dense connective tissue with many elastic and collagen fibers

Heart – Conducting system

- specially modified cardiac muscle cells (non-contracting, less myofibrils, abundant GA junctions)
- generate and conduct impulses of heart contraction to various parts of myocardium
- assure proper succession of beat of atria and ventricles

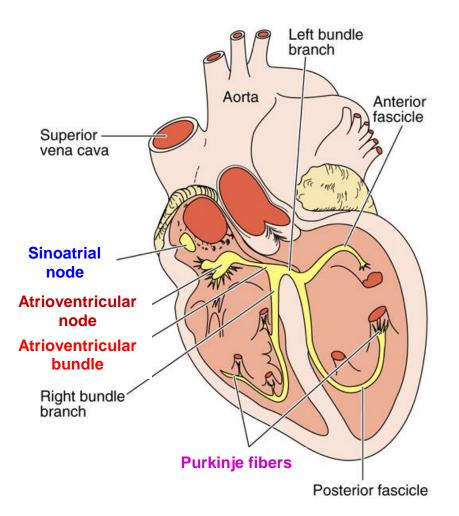

Sinoatrial node (node of Keith-Flack)

- it lies on the medial wall of the right atrium near the entrance of the superior vena cava
- PRIMARY PACEMAKER

Atrioventricular node (node of Ascoff and Tawara)

•it runs on the right side of the interatrial septum •SECONDARY PACEMAKER

Atrioventricular bundle (bundle of Hiss)

• it divides into 2 branches (for the left and right ventricles)

Purkinje fibres

· terminal ramifications of the AV bundle

Heart – Conducting system

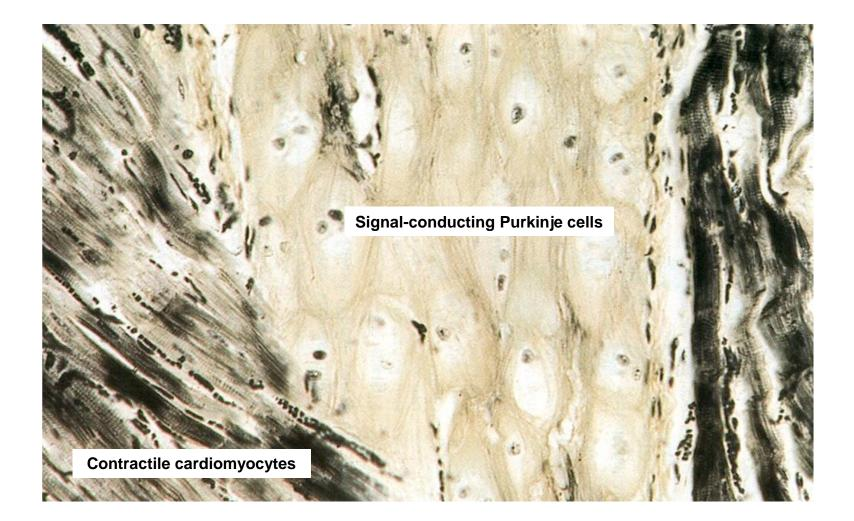

Heart – Coronary circulation

- blood in the heart chambers does not nourish the myocardium
- the heart has its own nourishing circulatory system: Coronary arteries & veins
- 5-7% of blood flows through the coronary arteries
- blood empties into the right atrium via the coronary sinus

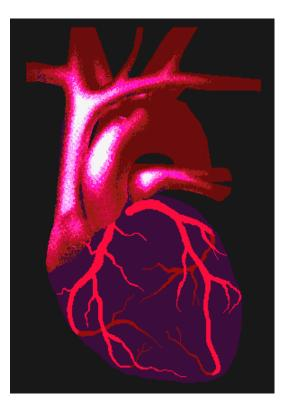

Thank you for your attention !

Questions and comments at: ahampl@med.muni.cz