

Case 3A

Patient male 28, No symptoms, only big lesion in mandibular first molar. The finding in oral cavity can be seen in the picture. Good physical condition. Compliance good, oral hygiene quite good.

Suggest diagnostic steps, therapy



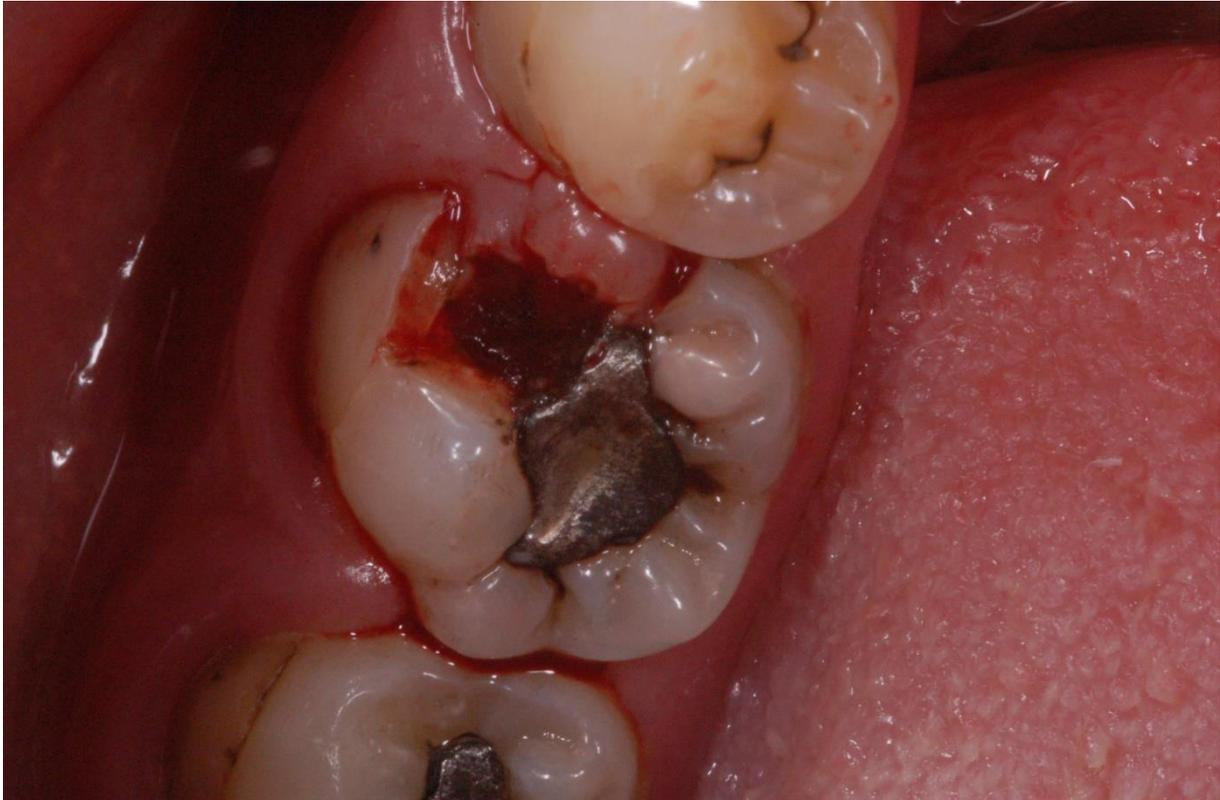

Describe diagnostic steps, suggestion of the treatment (possibilities)