Practice 2

Major salivary glands TMJ, Methods

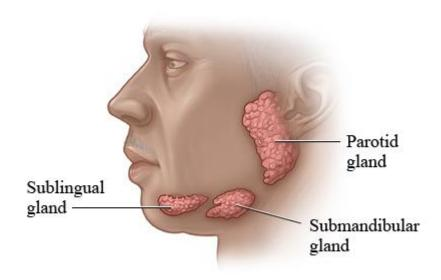

Structure of salivar glands

Ligaments – capsule, septa, connective tissue **Parenchyma** – lobules

- secretory compartments: serous acins, mucinous tubules or tubules with Gianuzzi lunules
- ducts: intercalated and striated ducts (interlobular and main in v septa between lobules)

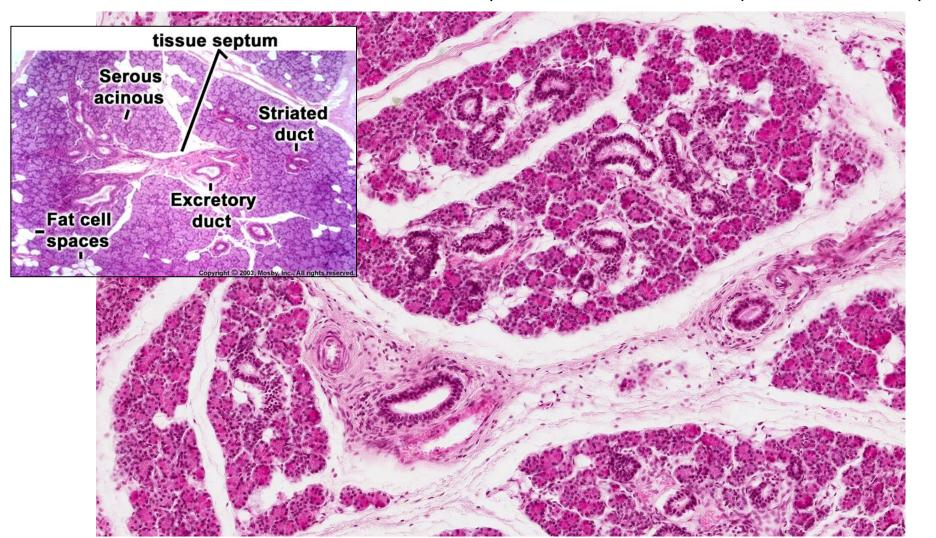

Serous acini BM, myoepithelial and serous cells

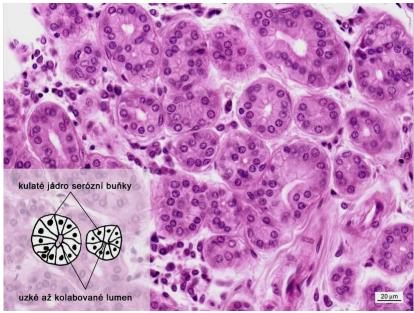

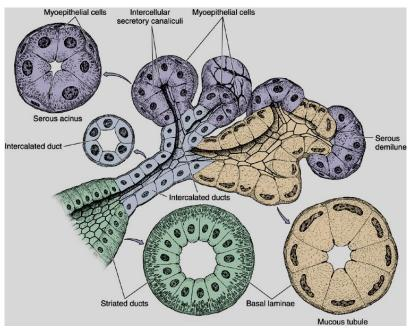

Mucinous tubules BM, myoepithelial and mucinous cells

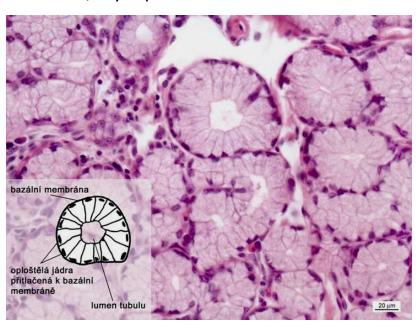

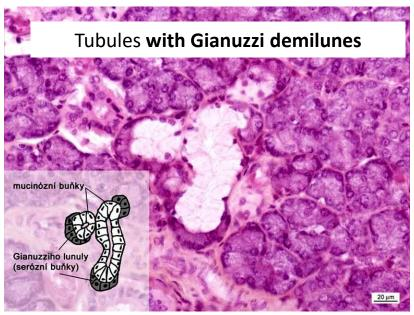

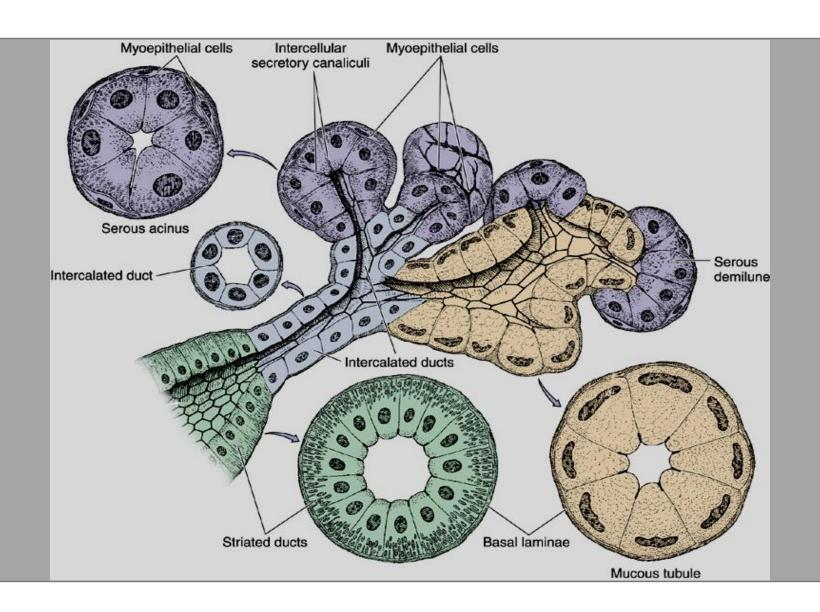

Myoepithelial cells

- Contraction
- Desmosomes
- Vegetative control

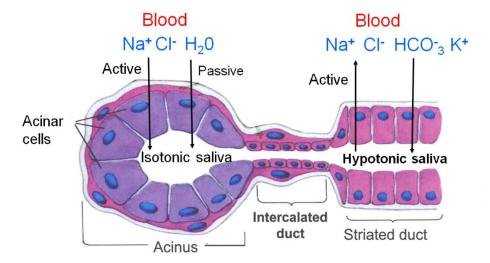

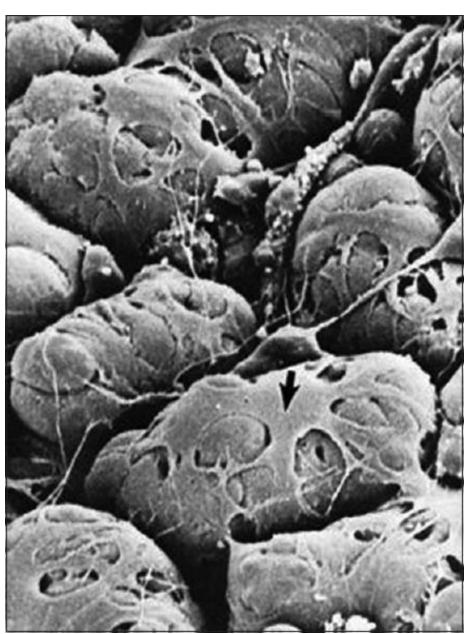

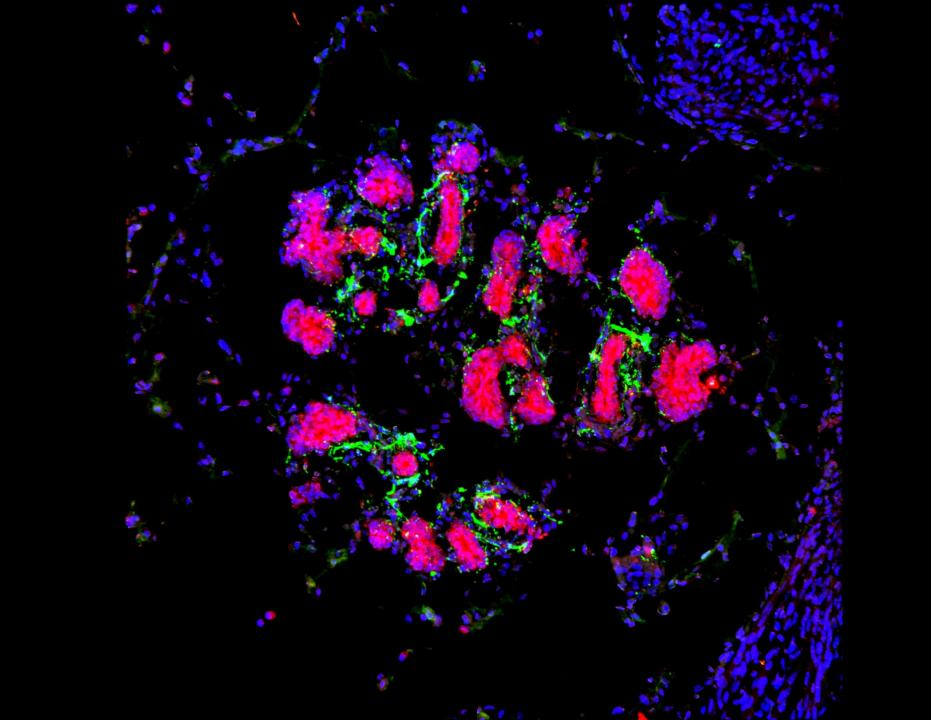

Salivary ducts types

- Intercelual (they do not have their own wall, intercellular space)
- Intercalated (simple squamous ep., only serous and mixed glands)
- Striated (simple cuboidal/low columnar ep.; basal labyrinth → striation)
- Interlobular (simple stratified columnar ep., in septs)
- Main (stratified columnar ep.)

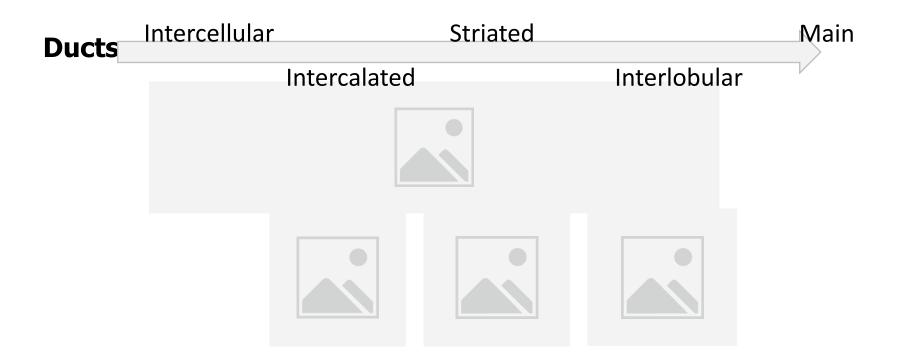

Intercalated ducts

Narrow and thin-walled channel, collapsed on slides

Wall: basal membrame, myoepithelial cells and simple squamouse to low cubic ep.

Numerous in serous type of glands

(cells of intercalated ducts secrete to saliva macromolecular substances: lysozym + lactoferin)

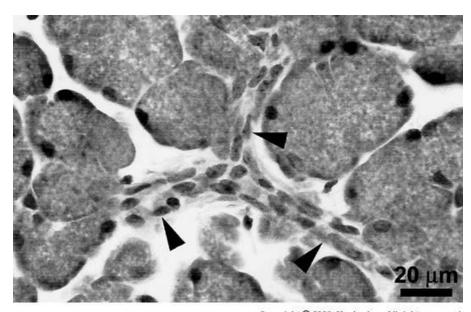



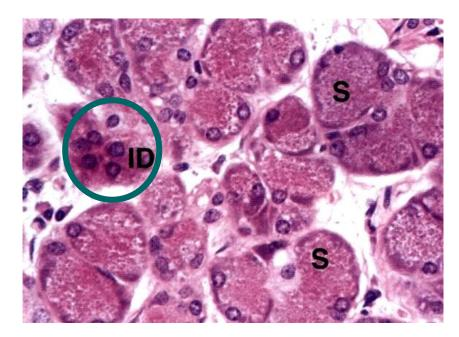

Striated ducts

Wider than the intercalated ducts (easy to find), usually in the middle of lobe **Wall**: Basal membrane and simple cuboidal/low columnar ep.

Microvilli on apexes and an bases characteristic striation (basolateral labyrinth)
In the cytoplasm of cytokeratin filaments

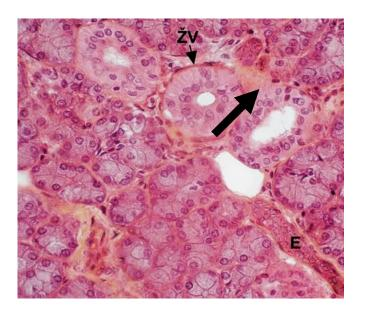

The cells of striated ducts regulate the content of water and electrolytes (Na+, K+, Cl-, Ca2+, Mg2+, HCO3-) in the secretion.

Resorption of Na+, and Cl-Secretion of K+ and HCO3nerve control

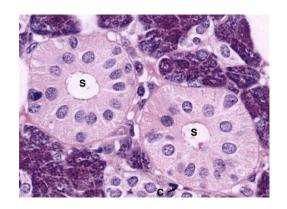

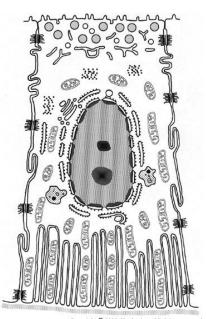

Copyright © 2003, Mosby, Inc., All rights reserv

Striated duct – basal labyrinth

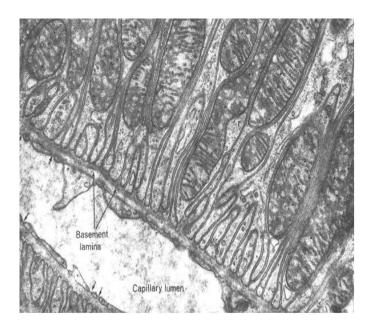

Base of epithelial cell:

Invagintion of cytoplasmic membrane, numerous mitochondria

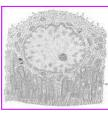

Epithelial cell

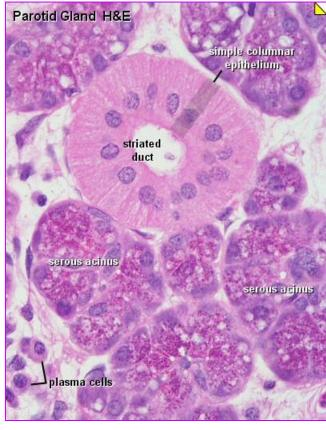

Interlobular and main ducts

Interlobular ducts

Located in fibrous septae between the lobes (columnar or stratified columnar epithelium)

They are formed by the **connection of several striated ducts**

Lined by a **high single-layer columnar** and in the terminal sections also **a stratified columnar** epithelium

Main ducts

Stratified columnar ep. with goblet cells

Ductus parotideus Ductus submandibularis Ductus sublinguales (major et minores)

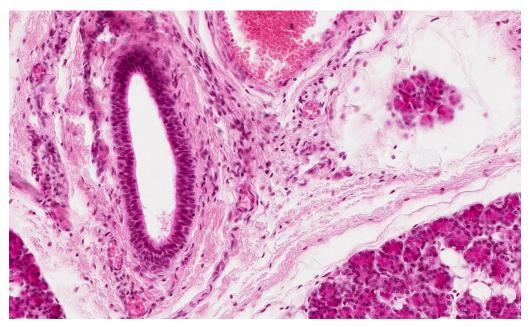

Main ducts

Stratified columnar ep.

In epithelium **Goblet cells**

Wall supported by the dense collagenous connective tissue and smooth muscle cells

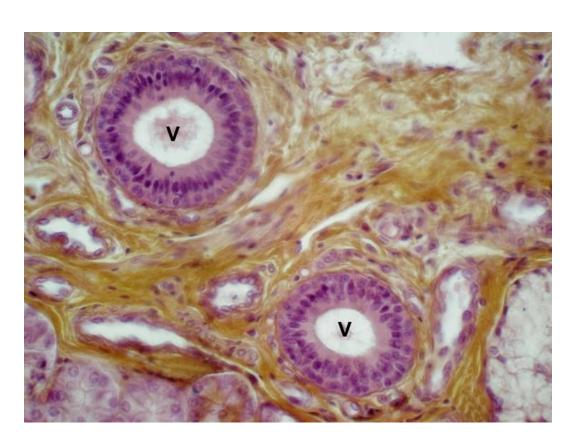

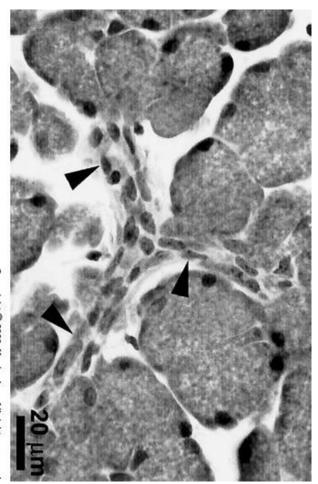

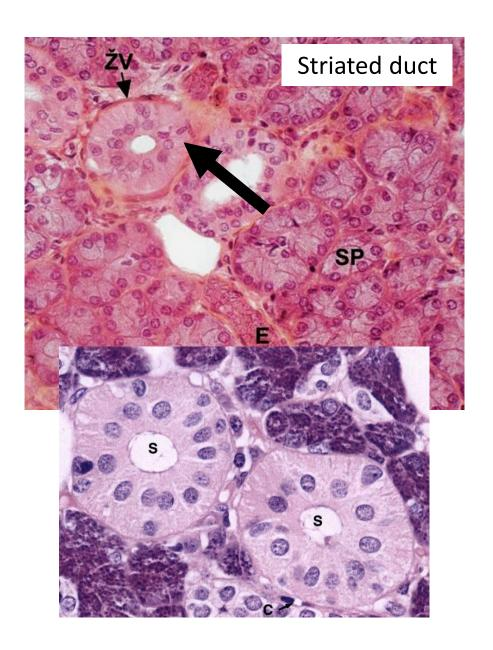

Copyright © 2003, Mosby, Inc., All rights reserved

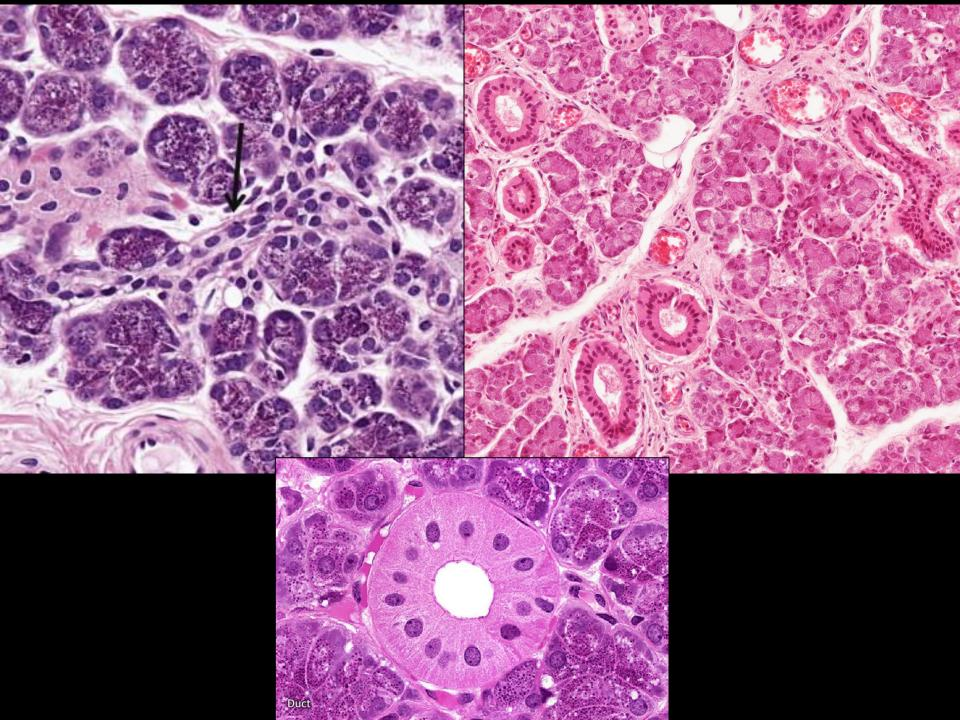

Sialendescopy

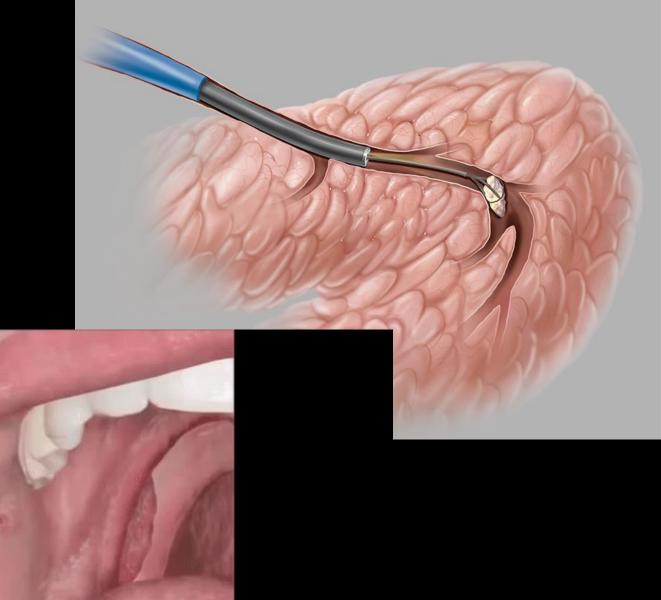

To help treat this problem obstructive stones can be removed from the parotid salivary duct. A miniature endoscope is introduced through the duct to locate the stone or stones in a procedure called sialendoscopy.

Glandula parotis

- SEROUS gland
- 14 28 g
- capsule, septs and lobules
- Serous acini, ducts: **long** intercalated ducts, **numerous** of striated ducts
- ductus parotideus (Stenoni) 2. upper molar (Steno/Stensen, Niels)
- adipocytes

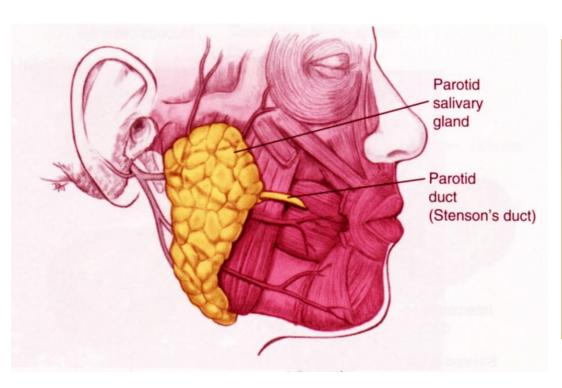

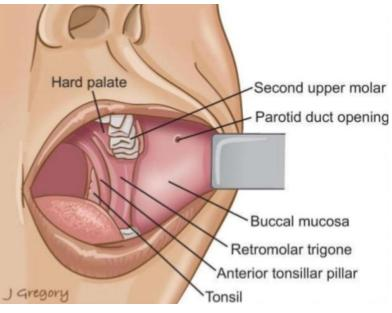

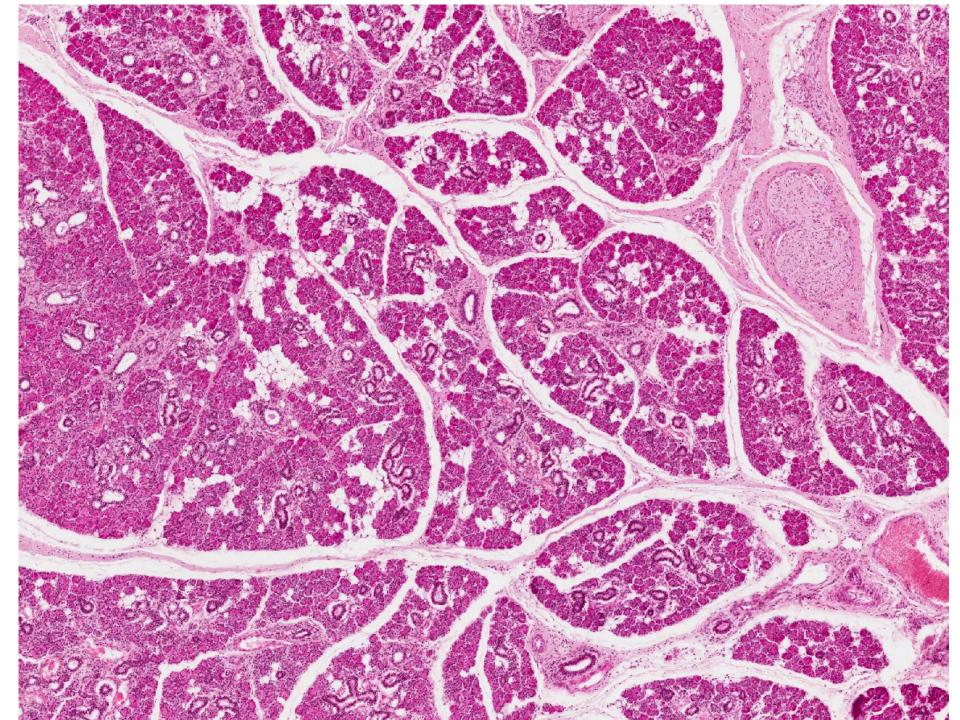

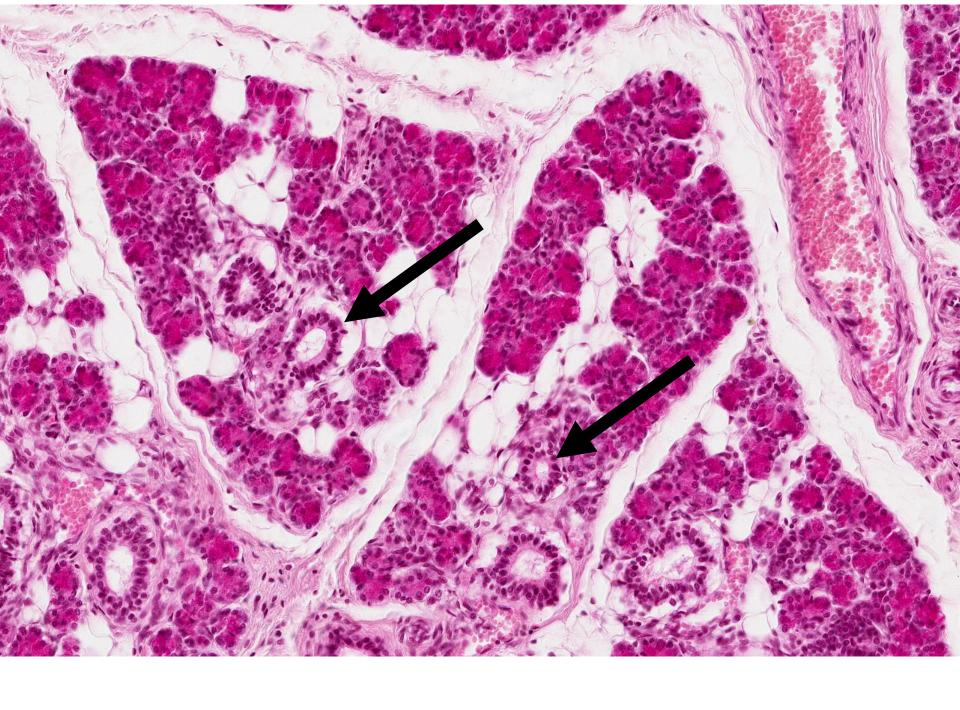

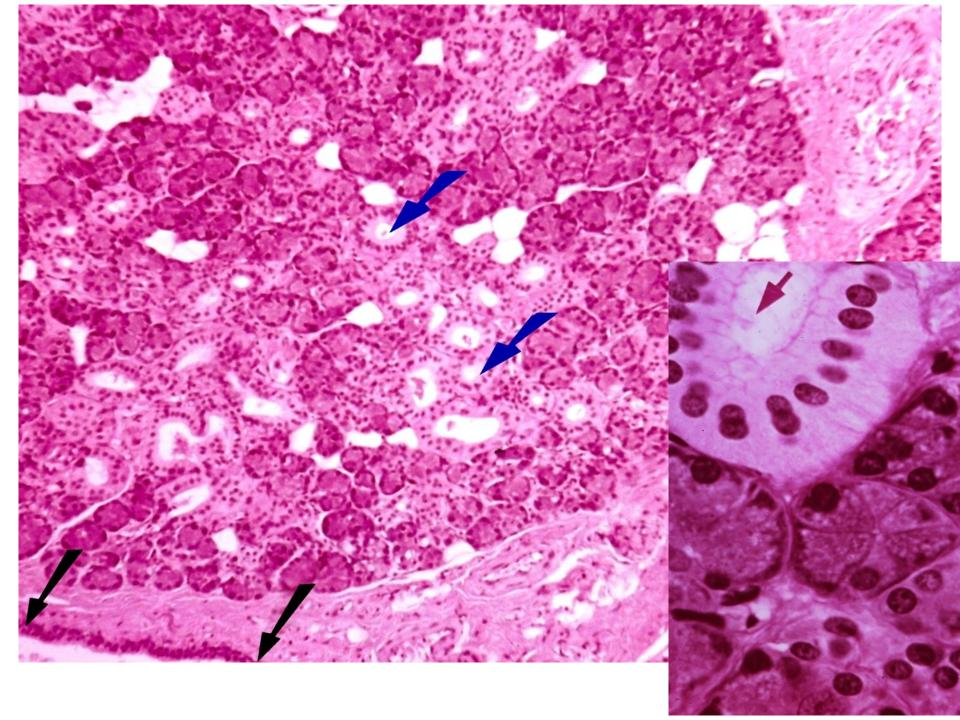

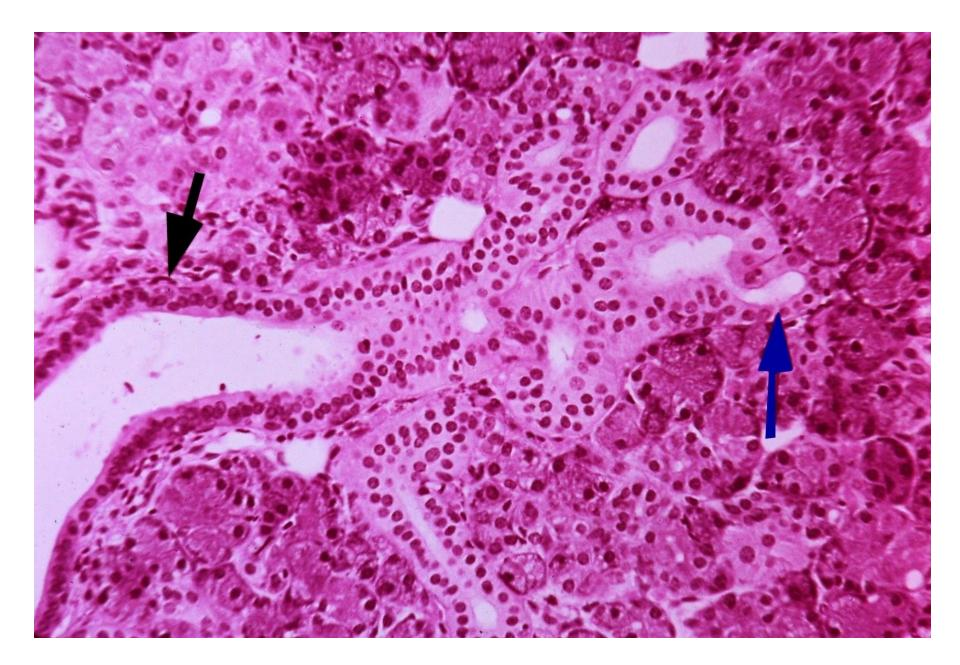

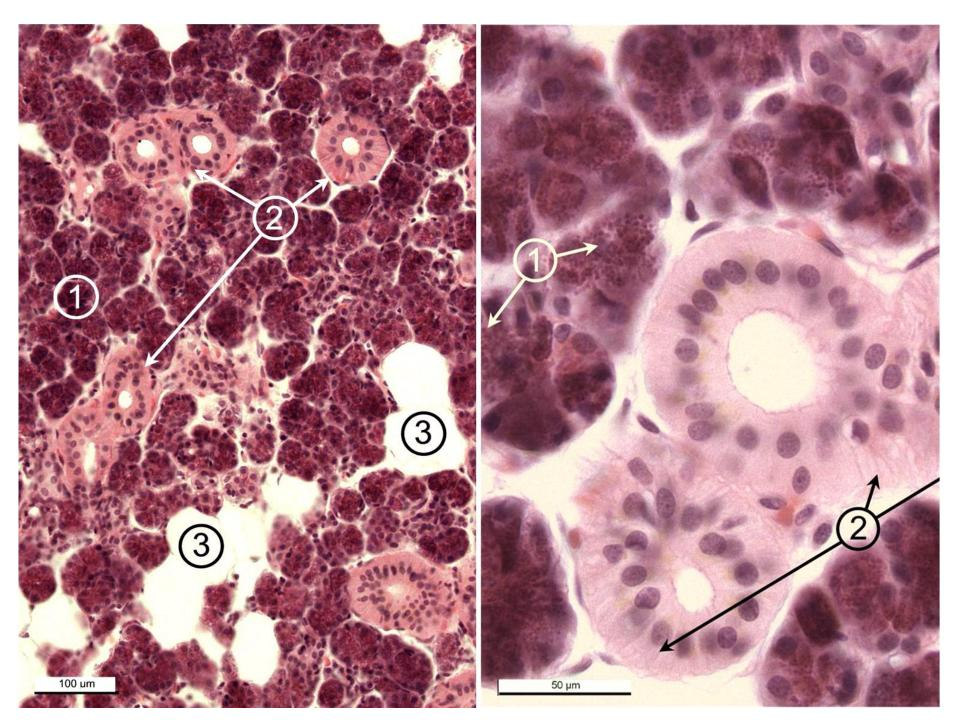

Glandula submandibularis

- MIXED tuboalveolar gland, predominantly SEROUS
- 10-15 g
- serous acini 80 %, rest are mucinous tubules with **Gianuzzi demilunes**
- intercalated and striated ducts
- ductus submandibularis (Whartoni) frenulum linguae

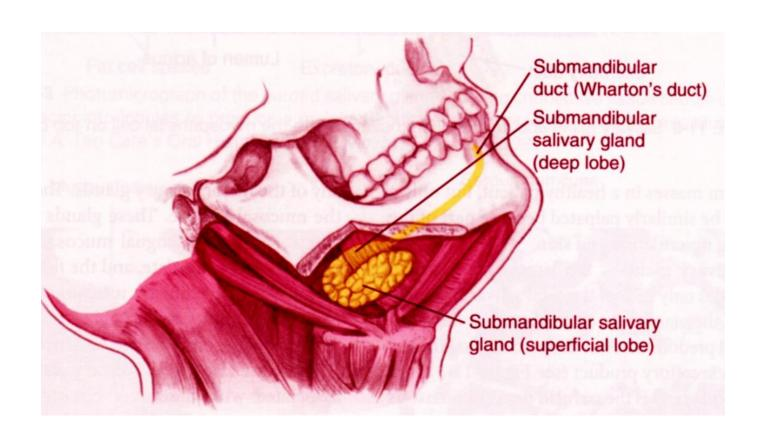

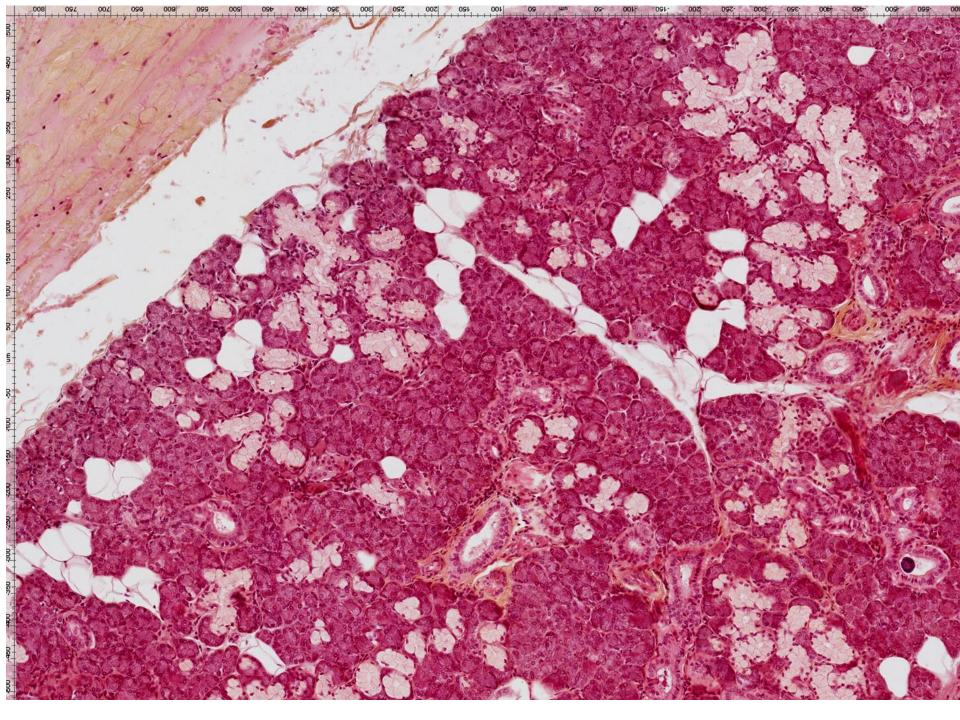

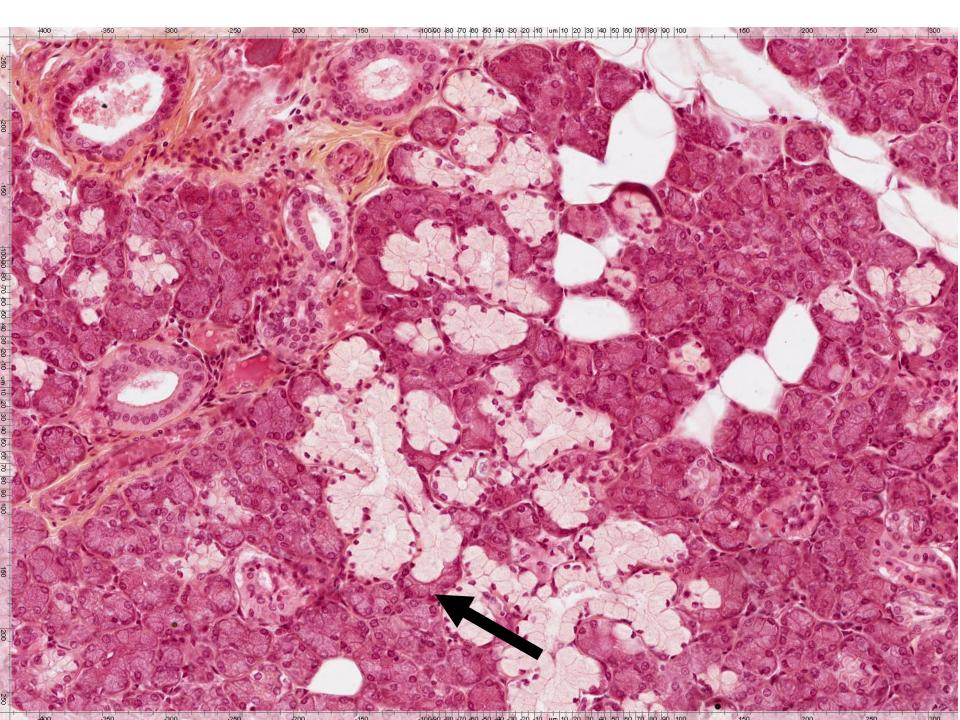

Glandula sublingualis

- MIXED tuboalveolar gland, predominantly MUCOUS
- 2g
- located on the floor of the mouth on mylohyoid muscle near the midline
- Mucinous tubules, serous acini are rare, instead of them: Gianuzzi demilunes
- Intercalated ducts are missing, striated ducta are present, but are reduced in number and short
- ductus sublingualis major (Bartholini)
- ductus sublinguales minores (Rivini) along the crest of the plica sublingualis

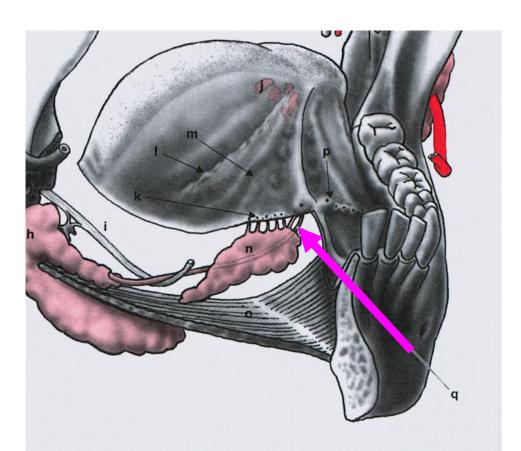

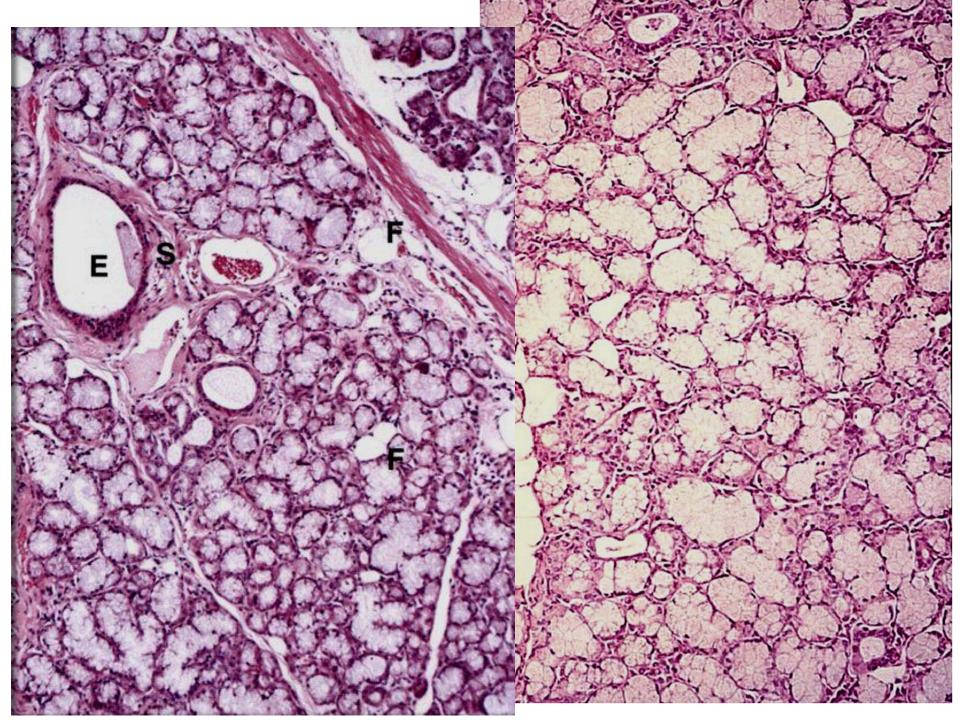

gl. sublingualis

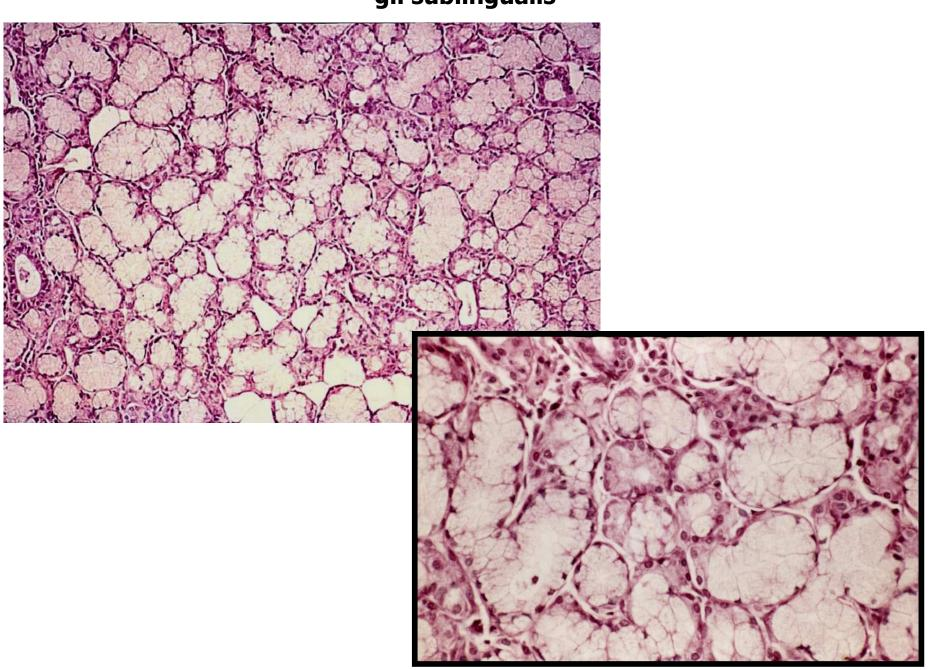

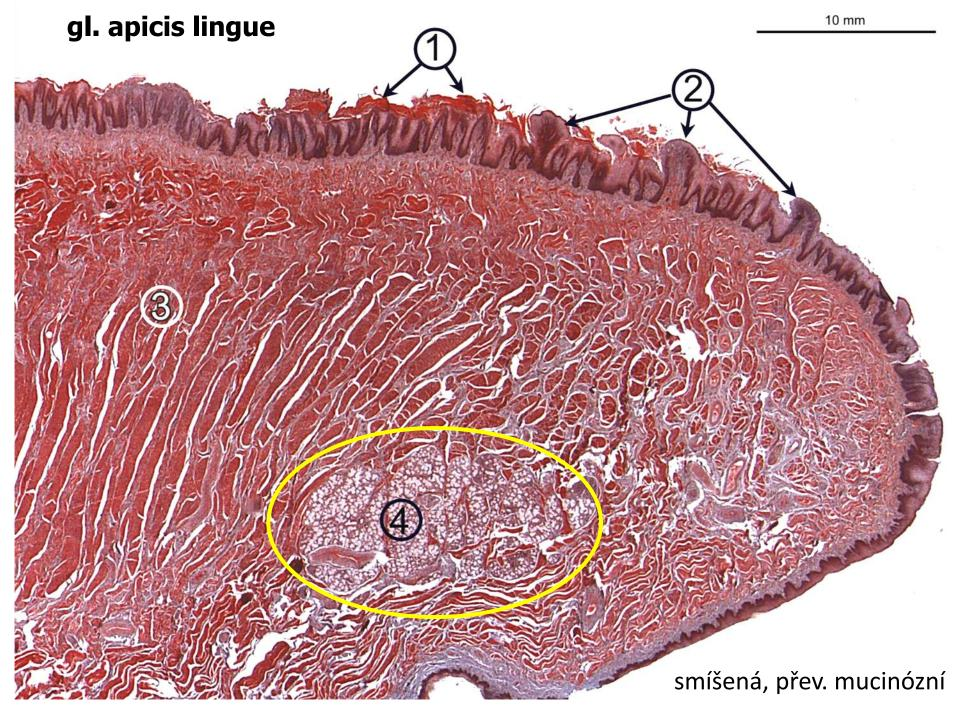

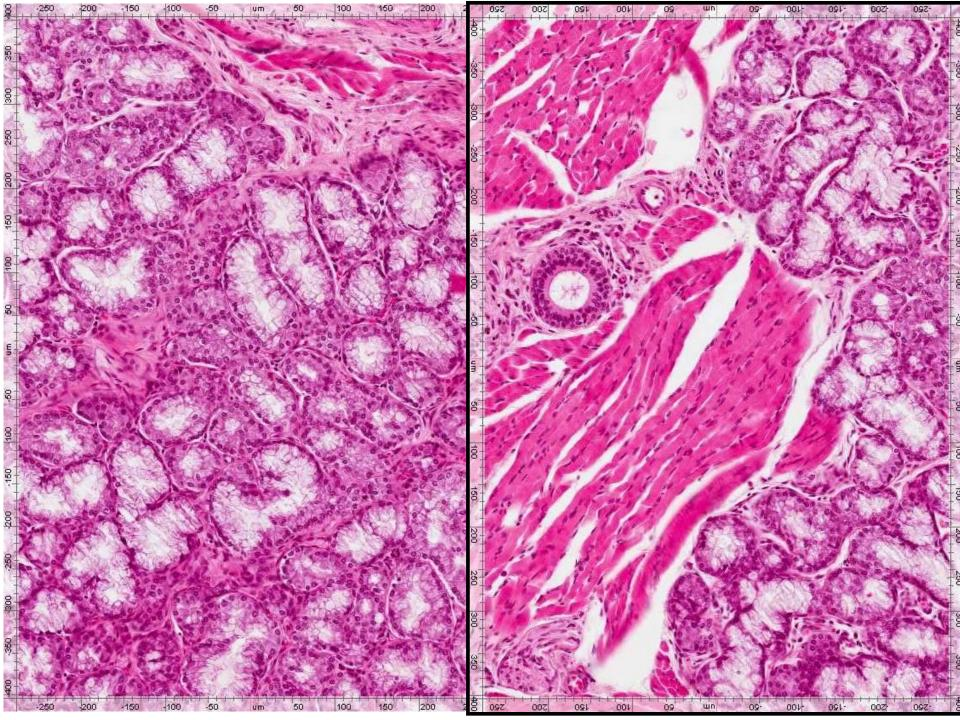

Location		Name	Туре	Size
Lips		gll. labiales sup. et inf.	mixed, pred. mucinous	minor
Cheeks		gll. buccales	mixed, pred. mucinous	minor
		gll. molares (retromolares)	mixed, pred. mucinous	minor
		GL. PAROTIS	serous	MAJOR
	hard	gll. palatinae (glandular zone)	mucinous	minor
Palate	soft	gll. palatinae	mucinous	minor
	Apex	gl. apicis lingue (Blandini-Nuhni)	mixed, pred. mucinous	minor/ major
Tongue	Terminal sulcus	gll. Ebner's (gll. papillae vallatae)	serous	minor
	Base	gll. Weber's (gll. linguales post.)	mucinous	minor
Floor of the mouth		GL. SUBMANDIBULARIS	mixed, pred. serous	MAJOR
		GL. SUBLINGUALIS	mixed, pred. mucinous	MAJOR

Comparison of the hard tooth tissues (and lamellar bone)

	Enamel	Dentin	Cementum	Lamellar bone
Colour	White (to light blue)	Ivory	Brown-yellow	Brown-yellow
Inorganic (%)	96 (86)	70 (45)	61 (33)	45 (23)
Organic (%)	1 (2)	20 (30)	27 (31)	30 (37)
H ₂ 0 (%)	3 (11)	10 (25)	12 (36)	25 (40)
Collagen fibres	NO	YES (perpendicular to the dentinal tubules)	YES (in all directions)	YES (same direction in lamellas)
Cells	Ameloblasts (missing in adults)	Odontoblasts (on the pulpal side of dentin)	Cementoblasts (cementocytes)	Osteoblasts (osteocytes)
Blood vessels	NO	NO	NO	YES (in Haversian canals)
Nerves	NO	YES (on entry of dentinal tubules)	NO	YES (in Haversian canals)

Procedures used to study the microscopic structure of teeth

2 basic methods of hard tissue processing are used in **light microscopy**:

- 1. Ground sections
- 2. Decalcified samples (and staining)

1. Ground sections

50 - 70 μm discs made by grinding



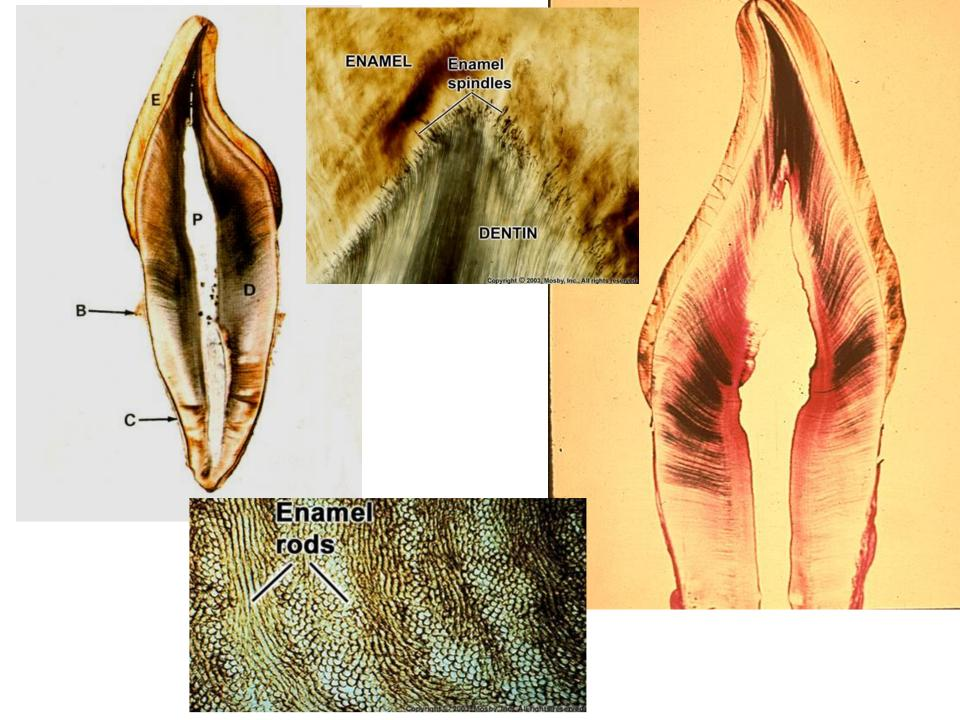



2. Stained sections of decalcified tooth

Long preparation: decalcification of the tooth, embedding, staining

Decalcification: dacalcification agents convert insoluble calcium salts (phosphate and carbonate) to water-soluble salts. The time required for descaling depends on the size of the object and the type of decalcifying fluid: **from several days to weeks and months**

Decalcification agents:

- > Acids (e.g. 5% nitric acid, 5% trichloroacetic acid and 22-23% formic acid) 1 week
- Chelating agents EDTA: 4 weeks 3 months
 preserves well the structure of the tissue and enable the staining

Embedding – paraffin, resins

Sectioning – cryotome, microtome (decalcified); staining

Stained slice of dacalcified tooth

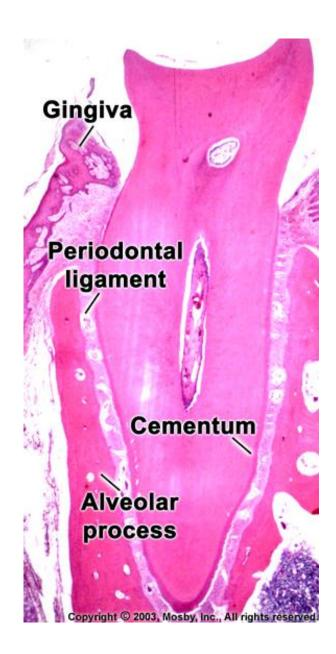

Soft tissues are not preserved on ground sections

Enamel is missing on decalcified teeth

Tooth - root

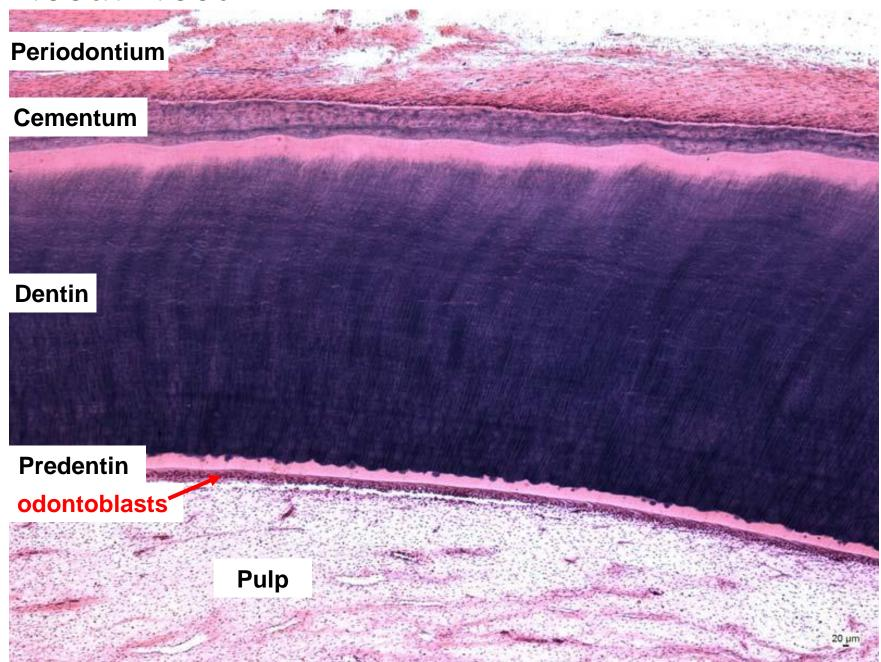

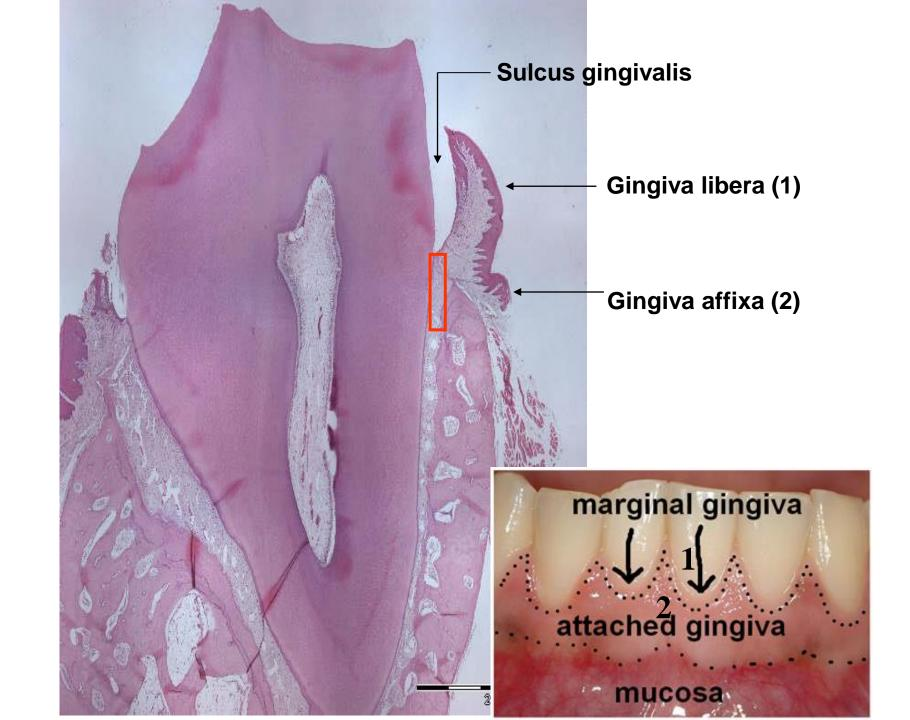



Dentin, SEM, 1 500x



Dentin, SEM, 1 500x

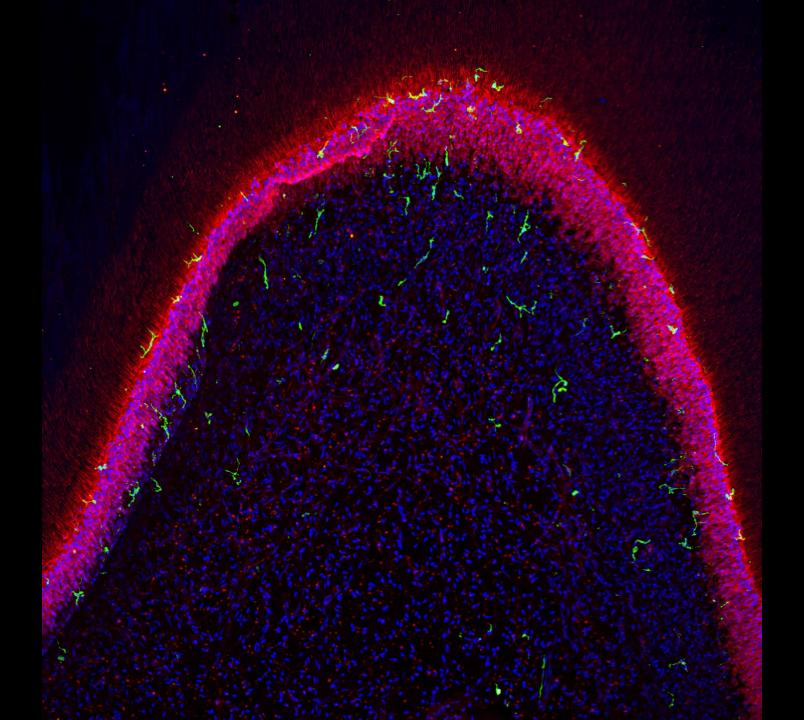

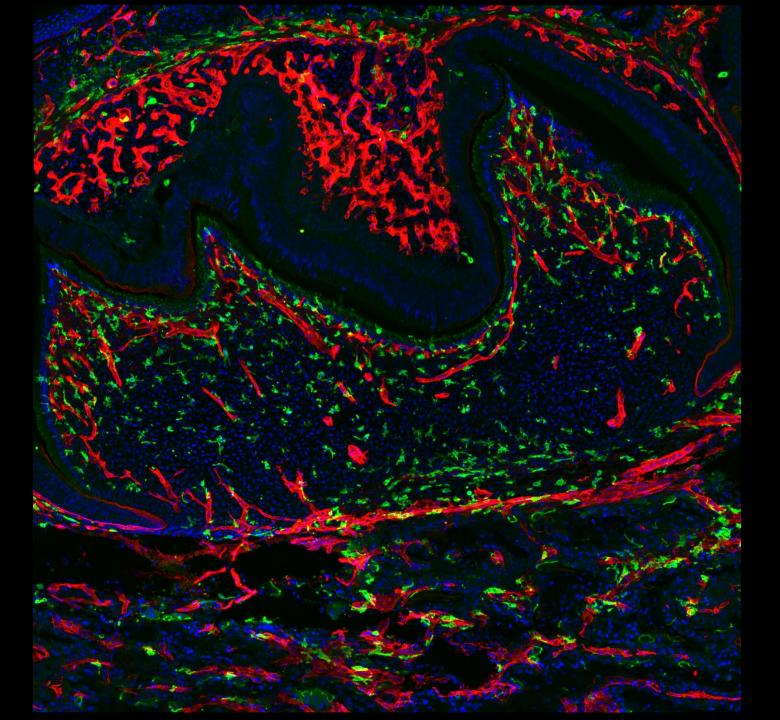

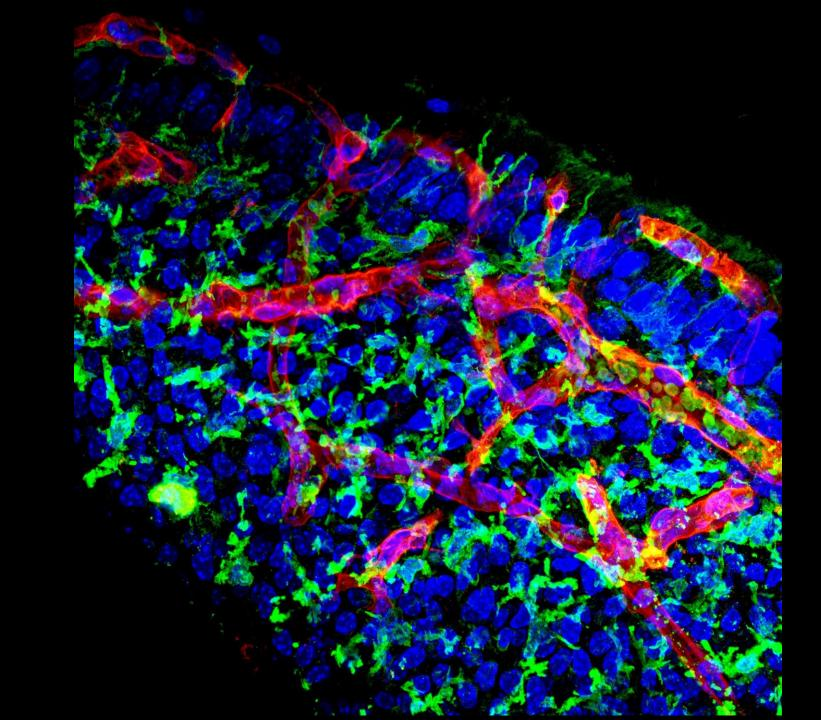

Samples

gl. parotisgl. submandibularisgl. sublingualis10

gl. apicis linguae 2

Lokalizace		Název	Тур	Velikost
Rty		gll. labiales sup. et inf.	smíšené, přev. mucinózní	malé
Tváře		gll. buccales	smíšené, přev. mucinózní	malé
		gll. molares (retromolares)	smíšené, přev. mucinózní	malé
		GL. PAROTIS	serózní	VELKÁ
Patro	tvrdé	gll. Palatinae (žlázová zóna)	mucinózní	malé
	měkké	gll. palatinae	mucinózní	malé
Jazyk		gl. apicis lingue (Blandini-Nuhni)	smíšená, přev. mucinózní	malá/ velká
		žlázky Ebnerovy (gll. papillae vallatae)	serózní	malé
		žlázky Weberovy (gll. linguales post.)	mucinózní	malé
Dno dutiny ústní		GL. SUBMANDIBULARIS	smíšená, přev. serózní	VELKÁ
		GL. SUBLINGUALIS	smíšená, přev. mucinózní	VELKÁ