

Pharyngeal arches
Tongue and Salivary glands development

Permanent dentition
Defects

May 2024

Pharyngeal arches

<https://www.youtube.com/watch?v=oP1-ejJdZyc>

Pharyngeal arches

Phylogenetically conserved organ, serves as a carrier for gills (**which work as a respiratory organ**)

First appears in sharks, around the pharyngeal gut

In vertebrates, transforms and forms the basis of important organs - **branchiogenic organs**



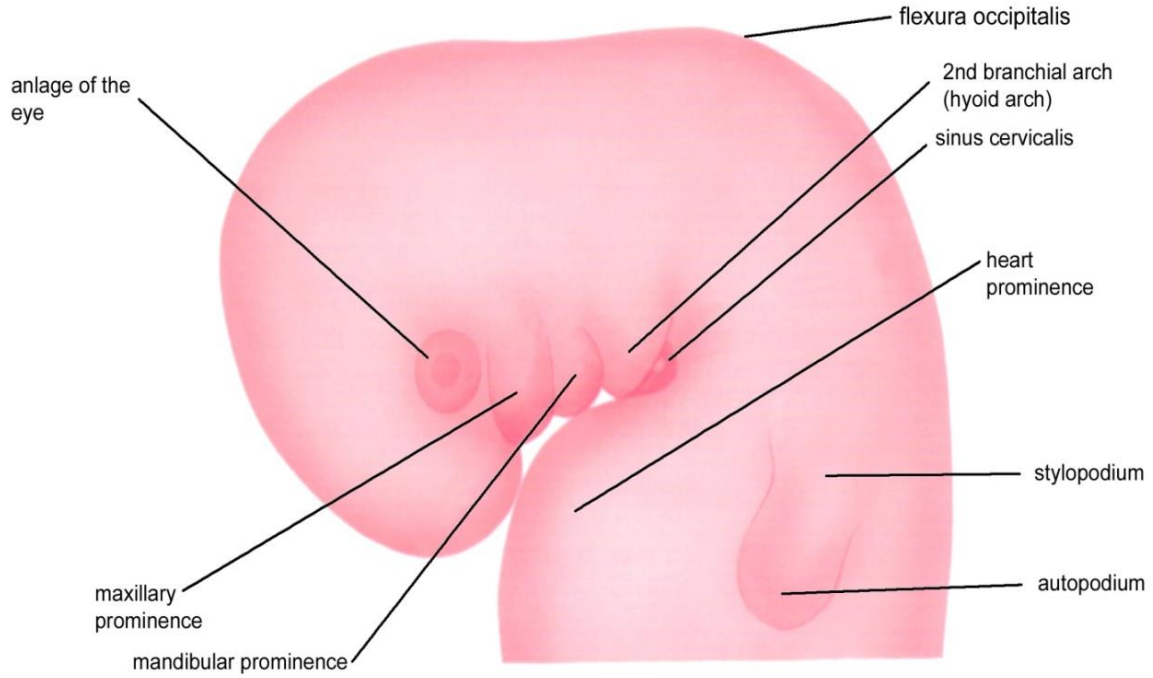

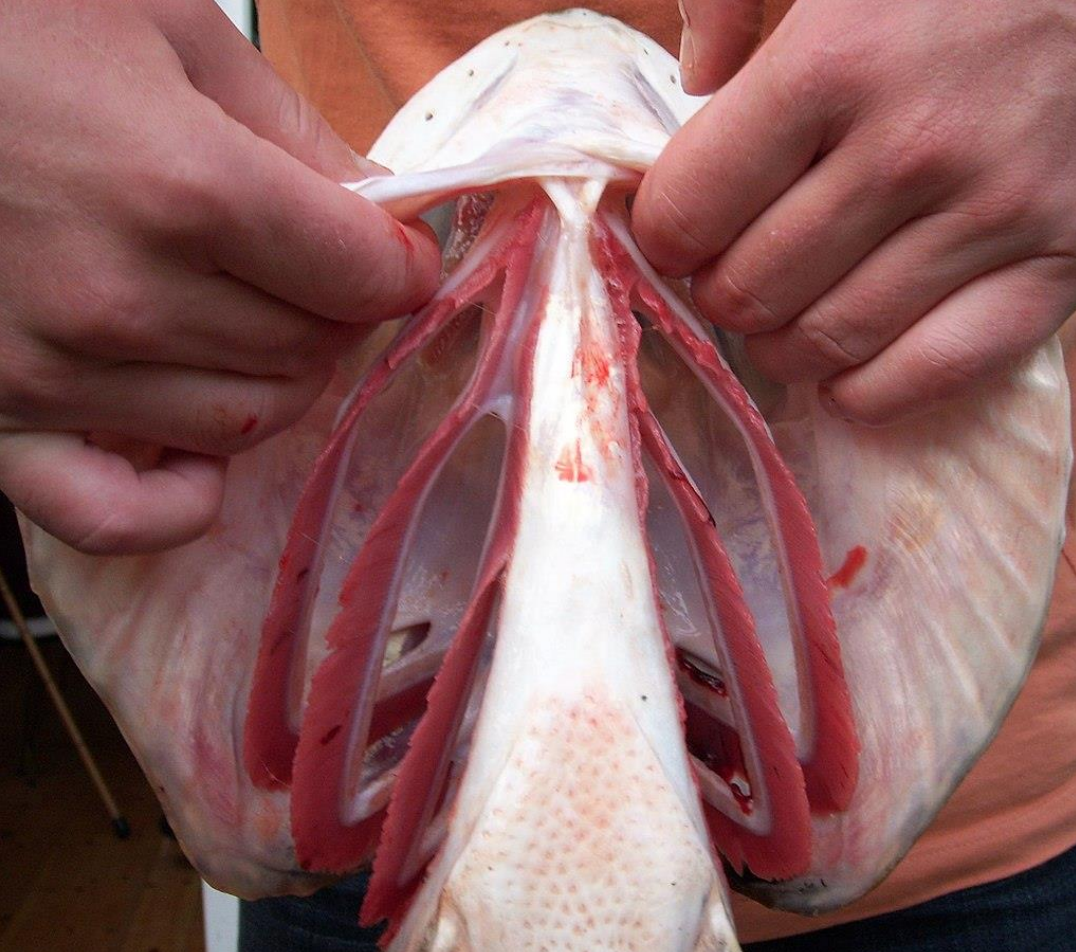

Pharyngeal arches

The pharyngeal apparatus starts to develop in human embryos in the neck region behind the frontal (frontonasal) prominence in the second half of the 4th week

Pharyngeal arches

Pharyngeal pouches (entodermal)

Pharyngeal clefts (grooves) (ectodermal)

Membranae obturantes

All structures are paired

6

5

4

4



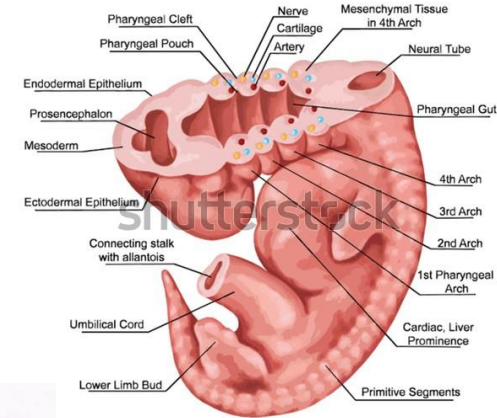

www.shutterstock.com · 180856136



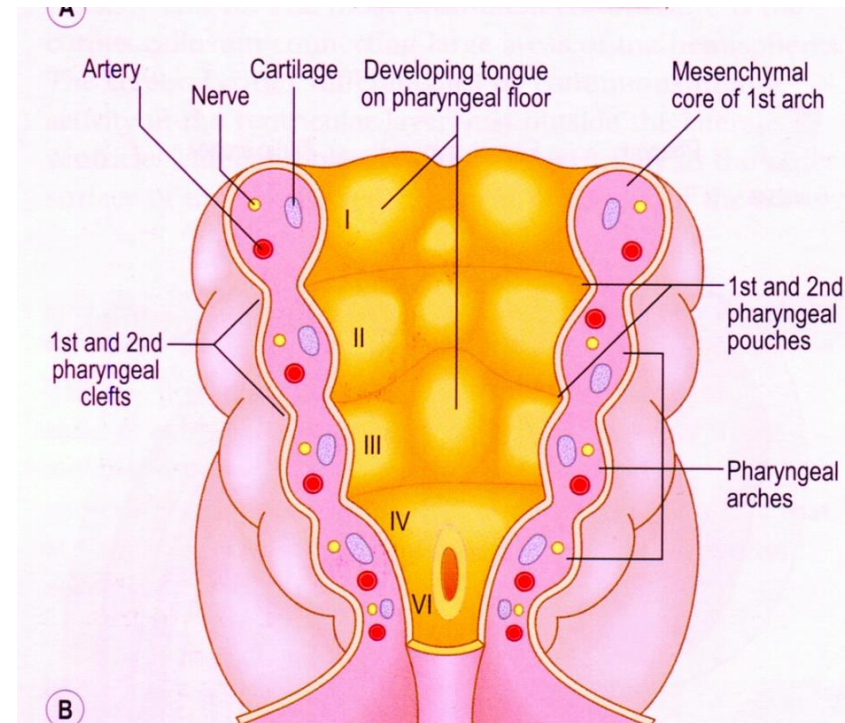

Derivates of pharyngeal folds	Arch number	Aortic arch	Cranial nerve	Examples of branchiomeric muscles	Skeletal derivates	Derivates of pharyngeal pouch
external auditory meatus	I mandibular	maxillary artery	V trigeminal	muscles of mastication etc.	malleus, incus spheno-mandibular lig. Meckel cart.	I middle ear auditory tube
	II hyoid	hyoid, stapedia artery	VII facial	muscles of facial expression etc.	stapes, styl. proc., stylohyoid lig., part of hyoid cart.	II supra-tonsillar fossa
neck	III	internal carotid artery	IX glosso-pharyng.	m. stylopharyngeus	parts of hyoid cart.	III thymus, parathyr. gland
	IV	right subclavian artery, aorta	X vagus	pharyngeal and laryngeal musculature	laryngeal cart.	IV thymus, parathyr. gland, ultimobranch. body

Pharyngeal (branchial) arches (6)

The first four - cause an obvious segmented structure of the neck (5th and 6th are rudimentary)

Cells of the **mesencephalic and rhombencephalic part of neural crest migrate** into the paraaxial mesoderm of the first cervical somites and contribute to formation on arches and subsequently organs

The formation of pharyngeal arches is controlled by the endoderm of the pharyngeal arches



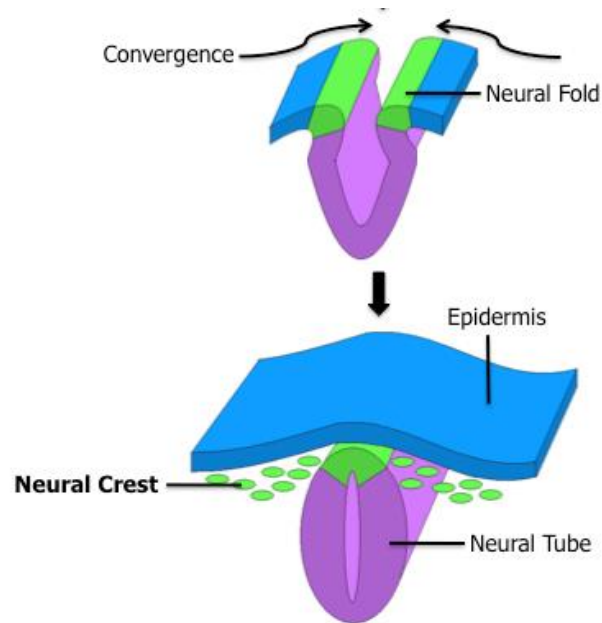

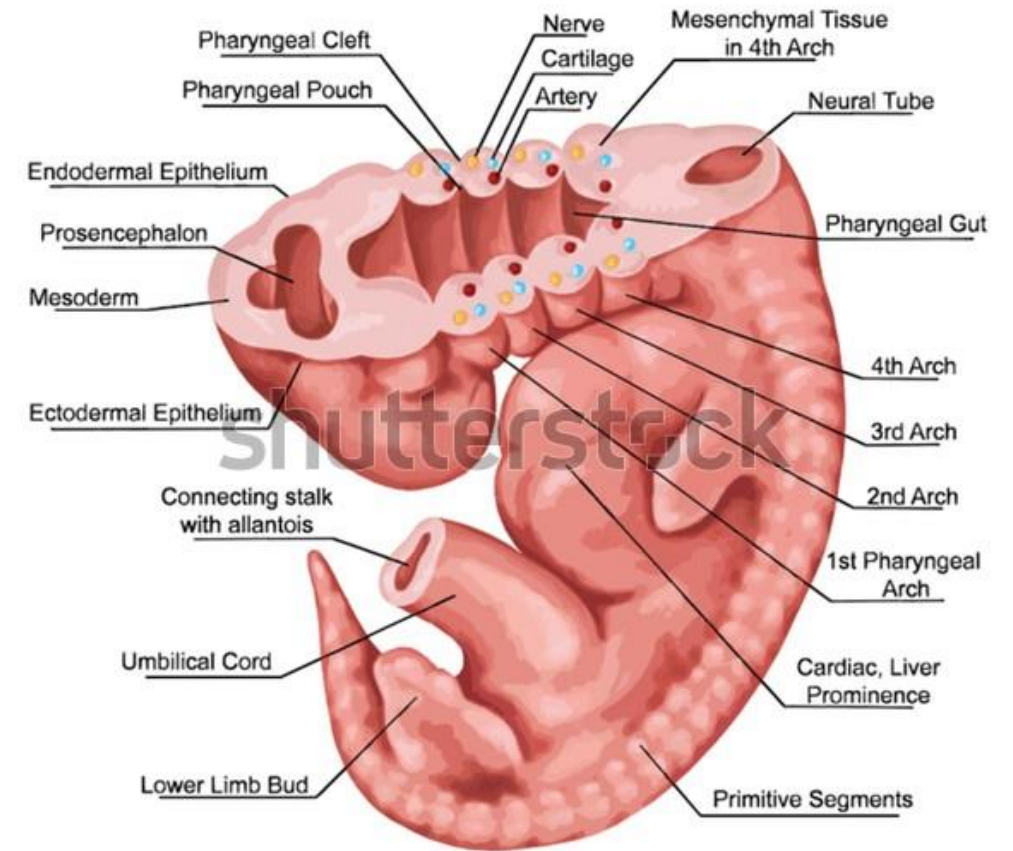

www.shutterstock.com · 180856136

Ectomesenchymal derivatives: ligaments, cartilages, bones

Paraaxial mesoderm derivatives: muscles of pharyngeal arches and branchial arteries

Migration of neural crest (ectomesenchyme) in several migratory pathways

Controlled by **Hox genes** which regulate expression of transcription factors with effector function

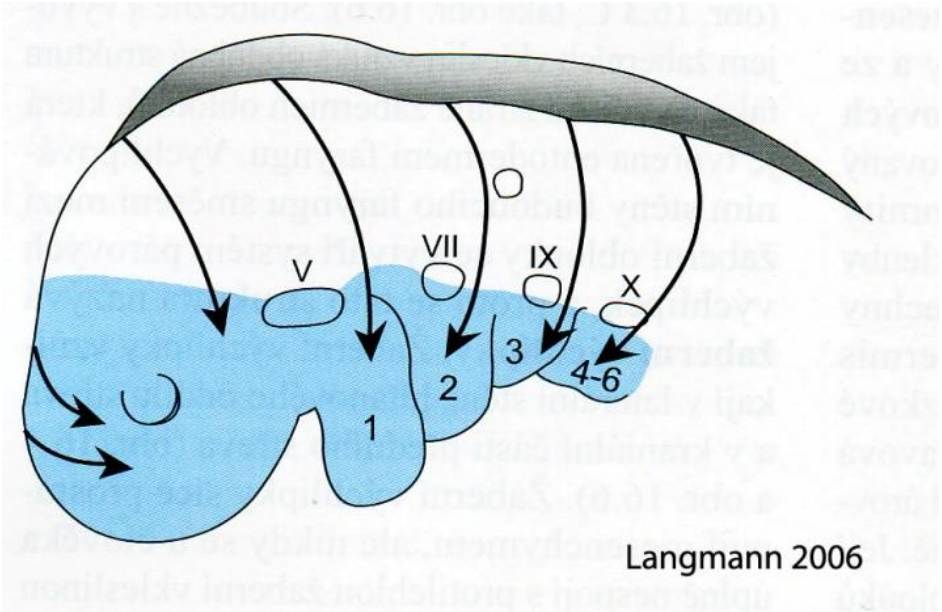

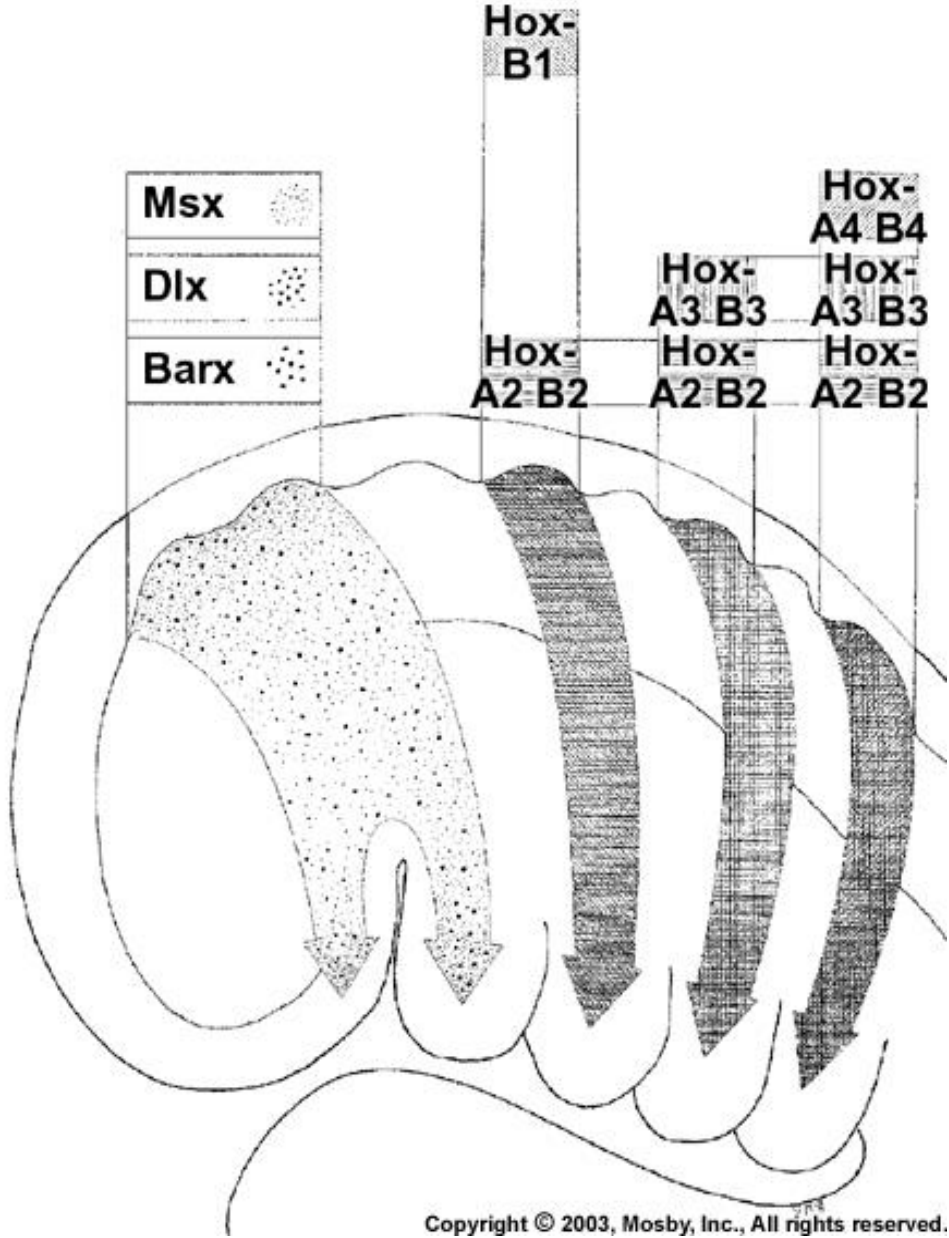

Pharyngeal pouches - 5

The first starts to develop on the stage of 5 somites

The 5th is rudimentary and develops as a part of the fourth pouch at end of the 1st month

Endodermal origin



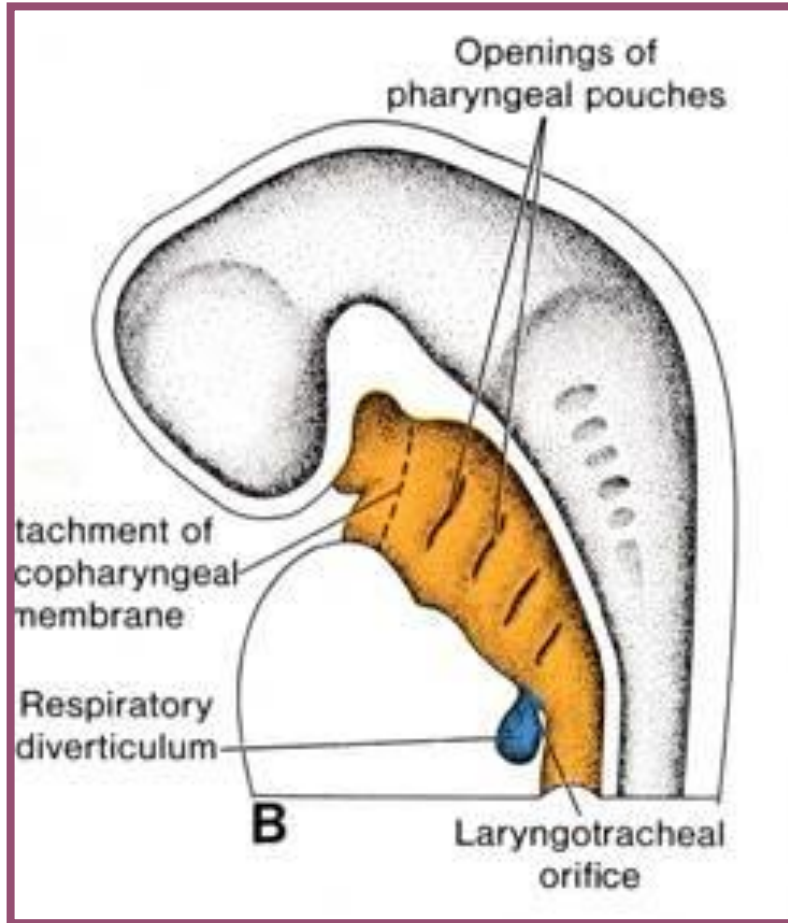

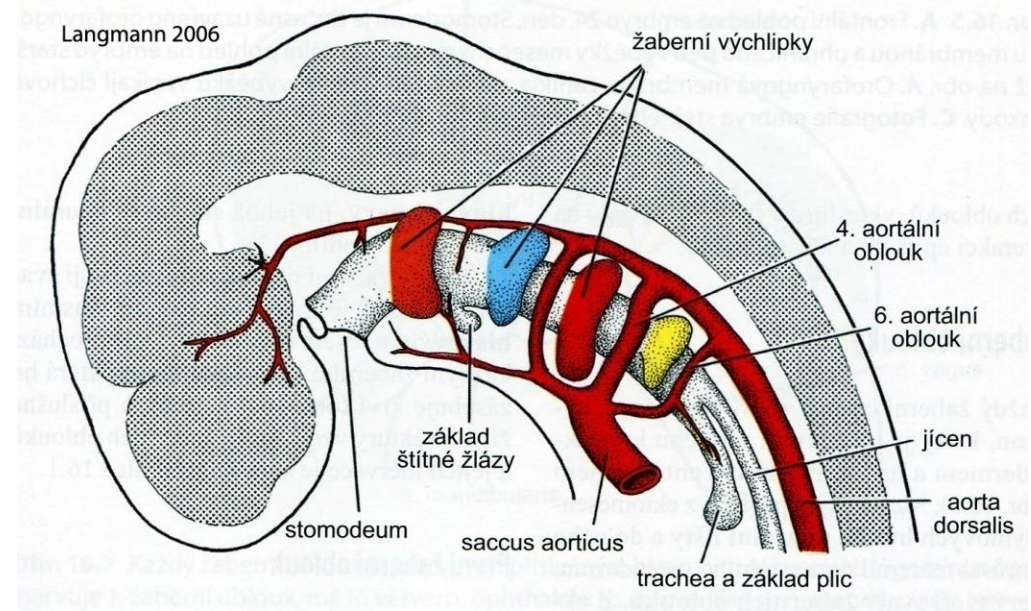

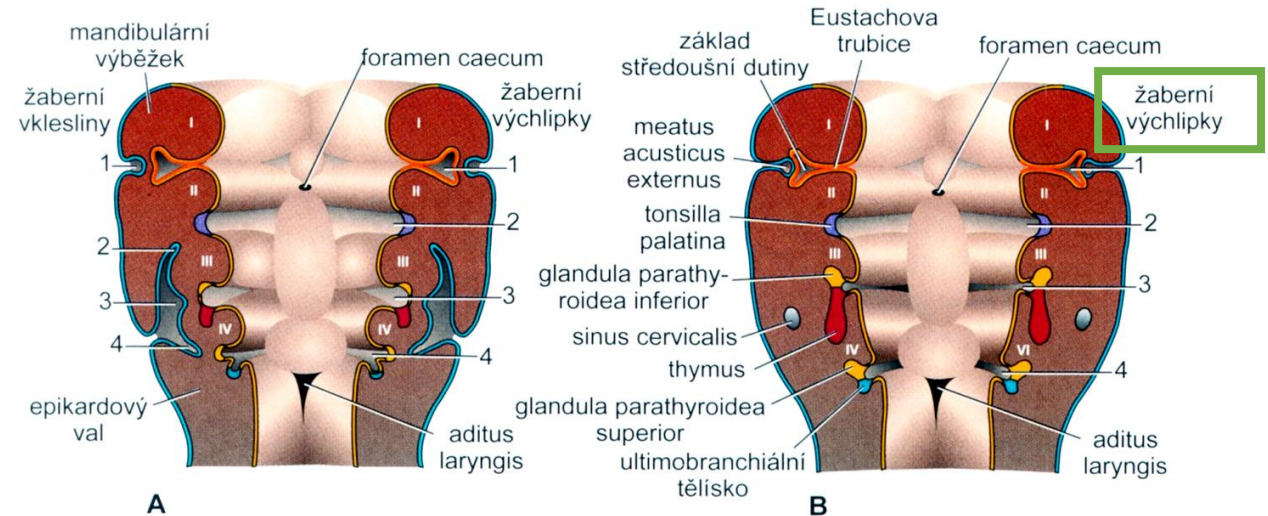

Pharyngeal clefts - 4

Form of shallow grooves

Ectoderm origin

Membranae obturantes - 4

Two-layer membranes that separate each ectoderm and entoderm groove (physiologically do not perforate in humans)



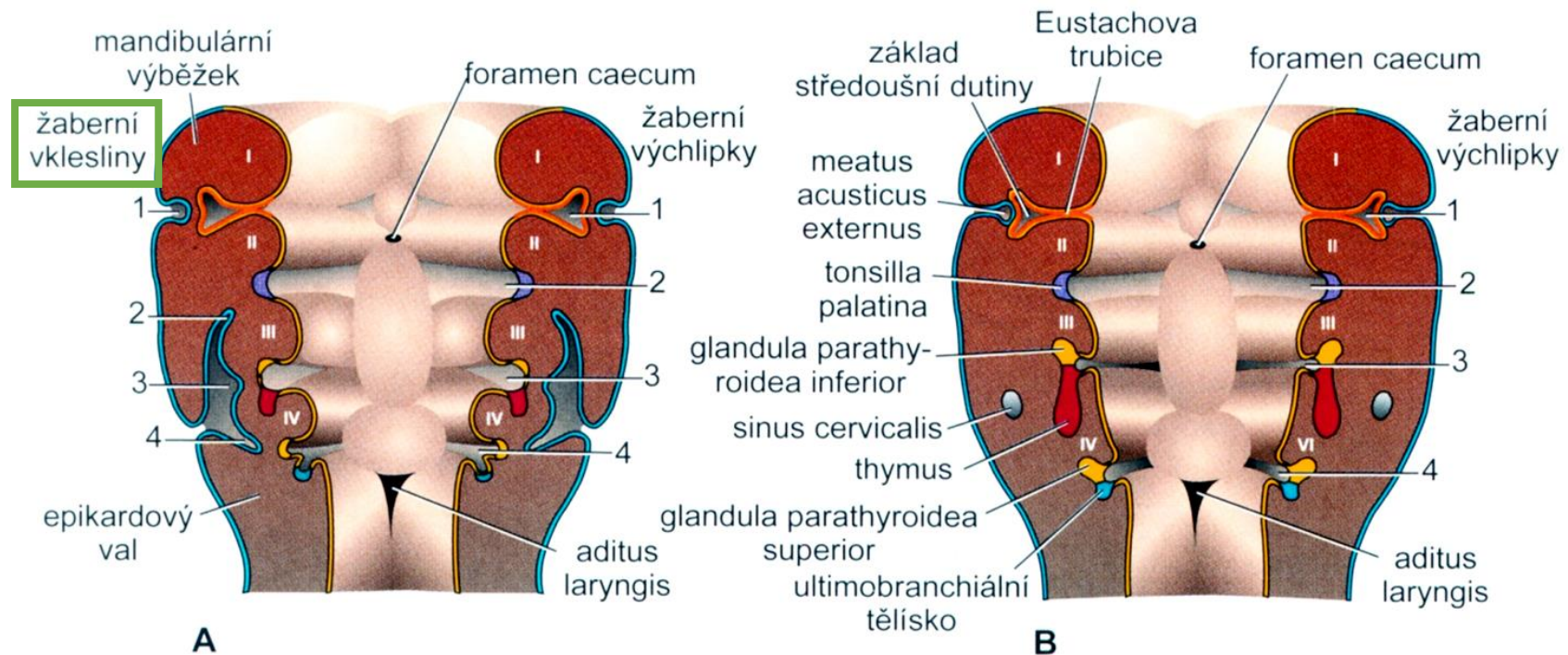

Frontal section through apparatus and branchial arch components



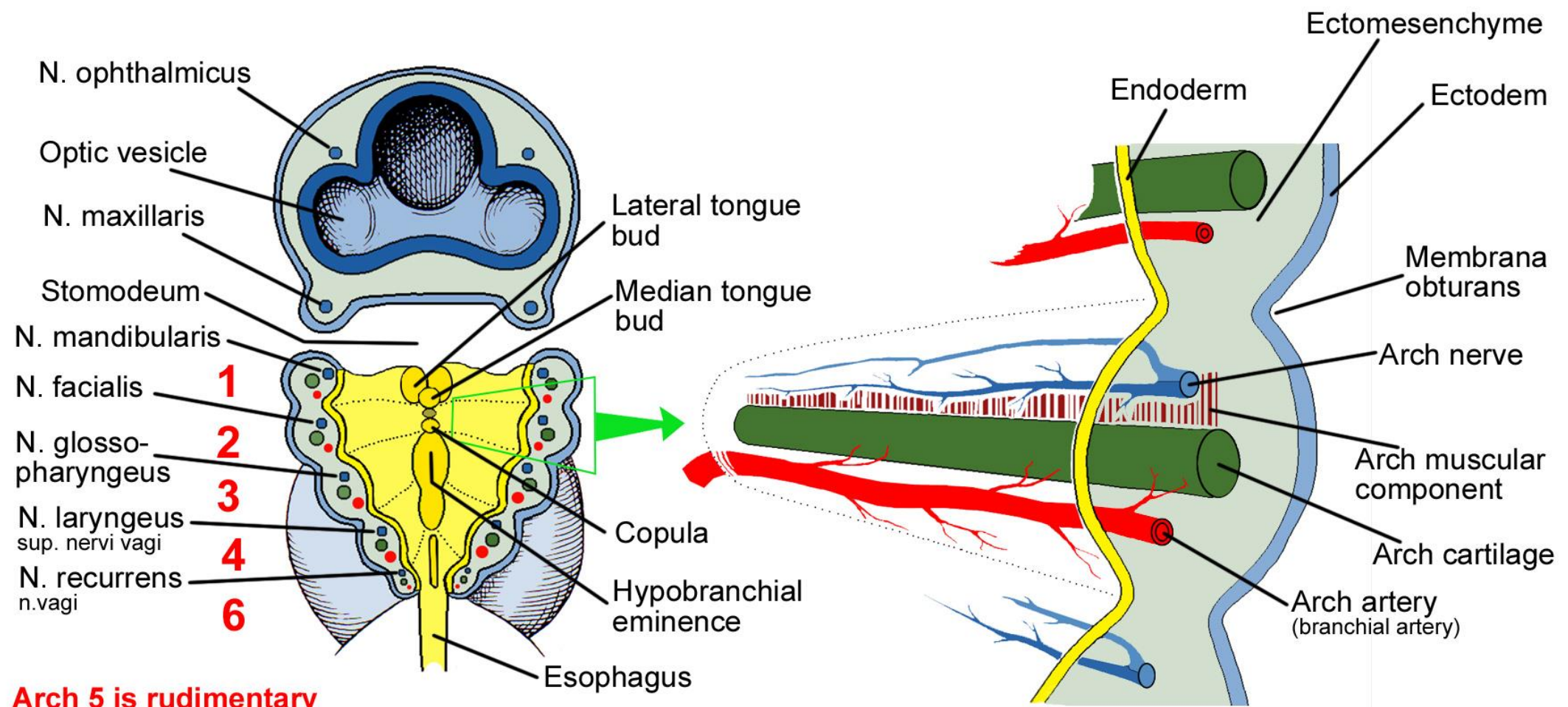

Arch 5 is rudimentary

A

In each arch is:

- Cartilage**
- Skeletal muscle basis (mezoderm)**
- Arch artery**
- Branchial arch nerve**

B

1. Pharyngeal arch (mandibular)

arch cartilage (Meckel's cartilage) - malleus, incus, lig. mallei ant., sphenomandibulare lig.

muscles of mastication, mylohyoid and anterior belly of digastric, tensor tympani, tensor veli palatini

the 1st aortic arch - disappears (a small portion may persist and form maxillary artery)

the 1st branchial nerve - trigeminal



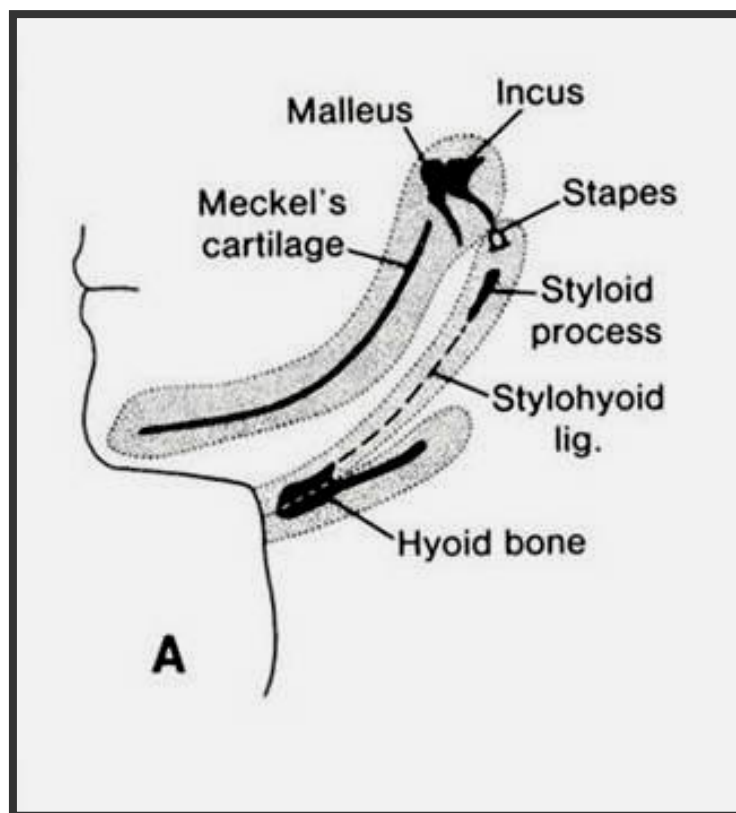

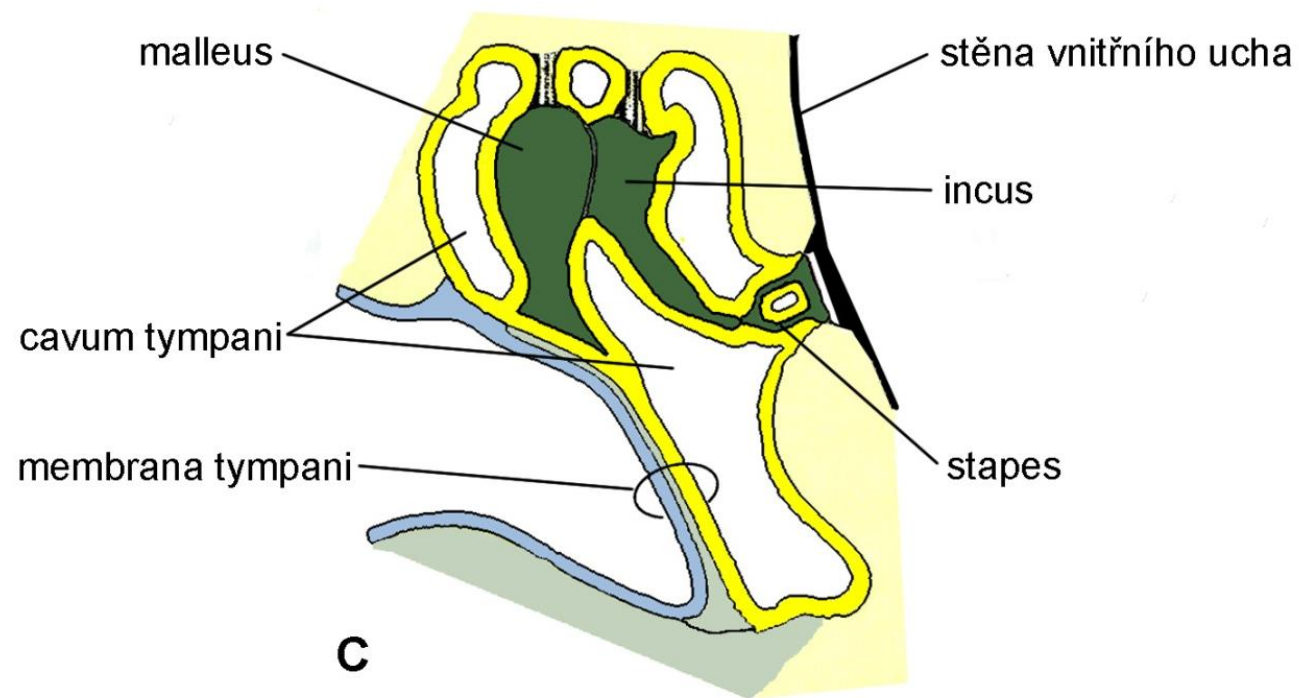

2. Pharyngeal arch (hyoid):

arch cartilage (Reichert's cartilage) - stapes, styloid process, lesser cornu of hyoid, upper part of body of the hyoid bone

muscles of facial expressions, stapedial and stylohyoid muscle, posterior belly of digastric

the 2nd aortic arch - disappears (small portions of this arch contributes to the hyoid and stapedial arteries)

the 2nd branchial nerve - facial



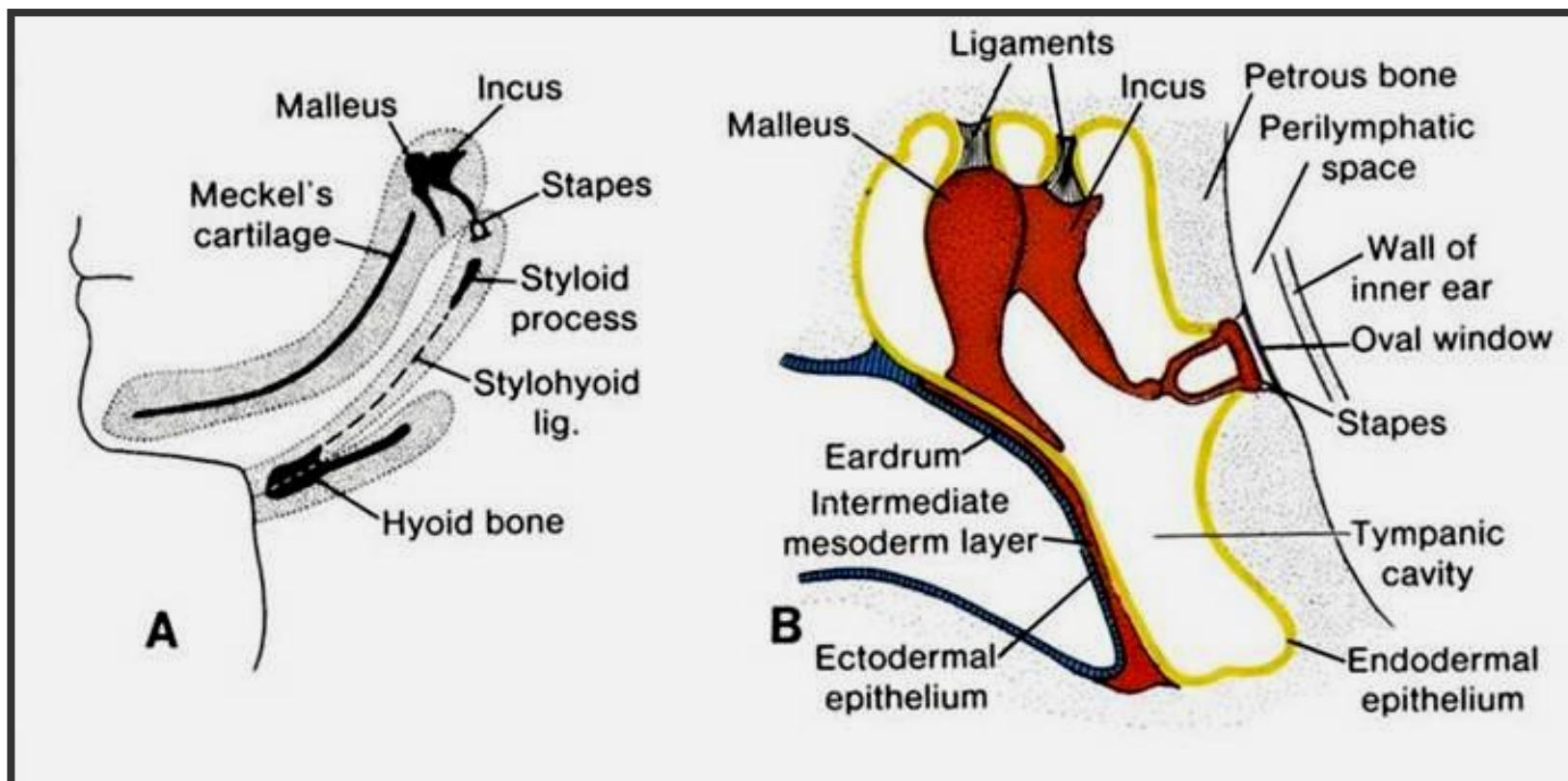

Pharyngeal clefts (ectodermal)

Functional in the future is only the
1. pouch
2. - 4. obliterates and form a sinus cervicalis



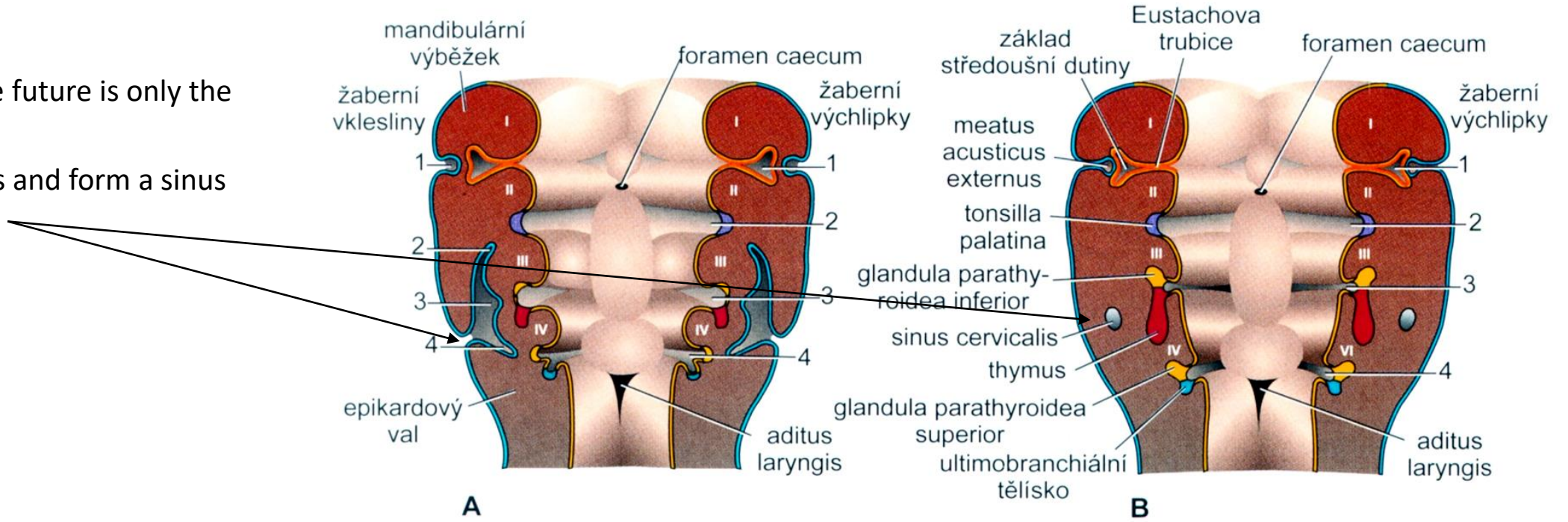

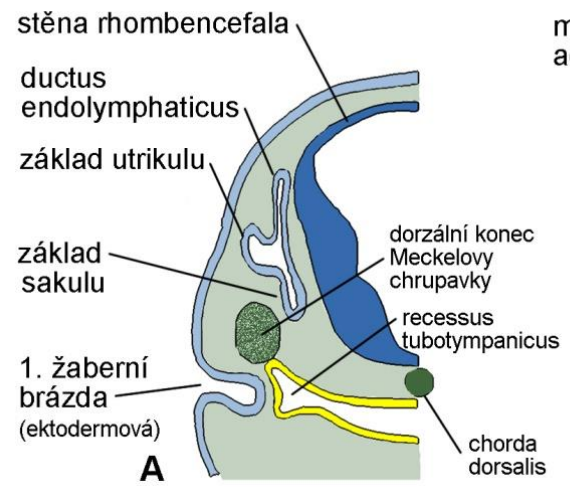

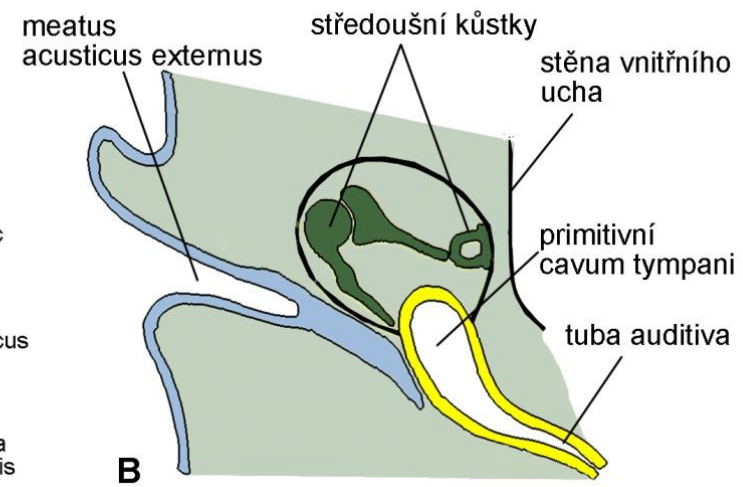

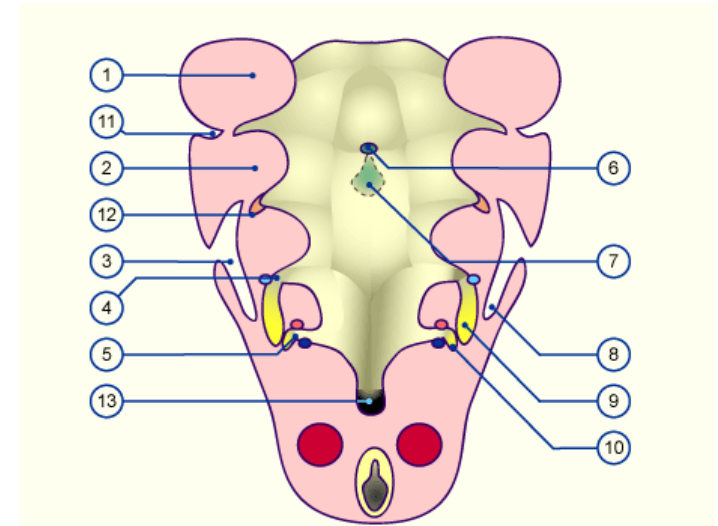

Defects caused by maldifferentiation of the pharyngeal apparatus

1. **Branchial (cervical) cysts**
2. **Branchial (cervical) fistulae**
3. Branchial (cervical) vestiges (rudiments of branchial arches)
4. Preauricular cysts a fistulae
5. **Syndrome of the 1. branchial arch**
6. **DiGeorge syndrome**
7. Ectopia of thymus

Branchial cysts (lateral neck cysts)

Origin from persisting sinus cervicalis, positioned under angulus mandibulae

Subcutaneously or deep around the pharynx (possibly larynx)

When a cyst ruptures, communication occurs with the body surface or pharynx

Lined with stratified squamous epithelium

They may contain a liquid content with cholesterol crystals

Usually clinically not important



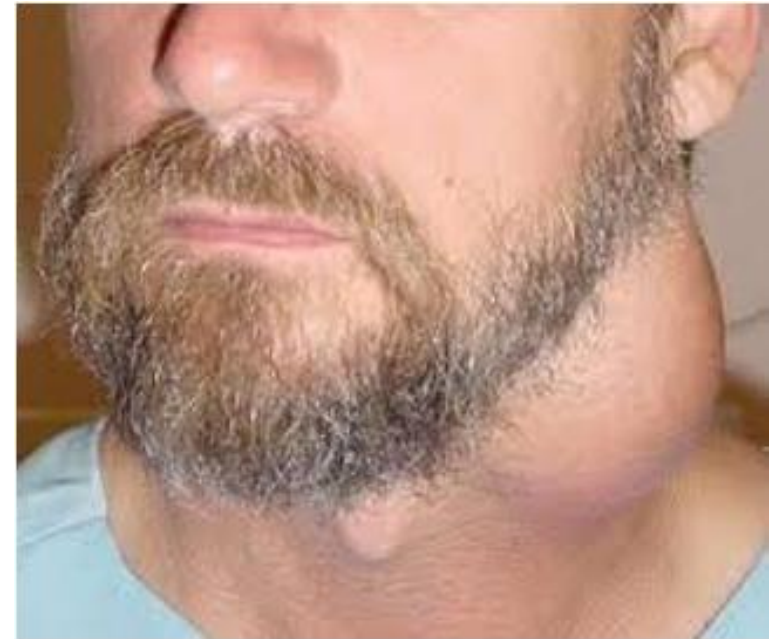

Figure 1 Branchial cleft cyst in the neck

Branchial fistula (lateral cervical fistula)

Abnormal communication of the pharyngeal cavity with the body surface

Between 2. pouch and cleft

(fossa tonsillaris - sternocleidomastoideus muscle)

Between 3. pouch and cleft

(tongue - art. sternoclavicularis)

Complete

at the surface of the skin

Incomplete

external, internal



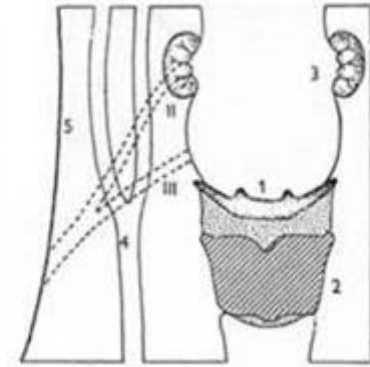

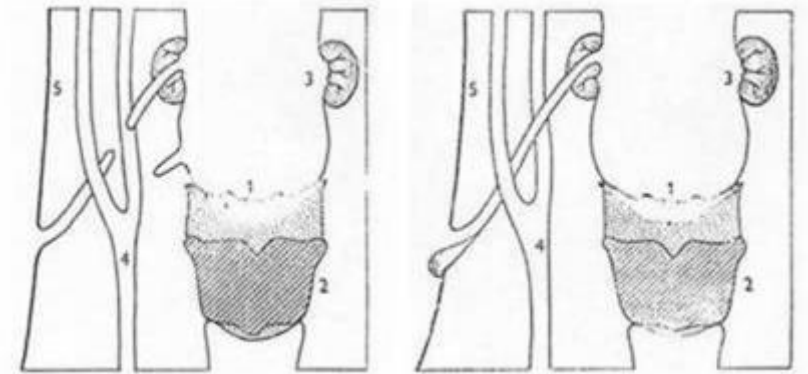

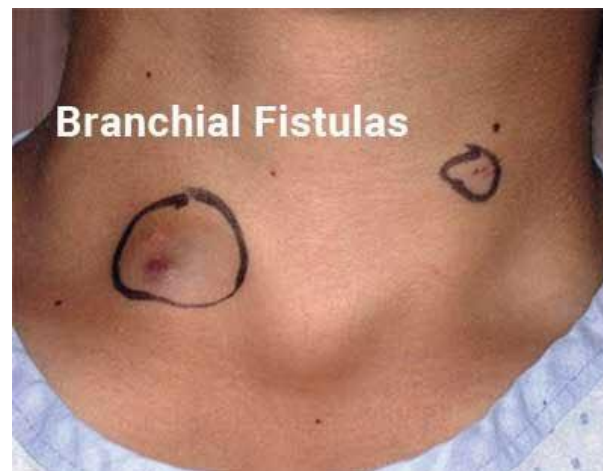

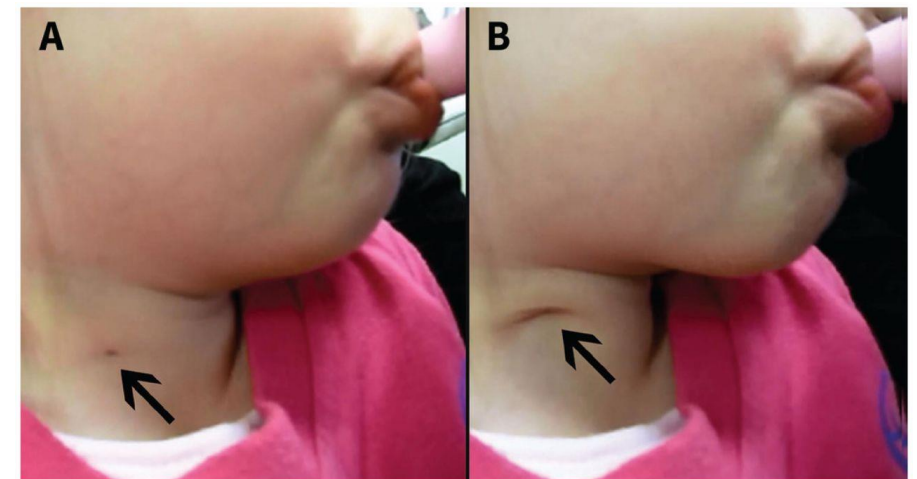

Branchial vestiges (rudiments of branchial arches)

Residues of some components of the pharyngeal arches, usually cartilage.

Occurrence: in the subcutaneous ligament of the neck above the lower 1/3 m.sternocleidomastoid

Rare

Preauricular cysts and fistulae

Small grooves, pits or cysts in skin in triangular area anteriorly to the pinna (auricle)

Origin: by persistence of sulci separating auricular hillocks



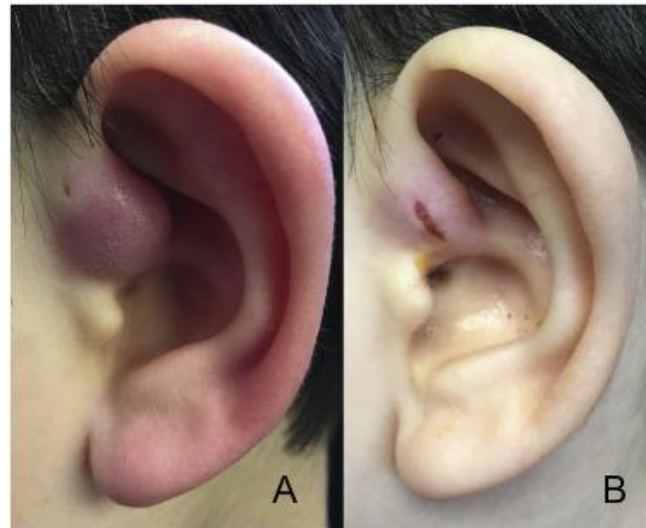

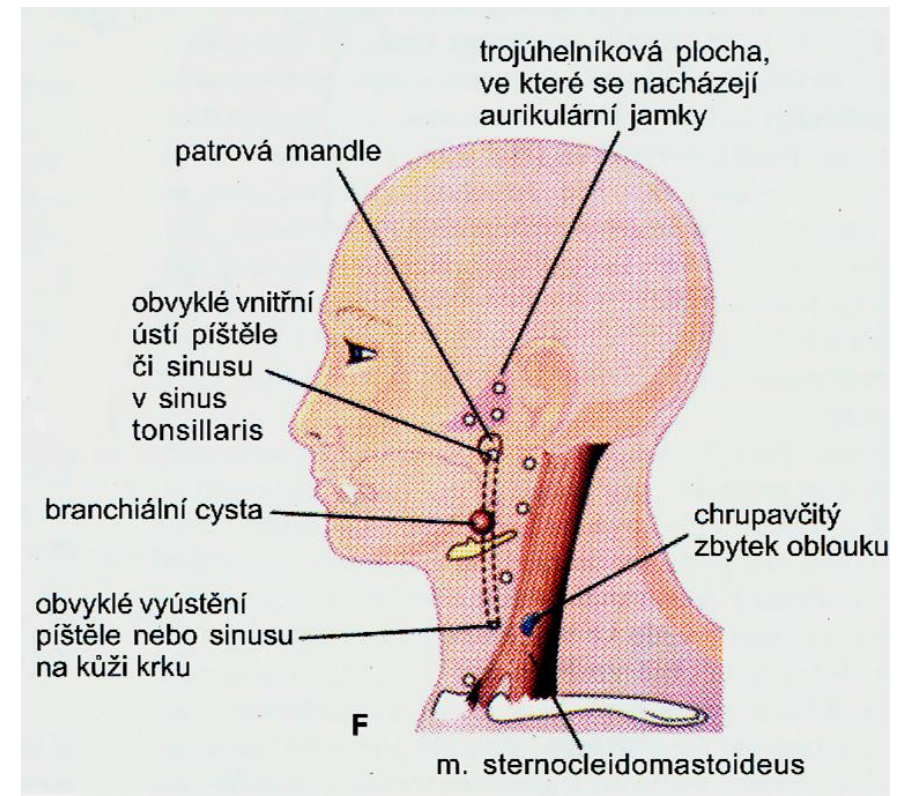

The First pharyngeal arch syndrome

Complex malformation of the skeleton of the face (both jaws, palate), eye and ear, **caused by delay or non-migration of crista neuralis** into the 1st pharyngeal arch

Types:

1) **Treacher-Collins syndrome** - dysostosis mandibulofacialis – autosomal dominant hereditary malformation

anatomically: hypoplasia to aplasia of zygomatic bones, hypoplasia of the upper and lower jaw, macrostomy, gothic floor, hypoplastic and sparse teeth, malocclusion - the face shows a characteristic physiognomy



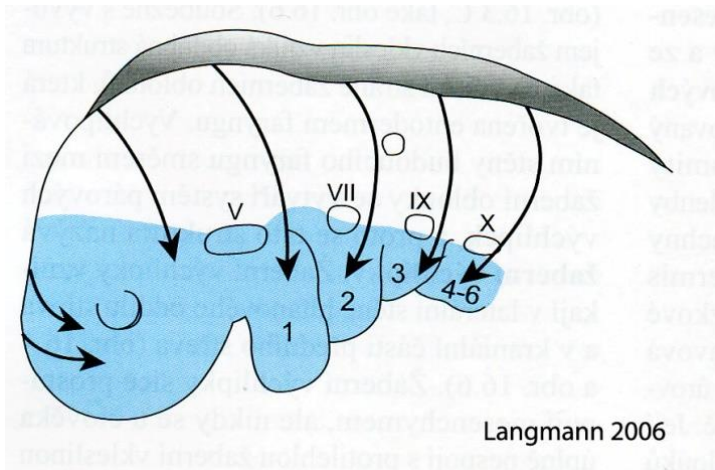

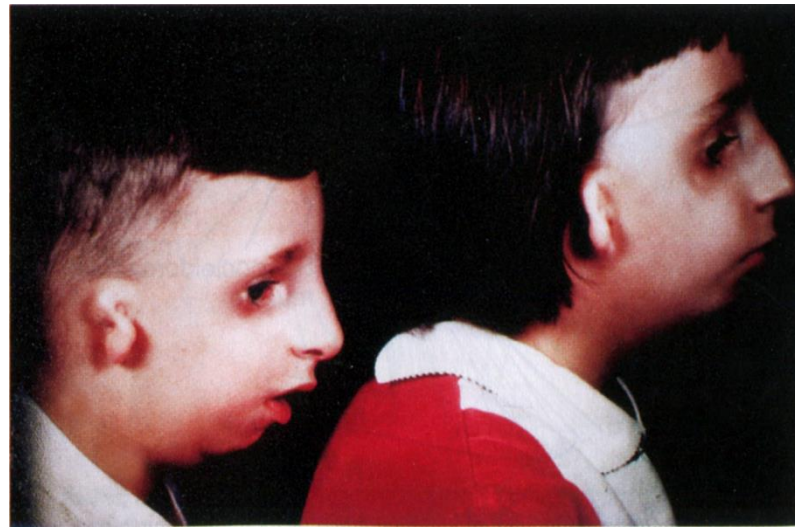

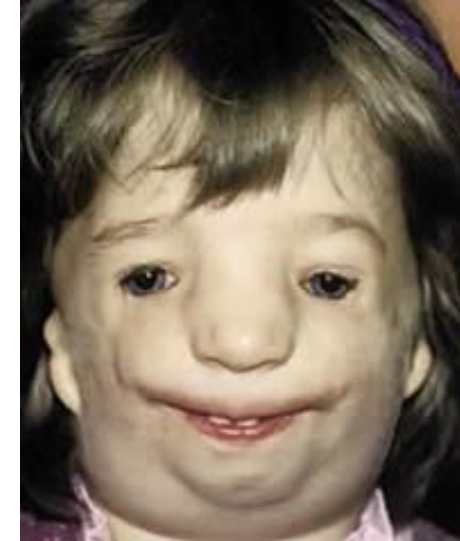

2) Pierre-Robin syndrom

Hypoplasia of the mandible, gothic floor or posterior cleft palate, glossoptosis, ear defects

Autosomal recessive inheritance, X chromosome - linked

The intellect of individuals is not affected

Symptoms: due to the shortened base of the oral cavity, individuals after birth have difficulty feeding and breathing (stridor - caused by a disproportion between the lower jaw and the tongue)

Agnathia



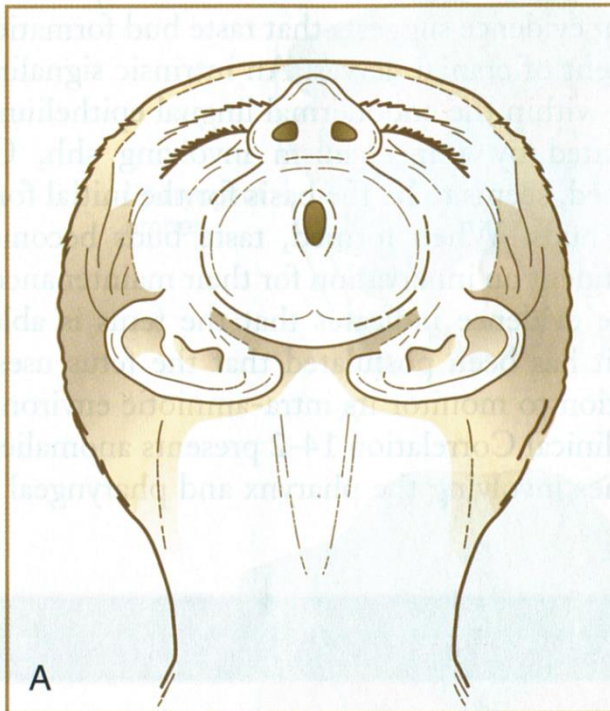

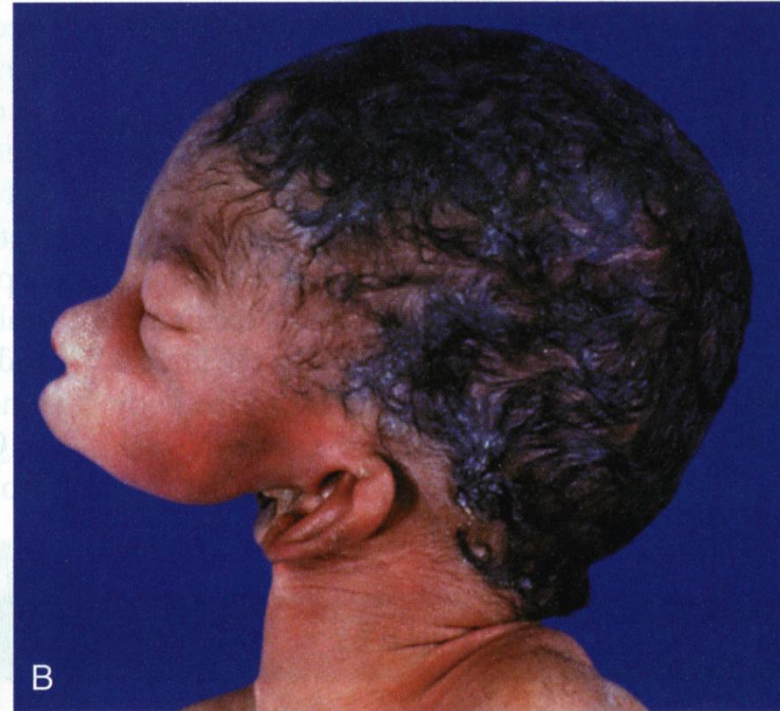

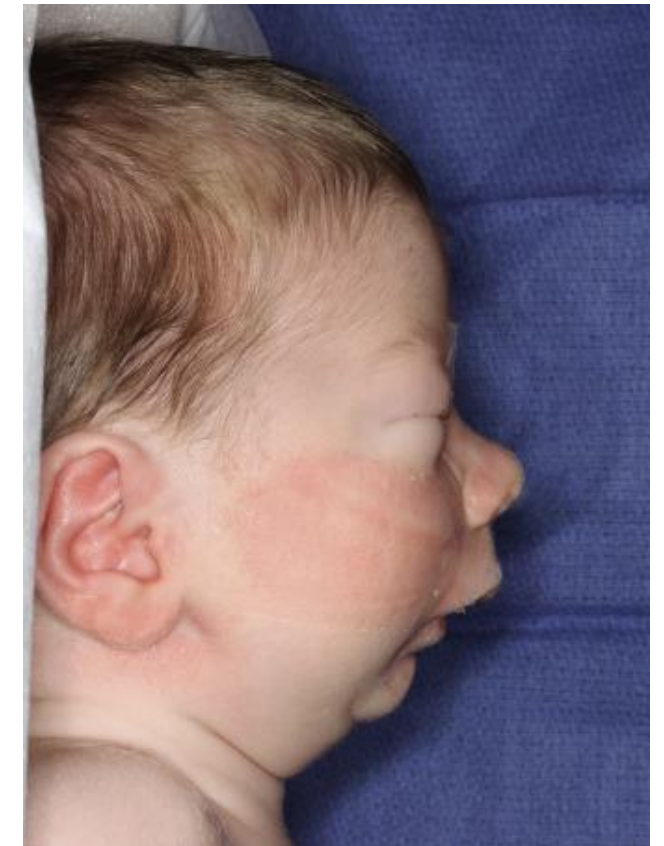

DiGeorge syndrome

Incorrect development of the 1st pharyngeal arch. **Caused by improper migration of neural crest cells.**

Anatomically: hypoplasia of the mandible, shortened philtrum - nasal hypoplasia, congenital aplasia of the thymus and parathyroid glands, hypoplasia of the thyroid gland, defects of the heart and large vessels (right aortic arch), external ear defects

Clinically: hypoparathyroidism (hypocalcemic seizures), absence of cellular immunity, manifestations of heart defect

Incidence 1: 50 000

Etiology: Most frequently deletion on chromosome 22 - (22q11)



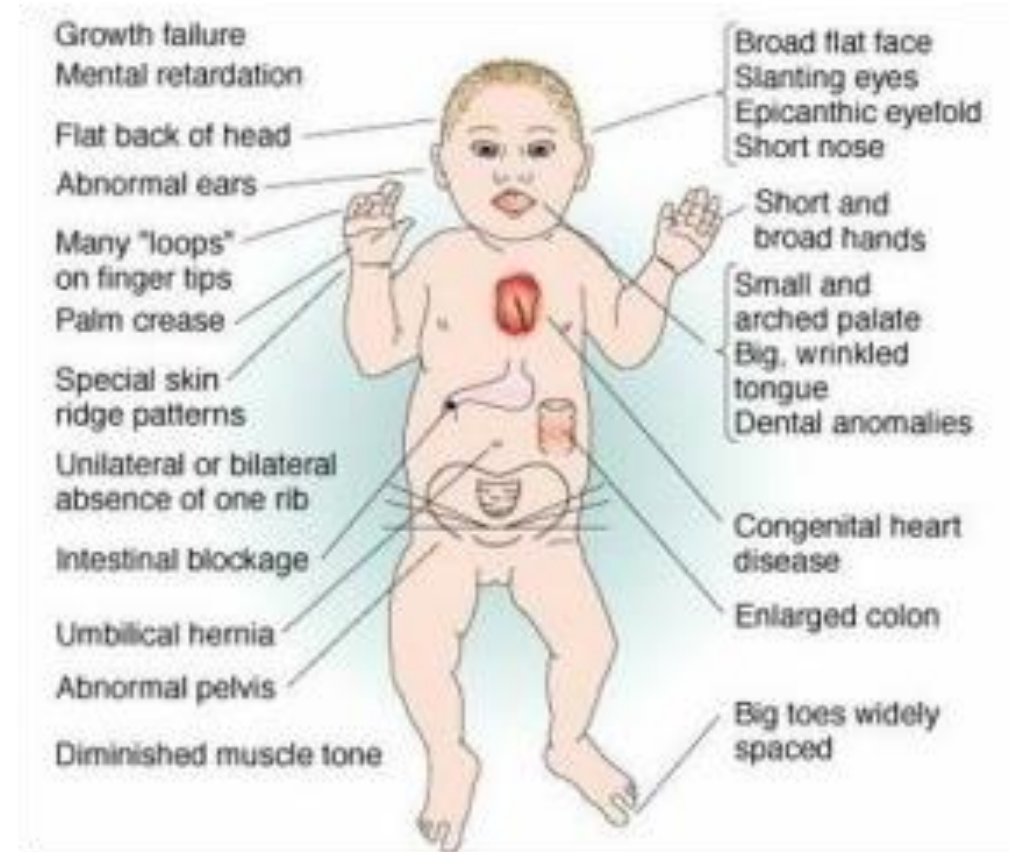

Tongue development

The development of the tongue begins in the **5th week** at the interface of the stomodeum and the beginning of the primitive pharynx

Anterior 2/3 of the tongue	Apex and corpus linguae	Formed from the mandibular process of the 1st pharyngeal arch
Posterior 1/3 of the tongue	Radix linguae	Formed from the 3rd and 4th pharyngeal arch

Apex and corpus

On the mandibular prominence are 3 mesenchymal protrusions covered with **ectoderm**:

Paired **tuberculum linguale laterale** (dx et sin) - distal lingual protrusion

Middle unpaired **tuberculum impar** (tuberculum linguale mediale) - middle tongue protrusion - more caudally



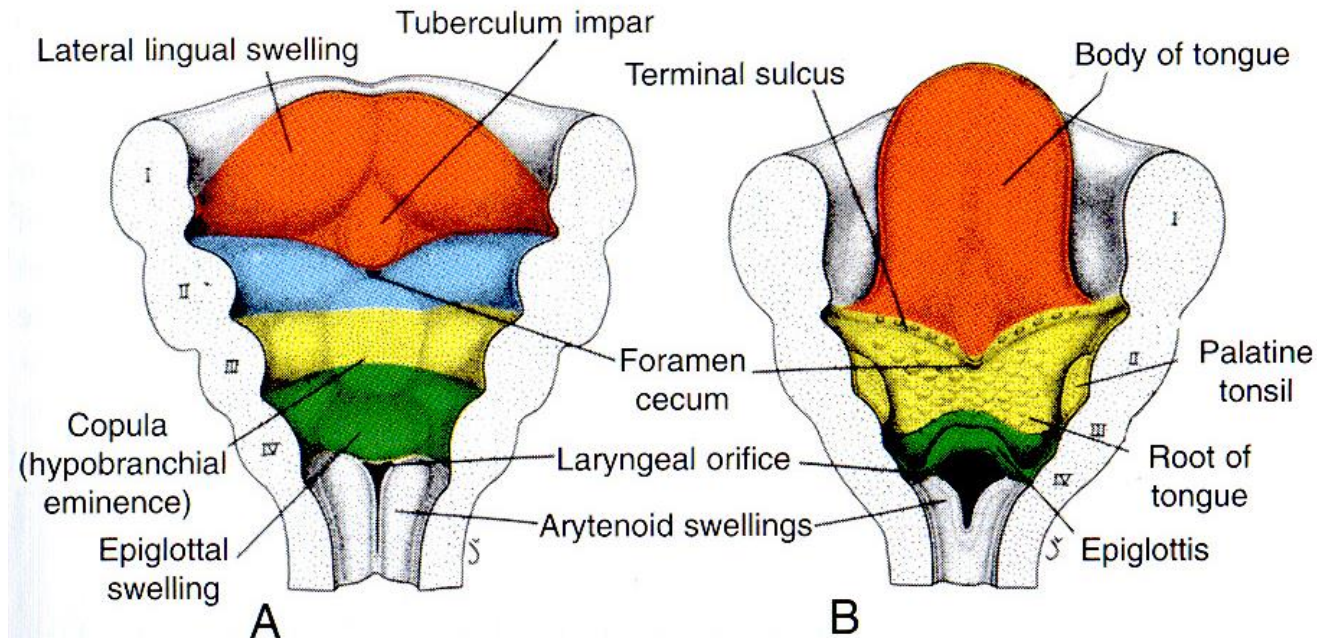

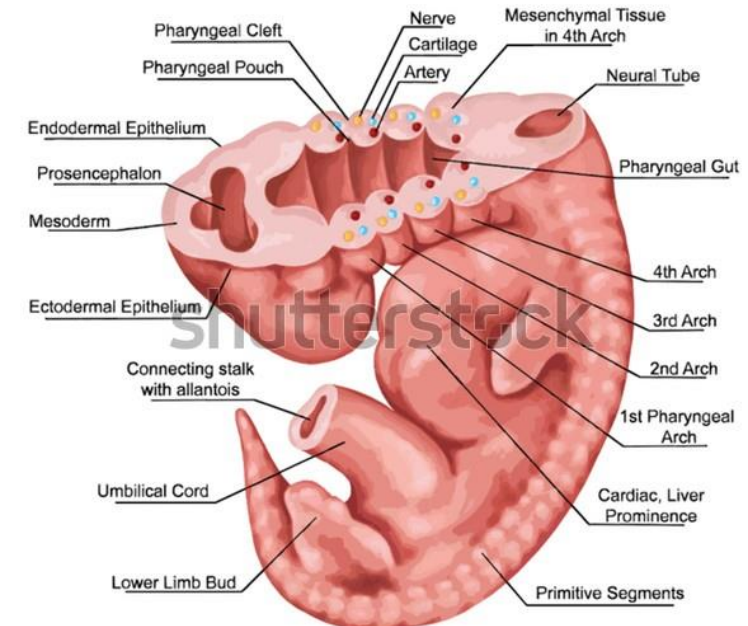

Radix linguae

2 foundations:

copula - fused ectomezenchyme of the ventral ends of the hyoid arch

eminentia hypobranchialis - formed by fusion of ventral ends of 3rd and 4th pharyngeal arch

both the copula and the hypobranchial eminence are covered by the **endoderm**

Endoderm between the tuberculum impar and the dome very intensively proliferates and grows caudally, its luminization creates a ductus thyreoglossus (see thyroid gland)



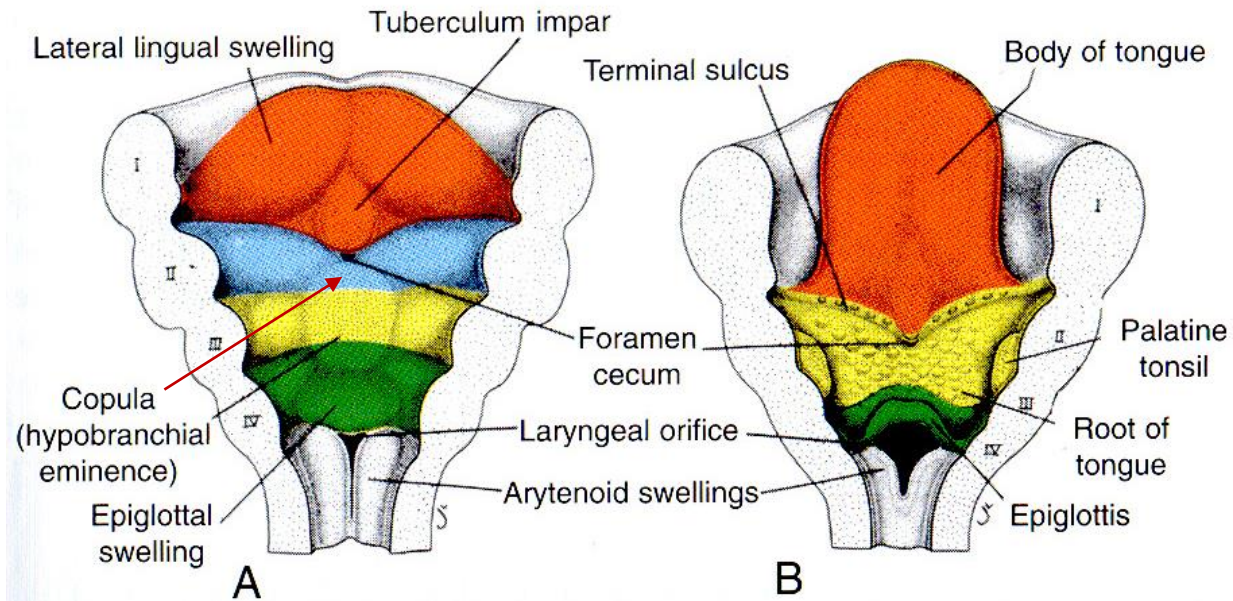

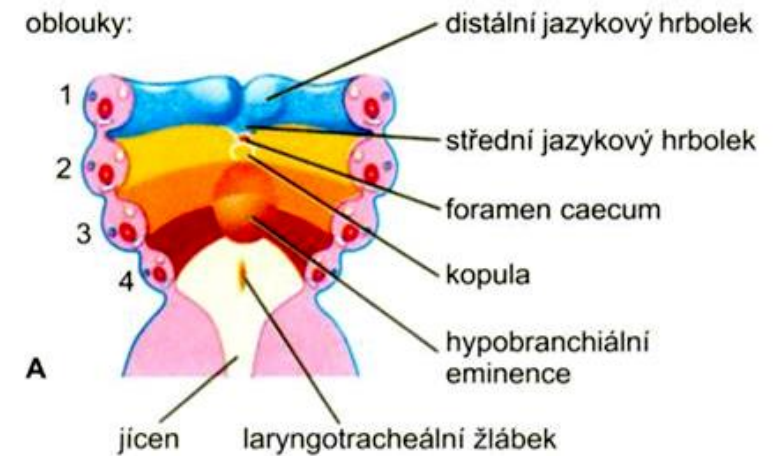

During the **6th week**, the protrusions begin to fuse together

Lateral protrusions enwrap the unpaired **tuberculum impar** - a uniform apex and corpus linguae is formed

In definitive proportions, it resembles the original symmetrical origin of the tip and body of the tongue **sulcus medianus linguae** (+septum linguae)

Only a small part of the body near the root of the tongue comes from the tuberculum impar)

oblouky:



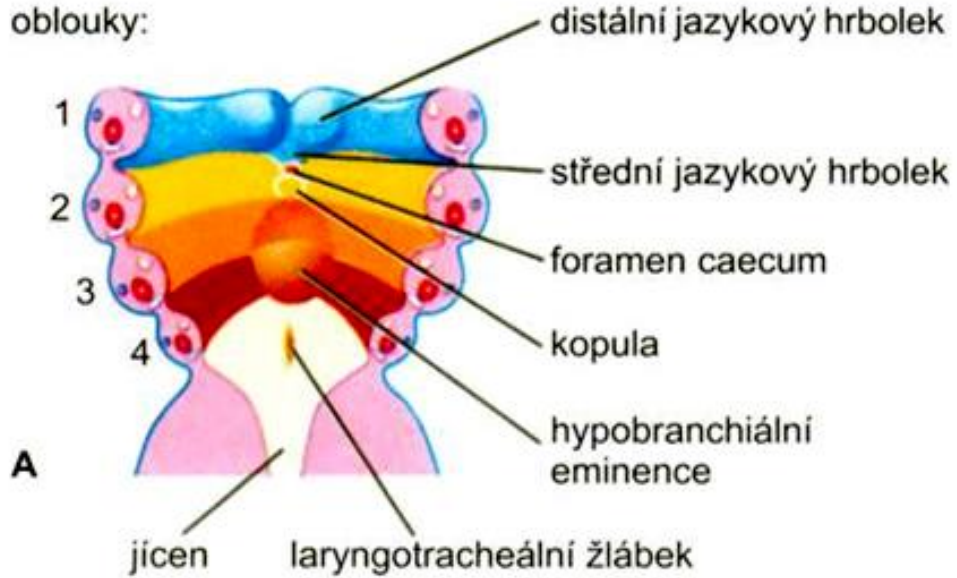

A



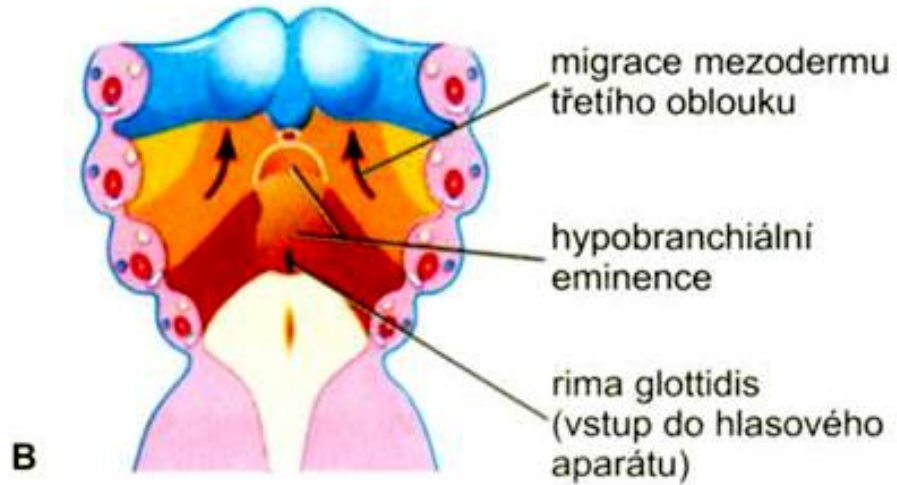

B

The hypobranchial process merges with copula and moves forward - approaching the base of the corpus with which it merges

Radix - Pharyngeal part of the tongue



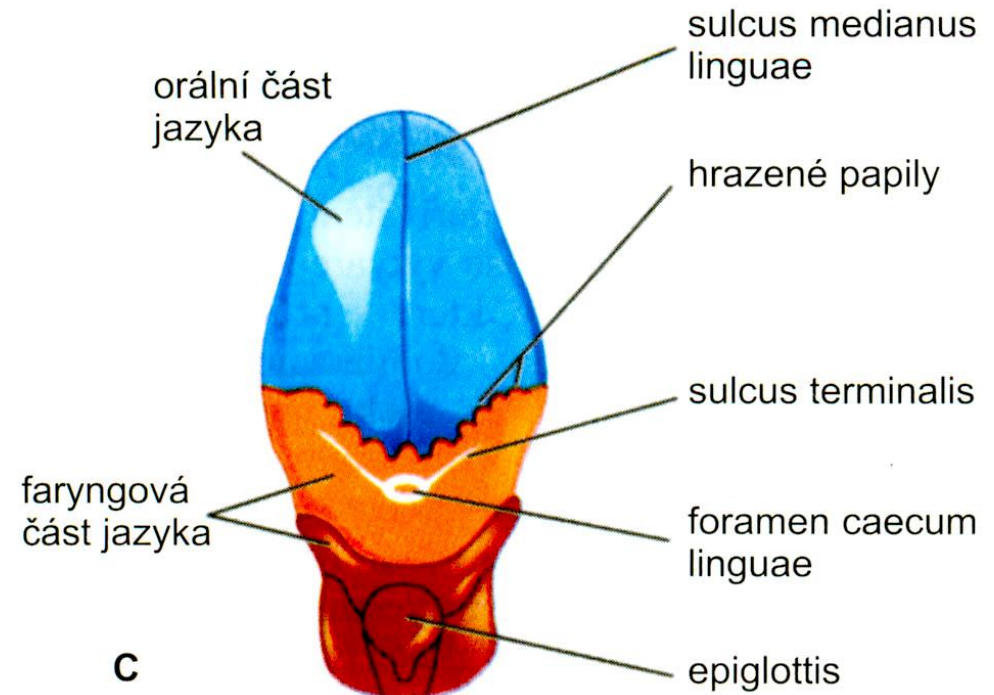

C



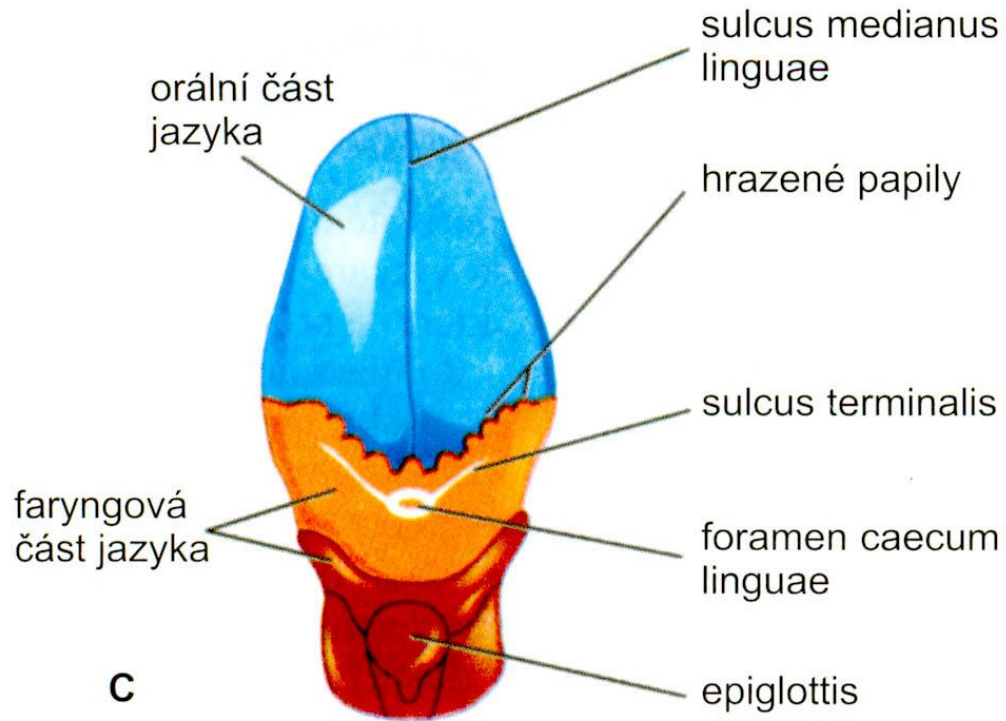

The fusion line is visible until adulthood as a shallow "V" - shaped groove - **Sulcus terminalis**

At the top of the "V" is a short channel: **Foramen caecum**, remnant of the proximal end of the **ductus thyreoglossus**

Deriváty faryngových oblouků obsažené v jazyku

- | | |
|---|--|
| ■ 1. faryngový oblouk
(CN V – ramus mandibularis) | ■ 2. faryngový oblouk
(CN VII – chorda tympani) |
| ■ 3. faryngový oblouk
(CN IX – glossopharyngeus) | ■ 4. faryngový oblouk
(CN X – vagus) |

Overview of tongue development defects

Ankyloglossia (lingua accreta) - short frenulum, limited mobility of the tip of the tongue, it is not possible to stick out the tongue (difficulty breastfeeding), 1: 300 births. The frenulum usually lengthens spontaneously (surgery is not needed)

Congenital lingual cysts and fistulas - persistence of ductus thyreoglossus – clinically usually non important, causes problems only when enlarged (discomfort in the pharynx or dysphagia)

Macroglossia - a rare, abnormally large tongue (associated with some syndromes, e.g. Down sy.)

Microglossia - a rare, abnormally small tongue (mostly associated with micrognathia; microglossia in combination with limb defects - Hanhart's syndrome)

Glossoptosis - displacement of the tongue dorsally. Pushes on the epiglottis, narrowing of the pharynx.

Lingua bifida (lingua fissa, glossoschisis) - a very rare anomaly, incomplete fusion of the tubercula lingualia lateralia

complete cleft - including the tip of the tongue (associated with the cleft of the lower lip and jaw)

partial cleft - deep longitudinal groove (groove) in the body of the tongue

Aglossia – tongue not developed



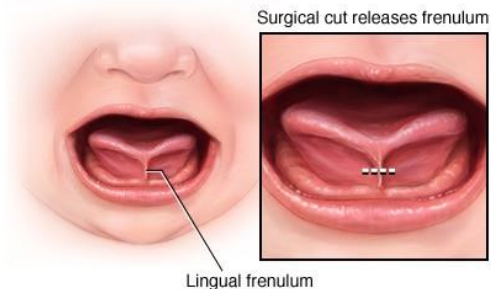

© MAYO FOUNDATION FOR MEDICAL EDUCATION AND RESEARCH. ALL RIGHTS RESERVED.



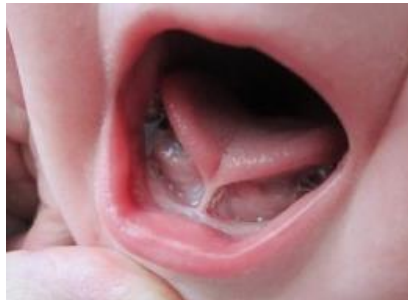

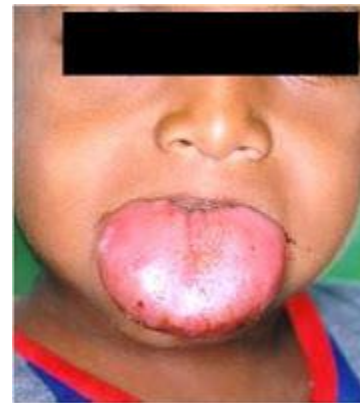

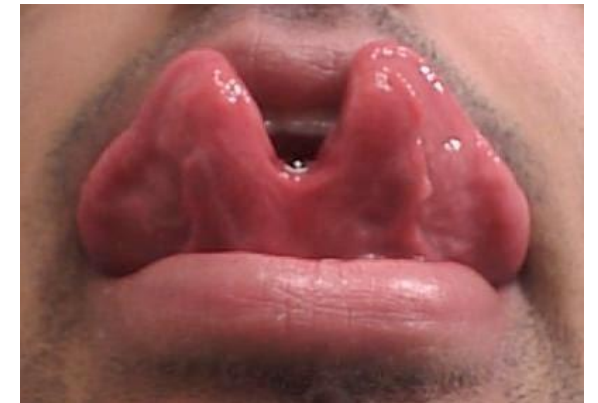

Development of salivary glands

Salivary glands as derivatives of the lining of the stomodea or other structures: the oral side of the palate, the tip (ectoderm) and the root of tongue and the oral base (entoderm)

ectoderm: small salivary glands of lips and face, palate, gl. apicis lingue and parotid gland

entoderm: Weber's and Ebner's glands of the tongue, gl. submandibularis and gl. sublingualis

They all develop in a similar way:

From the epithelium (ecto- or entoderm) at the site of the future gland(s): cells begin to proliferate against adjacent mesenchyme

They lengthen and branch - the basis for the glandular duct system is created, the last 6th generation form **terminal branches**



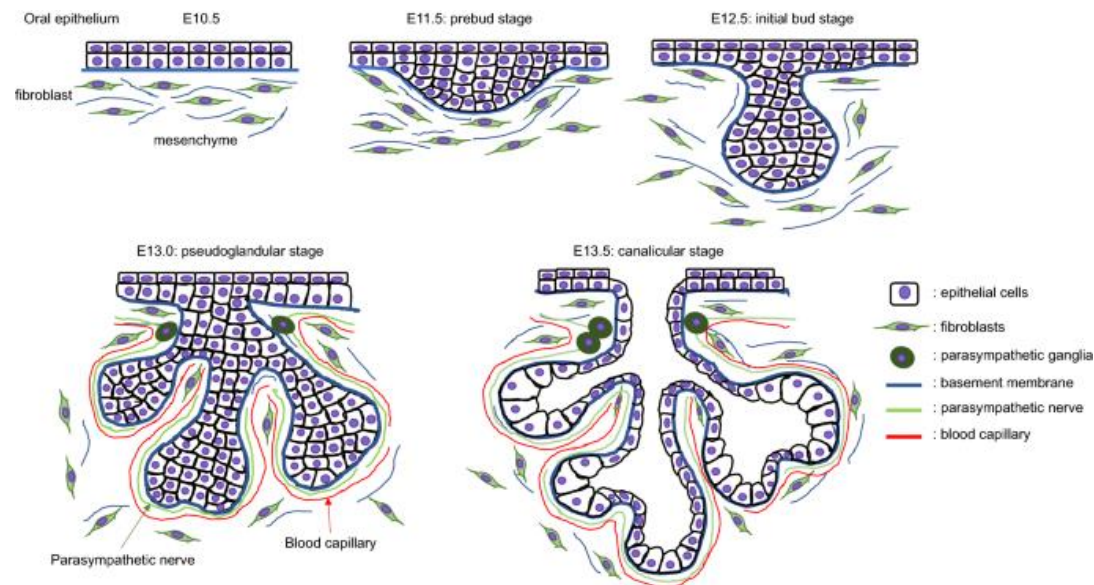

Permanent dentition Development

Defects

Eruption



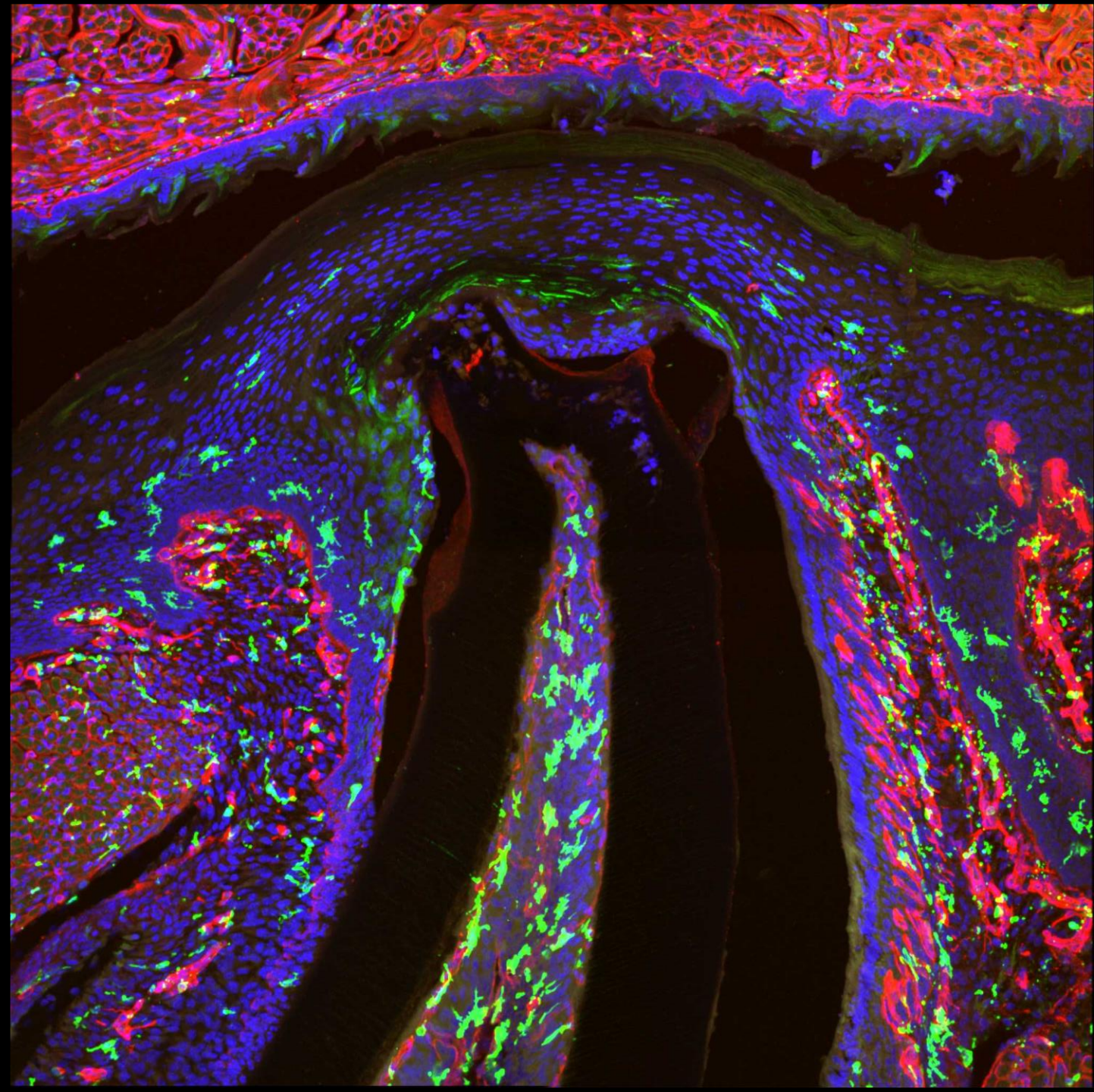

Eruption

Tooth eruption = growth process

It is manifested by the fact that the dental crowns protrude from the gingiva at a certain time, reach the oral cavity and eventually the occlusion plane.

Primary dentition: **5. - 30. month after born**

Growth and elongation of the root of the future tooth



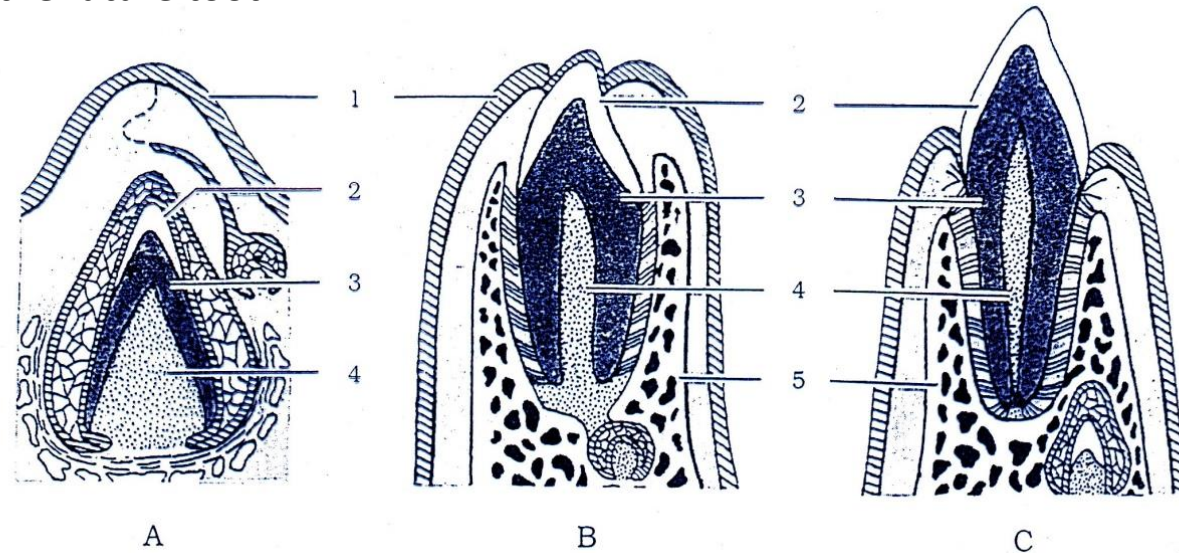

Progress:

The root of the tooth grows to the bottom of the ossified alveolar bone

During further growth it rises and pushes the dental crown to the surface of the gingival wall

Gingival compression - vascular supply disorder and necrosis in the terminal phase

After the dead tissue is removed, a dental crown hole is created

Eruption

During eruption, the crown is protected by the enamel residue: **reduced enamel epithelium (REE)**



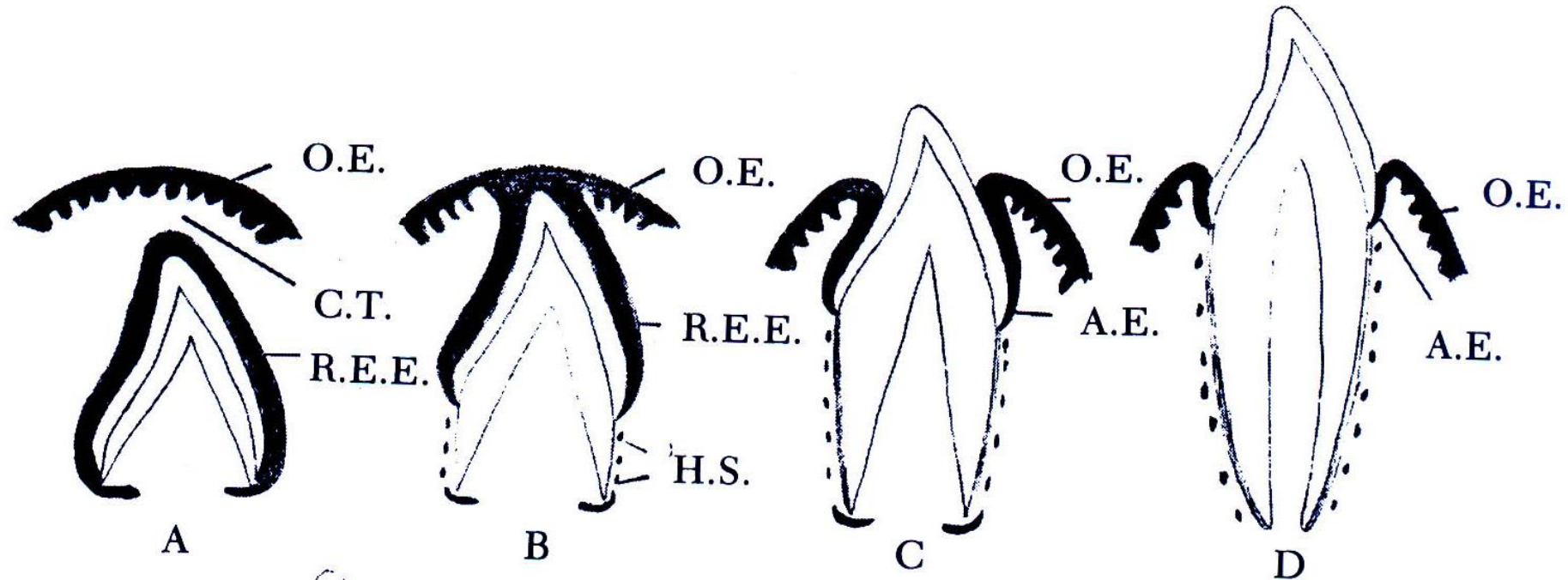

When the crown reaches the gum wall, **the reduced enamel epithelium fuses with the oral epithelium**

During the crown eruption, the reduced enamel epithelium gradually separates from the enamel surface

Eruption

When the tooth crown reaches the occlusion plane, there is a 1-2 mm wide stripe around the cervical part of the crown – **dento-gingival epithelium**

Fig. 26.6 Diagrammatic representation of the development of the dentogingival junction during the eruption of a tooth. R.E.E. = Reduced enamel epithelium (green). Red outline delineates oral epithelium.



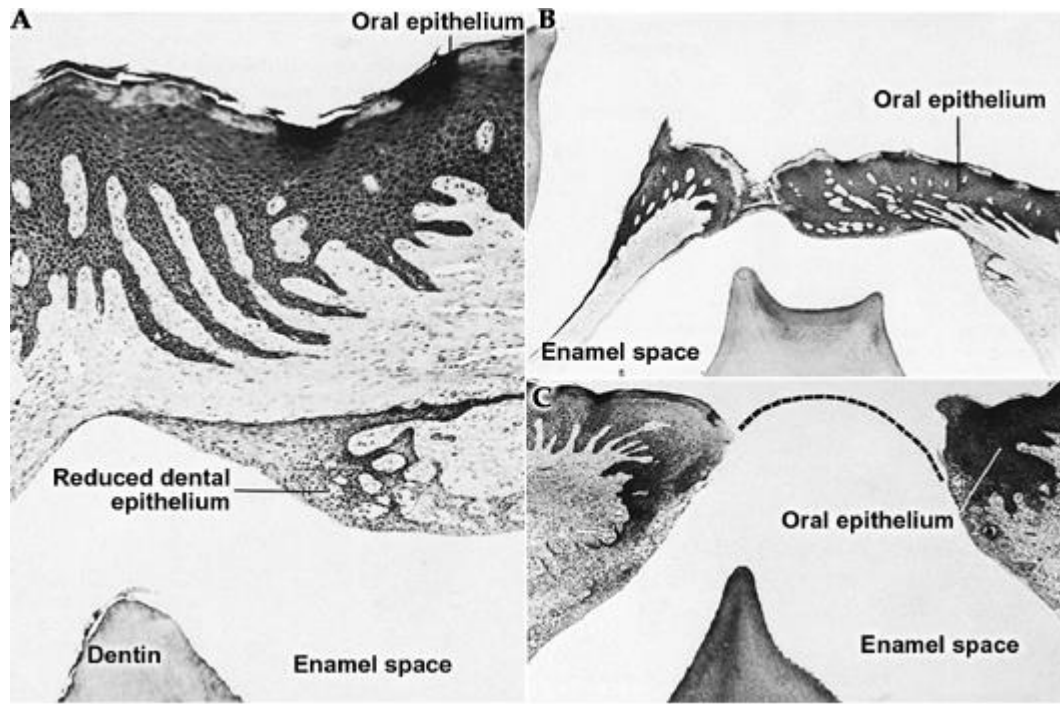

Copyright © 2003, Mosby, Inc., All rights reserved.



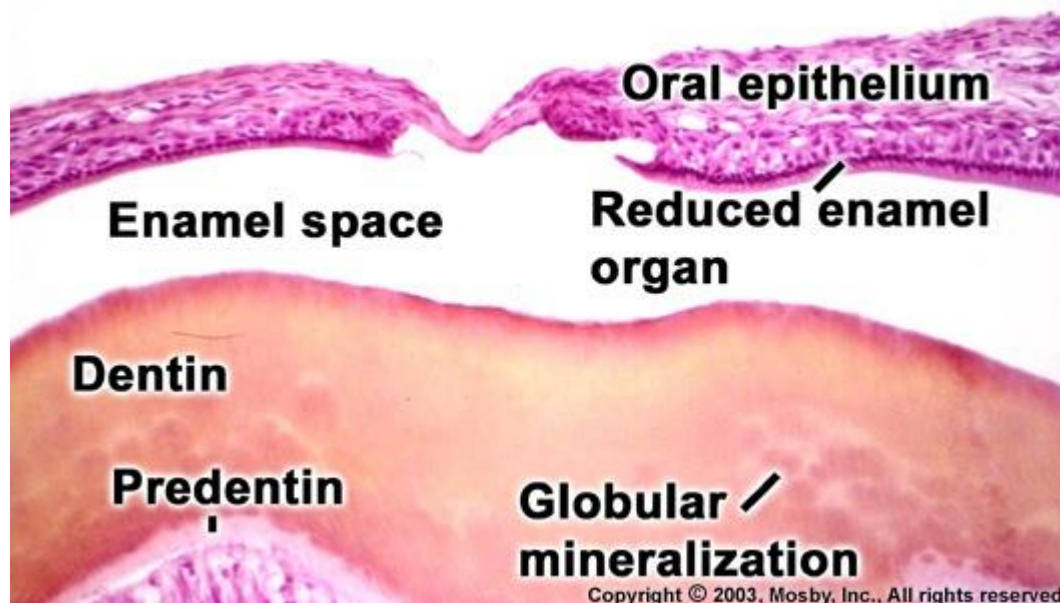

Copyright © 2003, Mosby, Inc., All rights reserved.



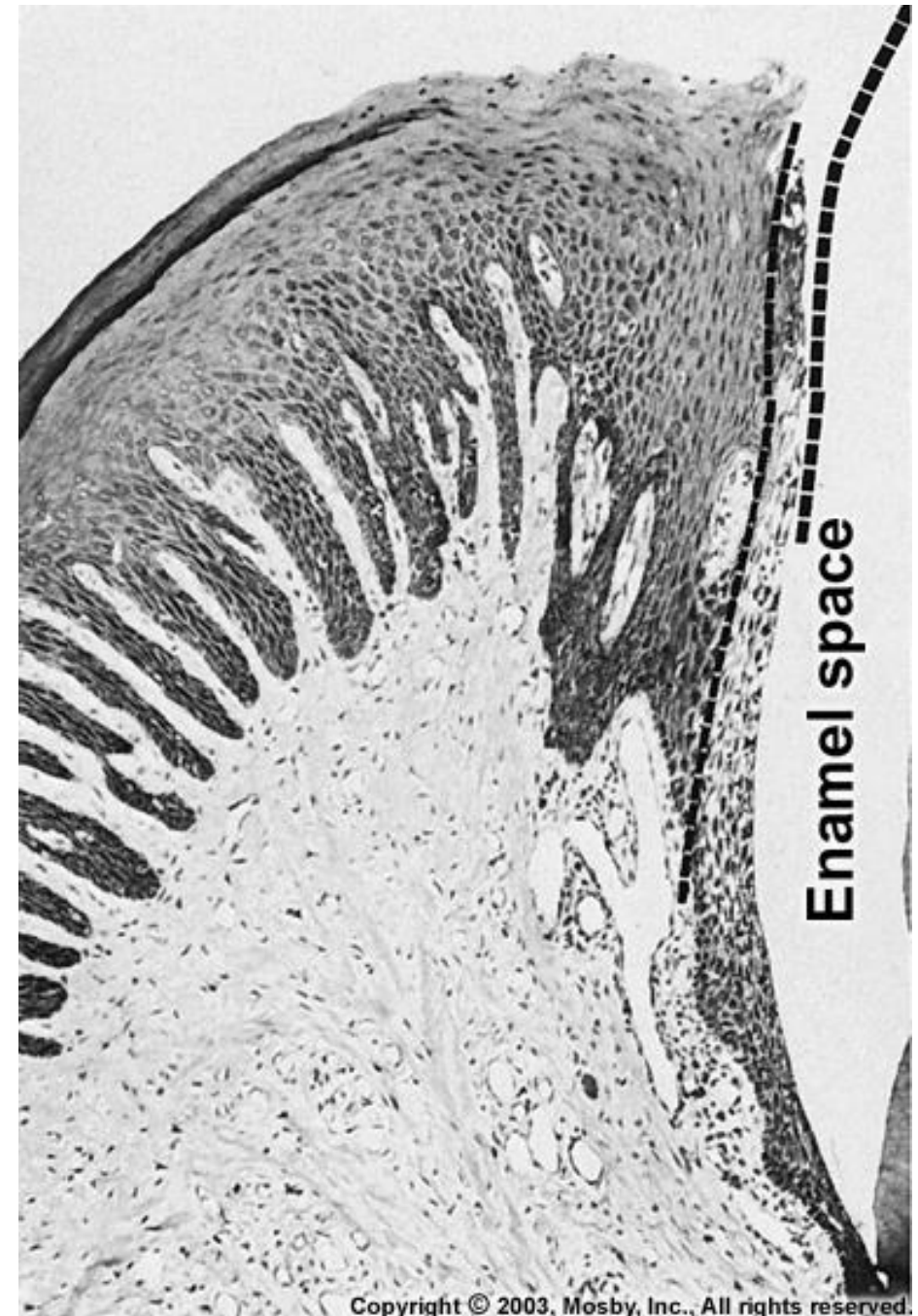

Copyright © 2003, Mosby, Inc., All rights reserved.

Alveolar process development

It is established together with the other parts of the upper and lower jaw. **Intramembranous ossification**

Initially, it is low and develops with the development of tooth roots and during eruption of the dentition.

It is distinguished into

- a) Cortical bone (*lamina vestibularis, lamina oralis*)
- b) Proper alveolar bone (*os alveolare*)
- c) Supporting bone (*spongiosa*)



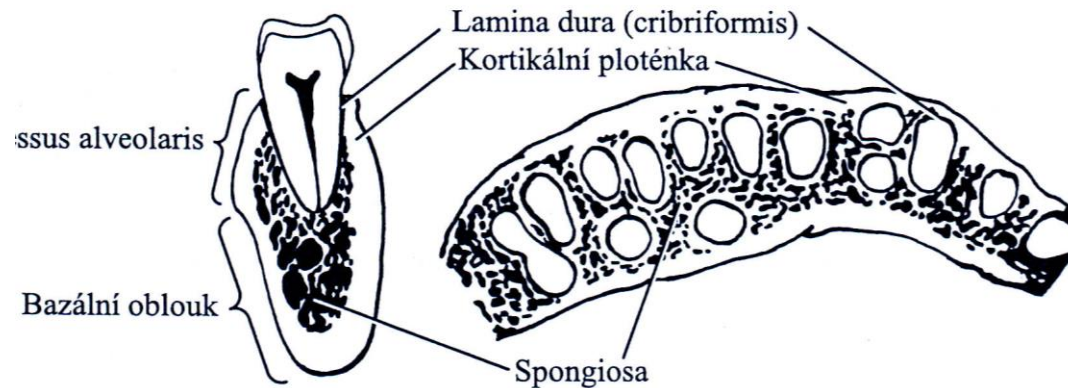

: 25-5. Podélný a příčný (horizontální) řez mandibulou demonstruje stavbu alveolárních výběžků a alveolární kosti.



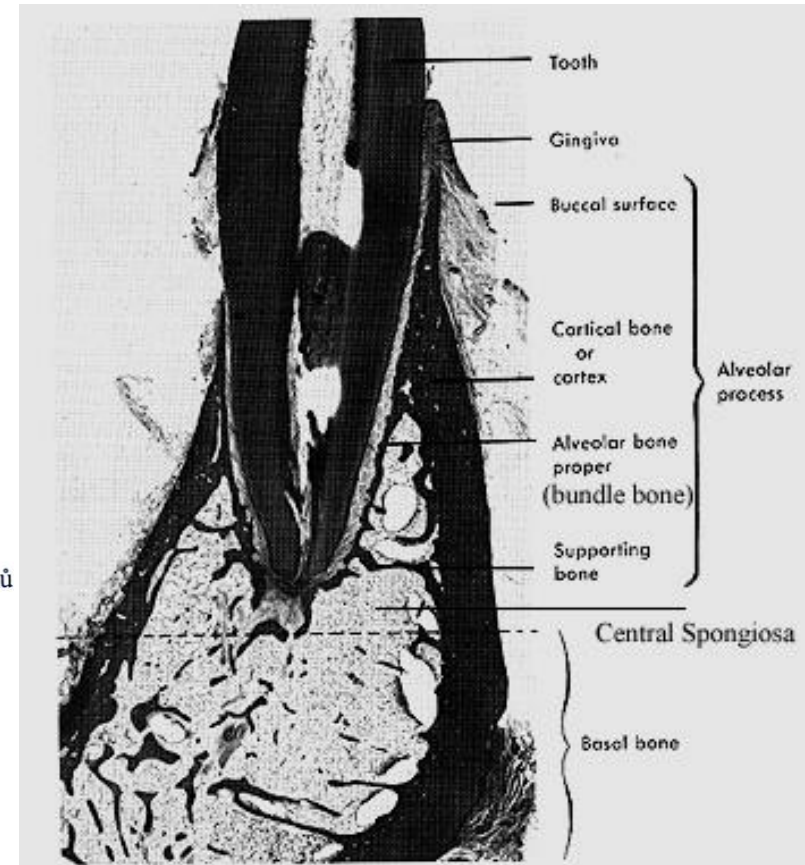

Timeline of primary dentition eruption

		Exfoliation (shedding)
i1	6. - 8. months	7 year
i2	7. - 12. months	8 year
c	15. - 20. months	12 year
m1	12. - 16. months	10 year
m2	20. - 30. months	11-12 year

Temporary dentition erupts between 5 - 30 months after birth

Temporary dentition is fully functional until 6. year, then is being changed with secondary dentition

Exfoliation of temporary dentition follows the eruption of secondary dentition

Permanent dentition development



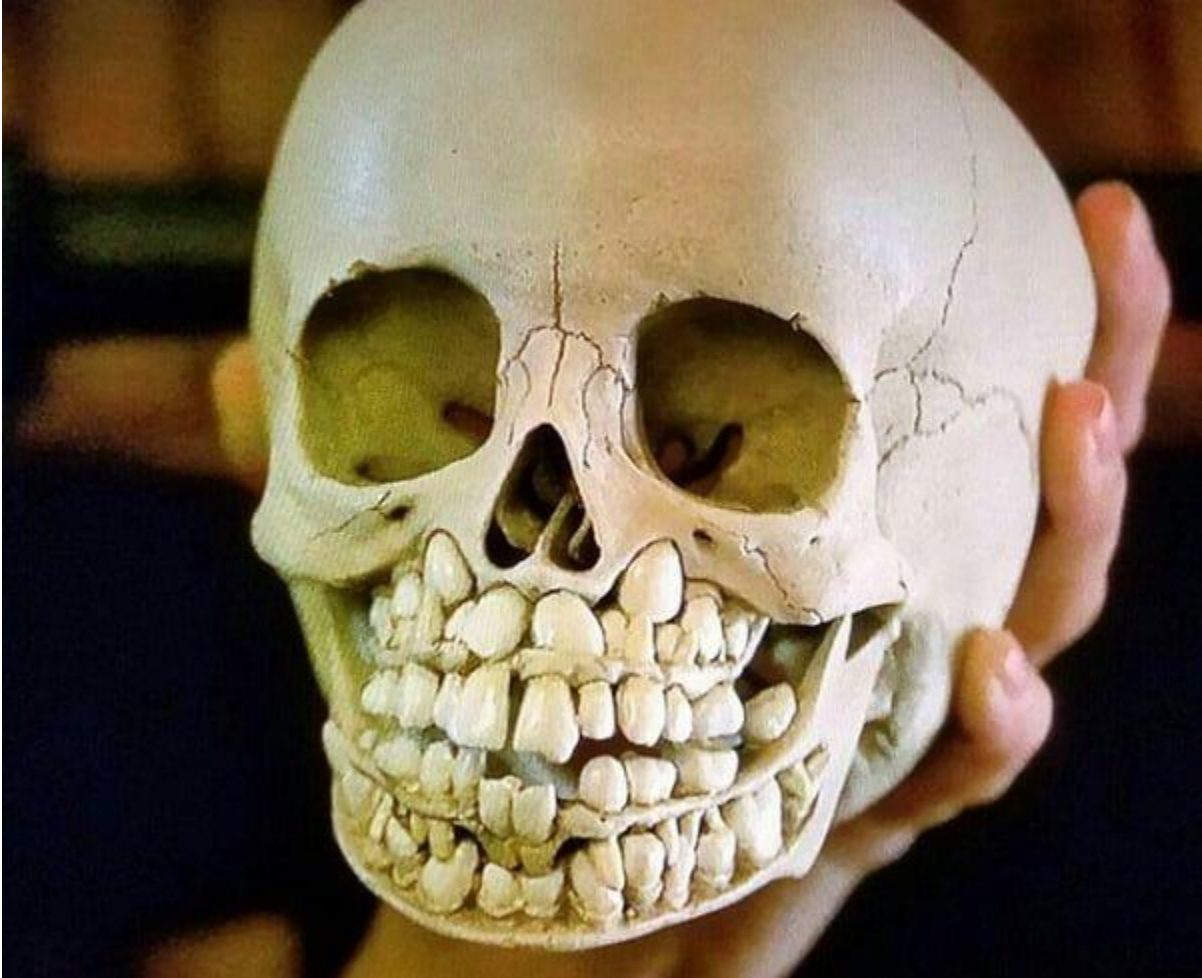

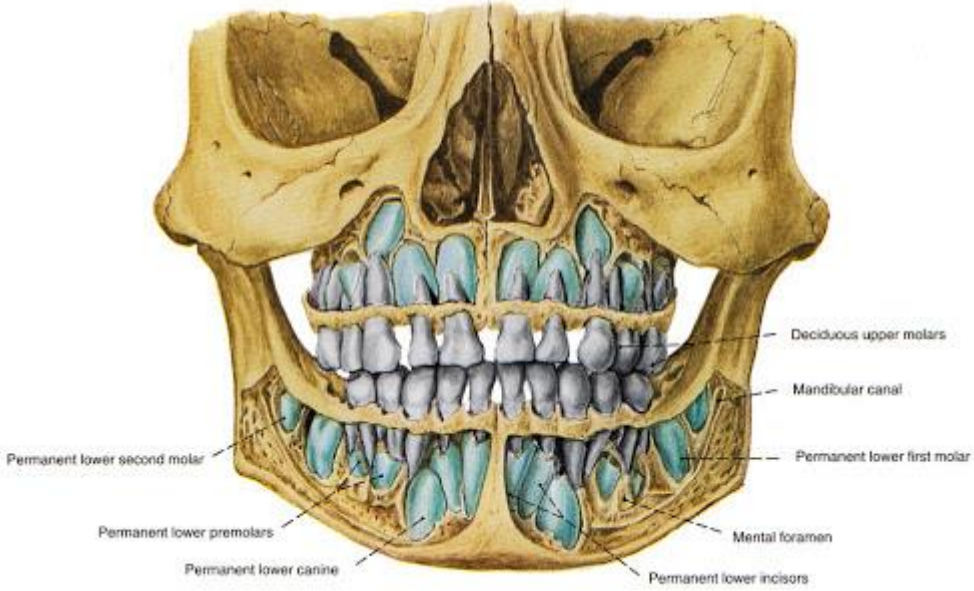

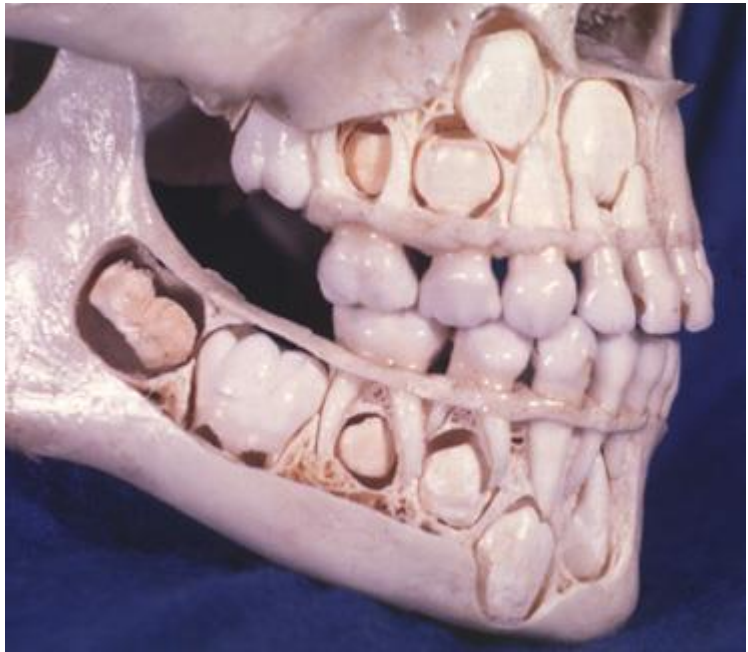

Permanent dentition development

Takes a substantially longer period than primary dentition

Starts in the **middle of the 2nd trimester** (approx. 4 months of prenatal development) and ends with eruption between 7. - 17. (40). year of age

Mechanisms and developmental **stages similar to temporary dentition**

I_1, I_2, C, P_1, P_2 , develop from a successional dental lamina

Successional dental lamina is a derivative of primary dental lamina and is segmented (in contrast to primary dental lamina)



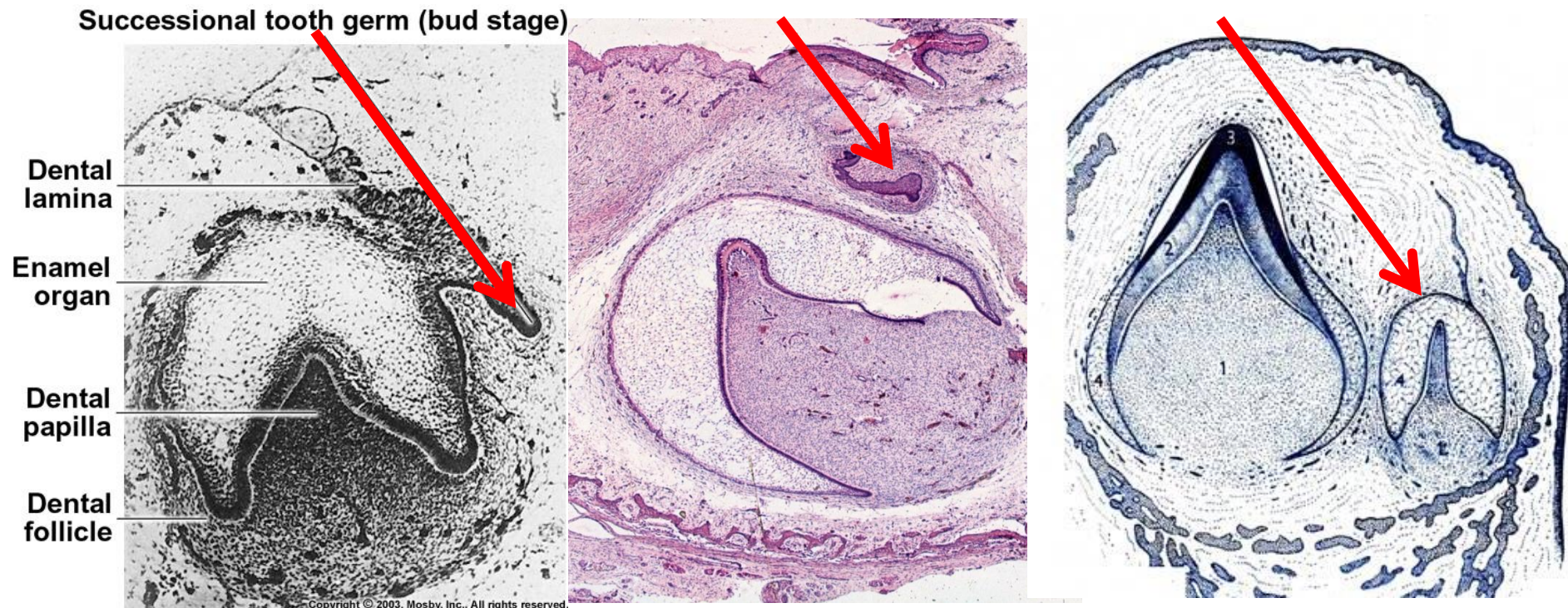

Permanent dentition development

M1, M2, M3 develop from the elongation of the primary dental lamina

Developmentally molars from the secondary dentition belong to the teeth of primary dentition



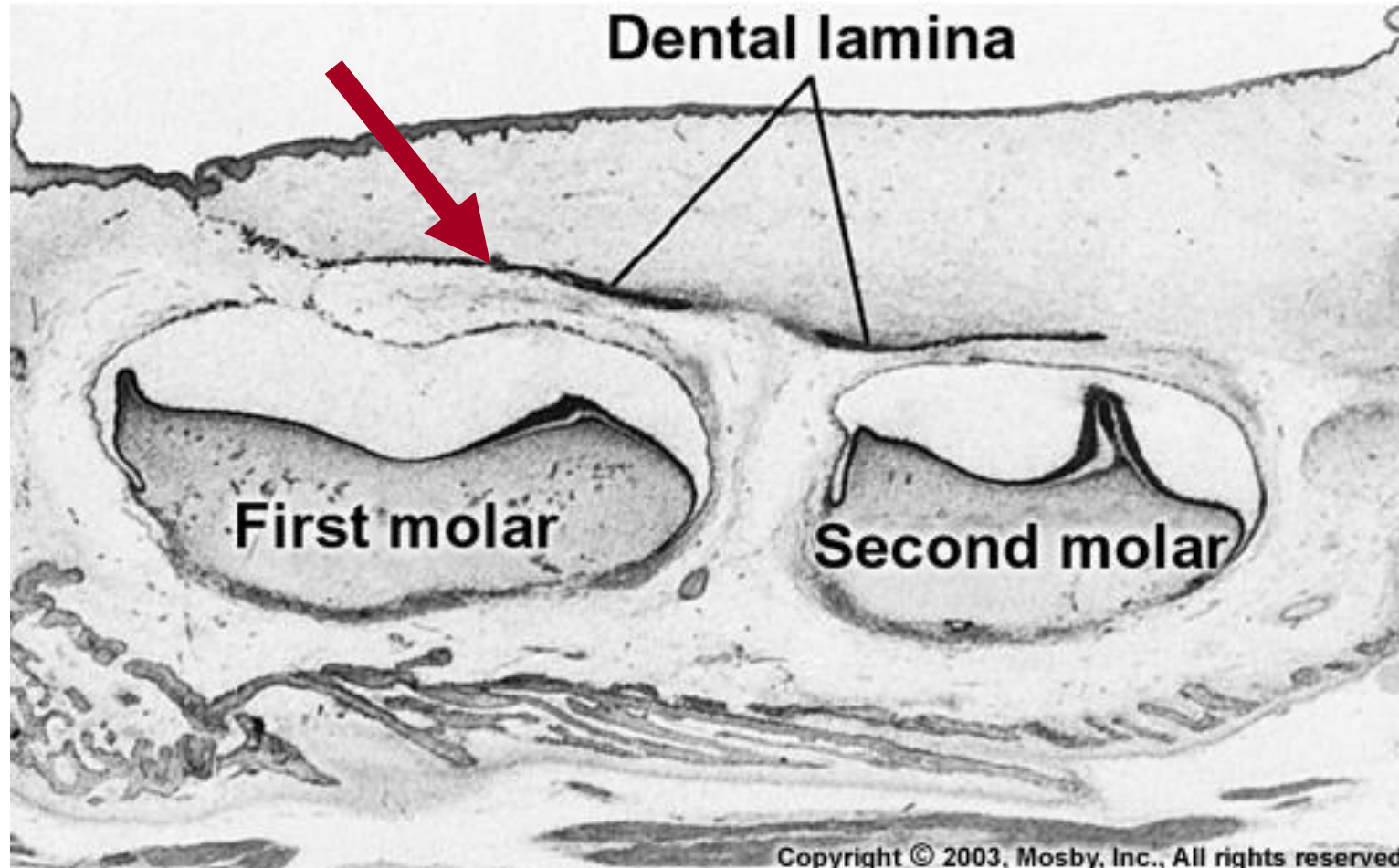

Permanent dentition development



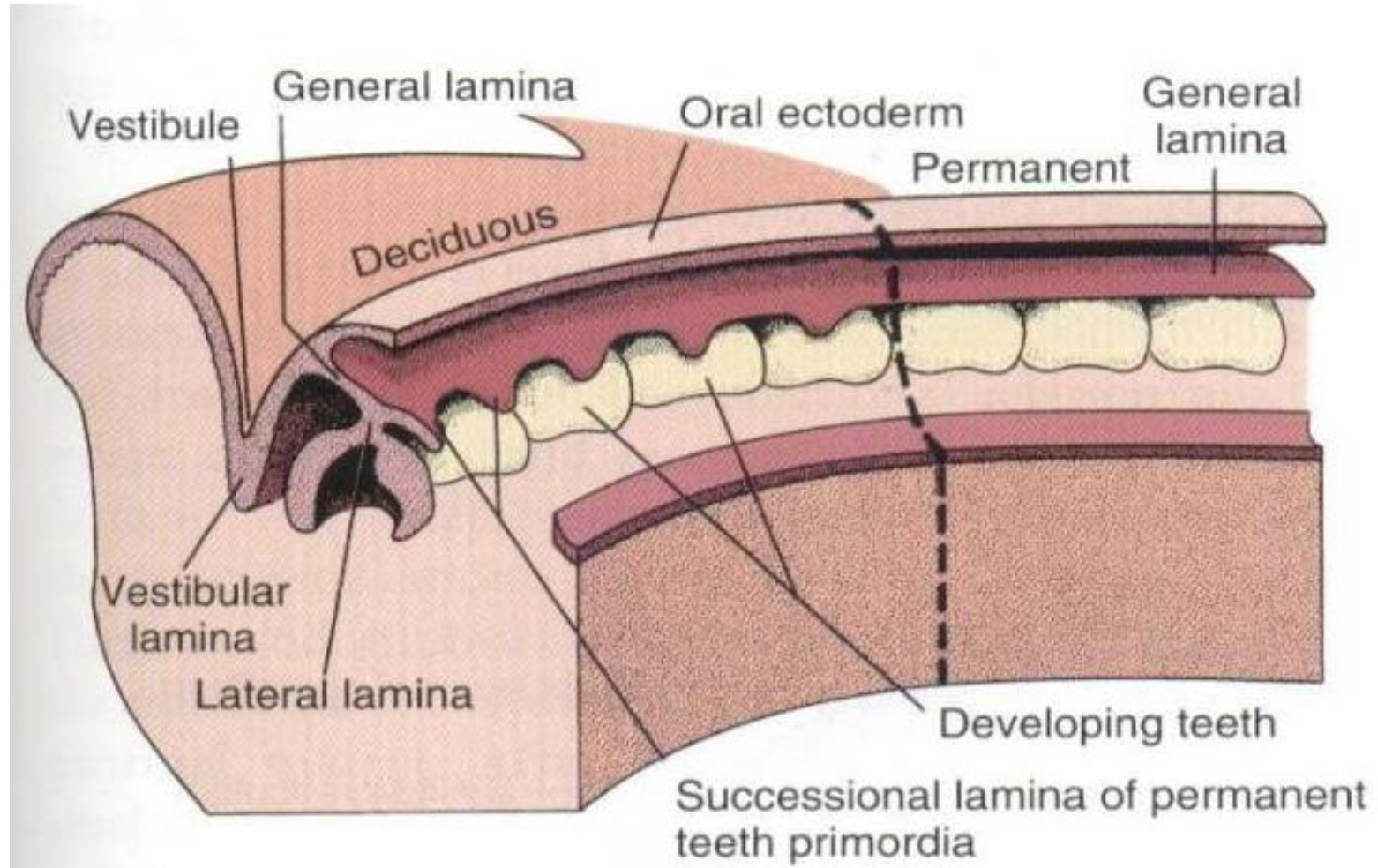

Timeline of primordia of permanent dentition formation

Prenatally:

M ₁	4. month – <i>distal prolongation of the <u>primary lamina</u></i>
I ₁ , I ₂	5 - 6. month
C	8. month

Postnatally:

M ₂	6. month – <i>distal prolongation of the <u>primary lamina</u></i>
P ₁	10. - 12. month
P ₂	18. month (1,5 year)
M ₃	5. year – <i>distal prolongation of the <u>primary lamina</u></i>

Permanent molars developmentally belong to teeth of primary dentition



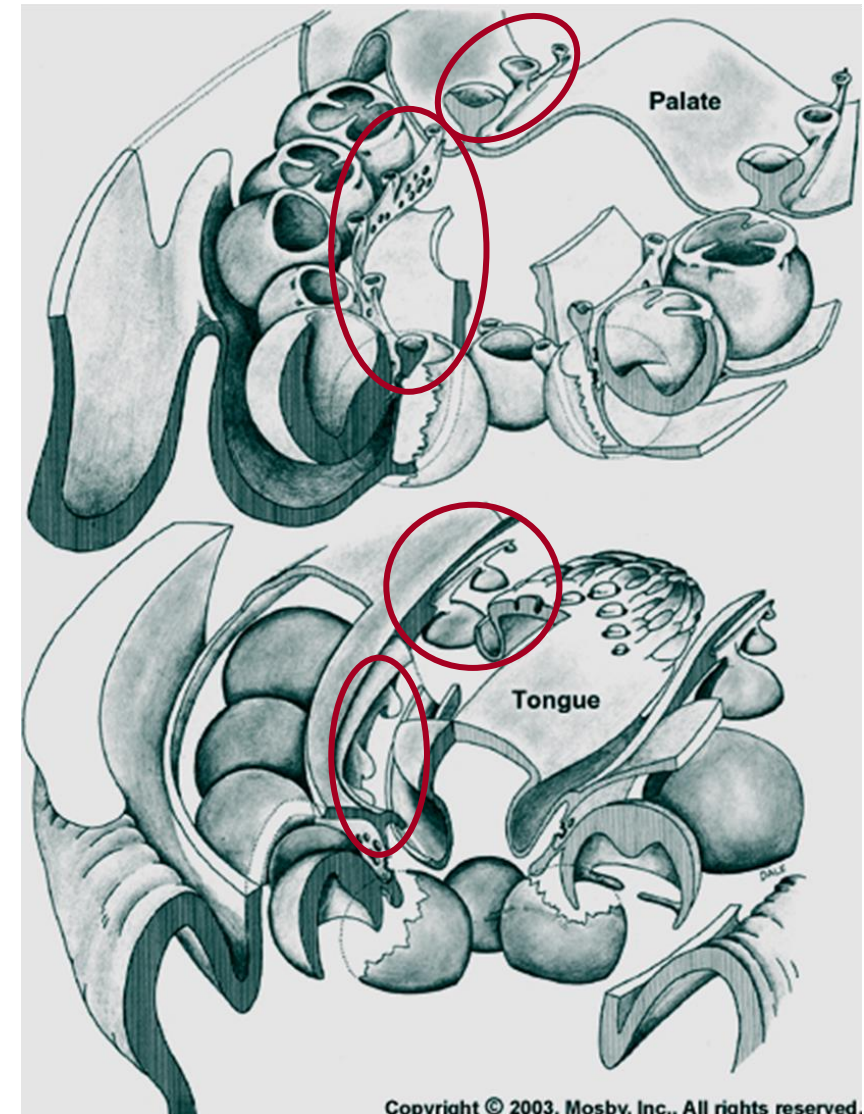

Copyright © 2003, Mosby, Inc., All rights reserved.

foetus - 6 month old

Permanent dentition development

The follicle of temporary and definitive tooth is initially at the same level, both surrounded by ectomezenchyme and sharing part of the dental follicle

During development, the primary tooth grows and secondary takes place under the root of the temporary tooth

The follicles of both teeth separates the bony barrier



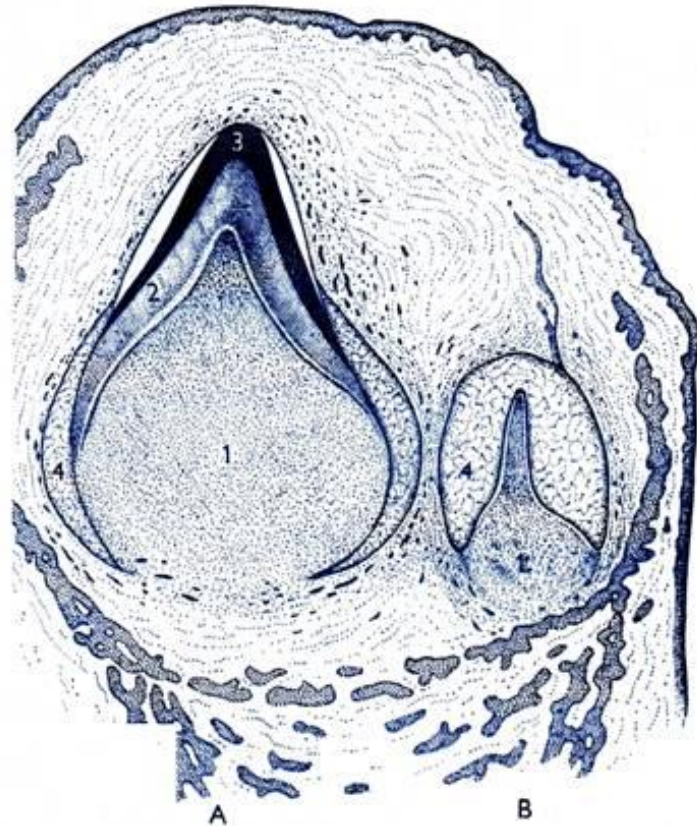

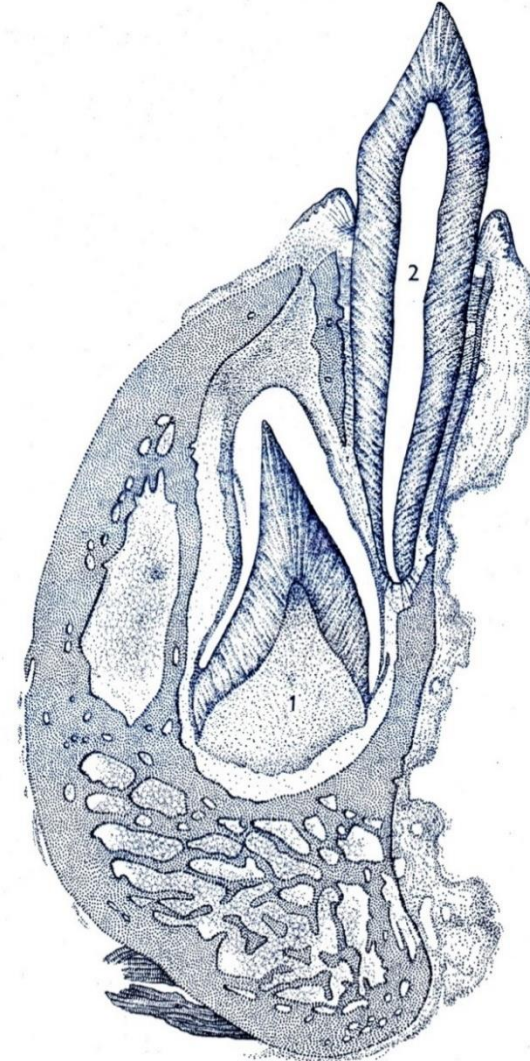

Obr. 83.
Věsná subu. Dočasný zub ve stadiu spozice (A), časné stadium

Bucolingual crosssections through incisors (newborn - 9 years)



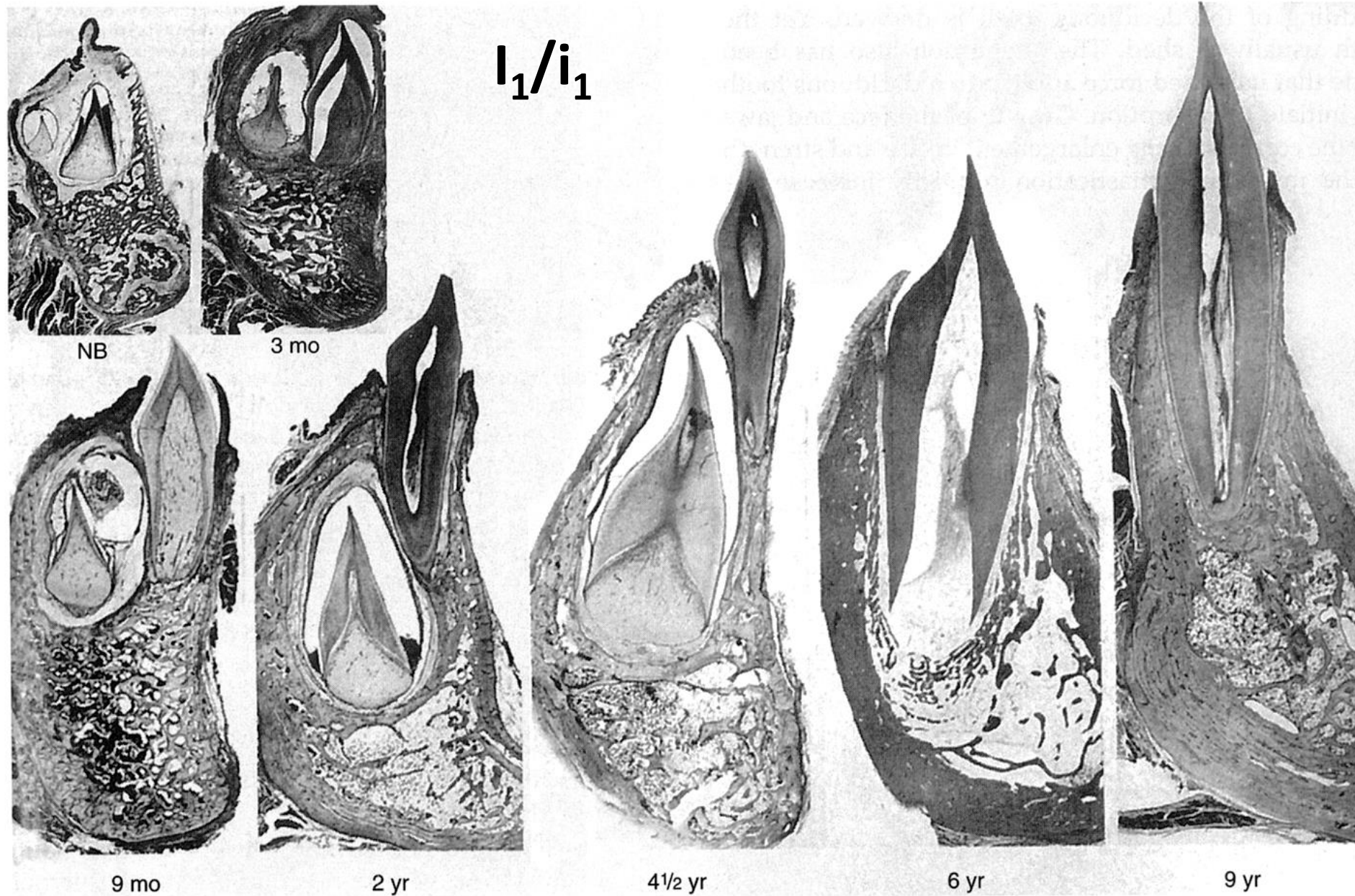

Eruption of permanent teeth

Periodontium loses its ligamentous character

conversion into loose collagenous connective tissue (it still retains the ability of redifferentiation because it provides material for the definitive periodontium)

Epithelial junction is disintegrated and cementum is exposed.

Dental pulp - transformation into stripes of dense connective tissue

... In case of increased load, when the ligaments are no longer sufficient to fix and stabilize the tooth when biting and chewing, the stripes break and the temporary tooth falls out (exfoliation)

The channel formed after the temporary tooth has fallen out (called **gubernacular**), will be used by a permanent crown for easier eruption into the oral cavity





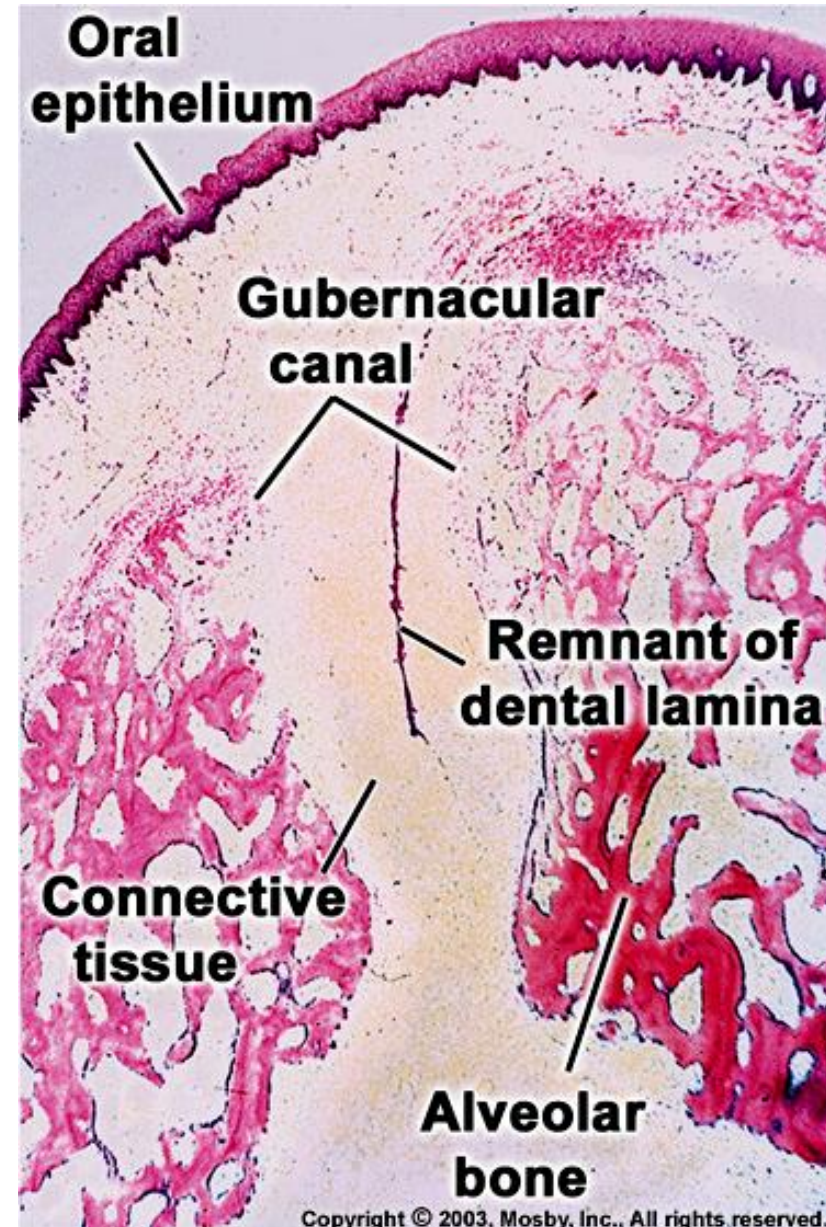

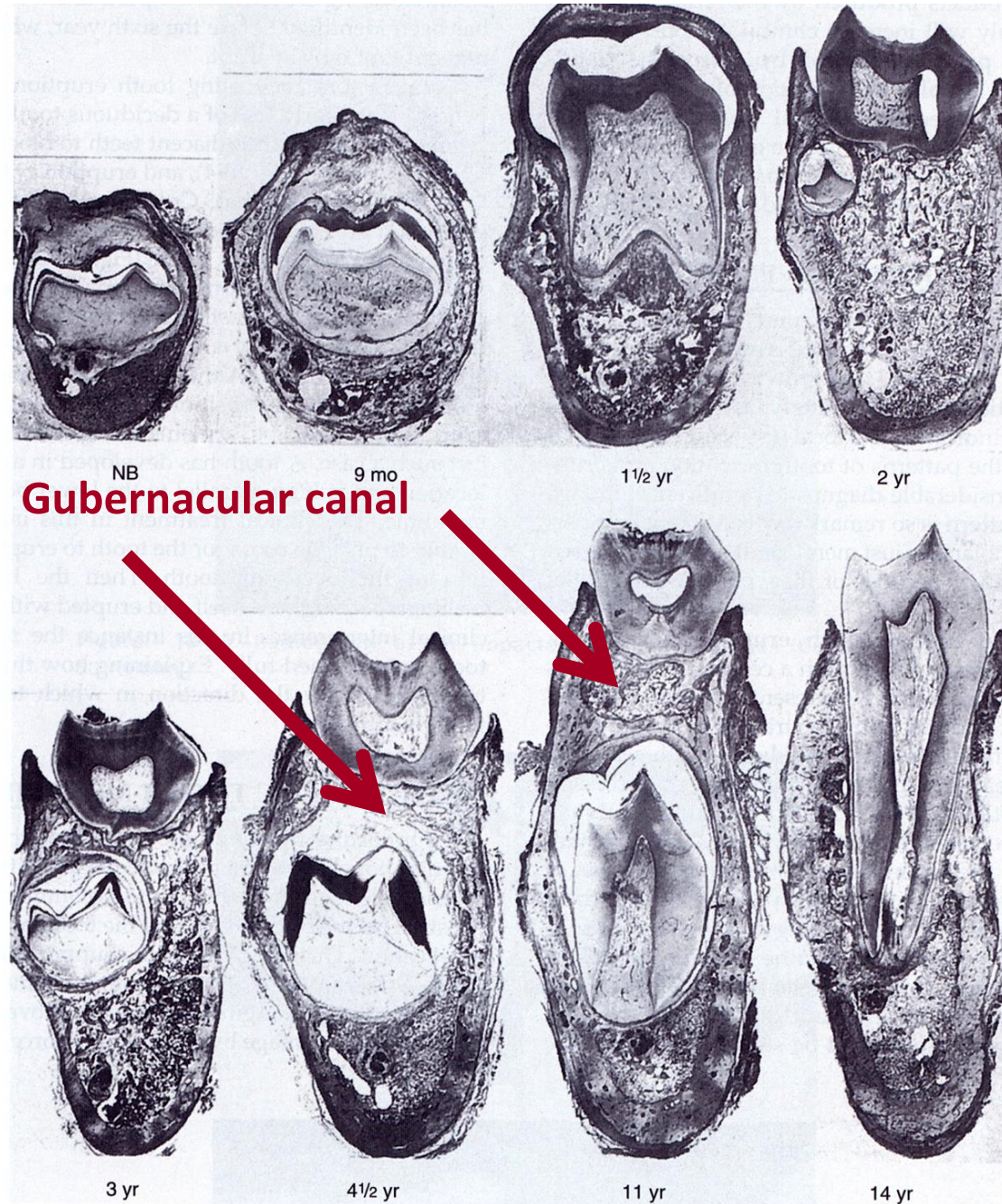

Gubernacular canal

Figure 10-22—cont'd B, Buccolingual sections through the deciduous first molar and permanent first premolar of the mandible at representative stages of develop-

Table 26.1 Chronology of tooth development and the order of eruption

Chronology of the deciduous dentition					Chronology of the permanent dentition									
Tooth	First evidence of calcification (months in utero)	Crown completed (months)	Eruption (months)	Root completed (years)	Tooth	First evidence of calcification	Crown completed (years)	Eruption (years)	Root completed (years)					
<i>Maxillary</i>					<i>Maxillary</i>									
A	3-4	4	7	1½-2	1	3-4 months	4-5	7-8	10					
B	4½	5	8	1½-2	2	10-12 months	4-5	8-9	11					
C	5	9	16-20	2½-3	3	4-5 months	6-7	11-12	13-15					
D	5	6	12-16	2-2½	4	1½-1¾ years	5-6	10-11	12-13					
E	6-7	10-12	21-30	3	5	2-2½ years	6-7	10-12	12-14					
<i>Mandibular</i>					<i>Mandibular</i>									
A	4½	4	6½	1½-2	1	3-4 months	4-5	6-7	9					
B	4½	4½	7	1½-2	2	3-4 months	4-5	7-8	10					
C	5	9	16-20	2½-3	3	4-5 months	6-7	9-10	12-14					
D	5	6	12-16	2-2½	4	1¾-2 years	5-6	10-12	12-13					
E	6	10-12	21-30	3	5	1¼-2½ years	6-7	11-12	13-14					
Unless otherwise indicated all dates are postpartum. The teeth are identified according to the Zsigmondy system.					6	Birth	2½-3	6-7	9-10					
					7	2½-3 years	7-8	12-13	14-15					
					8	7-9 years	12-16	17-21	18-25					
					All dates are postpartum. Teeth are identified according to the Zsigmondy system.					6	Birth	2½-3	6-7	9-10
										7	2½-3 years	7-8	12-13	14-15
										8	8-10 years	12-16	17-21	18-25

Mixed dentition

Dentition, in which temporary and permanent teeth are both present

Mixed dentition period - starts **by eruption of the first permanent molar (M_1)** and ends **by exfoliation of the second temporary molar (m_2)**

Lasts between **6. - 12. year**

Exfoliation (shedding) of deciduous teeth recapitulate their eruption

i1	6. – 8. month	7. year
i2	7. – 12. month	8. year
c	15. – 20. month	12. year
m1	12. – 16. month	10. year
m2	20. – 30. month	11. – 12. year

Mixed dentition



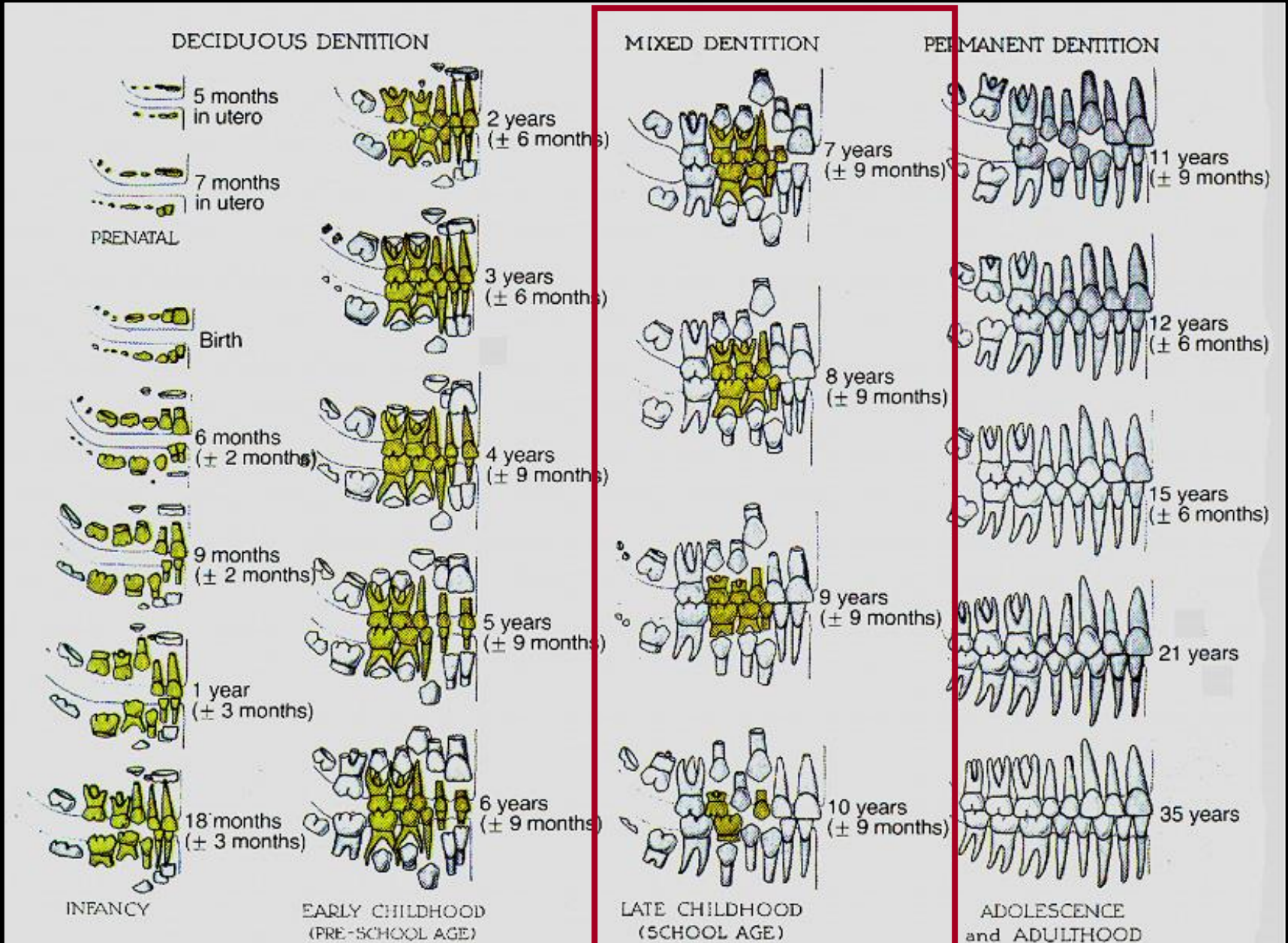

Deciduous teeth are coloured yellow

Congenital dental malformations

Teeth number anomaly

Increased number of teeth

Rudimentary

Supplemental

Decreased number of teeth

Hypodontia

Oligodontia

Anodontia

Fused teeth

dentes confusi

dentes concreti

dental druse

Tooth shape anomalies

Size anomalies

Macrodontia

Microdontia

Anomalies in the hard tissues formation

Enamel

Dentin

Cementum

Tooth positions anomalies

protrusion

transposition

rotation

heterotopy

retention

Anomalies in eruption (related to time)

dentitio tarda

dentitio praecox

Odontomas



Redneck Bird Dogs

Who says pets don't look like their owners?

Numerical abnormalities

a) Dentes supernumerarii (hyperdontia)

more frequent in permanent dentition, the shape of teeth is a normal or garbled (odontoid)
paramolar - molars located labial to molars // distomolar - molars located distal to molars

parapremolars, distopremolars

mesiodens - the upper middle

incisor (maxillary central incisor)



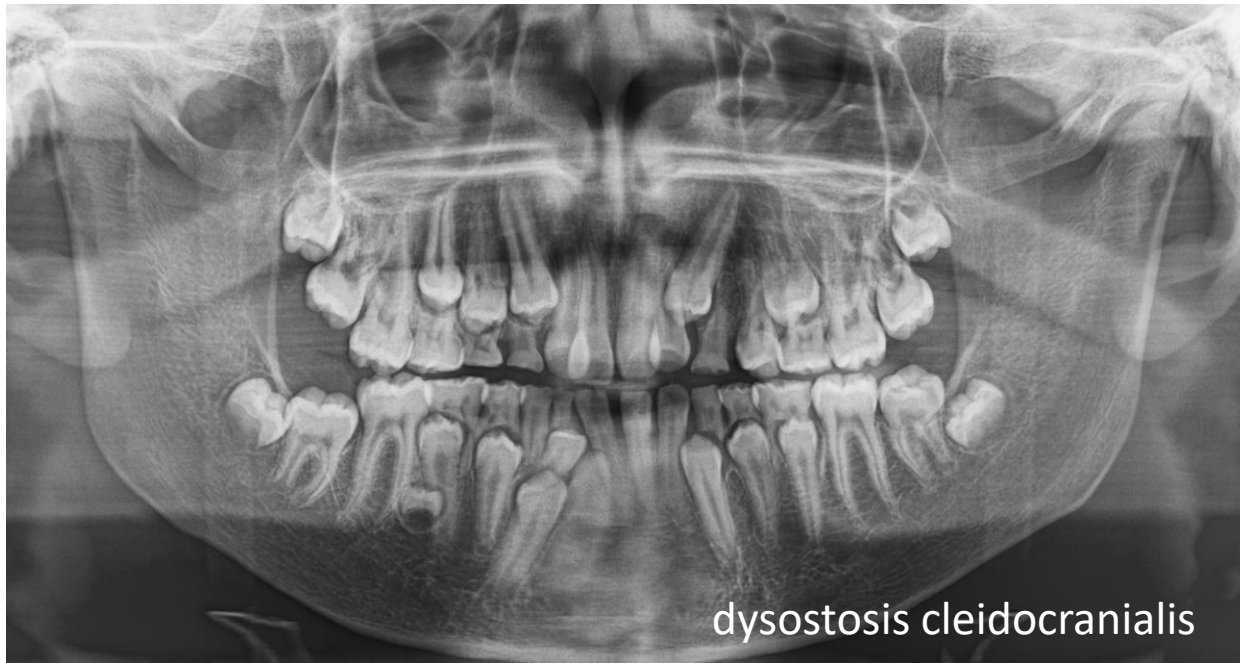

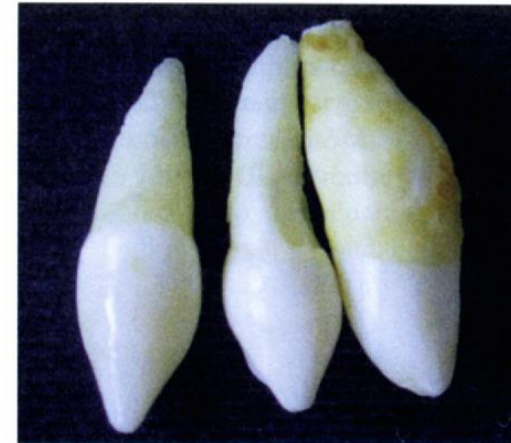

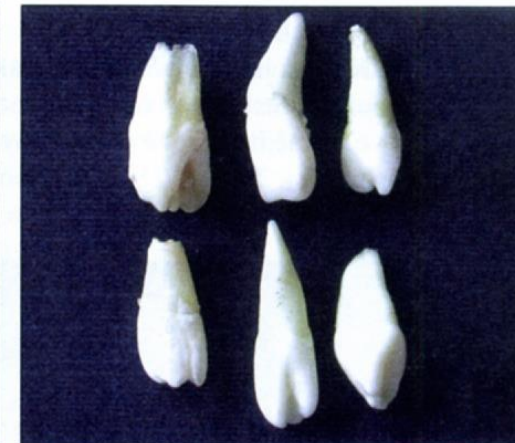

Obr. 22, 23 Extrahované mesiodenty čípkovité (vlevo); hrbolkového a soudkovitého typu (vpravo).



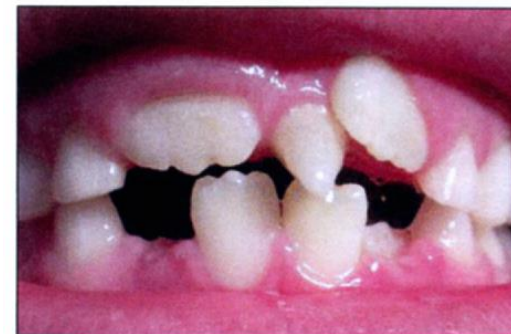

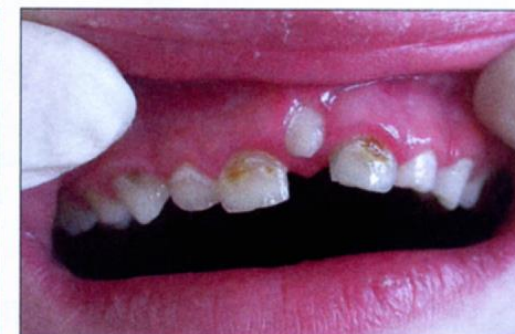

Obr. 24, 25a Prořezaný čípkovitý mesiodens (vlevo); totéž v dočasném chrupu (vpravo).

Mesiodens - in the gap between the upper middle incisors (spherical or conical shape)

Dens parapremolaris - supernumerary tooth on the bucal or palatal side or **dens distopremolaris** (between P2 and M1)

Dens paramolaris - between the first and second molars on the vestibular side

Dens distomolaris - supernumerary 4th molar (located distally to the 3rd molar)

Dentes prelactales (dentes natales) - rare; small supernumerary teeth present at birth, with a small crown and no root (occurring in the region of the lower incisors)

diferenc. dg.: dentitio precox



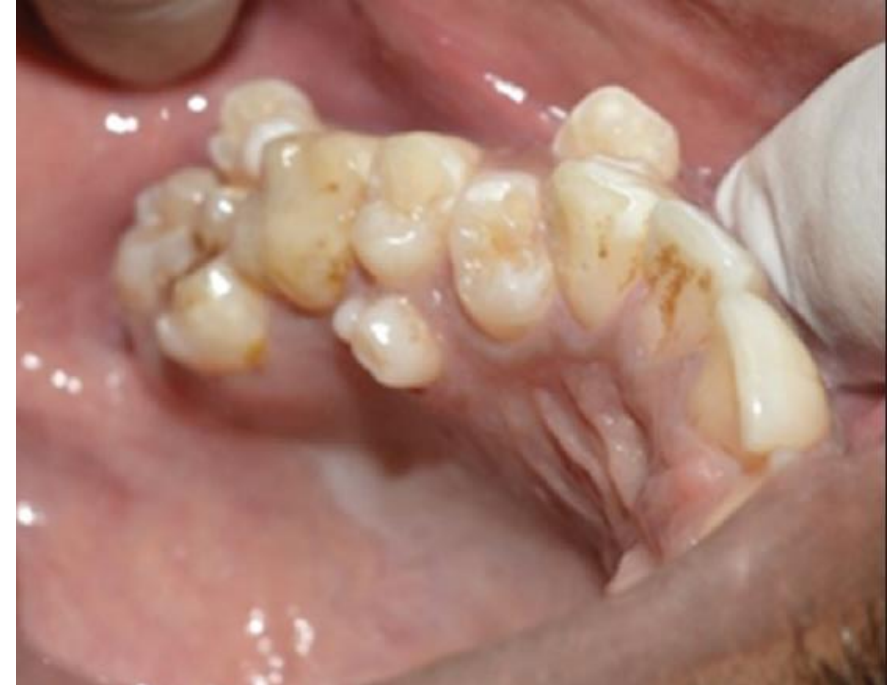

b) Hypodontia

number of lacking teeth is **lesser than 6** - most often M_3 , I_2 , P_2 (lower jaw)

Occurrence: 0.7% (temporary), **2%** (perm.) of individuals (M_3 , I_2 , P_2 /lower)

c) Oligodontia

number of lacking teeth is **more than 6**,

mostly teeth of the same type lack

familiar occurrence, AD inheritance

c) Anodontia

rare, associated with total dysplasia of the ectoderm and ectomesenchyme



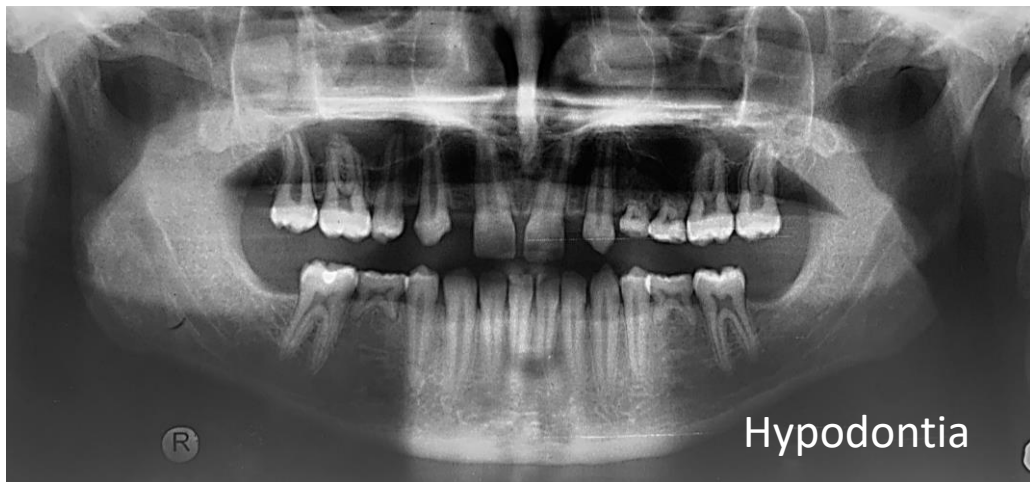

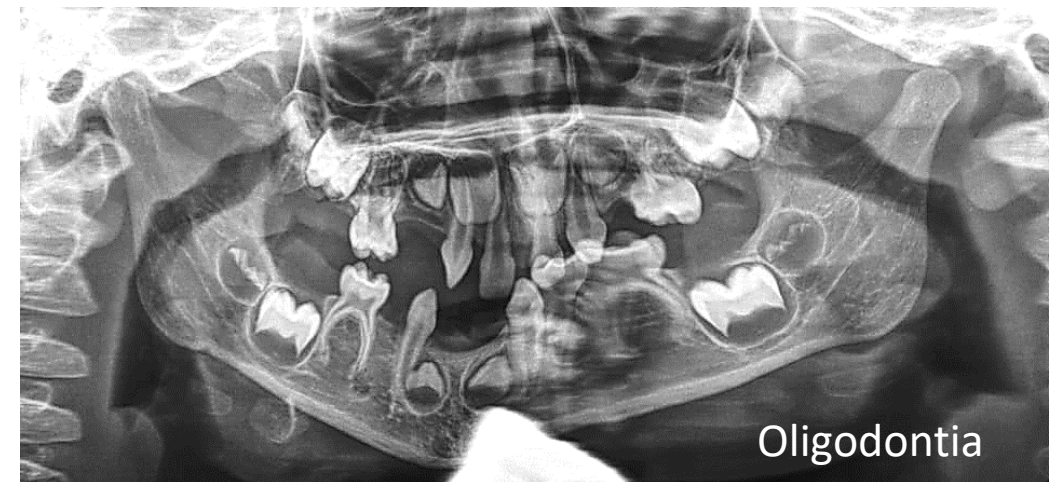

Fused teeth

Dentes concreti and dentes confusi (double teeth)

concreti - adjacent teeth coupled with their roots - **A,B** (separate dental cavities)

confusi - adjacent teeth coupled in the full length (from the crown to the apex) - **C**
have a common dental cavity

most often caused by a fusion of tooth buds
(rarely by division of one tooth bud - dentes geminati)

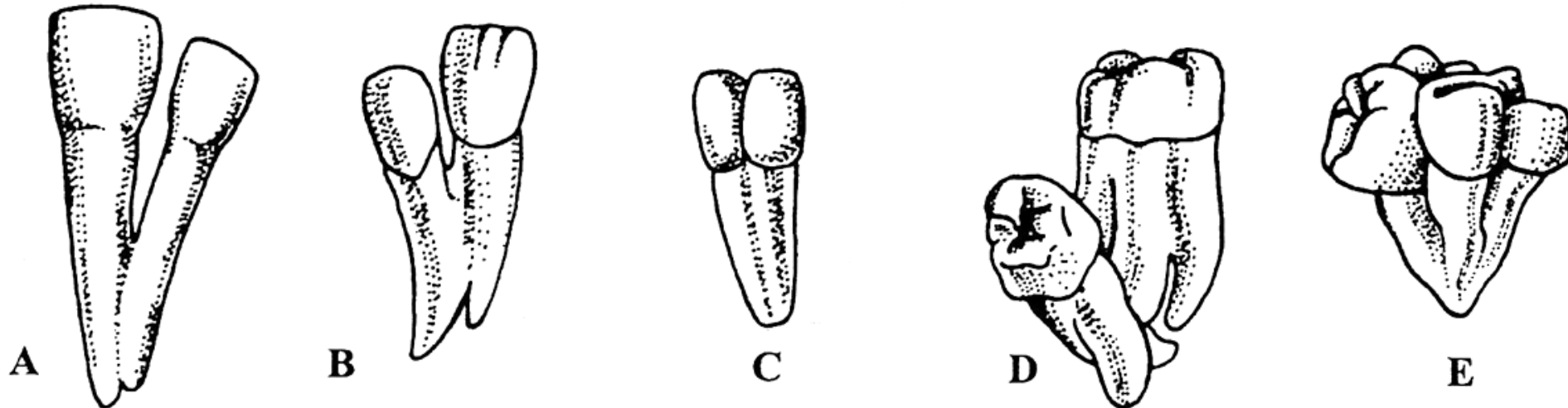

Anomalies of tooth shape

Common – manifested in a crown, neck or root

Caused by activity of aberrant ameloblasts or by defectly developed Hertwig's epithelial sheath

Examples: conically shaped crowns of lateral incisors, reduced or increased length of the root, reduced or increased number of the root branches etc.



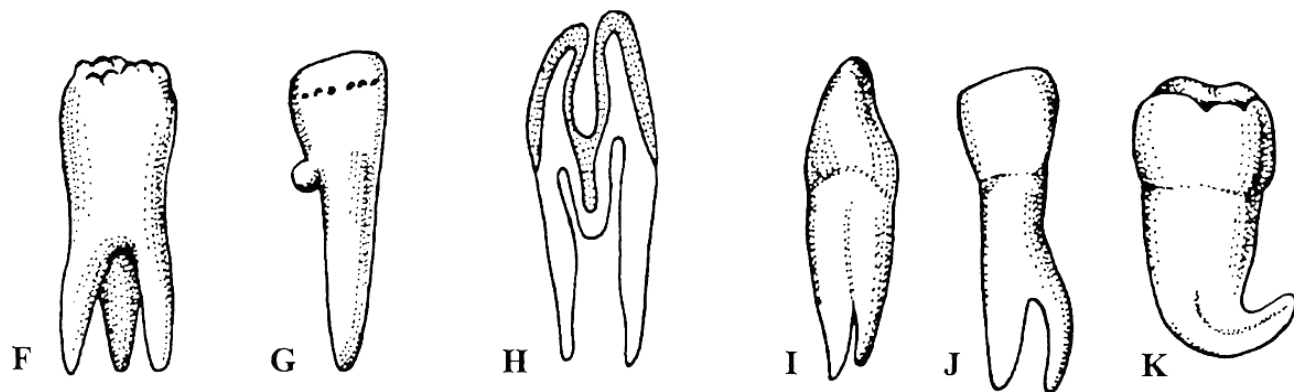

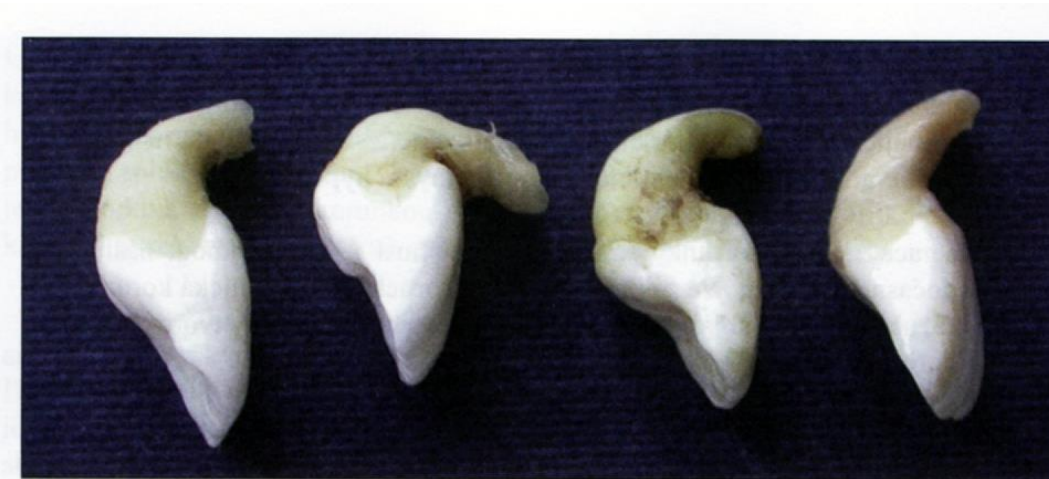

Obr. 68 Kolénkovité zahnutí radixů horních řezáků.

Size of teeth

Macrodontia and Microdontia - increased/decreased activity of individual parts or the entire dental bar (disproportion between the size of teeth and jaws)

Isolated (*microdontia, macrodontia*)

Complete (*macrodontism, microdontism*)



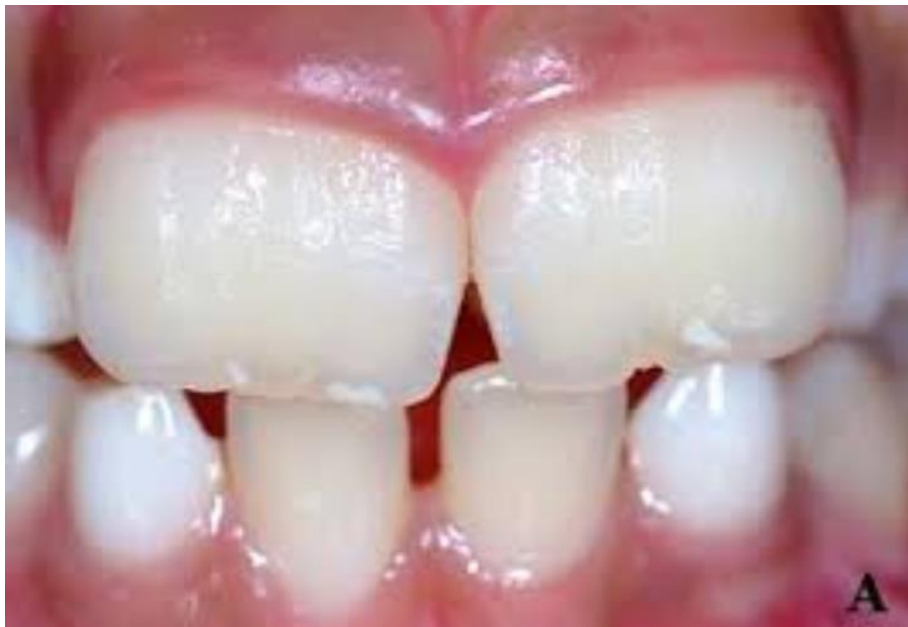

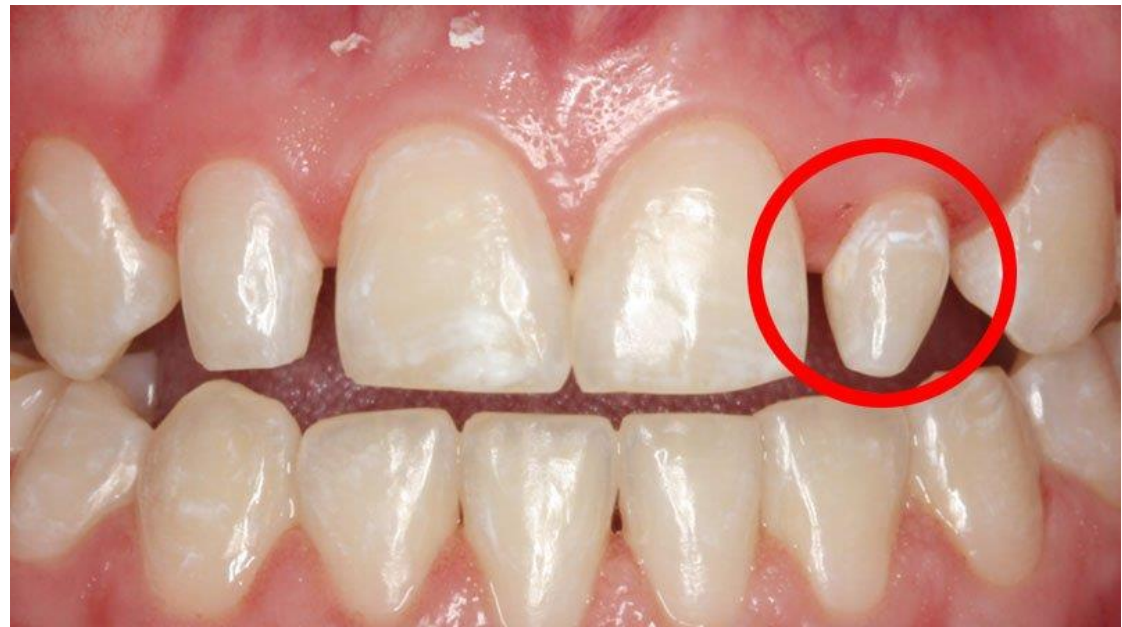

Anomalies of hard tooth tissues

Enamel hypoplasia

occurs when activity of ameloblasts is finished earlier than should be

findings: crown shows usually abnormal shape; enamel is thinner; fissures, scratches, and holes
isolated teeth or group of teeth

Causes:

rachitis, hypoparathyroidism

syphilis congenita (Hutchinson incisors with semilunar edges, „mulberry“ molars)

Inflammatory affections of deciduous teeth connected **with affections of tooth germs of permanent teeth** - enamel of permanent teeth crowns has fissures and is pigmented - Turner's teeth)

treatment of tetracyclin antibiotics



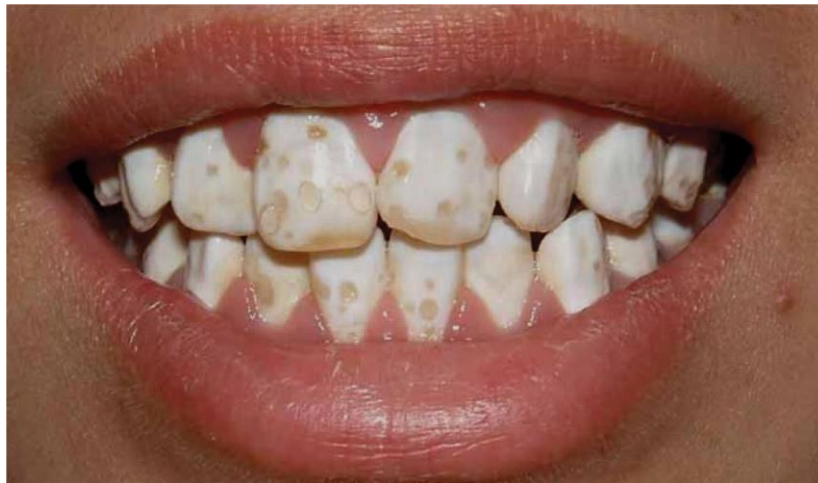

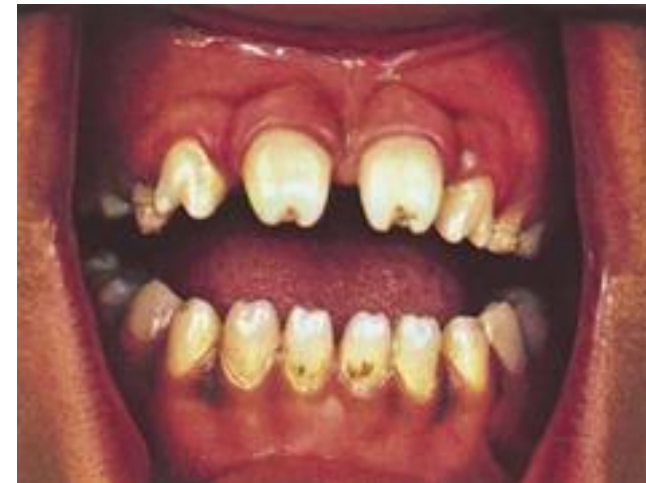

Amelogenesis imperfecta

Always hereditary cause, inheritance of AD, AR, but also linkage to the X chromosome
3 forms: hypoplastic, hypomaturation and hypomineralization

Hypoplastic: local defects (fissures, pitting) or overall thinned enamel, affecting both dentition, temporary or permanent, AD inheritance
(ameloblasts are not functional throughout amelogenesis)

Hypomaturation: normal enamel thickness, but pigmented appearance and yellow-white to brown colour compared to healthy enamel, softer and easily peels away from dentin
Occurrence temporary, permanent or both dentitions, AR inheritance

Hypomineralisation: the enamel is of normal thickness after eruption, but is very soft.
Soon disappears during natural attrition (it can also be removed with sharp objects)
patients complain of sensitivity to cold and heat
1 in 20 000 school-age children

Dentin

Dentinogenesis imperfecta

disorder in the development of dentin, which is pinkish to brownish and contains a reduced number of dentinal tubules
teeth are smaller, gray-blue color to brownish color

enamel is normal, but is easily separated from dentin (fast abrasion), the in temporary teeth are usual crown fracture

rare, AD inheritance

Sclerosis of dentin

caused by obliteration of dentinal tubules



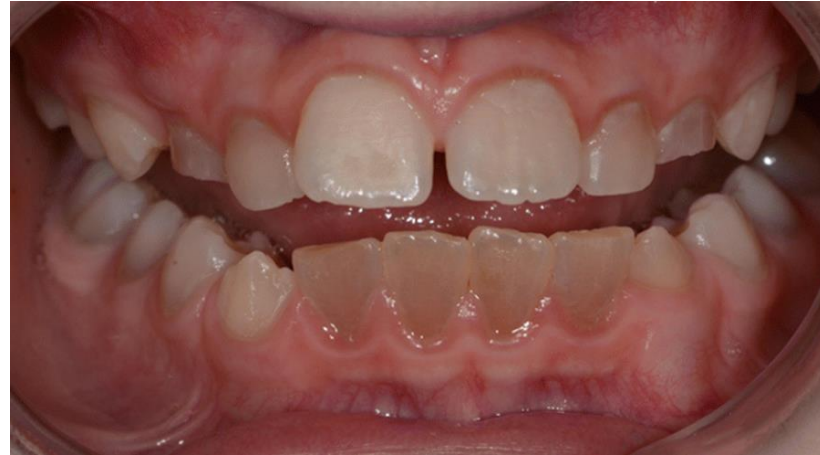

Cementum

hypercementosis (hereditary)

aberrant cementum

in the periodontium **cementicles**



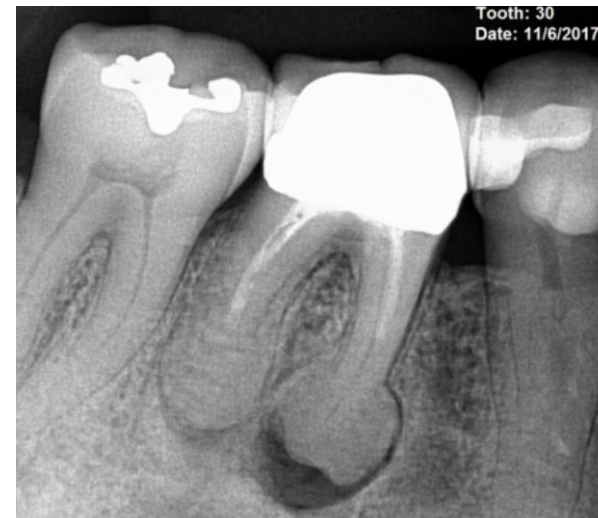

Anomalies of tooth position

Protrusion - longitudinal axis inclined labially

Retrusion - longitudinal axis inclined orally (into the oral cavity)

Transposition - exchange of space between 2 adjacent teeth in the dental arch (canine / incisor or first molar / canine)

Rotation - rotation of the tooth around the longitudinal axis (mesiorotation, distorotation)

Heterotopia (anomalous eruption) (heteros other, topos - site location)

the tooth was established and developed at an atypical site (isthmus faucium, hard palate) or cut outside the maxillary arch (vestibularly or lingually)

Anomalies in eruption (time)

Dentitio tarda - no tooth is erupted until the end of the 10th month

Dentitio praecox - the first temporary tooth erupt before the 4th month of age