Cerebellum

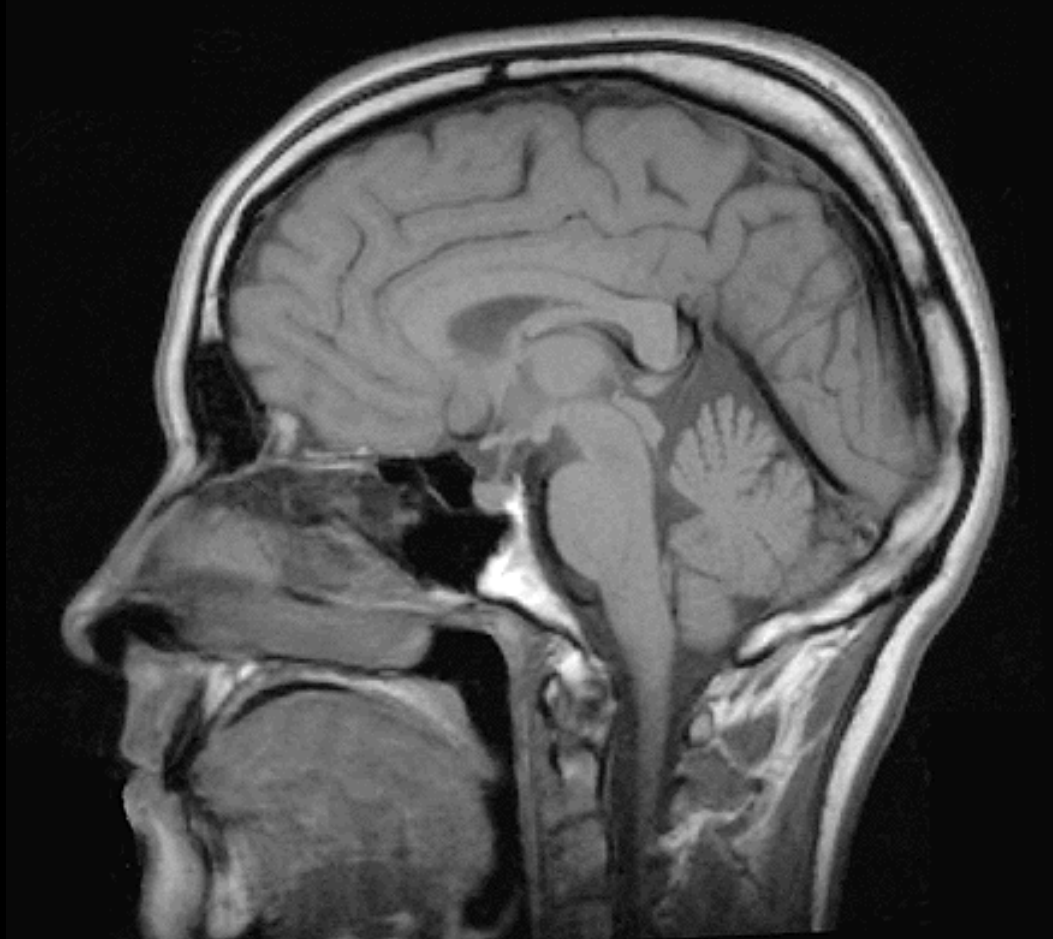

Coordination of movements



Margo ant., incisura cerebelli ant.

Margo post., incisura cerebelli post.

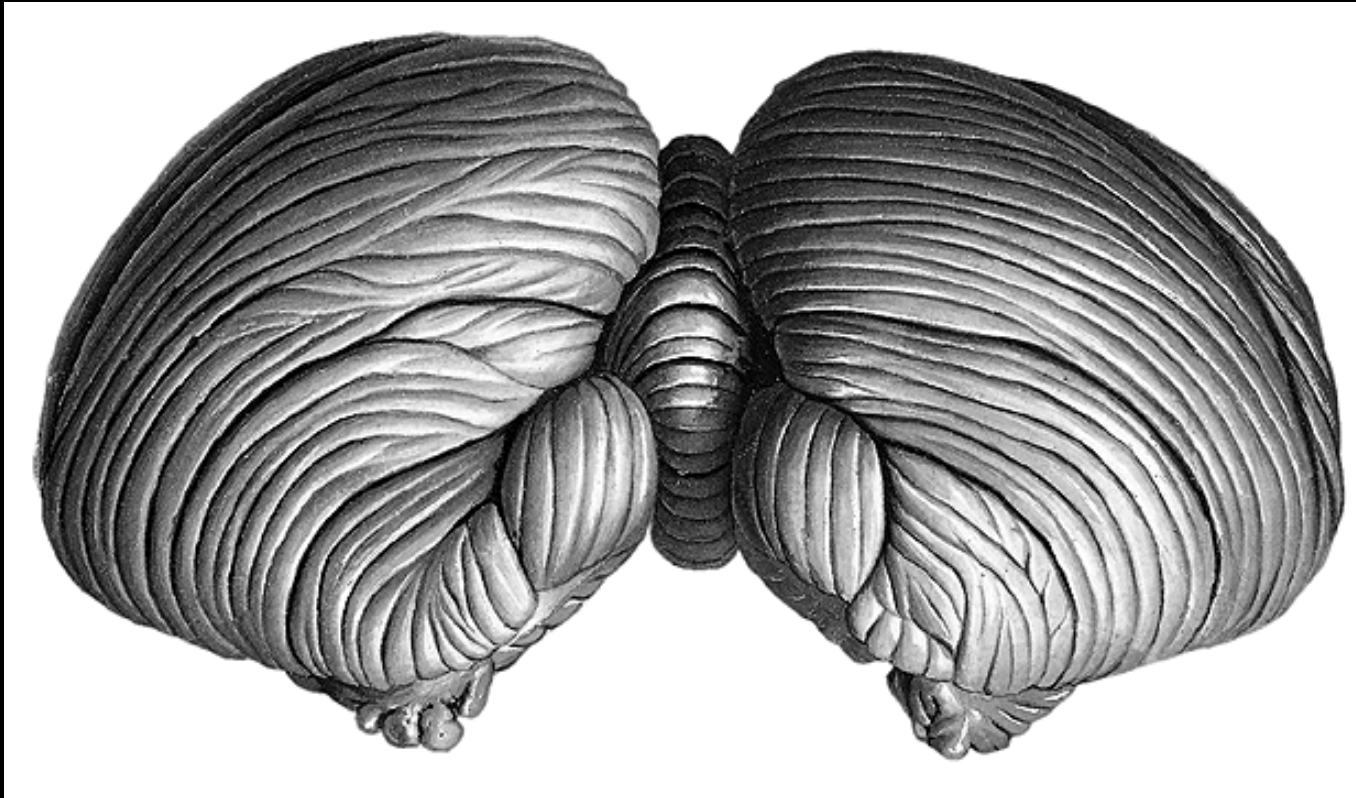

Vermis

Hemispheres

Pars flocculonodularis

Folia, lobuli, lobi





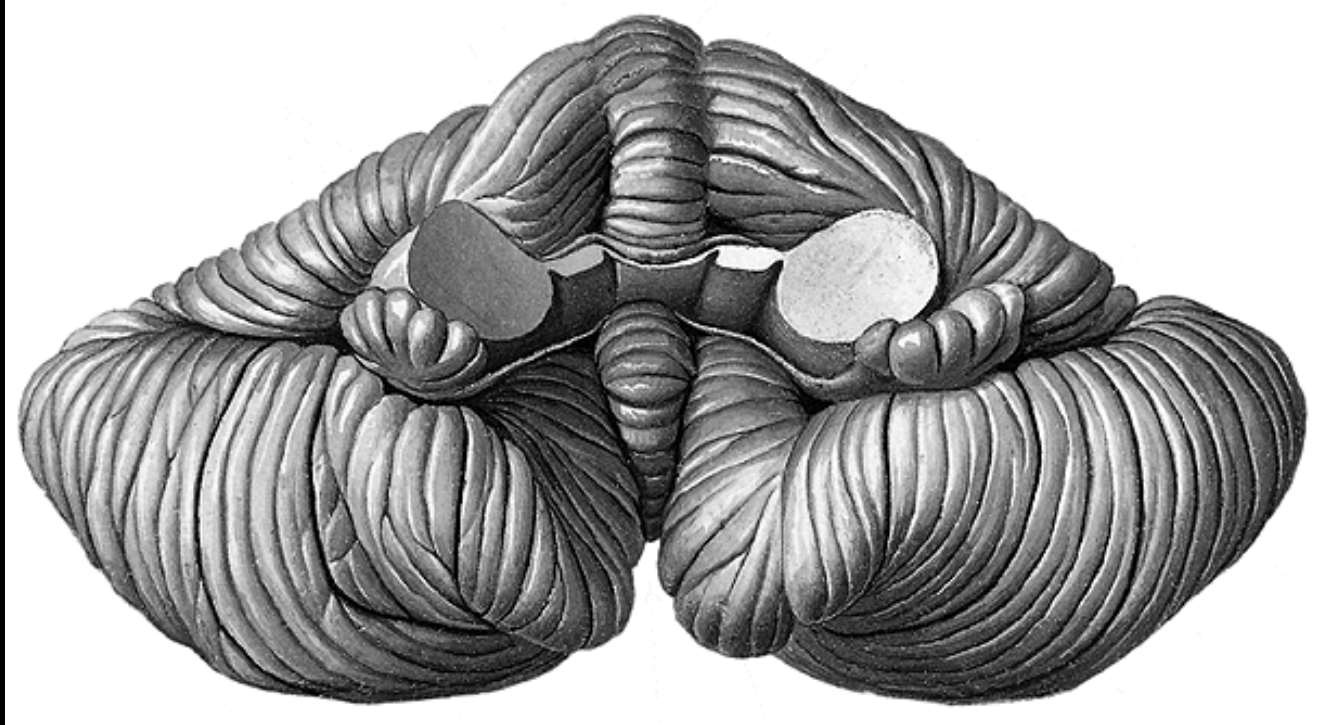

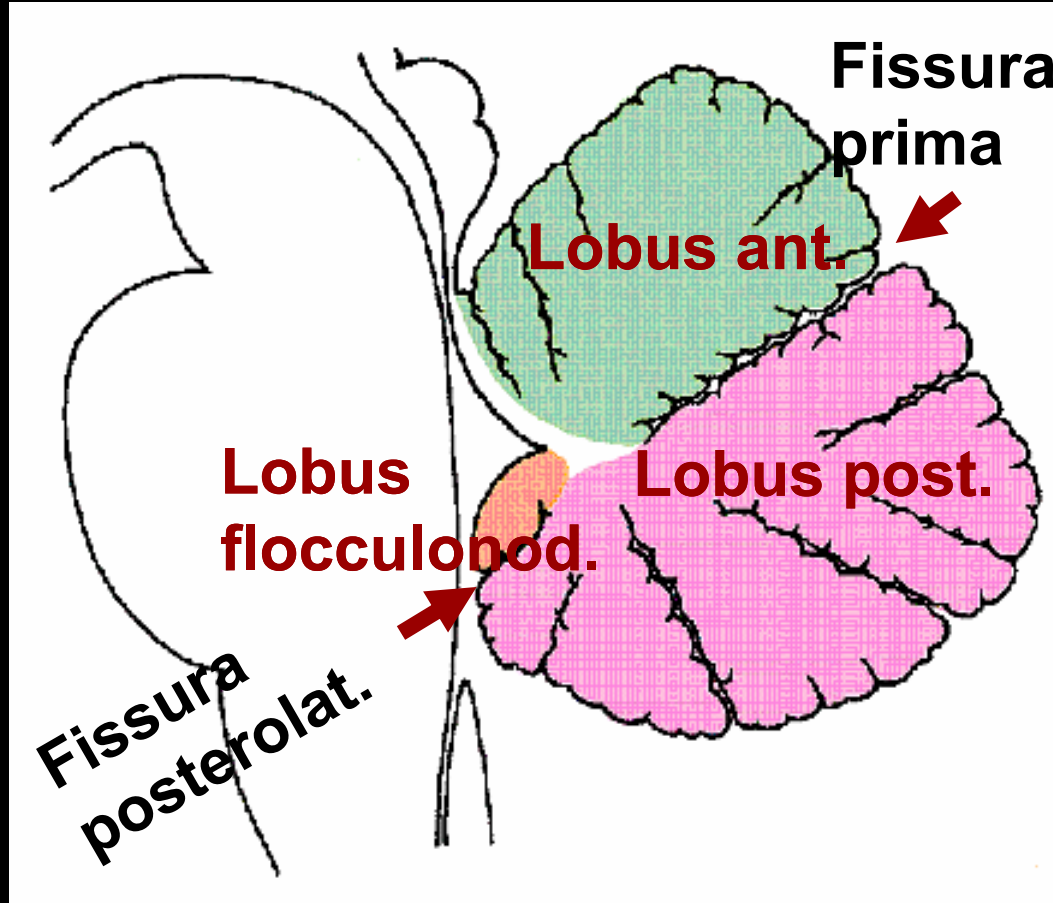

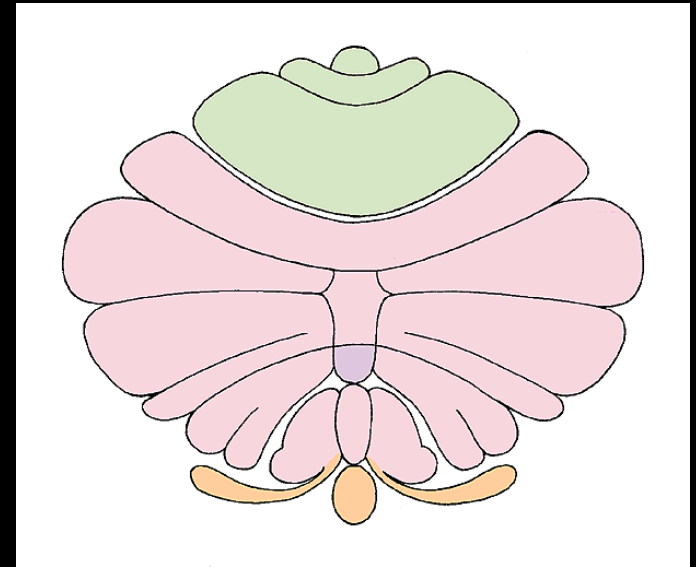

Developmental anatomy



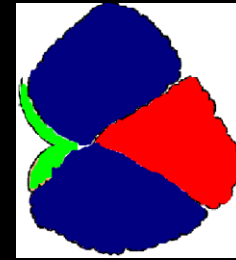

Afferents from vestib. labyrinth
fish, amphibians

Archi cerebellum

VESTIBULO - CEREBELLUM

Afferents from spinal cord and brainstem

Paleo cerebellum

SPINO - CEREBELLUM

reptiles, birds, mammals

Afferents from cortex telencephali

Neo cerebellum

PONTO - CEREBELLUM

Structure of the cerebellum



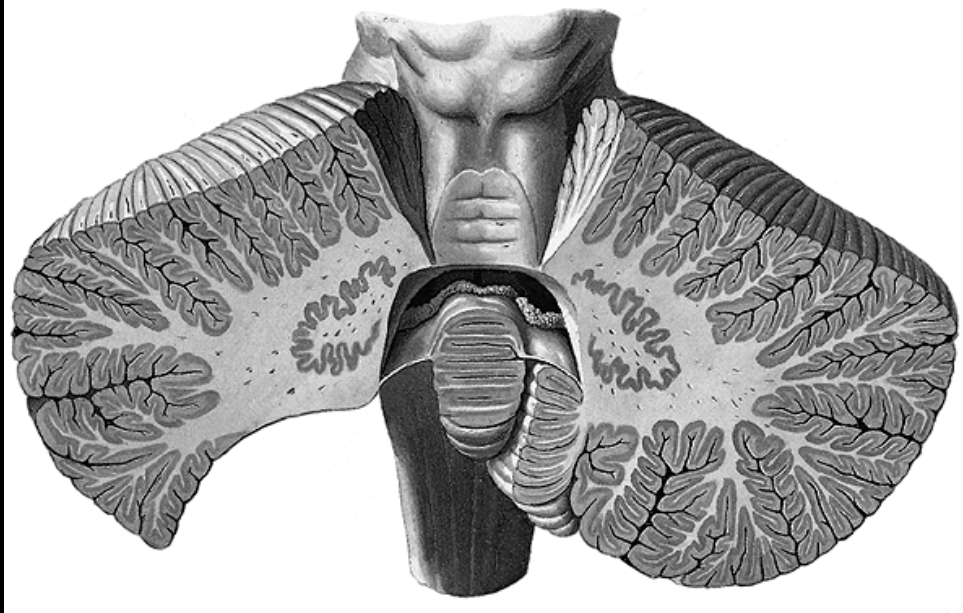

Grey matter

Cortex cerebelli

→ str. moleculare

← str. ganglionare

→ str. granulare

Nuclei cerebellares

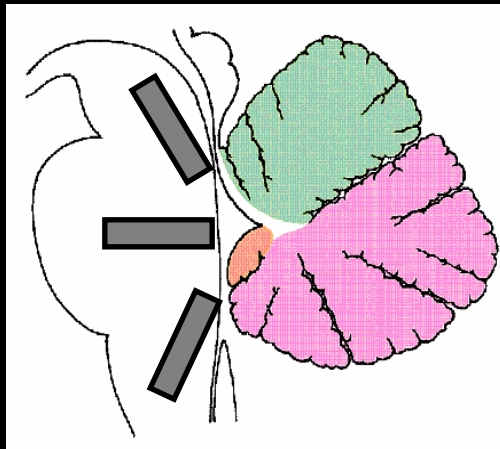

White matter

Subst. medullaris

laminae albae (arbor vitae)

Pedunculi cerebellares



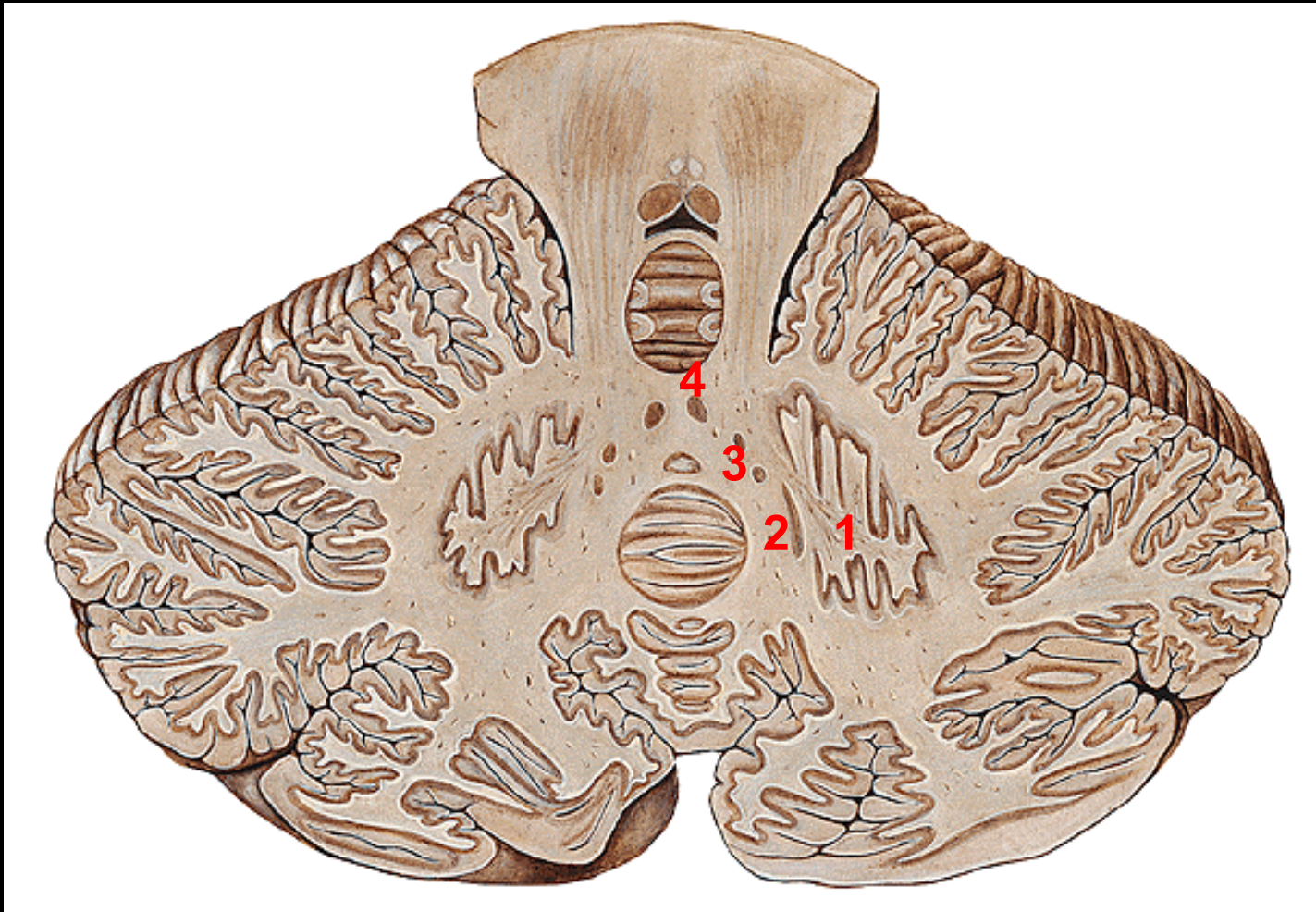

1 ncl. dentatus

2 ncl. emboliformis

3 ncll. globosi

4 ncl. fastigii

Nuclei cerebelli





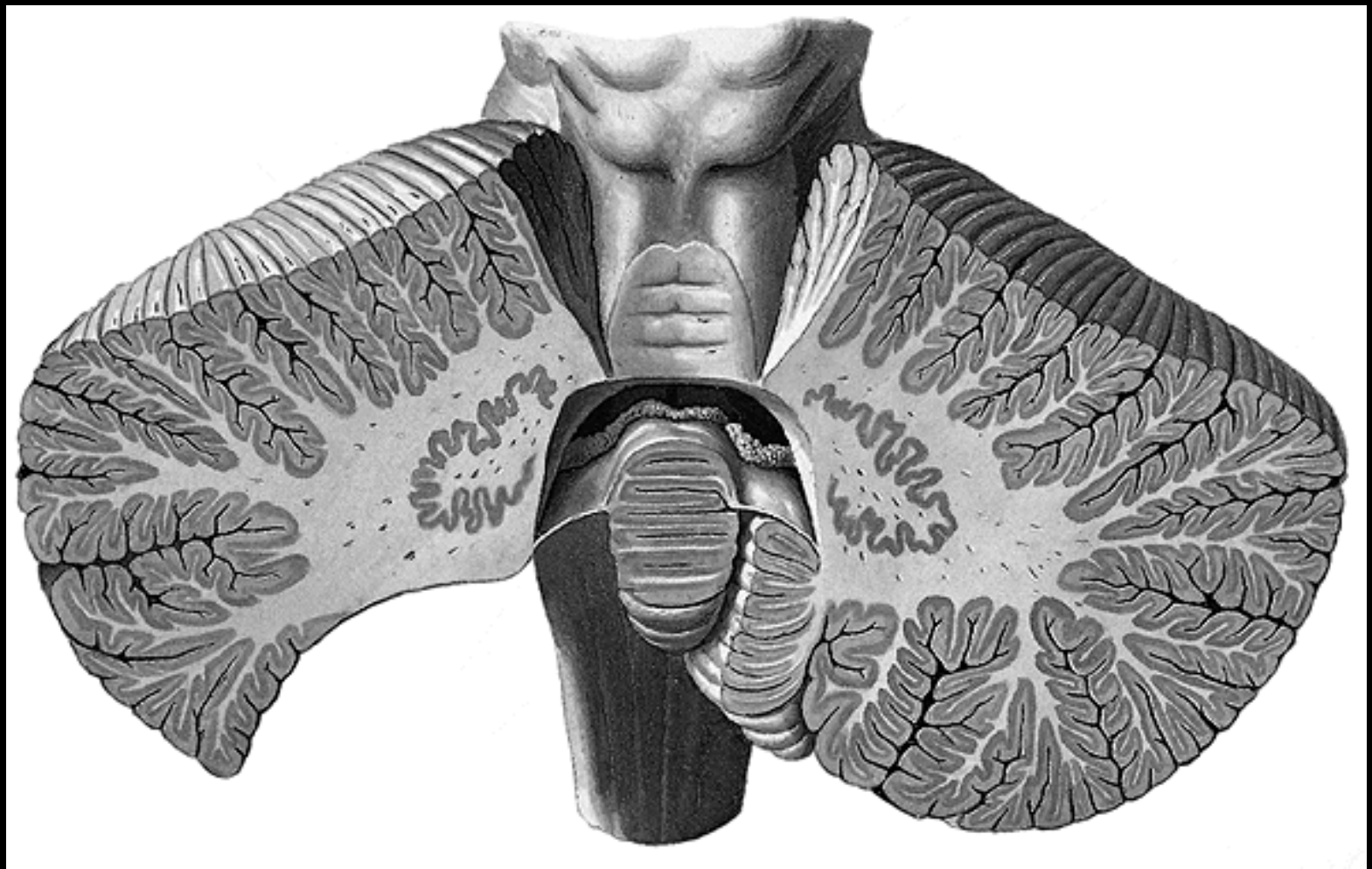

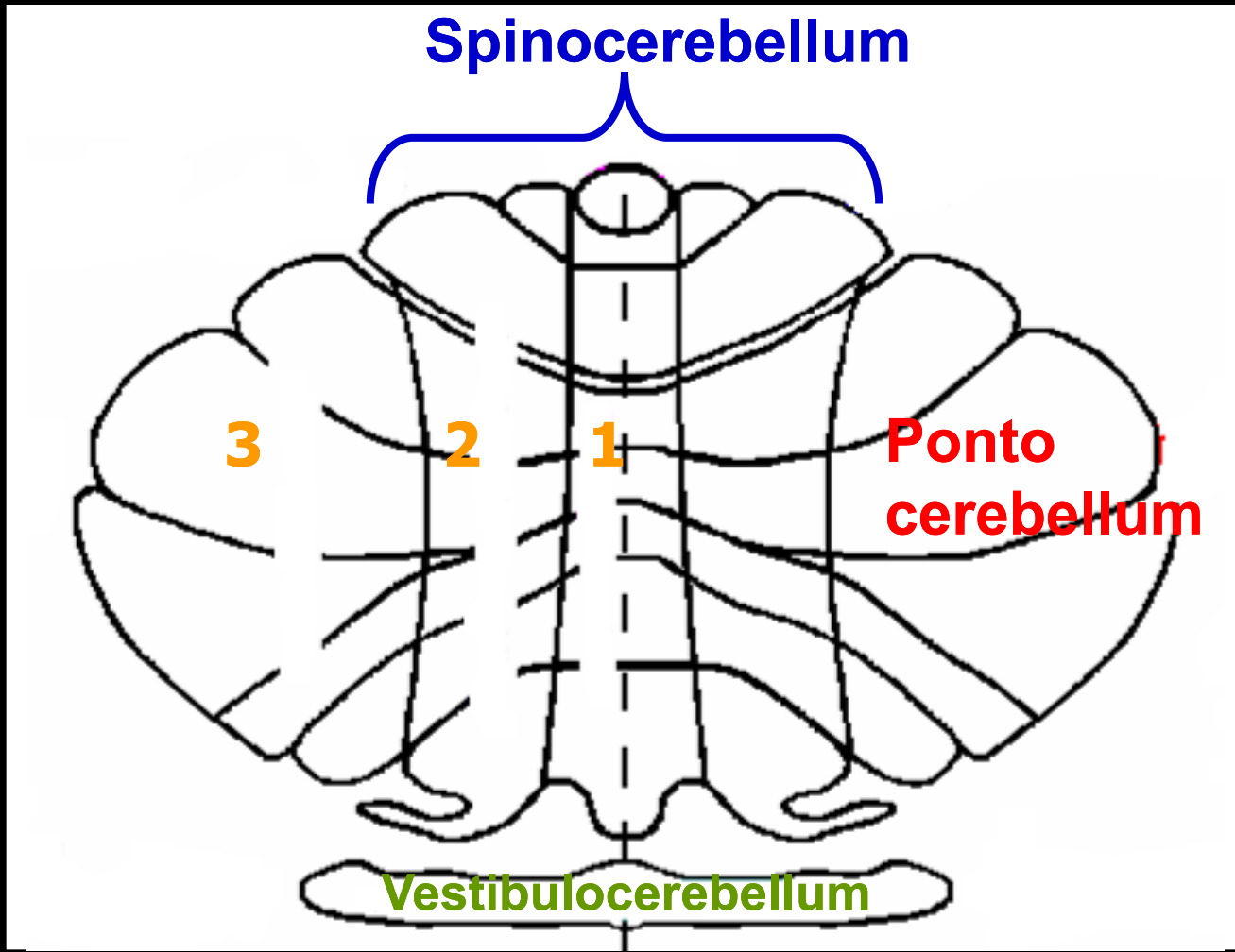

- 1** median zone
- 2** paramedian zone L. flocculonodularis
- 3** lateral zone



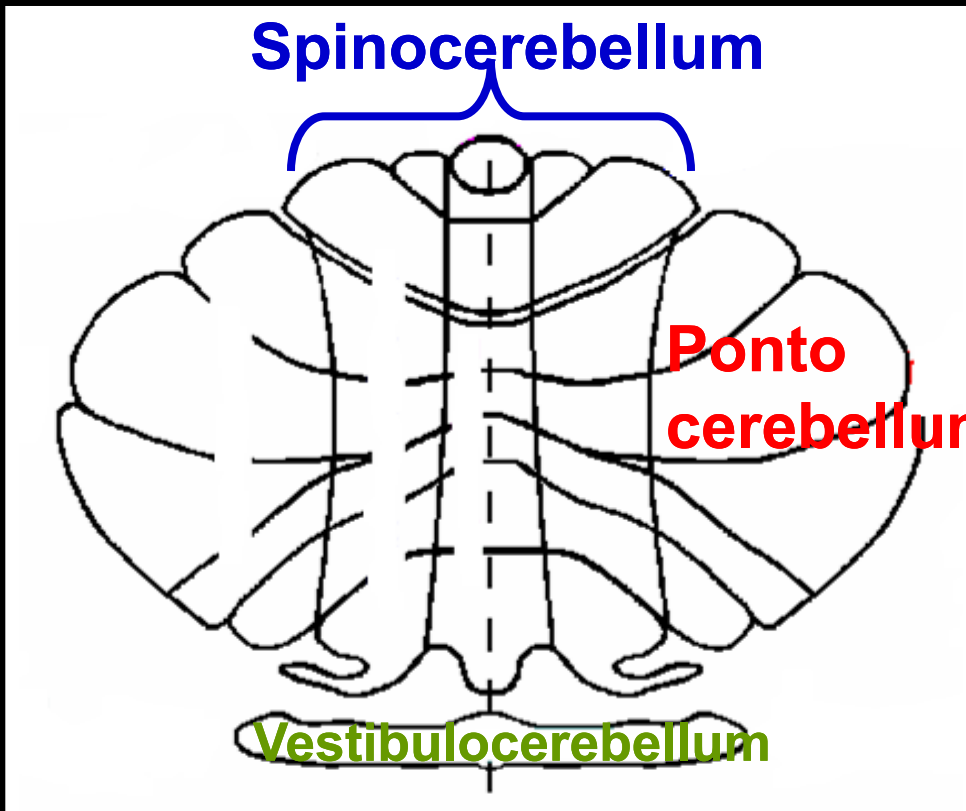

Vestibulocereb. ncl. vestibulares

Spinocereb. ncl. fastigii, emboliformes, globosi

Neocereb. ncl. dentatus



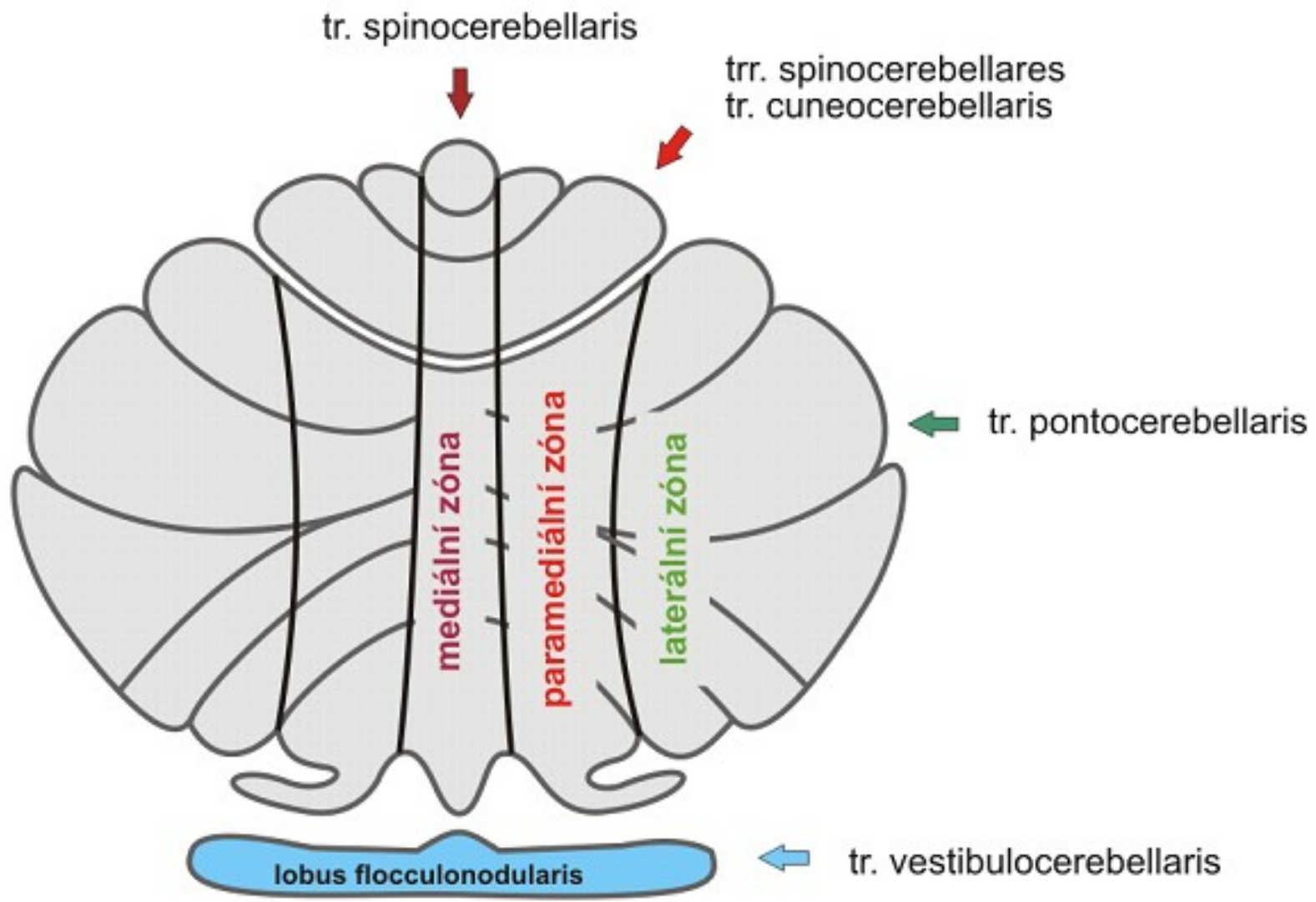

tr. spinocerebellaris

tr. spinocerebellares
tr. cuneocerebellaris

tr. pontocerebellaris

mediální zóna

paramediální zóna

laterální zóna

lobus flocculonodularis

tr. vestibulocerebellaris

Pedunculi cerebel. inf.

→ tr. sp-ce post., cuneo-ce, bulbo-ce, ve-ce, re-ce, olivo-ce

← from lobus flocculonodul. do ncll. vestibulares (tr. ce-ve) to RF of the brainstem (tr. ce-re)

Pedunculi cerebel. medii

→ tr. ponto-ce

Pedunculi cerebel. sup.

→ tr. sp-ce ant., ru-ce a afferents from ncl. mesenceph. CN V

← from ncll. emboliformes, globosi and dentatus

Afferents : efferents = 40:1

Pathways of the cerebellum



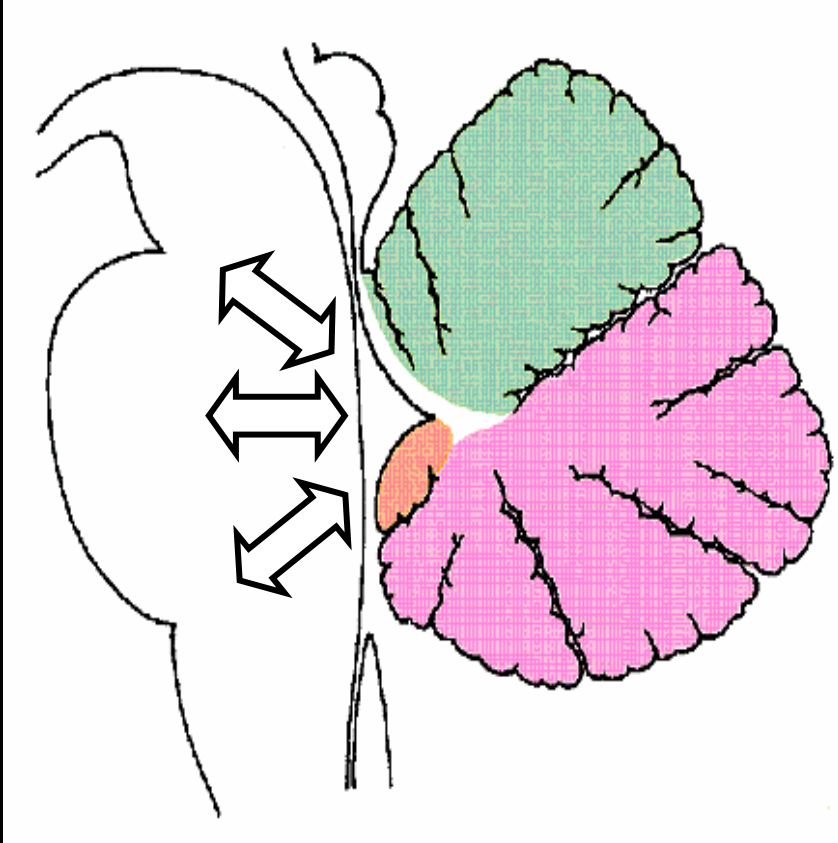

Afferents to the cortex cerebelli

from vestib. labyrinth
from spinal cord and
brainstem

from cortex of the brain

Efferents from the nuclei
to brainstem, thalamus

Function of the cerebellum

archicerebellum > posture and eye movements

paleocerebellum > progressive movements (walking, swimming etc.)

neocerebellum > manipulative movements and speech

Ataxia inability to stand upright without support

Dysmetria „overshooting“ - the hand may travel past the target

Dyssynergia incoordination

Adiadochokinesia inability to perform rapid alternating movements



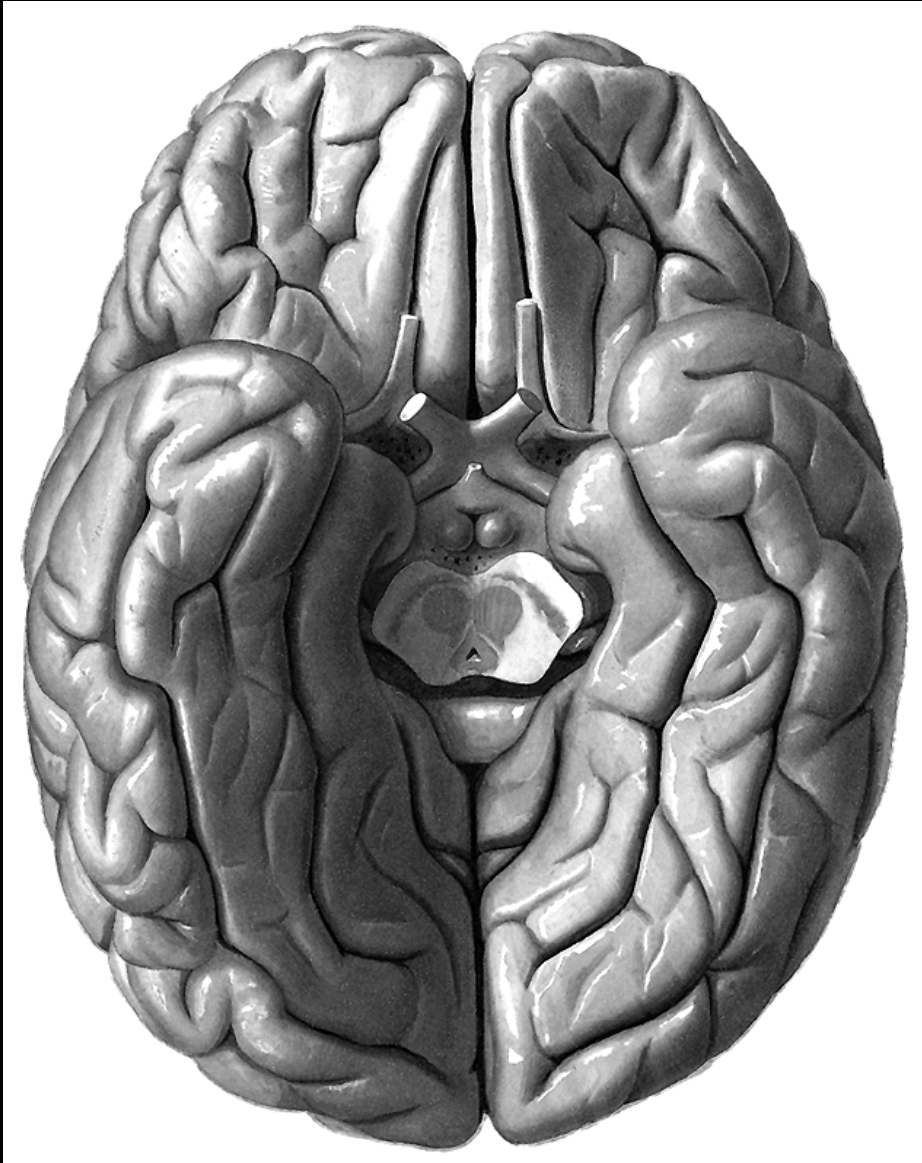

DIENCEPHALON

thalamus

epithalamus

subthalamus

hypothalamus

(metathalamus)



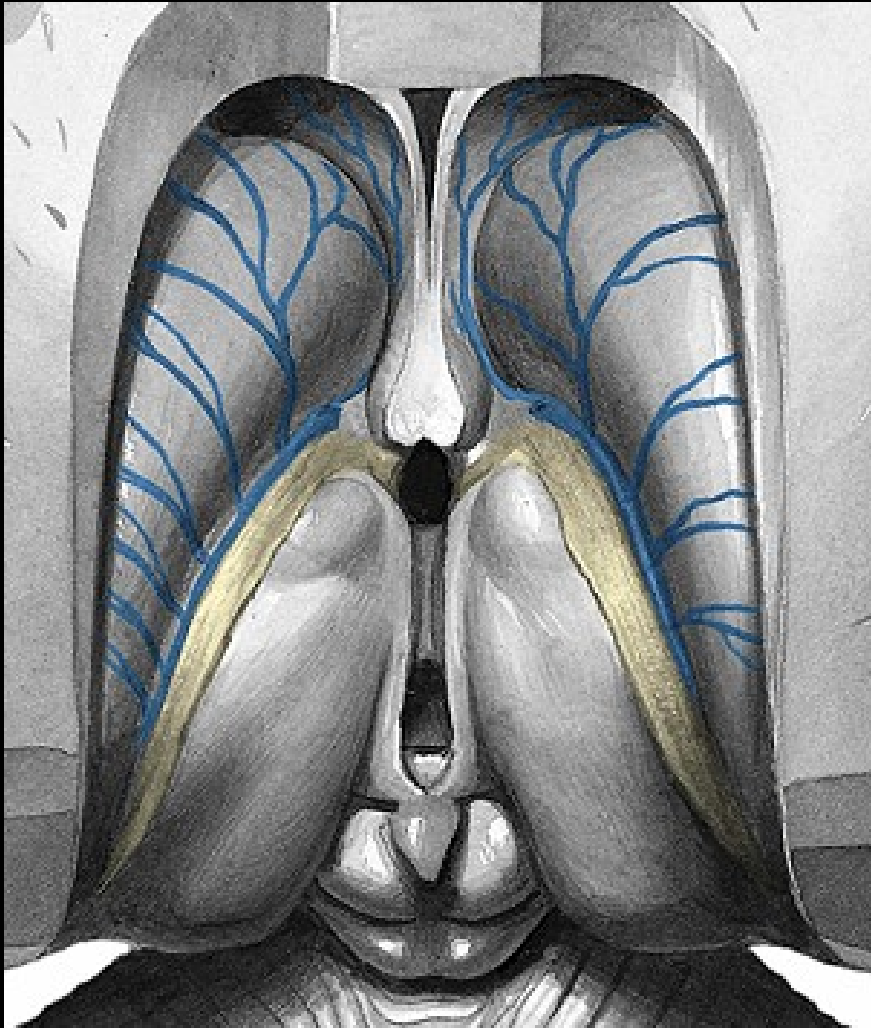

Thalamus

tuberculum ant.

pulvinar

stria medullaris

(tela choroidea ventr. III.)

fissura transversa cerebri

taenia choroidea

(tela choroidea ventr. lat.)

lamina affixa thalami

stria terminalis



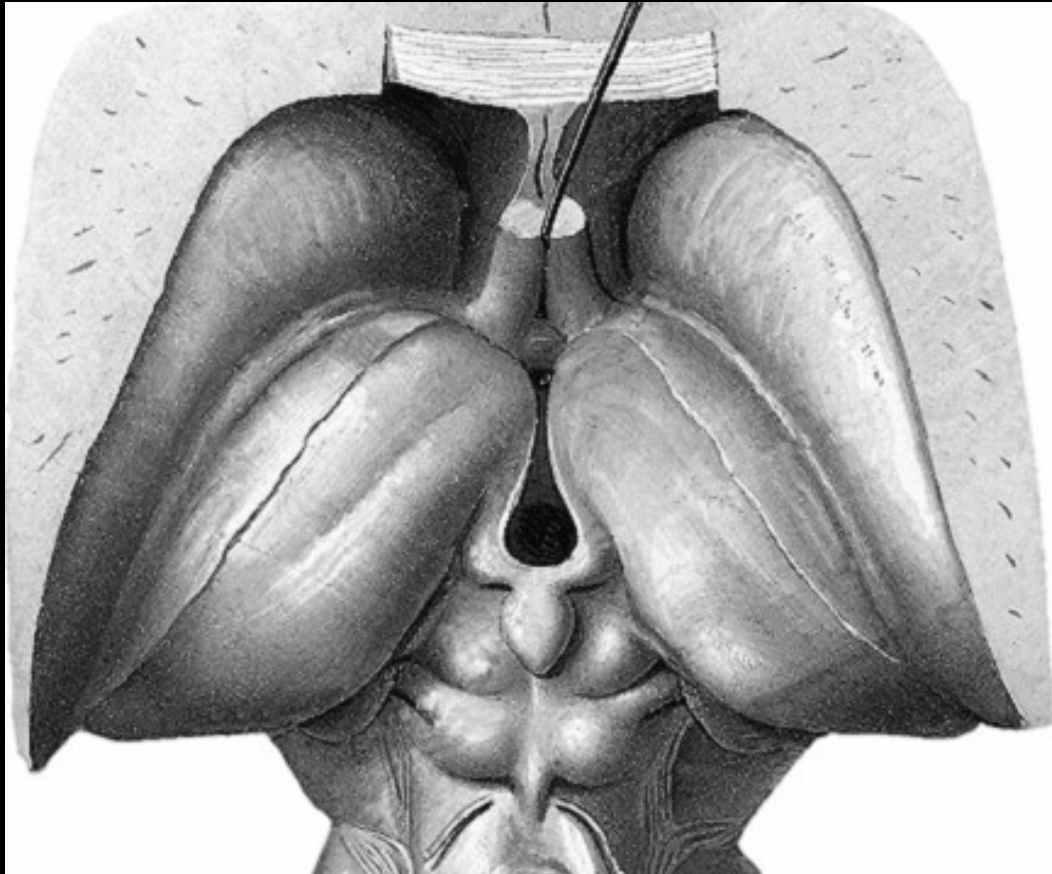

Epithalamus

stria medullaris thalami
trigona habenularum
commissura habenularum et post.
corpus pineale (epiphysis cerebri)

Subthalamus



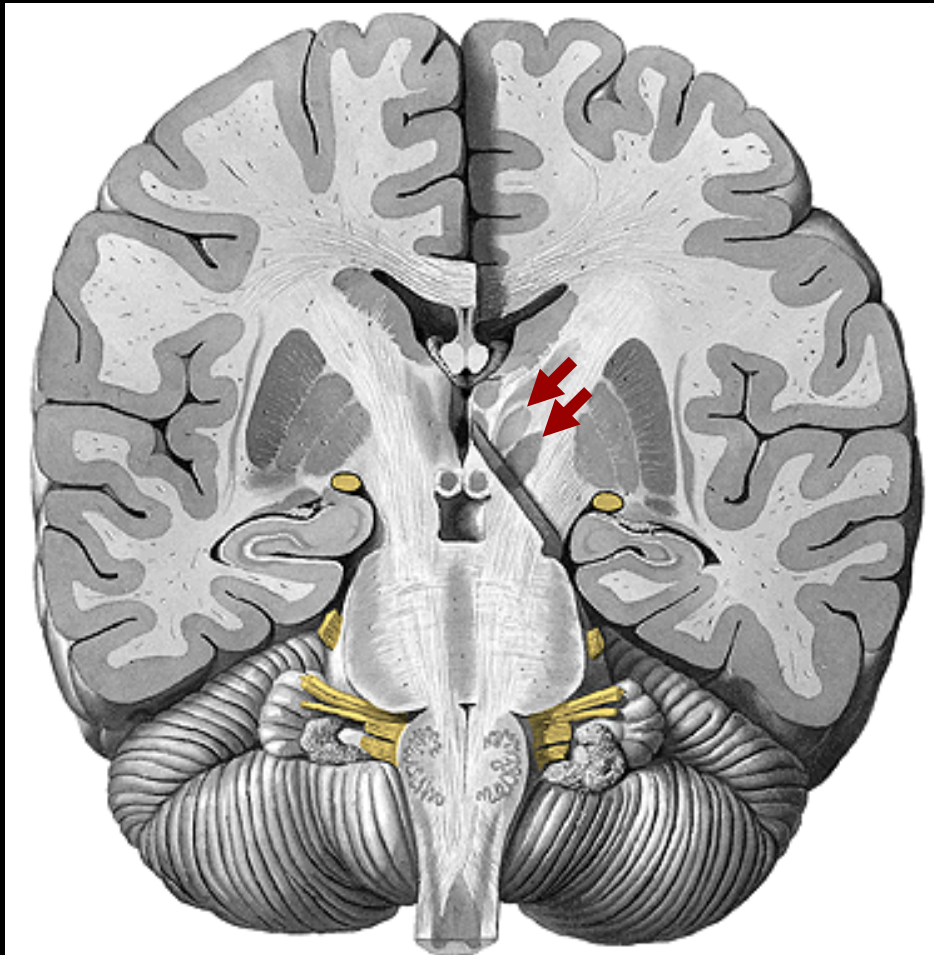

Involved in motor circuits

Grey matter

← ncl.

subthalamicus

part of subst. nigra

part of globus pallidus

← **zona incerta**

White matter

Fasc. thalamicus

Fasc. lenticularis

Ansa lenticularis

Fasc. subthalamicus



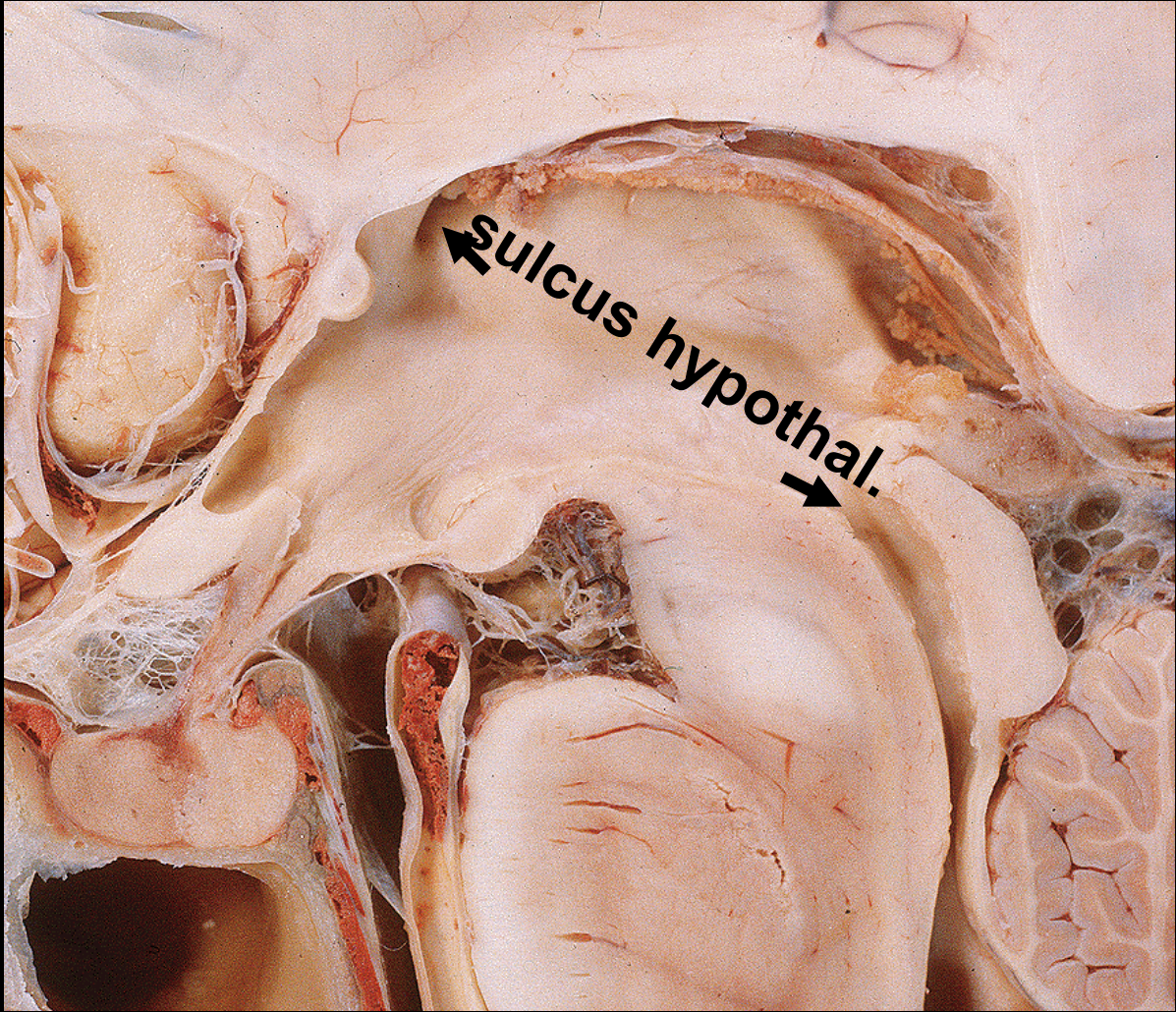

Hypothalamus



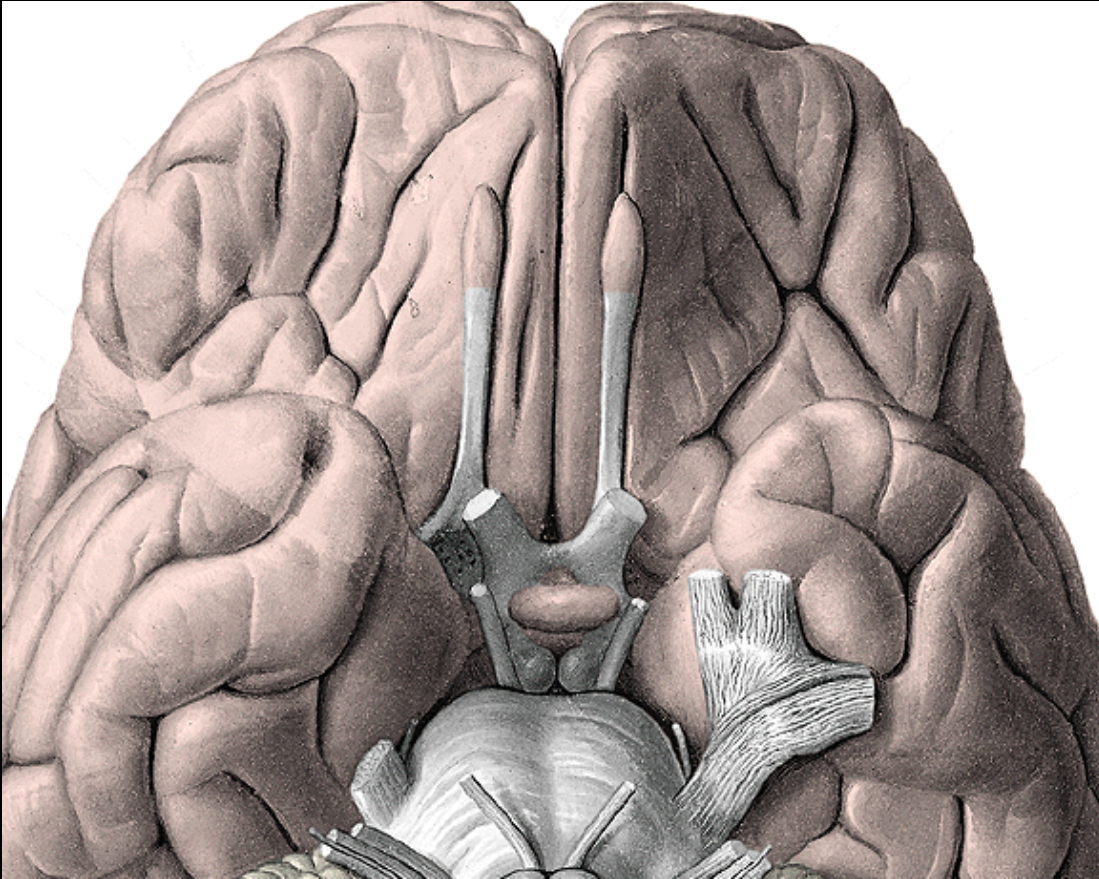

Corp. mamillaria

Infundibulum

Tuber cinereum

Hypophysis cerebri

Metathalamus

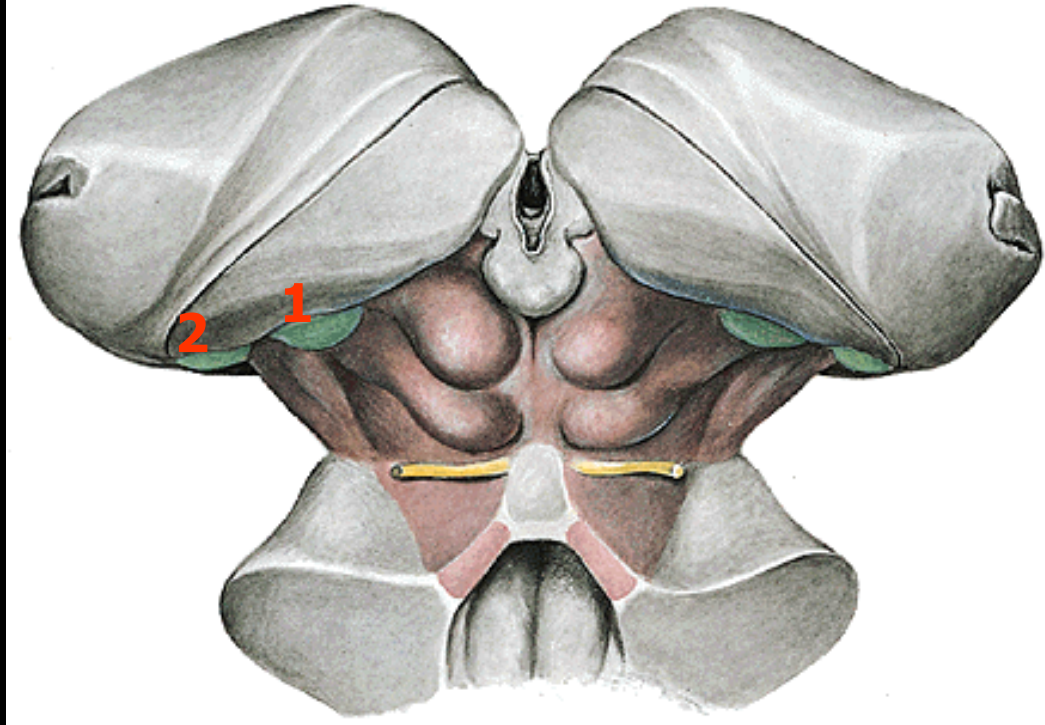

1 corp. geniculatum med.

brachium colliculi inf. – colliculus inf. **2**

corp. geniculatum lat.

brachium colliculi sup. – colliculus sup.



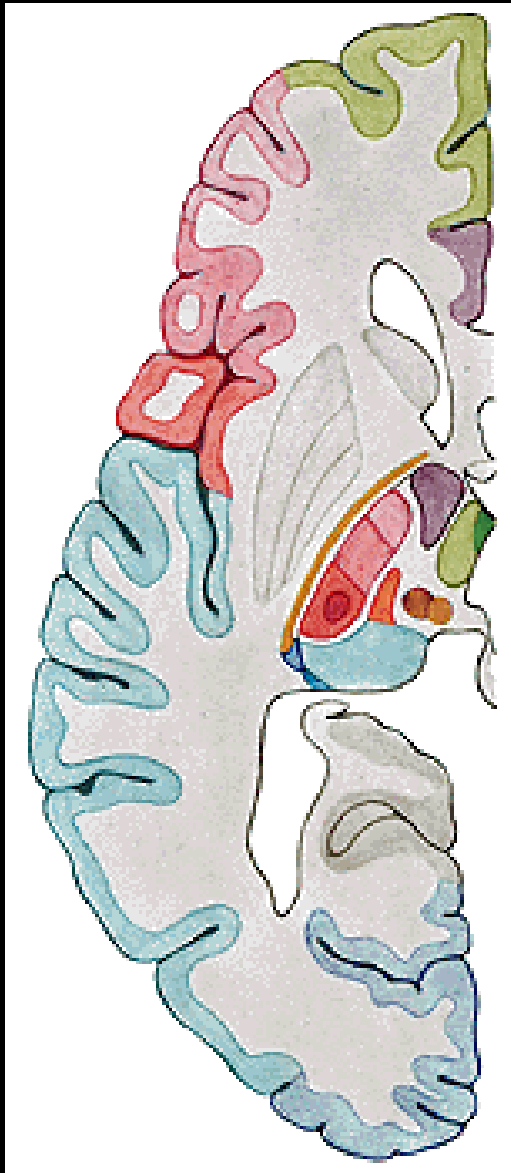

THALAMUS

- ✓ relay station of ascending pathways
- ✓ involved in motor circuits
- ✓ reciprocal connections to the association areas of the cerebral cortex – functions related to memory, cognition, judgement, mood

Anterior group

A ncll. ant.

Lateral group

dorsal row

LD ncl. lat. dors.

LP ncl. lat. post.

ventral row

VA ncl. ventr. ant.

VL ncl. ventr. lat.

VP ncl. ventr. post.:

VPL ncl. ventr. post-lat

VPM ncl. ventr. post-med

CGL ncl. corporis gen. lat.

CGM ncl. corporis gen. med.



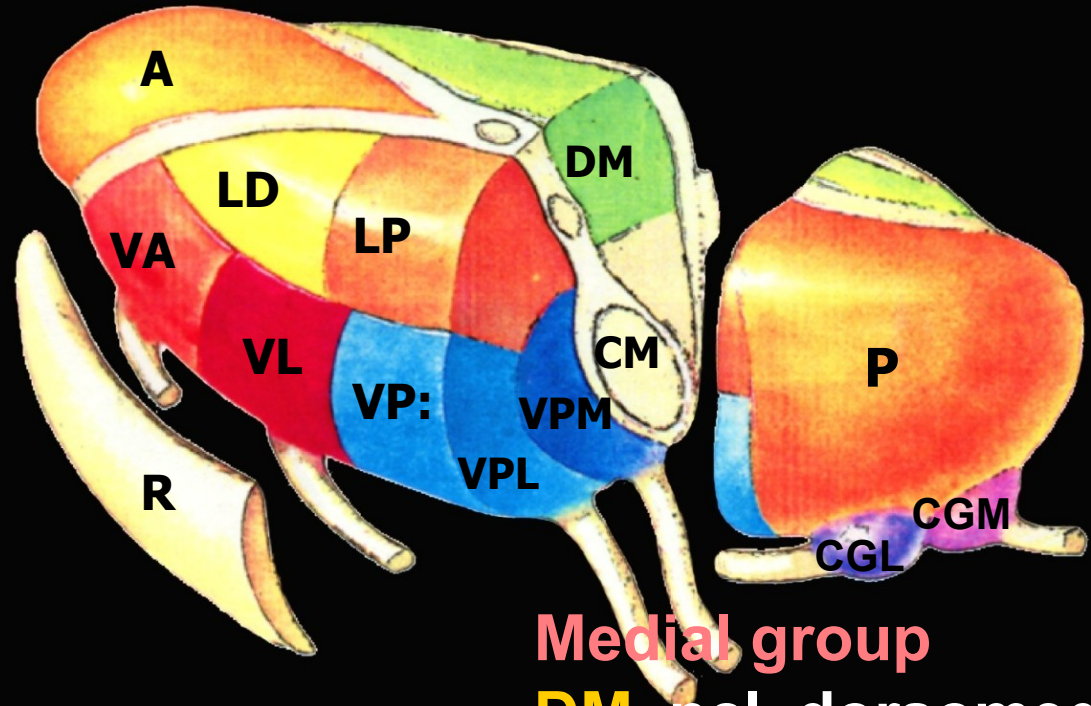

Medial group

DM ncl. dorsomed.

Posterior group

P ncll. pulvinari, post.

Intralaminar group

CM ncl. centromed.

R ncll. reticulares

Functional groups of nuclei

specific nuclei

somatosensory

sensory

motor

non-specific nuclei

association nuclei

Specific nuclei



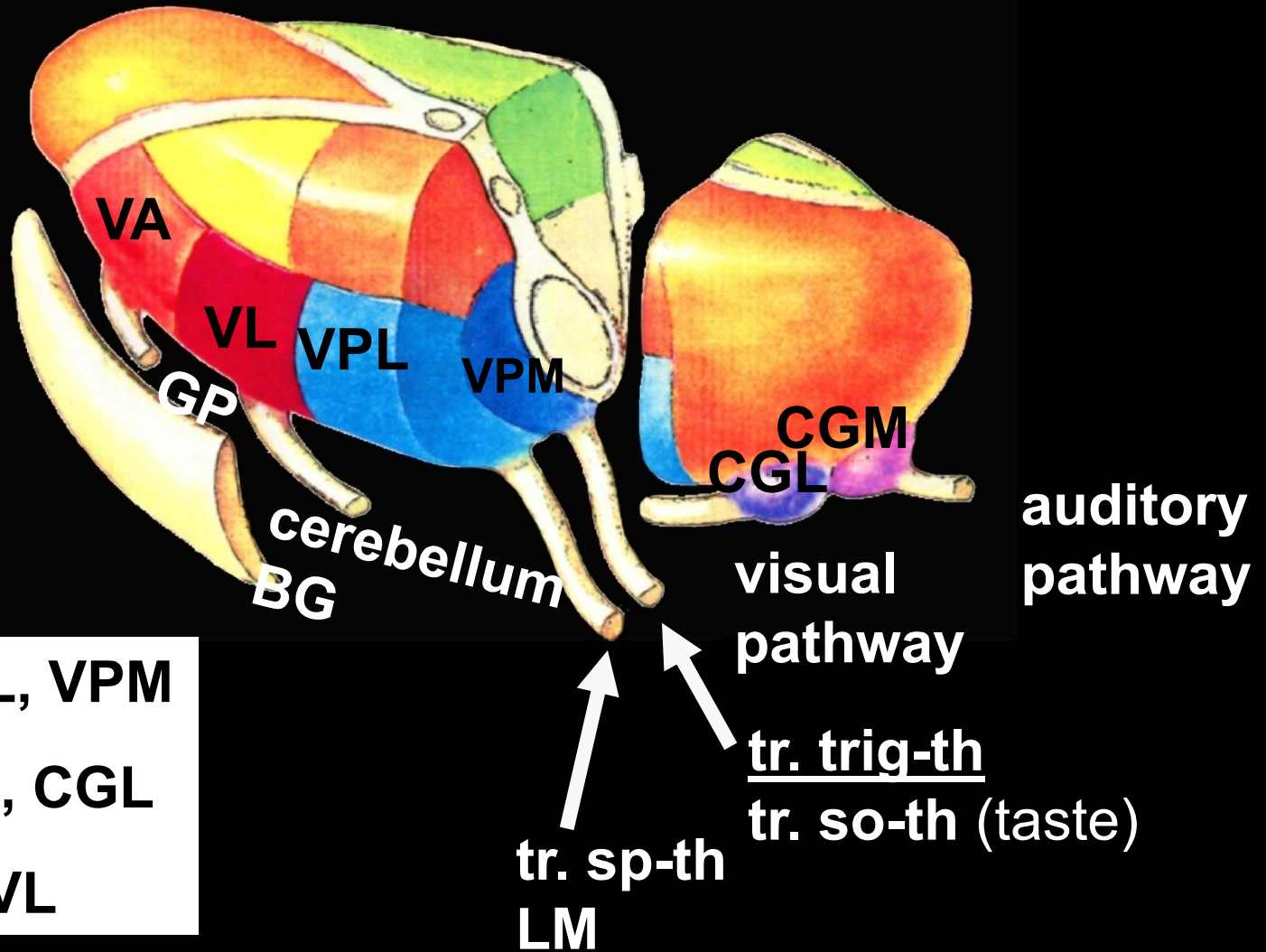

Non-specific nuclei



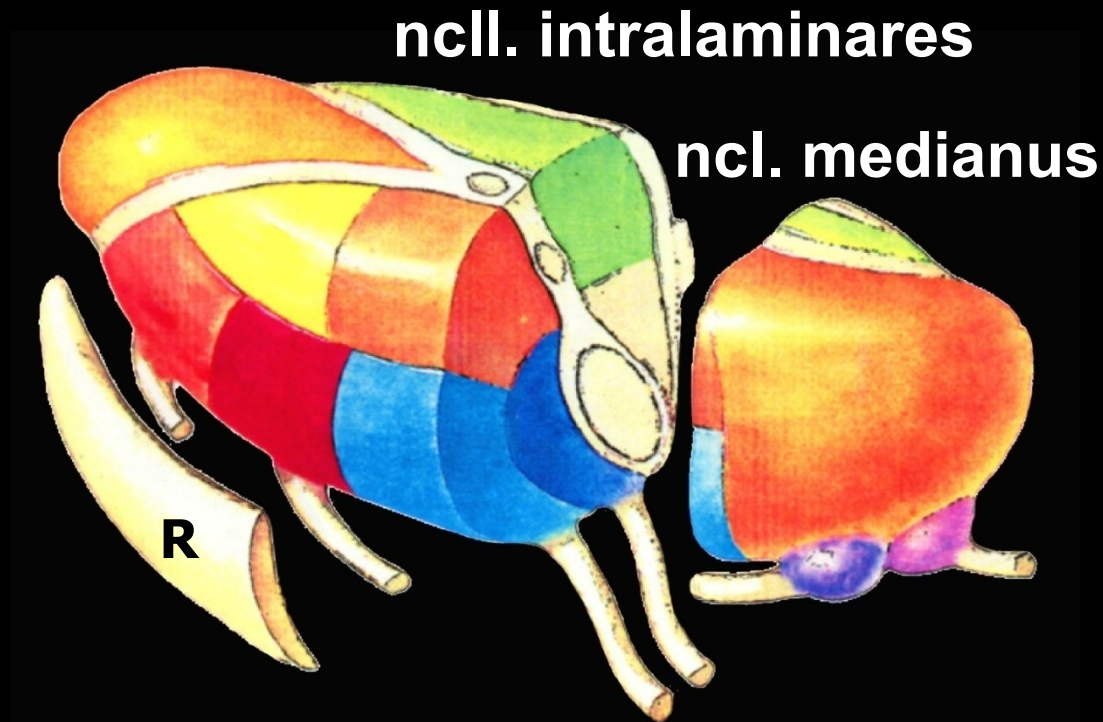

→ from FR of the brainstem and other thalamic nuclei

← to BG, thalamus, cortex (ARAS)

Projection to the cortex through specific and non-specific thalamic nuclei

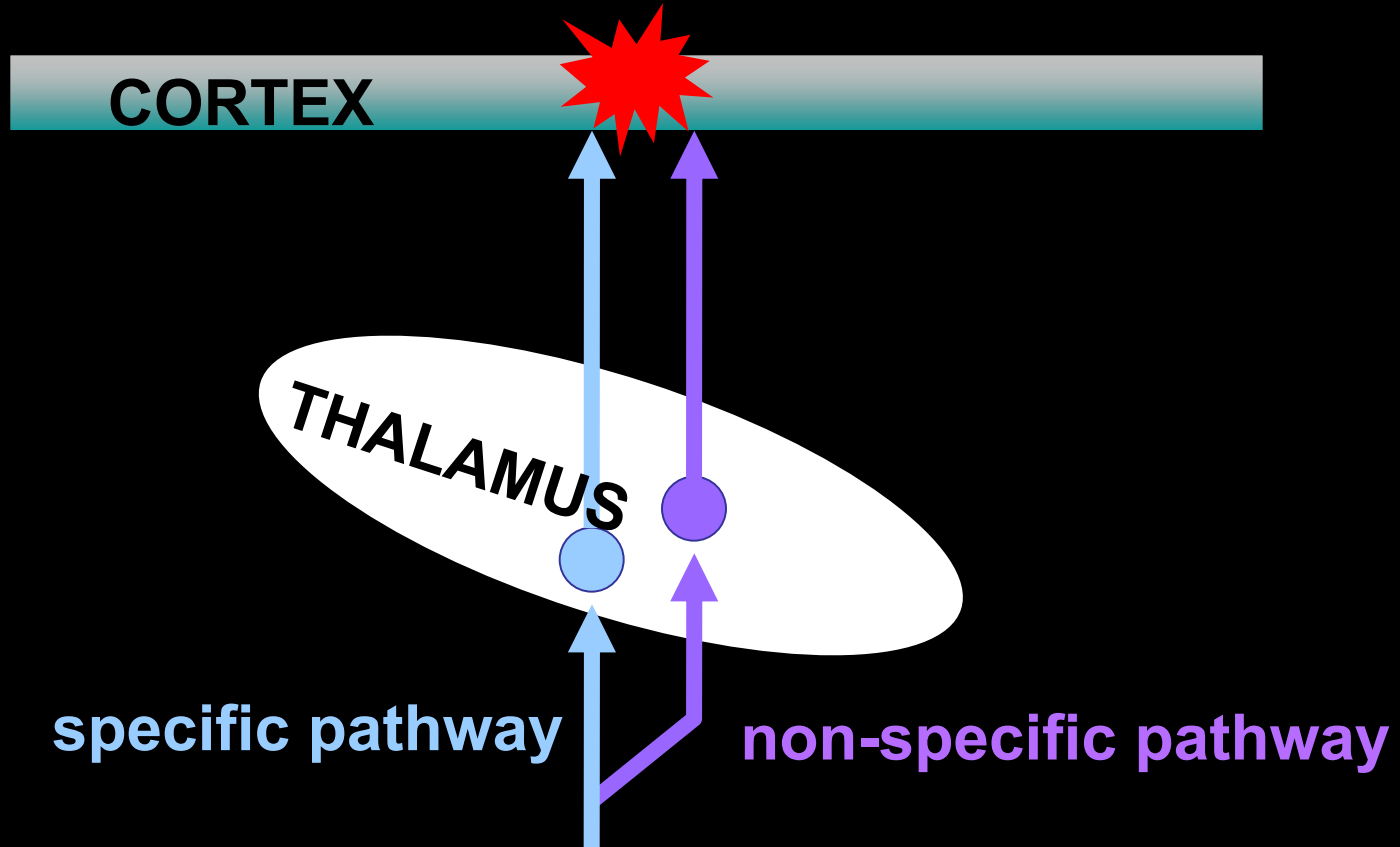

Association nuclei

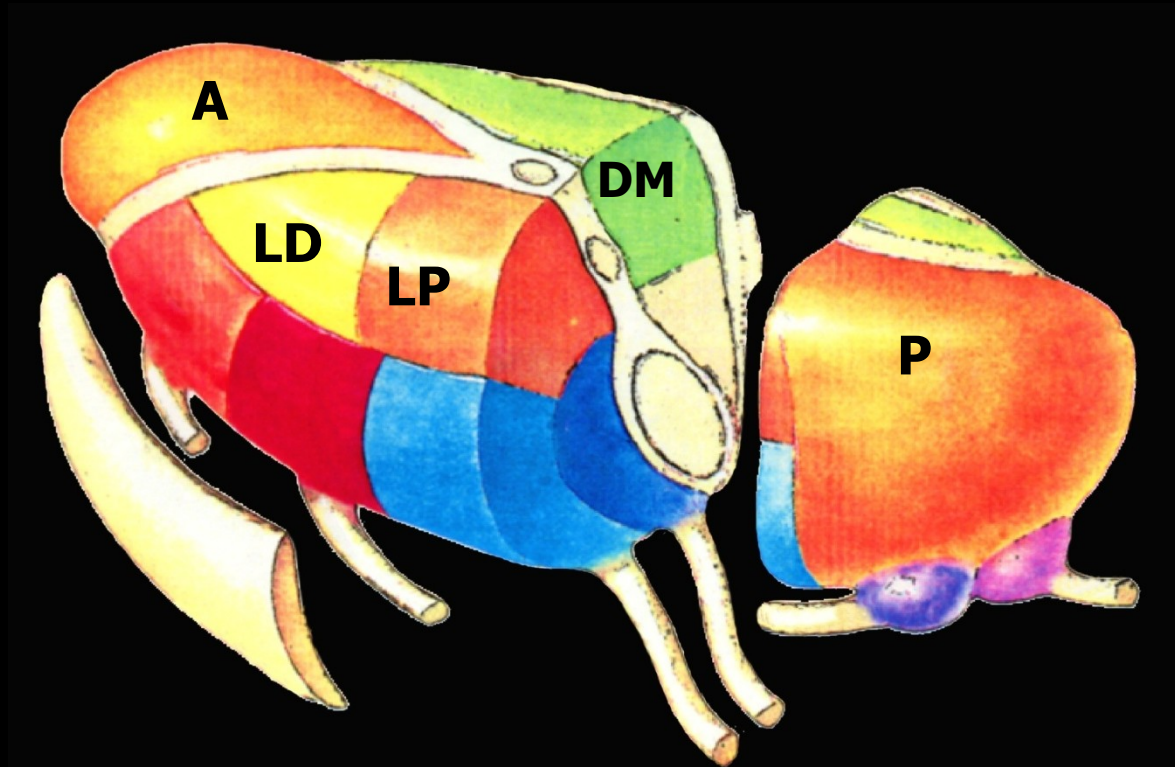

integration of GSA a SA inputs \Rightarrow to cortex
reciprocal connections with the association
cortex

Function of association nuclei



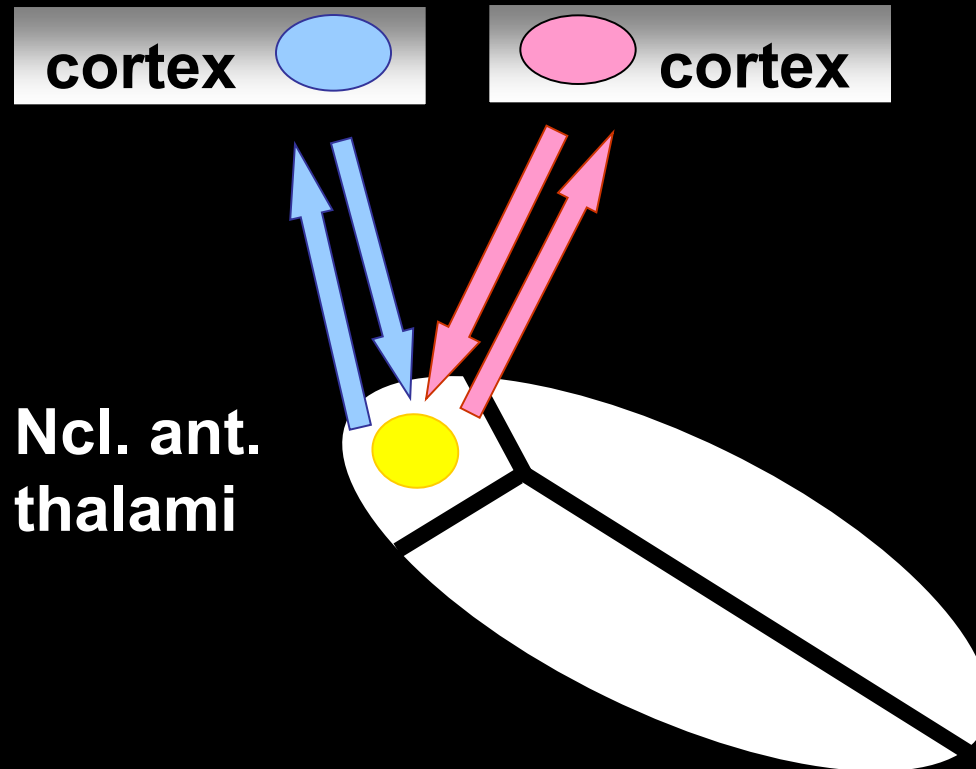

Interconnection of association areas of the cortex



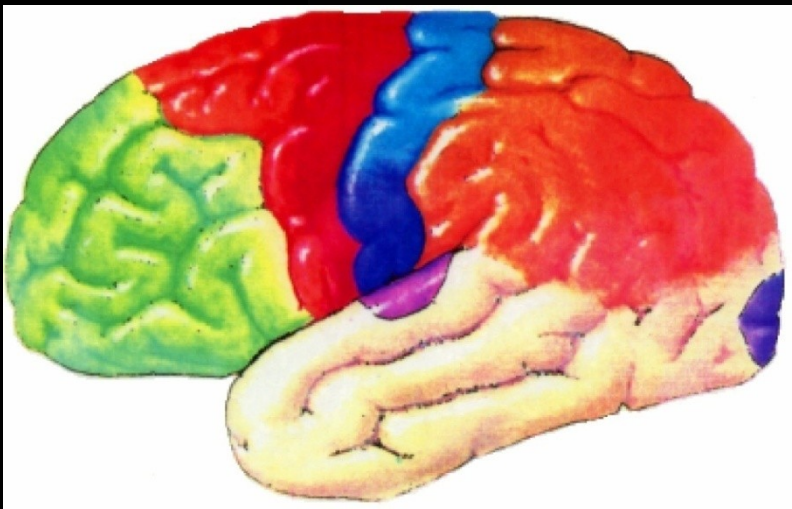

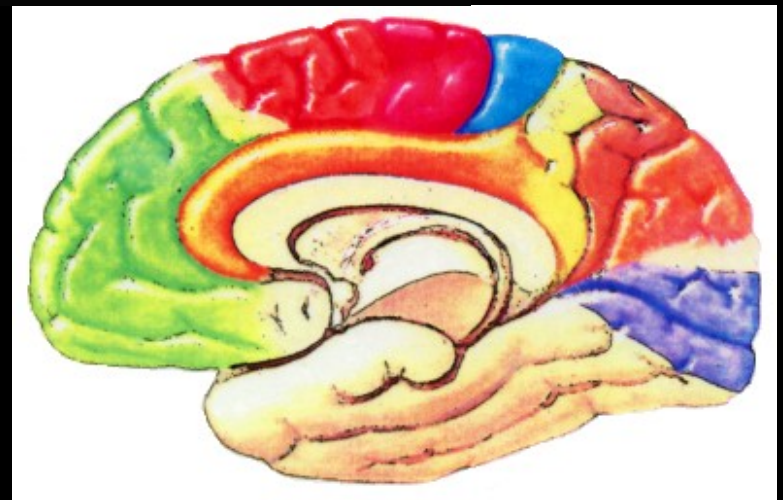

Thalamic connections



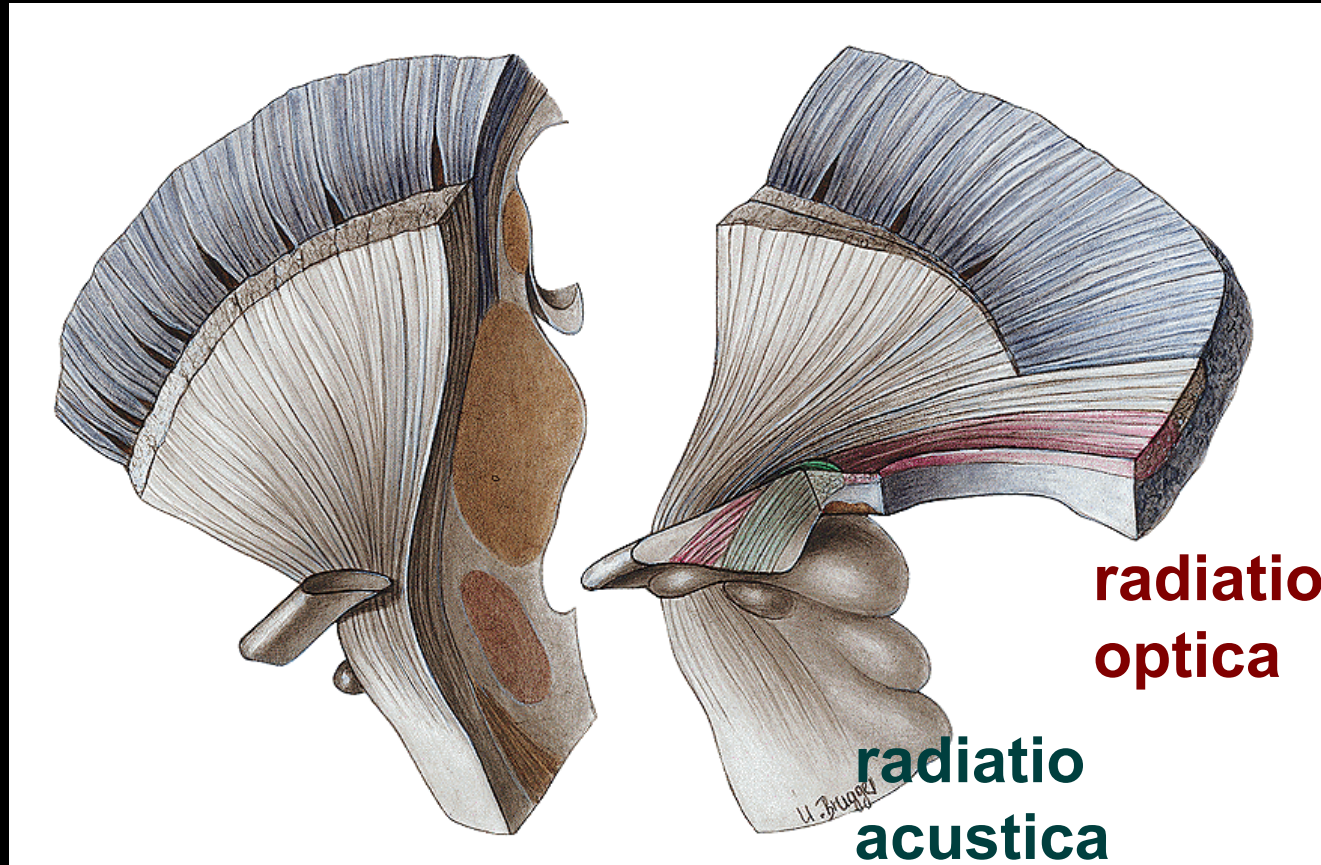

Hypothalamus

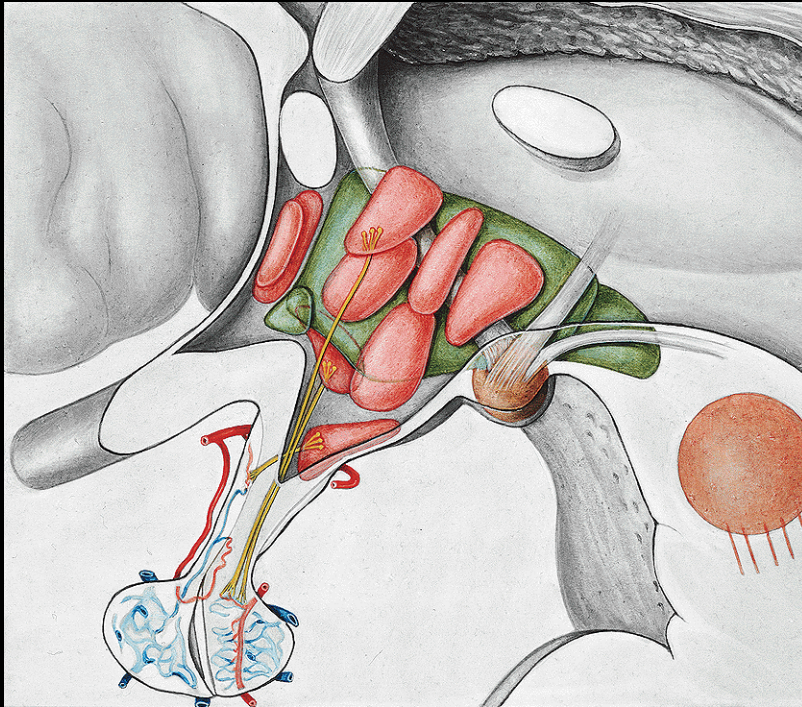

Hypothalamus

control of:

- ANS
- endocrine system

Function of the hypothalamus is related to:
control of vital functions that maintain **homeostasis**
control of emotions

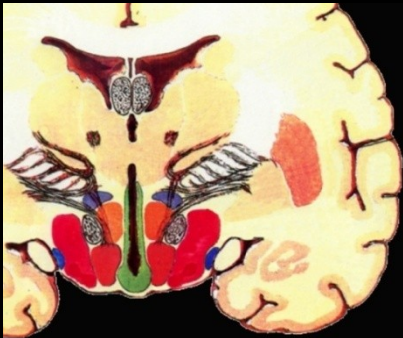

Hypothalamic nuclei at the frontal section

Periventricular row



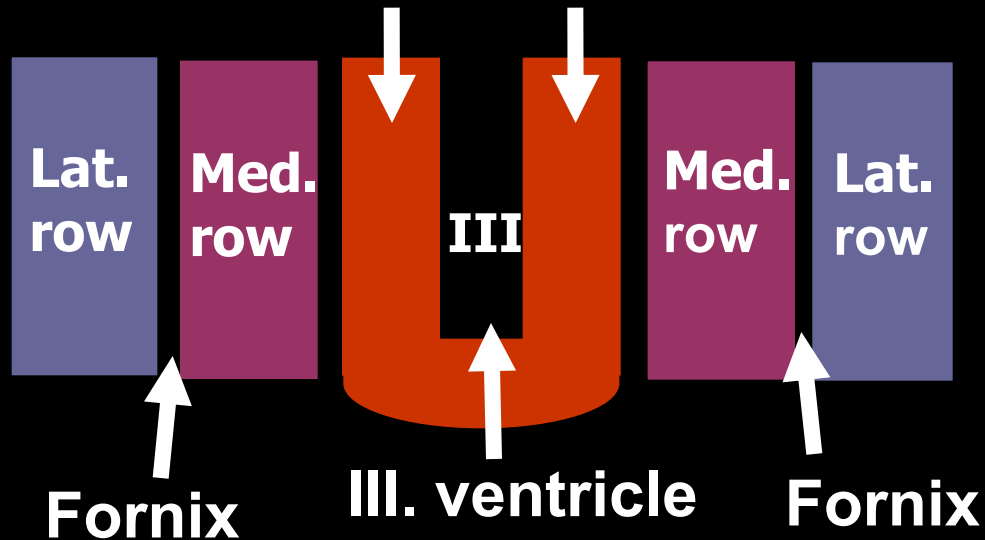

ant. medial post.



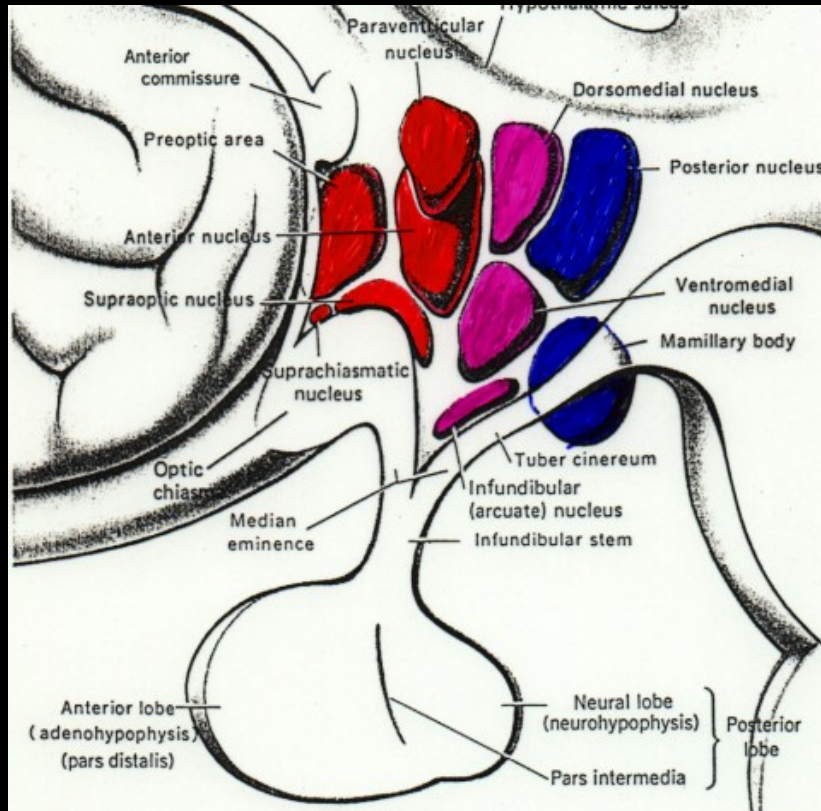

Hypothalamic nuclei

- sagittal section

Anterior nuclei

Periventricular row:

ncl. suprachiasmatic.

Medial row:

ncl. preopticus, ncl. supraopticus, ncl. ant., ncl. paraventr.



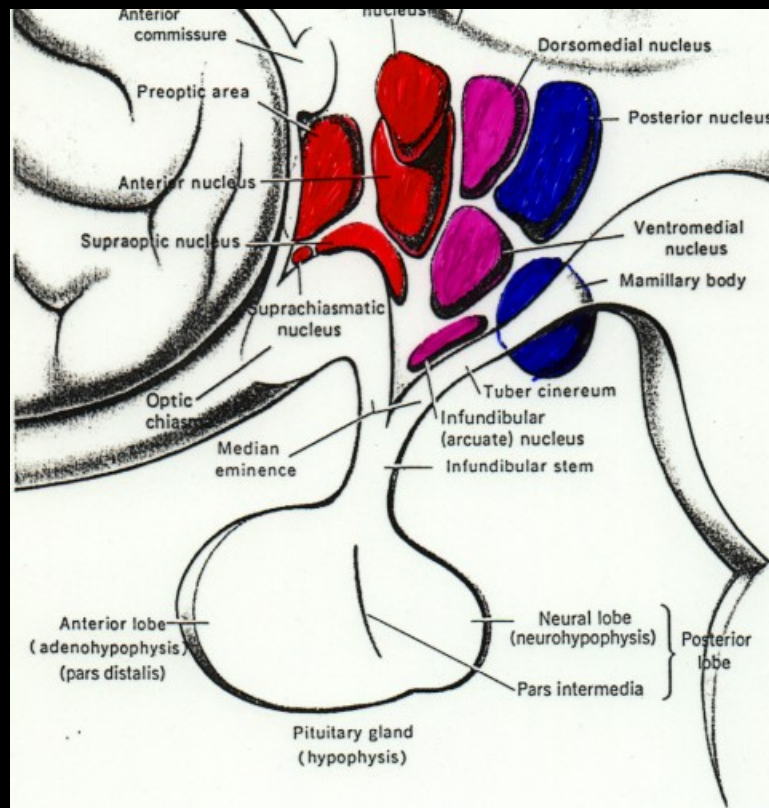

Medial nuclei

Periventricular row: **ncl. arcuatus**

Medial row: **ncl. ventromed. et ncl. dorsomed.**



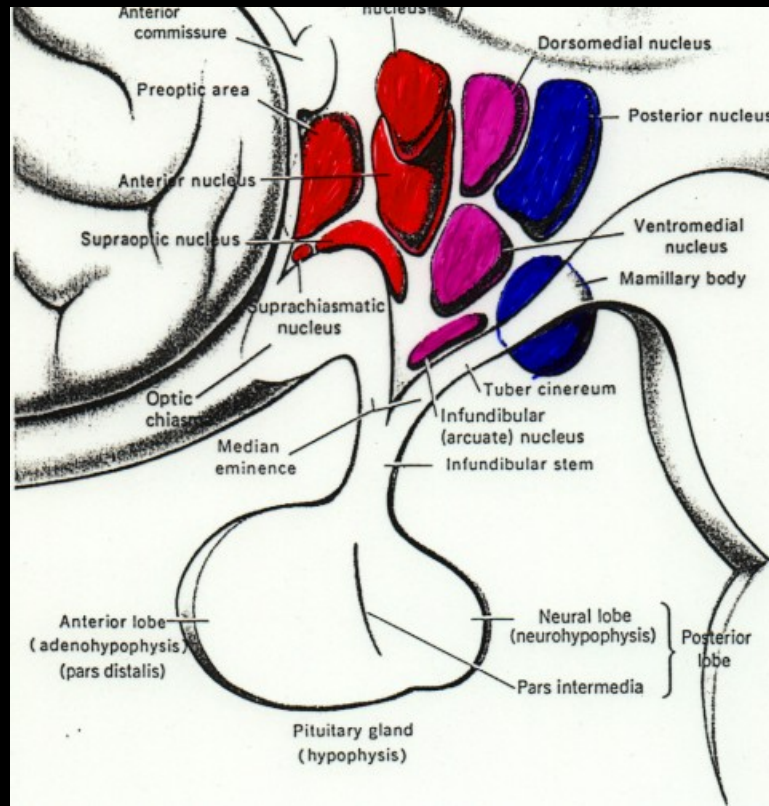

Posterior nuclei

Periventricular + med. rows: **ncl. post. et ncl. mamillaris**



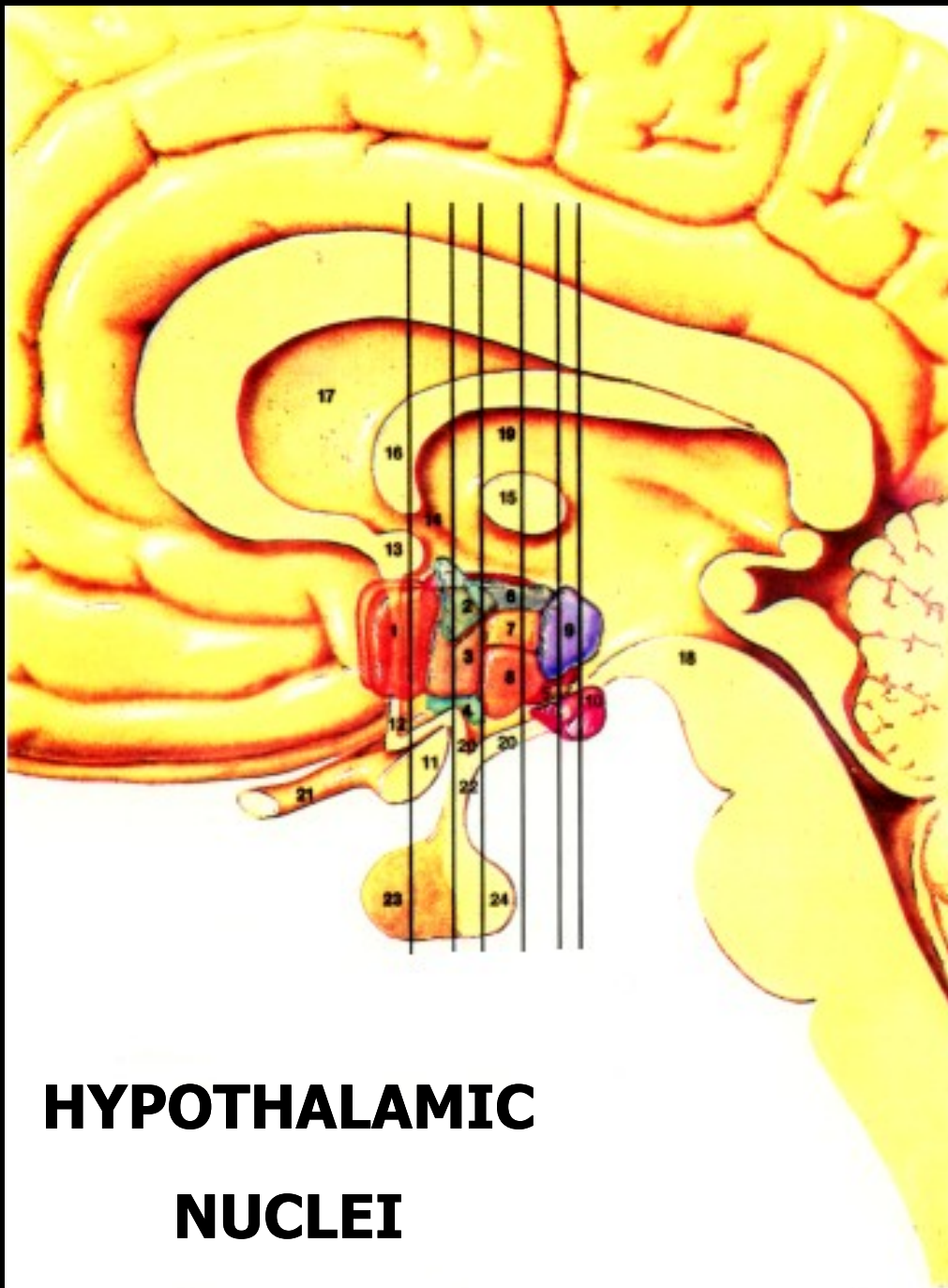

HYPOTHALAMIC NUCLEI

1. ncl. preopticus
2. ncl. paraventricularis
3. ant. hypoth. area
4. ncl. supraopticus
5. lat. hypoth. area
6. dorsal hypoth.
7. ncl. dorsomedialis
8. ncl. ventromed.
9. post. hypoth. area
10. corpus mammillaris
11. chiasma opticum
12. lamina terminalis
13. commissura ant.
14. sulcus hypothal.
15. adhesio interthal.
16. fornix
17. septum pellucidum
18. fossa interped.
19. thalamus
20. tuber cinereum
21. n. opticus
22. infundibulum
23. lobus ant.
24. lobus post.

White matter of the diencephalon



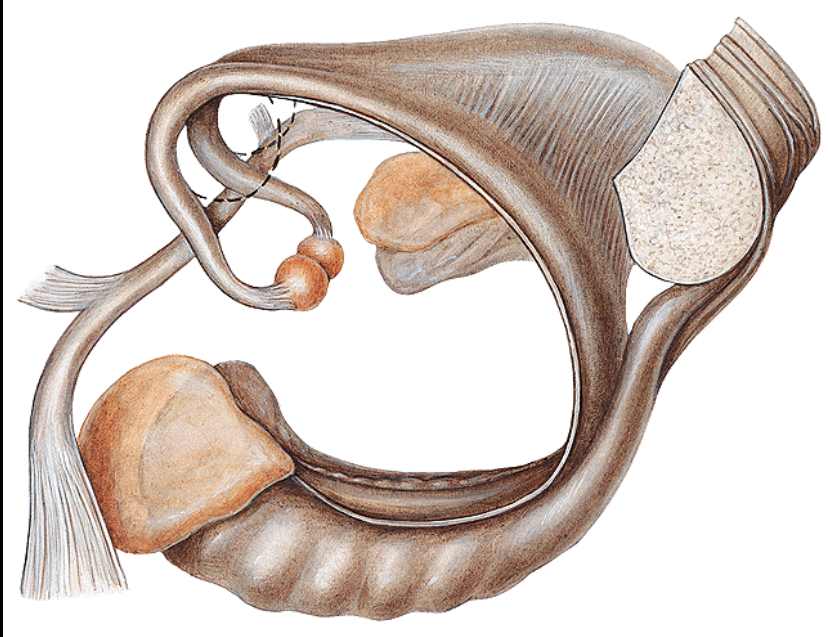

Fornix

Stria medullaris

Stria terminalis

FLD



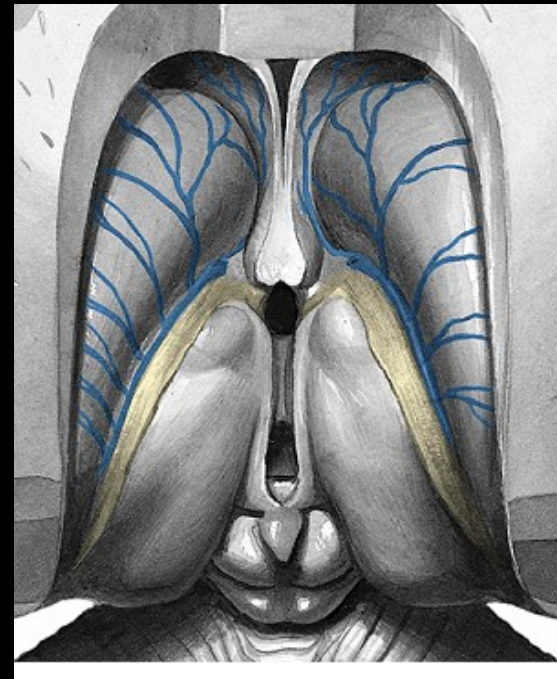

Hypophysis cerebri



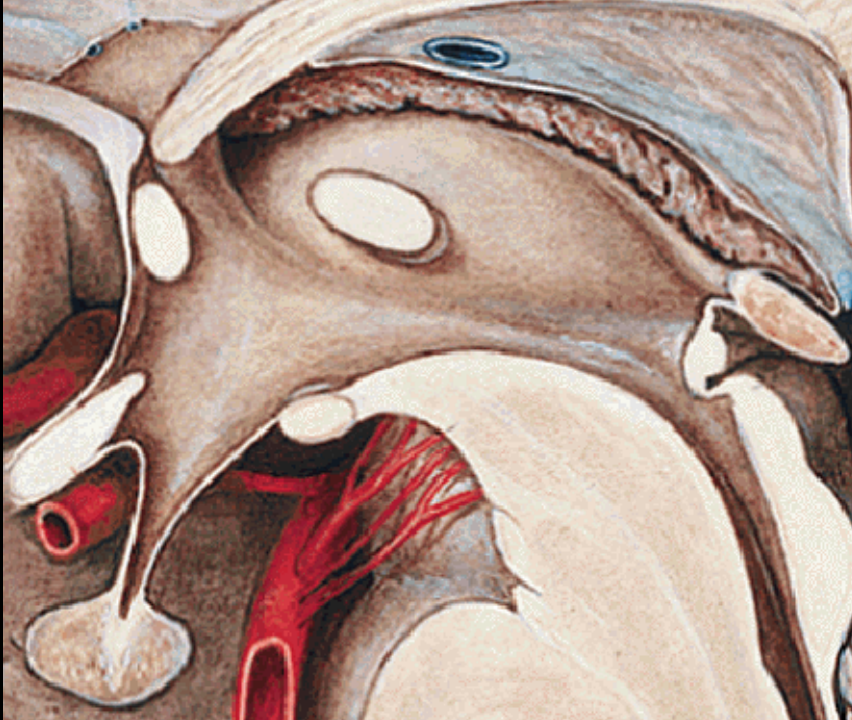

Lobus ant.
adenohypophysis

Pars intermedia

Lobus post.
neurohypophysis
(eminentia mediana
infundibular stalk
lobus post.)

Adenohypophysis

Secretion of hormones:

Thyrotropin

Gonadotropic

Growth

Adrenocorticotropic

cells of adenohypophysis are stimulated or inhibited by „**releasing**“ and „**inhibiting**“ hormones producing in some hypothalamic nuclei (**neurosecretion**)

- ✓ parvocellular neurons reach the median eminence
- ✓ from the infundibulum are transported to the adenohypophysis by the **portal vessels**





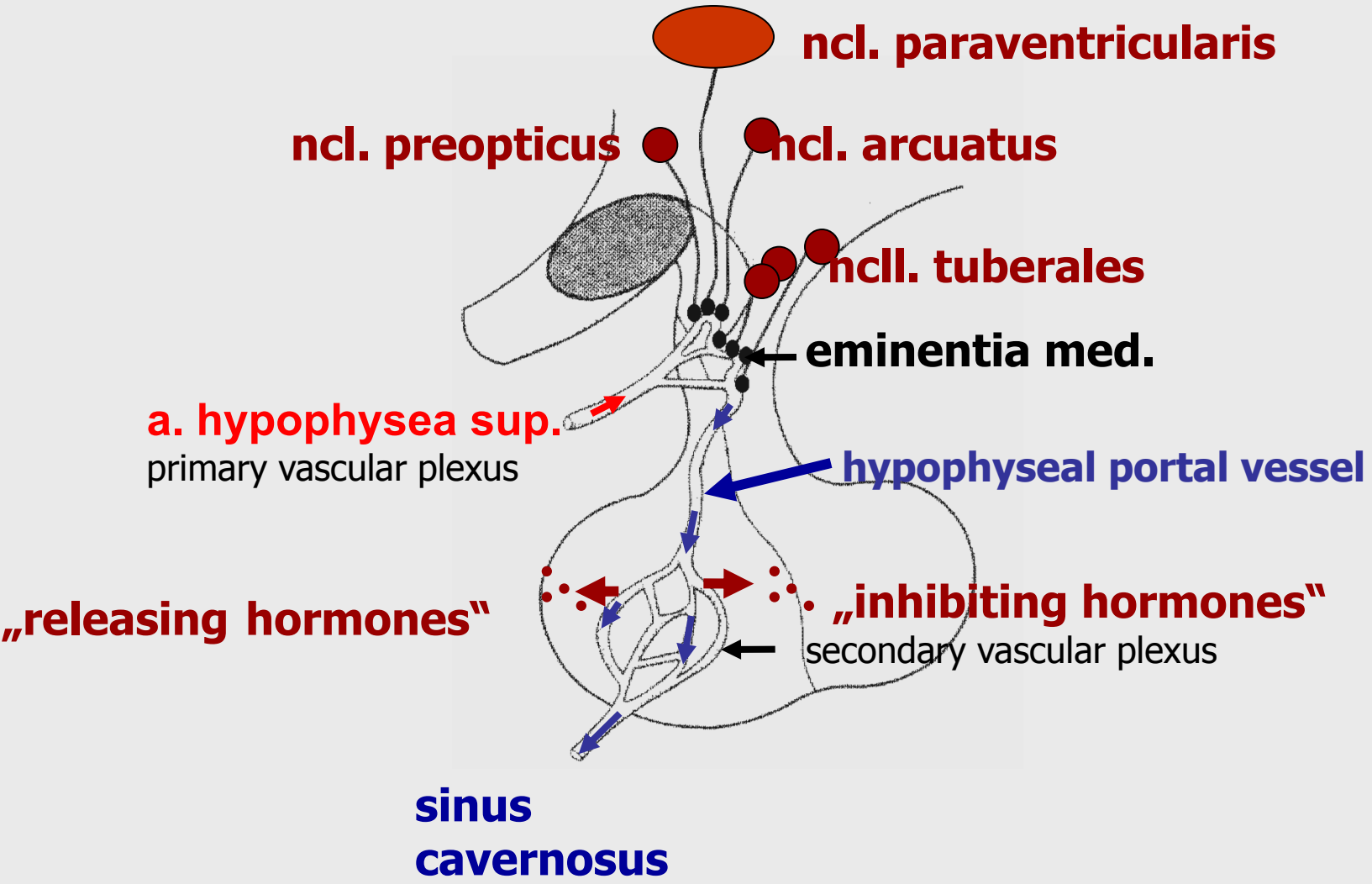

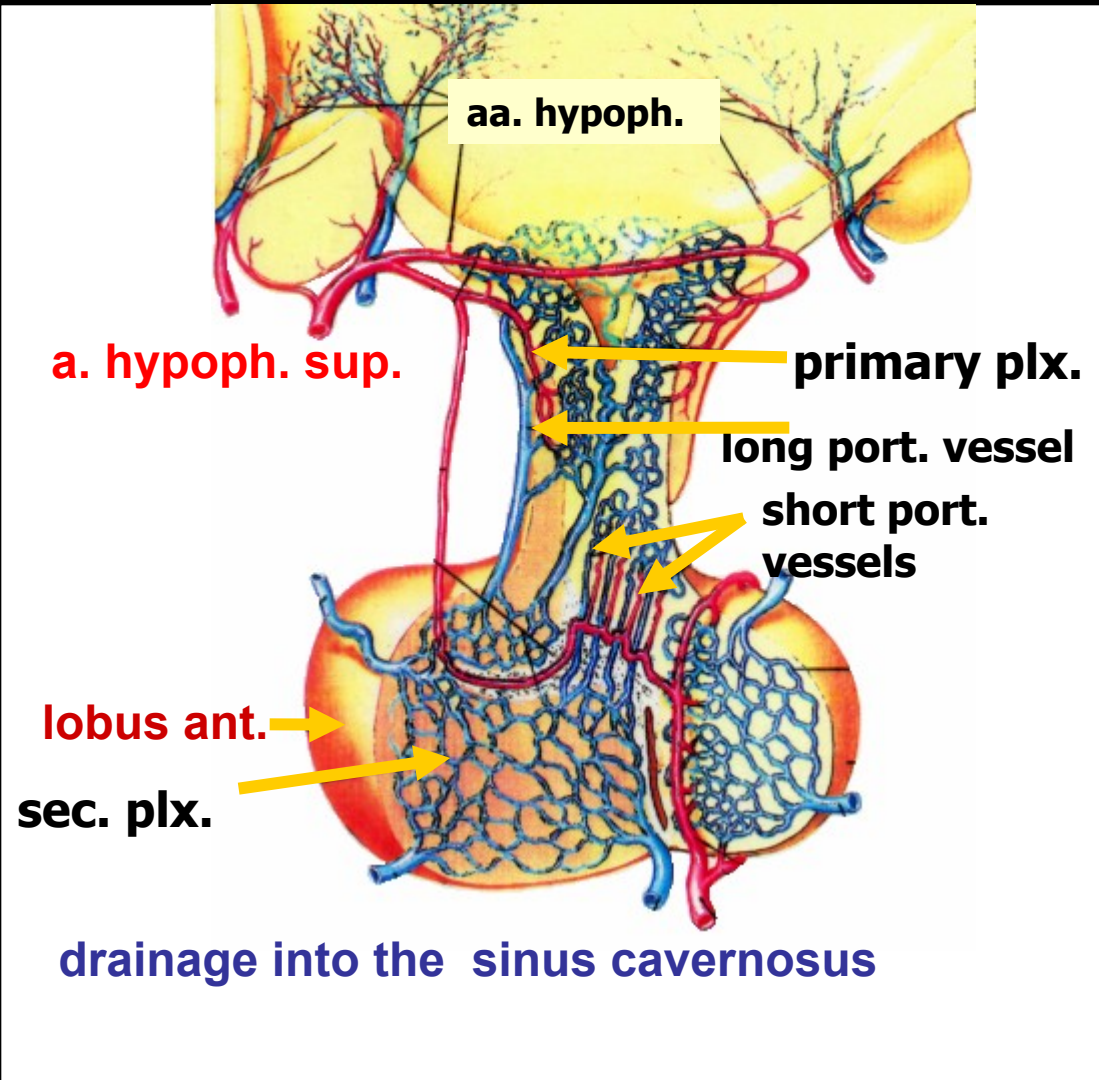

Neurohypophysis

receives axons of magnocellular neuroendocrine cells of the supraoptic and paraventricular hypoth. nuclei

developmentally – part of diencephalon

oxytocin and **ADH**

neuroendocrine cells reach the posterior lobe of the hypophysis through **tr. hypothalamo-hypophysialis**

Tr. hypoth.-hypophysialis

Ncl. supraopticus
Antidiuretic h.
(Vasopresin)

Ncl. paraventricularis
Oxytocin

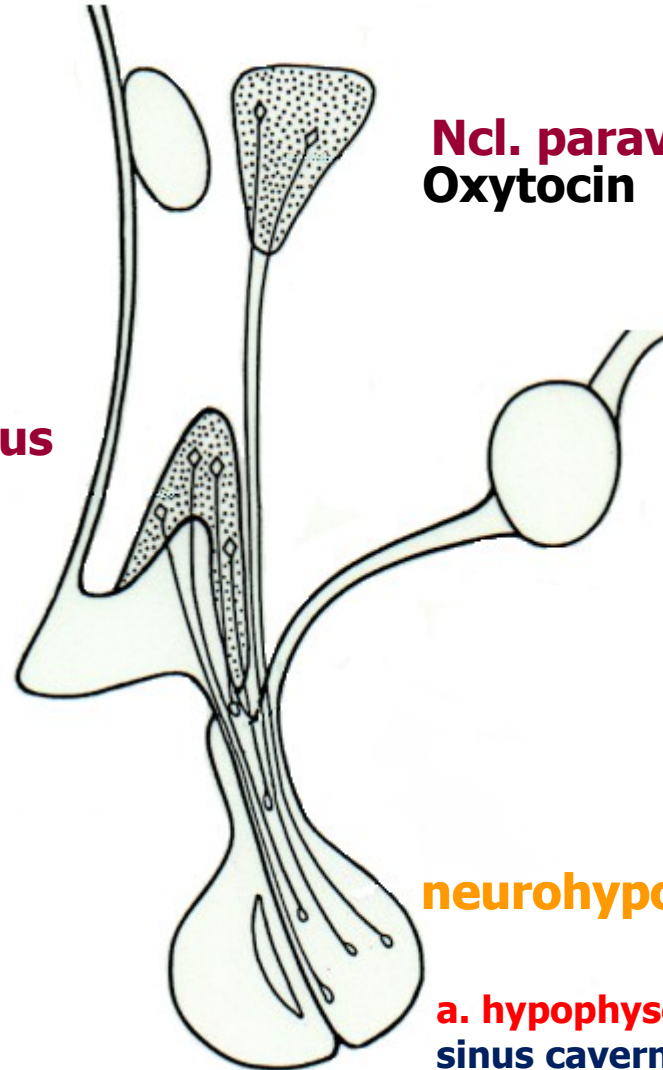

neurohypophysis

a. hypophyseae inf.
sinus cavernosus

Telencephalon





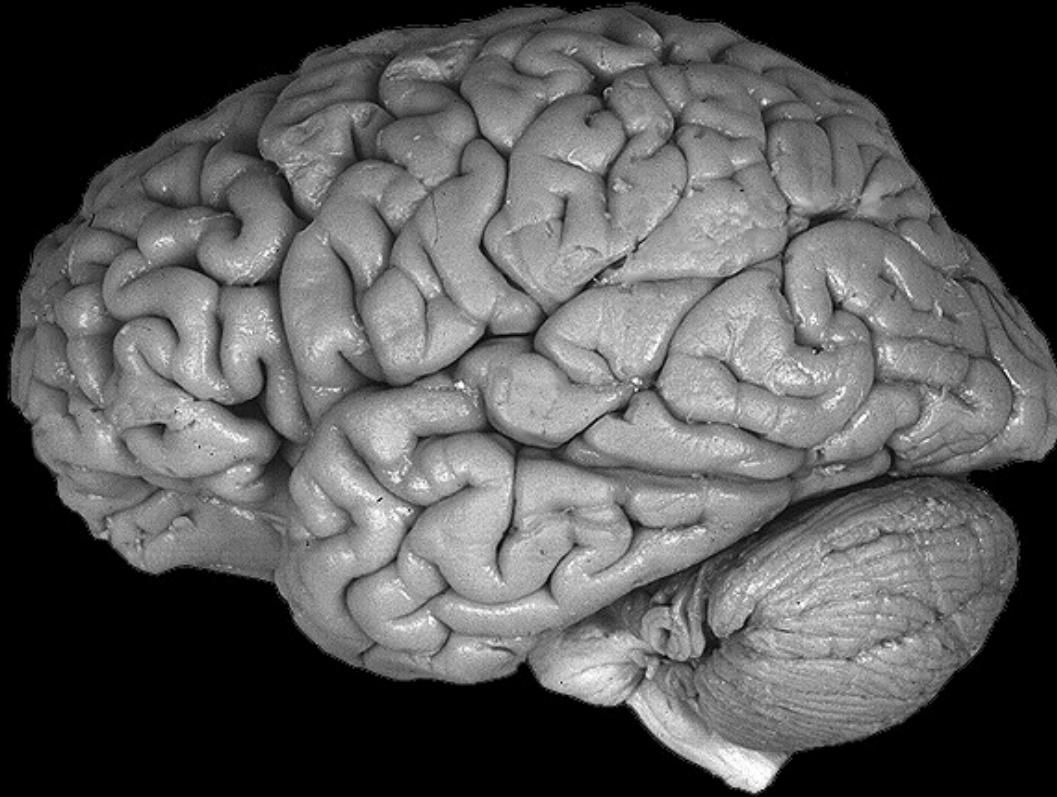

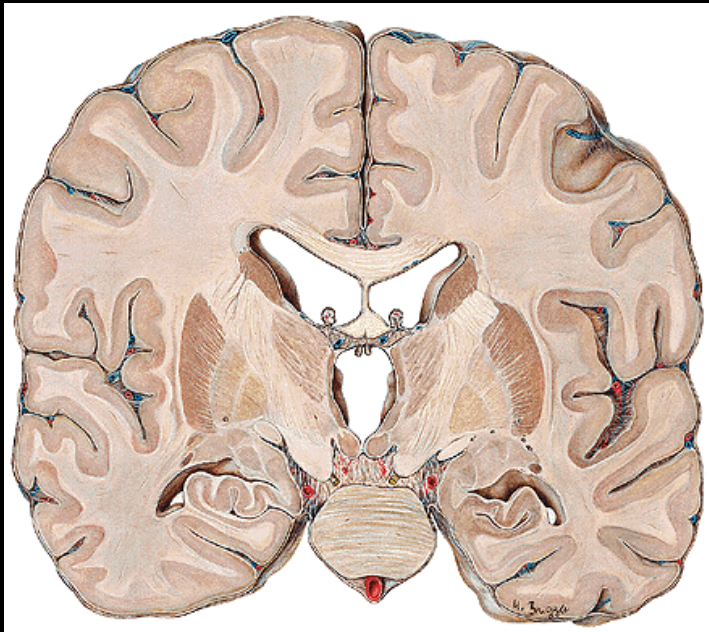

Structure of telencephalon

Gray matter
Basal ganglia
Cortex



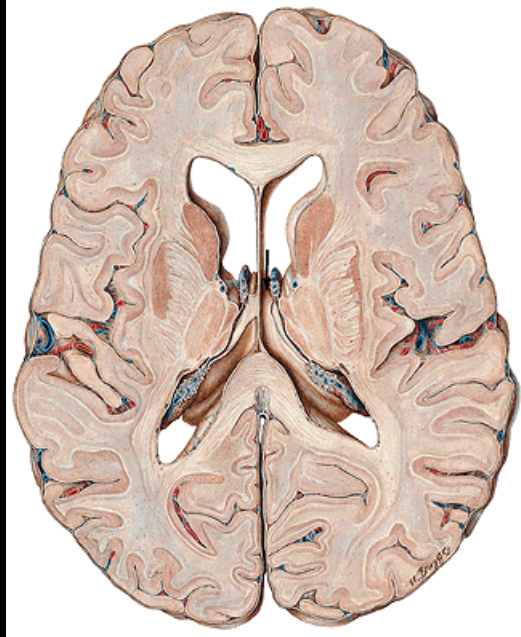

White matter -
pathways
Projection
Commissural
Association

Basal ganglia



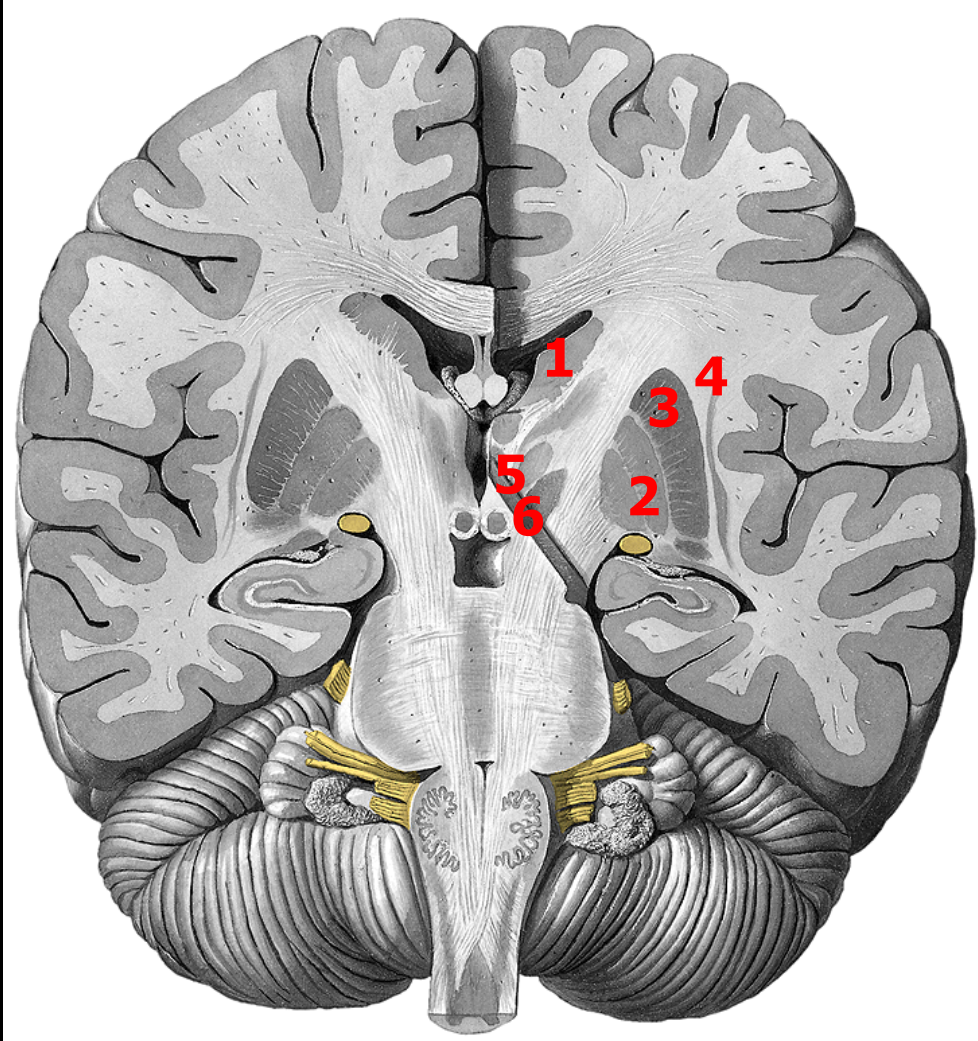

- 1 ncl. caudatus
- 2 globus pallidus
- 3 putamen
- 4 claustrum
corp. amygdaloideum

Functionally

- 5 ncl. subthalamicus
- 6 substantia nigra

globus pallidus +
putamen = **ncl. lentif.**
ncl. caudatus + putamen
= **corpus striatum**

Development of BG

Palleostriatum (pallidum) = globus pallidus
lat. + med. segment – dorsal pallidum
ventral pallidum

Neostriatum (striatum)
ncl. caudatus, putamen – dorsal striatum
ncl. accumbens – ventral striatum

Archistriatum
corpus amygdaloideum

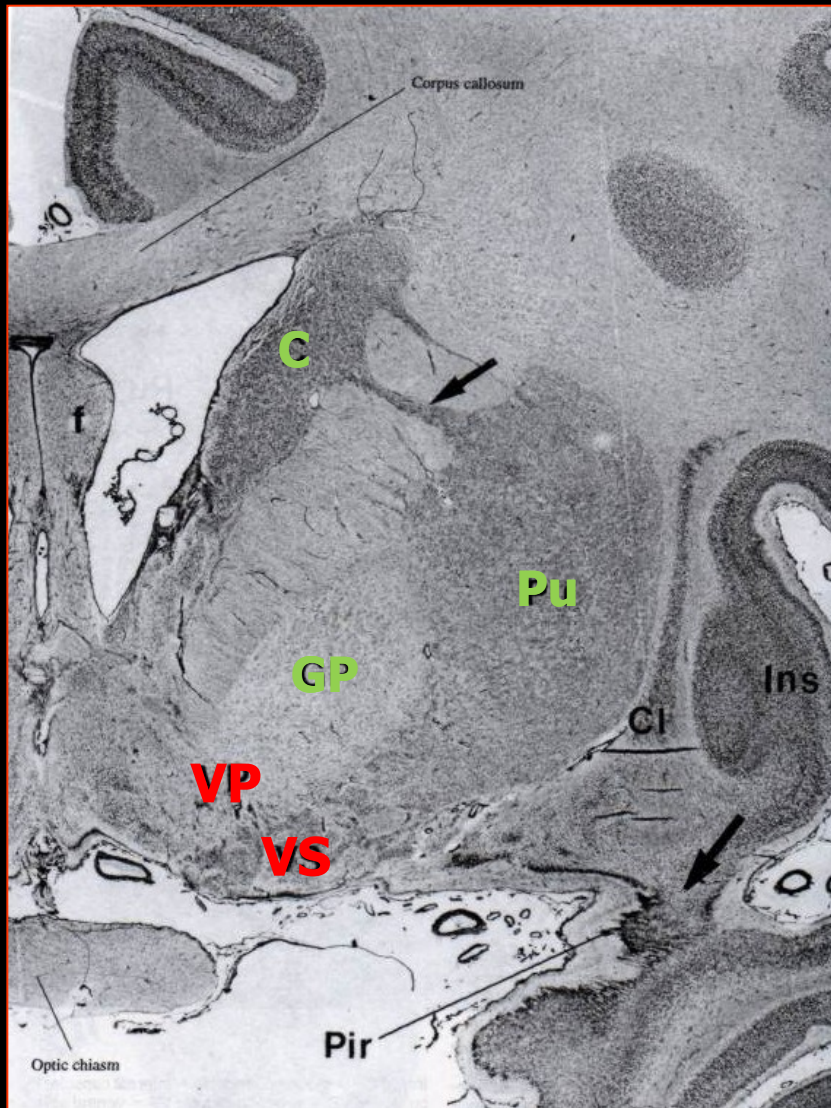

Ncl caudatus + putamen
= dorsal striatum

Globus pallidus
= dorsal pallidum

VS = ventr. striatum (ncl.
accumbens septi)

VP = ventral pallidum
(ncl. basalis Meynerti)



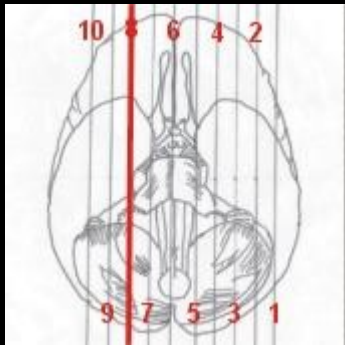

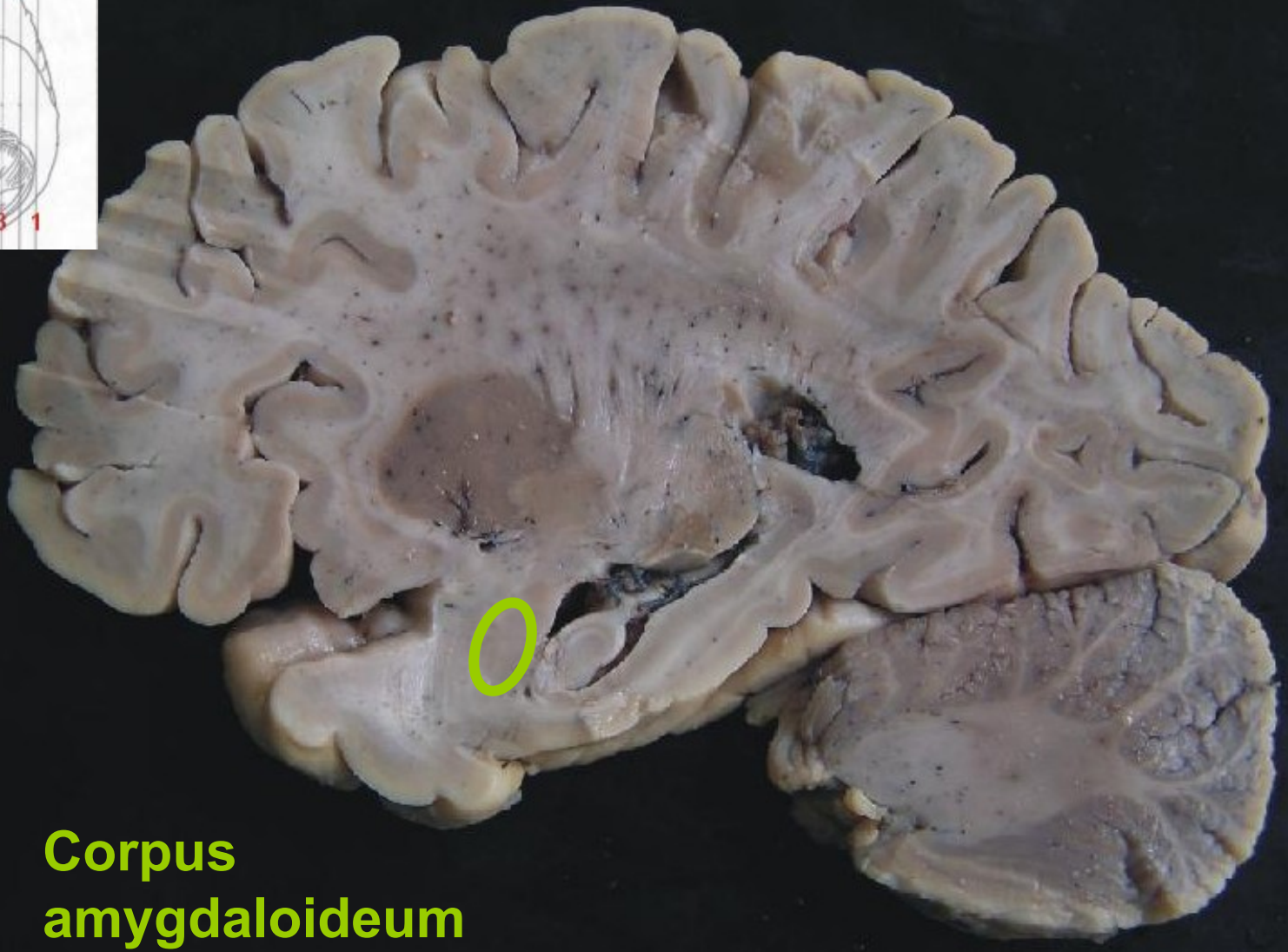

**Corpus
amygdaloideum**

Functional connections of BG



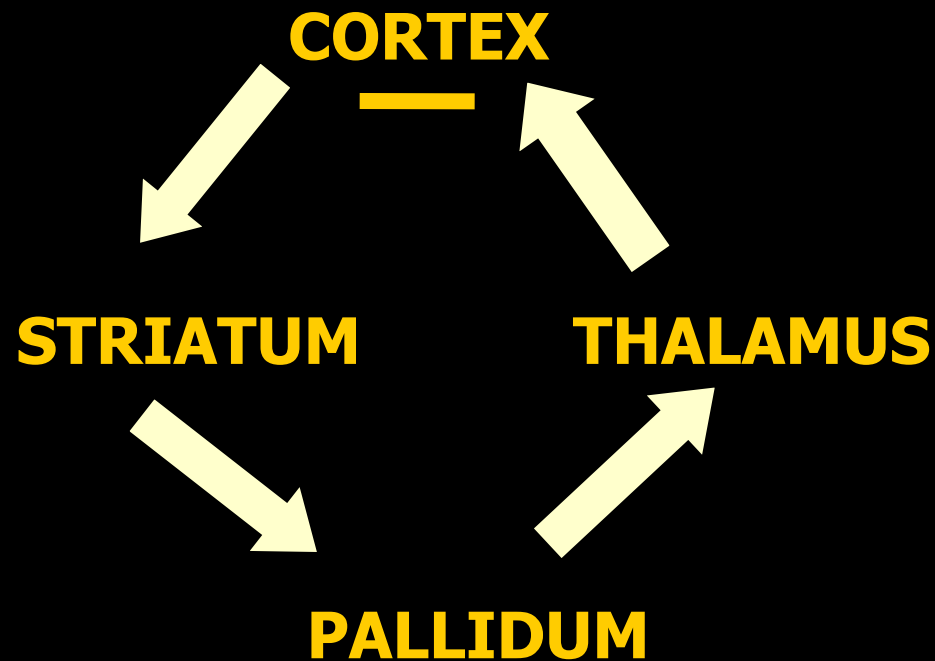

Function of BG

inhibition of cortical and subcortical motor functions

Cerebral cortex



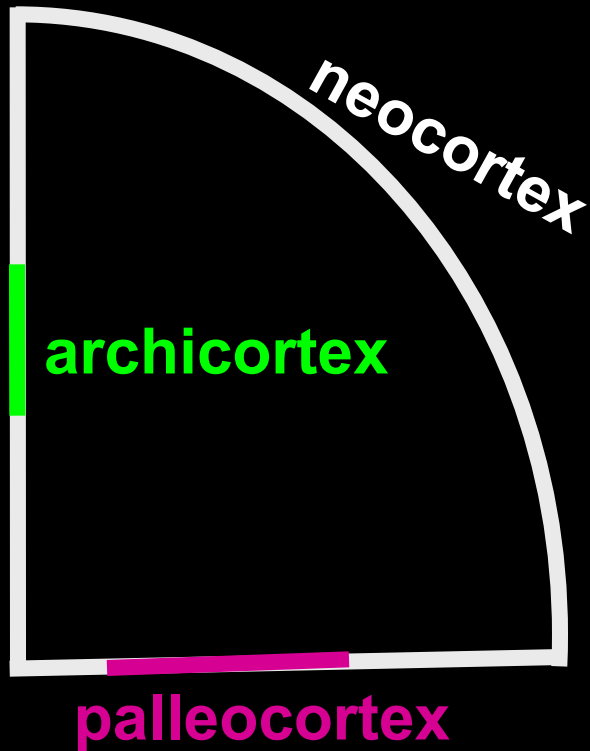

ALLOCORTEX

3-4 layers

a) **paleocortex** (rhinencephalon)

b) **archicortex**

NEOCORTEX

6 layers

Brodman's map (cytoarchitectonic map of cortex)

11 regiones

52 areae



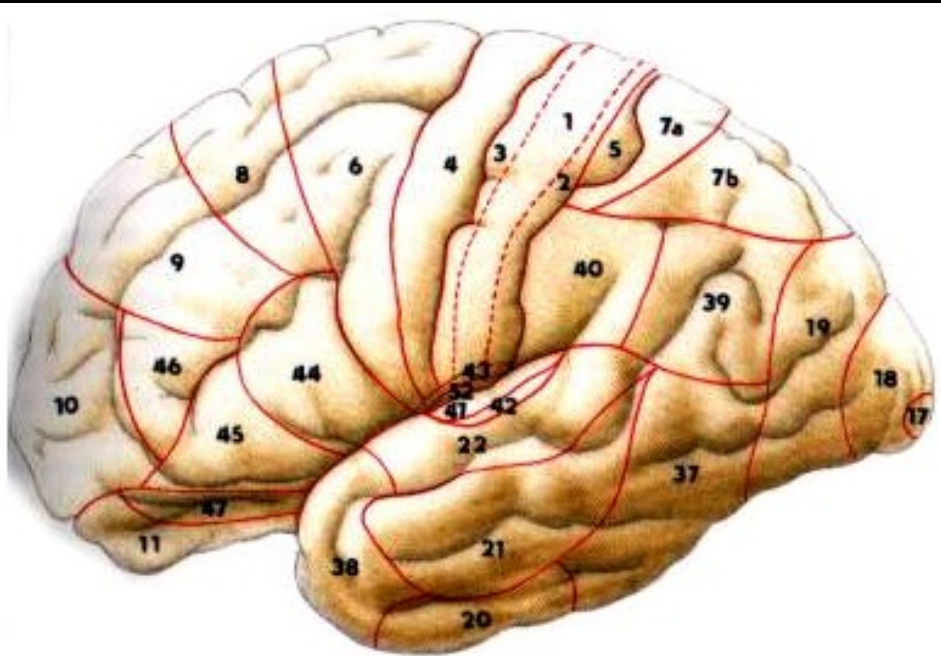

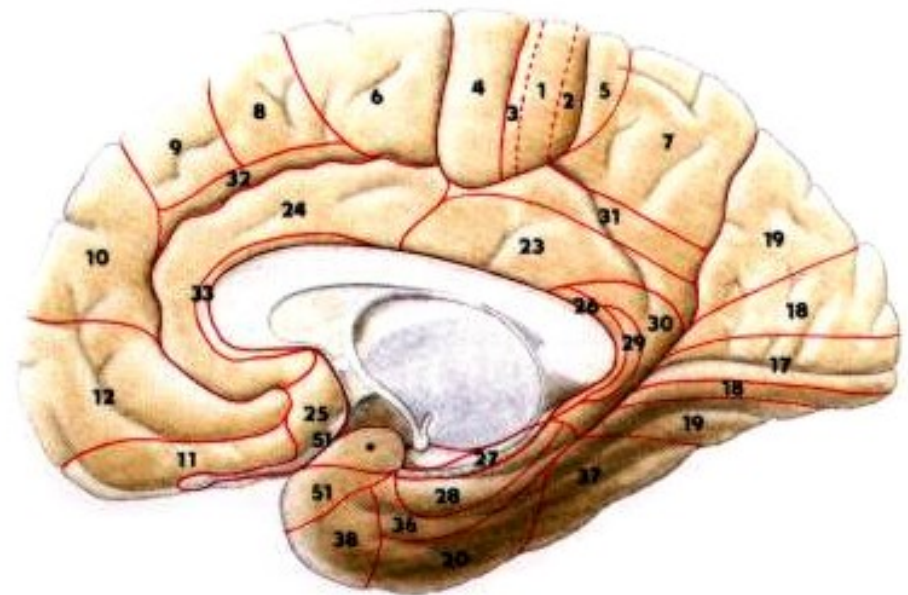

Functional regions of cortex



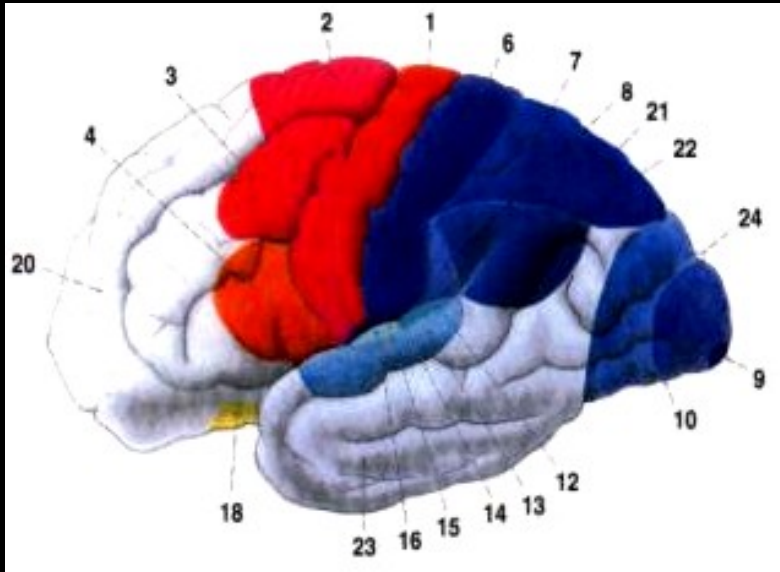

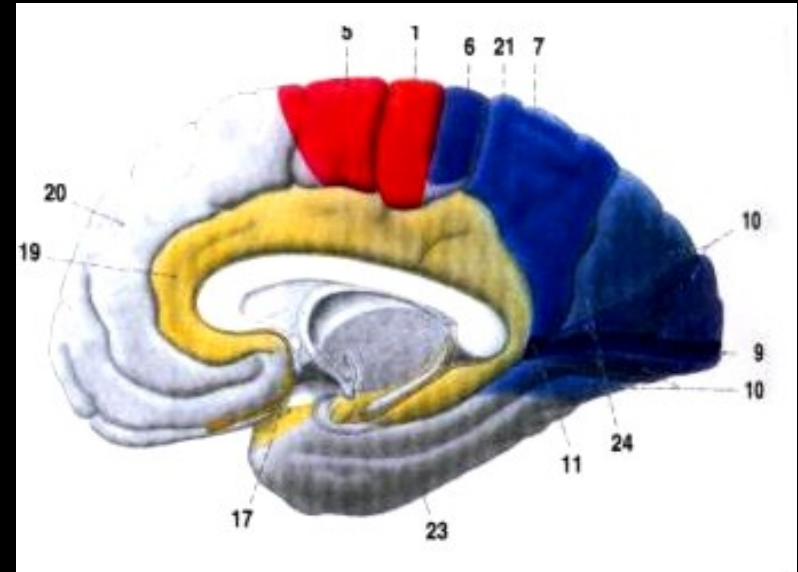

Primary motor c. (a 4), primary somatic sensory c. (a 3,1,2), primary visual c. (a 17), primary auditory c. (a 41,42)

Secondary and association areas

Representation of contralateral body parts

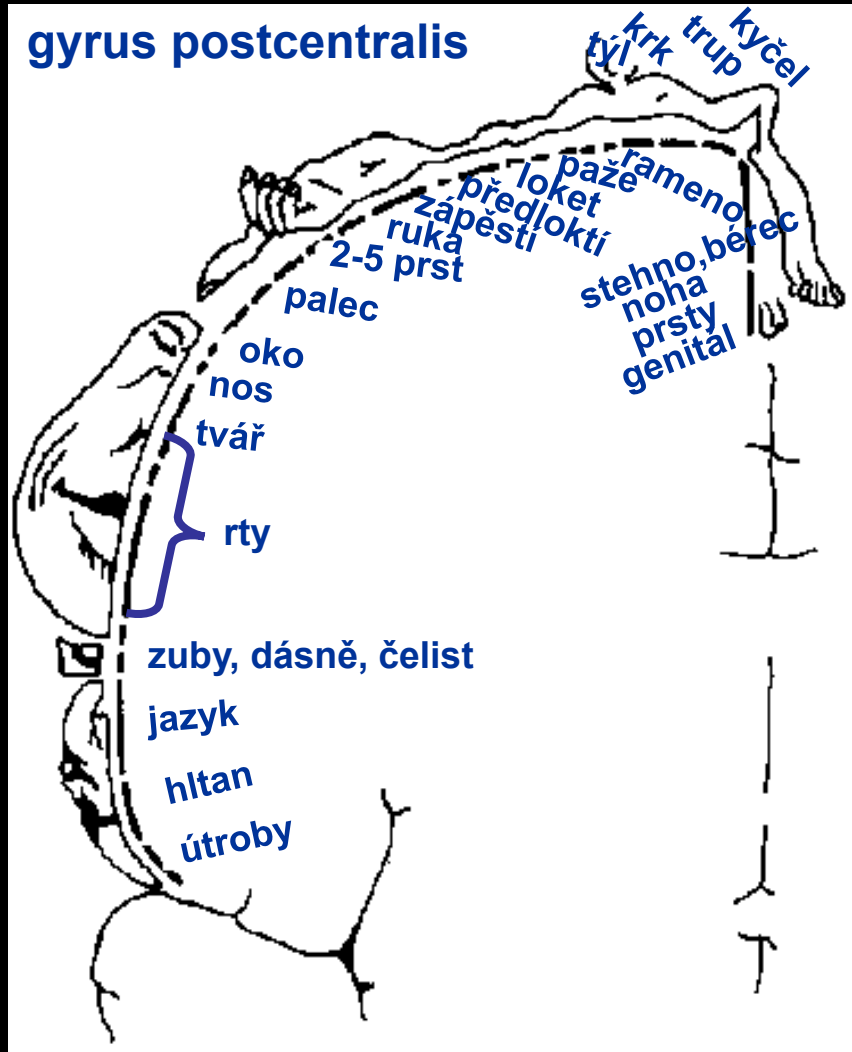

„sensory homunculus“



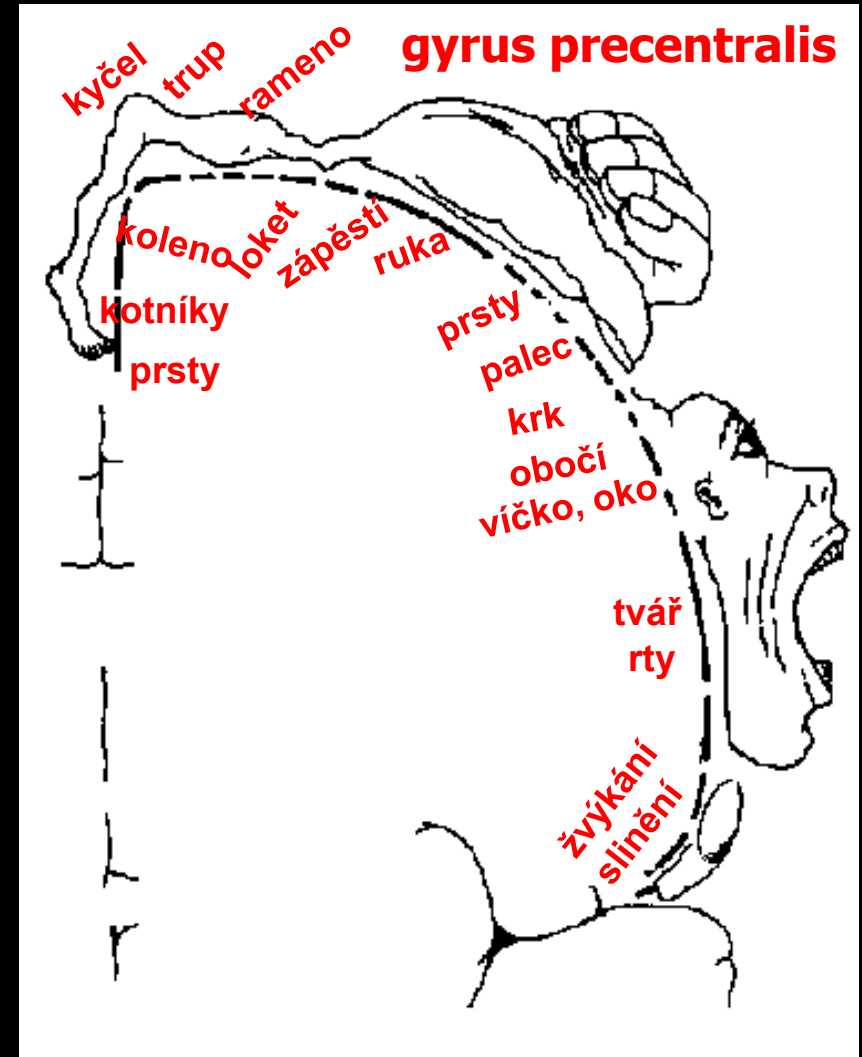

„motor homunculus“

White matter of the telencephalon - **corpus medullare**

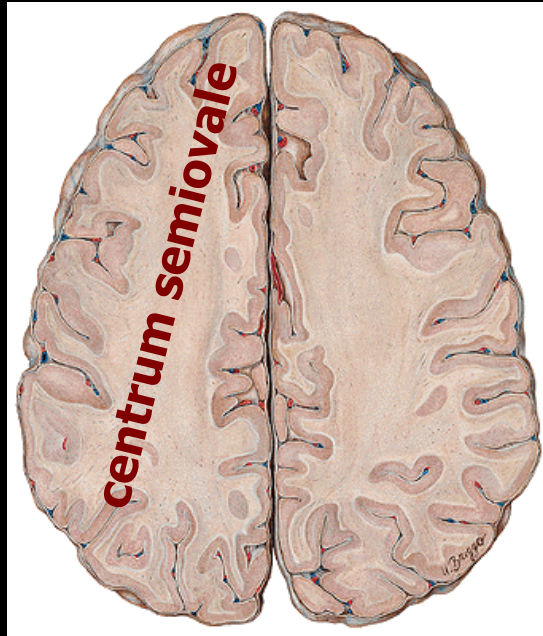

Fibers

commissural
projection
association



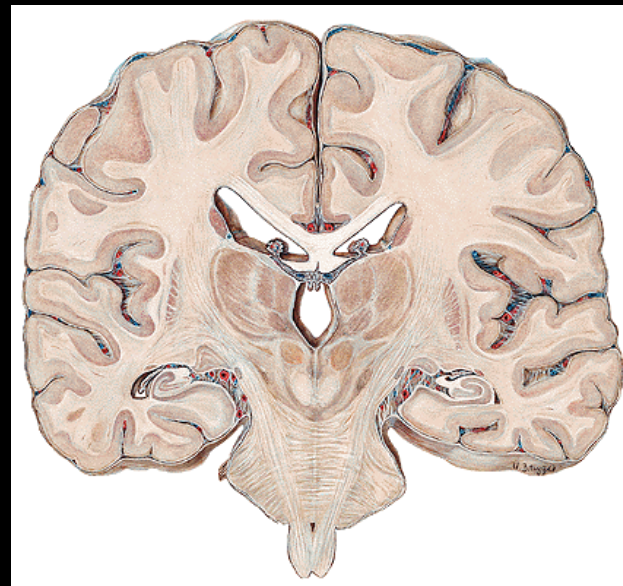

Commissural fibers



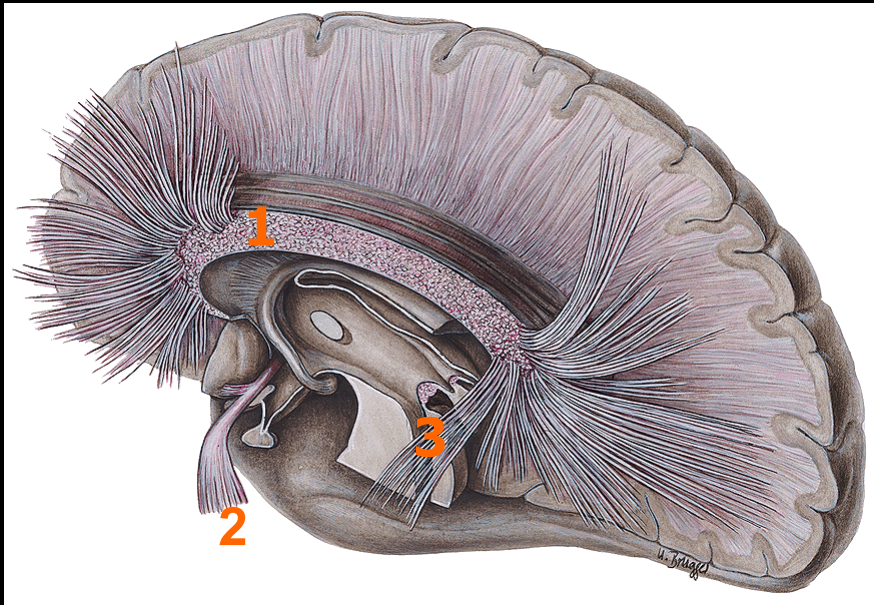

1 corpus callosum
neocortex

2 commissura ant.
pars ant.- paleocortex
pars post. - neocortex

3 commissura fornicis
archicortex

Corpus callosum - 300 million fibers

forceps minor
connection of frontal
lobes

forceps major
connection of
occipital lobes

tapetum roof
of the posterior
horn



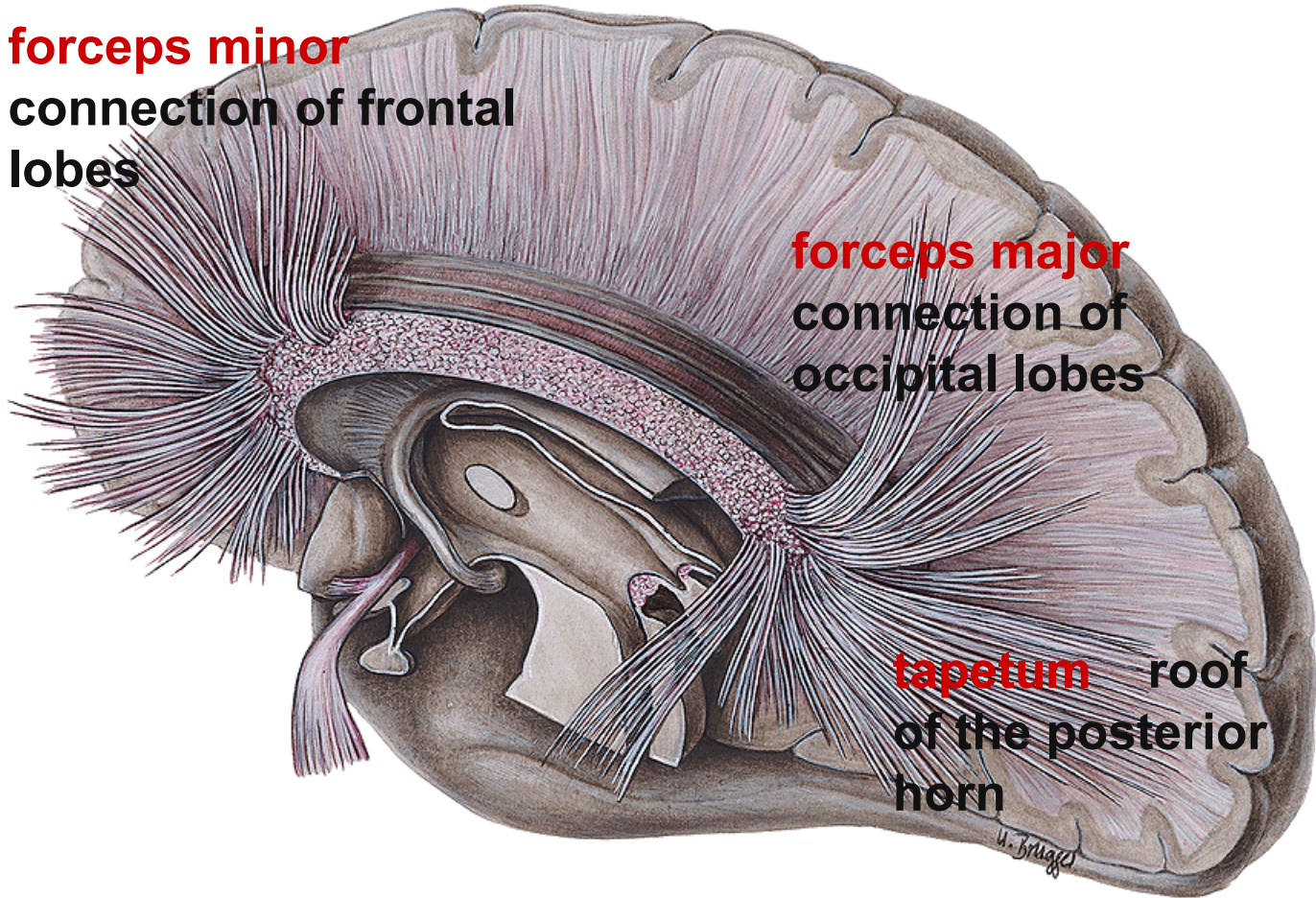

Commissura fornicis et anterior



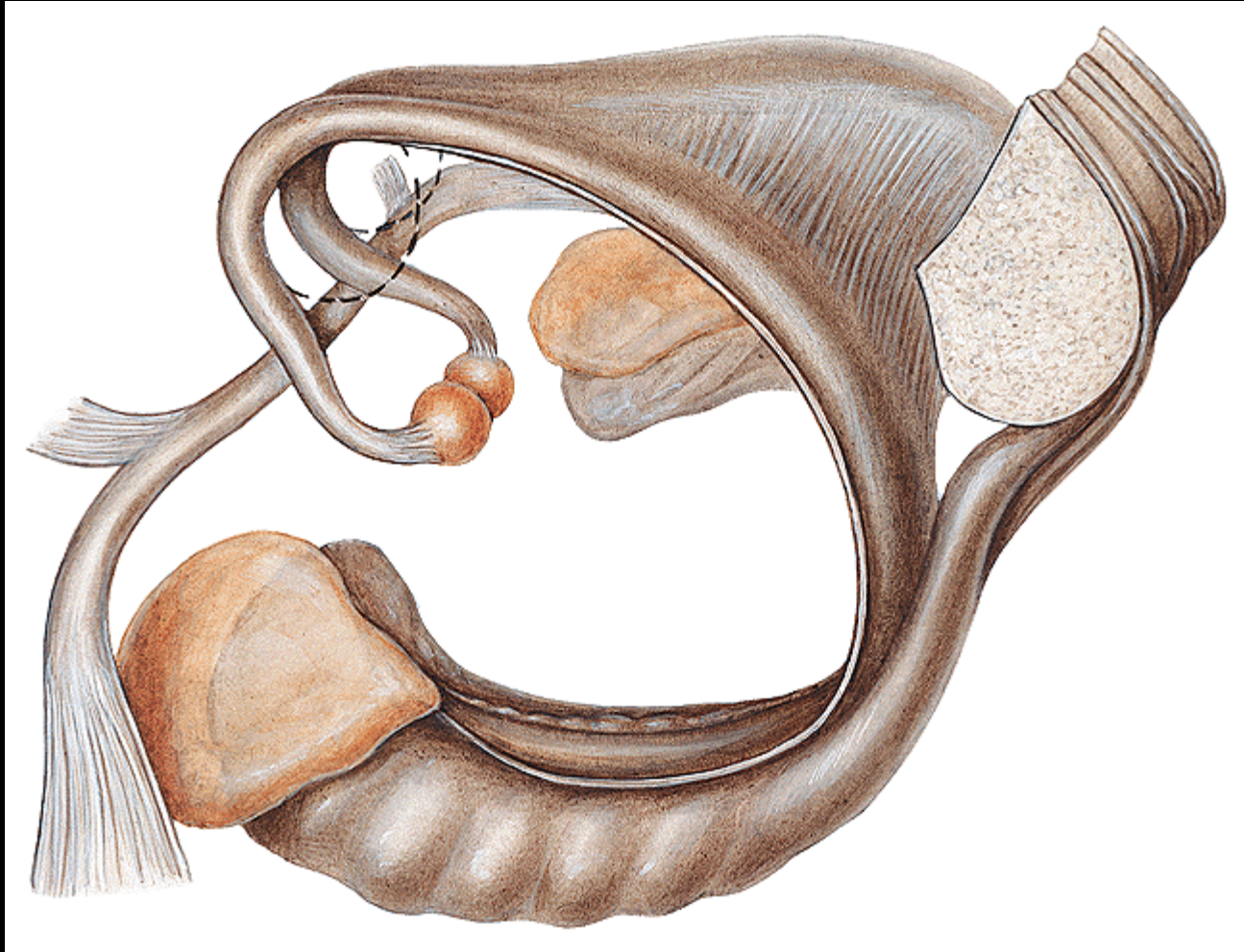

Projection fibers



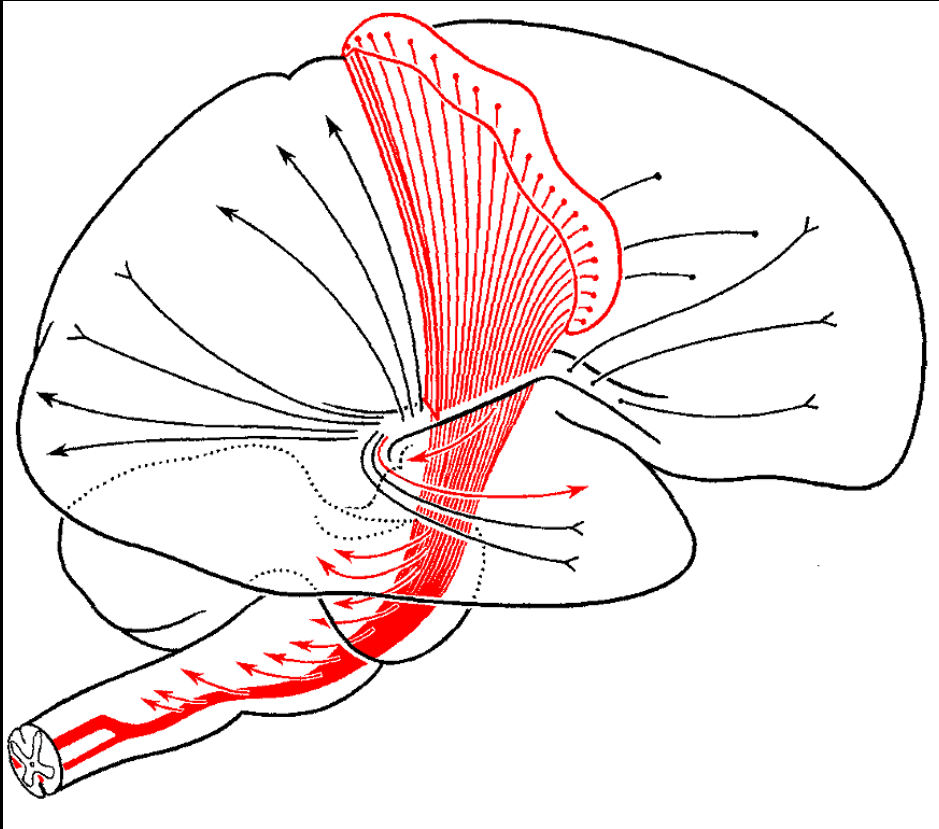

short

connections between
cortex and BG

reciprocal connections
between cortex and
thalamus

long

tr. co-sp

tr. co-ncl

tr. co-ret

tr. co-tec

tr. co-ru

tr. co-bulb

tr. co-po

capsula
interna







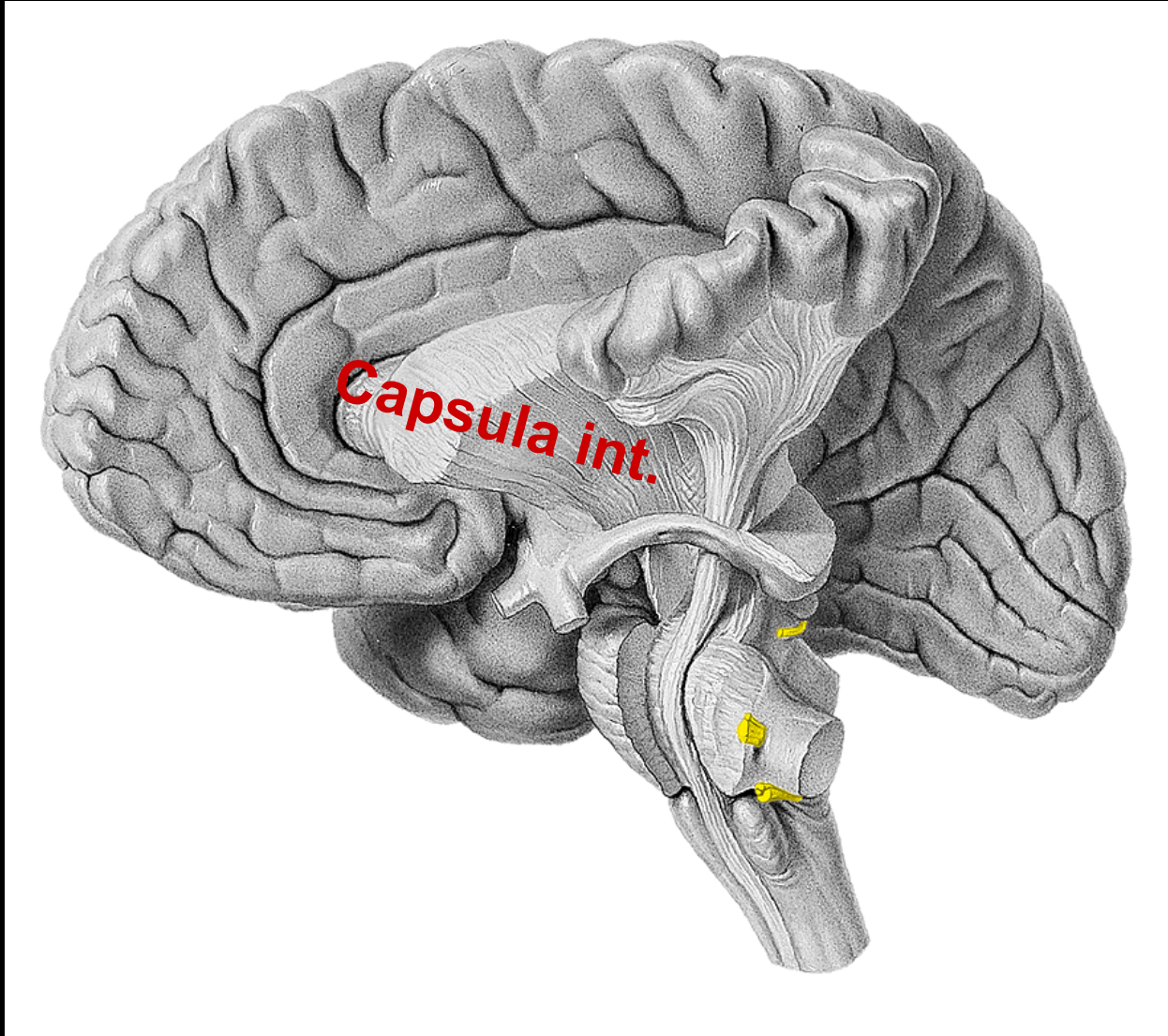

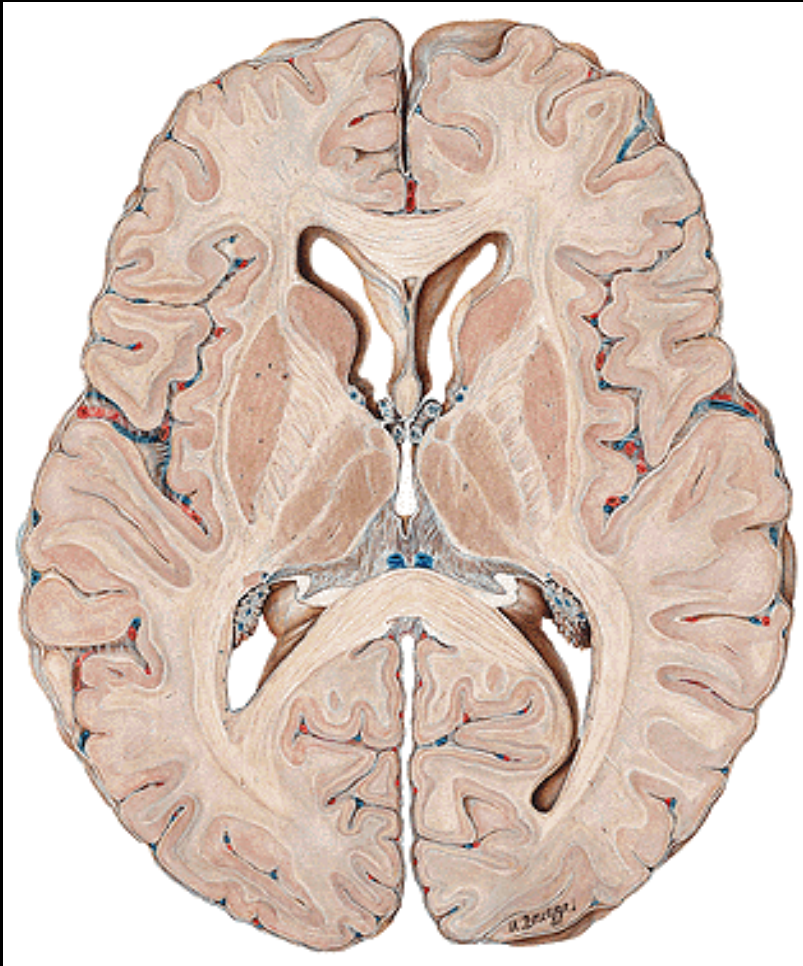

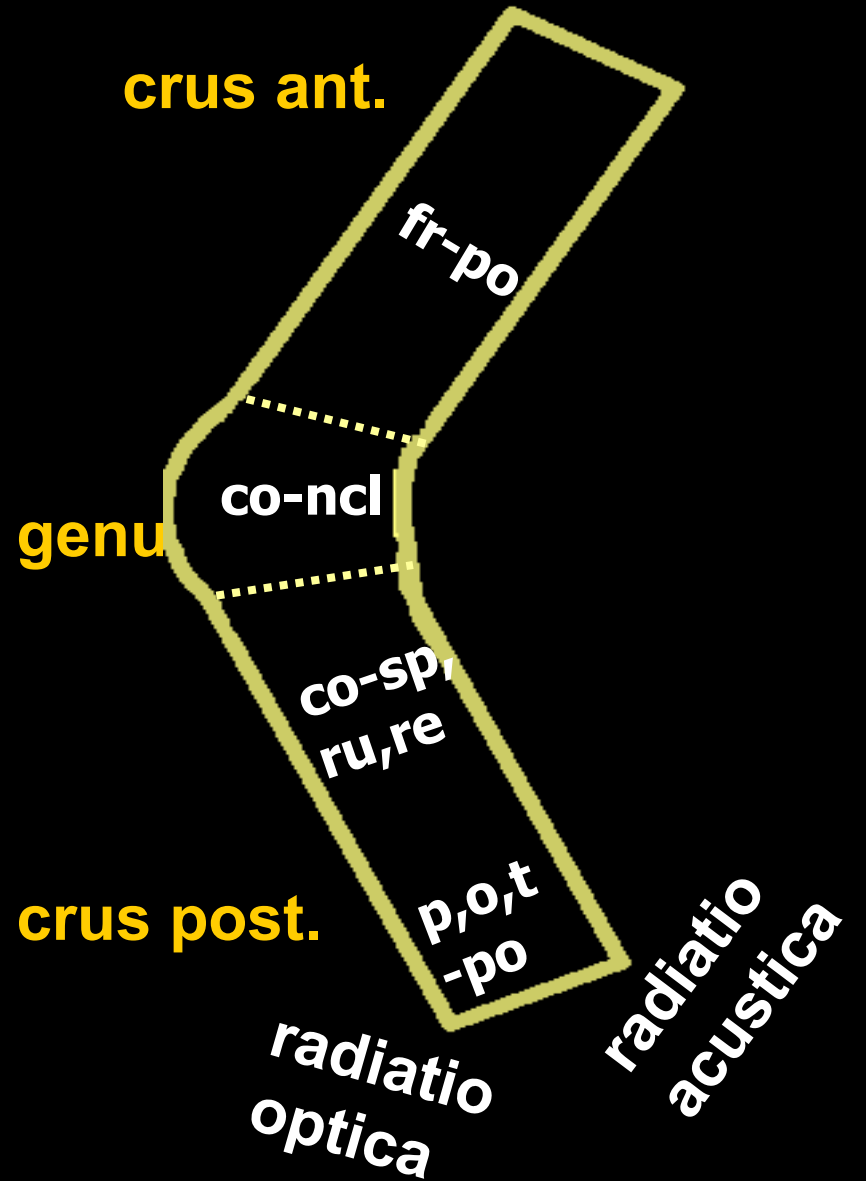

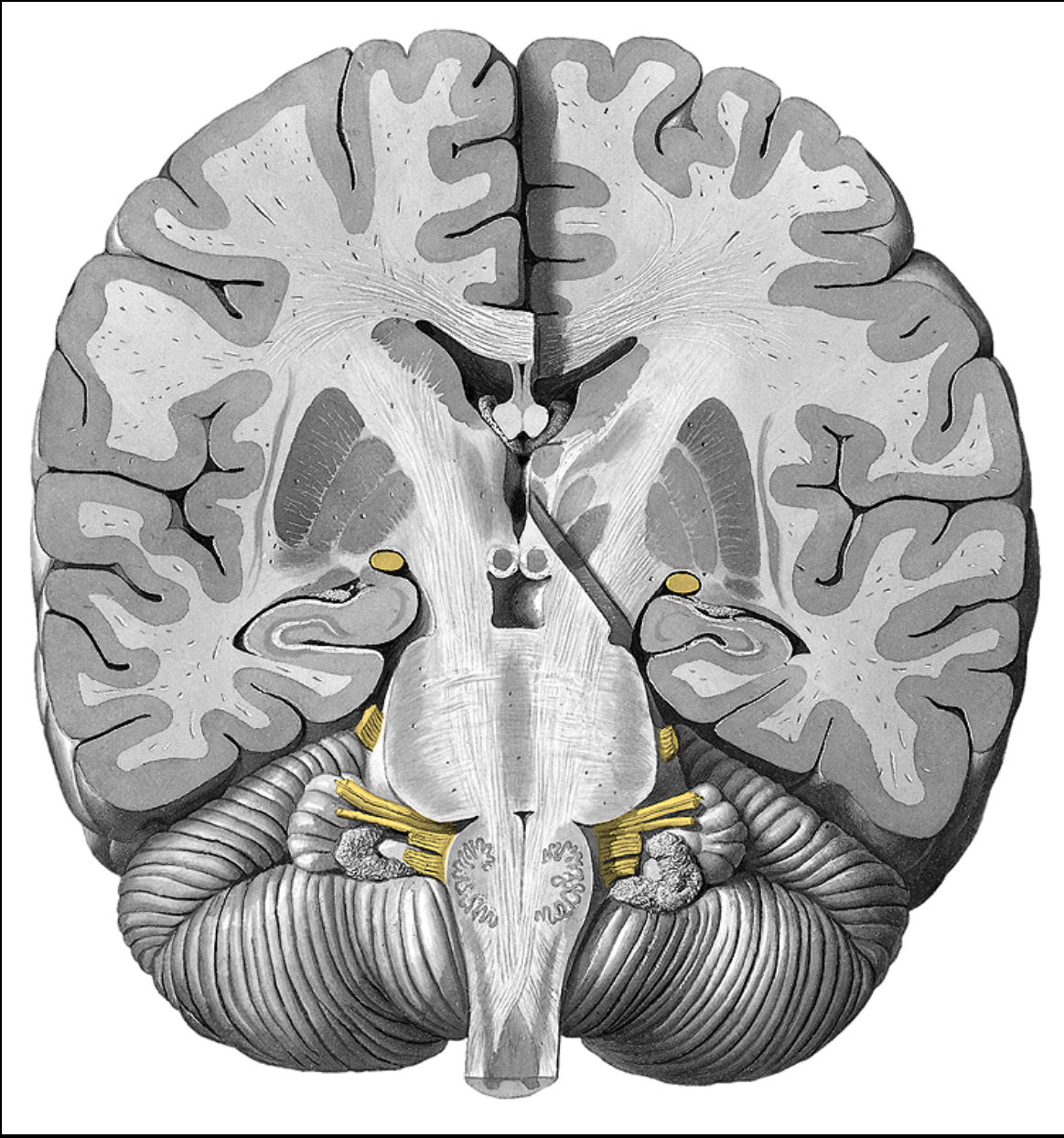

Association fibers: short (fibrae arcuatae), long

