Pelvis with the Distance, Georgia O'Keeffe

REGIO PERINEALIS

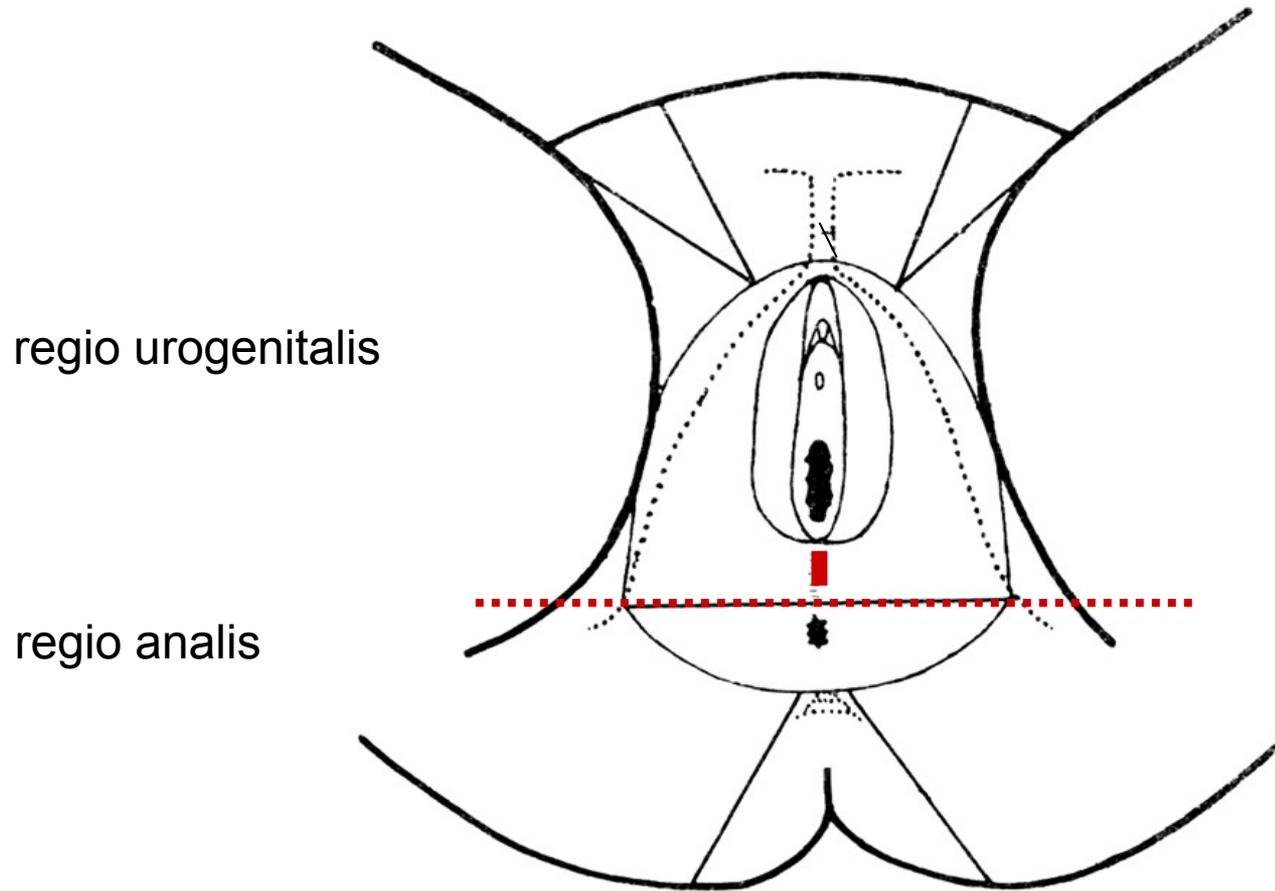

diaphragma urogenitale



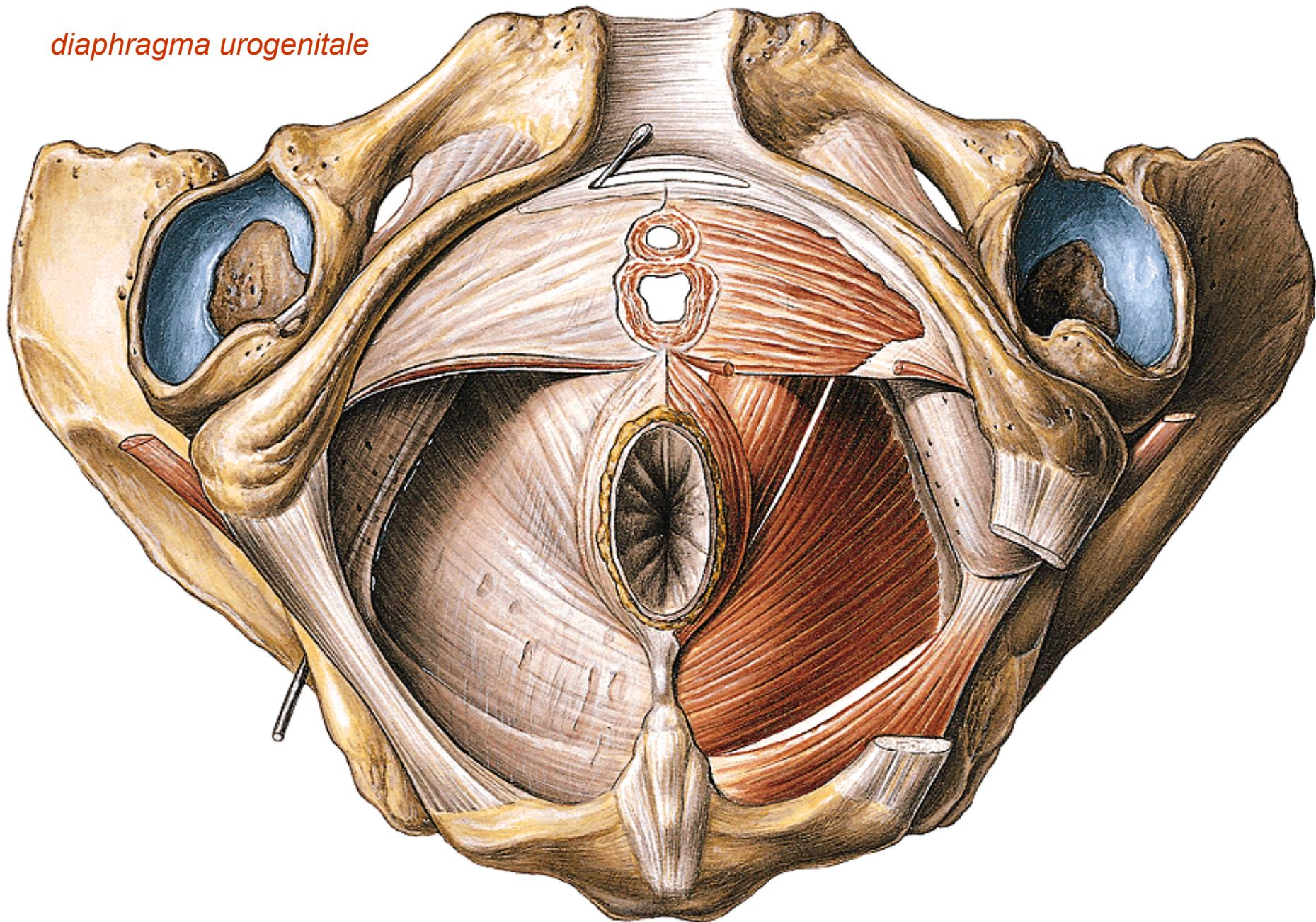

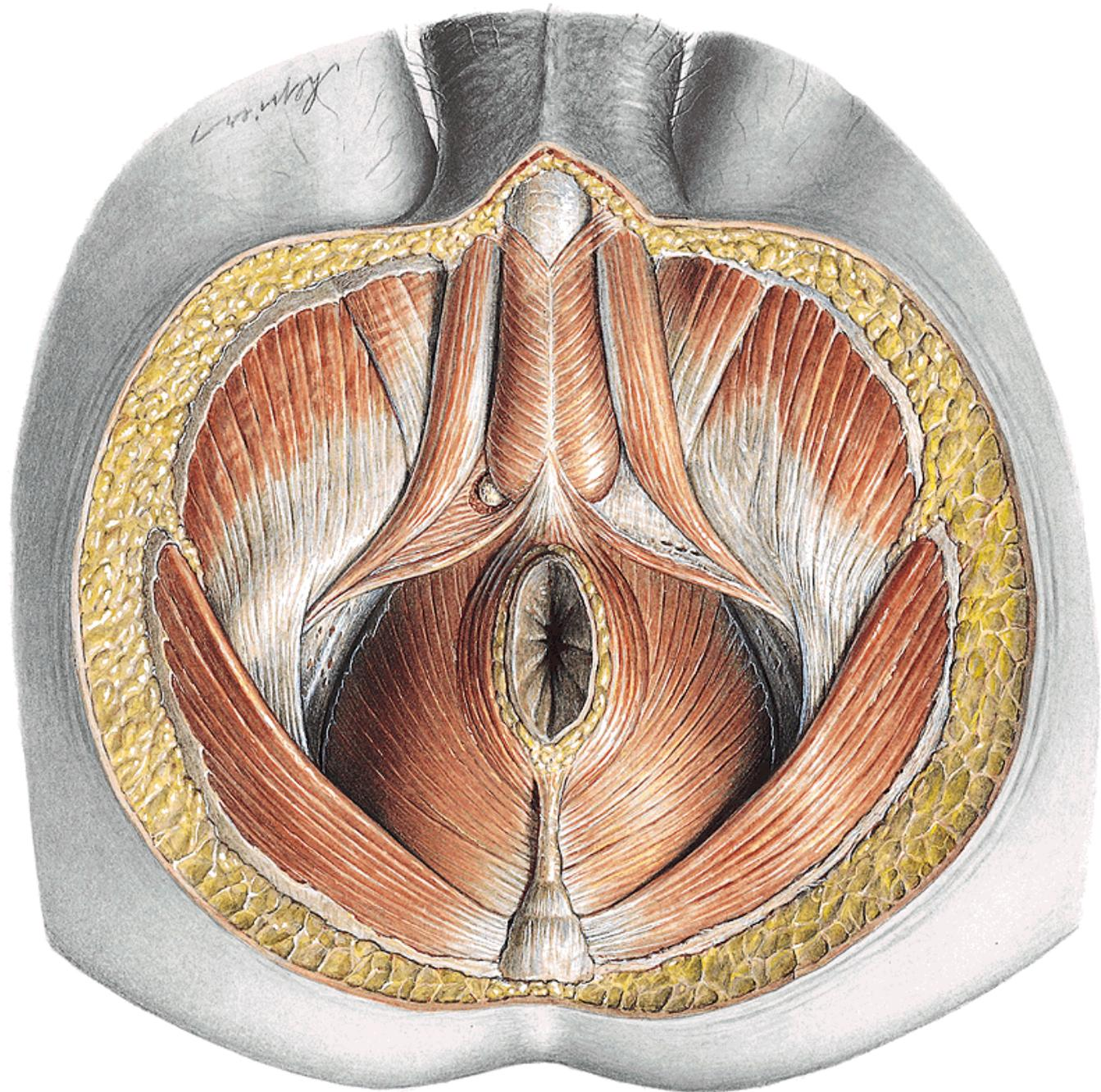

n. pudendus
vasa pudenda int.





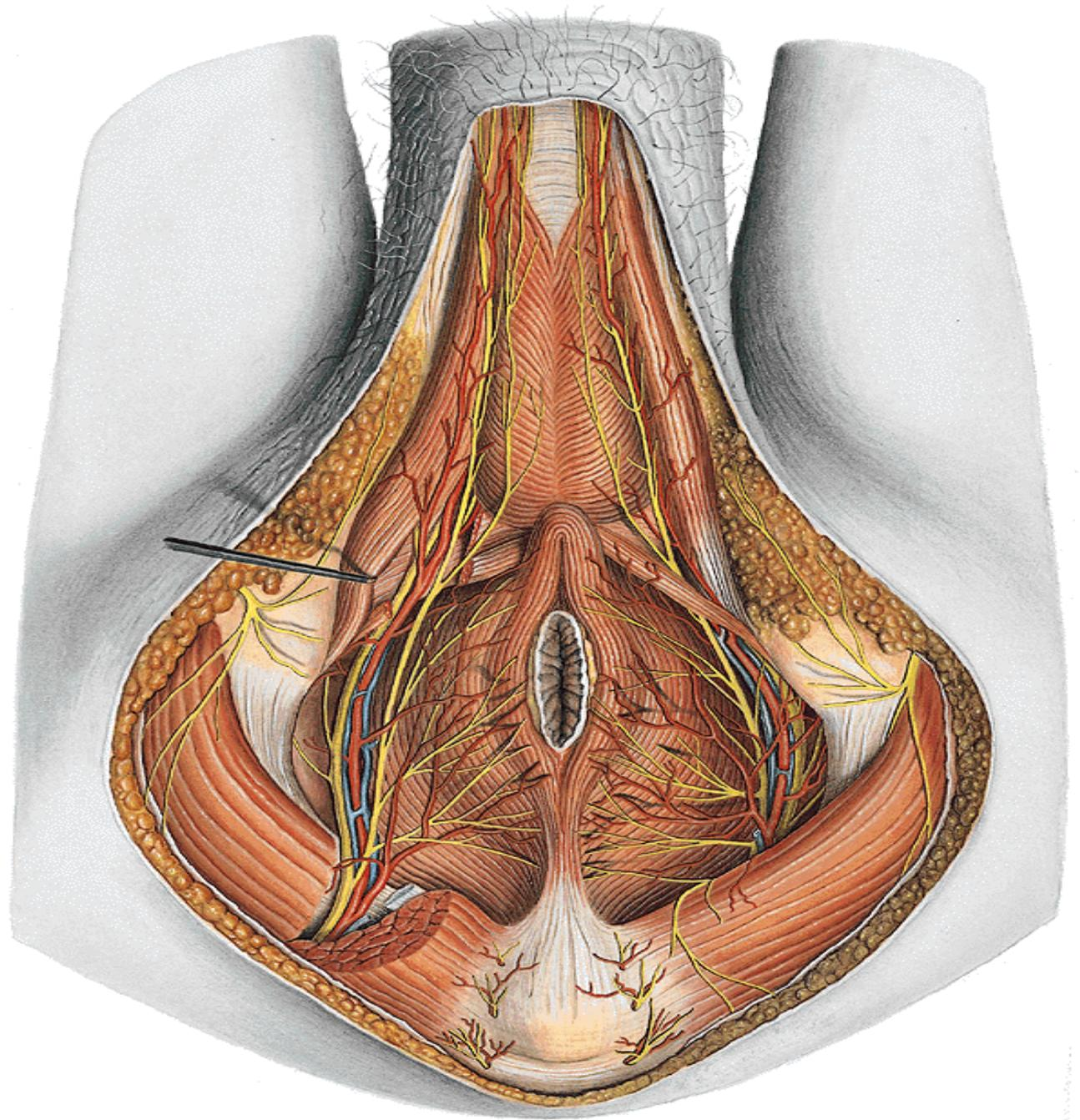

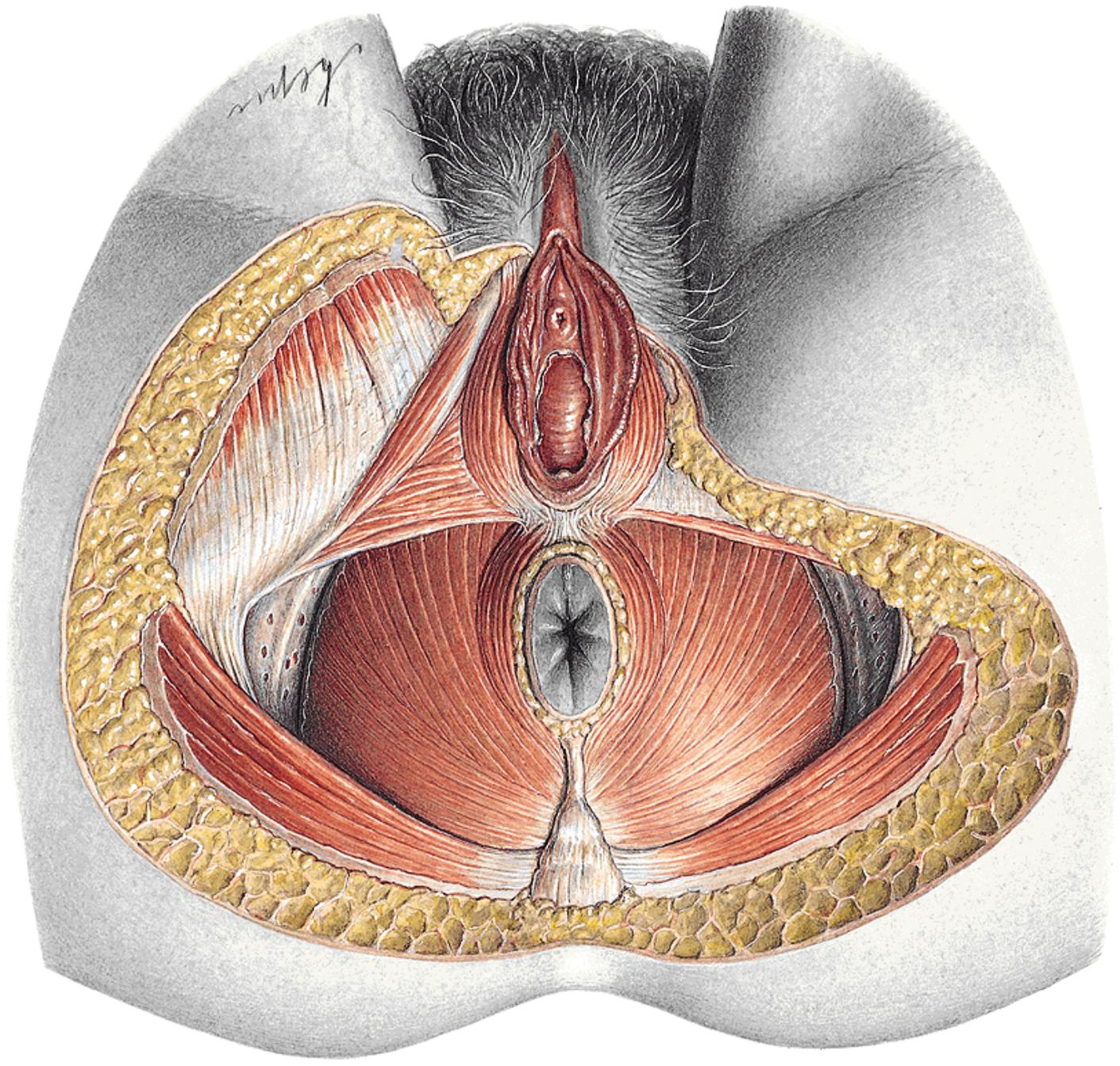

n. pudendus
vasa pudenda int.



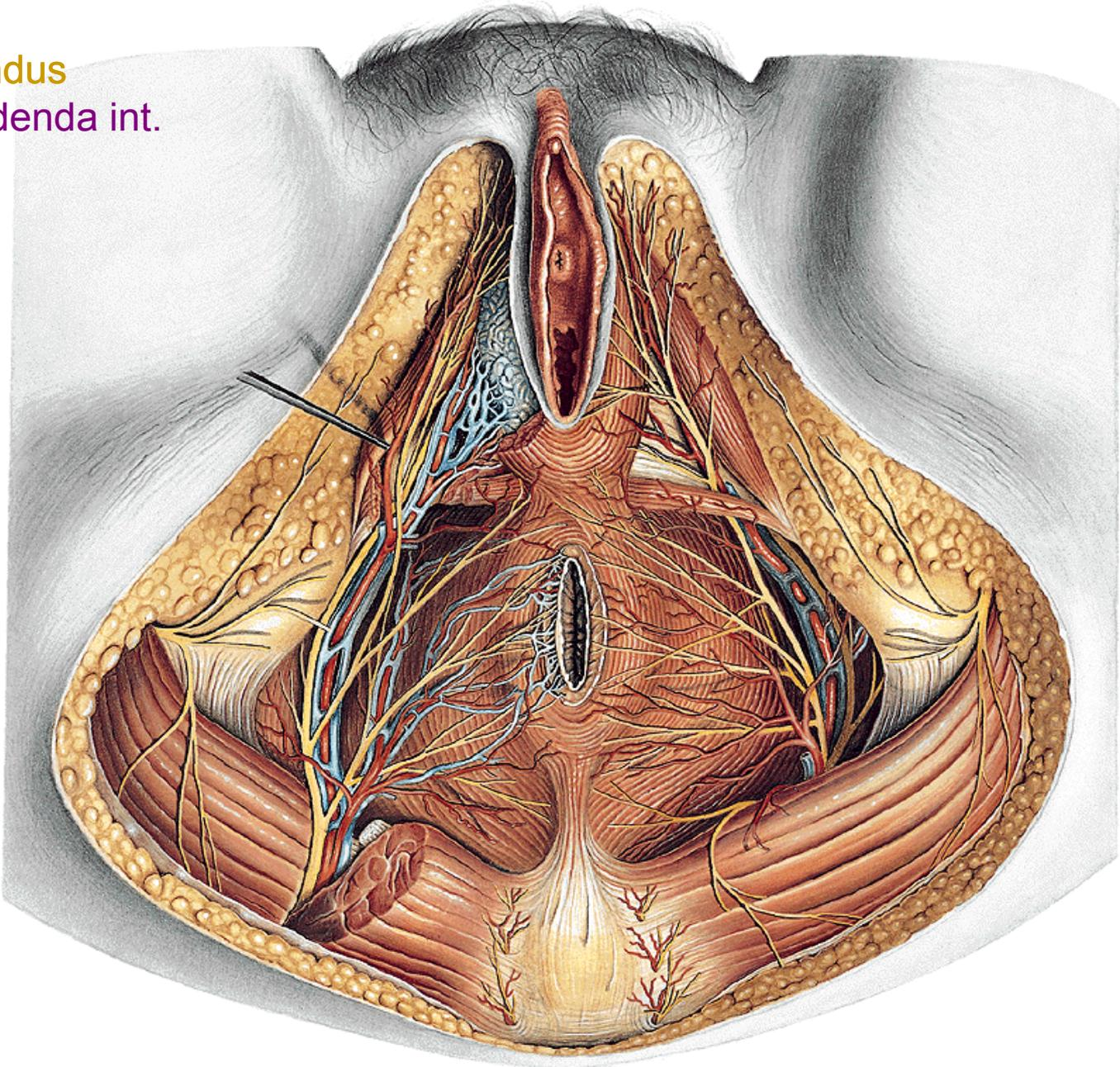

FOSSA ISCHIORECTALIS

fascia diaphragmatis pelvis sup.

fascia diaphragmatis pelvis inf.



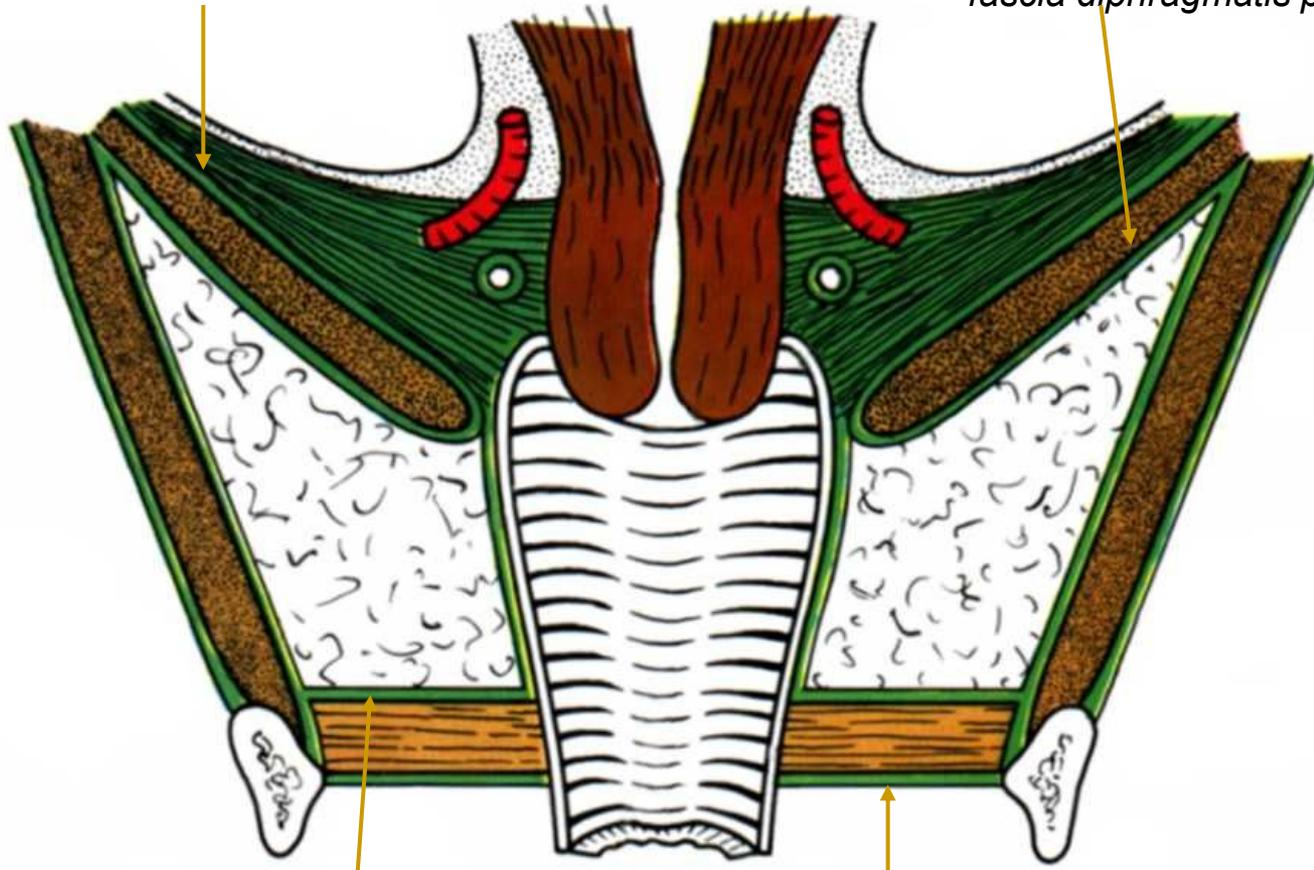

fascia diaphragmatis urogenitalis sup.

fascia diaphragmatis urogenitalis inf.





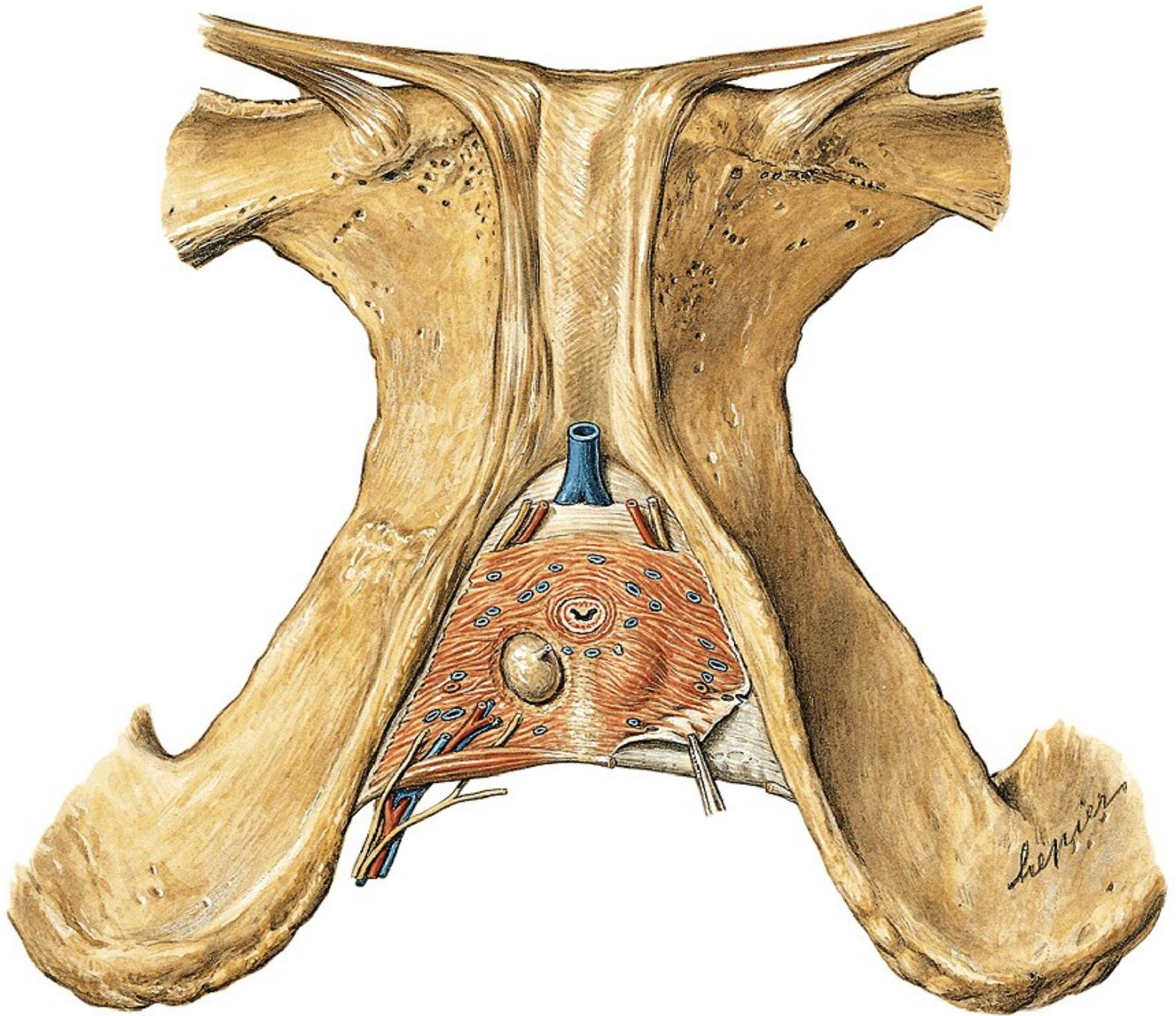

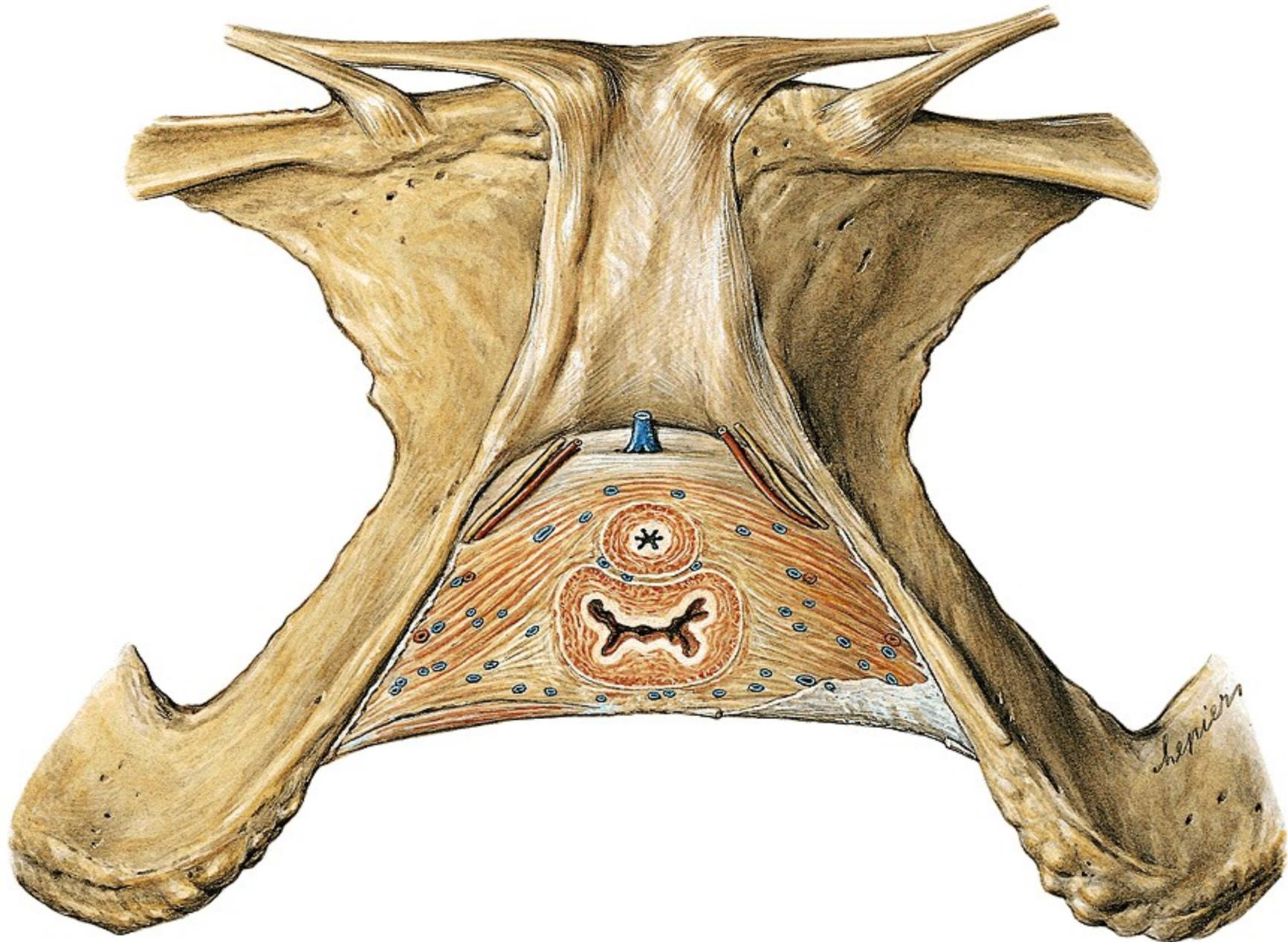

Inguinal and Femoral Regions

Subcutaneous Fascia Removed



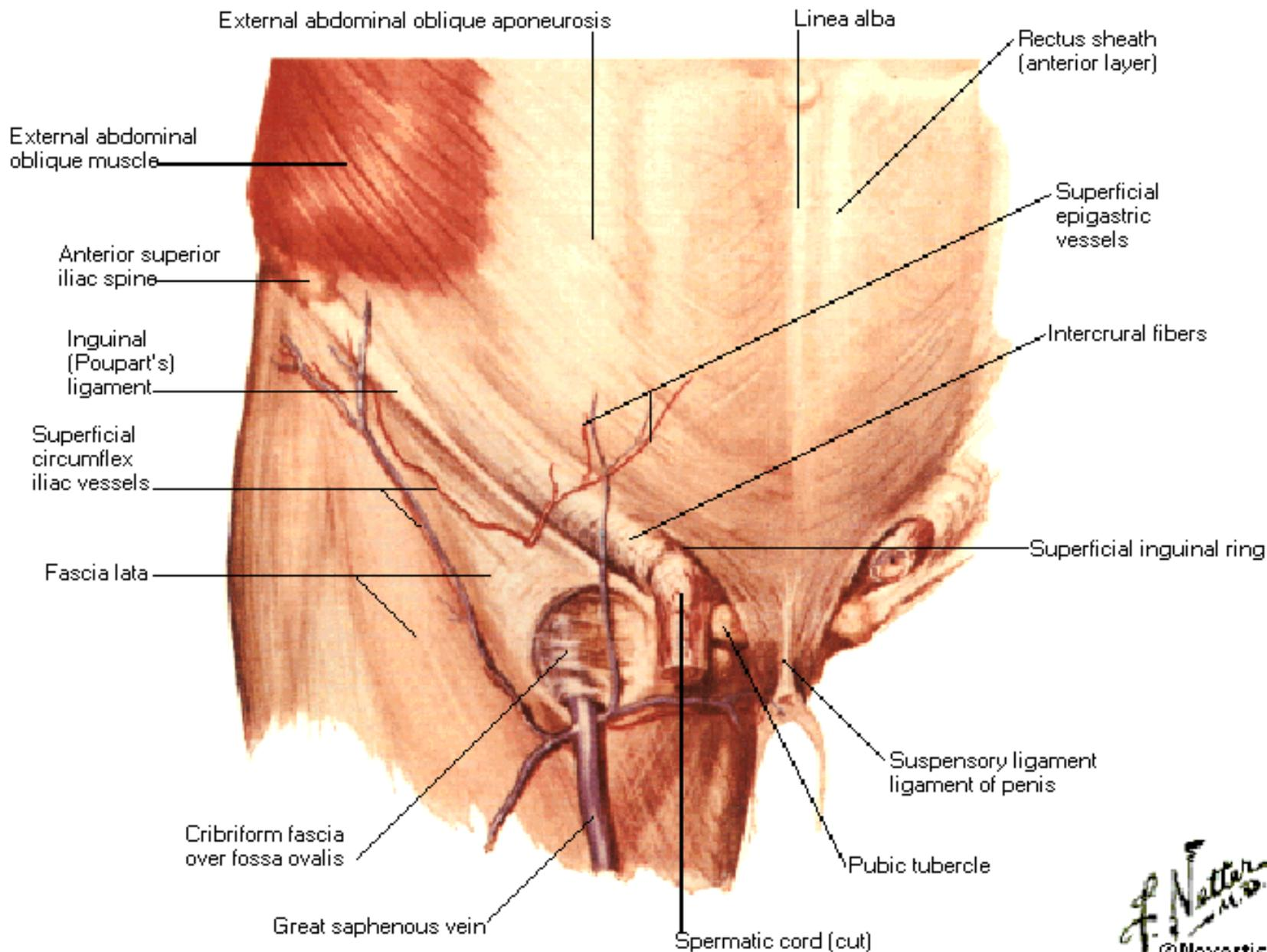

Inguinal and Femoral Regions

Cribriform Fascia Removed



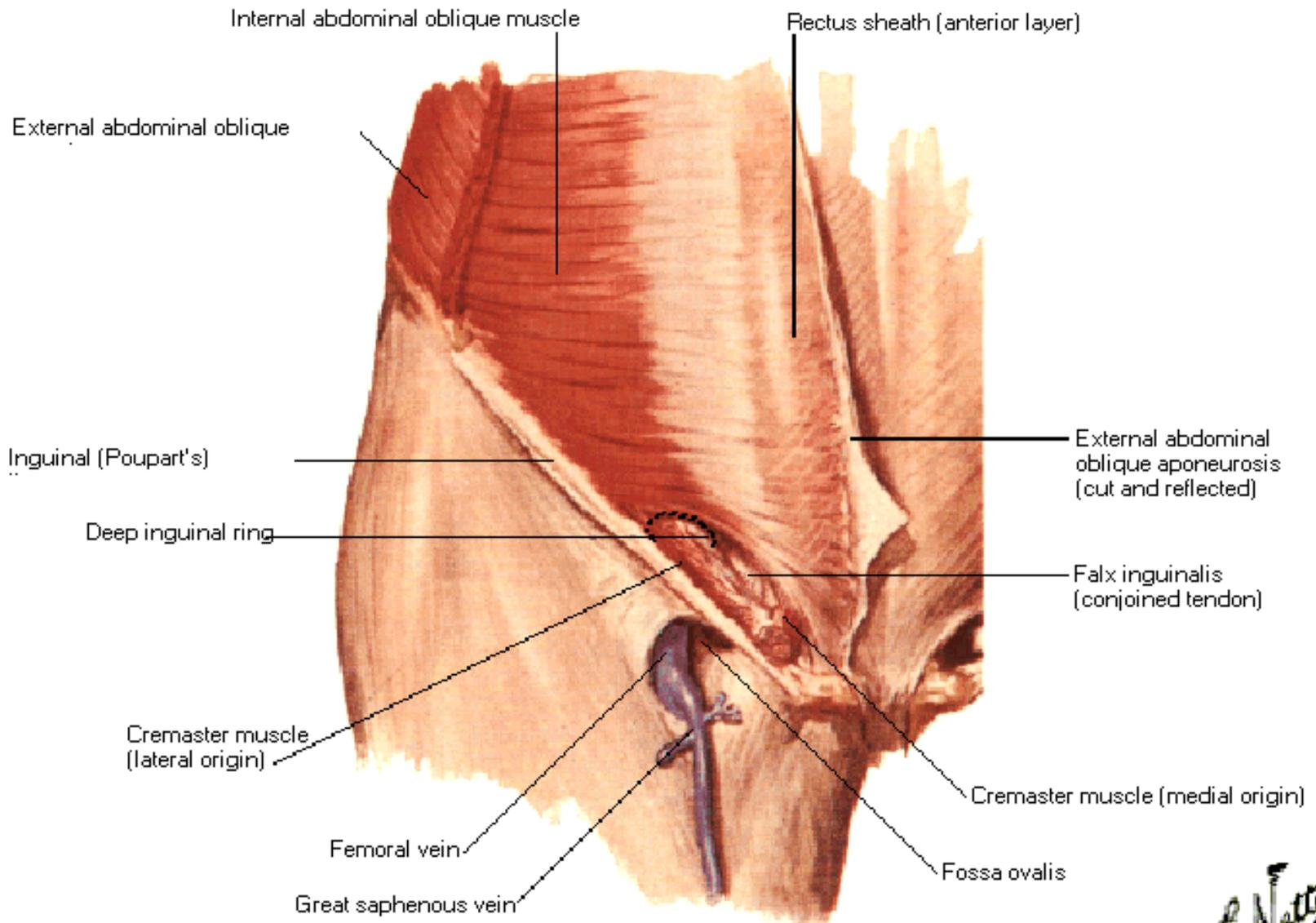

Inguinal Region

Dissection - Anterior View

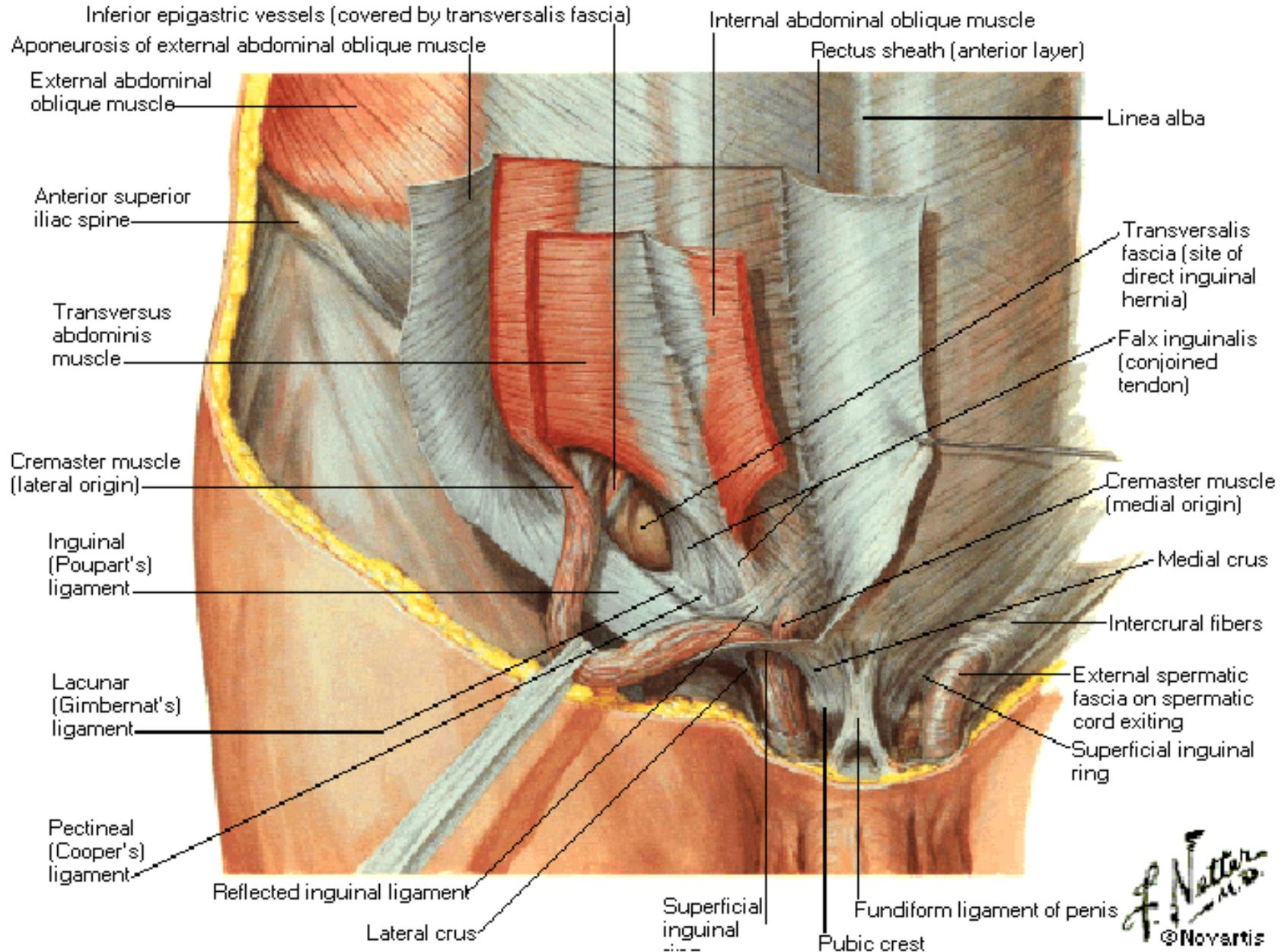

Inguinal Region

Dissection - Posterior [Internal] View



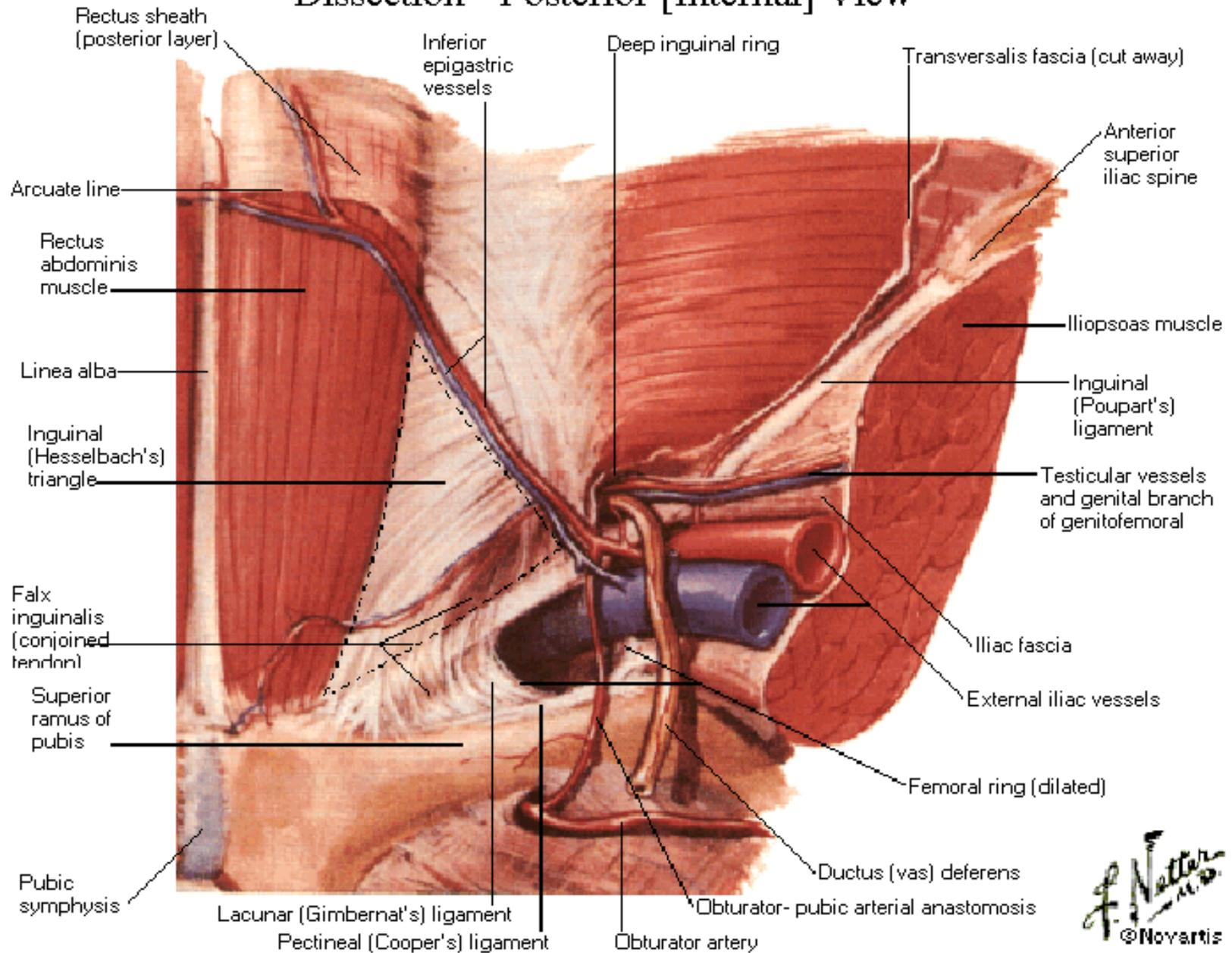

Femoral Sheath and Inguinal Canal



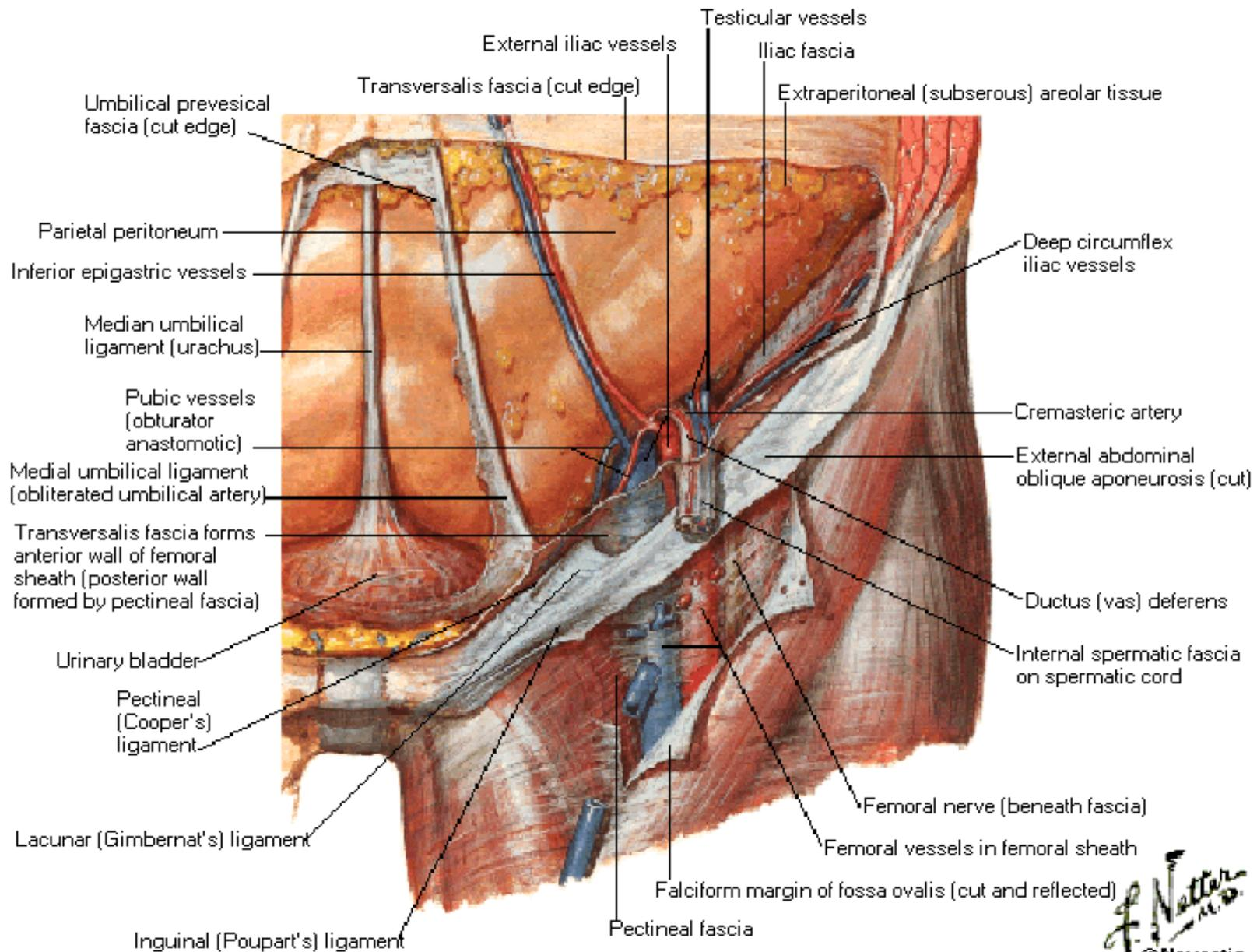

Inguinal Canal and Spermatic Cord

