

REGIONAL ANATOMY OF THE BACK

A

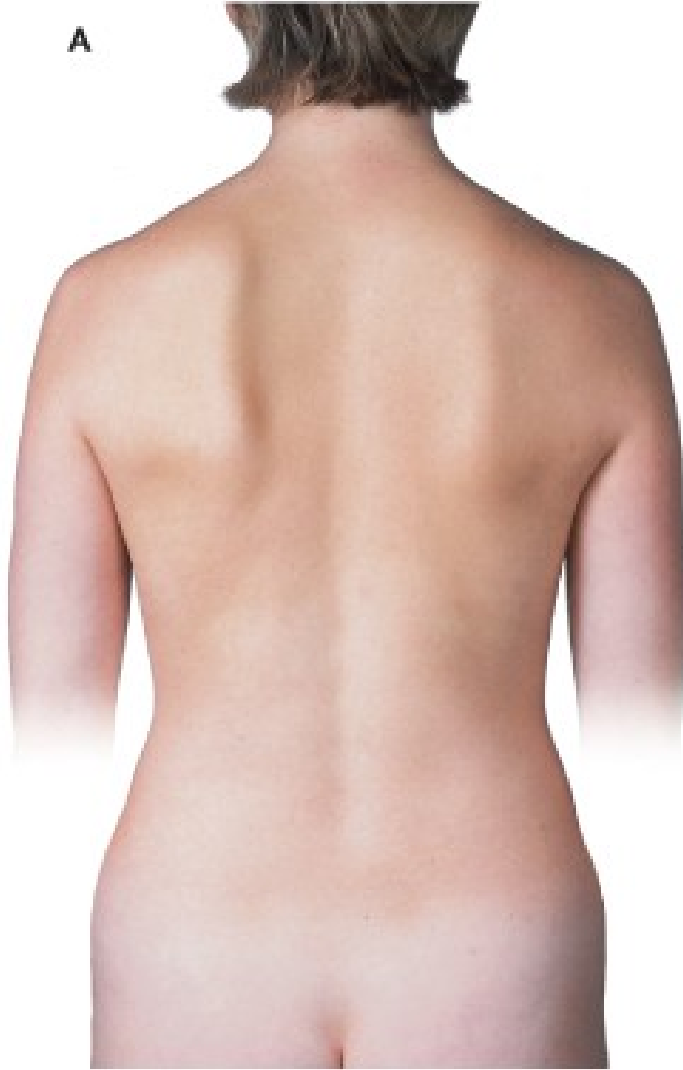

B

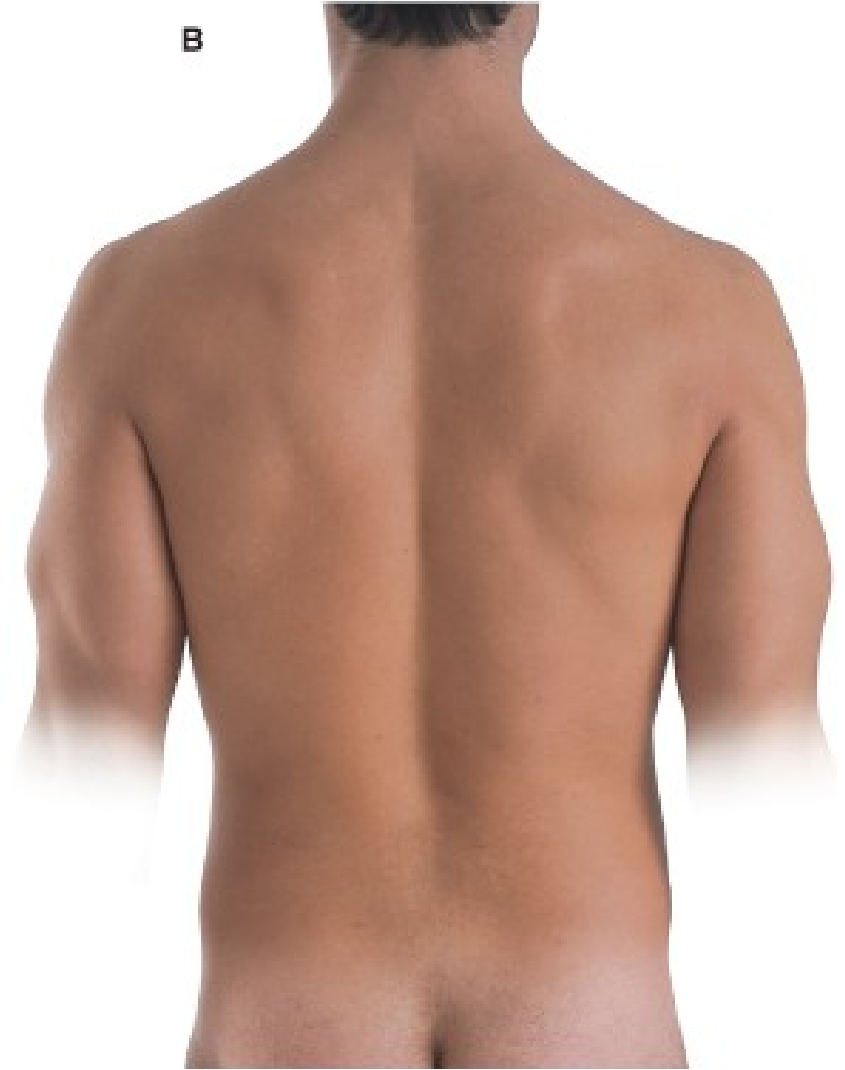

Regiones dorsii

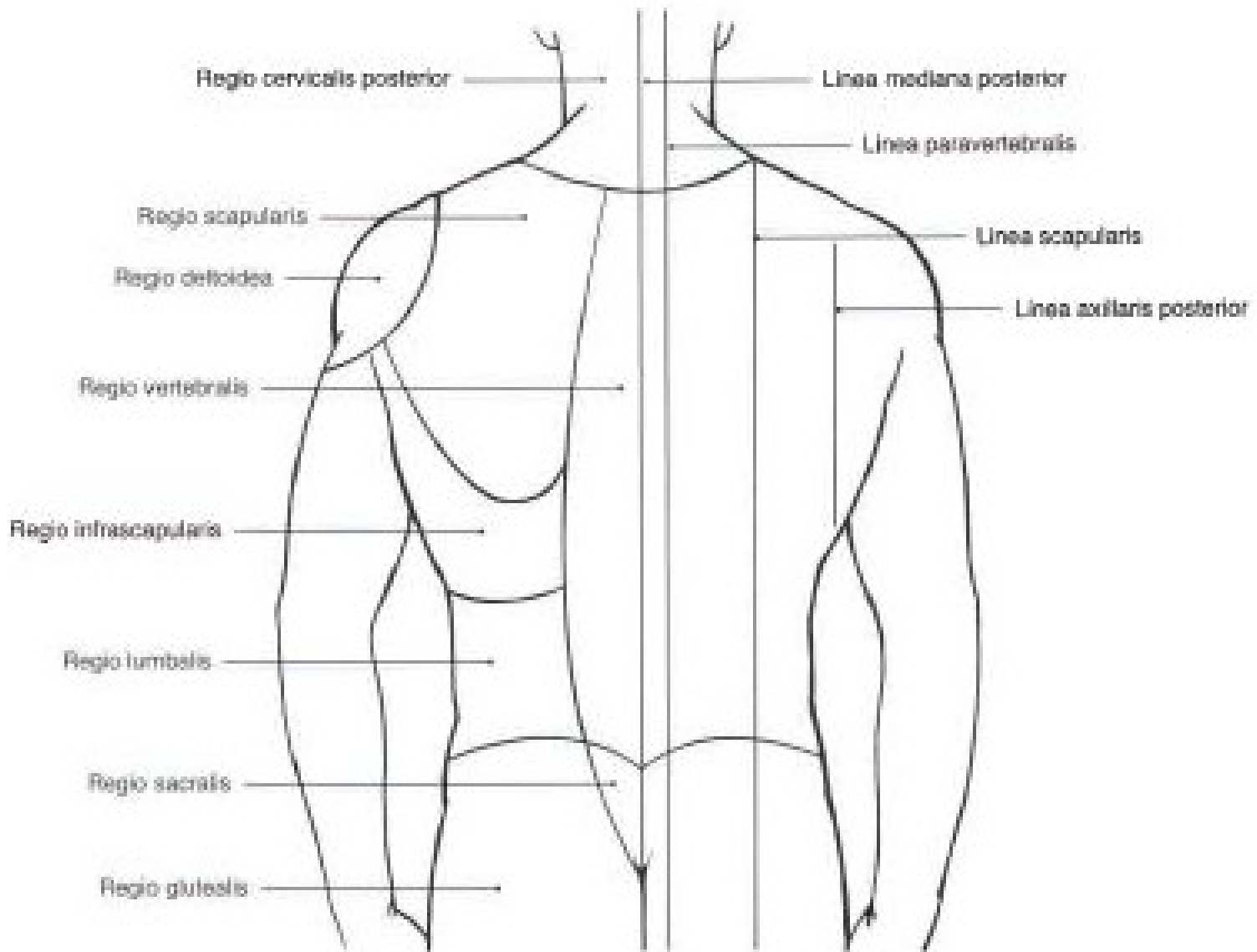

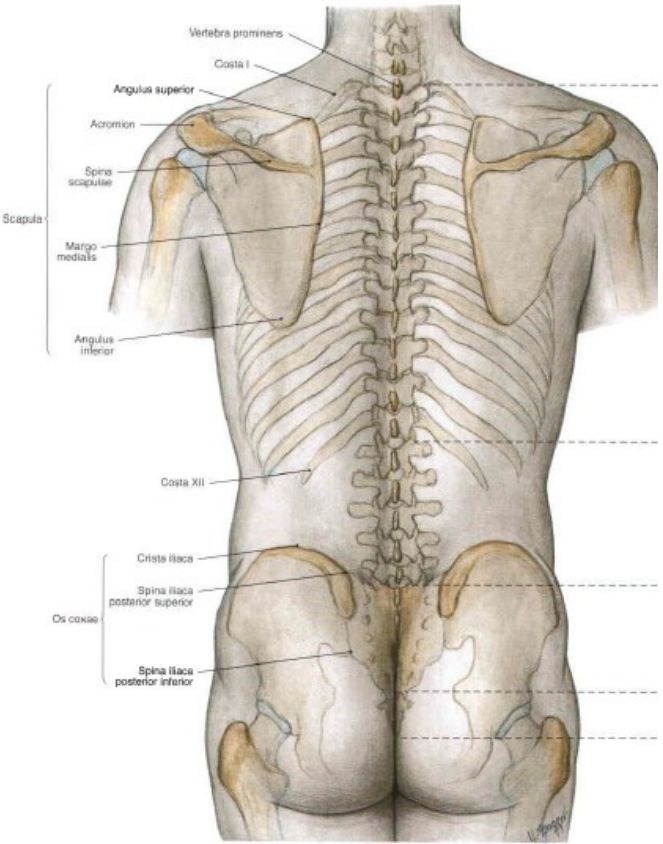

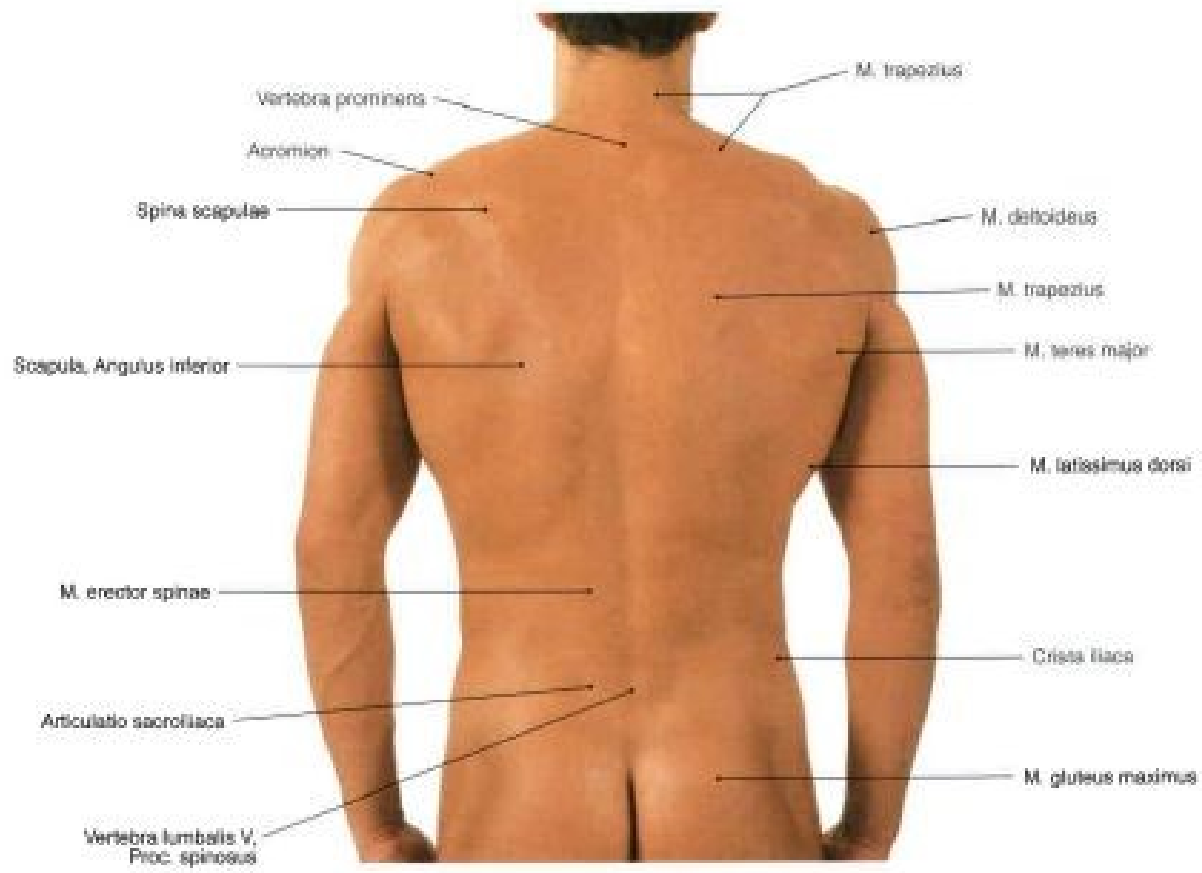

Identification of vertebral spinal processes



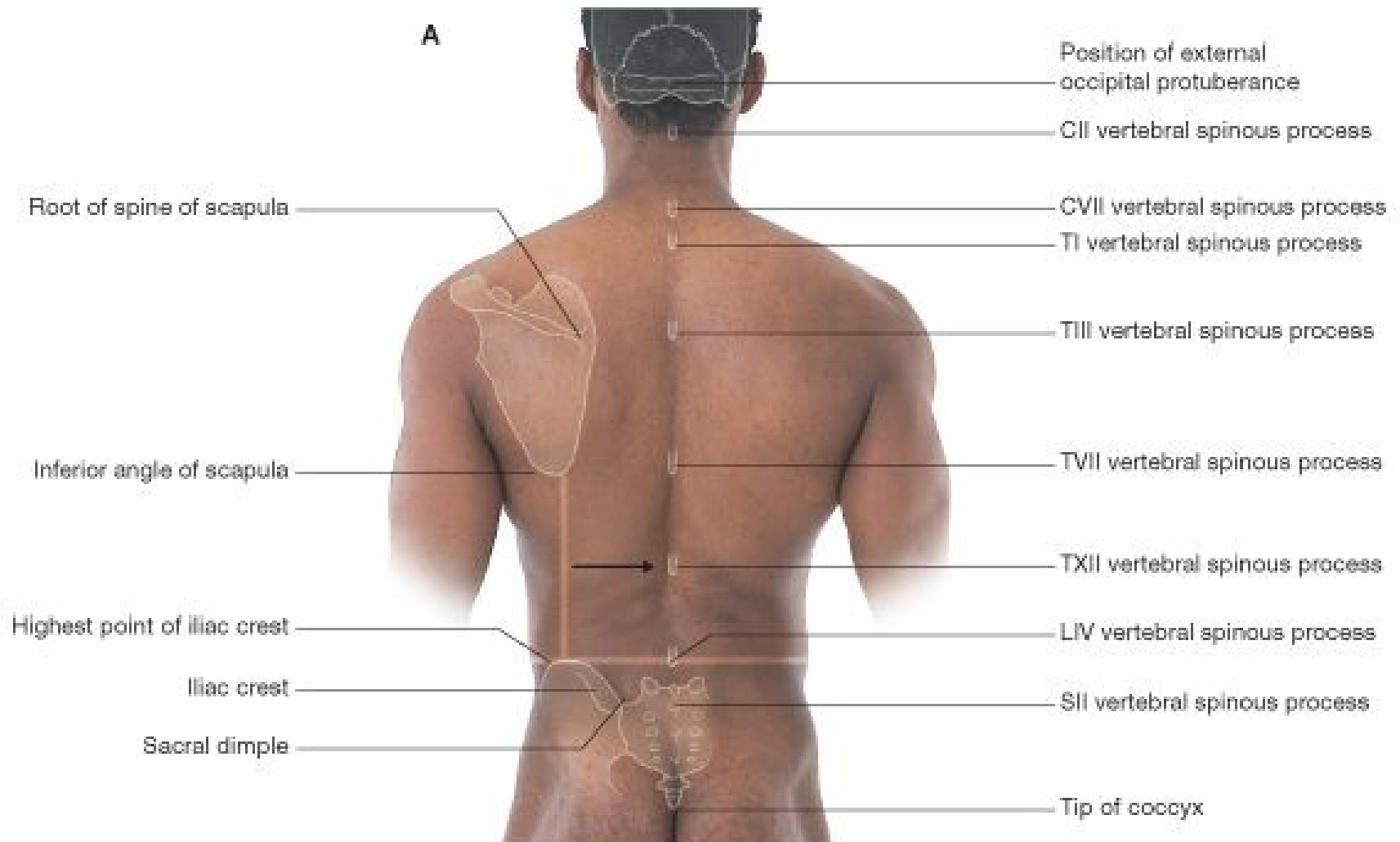

Vasa intercostalia post.
Rr. dorsales nn. spinalium
V. azygos dorsi



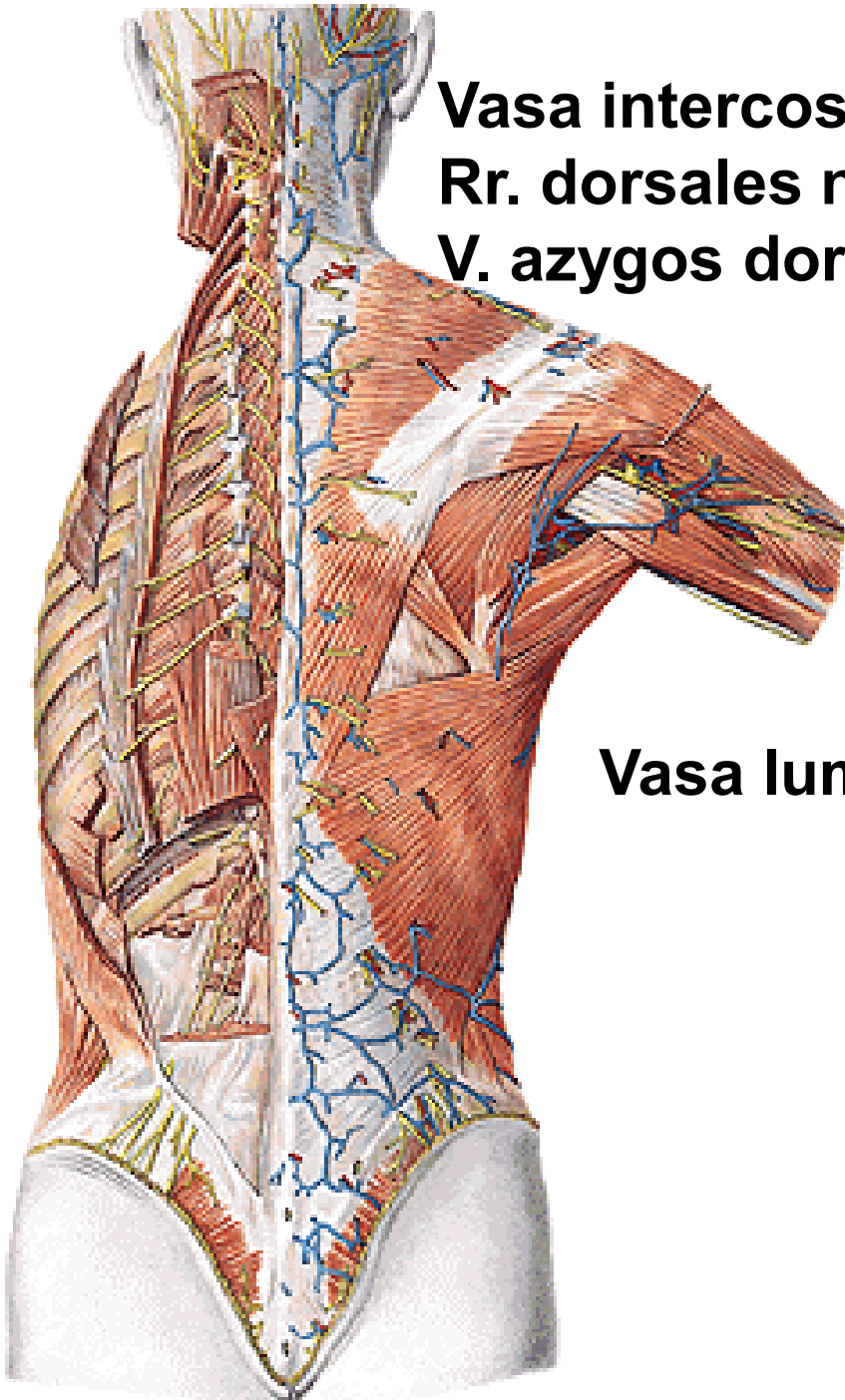

Vasa lumbalia

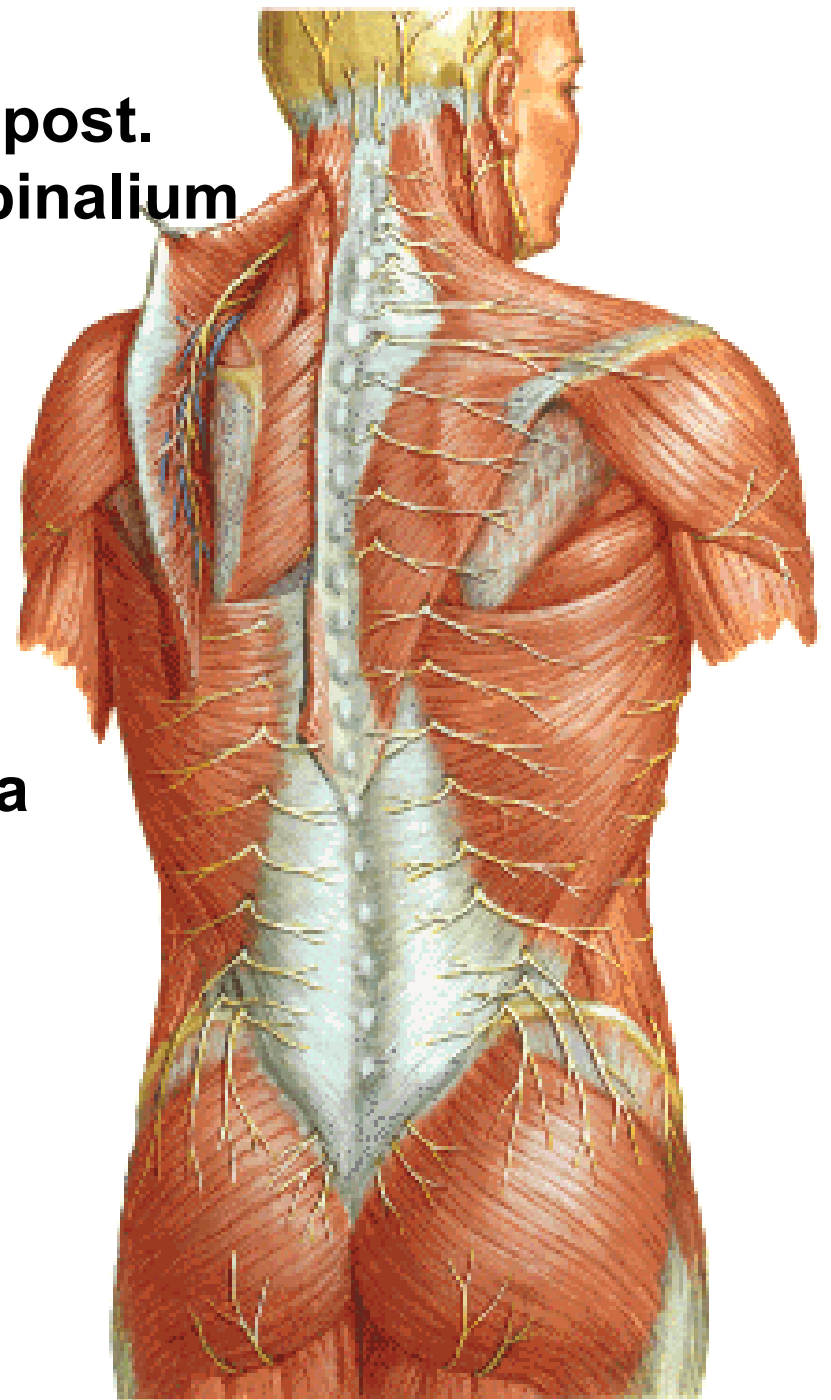

N. spinalis



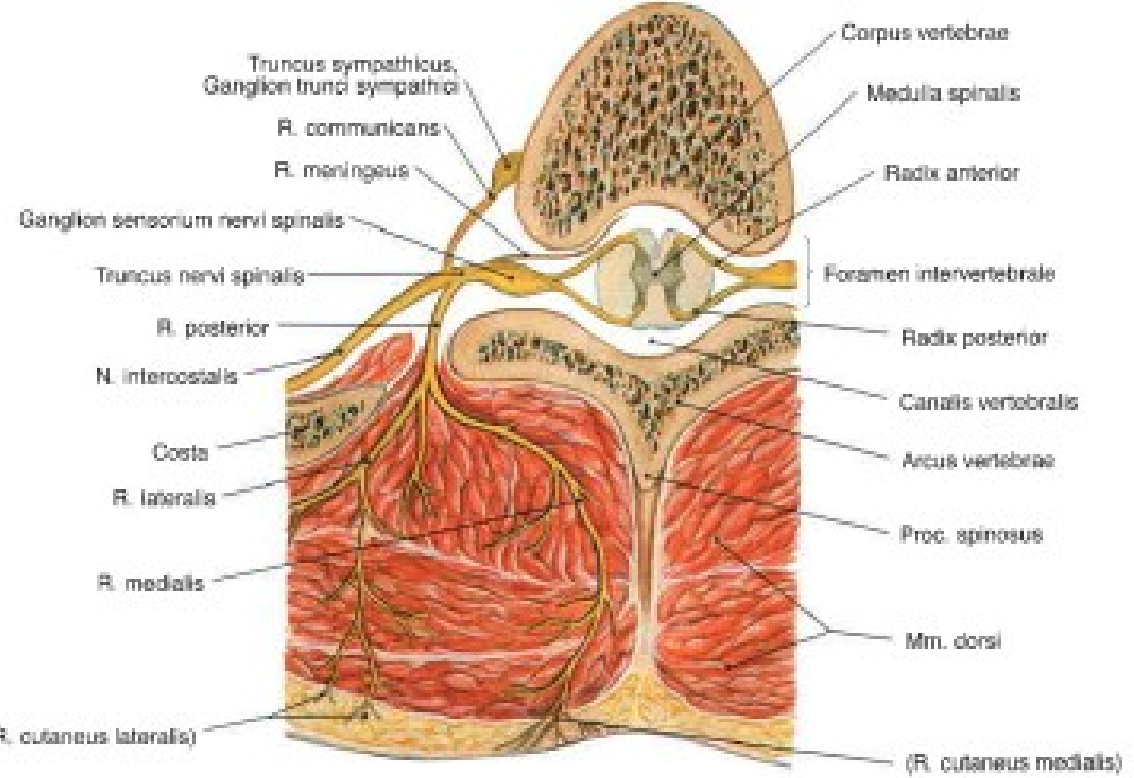

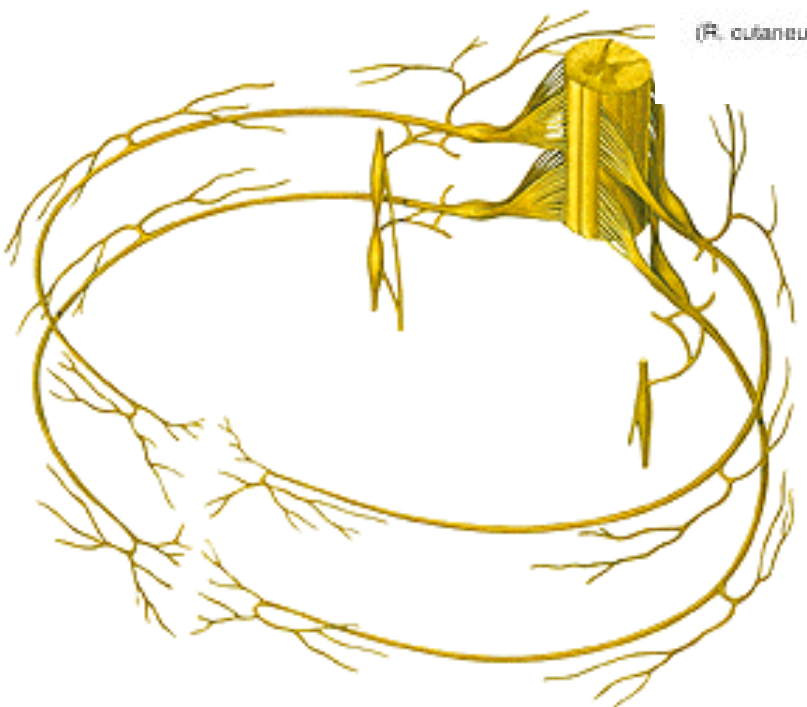

Dermatomes





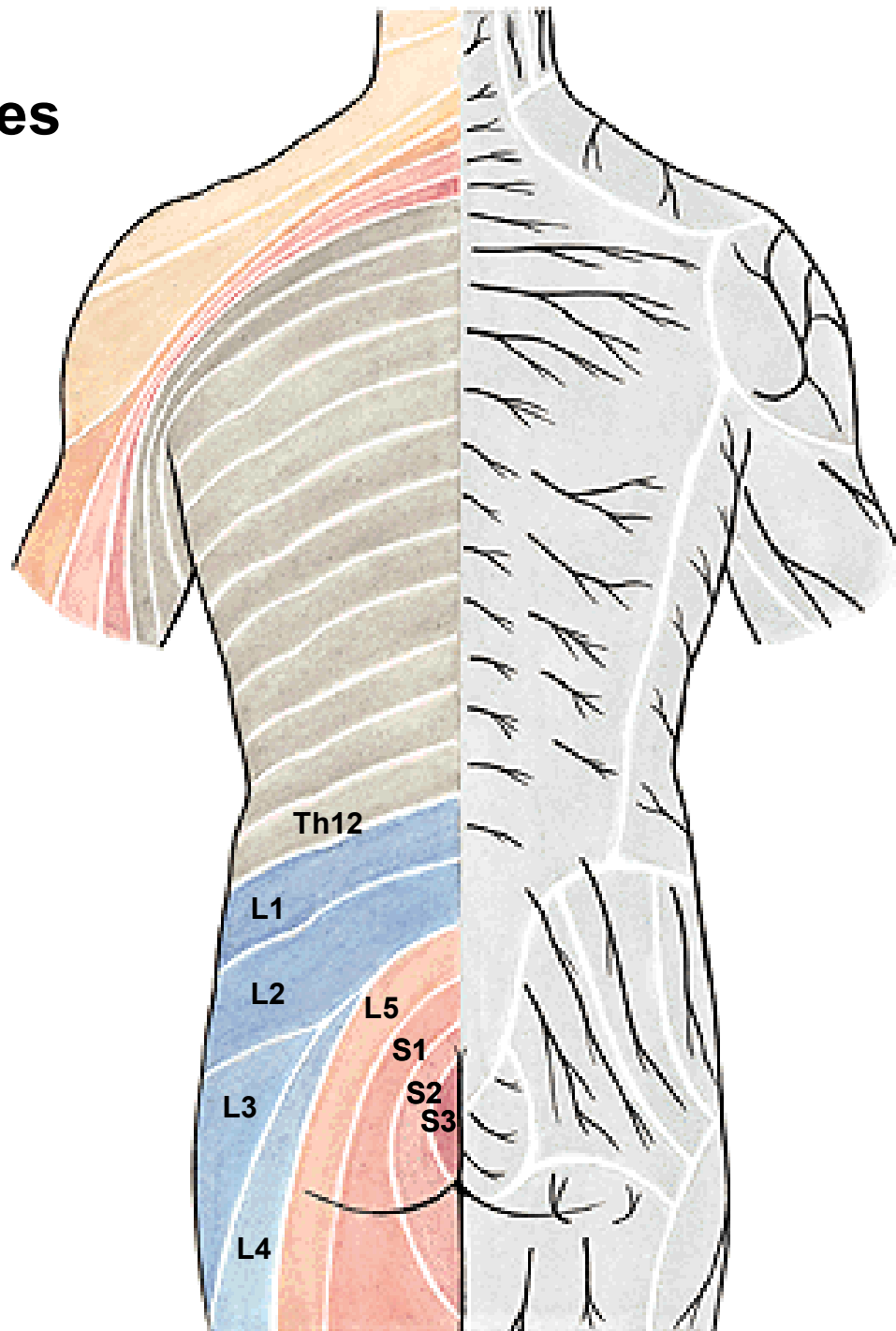

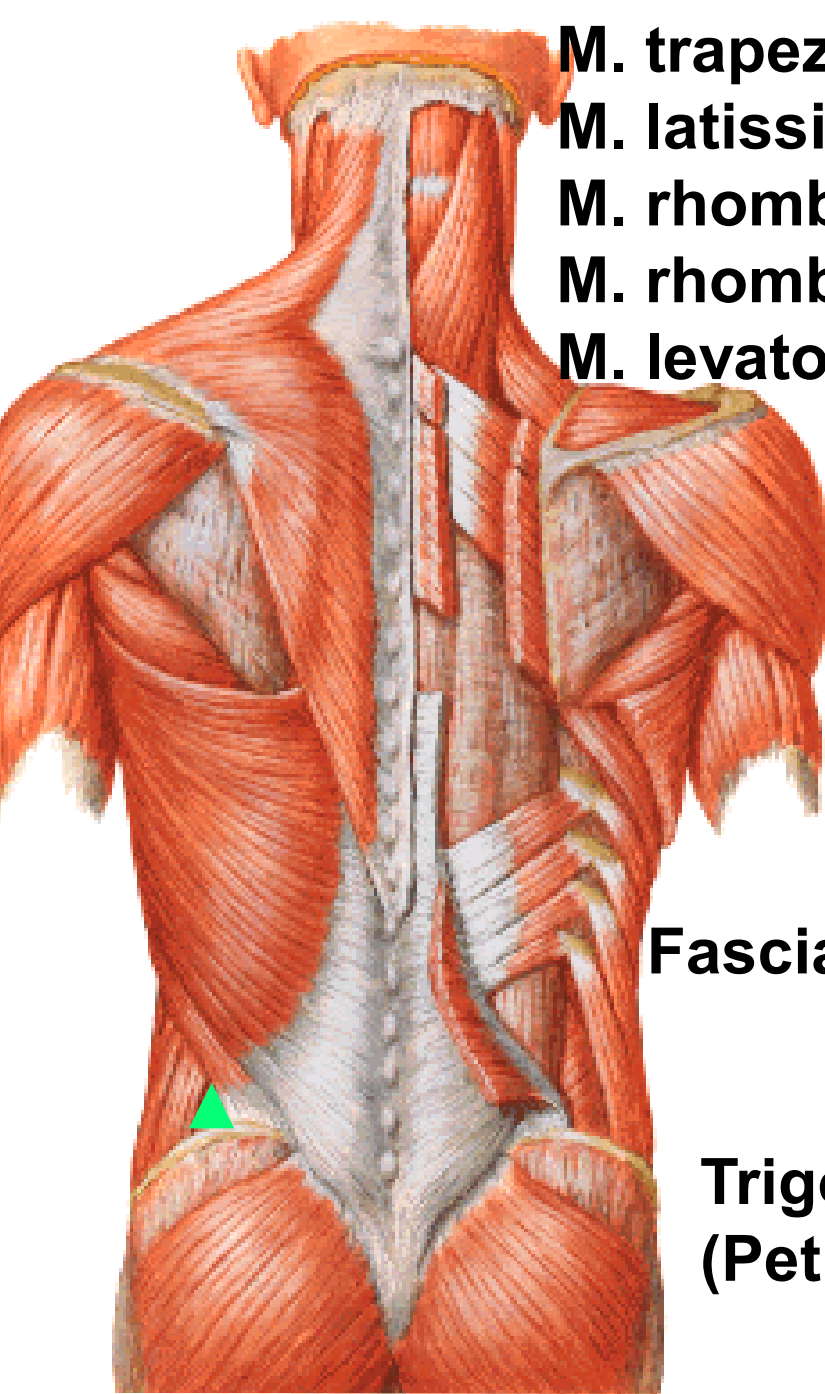

M. trapezius

M. latissimus dorsi

M. rhomboideus major

M. rhomboideus minor

M. levator scapulae

Fascia thoracolumbalis

**Trigonum lumbale
(Petit)**

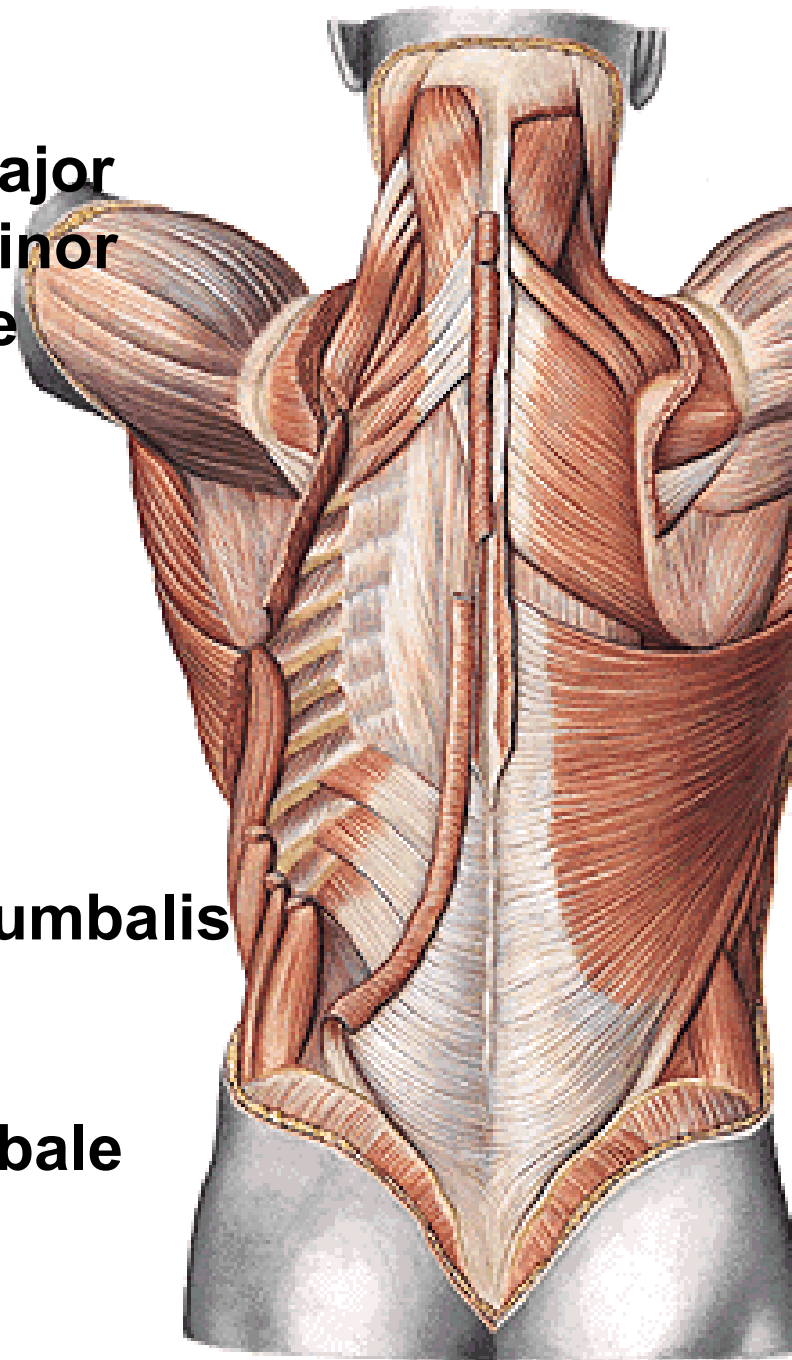

N. accessorius (CN XI)
N. dorsalis scapulae
A. transversa colli
(a. subclavia)



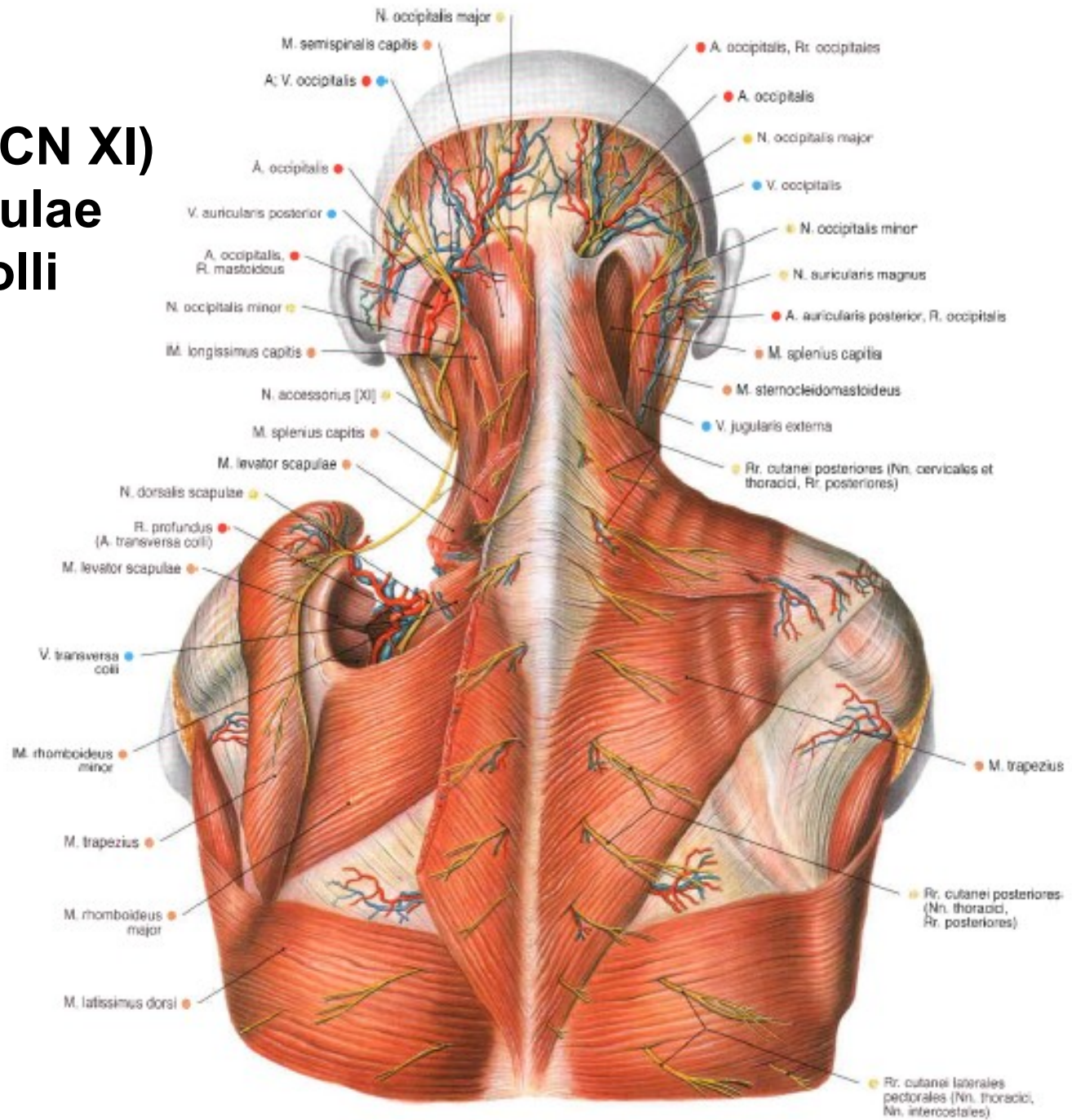

A. thoracodorsalis
(a. subscapularis)
V. thoracodorsalis
N. thoracodorsalis





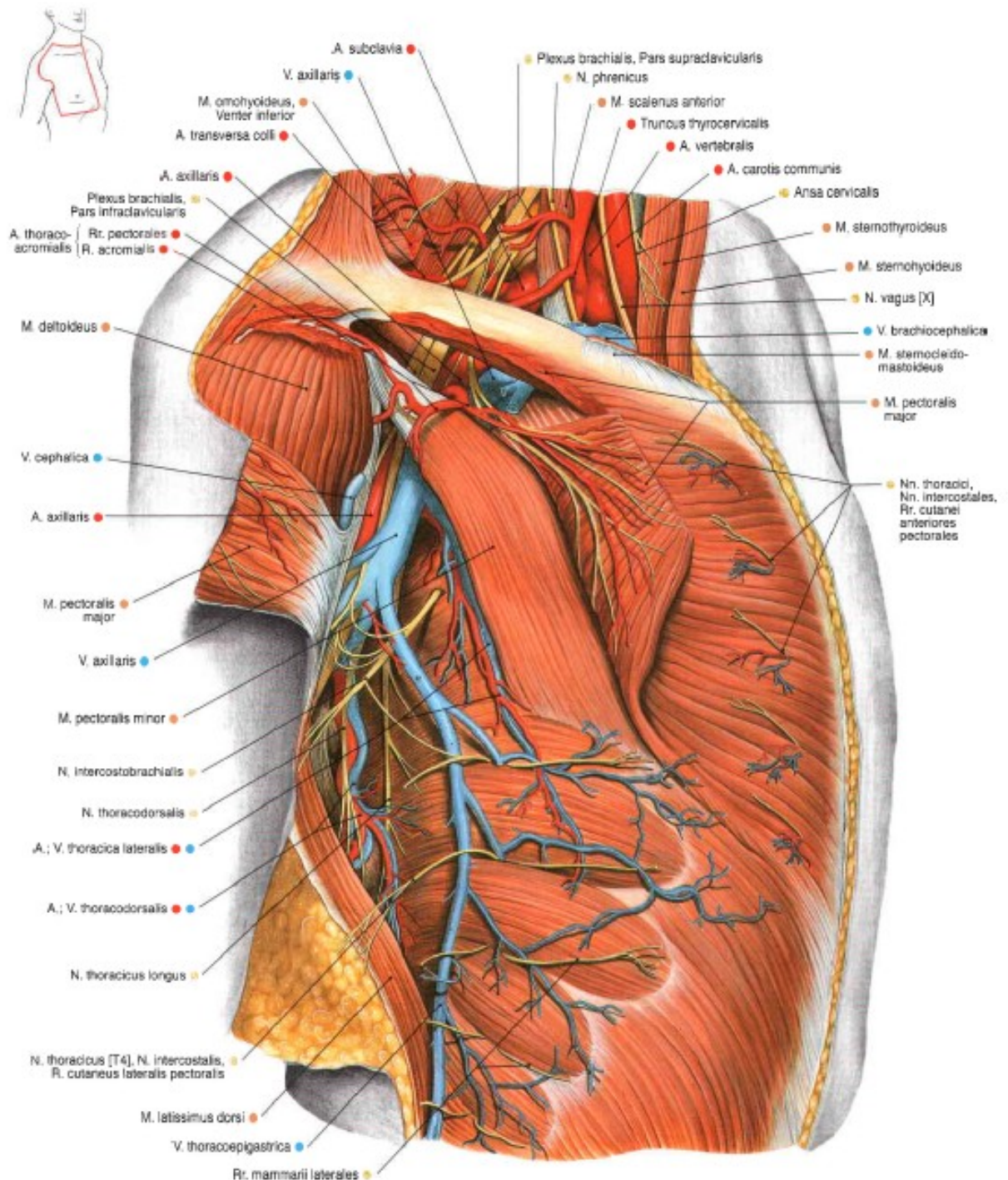

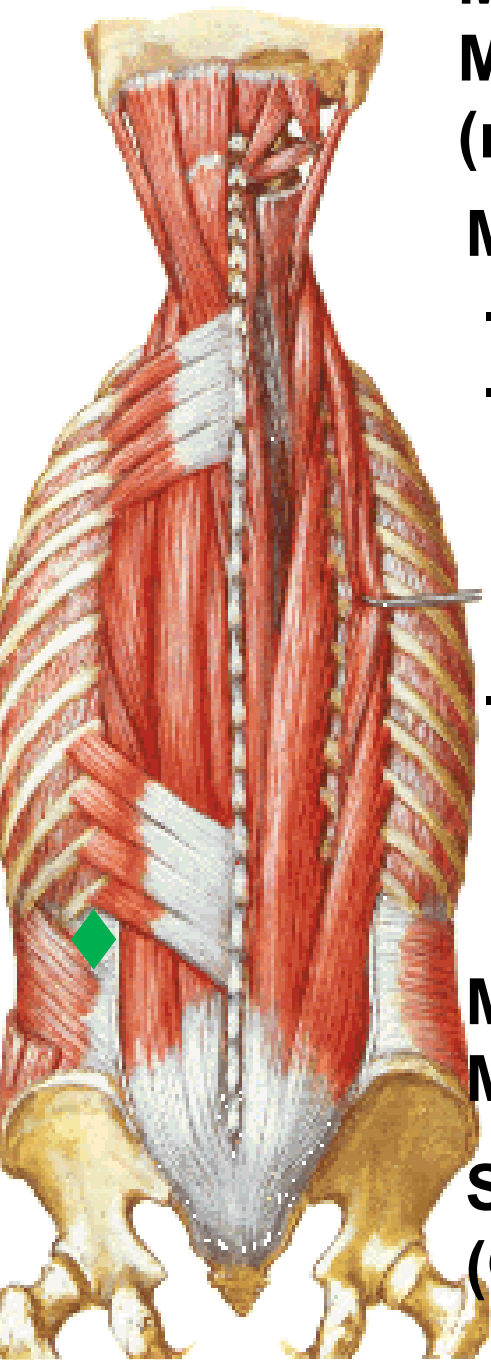

M. serratus post. sup.

M. serratus post. inf.

(nn. intercostales)

M. erector spinae

- **m. spinalis**

- **m. longissimus**

(thoracis

cervicis

capitis)

- **m. iliocostalis**

(lumborum

thoracis

cervicis

M. splenius capitis

M. splenius cervicis

Spatium tendineum lumbale

(Grynfelt, Krause)



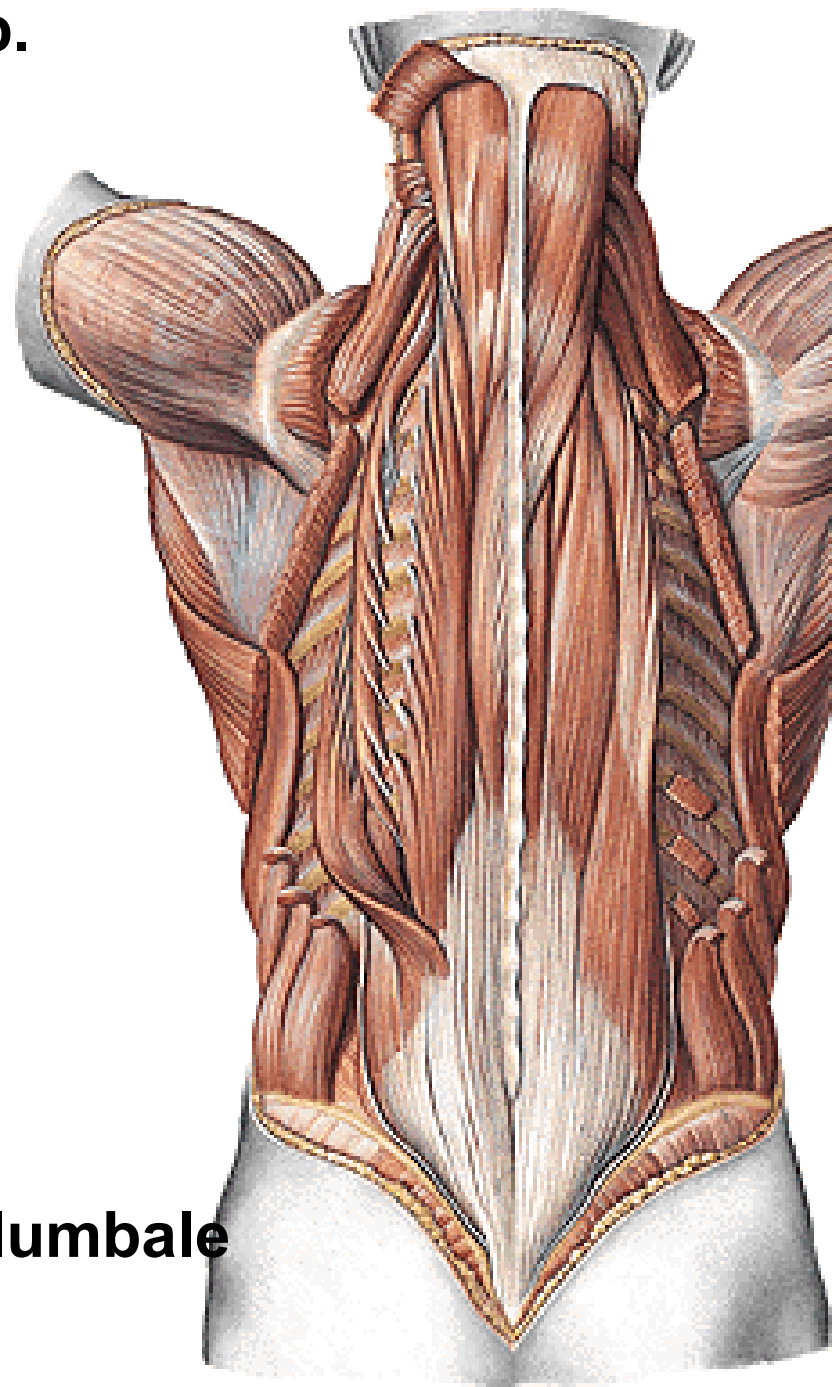

Mm. semispinales
Mm. multifidi
Mm. rotatores



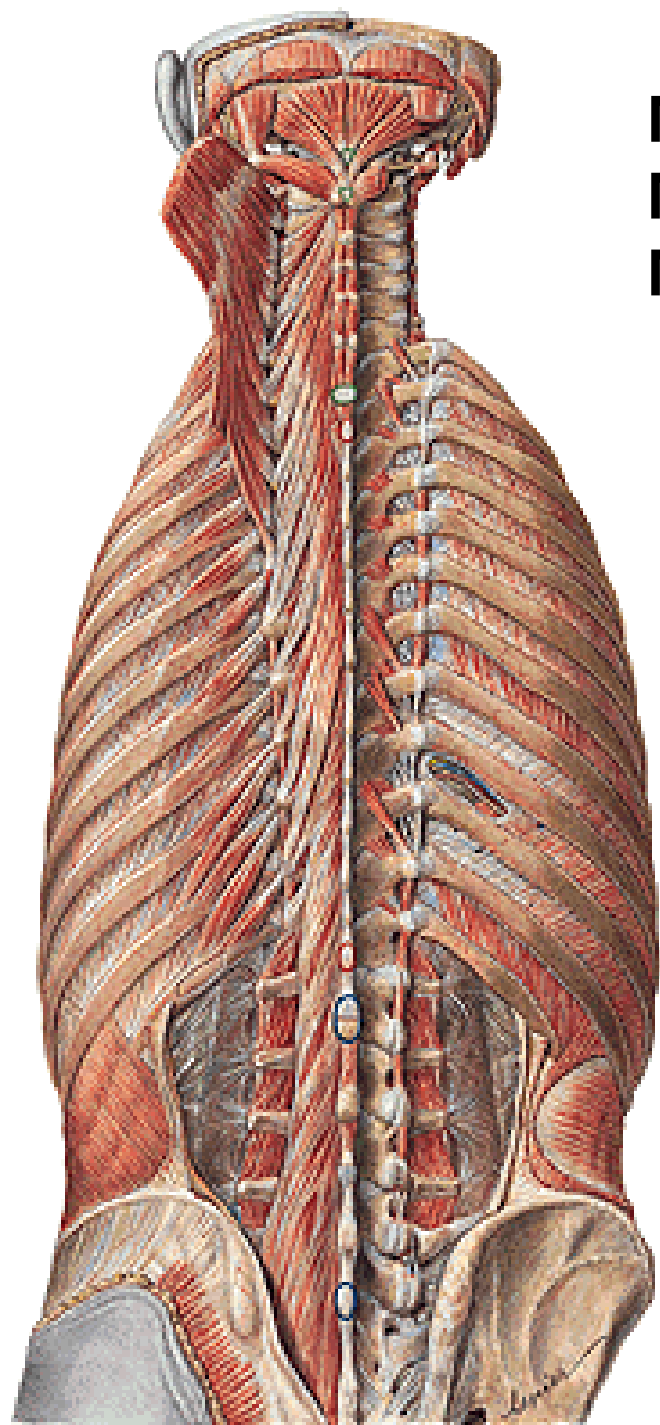

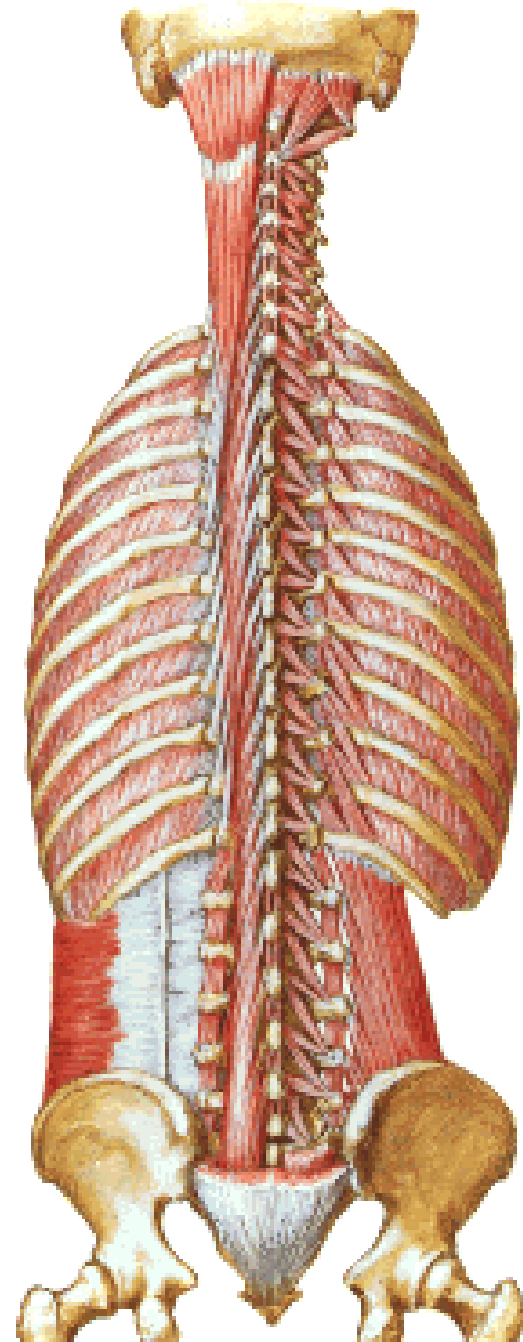

Mm. intertransversarii

Mm. interspinales

Mm. levatores costarum



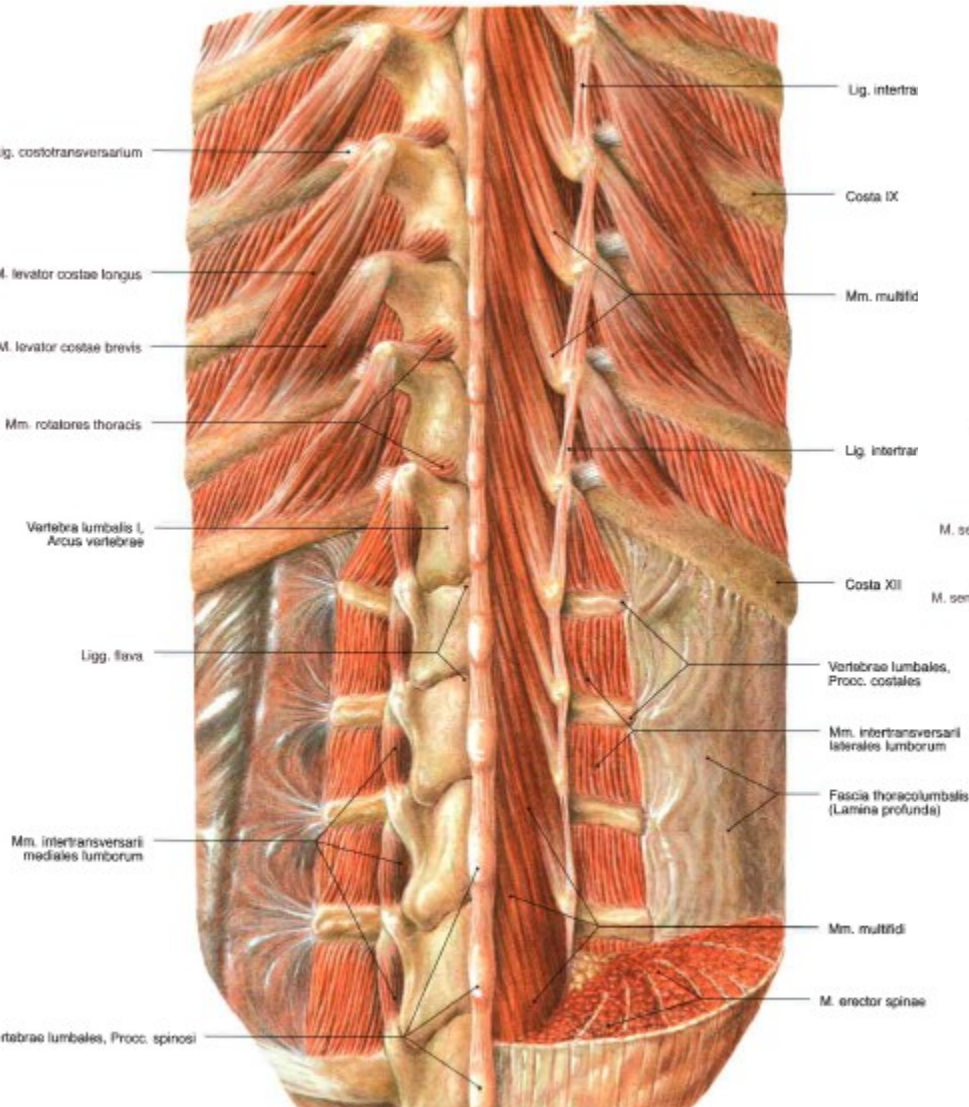

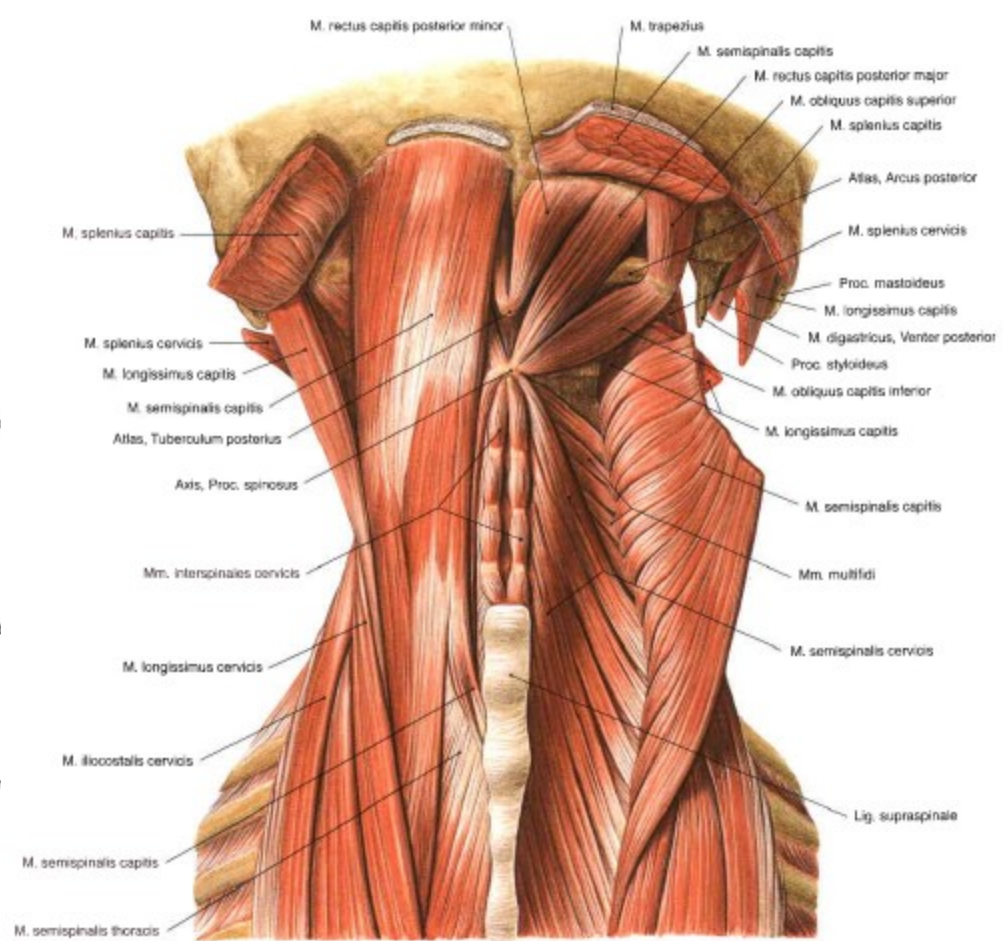

Lig. nuchae

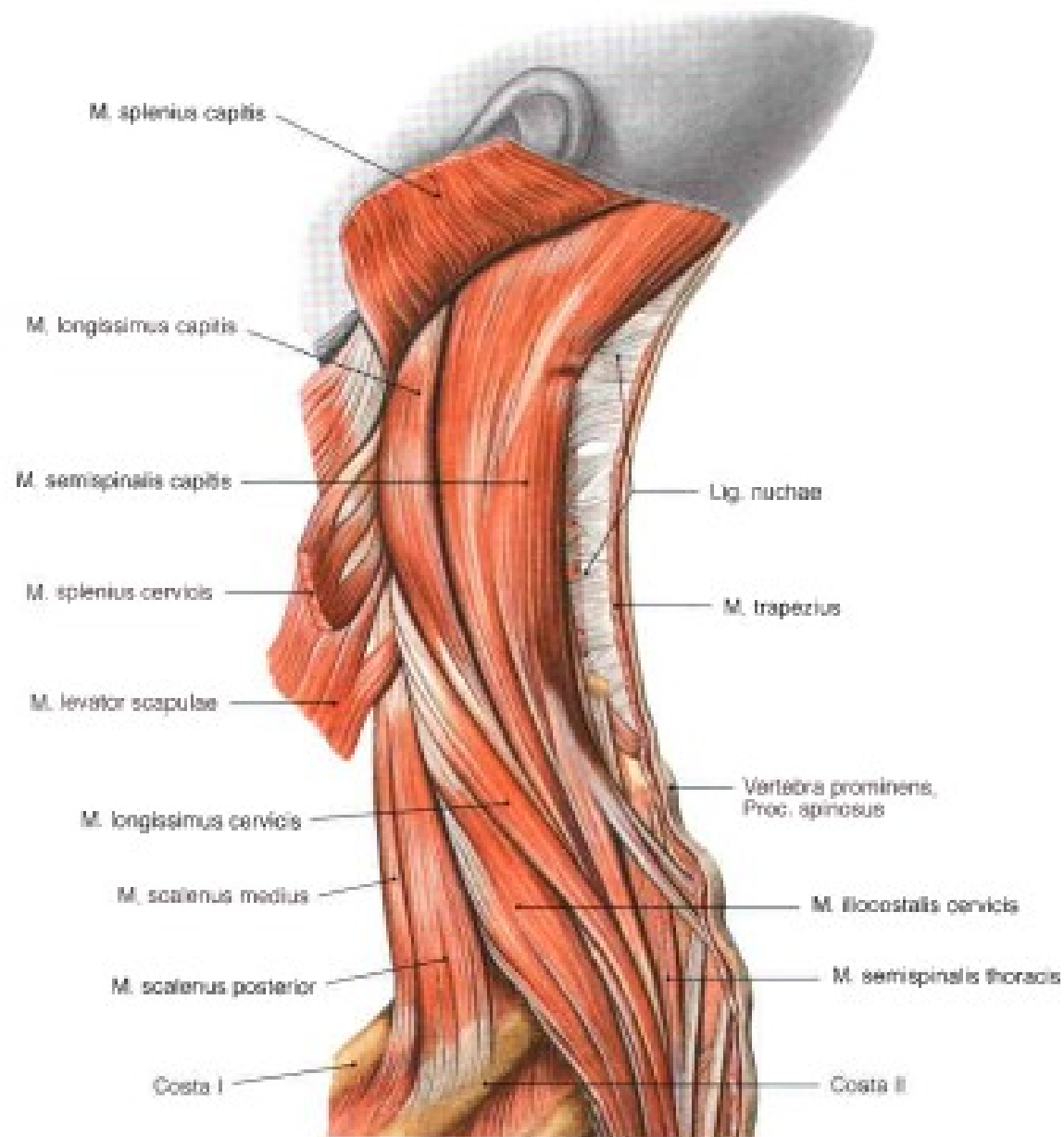

Fascia thoracolumbalis

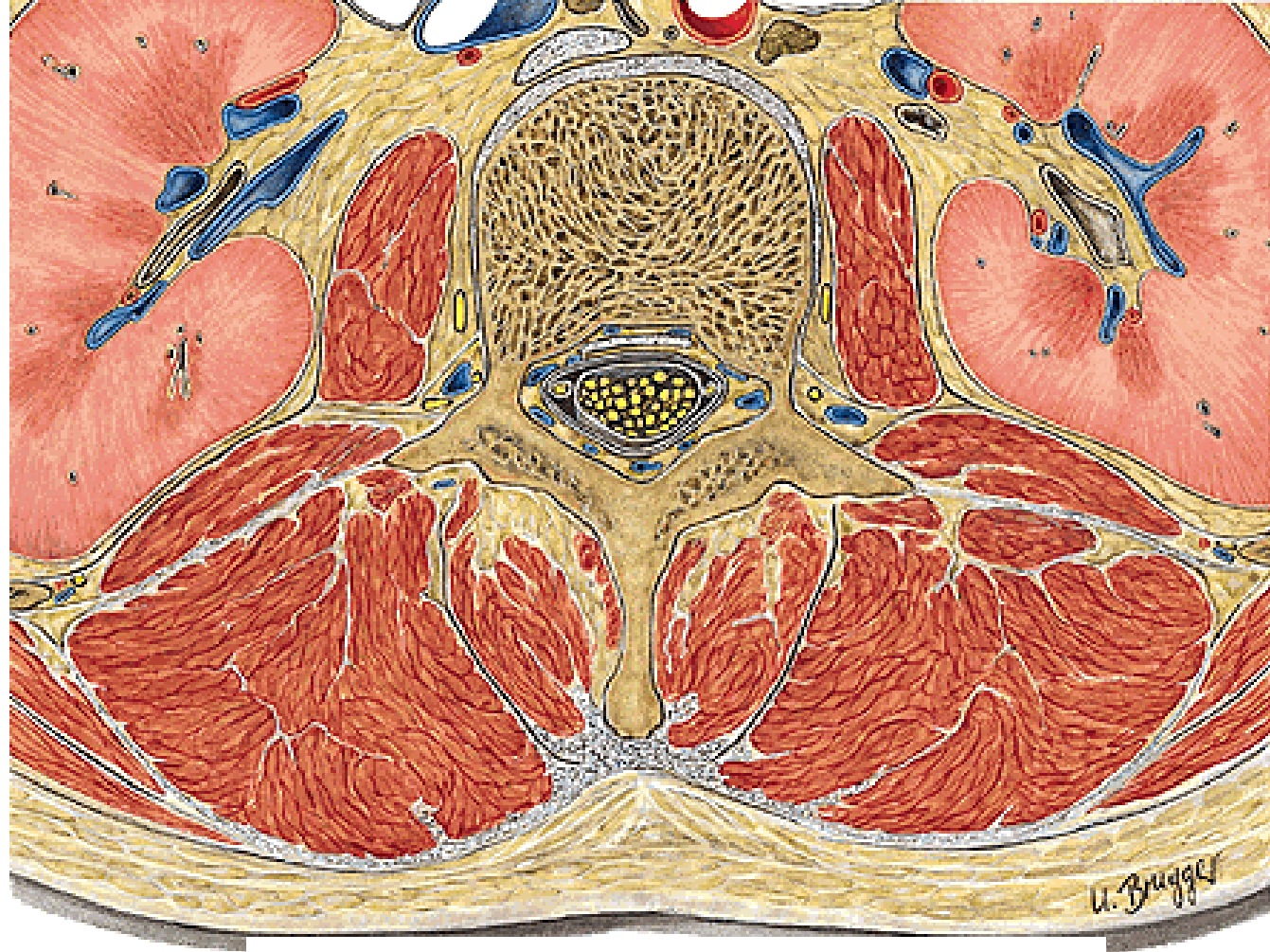

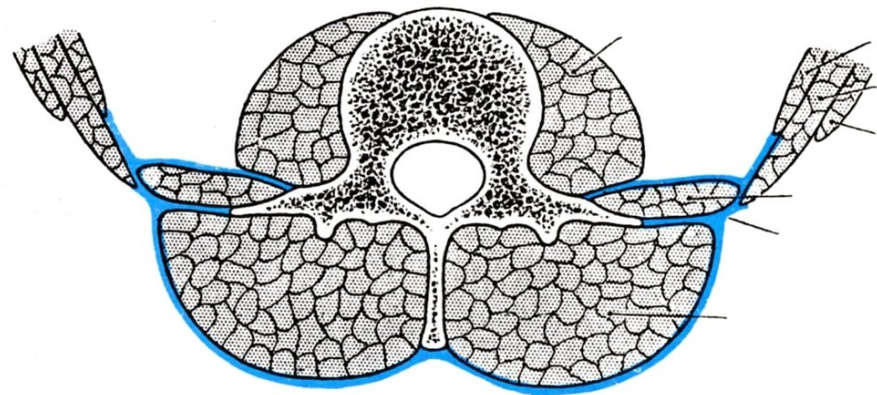

Aponeurosis lumbalis





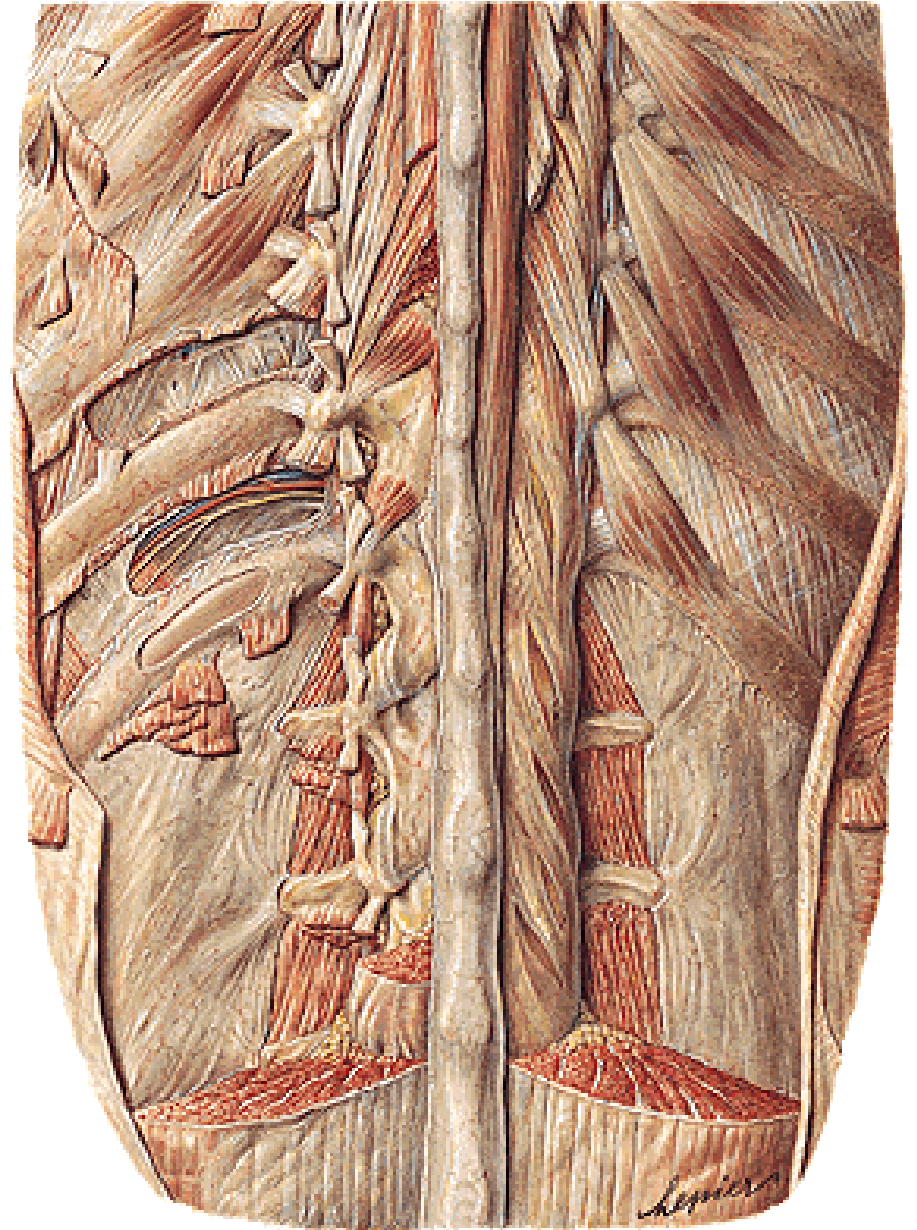

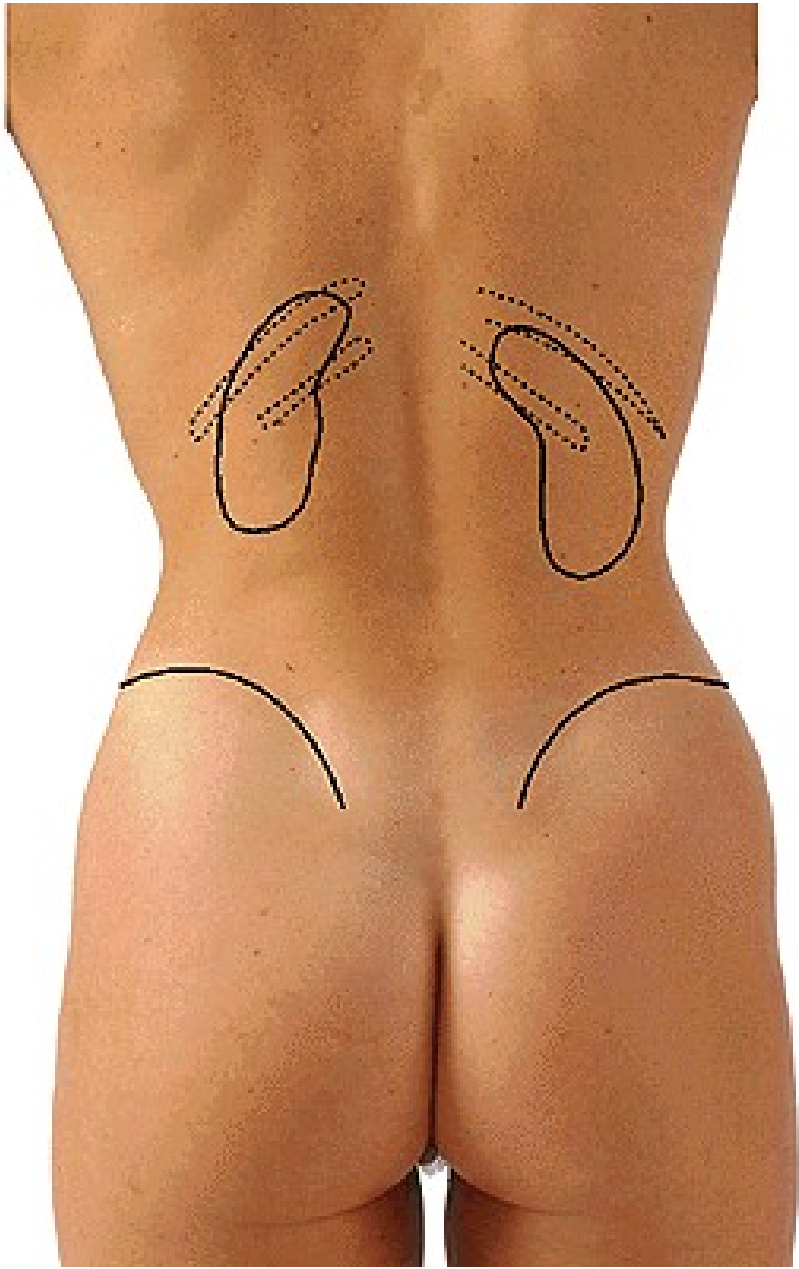

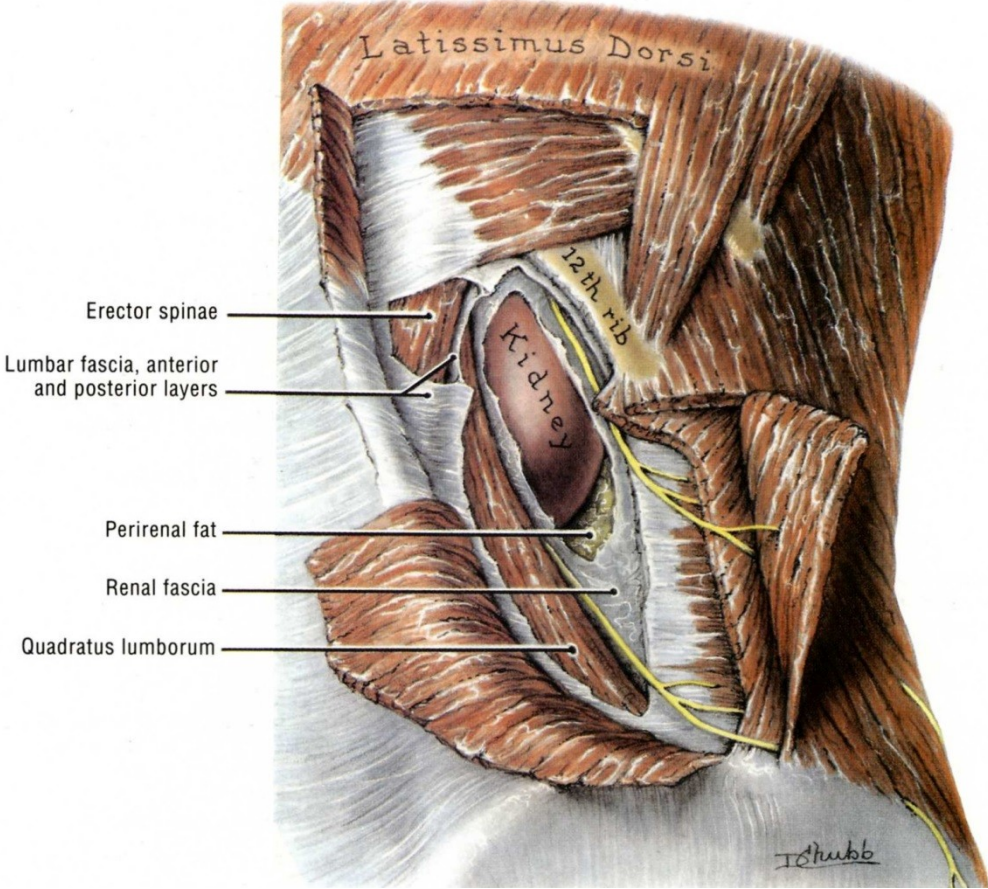

N. occipitalis major
N. occipitalis minor
N. occipitalis tertius
A. et v. occipitalis



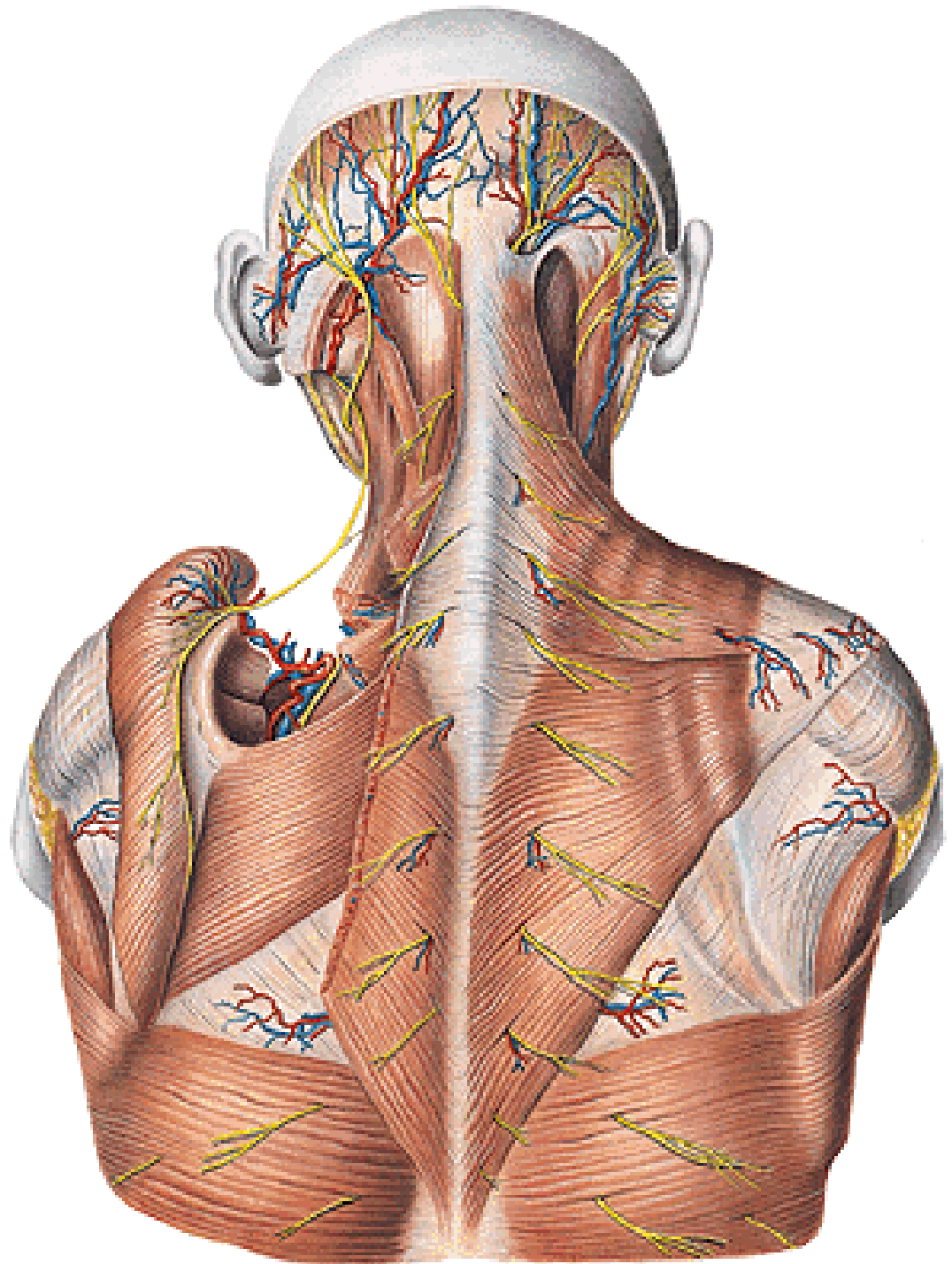

Mm. nuchae profundi

- m. rectus capitis post. major
- m. rectus capitis post. minor
- m. obliquus capitis sup.
- m. obliquus capitis inf.

Trigonum suboccipitale

- n. suboccipitalis
- a. vertebralis
- arcus post. atlantis

Vasa cervicalia prof.





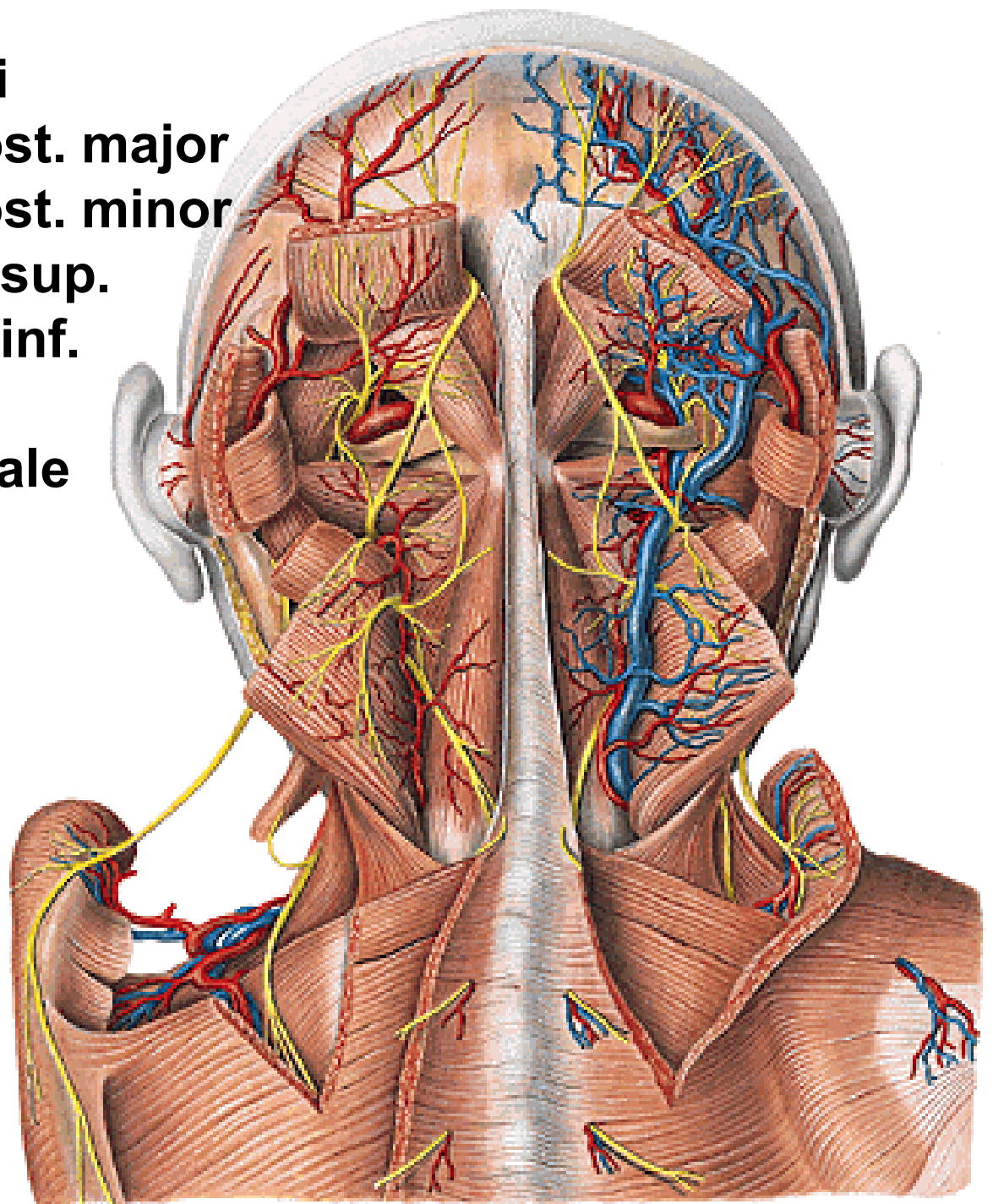

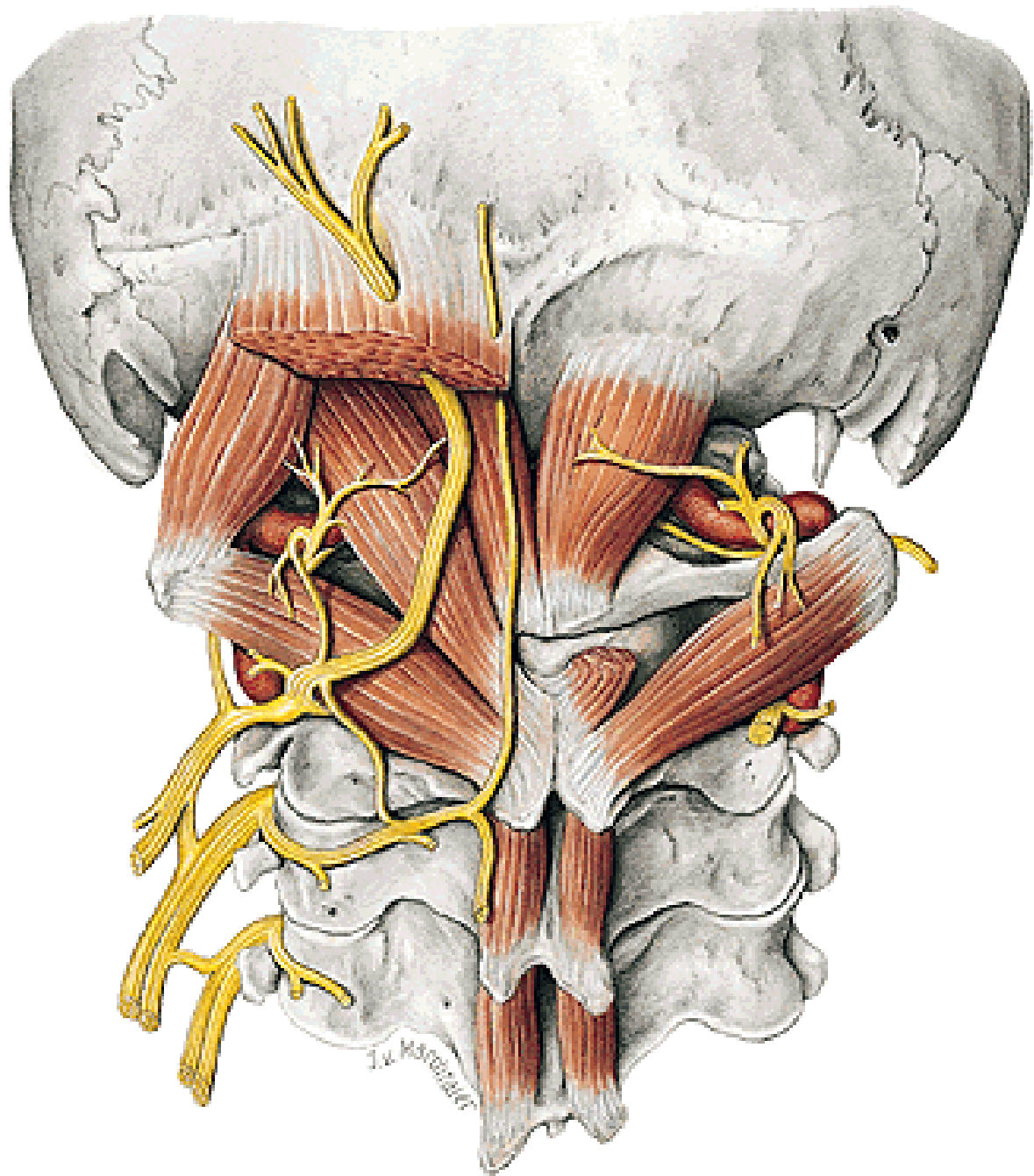

Illustrations and photographs were copied from:
Atlas der Anatomie des Menschen/Sobotta.
Putz,R., und Pabst,R. 20. Auflage. München:
Urban & Schwarzenberg, 1993
Netter: Interactive Atlas of Human Anatomy.
Windows Version 2.0