Male reproductive system

Aleš Hampl

Key components & Gross anatomy

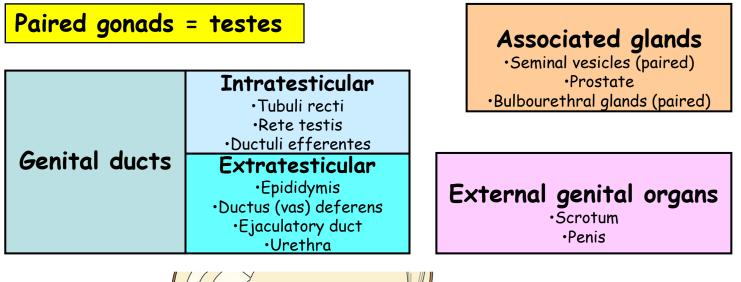

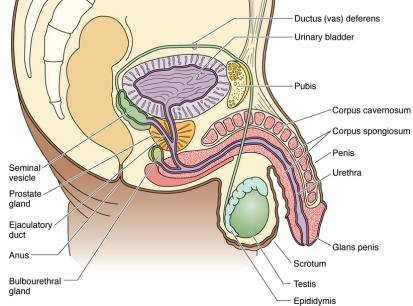

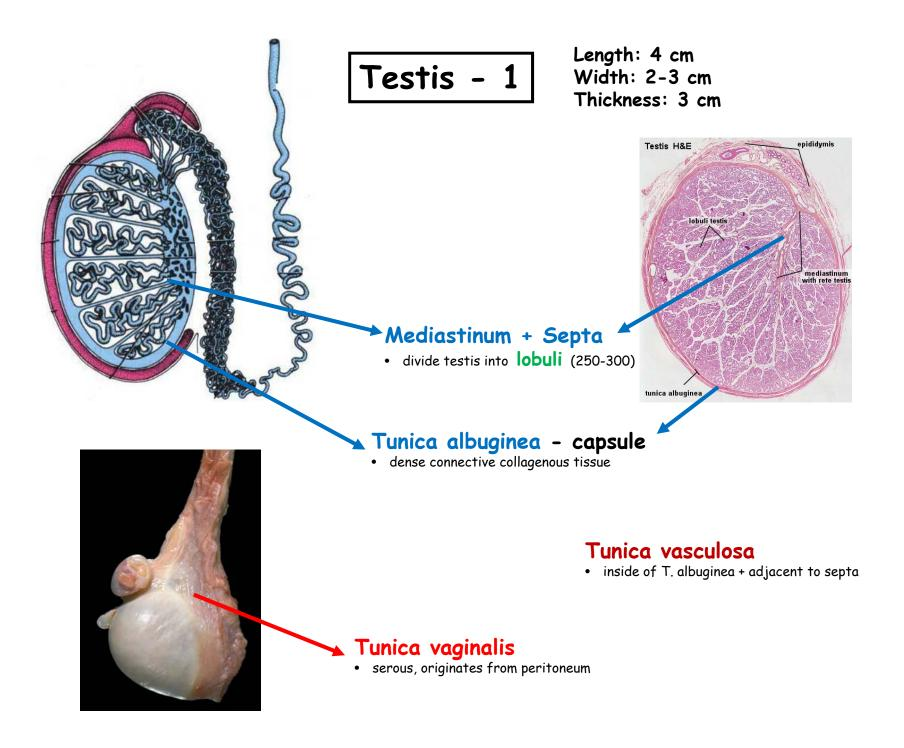

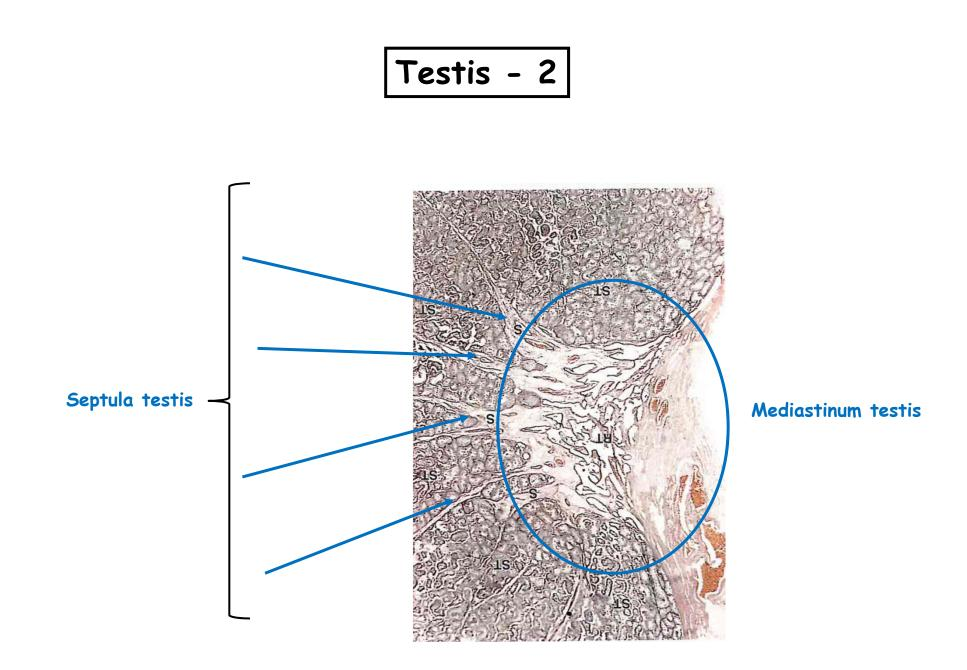

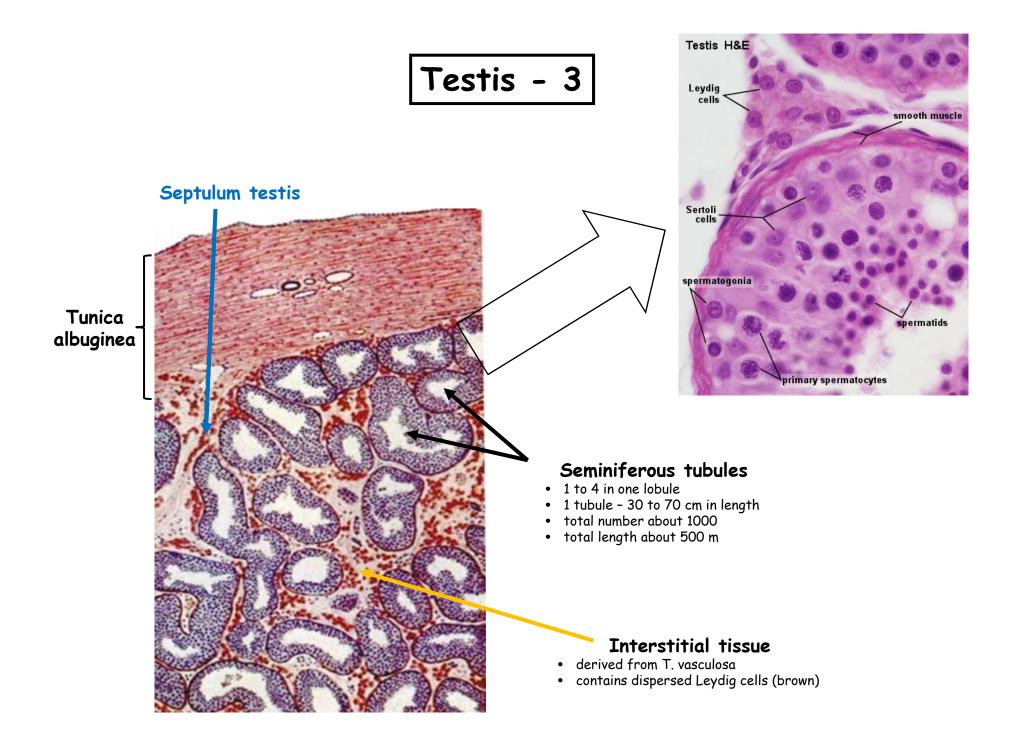

Testis - 4 - continuation of seminiferous tubuli

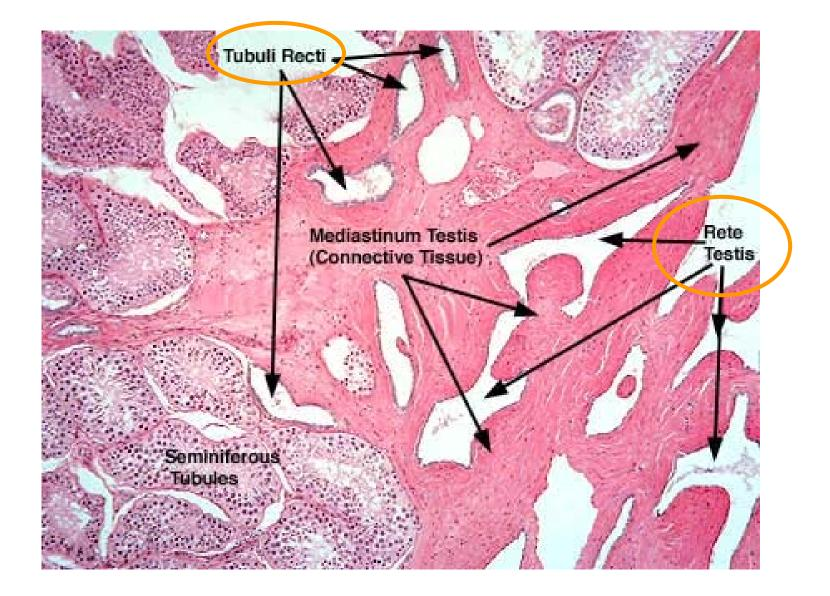

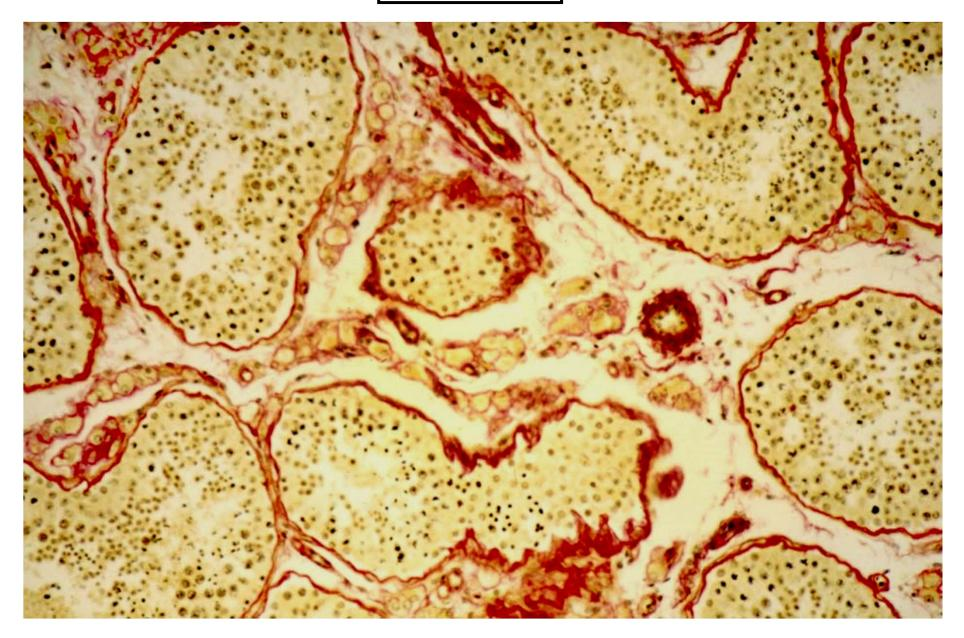

Testis - 6 - interstitium - Leydig cells

Interstitium

- loose connective tissue
- fenestrated capillaries + lymphatics + nerves
- mast cells + macrophages + Lyedig cells

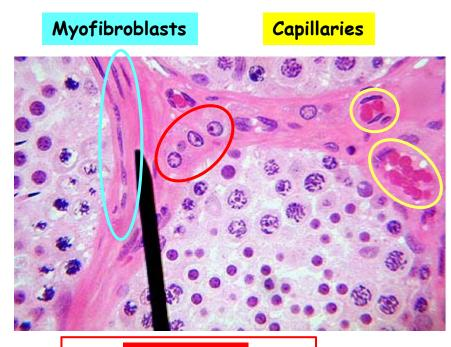

Leydig cells

- round shaped
- large centrally located nuclei
- eosinophilic cytoplasm
- lipid droplets
- testosterone synthesis

Testis - 7 - interstitium - Leydig cells

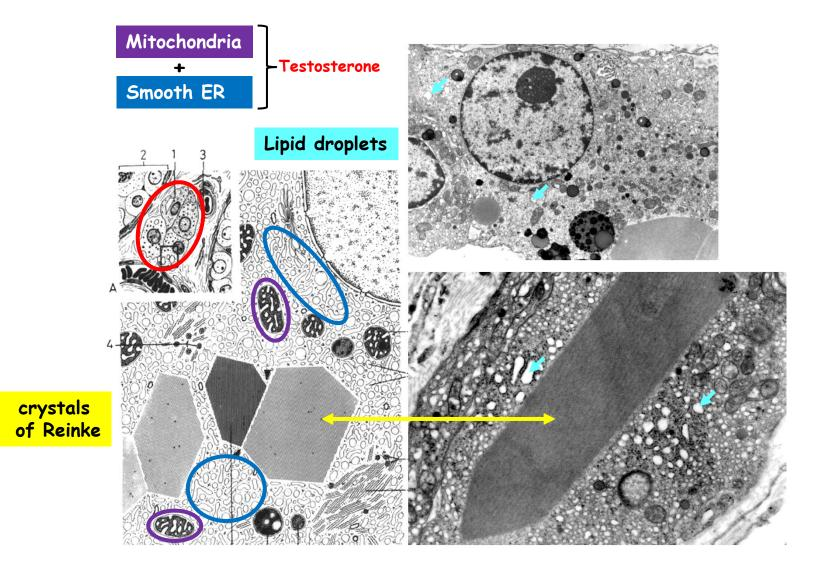

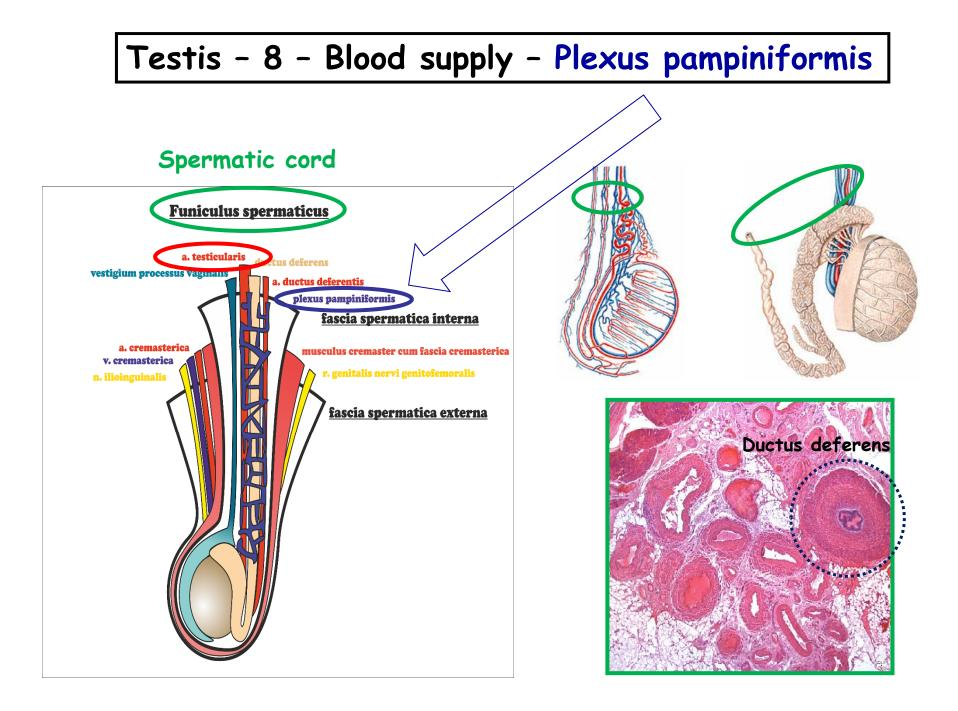

Testis – 9 – Seminiferous / Germinal epithelium

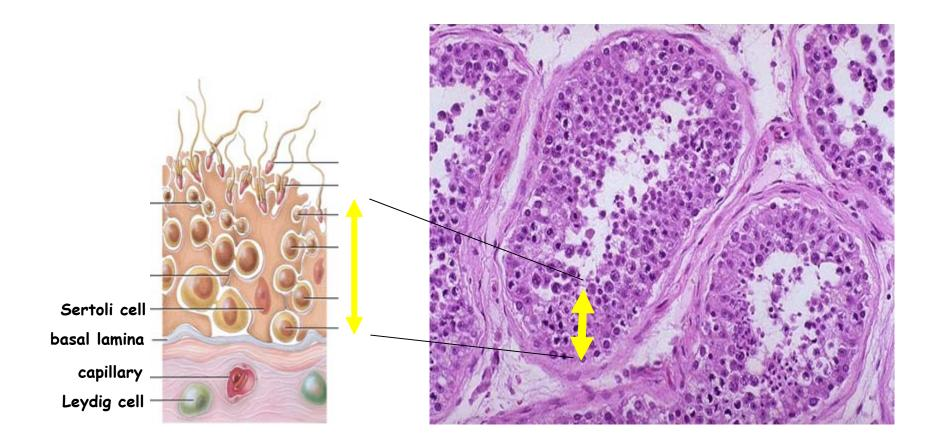

Testis – 10 – <mark>Sertoli cells</mark>

Morphology:

- tall, collumnar
- highly folded membranes, undistingushable boundaries
- hosts 30 to 50 germ cells
- abundant SER, minimal RER
- numerous mitochondria + well developed Golgi
- abundant cytoskeletal elements
- occluding (zonulae occludentes) + gap junctions

Function:

- support physical + nutritional
- blood-testis barrier
- phagocytosis
- secretion of sperm transporting fluid + fructose
- endocrine: anti-Mullerian hormone + inhibin + androgen-binding protein

adluminal compartment

basal compartment

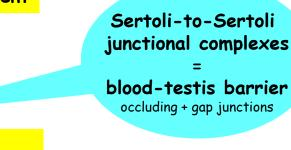

Testis – 11 – Sertoli cells – Junctional complexes

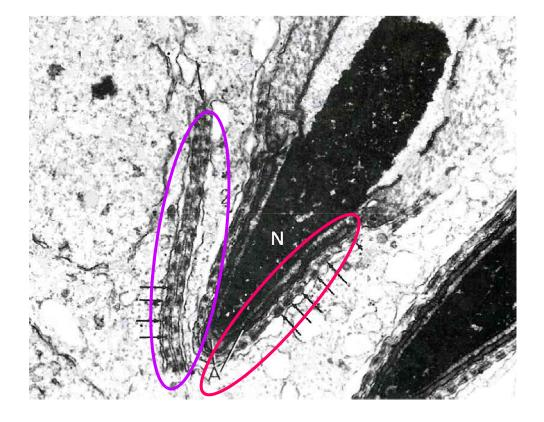

Sertoli-to-Sertoli Sertoli-to-Spermatid

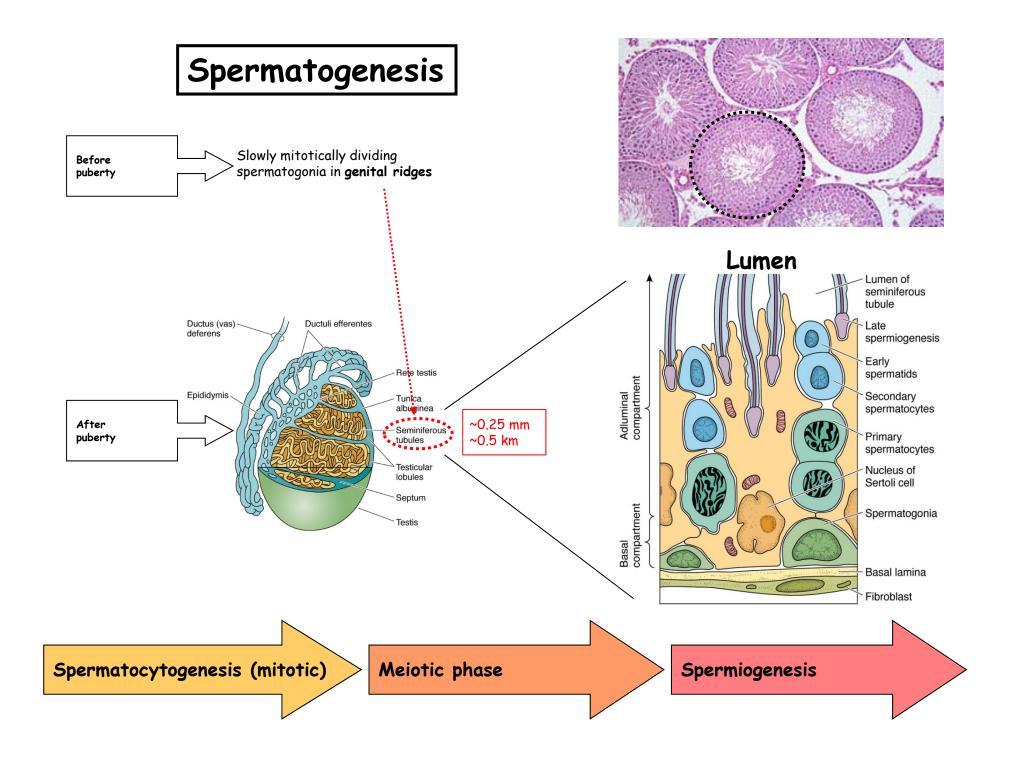

Spermatogenesis

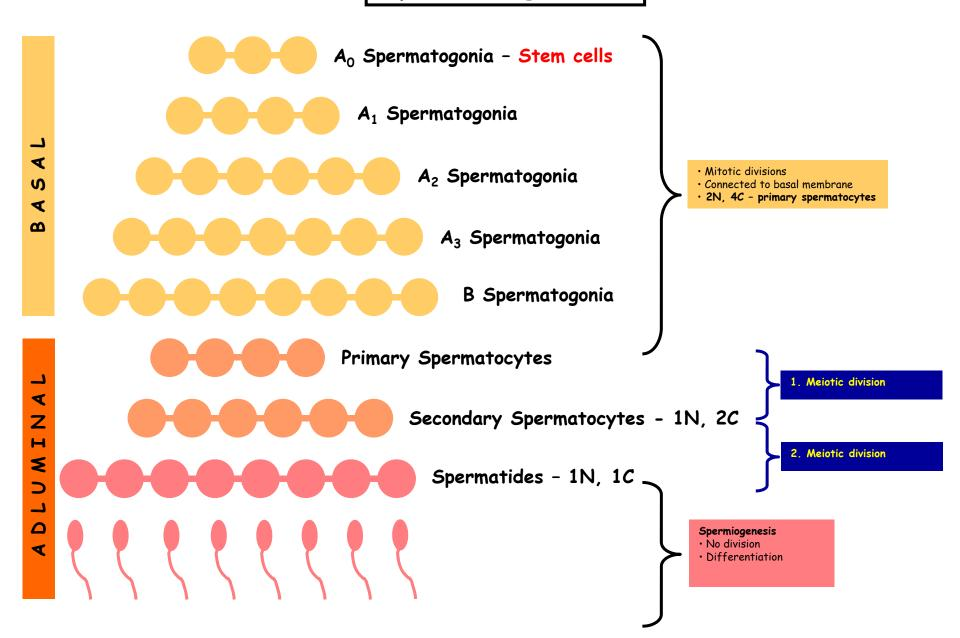

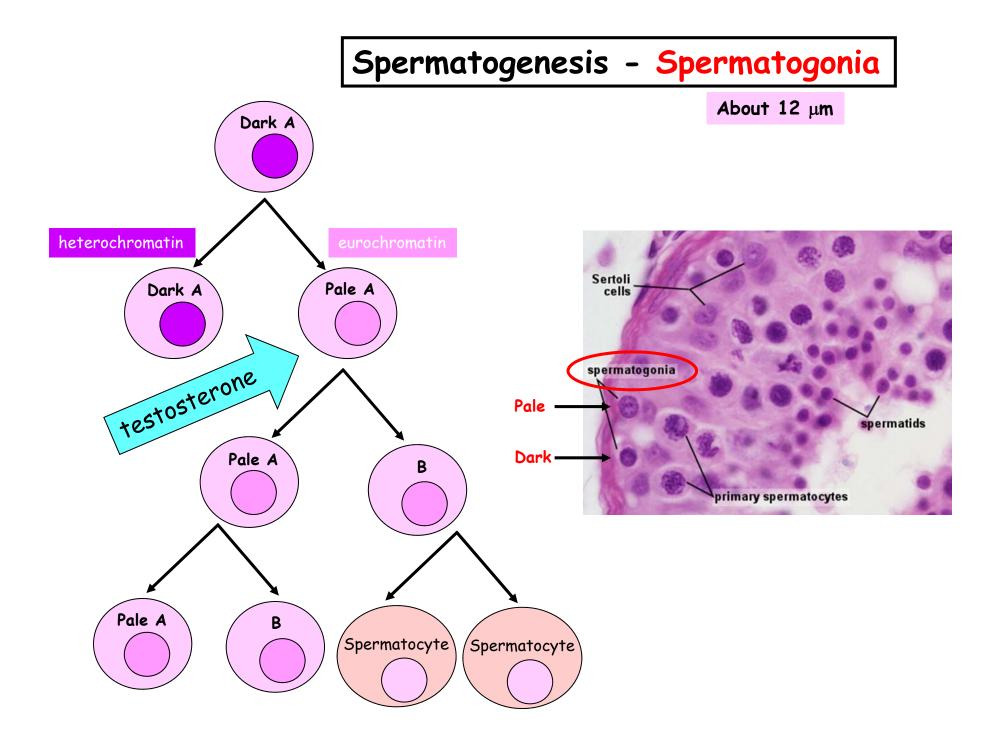

Spermatogenesis - Spermatocytes

Primary spermatocytes

- largest germ cells (16 μ m)
- at various stages of Mei 1 (~24 days)
- from basal to adluminal compartment
- occlusion junctions with Sertoli cells

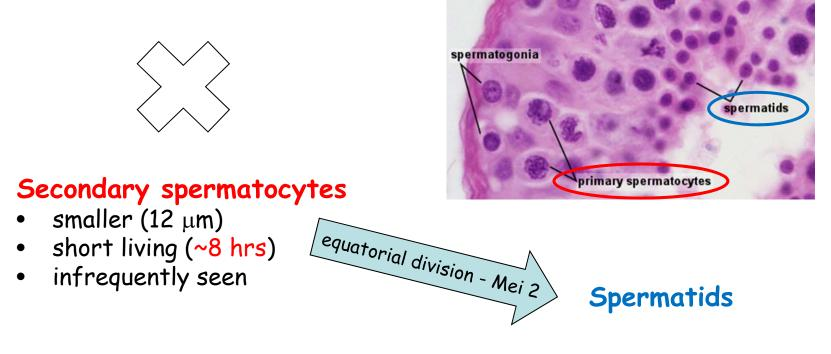

Sertoli

cells

Spermatogenesis - Spermatocytes

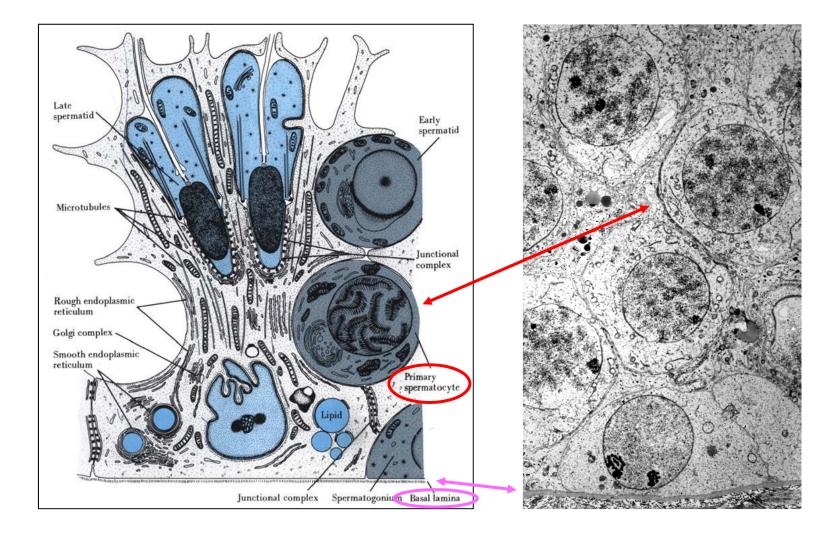

Spermatogenesis – Cytoplasmic bridges

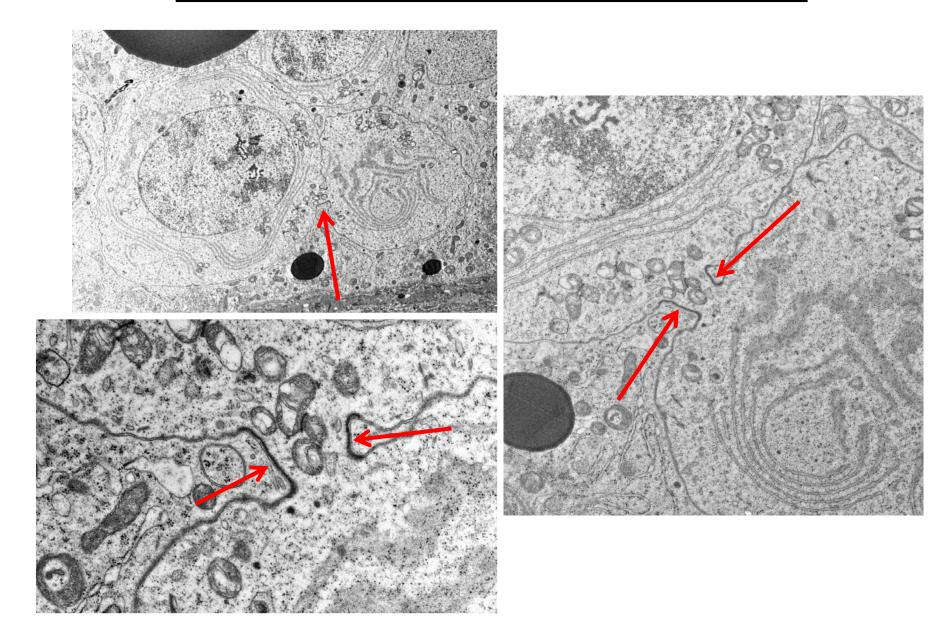

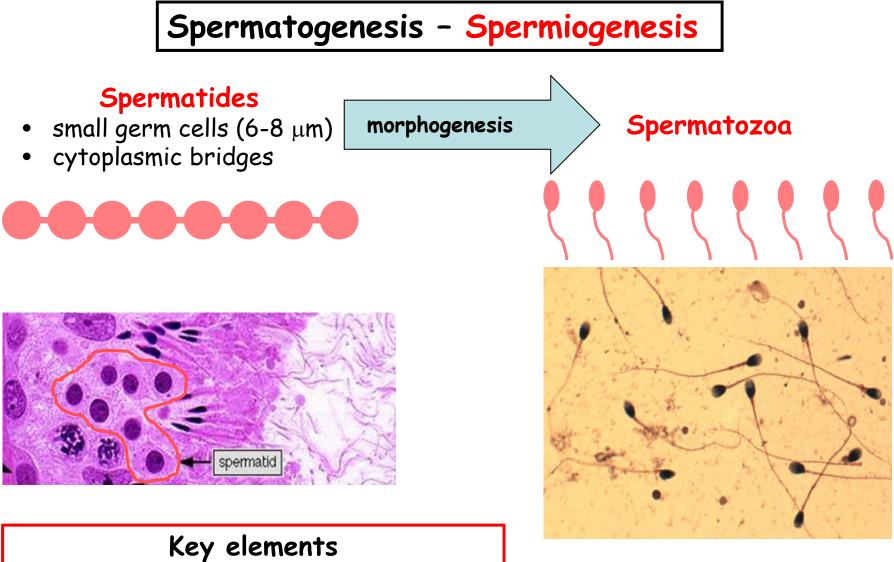

- 1. Formation of acrosome
- 2. Development of flagellum
- 3. Chromatin condensation + shaping the nucleus
- 4. Reduction of cytoplasm

Spermatogenesis - Spermiogenesis

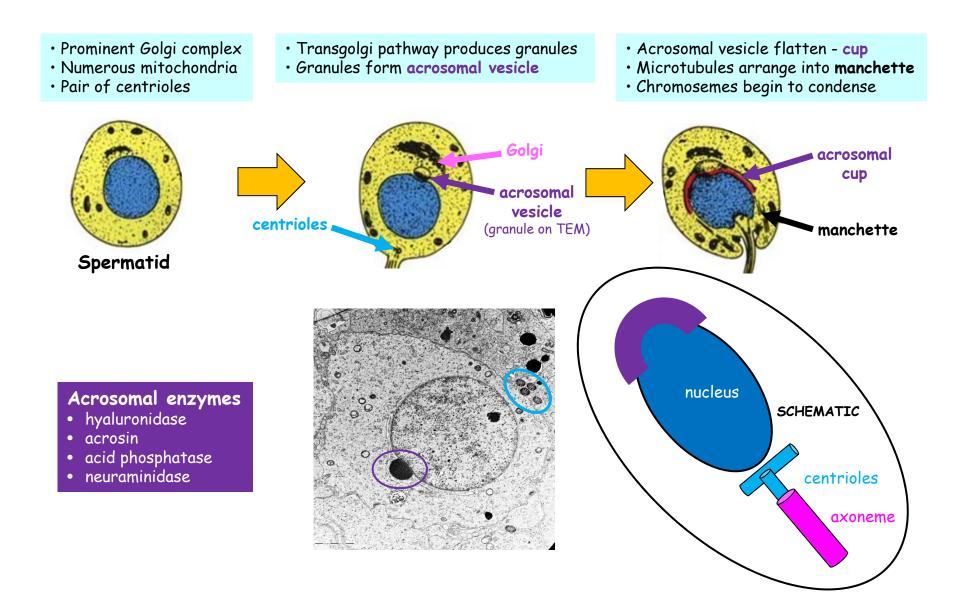

Spermatogenesis - Spermiogenesis

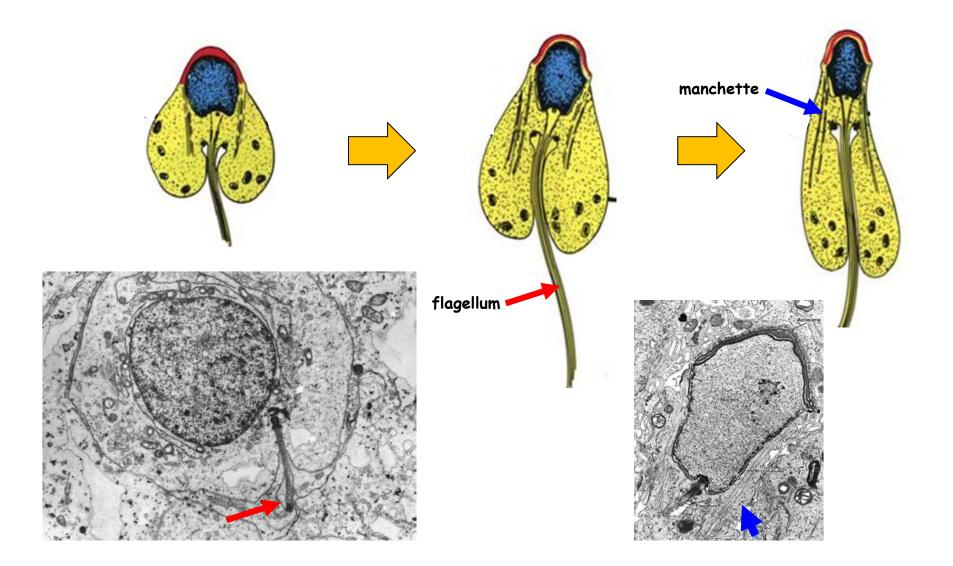

Spermatogenesis - Spermiogenesis

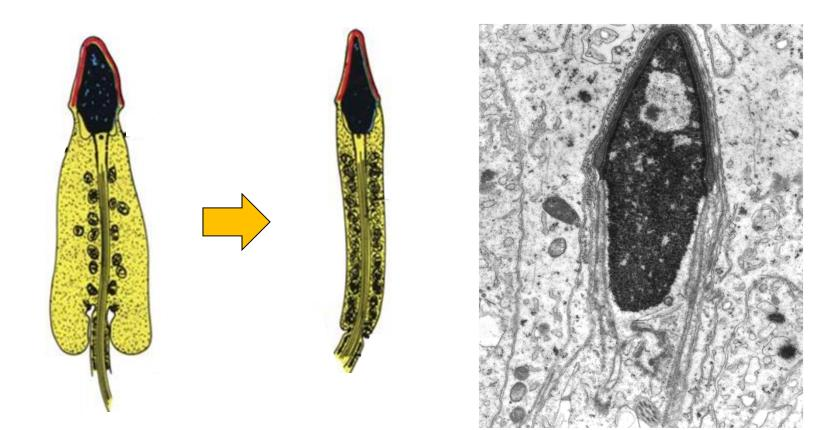

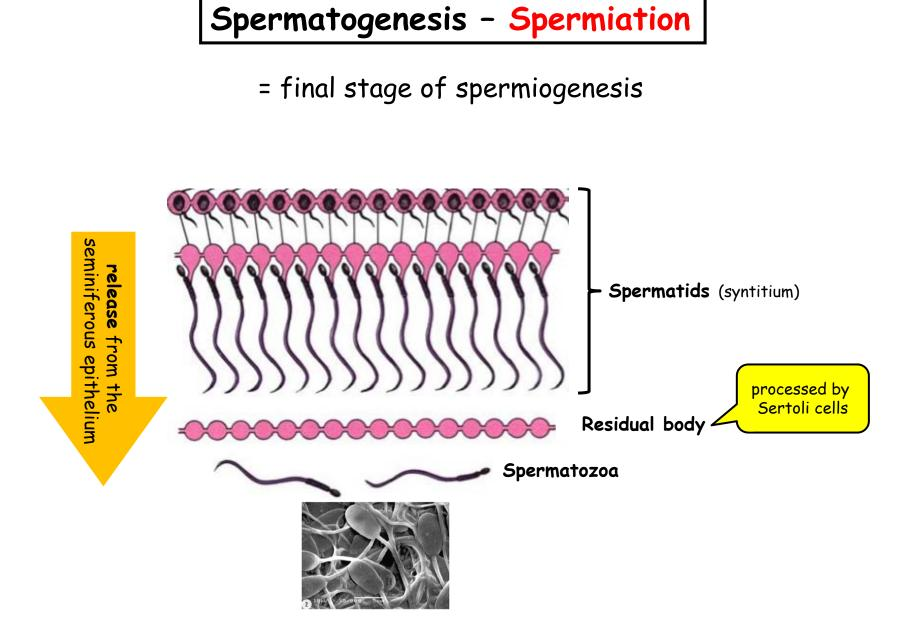

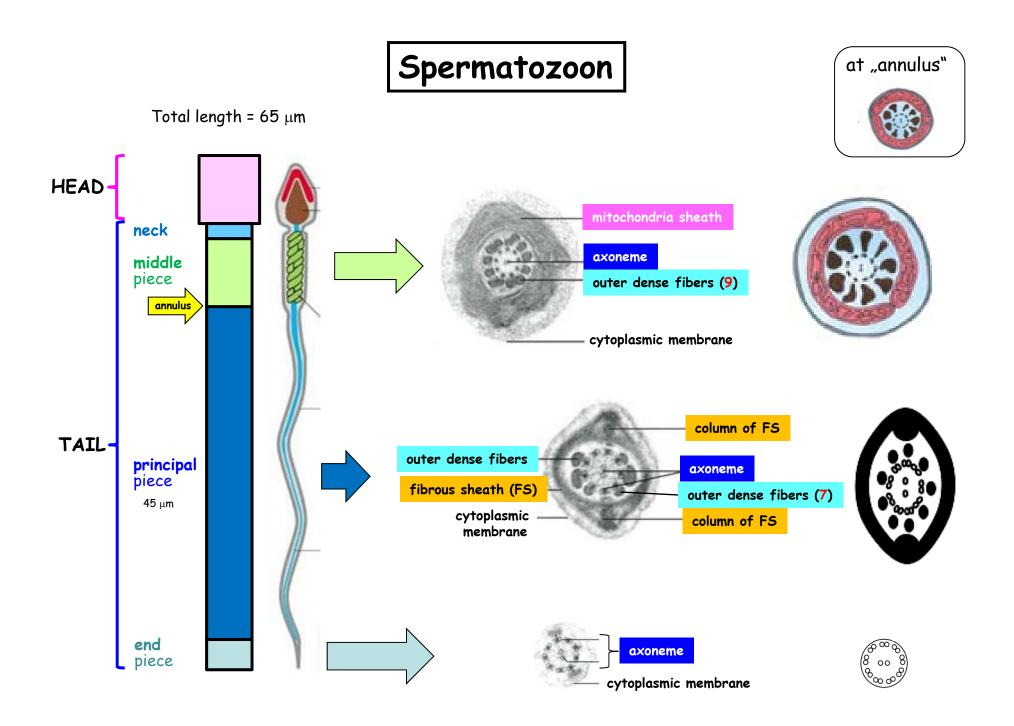

Spermatozoon

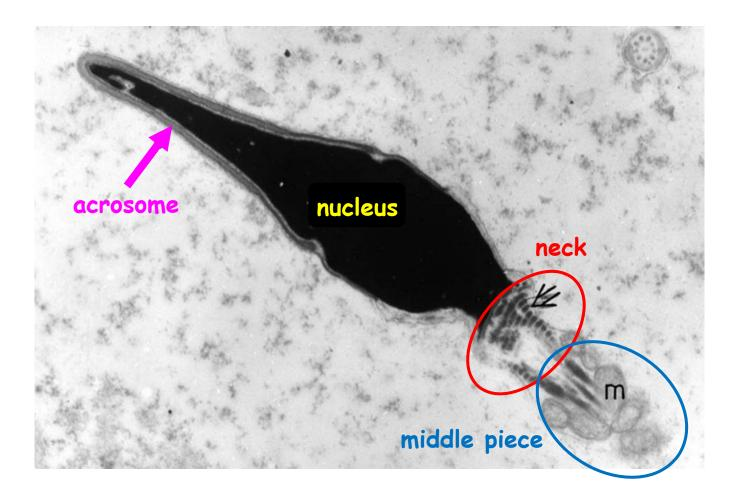

Spermatogenesis - Hormonal regulation

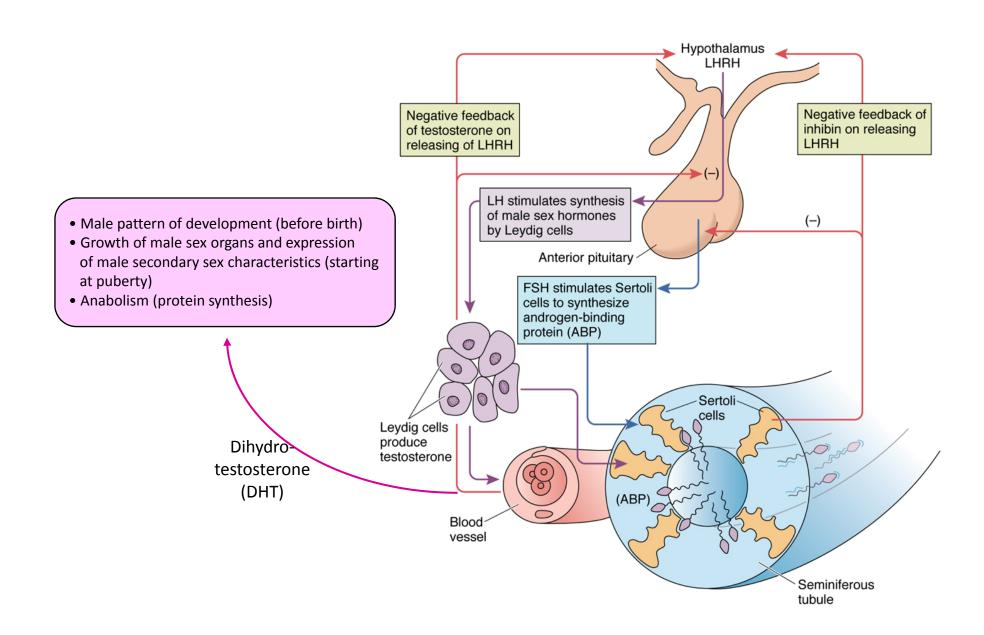

Spermatozoa + Ejaculate

Properties of spermatozoa

- life-span: 2 to 3 dys in female reproductive tract
 - several weeks in epidydimis
- fertilising ability: up to 2 days
- velocity: 3-5 mm/min.
- 2 types of spermatozoa: with X or Y chromosome

Composition of ejaculate

Corpuscular:

- spermatozoa (40-100 mil./1ml)
- desquamated epithelia
- residual bodies
- prostatic concrements

Seminal plasma:

- secretions of seminal vesicles, prostate, bulbourethral, and Littré's glands
- testicular fluid
- secretions of epithelia of excretory ducts

Spermatozoa + Ejaculate

Normozoospermia – WHO standard

- volume of ejaculate: 2,0 ml and more
- pH of ejaculate: 7,2-7,8
- sperm concentration: minimally 20 mil. spermatozoa/1ml, total at least 40 mil./ejaculate
- movability: min. 50 % movable with 25 % quickly and progressively moving
- morphology: min. 30 % normal spermatozoa
- vital spermatozoa: minimally 50 %

Abnormal spermiogram - Nomeclature

- Asthenozoospermia: reduced sperm motility
- Oligozoospermia: reduced sperm concentration in ejaculate
- Teratozoospermia: large numbers of morphologically abnormal sperm
- Oligoastenoteratospermia: combined abnormality in numbers, motility, and morphology of sperm
- Azoospermia: complete absence of sperm in ejaculate
- Necrozoospermia: high percentage of dead sperm (norm = minimum 50%)
- Pyospermia: unusually high numbers of leukocytes in ejaculate (norm = max. 1 million)

Male efferent passages = Genital ducts

Genital ducts	Intratesticular •Tubuli recti •Rete testis •Ductuli efferentes
	Extratesticular •Epididymis •Ductus (vas) deferns •Ejaculatory duct •Urethra

Intartatesticular genital ducts - Tubuli recti

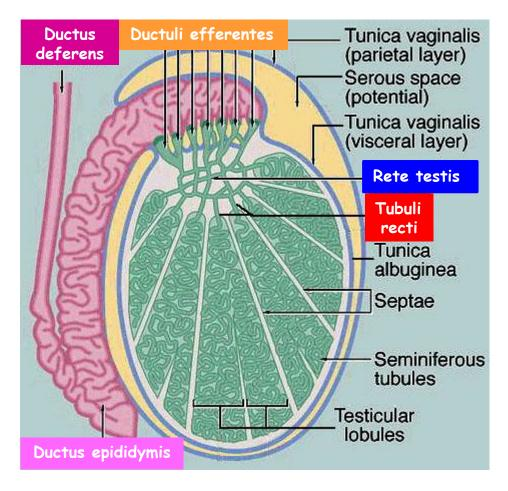

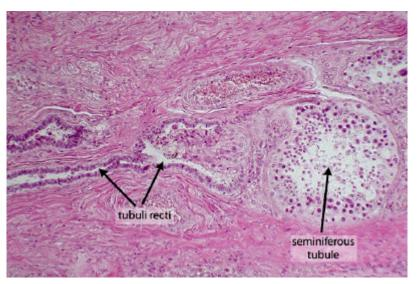

- short about 1 mm
- in septula
- proximal part: Sertoli cells
- distal part: simple cuboidal epithelium (short microvilli + cilium)

Intartatesticular genital ducts - Rete testis

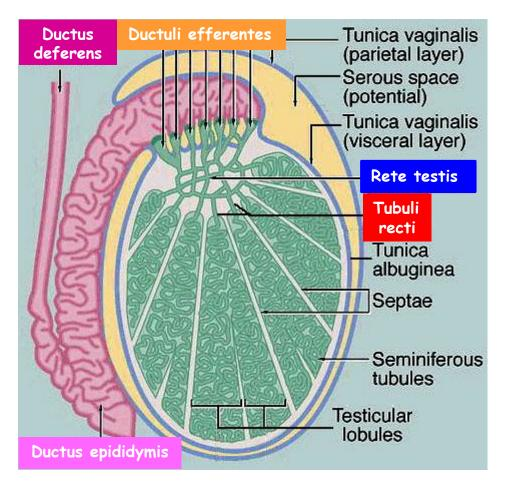

- labyrinth interconnected channels
- in mediastinum
- simple cuboidal epithelium (as in Tubuli recti) (with microvili + cilium)
- circular smooth muscle cells

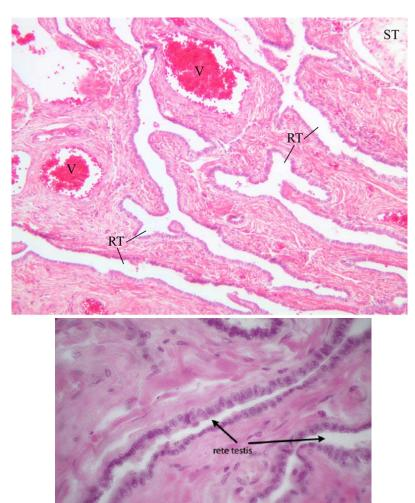

Intartatesticular genital ducts - Ductuli efferentes

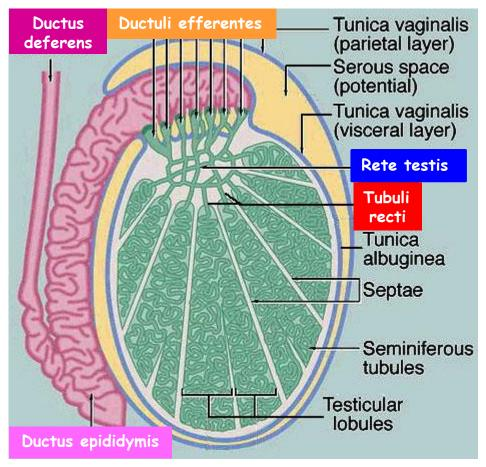

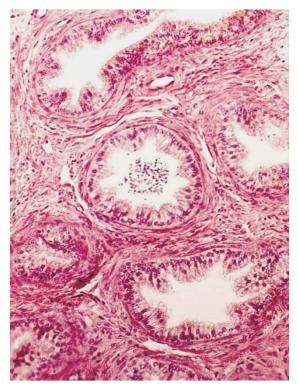

- 10 to 20
- penetrate tunica albuginea
- cuboidal + collumnar cells (patches)
- non-ciliated + ciliated sperm passage
- microvili + lysosomes absoption of luminal fluid
- smooth muscle cells passage of sperm

Extratesticular genital ducts - Ductus epididymis 1

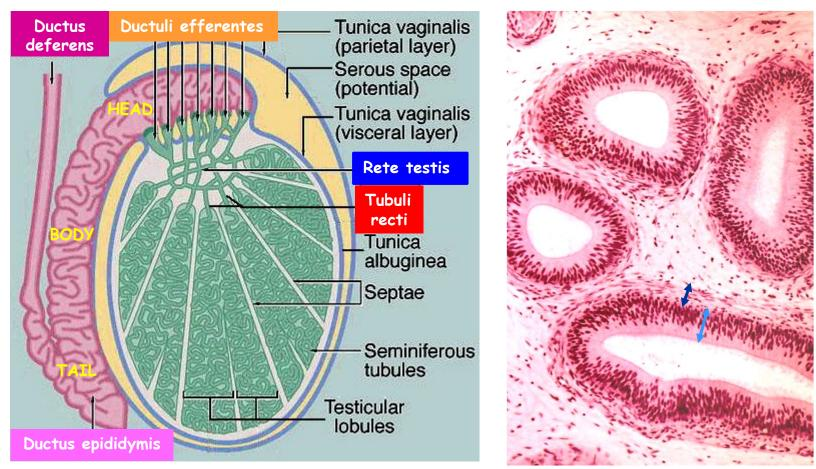

- about 5 meters long
- highly convoluted (head + body)
- tail (cauda) straight sperm storage + maturation (under hormonal influence)
- collumnar pseudostratified lining: basal cells (polyhedral) + principal cells (collumnar)
- principal cells with stereocilia
- surrounded by circular smooth muscle layer (peristaltic motion)

Extratesticular genital ducts – Ductus epididymis 2

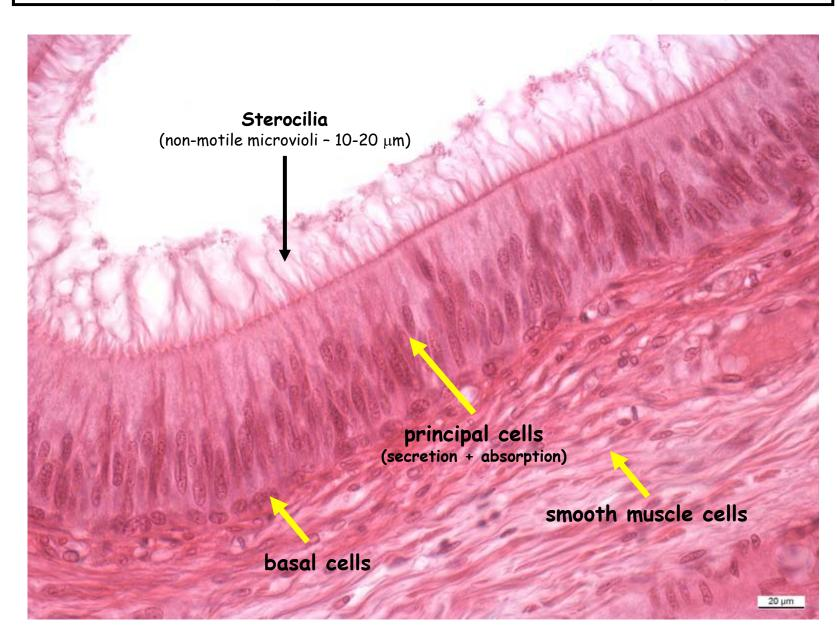

Extratesticular genital ducts - Ductus deferens 1

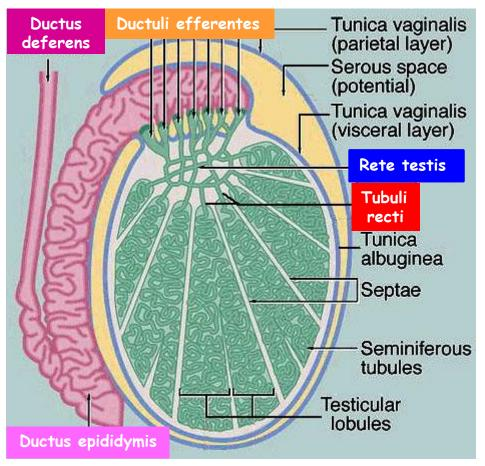

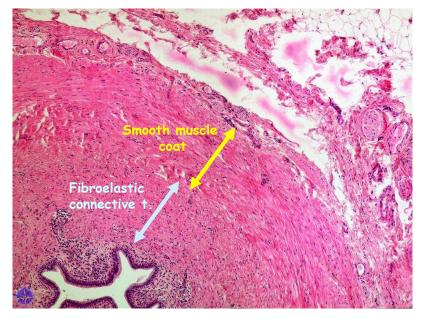

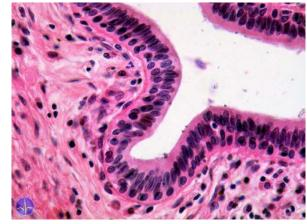

- thick walled + folded lumen
- epithelia similar to D. epididimis collumnar pseudostratified (basal cells + principal cells)
- surrounded by three layers of smooth muscle layer (circ+long+long)
- \cdot sympathetic inervation initiate ejaculation

Extratesticular genital ducts - Ductus deferens 2

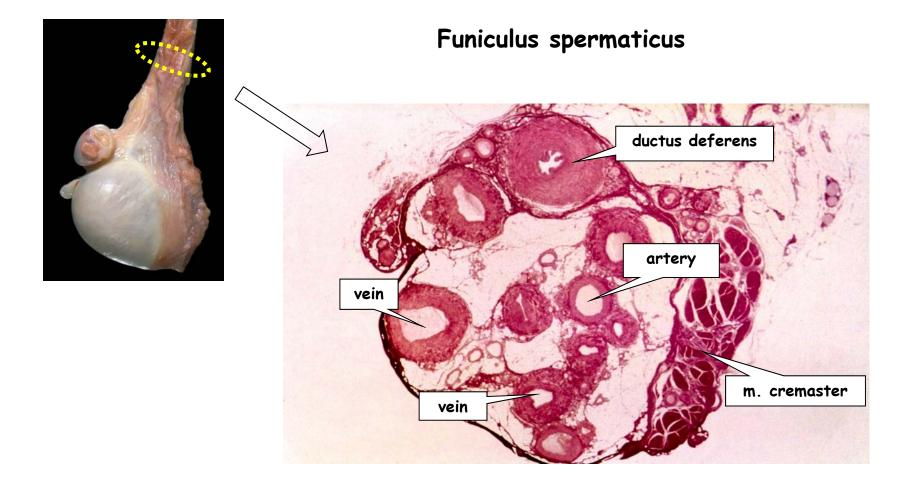

Extratesticular genital ducts - Ejaculatory duct

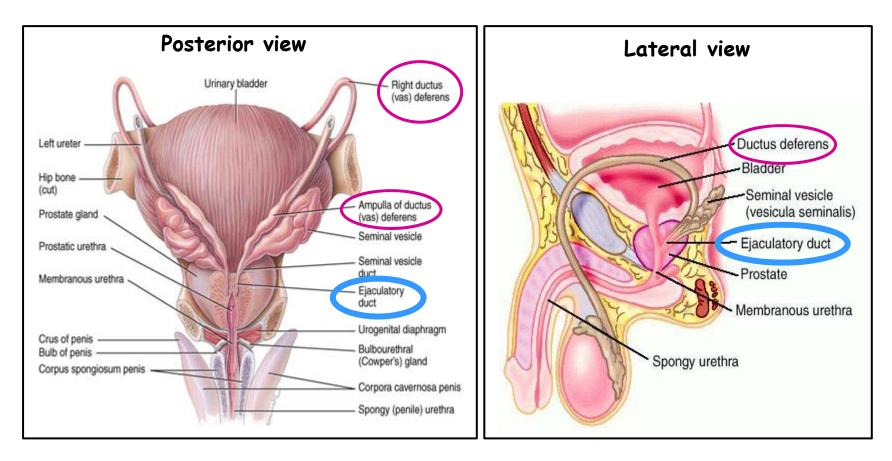

- short + straight
- · portion after entry of seminal vesicle duct
- surrounded by prostate
- enters ure thra at the colliculus seminalis (verumontanum)
- · lined with simple collumnar epithelium
- \cdot NO smooth muscle laeyer

Accessory genital glands - Seminal vesicles

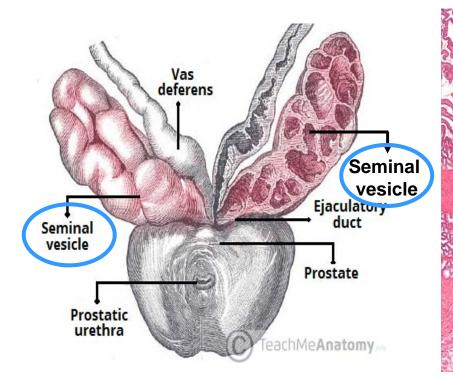

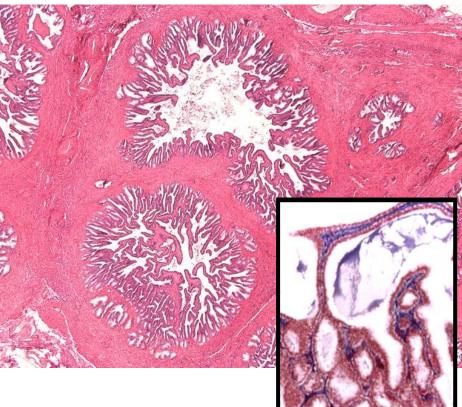

- develops from ductus deferens
- about 15 cm long snaking tube tubular gland
- highly folded mucosa labyrinthous cul-de-sac with opennings to lumen
- pseudostratified epithelium basal + principal cells (with microvilli+ cilium)
- fibroelastic submucosa + smooth muscle layer
- seminal fluid constitutes about 70 of ejaculate (rich for fructose)

Accessory genital glands - Prostate gland 1

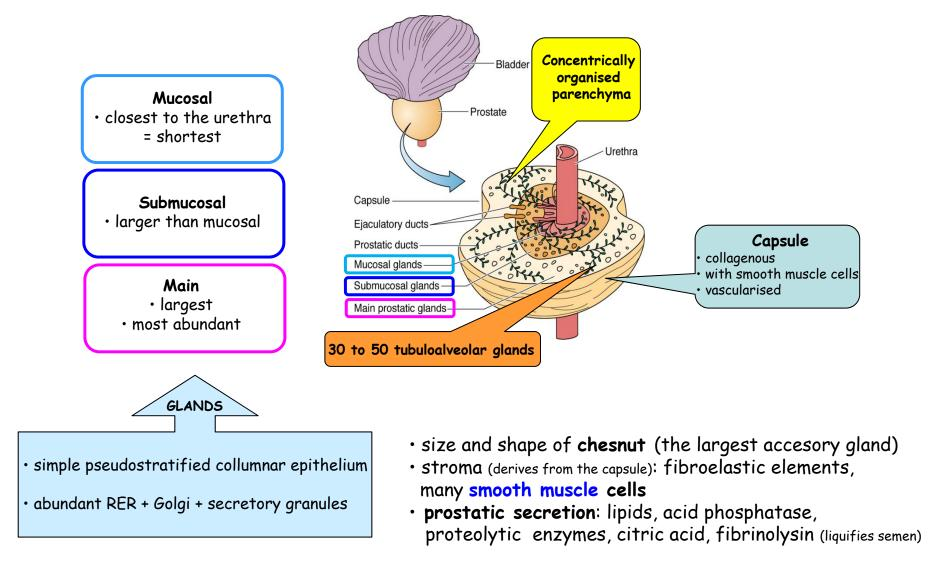

Accessory genital glands - Prostate gland 2

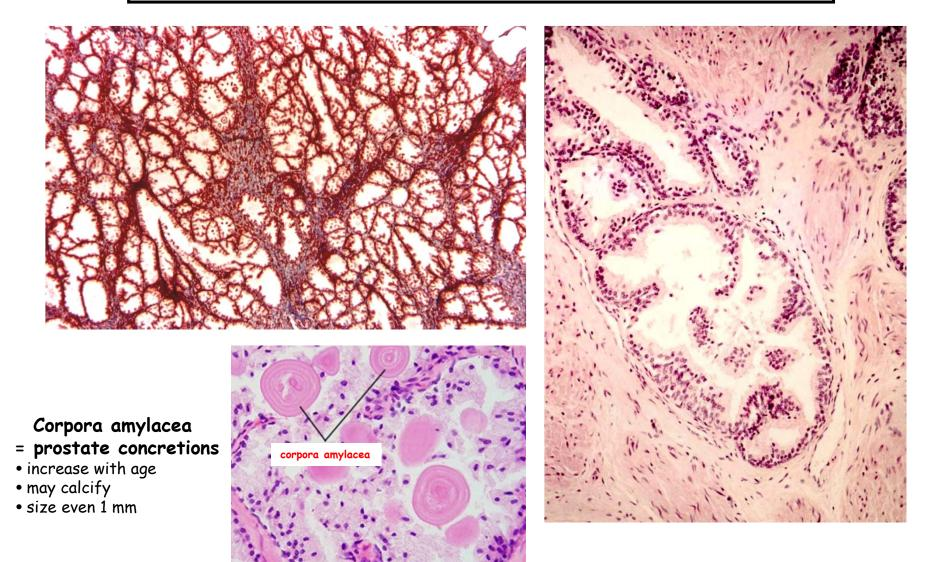

Accessory genital glands - Prostate gland 3

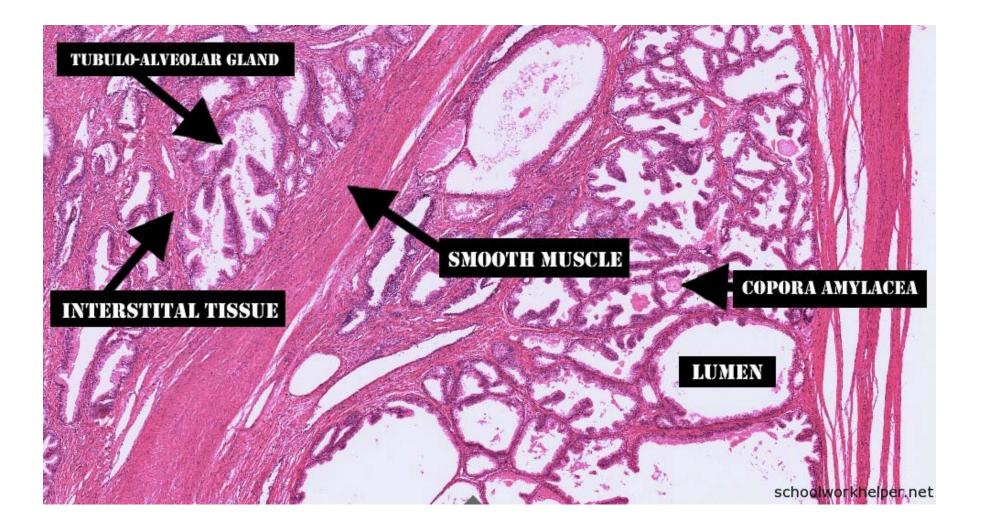

Accessory genital glands - Bulbourethral glands

Lateral view

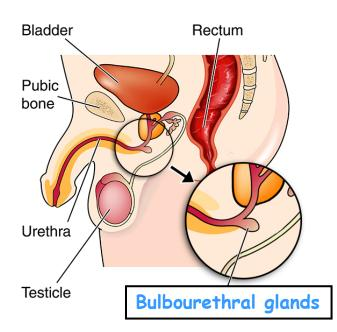

- 1 Tubular secretory units 2 Skeletal muscle fibers (longitudinal section) 3 Connective tissue capsule 4 Excretory duct 5 Connective tissue 6 Acinar secretory units 7 Skeletal muscle fibers (transverse section)

- small 3 to 5 mm
- at the root of the penis
- lobular structure (septa)
- skeletal muscle fibers (derived from urogenital diaphragm)
- simple cuboidal epithelium
- lubricating fluid (sialic acid + galactose)

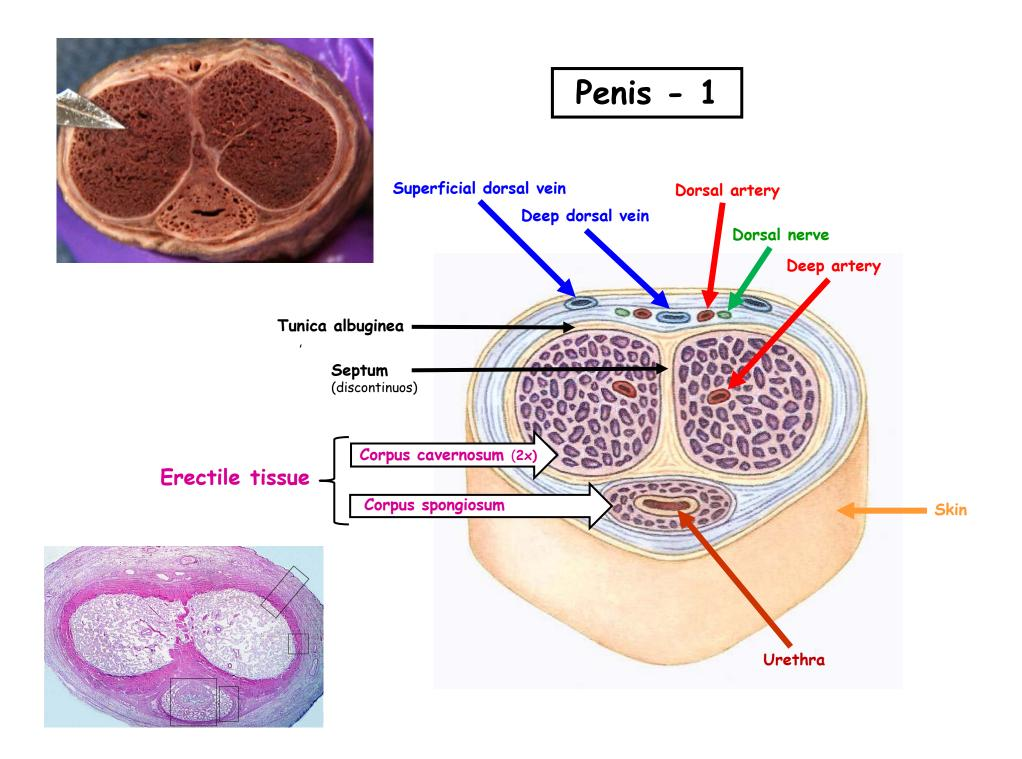

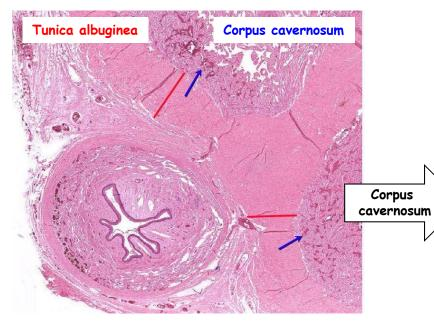

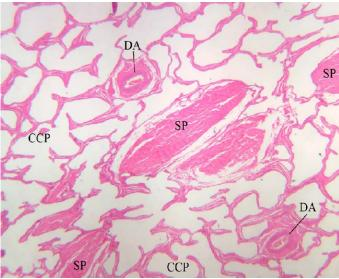

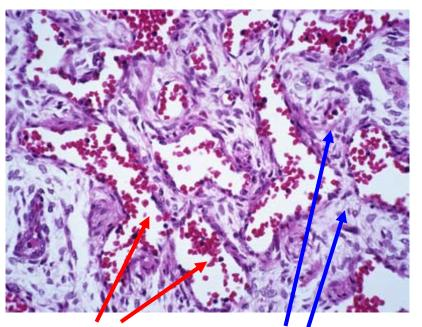

Vascular spaces

lined by endothelia

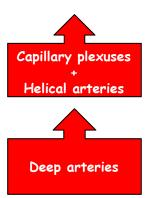

Trabeculae

elastic fibers
smooth muscle cells

Genital system

Sexual dimorfism - individual can only have one type of genital organs

Genetic determination:

- Heterogametic (XY) male
- Homogametic (XX) female

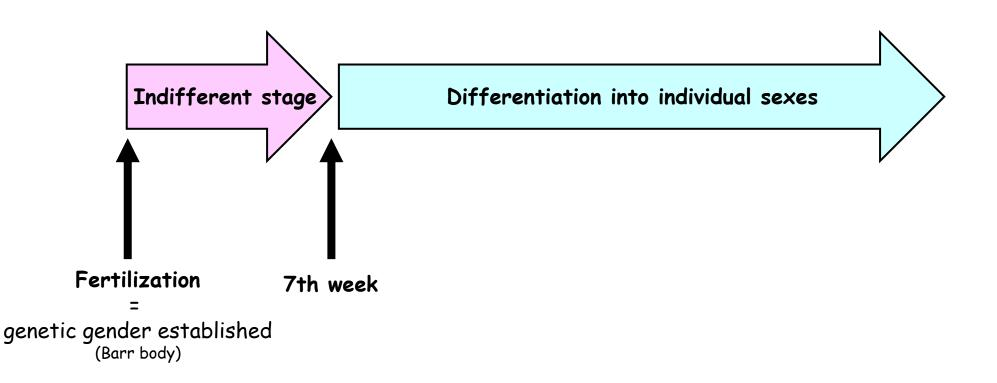

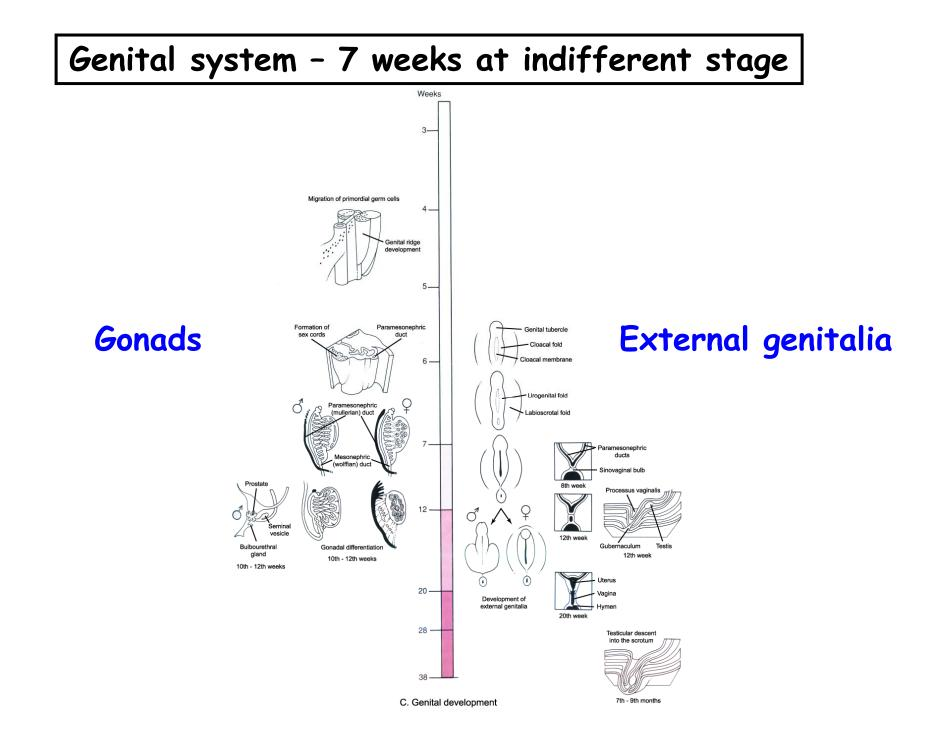

Genital system - Sry gene

<mark>Y chromosome decides</mark> XXY - male X0 - female

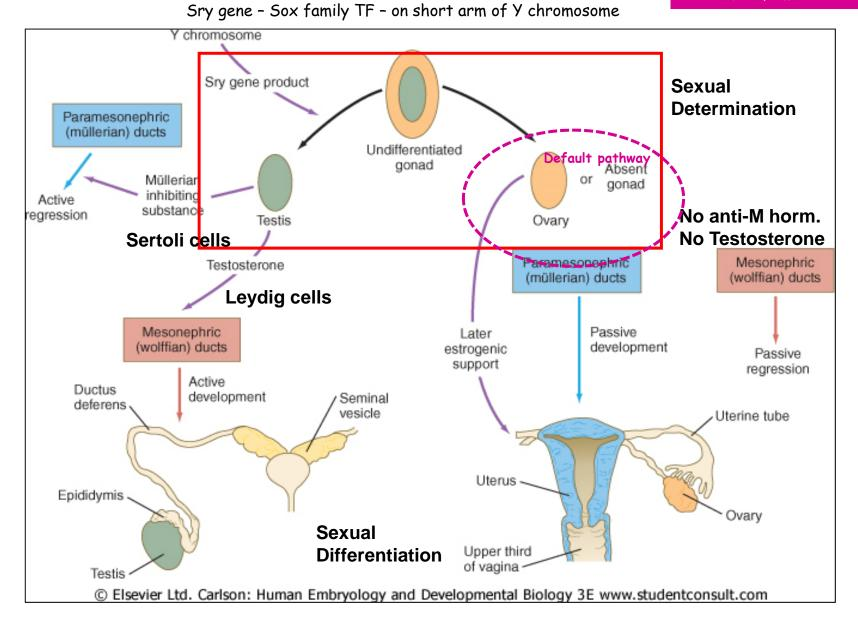

Genital system - Sry gene

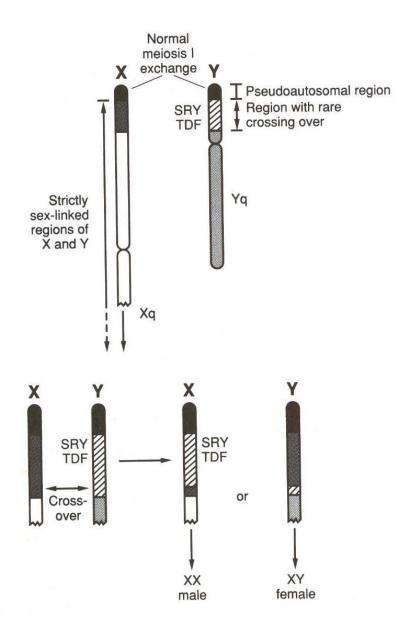

Pairing of X and Y chromosomes in pseudoautosomal region during meiosis

Rare crossing-over causes translocation of SRY to X chromosome: XY females or XX males

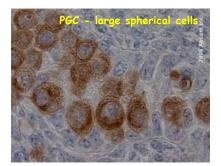

Genital system - Primordial germ cells

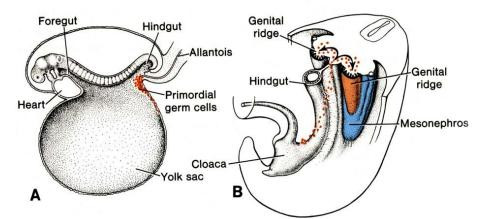

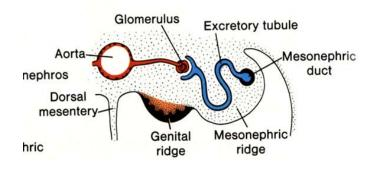

 Human Embryo Gragola stage 3 (kty 30, somital sky 40, kt - 1.5 mm)

 Ventrolateral view

 Indiget region

 Indiget region

 Ventrolateral view

Primordial germ cells (PGC)

- first recognizable at day 24
- from epiblast-derived extraembryonic msoderm
- few cells among endodermal cells of the yolk sac
- they migrate through the dorsal mesentery of the hindgut
- migrate towards genital rigdes (plicae genitales)
- proliferate during migration
- reach (1-2 thousands) genital ridges on week 6 of gestation

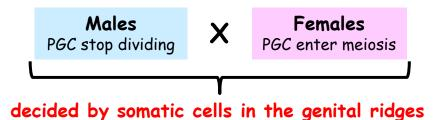

Genital system - migration of PGC into gonadal anlagen

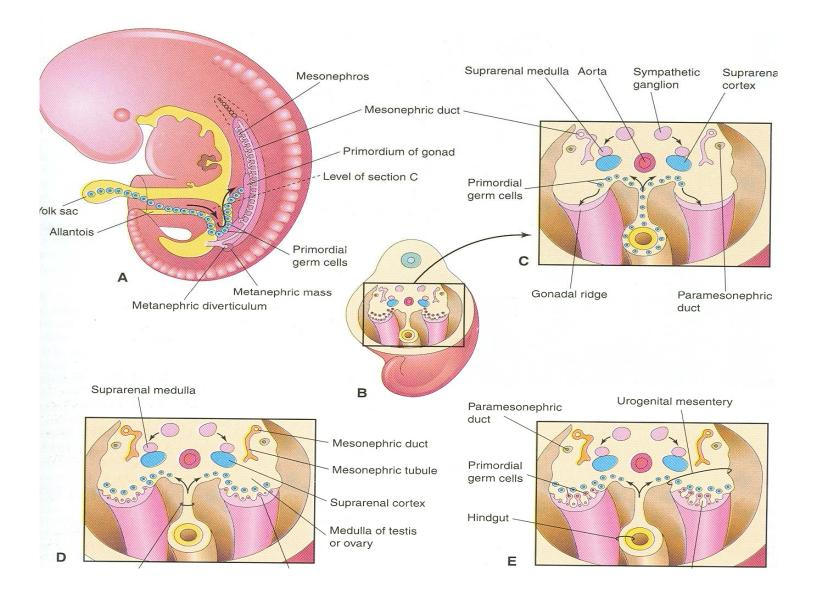

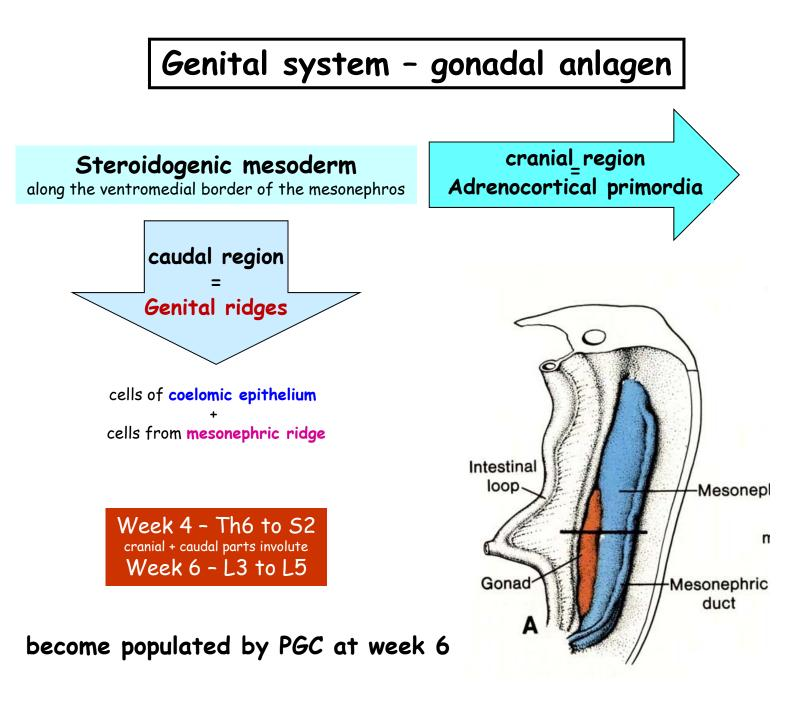

Genital system - indifferent gonade (week 6)

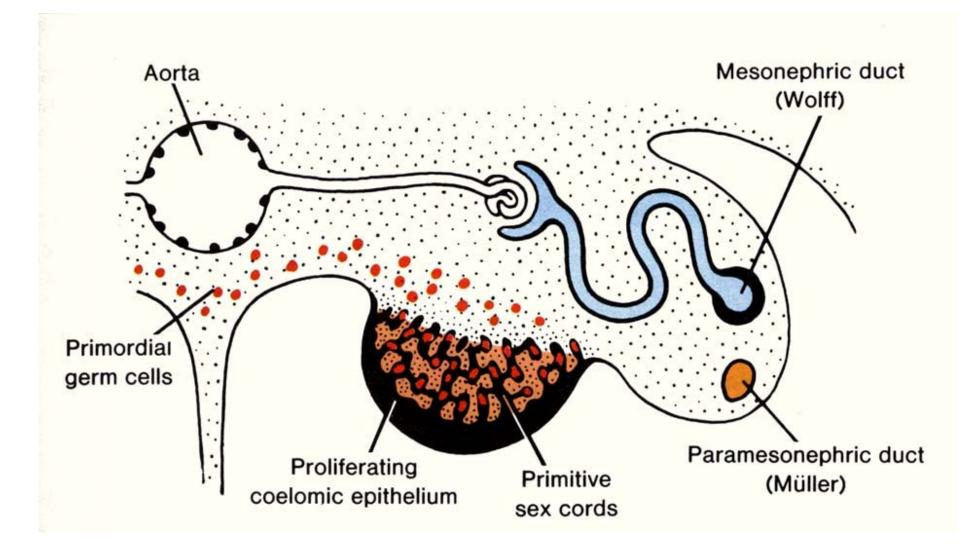

Genital system - Descent of the testes

"Prerequisites + driving forces" for the descent of testes:

- testes enlargement
- atrophy of mesonphros allows for caudal movement
- tension of gubernaculum
- atrophy of paramesonephric ducts move to unquinal canal
- enlargement of processus vaginalis peritonei (6th month)
- increased intraabdominal pressure ?

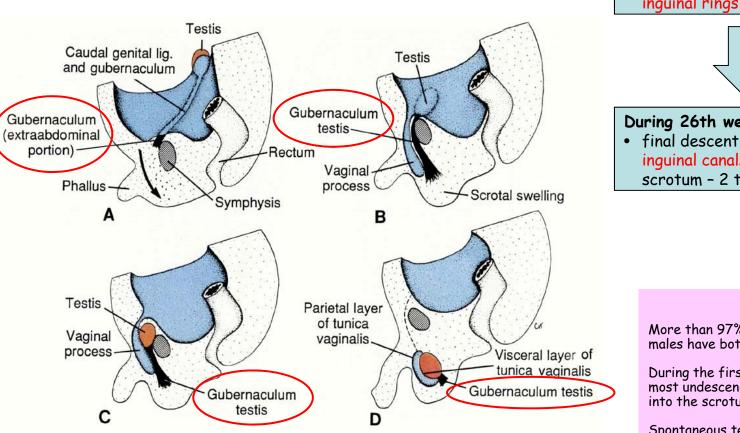

Gubernaculum - originates from caudal portion of genital ridge

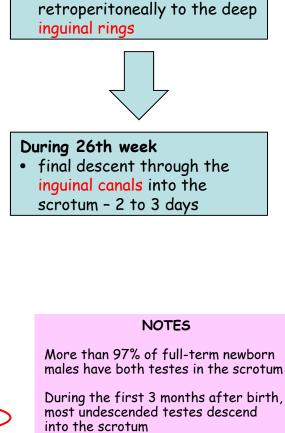

the testes have descended

By 26 weeks

Spontaneous testicular descent does not occur after the age of one year

Genital system - Descent of the testes

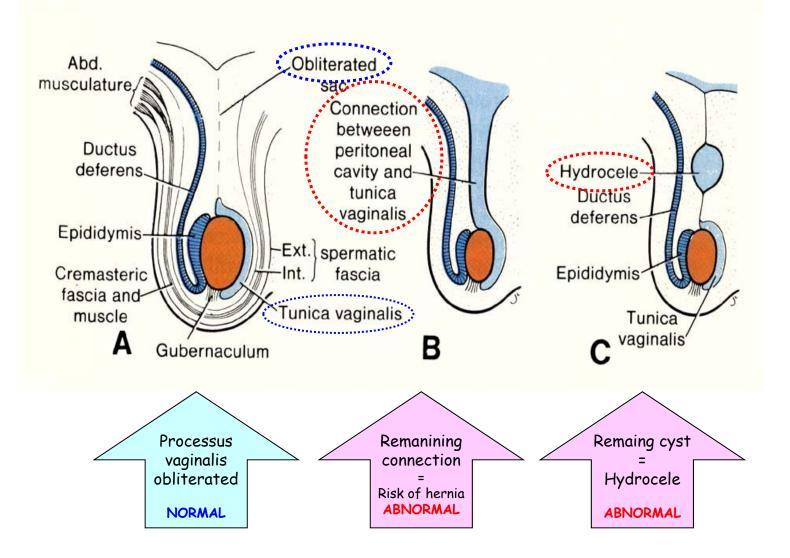

Genital system - Differentiation of the testes

Late 6th week

Cord cells differentiate to Sertoli cells (meiosis-inhibiting factor, anti-mullerian substance, androgen binding factor)

Tunica albuginea develops (sets barrier between coelomic epithelium and testis cords)

Cord cells form seminiferous tubuli, tubuli recti, and rete testis

Rete testis joints ductuli efferentes that are derived from mesonephric ducts (5th to 12th)

Week 8 to 18

Leydig cells develop and function in developing testis

- from coelomic epithelia and mesonphros
- produce testosteron
- support development of Wolfian (mesonephric) duct
- support development of external genitalia

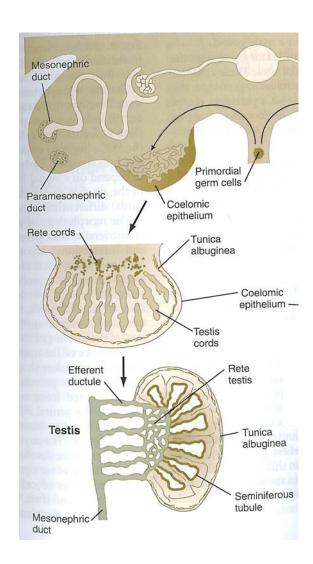

Genital system - Sexual duct system - Indifferent stage

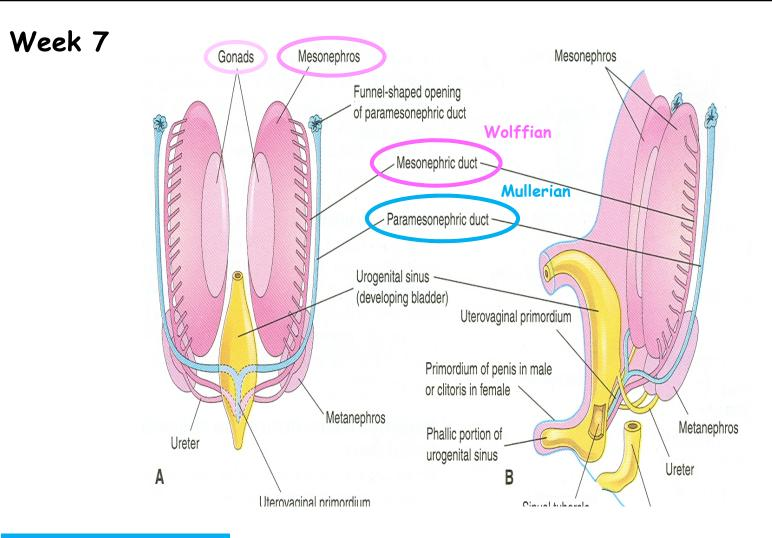

Paramesonephric duct Develops at days 44 to 48 Cranially opens to coelomic cavity

Genital system - Sexual duct system - Male

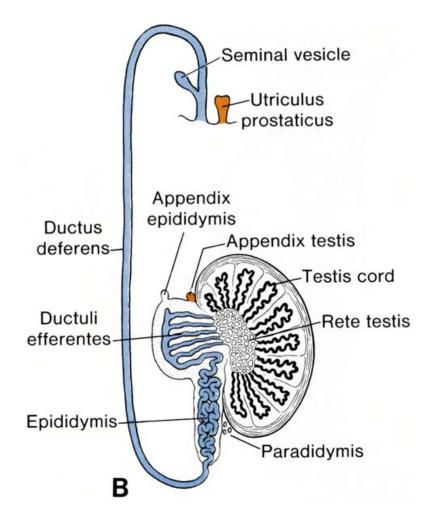

Mesonephric ducts (Wolffian)

- Ductus epididymis
- Ductus deferens
- Ductus ejaculatorius
- Seminal vesicle

Paramesonephric ducts (Mullerian) regresses in week 8 (anti-M hormone)

- Appendix testis (cranial part)
- Utriculus prostaticus (caudal part)

Mesonephros

- Ductuli efferentes
- Paradidymis (under the testis, nonfunctional)

Genital system - External genitalia - Indifferent stage

They are derived from a complex mesodermal tissue located around cloaca.

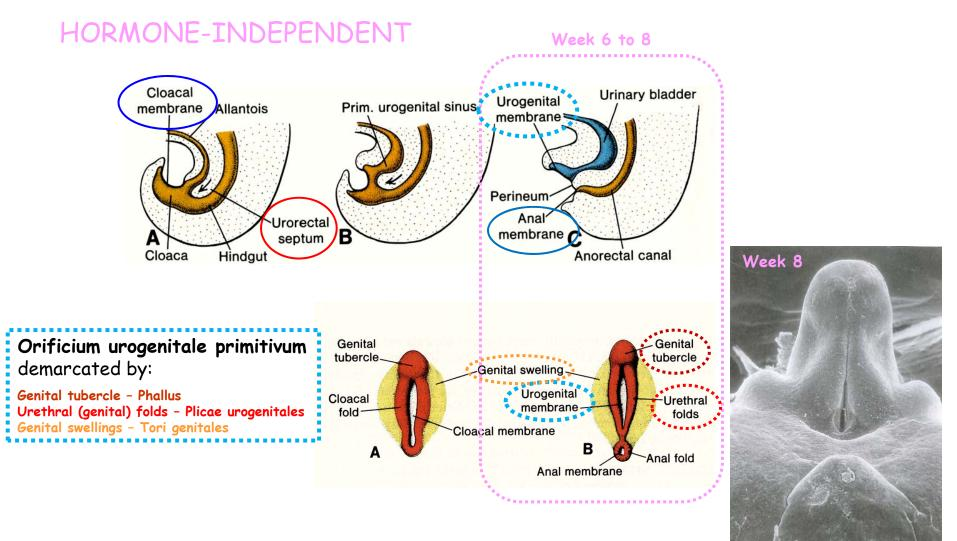

Genital system - External genitalia - Dimorphism

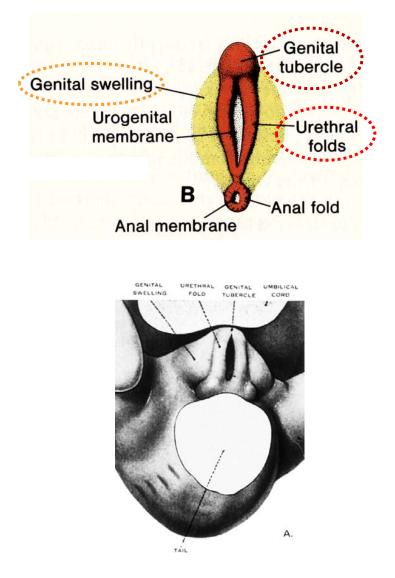

Week 9 to 13

Weeks 12 + 13 are particularly critical = fusing of urethral folds

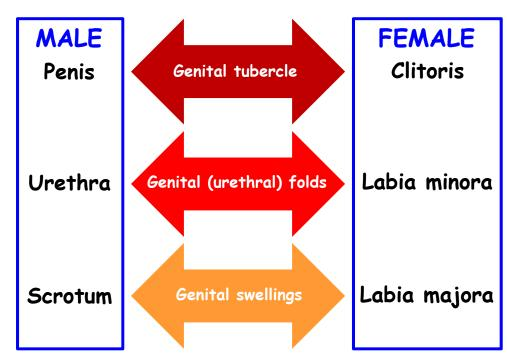

Genital system - External genitalia - Male

Influenced by dihydrotestosterone

Influenced by testosterone

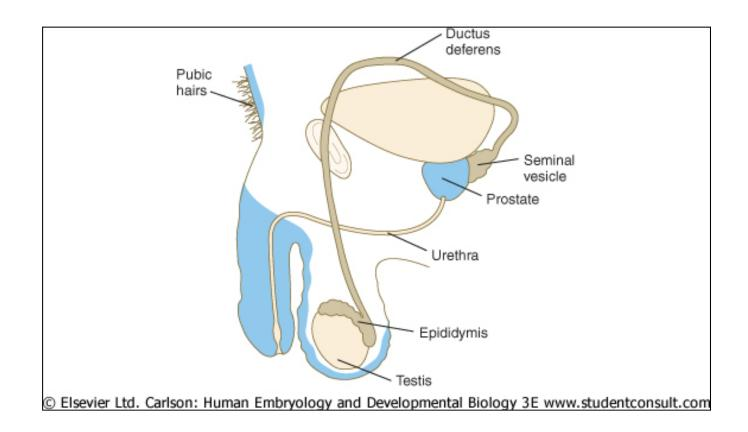

Genital system – External genitalia – Male

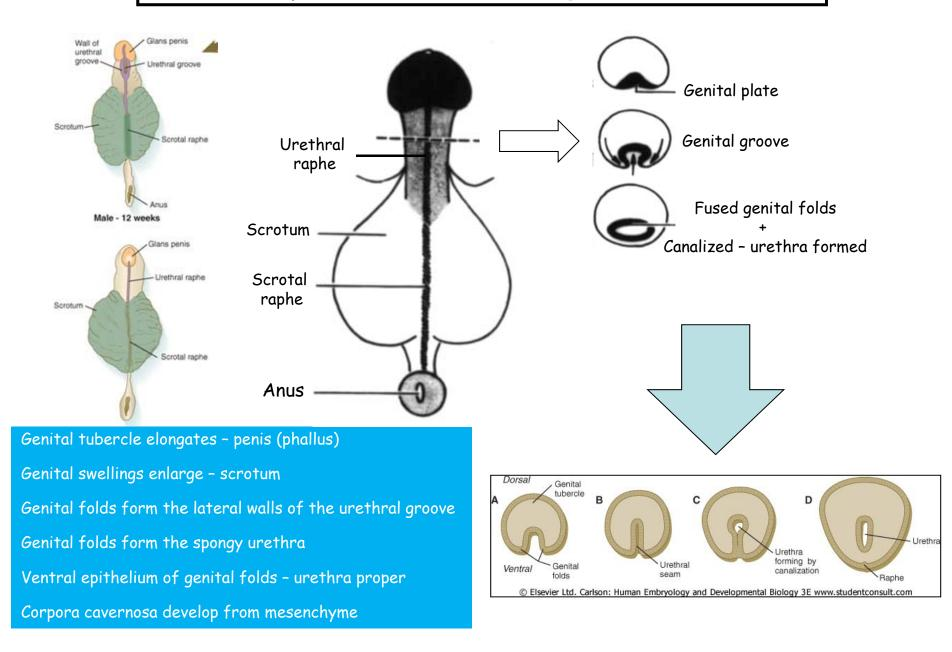

Genital system - External genitalia - Urethral orifice

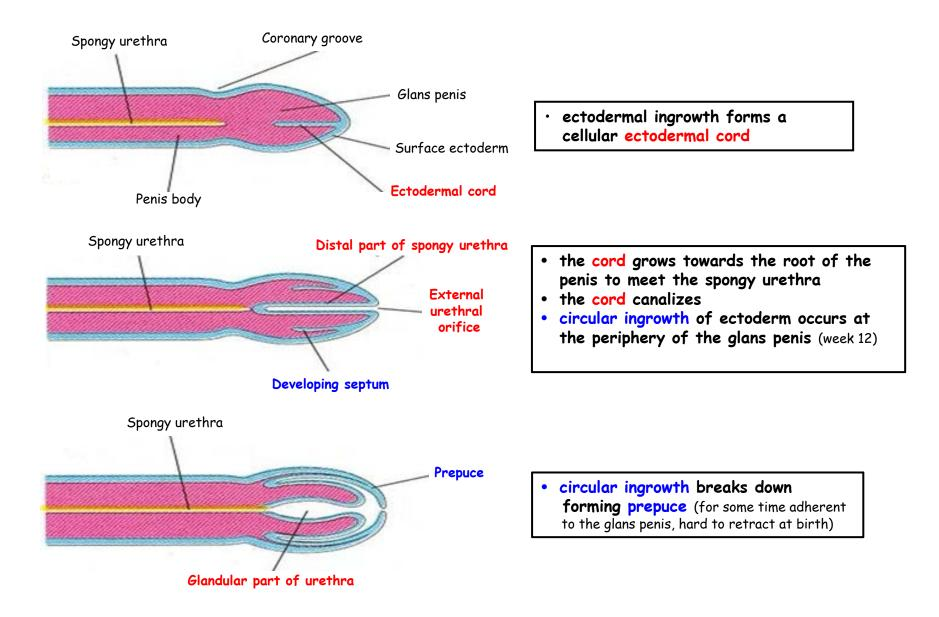

Genital system - External genitalia - Male hypospadia

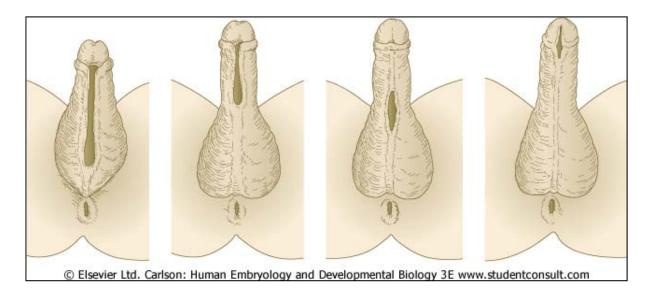



Normal midline raphe

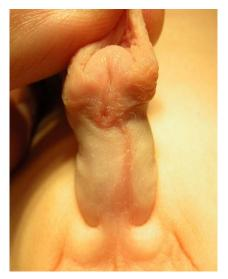

Raphe off center

Thank you for your attention !

Questions and comments at: ahampl@med.muni.cz