# **Protocol** Electrocardiography (ECG)

## Method

#### **Equipment:**

Set of standard limb electrodes, 6 chest single-use electrodes with connectors to cables or electrodes with fastening belt, connecting cables, PC, ECG gel, cotton-wool, examination bed, ECG ruler.

### **Procedure:**

Clean the skin of the examined subject with alcohol and spread ECG contact gel on the electrodes. Place the single-use electrodes at the corresponding locations. Connect all electrodes by connecting cables, which are marked with the respective letter and – in the case of limb electrodes – the respective color.

#### The places for fixing the electrodes

	red electrode: yellow electrode: green electrode: black electrode:	right hand wrist left hand wrist left foot right foot
Chest leads:	V <sub>1</sub> V2	4 <sup>th</sup> intercostal space right from the sternum 4 <sup>th</sup> intercostal space left from the sternum
	V2 V4	5 <sup>th</sup> intercostal space in the left medioclavicular line
	V3	between V2 a V4
	V5	5 <sup>th</sup> intercostal space in the left front axillar line
	V6	5 <sup>th</sup> intercostal space in the left medial axillar line

#### Working with PC:

- 1. Launch the application ECG-Seiva (the icon with a heart)
- 2. Press **Ins** and set the name and surname of the experimental subject; the other values are not relevant for this practical. Confirm by pressing **CTRL+Enter**. Press twice "**Beru na vědomí**".
- 3. By pressing  $F_4$  activate ECG recording.
- 4. Press  $F_4$  to start ten-second ECG recording; it is necessary for the experimental subject to stay calm. Recording will terminate automatically.
- 5. Print the record by pressing  $\mathbf{F}_6$ .
- 6. To return to the main menu, press Alt+ $F_4$ . To examine the next experimental subject, repeat the procedure from step 2.
- 7. Terminate the program by repeatedly pressing  $Alt+F_4$

## **Evaluating an ECG record:**

- 1. Heart rhythm:
  - **Regularity:** Is the heart rhythm regular?
    - YES (heart rhythm is regular)
    - NO (heart rhythm is irregular)
  - **Rhythm source:** Is each QRS complex preceded by P wave?
    - YES (sinus rhythm)
    - NO (idiopathic rhythm)

#### 2. Heart rate:

- from PC:....
- calculation from paper speed (25 mm/s).....
- evaluation according to ECG ruler.....

#### 3. Duration of:

- RR interval.....
- PQ interval.....
- QRS complex.....
- QT interval.....

**Challenge:** estimate the <u>Sokolow-Lyon index</u> [S wave  $(V_1 \text{ or } V_2) + R (V5 \text{ or } V6)$ ]:

(> 35 mm = left ventricle hypertrophy)



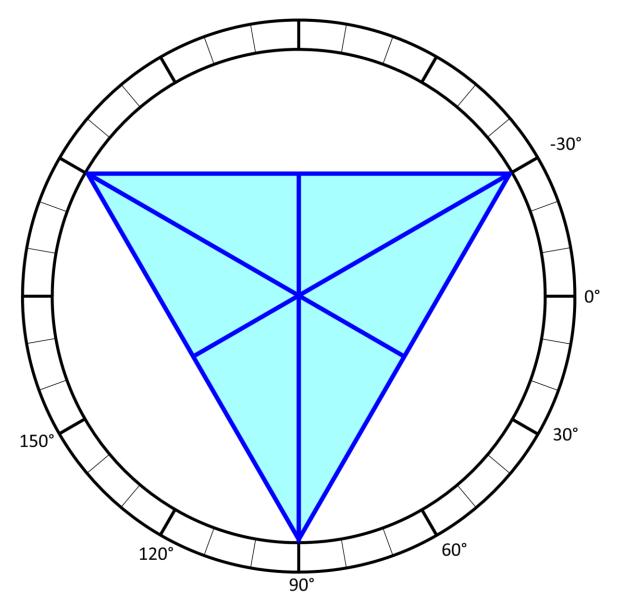

Construct **electrical axis** of the heart from two limb leads into the Einthoven triangle and measure its angle in frontal plane. Assess its angle in horizontal plane from chest leads.

# Conclusion

• • •	• •	•••	•••	•••	 ••	 •••	 ••	•••	•••	••	••	•••	•••	•••	•••	••	•••	•••	•••	 • • •	•••	 •••	•••	•••	•••	••	• • •	• • •	••	 ••	•••	 ••				
				•••	 ••	 •••	 							•••			•••		•••	 		 	•••		•••	•••			•••	 		 		• • •	 •••	
•••	• •		• • •	•••	 ••	 •••	 ••						• • •	•••		•••	•••		•••	 		 	• • •		•••	••	• • •		•••	 •••		 	••		 •••	
•••	• •			•••	 ••	 •••	 ••			••			• • •	•••		•••	•••		••	 		 •••	•••	•••	•••	••	• • •		•••	 •••	•••	 	••		 •••	•
•••	•••			•••	 	 •••	 ••				•••			•••			•••		•••	 		 				•••			•••	 		 			 •••	
				<b>.</b>	 	 	 •••	•••									•••		•••	 		 •••			•••	•••			•••	 		 	••	•••	 •••	•
				<b>.</b>	 	 • • •	 										•••		•••	 		 •••			•••	•••			• • •	 		 			 •••	
				<b>.</b>	 	 •••	 •••				•••								•••	 		 	• • •		•••	••			•••	 		 			 •••	

This text was supported by project FRMU no. MUNI/FR/1552/2015 (Faculty of Medicine, Masaryk University).