Urogenital system - Development

Aleš Hampl

Urogenital system - Overall picture

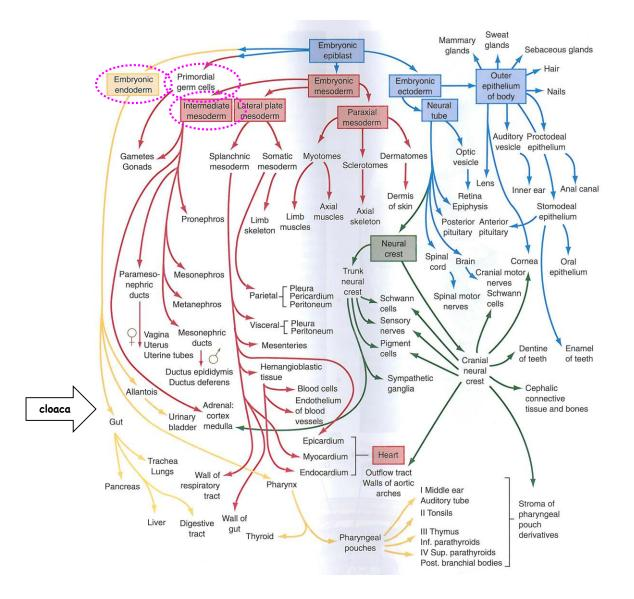

Urogenital system - Reminder

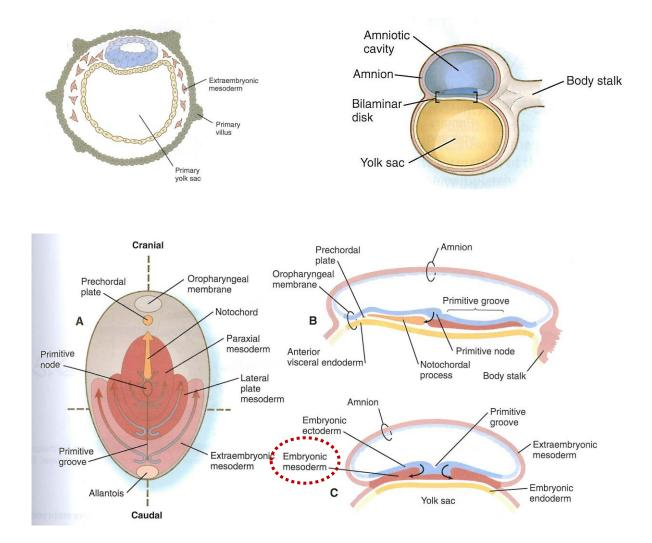

Urogenital system - Intermediate mesoderm

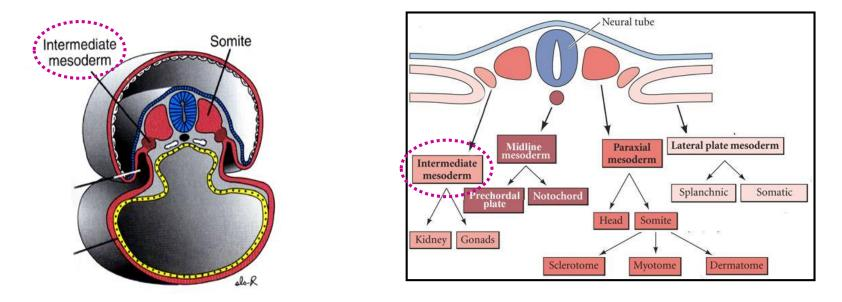

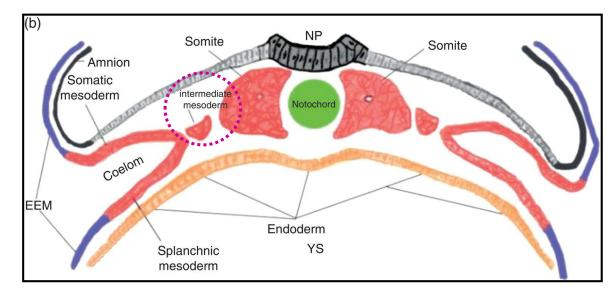

Urogenital system - Early forms of kidneys - Pronephros

Recapitulation of three stages of evolution of kidneys in a cranial to caudal sequence:

pronephros

Nephrogenic cord

mesonephros

Genital ridge

metanephros

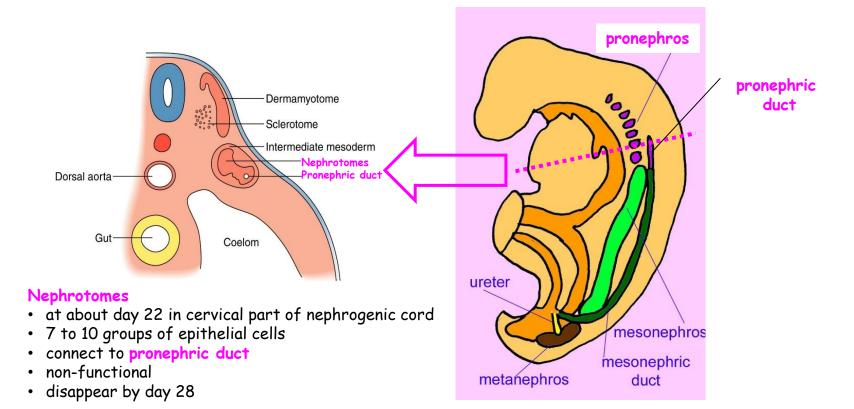

Urogenital system – Early forms of kidneys – Mesonephros

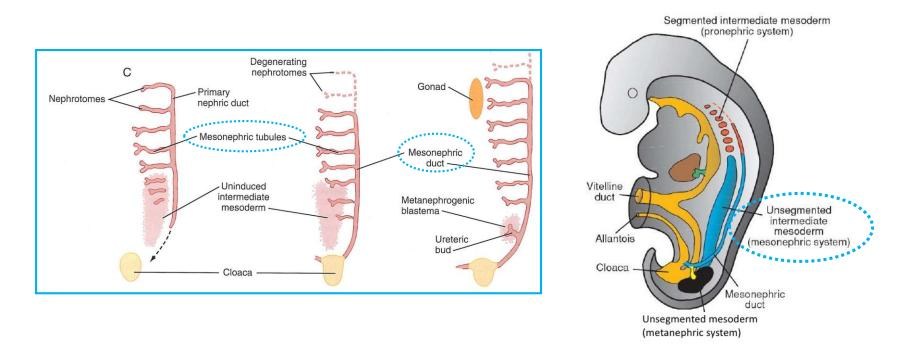

Mesonephros

- · caudal continuation of nephrogenic cord
- thoracolumbar region
- unsegmented intermediate mesoderm
- mesonephric ducts (paired) Wolffian ducts
- mesonephric tubuli open individually into m. duct
- 36 to 40 m. tubuli in total (on one side)
- some filtration mesonephric unit
- mesonephros is most prominent when metanephros start to shape
- then they diasappear fast
- mesonephric ducts persist in males

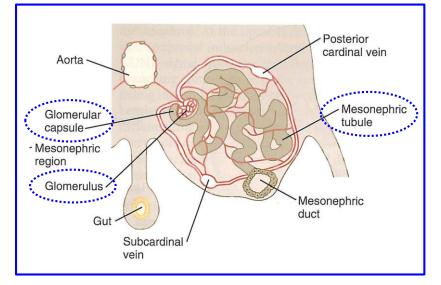

Urogenital system - Definitive kidneys - Metanephros

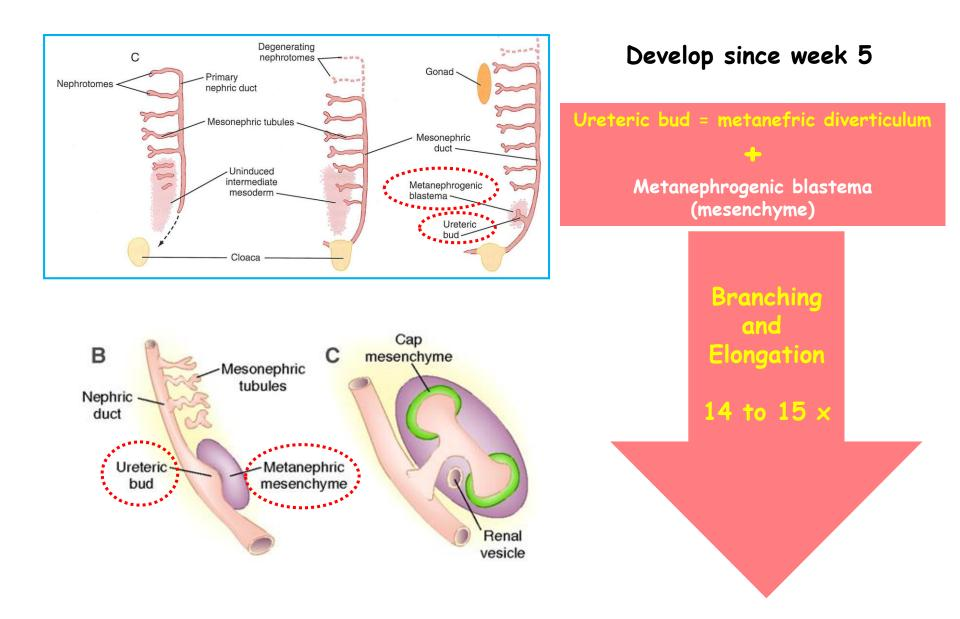

Urogenital system - Definitive kidneys - Metanephros

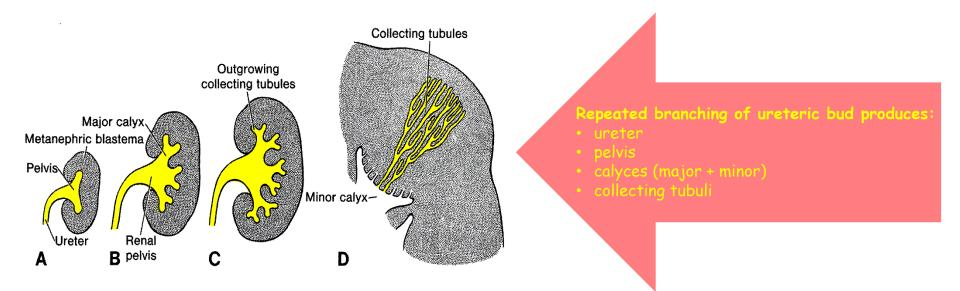

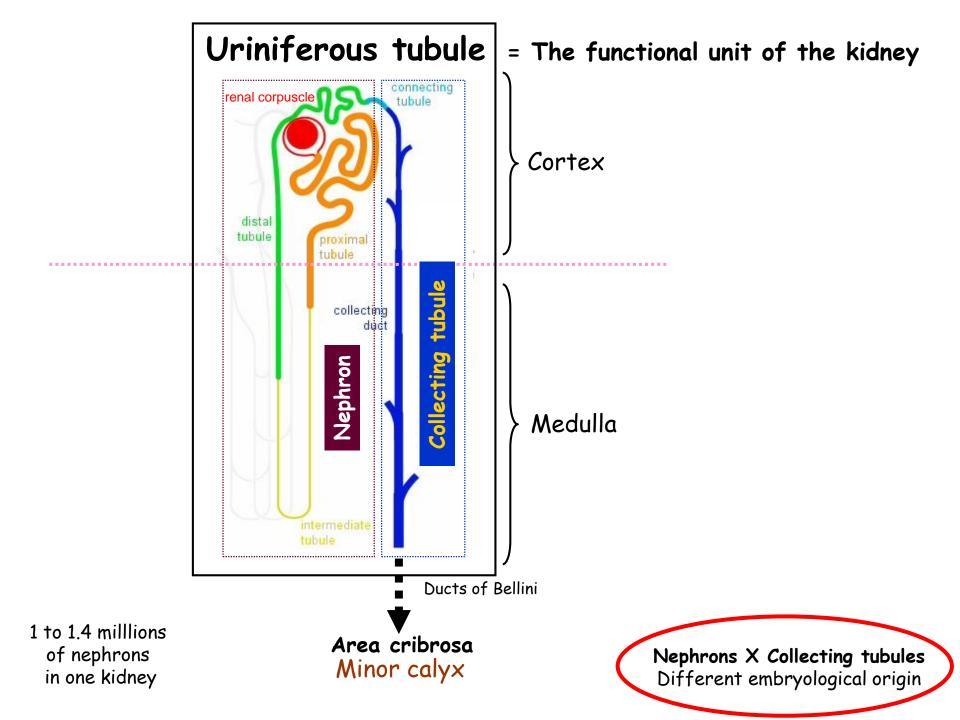

Urogenital system - Metanephros - Nephrons

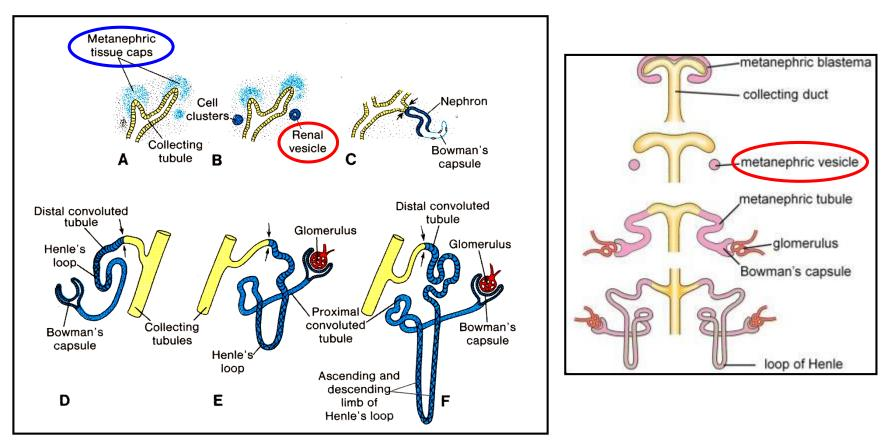

- arched ampulous endings of ureteric ducts (collecting tubuli) capping by condensed mesenchyme
- part of the cap cells differentiate into nephrogenic vesicle
- vesicles elongate
- · vesicles open to the collecting tubulus on one end
- · distal from the ducts, the cells of elongating vesicles polarize and form lumen and basal lamina
- precursors of endothelia grow into this area glomerulus
- endothelia connect to branches of dorsal aorta gromerular circulation
- production of urine since week 10

Urogenital system - Metanephros - Nephrons

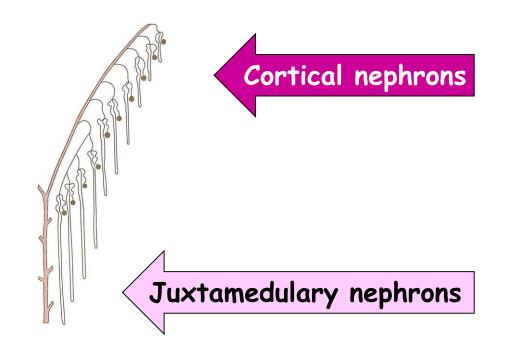

- about 15 successive generations of nephrons in peripheral zone of kidney
- outermost nephrons are less mature

Urinary system - Bladder

Cloaca = terminal part of the hindgut + allantois

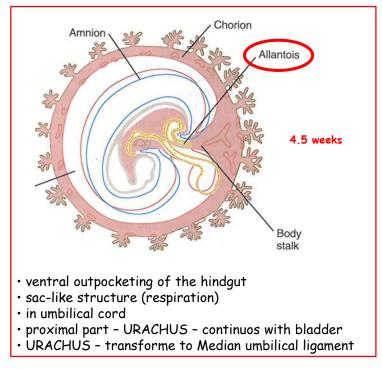

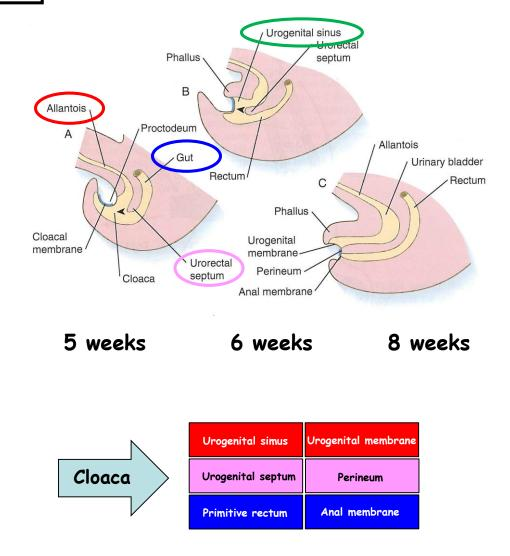

Urinary system - Bladder + Ureters + Urethra

Posterior view

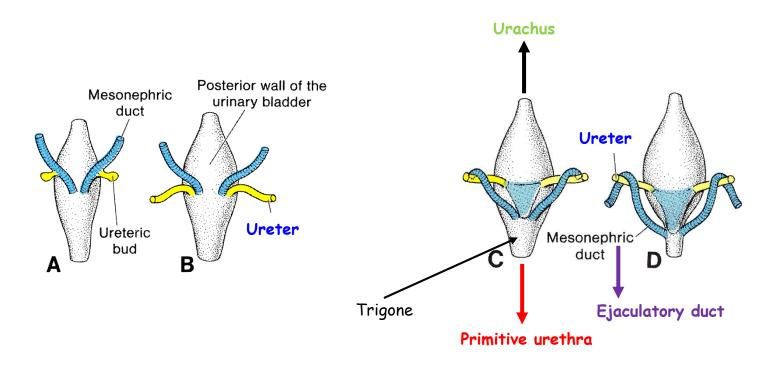

- alantois expands urinary bladder
- initially bladder is continuos with alanotois then obliteration urachus median umbilical ligament
- caudal portions of mesonepric ducts become absorbed by the bladder wall separation ureters + ejaculatory ducts

Urinary system - Congenital anomalies

- 1. Agenesis
- 2. Duplication
- 3. Anomalies of shape
- 4. Abnormal of position
- 5. Congenital polycystic kidney

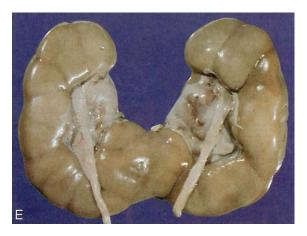

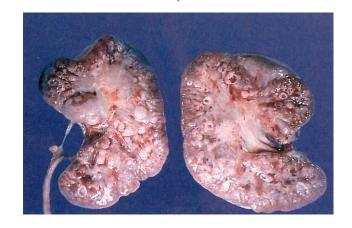

Horseshoe kidney

Genital system

Sexual dimorfism - individual can only have one type of genital organs

Genetic determination:

- Heterogametic (XY) male
- Homogametic (XX) female

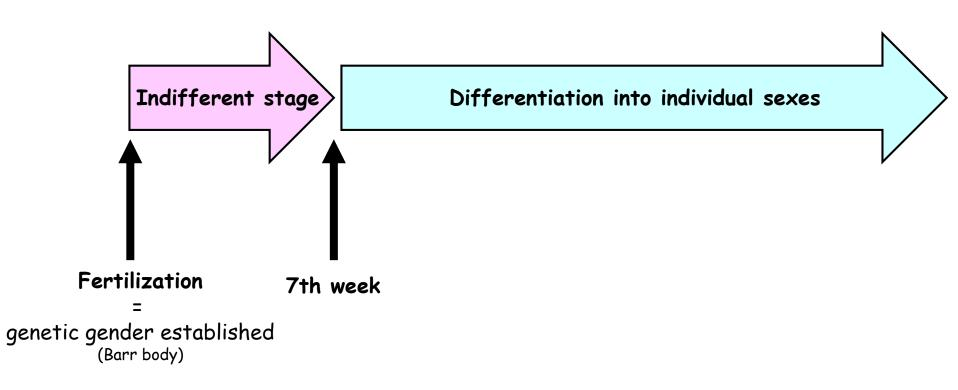

Genital system - 7 weeks at indifferent stage

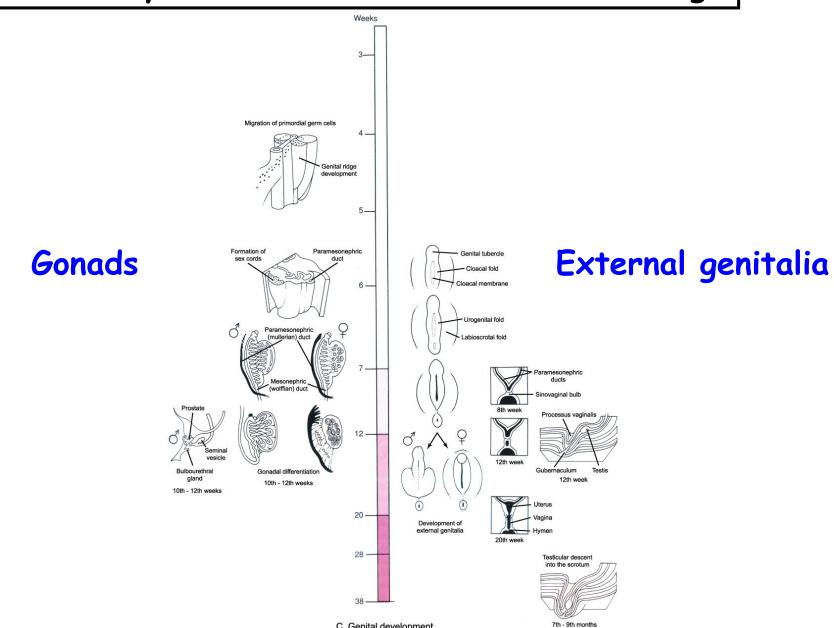

C. Genital development

Genital system - Sry gene

Y chromosome decides XXY - male X0 - female

Sry gene - Sox family TF - on short arm of Y chromosome

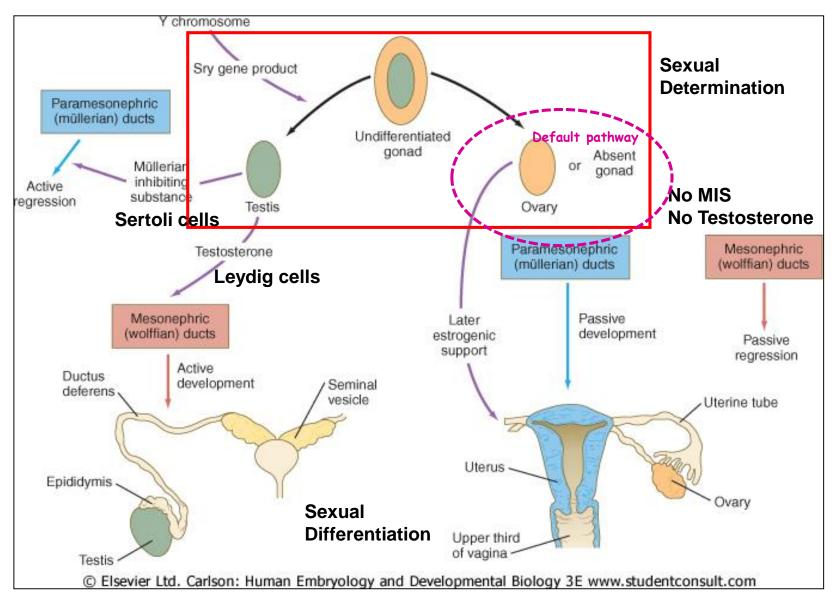

Genital system - Sry gene

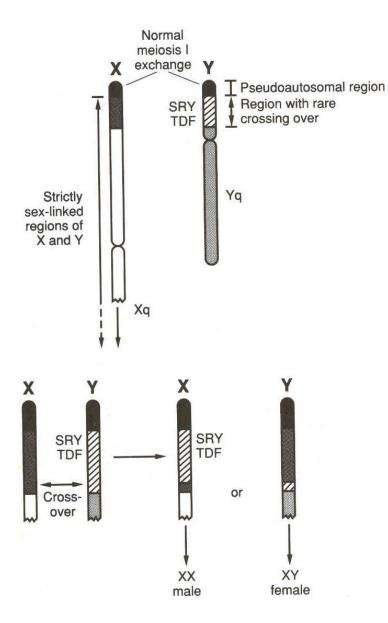

Pairing of X and Y chromosomes in pseudoautosomal region during meiosis

Rare crossing-over causes translocation of SRY to X chromosome: XY females or XX males

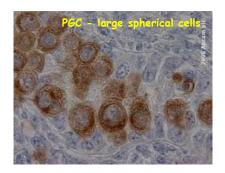

Genital system - Primordial germ cells

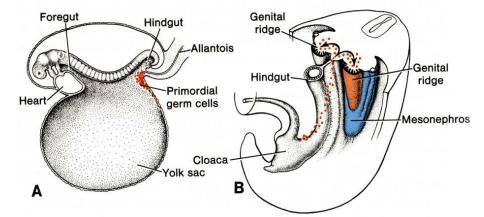

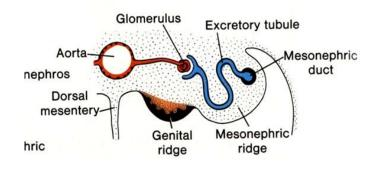

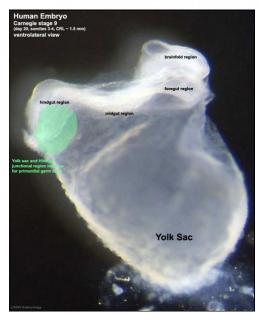

Primordial germ cells (PGC)

- first recognizable at day 24
- from epiblast-derived extraembryonic mesoderm
- · few cells among endodermal cells of the yolk sac
- they migrate through the dorsal mesentery of the hindgut
- migrate towards genital rigdes (plicae genitales)
- proliferate during migration
- reach genital ridges on week 6 of gestation

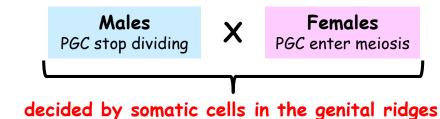

Genital system - migration of PGC into gonadal anlagen

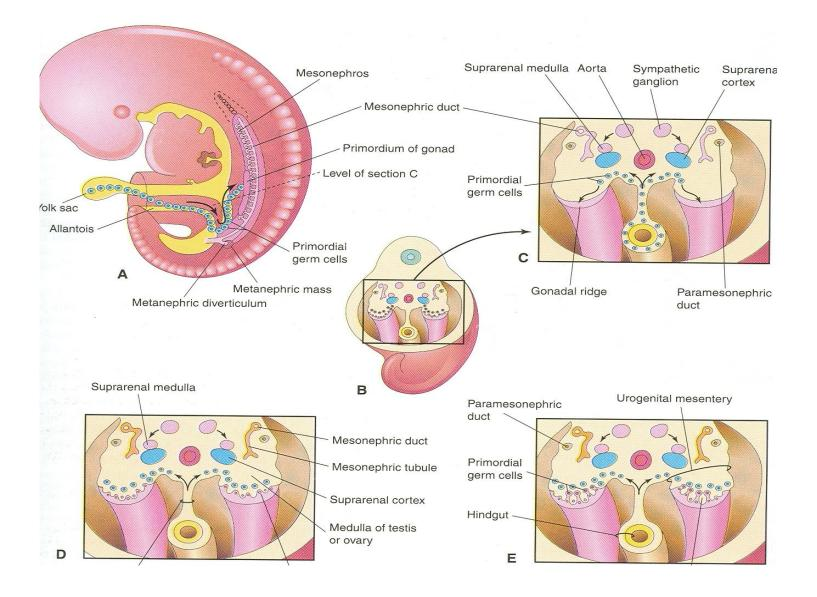

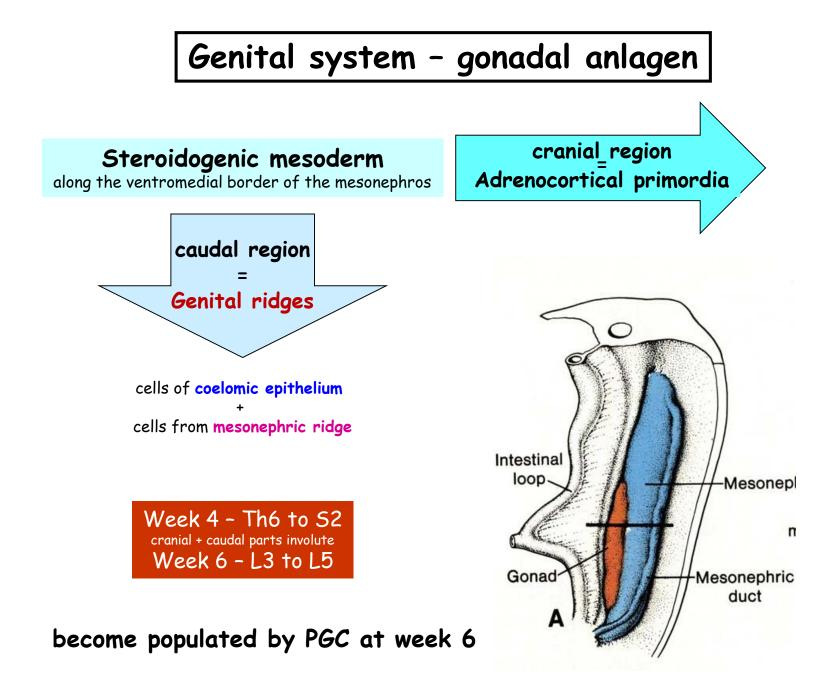

Genital system - indifferent gonade (week 6)

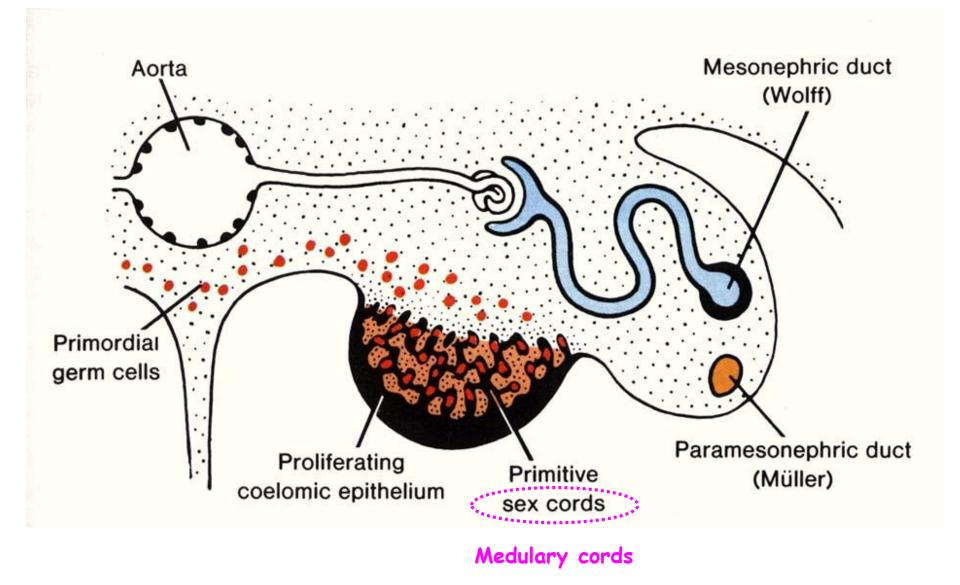

Genital system - Descent of the testes

"Prerequisites + driving forces" for the descent of testes:

- testes enlargement
- atrophy of mesonphros allows for caudal movement
- tension of gubernaculum
- atrophy of paramesonephric ducts move to unquinal canal
- enlargement of processus vaginalis peritonei (6th month)
- increased intraabdominal pressure ?

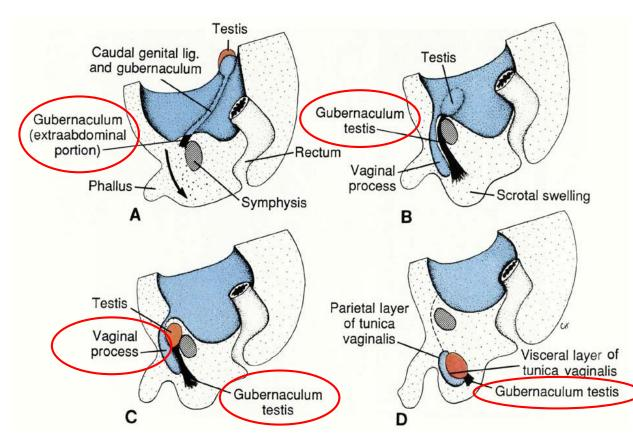

Gubernaculum - originates from caudal portion of genital ridge

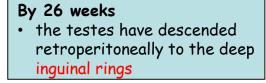

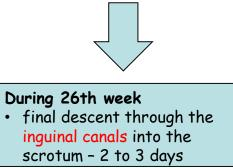

NOTES

More than 97% of full-term newborn males have both testes in the scrotum

During the first 3 months after birth, most undescended testes descend into the scrotum

Spontaneous testicular descent does not occur after the age of one year

Genital system - Descent of the testes

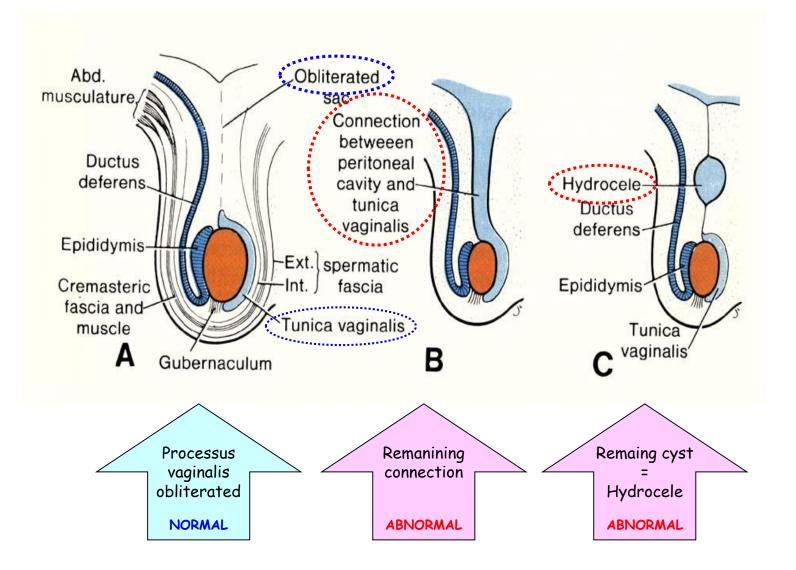

Genital system - Differentiation of the testes

Late 6th week

Cord cells differentiate to Sertoli cells (meiosis-inhibiting factor, anti-mullerian substance, androgen binding factor)

Tunica albuginea develops (sets barrier between coelomic epithelium and testis cords)

Cord cells form seminiferous tubuli, tubuli recti, and rete testis

Rete testis joints ductli efferentes that are derived from mesonephric ducts (5th to 12th)

Week 8 to 18

Leydig cells develop and function in developing testis

- from coelomic epithelia and mesonphros
- produce testosteron
- support development of Wolfian (mesonephric) duct
- · support development of external genitalia

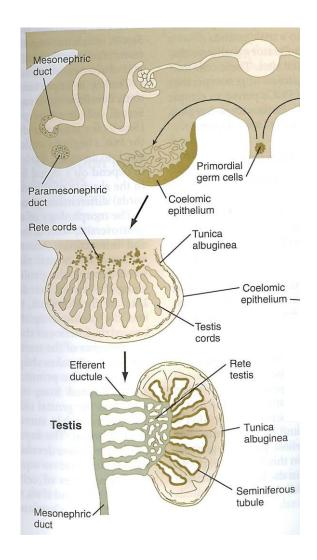

Genital system - Differentiation of the ovaries

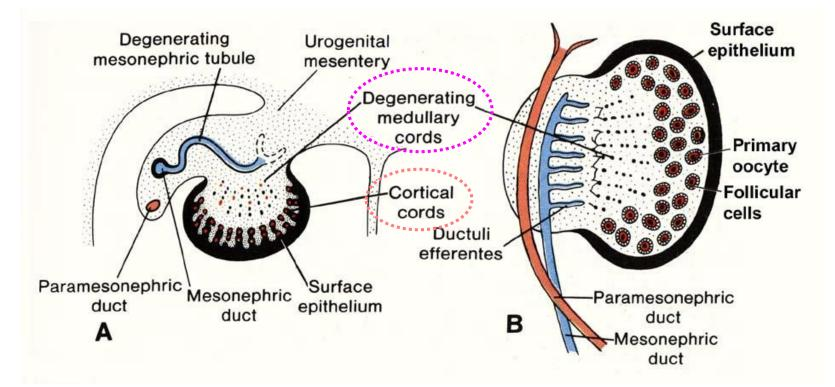

- PGC concentrate in the cortical region
- PGC proliferate (max until week 22) and then enter meiosis arrest in prophase
- Ovarian follicles develop (somatic cell contribution is not understood)
- Transient rete ovarii develops in medullary region
- Medulla contains connetive tissue and vasculature derived from mesonephros

Genital system - Sexual duct system - Indifferent stage

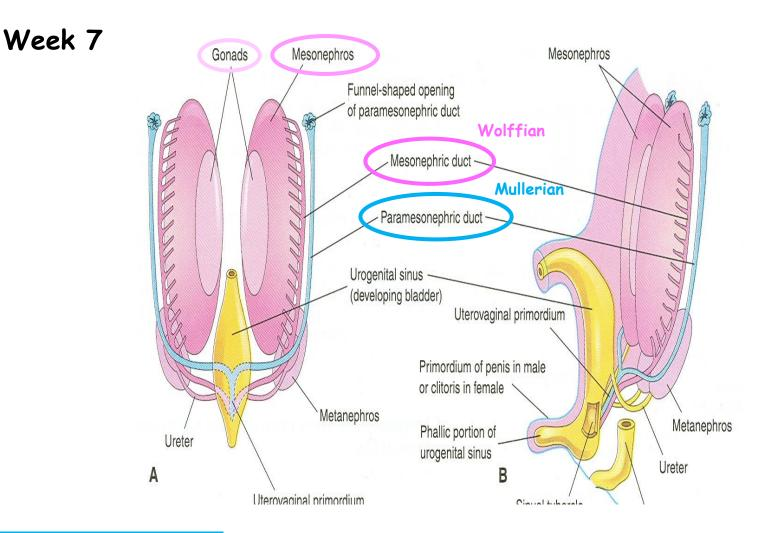

Paramesonephric duct Develops at days 44 to 48 Cranially opens to coelomic cavity

Genital system - Sexual duct system - Male

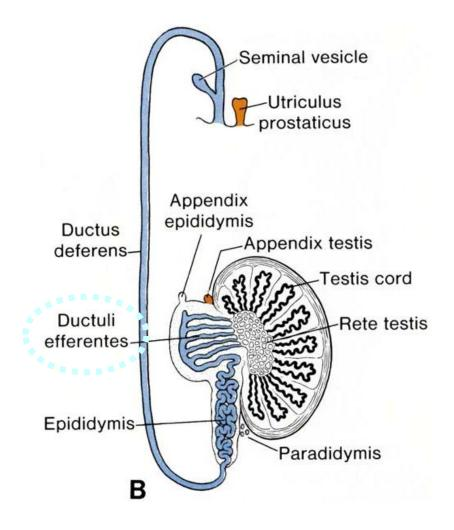

Mesonephric ducts (Wolffian)

- Ductus epididymis
- Ductus deferens
- Ductus ejaculatorius
- Seminal vesicle

Paramesonephric ducts (Mullerian)

regresses in week 8 (anti-M hormone)

- Appendix testis (cranial part)
- Utriculus prostaticus (caudal part)

Mesonephros

- Ductuli efferentes
- Paradidymis (under the testis, nonfunctional)

Genital system - Sexual duct system - Female

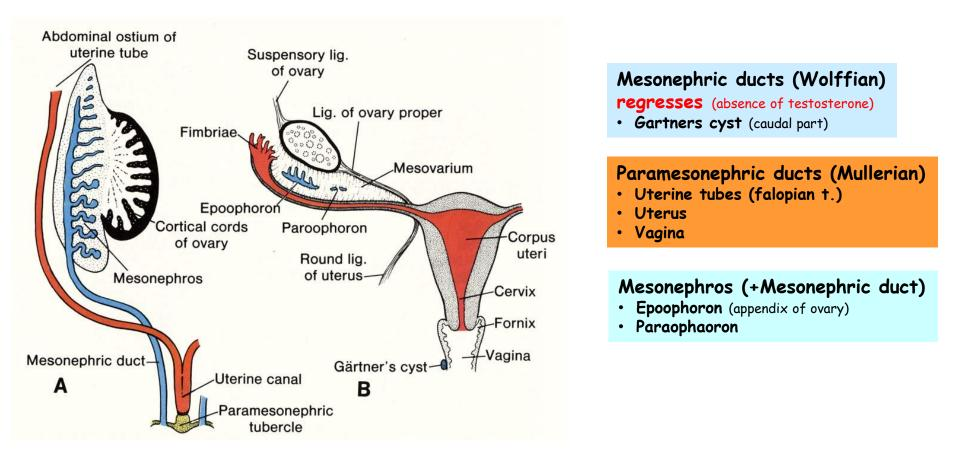

Genital system - Sexual duct system - Uterus

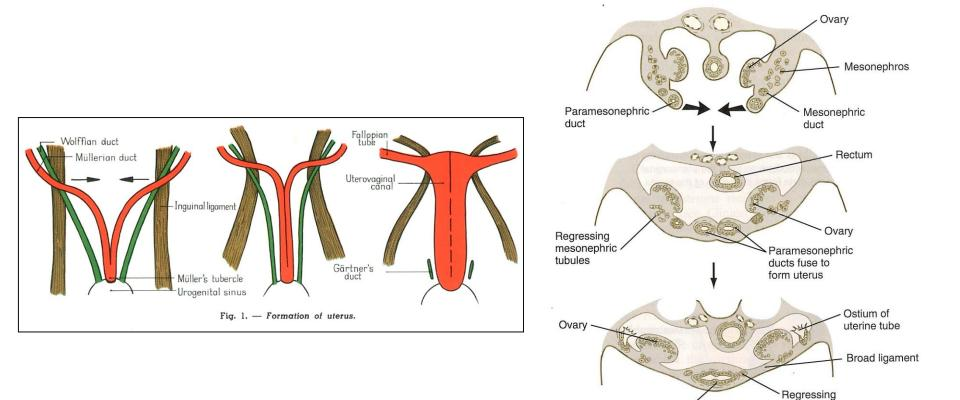

mesonephric duct

Uterus

Genital system - Duct system - Uterovaginal channel

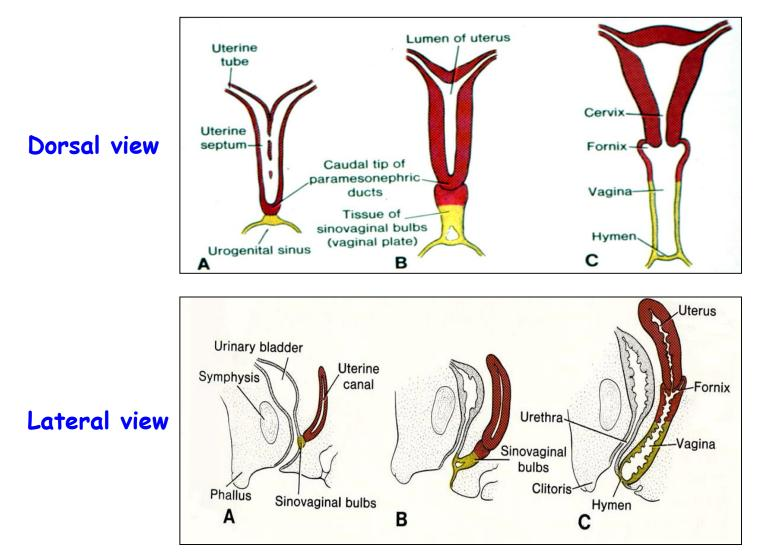

Paramesonephric (Mullerian) ducts fuse to form uterus and upper 1/3 of vagina

Genital system - Uterovaginal channel - Anomalies

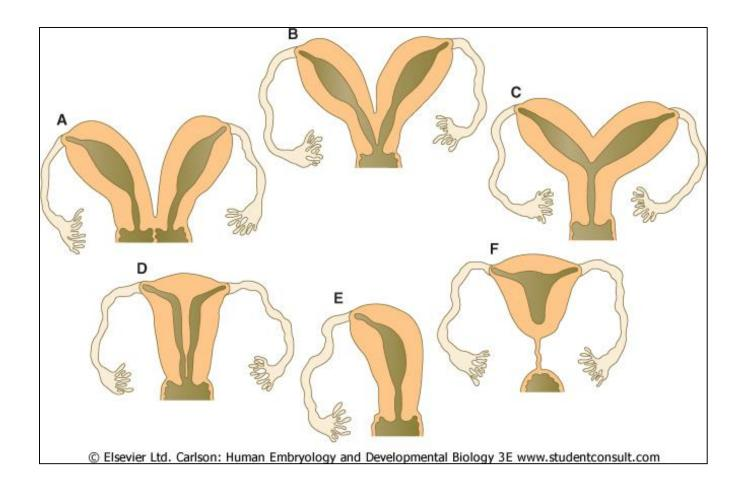

Genital system – External genitalia – Indifferent stage

They are derived from a complex mesodermal tissue located around cloaca.

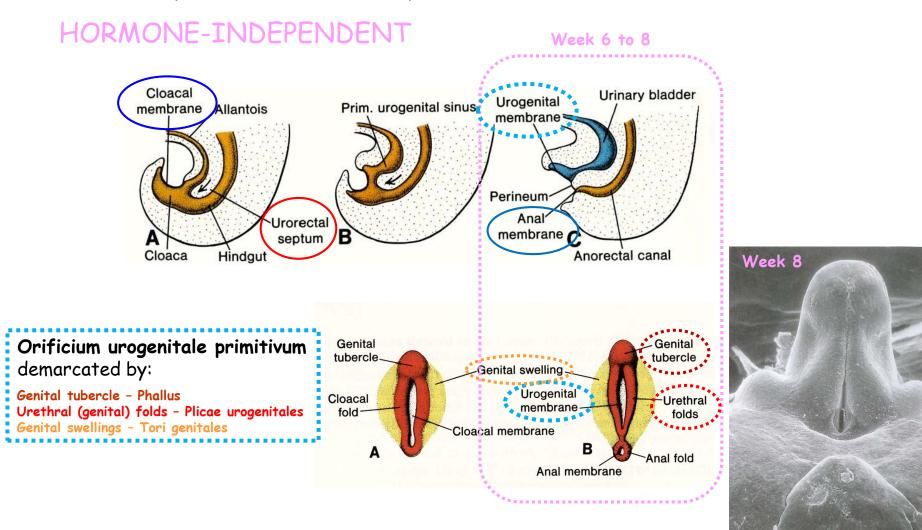

Genital system - External genitalia - Dimorphism

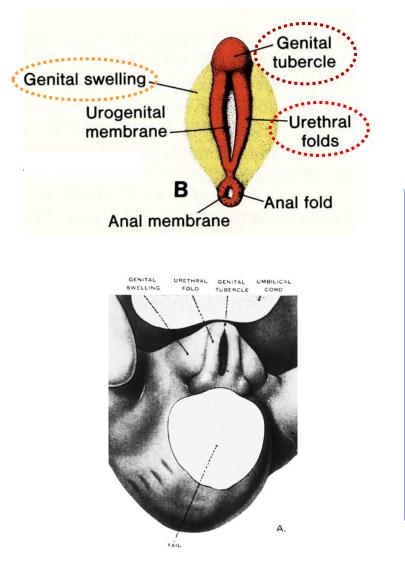

Week 9 to 13

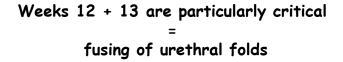

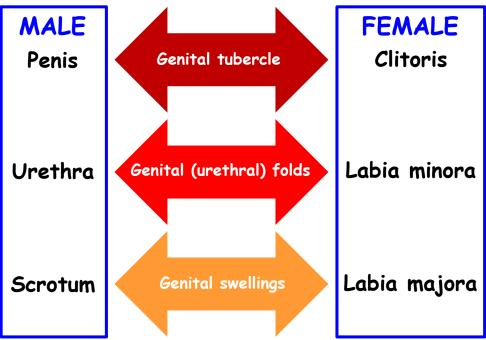

Genital system – External genitalia – Male

Influenced by dihydrotestosterone

Influenced by testosterone

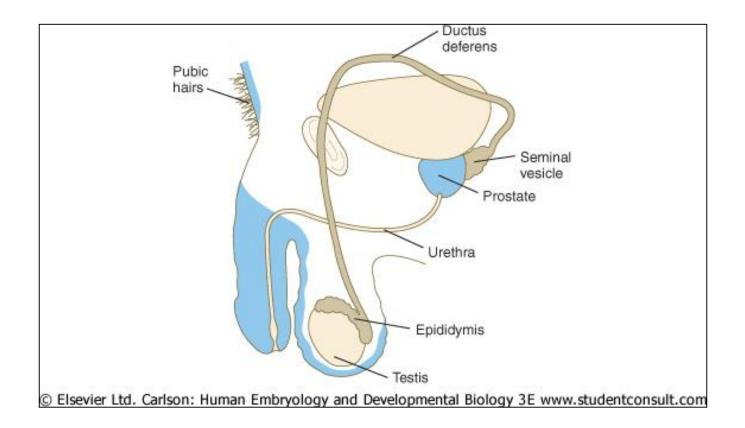

Genital system - External genitalia - Male

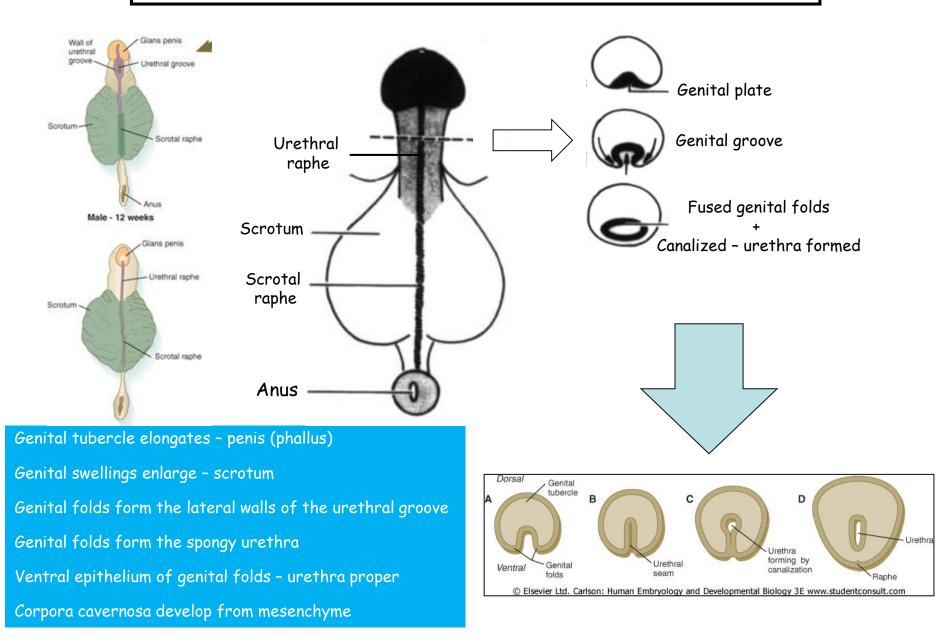

Genital system - External genitalia - Urethral orifice

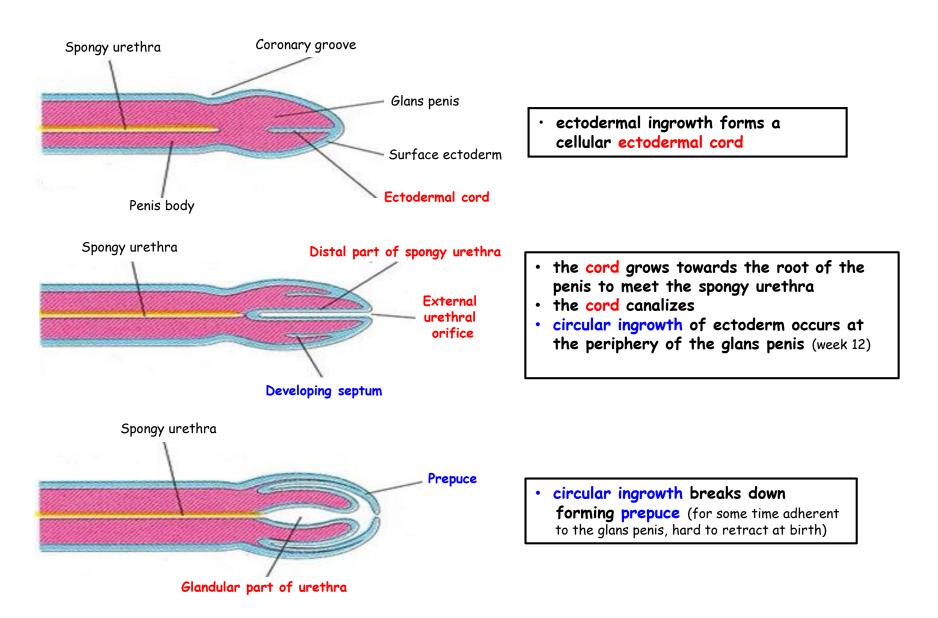

Genital system – External genitalia – Male hypospadia

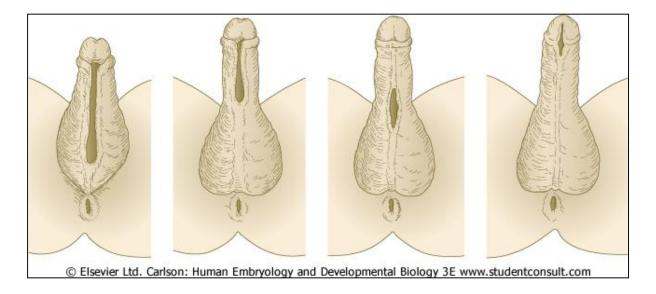

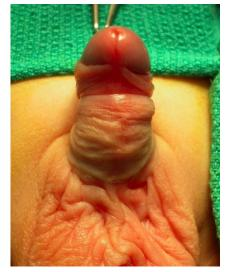

Normal midline raphe

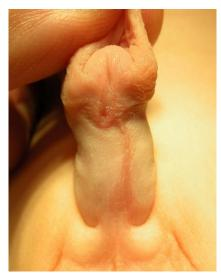

Raphe off center

Genital system - External genitalia - Female

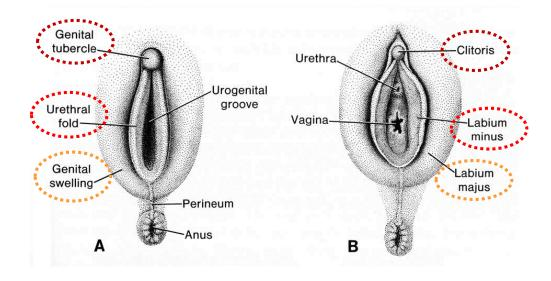

urethra and vagina open into vestibule = from urogenital sinus

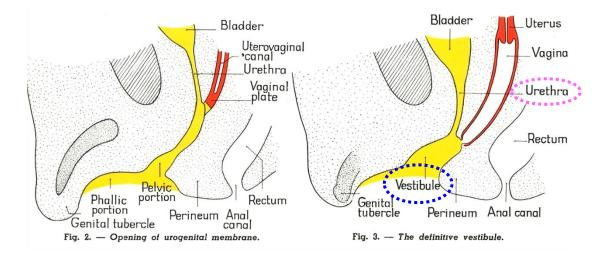

urethra develops from the more cranial part of urogenital sinus – equivalent to prostatic urethra

Temporary organ

Functions

- 1) transport (water, oxygen, carbon dioxide, nutrients, antibodies, drugs, waste, ...)
- 2) metabolism (synthesis of glycogen, cholesterol, fatty acids)
- 3) hormonal production
- steroids: progesteron, estrogen maintenance of pregnancy
- peptides: human chorionic gonadotropin, human placentar lactogen, relaxin, leptin, growth factors)

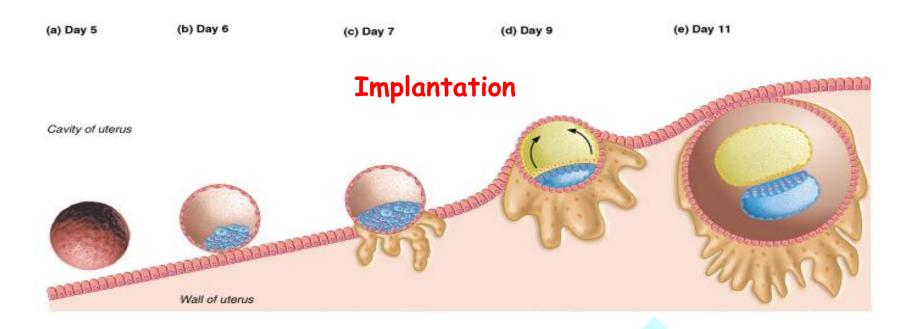

Copyright @ Pearson Education, Inc., publishing as Benjamin Cummings.

Syncytiotrophoblast invades the sorrounding stroma

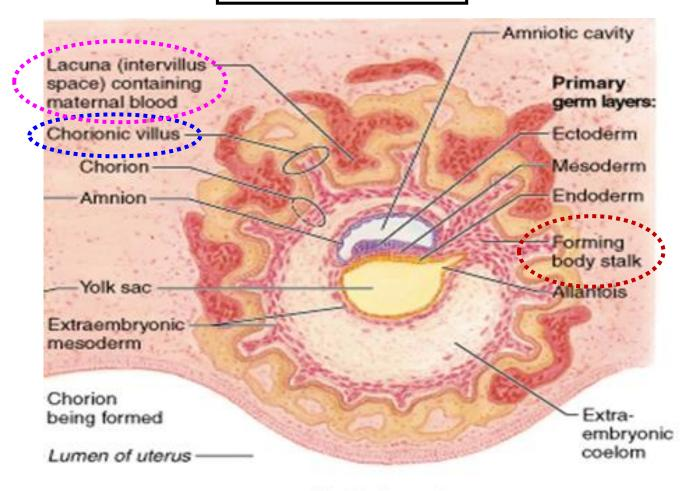

(c) 16-day embryo

Chorionic villi - finger like projection of embryonic tissue that come in contact with bleeding endometrium Decidual cells - fibroblast of endometrium (large, cuboidal, very active proteosynthesis) Placenta - thick disk made by decidua and chorionic villi (formed at the start of month 4)

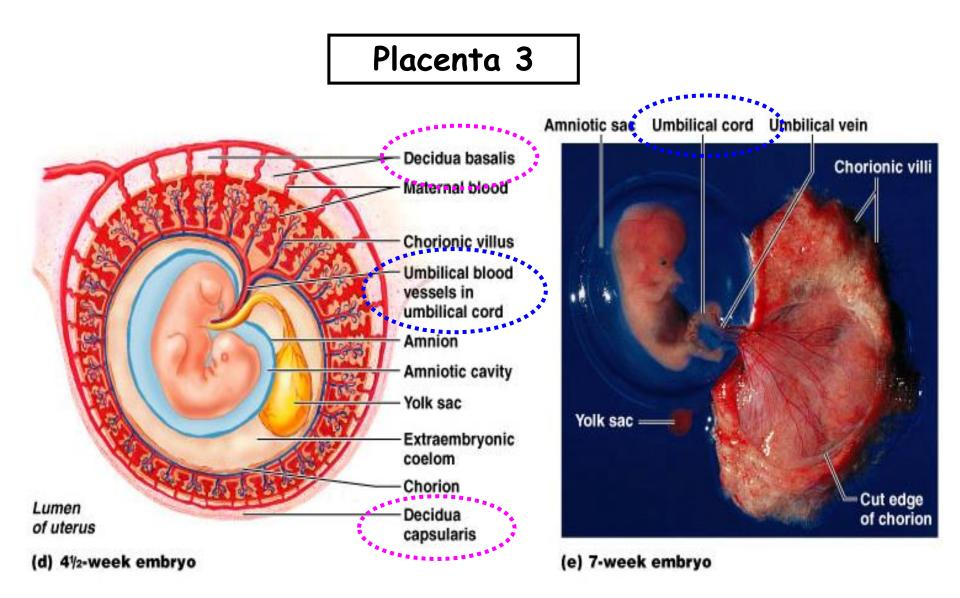

Decidua basalis - between embryo and myometrium Decidua capsularis - between embryo and the uterine lumen (thins as the embryo grow) discoid 15 - 20 cm 400 - 600 g

Placenta 4

Discoidalis + Hemochorialis

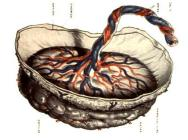

- pars fetalis chorion plate, chorion villi (anchored, free = terminal)
- pars materna decidua basalis
- intervilous spaces develop from lacunes

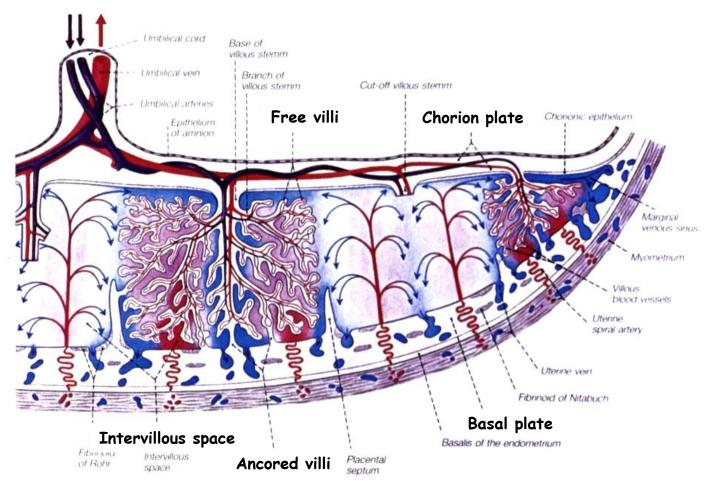

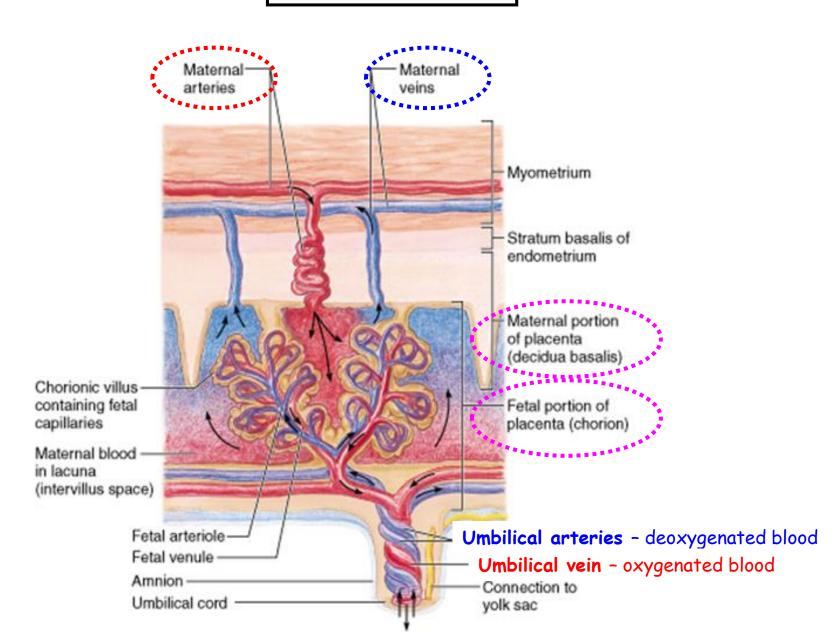

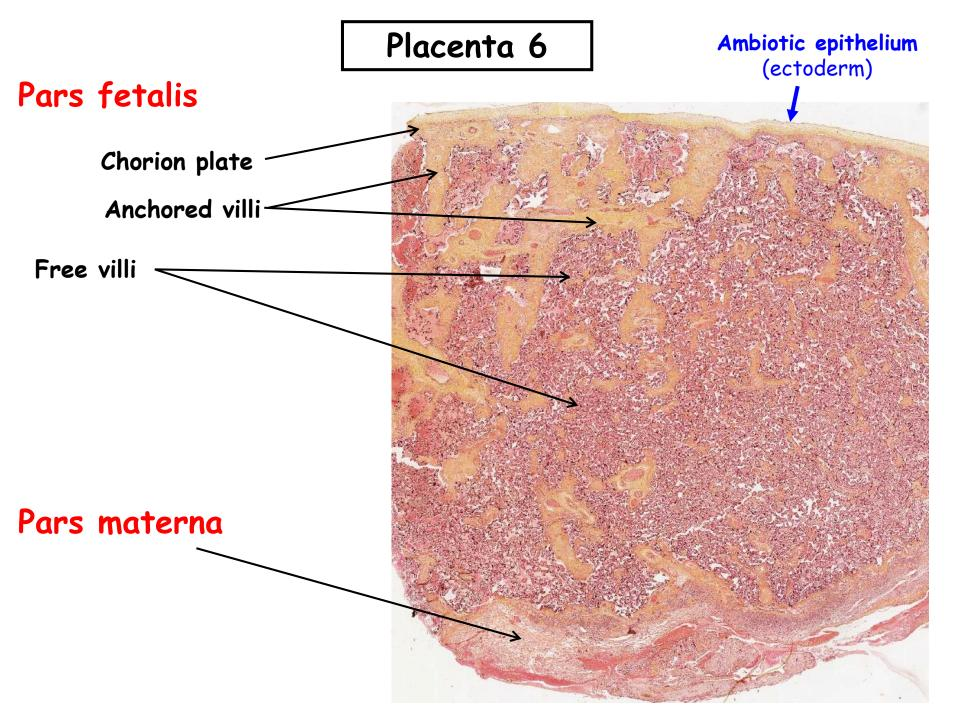

Chorion plate

Anchored villus

> Free (terminal) villi (crossections)

Placenta 8 - Free villi

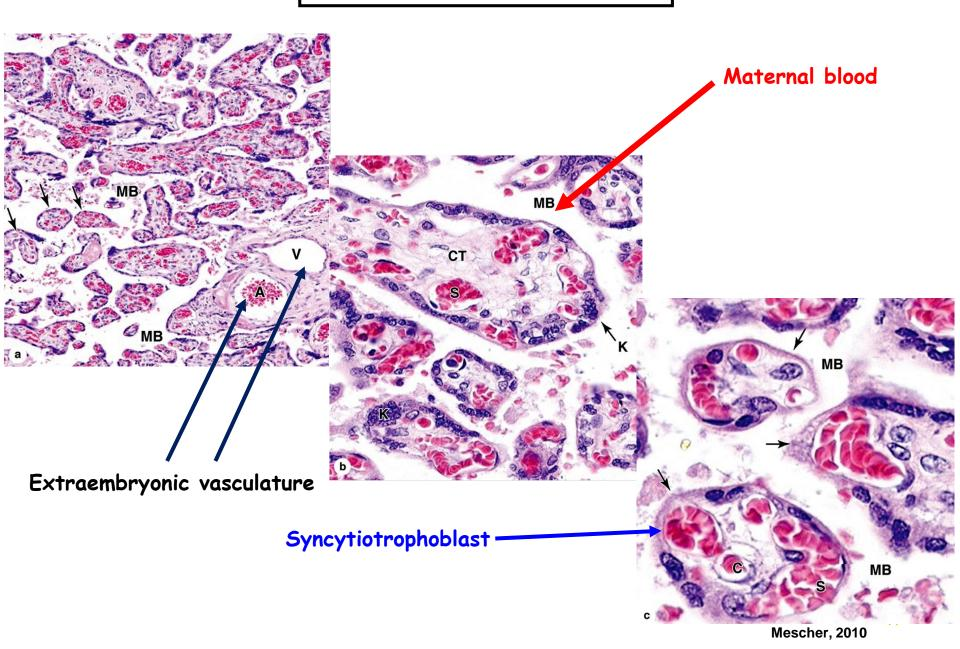

Placental barrier

Until mid pregnancy

- capillary endothelium
- basal lamina of endothelium
- mucous connective tissue
- cytotrophoblast
- basal lamina of syncytiotrophoblast
- syncytiotrophoblast

Since month 5

- capillary endothelium
- basal lamina of endothelium
- basal lamina of syncytiotrophoblast
- syncytiotrophoblast

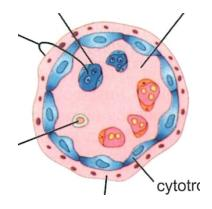

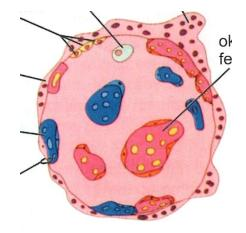

Thank you for your attention !

Questions and comments at: ahampl@med.muni.cz