**Assign the structures with correct labels**

Oral epithelium • Mesenchyme (ectomesenchyme) • Dental lamina • Dental bud • Dental papilla • Enamel organ • primordium of permanent tooth • Inner enamel epithelium • Outer enamel epithelium • Stellate reticulum • Ameloblasts • Odontoblasts • Degenerating dental lamina • Dental follicle • Bone • Dental pulp • Cervical loop (epithelial root sheet of Hertwig) • Dental cap • Bell stage • Periodontal ligament



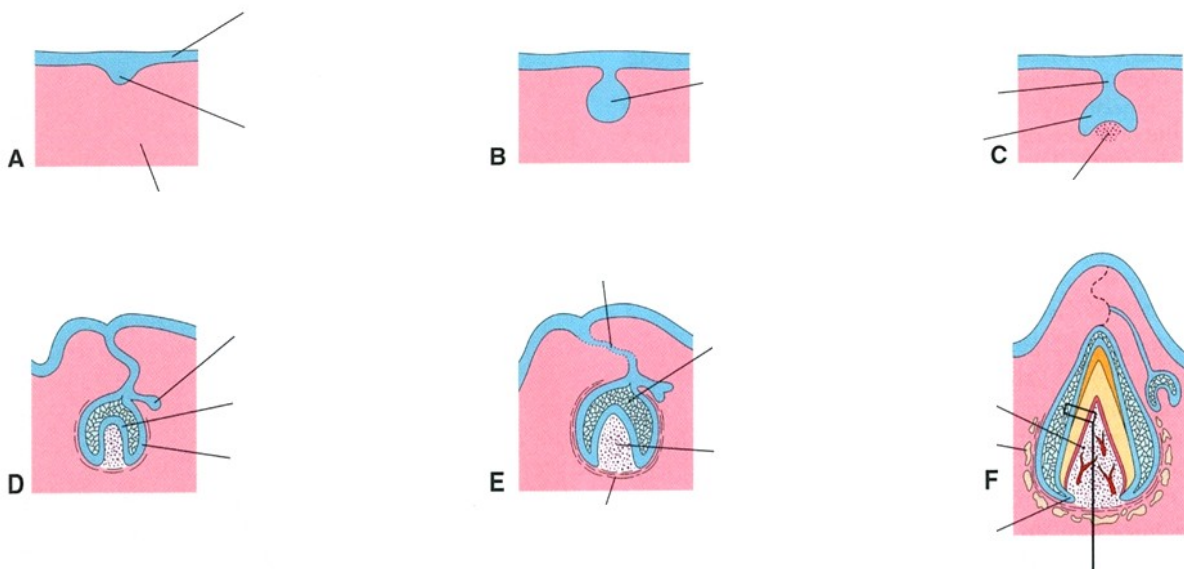

**Assign the structures with correct labels**

Oral epithelium • Mesenchyme (ectomesenchyme) • Dental lamina • Dental bud • Dental papilla • Enamel organ • primordium of permanent tooth • Inner enamel epithelium • Outer enamel epithelium • Stellate reticulum • Ameloblasts • Odontoblasts • Degenerating dental lamina • Dental follicle • Bone • Dental pulp • Cervical loop (epithelial root sheet of Hertwig) • Dental cap • Bell stage • Periodontal ligament