Leukemia. Lymphomas. (WHO classification)

Markéta Hermanová

Leukemia (hemoblastosis)

- Diffuse replacement of normal BM by leukemic cells with their subsequent variable accumulation in peripheral blood (=leukemization)
- Infiltration of peripheral organs (liver, spleen, lymph nodes, meninges, gonads,....)

Lymphoma (hemoblastoma)

- Neoplastic/lymphoma cells form tumor/neoplastic mass (nodal and/or extranodal)
- Lymphomas may also present by leukemic infiltrates and leukemias also form solid neoplastic massess

Hematooncology

- Mutations that inhibit normal differentiation and maturation of progenitor cells, or mutations disrupting the regulation of progenitor and precursor cells by growth factors
- ⇒ Inregulated clonal expansion of immature hematopoietic cells → inhibition of normal hemopoiesis → release of immature blast into circulation, infiltration of peripheral organs

Hematooncology

Myeloid neoplasms

- from stem cells that normally give rise to the formed blood elements (granulocytes, red cells, platelets)
- 3 categories
 - → acute myelogenous leukemias
 - → myeloproliferative disorders
 - → myelodysplastic syndromes

Lymphoid neoplasms/lymphomas

- \rightarrow non-Hodgkin lymphomas
- (incl. lymphocytic leukemias and plasma cell dyskrasias)
- → Hodgkin lymphomas
- Histiocytic neoplasms

LYMPHOID NEOPLASMS (B-cell) - cells of origin

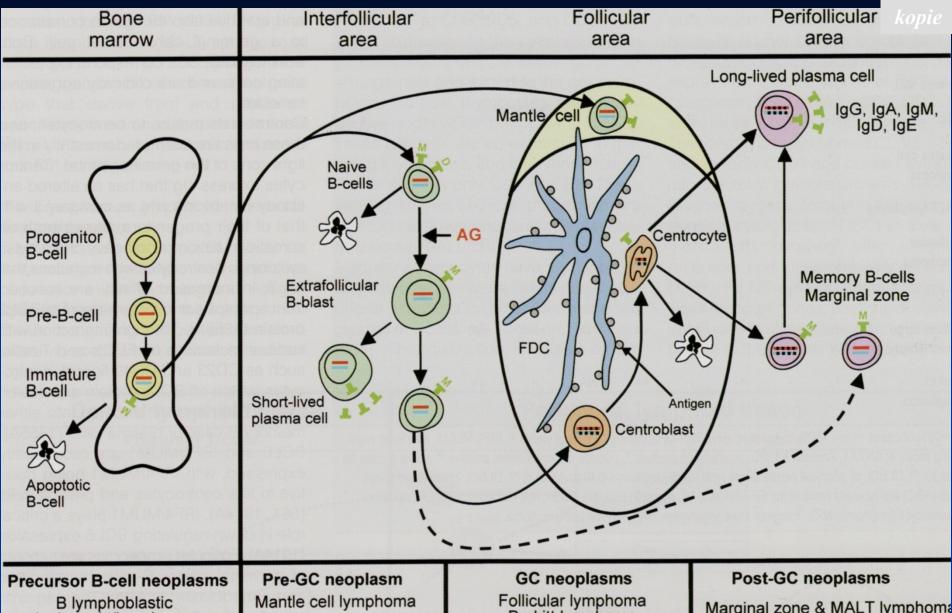

leukaemia/lymphoma

Burkitt lymphoma DLBCL (some) Hodgkin lymphoma

Marginal zone & MALT lymphoma Lymphoplasmacytic lymphoma CLL/SLL, DLBCL(some) Plasma cell myeloma

LYMPHOID NEOPLASMS (B-cell) — immunophenotype of cells of origin

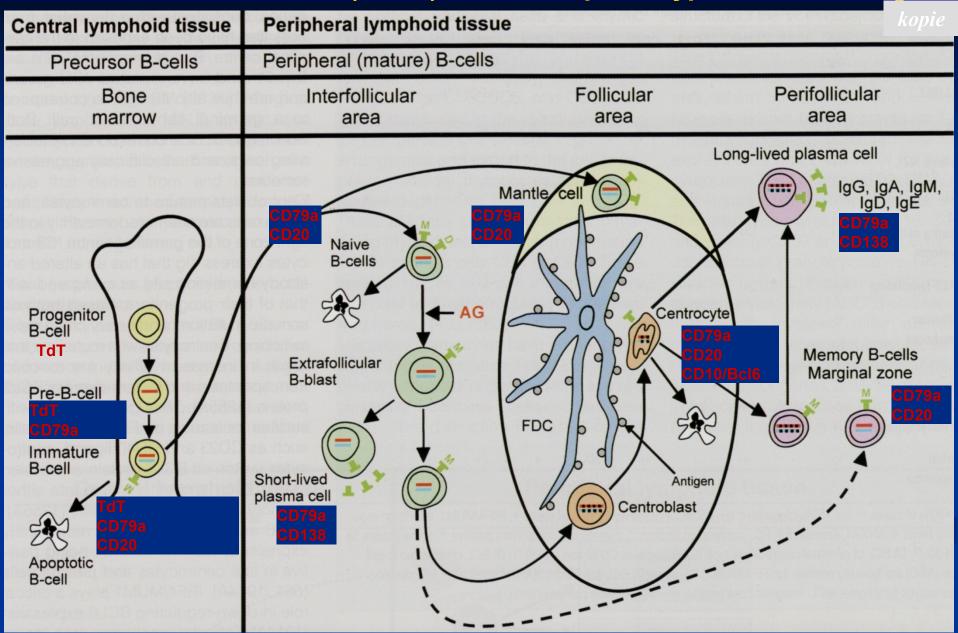

T LYMPHOID NEOPLASMS - CELLS OF ORIGIN

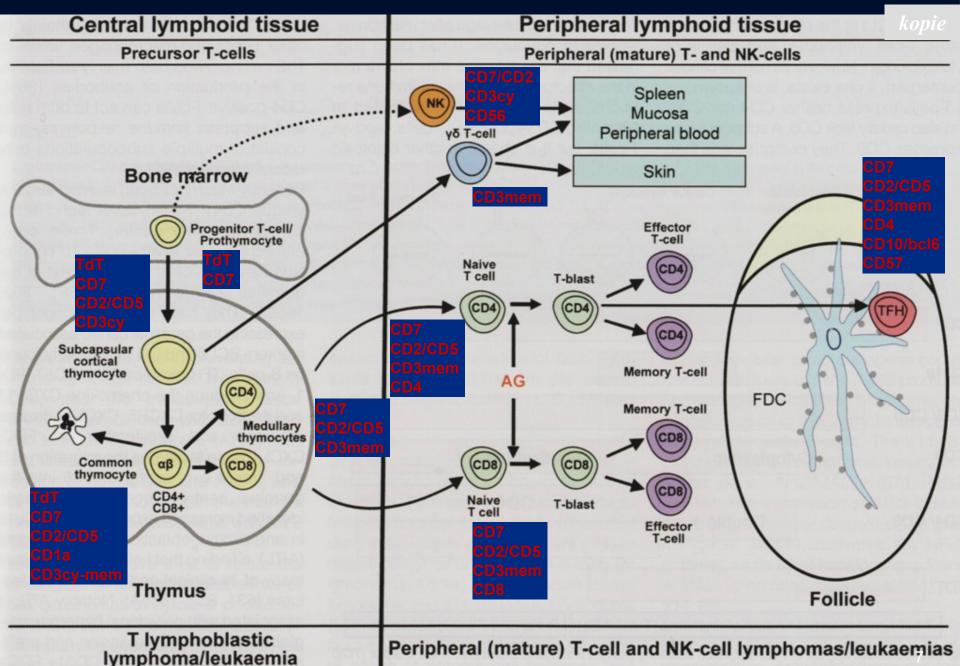

WHO classification of lymphomas

- B-cell neoplasms
- 1. precursor B-cell neoplasms
- 2. peripheral B-cell neoplasms
- T-cell neoplasms
- 1. precursor T-cell neoplasms
- 2. peripheral T-cell neoplasms
- Hodgkin lymphomas
- 1. Classical subtypes
- 2. Lymphocyte predominance

Non-Hodgkin lymphomas/WHO classification

- I. Precursor B-Cell Neoplasms
 - B-cell acute lymphoblastic leukemia/lymphoma (B-ALL)

II. Peripheral B-Cell Neoplasms

- B-cell chronic lymphocytic leukemia/small lymphocytic lymphoma (CLL/SLL)
- B- prolymphocytic leukemia
- Lymphoplasmacytic lymphhoma
- Follicular lymphoma (FL)
- Extranodal marginal zone lymphoma (MALT lymphoma)
- Mantle cell lymphoma (MCL)
- Splenic and nodal marginal zone lymphoma
- Hairy cell leukemia
- Plasmacytoma/plasma cell myeloma
- Diffuse large B-cell lymphoma (DLBCL)
- Burkitt lymphoma

Non-Hodgkin lymphomas/WHO classification

III. Precursor T-Cell neoplasms.

• T-cell acute lymphoblastic leukemia/lymphoma (T-ALL)

IV. Peripheral T-/NK-Cell Neoplasms

- T- cell prolymphocytic leukemia
- Mycosis fungoides/Sézary syndrome
- Peripheral T-cell lymphoma, NOS
- Angioimmunoblastic T-cell lymphoma
- Anaplastic large-cell lymphoma
- Enteropathy-type T-cell lymphoma
- Panniculitis-like T-cell lymphoma
- Hepatosplenic γδ T-cell lymphoma
- NK/T-cell lymphoma, nasal type
- NK-cell leukemia
- Adult T-cell leukamia/lymphoma (HTLV1)

Neoplasms of immature B and T cells (precursor B and T cell neoplasms)

1. Precursor -B-cell acute lymphoblastic leukemia/lymphoma

- bone marrow precursor B-cell expressing TdT and lacking surface Ig
- children (peak at age 4), highly aggressive/chemosensitive, leukemic presentation (80 %)
- infiltration of bone marrow, LN, liver, spleen,...
- diverse chromosomal translocation (t(12;21)

2. Precursor-T-cell acute lymphoblastic leukemia/lymphoma

- precursor T-cell (often of thymic origin) expressing TdT
- diverse chromosomal translocations (TCR loci)
- Adolescent males, thymic mass, variable splenic, hepatic, and bone marrow involvement; aggressive
- B-ALL>>>T-ALL

Neoplasms of mature B-cells (peripheral B cells neoplasms)

1. B-chronic lymphocytic leukemia/small lymphocytic lymphoma

- naive B-cell or postgerminal center memory B-cell (CD5+)
- trisomy 12, deletions 11q, 13q, 17p
- adults; bone marrow, lymph nodes, spleen, liver; indolent; transformation into high grade lymphoma Richter's syndrome

2. Mantle cell lymphoma

- naive B-cell of mantles (CD5+, cyclinD1+(promotesG1 to S phase progression)
- t(11;14); cyclinD1 locus/IgH locus
- older males, often extranodal (lymphomatous polyposis); moderately aggressive resistent to therapy

3. Follicular lymphoma

- germinal center B-cell (CD10+, bcl-2+, bcl-6+): centrocytes; centroblasts and immunoblasts
- t(14;18); bcl-2/IgH (bcl-2 (inhibitor of apoptosis) overexpression promotion of the survival of follicular lymphoma cells
- adults; primary nodal, later disseminated; indolent

Spleen, follicular lymphoma

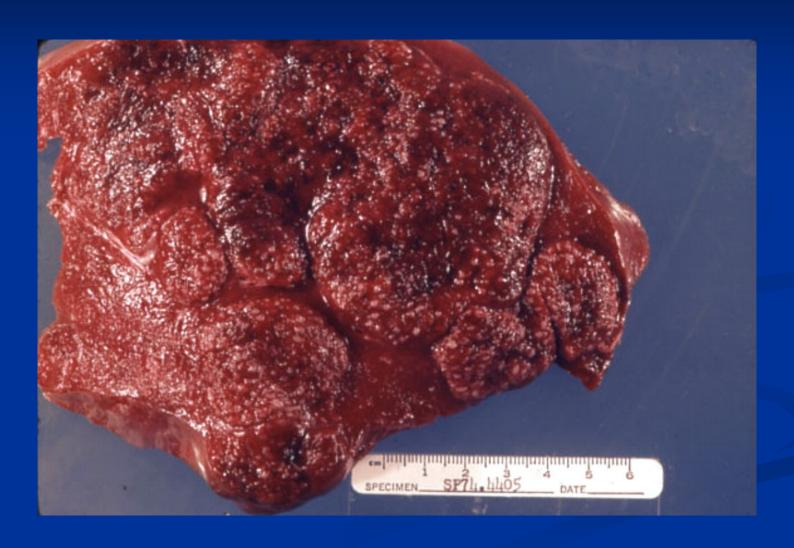

Follicular lymphoma

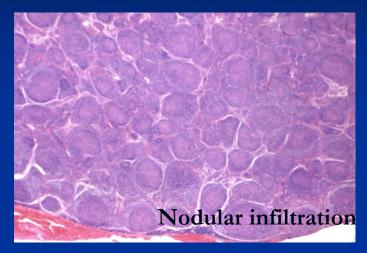

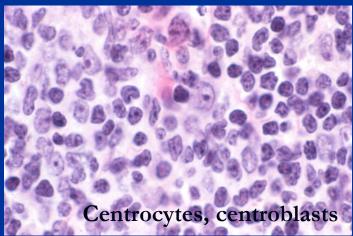

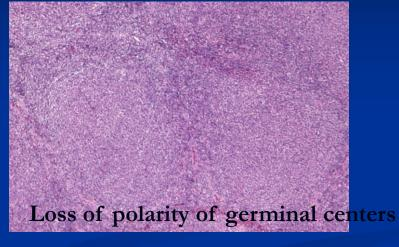

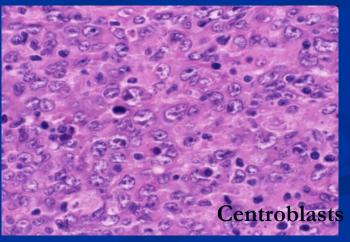

4. Diffuse large B-cell lymphoma

- germinal center or postgerminal center B-cell (centroblasts and immunoblasts)
- diverse chromosomal translocations (bcl-6 rearrangement)
- all ages, usually adults; 40 % extranodal; aggressive

5. Burkitt lymphoma

(African endemic (jaws); sporadic (intestinal); HIV+ related)

- germinal center B-cell (CD10+)?; "starry sky" pattern; high mitotic rate, high apoptotic rate
- t(8;14) (c-myc/IgH), t(2;8) (c-myc/kappa light chains), t(8;22) (c-myc/lambda light chains)
- adolescents, young adults; aggressive, often association with EBV

6. Extranodal marginal zone lymphoma (MALT lymphomas)

- postgerminal center memory B-cell
- extranodal in adults with chronic infalmmation (*Helicobacter pylori* gastritis, Sjogren's syndrome, chronic lymphocytic autoimmune thyreoiditis,...); indolent, possible transformation into high grade lymphoma
- + nodal marginal zone B-cell lymphoma; + splenic marginal zone B-cell lymphoma

Diffuse large B cell lymphoma

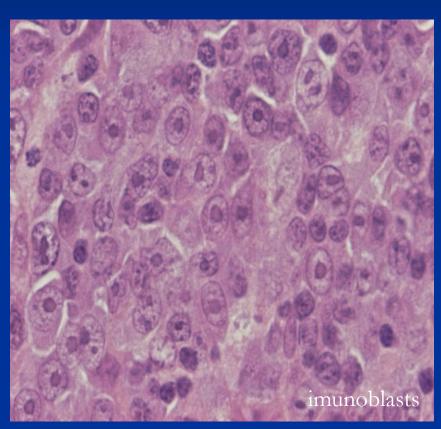

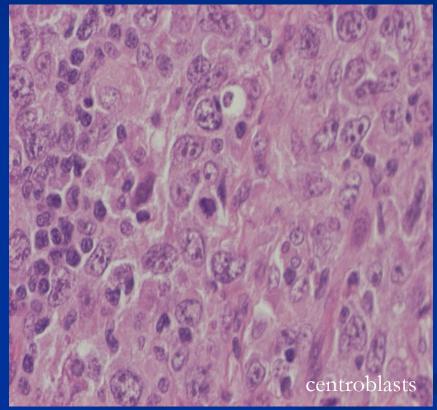

Burkitt lymphoma

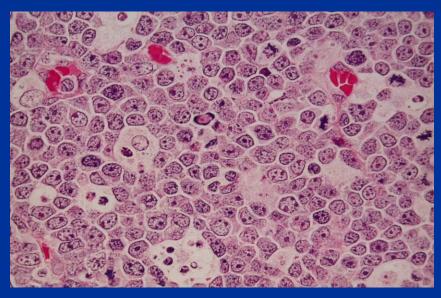

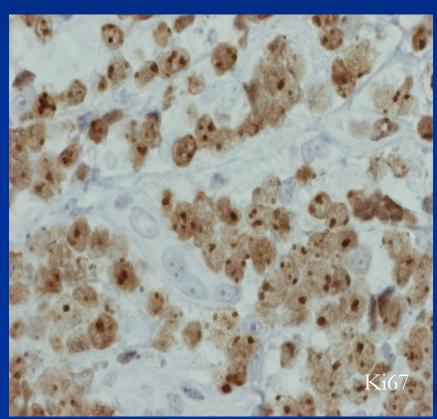

7. Hairy cell leukemia

- postgerminal center memory B-cell (no known the physiological equivalent; hairlike projections)
- no specific chromosomal abnormality
- older males; pancytopenia, infections, bone marrow, liver and spleen infiltration, no lymph nodes involvement; indolent

8. Multiple (plasma cell) myeloma/plasmacytoma

- plasma cell derived from a postgerminal center B-cell; neoplastic cell synthesizes and secretes a single homogeneous immunoglobulin or its fragments (monoclonal neoplastic proliferation of plasma cells)
- diverse reaarangements involving IgH;
- Myeloma: older adults; lytic lesions of bones, primary amyloidosis, renal failure.
- Plasmacytoma: neoplastic plasma cell masses in bone or soft tissues
- + monoclonal gammapathy of undetermined significance; + heavy chain disease;
 +extraosseal plasmacytoma; +primary or immunocyte-associated amyloidosis

9. Lymphoplasmacytic lymphoma

- peripheral CD5- post-germinal center memory B-cell with activated plasma cell differentiation program; neoplastic cells with PAS+ inclusions containing Ig (cytoplasmic Russell bodies and nuclear Dutcher bodies)
- lymph nodes, bone marrow and spleen involvement
- Waldenstrom macroglobulinemia (excess of IgM, hyperviscosity syndrome)
- Indolent

Multiple myeloma

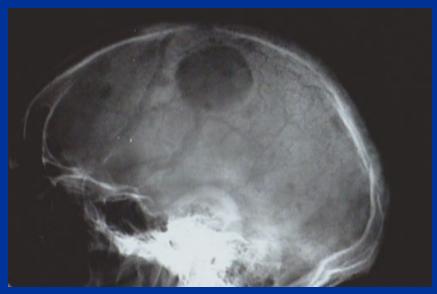

Osteolytic lesions

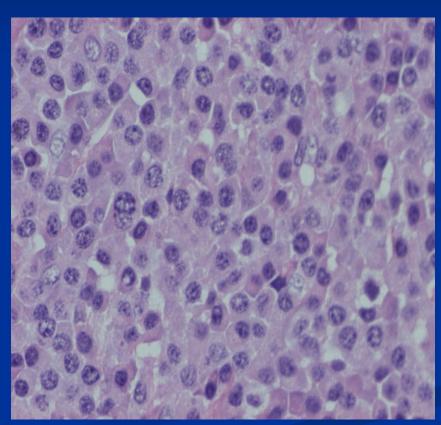

Infiltration by neoplastic plasma cells

Neoplasms of mature B-cells

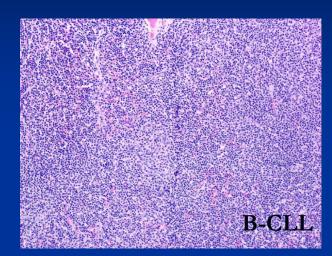

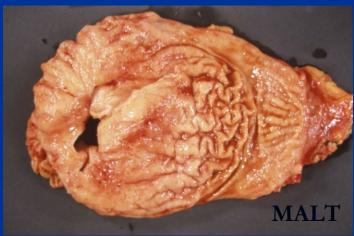

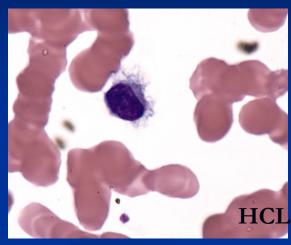

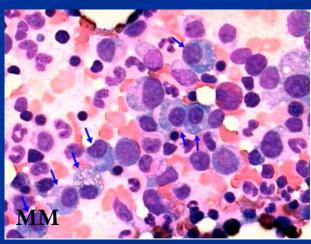

Neoplasms of mature T-cells (peripheral T cells neoplasms)

- 1. Adult T-cell leukemia/lymphoma
- helper T-cell (CD25+; IL-2 receptor)
- HTLV-1 provirus in neoplastic cells
- lymph nodes, bone marrow, hypercalcemia, osteolysus; aggressive
- 2. Anaplastic large cell lymphoma T or null cell
- cytotoxic T cell
- rearangements of ALK
- children, young adults, lymph nodes, soft tissues, skin; aggressive
- 3. Extranodal NK/T cell lymphoma, nasal and nasal typ
- NK cells, cytotoxic T cells (before WHO classification: angiocentric lymphoma)
- nasal (lethal midline granuloma), lung (lymphomatoid granulomatosis), CNS, skin
- aggressive, accompanied with hemophagocytic syndrome
- 4. Enteropathy-type-T-cell lymphoma
- IEL (intraepithelial T cell; CD3+, CD4-, CD8+/-)
- clonal reaarangement of TCR
- often associated with CS (ulcerative jejunitis, therapy refractory sprue)
- aggressive

- 5. Peripheral T-cell lymphoma (unspecified)
- 6. Mycosis fungoides/Sezary syndrome (leukemic)
- helper cells
- no specific chromosomal abnormality
- skin involvement (patches, plaques, nodules or generalized erythema)
- 7. T-chronic prolymphocytic leukemia
- splenomegaly, leukemia
- More aggressive than B-CLL
- 8. T-cell granular lymphocytic leukemia
- CD8+ T cells or CD56+ NK cells (Asia, EBV)
- splenomegaly, neutropenia, associated with autoimmune diseases reumatoid arthritis
- indolent (CD8+); aggressive (CD56+)
- + angioimmunoblastic T-cell lymphoma, panniculitis-like T-cell lymphoma, hepatosplenic γδ T-cell lymphoma

Differences between HL and NHL

Hodgkin lymphoma	Non-Hodgkin Lymphoma
Usually localized to a single axial group of LN (cervical, mediastinal, para-aortic)	Involvement of multiple peripheral LN
Contiguous spreading	Non-contiguous spreading
Mesenteric LN and Waldeyer ring rarely involved	commonly involved
Extranodal rare	Extranodal common
Diagnostic (neoplastic) cells admixed with reactive non-malignant inflammatory cells	Neoplastic/lymphoma cells dominate
B-cell origin	B- or T-cell origin

Hodgkin lymphoma

- neoplastic cells (diagnostic cells) minor fraction (germinal or postgerminal B-cells)
- reactive lymphocytes, macrophages, granulocytes major fraction of tumor mass

Classical HL:

- Nodular sclerosis
- Lymphocyte-rich
- Mixed cellularity
- Lymphocyte depletion
- + Lymphocyte predominance/nodular (diagnostic cells the L&H (pop corn) cells- B phenotype)

Hodgkin lymphoma

Clinical picture

- Painless enlargement of lymph nodes (cervical, mediastinal, paraaortic: often localized to single axial group with spread by contiguity); mesenteric nodes and Waldeyer ring rarely involved, extranodal involvement uncommon
- Young patients
- Night sweats, weight loss

Neoplastic cells in classical HL

- Diagnostic Reed-Sternberg and Hodgkin cells (multiple or single nucleus)
- Lacunar cells

Diagnostic cells – HL, classical

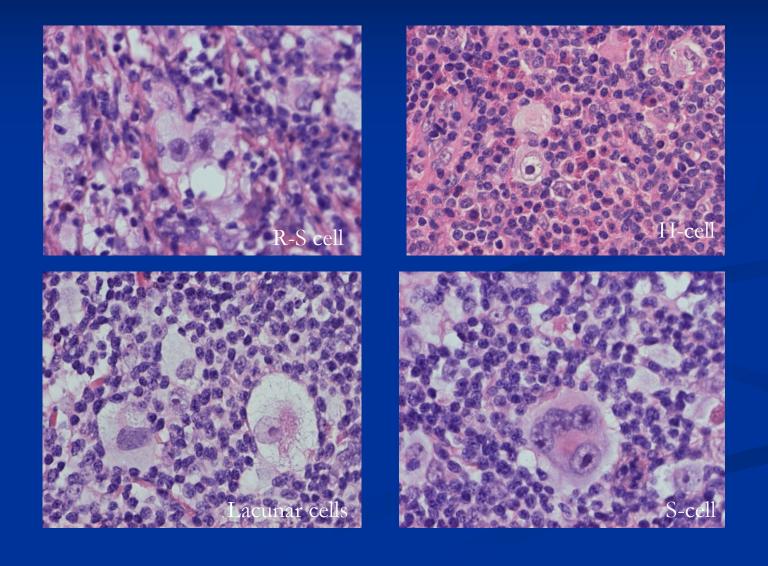

Myeloid neoplasms

- Neoplasms originated from hematopoietic progenitor/stem cells capable of giving rise to differentiated cells of myeloid series
- Cells of the myeloid series
 (erythrocytes, granulocytes, monocytes, platelets)
- Primary involvement of bone marrow (secondary spleen, liver and lymph nodes)
- 3 categories:
- 1. Acute myelogenous leukemias
- 2. Myelodysplastic syndromes
- 3. Chronic myeloproliferative disorders

Acute myelogenous leukemia (AML)

- Peak incidence 15-39 years
- Replacement of normal bone marrow elements by undifferentiated elements (myeloid blasts)
- Hiatus leukemicus
- Immature blasts released into peripheral blood
- Leukemic infiltrates in <u>bone marrow</u>, liver, spleen, lymph nodes....
 - ⇒ Clinical signs of bone marrow failure
 - → anemia (fatigue, palor)
 - → trombocytopenia (abnormal bleeding)
 - → leukopenia (infections fever)
- Generally poor prognosis (60 % remision; 15-30 % disease free for 5 years)

AML classification

- FAB classification
- 1. M0 AML minimally differentiated
- 2. M1 AML without differentiation
- 3. M2 AML with maturation
- 4. M3 acute promyelocytic leukemia
- 5. M4 acute myelomonocytic leukemia
- 6. M5 acute monocytic leukemia
- 7. M6 acute erythroleukemia
- 8. M7 acute megakaryocytic leukemia
- WHO classification
- 1. AML with recurrent chromosomal rearrangements/with genetic aberrations
- t(8;21) favorable prognosis; inv16 favorable; t(15;17) intermediate; t(11q23v) poor
- 2. AML with multilineage dysplasias/with MDS-like features
- with prior myelodysplastic syndrome (very poor prognosis)
- without prior myelodysplastic syndrome (poor prognosis)
- 3. **AML, therapy related** (alkylated agents related; epipodophyllotoxin related) very poor prognosis
- 4. **AML, not otherwise specified** (M0-M7), intermediate prognosis

Myelodysplastic syndromes (MDS)

Clonal stem/progenitor cell disorder characterized by maturation defects (=ineffective maturation of myeloid progenitors) associated with ineffective hematopoiesis and an increased risk of development of AML.

- idiopathic
- therapy-related
- Bone marrow: hypercellular or normo-cellular
- · Peripheral blood: cytopenia of one or more cell lines
- Risk of transformation into AML

(abnormal stem cell clone genetically unstable \rightarrow additional mutations \rightarrow AML

Chronic myeloproliferative disorders

Chronic myelogenous leukemia

Polycythemia vera

Essential thrombocytosis

Primary myelofibrosis

Chronic myelogenous leukemia

- adults, peak incidence in 4th and 5th decade
- cell of origin: pluripotent stem cell
- acquired genetic abnormality: t(9;22); BCR-ABL fusion gene: fusion protein with tyrosinkinase activity; Philadelphia chromosome
- clinical picture: anemia, hypermetabolism due to increased cell turnover: fatigability, weakness, weight loss, anorexia.....slow progression-accelerated phase-blastic crisis (AML-like)
- poor prognosis; therapy: transplantation of bone marrow, imatinib mesylate (inhibitor of the BCR-ABL tyrosine kinase)

Chronic myelogenous leukemia

- Elevated leukocyte count (>100,000 cells μ /l)
- Hypercellular bone marrow
 (hyperplasia of granulocytic and megakaryocytic precursors)
- **Circulating cells:** predominantly neutrofils, metamyelocytes and myelocytes, myeloblasts <5 %
- Extreme hepatosplenomegaly, spleen up to 20 kg
- Extramedullary hematopoiesis

Polycythemia vera

- multipotent myeloid stem cell
- increased marrow production of erythroid, granulocytic and megakaryocytic elements
- symptoms related to the increased red cell mass and hematocrit: plethora, cyanosis owing stangnation and deoxygenation, headache, dizziness, hypertension, GIT symptoms, hyperuricemia due to increased cell turnover, increased risk of major bleeding and thrombosis
- transition into myelofibrosis
- development of AML (treatment related alkylating drugs)

Thank you for your attention.