# Class I cavity

#### Location:

Fissures and pits (palatal surfaces of upper incisors – mainly the lateral incisors, buccal surface of lower molars and palatal surfaces of upper molars).

## Materials:

Amalgam

Composite

Inlay

Glass ionomer cement in combination with composite

Indication for material selection

Amalgam: medium to large cavities.

Composite: small to medium cavities, good oral hygiene and the possibility of securing a completely dry working field required.

Inlay: very large cavities, good oral hygiene required.

Glass ionomer cement in combination with composite: preventive filling, preparation and filling procedure will be taught in the clinical subjects.

Fig. 1: Small, medium and large caries in the fissure  $% \left( 1\right) =\left( 1\right) \left( 1\right)$ 

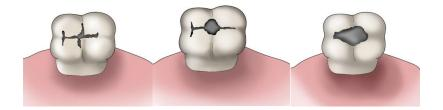

#### **PREPARATION**

#### **Amalgam:**

Access:

From the occlusal surface (caries in fissures), from oral surface (pits on upper incisors and upper molars). From vestibular surface (pits on the lower molars).

Tools for tooth preparation:

Tools for preparation of the cavosurface margin:

Fissure bur, diamond pear-shaped bur or cylinder bur. The bur has a standard grit (blue code). Using of the pear form bur can undermine the proximal ridge. Therefor we prefer to use this bur only in vestoibular and oral part of the cavity.

For finishing of the preparation:

A drill or pear-shaped bur for preparation of undercuts, a fine diamond bur (red code) for smoothing the edges of enamel.

Extention for prevention:

The shape of the cavity should correspond to the shape of the fissure. Oblique or transverse ridge remain preserved as long as they are not undermined by dental carries.

Retention:

A box-shaped cavity whose walls are divergent in the pulpal direction – an undercut.

The principle of resistance:

An amalgam filling is minimally1,5 - 2 mm high, the enamel is supported with dentin everywhere, the cavity does not have any sharp edges. Proximal marginal ridges must not be undermined (during preparation of undercuts we have to proceed with extreme caution, preferably we do not prepare them in the mesial and distal part of the cavity).

Fig. 2.

Guidance of the preparatory instrument and creation of cavity outline. The second lower molar is involved.

We begin with preparation in the middle of the fissure and we guide the bur mesially and distally, orally and vestibulary in the fissure.

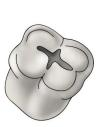

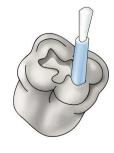

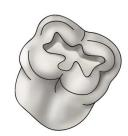

The shape of the individual cavities:

Fig. 3:

A cavity on the upper premolar

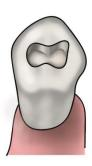

Crista transversalis is preserved in the first lower premolar. We thus prepare two isolated cavities.



## Fig. 4:

The shape of cavities on upper molars. We usually prepare two isolated cavities in the first upper molar, in this way we preserve the crista obliqua.

Komentář [Z1]: Nevím, co zde znamená v obrázku níže zkratka "mde", proto nechávám, v dalším textovém poli zůstávají dva červené otazníky z původního textu

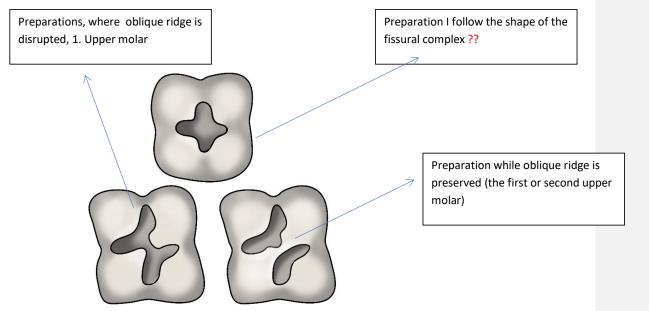

Fig. 5: The shape of cavities on lower molars

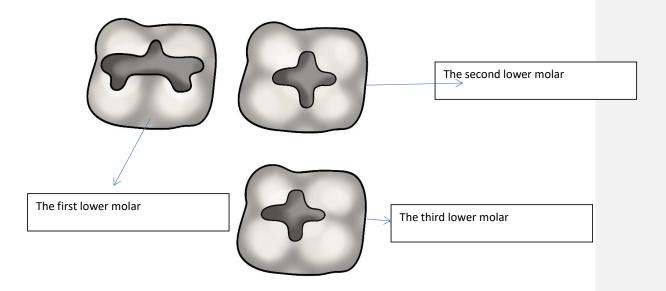

Fig. 6:

A cavity in the pit on the upper incisor (palatal surface ) - the preparation is limited on the carious lesion only

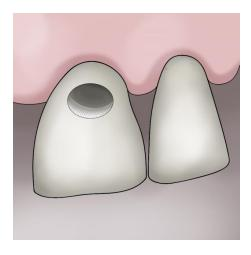

Fig. 7:

Caries in the pit on the first lower molar.

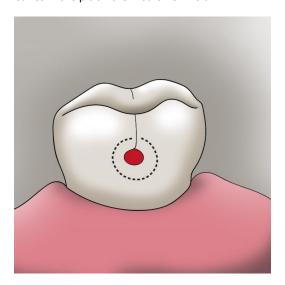

Fig. 8: If caries spreads in the direction towards the occlusal surface and undermines the enamel there, extension on occlusal surface is necessary.

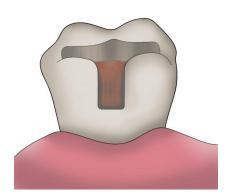

## **MAKING OF THE FILLING**

Filling of the cavity:

A a base of the zinc phosphate cement protects the pulp against thermic irritation.

We fill the cavity in parts and condense amalgam thoroughly.

We form the filling with carvers and smoothen using burnishers, in the next appointment the finishing and polishing is performed (finishing, polishing, and rubber tools).

When smoothening the filling and during its following polishing, we proceed from the middle of the filling to its edges.

## Composite:

The cavity does not have any indercuts. A box is rounded (no sharp edges), no undercuts are prepared. A fissure of diamond bur (cylinder bur) with standard grit (blue) is used.

For finishing of the preparation: Diamond cylinder bur with fine grit (red code).

We do not bevel the enamel.

The principle of preventive extension:

If the caries is small, cavity is limited to the carious lesion. We open the fissures leading to the carious lesion and include them into preparation. We seal the carries of small extent.

The principle of retention:

Acid etching using phosphoric acid is performed, washing, application of the primer bond and light curing follow. The filling material is placed in portions (appr. 1 mm) and each portion is cured.

The principle of resistance:

The thickness of filling is minimally 2 mm, enamel is supported by dentin everywhere, all transitions are rounded with no sharp edges.

Inlay from metal alloy (we use dental precious metal).

Tools for cavity outline:

A fissure of diamond bur (cylinder bur) with standard grit (blue). It is of advantage to use a coneshaped preparation instrument which ensures the divergence of cavity walls.

For finishing of the preparation:

A fine diamond bur (red) for smoothening the edges of enamel. We bevel the enamel in a 45° angle in the outer half.

The outline of class I cavity on molars:

The principle of preventive extension

The cavity takes the whole fissure complex.

The principle of retention:

The surface friction and cement adhesiveness. The cavity is box-shaped, its walls are divergent towards the occlusal surface.

The angle of the divergence is 6° to 15°.

The principle of resistance

The metal inlay is approximately 1.5 mm thick. The enamel must always be supported by dentin, all transitions are rounded.

Composite or ceramic inlay

Unlike during the preparation for a metal inlay, we do not bevel the enamel.

Otherwise, the preparation is identical with the preparation for a metal inlay.

We use composite cement and adhesive technology for cementing (similarly as when making the composite filling). This procedure will be taught in the clinical part of the studies.

Fig. 7: Basic differences in preparation





