

# **ANS vs. somatic NS**

#### **Comparison of Somatic Motor and Autonomic Divisions**

	SOMATIC MOTOR	AUTONOMIC
Number of neurons in efferent path	1	2
Neurotransmitter/receptor at neuron-target synapse	ACh/nicotinic	ACh/muscarinic or NE/ $\alpha$ - or $\beta$ -adrenergic
Target tissue	Skeletal muscle	Smooth and cardiac muscle; some endocrine and exocrine glands; some adipose tissue
Neurotransmitter released from	Axon terminals	Varicosities and axon terminals
Effects on target tissue	Excitatory only: muscle contracts	Excitatory or inhibitory
Peripheral components found outside the CNS	Axons only	Preganglionic axons, ganglia, postganglionic neurons
Summary of function	Posture and movement	Visceral function, including movement in internal organs and secretion; control of metabolism

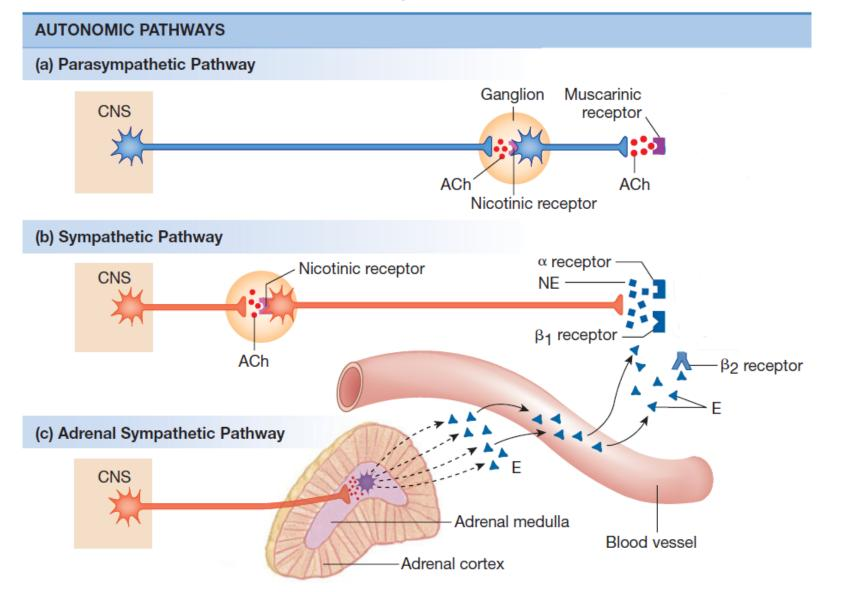

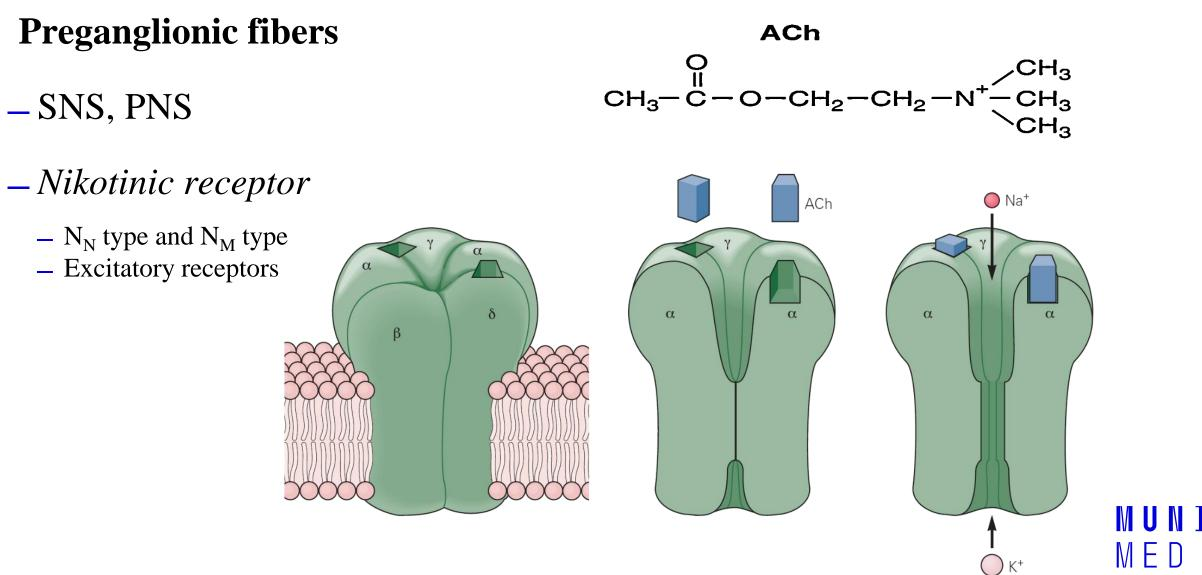

#### **Second messenger systems**

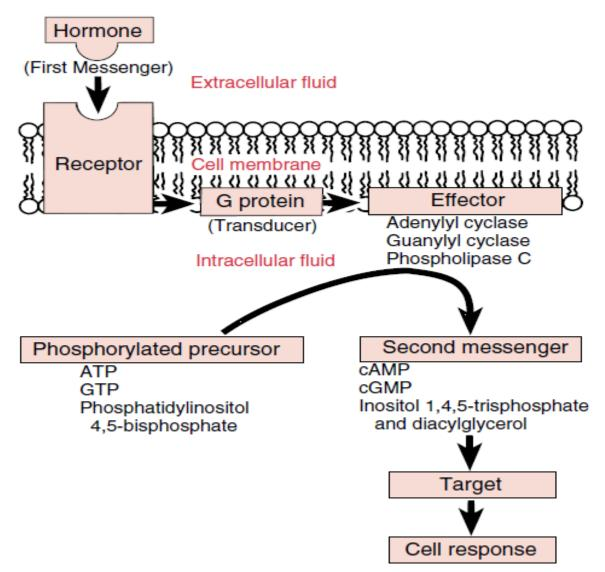

#### **Postganglionic fibers**

– PNS

#### - Muscarinic receptor

- G-protein coupled
- Excitatory receptors (M<sub>1</sub>, M<sub>3</sub>, M<sub>5</sub>)
- Inhibitory receptors  $(M_2, M_4)$

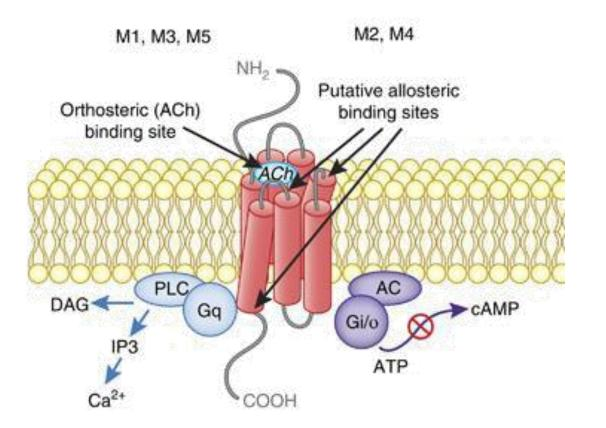

# – Postganglionic fibers – SNS – Adrenergic receptor

- G-protein coupled

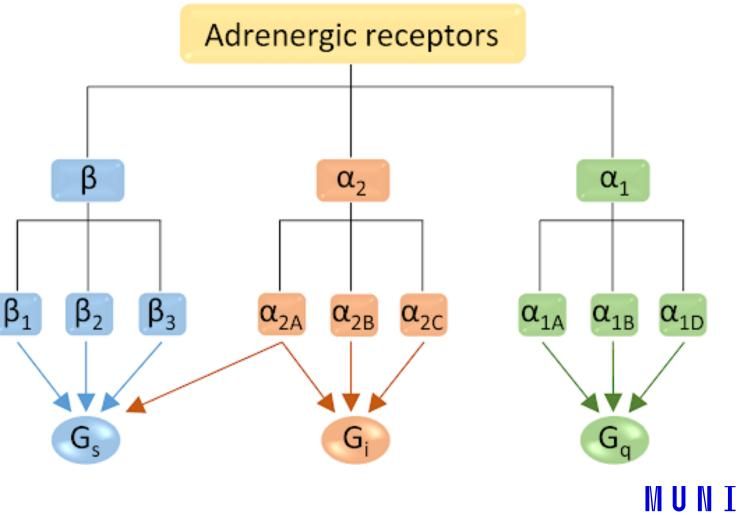

MED

#### Adrenergic receptor

- G-protein coupled
- Type  $\alpha$  –Excitatory receptors
- Type  $\beta$  Inhibitory receptors

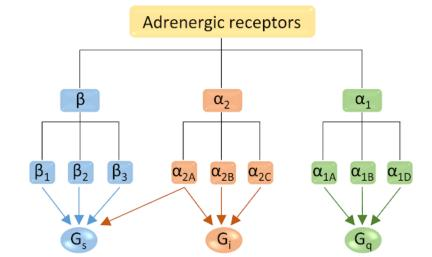

Receptor Type	Primary Mechanism of Action	Examples of Tissue Distribution	Examples of Action	
α <sub>1</sub> α <sub>2</sub>	↑ IP3 and Ca⁺⁺, DAG ↓ cAMP	Sympathetic postsynaptic nerve terminals Sympathetic presynaptic nerve terminals,	Increase vascular smooth muscle contraction Inhibit norepinephrine release, inhibit insulin	
-		beta cell of pancreatic islets	release	
β1 β2	↑ cAMP ↑ cAMP	Heart Liver; smooth muscle of vasculature,	Increase cardiac output Increase hepatic glucose output; decrease	
		bronchioles, and uterus	contraction of blood vessels, bronchioles, and uterus	MUNI
β <sub>3</sub>	↑ cAMP	Liver, adipose tissue	Increase hepatic glucose output, increase lipolysis	MED

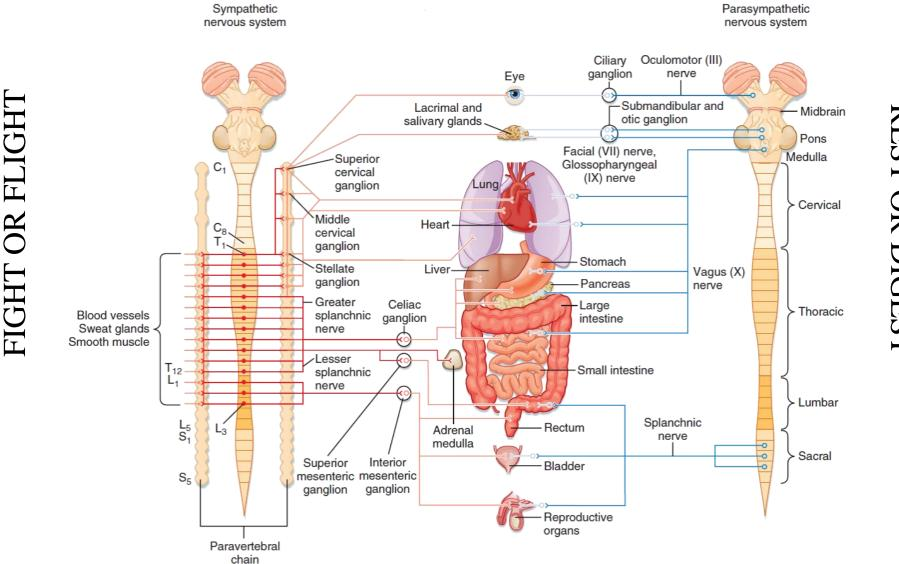

**REST OR DIGEST** 

# **Brain control of ANS**

Autonomic centers—brain stem and hypothalamus

#### 1. Medulla

- Vasomotor center
- Respiratory center
- Swallowing, coughing, and vomiting centers

#### 2. Pons

- Pneumotaxic center
- 3. Midbrain
  - Micturition center

#### 4. Hypothalamus

- Temperature regulation center
- Thirst and food intake regulatory centers

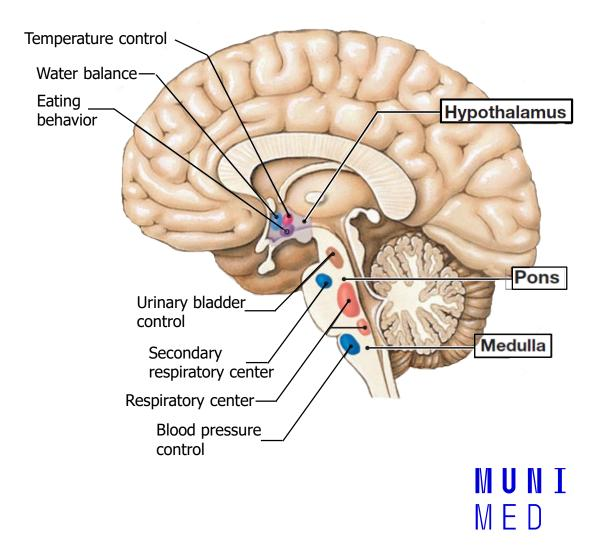

#### **Baroreceptor vs. Chemoreceptor**

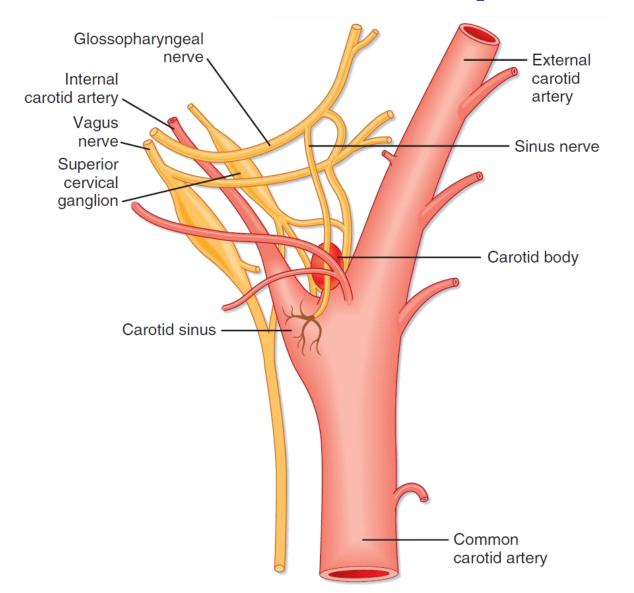

## **Baroreflex I**

Aferent pathway
 Parasympathetic pathway
 Sympathetic pathway

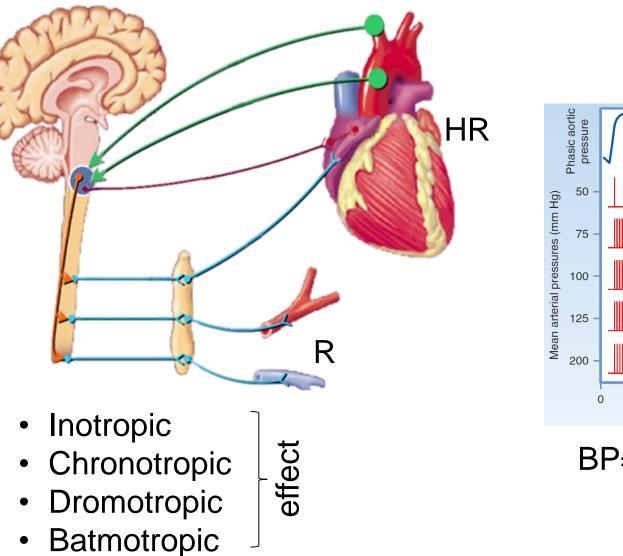

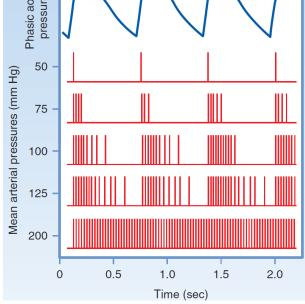

BP=HR x SV x R

# Sinus respiratory arytmie

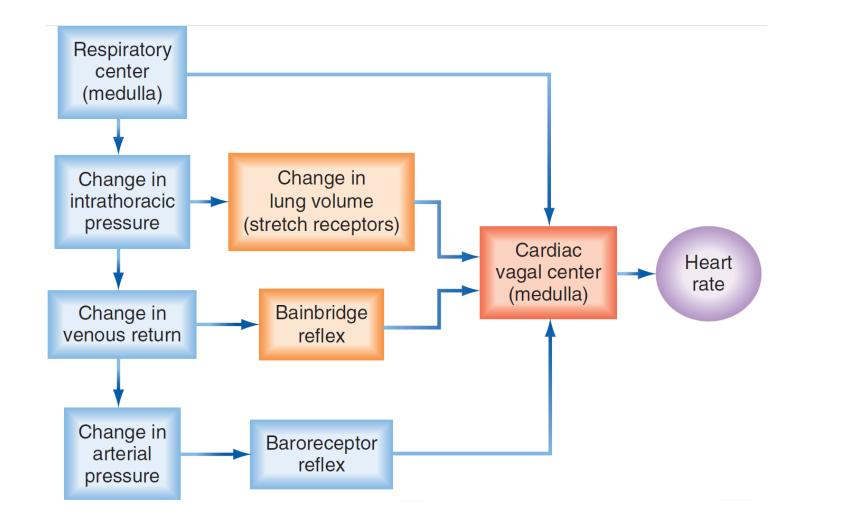

# Something more...

#### Oculocardial reflex

- Pressure on the eyebulbes decreases heart rate (activation of the vagus)
- It is used to suppress or stop tachycardia

#### – Low pressure baroreflex

greater expansion of the left ventricle stimulates baroreceptors –vagus→medulla - inhibition of SNS – vasodilation, bradycardia – decrease of BP

#### <u>Diving reflex</u>

- Cold water on the face causes respiratory arrest, peripheral vasoconstriction and bradycardia

#### - Coronary chemoreflex (Bezoldov-Hirtov-Jarisch reflex)

 Substances applied to the left coronary artery (veratridine, capsaicin, some contrast agents, substances produced by ischemic tissue) induce apnea and then hyperpnea, hypotension, bradycardia (vagal afferentation)

## Chemoreflex

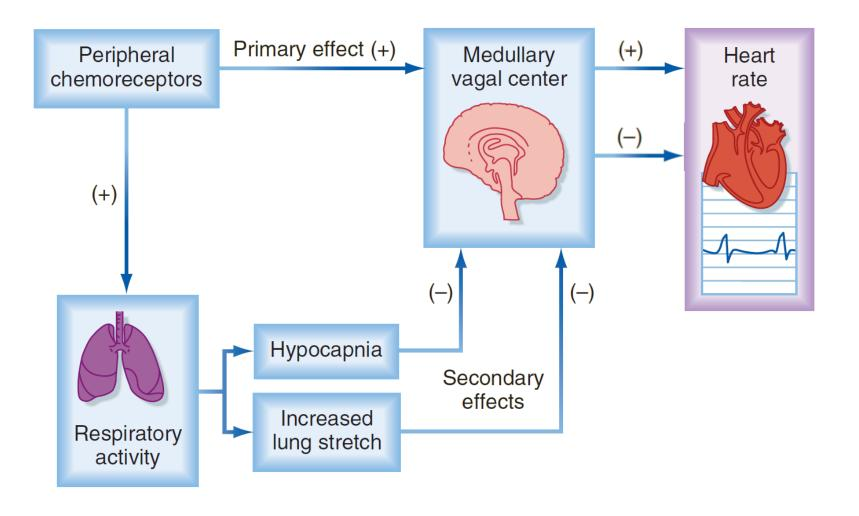

#### **ANS and blood vessels**

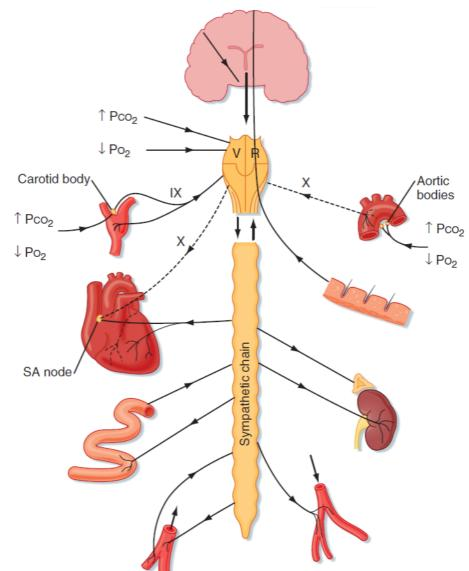

EFECTORS	RECEPTORS	ADRENERGIC REACTION
CORONARY A.	α, β <sub>2</sub>	C, D
SKIN A.	α	С
SKELETAL MUSCLE	α, β <sub>2</sub>	C, D
BRAIN A.	α	С
LUNGS A.	α, β <sub>2</sub>	C, D
ABDOMENAL A.	α, β <sub>2</sub>	C, D
VEINS	α, β <sub>2</sub>	C, D

# **GIT and ANS**

**SNS** 

PNS

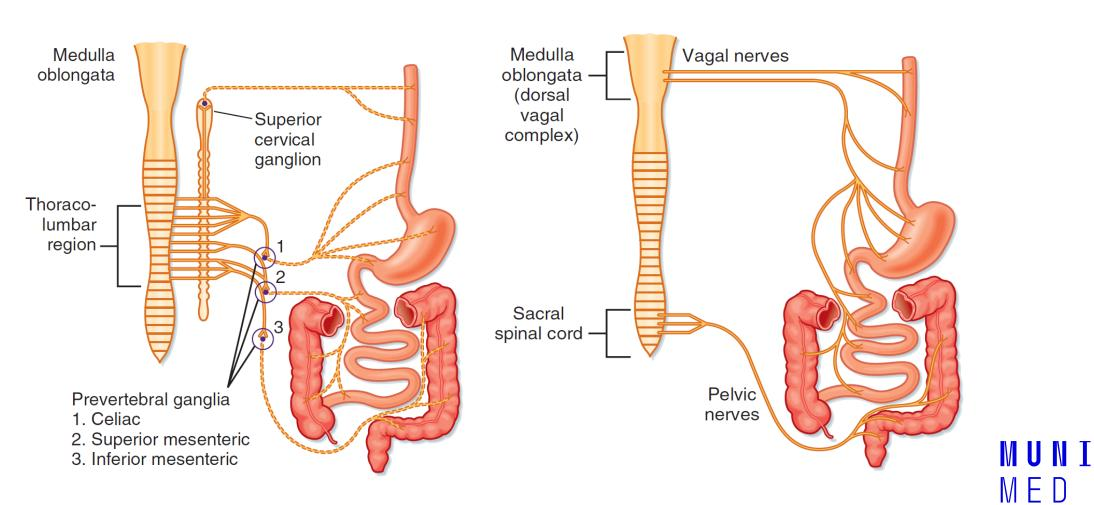

## **GIT - Enteric Nervous System**

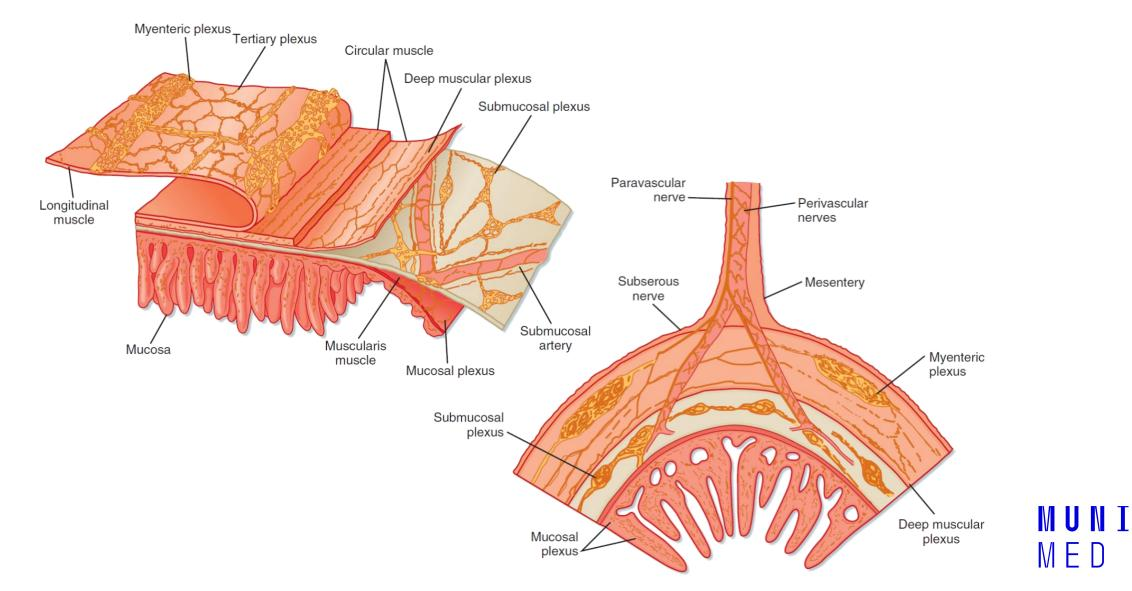

# **ANS and urinary bladder**

SNS	
DETRUSOR	RELAXATION
SPHINCTER	CONTRACTION

PSN	
DETRUSOR	CONTRACTION
SPHINCTER	RELAXATION

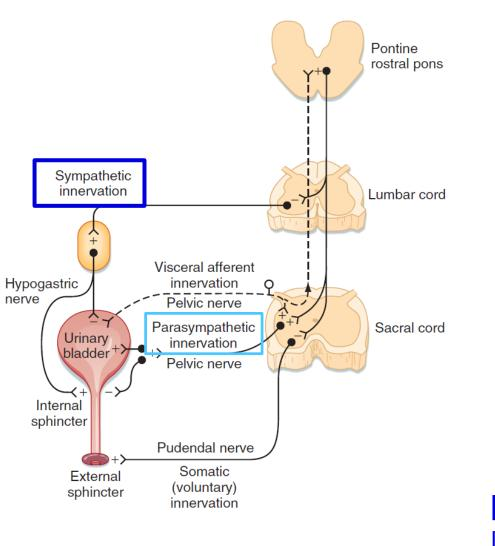

# **Neurogenic bladder**

NAME	COMMENTS
Uninhibited bladder	Lesion: above the pontine micturition center Signs: reduced awareness of bladder fullness, incontinence may occur
Upper motor neuron bladder (Detrusor-sphincter dyssynergia)	Lesion: between the pontine micturition center and sacral cord Signs: detrusor is usually spastic, simultaneous detrusor and urinary sphincter contractions increase pressures in the bladder, can lead to vesicoureteral reflux that and renal damage
Mixed type A bladder	Lesion: sacral cord lesion at the detrusor nucleus with sparring of the pudendal nucleus Signs: the detrusor muscle is flaccid, bladder is large, external urinary sphincter is spastic, incontinence uncommon
Mixed type B bladder	Lesion: sacral cord lesion at the pudendal nucleus with sparring of the detrusor nucleus Signs: the bladder is spastic and the external urinary sphincter is flaccid, incontinence is common
Lower motor neuron bladder	Lesion: sacral cord or sacral root while the thoracic sympathetic outflow to the lower urinary tract is preserved Signs: bladder is large and hypotonic, incontinence uncommon

#### **ANS and sexual function**

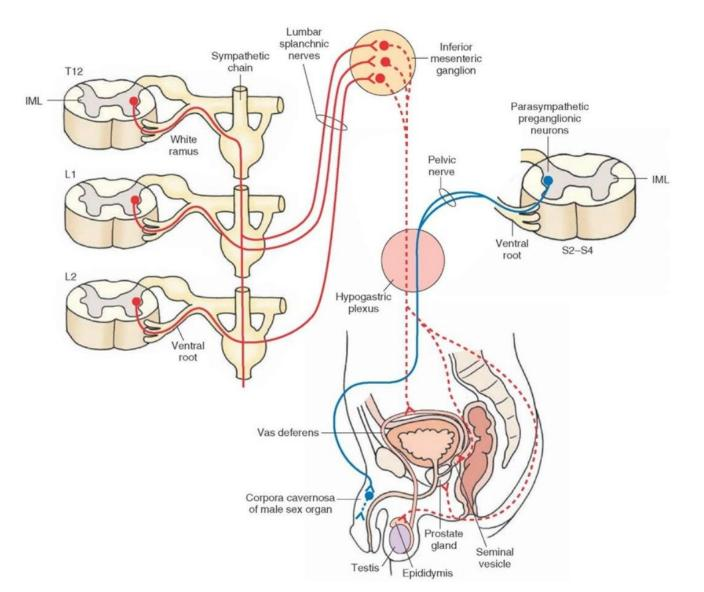

MUNI MED

## **ANS and sexual function**

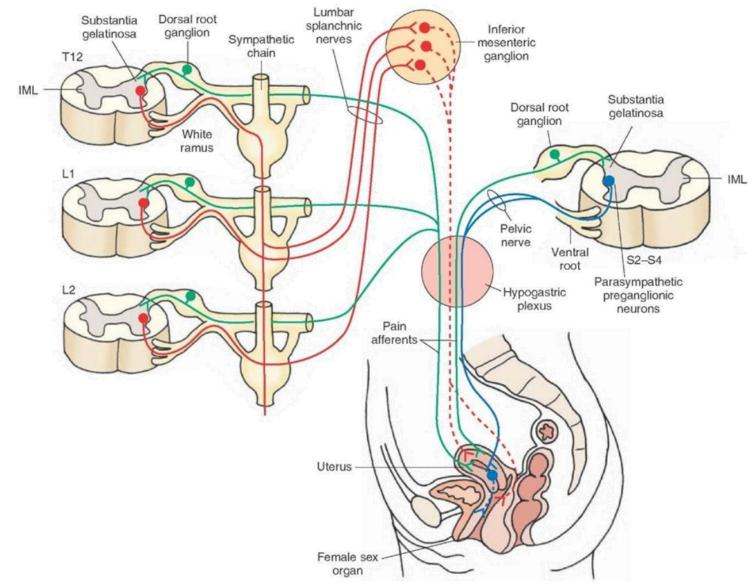

#### Thank you for your attention