



INTEGUMENTARY SYSTEM

- Skin
 - thin type
 - thick type

- Keratinized adnexa
 - hair
 - nail

- Nonkeratinized adnexa
 - small sweat glands
 - great sweat glands
 - sebaceous glands
 - mammary glands

Skin (integumentum)

Epidermis

- stratum corneum proprium (stratum lucidum)
- stratum granulosum
- stratum spinosum
- stratum basale

Dermis (corium)

- pars papillaris
- pars reticularis

Hypodermis)



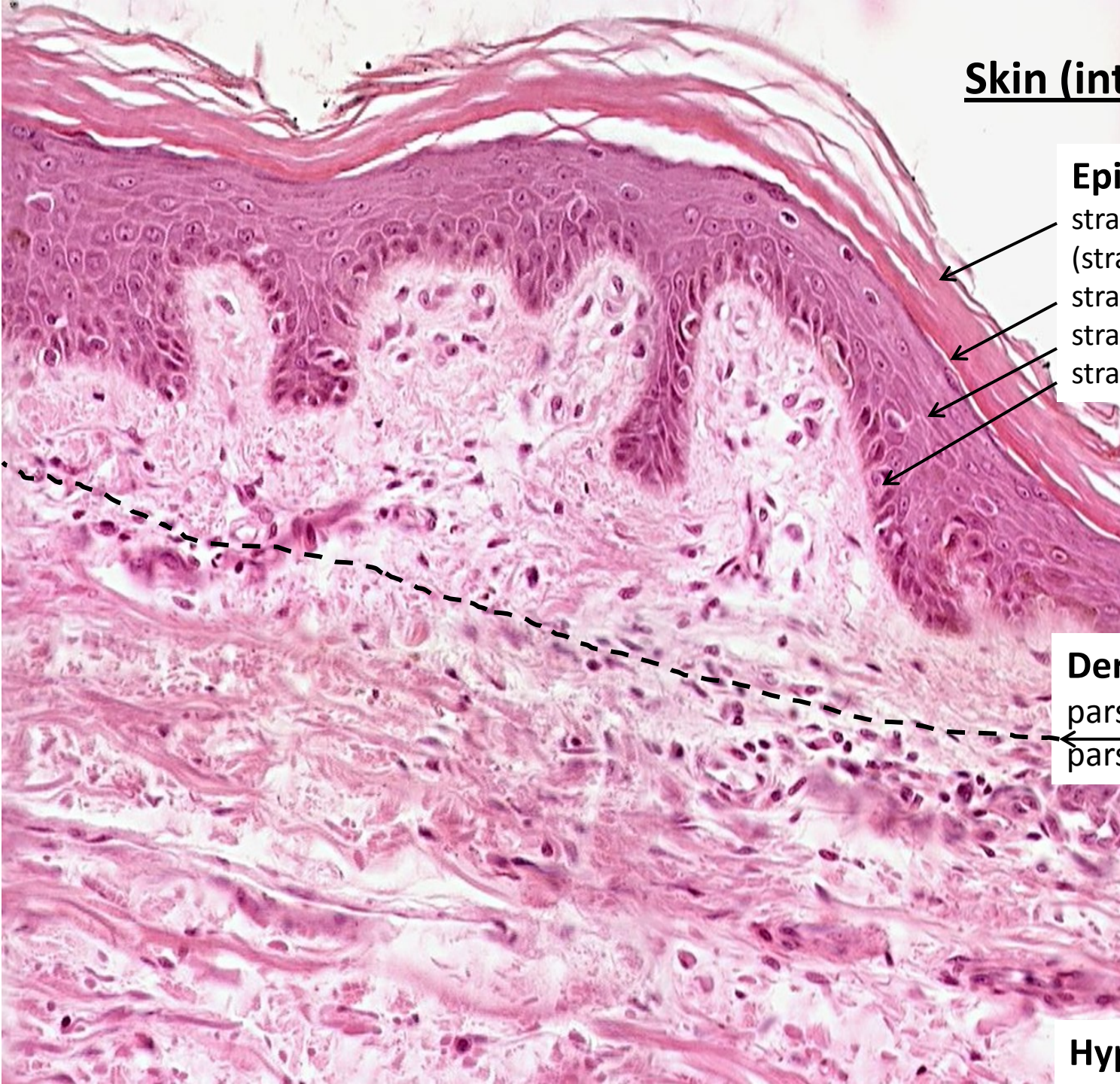

Epidermis



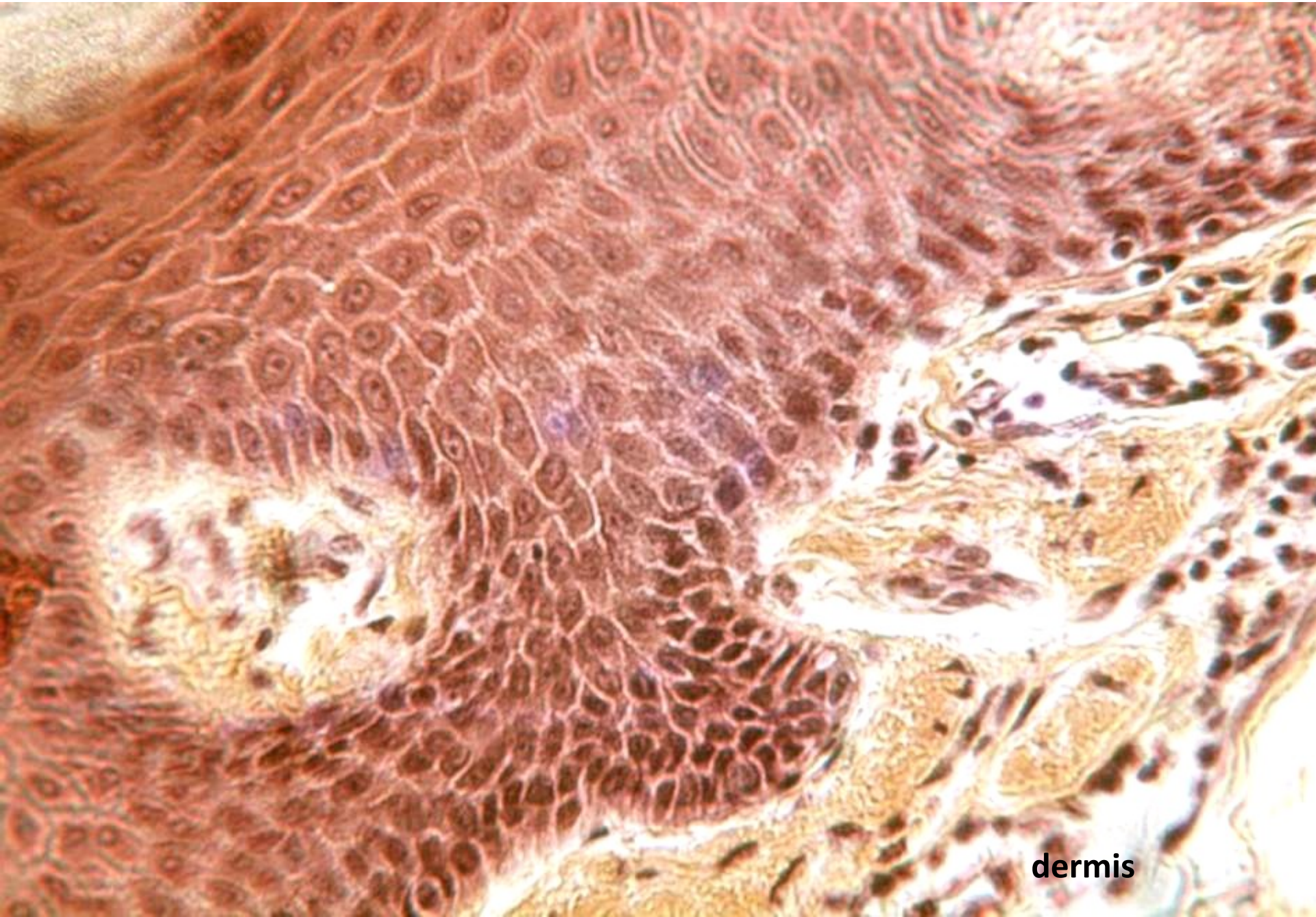

dermis



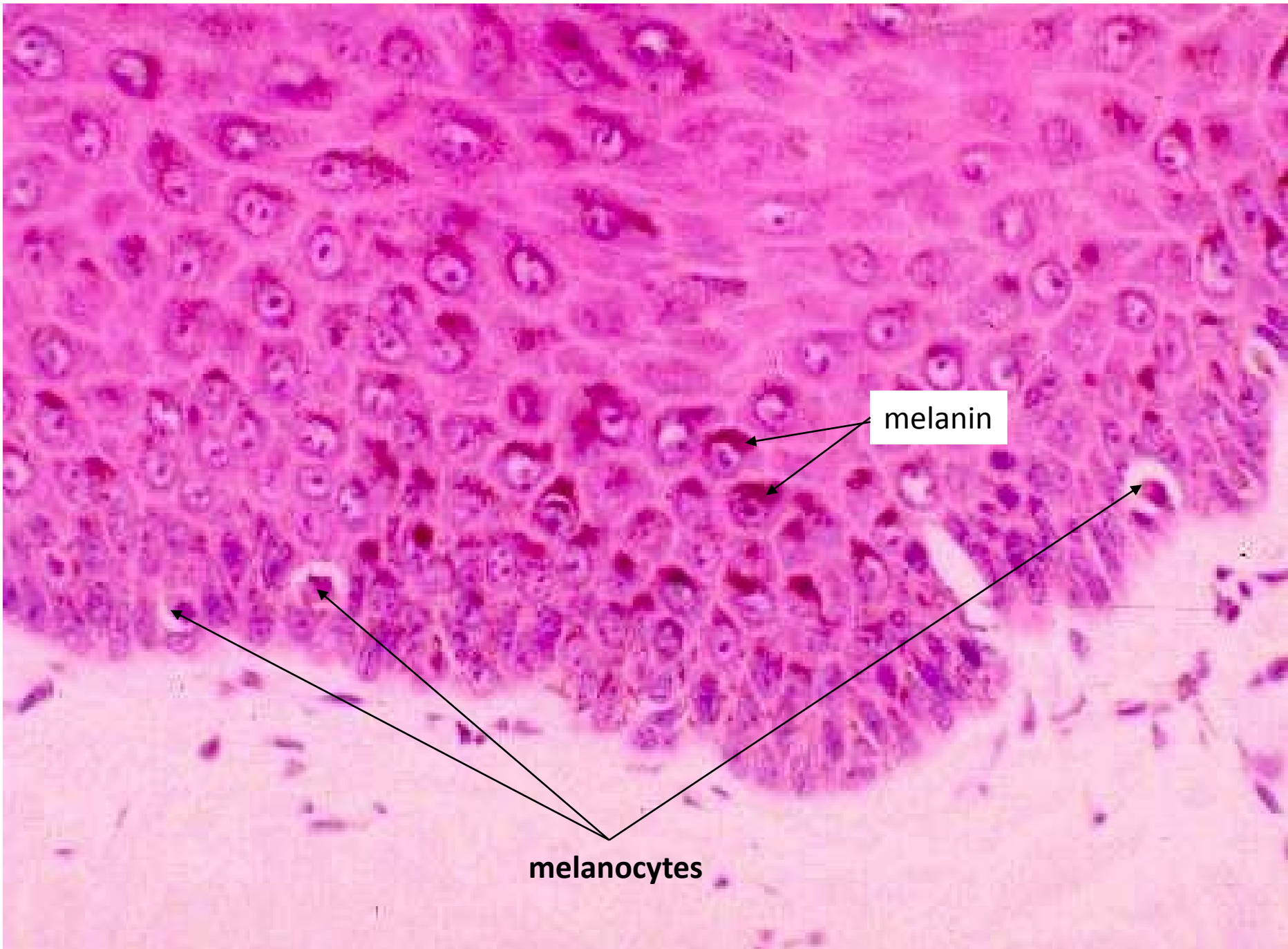

melanin

melanocytes

Thin skin



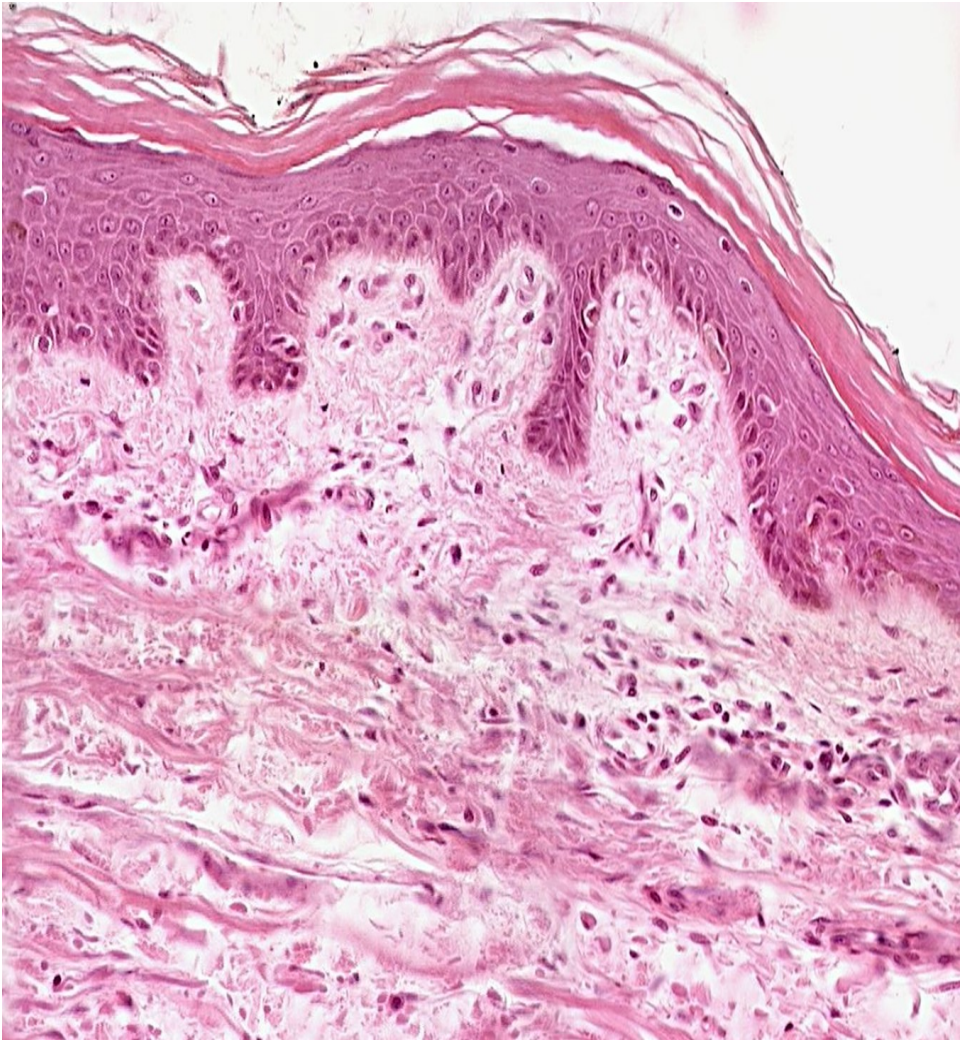

Thick skin

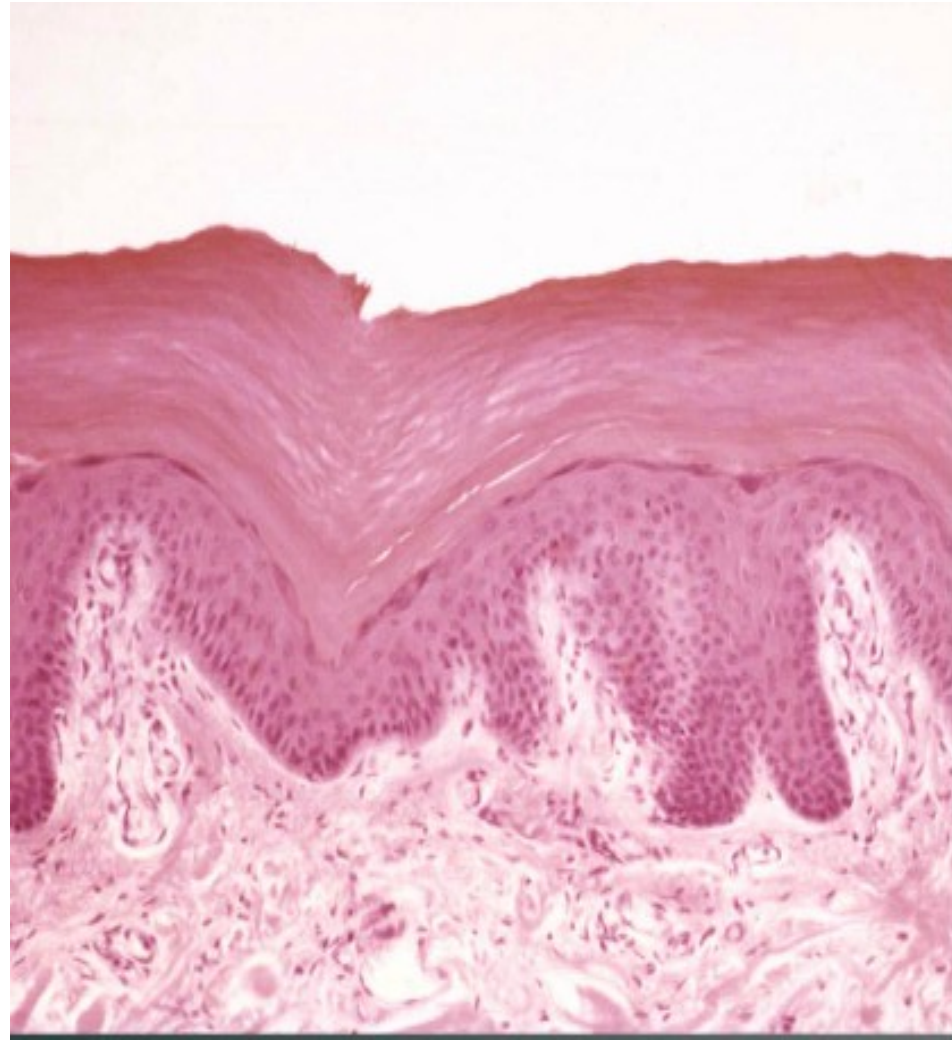

Occurrence: palma manus, planta pedis

Skin glands

small sweat (eccrine)
large sweat (apocrine)
sebaceous (holocrine)

} Gll. sudoriferae
Gll. sebaceae

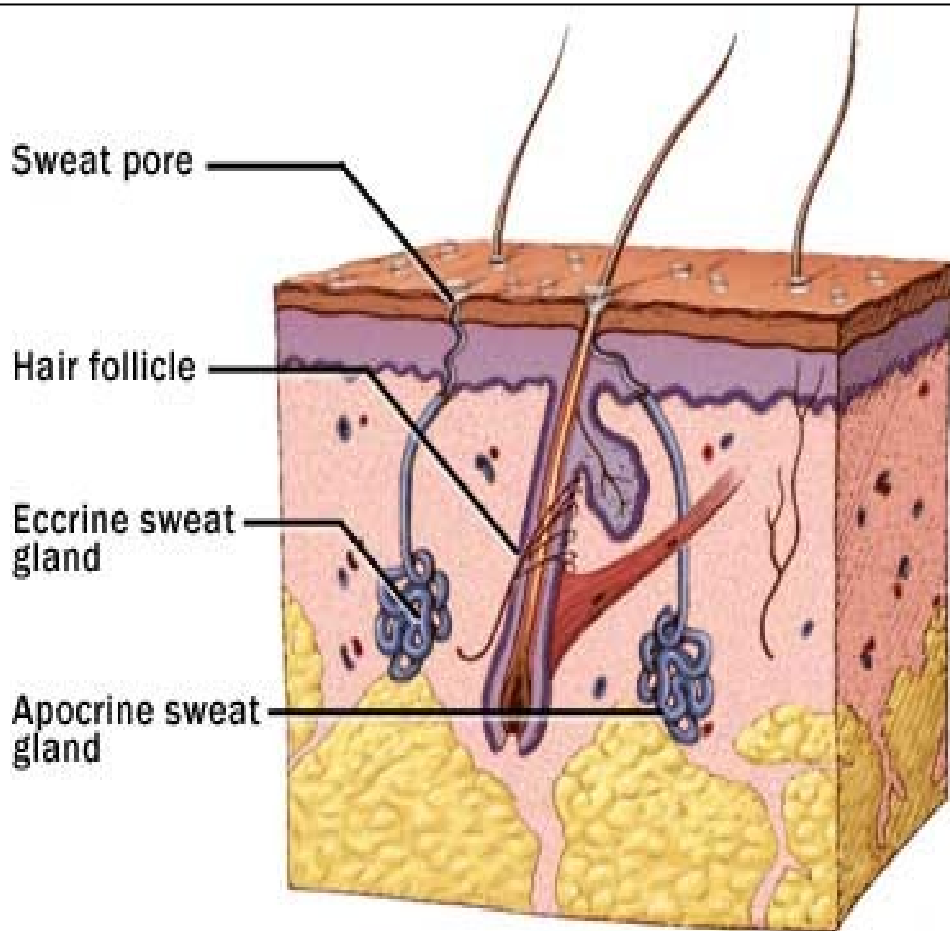

General structure of glands:

- excretory portion (ducts)
- secretory portion
 - glandular cells
 - myoepithelial cells

SWEAT GLANDS (gll. sudoriferae)

small ecrine



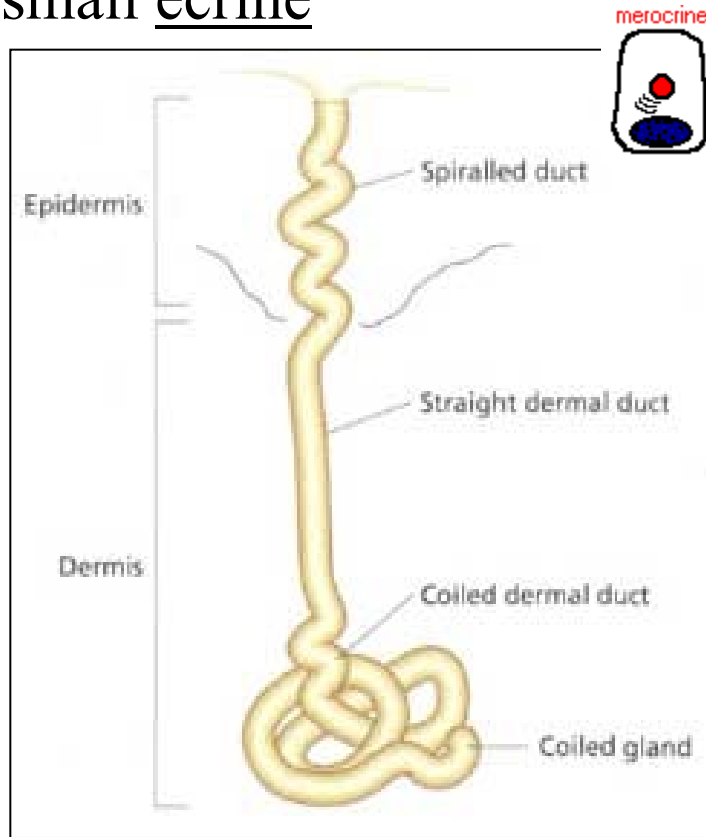

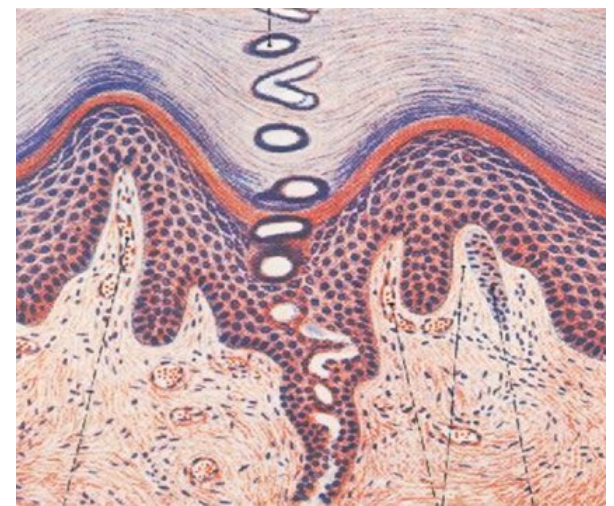

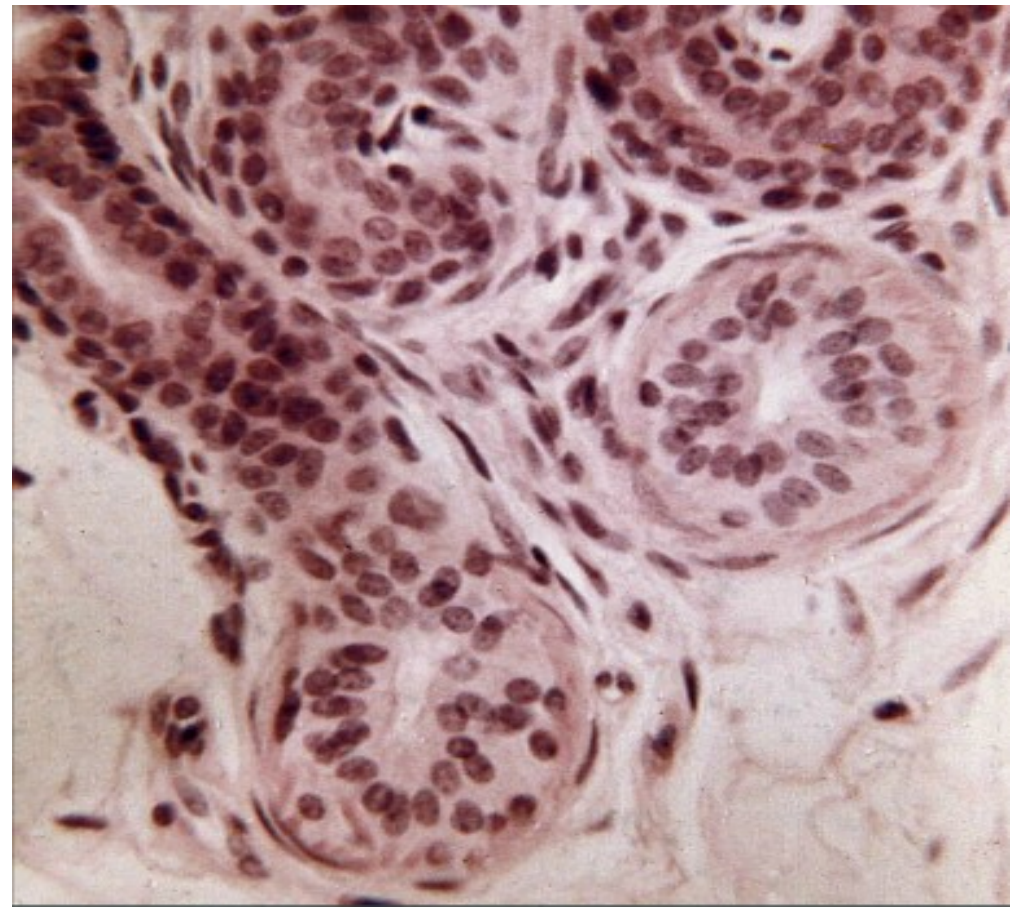

SWEAT – H_2O , $NaCl_2$, NH_3 ,
urea, uric acid, proteins

SWEAT GLANDS (gll. sudoriferae)

large apocrine



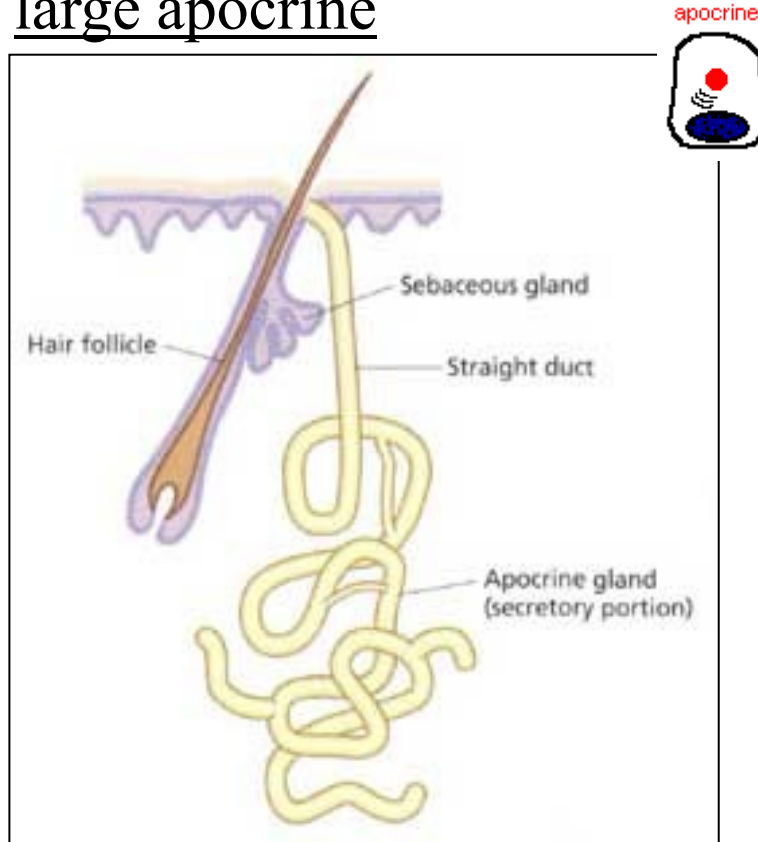

after puberty complete **sweat**
–pheromones, fats, steroids;
under hormonal influence



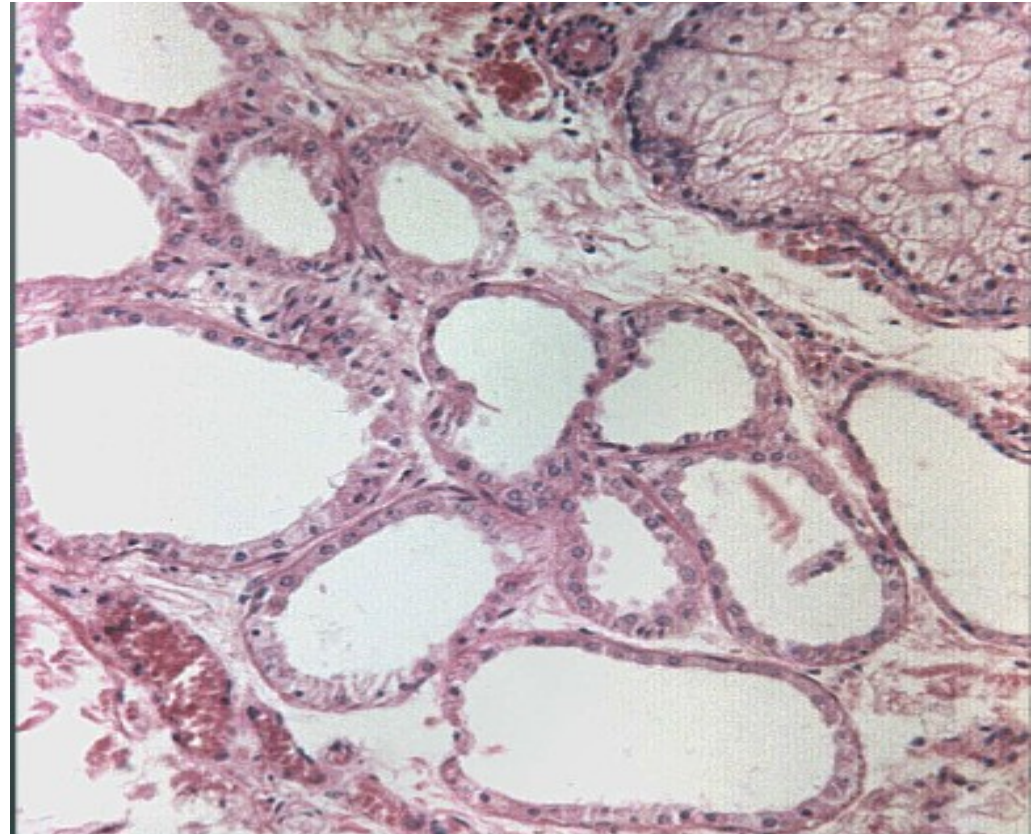

Skin from axilla – great sweat glands (apocrine, aromatic)

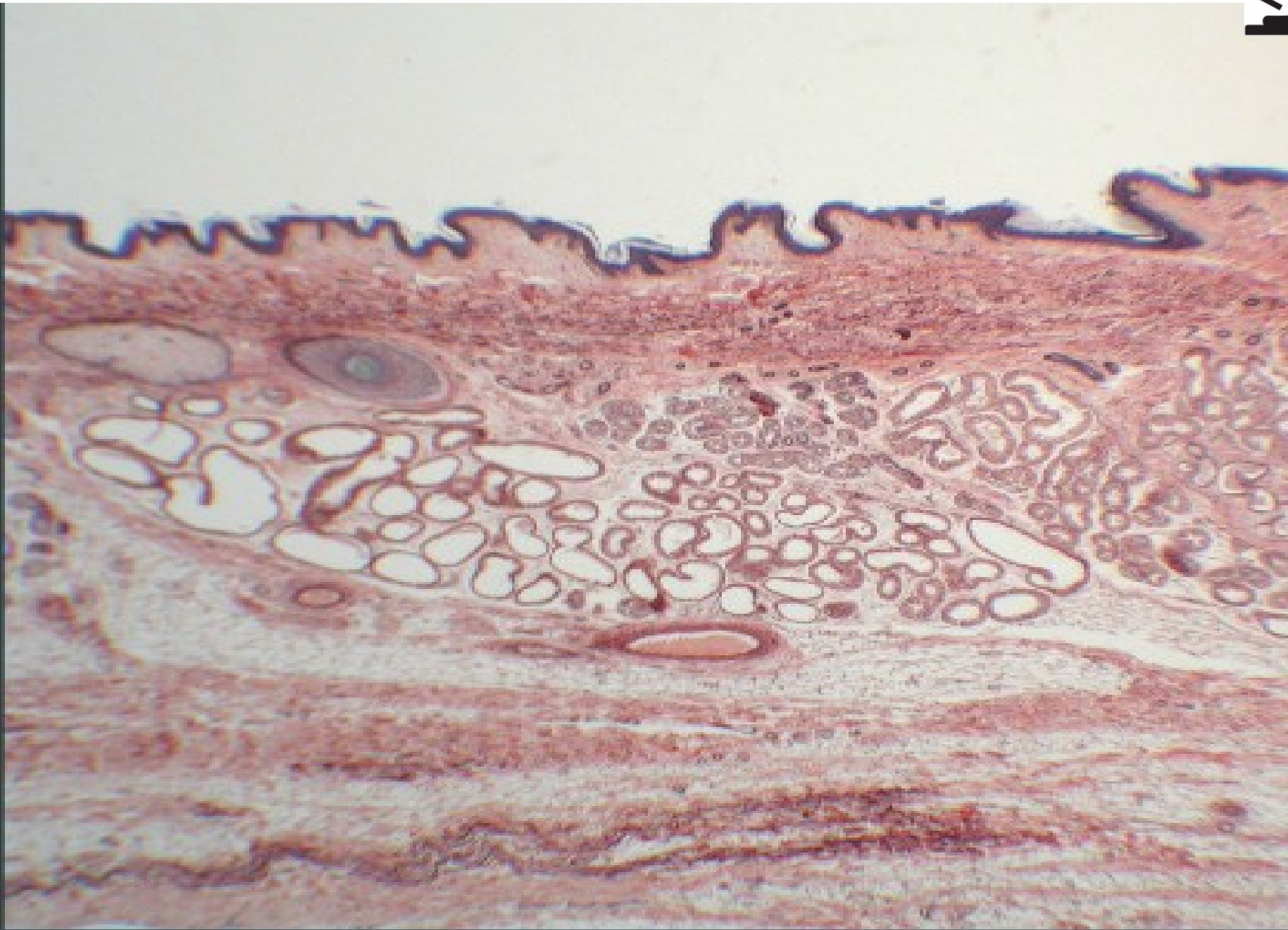

Sebaceous glands (HES)

hair follicle

m. arrector pili



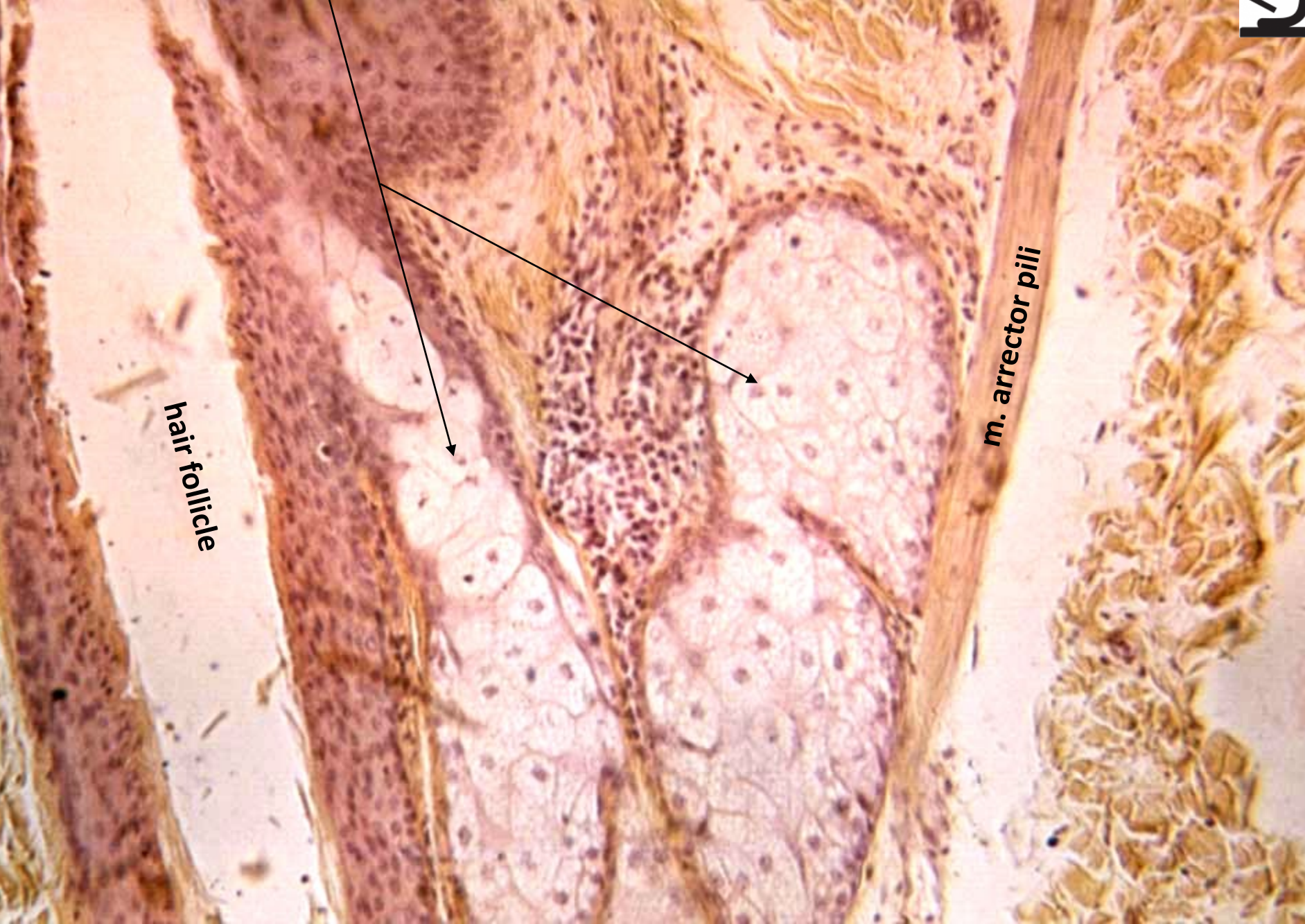

Sebaceous glands (HE)



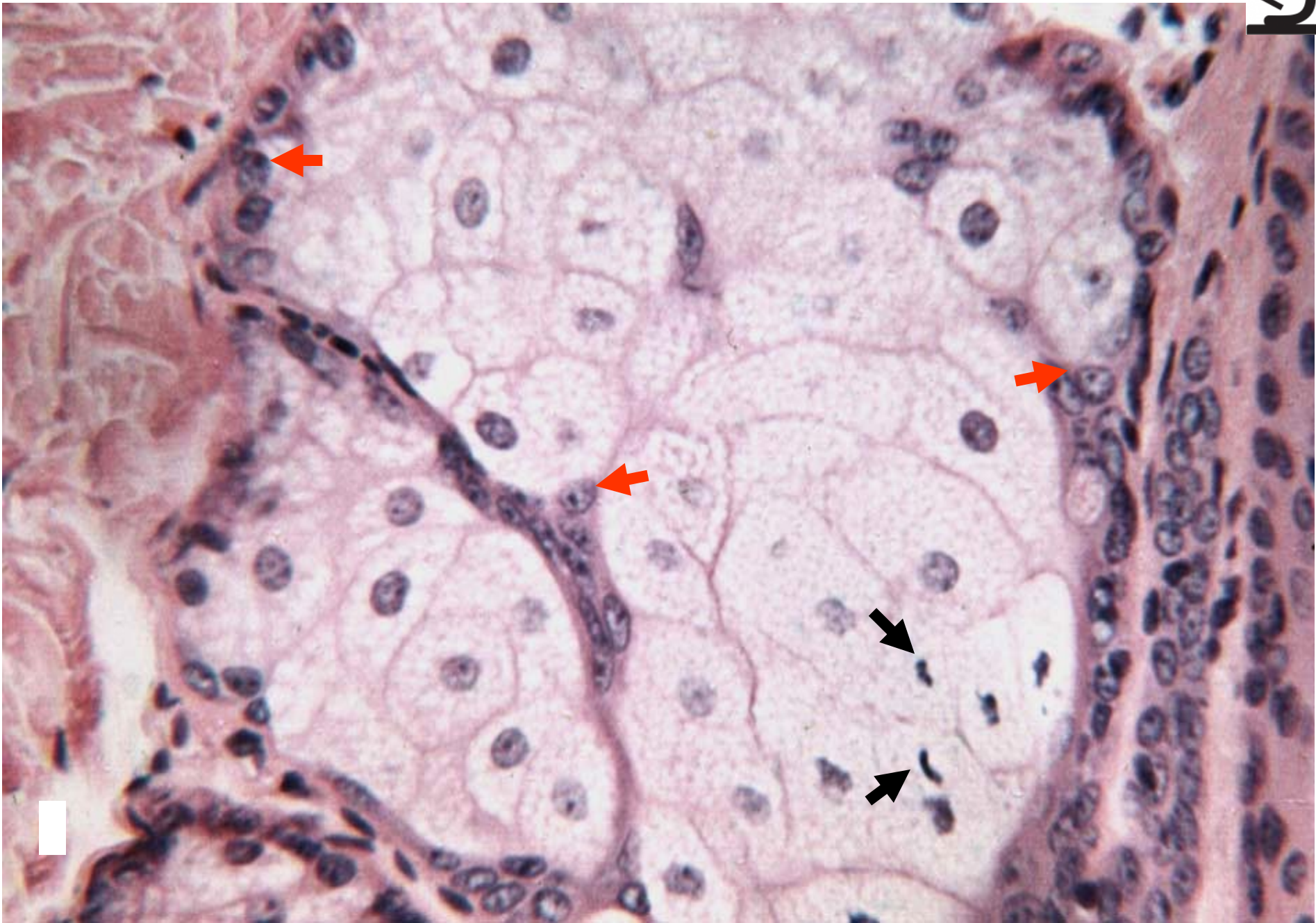

Mamma non lactans (HE)



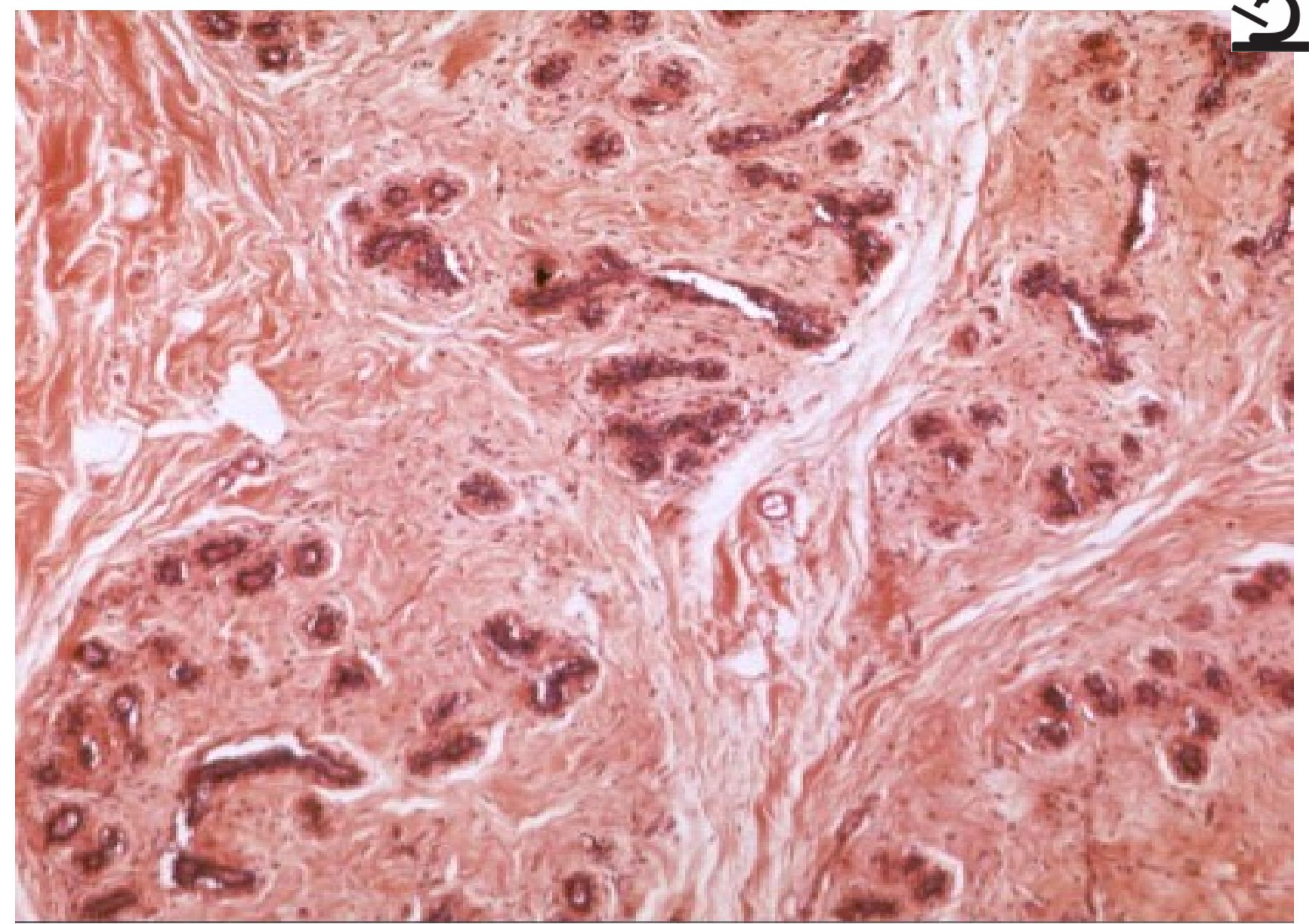

Mamma non lactans (HE)



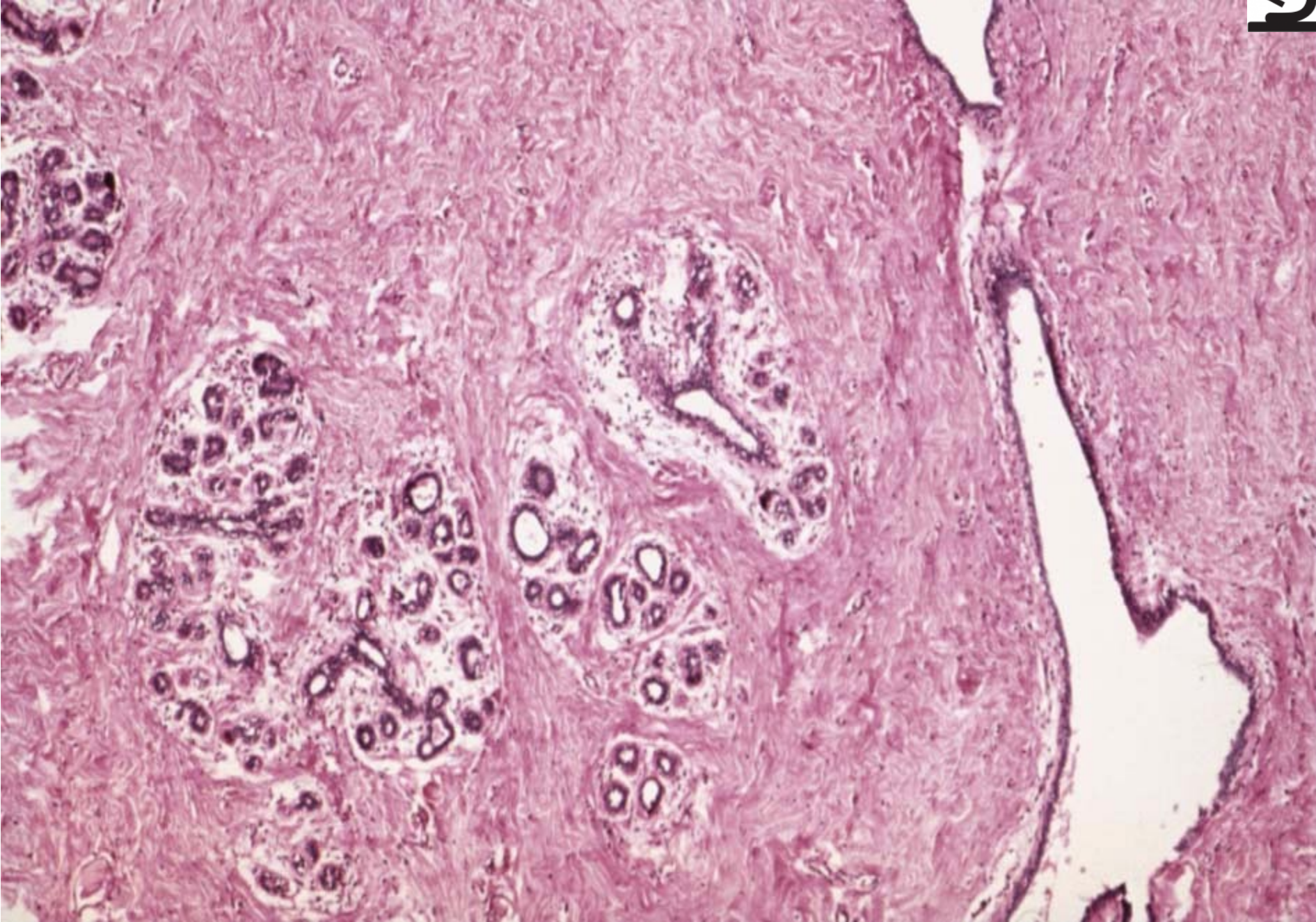

Mamma lactans (HE)



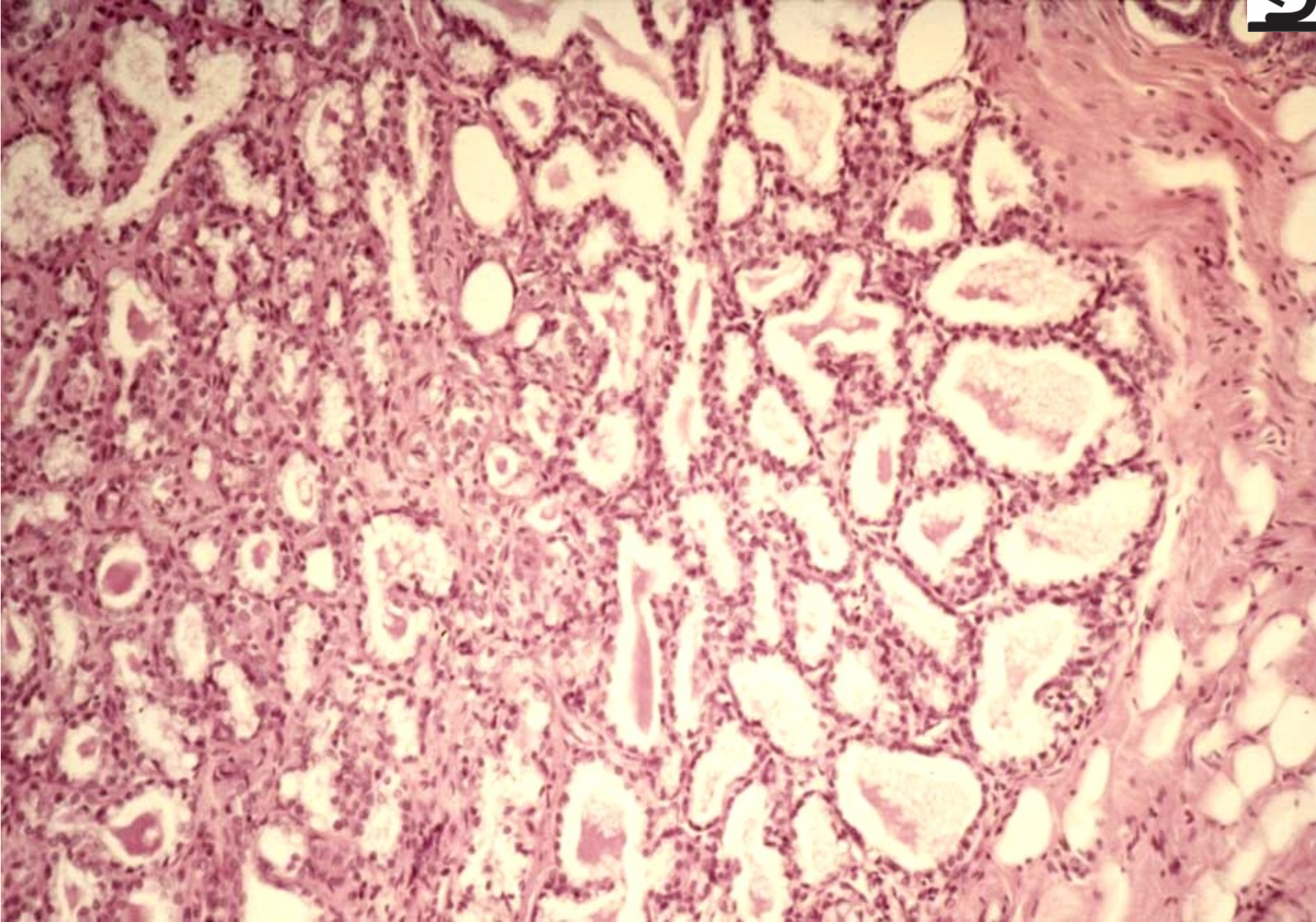

Skin from axilla with hair (HE)



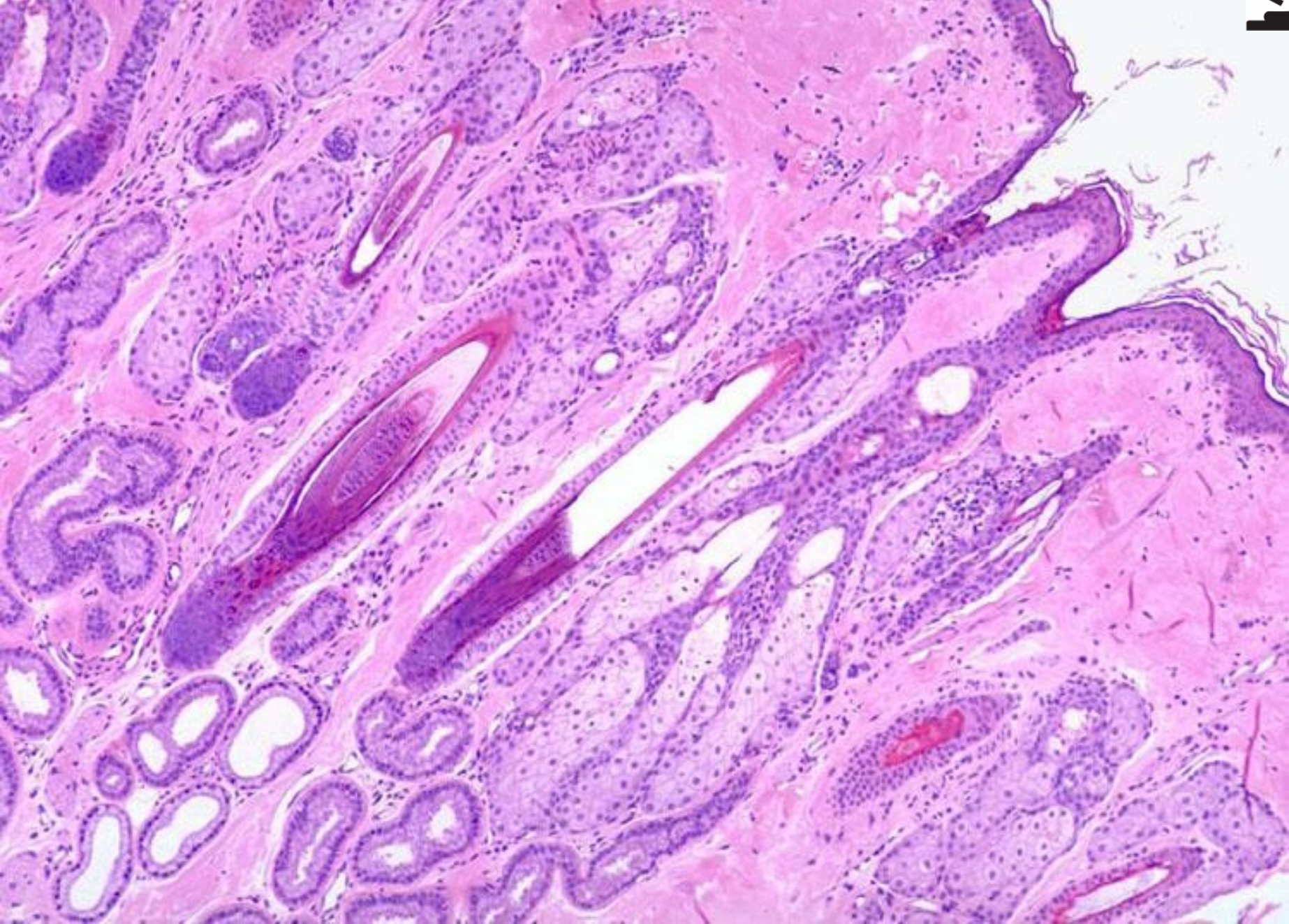

Hair (HEŠ)



m. arrector pili



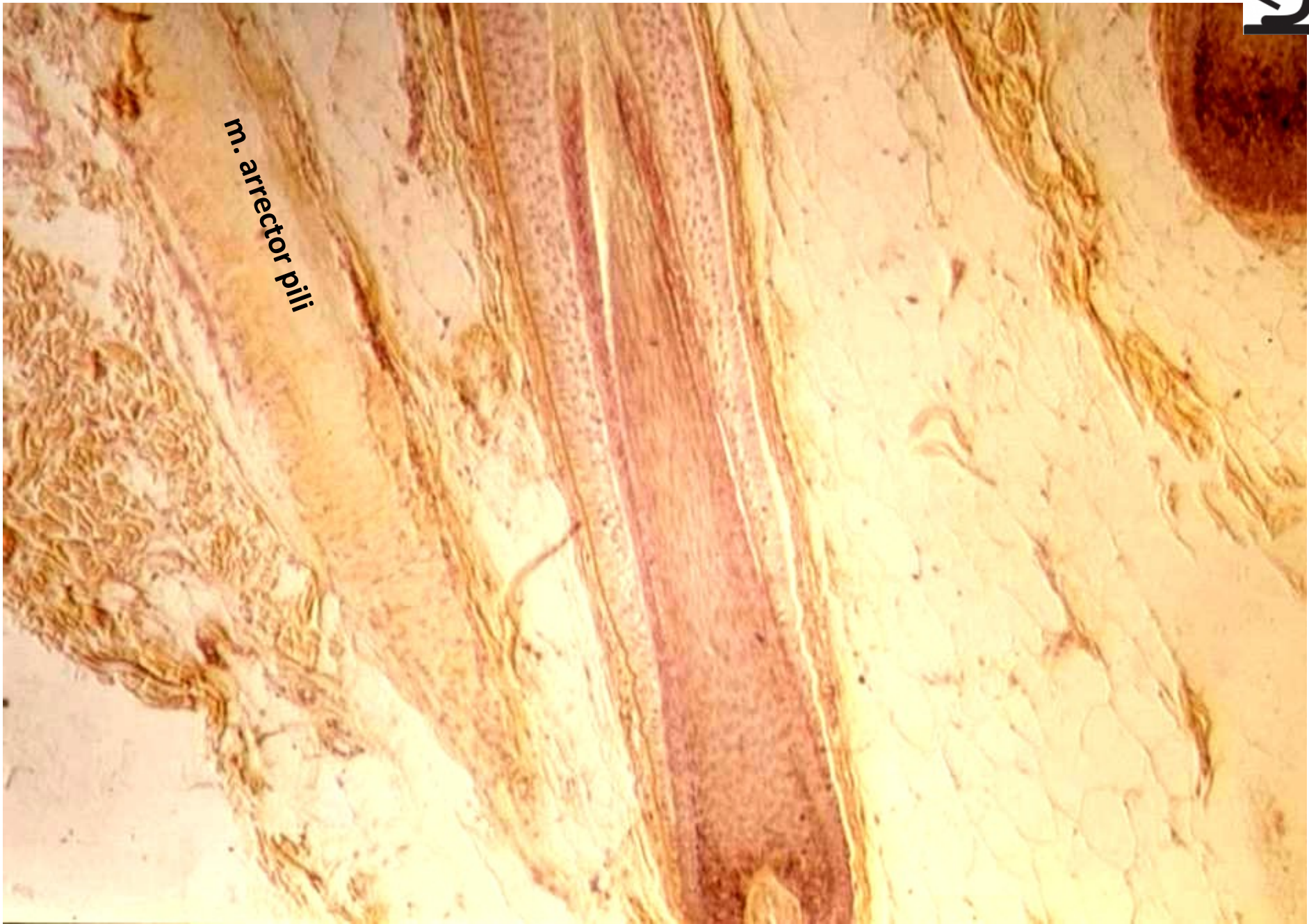

Hair – bulbus pili with melanocytes (HE)



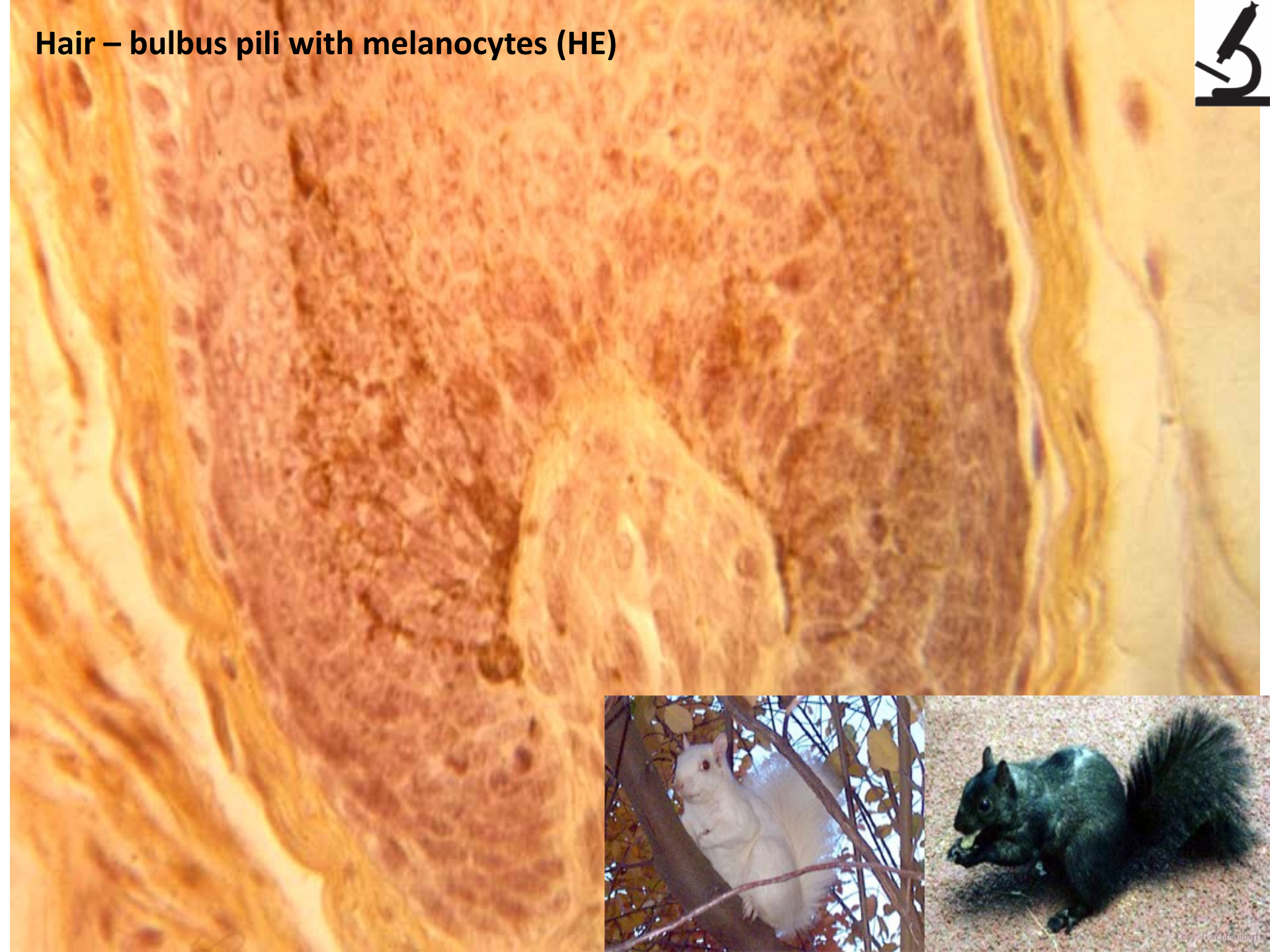

Hair – bulbus pili with melanocytes, papilla pili (HES)



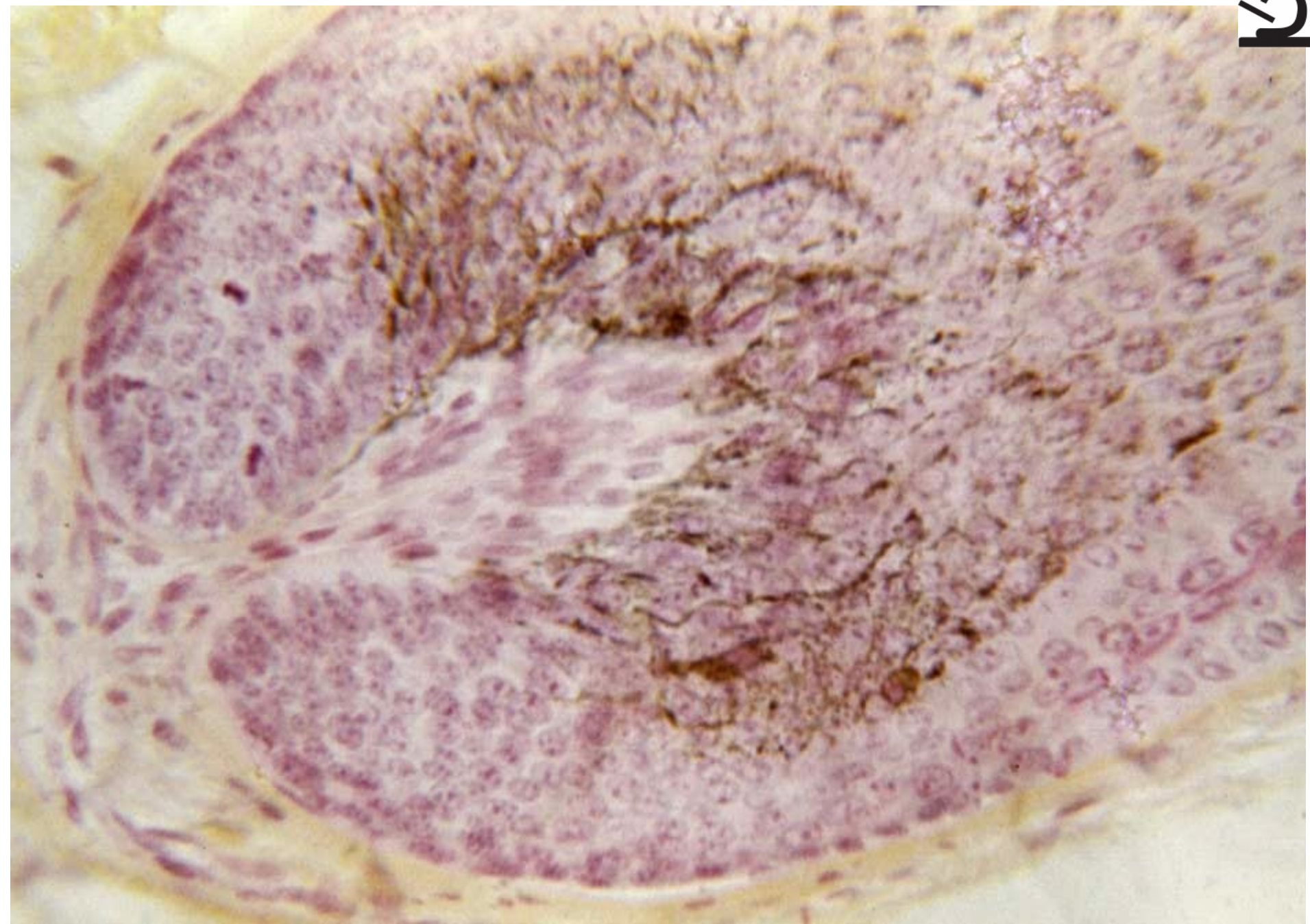

Hair (eng) – Vlas (cs) – Pilus (lat)



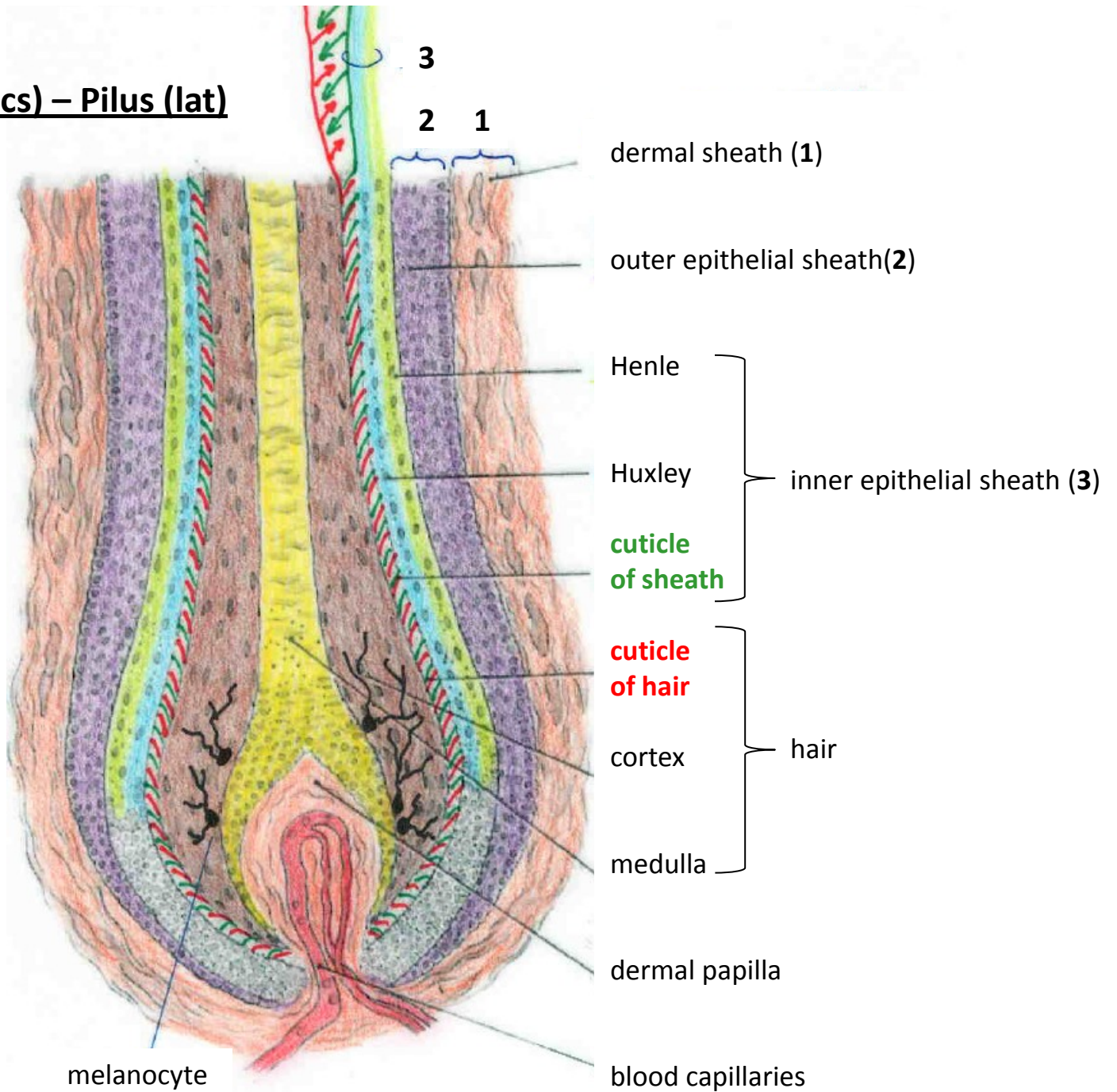

Nail (eng) – Nehet (cs) – Unguis (lat) – Onyx (gr)



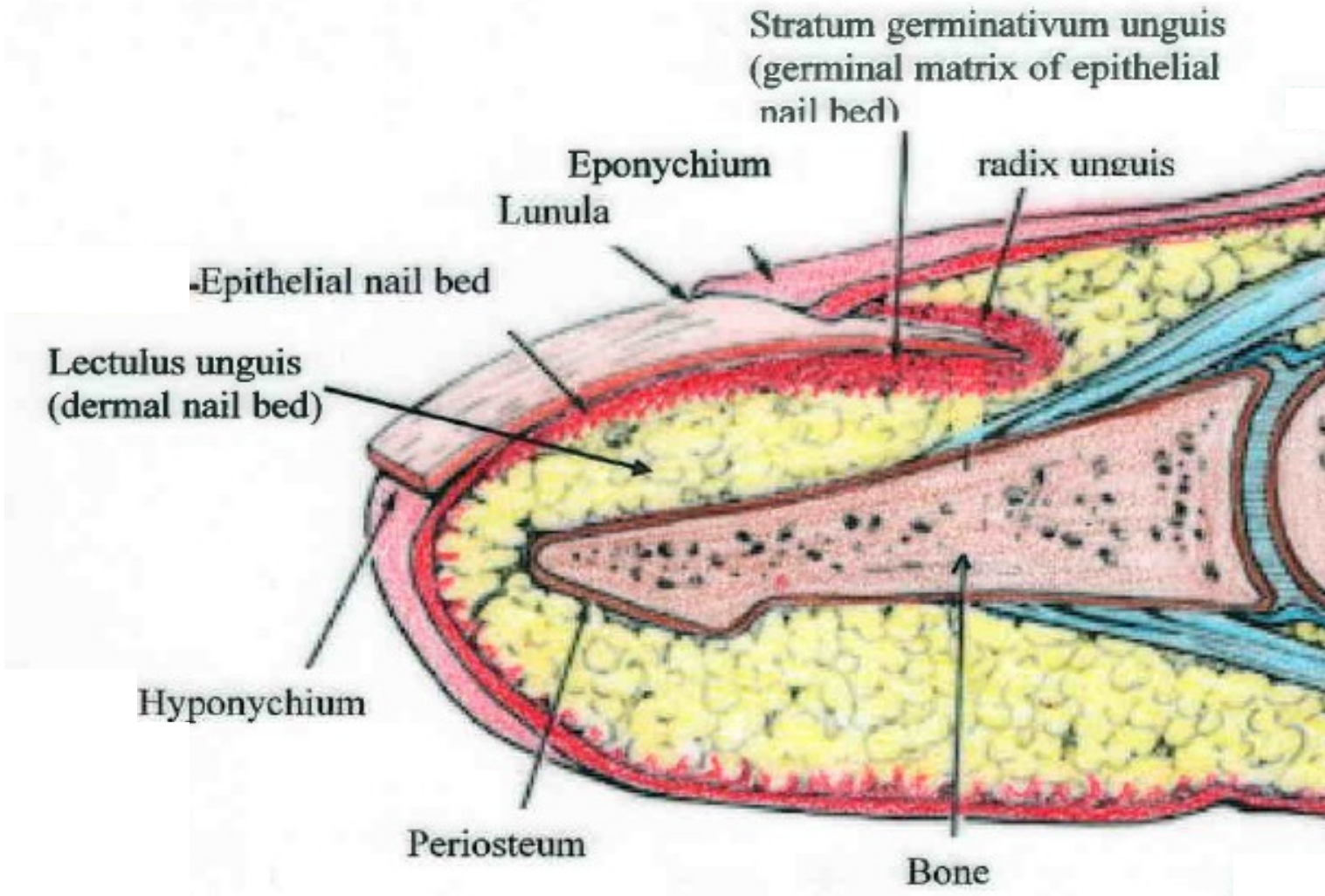

Nail (eng) – Nehet (cs) – Unguis (lat) – Onyx (gr)



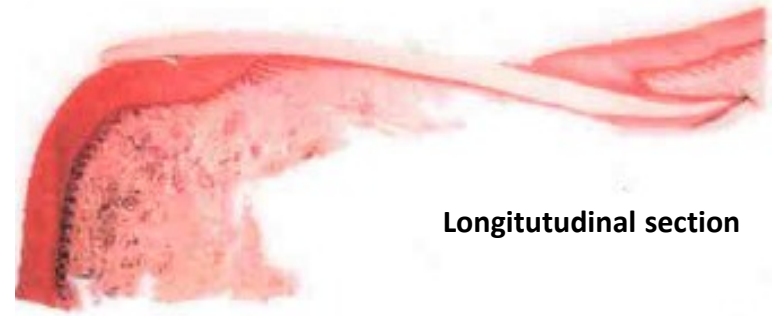

Longitudinal section

vallum unguis

nail plate



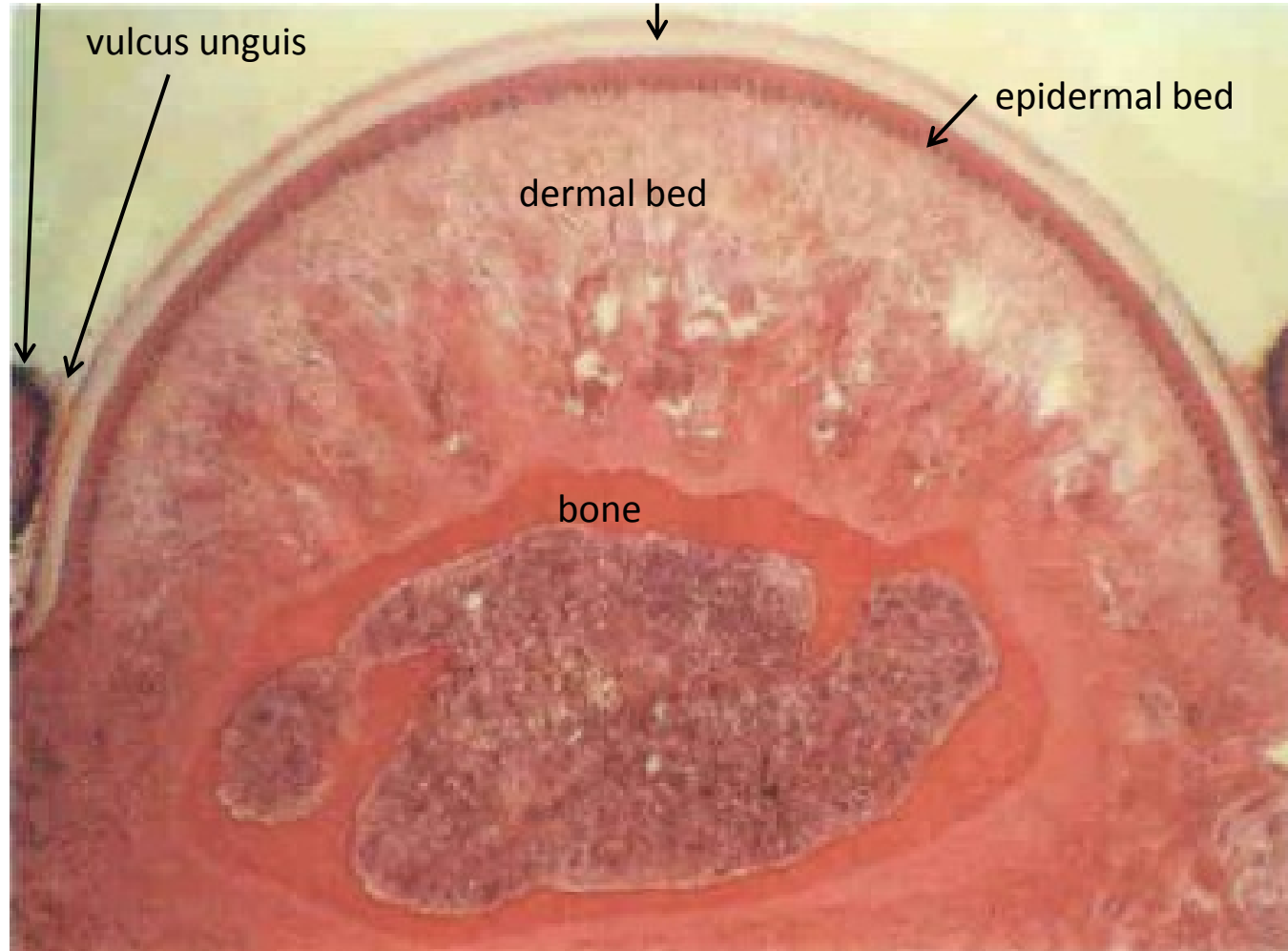

Cross section



INTEGUMENTARY SYSTEM



Slides:

- 69. Skin from tip of finger
- 70. Skin from axilla
- 71. Skin with hair
- 72. Nail
- 73. Mamma non-lactans
- 74. Mamma lactans

Development of epidermis and corium



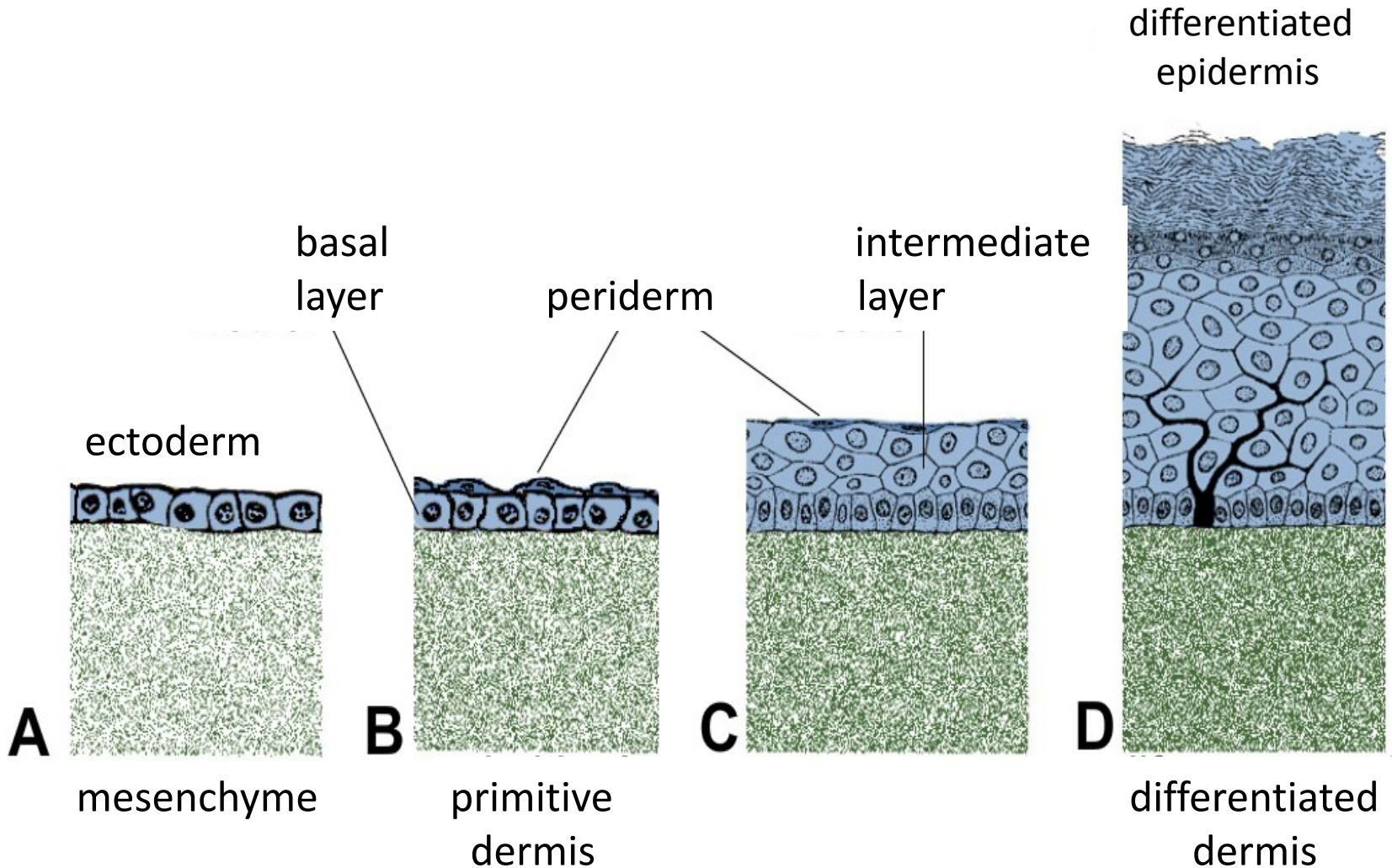

Development of sweat glands



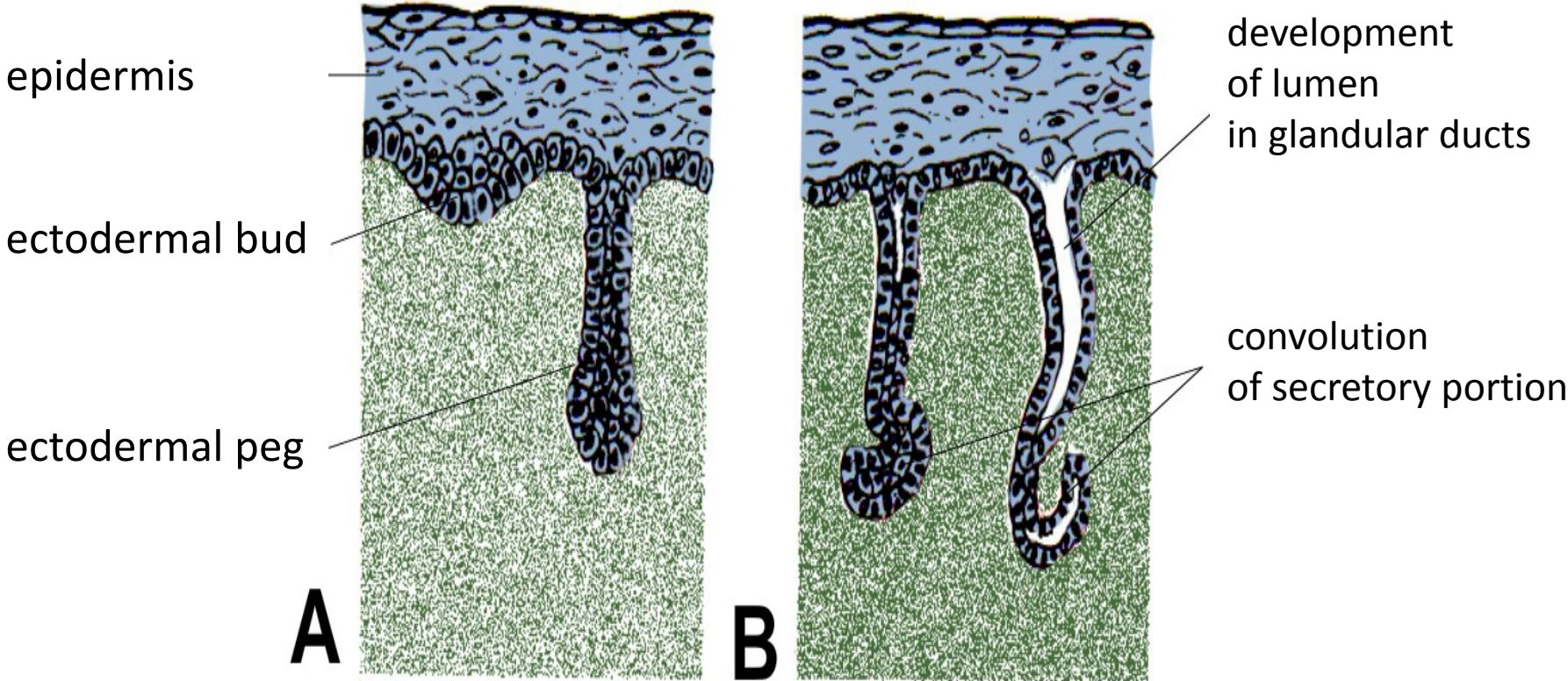

Development of mammary line and gland



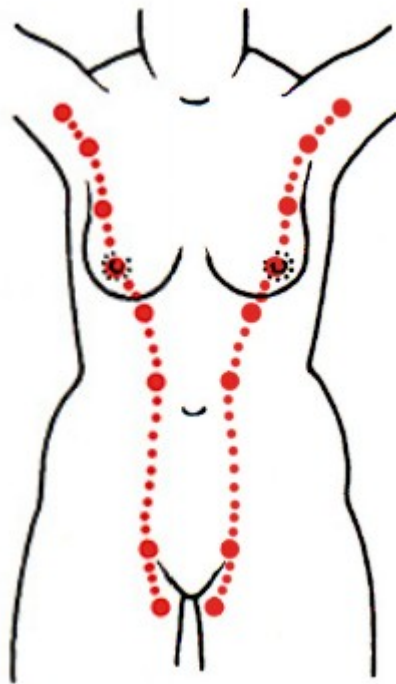

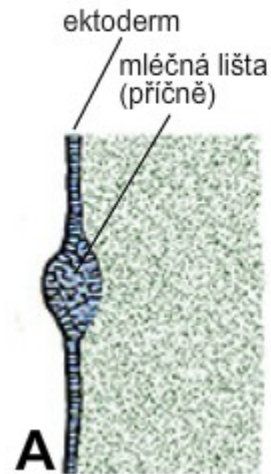

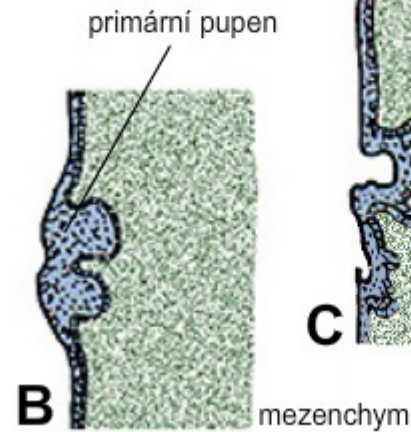

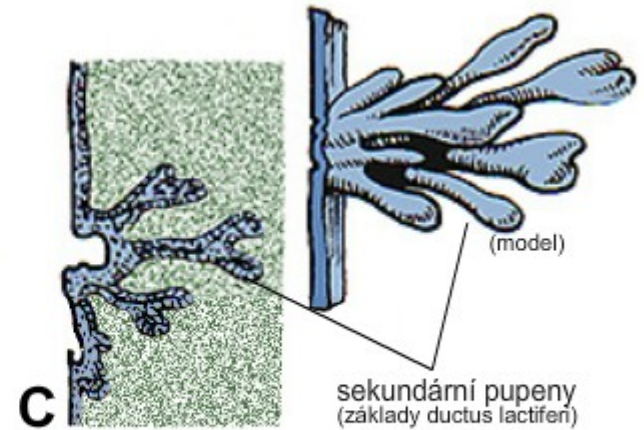

B, C: primary and secondary ectodermal buds ingrowth mesenchyme

Development of hair and sebaceous gland

