# The female reproductive system

Aleš Hampl

November 2020

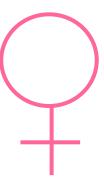

# Functions of the female reproductive system

- 1. Oogenesis
- 2. Copulation receives sperm from male
- 3. Hormone production
- 4. Provides sites for egg fertilization, implantation, and development
- 5. Acts as birth canal

# Female genital organs - Gross anatomy 1

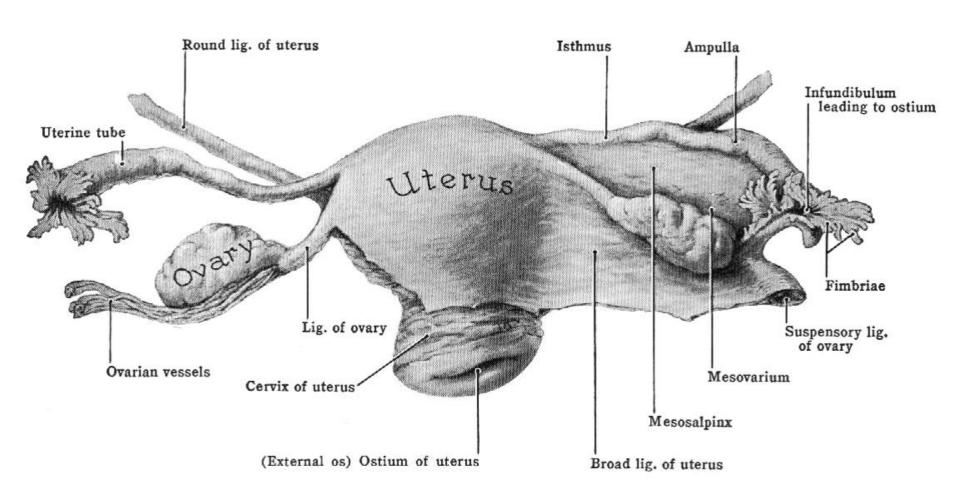

# Female genital organs - Gross anatomy 2

Ovary

Uterine tube (fallopian)

Fundus of **uterus** 

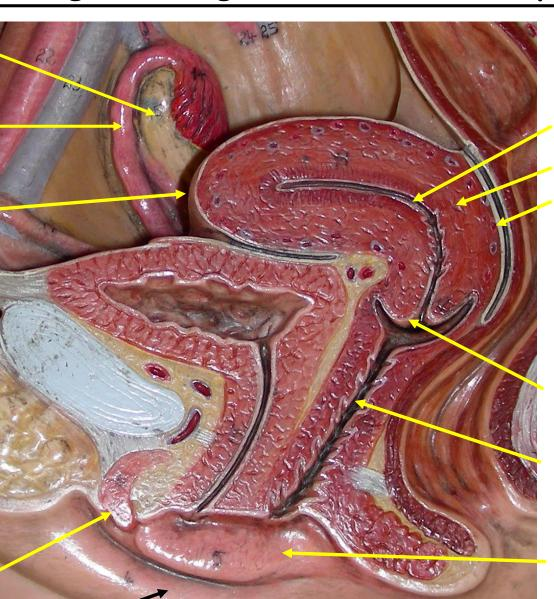

Endometrium Myometrium Epimetrium

Cervix of uterus

Vagina

Labia minora

Clitoris

Labia majora

Length - 3 cm Width - 1.5 cm Thickness - 1 cm

# Ovary - Overall structure

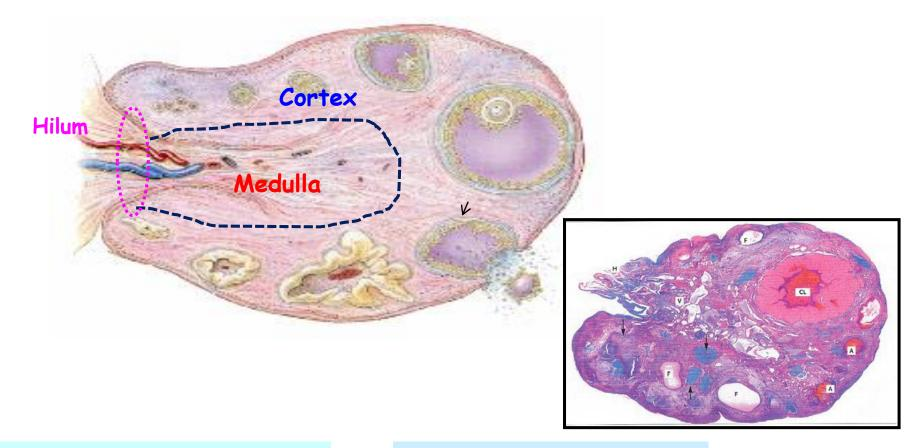

#### Cortex

- Follicles
- · Highly vascularized stroma

#### Medulla

- Vessels
- Loose connective tissue

# 4 5 1 2 Cortex

# Surface epithelium (germinal) cuboidal cells Tunica albuginea (capsule) dense connective t.

# Ovary - Surface

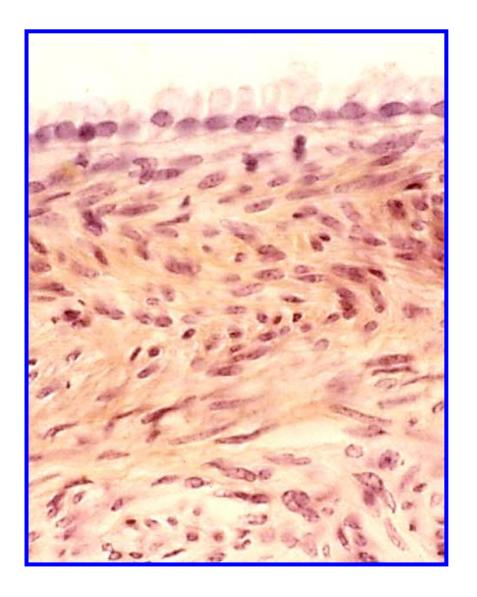

# Oogenesis - Key periods

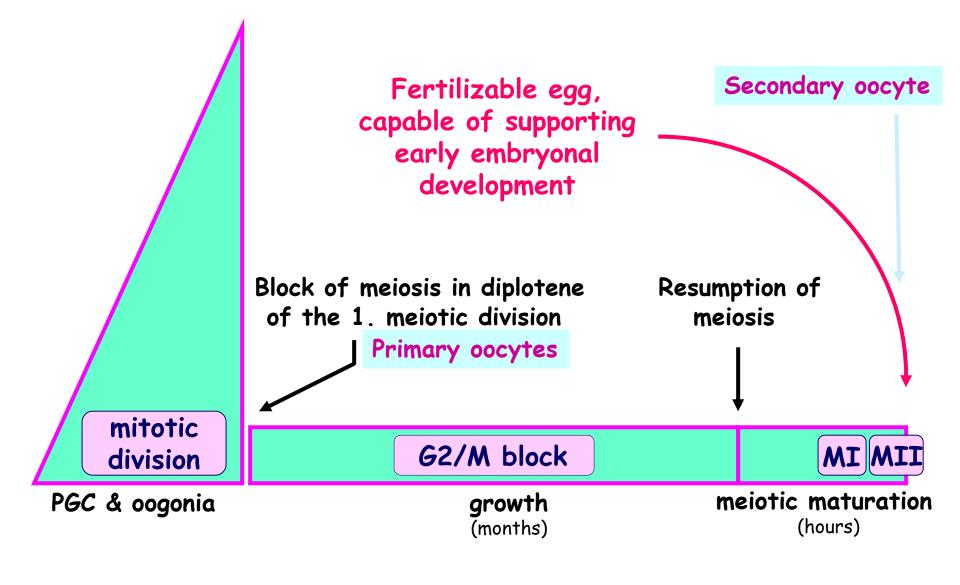

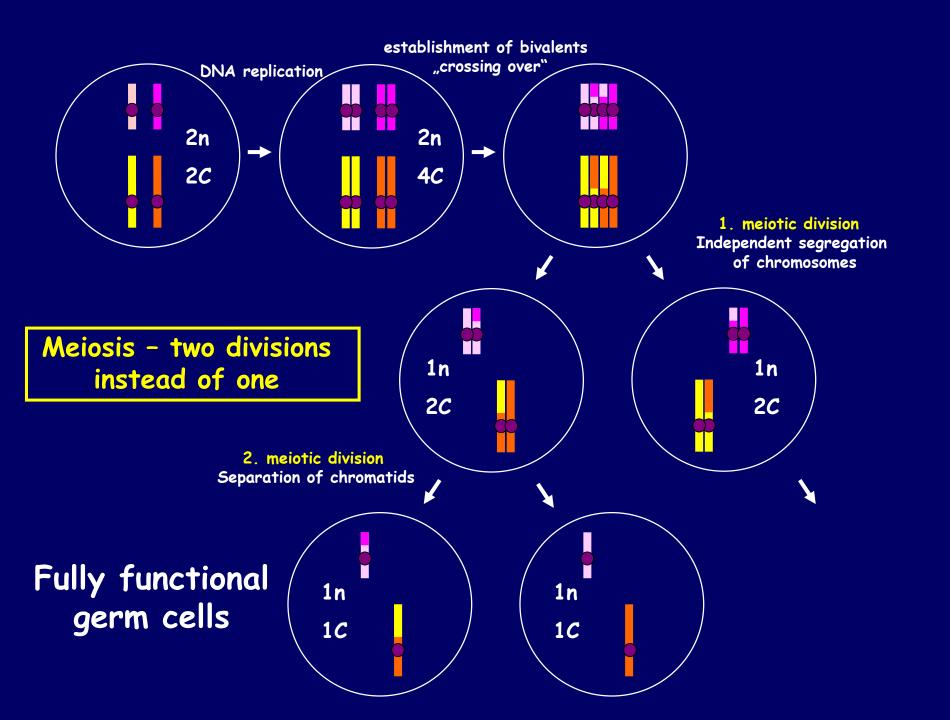

# Oogenesis - Lifetime summary

At the end of 6 month of fetal development ~ 6 - 7 millions of primary oocytes



Atresia

At the time of birth ~ 500 thousands of primary oocytes



Atresia
Ovulation (~ 500 oocytes)

At the time of menopause max. 100 - 1000 remaining oocytes

# Oogenesis - Polar body production

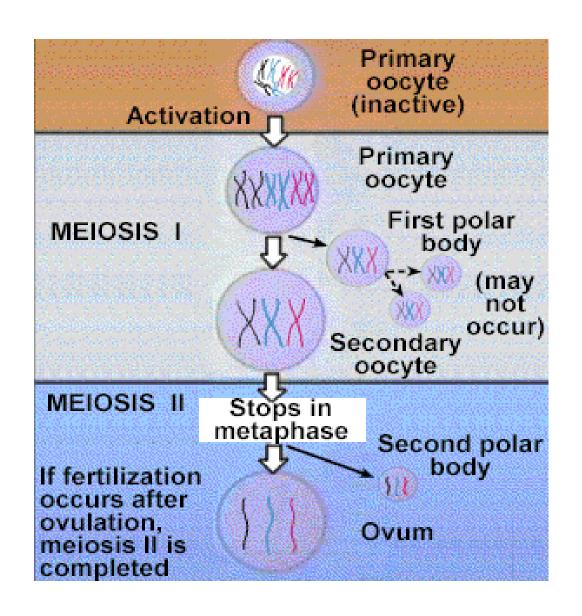

# Ooogenesis - stages of the oocyte development

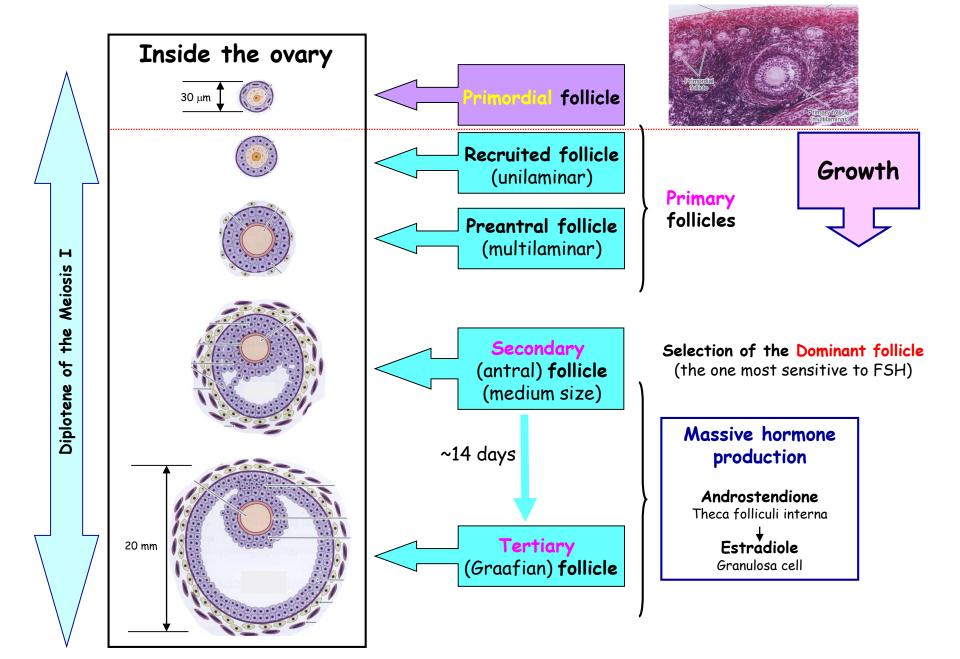

# Oogenesis - Overall picture inside the ovary

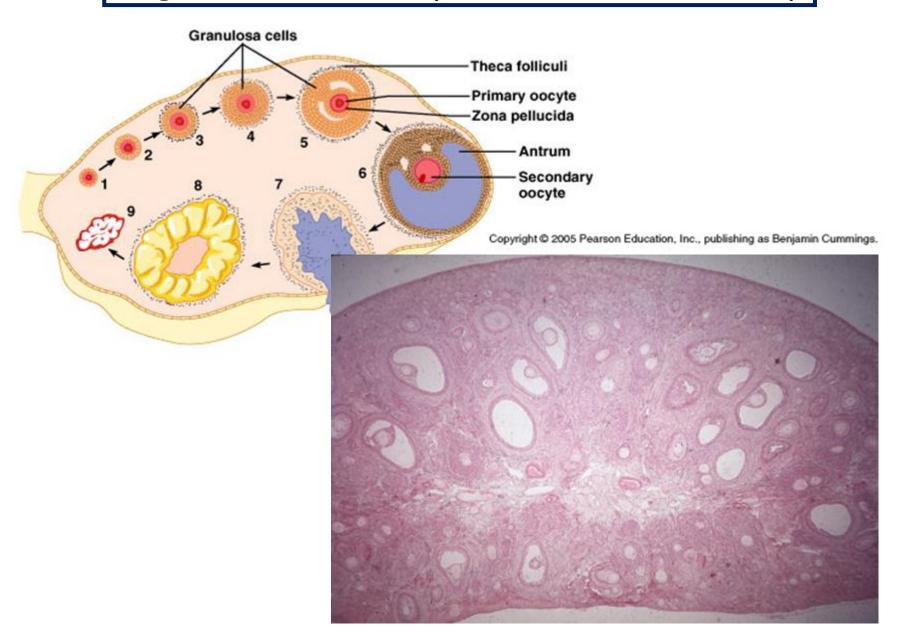

# Oogenesis - Primordial follicles

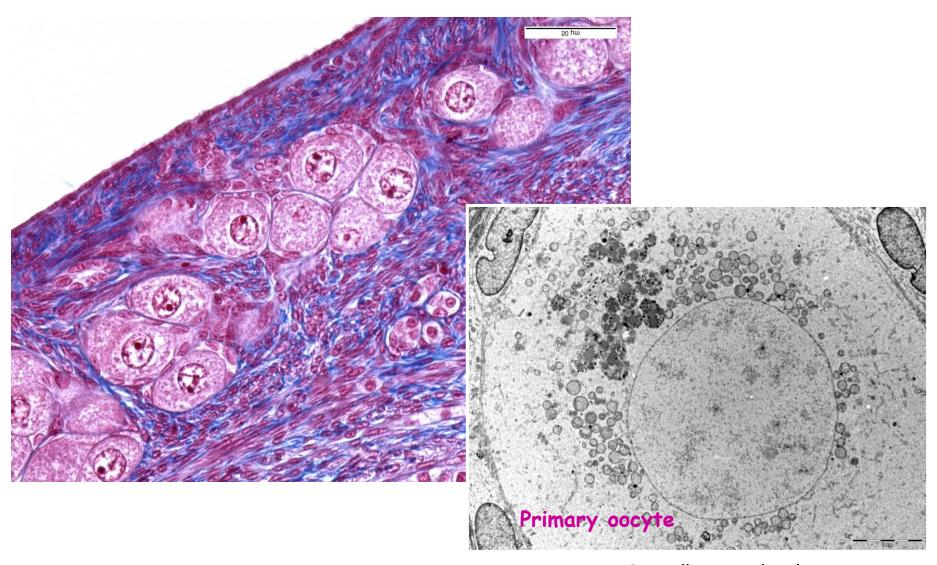

- · Organelles around nucleus
- · Abundant mitochondria
- · Abundant RER

# Oogenesis - Primary follicles

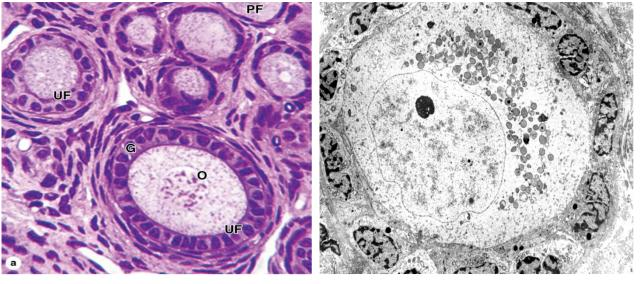

Unilaminar

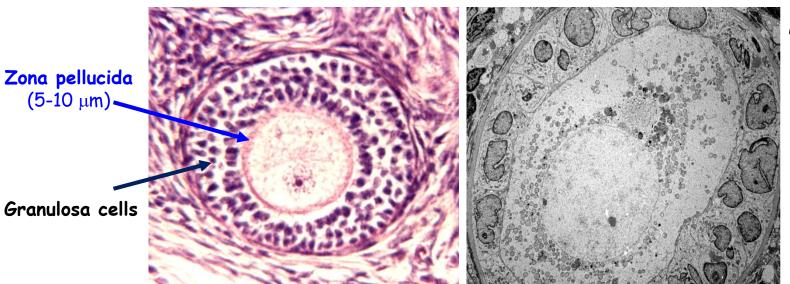

Multilaminar

# Oogenesis - Secondary (antral) follicles

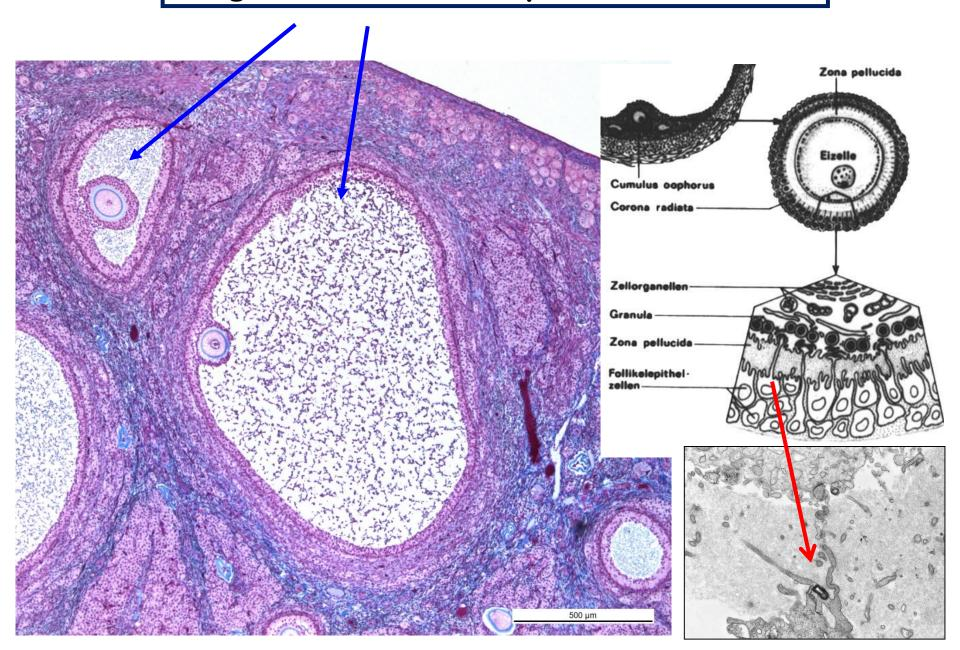

# Oogenesis - Tertiary (Graafian, preovulatory) follicle

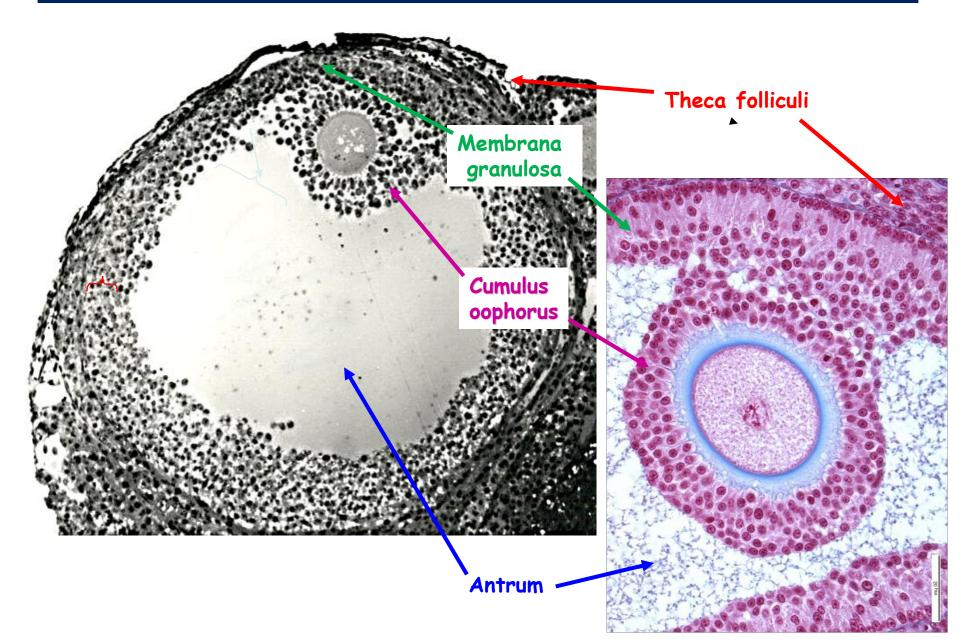

# Oogenesis - Wall of tertiary follicle

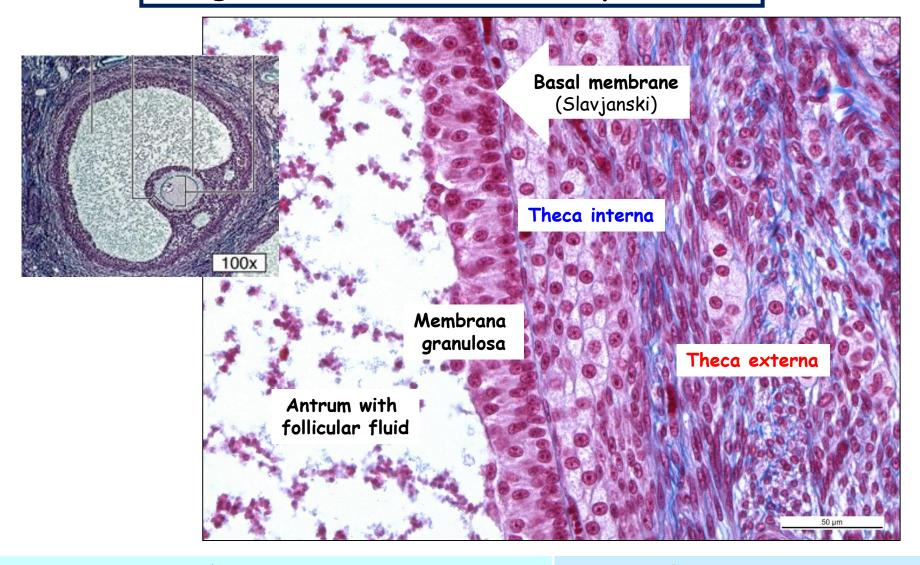

#### Theca interna

- Vascularized
- Androstendione to granulosa cells estradiol

#### Theca externa

• Fibrous with smooth m. cells

# Oogenesis - MI phase oocyte surrounded by corona radiata

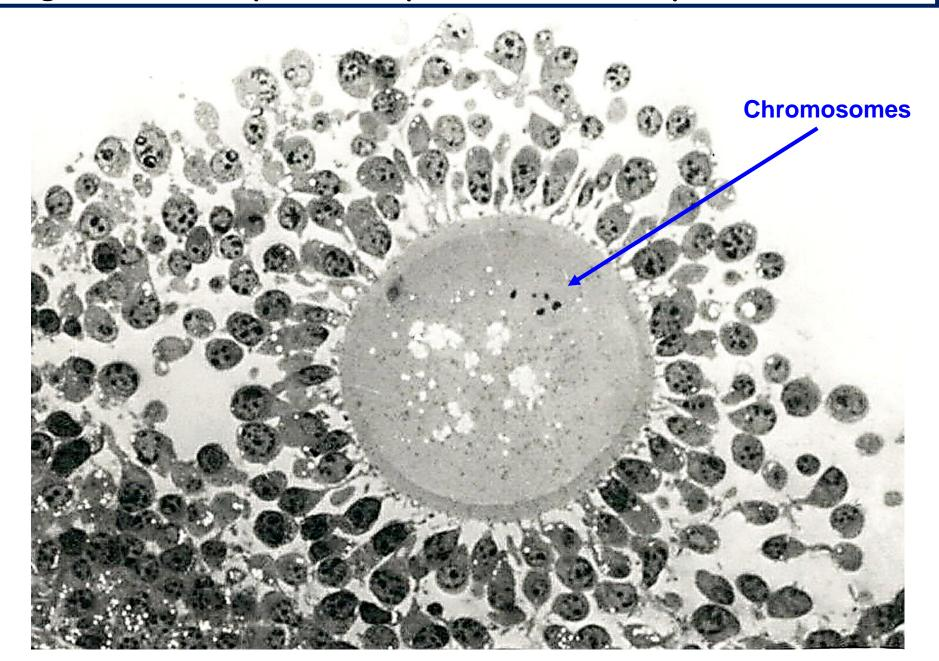

# Oogenesis - MII phase oocyte

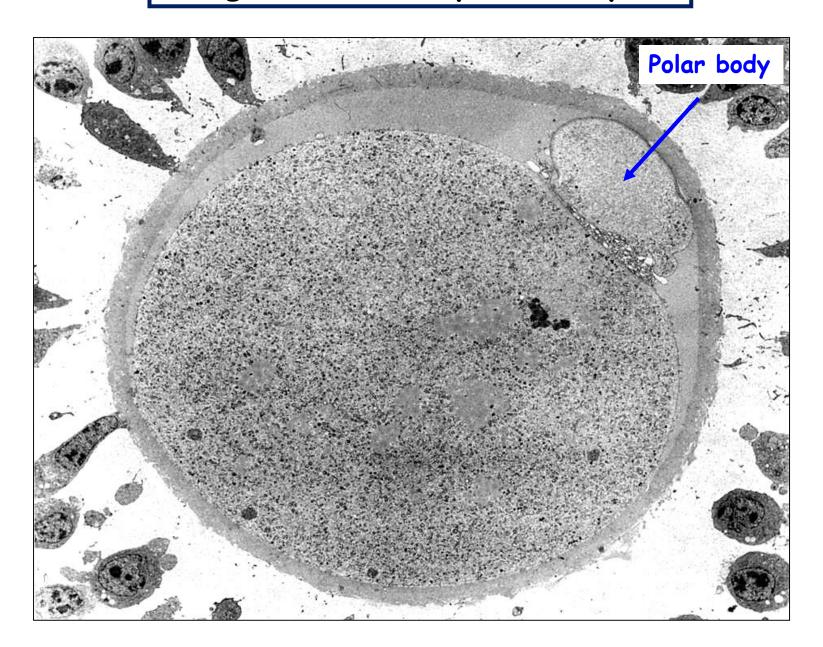

# Oogenesis - Ovulation

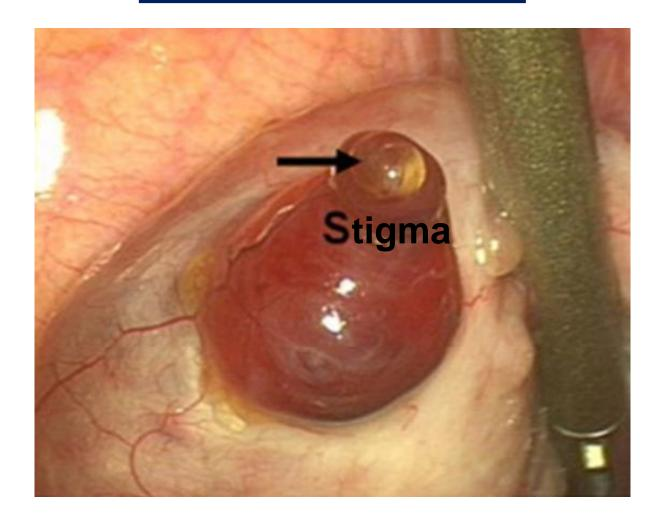

- initiated by LH surge
- no blood flow at stigma ischemia smooth muscle contractions theca f. externa

# Oogenesis - Ovulated oocyte

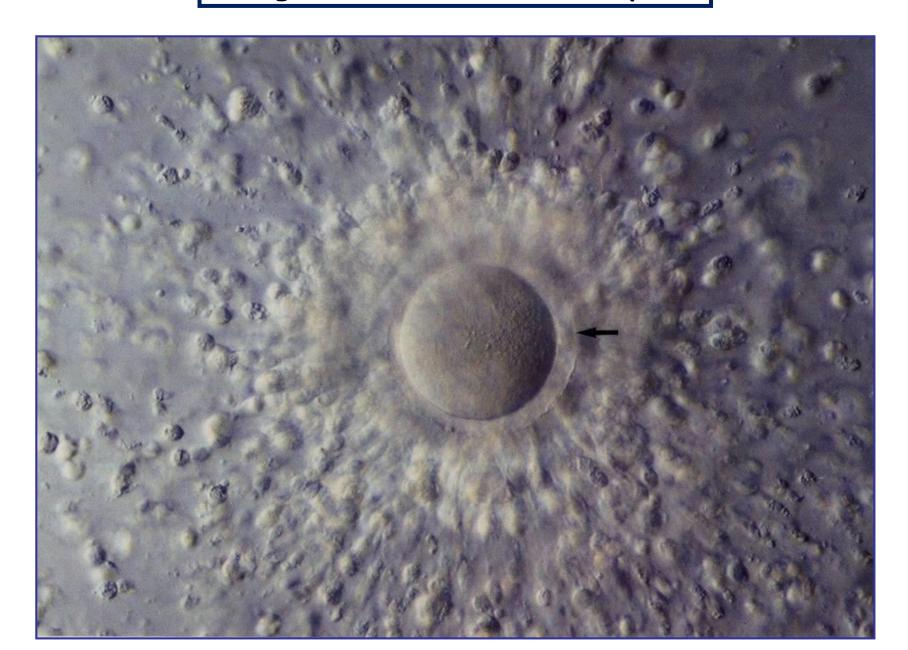

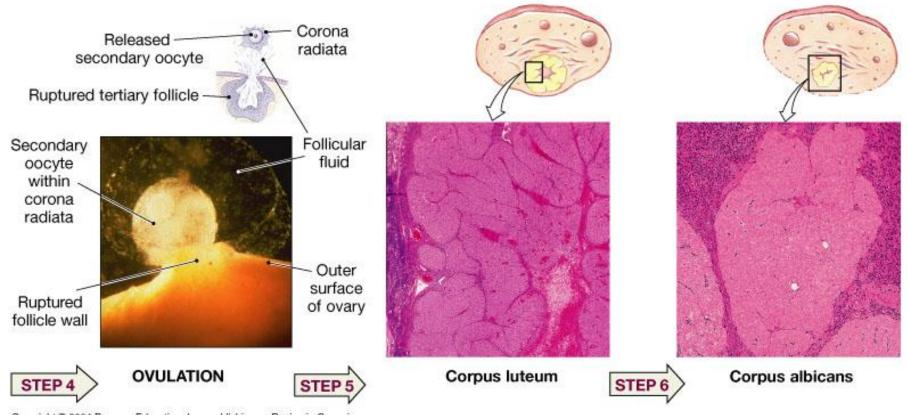

Copyright © 2004 Pearson Education, Inc., publishing as Benjamin Cummings.

#### Granulosa cells - Granulosa lutein cells

- large (20-30 μm)
- 80 % of CL
- convert androstendione to progesterone and estradiol

#### Theca interna cells - Theca lutein cells

- smaller (10-15 μm)
- production of steroids
- vascularized fenestrated caps.

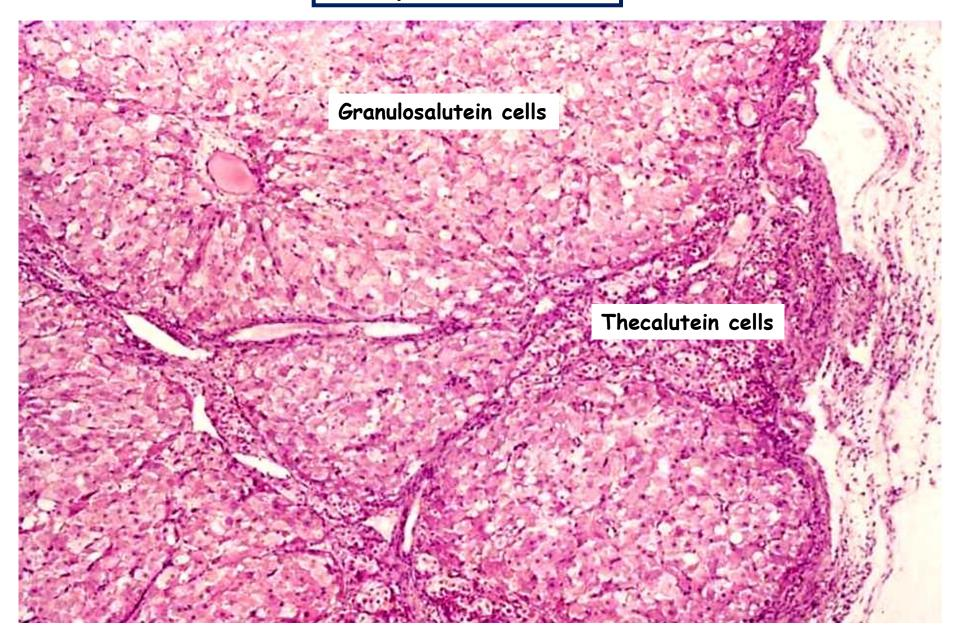

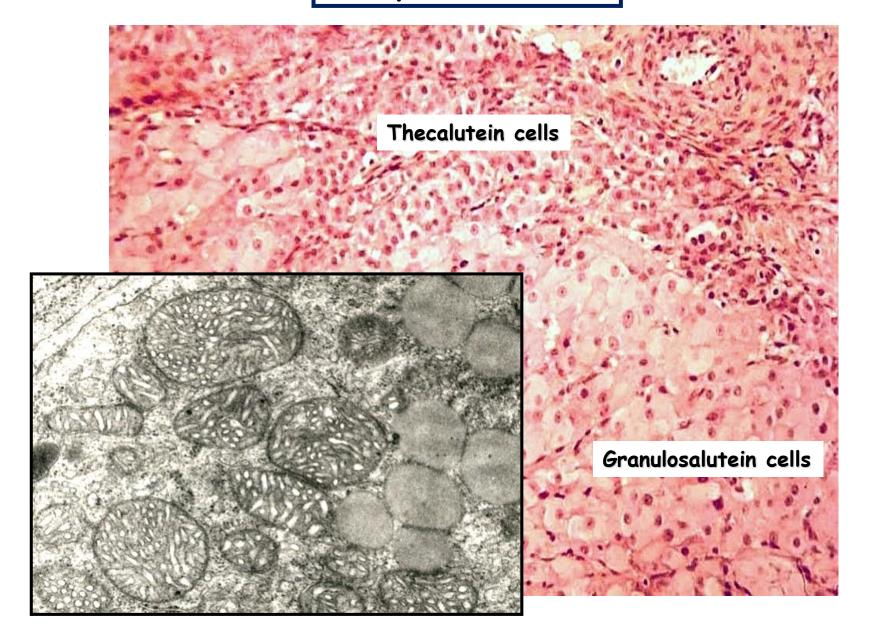

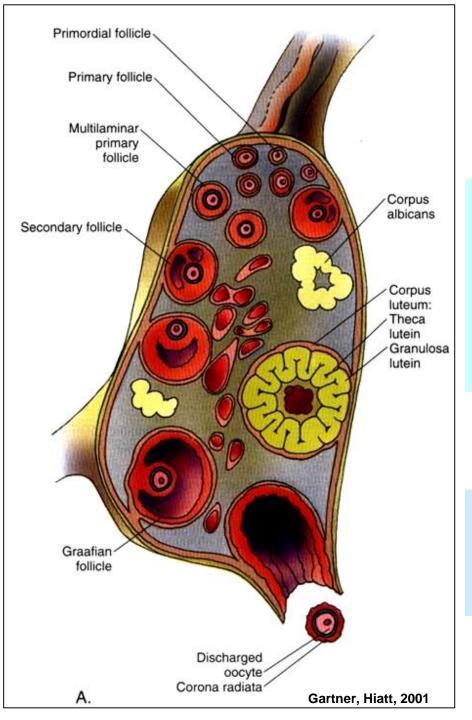

#### CL graviditatis

- diameter 2 3 cm
- maintains pregnancy
- mantained by chorionic gonadotropin (HCG)
- maximal at 2 months
- changes to c. albicans at month 4-5

#### CL menstruationis

- 10 12 days
- changes to c. albicans
   (dense connective tissue collagen + fibroblasts)

# Corpus luteum & albicans

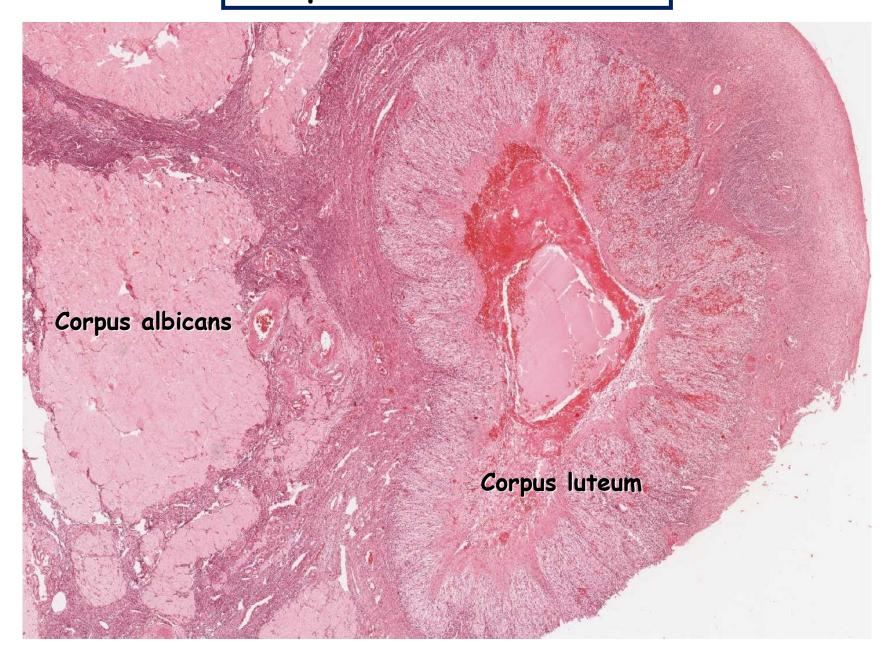

# Corpus albicans

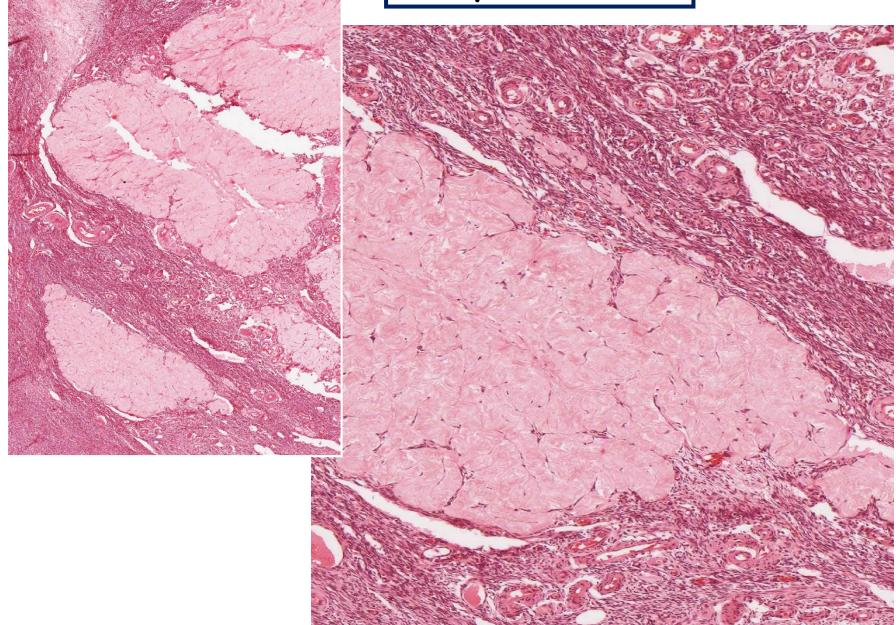

# Follicular atresia

- all types of follicles apoptosis of follicular cells autolysis (autophagy) oocytes phagocytosis by macrophages zona pellucida and basal lamina persist the longest time

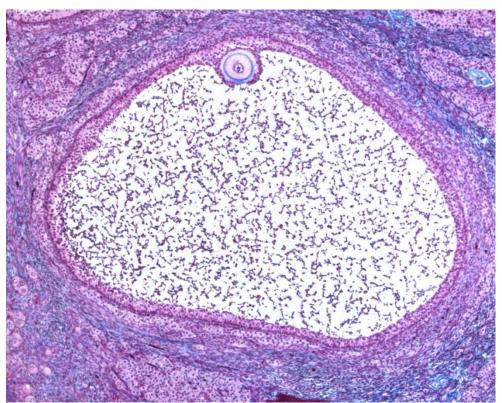

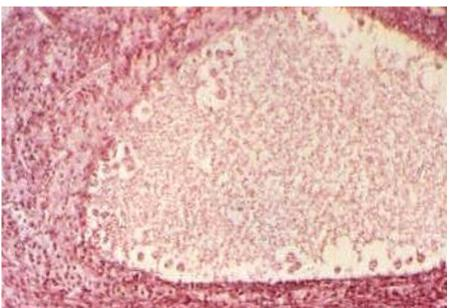

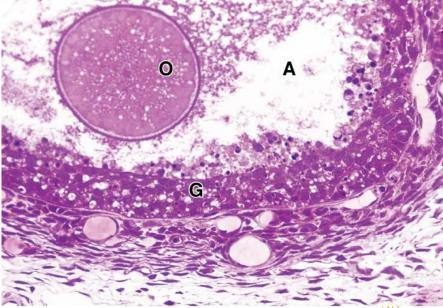

# Ovarian cycle - 28 days

#### Preovulatory phase

- days 1 to 14
- growth and maturation of follicles
- production of steroid hormones

#### **Ovulation**

at day 15

#### Postovulatory phase

- days 16 to 28
- corpus luteum
- production of progesterone

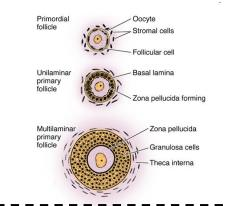

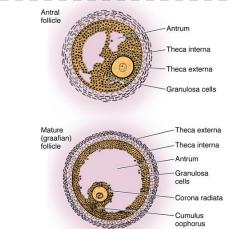

Mescher, 2010

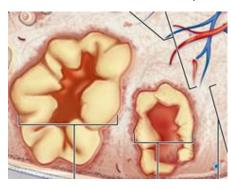

# Uterine tubes = Fallopian tubes = Oviducts

- connect the ovaries to the uterus
- 12 to 15 cm long x 0.7 to 5 cm in diameter
- location of fertilization and early embryonic development

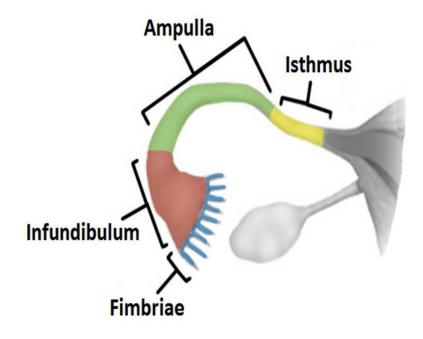

Teachmeanatomy.info

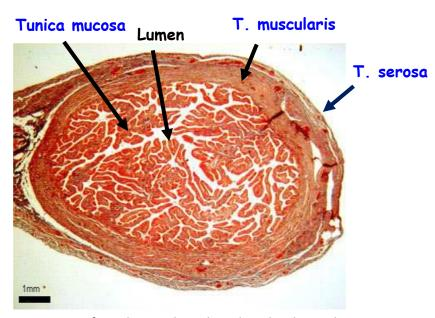

University of Leeds Histolgoy, histology.leeds.ac.uk

# Oviduct – Ampula

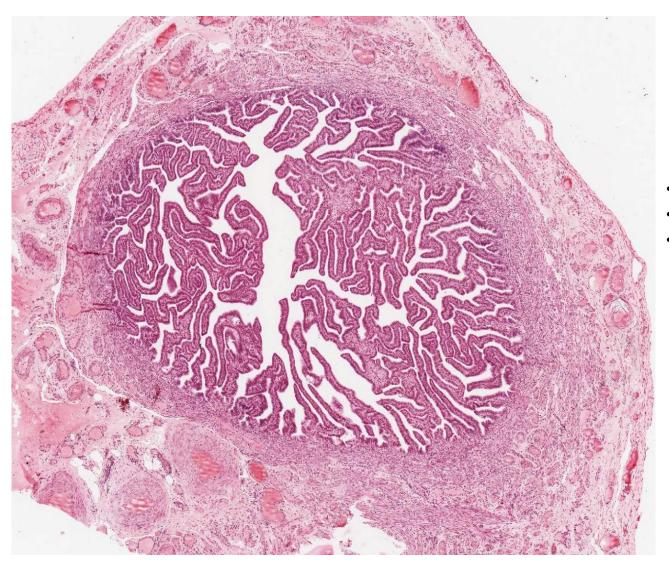

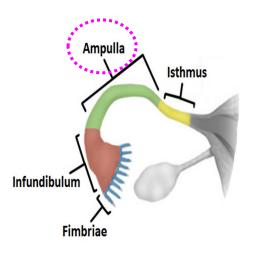

- highly branched mucosa
- longitudinal folds
- labyrinth

# Oviduct – Ampula

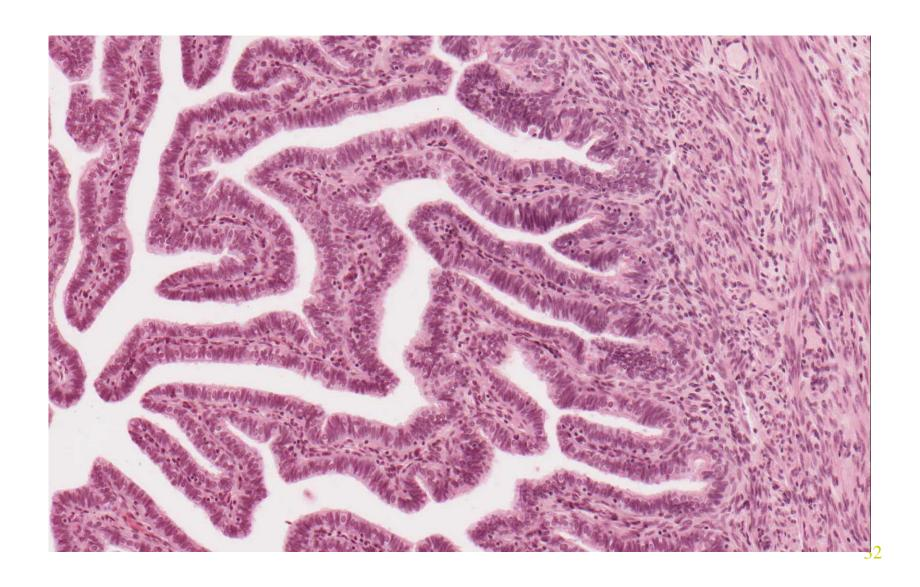

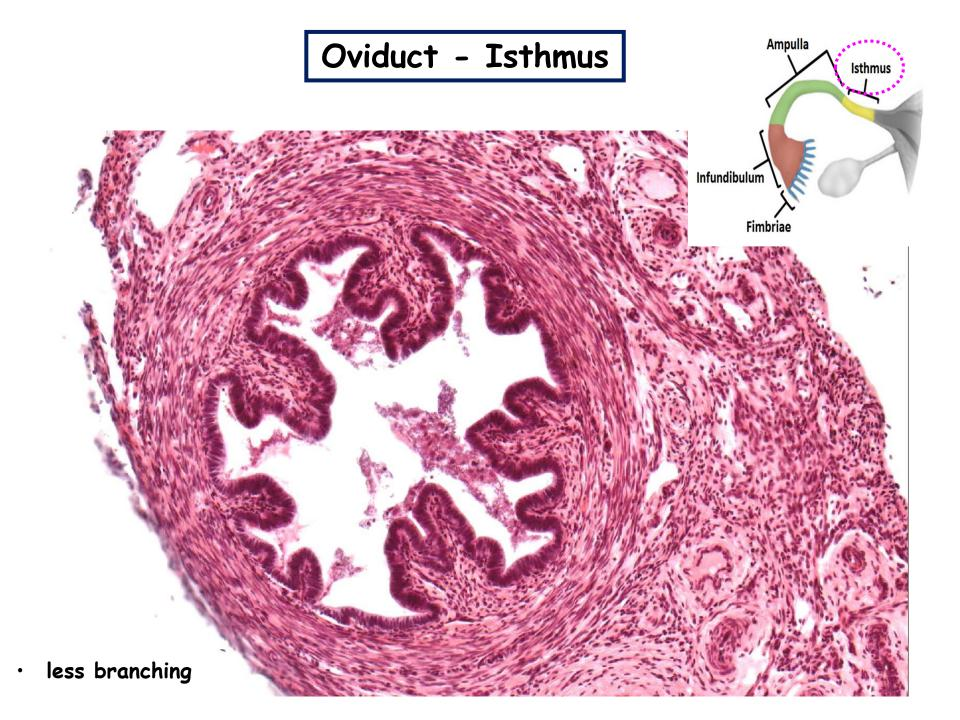

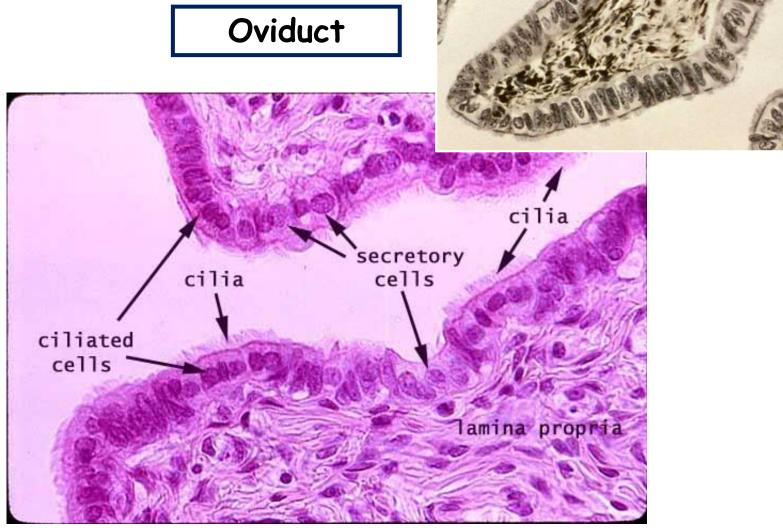

#### Tunica mucosa

- lamina epithelialis simple columnar epithelium
- 1.) CILIATED CELLS -possess many cilia- transport of the ovum and embryo
- 2.) SECRETORY CELLS (PEG) secrete a nutrient rich medium
- lamina propria loose connective tissue (is richly vascularized!)

## Uterus 1

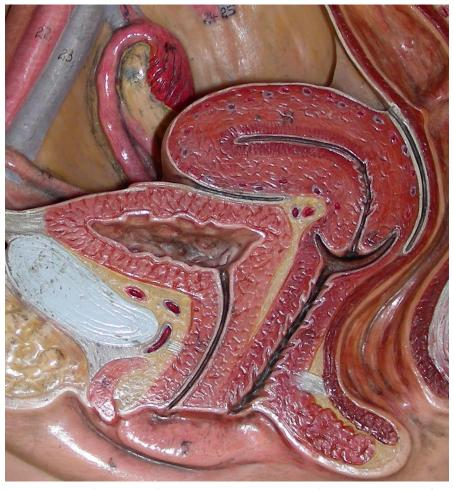

- Mechanical protection and nutritional support to developing embryo
- Bends anteriorly (anteflexion)
- Stabilized by broad, uterosacral, round, and lateral ligaments

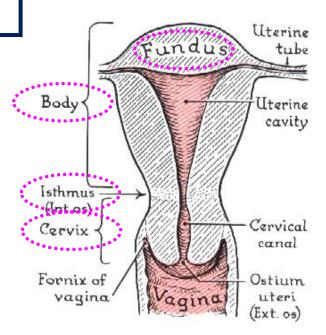

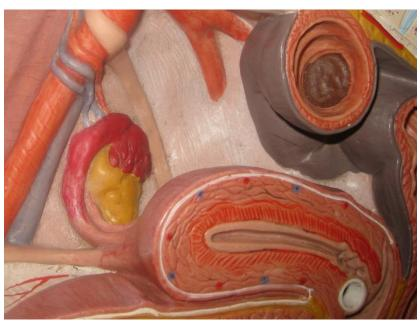

### Uterus 2

#### Uterine wall ~ 1.5 - 2 cm

- 1. Endometrium T. Mucosa
- 2. Myometrium T. muscularis
- 3. Perimetrium T. Serosa

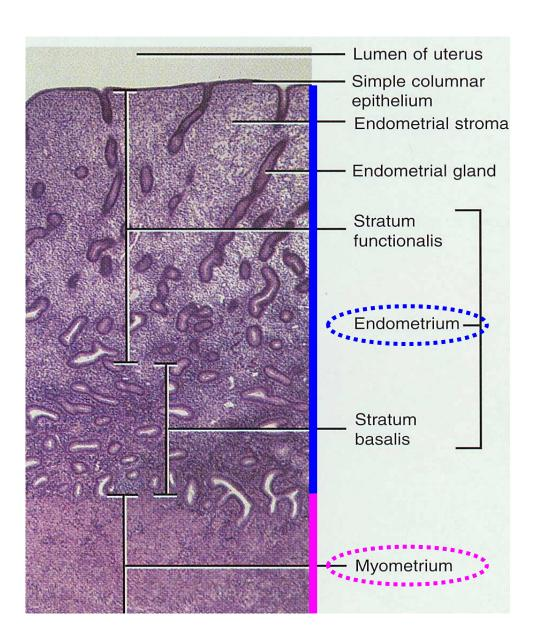

#### Uterus - Endometrium 1

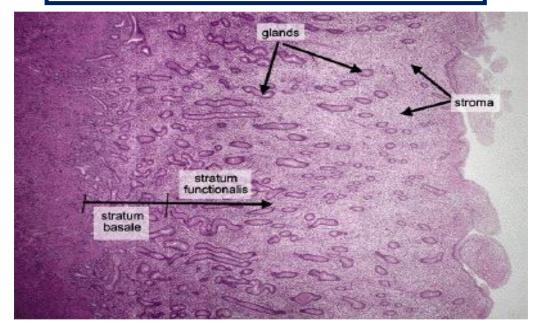

Dartmouth Medical School, Virtual Histology http://www.dartmouth.edu/~anatomy/Histo

- consists of lamina epithelialis and lamina propria
- epithelial lining simple columnar epithelium containing secretory and ciliated cells
- lamina propria loose connective tissue with many stellate fibroblasts, contains abundant amorphous ground substance uterine glands simple tubular glands (covered by simple columnar epithelial cells)

#### 1. Stratum functionalis (~ 5 mm)

- o exhibit dramatic changes during menstrual cycle every month (hormone-driven)
- shed during menstruation!

#### 2. Stratum basale (~ 1 mm)

- o undergoes little changes during the menstrual cycle
- o not shed during menstruation!
- o provides a new epithelium and lamina propria for the renewal of the endometrium!

## Uterus - Endometrium 2

Simple columnar epithelium

Endometrial glands

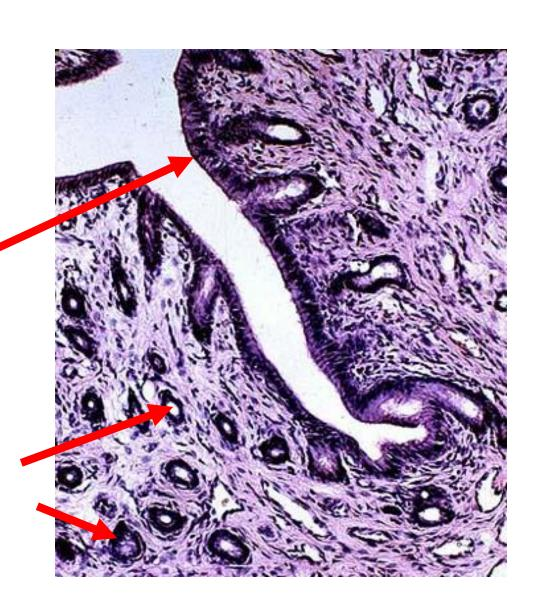

# Uterus - Endometrium - Blood supply

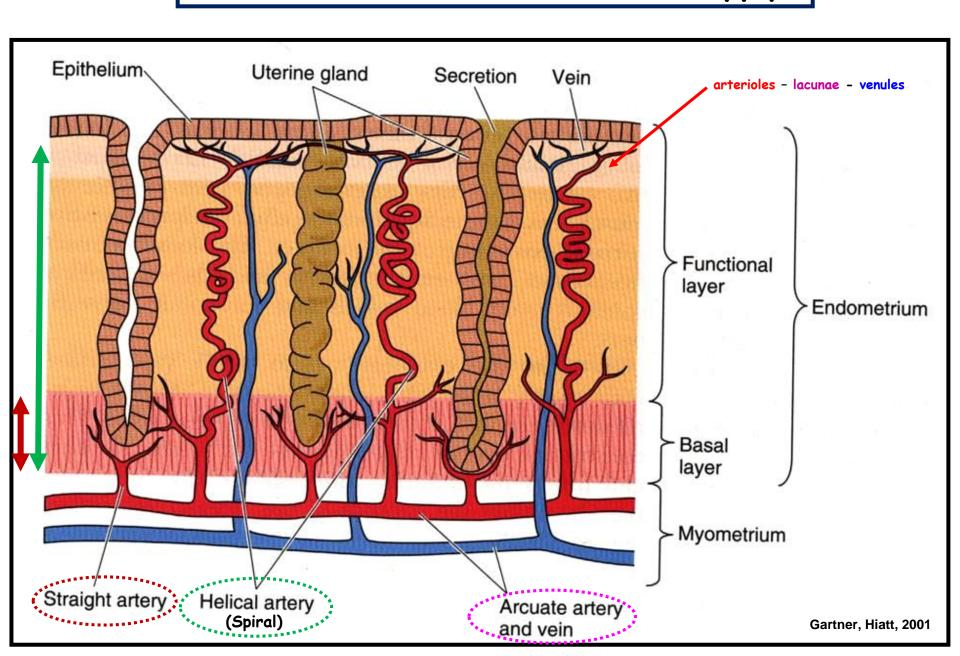

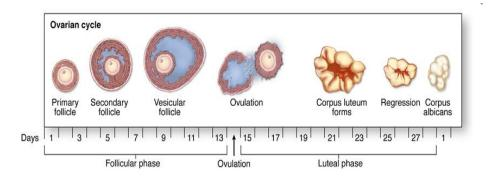

# Gonadotropin levels Pays The pays of the payon in the p

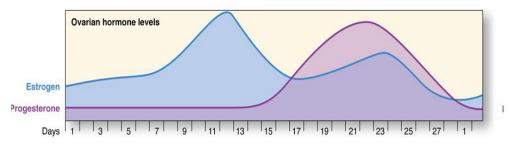

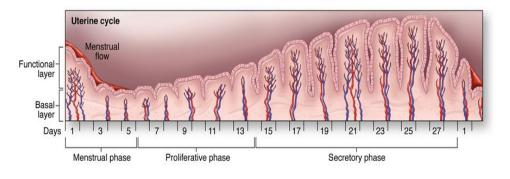

### Uterus - Menstrual cycle

(28 days)

Menstrual phase (days 1 - 4)

Proliferative phase (days 5 - 15) (driven by estrogens)

Secretory phase (days 16 - 27) (driven by progesteron)

Ischemic phase (day 28)

## Endometrium - Proliferative phase

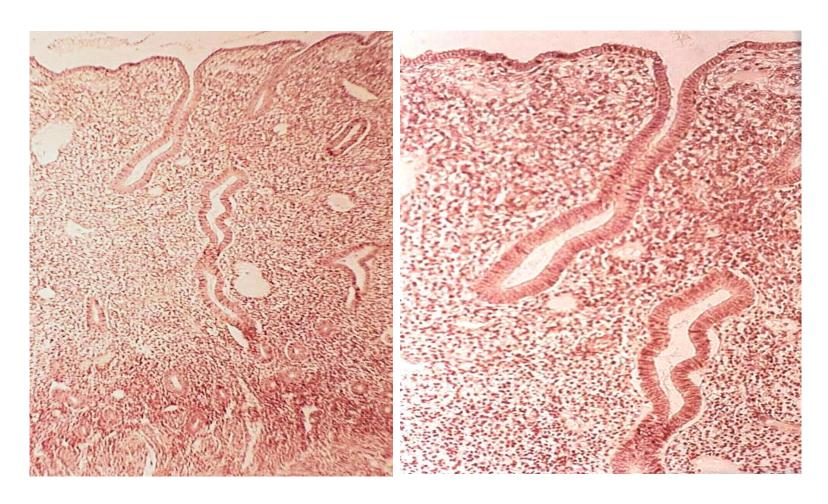

- · rising estrogen from the developing follicles
- · the stratum basalis is regrowing the stratum functionalis new glands form
- · long and straight uterine glands which are not yet functional

## Endometrium - Secretory phase

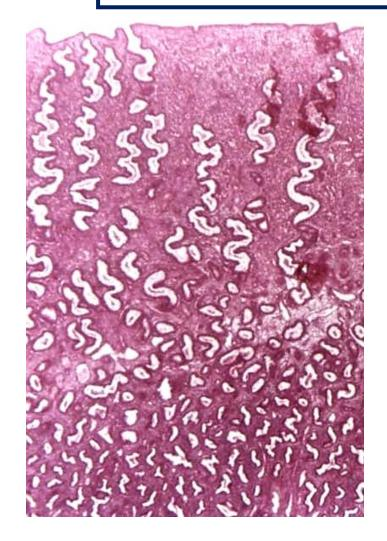

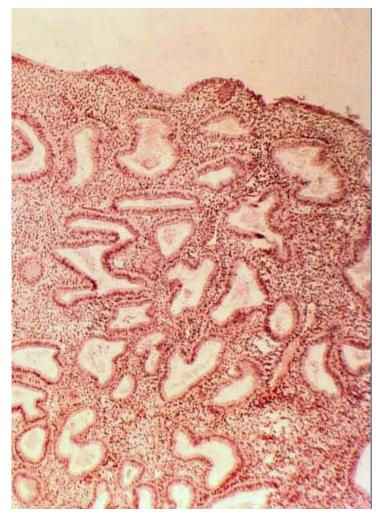

Sobotta, 1995

- · under the control of estrogen and progesterone from the corpus luteum
- · the uterine glands of the stratum functionalis begin to function, producing glycogen
- · the curvy and dilated glands and elongated spiral arteries

## Endometrium - Menstrual phase

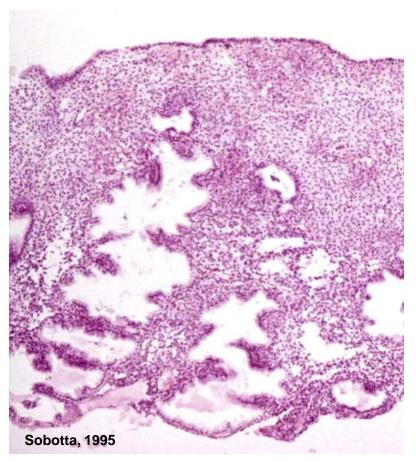

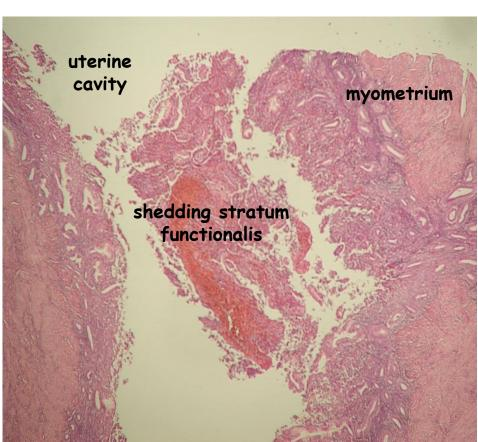

- · lack of estrogen and progesterone from the dead corpus luteum
- the stratum functionalis dies and loses its anatomical integrity, breaking lose and shedding from the stratum basalis

## Uterus - Myometrium

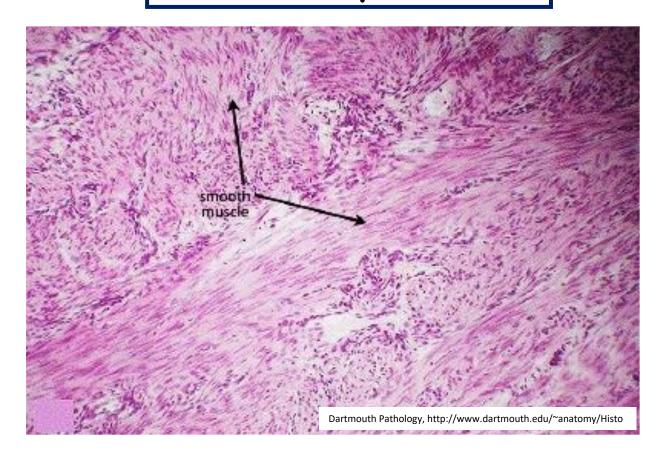

- three interwoven layers of smooth muscle
- · during pregnancy smooth muscle cell hyperplasia + hypertrophy
- · contract in response to oxytocin during labor to expel the fetus from the uterus

## The Cervix + Orificium externum uteri

- 2-3 cm in length
- cylindrical shape
- cervical canal connects lumen of uterus to lumen of vagina
- numerous mucous glands
- changes thickness throughout ovulation cycle
- important for pregnancy and childbirth
- contributes to capacitation

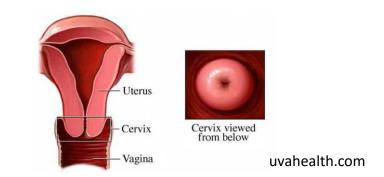

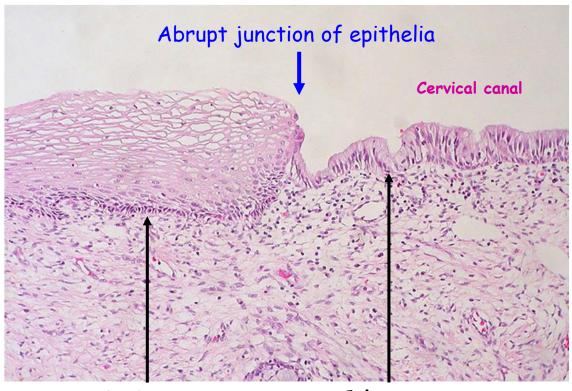

Stratified squamous ep.

Columnar ep.

# The Cervix

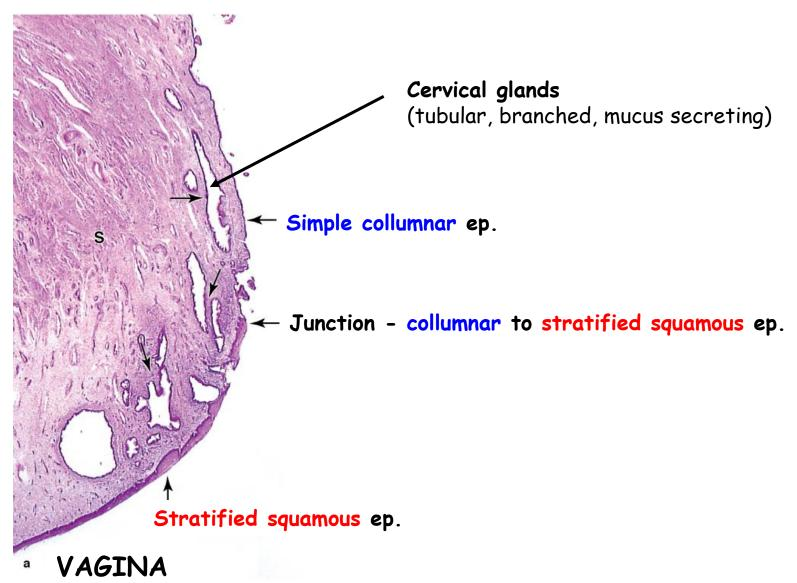

# Vagina 1

- receives sperm during copulation
- serves as birth canal

#### 3 tissue layers

- a) mucosal layer inner layer; non-keratinizing stratified squamous
- b) muscular layer middle layer; smooth muscle in two layers
- c) advetitia outer layer; areolar connective tissue

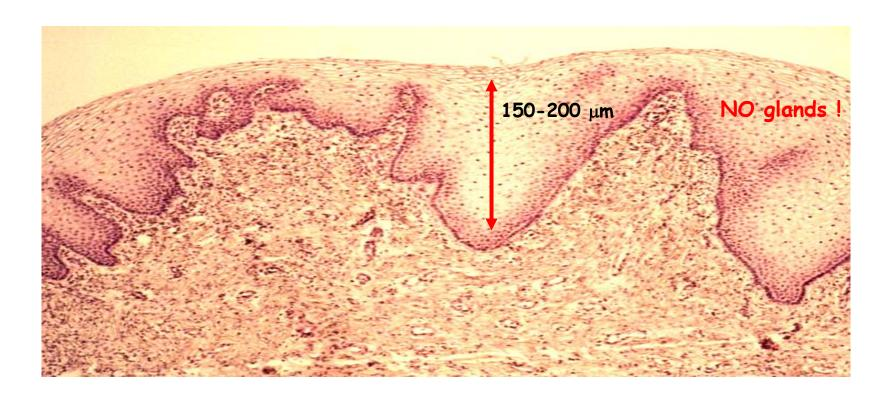

# Vagina 2

Epithelial cells sythesize and accumulate glycogen (upon stimulation by estrogens)

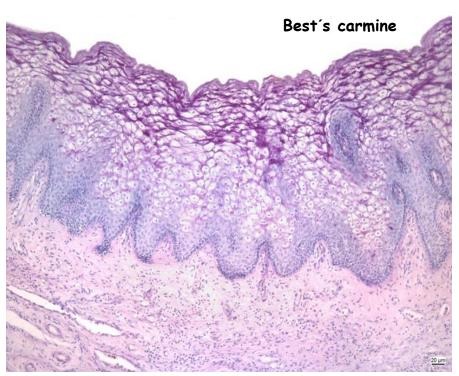

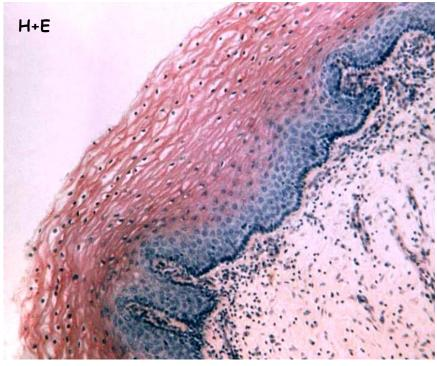

# Vagina 3

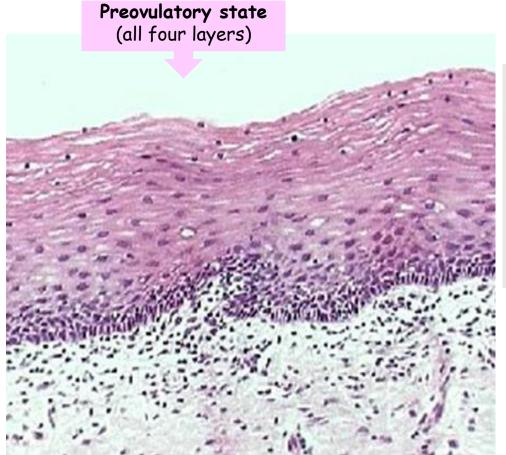

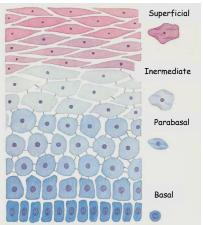

#### Released after ovulation

- glycogen Lactobacillus
- acidification

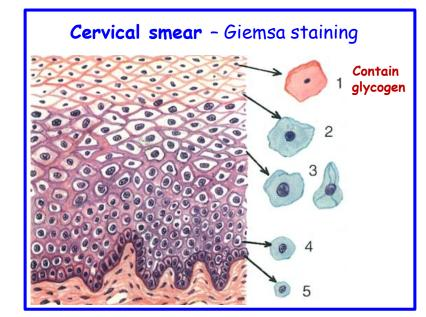



Covered by hairless skin

Nerves Veins

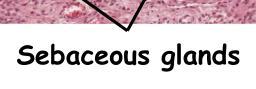

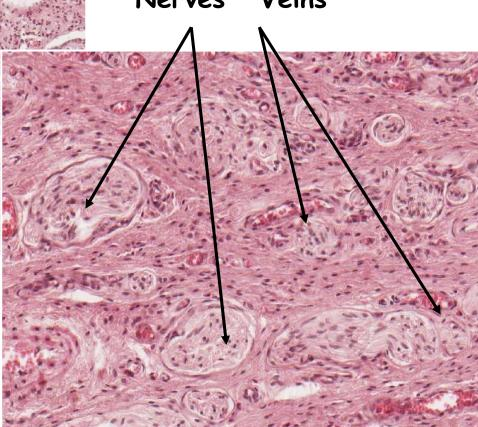

#### Temporary organ

#### **Functions**

- 1) transport (water, oxygen, carbon dioxide, nutrients, antibodies, drugs, waste, ...)
- 2) metabolism (synthesis of glycogen, cholesterol, fatty acids)
- 3) hormonal production

steroids: progesteron, estrogen - maintenance of pregnancy

peptides: human chorionic gonadotropin, human placentar lactogen, relaxin, leptin, growth factors)

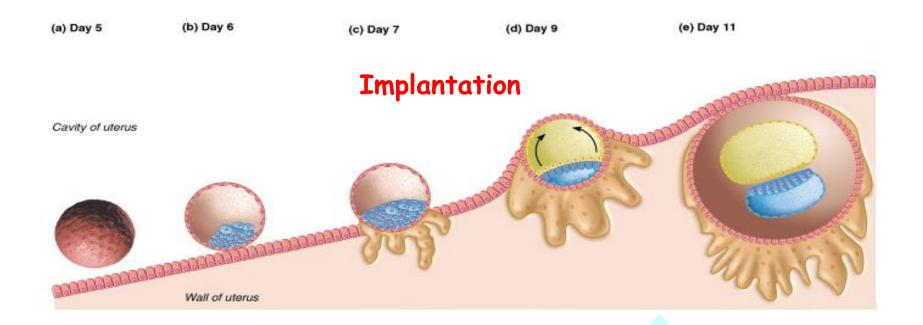

Copyright @ Pearson Education, Inc., publishing as Benjamin Cummings.

Syncytiotrophoblast invades the sorrounding stroma

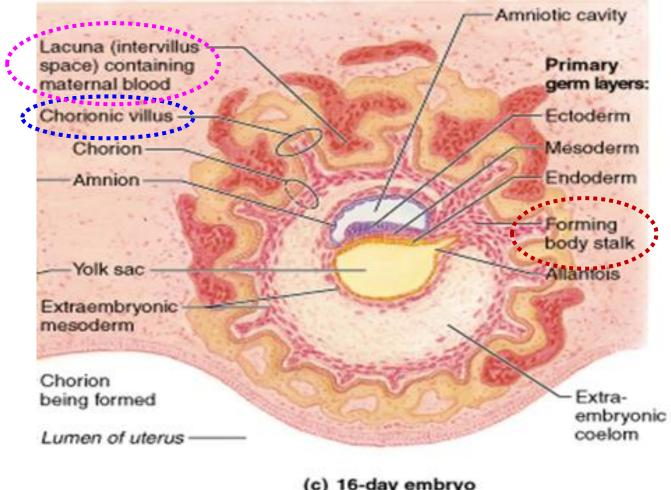

(c) 16-day embryo

Chorionic villi - finger like projection of embryonic tissue that come in contact with bleeding endometrium

Decidual cells - fibroblast of endometrium (large, cuboidal, very active proteosynthesis) Placenta - thick disk made by decidua and chorionic villi (formed at the start of month 4)

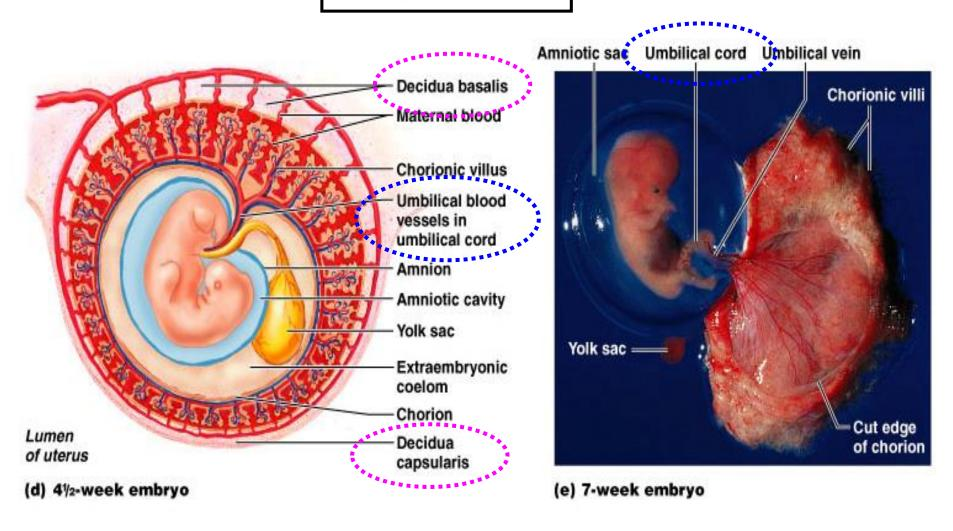

Decidua basalis - between embryo and myometrium

Decidua capsularis - between embryo and the uterine lumen (thins as the embryo grow)

discoid 15 - 20 cm 400 - 600 g

#### Placenta 4

#### Discoidalis + Hemochorialis

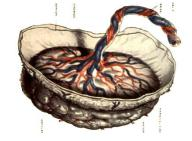

- pars fetalis chorion plate, chorion villi (anchored, free = terminal)
- · pars materna decidua basalis
- intervilous spaces develop from lacunes

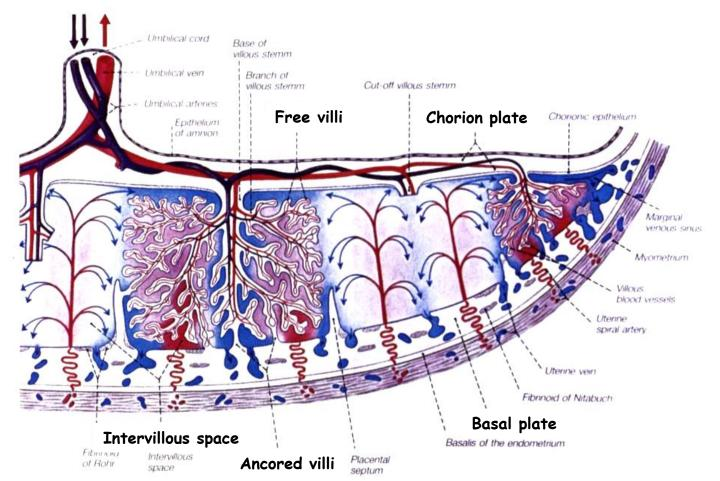

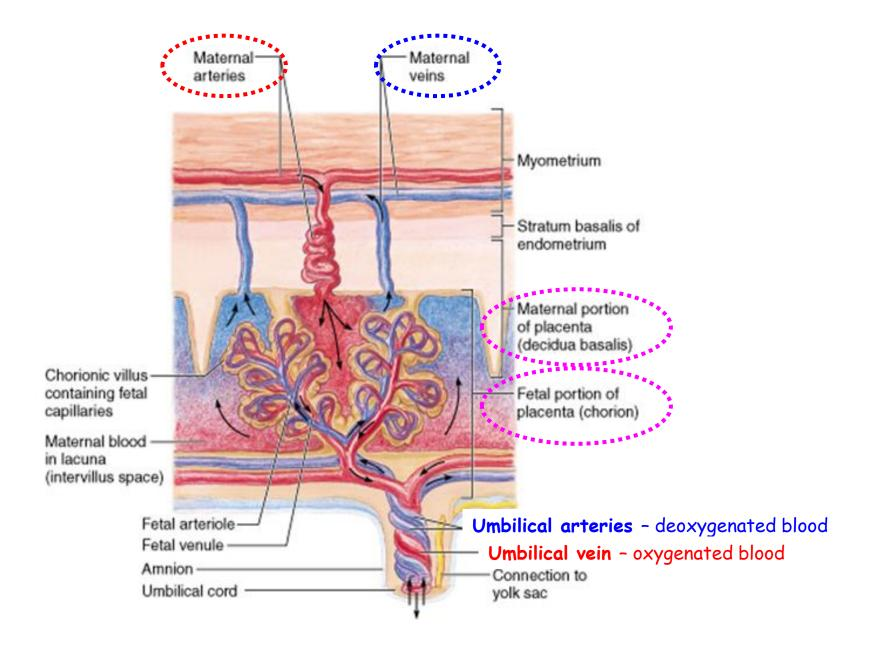

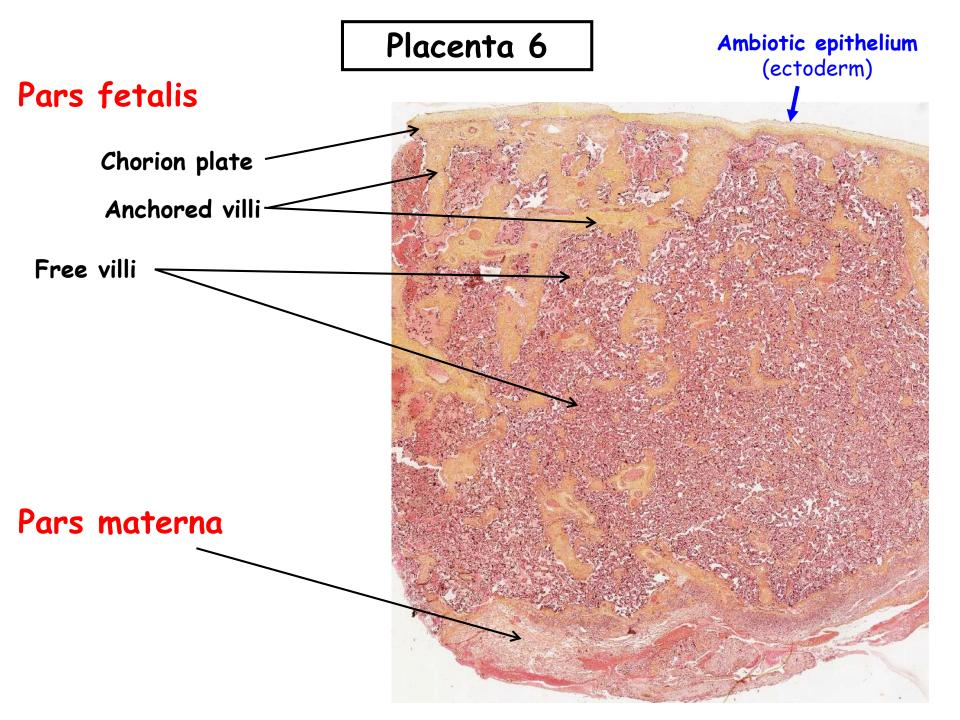

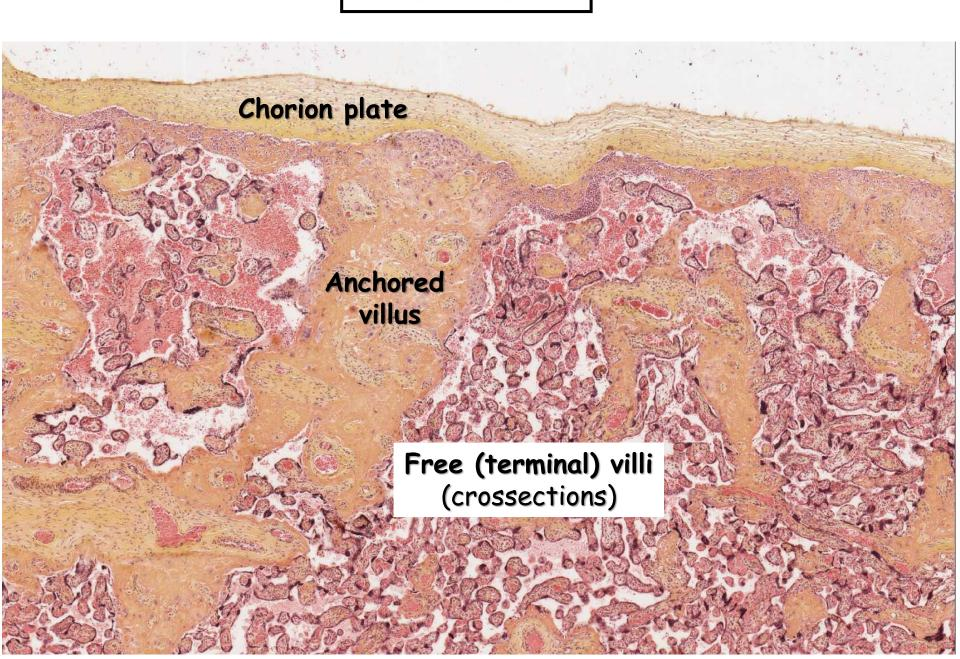

# Placenta 8 - Free villi

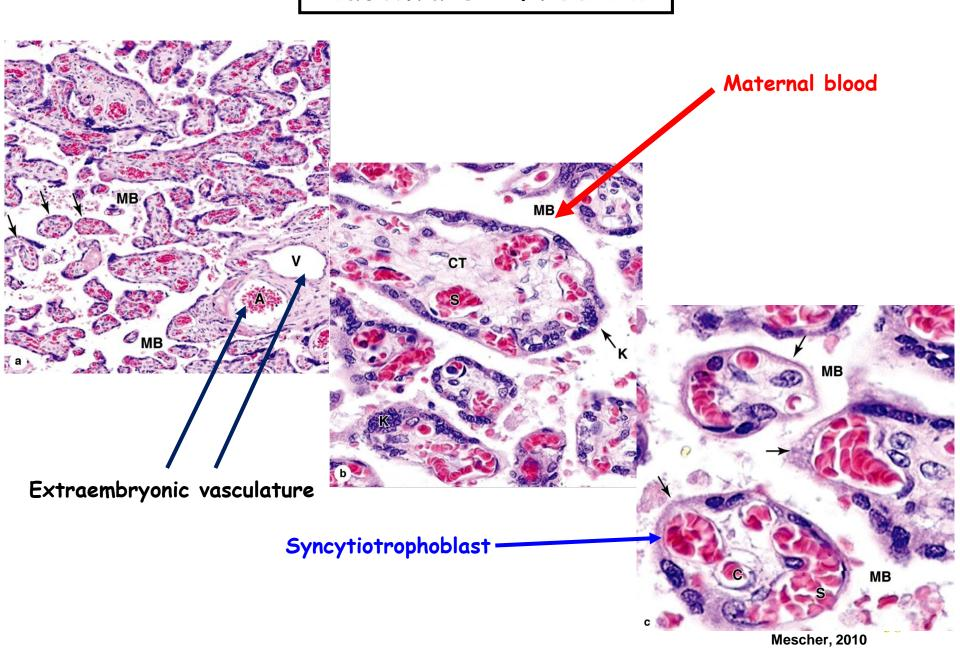

#### Placental barrier

#### Until mid pregnancy

- capillary endothelium
- basal lamina of endothelium
- mucous connective tissue
- cytotrophoblast
- basal lamina of syncytiotrophoblast
- syncytiotrophoblast

#### Since month 5

- capillary endothelium
- basal lamina of endothelium
- basal lamina of syncytiotrophoblast
- syncytiotrophoblast

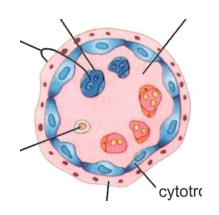

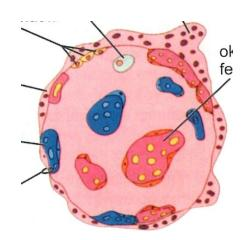

## Umbilical cord

- links foetus to placenta
- · about 55 cm in legth

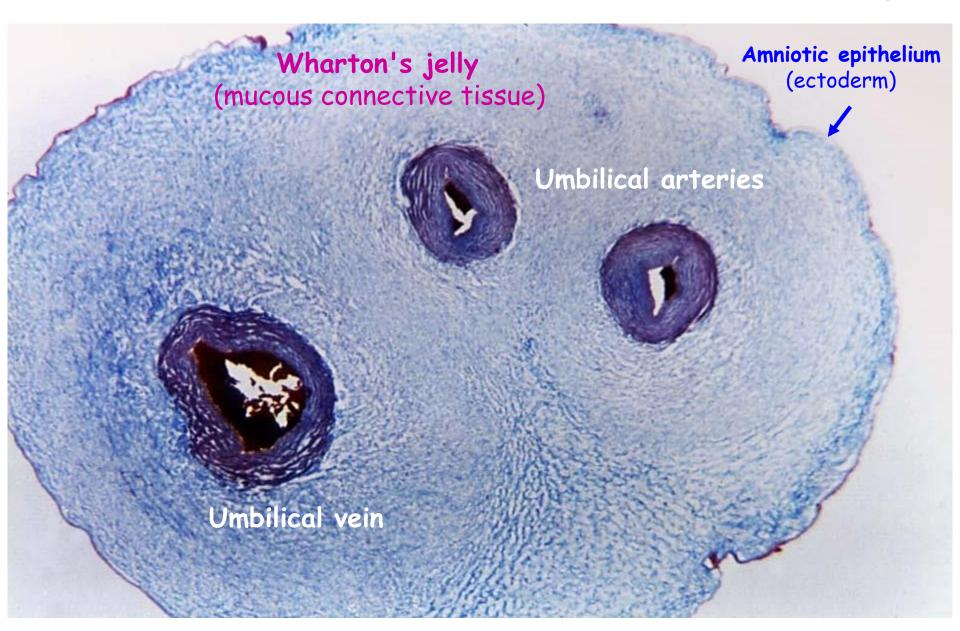

# Thank you for your attention!

Questions and comments at: ahampl@med.muni.cz